



**University of  
Zurich**<sup>UZH</sup>

**Zurich Open Repository and  
Archive**

University of Zurich  
University Library  
Strickhofstrasse 39  
CH-8057 Zurich  
[www.zora.uzh.ch](http://www.zora.uzh.ch)

---

Year: 2014

---

## **Pheochromocytoma crisis**

Tschuor, Christoph ; Sadri, Helen ; Clavien, Pierre-Alain

**Abstract:** KEY CLINICAL MESSAGE: Adrenergic crisis induced by a pheochromocytoma leads to life-threatening catecholamine-induced hemodynamic disturbances. Successful treatment of a pheochromocytoma crisis demands prompt diagnosis, vigorous pharmacological therapy and emergent tumor removal, if the patient continues to deteriorate.

DOI: <https://doi.org/10.1002/ccr3.6>

Posted at the Zurich Open Repository and Archive, University of Zurich

ZORA URL: <https://doi.org/10.5167/uzh-104319>

Journal Article

Published Version



The following work is licensed under a Creative Commons: Attribution-NonCommercial-NoDerivs 3.0 Unported (CC BY-NC-ND 3.0) License.

Originally published at:

Tschuor, Christoph; Sadri, Helen; Clavien, Pierre-Alain (2014). Pheochromocytoma crisis. *Clinical Case Reports*, 2(1):14.

DOI: <https://doi.org/10.1002/ccr3.6>

## CLINICAL IMAGE

### Pheochromocytoma crisis

Christoph Tschuor, Helen Sadri & Pierre-Alain Clavien

Department of Surgery and Transplantation, University Hospital Zurich, Raemistrasse 100, CH-8091, Zurich, Switzerland

#### Correspondence

Pierre-Alain Clavien, Department of Surgery, University Hospital Zurich, Raemistrasse 100, CH-8091 Zurich. Tel: +41 44 255 3300; Fax: +41 44 255 4999; E-mail: [clavien@access.usz.ch](mailto:clavien@access.usz.ch)

#### Funding Information

No funding information provided.

Received: 21 June 2013;

Accepted: 28 July 2013

*Clinical Case Reports* 2014; 2(1): 14

doi: 10.1002/ccr3.6

#### Question

What is the correct patient's diagnosis, and which is the most appropriate treatment?

- (A) A pheochromocytoma, treatment by tumor removal
- (B) A pheochromocytoma crisis, treatment by emergent tumor removal
- (C) A pheochromocytoma crisis, treatment by emergent tumor removal if vigorous pharmacological therapy fails
- (D) A pheochromocytoma, treatment by vigorous pharmacological therapy

Correct answer: C

A 49-year-old woman presented with a 1-day history of nausea. ECG showed anterior ST-segment elevations (V1–V6) (Figure A) and the troponin test was positive. Echocardiography disclosed anterior hypokinesia of the left ventricle



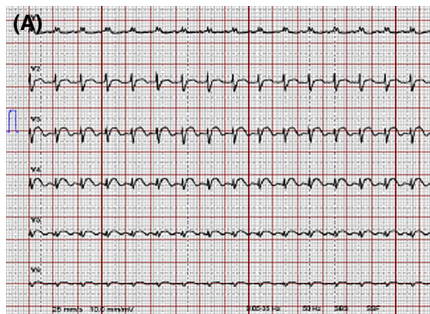

#### Key Clinical Message

Adrenergic crisis induced by a pheochromocytoma leads to life-threatening catecholamine-induced hemodynamic disturbances. Successful treatment of a pheochromocytoma crisis demands prompt diagnosis, vigorous pharmacological therapy and emergent tumor removal, if the patient continues to deteriorate

#### Keywords

Critical care medicine, general surgery

with a left ventricular ejection fraction (LVEF) of 23%. The patient developed a cardiogenic shock accompanied by acute liver, kidney, and respiratory failures. Computed tomography showed an 8-cm right-sided adrenal mass with central necrosis (Figure B), which was removed *in toto* during emergency surgery (Figure C). Adrenergic crisis induced by a pheochromocytoma leads to life-threatening, catecholamine-induced hemodynamic disturbances. Successful treatment of a pheochromocytoma crisis demands prompt diagnosis, vigorous pharmacological therapy, and emergent tumor removal, if the patient continues to deteriorate.

#### Financial Support

None.

#### Conflict of Interest

None declared.

