

Departement für Nutztiere, Klinik für Reproduktionsmedizin  
der Vetsuisse-Fakultät Universität Zürich

Direktor: Prof. Dr. Heiner Bollwein

**Effect of xylazine, isoxsuprine and lidocaine on Doppler sonographic uterine  
and umbilical blood flow measurements in cows during the last month of  
pregnancy**

Inaugural-Dissertation

zur Erlangung der Doktorwürde der  
Vetsuisse-Fakultät Universität Zürich

vorgelegt von

**Domenico Waldvogel**

Tierarzt

von Unteriberg SZ, Schweiz

genehmigt auf Antrag von

Prof. Dr. Ulrich Bleul, Referent

2014

Departement für Nutztiere, Klinik für Reproduktionsmedizin  
der Vetsuisse-Fakultät Universität Zürich

Direktor: Prof. Dr. Heiner Bollwein

**Effect of xylazine, isoxsuprine and lidocaine on Doppler sonographic uterine  
and umbilical blood flow measurements in cows during the last month of  
pregnancy**

Inaugural-Dissertation

zur Erlangung der Doktorwürde der  
Vetsuisse-Fakultät Universität Zürich

vorgelegt von

**Domenico Waldvogel**

Tierarzt

von Unteriberg SZ, Schweiz

genehmigt auf Antrag von

Prof. Dr. Ulrich Bleul, Referent

2014

# Contents

Abstract .....	3
1. Introduction.....	4
2. Materials and Methods .....	6
2.1 Animals.....	6
2.2 Study design.....	6
2.3. B mode and Doppler sonography.....	7
2.4. Data collection, analysis and statistics .....	8
2.5 Animal experiment permission .....	9
3. Results .....	9
3.1. Changes in B mode and Doppler sonographic variables during the last 4 weeks of gestation .....	9
3.1.1. Pulse rate in cows and fetuses.....	9
3.1.2. Diameter of the AUT and AUM.....	10
3.1.3. Resistance index, blood flow velocity and blood flow volume in the AUT and AUM .....	10
3.2. Comparison of B mode and Doppler sonographic measurements before and after medication .....	11
3.2.1. Pulse rates in cows and fetuses .....	11
3.2.2. Diameter of the AUT and AUM.....	12
3.2.3. Resistance index of the AUT and AUM .....	12
3.2.4. Time-averaged maximum velocity of the AUT and AUM.....	13
3.2.5. Blood flow volume in the AUT and AUM.....	13
3.3. Comparison of the experimental drugs .....	15
3.3.1. Pulse rate in cows and foetuses.....	15
3.3.2. Diameter of the AUT and AUM.....	15
3.3.3. Resistance index of the AUT and AUM .....	15
3.3.4. Time-averaged maximum velocity in the AUT and AUM.....	16
3.3.5. Blood flow volume in the AUT and AUM.....	16
4. Discussion .....	17
4.2. Analysis of sonographic measurements .....	18
4.3. Effects of medication on blood flow in the AUT and AUM.....	19

4.3.1. Isoxsuprine.....	19
4.3.2. Epidural anesthesia.....	21
4.3.3. Xylazine .....	21
5. References .....	24
6. Curriculum vitae .....	26
7. Acknowledgments .....	27

## Abstract

The maternal portion of the bovine placenta receives blood mainly from the uterine arteries and the fetal portion from the umbilical arteries. Placental perfusion is crucial for fetal development and undergoes adaptive changes during pregnancy according to fetal requirements. One goal of this study was to investigate changes in Doppler sonographic measurements of blood vessels that supply blood to the placenta in cows during the last four weeks of pregnancy. Another goal was to examine how these measurements are affected by three drugs commonly used in cows at the time of parturition. Nine cows underwent Doppler sonographic examination of the uterine arteries (AUT) ipsilateral and contralateral to the pregnant horn and one umbilical artery (AUM) three times per week during the last four weeks of gestation. This was followed by the randomized administration of one of the three following experimental drugs per day: isoxsuprine (200 mg/cow, intravenously), xylazine (2 mg/100 kg, intravenously) and lidocaine for epidural anesthesia (100 mg/cow). Doppler sonographic examination was repeated 30 minutes after medication.

Maternal pulse rate increased during the study period ( $P < 0.001$ ) and the diameter of the contralateral AUT was smaller in the last week before birth than in the two preceding weeks. The resistance index (RI) of the ipsilateral AUT was smaller in the last week than in the first two weeks of the study period. Uterine blood flow volume (BFV) increased after isoxsuprine by 5% and after epidural anesthesia by 6% (both  $P \leq 0.05$ ) and decreased after xylazine by 10% ( $P < 0.001$ ). Isoxsuprine was the only drug that elevated the BFV in the AUM ( $P \leq 0.05$ ). Xylazine increased the RI of both AUT (both  $P < 0.001$ ) and significantly reduced maternal and fetal pulse frequencies, whereas isoxsuprine significantly reduced the RI of both AUT and the AUM and increased maternal and fetal pulse frequencies. The results showed that Doppler sonographic measurements of uterine and umbilical arteries change little in the last month of pregnancy in the cow. Isoxsuprine and epidural anesthesia with lidocaine have the potential to improve uterine perfusion.

*Keywords: Cow; fetus; gestation; ultrasound; Doppler ultrasound; intrauterine resuscitation*

# 1. Introduction

Color Doppler sonography has become the diagnostic technique of choice in human medicine for assessing placental function and fetal wellbeing. This imaging modality has been used routinely for years for monitoring pregnant women and to establish a prognosis in conditions such as fetal growth restriction [1]. Doppler sonography is non-invasive and provides information pertaining to pulse waves, vascular resistance, blood flow volumes and changes in blood flow [2-5]. For example, analysis of blood flow velocity and blood flow resistance in the umbilical arteries (AUM), uterine arteries (AUT) and fetal blood vessels aids in the identification of morphological changes in the fetoplacental vascular bed.

Doppler sonography has also been used to study uterine perfusion in cows during normal pregnancy [6-8]. Because the AUT provide the major portion of blood supply to the bovine uterus, changes in blood flow in these vessels reflect changes in uterine perfusion [9]. The cranial half of the uterus also receives blood from the uterine branch of the ovarian artery [10]. Time-averaged maximum blood flow velocity (TAMV) increased and resistance index (RI), which measures vascular resistance in tissues distal to the point of examination, decreased during pregnancy [6]. Another study showed a massive increase in blood flow volume during the second half of gestation as a function of the birth weight of the calf [8]. The increase was based mainly on an increase in the diameter of blood vessels rather than on an increase in blood flow velocity.

Changes in fetal blood supply through the umbilical vessels have been investigated in several animal species. There has been one study on umbilical blood flow in calves during parturition using sonographic transducers fixed to the umbilical vessels [11], and several others in canine, equine and ovine fetuses [12-16].

Transabdominal Doppler sonographic examination of an AUM in pony mares at the 5<sup>th</sup>, 8<sup>th</sup> and 10<sup>th</sup> month of pregnancy revealed a progressive decrease in the ratio between systolic and diastolic blood pressure [12]. In contrast, transrectal Doppler sonographic examination of the AUM in pregnant mares starting at week 19 showed an increase in RI in the last few weeks of gestation [13]. In the pregnant

bitch, a progressive increase occurred in the time averaged maximum velocity in the AUM and a decrease in RI between the 4<sup>th</sup> and 9<sup>th</sup> week of gestation [14].

Toward the end of gestation, both the placenta and fetus undergo profound maturation processes [15]. One goal of this study was therefore to examine the effects of vascular changes in placenta and fetus on Doppler sonographic measurements of the AUT and AUM in the last month of gestation in cows.

In human medicine, a variety of measures are used to determine and prevent fetal hypoxia. These include prepartal and periparturient monitoring of uterine, placental and fetal perfusion but also pharmacological interventions to improve uterine perfusion in pregnant women and women giving birth [16]. These steps are referred to as intrauterine resuscitation and may include the administration of tocolytic agents to control excessive uterine contractions, in cases of fetal growth restriction or chronic asphyxia [17]. To our knowledge, analogous studies investigating the positive and adverse effects of commonly used drugs on uterine perfusion in pregnant cows have not been published. The drugs most commonly used in bovine obstetrics are lidocaine for epidural anesthesia, and isoxsuprine and xylazine. Isoxsuprine, a  $\beta_1$ - and  $\beta_2$ -adrenomimetic drug, is used to relax the uterus to facilitate fetal deliveries or to exteriorize the uterus during Caesarean section. Isoxsuprine relaxes the smooth musculature of the uterus and blood vessels and has a peripheral vasodilatory effect [18,19]. It stimulates  $\beta_2$ -receptors to activate adenylyl cyclase, which results in an increase in myometrial cAMP and thus a decrease in uterine contractility. Isoxsuprine also affects phosphodiesterase, which converts cAMP to AMP [20,21].

Xylazine has the opposite effect. A study in pregnant goats showed that it stimulates postsynaptic uterine  $\alpha_2$ -receptors causing an increase in uterine tone and a decrease in uterine arterial blood flow [22]. It is used for sedation of fractious animals and also has analgesic and muscle-relaxant properties [23].

Epidural anesthesia with a local anesthetic drug is used mainly during conservative or surgical obstetrical procedures to block the Ferguson reflex and the evacuation reflex. With an appropriate dose of local anesthetic, the anogenital region, the pelvic area and the proximal part of the udder can be desensitized without inducing recumbency [24]. Epidural anesthesia is used in women for pain control during labor [25] and for caesarean sections because it has fewer adverse effects on uterine and fetal perfusion compared with general anesthesia [26]. Lidocaine is a commonly used local anesthetic and has intermediate efficacy and duration of action

compared with other similar drugs. It affects the permeability of the sodium and potassium channels in the cell membrane of neurons, thus blocking the action potential [27]. By blocking Na<sup>+</sup> and K<sup>+</sup> channels in the dorsal horn neurons of the spinal cord, it stops the transmission of pain-induced stimuli [28].

It is conceivable that isoxsuprine, xylazine and lidocaine also affect uterine and fetal perfusion in cattle and thus are involved in fetal hypoxia. Another goal of this study was therefore to examine the effects of these drugs on the hemodynamics of uterine and umbilical arteries in cows during the final four weeks of gestation.

## **2. Materials and Methods**

### **2.1 *Animals***

Seven Braunvieh and two Red Holstein cows, which ranged in age from 3 to 17 years and weighed between 720 and 866 kg, were used. Parity ranged from second to 14th. The cows were brought to our clinic 4 weeks before the calculated due date. They were kept in tie stalls, bedded with straw and fed hay, grass silage and water ad libitum. They had daily access to pasture. The cows were moved to a straw-bedded pen upon the first signs of calving and remained there until after delivery of the placenta.

The cows underwent daily clinical examination and transrectal manual and sonographic examinations to identify which uterine horn was pregnant and to confirm that the fetus was alive. The sonographic appearance of the amniotic and allantoic fluid was monitored. The calves were examined clinically immediately after birth.

### **2.2 *Study design***

The cows were placed in a chute and were allowed to eat and drink during sonographic examinations. Before the first examination, the right lower flank was clipped from the ventral midline to the level of the stifle. The examinations, which lasted from 1.5 to 3 hours, started 30 minutes after clipping. During the 4 weeks before the calculated due date, the cows were examined sonographically every Monday, Wednesday and Friday by the same examiner (DW). First the position of the fetus was determined using B mode sonography via the right flank, and then one



AUM was examined via the right flank and both AUT were examined transrectally using B mode and Doppler sonography.

One of the three experimental drugs was then administered. The other two drugs were given on the other two examination days of the same week; a given drug was used only once per cow per week. The order of drug administration varied among cows and changed weekly. The drugs were administered according to the recommendations of the manufacturer. Isoxsuprine (Isoxsuprini hydrochloridum 10 mg/ml, Degraspasmin, Graeub, Bern, Switzerland) was administered into a jugular vein at a dose of 200 mg/cow. Xylazine (20 mg/ml, Xylazin Streuli, Streuli Pharma, Uznach, Switzerland) was given into a coccygeal vene at the tail site at a dose of 0.02 mg/kg. Epidural anesthesia was achieved with 5 ml 2% lidocaine (Lidocain 20 mg/ml, Lidocain 2% Chassot, Vétoquinol, Ittingen, Switzerland) injected into the sacrococcygeal space or between the first two coccygeal vertebrae. B mode and Doppler sonographic examination of both AUT and one AUM was carried out 30 minutes after medication.

### **2.3. B mode and Doppler sonography**

A LOGIQ e ultrasound machine (GE Medical Systems, Glattbrugg, Switzerland) with a 3.5 MHz convex transducer for transabdominal examinations of the umbilical cord and a 10 MHz linear transducer for transrectal examinations of the AUT was used. Using B mode sonography, the umbilical cord was usually identified near the uterine wall and one of the AUM was imaged transabdominally in the right ventral flank cranial to the udder. The typical triad of two arteries and two veins confirmed the identity of the cord, and color Doppler sonography was used to identify the direction of blood flow. Three to 5 transverse images of the umbilical cord were taken in B mode for measuring the arterial diameter and 5 to 15 Doppler sonographic images were taken for blood flow analysis; all images were saved for further analysis.

Both AUT were examined transrectally and were identified as described [29]. The external iliac arteries were identified at the point where they branched off the aorta. Following the external iliac artery ventrally, the AUT was identified crossing the external iliac artery. To confirm the identity of the AUT, the artery was followed dorsally toward the internal iliac artery, during which the *ligamentum teres vesicae* was encountered. This is the atrophied stump of the umbilical artery and it allowed

the final identification of the AUT. The AUT was then traced back toward the uterus and the point of measurement located immediately cranial to the point where the AUT crossed the external iliac artery and vein. Three to 5 transverse images of both AUT in B mode and 1 to 3 Doppler sonographic images were taken. Measurements were repeated 5 to 8 times. For this purpose, the transducer was temporarily removed from the site of measurement and repositioned after a period of at least 30 seconds to carry out the next measurement.

For generation of optimum spectral displays, an insonation angle of 20° to 60° was chosen for the AUT and AUM. The AUT was first imaged using color Doppler sonography to set the angle, and then spectral graphs were generated in spectral mode. For maximum resolution the spectrum was adjusted to the magnitude of the pulse wave. The images were saved on the ultrasound machine and then uploaded to a personal computer.

#### **2.4. *Data collection, analysis and statistics***

The images were visually assessed using Photoshop Album Starter Edition 3.0 (Adobe, Zürich, Switzerland) and selected for analysis. Three sharp gray-scale images of arteries with the most circular cross-section were selected and the arterial diameter (DM) was measured and the mean calculated. Four spectral displays with regular representative waveforms were selected and analyzed using PixelFlux Scientific (Chameleon Software, Freiburg i. Br., Germany). The time-averaged maximum velocity (TAMV) and RI and their means were calculated for 4 cardiac cycles. The maximum velocity of the arterial blood during a cardiac cycle is derived from the formula  $TAMV [cm/s] = (TAMF \times c) / (2F \times \cos \alpha)$  where TAMF represents the time-averaged maximum rate shift over the cardiac cycle, c the ultrasound propagation speed, F the transmitted wave rate, and  $\alpha$  the angle between the ultrasound beam and the blood flow direction.

The RI was used as an expression of the resistance in the vascular bed distal to the point of examination and calculated using the formula  $RI = (D-S)/S$ , where D is the end-diastolic blood flow velocity and S the peak-systolic velocity. The blood flow volume (BFV) was calculated using the formula  $BFV [cm^3/sec] = TAMV \times A$ , where A is the arterial circumference, derived from the DM and using  $A = \pi \times (DM/2)^2$ . The pulse rate (PR) was defined as number of spectral waves per unit of time [ $min^{-1}$ ].

The program StatView 5.0 (SAS Institute, Wangen, Switzerland) was used for statistical calculations. For each variable, means and standard deviations were calculated before and after the administration of each drug. Changes in the measured variables during the study period were analyzed using ANOVA for repeated measures. Fisher's PLSD test was used to analyze differences among measurements obtained in different weeks. Differences between measurements before and after the administration were analyzed using a paired *t*-test. For comparison among drugs, differences in measurements obtained after the administration of different drugs were also analyzed using a paired *t*-test. A *P*-value  $\leq 0.05$  was considered significant.

## **2.5 *Animal experiment permission***

This study was authorized by the veterinary office of the Canton of Zurich (permit number 227-2008).

## **3. Results**

All cows calved spontaneously or supported by mild manual traction after a mean gestation length of  $286 \pm 2$  days. There were 5 right-horn and 4 left-horn pregnancies and 4 heifer and 5 bull calves.

### **3.1. *Changes in B mode and Doppler sonographic variables during the last 4 weeks of gestation***

#### **3.1.1. *Pulse rate in cows and fetuses***

The PR of the dam, assessed in both AUT, increased significantly during the study period (both  $P < 0.001$ ). The PR of the ipsilateral AUT increased from  $78.9 \text{ min}^{-1}$  to  $84.9 \text{ min}^{-1}$ . The changes in pulse rate in the AUM were not significant (Fig. 1).

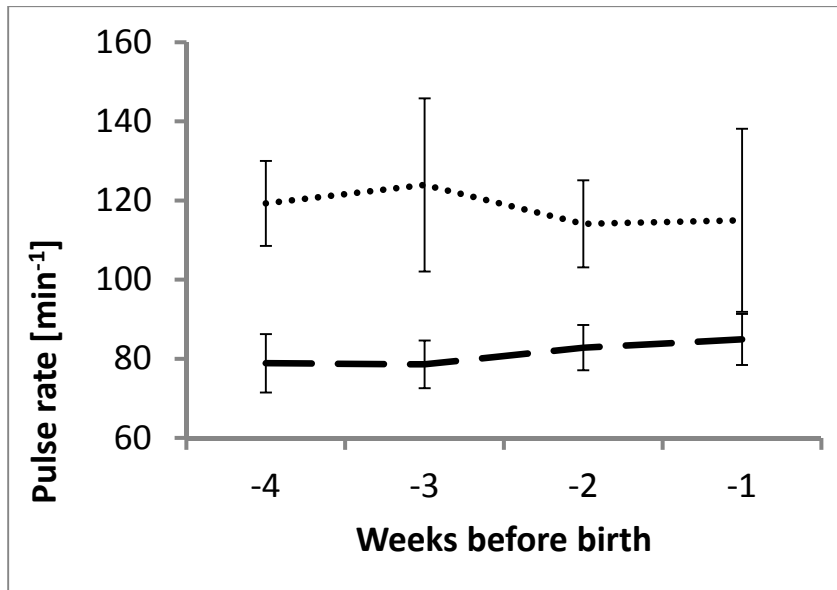

Fig. 1: Changes in pulse rate in the ipsilateral AUT (—) and an AUM (····) during the 4-week study period. The increase in pulse rate in the ipsilateral AUT was significant ( $P < 0.001$ ).

### 3.1.2. Diameter of the AUT and AUM

The diameter of the AUM and ipsilateral and contralateral AUT did not change over the study period but there were differences between weekly means for the contralateral AUT; the DM in the last week before birth ( $10.30 \pm 1.55$  mm) was smaller than in week -3 ( $10.61 \pm 1.71$  mm) and in week -2 ( $10.63 \pm 1.63$  mm; both  $P \leq 0.05$ ).

### 3.1.3. Resistance index, blood flow velocity and blood flow volume in the AUT and AUM

The changes in RI of the AUT and AUM over the study period were not significant. In the ipsilateral AUT, the RI ranged from  $0.472 \pm 0.059$  to  $0.513 \pm 0.042$ , in the contralateral AUT from  $0.566 \pm 0.085$  to  $0.590 \pm 0.068$  and in the AUM from  $0.595 \pm 0.087$  to  $0.620 \pm 0.052$ . The RI of the ipsilateral AUT was significantly greater in week -4 ( $0.513 \pm 0.042$ ) and -3 ( $0.508 \pm 0.052$ ) of the study period than in the last week ( $0.472 \pm 0.059$ ;  $P \leq 0.05$ ).

The TAMV and mean BFV of the arteries did not change significantly during the study period.

## 3.2. Comparison of B mode and Doppler sonographic measurements before and after medication

### 3.2.1. Pulse rates in cows and fetuses

The maternal PR, assessed in both AUT, increased after isoxsuprine from  $80.8 \pm 6.5 \text{ min}^{-1}$  to  $132.0 \pm 10.5 \text{ min}^{-1}$  and decreased after xylazine from  $79.8 \pm 6.8 \text{ min}^{-1}$  to  $66.0 \pm 5.9 \text{ min}^{-1}$  (Figs. 2a, b; both  $P < 0.0001$ ). There was a trend for a difference between maternal PR in the ipsilateral AUT before and after epidural anesthesia ( $P = 0.06$ ), and a significant difference for the contralateral AUT (decrease from  $81.4 \pm 6.7 \text{ min}^{-1}$  to  $79.7 \pm 6.4 \text{ min}^{-1}$ ; Fig. 2b;  $P < 0.01$ ). The pulse rate in the AUM increased after isoxsuprine from  $119.1 \pm 14.5 \text{ min}^{-1}$  to  $163.1 \pm 23.6 \text{ min}^{-1}$  and decreased after xylazine from  $117.0 \pm 13.5 \text{ min}^{-1}$  to  $110.5 \pm 9.8 \text{ min}^{-1}$  (Fig. 2c; both  $P < 0.001$ ).

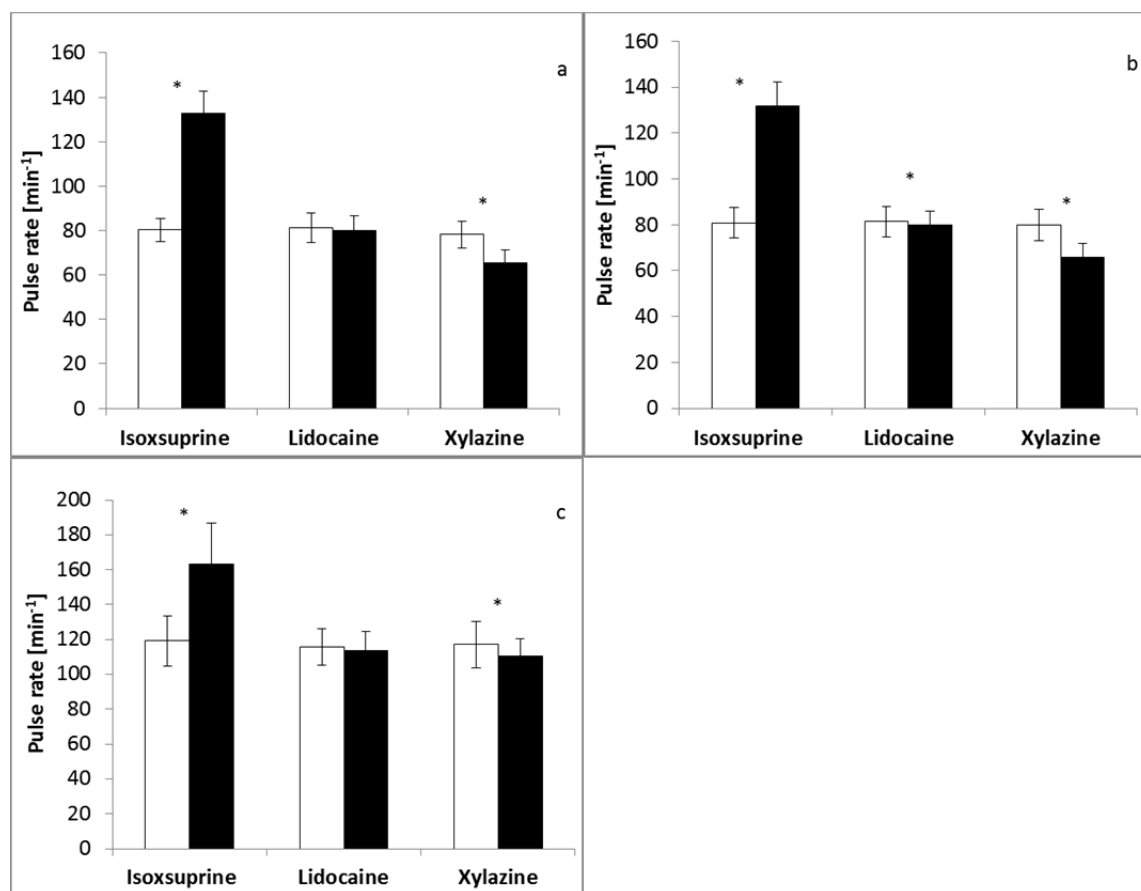

Fig. 2: Pulse rate of the ipsilateral (a) and contralateral AUT (b) and AUM (c) before (□) and after (■) medication

### 3.2.2. Diameter of the AUT and AUM

The DM of the ipsilateral AUT, but not the contralateral AUT, decreased after epidural anesthesia from  $14.1 \pm 1.1$  mm to  $13.9 \pm 1.3$  mm (Fig. 3a;  $P < 0.001$ ). The DM of the contralateral AUT increased after isoxsuprine from  $9.9 \pm 1.8$  mm to  $10.9 \pm 2.0$  mm (Fig. 3b;  $P < 0.001$ ) and also after xylazine from  $9.8 \pm 2.1$  mm to  $10.2 \pm 2.0$  mm (Fig. 3b;  $P < 0.001$ ). The DM of the AUM was not affected by any of the drugs.

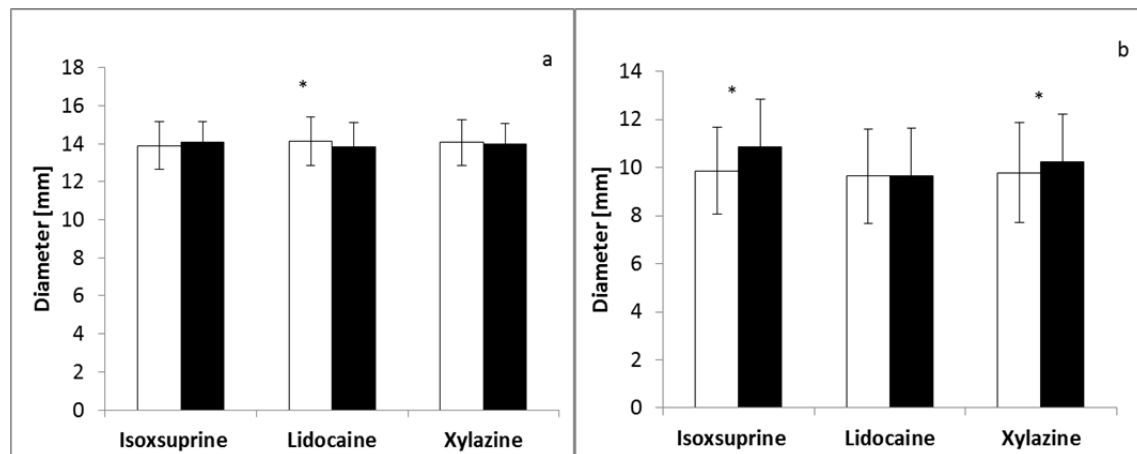

Fig. 3: Diameter of the ipsilateral AUT (a) and contralateral AUT (b) before (□) and after (■) medication.

### 3.2.3. Resistance index of the AUT and AUM

The RI of the ipsilateral and contralateral AUT decreased after isoxsuprine from  $0.484 \pm 0.050$  to  $0.387 \pm 0.040$  and from  $0.561 \pm 0.058$  to  $0.498 \pm 0.079$ , respectively (both  $P < 0.001$ ) and increased after xylazine from  $0.496 \pm 0.057$  to  $0.558 \pm 0.074$  and from  $0.585 \pm 0.073$  to  $0.645 \pm 0.080$ , respectively (Figs. 4a, b; both  $P < 0.001$ ). The RI of the AUM decreased significantly after isoxsuprine from  $0.611 \pm 0.077$  to  $0.481 \pm 0.080$  (Fig. 4c;  $P < 0.001$ ). The RI of the examined arteries was not affected by epidural anesthesia.

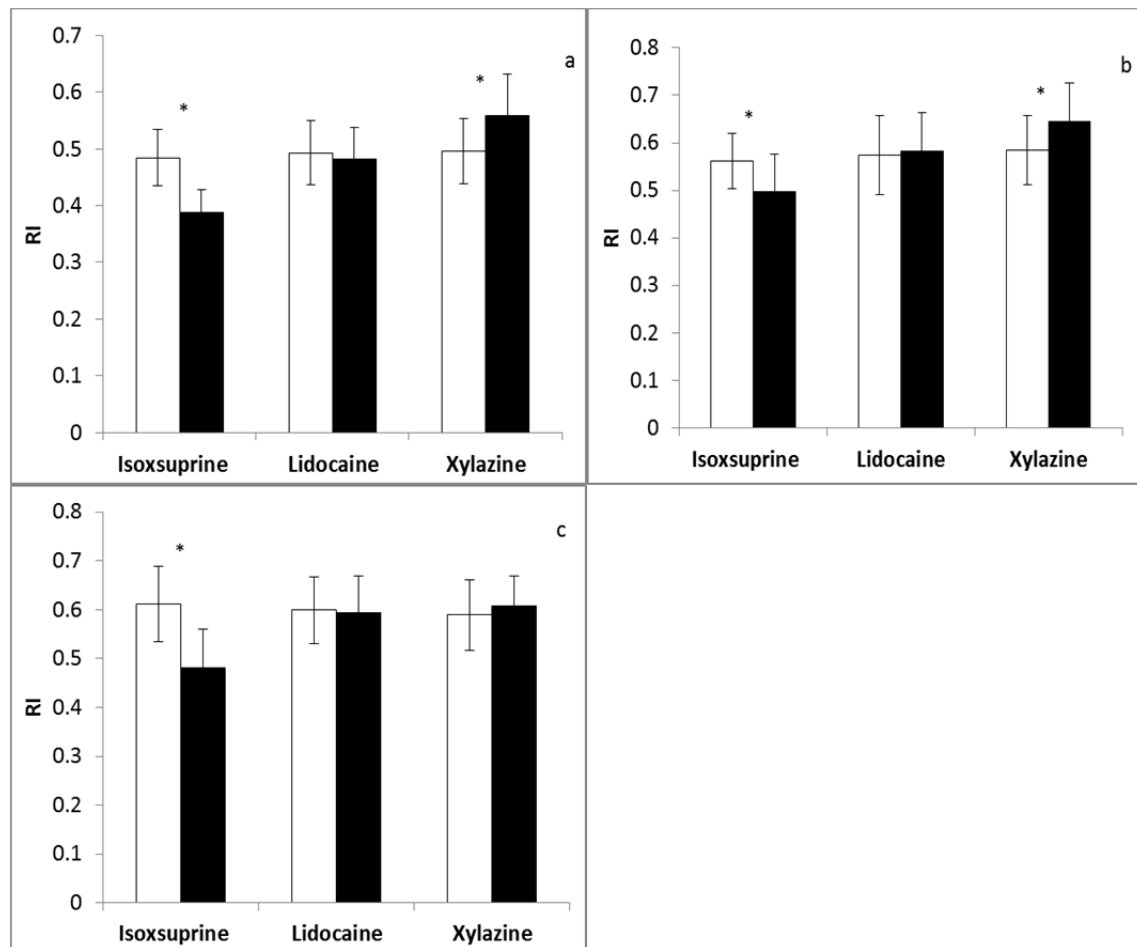

Fig. 4: Resistance index of the ipsilateral (a) and contralateral AUT (b) and AUM (c) before (□) and after (■) medication

#### 3.2.4. Time-averaged maximum velocity of the AUT and AUM

The TAMV of the ipsilateral AUT increased significantly after epidural anesthesia from  $137.79 \pm 21.93$  cm/s to  $153.81 \pm 25.73$  cm/s and decreased after xylazine from  $141.18 \pm 20.38$  cm/s to  $125.13 \pm 18.80$  cm/s (both  $P < 0.001$ ). The TAMV of the contralateral AUT decreased significantly after isoxsuprine and xylazine from  $118.44 \pm 23.05$  cm/s to  $106.48 \pm 21.38$  cm/s and from  $107.64 \pm 23.05$  cm/s to  $91.58 \pm 20.63$  cm/s, respectively (both  $P < 0.001$ ). The TAMV of the AUM was not affected by any of the experimental drugs.

#### 3.2.5. Blood flow volume in the AUT and AUM

The BFV in the ipsilateral AUT increased after epidural anesthesia from  $214.68 \pm 39.60$  cm<sup>3</sup>/s to  $232.06 \pm 48.36$  cm<sup>3</sup>/s and Xylazine caused a decrease in BFV from  $216.60 \pm 31.77$  cm<sup>3</sup>/s to  $191.87 \pm 35.63$  cm<sup>3</sup>/s (Fig. 5a; both  $P < 0.01$ ). In

the contralateral AUT, isoxsuprine caused an increase from  $90.20 \pm 29.75 \text{ cm}^3/\text{s}$  to  $101.99 \pm 42.25 \text{ cm}^3/\text{s}$  and xylazine resulted in a decrease from  $84.66 \pm 33.96 \text{ cm}^3/\text{s}$  to  $79.37 \pm 34.21 \text{ cm}^3/\text{s}$  (Fig. 5b; both  $P \leq 0.05$ ). The combined BFV in both AUT was affected by all 3 drugs (Fig. 5c). Isoxsuprine caused an increase from  $301.72 \pm 73.41 \text{ cm}^3/\text{s}$  to  $317.44 \pm 73.65 \text{ cm}^3/\text{s}$  and epidural anesthesia caused an increase from  $297.77 \pm 41.70 \text{ cm}^3/\text{s}$  to  $315.53 \pm 49.88 \text{ cm}^3/\text{s}$  (both  $P \leq 0.05$ ). Xylazine caused a decrease in total BFV from  $302.83 \pm 37.66 \text{ cm}^3/\text{s}$  to  $271.81 \pm 45.59 \text{ cm}^3/\text{s}$ . ( $P < 0.001$ ).

Isoxsuprine caused the BFV in the AUM to increase from  $72.87 \pm 19.76 \text{ cm}^3/\text{s}$  to  $82.01 \pm 24.22 \text{ cm}^3/\text{s}$  (Fig. 5d;  $P \leq 0.05$ ) but epidural anesthesia and xylazine had no effect.

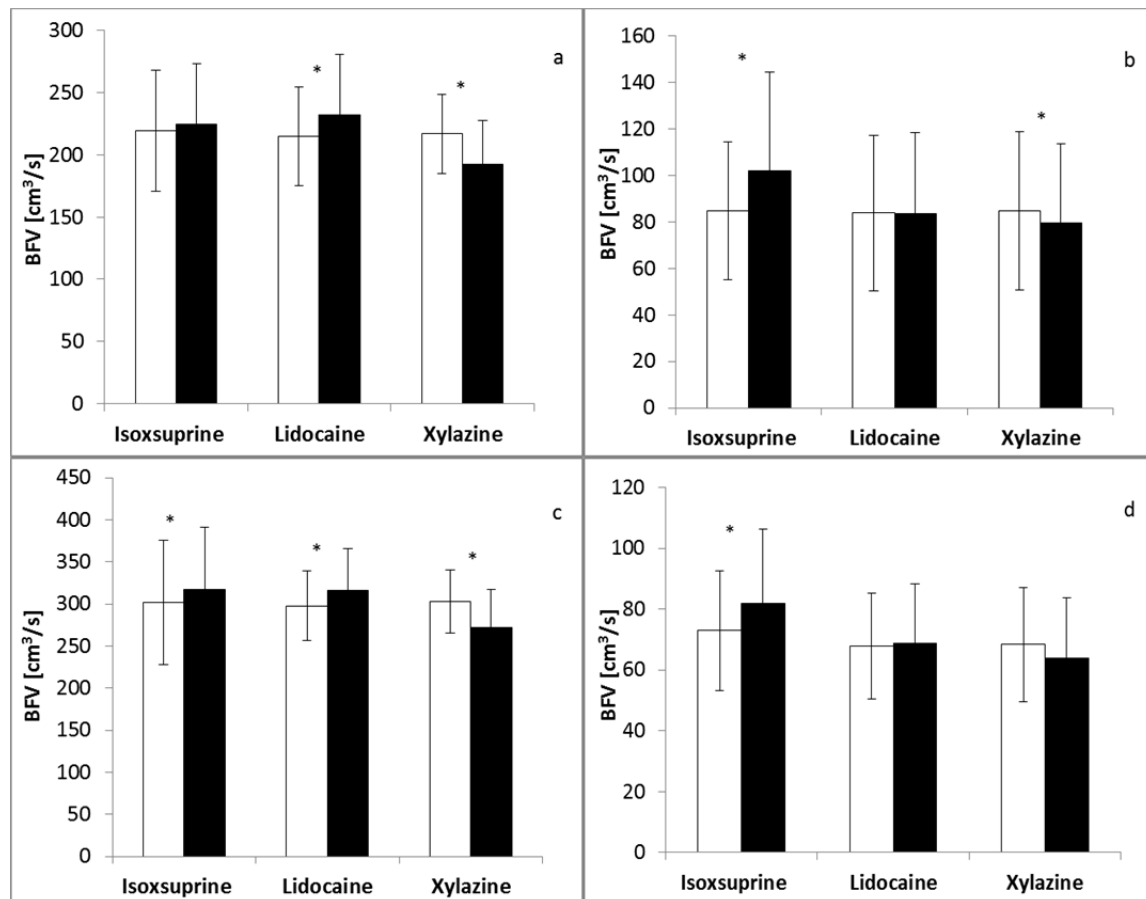

Fig. 5: Blood flow volume (BFV) in the ipsilateral (a) and contralateral AUT (b), total uterine BFV (c) and BFV of the AUM (d) before (□) and after (■) medication.



### 3.3. Comparison of the experimental drugs

#### 3.3.1. Pulse rate in cows and fetuses

The effects of the 3 drugs on PR of the cows differed. Isoxsuprine caused the highest pulse rate ( $132.6 \pm 10.3 \text{ min}^{-1}$ ) followed by epidural anesthesia ( $79.9 \pm 6.4 \text{ min}^{-1}$ ) and xylazine ( $65.5 \pm 5.6 \text{ min}^{-1}$ ) (Fig. 6a; all  $P < 0.0001$ ).

Isoxsuprine caused a higher PR in the AUM ( $163.1 \pm 23.6 \text{ min}^{-1}$ ) than epidural anesthesia ( $113.7 \pm 10.7 \text{ min}^{-1}$ ; Fig. 6b;  $P < 0.01$ ) and xylazine ( $110.5 \pm 9.8 \text{ min}^{-1}$ ;  $P < 0.001$ ).

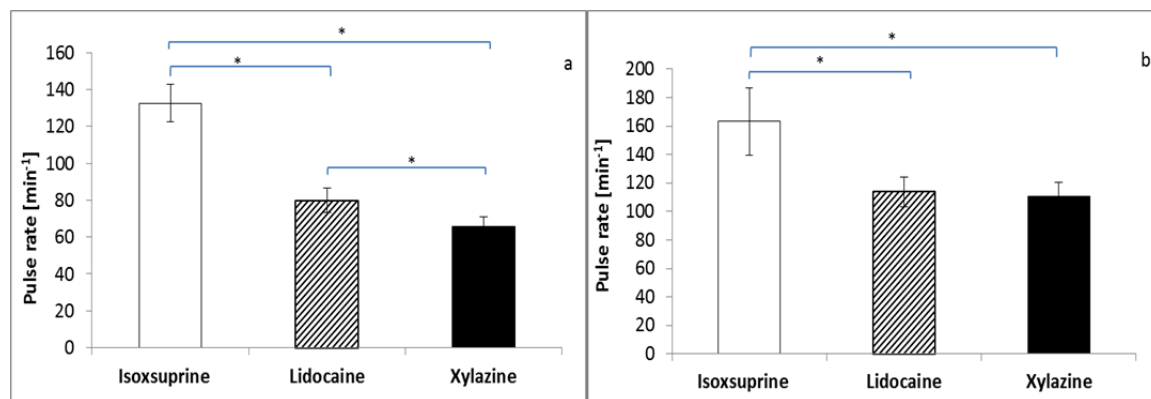

Fig. 6: Comparison of the effects of the three experimental drugs on pulse rate in the contralateral AUT (a) and AUM (b).

#### 3.3.2. Diameter of the AUT and AUM

The 3 drugs had no effect on DM of the ipsilateral AUT. The DM of the contralateral AUT was greater after isoxsuprine ( $10.88 \pm 1.99 \text{ mm}$ ) than after epidural anesthesia ( $9.64 \pm 1.99 \text{ mm}$ ,  $P < 0.01$ ).

The DM of the AUM was greater after isoxsuprine ( $10.44 \pm 1.00 \text{ mm}$ ) than after epidural anesthesia ( $9.77 \pm 0.79 \text{ mm}$ ) and xylazine ( $9.81 \pm 1.23 \text{ mm}$ ) (both  $P < 0.01$ ).

#### 3.3.3. Resistance index of the AUT and AUM

The effects of the medication on RI of both the ipsi- and contralateral AUT differed significantly (all  $P < 0.001$ ). The smallest RI occurred after isoxsuprine (ipsilateral  $0.398 \pm 0.040$ , contralateral  $0.498 \pm 0.079$ ) followed by epidural

anesthesia (ipsilateral  $0.482 \pm 0.055$ , contralateral  $0.582 \pm 0.082$ ) and xylazine (ipsilaterale  $0.558 \pm 0.074$ , contralateral  $0.645 \pm 0.080$ ).

In the AUM, the RI was smaller after isoxsuprine ( $0.481 \pm 0.080$ ) than after epidural anesthesia ( $0.594 \pm 0.076$ ) and xylazine ( $608 \pm 0.062$ ) (both  $P < 0.001$ ).

#### **3.3.4. Time-averaged maximum velocity in the AUT and AUM**

The effect of xylazine on TAMV in both AUT differed significantly from the effects of epidural anesthesia and isoxsuprine (all  $P < 0.001$ ). After xylazine, the TAMV in the ipsilateral ( $125.13 \pm 10.80$  cm/s) and contralateral AUT ( $91.58 \pm 20.63$  cm/s) were smaller than after epidural anesthesia (ipsilateral  $153.81 \pm 25.73$  cm/s, contralateral  $109.03 \pm 23.99$  cm/s) and after isoxsuprine (ipsilateral  $145.99 \pm 27.08$  cm/s, contralateral  $106.48 \pm 21.38$  cm/s).

The TAMV in the AUM after isoxsuprine ( $95.45 \pm 22.94$  cm/s) was greater than after xylazine ( $81.829 \pm 17.51$  cm/s,  $P \leq 0.05$ ).

#### **3.3.5. Blood flow volume in the AUT and AUM**

The BFV in the ipsilateral AUT was greater after epidural anesthesia ( $232.06 \pm 48.36$  cm<sup>3</sup>/s) and after isoxsuprine ( $224.25 \pm 48.44$  cm<sup>3</sup>/s) than after xylazine ( $191.87 \pm 35.63$  cm<sup>3</sup>/s, Fig. 7a, both  $P < 0.001$ ). The BFV in the contralateral AUT was greater after isoxsuprine ( $101.98 \pm 42.25$  cm<sup>3</sup>/s) than after epidural anesthesia ( $83.46 \pm 35.02$  cm<sup>3</sup>/s,  $P \leq 0.05$ ) and xylazine ( $79.37 \pm 34.21$  cm<sup>3</sup>/s, Fig. 7b, both  $P < 0.01$ ).

The combined BFV in both AUT was greater after isoxsuprine ( $326.23 \pm 90.68$  cm<sup>3</sup>/s) than after xylazine ( $271.24 \pm 69.84$  cm<sup>3</sup>/s, Fig. 7c,  $P \leq 0.05$ ).

The BFV in the AUM was greater after isoxsuprine ( $82.01 \pm 24.22$  cm<sup>3</sup>/s) than after xylazine ( $68.68 \pm 19.65$  cm<sup>3</sup>/s,  $P < 0.001$ ) and epidural anesthesia ( $63.72 \pm 20.00$  cm<sup>3</sup>/s, Fig. 7d;  $P \leq 0.05$ ).

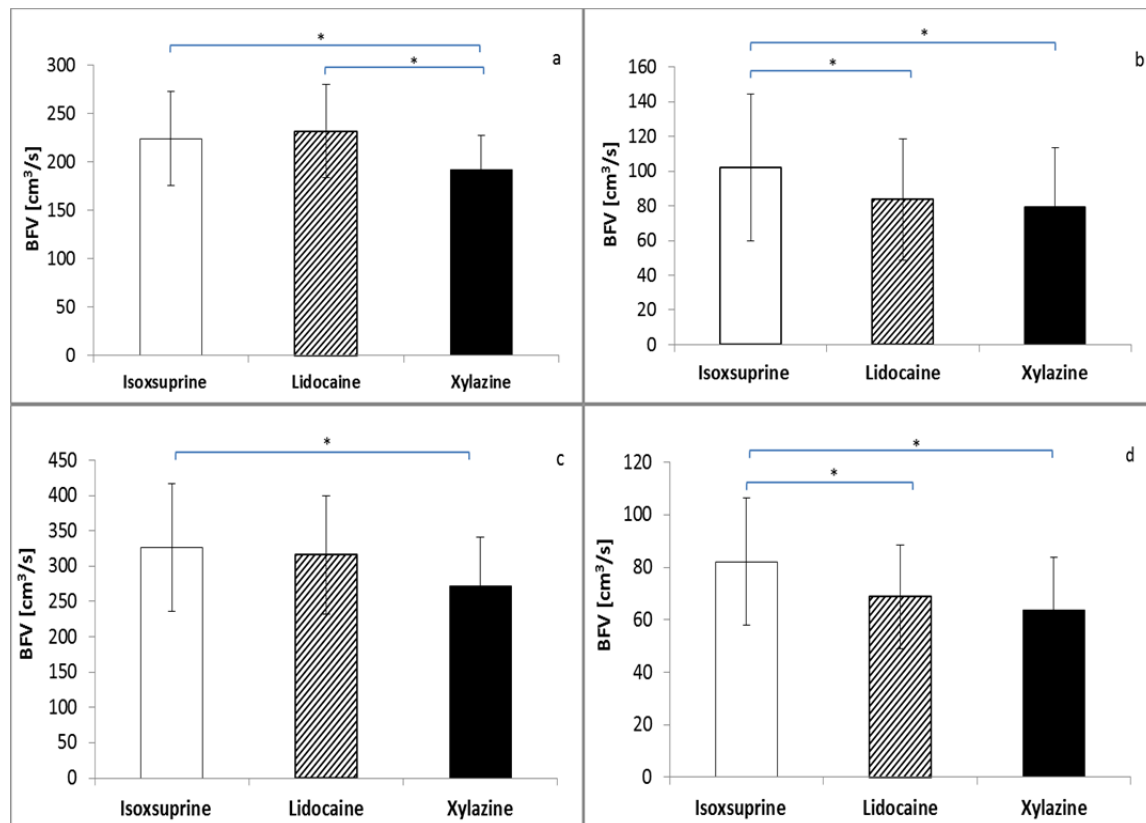

Fig. 7: Comparison of the effects of the three experimental drugs on BFV in the ipsilateral AUT (a) and contralateral AUT (b), on the total uterine BFV (c) and on BFV of the AUM (d).

## 4. Discussion

### 4.1. Feasibility of measurements

Because an intestinal spasmolytic was not used in the cows during transrectal sonographic examinations, intestinal movements made it difficult to place the transducer adjacent to the AUT for an extended length of time, particularly before the experimental drugs were given. Five to 8 repeated measurements were therefore made, between which the transducer was temporarily removed from the measuring site, and then reapplied. This enabled us to overcome problems caused by peristalsis, and blood flow could be evaluated without the use of artifact-causing medication. The same technique was used after medication. Scanning of the AUM was at times difficult or even impossible after xylazine and close to the due date because of an increase in uterine contractions. Both of these factors caused the

umbilical blood vessels to be situated far from the abdominal wall and beyond the depth of penetration of the transducer.

#### **4.2. *Analysis of sonographic measurements***

In human medicine, Doppler sonographic examination of the uterine and umbilical arteries is instrumental for monitoring fetal well-being [30,31]. The hemodynamic parameters are interpreted in relation to the stage of gestation. Monthly monitoring of the uterine arteries for diameter, TAMV, BFV, and RI was also done in cows and revealed marked changes throughout gestation [6, 8]. There were local adaption processes but also indications that the changes documented in the uterine arteries are changes that affect the entire cardiovascular system. We observed an increase in maternal pulse rate of 7.6% during the last 4 weeks of gestation. An analogous increase also occurred in pregnant women and was interpreted as a sequel to the increase in blood volume, which accounts for up to 45% throughout the entire gestation period. In agreement with other studies, we did not observe an increase in fetal pulse rate, even though an increased demand on the cardiovascular system during fetal development appears obvious [8,32]. This demand is most likely met instead by the increasing size and efficiency of the heart in bovine as well as human fetuses [33,34].

The diameters of the AUT and AUM did not change significantly during the study period, which was in agreement with another study in which no diameter changes were seen in cows from week 37 to 39 of gestation [8,35]. However, the mean DM of the contralateral AUT was significantly greater in week -3 (3.2 %) and -2 (3.0 %) than in the last week of the study period. This may not have been biologically relevant because the TAMV, BFV and RI of this artery did not undergo corresponding changes during the same period. The mean RI of the ipsilateral AUT was 7% smaller in the week of calving than in the first week of the study. A continuous decrease of 35% in the RI of both AUT occurred in cattle during the first 28 weeks of gestation, but no further decrease was noted at monthly measurements during the remainder of gestation [6]. Likewise, there was no decrease in RI in cows from week 37 to week 39 of gestation [38]. The fall in RI represents an adaption to growing demands on gas exchange and transfer of nutrients and metabolites during the last trimester of gestation [36-38]. Structural changes in blood vessels of the human fetoplacental unit

are associated with increased vascular elasticity and result in a reduction of vascular resistance [39]. The ability to increase vascular elasticity under the influence of the pressure within the vessels can also be affected by maternal factors such as diseases, age or parity. The mechanisms involved in the decrease in RI in pregnant cows remain unknown. Whether parity could have an influence on the compliance of the AUT in cows, which we could not analyze due to the large age differences between the cows, and changes in RI indicate a pregnancy disorder as they do in women needs further study.

### ***4.3. Effects of medication on blood flow in the AUT and AUM***

#### ***4.3.1. Isoxsuprine***

After administration of isoxsuprine, the PR increased an average of 64% in the AUT and 37% in the AUM; in some cows, the PR even doubled. All cows had other adverse effects including droopy eyelids, anxiousness, insecure stance, shifting weight in all 4 legs and muscle tremors, mostly in the triceps muscle. These adverse effects are common after intravenous administration of isoxsuprine [40]. A positive chronotropic effect of isoxsuprine was thought to account for the increase in pulse rate in the cows and fetuses. In addition, isoxsuprine is a  $\beta$ -adrenergic agonist that causes vasodilatation in peripheral blood vessels by stimulating  $\beta_2$ -receptors [41], which in turn can lead to a compensatory increase in heart rate.

In our study, the vasodilatory effect of isoxsuprine was limited to the contralateral AUT, in which the diameter increased by an average of 10%. It is not known why the diameter of the ipsilateral AUT did not increase in diameter during the study period and why it failed to dilate after administration of isoxsuprine. The ipsilateral AUT was considerably larger than the contralateral AUT in the last week of gestation ( $14.03 \pm 1.27$  mm versus  $9.77 \pm 2.09$  mm). It is possible that the capacity of the former to dilate in response to isoxsuprine was restricted because of the massive increase in diameter that had already occurred during gestation before the study started. Because the RI decreased significantly in the AUT and AUM, it can be concluded that isoxsuprine had a dilatory effect on the arterioles of the maternal as well as the fetal placenta. Compared with other arterial blood vessels, arterioles have the thickest smooth muscle layer relative to the luminal diameter and therefore have the greatest potential to respond to isoxsuprine [42]. After isoxsuprine, the RI

decreased by 20.0% and 11.2% in the ipsilateral and contralateral AUT and by 21.3% in the AUM. A similar effect of  $\beta$ -sympathomimetic drugs on the RI of uterine and umbilical arteries occurred in pregnant women [43,44], in which these drugs are used for prevention of preterm birth and for intrauterine resuscitation [16]. The effect of the tocolytic drug ritodrine on the systolic-to-diastolic (S/D) ratio of the AUT and AUM was investigated in an early study of pregnant women [45]. Ritodrine is another  $\beta_2$ -adrenergic receptor agonist, and the S/D ratio describes the vascular resistance of the placental vascular bed distal to the point of measurement, similar to the RI. The S/D ratio of both the AUT and AUM decreased after ritodrine. A study of the effect of another  $\beta_2$ -mimetic drug, terbutaline, on fetal perfusion produced similar results [43].

A decrease of 10% in TAMV in the contralateral AUT was the only significant effect of isoxsuprine on blood flow velocity. This may have been related to the increase in diameter of the blood vessel because the continuity equation dictates that flow velocity decreases with increasing vessel diameter.

Beta-sympathomimetics are used in human medicine to control excessive uterine contractions or to bridge the time until a caesarean section can be started [16]. These so-called intrauterine resuscitative measures are instituted to reverse or prevent fetal hypoxia by ensuring adequate uterine perfusion. Judging by the increase in BFV in both the contralateral AUT and AUM after isoxsuprine, this effect seems to also have occurred in our study. Although this effect was not apparent in the ipsilateral AUT – presumably related to the failure to dilate – the combined BFV in both AUT increased by 5.2% and indicated an increase in uterine perfusion. The BFV in the AUM also increased by 12.5%, but it is not known whether this translated into an increased blood flow in the umbilical veins and thus to the fetus.

The distinct increase in fetal PR after isoxsuprine indicated increased workload of the fetal heart and, in turn, increased myocardial oxygen requirement. This could add to hypoxia in a fetus that is already compromised in later stages of pregnancy or during birth.

#### **4.3.2. Epidural anesthesia**

To our knowledge, the effect of epidural anesthesia on fetal well-being has not been investigated in cattle. Epidural anesthesia is typically used in bovine obstetrics for mutation procedures for the relief of dystocia, or during caesarean section to control excessive uterine contractions. In this study, it resulted in a significant decrease in pulse rate in the contralateral AUT and in a marked decrease in the ipsilateral AUT. We explained this discrepancy by the fact that the two arteries were not examined at exactly the same time. Although all cows were accustomed to frequent transrectal examinations and tolerated the examinations well, the epidural anesthesia could have alleviated stress and thus lowered the pulse rate.

Epidural anesthesia did not affect the RI in the present study, and its effect on uterine and fetal perfusion in humans is controversial. In a study involving normal women in labor, epidural anesthesia did not affect the S/D ratio [46], whereas a significant decrease in peripheral vascular resistance in the AUM and uteroplacental vasculature was noticed in another study and interpreted as improved perfusion [47]. Because epidural anesthesia may be associated with peripheral vasodilation lowering blood pressure, a fluid preload is usually given in human medicine to prevent hypovolemia [48].

Epidural anesthesia increased uterine BFV by 6% in the absence of significant changes in the RI of the AUT and AUM. This can be explained by the 8% increase in BFV in the ipsilateral AUT, which occurred despite a 1.4% decrease in diameter. The BFV did not increase in the contralateral AUT. Conversely, epidural anesthesia in ewes using nesacaine did not affect uterine blood flow [49]. Epidural anesthesia was also used in Doppler sonographic studies to facilitate transrectal positioning of the transducer and to increase accuracy of the results. However, our findings indicate that measurements made with epidural anesthesia may be fraught with artifacts and may differ from those obtained from untreated animals.

Epidural anesthesia may have potential usefulness for intrauterine resuscitation because it improves uterine perfusion without adversely affecting umbilical blood flow.

#### **4.3.3. Xylazine**

The use of the  $\alpha$ -2 sympathomimetic drug xylazine in the last trimester is problematic in cows because of the risk of abortion [50,51]. Despite this limitation,

sedation of cattle in late pregnancy or with dystocia is sometimes required. Xylazine has local uterine as well as systemic adverse effects and its use during dystocia or caesarean section may cause critical fetal hypoxia [52]. In agreement with another study [40], the PR in our cows fell by 17% and the fetal PR by 6%. In pregnant goats, the blood pressure in the femoral artery fell after the administration of xylazine [22]. The combined effects of decreased heart rate and lowered blood pressure may result in hypoxia in peripheral organs. Compensatory reduction in blood vessel diameter to counteract this effect did not occur in our cows; the diameter did not change in the ipsilateral AUT and even increased by 4% in the contralateral AUT. As a result, the TAMV decreased after xylazine by 11% in the ipsilateral AUT and by 15% in the contralateral AUT, causing a reduction in ipsilateral BFV by 11%, in contralateral BFV by 6.2%, and in combined BFV in both AUT by 10%.

The BFV of the internal iliac artery of pregnant heifers was not reduced after intramuscular administration of xylazine at the same dose as in the present study, but the BFV was lowered by 40% after 10 minutes [53]. It is possible that a more pronounced fall in BFV would have been detected in the present study, if measurements had been made sooner after intravenous xylazine administration. When xylazine was given to pregnant cows intravenously at twice the dose we used, a maximum reduction in BFV of almost 60% was measured 5 minutes after medication, and the BFV remained below baseline 45 minutes later [52]. In the same study, blood flow and vascular resistance in the uterine artery changed in opposite directions; changes in vascular resistance reached a maximum of 156% 5 minutes after medication and remained increased 45 minutes later. Although it is a measure of vascular resistance distal to the point of examination, the RI increased by 13% and 10%, respectively, in the ipsilateral and contralateral AUT in our study. This was interpreted as a peripheral vasoconstrictive effect in the vascular bed of various organs, which is typical for  $\alpha$ -2 adrenoreceptor agonists such as xylazine [54]. Thus, the reduction in BFV in the AUT may have been caused by the increased RI alone or in combination with the lowered maternal pulse rate. Although a reduction in pulse rate was the only effect of xylazine in the AUM, fetal hypoperfusion as a result of prolonged uterine hypoperfusion cannot be ruled out. In pregnant goats, xylazine given intramuscularly reduced uterine blood flow for more than one hour and lowered fetal blood pH [22]. Xylazine has the potential to exacerbate hypoxia in a fetus



already compromised during birth by placental separation or compression of the umbilical cord.

The effects of the three drugs on uterine and umbilical arteries varied greatly. Isoxsuprine ensured the greatest BFV to the fetal portion of the placenta as indicated by the highest fetal pulse rate, largest diameter and smallest RI recorded in the AUM. Similar differences among the three drugs were seen in BFV of the contralateral AUT. However, the effect on blood flow to the maternal portion of the placenta differed only between isoxsuprine and xylazine.

## **4.2. Conclusion**

The use of isoxsuprine as a tocolytic agent in bovine obstetrics provides the added advantage of increased perfusion of both the maternal and fetal portion of the placenta. Further studies are needed to determine whether this positive effect is abolished by the increased fetal myocardial oxygen requirement associated with the increased workload of the heart. Epidural anesthesia with lidocaine also increased blood flow to the maternal portion of the placenta, and because there were no systemic adverse effects in the fetus, this treatment may have potential usefulness in intrauterine resuscitation. It seems that in a cow with dystocia, the elimination of strong contractions could improve placental perfusion considering that venous blood flow to the fetus is impaired during a contraction [11]. In contrast, xylazine should be given to cows in the final stage of pregnancy or during parturition only after careful consideration because of the risk of transient fetal hypoxia. This could have devastating consequences in a fetus that is already compromised as a result of dystocia.

## 5. References

- [1] Goldenberg RL, Cliver SP. Small for gestational age and intrauterine growth restriction: definitions and standards. *Clin Obstet Gynecol* 1997;40: 704-14
- [2] Dudwiesus H, Krieg R, Schmidt KJ. Physikalisch- technische Grundlagen der Dopplersonographie. In: Sohn C, W. Stolz W, Bastirt G (eds). *Dopplerultrasonographie in der Gynäkologie und Geburtshilfe*. Georg-Thieme Verlag, Stuttgart: 1995. P. 1-11
- [3] Dickey R. Doppler ultrasound investigation of uterine and ovarian blood flow in infertility and early pregnancy. *Hum Rep Update* 1997;3: 467-503.
- [4] Maulik D. Spectral Doppler: basic principles and instrumentation. In: Maulik D (ed), *Doppler Ultrasound in Obstetrics and Gynecology*: Springer, 1997;21-42.
- [5] Ginther OJ, Matthew D. Doppler ultrasound in equine reproduction: principles, techniques, and potential. *Journal of Equine Vet Sci* 2004;24: 516-26.
- [6] Bollwein H, Baumgartner U, Stolla R. Transrectal Doppler sonography of uterine blood flow in cows during pregnancy. *Theriogenology* 2002;57: 2053-61.
- [7] Panarace M, Garnil C, Marfil M, Jauregui G, Lagioia J, Luther E, Medina M. Transrectal Doppler sonography for evaluation of uterine blood flow throughout pregnancy in 13 cows. *Theriogenology* 2006;66: 2113-9.
- [8] Herzog K, Koerte J, Flachowsky G, Bollwein H. Variability of uterine blood flow in lactating cows during the second half of gestation. *Theriogenology* 2011;75: 1688-94.
- [9] Vollmerhaus B. Gefäßarchitektonische Untersuchungen am Geschlechtsapparat des weiblichen Hausrind (*Bos primigenitus f. taurus* L. 1758) *Zbl Vet Med A* 1964;11: 538-646.
- [10] Ginther OJ, Campo CHD. Vascular anatomy of the uterus and ovaries and the unilateral luteolytic effect of the uterus: cattle. *Am J Vet Res* 1974;35: 193-203.
- [11] Bleul U, Lejeune B, Schwantag S, Kähn W. Ultrasonic transit-time measurement of blood flow in the umbilical arteries and veins in the bovine fetus during stage II of labor. *Theriogenology* 2007;67: 1123-33.
- [12] McGladdery AL, Ousey JC, Rossdale PD. Serial Doppler ultrasound studies of the umbilical artery during equine pregnancy. In: *Proceedings of the 3<sup>rd</sup> International Veterinary Perinatology Society* 1993; p. 37.
- [13] Bollwein H, Weber F, Woschée I, Stolla R. Transrectal Doppler sonography of uterine and umbilical blood flow during pregnancy in mares. *Theriogenology* 2004;61: 499-509.
- [14] Nautrup CP. Doppler ultrasonography of canine maternal and fetal arteries during normal gestation. *J Reprod Fertil* 1998;112: 301-14.
- [15] Schoon H-A. Lungen- und Plazentareife beim Rind in der Endphase der Gravidität, Thesis Habil. med. vet. TiHo: Hannover, 1989.
- [16] Garite TJ, Simpson KR. Intrauterine Resuscitation During Labor. *Clin Obstet Gynecol* 2011;54: 28-39.
- [17] Thurlow JA, Kinsella SM. Intrauterine resuscitation: active management of fetal distress. *International Journal of Obstetric Anesthesia* 2002;11: 105-16.
- [18] Plumb D. *Veterinary Drug Handbook*. White Bear Lake (USA), 1999. p. 113-4.
- [19] Windholz M, Budavari S, Blumetti R, Otterbein E. *The Merck Index*. Rahway, 1983;2194.
- [20] Rydén G, Andersson RG, Berg G. Is the relaxing effect of beta-adrenergic agonists on the human myometrium only transitory? *Acta Obstet Gynecol Scand Suppl* 1982;108: 47-51.
- [21] Berg G, Andersson RG, Ryden G. Effects of different phosphodiesterase-inhibiting drugs on human pregnant myometrium: an in vitro study. *Arch Int Pharmacod T* 1987;290: 288-92.
- [22] H Sakamoto KM, Nakama M, Aoki Y. The effects of xylazine on intrauterine pressure, uterine blood flow, maternal and fetal cardiovascular and pulmonary function in pregnant goats. *J Vet Med Sci* 1996;58: 211-7.
- [23] Gross M. *Veterinary Pharmacology and Therapeutics*. Iowa State University Press 2001: 299-342.

- [24] Tranquilli W, Thurmon J, Grimm K. Caudal Epidural Anaesthesia. In: Lumb & Jones' Veterinary Anesthesia and Analgesia, Blackwell Publishing, 2004. p. 355-76
- [25] Leighton BL, Halpern SH. Epidural analgesia: Effects on labor progress and maternal and neonatal outcome. *Sem Perinatol* 2002;26: 122-35.
- [26] Morgan B, Barker J, Goroszeniuk T, Aulakh J, Reginald P, Trojanowski A. Anesthetic morbidity following Caesarean section under epidural or general anesthesia. *The Lancet* 1984;323: 328-30.
- [27] Skarda R, Tranquilli W. Local Anesthetics. In: Tranquilli W, Thurmon J, Bensons G (eds), Lumb & Jones' Veterinary Anesthesia and Analgesia, Blackwell Publishing, 2007. p. 395-418.
- [28] Olschewski A, Hempelmann G, Vogel W, Safronov BV. Blockade of Na<sup>+</sup> and K<sup>+</sup> currents by local anesthetics in the dorsal horn neurons of the spinal cord. *Anesthesiology* 1998;88: 172-9.
- [29] Bollwein H, Meyer HH, Maierl J, Weber F, Baumgartner U, Stolla R. Transrectal Doppler sonography of uterine blood flow. *Theriogenology* 2000;53: 1541-52.
- [30] Alfievic Z, Neilson JP. Doppler ultrasound for fetal assessment in high risk pregnancies. *Cochrane Database Syst Rev* 2010: CD000073.
- [31] Hofstaetter C, Dubiel M, Gudmundsson S, Marsal K. Uterine artery color Doppler assisted velocimetry and perinatal outcome. *Acta Obstet Gynecol Scand* 1996;75: 612-9.
- [32] Herzog K, Bollwein H. Application of Doppler ultrasonography in cattle reproduction. *Reprod Domest Anim* 2007;42 Suppl 2: 51-8.
- [33] Wheeler T, Murrills A. Patterns of fetal heart rate during normal pregnancy. *BJOG-Int J Obstet Gyn* 1978;85: 18-27.
- [34] Pillai M, James D. The development of fetal heart rate patterns during normal pregnancy. *Obstet Gynecol* 1990;76: 812-6.
- [35] Körte J. Farbdopplersonographische Studien zur uterinen Blutversorgung in der zweiten Hälfte der Gravidität bei laktierenden Holstein Friesian Kühen, Thesis Dr. med. vet. TiHo Hannover, 2007.
- [36] Böhles H. Beeinträchtigung der Plazentafunktion und ihre Auswirkungen auf das Kind. *Monatsschr Kinderh* 2001;149: 17-24.
- [37] Schnorr B, Kressin M. Embryologie der Haustiere: Ein Kurzlehrbuch: Enke Verlag, Stuttgart, 2006. p. 22-9
- [38] Wollmann HA. Growth hormone and growth factors during perinatal life. *Horm Res Paediatr* 2000;53: 50-54.
- [39] Brosens I, Robertson WB, Dixon HG. The physiological response of the vessels of the placental bed to normal pregnancy. *J Pathol* 1967;93: 569-79.
- [40] Demuth D, Müntener C. Isoxsuprin. *Tierarzneimittelkompendium der Schweiz* 2008/2009 2008;8: 1-776.
- [41] Engelhardt W. Kreislauf. In: Engelhardt W, Breves G (ed), *Physiologie der Haustiere*. Stuttgart, 2010;172-95.
- [42] Levy MN, Pappano AJ, Berne RM. Cardiovascular physiology: Mosby Elsevier, 2007.
- [43] Wright J, Patterson R, Ridgway 3rd L, Berkus M. Effect of tocolytic agents on fetal umbilical velocimetry. *Am J Obstet Gynecol* 1990;163: 748.
- [44] Deutinger J, Rudelstorfer R, Pattermann A, Bernaschek G. Vaginosonographic velocimetry in uterine arteries before and after administration of beta-mimetics. *BJOG-Int J Obstet Gyn* 1992;99: 417-21.
- [45] Brar HS, Medearis AL, DeVORE GR, Platt LD. Maternal and fetal blood flow velocity waveforms in patients with preterm labor: effect of tocolytics. *Obstet Gynecol* 1988;72: 209.
- [46] Patton DE, Lee W, Miller J, Jones M. Maternal, uteroplacental, and fetoplacental hemodynamic and Doppler velocimetric changes during epidural anesthesia in normal labor. *Obstet Gynecol* 1991;77: 17-9.

- [47] Giles WB, Lah FX, Trudinger BJ. The effect of epidural anaesthesia for caesarean section on maternal uterine and fetal umbilical artery blood flow velocity waveforms. *Br J Obstet Gynaecol* 1987;94: 55-9.
- [48] Visser L. Epidural Anaesthesia. *Update in Anaesthesia* 2001;11: 1-4.
- [49] Wallis KL, Shnider SM, Hicks JS, Spivey HT. Epidural anesthesia in the normotensive pregnant ewe: Effects on uterine blood flow and fetal acid-base status. *Anesthesiology* 1976;44: 481-7.
- [50] Knight A. Xylazine. *J Am Vet Med Assoc* 1980;176: 454-5.
- [51] Jones RS. A review of tranquillisation and sedation in large animals. *Vet Rec* 1972;90: 613-7.
- [52] Hodgson DS, Dunlop CI, Chapman PL, Smith JA. Cardiopulmonary effects of xylazine and acepromazine in pregnant cows in late gestation. *Am J Vet Res* 2002;63: 1695-9.
- [53] Araujo RR, Ginther OJ. Vascular perfusion of reproductive organs in pony mares and heifers during sedation with detomidine or xylazine. *Am J Vet Res* 2009;70: 141-8.
- [54] Langer SZ, Hicks PE. Alpha-adrenoreceptor subtypes in blood vessels: physiology and pharmacology. *Journal Cardiovasc Pharm Suppl* 4 1984;6: 547-58.