



---

Year: 2015

---

## **Hedgehog Pathway Inhibitors Promote Adaptive Immune Responses in Basal Cell Carcinoma**

Otsuka, Atsushi ; Dreier, Jil ; Cheng, Phil F ; Nägeli, Mirjam ; Lehmann, Holger ; Felderer, Lea ; Frew, Ian J ; Matsushita, Shigeto ; Levesque, Mitchell P ; Dummer, Reinhard

**Abstract:** PURPOSE Basal cell carcinomas (BCCs) are tumors ignored by immune surveillance. Activated Hedgehog (Hh) signaling within primary cilia is a key driver in the pathogenesis of BCCs. We examined immune alterations during treatment with systemic Hh inhibitors. **EXPERIMENTAL DESIGN** We investigated biopsies from patients with BCC before (23 patients) and after 4 weeks of treatment (5 patients) with Hh signaling inhibitor. Ber-Ep4, BCL-2, Ki-67, CD4, CD8, MHC class I, HLA-DR-class II, and SOX9 were analyzed by immunohistochemistry. Primary cilia were analyzed by double immunofluorescence of acetylated tubulin and SOX9. Differential gene expression for 84 cytokines and chemokines was analyzed in 3 patients. **RESULTS** After 4 weeks of treatment, we found reduction of Ki-67, SOX9, Ber-EP4, and BCL-2 expression in tumors associated with morphologic signs of squamous differentiation. In addition, the number of cilia-positive BCC cells was significantly decreased. An upregulation of MHC I expression on the cell membranes of residual tumor cells and an influx of CD4(+), HLA-DR-class II(+), and CD8(+) cells with invasion into the tumor cell nests were found. Finally, qPCR arrays showed the differential expression of genes involved in modulating immune responses. **CONCLUSIONS** We show that Hh pathway inhibitor-induced tumor regression is accompanied by a dynamic change of the microenvironment with a disruption of immune privilege involving an influx of cytotoxic T cells, activation of the adaptive immune functions, and a profound alteration of the local chemokine/cytokine network. Clin Cancer Res; 1-9. ©2015 AACR.

DOI: <https://doi.org/10.1158/1078-0432.CCR-14-2110>

Posted at the Zurich Open Repository and Archive, University of Zurich

ZORA URL: <https://doi.org/10.5167/uzh-109840>

Journal Article

Accepted Version

Originally published at:

Otsuka, Atsushi; Dreier, Jil; Cheng, Phil F; Nägeli, Mirjam; Lehmann, Holger; Felderer, Lea; Frew, Ian J; Matsushita, Shigeto; Levesque, Mitchell P; Dummer, Reinhard (2015). Hedgehog Pathway Inhibitors Promote Adaptive Immune Responses in Basal Cell Carcinoma. Clinical Cancer Research:1289-1297.

DOI: <https://doi.org/10.1158/1078-0432.CCR-14-2110>

# Hedgehog pathway inhibitors promote adaptive immune responses in basal cell carcinoma

Atsushi Otsuka<sup>1,4</sup>, Jil Dreier<sup>1,4</sup>, Phil F. Cheng<sup>1,4</sup>, Mirjam Nägeli<sup>1</sup>, Holger Lehmann<sup>2</sup>, Lea Felderer<sup>1</sup>,  
 Ian J. Frew<sup>2</sup>, Shigeto Matsushita<sup>1,3</sup>, Mitchell P. Levesque<sup>1</sup>, and Reinhard Dummer<sup>1</sup>

*1 Department of Dermatology, University Hospital Zurich, Gloriastrasse 31, 8091 Zurich, Switzerland*

*2 Institute of Physiology, University of Zurich, Winterthurerstrasse 190, 8057 Zurich, Switzerland*

*3 Department of Dermato-Oncology / Dermatology, National Hospital Organization Kagoshima Medical Center, 8-1 Shiroyamacho, Kagoshima, 892-0853, Japan*

*4 These authors contributed equally.*

Running Title: Hedgehog Pathway Inhibitors effect on Basal Cell Carcinoma

## Correspondence

Mitchell P. Levesque and Reinhard Dummer

Department of Dermatology,

University Hospital of Zurich,

Gloriastrasse 31, CH-8091, Zürich, Switzerland

Phone: +41-44-255-2507

Fax: +41-44-255-8988

Email: mitchellpaul.levesque@usz.ch, or reinhard.dummer@usz.ch

Word Count: 3222

Number of References: 32

Number of Figures: 5

Number of Tables: 1

Supplementary figures: 2

## Disclosure of potential conflicts of interest

RD has received honoraria as a consultant for Roche and Novartis. No potential conflicts of interest were disclosed by the other authors.

Basal cell carcinoma (BCC) is the most common malignancy in humans. Despite the presence of cancer testis antigens, BCCs are tumors that escape from adaptive immune surveillance. Since Hh pathway inhibitors are used in the clinic to treat patients with advanced or metastatic BCC, we investigated immune alterations during this systemic therapy. In this report, we show that Hh pathway inhibitor treatment reduces tumor burden and is accompanied by a recruitment of cytotoxic T cells into the tumor and reduction in the frequency of ciliated cells, which appear to be required for Hh inhibitor efficacy. We propose that these immune responses are crucial for long-term tumor control and hypothesize that a combination of Hh inhibitors with immune modifiers might be therapeutically beneficial.

## Abstract

### Purpose:

Basal cell carcinomas (BCC) are tumors ignored by immune surveillance. Activated Hedgehog (Hh) signaling within primary cilia is a key driver in the pathogenesis of BCCs. We examined immune alterations during treatment with systemic Hh inhibitors.

### Experimental Design:

We investigated biopsies from BCC patients before (23 patients) and after 4 weeks treatment (5 patients) with Hh signaling inhibitor. Ber-Ep4, BCL-2, Ki-67, CD4, CD8, MHC Class I, HLA-DR-Class II, and SOX9 were analyzed by immunohistochemistry. Primary cilia were analyzed by double immunofluorescence of acetylated tubulin and SOX9. Differential gene expression for 84 cytokines and chemokines were analyzed in 3 patients.

### Results:

After 4 weeks of treatment, we found reduction of Ki-67, SOX9, Ber-EP4, and BCL-2 expression in tumors associated with morphological signs of squamous differentiation. In addition, the number of cilia-positive BCC cells was significantly decreased. An up-regulation of MHC I expression on the cell membranes of residual tumor cells and an influx of CD4<sup>+</sup>, HLA-DR-Class II<sup>+</sup> and CD8<sup>+</sup> cells with invasion into the tumor cell nests was found. Finally, qPCR arrays showed the differential expression of genes involved in modulating immune responses.

### Conclusions:

We show that Hh pathway inhibitor-induced tumor regression is accompanied by a dynamic change of the microenvironment with a disruption of immune privilege involving an influx of cytotoxic T cells, activation of the adaptive immune functions and a profound alteration of the local chemokine/cytokine network.

## Introduction

Advanced basal cell carcinomas (BCCs) are a small subset of basal cell carcinomas that cause significant morbidity and remain a therapeutic challenge due to their local invasiveness and proximity to vital structures(1). Despite the presence of cancer testis and other tumor antigens, BCCs escape from immune surveillance by the down-regulation of HLA class I expression (2). Recently, targeted therapy based on knowledge of BCC pathogenesis has become available either commercially or in the context of human clinical trials. These orally available drugs such as vismodegib and sonidegib inhibit the Hedgehog (Hh) signaling pathway, and have improved the therapeutic repertoire (3-6).

The Hh pathway plays a crucial role in patterning and organogenesis during early development, and is largely inactive in the adult, except for its function in tissue repair and maintenance (7). The central components of the Hh pathway consist of three secreted ligands (Sonic Hh, Indian Hh, and Desert Hh), a negative regulatory receptor (Patched (PTCH)), a positive regulatory receptor (Smoothened (SMO)), and glioma-associated oncogene (GLI) transcription factors (GLI1, GLI2, and GLI3) (7, 8). Primary cilia are involved in a number of signaling cascades including the hedgehog pathway (9). The primary cilium is a microtubule-based organelle that protrudes from the plasma membrane and acts as a sensor for extracellular signals. Hh signaling requires primary cilia. PTCH is located at the primary cilium in the absence of Hh, upon Hh binding, PTCH moves out of the cilium and SMO moves in and activates the GLI transcription factors (10, 11). In addition, a recent study showed that ciliary ablation strongly inhibited activated SMO induced BCC-like tumors(12).

Vismodegib and sonidegib inhibit SMO and achieve significant tumor regressions including complete response in locally advanced and metastatic BCCs (3-6). Hh pathway activation was linked to BCC after the initial discovery of germline loss-of-function mutations in PTCH in patients with nevoid BCC syndromes (13). Most BCCs have mutations in the Hh signaling pathway that inactivate PTCH1 (loss-of-function mutation) (8, 13) or, less commonly, constitutively activate SMO (gain-of-function mutation) (14). These mutations cause active Hh pathway signaling, which in BCCs support proliferation of the neoplasia (3).

In this study, we demonstrate that inhibition of the Hh pathway results in up-regulated MHC class I expression on BCCs and attracts MHC class II<sup>+</sup>, CD4<sup>+</sup>, and CD8<sup>+</sup> T cells into the tumor cell nests. The in situ cytokine and chemokine networks are altered to an immune-supportive network and cilia on BCCs were decreased during the treatment of Hh pathway inhibitors. This suggests that Hh pathway inhibitors promote adaptive immune reactions in BCCs.

## Materials and methods

### *Patients and treatments*

We investigated biopsies of 23 BCC patients treated with vismodegib (n=22) or sonidegib (n=1).

Biopsies were collected after informed consent (EK number 647) was given. Patients were treated with vismodegib (150mg daily) in the STEVIE study (a single-arm, open-label, phase II, multicenter study to assess the safety of vismodegib in patients with locally advanced or metastatic BCC) or with sonidegib (200 or 800mg daily) in the BOLT study (a phase II study of efficacy and safety in patients with locally advanced or metastatic BCC) (15).

The overall response rate in those patients with measurable disease was according to Response Evaluation Criteria in Solid Tumors, Version 1.1 [RECIST, v1.1]. Evaluation of target lesions was performed as below. Complete Response: disappearance of all target lesions. Any pathological lymph nodes (whether target or non-target) must have reduction in short axis to <10 mm. Partial Response: at least a 30% decrease in the sum of diameters of target lesions, taking as reference the baseline sum diameters.

Punch biopsies (3- 6mm) were taken before (23 samples) treatment initiation and after 4 weeks (5 samples, detailed information on the patients: Table 1)) of treatment. Punch biopsies were outside the initial biopsy areas.

### ***Immunohistochemistry***

All tissues used for immunohistochemistry were fixed in 4% paraformaldehyde and embedded in paraffin. Sections were deparaffinized in xylene and rehydrated. Epitope retrieval was performed in antibody specific buffers. The following antibodies were used: Ber-Ep4, Bcl-2, Ki-67, CD8 (DAKO, Carpinteria, CA), CD4, HLA-DR-class II (Novocastra, Newcastle, UK), MHC class I (RDI Research Diagnostics, Flanders, NJ), CD68 (DAKO), Foxp3 (Abcam, Cambridge, UK), and Sox9 (Millipore, MA). Staining was performed using kits supplied by Ventana (Ventana, AZ) or Dako REAL Detection System (kit 5005) (Carpinteria, CA). Antigen-specific antibodies were applied and visualized with either the iVIEW DAB detection kit (Ventana) or the ChemMate detection kit (Dako). Slides were counterstained with haematoxylin and eosin (HE). The figures show representative paired pre- and post-treatment samples.

### ***Immunofluorescence***

Sections were deparaffinized with xylene and rehydrated with 70% EtOH. Antigen retrieval was performed at 110°C in a pressure cooker for 5 minutes in citrate buffer. Blocking was performed for 30 minutes at room temperature in blocking solution (10% Goat Serum, 0.3% Tween). Incubation with primary antibodies: acetylated Tubulin (T6793, Sigma) 1:1000 dilution and Sox9 (sc-20095, Santa Cruz) 1:50 dilution. Incubation with secondary antibody: Alexa-488 goat anti-mouse (Life Technologies) 1:1000 dilution and Alex-568 goat anti-rabbit (Life Technologies)

1:100 dilution. Incubation with DAPI (500ng/ml). The results showed representative paired pre- and post-treatment samples.

### **RT-PCR**

Total RNA was extracted from a punch of frozen tumor material using TRIzol (Invitrogen) according to manufacturer's instructions. cDNA was made from RT2 HT First Strand Kit (330441, Qiagen, Germany) according to manufacturer's instructions. Genes were evaluated with the Human cytokine & chemokine PCR array (PAHS-150ZA, Qiagen, Germany) with the Vii7 system from Applied Biosystems (Carlsbad, CA). Fold change and p values were calculated by RT<sup>2</sup> Profiler PCR Array Analysis(Qiagen). Genes were normalized to the three housekeeping genes on the array.

### **Image analysis and quantification**

Images of the stained paraffin sections were acquired with Scanscope Image (Image Scope, Aperio Technologies, CA). Quantification of CD4, CD8, HLA-DR-class II, CD68, Foxp3<sup>+</sup> cells in intratumoral and peritumoral regions was done by counting cells in high-power fields (HPF) of ×40 magnification. For each section, 4 ×40 HPF representative areas per sample were counted. Immunoreactivity of Ki67 (nuclear), Sox9 (nuclear), BerEP (cytoplasm), Bcl2 (cytoplasm), and MHC class I expression (membrane of tumor cells) on tumor cells was quantified by investigation of 4 ×40 HPF representative areas per sample and evaluated as grade 1 (< 10% of cells), grade 2 (10- 30% of cells) and grade 3 (>30% of cells). The number of cilia positive cells in each section was determined by counting cells in high-power fields (HPF) of ×100 magnification. The nucleated cells are counted in all experiments. A point on the immunological figures represents each single counted field.

### **Statistical analysis**

Data of immunological studies and RT-PCR are presented as the means ± standard deviation (SD). RT-PCR data include data of three independent experiments. *P*-values were calculated with a parametric Student's *t*-test. \* *p* < 0.05.

## **Results:**

### **Reduction of Ki67, Sox9, Ber-EP4, Bcl-2, cilium expressions on BCC after the treatment with Hh pathway inhibitors**

In all 23 pre-treatment biopsies, diagnosis of BCC was histologically confirmed in HE stained sections by a board certified dermatopathologist (RD). Twenty three patients (10 male, 13 female;



46 - 90 years; mean 70 years) were all partial responders of Hh pathway inhibitor treatment.

Further investigation was focused on 5 patients (Table 1) with paired biopsies taken before and after 4 weeks treatment with Hh pathway inhibitors, who consented to the biopsy for clinical research. All patients suffered from locally advanced BC without Gorlin's syndrome. Clinical presentation and histological diagnosis of these patients are summarized in Table 1. In all cases, comparison of HE stained sections from before and after 4 weeks of Hh pathway inhibitor treatment showed a tumor regression with a reduction of the tumor nest (Figure 1A). The morphology was altered with a more eosinophilic staining pattern and signs of cornification suggesting a transdifferentiation into a squamous phenotype. In one case we observed the formation of cystic structures filled with keratin (Figure 1A).

We examined the expression of tumor- or BCC-associated proteins by immunohistochemical staining. In all cases, we found dramatic reduction of the expression of the proliferation marker Ki-67, the stemness marker Sox9, the hair follicle-specific antigen Ber-EP4, and the anti-apoptotic molecule Bcl-2 on the tumor cells after 4 weeks treatment with Hh pathway inhibitors (Figure 1A, B). This was in one case associated with cyst formation.

The primary cilium has emerged as an important organelle that is required for Hh signaling (9). However, it is still unknown how cilia change on human BCCs during Hh pathway inhibitor treatment. Therefore, we next examined the expression of cilia that are identified by acetylated tubulin. In all cases investigated, we found ciliated BCC cells by immunofluorescence. Intriguingly, the number of cilia-positive cells on BCC is significantly decreased after 4 weeks treatment compared to that before Hh pathway inhibitor treatment (Figure 2). We confirmed that there was no non-specific staining for cilia (Supplementary Figure S1A).

### **Promotion of adaptive immune cell infiltration and up-regulation of MHC class I in BCCs following Hh inhibitor treatment**

We next analyzed the effect of Hh pathway inhibitor treatment on immune reactions in BCCs. In pre-treatment biopsies, CD68<sup>+</sup>, CD4<sup>+</sup>, CD8<sup>+</sup> and FoxP3<sup>+</sup> cells were rare and solely located in the stroma. Immunohistological staining revealed an increase and invasion of CD8<sup>+</sup> T cells into tumor cell nests (Figure 3A) with an upregulation of MHC Class I expression on tumor cell membranes (Figure 3B, Supplementary Figure S2). Interestingly, at week 4 an increase of peri- and intratumoral CD4<sup>+</sup> T cells was detected in the tumor area (Figure 3C). In addition, the number of HLA-DR-Class II<sup>+</sup> mononuclear cells was significantly increased in the intratumoral and peritumoral areas after 4 weeks of treatment (Figure 3D).

Moreover, the number of CD68<sup>+</sup> macrophages was significantly increased in the intratumoral and peritumoral areas after 4 weeks of treatment (Figure 4A). BCC has been shown to be associated with regulatory T cells (Tregs) that could contribute to an immunosuppressive activity



215 against tumor-specific T cell responses (16). Therefore, we next analyzed the number of Foxp3<sup>+</sup>

216 Tregs. The number of Tregs was significantly increased in the intratumoral and peritumoral areas  
 217 after 4 weeks of treatment (Figure 4B). Interestingly, the ratio CD8<sup>+</sup>/Foxp3<sup>+</sup> was increased only in  
 218 the intratumoral and but not in peritumoral areas (Fig. 4C). We confirmed that there was no non-  
 219 specific staining (Supplementary Figure S1B).

## 221 **Change of the cytokine and chemokine milieu after Hh pathway treatment**

222 It is likely that there is an immunological change after the treatment of Hh pathway inhibitors. To  
 223 address this issue, we performed qRT-PCR using an array that included 84 cytokines and  
 224 chemokines. The results showed 6 genes to be differentially expressed after Hh pathway inhibitor  
 225 treatment. Of these 6 genes, 5 were upregulated by at least 2-fold after the treatment and 1 was  
 226 downregulated at least 2 fold after treatment (Figure 5). There was a significant increase of the  
 227 expression levels of the chemokines and cytokines: chemokine (C-C motif) ligand (CCL)18,  
 228 CCL21, chemokine (C-X-C motif) ligand (CXCL) 9, vascular endothelial growth factor a  
 229 (VEGFA) and tumor necrosis factor ligand superfamily member 11 (TNFSF11, receptor activator  
 230 of nuclear factor kappa-B ligand, RANKL). Furthermore, the qPCR results showed a consistent  
 231 decrease during treatment of the expression levels of tumor necrosis factor receptor superfamily  
 232 member 11B (TNFRSF11B, osteoprotegerin) (Figure 5). The expression level of interferon (IFN)-  
 233  $\gamma$  increased 1.63-fold but this was not significant.

## 236 **Discussion**

237 This study reports on the histological alterations on the tumor cell population and the  
 238 inflammatory tumor microenvironment of patients with BCCs as a result of Hh inhibitor  
 239 treatment. The data provide evidence that the Hh pathway- induced tumor regression leads to a  
 240 dramatic change in the microenvironment that is characterized with a disruption of immune  
 241 privilege and the activation of the adaptive immune effector functions.

242 A previous study demonstrated that vismodegib showed a 30 and 60 % response rate for  
 243 metastatic and locally advanced basal-cell carcinoma (5). However, most responses were partial  
 244 responses. In addition, significant adverse events with negative impact on the quality of life  
 245 including muscle spasms, alopecia, dysgeusia, weight loss, and fatigue were occurred in more than  
 246 30% of patients. Therefore, improvement of the therapy using Hh pathway inhibitors is required.  
 247 In this study, we demonstrated that Hh pathway inhibitors promoted adaptive immunity via  
 248 upregulation of MHC class I and infiltrating immune cells into the tumor sites. A combination

therapy with immune modifiers has a possibility to improve the efficiency by shortening the treatment related drug exposure and achieving a complete remission rate.

We demonstrated substantial alterations in the immune- microenvironment with an intra- and peritumoral increase of CD4<sup>+</sup> and cytotoxic CD8<sup>+</sup> T cells and an up-regulation of MHC class I during tumor regression under treatment with Hh pathway inhibitors. In addition, reduction of primary cilia was observed after Hh pathway inhibitor treatment. Primary cilia have been implicated in Hh pathway signaling and ablation of cilia in SMO activated cells inhibits tumor growth (17). Before treatment, all BCC cells are ciliated, suggesting that they are responsive to Hh signalling. By inhibiting Hh signaling, the BCC cells lose their cilia and subsequently stop proliferating, as seen in the reduction of Ki-67 staining.

T cell activation requires both T cell receptor (TCR) and co-stimulatory molecule ligation by professional antigen-presenting cells (APC), and the outcome of the stimulatory signal is influenced by the microenvironment of the T cell and the APC. Hh signaling pathway reduced the strength of the TCR signal in mature peripheral T cells (18, 19). Additionally, the repression of the Hh signaling pathway in T cells increased T cell activation (20). This suggests that the Hh pathway inhibitor has direct effects on peripheral T cell and activates adaptive immune responses. The precise mechanism of the Hh inhibitor on immune modulation requires further investigation.

RT- PCR results showed that the expression levels of different chemo- and cytokines changed during treatment (Figure 5). Although these are limited in number, our data suggest that these changes in the immune environment may be crucial for tumor control and highlights the poorly understood interface between targeted therapy and immune responses. BCCs frequently express multiple cancer testis antigens but are also associated with relative absence of MHC class I molecules from tumor cells and it has been hypothesized that BCCs produce immunosuppressive factors such as IL-10 (2, 21) and therefore are resistant to adaptive immune response. This might explain the absence of infiltrating CD8<sup>+</sup> cells in BCC. We found that the chemokines CCL18, CCL21, CXCL9 were up-regulated during treatment with Hh pathway inhibitors. These chemokines are produced and secreted by innate immune cells such as macrophages and exert their effect mainly on the adaptive immune system. It is known that epithelial cells can produce CCL18, CCL21, and CXCL9 (22-24). These chemokines are thought to have a critical role in tumor suppression. Interestingly, high CCL18 or CCL21 expression was reported as a favourable prognostic factor in patients with colorectal cancer (25, 26). Additionally we found an upregulation of VEGFA during treatment, which may support granulation reactions with angiogenesis in regressive BCC lesions.

Although the expression level of IFN- $\gamma$  increased 1.63-fold, and was not significant in this study, our current findings provide an indirect indication for an IFN- $\gamma$  primed micro- environment favoring immune response. It is known that IFN- $\gamma$  up-regulates MHC class I antigen presentation by inducing gene expression signatures that are related to MHC class I antigen processing and presentation including activation of JAK/STAT1 signal transduction pathway (27). Furthermore, changes in cytokine profiles with up-regulation of CXCL9 (also known as Monokine induced by gamma interferon (MIG)), which has chemotactic activity on T cells induced by IFN- $\gamma$ , supports this hypothesis. A potential cross-talk between IFN- $\gamma$  and the Hh pathway was recently described by Laner- Plamberger et. al (28). They demonstrated that suppressor of cytokine signaling 1 (SOCS1) is a direct target of Hh/GLI signaling in human keratinocytes and medulloblastoma cells and a potent inhibitor of IFN- $\gamma$  -STAT1 signaling, which can induce cell cycle arrest, apoptosis and anti-tumor immunity. It was shown that the transcription factors GLI1 and GLI2 activated the SOCS1 promoter and STAT1 phosphorylation was reduced in cells with active Hh/GLI signaling (28). mRNA levels including IFN- $\gamma$  depend on when the samples are collected (29, 30). A previous report showed that IFN- $\gamma$  mRNA expression in the skin infiltrated IFN- $\gamma$  producing T cells increased at the peak of 12 hours and diminished after 24 hours in skin allergic inflammation (30). In addition to the limited number of samples in this work, the biopsy time point may be too late to directly document the IFN- $\gamma$  peak.

In vitro studies on bone tissue showed that Hh signaling indirectly induced osteoclast differentiation by upregulating osteoblast expression of parathyroid hormone-related protein (PTHrP), which promoted *RANKL* expression. (31) Mouse models on human bone tissue emphasized these results. *RANKL* was induced by activation of the Hh pathway and the expression of *RANKL* was inversely associated with that of HLA-G5, especially with Hh stimulation (32). Our analyses of cytokine profiles showed an up-regulation of *RANKL* during treatment with Hh inhibitors. *RANKL* is also expressed by Th cells and is thought to be involved in dendritic cell maturation as well as the regulation of T cell-dependent immune responses,

In conclusion, we demonstrated that Hh pathway inhibitor treatment induced tumor regression were accompanied by a recruitment of cytotoxic T cells into the tumor and reduction in the frequency of ciliated cells, which appeared to be required for Hh inhibitor efficacy. Therefore, we propose that these immune responses are crucial for long-term tumor control and hypothesize that a combination of Hh inhibitors with immune modifiers might be therapeutically beneficial.

## Grant support

Translational Cancer Research (U-402), by the Society for Skin Cancer Research to M.P.L (F-85803-03-01), and the EMPIRIS Foundation (P13.28).

## Acknowledgement

We thank Ines Kleiber-Schaaf for technical assistance.

## References

- Dreier J, Cheng PF, Bogdan Alleman I, Gugger A, Hafner J, Tschopp A, et al. Basal cell carcinomas in a tertiary referral centre: a systematic analysis. *The British journal of dermatology*. 2014;171:1066-72.
- Walter A, Barysch MJ, Behnke S, Dziunycz P, Schmid B, Ritter E, et al. Cancer-testis antigens and immunosurveillance in human cutaneous squamous cell and basal cell carcinomas. *Clin Cancer Res*. 2010;16:3562-70.
- Von Hoff DD, LoRusso PM, Rudin CM, Reddy JC, Yauch RL, Tibes R, et al. Inhibition of the hedgehog pathway in advanced basal-cell carcinoma. *N Engl J Med*. 2009;361:1164-72.
- Rodon J, Tawbi HA, Thomas AL, Stoller RG, Turtzsch CP, Baselga J, et al. A phase I, multicenter, open-label, first-in-human, dose-escalation study of the oral smoothened inhibitor Sonidegib (LDE225) in patients with advanced solid tumors. *Clin Cancer Res*. 2014;20:1900-9.
- Sekulic A, Migden MR, Oro AE, Dirix L, Lewis KD, Hainsworth JD, et al. Efficacy and safety of vismodegib in advanced basal-cell carcinoma. *N Engl J Med*. 2012;366:2171-9.
- Tang JY, Mackay-Wiggan JM, Aszterbaum M, Yauch RL, Lindgren J, Chang K, et al. Inhibiting the hedgehog pathway in patients with the basal-cell nevus syndrome. *N Engl J Med*. 2012;366:2180-8.
- Varjosalo M, Taipale J. Hedgehog: functions and mechanisms. *Genes Dev*. 2008;22:2454-72.
- Johnson RL, Rothman AL, Xie J, Goodrich LV, Bare JW, Bonifas JM, et al. Human homolog of patched, a candidate gene for the basal cell nevus syndrome. *Science*. 1996;272:1668-71.
- Wong SY, Reiter JF. The primary cilium at the crossroads of mammalian hedgehog signaling. *Curr Top Dev Biol*. 2008;85:225-60.
- Corbit KC, Aanstad P, Singla V, Norman AR, Stainier DY, Reiter JF. Vertebrate Smoothened functions at the primary cilium. *Nature*. 2005;437:1018-21.
- Rohatgi R, Milenkovic L, Scott MP. Patched1 regulates hedgehog signaling at the primary cilium. *Science*. 2007;317:372-6.
- Liao X, Siu MK, Au CW, Chan QK, Chan HY, Wong ES, et al. Aberrant activation of hedgehog signaling pathway contributes to endometrial carcinogenesis through beta-catenin. *Mod Pathol*. 2009;22:839-47.
- Hahn H, Wicking C, Zaphiropoulos PG, Gailani MR, Shanley S, Chidambaram A, et al. Mutations of the human homolog of Drosophila patched in the nevoid basal cell carcinoma syndrome. *Cell*. 1996;85:841-51.
- Xie J, Murone M, Luoh SM, Ryan A, Gu Q, Zhang C, et al. Activating Smoothened mutations in sporadic basal-cell carcinoma. *Nature*. 1998;391:90-2.
- Grob JJ, Kunstfeld R, Dreno B, Jouary T, Mortier L, & Basset-Seguin N. Vismodegib, a Hedgehog pathway inhibitor (HPI), in advanced basal cell carcinoma (aBCC): STEVIE study interim analysis in 300 patients. *J Clin Oncol* 2013;31:9036.
- Kaporis HG, Guttman-Yassky E, Lowes MA, Haider AS, Fuentes-Duculan J, Darabi K, et al. Human basal cell carcinoma is associated with Foxp3+ T cells in a Th2 dominant microenvironment. *J Invest Dermatol*. 2007;127:2391-8.
- Wong SY, Seol AD, So PL, Ermilov AN, Bichakjian CK, Epstein EH, Jr., et al. Primary cilia can both mediate and suppress Hedgehog pathway-dependent tumorigenesis. *Nat Med*. 2009;15:1055-61.

18. Rowbotham NJ, Hager-Theodorides AL, Cebecauer M, Shah DK, Drakopoulou E, Dyson J, et al. Activation of the Hedgehog signaling pathway in T-lineage cells inhibits TCR repertoire selection in the thymus and peripheral T-cell activation. *Blood*. 2007;109:3757-66.
19. Rowbotham NJ, Hager-Theodorides AL, Furmanski AL, Crompton T. A novel role for Hedgehog in T-cell receptor signaling: implications for development and immunity. *Cell Cycle*. 2007;6:2138-42.
20. Rowbotham NJ, Furmanski AL, Hager-Theodorides AL, Ross SE, Drakopoulou E, Koufaris C, et al. Repression of hedgehog signal transduction in T-lineage cells increases TCR-induced activation and proliferation. *Cell Cycle*. 2008;7:904-8.
21. Nestle FO, Burg G, Fah J, Wrone-Smith T, Nickoloff BJ. Human sunlight-induced basal-cell-carcinoma-associated dendritic cells are deficient in T cell co-stimulatory molecules and are impaired as antigen-presenting cells. *Am J Pathol*. 1997;150:641-51.
22. Ichimura M, Hiratsuka K, Ogura N, Utsunomiya T, Sakamaki H, Kondoh T, et al. Expression profile of chemokines and chemokine receptors in epithelial cell layers of oral lichen planus. *J Oral Pathol Med*. 2006;35:167-74.
23. Lkhagvasuren E, Sakata M, Ohigashi I, Takahama Y. Lymphotoxin beta receptor regulates the development of CCL21-expressing subset of postnatal medullary thymic epithelial cells. *J Immunol*. 2013;190:5110-7.
24. Huang W, Hu K, Luo S, Zhang M, Li C, Jin W, et al. Herpes simplex virus type 2 infection of human epithelial cells induces CXCL9 expression and CD4+ T cell migration via activation of p38-CCAAT/enhancer-binding protein-beta pathway. *J Immunol*. 2012;188:6247-57.
25. Yuan R, Chen Y, He X, Wu X, Ke J, Zou Y, et al. CCL18 as an independent favorable prognostic biomarker in patients with colorectal cancer. *J Surg Res*. 2013;183:163-9.
26. Zou Y, Chen Y, Wu X, Yuan R, Cai Z, He X, et al. CCL21 as an independent favorable prognostic factor for stage III/IV colorectal cancer. *Oncol Rep*. 2013;30:659-66.
27. Zhou F. Molecular Mechanisms of IFN-γ to Up-Regulate MHC Class I Antigen Processing and Presentation. *International Reviews of Immunology*. 2009;28:239-60.
28. Laner-Plamberger S, Wolff F, Kaser-Eichberger A, Swierczynski S, Hauser-Kronberger C, Frischau AM, et al. Hedgehog/GLI signaling activates suppressor of cytokine signaling 1 (SOCS1) in epidermal and neural tumor cells. *PLoS One*. 2013;8:e75317.
29. Otsuka A, Nakajima S, Kubo M, Egawa G, Honda T, Kitoh A, et al. Basophils are required for the induction of Th2 immunity to haptens and peptide antigens. *Nat Commun*. 2013;4:1739.
30. Kitagaki H, Ono N, Hayakawa K, Kitazawa T, Watanabe K, Shiohara T. Repeated elicitation of contact hypersensitivity induces a shift in cutaneous cytokine milieu from a T helper cell type 1 to a T helper cell type 2 profile. *J Immunol*. 1997;159:2484-91.
31. Mak KK, Bi Y, Wan C, Chuang PT, Clemens T, Young M, et al. Hedgehog signaling in mature osteoblasts regulates bone formation and resorption by controlling PTHrP and RANKL expression. *Developmental cell*. 2008;14:674-88.
32. Deschaseaux F, Gaillard J, Langonné A, Chauveau C, Naji A, Bouacida A, et al. Regulation and function of immunosuppressive molecule human leukocyte antigen G5 in human bone tissue. *The FASEB Journal*. 2013;27:2977-87.

Table 1 Clinical presentation and Histology of the 5 patients with paired biopsies

Patient	Clinical presentation	Histology before treatment	Histology after 4 weeks	Tumor size (after 4 weeks and 8 weeks) Best response after weeks of vismodegib treatment
1	Locally advanced, facial, ulcerated,	Solid BCC	Regression of tumor with inflammatory infiltrate	120×80mm, 120×80mm

	150×80 mm measuring BCC			CR after 16 weeks
2	Locally advanced, thoracal, ulcerated, 80×60 mm measuring BCC	Solid BCC	Regression of tumor with inflammatory infiltrate	80×60 mm, 50×40 mm  PR after 12 weeks
3	Locally advanced, facial, ulcerated 50×60 mm measuring BCC	BCC with basosquamous differentiation	Epithelial tumor rests infiltrated by inflammatory cells.	40×40 mm, 40×35 mm  PR after 16 weeks
4	Multiple locally advanced, recurrent BCC, 10×12 mm with lower leg	Superficial BCC	Superficial tumor rests and inflammatory infiltrate	10×12 mm, 10×10 mm  PR after 12 weeks
5	Multiple BCC, 45×15 mm with upper arm	Superficial BCC	Regression of BCC with focal basosquamous differentiation, inflammatory infiltrate and cystic formation.	45×15 mm, 45×10 mm  MR after 12 weeks

CR: complete remission according protocol

PR: partial remission according protocol

MR: minor remission (not qualifying for PR, but clinical improvement)

#### Figure legends:

#### Figure 1: Histology and Immunohistochemical stainings of Ki67, Sox9, BerEP, and bcl2

(A) HE staining and Ki67, Sox9, BerEP, and bcl2 by immunohistochemical staining of a representative pair of biopsies with different high power fields before and after 4 weeks treatment. Scale bar; 100  $\mu$ m (B) Ki67, BerEP, Bcl2, and Sox9 expression on tumor cells was quantified by investigation of 4 ×40 HPF representative of different patients and different high power fields per sample and evaluated as grade 1 (< 10% of cells or none staining for Sox9), grade 2 (10- 30% of cells or weak staining for Sox9) and grade 3 (>30% of cells or strong staining for Sox9).



**Figure 2: Expression of cilia and SOX9**

(A) Cilia, and Sox9 by immunohistochemical staining of a representative biopsy pair before and after 4 weeks treatment. (B) 3 x 100 HPF representative areas per sample were counted in BCC biopsies from patients before and after 4 week treatment with Hh inhibitors (n=4). \*,  $p < 0.05$

**Figure 3: CD4, CD8, HLA-DR-class II, and MHC class I expression.**

MHC class I expression on tumor cells was quantified by investigation of 4 x 40 HPF of a representative biopsy pair and evaluated as grade 1 (< 10% of cells), grade 2 (10- 30% of cells) and grade 3 (>30% of cells). Quantification of CD4, CD8, HLA-DR-class II<sup>+</sup> cells in intratumoral and peritumoral regions was done by counting cells in high-power fields (HPF) of x40 magnification. For each section, 4 x 40 HPF representative areas per sample were counted from patients before and after 4 week treatment with Hh inhibitors. \*,  $p < 0.05$

**Figure 4: Immunohistochemical stainings of CD68, and Foxp3.**

(A, B) For CD68 and Foxp3 staining, 4 x 40 HPF of a representative biopsy pair are shown and 5 pairs were counted in BCC biopsies from patients before and after 4 week treatment with Hh inhibitors (n=5). \*,  $p < 0.05$  (C) The ratio CD8<sup>+</sup>/Foxp3<sup>+</sup> was increased only in the intratumoral and but not in peritumoral areas.

**Figure 5: Changes in cytokine profile**

PCR array of paired biopsies (n=3) before and after 4 weeks of treatment with Hh inhibitors showed an increase of the expression levels of different chemokines and cytokines: CCL18, CCL21, CXCL 9, VEGFA and TNFSF11 (RANKL), and consistent decrease during treatment of the expression levels of TNFSF11 (RANKL) receptor TNFRSF11B. \*,  $p < 0.05$



A



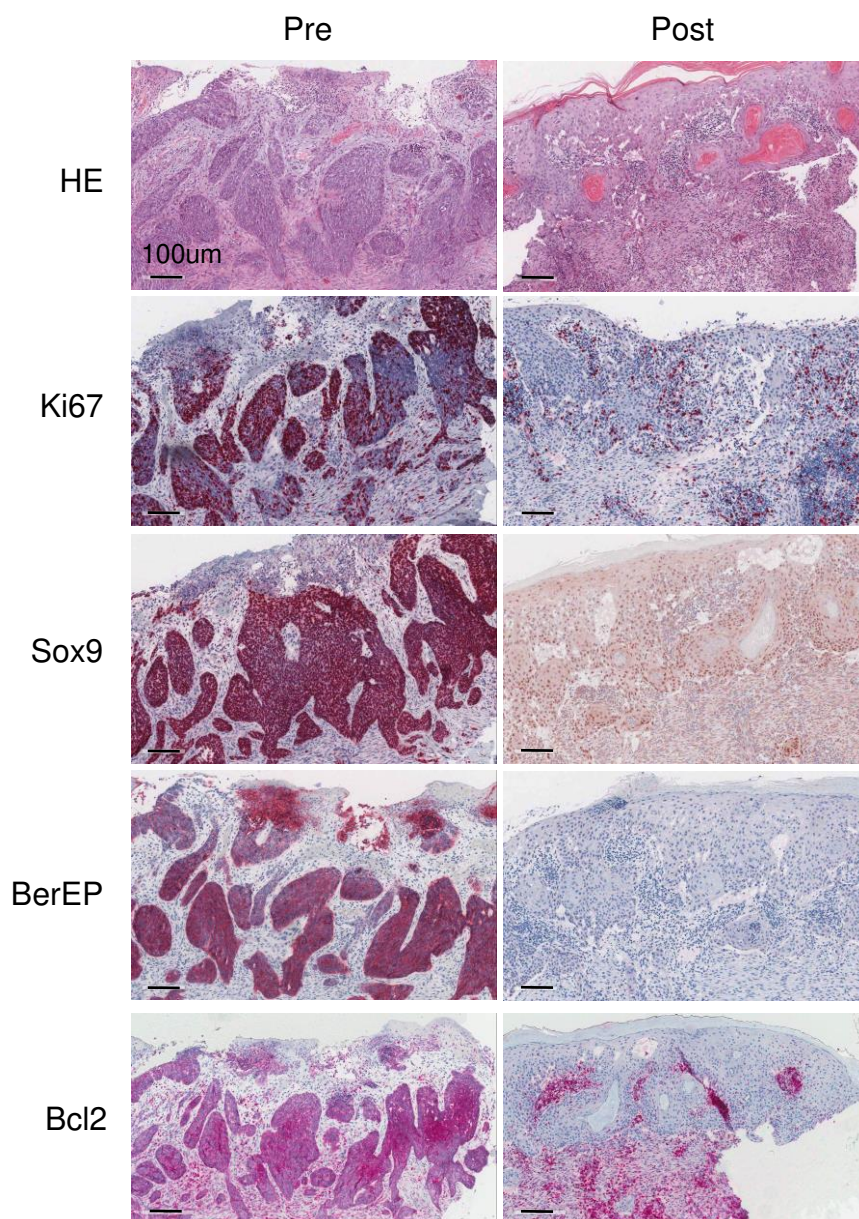

B

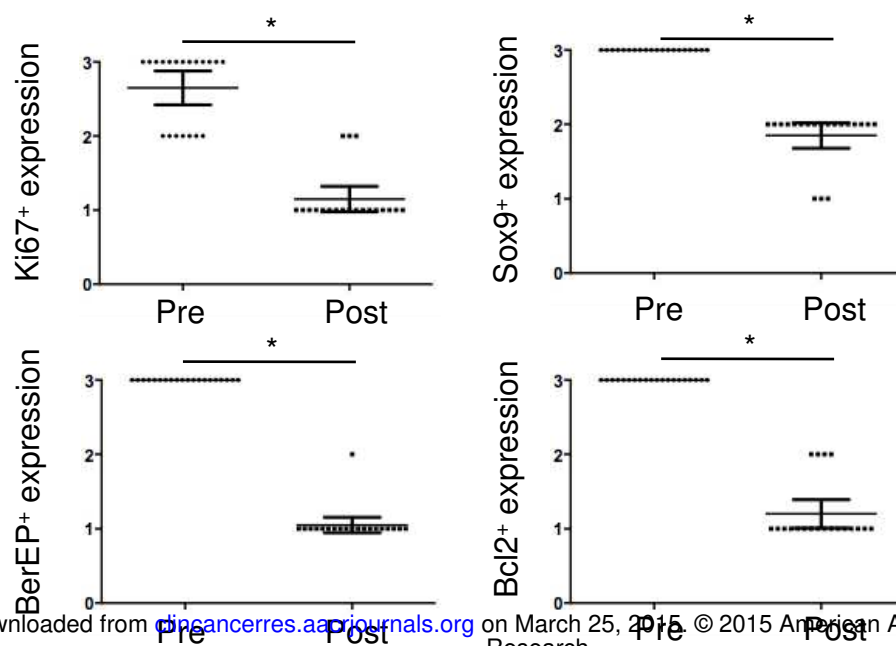

Figure 2

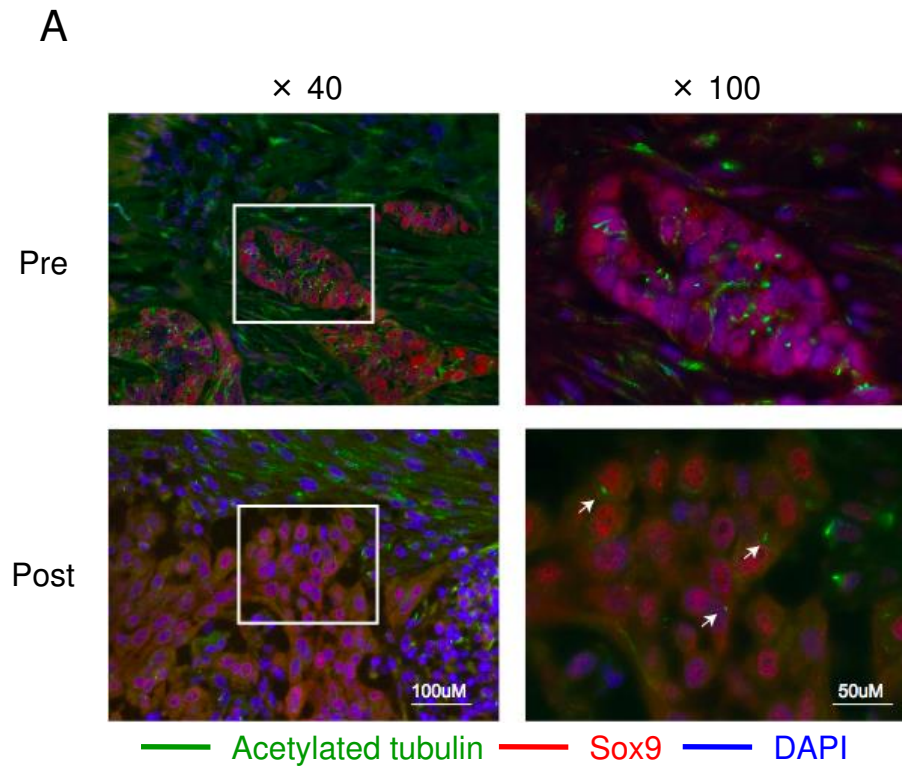

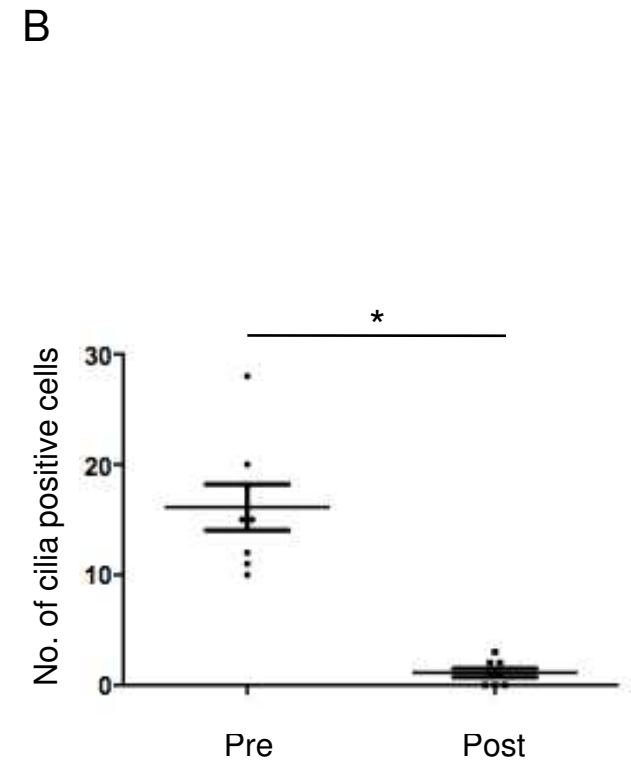

Figure 3

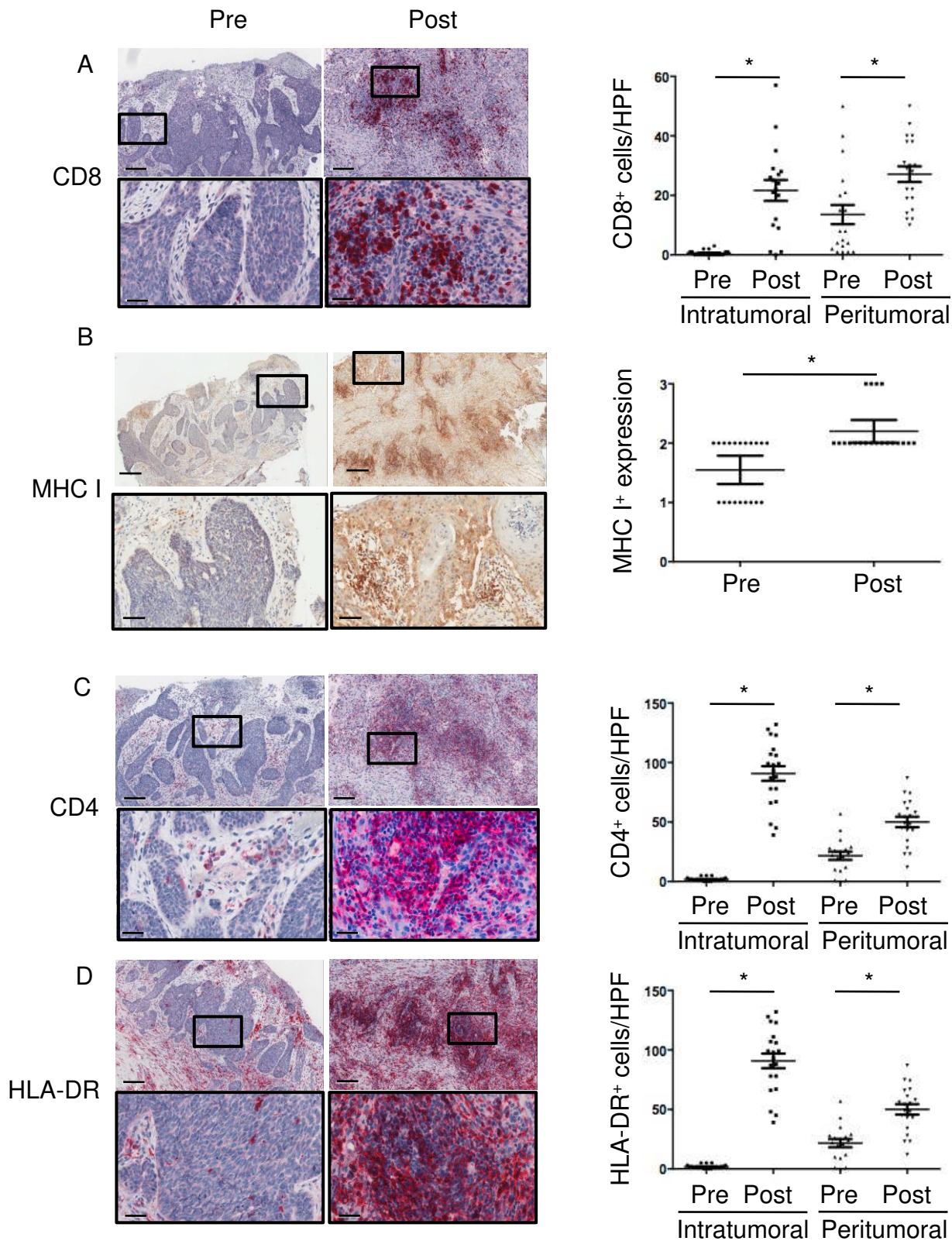

Figure 4

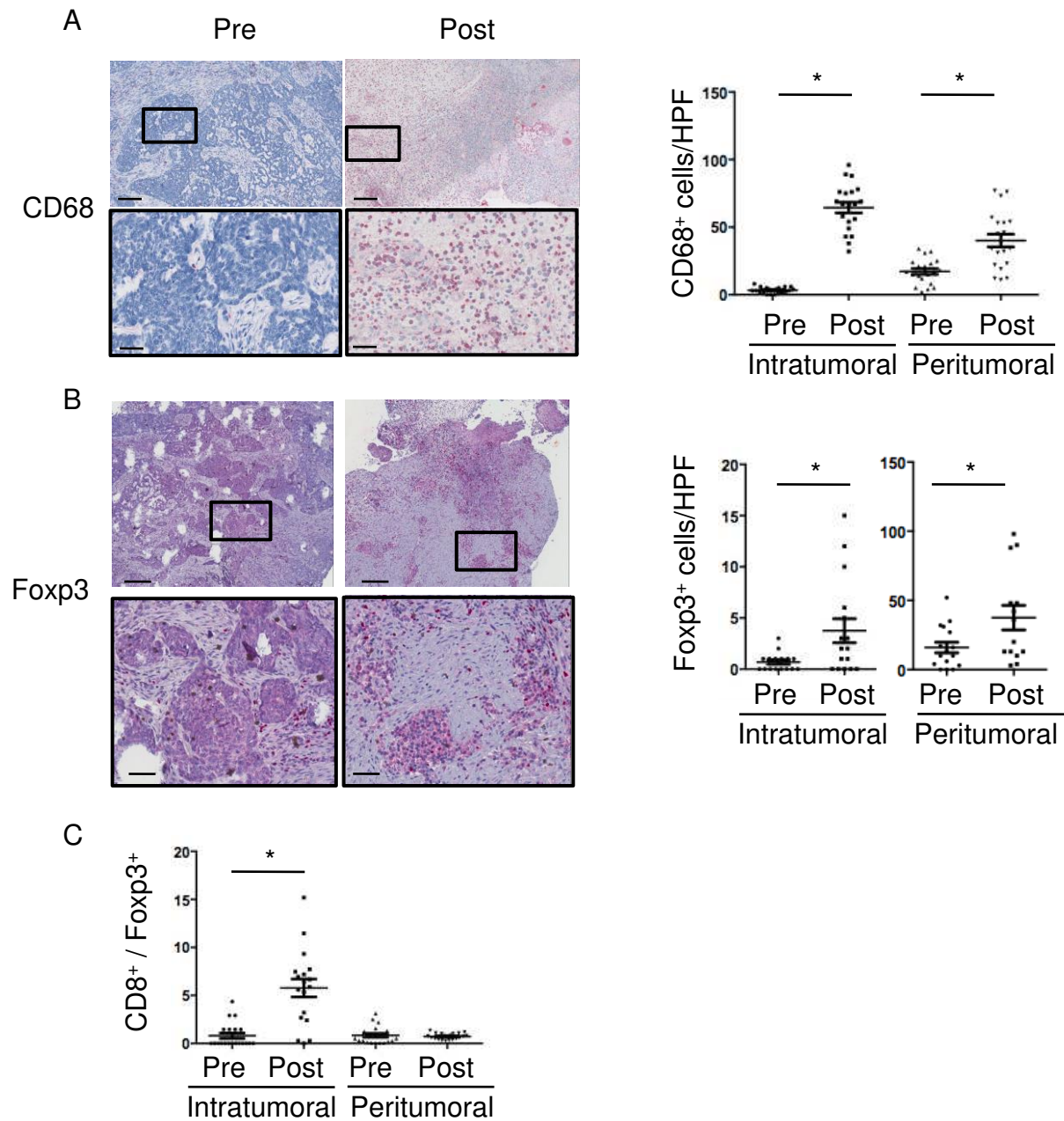

Figure 5



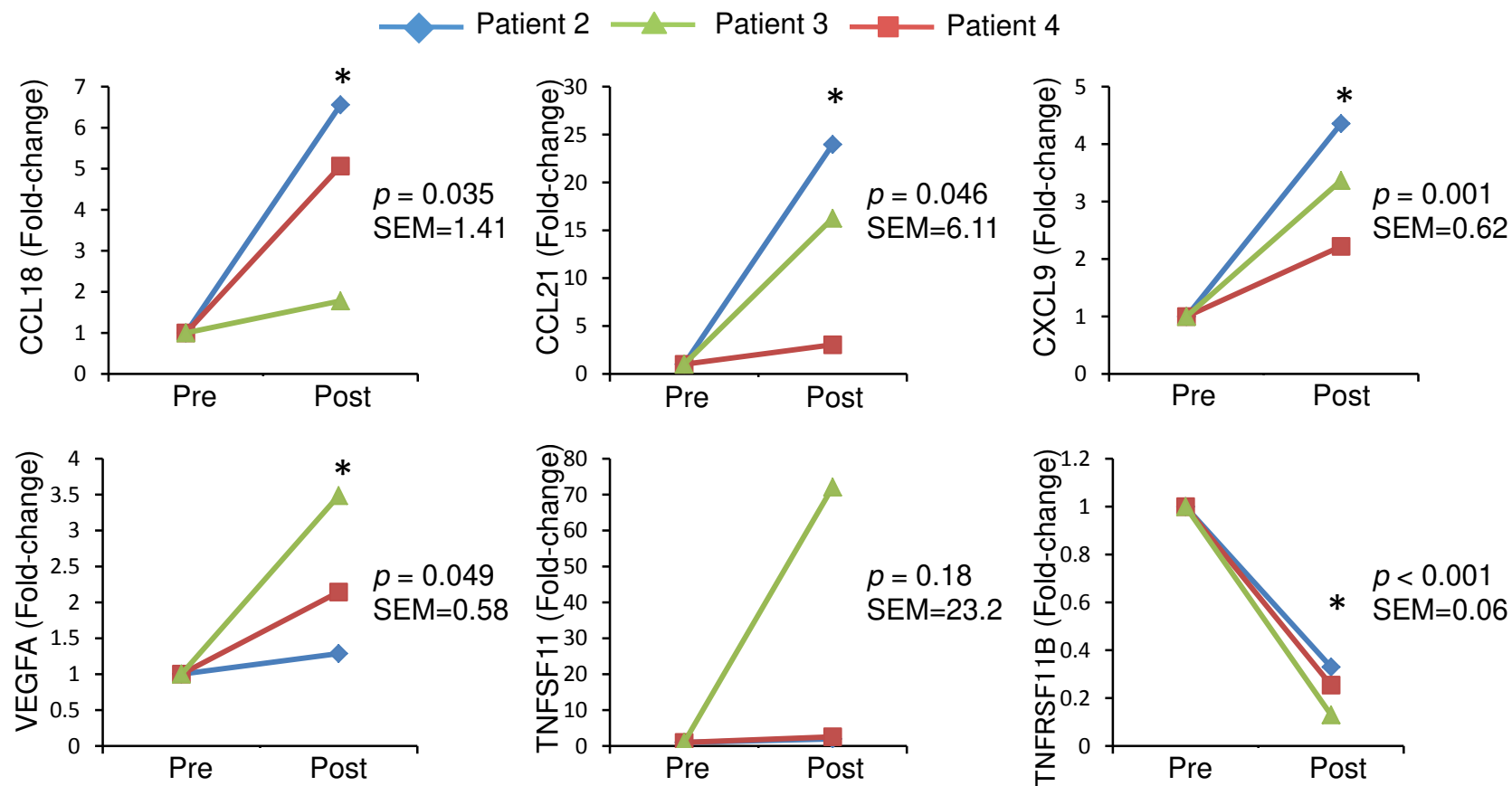

# Clinical Cancer Research

## Hedgehog pathway inhibitors promote adaptive immune responses in Basal Cell Carcinoma

Atsushi Otsuka, Jil Dreier, Phil F Cheng, et al.

*Clin Cancer Res* Published OnlineFirst January 15, 2015.

<b>Updated version</b>	Access the most recent version of this article at: doi: <a href="https://doi.org/10.1158/1078-0432.CCR-14-2110">10.1158/1078-0432.CCR-14-2110</a>
<b>Supplementary Material</b>	Access the most recent supplemental material at: <a href="http://clincancerres.aacrjournals.org/content/suppl/2015/01/16/1078-0432.CCR-14-2110.DC1.html">http://clincancerres.aacrjournals.org/content/suppl/2015/01/16/1078-0432.CCR-14-2110.DC1.html</a>
<b>Author Manuscript</b>	Author manuscripts have been peer reviewed and accepted for publication but have not yet been edited.

<b>E-mail alerts</b>	<a href="#">Sign up to receive free email-alerts</a> related to this article or journal.
<b>Reprints and Subscriptions</b>	To order reprints of this article or to subscribe to the journal, contact the AACR Publications Department at <a href="mailto:pubs@aacr.org">pubs@aacr.org</a> .
<b>Permissions</b>	To request permission to re-use all or part of this article, contact the AACR Publications Department at <a href="mailto:permissions@aacr.org">permissions@aacr.org</a> .