



**University of  
Zurich<sup>UZH</sup>**

**Zurich Open Repository and  
Archive**

University of Zurich  
University Library  
Strickhofstrasse 39  
CH-8057 Zurich  
[www.zora.uzh.ch](http://www.zora.uzh.ch)

---

Year: 2015

---

## **The Lemierre syndrome - a neuroophthalmological approach**

Vadasz, Vinzenz A C ; Gerth-Kahlert, Christina

**Abstract:** Case report of a twenty-two year old woman with double vision after tonsillitis, caused through multiples thrombosis by an infection with fusobacterium necrophorum known as the Lemierre-Syndrome. Fig. 1: Ocular motility at ICU (lying position) Fig. 2: white arrows show thrombosis of the right ophthalmic vein Fig. 3: white arrows show retropharyngeal mass Fig. 4: White arrows show thrombosis of the inner jugular veins Fig. 5: Brain-MRA shows fusiform aneurysm of the right internal carotic artery in the cavernous segment Fig. 6: Demonstrates palsy of the left abducens nerve Fig. 7: Demonstrates normal eye position and movement Fig. 8: Prof. Lemierre

Posted at the Zurich Open Repository and Archive, University of Zurich  
ZORA URL: <https://doi.org/10.5167/uzh-112843>  
Scientific Publication in Electronic Form  
Published Version

Originally published at:

Vadasz, Vinzenz A C; Gerth-Kahlert, Christina (2015). The Lemierre syndrome - a neuroophthalmological approach. Utah: Spencer S. Eccles Health Sciences Library, University of Utah.

# **The Lemierre Syndrome**

## **A Neuroophthalmological Approach**

Vinzenz A. C. Vadasz, Christina Gerth-Kahlert

# Case Report

- Twenty-two year old female patient
- Diagnosed with acute tonsillitis 6 days ago
- Symptoms: diplopia, photophobia
- Signs:
  - full visual acuity
  - OU: VI nerve palsy
  - OD: partial III nerve palsy
  - OD exophthalmus 2.5mm
  - incomplete trismus
  - discrete signs of meningism
  - fever

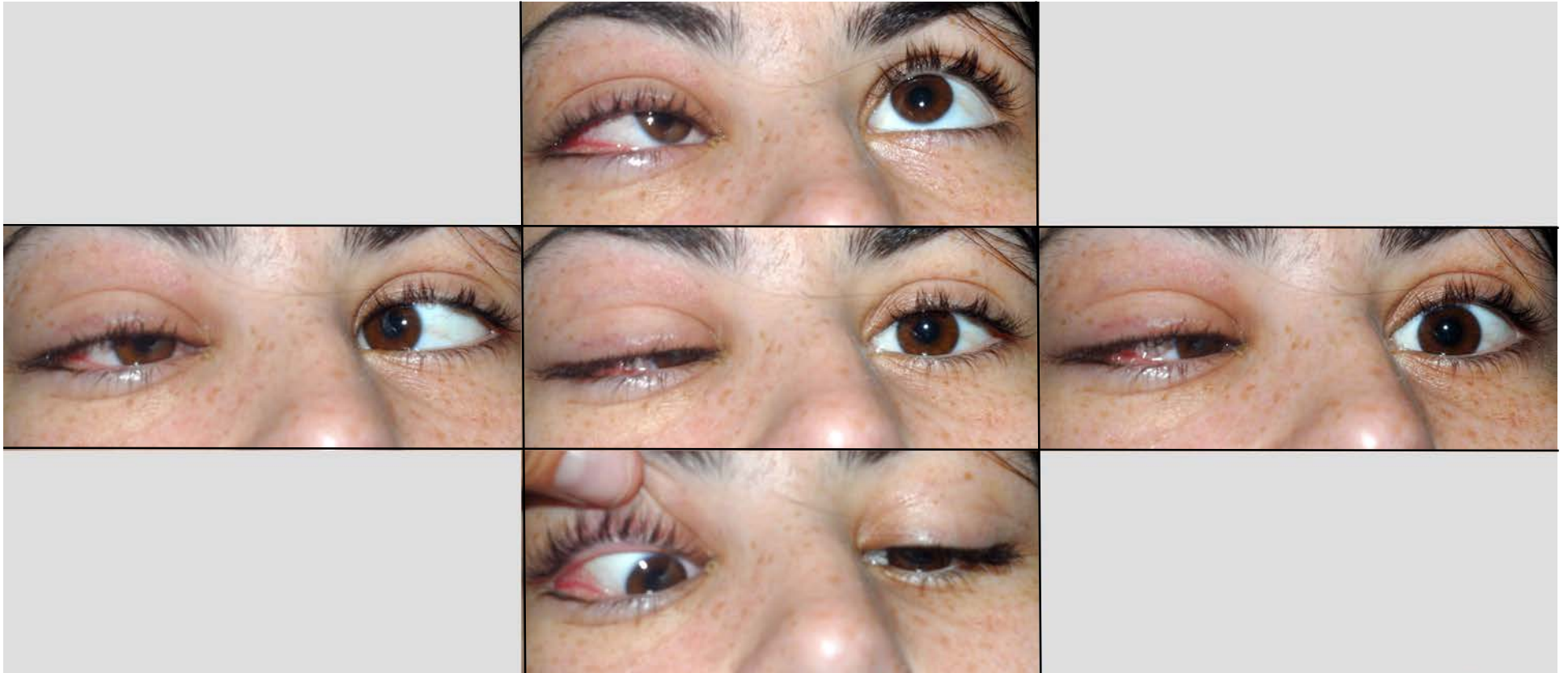

Fig. 1: Ocular motility at ICU (lying position)

Head MRI (flair) 3 days after symptom onset

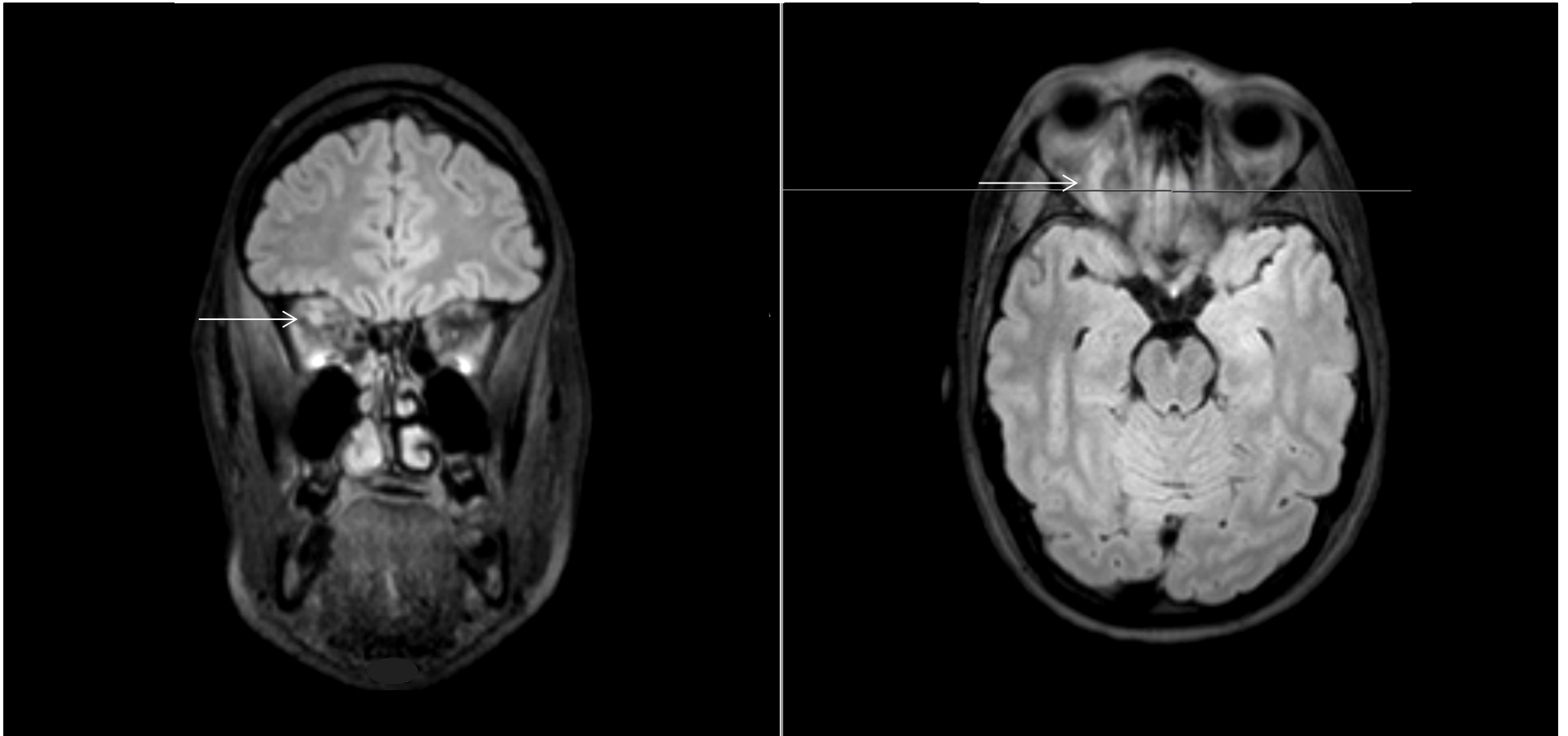

Coronal plane

Transverse plane

Fig. 2: white arrows show thrombosis of the right ophthalmic vein

Head MRI (flair) 3 days after symptom onset

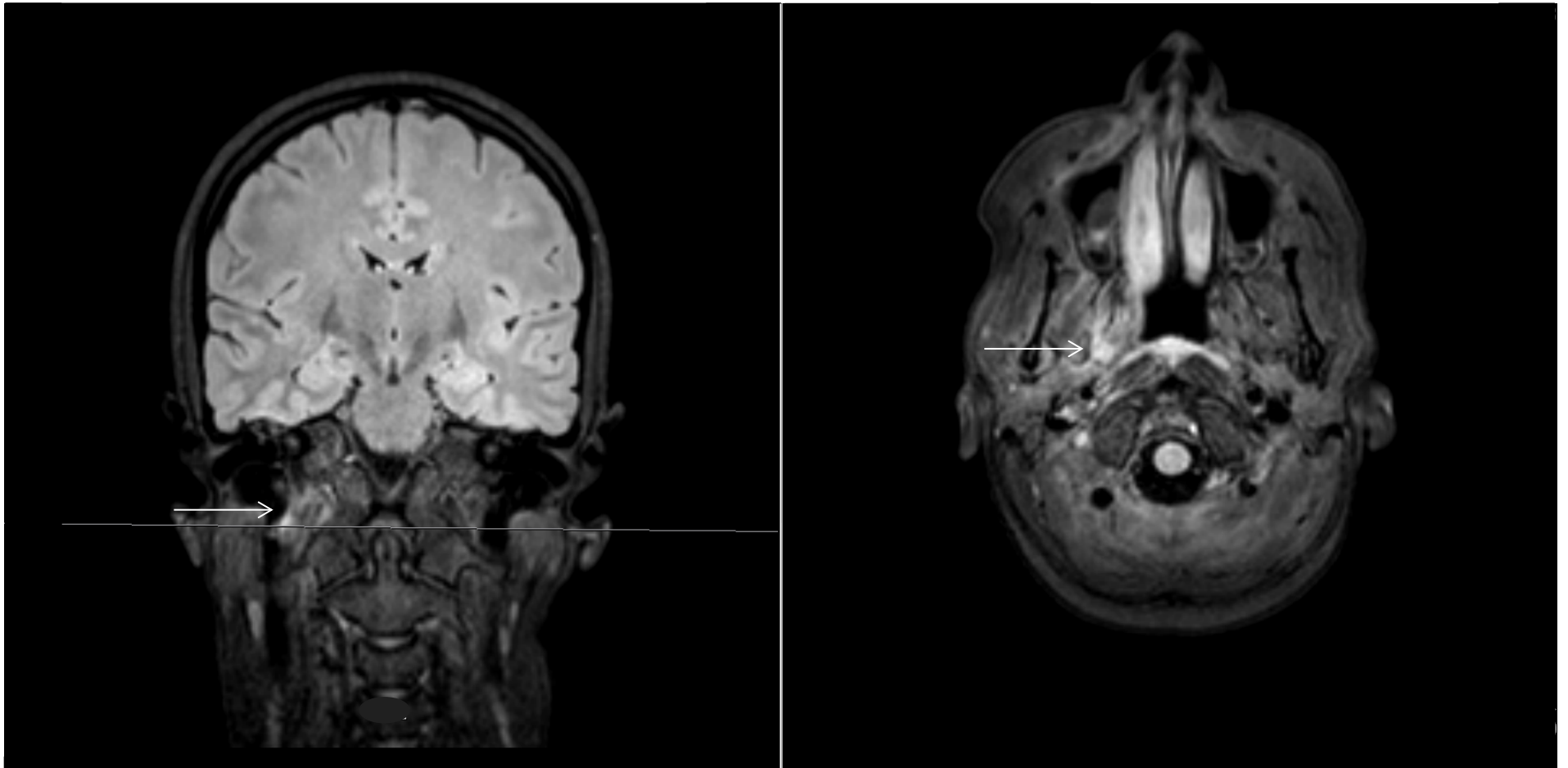

Coronal plane

Transverse plane

Fig. 3: white arrows show retropharyngeal mass

Head MRI (flair) 10 days after symptom onset



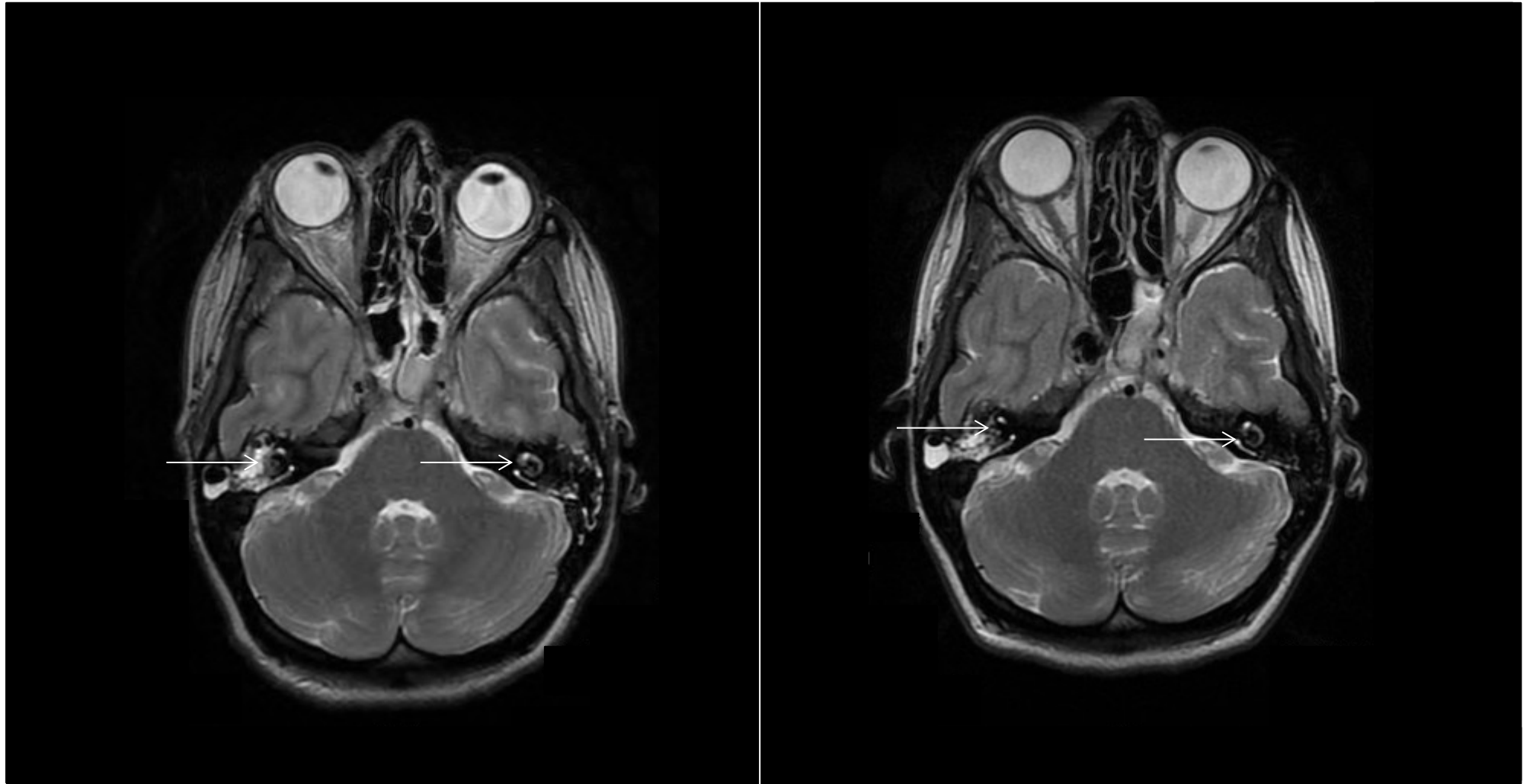

Transverse plane

Fig. 4: White arrows show thrombosis of the inner jugular veins

Head MRA 14 days after symptom onset



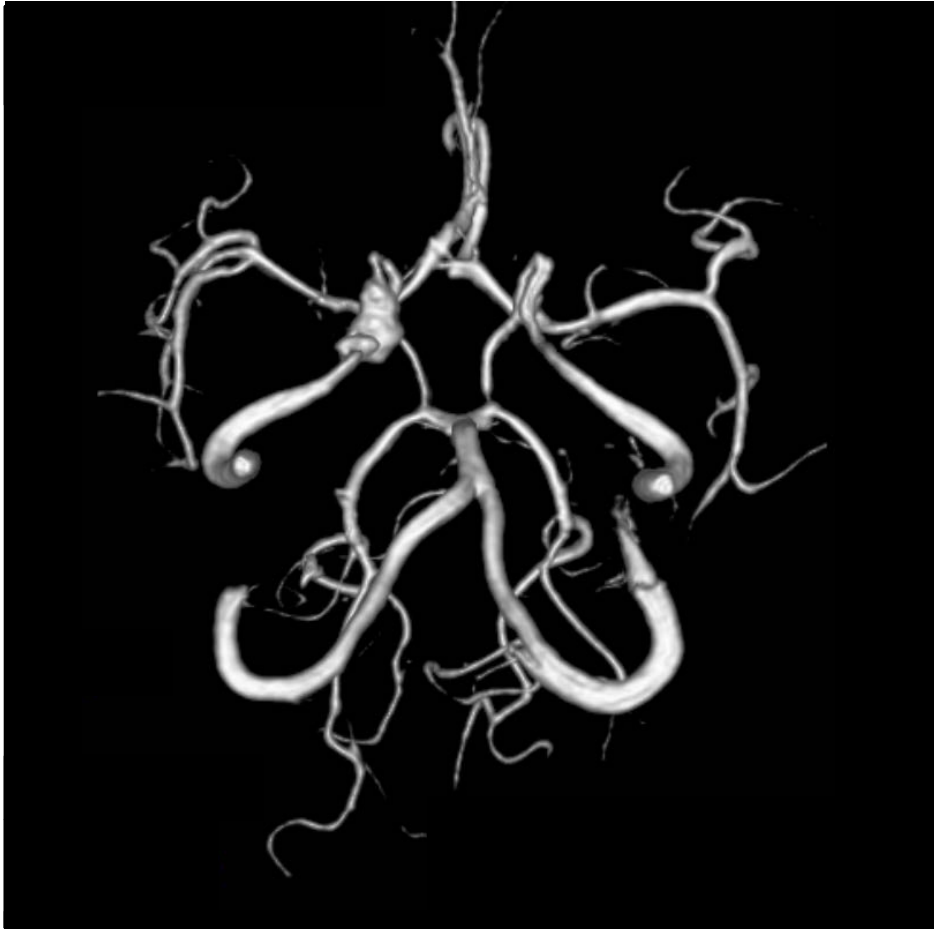

Bottom view

Fig. 5: Brain-MRA shows fusiform aneurysm of the right internal carotid artery in the cavernous segment



# Diagnostics

Laboratory:

Leucocytosis: 16.000/ $\mu$ l (15.000/ $\mu$ l neutrophils, 45% left shift)

C-reactive protein (CRP): 271 g/l

Thrombocytopenia (21,000/ $\mu$ l)

International normalized ratio (INR): 1.27

Blood cultures:

*Fusobacterium necrophorum* was found in blood cultures

# Diagnoses

## Lemierre Syndrome with:

### 1. **Septic thrombosis:**

- Bilateral cavernous sinus
- Right superior ophthalmic vein
- Bilateral sphenoparietal sinus
- Bilateral internal jugular vein
- Right subclavian vein with thrombus
- Right retromandibular vein and basis of the skull

### 2. Bilateral **septic pulmonary embolism**

### 3. **Brain abscess**, right temporo-basal area

### 4. **Basal meningitis**

### 5. Vascular change of the left carotic artery

fusiform aneurysm of the right internal carotic artery in the cavernous segment

### 6. **Sphenoidal sinusitis**

- transnasal left sphenoidectomy

Hospital course

5 months after symptom onset

Fig. 6: Demonstrates palsy of the left abducens nerve



26 months after symptom onset, 12 months after strabismus surgery

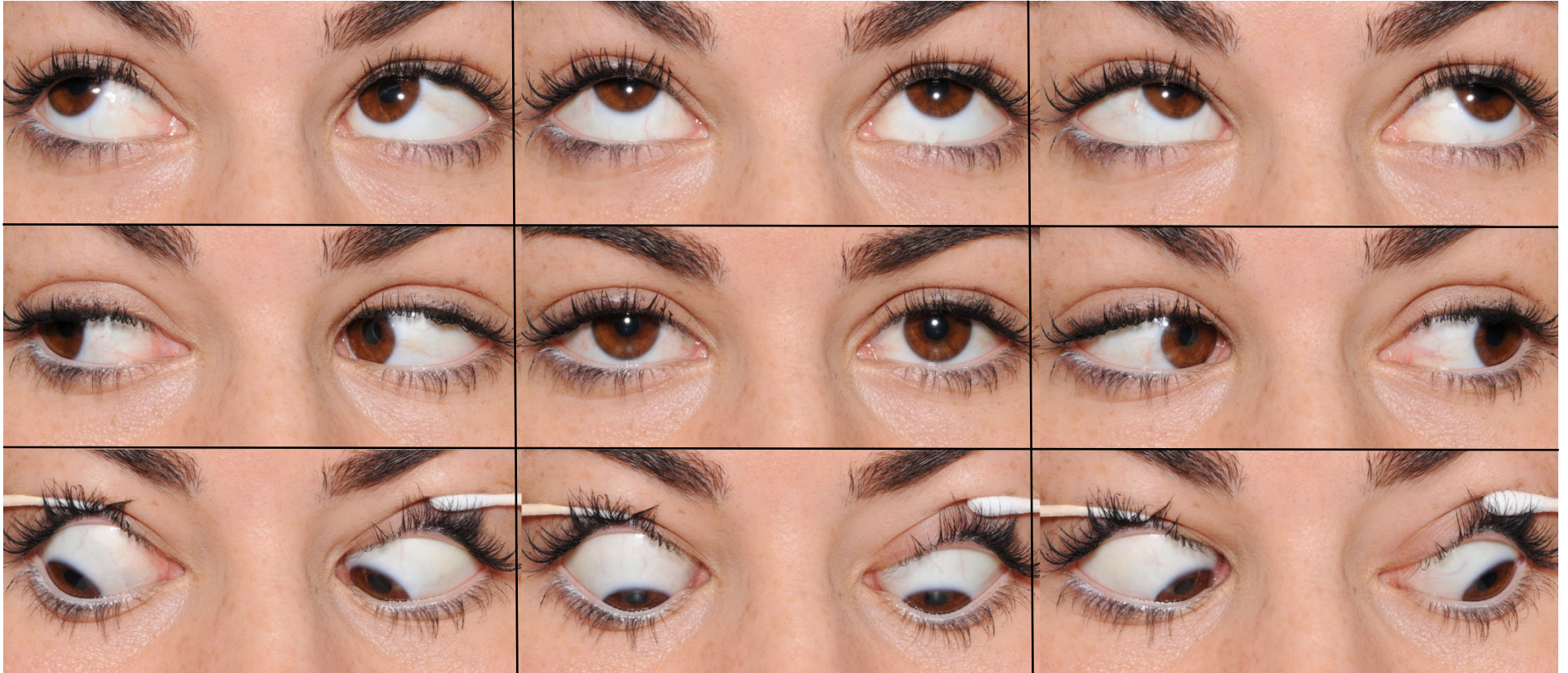

Fig. 7: Demonstrates normal eye position and movement

# Lemierre Syndrome: Background

# Lemierre Syndrome

(Postanginal septicemia)

- Acute oropharyngeal infection with secondary septic thrombophlebitis of the internal jugular vein (IJV) and frequent metastatic infections. <sup>1</sup>
- The common etiologic agent is *Fusobacterium necrophorum*<sup>1</sup>



MONSIEUR  
LE PROFESSEUR

Fig. 8: Prof. Lemierre<sup>2</sup>

## References:

- 1) Medicine (Baltimore). 2002 Nov;81(6):458-65. **The evolution of Lemierre syndrome: report of 2 cases and review of the literature.** Chirinos JA
- 2) Foto: <http://ihm.nlm.nih.gov/images/B17177>

# Fusobacterium necrophorum

- Normal flora of the oral cavity, the female genital tract and the gastrointestinal tract<sup>1</sup>
- Strictly anaerobe, non-motile, non-spore-forming, Gram-negative rod<sup>1</sup>
- Was found in 61-100% of the cases (blood)<sup>2</sup>
- Ability to cause severe disease as a primary pathogenic agent<sup>1</sup>

## References:

- 1) Medicine (Baltimore). 2002 Nov;81(6):458-65. **The evolution of Lemierre syndrome: report of 2 cases and review of the literature.** Chirinos JA
- 2) Postgrad Med J 2004 Jun;80(944):328-34. **Lemierre's syndrome: more than a historical curiosa.** Riordan T



# Pathogenesis

- Primary infection
  - Palatine tonsils/peritonsillar tissue (87.1%) with sore throat
  - Fever (82.5%), not necessarily at the time of initial presentation
  - < 1 week between onset of oropharyngeal infection and second stage

## **Reference:**

Medicine (Baltimore). 2002 Nov;81(6):458-65. **The evolution of Lemierre syndrome: report of 2 cases and review of the literature.** Chirinos JA

# Pathogenesis

- Metastatic complications
  - Bacteremia with hematogenous spread
  - most commonly to the lungs (79.8%) and joints (16.5%)
  - Chest X-ray with pleural effusion (43.1%)
  - Normal chest X-ray (19.2%)

## Reference:

Medicine (Baltimore). 2002 Nov;81(6):458-65. **The evolution of Lemierre syndrome: report of 2 cases and review of the literature.** Chirinos JA

# Pathogenesis

- Second stage
  - Infection spreads from peritonsillar tissue to the adjacent lateral pharyngeal space via lymphatic vessels
  - Thrombophlebitis of the IJV, severe sepsis with metastatic infections
  - Swollen and/or tender neck complaints (52.2%)
  - No significant neck findings (47.7%)
  - Horner syndrome (sympathetic trunk involvement), carotid artery rupture

## Reference:

Medicine (Baltimore). 2002 Nov;81(6):458-65. **The evolution of Lemierre syndrome: report of 2 cases and review of the literature.** Chirinos JA

# Reported neuroophthalmic complications

- Cranial nerves III<sup>1</sup>, IV<sup>2</sup>, VI<sup>3</sup>, IX – XII<sup>3</sup>
- Horner syndrome<sup>3</sup>
- Chemosis<sup>4</sup>, ptosis<sup>4</sup>, septic orbital vein thrombosis<sup>4,5,6</sup>, proptosis<sup>5</sup>, orbital cellulitis<sup>6</sup>
- Endophthalmitis<sup>7</sup>

## References:

- 1) Nervenarzt. 2003 Dec;74(12):1118-21. **[Bacterial meningitis as a complication of Fusobacterium necroforum infection in adults]**. Spitzer C
- 2) J AAPOS. 2009 Feb;13(1):107-8. doi: 10.1016/j.jaapos.2008.08.004. Epub 2008 Oct 18. **Lemierre's syndrome with fourth nerve palsy**. Lee S
- 3) Laryngoscope. 2007 Sep;117(9):1605-10. **Lemierre syndrome: two cases and a review**. Syed MI
- 4) Neurology. 2013 Sep 24;81(13):1179-80. **Lemierre syndrome: more than "the forgotten disease"**. Morelli N
- 5) Ophthal Plast Reconstr Surg. 2011 May-Jun;27(3):e67-8. **Orbital dissemination of Lemierre syndrome from gram-positive septic emboli**. Kahn JB
- 6) Auris Nasus Larynx. 2013 Oct;40(5):493-6. **Blindness caused by septic superior ophthalmic vein thrombosis in a Lemierre Syndrome variant**. Akiyama K
- 7) Eye (Lond). 2004 Aug;18(8):860-2. **Endogenous endophthalmitis secondary to Lemierre's syndrome**. Ahad MA

# Clues to Diagnosis

- Recurrence of severe pyrexial attacks several days after onset of a sore throat (tonsillary abscess) with initial rigor, or - more distinctly - the occurrence of pulmonary infarctions and arthritic manifestations.
- The first clue from blood cultures: *Fusobacterium necrophorum* (69.7%)

## **Reference:**

Medicine (Baltimore). 2002 Nov;81(6):458-65. **The evolution of Lemierre syndrome: report of 2 cases and review of the literature.** Chirinos JA

# Management

- Blood cultures
- CT as primary diagnostic method
- Ultrasound for follow-up
- MRI for infections arising from the mastoid (intracerebral vein thrombosis)
- Metronidazole or Clindamycin for 3-6 weeks
- Surgical ligation or excision of the IJV in patients with uncontrolled sepsis and ongoing septic emboli

## **Reference:**

Medicine (Baltimore). 2002 Nov;81(6):458-65. **The evolution of Lemierre syndrome: report of 2 cases and review of the literature.** Chirinos JA