



**University of
Zurich**^{UZH}

**Zurich Open Repository and
Archive**

University of Zurich
University Library
Strickhofstrasse 39
CH-8057 Zurich
www.zora.uzh.ch

Year: 2016

Visualization of parathyroid hyperplasia using 18F-fluorocholine PET/MR in a patient with secondary hyperparathyroidism

Huellner, Martin W ; Aberle, Susanne ; Sah, Bert-Ram ; Veit-Haibach, Patrick ; Bonani, Marco ; Schmid, Christoph ; Steinert, Hans

Abstract: Several imaging modalities exist for the detection of parathyroid adenomas in patients with primary hyperparathyroidism. Unlike solitary parathyroid adenoma, parathyroid hyperplasia in patients with secondary hyperparathyroidism hitherto is difficult to assess with any imaging modality. Our case of a young patient with chronic kidney failure illustrates that F-fluorocholine PET/MR might be an imaging tool suitable for the diagnosis and presurgical assessment of parathyroid hyperplasia.

DOI: <https://doi.org/10.1097/RLU.0000000000001053>

Posted at the Zurich Open Repository and Archive, University of Zurich

ZORA URL: <https://doi.org/10.5167/uzh-114387>

Journal Article

Published Version

Originally published at:

Huellner, Martin W; Aberle, Susanne; Sah, Bert-Ram; Veit-Haibach, Patrick; Bonani, Marco; Schmid, Christoph; Steinert, Hans (2016). Visualization of parathyroid hyperplasia using 18F-fluorocholine PET/MR in a patient with secondary hyperparathyroidism. *Clinical Nuclear Medicine*, 41(3):e159-e161. DOI: <https://doi.org/10.1097/RLU.0000000000001053>

Visualization of Parathyroid Hyperplasia Using ^{18}F -Fluorocholine PET/MR in a Patient With Secondary Hyperparathyroidism

Martin W. Huellner, MD,*† Susanne Aberle, MD,* Bert-Ram Sah, MD,* Patrick Veit-Haibach, MD,*‡ Marco Bonani, MD,§ Christoph Schmid, MD,|| and Hans Steinert, MD*

Abstract: Several imaging modalities exist for the detection of parathyroid adenomas in patients with primary hyperparathyroidism. Unlike solitary parathyroid adenoma, parathyroid hyperplasia in patients with secondary hyperparathyroidism hitherto is difficult to assess with any imaging modality. Our case of a young patient with chronic kidney failure illustrates that ^{18}F -fluorocholine PET/MR might be an imaging tool suitable for the diagnosis and presurgical assessment of parathyroid hyperplasia.

Key Words: ^{18}F -choline, hyperparathyroidism, parathyroid hormone, PET/MR

(*Clin Nucl Med* 2015;00: 00–00)

Received for publication June 19, 2015; revision accepted September 11, 2015. From the Divisions of *Nuclear Medicine, †Neuroradiology, and ‡Diagnostic Radiology, Department of Medical Radiology, and Divisions of §Nephrology and ||Endocrinology and Diabetology, Department of Internal Medicine, University Hospital Zurich, Zurich, Switzerland.

Conflicts of interest and sources of funding: none declared.

Correspondence to: Martin W. Huellner, MD, Divisions of Nuclear Medicine and Neuroradiology, Department of Medical Radiology, University Hospital Zurich, Rämistrasse 100, CH-8091 Zurich, Switzerland. E-mail: martin.huellner@usz.ch.

Copyright © 2015 Wolters Kluwer Health, Inc. All rights reserved.

ISSN: 0363-9762/15/0000-0000

DOI: 10.1097/RLU.0000000000001053

REFERENCES

- Hindié E, Ugur O, Fuster D, et al. 2009 EANM parathyroid guidelines. *Eur J Nucl Med Mol Imaging*. 2009;36:1201–1216.
- Koljević Marković A, Janković MM, Marković I, et al. Parathyroid dual tracer subtraction scintigraphy: small regions method for quantitative assessment of parathyroid adenoma uptake. *Ann Nucl Med*. 2014;28:736–745.
- Borley NR, Collins RE, O'Doherty M, et al. Technetium-99m sestamibi parathyroid localization is accurate enough for scan-directed unilateral neck exploration. *Br J Surg*. 1996;83:989–991.
- Hindié E, Mellié D, Jeanguillaume C, et al. Unilateral surgery for primary hyperparathyroidism on the basis of technetium Tc 99m sestamibi and iodine 123 subtraction scanning. *Arch Surg*. 2000;135:1461–1468.
- Johnston LB, Carroll MJ, Britton KE, et al. The accuracy of parathyroid gland localization in primary hyperparathyroidism using sestamibi radionuclide imaging. *J Clin Endocrinol Metab*. 1996;81:346–352.
- Rubello D, Pelizzo MR, Casara D. Nuclear medicine and minimally invasive surgery of parathyroid adenomas: a fair marriage. *Eur J Nucl Med Mol Imaging*. 2003;30:182–189.
- Wachtel H, Bartlett EK, Kelz RR, et al. Primary hyperparathyroidism with negative imaging: a significant clinical problem. *Ann Surg*. 2014;260:474–480; discussion 480–472.
- Hoang JK, Sung WK, Bahl M, et al. How to perform parathyroid 4D CT: tips and traps for technique and interpretation. *Radiology*. 2014;270:15–24.
- Bahl M, Muzaffar M, Vij G, et al. Prevalence of the polar vessel sign in parathyroid adenomas on the arterial phase of 4D CT. *AJNR Am J Neuroradiol*. 2014;35:578–581.
- Orevi M, Freedman N, Mishani E, et al. Localization of parathyroid adenoma by ^{11}C -choline PET/CT: preliminary results. *Clin Nucl Med*. 2014;39:1033–1038.
- Cazaentre T, Clivaz F, Triponez F. False-positive result in ^{18}F -fluorocholine PET/CT due to incidental and ectopic parathyroid hyperplasia. *Clin Nucl Med*. 2014;39:e328–e330.
- van Raalte DH, Vlot MC, Zwijnenburg A, et al. F18-choline PET/CT: a novel tool to localize parathyroid adenoma? *Clin Endocrinol (Oxf)*. 2015;82:910–912.
- Lezaic L, Rep S, Sever MJ, et al. ^{18}F -Fluorocholine PET/CT for localization of hyperfunctioning parathyroid tissue in primary hyperparathyroidism: a pilot study. *Eur J Nucl Med Mol Imaging*. 2014;41:2083–2089.
- Mapelli P, Busnardo E, Magnani P, et al. Incidental finding of parathyroid adenoma with ^{11}C -choline PET/CT. *Clin Nucl Med*. 2012;37:593–595.
- Hodolic M, Huchet V, Balogova S, et al. Incidental uptake of (18)F-fluorocholine (FCH) in the head or in the neck of patients with prostate cancer. *Radiol Oncol*. 2014;48:228–234.
- Rubello D, Fanti S, Nanni C, et al. ^{11}C -methionine PET/CT in $^{99\text{m}}\text{Tc}$ -sestamibi-negative hyperparathyroidism in patients with renal failure on chronic haemodialysis. *Eur J Nucl Med Mol Imaging*. 2006;33:453–459.
- Grassetto G, Abass A, Domenico R. PET and parathyroid. *PET Clin*. 2007;2:385–393.
- Michaud L, Burgess A, Huchet V, et al. Is ^{18}F -fluorocholine-positron emission tomography/computerized tomography a new imaging tool for detecting hyperfunctioning parathyroid glands in primary or secondary hyperparathyroidism? *J Clin Endocrinol Metab*. 2014;99:4531–4536.

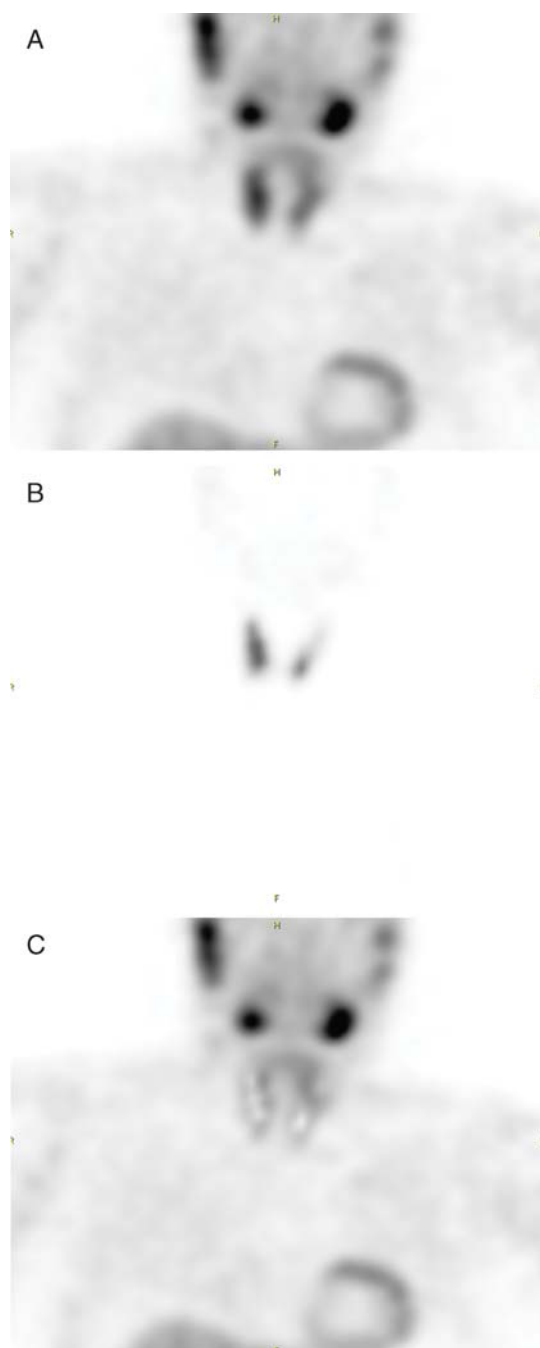

FIGURE 1. Conventional dual-isotope scintigraphy of the neck in a 35-year-old man with chronic kidney failure and clinical suspicion of autonomous parathyroid hormone (PTH) secretion. During the last 7 months, the patient's serum PTH concentration was increasing from 830 to 1130 ng/L (reference range, 15–65 ng/L), whereas the serum calcium concentration was normal. Coronal ^{99m}Tc-tetrofosmin image (A), ¹²³I image (B), and subtraction image (C) reveal no suspicious lesion in the neck or upper mediastinum. Ultrasonography (not shown) was negative as well.



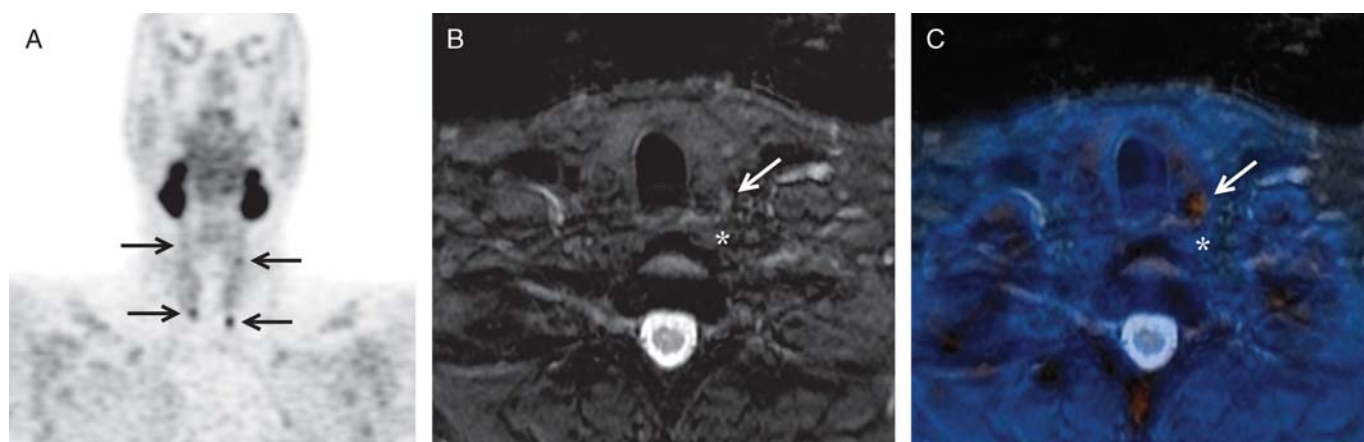

FIGURE 2. ^{18}F -fluorocholine PET/MR imaging of the neck acquired 3 weeks later. Coronal ^{18}F -fluorocholine PET image (A) shows 4 small active lesions (arrows), situated bilaterally at the upper and lower end of the thyroid gland. Inferior lesions are most prominent. Axial T2-weighted fat-suppressed MR image (B) and ^{18}F -fluorocholine PET/MR image (C) at the level of the left-sided inferior lesion reveal a small hyperintense nodule (arrow) between thyroid gland and longus colli muscle (asterisk). Along with the patient's clinical history, these imaging findings are consistent with parathyroid hyperplasia. Secondary hyperparathyroidism occurs in patients with chronic kidney failure or other causes of vitamin D deficiency such as malabsorption. The lack of bioactive calcitriol (1,25-dihydroxyvitamin D_3) causes hypocalcemia, which is corrected by an appropriate increase in PTH synthesis. Tertiary hyperparathyroidism develops if this endocrine relationship is uncoupled and PTH secretions increase despite normal or even elevated serum calcium. In both conditions, parathyroid hyperplasia represents the typical histopathologic correlate. Surgical therapy can be curative, and usually all parathyroid glands but the smallest one are resected. The current imaging standard in patients with hyperparathyroidism is dual-tracer subtraction scintigraphy using $^{99\text{m}}\text{Tc}$ -tetrofosmin and ^{123}I , together with ultrasonography.^{1,2} The sensitivity and specificity of these methods are high (approximately 90%) in patients with single parathyroid adenomas, but lower (30%–80%) if multiple gland pathology is present.^{3–6} Negative imaging findings in patients with hyperparathyroidism are a problem.⁷ Recently, dynamic contrast-enhanced CT imaging and choline PET/CT imaging have been advocated to identify parathyroid adenomas if conventional imaging was negative.^{8–13} Normally functioning parathyroid glands are not seen on choline PET images, but occasionally incidental parathyroid adenomas are found in patients undergoing prostate cancer staging with choline PET, and hitherto unnoticed primary hyperparathyroidism is revealed.^{11,14,15} Secondary hyperparathyroidism and tertiary hyperparathyroidism most often result in asymmetrical parathyroid gland hyperplasia and only subtle glandular enlargement, as seen in our case.^{1,16,17} The inferior parathyroid glands usually are more hyperplastic than the superior parathyroid glands. ^{18}F -fluorocholine PET/CT has been suggested as first-line imaging modality for the detection of hyperfunctioning parathyroid glands in patients with secondary hyperparathyroidism.^{11,18} We believe that ^{18}F -fluorocholine PET/MR might be even more suitable, owing to less radiation exposure and higher soft-tissue contrast of MR, allowing for a morphological correlation of PET findings. ^{18}F -fluorocholine PET/MR might also aid surgical planning, confirming not only the presence of parathyroid hyperplasia, but also mapping the location and size of hyperplastic parathyroid glands.