



**University of
Zurich**^{UZH}

**Zurich Open Repository and
Archive**

University of Zurich
University Library
Strickhofstrasse 39
CH-8057 Zurich
www.zora.uzh.ch

Year: 2015

Der perkutane Aortenklappenersatz - Aufbruch in eine neue Ära

Toggweiler, Stephan

Posted at the Zurich Open Repository and Archive, University of Zurich

ZORA URL: <https://doi.org/10.5167/uzh-123365>

Habilitation

Published Version

Originally published at:

Toggweiler, Stephan. Der perkutane Aortenklappenersatz - Aufbruch in eine neue Ära. 2015, University of Zurich, Faculty of Medicine.

Klinik für Kardiologie
UniversitätsSpital Zürich
Direktor: Prof. Dr. med. Thomas F. Lüscher

Transcatheter Aortic Valve Implantation

Kumulative Habilitationsschrift

zur Erlangung der Venia Legendi
der Universität Zürich

vorgelegt von
Stefan Toggweiler
aus Zürich

Mai 2013

Contents

1. Introduction.....	3
1.1. Aortic stenosis	3
1.2. A brief history of TAVI	4
1.3. Summary of previous research.....	7
1.4. Unsolved issues and open questions	9
2. Patient selection: TAVI in specific patient subgroups	11
2.1. TAVI in patients with concomitant mitral regurgitation	11
2.2. TAVI in women	14
3. Measurement of the aortic annulus and valve sizing	17
3.1. MDCT based annular measurements	18
4. Predictors and relevance of vascular complications	20
5. Long-term outcomes after transcatheter aortic valve replacement.....	22
6. Perspective	25
7. References	27
8. Acknowledgments	32
9. Appendix.....	34

1. Introduction

The introduction of this cumulative habilitation thesis will provide a background of the nature and prognosis of aortic valve stenosis. Treatment options of aortic stenosis will be discussed and the development of transcatheter aortic valve implantation (TAVI) will be reviewed. Furthermore, previous research is summarized and a list of open questions and areas of research are provided.

1.1. Aortic stenosis

Aortic stenosis occurs due to calcific degeneration of a tricuspid or bicuspid valve, or due to rheumatic heart disease. Calcific aortic stenosis is the most frequent cause of valvular heart disease in the Western world, and the leading indication for operative valve replacement. The prevalence of aortic stenosis increases with age and reaches almost 5% in patients ≥ 75 years (Figure 1)¹. Aortic stenosis is a mechanical problem that requires a mechanical solution. If treated with medical therapy only, patients experience a high rate of death^{2, 3}.

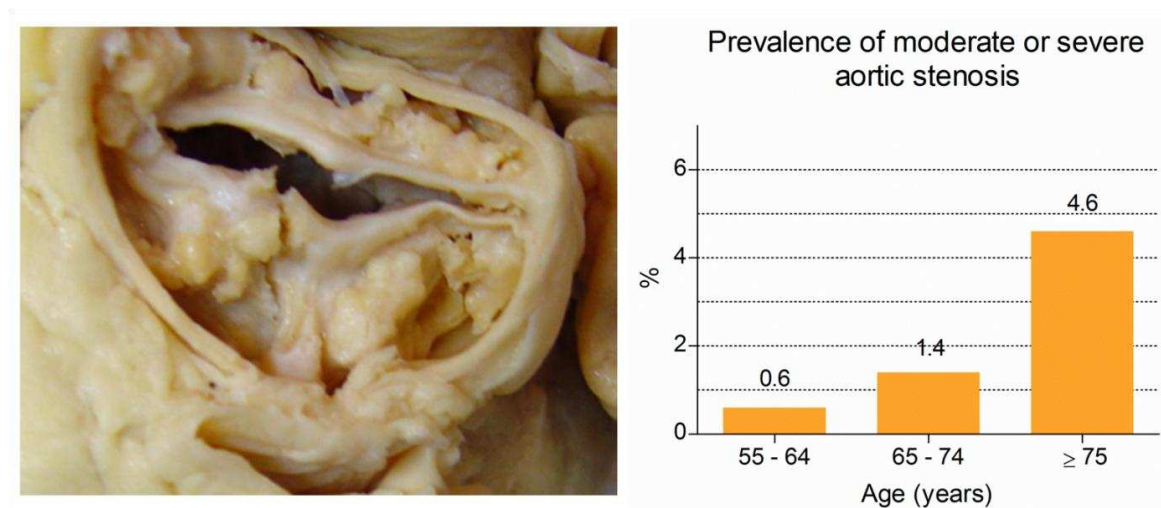

Figure 1. A severely calcified and stenotic aortic valve (left). The prevalence of moderate or severe aortic stenosis increases with age (right).

Surgical aortic valve replacement improves both symptoms and survival in patients with severe stenosis; but with advanced age, poor left ventricular function, or comorbidities, operative risk may be high or even prohibitive^{4, 5}. A survey of European hospitals in 2001

found that surgery was not offered in 10% of patients with severe aortic stenosis⁶. In addition, many elderly patients refuse to undergo open heart surgery. As a consequence, during the last decade, transcatheter aortic valve implantation (TAVI) has emerged as an alternative, less invasive treatment option in such patients^{7, 8}.

1.2. A brief history of TAVI

The search for less invasive treatment options for patients with valvular heart disease was pioneered by Hywel Davies in 1965. Davies developed a parachute-like valve to treat aortic regurgitation. The valve was placed in the descending aorta and offered little resistance to the systolic blood flow in antegrade direction, but passively opened during diastole to obstruct the retrograde diastolic flow⁹. However, such valves were never utilized in humans.

Figure 2. In 1965, Hywel Davies implanted a parachute-like valve in the descending aorta of a dog. The valve was intended to treat patients with aortic regurgitation but was never utilized in humans.

In 1985, Alain Cribier performed the first aortic balloon valvuloplasty, which was the first catheter-based intervention specifically designed to treat non-operable calcific aortic stenosis¹⁰. At that time, age > 75 years per se was often a contraindication to aortic valve replacement. After rapid adoption of balloon valvuloplasty and explosive growth worldwide, the lack of survival benefit and the high recurrence rate of severe stenosis led to a marked decline in its use¹¹.

In 1989, Henning Andersen developed a balloon expandable aortic valve that could be implanted percutaneously in a porcine model¹², but he did never use this technique in humans. The first in human transcatheter valve implantation was performed by Philip Bonhoeffer in 2000. He implanted a stented valve made of a bovine jugular vein into a pulmonary artery conduit of a young patient with congenital heart disease.

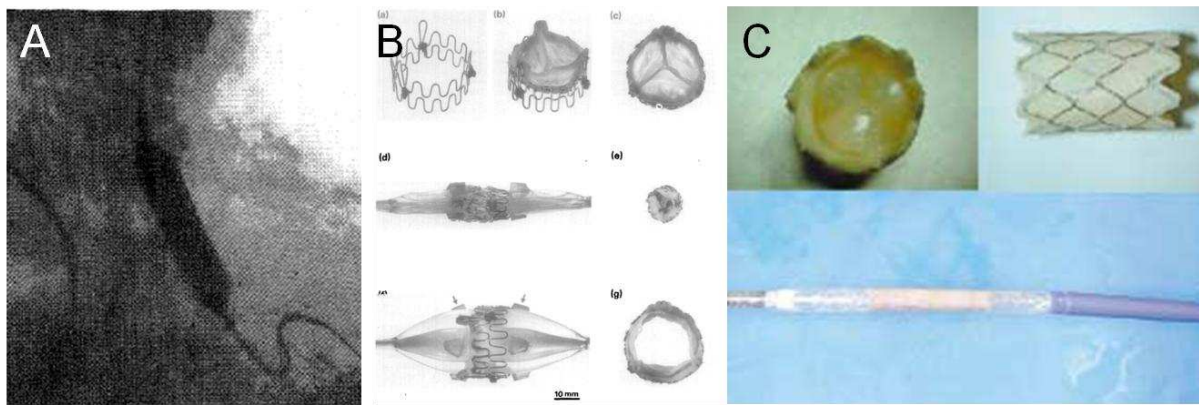

Figure 3. In 1985, the first balloon aortic valvuloplasty was performed by Alain Cribier in Rouen, France (A). Four years later, Henning-Rud Andersen implanted a balloon expandable valve within a porcine model (B). The first in man transcatheter valve implantation was performed 2000 by Philip Bonhoeffer in Paris utilizing a valve made of a bovine jugular vein (C).

Soon after the development of aortic balloon valvuloplasty, Alain Cribier started working on a stent that could deploy an aortic valve in patients with calcific stenosis, regardless of the amount of calcification¹¹. It took 9 years of development and animal trials until the first-in-man implantation of a transcatheter aortic valve could be successfully performed on April 16th, 2002 by Alain Cribier in Rouen, France. Cribier implanted a 23 mm balloon-expandable transcatheter heart valve in a patient with severe heart failure and multiple comorbidities utilizing an antegrade transseptal approach through the femoral vein.

The retrograde transfemoral arterial access with a balloon expandable valve was later developed and standardized in Vancouver by John Webb in 2005¹³. This approach allowed a higher technical success rate, although there was an initial learning curve with a relatively high rates of vascular complications. At the same time, Eberhard Grube and Jean-Claude Labordé started implanting a self-expanding valve with porcine pericardial tissue leaflet, the CoreValve¹⁴.

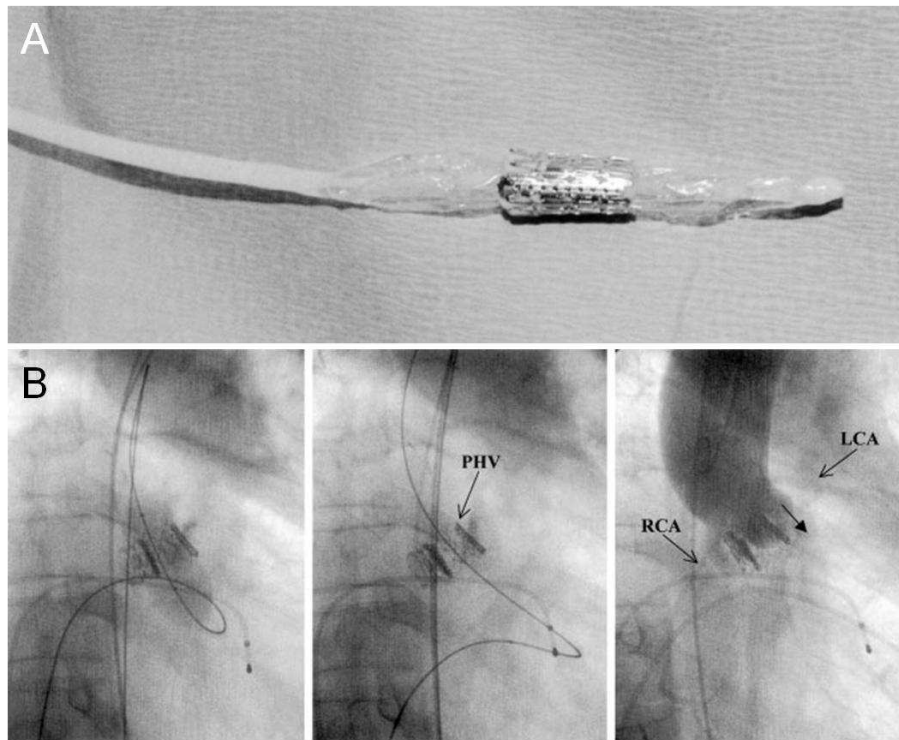

Figure 4. Alain Cribier developed a balloon expandable bovine valve on a cobalt chromium alloy stent (A). The first-in-man transcatheter aortic valve implantation was performed in 2002 utilizing an antegrade transvenous approach (B).

With the initial high profile catheters and sheaths, not all patients could be treated through the femoral arteries. In 2006, Sam Lichtenstein, a cardiac surgeon from Vancouver, performed the first transapical TAVI through a left-sided mini thoracotomy. During the following years, other alternative access routes were developed including the transaxillary/subclavian access, the direct aortic access, and even a transcarotid access. In Switzerland, the first TAVI was performed in 2007. It is estimated that as of 2012, about 100'000 TAVI procedures have been performed worldwide.



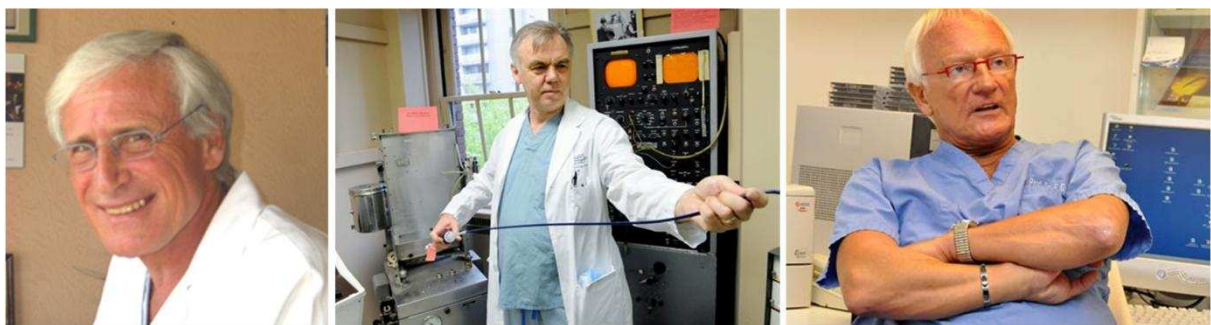

Figure 5. Pioneers in transcatheter aortic valve implantation. From left to right: Alain Cribier, John Webb, and Eberhard Grube.

1.3. Summary of previous research

After Cribier et al. had reported the short-term outcome of their first 6 patients in 2004 utilizing the antegrade transvenous approach¹⁵, Webb et al. and others reported their experience with the retrograde transarterial access^{13, 14, 16-21}. From these early transarterial case series, it became evident that vascular complications were one of the limiting factors of transarterial transfemoral TAVI. These complications included dissection or rupture of the iliac and femoral arteries, the aorta, and the aortic annulus and were reported in up to 30% of patients undergoing TAVI with the early high profile catheters requiring 22-24 F sheaths. In an attempt to reduce iliofemoral complications, a surgical cut-down to expose and control the iliofemoral artery above and below the puncture site was initially performed^{8, 13, 14, 16, 21-23}. Later, operators started utilizing percutaneous closure devices to reduce the invasiveness of the procedure and allow earlier patient ambulation^{18-20, 24-26}.

Another problem that was recognized very early were paravalvular leaks. Cribier noted in his first publication that 2/6 patients had severe paravalvular aortic regurgitation (PAR) following TAVI¹⁵. Subsequent publications reported moderate or severe PAR in 8-22%. Patients with acute severe PAR often developed cardiogenic shock, but the relevance of moderate or mild PAR was less clear. It was known that there were different mechanisms that caused PAR. Undersizing of transcatheter valves was the most frequent cause, but malpositioning (too low or too high), or severe calcification were other causes. Before 2010, valves were selected based on a single measurement of the annular diameter on transthoracic or transesophageal echocardiography²⁷. However, the annulus is a complex, three-dimensional, nearly uniformly oval shaped structure²⁸. To measure the annulus in its true plane, a three-dimensional imaging modality appeared necessary, but it was unknown if such a strategy will truly lead to less PAR. Furthermore, there was a concern that larger valves may increase the risk for annular rupture.

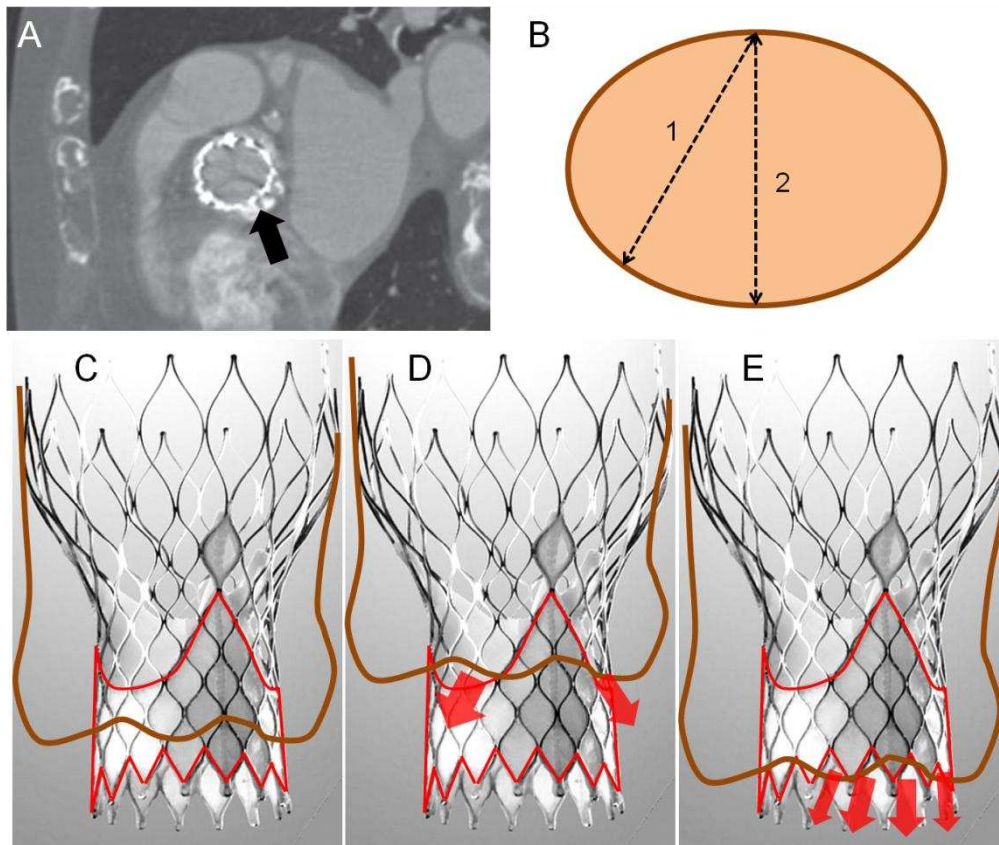

Figure 6. Mechanisms of paravalvular regurgitation. Heavily calcified leaflets may prevent complete sealing (A, arrow). The potential hazards of 2-dimensional imaging techniques for measurements of a 3-dimensional, oval structure is demonstrated in B. The true annular diameter is underestimated in both measurements (arrow 1, tangential measurement, arrow 2, measurement of the short axis). C shows a correctly positioned CoreValve. Paravalvular regurgitation (red arrows) may result from too low (D) or too high (E) implantation.

Initially, the rate of cerebrovascular events during and after TAVI ranged between 2-6%, although definitions did vary^{13, 16, 18-21, 29, 30}. However, it was the publication of the PARTNER A trial that made the risk for strokes one of the hot research topics in TAVI⁷. In this trial, the rate of cerebrovascular events (including major strokes, minor strokes, and transient ischemic attacks) was higher in the TAVI group than in the surgical group, although the rates of strokes (4.6% vs. 2.4% at 30 days) did not differ significantly. Periprocedural strokes may result from embolization of calcified microdebris during positioning and deployment of the valve, but also during passage through the aortic arch with the guidewire and the catheter, during balloon valvuloplasty, or re-capture of a valve. Not infrequently, strokes occurred during the first 1-2 days after the procedure. These postprocedural stroke may be due to the non-endothelialised and thrombogenic bioprosthesis itself, new-onset atrial fibrillation, late calcific embolism, or possibly due to late thrombosis or hemorrhage following earlier embolism.

1.4. Unsolved issues and open questions

After the pioneering initial use of TAVI proving its feasibility, several open questions remained:

- Patient selection
- Vascular complications
- Valve sizing and paravalvular regurgitation
- Cerebrovascular events
- Need for a permanent pacemaker
- Safety and efficacy of next-generation valves
- Long-term outcome and valve durability



Figure 7. Currently, the two most frequently implanted valves include the Edwards SAPIEN XT (Edwards Lifesciences, Irvine, USA) and the Medtronic CoreValve (Medtronic Inc., Minneapolis, USA).

The research presented and discussed in this cumulative habilitation thesis aims to answer some of these open questions. The research addressing such issues was performed at St. Paul's Hospital, University of British Columbia, Vancouver, Canada. Some of the projects were done in collaboration with other centers such as the Québec Heart and Lung Institute, Québec City, Canada, the Cleveland Clinic, Cleveland, USA, and Aarhus University Hospital, Aarhus, Denmark.

First, the relevance of concomitant mitral regurgitation in patients with severe aortic stenosis undergoing TAVI was investigated (**Toggweiler** et al., *J Am Coll Cardiol* 2012). We showed that women may be excellent candidates for TAVI (**Humphries, Toggweiler** et al., *J Am Coll Cardiol* 2012). Then, the role of annular measurements with computed tomography for valve sizing protocols and their impact on the reduction of paravalvular regurgitation after TAVI was investigated (**Willson** et al., *J Am Coll Cardiol* 2012). Predictors for vascular complications, initially the most feared complication in TAVI, were then identified and their importance for patient selection and complication rates defined (**Toggweiler** et al., *J Am Coll Cardiol* 2012). Finally, five year outcome of TAVI was for the first time evaluated (**Toggweiler** et al., *J Am Coll Cardiol* 2012).

2. Patient selection: TAVI in specific patient subgroups

Typically, patients that are currently selected for TAVI are more than 80 years old, and have comorbidities such as coronary artery disease, diabetes, a prior stroke, chronic pulmonary disease, or kidney disease. These restrictions are applied more rigidly in North America than in other part of the world. Across Europe and especially in Germany, there is a trend towards TAVI in lower (intermediate) risk patients. Multicenter trials randomizing such patients vs. open heart surgery are under way (PARTNER 2, ADVANCE). With the current high-risk patients, studies with follow-ups beyond 2 years have shown that the median time of survival after TAVI is about 3 years³¹. Subgroup analyses of the PARTNER trial have demonstrated that long-term survival is mainly determined by (non-cardiac) comorbidities³². Therefore, TAVI should not be performed in the presence of relevant comorbidities that limit survival to less than 2-3 years. It is now generally recommended that each patient should be discussed and selected by a multidisciplinary Heart Team including cardiologists and cardiac surgeons. However, there are certain subgroups of patients that may benefit more from TAVI than others. Two of these subgroups may be patients with concomitant mitral regurgitation and women.

2.1. TAVI in patients with concomitant mitral regurgitation

Concomitant mitral regurgitation (MR) is present in most patients with severe aortic stenosis. The reported prevalence of moderate or severe MR in patients undergoing surgical aortic valve replacement ranges from 13% to 75%. Traditionally, patients with severe aortic stenosis and concomitant severe MR have been treated with surgical aortic valve replacement and mitral valve reconstruction or replacement. Patients with severe aortic stenosis and concomitant mild or less MR have been treated with aortic valve replacement only. The situation is less clear in patients with severe aortic stenosis and moderate MR. In contrast to surgical aortic valve replacement concurrent mitral valve repair or replacement has not been an option in patients undergoing TAVI, although new transcatheter mitral therapies such as the Mitraclip (Abbott Vascular, Illionois, USA) may offer options in future³³.

To better define the role of MR for outcome after TAVI, we tried to address the following clinical questions:

- What is the impact of MR on outcome after TAVI?
- Does MR improve after TAVI?
- Are there certain factors that predict improvement?

A total of 451 patients undergoing TAVI with a balloon expandable valve (Cribier Edwards, Edwards SAPIEN, and Edwards SAPIEN XT, all Edwards Lifesciences, Irvine, USA) at St. Paul's Hospital, Vancouver, British Columbia, and at the Quebec Heart and Lung Institute, Quebec City were analyzed³⁴. MR at baseline was \leq mild in 319 patients (71%), moderate in 89 (20%) and severe in 43 (10%). Patients with moderate or severe MR were older, were more often in atrial fibrillation, had more often a prior myocardial infarction, a lower ejection fraction, a smaller aortic valve area, and a higher Society of Thoracic Surgeons' (STS) risk score.

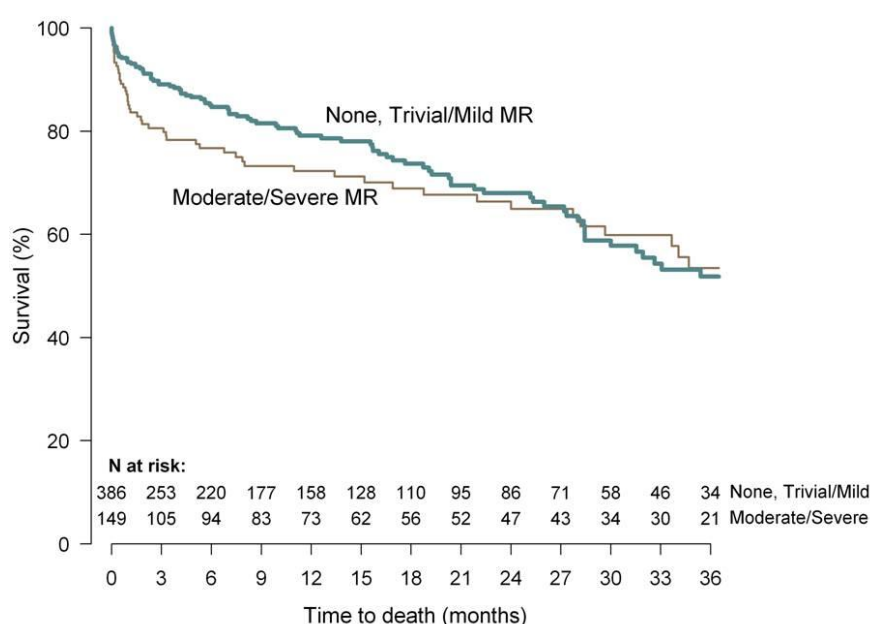

Figure 8. Kaplan-Meier curves for all-cause mortality in patients with none, trivial or mild MR and moderate or severe MR at baseline. (Toggweiler et al., *J Am Coll Cardiol* 2012;59:2068-2074)

Compared to patients with none, trivial or mild MR, patients with moderate/severe MR had a higher mortality rate during the first 30 days (unadjusted hazard ratio (HR) 2.04, 95% confidence interval (CI) 1.11 – 3.74, $p = 0.02$; adjusted HR 2.10, 95% CI 1.12 – 3.94, $p = 0.02$) but no difference after 30 days (unadjusted HR 0.94, 0.58 – 1.51, $p = 0.80$; adjusted HR

0.82, 0.50 – 1.34, $p = 0.42$). Therefore, moderate or severe MR was associated with an increased early, but not late mortality.

Since the severity of MR depends primarily on regurgitant orifice area and the systolic pressure gradient between the left ventricle and the left atrium, MR is expected to improve immediately after TAVI and may improve further in the mid- and long-term should positive left ventricular remodeling occur^{35, 36}. Indeed, in our study, we observed that a few days after TAVI, MR improved in 61% of the patients with moderate or severe MR at baseline, and rarely worsened. At 1 year follow-up MR had improved in 55%, remained unchanged in 16%, and worsened in 1%; the remaining 28% had died.

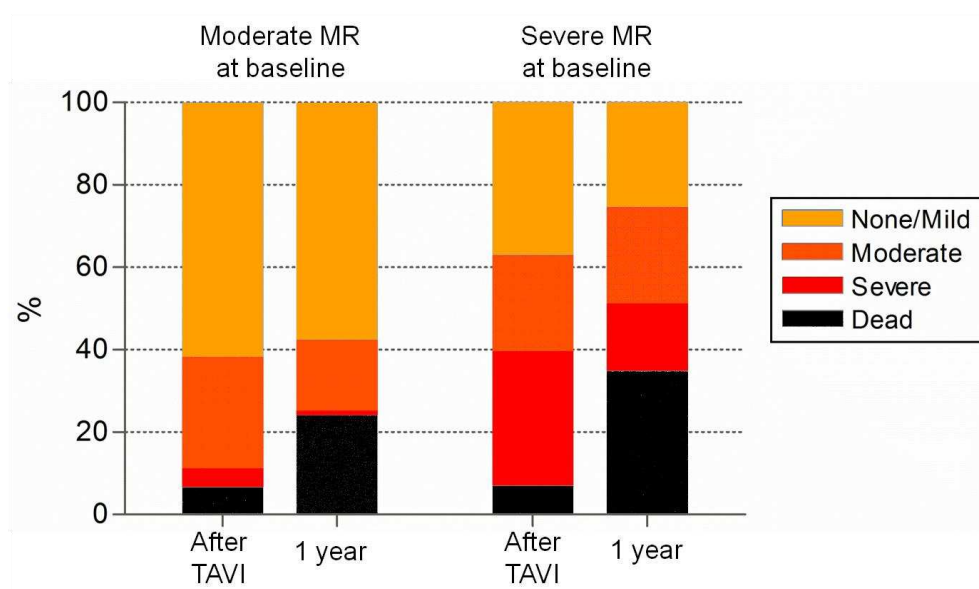

Figure 9. The degree of mitral regurgitation (MR) post TAVI and at 1 year follow-up in patients with moderate or severe mitral regurgitation at baseline. (Toggweiler et al., *J Am Coll Cardiol* 2012;59:2068-2074)

As expected, multivariable predictors of improved MR at 1 year (vs. unchanged MR, worse MR or death) were a mean aortic transvalvular gradient ≥ 40 mmHg, functional (as opposed to structural) MR, the absence of pulmonary hypertension, and the absence of atrial fibrillation. Indeed, a higher mean aortic transvalvular gradient at baseline results in a greater drop in afterload after TAVI and therefore also in a greater reduction of MR. In case of a positive left ventricular remodeling, patients with functional MR may improve even more. Pulmonary hypertension has been identified as a predictor of mortality and adverse outcome in previous studies. Finally, atrial fibrillation may worsen MR due to atrial and annular enlargement.

The randomized Placement of Aortic Transcatheter Valves (PARTNER) study suggested that patients with moderate or severe mitral regurgitation may derive a larger benefit from TAVI compared to both medical management and surgical aortic valve replacement^{7, 8}. In the PARTNER B study, subgroup analysis showed that the number needed to treat to prevent 1 death at 1 year was 3 in patients with moderate or severe MR versus 7 in patients without it. In the PARTNER A study, 1-year mortality of patients with moderate or severe MR was 24.2% after TAVI (similar to the 27.7% in our study) and as high as 35% after surgical aortic valve replacement.

In conclusion, patients with severe aortic stenosis and concomitant moderate or severe MR have a very poor prognosis, if treated with medical therapy. Procedural mortality is increased in patients with advanced MR. Nevertheless these findings demonstrate late functional benefit in survivors and are consistent with (but do not prove) a possible late survival benefit. MR improved in over one half of patients at 1-year follow-up due to the combination of a reduced afterload and a positive remodeling. Improvement was more likely in patients with a high aortic transvalvular gradient, functional MR, without pulmonary hypertension and without atrial fibrillation. Thus, such patients with severe aortic stenosis and concomitant moderate or severe MR may be ideal candidates for isolated treatment of aortic valve disease.

2.2. TAVI in women

In the PARTNER trial, a pre-specified subgroup analysis suggested that women benefit more from TAVI than men do⁷. Two additional publications examined sex differences in outcomes after TAVI. One found no difference in mortality at 30 days and 1 year after TAVI³⁷. One study analyzing 260 consecutive patients reported better 1-year survival in women, but failed to adjust for baseline characteristics, which varied substantially between men and women³⁸.

In light of limited and conflicting evidence, we aimed to answer the following questions:

- Are there difference in baseline characteristics between men and women?
- Does periprocedural outcome differ between men and women?
- Is there a difference in long-term survival?

We evaluated 641 consecutive patients (51% women, 49% men) who underwent TAVI at St. Paul's Hospital, Vancouver, Canada, and at the Québec Heart and Lung Institute, Québec City, Canada³⁹.

We found that women had higher mean aortic gradients, worse renal function, more often a porcelain aorta, and a better left-ventricular systolic function than men. Women were more often frail, while coronary artery disease, a prior myocardial infarction, prior percutaneous revascularisation and chronic obstructive pulmonary disease (COPD) was more frequently present in men.

We made the following observations regarding procedural outcome:

- Women had more vascular complications
- Women had more life-threatening bleeds
- Women required more blood transfusions
- Despite these adverse events, the (adjusted) female odds ratio for 30-day mortality was 0.39 (95% CI 0.19 – 0.80)

This 30 day survival advantage was maintained up to 2 years:

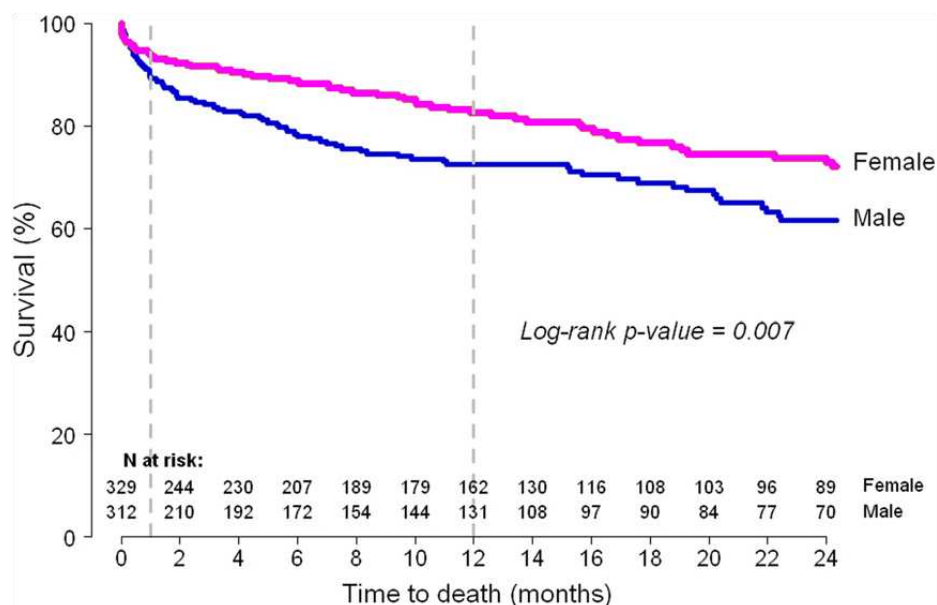

Figure 10. Women's survival advantage after TAVI throughout the 2-year follow-up period. (Humphries et al., J Am Coll Cardiol 2012;60:882-886.)

The reason for these findings remains unclear. It is unlikely that the survival advantage can be explained by the difference in baseline characteristics such as coronary artery disease. Also, the higher post-procedural complication rate may increase short- and mid-term mortality. One possible explanation may be the fact that interstitial fibrosis is more pronounced in male hearts with severe aortic stenosis, as is collagen I, II, and matrix metalloproteinase expression^{40, 41}. Lower levels of fibrosis in women might lead to more rapid reversal of myocardial hypertrophy after correction of aortic stenosis⁴². Another explanation for the survival advantage might be the higher life-expectancy of women. However, the Kaplan Meier figure shows that the curves separate during the first 6 months and are parallel thereafter. The reason for this early survival advantage despite the higher periprocedural complication rate remained unclear.

3. Measurement of the aortic annulus and valve sizing

While during open heart surgery the aortic annulus can be directly inspected and sized, TAVI operators depend on external, indirect measurements of annular size. However, correct sizing of the annulus and choice of prosthesis is of utmost importance in order to avoid paravalvular leakage, device embolization, and annular rupture. Studies have shown that about 10-20% of patients are left with moderate or severe paravalvular regurgitation after TAVI and this has been associated with increased morbidity and mortality in several independent publications⁴³⁻⁴⁵.

During the early experience with TAVI, the annulus was measured with 2-dimensional echocardiography using the parasternal long-axis view during transthoracic echocardiography (TTE) or with transesophageal echocardiography (TEE) in the ~130° view. However, it is well known that the annulus is an oval structure where the long axis is in average 5-6 mm (about 20%) longer than the short axis^{46, 47}. Therefore, measuring an oval-shaped annulus in only one dimension may under- or overestimate its true size.

On the other hand, multidetector computed tomography (MDCT) offers a 3-dimensional to echocardiography and allows reconstruction of the aortic annulus in its true plane. Utilizing MDCT for annulus measurements, we aimed to address the following questions:

- Does valve sizing according to MDCT annular measurements result in lower rates of paravalvular regurgitation?
- How should MDCT be integrated into valve sizing protocols?

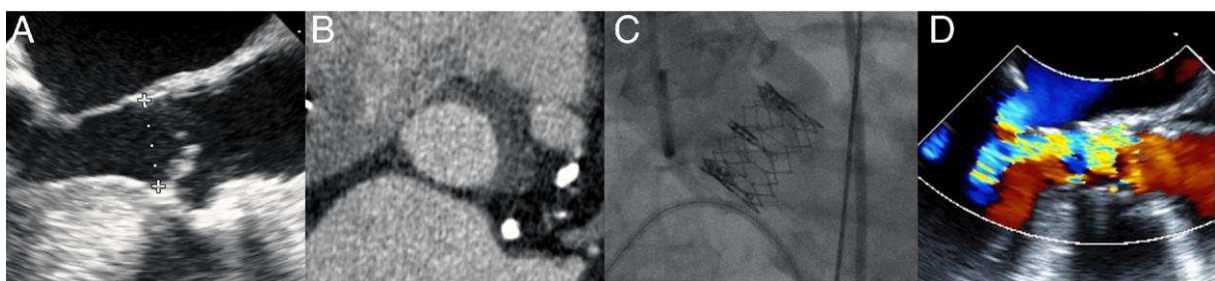

Figure 11. In a 82 year old patient, a 23-mm Sapien XT (Edwards Lifesciences, Irvine, California) valve was selected based on a TEE annular diameter of 22 mm (A). The MDCT mean annular diameter was 25 mm (22 x 28 mm) and area 4.90 cm². The THV was undersized by 2 mm relative to the mean diameter and by 15% relative to the annular area (B). The THV appeared undersized on aortic root angiography (C). The patient had moderate to severe paravalvular regurgitation on echocardiography (D).

3.1. MDCT based annular measurements

We analyzed a total of 109 consecutive patients who underwent MDCT before TAVI at 2 centers, St. Paul's Hospital, Vancouver, Canada and Aarhus University Hospital, Aarhus, Denmark. Annular size was measured by TEE and MDCT. Valve size was chosen based on TEE measurements. A subset of patients ($n = 50$) also underwent MDCT before discharge to assess post-implant geometry of the balloon-expandable valves⁴⁷.

In our study, there was no patient with annular rupture, although this has been a concern when oversizing balloon expandable valves. The mean MDCT mean annular diameter was 23.9 ± 2.4 mm which was significantly larger than the mean TEE annular diameter (22.5 ± 1.9 mm, $p < 0.01$).

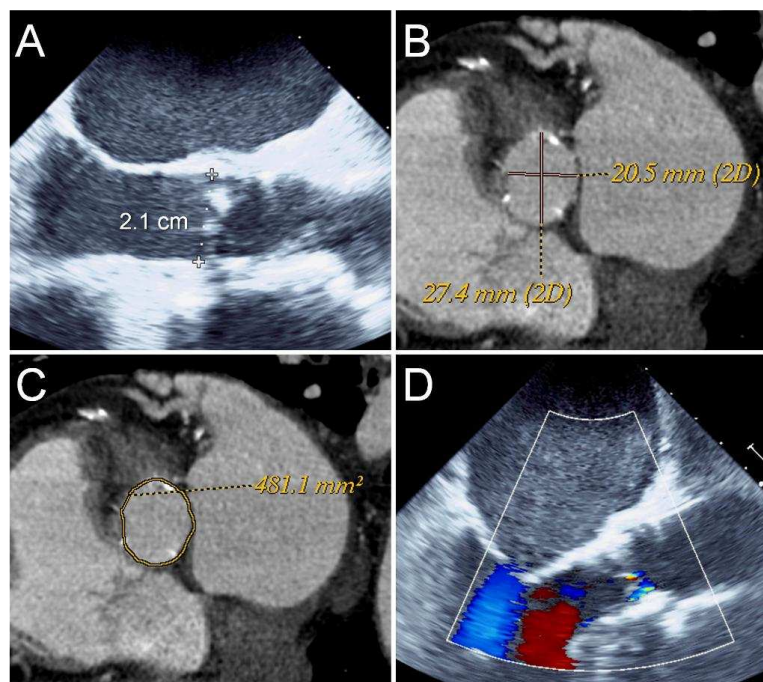

Figure 12. In a 79 year old patient TEE measured an annulus of 2.1 cm suggesting a 23 mm Edwards SAPIEN or a 26 mm Medtronic CoreValve (A). CT angiography measured an area of 481 mm² (C) and a mean diameter of 24 mm (B) suggesting a 26 mm Edwards SAPIEN or a 29 mm Medtronic CoreValve valve with ~10% oversizing. A 26 mm Edwards SAPIEN valve was implanted with trace paravalvular leak (D).

Undersizing the nominal diameter or area of the valve relative to the MDCT measurements resulted in significantly more moderate or even severe paravalvular regurgitation. MDCT diameter (area under the curve (AUC) 0.81) and area (AUC 0.80) were more predictive of moderate or severe paravalvular regurgitation than TEE annulus diameter (AUC 0.70). For

patients with a valve diameter – mean annulus diameter < 1 mm, the incidence of moderate or severe paravalvular regurgitation was 21.4% vs 2.2% when the difference was ≥ 1 mm. For patients with a nominal area < 10% greater than the annular area, the incidence of moderate or severe paravalvular regurgitation was 19.1% vs. 0% when the nominal area was > 10% above the annular area.

Our results indicate that CT annular measurements have a good predictive value of moderate or severe paravalvular regurgitation following TAVI. Two-dimensional TEE measurements did often underestimate the true annular size. Our results therefore suggest that when utilizing CT measurements for valve sizing, the valve should be oversized by 10% relative to the measured area and by 1 mm relative to the mean diameter.

Based on these results, we published sizing recommendations for balloon expandable valves with the goal to oversize the valve relative to the measured area by 10-15%⁴⁸.

4. Predictors and relevance of vascular complications

Vascular complications are a major limiting factor when utilizing the large sheaths and catheters required for TAVI. For example, the rigorously monitored randomized PARTNER 1B trial that used the large 22- and 24 F sheaths reported major vascular complications in 30.7% of patients. Depending on its severity, vascular complications are associated with relevant mortality and morbidity⁴⁹. Most studies have used non-standardized definitions and thus have yielded a wide range of vascular complication rates. In an attempt to allow direct comparison between clinical trials, the Valve Academic Research Consortium (VARC) has proposed standardized definitions for clinical endpoints^{50, 51} which have recently been revised^{52, 53}.

Based on these data, we aimed to address the following issues with our research project:

- Evaluate the frequency and type of vascular complications in patients undergoing TAVI using current techniques and equipment
- Identify predictors for vascular complications

In this single-center study, we analyzed 137 patients undergoing percutaneous transfemoral TAVI at St. Paul's Hospital, Vancouver, British Columbia. All patients were evaluated with fluoroscopy and most also with CT angiography. Vascular and bleeding complications were defined according to the VARC and occurred in 24 patients (18%), major vascular complications in 5 (4%). We identified 3 predictors for vascular complications:

- Sheath size > minimal arterial diameter (as assessed by fluoroscopy and CT angiography)
- Moderate or severe calcification of the iliofemoral arteries as assessed by CT angiography
- Operator's experience

The rate of vascular complications was higher when the minimal artery diameter was smaller than the external sheath diameter (24% vs. 10%, $p = 0.03$), in the presence of moderate or severe calcification (29% vs. 9%, $p = 0.03$). The rate of vascular complications fell from 32% to 9% during the study period indicating a learning curve. We also showed that major

vascular complications were associated with a 30 day mortality rate of 20% and that the duration of hospital stay was more than twice as long as without complications.

Transfemoral access is considered the access of choice due to its least invasive nature and is feasible in the majority of patients undergoing TAVI. Most interventional cardiologists are very familiar with the transfemoral route due to their experience with percutaneous coronary intervention. However, iliofemoral complications are the most common vascular complications in transfemoral TAVI. These complications include iliofemoral dissection, iliofemoral rupture, access site infection, stenosis, thrombosis, or occlusion, pseudoaneurysms, and femoral bleeding. To avoid these complications, a surgical cut-down was often performed in initial studies. A planned surgical cut-down can be performed at the beginning of the procedure to allow visualization and selection of the ideal puncture site and control of the artery above and below the puncture. Alternatively, a percutaneous puncture is performed and the artery is exposed for closure only. More recently, operators utilized percutaneous closure devices. Our study showed that with a fully percutaneous procedure utilizing percutaneous closure with two ProGlides or one ProStar, low vascular complication rates can be achieved. Careful patient selection, and screening with CT angiography or fluoroscopic angiography were used to identify patients at high risk of complications. Such complications occurred more often if the minimal artery diameter was smaller than the sheath external diameter, and in the presence of moderate or severe calcification. With the available alternative access routes (transaxillary, transapical, transaortic), such patients should not undergo transfemoral TAVI.

5. Long-term outcomes after transcatheter aortic valve replacement

Since its introduction, the number of TAVI procedures was growing quickly world-wide. In 2012, it was estimated that in third-world countries, 20-50% of patients with severe aortic stenosis now undergo TAVI. Despite the growing popularity of TAVI, previous reports have focused on short- and mid-term outcomes, while little was known about longer-term outcomes. A few reports have investigated outcome up to 3 years^{31, 54}. From these reports, it was known that with current patient selection, median survival after TAVI was about 3 years. Accelerated *in-vitro* testing showed that valves may last up to 15 years. In the early series, the high mortality rate was unlikely due to valve deterioration, but more likely due to the types of patients undergoing TAVI. Another important issue was and still is the occurrence of strokes. In the PARTNER trial, TAVI has been associated with higher rates of strokes and transient ischemic attacks than surgery, although the combined endpoint of strokes and death was non-significantly lower with TAVI compared to surgical AVR⁷. By analyzing long-term outcome, we also looked at the timing and type of strokes. We aimed to answer the following questions:

- Do transcatheter aortic valves last 5 years or are there signs of structural valve degeneration?
- Are there factors that predict long-term survival?
- What is the long-term stroke rate?

We analyzed 5 year outcome of the initial 111 patients undergoing TAVI at St. Paul's Hospital, Vancouver, British Columbia from January 2005 to March 2007⁵⁵. Patients with unsuccessful valve implantation or who died within 30 days were excluded from the analysis, leaving 88 patients who were assessed. Median survival time after TAVI was 3.4 years (95% CI 2.5, 4.4 years) and survival rates at 1-5 years were 83%, 74%, 53%, 42%, and 35%, respectively. Median survival time for patients with and without COPD was 2.3 and 3.9 years, respectively. Median survival time for patients with \geq moderate PAR and mild/trivial/no PAR was 1.7 and 3.4 years. Mean aortic valve gradient decreased from 46 to 10 mmHg post TAVI, and was 11.8 mmHg after five years ($p = 0.06$ for post-TAVI trend). Mean aortic valve area increased from 0.62 to 1.67 cm² post TAVI, and was 1.4 cm² at five years ($p < 0.01$ for post-TAVI trend).

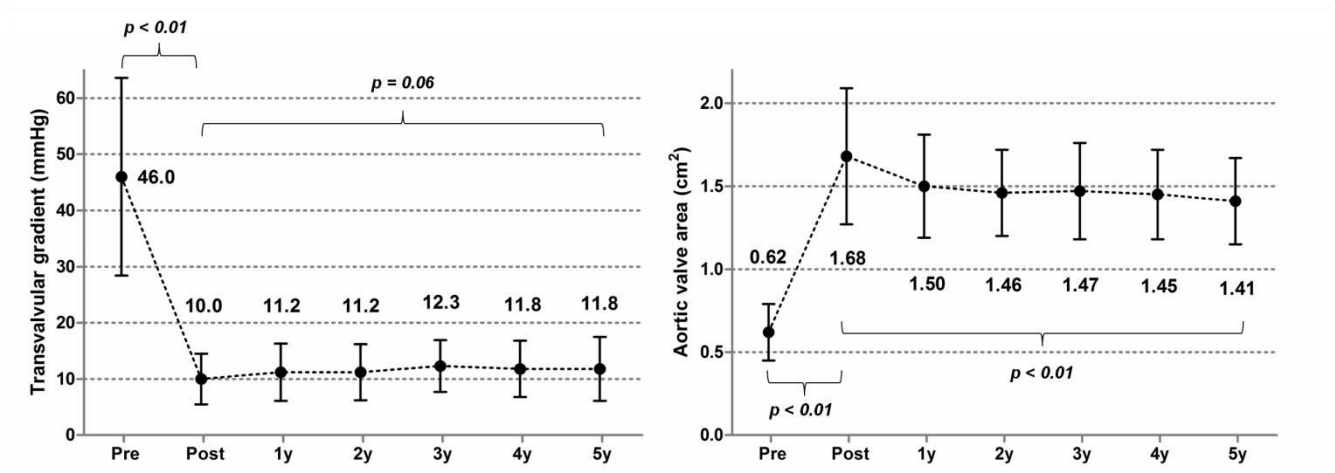

Figure 13. Mean gradients and aortic valve area remained stable with only marginal increase in gradient and mild decrease in valve area over time. (Toggweiler et al., *J Am Coll Cardiol* 2012;61:413-419)

Up to 4 years, no patient had signs of structural valve deterioration, but at 5 years, 3 patients had moderate prosthetic valve dysfunction (moderate transvalvular regurgitation in one, moderate stenosis in one (aortic valve area 1.2 cm², mean gradient 26 mmHg), and moderate mixed disease in one (aortic valve area 1.1 cm², mean gradient 23 mmHg). However, no patient developed severe stenosis or severe regurgitation and no patient required re-operation.

During the observation period, a total of 6 ischemic and 4 hemorrhagic major or fatal strokes occurred. Cumulative major ischemic stroke rate at 1-5 years was 3.6%, 5.2%, 7.3%, 7.3% and 9.7%, respectively, and 3/6 (50%) of ischemic strokes were fatal. Cumulative major hemorrhagic stroke rate at 1-5 years was 2.8%, 4.4%, 4.4%, 7.3%, and 7.3%, respectively, and 2/4 (50%) of hemorrhagic strokes were fatal.

To put these findings in perspective, it is important to remember that these patients represented the first in-human experience with transfemoral and transapical TAVI in truly inoperable patients explaining the relatively poor long-term survival. However, hemodynamics were excellent and signs of moderate prosthetic valve failure were observed in only 3.4% of patients after 5 years.

Cumulative ischemic stroke rate at 5 years was 9.7%, indicating an annual risk of ischemic strokes of about 2%. At the same time, cumulative major hemorrhagic stroke rate at 5 years was 7.3%. Of note, atrial fibrillation was present in 60% of these events indicating that atrial fibrillation may cause ischemic strokes (thromboembolism) and hemorrhagic strokes (bleeding due to antithrombotic therapy).

Stroke type	Days post TAVI	Risk factors	Antiplatelet regimen	Outcome
Ischemic	2	Atrial fibrillation	Aspirin, clopidogrel	Patient survived
Ischemic	54	None	Aspirin, clopidogrel	Patient died
Ischemic	119	Atrial fibrillation	Warfarin	Patient died.
Ischemic	637	None	Aspirin	Patient survived
Ischemic	902	Carotid stenosis	Aspirin	Patient died
Ischemic	1674	Atrial fibrillation	Aspirin, clopidogrel	Patient survived
Hemorrhagic	203	Atrial fibrillation	Warfarin, aspirin	Patient died
Hemorrhagic	211	Atrial fibrillation	Warfarin	Patient died
Hemorrhagic	608	Atrial fibrillation	Warfarin	Patient survived
Hemorrhagic	1405	None	Aspirin, clopidogrel	Patient survived

Table 1. Ischemic and hemorrhagic strokes up to 5 years post TAVI. (Toggweiler et al., *J Am Coll Cardiol* 2012;61:413-419)

Based on our results, we were confident that transcatheter valves will last longer than 5 years and that patients with a longer life-expectancy will have long-term benefits from a durable valve.

6. Perspective

Further refinement of the procedure and current developments focus on minimizing vascular complications, reducing the risk for cerebrovascular accidents, improving paravalvular sealing, and facilitating accurate prosthesis implantation. Some of these issues may be addressed by next-generation valves that currently undergo early clinical evaluation. Most of these valves are constructed of self-expanding nitinol which offers the potential for recapture, repositioning, and removal, if required⁵⁶.

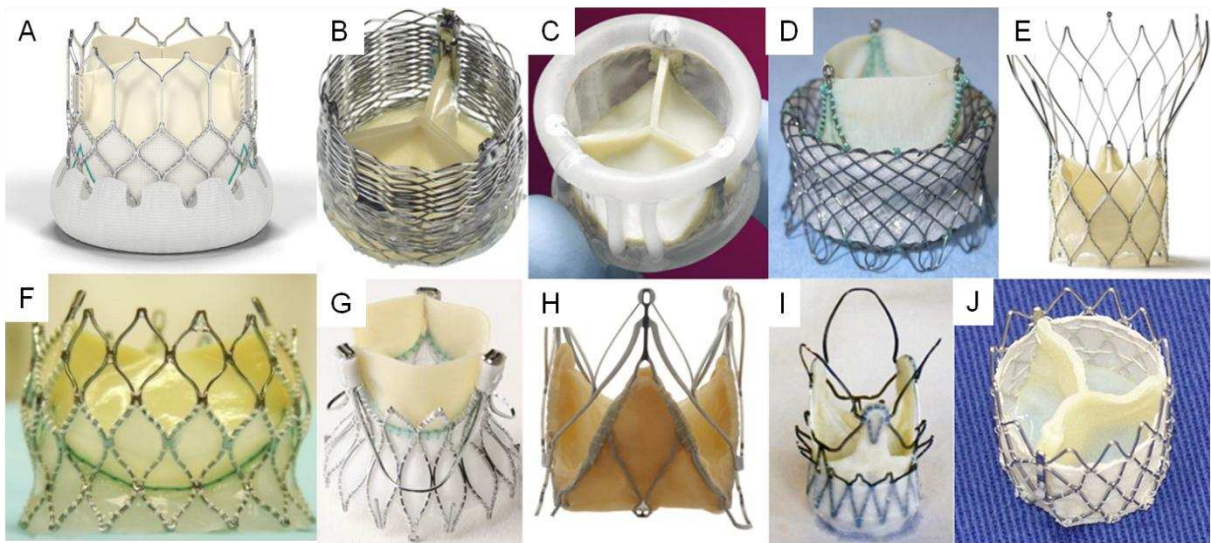

Figure 14. Next generation transcatheter heart valves. A: S3 (Edwards Lifesciences), B: Lotus Valve (Boston Scientific), C: Direct Flow (Direct Flow Medical), D: HLT System (Heart Leaflet Technologies), E: Portico (St. Jude Medical), F: Centra (Edwards Lifesciences), G: Engager (Medtronic), H: JenaValve (JenaValve Technology), I: Accurate (Symetis), J: Inovare (Braile Biomedica).

The S3 valve (Edwards Lifesciences, Irvine, USA) has a delivery system that is inserted through a 14 F expandable sheath which facilitates a fully percutaneous implantation in a broader range of patients. Furthermore, the valve has a parachute-like outer polyethylene terephthalate (PET) skirt that enhances paravalvular sealing⁵⁷.

Unlike other valves, the Direct Flow aortic valve (Direct Flow Medical, Santa Rosa, USA) is not based on a metallic stent frame technology. To deploy the valve, the lower ventricular and the upper aortic rings are inflated with 50%/50% saline/contrast. If required, repositioning can be performed after partial deflation, or the valve can be removed completely and exchanged for a valve of a different size. When correct position is achieved, the saline/contrast mix is

exchanged with a polymer which is firmly gelled within 90 minutes and fully cured within 24 hours⁵⁸.

The Portico valve (St. Jude Medical Inc., St. Paul, USA), is a self-expanding valve very similar to a CoreValve. However, the Portico valve allows partial or complete recapture enabling the valve to be repositioned or removed. Only the 23 mm device is currently available⁵⁹.

The Centera valve (Edwards Lifesciences, Irvine, USA) is a relatively short self-expanding valve that does not extend into the ascending aorta for self-alignment or anchoring. The inflow is non-tubular flared, with a narrower annular segment and a larger diameter outflow. The idea behind this shape is to facilitate self-seating in the aortic annulus and reduce paravalvular regurgitation. The Centera valve can be deployed and if necessary recaptured using a single hand operated motorized delivery system⁶⁰.

The self-expanding Acurate valve (Symetis, Ecublens, Switzerland) has three stabilization arms meant to stabilize the valve in the ascending aorta. The valve has an upper crown that provides tactile feedback during positioning. Similar to a 'hook concept', optimal valve position is achieved by applying slight tension on the delivery system and thereby on the upper crown⁶¹.

With improved equipment, and more experience, there is no doubt that rates of mortality, paravalvular regurgitation, strokes, and vascular complications will decrease. Compared to open heart surgery, TAVI is less invasive, allows earlier patient ambulation, and requires a shorter recovery and rehabilitation period. There is no doubt that the indication for TAVI will be extended and that TAVI will be applied in a broader spectrum of patients with severe aortic stenosis or regurgitation.

7. References

1. Nkomo VT, Gardin JM, Skelton TN, Gottdiener JS, Scott CG, Enriquez-Sarano M. Burden of valvular heart diseases: A population-based study. *Lancet*. 2006;368:1005-1011
2. Varadarajan P, Kapoor N, Bansal RC, Pai RG. Clinical profile and natural history of 453 nonsurgically managed patients with severe aortic stenosis. *Ann Thorac Surg*. 2006;82:2111-2115
3. Kelly TA, Rothbart RM, Cooper CM, Kaiser DL, Smucker ML, Gibson RS. Comparison of outcome of asymptomatic to symptomatic patients older than 20 years of age with valvular aortic stenosis. *Am J Cardiol*. 1988;61:123-130
4. Thourani VH, Ailawadi G, Szeto WY, Dewey TM, Guyton RA, Mack MJ, Kron IL, Kilgo P, Bavaria JE. Outcomes of surgical aortic valve replacement in high-risk patients: A multiinstitutional study. *Ann Thorac Surg*. 2011;91:49-55; discussion 55-46
5. Sharony R, Grossi EA, Saunders PC, Schwartz CF, Ciuffo GB, Baumann FG, Delianides J, Applebaum RM, Ribakove GH, Culliford AT, Galloway AC, Colvin SB. Aortic valve replacement in patients with impaired ventricular function. *Ann Thorac Surg*. 2003;75:1808-1814
6. Iung B, Cachier A, Baron G, Messika-Zeitoun D, Delahaye F, Tornos P, Gohlke-Barwolf C, Boersma E, Ravaud P, Vahanian A. Decision-making in elderly patients with severe aortic stenosis: Why are so many denied surgery? *Eur Heart J*. 2005;26:2714-2720
7. Smith CR, Leon MB, Mack MJ, Miller DC, Moses JW, Svensson LG, Tuzcu EM, Webb JG, Fontana GP, Makkar RR, Williams M, Dewey T, Kapadia S, Babaliaros V, Thourani VH, Corso P, Pichard AD, Bavaria JE, Herrmann HC, Akin JJ, Anderson WN, Wang D, Pocock SJ. Transcatheter versus surgical aortic-valve replacement in high-risk patients. *N Engl J Med*. 2011;364:2187-2198
8. Leon MB, Smith CR, Mack M, Miller DC, Moses JW, Svensson LG, Tuzcu EM, Webb JG, Fontana GP, Makkar RR, Brown DL, Block PC, Guyton RA, Pichard AD, Bavaria JE, Herrmann HC, Douglas PS, Petersen JL, Akin JJ, Anderson WN, Wang D, Pocock S. Transcatheter aortic-valve implantation for aortic stenosis in patients who cannot undergo surgery. *N Engl J Med*. 2010;363:1597-1607
9. Davies H. Catheter-mounted valve for temporary relief of aortic insufficiency. *Lancet*. 1965;285:250
10. Cribier A, Savin T, Saoudi N, Rocha P, Berland J, Letac B. Percutaneous transluminal valvuloplasty of acquired aortic stenosis in elderly patients: An alternative to valve replacement? *Lancet*. 1986;1:63-67
11. Cribier A. Development of transcatheter aortic valve implantation (tavi): A 20-year odyssey. *Arch Cardiovasc Dis*. 2012;105:146-152
12. Andersen HR, Knudsen LL, Hasenkam JM. Transluminal implantation of artificial heart valves. Description of a new expandable aortic valve and initial results with implantation by catheter technique in closed chest pigs. *Eur Heart J*. 1992;13:704-708
13. Webb JG, Chandavimol M, Thompson CR, Ricci DR, Carere RG, Munt BI, Buller CE, Pasupati S, Lichtenstein S. Percutaneous aortic valve implantation retrograde from the femoral artery. *Circulation*. 2006;113:842-850
14. Grube E, Schuler G, Buellesfeld L, Gerckens U, Linke A, Wenaweser P, Sauren B, Mohr FW, Walther T, Zickmann B, Iversen S, Felderhoff T, Cartier R, Bonan R. Percutaneous aortic valve replacement for severe aortic stenosis in high-risk patients using the second- and current third-generation self-expanding corevalve prosthesis: Device success and 30-day clinical outcome. *J Am Coll Cardiol*. 2007;50:69-76
15. Cribier A, Eltchaninoff H, Tron C, Bauer F, Agatiello C, Sebah L, Bash A, Nusimovici D, Litzler PY, Bessou JP, Leon MB. Early experience with percutaneous transcatheter implantation of heart valve prosthesis for the treatment of end-stage inoperable patients with calcific aortic stenosis. *J Am Coll Cardiol*. 2004;43:698-703

16. Webb JG, Altwegg L, Boone RH, Cheung A, Ye J, Lichtenstein S, Lee M, Masson JB, Thompson C, Moss R, Carere R, Munt B, Nietlispach F, Humphries K. Transcatheter aortic valve implantation: Impact on clinical and valve-related outcomes. *Circulation*. 2009;119:3009-3016
17. Piazza N, van Gameren M, Juni P, Wenaweser P, Carrel T, Onuma Y, Gahl B, Hellige G, Otten A, Kappetein AP, Takkenberg JJ, van Domburg R, de Jaegere P, Serruys PW, Windecker S. A comparison of patient characteristics and 30-day mortality outcomes after transcatheter aortic valve implantation and surgical aortic valve replacement for the treatment of aortic stenosis: A two-centre study. *EuroIntervention*. 2009;5:580-588
18. Bleiziffer S, Ruge H, Mazzitelli D, Schreiber C, Hutter A, Laborde JC, Bauernschmitt R, Lange R. Results of percutaneous and transapical transcatheter aortic valve implantation performed by a surgical team. *Eur J Cardiothorac Surg*. 2009;35:615-620.
19. Piazza N, Grube E, Gerckens U, den Heijer P, Linke A, Luha O, Ramondo A, Ussia G, Wenaweser P, Windecker S, Laborde JC, de Jaegere P, Serruys PW. Procedural and 30-day outcomes following transcatheter aortic valve implantation using the third generation (18 fr) corevalve revalving system: Results from the multicentre, expanded evaluation registry 1-year following ce mark approval. *EuroIntervention*. 2008;4:242-249
20. Grube E, Buellesfeld L, Mueller R, Sauren B, Zickmann B, Nair D, Beucher H, Felderhoff T, Iversen S, Gerckens U. Progress and current status of percutaneous aortic valve replacement: Results of three device generations of the corevalve revalving system. *Circ Cardiovasc Interv*. 2008;1:167-175
21. Webb JG, Pasupati S, Humphries K, Thompson C, Altwegg L, Moss R, Sinhal A, Carere RG, Munt B, Ricci D, Ye J, Cheung A, Lichtenstein SV. Percutaneous transarterial aortic valve replacement in selected high-risk patients with aortic stenosis. *Circulation*. 2007;116:755-763
22. Osten MD, Feindel C, Greutmann M, Chamberlain K, Meineri M, Rubin B, Mezody M, Ivanov J, Butany J, Horlick EM. Transcatheter aortic valve implantation for high risk patients with severe aortic stenosis using the edwards sapien balloon-expandable bioprosthesis: A single centre study with immediate and medium-term outcomes. *Catheter Cardiovasc Interv*. 2010;75:475-485
23. Ducrocq G, Francis F, Serfaty JM, Himbert D, Maury JM, Pasi N, Marouene S, Provenchere S, lung B, Castier Y, Leseche G, Vahanian A. Vascular complications of transfemoral aortic valve implantation with the edwards sapien prosthesis: Incidence and impact on outcome. *EuroIntervention*. 2010;5:666-672
24. Van Mieghem NM, Nuis RJ, Piazza N, Apostolos T, Ligthart J, Schultz C, de Jaegere PP, Serruys PW. Vascular complications with transcatheter aortic valve implantation using the 18 fr medtronic corevalve system: The rotterdam experience. *EuroIntervention*. 2010;5:673-679
25. Tchetché D, Dumonteil N, Sauguet A, Descoutures F, Luz A, Garcia O, Soula P, Gabiache Y, Fournial G, Marcheix B, Carrie D, Fajadet J. Thirty-day outcome and vascular complications after transarterial aortic valve implantation using both edwards sapien and medtronic corevalve bioprostheses in a mixed population. *EuroIntervention*. 2010;5:659-665
26. Sharp AS, Michev I, Maisano F, Taramasso M, Godino C, Latib A, Denti P, Dorigo E, Giacomini A, Iaci G, Manca M, Ielasi A, Montorfano M, Alfieri O, Colombo A. A new technique for vascular access management in transcatheter aortic valve implantation. *Catheter Cardiovasc Interv*. 2010;75:784-793
27. Moss RR, Ivens E, Pasupati S, Humphries K, Thompson CR, Munt B, Sinhal A, Webb JG. Role of echocardiography in percutaneous aortic valve implantation. *JACC Cardiovasc Imaging*. 2008;1:15-24
28. Piazza N, de Jaegere P, Schultz C, Becker AE, Serruys PW, Anderson RH. Anatomy of the aortic valvar complex and its implications for transcatheter implantation of the aortic valve. *Circ Cardiovasc Interv*. 2008;1:74-81
29. Kahlert P, Knipp SC, Schlamann M, Thielmann M, Al-Rashid F, Weber M, Johansson U, Wendt D, Jakob HG, Forsting M, Sack S, Erbel R, Eggebrecht H. Silent and apparent cerebral ischemia

- after percutaneous transfemoral aortic valve implantation: A diffusion-weighted magnetic resonance imaging study. *Circulation*. 2010;121:870-878
30. Himbert D, Descoutures F, Al-Attar N, Iung B, Ducrocq G, Detaint D, Brochet E, Messika-Zeitoun D, Francis F, Ibrahim H, Nataf P, Vahanian A. Results of transfemoral or transapical aortic valve implantation following a uniform assessment in high-risk patients with aortic stenosis. *J Am Coll Cardiol*. 2009;54:303-311
 31. Rodes-Cabau J, Webb JG, Cheung A, Ye J, Dumont E, Osten M, Feindel CM, Natarajan MK, Velianou JL, Martucci G, Devarennes B, Chisholm R, Peterson M, Thompson CR, Wood D, **Toggweiler S**, Gurvitch R, Lichtenstein SV, Doyle D, Delarochelliere R, Teoh K, Chu V, Baine K, Lachapelle K, Cheema A, Latter D, Dumesnil JG, Pibarot P, Horlick E. Long-term outcomes after transcatheter aortic valve implantation: Insights on prognostic factors and valve durability from the canadian multicenter experience. *J Am Coll Cardiol*. 2012
 32. Makkar RR, Fontana GP, Jilaihawi H, Kapadia S, Pichard AD, Douglas PS, Thourani VH, Babaliaros VC, Webb JG, Herrmann HC, Bavaria JE, Kodali S, Brown DL, Bowers B, Dewey TM, Svensson LG, Tuzcu M, Moses JW, Williams MR, Siegel RJ, Akin JJ, Anderson WN, Pocock S, Smith CR, Leon MB. Transcatheter aortic-valve replacement for inoperable severe aortic stenosis. *N Engl J Med*. 2012;366:1696-1704
 33. Barbanti M, Ussia GP, Tamburino C. Percutaneous treatment of aortic stenosis and mitral regurgitation in the same patient: First human cases description. *Catheter Cardiovasc Interv*. 2011;78:650-655
 34. **Toggweiler S**, Boone RH, Rodes-Cabau J, Humphries KH, Lee M, Nombela-Franco L, Bagur R, Willson AB, Binder RK, Gurvitch R, Grewal J, Moss R, Munt B, Thompson CR, Freeman M, Ye J, Cheung A, Dumont E, Wood DA, Webb JG. Transcatheter aortic valve replacement: Outcomes of patients with moderate or severe mitral regurgitation. *J Am Coll Cardiol*. 2012;59:2068-2074
 35. Harpole DH, Jr., Gall SA, Jr., Wolfe WG, Rankin JS, Jones RH. Effects of valve replacement on ventricular mechanics in mitral regurgitation and aortic stenosis. *Ann Thorac Surg*. 1996;62:756-761
 36. Simpson IA, Valdes-Cruz LM, Sahn DJ, Murillo A, Tamura T, Chung KJ. Doppler color flow mapping of simulated in vitro regurgitant jets: Evaluation of the effects of orifice size and hemodynamic variables. *J Am Coll Cardiol*. 1989;13:1195-1207
 37. Buchanan GL, Chieffo A, Montorfano M, Maisano F, Latib A, Godino C, Cioni M, Gullace MA, Franco A, Gerli C, Alfieri O, Colombo A. The role of sex on varc outcomes following transcatheter aortic valve implantation with both edwards sapien and medtronic corevalve revalving system(r) devices: The milan registry. *EuroIntervention*. 2011;7:556-563
 38. Hayashida K, Morice MC, Chevalier B, Hovasse T, Romano M, Garot P, Farge A, Donzeau-Gouge P, Bouvier E, Cormier B, Lefevre T. Sex-related differences in clinical presentation and outcome of transcatheter aortic valve implantation for severe aortic stenosis. *J Am Coll Cardiol*. 2012;59:566-571
 39. Humphries KH, **Toggweiler S**, Rodes-Cabau J, Nombela-Franco L, Dumont E, Wood DA, Willson AB, Binder RK, Freeman M, Lee MK, Gao M, Izadnegahdar M, Ye J, Cheung A, Webb JG. Sex differences in mortality after transcatheter aortic valve replacement for severe aortic stenosis. *J Am Coll Cardiol*. 2012;60:882-886
 40. Villari B, Campbell SE, Schneider J, Vassalli G, Chiariello M, Hess OM. Sex-dependent differences in left ventricular function and structure in chronic pressure overload. *Eur Heart J*. 1995;16:1410-1419
 41. Fielitz J, Leuschner M, Zurbrugg HR, Hannack B, Pregla R, Hetzer R, Regitz-Zagrosek V. Regulation of matrix metalloproteinases and their inhibitors in the left ventricular myocardium of patients with aortic stenosis. *J Mol Med (Berl)*. 2004;82:809-820
 42. Petrov G, Regitz-Zagrosek V, Lehmkuhl E, Krabatsch T, Dunkel A, Dandel M, Dworatzek E, Mahmoodzadeh S, Schubert C, Becher E, Hampl H, Hetzer R. Regression of myocardial hypertrophy after aortic valve replacement: Faster in women? *Circulation*. 2010;122:S23-28

43. Sinning JM, Hammerstingl C, Vasa-Nicotera M, Adenauer V, Lema Cachiguango SJ, Scheer AC, Hausen S, Sedaghat A, Ghanem A, Muller C, Grube E, Nickenig G, Werner N. Aortic regurgitation index defines severity of peri-prosthetic regurgitation and predicts outcome in patients after transcatheter aortic valve implantation. *J Am Coll Cardiol*. 2012;59:1134-1141
44. Gilard M, Eltchaninoff H, Iung B, Donzeau-Gouge P, Chevreul K, Fajadet J, Leprince P, Leguerrier A, Lievre M, Prat A, Teiger E, Lefevre T, Himbert D, Tchetché D, Carrie D, Albat B, Cribier A, Rioufol G, Sudre A, Blanchard D, Collet F, Dos Santos P, Meneveau N, Tirouvanziam A, Caussin C, Guyon P, Bosch J, Le Breton H, Collart F, Houel R, Delpine S, Souteyrand G, Favereau X, Ohlmann P, Doisy V, Grollier G, Gommeaux A, Claudel JP, Bournon F, Bertrand B, Van Belle E, Laskar M. Registry of transcatheter aortic-valve implantation in high-risk patients. *N Engl J Med*. 2012;366:1705-1715
45. Tamburino C, Capodanno D, Ramondo A, Petronio AS, Ettori F, Santoro G, Klugmann S, Bedogni F, Maisano F, Marzocchi A, Poli A, Antonucci D, Napodano M, De Carlo M, Fiorina C, Ussia GP. Incidence and predictors of early and late mortality after transcatheter aortic valve implantation in 663 patients with severe aortic stenosis. *Circulation*. 2011;123:299-308
46. Messika-Zeitoun D, Serfaty JM, Brochet E, Ducrocq G, Lepage L, Detaint D, Hyafil F, Himbert D, Pasi N, Laissy JP, Iung B, Vahanian A. Multimodal assessment of the aortic annulus diameter: Implications for transcatheter aortic valve implantation. *J Am Coll Cardiol*. 2010;55:186-194
47. Willson AB, Webb JG, Labounty TM, Achenbach S, Moss R, Wheeler M, Thompson C, Min JK, Gurvitch R, Norgaard BL, Hague CJ, **Toggweiler S**, Binder R, Freeman M, Poulter R, Poulsen S, Wood DA, Leipsic J. 3-dimensional aortic annular assessment by multidetector computed tomography predicts moderate or severe paravalvular regurgitation after transcatheter aortic valve replacement: A multicenter retrospective analysis. *J Am Coll Cardiol*. 2012;59:1287-1294
48. Willson AB, Webb JG, Freeman M, Wood DA, Gurvitch R, Thompson CR, Moss RR, **Toggweiler S**, Binder RK, Munt B, Cheung A, Hague C, Ye J, Leipsic J. Computed tomography-based sizing recommendations for transcatheter aortic valve replacement with balloon-expandable valves: Comparison with transesophageal echocardiography and rationale for implementation in a prospective trial. *J Cardiovasc Comput Tomogr*. 2012
49. **Toggweiler S**, Webb J. Challenges in transcatheter aortic valve implantation. *Swiss Med Wkly*. 2012;142:0
50. Leon MB, Piazza N, Nikolsky E, Blackstone EH, Cutlip DE, Kappetein AP, Krucoff MW, Mack M, Mehran R, Miller C, Morel MA, Petersen J, Popma JJ, Takkenberg JJ, Vahanian A, van Es GA, Vranckx P, Webb JG, Windecker S, Serruys PW. Standardized endpoint definitions for transcatheter aortic valve implantation clinical trials: A consensus report from the valve academic research consortium. *Eur Heart J*. 2011;32:205-217
51. Leon MB, Piazza N, Nikolsky E, Blackstone EH, Cutlip DE, Kappetein AP, Krucoff MW, Mack M, Mehran R, Miller C, Morel MA, Petersen J, Popma JJ, Takkenberg JJ, Vahanian A, van Es GA, Vranckx P, Webb JG, Windecker S, Serruys PW. Standardized endpoint definitions for transcatheter aortic valve implantation clinical trials a consensus report from the valve academic research consortium. *J Am Coll Cardiol*. 2011;57:253-269
52. Kappetein AP, Head SJ, Genereux P, Piazza N, van Mieghem NM, Blackstone EH, Brott TG, Cohen DJ, Cutlip DE, van Es GA, Hahn RT, Kirtane AJ, Krucoff MW, Kodali S, Mack MJ, Mehran R, Rodes-Cabau J, Vranckx P, Webb JG, Windecker S, Serruys PW, Leon MB. Updated standardized endpoint definitions for transcatheter aortic valve implantation: The valve academic research consortium-2 consensus document. *Eur Heart J*. 2012;33:2403-2418
53. Kappetein AP, Head SJ, Genereux P, Piazza N, van Mieghem NM, Blackstone EH, Brott TG, Cohen DJ, Cutlip DE, van Es GA, Hahn RT, Kirtane AJ, Krucoff MW, Kodali S, Mack MJ, Mehran R, Rodes-Cabau J, Vranckx P, Webb JG, Windecker S, Serruys PW, Leon MB. Updated standardized endpoint definitions for transcatheter aortic valve implantation: The valve academic research consortium-2 consensus document. *J Am Coll Cardiol*. 2012;60:1438-1454

54. Gurvitch R, Wood DA, Tay EL, Leipsic J, Ye J, Lichtenstein SV, Thompson CR, Carere RG, Wijesinghe N, Nietlispach F, Boone RH, Lauck S, Cheung A, Webb JG. Transcatheter aortic valve implantation: Durability of clinical and hemodynamic outcomes beyond 3 years in a large patient cohort. *Circulation*. 2010;122:1319-1327
55. **Toggweiler S**, Humphries KH, Lee M, Binder RK, Moss RR, Freeman M, Ye J, Cheung A, Wood DA, Webb JG. 5-year outcome after transcatheter aortic valve implantation. *J Am Coll Cardiol*. 2013;61:413-419
56. Webb JG, Wood DA. Current status of transcatheter aortic valve replacement. *J Am Coll Cardiol*. 2012
57. Binder RK, Rodes-Cabau J, Wood DA, Mok M, Leipsic J, De Larochelliere R, **Toggweiler S**, Dumont E, Freeman M, Willson AB, Webb JG. Transcatheter aortic valve replacement with sapien 3. A new balloon-expandable transcatheter heart valve. *J Am Coll Cardiol Interv*. 2013;in press
58. Treede H, Tubler T, Reichenspurner H, Grube E, Pascotto A, Franzen O, Mueller R, Low R, Bolling SF, Meinertz T, Schofer J. Six-month results of a repositionable and retrievable pericardial valve for transcatheter aortic valve replacement: The direct flow medical aortic valve. *J Thorac Cardiovasc Surg*. 2010;140:897-903
59. Willson AB, Rodes-Cabau J, Wood DA, Leipsic J, Cheung A, **Toggweiler S**, Binder RK, Freeman M, DeLarochelliere R, Moss R, Nombela-Franco L, Dumont E, Szummer K, Fontana GP, Makkar R, Webb JG. Transcatheter aortic valve replacement with the st. Jude medical portico valve: First-in-human experience. *J Am Coll Cardiol*. 2012;60:581-586
60. Binder RK, Schäfer U, Kuck KH, Wood DA, Moss RR, Leipsic J, **Toggweiler S**, Freeman M, Ostry AJ, Frerker C, Willson AB, Webb JG. Transcatheter aortic valve replacement with a new self-expanding transcatheter heart valve and motorized delivery system. *J Am Coll Cardiol Interv*. 2013;in press
61. Kempfert J, Rastan AJ, Beyersdorf F, Schonburg M, Schuler G, Sorg S, Mohr FW, Walther T. Trans-apical aortic valve implantation using a new self-expandable bioprosthesis: Initial outcomes. *Eur J Cardiothorac Surg*. 2011;40:1114-1119

8. Acknowledgments

This work and habilitation script would not have been possible without support from the following people I am indebted to:

Professor Dr. med. Thomas F. Lüscher

Director of Cardiology, University Hospital Zurich, Zurich, Switzerland

Being a mentor and a great clinical and academic teacher, Prof. Lüscher supported my research activities and career, and made my Fellowship in Interventional Cardiology at St. Paul's Hospital possible.

Professor Dr. John G. Webb

Head of Interventional Cardiology, St. Paul's Hospital, University of British Columbia, Vancouver, Canada

Prof. Webb is a pioneer in transcatheter aortic valve implantation. He supervised most of my research discussed in this cumulative habilitation. Through him, I learned how to perform the procedure safe and efficient and got involved with engineers that develop new transcatheter valve systems.

Professor Dr. med. Paul Erne

Head of Cardiology, Hospital Lucerne, Lucerne, Switzerland

My long-term mentor and clinical teacher. Without him, this habilitation script and my whole clinical and academic career would not have been possible.

Dr. Alexander B. Willson, Dr. Ronen Gurvitch, Dr. Ronnie K. Binder, and Dr. Melanie Freeman

Interventional Cardiology Fellows at St. Paul's Hospital, University of British Columbia, Vancouver, Canada.

It is important that each project has a leader, but research is not a one-man show. I had the pleasure to work with a group of highly skilled and motivated fellows. We were all excited of having the opportunity to work at St. Paul's Hospital.

My parents Franz and Vreni Toggweiler,

For all their love and patience and for giving me their academic interest to take with me.

My wife Nicole Mathys and my children Alissa Lucy and Ryan Stefan,

For supporting my academical activity and for understanding the long working days and extra hours in the evening and during the weekends.

9. Appendix

Appendix 1 **Stefan Toggweiler**, Robert H. Boone, Josep Rodés-Cabau, Karin H. Humphries, May Lee, Luis Nombela-Franco, Rodrigo Bagur, Alexander B. Willson, Ronald K. Binder, Ronen Gurvitch, Jasmine Grewal, Robert Moss, Brad Munt, Christopher R. Thompson, Melanie Freeman, Jian Ye, Anson Cheung, Eric Dumont, David A. Wood, John G. Webb.

Transcatheter Aortic Valve Replacement: Outcomes of Patients With Moderate or Severe Mitral Regurgitation. *J Am Coll Cardiol* 2012;**59**:2068-2074.

Appendix 2 Karin H. Humphries, **Stefan Toggweiler**, Josep Rodés-Cabau, Luis Nombela-Franco, Eric Dumont, David A. Wood, Alexander B. Willson, Ronald K. Binder, Melanie Freeman, May K. Lee, Min Gao, Mona Izadnegahdar, Jian Ye, Anson Cheung, John G. Webb.

Sex Differences in Mortality After Transcatheter Aortic Valve Replacement for Severe Aortic Stenosis. *J Am Coll Cardiol* 2012;**60**:882-886.

Appendix 3 Alexander B. Willson, John G. Webb, Troy M. LaBounty, Stephan Achenbach, Robert Moss, Miriam Wheeler, Christopher Thompson, James J. Min, Ronen Gurvitch, Bjarne L. Norgaard, Cameron J. Hague, **Stefan Toggweiler**, Ronald Binder, Melanie Freeman, Rohan Poulter, Steen Poulsen, David A. Wood, Jonathon Leipsic.

3-Dimensional Aortic Annular Assessment by Multidetector Computed Tomography Predicts Moderate or Severe Paravalvular Regurgitation After Transcatheter Aortic Valve Replacement. *J Am Coll Cardiol* 2012;**59**:1287-1294.

Appendix 4 **Stefan Toggweiler**, Ronen Gurvitch, Jonathon Leipsic, David A. Wood, Alexander B. Willson, Ronald K. Binder, Anson Cheung, Jian Ye, John G. Webb.

Percutaneous Aortic Valve Replacement: Vascular Outcomes With a Fully Percutaneous Procedure. *J Am Coll Cardiol* 2012;**59**:113-118.

Appendix 5 **Stefan Toggweiler**, Karin H. Humphries, May Lee, Ronald K. Binder, Robert R. Moss, Melanie Freeman, Jian Ye, Anson Cheung, David A. Wood, John G. Webb.

5-year Outcome After Transcatheter Aortic Valve Implantation. *J Am Coll Cardiol* 2013;**61**:413-419.