



**University of
Zurich**^{UZH}

**Zurich Open Repository and
Archive**

University of Zurich
University Library
Strickhofstrasse 39
CH-8057 Zurich
www.zora.uzh.ch

Year: 2009

Seizure-induced periorbital petechial rash

Roth, P ; Zumsteg, D

DOI: <https://doi.org/10.1159/000206824>

Posted at the Zurich Open Repository and Archive, University of Zurich

ZORA URL: <https://doi.org/10.5167/uzh-35511>

Journal Article

Published Version

Originally published at:

Roth, P; Zumsteg, D (2009). Seizure-induced periorbital petechial rash. *European Neurology*, 61(5):317.

DOI: <https://doi.org/10.1159/000206824>

Seizure-Induced Periorbital Petechial Rash

Patrick Roth Dominik Zumsteg

Department of Neurology, University Hospital Zurich, Zurich, Switzerland

A 58-year-old man was admitted after a generalized tonic-clonic seizure. The neurological examination was normal, except for bilateral periorbital, enoral and superior thoracic petechiae, which had only occurred after the seizure. The blood pressure, CT scan of the brain and routine laboratory were unremarkable.

Seizure-related petechial rash is a rare finding that might be helpful for the diagnosis of an epileptic event in the absence of other objective signs [1, 2]. It may occasionally show a predilection for the periorbital area, as in our case. The petechiae generally resolve spontaneously and do not need special treatment [3].

References

- 1 Reis JJ, Kaplan PW: Postictal hemifacial purpura. *Seizure* 1998;7:337–339.
- 2 Alcalay J, Ingber A, Sandbank M: Mask phenomenon: postemesis facial purpura. *Cutis* 1986;38:28.
- 3 Rubegni P, Fimiani M, De Aloe G, Andreassi L: Thoracocervicofacial purpura as the single manifestation of epileptic seizure. *J Neurol Neurosurg Psychiatry* 1998;65:365.



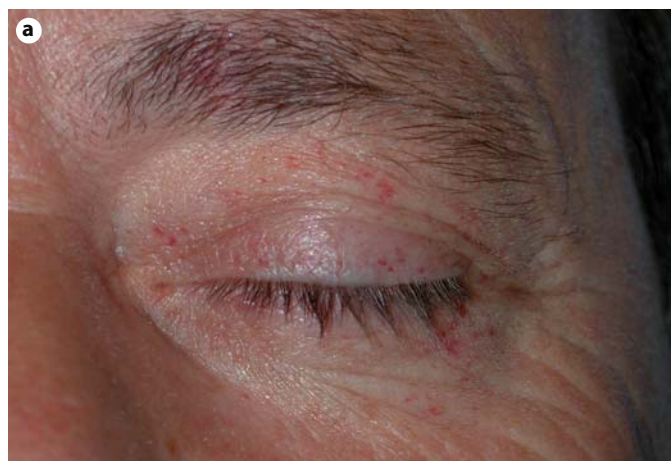

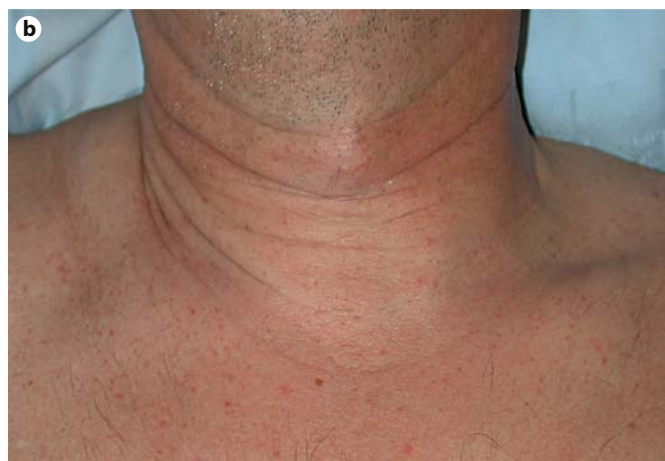

Fig. 1. Periorbital petechial rash (a) and symmetrically distributed petechiae at the superior thoracic aperture (b) that occurred after a generalized seizure.

KARGER

Fax +41 61 306 12 34
E-Mail karger@karger.ch
www.karger.com

© 2009 S. Karger AG, Basel
0014-3022/09/0615-0317\$26.00/0

Accessible online at:
www.karger.com/ene

Dr. Patrick Roth
Department of Neurology, University Hospital Zurich
Frauenklinikstrasse 26
CH-8091 Zurich (Switzerland)
Tel. +41 44 255 5511, Fax +41 44 255 4380, E-Mail patrick.roth@usz.ch

Color version available online