



**University of
Zurich^{UZH}**

**Zurich Open Repository and
Archive**

University of Zurich
University Library
Strickhofstrasse 39
CH-8057 Zurich
www.zora.uzh.ch

Year: 2005

Neuronal and nonneuronal quantitative BACE immunocytochemical expression in the entorhinohippocampal and frontal regions in Alzheimer's disease

Leuba, G ; Wernli, G ; Vernay, A ; Kraftsik, R ; Mohajeri, M H ; Saini, K D

Abstract: In this study, we quantitatively investigated the expression of beta-site amyloid precursor protein cleaving enzyme (BACE) in the entorhinohippocampal and frontal cortex of Alzheimer's disease (AD) and old control subjects. The semiquantitative estimation indicated that the intensity of BACE overall immunoreactivity did not differ significantly between AD and controls, but that a significantly stronger staining was observed in the hippocampal regions CA3-4 compared to other regions in both AD patients and controls. The quantitative estimation confirmed that the number of BACE-positive neuronal profiles was not significantly decreased in AD. However, some degeneration of BACE-positive profiles was attested by the colocalization of neurons expressing BACE and exhibiting neurofibrillary tangles (NFT), as well as by a decrease in the surface area of BACE-positive profiles. In addition, BACE immunocytochemical expression was observed in and around senile plaques (SP), as well as in reactive astrocytes. BACE-immunoreactive astrocytes were localized in the vicinity or close to the plaques and their number was significantly increased in AD entorhinal cortex. The higher amount of beta-amyloid SP and NFT in AD was not correlated with an increase in BACE immunoreactivity. Taken together, these data accent that AD progression does not require an increased neuronal BACE protein level, but suggest an active role of BACE in immunoreactive astrocytes. Moreover, the strong expression in controls and regions less vulnerable to AD puts forward the probable existence of alternate BACE functions.

DOI: <https://doi.org/10.1159/000083496>

Posted at the Zurich Open Repository and Archive, University of Zurich

ZORA URL: <https://doi.org/10.5167/uzh-49350>

Journal Article

Published Version

Originally published at:

Leuba, G; Wernli, G; Vernay, A; Kraftsik, R; Mohajeri, M H; Saini, K D (2005). Neuronal and non-neuronal quantitative BACE immunocytochemical expression in the entorhinohippocampal and frontal regions in Alzheimer's disease. *Dementia and Geriatric Cognitive Disorders*, 19(4):171-183.

DOI: <https://doi.org/10.1159/000083496>

Neuronal and Nonneuronal Quantitative BACE Immunocytochemical Expression in the Entorhinohippocampal and Frontal Regions in Alzheimer's Disease

Geneviève Leuba^a Gwenaëlle Wernli^a André Vernay^a Rudolf Kraftsik^b
M. Hasan Mohajeri^c Krishan D. Saini^c

^aCenter for Psychiatric Neuroscience and Service of Old Age Psychiatry, Department of Psychiatry-CHUV,

^bDepartment of Cell Biology and Morphology, University of Lausanne, Lausanne, and ^cDivision of Psychiatric Research, University of Zurich, Zurich, Switzerland

Key Words

Quantitative immunocytochemistry · β -Site amyloid precursor protein cleaving enzyme · Amyloid · Neurons · Astrocytes · Senile plaques · Neurofibrillary tangles · Entorhinal cortex · Frontal cortex · Hippocampus

Abstract

In this study, we quantitatively investigated the expression of β -site amyloid precursor protein cleaving enzyme (BACE) in the entorhinohippocampal and frontal cortex of Alzheimer's disease (AD) and old control subjects. The semiquantitative estimation indicated that the intensity of BACE overall immunoreactivity did not differ significantly between AD and controls, but that a significantly stronger staining was observed in the hippocampal regions CA3–4 compared to other regions in both AD patients and controls. The quantitative estimation confirmed that the number of BACE-positive neuronal profiles was not significantly decreased in AD. However, some degeneration of BACE-positive profiles was attested by the colocalization of neurons expressing BACE and exhibiting neurofibrillary tangles (NFT), as well as by a decrease in the surface area of BACE-positive profiles.

In addition, BACE immunocytochemical expression was observed in and around senile plaques (SP), as well as in reactive astrocytes. BACE-immunoreactive astrocytes were localized in the vicinity or close to the plaques and their number was significantly increased in AD entorhinal cortex. The higher amount of β -amyloid SP and NFT in AD was not correlated with an increase in BACE immunoreactivity. Taken together, these data accent that AD progression does not require an increased neuronal BACE protein level, but suggest an active role of BACE in immunoreactive astrocytes. Moreover, the strong expression in controls and regions less vulnerable to AD puts forward the probable existence of alternate BACE functions.

Copyright © 2005 S. Karger AG, Basel

Introduction

Alzheimer's disease (AD) is characterized by the extracellular deposition of a 4-kDa peptide of 40–42 aa, the β -amyloid peptide ($A\beta$). $A\beta$ is deposited into senile plaques (SP) and the relationship between SP, neurofibrillary tangles (NFT) and the pathogenic mechanism of AD

KARGER

Fax +41 61 306 12 34
E-Mail karger@karger.ch
www.karger.com

© 2005 S. Karger AG, Basel
1420–8008/05/0194–0171\$22.00/0

Accessible online at:
www.karger.com/dem

Geneviève Leuba
Center for Psychiatric Neuroscience and Service of Old Age Psychiatry
Department of Psychiatry-CHUV, University of Lausanne
CH–1008 Lausanne (Switzerland)
Tel. +41 21 6436320, Fax +41 21 6436340, E-Mail Genevieve.Leuba@hospvd.ch

is controversial. However, several lines of evidence indicate that A β deposit is involved at an early stage of the disease. A β is cleaved from the ubiquitous amyloid precursor protein (APP), sequentially by two secretases, first the β -secretase – producing an ectodomain of APP named APPs β and the C-terminal 99 amino acids of APP (C99) – then the γ -secretase, generating the C-terminus of A β . Mutations around the β - and γ -secretase cleavage site in APP lead to early-onset AD, probably due to an increased affinity of the secretases for the APP substrate [1].

The enzyme responsible for the main β -secretase cleavage has been identified and cloned. It corresponds to a membrane-bound aspartyl protease called β -site APP cleaving enzyme – BACE1 or BACE – also named Asp2 or Memapsin2 [2]. Another β -secretase, BACE2, has been isolated but the level of BACE2 mRNA is very low or almost undetectable in human and rat brain while higher in peripheral tissues [3]. It has been shown that BACE is the major β -secretase for generation of A β in neurons [4] and would thus represent the key enzyme initiating the formation of A β in the brain. However, no mutations or significant polymorphisms in the sequence of BACE gene have been found until now in different populations of AD patients [5–9], although the combination of BACE-specific allele and ApoE4 may slightly increase the risk of AD above that of ApoE4 alone [10]. Nevertheless, inhibition of BACE activity represents an attractive drug target for AD [11], as knockout mice are healthy despite lacking the primary β -secretase activity in the brain [12]. The lack of A β generation in the brain of BACE-deficient mice overexpressing the Swedish APP mutation suggests that the therapeutic BACE inhibition could reduce A β in the brain of AD patients [11].

The few studies on the BACE protein level, BACE mRNA and BACE enzymatic activity in human AD patients generally show an increase in BACE protein expression in the cerebral cortex of AD patients compared to controls [13, 14], an increase [14] or stable BACE transcription [15, 16], and an increase in BACE enzymatic activity in various areas and to various degrees [14, 17, 18]. However, only one paper studied the distribution and localization of BACE by immunocytochemical methods in the entorhinal cortex (EC) and hippocampus. It reveals both an increase in the CA1 region and a decrease in the EC [19].

While BACE inhibition is a promising drug target, its immunocytochemical expression needs to be further investigated with quantitative methods. Our study is the first presenting both a semiquantitative analysis of BACE immunoreactivity related to the amount of SP and NFT

in the hippocampus, the subiculum (SUB) and the EC, but also in the frontal cortex (FC), together with a quantitative study of BACE immunopositive profiles.

Materials and Methods

Brain Samples

Brain samples were collected from 12 AD patients, both sporadic AD and familial AD (FAD) (mean age: 77.5 years), and 16 age-matched controls (mean age: 72.8 years) without neurological disease (table 1). Brains were fixed in 10–15% formalin for 4 weeks and stored in 5% formalin. Tissue blocks were taken from the EC and from the hippocampal formation including dentate gyrus (DG) and regions 1–4 of Ammon's horn (CA1–4), as well as from the frontal cortex area 9 (FC9) or 10 (FC10) of Brodmann. Not all regions were available in all cases (table 1). Blocks were embedded in paraffin and serial 7- μ m-thick sections were generated. Alternate sections were used for BACE, A β and glial fibrillary acidic protein (GFAP) immunocytochemistry, and for the Gallyas silver iodide [20] method to detect NFT degeneration. Double immunocytochemical staining of BACE/A β and of GFAP/A β was also performed. Finally, a two-step protocol was used to visualize BACE immunocytochemistry and Gallyas staining on the same section.

Immunocytochemical Methods

BACE Immunocytochemical Staining

BACE immunocytochemical staining was performed using a polyclonal goat anti-BACE IgG raised against the human BACE1-specific amino acid sequence 485–501 (Chemicon International Inc. AB5488, dilution 1:2,500; no similarity to BACE2). A biotinylated rabbit antgoat (Dako Diagnostics AG E0466, dilution 1:300) was used as secondary antibody. The specificity of the BACE antibody is guaranteed by the firm for formalin-fixed paraffin-embedded sections and has been demonstrated both with Western blots and immunocytochemistry [21]. Immunocytochemistry also employed an avidin-biotin-peroxidase complex kit (ABC kit; Dako K0355; solutions A and B, dilution 1%) and normal rabbit serum (Dako X0902, dilution 1:10). Phosphate-buffered saline (PBS; 0.01 M and 0.1 M, pH 7.4) was used for rinsing and for dilution of 3,3'-diaminobenzidine (DAB; Sigma Aldrich Chemie D5637), which was employed for antibody revelation. PBSA (1% of albumin from bovine serum in PBS, 0.01 M, pH 7.4) was used for antibodies and ABC kit dilution.

Deparaffinized sections were permeabilized with 0.1% Triton X-100 in PBS 0.1 M for 15 min, rinsed 3 times in PBS 0.1 M. To reduce background, they were pretreated in 10% methanol and 0.3% H₂O₂ (30%) in PBS 0.1 M for 15 min and rinsed twice in water. To enhance immunocytochemical staining, they were put in buffered citric acid (0.01 M; pH 6.0) in the microwave (800 W) for 5 min. After rinsing twice in PBS 0.01 M (2 \times 2.5 min) and incubating for 10 min in normal rabbit serum (dilution 1:10), incubation with the first antibody (dilution 1:2,500) was carried out overnight at 4°C. After rinsing in PBS 0.01 M (2 \times 5 min), sections were incubated with the secondary antibody (dilution 1:300) for 1 h at room temperature. Sections were rinsed twice in PBS 0.01 M and incubated in a solution of ABC kit for 35 min at room temperature. After rinsing twice in PBS 0.01 M, staining was revealed for 10 min in 0.03% DAB and 0.015% H₂O₂ in PBS 0.01 M. Sections were rinsed twice in tap

Table 1. Description of cases and availability of material

Case	Sex	Age	PMD, h	Group	Cause of death	Region
1	M	30	12	C	myocardial infarct	FC10
2	M	48	10	C	myocardial infarct	Hipp/FC10
3	M	52	16	C	myocardial infarct	FC10
4	M	55	19	C	cardiac failure	FC10
5	M	71	38	C	pancreatic carcinoma	FC10
6	F	71	11	C	cardiac insufficiency	FC10
7	F	77	19	C	pulmonary embolism	Hipp
8	M	78	22	C	urinary bladder carcinoma	Hipp/FC9
9	M	78	28	C	bronchopneumonia	Hipp/FC9
10	M	78	24	C	thrombosis	FC10
11	M	84	<24	C	cachexia	FC10
12	F	84	30	C	myocardial infarct	Hipp/FC9
13	F	87	92	C	uterus carcinoma	Hipp
14	M	89	15	C	bronchopneumonia	FC9
15	F	90	61	C	myocardial infarct	Hipp
16	M	93	18	C	infection	FC10
17	M	55	18	FAD	coma	FC10
18	M	67	1	AD	bronchopneumonia	FC10
19	M	69	9	FAD	cardiac failure	Hipp/FC10
20	M	71	20	FAD	breathing failure	Hipp/FC10
21	M	71	20	AD	cachexia	FC10
22	F	80	21	AD	renal insufficiency	Hipp/FC9
23	F	80	–	AD	–	FC10
24	M	81	28	AD	bronchoaspiration	FC10
25	M	86	23	AD	bronchopneumonia	FC10
26	F	87	64	AD	cardiac insufficiency	Hipp/FC9
27	F	88	7	AD	cardiac insufficiency	Hipp/FC9
28	F	95	16	AD	myocardial infarct	Hipp/FC9

M = Male; F = female; C = control case; AD = Alzheimer's disease; FAD = familial Alzheimer's disease; PMD = postmortem delay; Hipp = hippocampal region including EC and SUB; FC9 = frontal area 9; FC10 = frontal area 10.

water, twice in water and counterstained with Mayer hematoxylin without citric acid for 1 min, then rinsed three times in tap water and counterstained in a Scott blue solution for 30 s. Sections were dehydrated and mounted with Pertex. For each batch of sections, control consisted of omitting primary antibody.

A β and GFAP Immunocytochemical Staining

A β immunocytochemical staining was performed using a monoclonal mouse anti-A β IgG raised against the human sequence 8–17 of the A β protein (Dako M0872, dilution 1:100) and a biotinylated rabbit antimouse (Dako E0413, dilution 1:300) as secondary antibody. Immunocytochemical staining of GFAP (principal intermediate filament of astrocytes) was detected using a polyclonal rabbit antihuman GFAP (Dako Z0334, dilution 1:1,500) and a biotinylated swine anti-rabbit immunoglobulin (Dako E0353, dilution 1:300) as secondary antibody. All sections were pretreated in methanol: H₂O₂ (97:3) for 10 min to reduce background, rinsed twice in water and only A β sections were put in 80% formic acid for 5 min to enhance immunocytochemical staining. After rinsing twice in water and twice in PBS 0.01 M, sections were incubated for 10 min in normal rabbit serum (A β) or normal swine serum 1:10 (GFAP) and then with primary antibody over night at 4°C. After rinsing in PBS 0.01 M (2 \times 5 min),

sections were incubated with the secondary antibody for 1 h at room temperature. Revelation, counterstaining and control were performed as above.

BACE/A β and GFAP/A β Double Immunocytochemical Staining

To reveal BACE, a peroxidase substrate (Novared kit, Vector Laboratories, Inc. SK-4800) was used. Then a nickel method was used to reveal the A β labeling, employing a solution of Tris buffer (0.1 M; pH 7.4) made of 0.016 M Trizma base and of 0.084 M Trizma-HCl in water, solution A made of 0.2% (NH₄)₂Ni(SO₄)₂ \times 6H₂O in Tris buffer, solution B made of 0.2% (NH₄)₂Ni(SO₄)₂ with 0.035% DAB in Tris buffer and solution C made of solution B plus 0.01% H₂O₂ (30%). Pretreatment was identical to pretreatment of the BACE method except for the citric acid bath replaced by the formic acid bath (due to the combination with A β immunocytochemical staining; see above) for 5 min at room temperature. To perform the first immunocytochemical staining, sections were incubated in normal rabbit serum (see above), then with the primary anti-BACE antibody at 4°C overnight, rinsed in PBS 0.01 M (2 \times 5 min) and incubated with the secondary antibody (dilution 1:300) for 1 h at room temperature. Sections were rinsed twice in PBS 0.01 M and incubated in a solution of the ABC kit for 35 min at room temperature.

After rinsing twice in PBS 0.01 *M*, sections were revealed using the peroxidase substrate Novared kit for 10 min. To perform the secondary staining, sections were rinsed twice in tap water, twice in water, twice in PBS 0.01 *M* and incubated in normal rabbit serum for 10 min (see above). Sections were incubated at 4 °C overnight with the primary anti-A β antibody (dilution 1:100), rinsed in PBS 0.01 *M* (2 \times 5 min) and incubated with the secondary anti-A β antibody (dilution 1:300) for 1 h at room temperature. After rinsing twice in PBS 0.01 *M*, sections were incubated in an ABC kit for 35 min at room temperature. Sections were rinsed twice in PBS 0.01 *M* and the peroxidase was revealed by conditioning in Tris buffer (twice) for 10 min, in solution A for 10 min, in solution B for 10 min and in solution C for 10 min. Counterstaining was performed as above. GFAP/A β double immunocytochemical staining was identical to BACE/A β double immunocytochemical staining. GFAP was labeled first (antibody's dilution 1:2,500), revealed with the Novared kit and A β was labeled afterwards (antibody's dilution 1:100), revealed using the nickel method.

BACE/Gallyas Two-Step Protocol

BACE immunocytochemistry was performed first as described for BACE simple immunocytochemical staining and photographs were taken at specific locations on humid unmounted sections; modified Gallyas silver iodide staining [20] with light green SF (Chroma-Gesellschaft no 1B211) counterstaining was performed on the same section and photographs were taken at the same locations, allowing detection of possible signal colocalization.

Semiquantitative Study and Statistical Analysis

BACE immunopositive neurons, A β SP, NFT and mature GFAP-positive astrocytes were estimated semiquantitatively under bright-field illumination using a Zeiss Axioplan microscope, at a magnification of \times 200, in all sampled regions, i.e. in all layers of EC, FC9 and FC10, as well as in DG, CA3–4 and CA1 regions of the hippocampus and in the SUB. The screening was performed by 2 independent people using at least 12 fields on 2–3 different sections in each region and in each brain. In addition, each observer performed screenings twice in order to check his own observations. Estimations were comparable, taking into account both the amount of stained elements and the intensity of the staining. Tables 3 and 4 indicate that they varied from 0 (no staining) to + (weak staining), ++ (medium staining), +++ (strong staining) and ++++ (very strong staining). For data analysis, these semiquantitative estimations were graded from 0 to 4 (fig. 2). We have recently used this method to quantify LMO4 protein immunoreactivity in Alzheimer brains [22].

Data were analyzed with the help of a statistical analysis package SAS [23]. Explanatory data analysis included a box-plot representation of the estimations of BACE immunocytochemical staining, A β -stained SP, Gallyas-marked NFT and GFAP-reactive astrocytes (fig. 2). A nonparametric test such as Kruskal-Wallis variance analysis was used to compare groups and a Spearman correlation analysis was performed between parameters.

Quantitative Study and Statistical Analysis

In addition to the semiquantitative analysis, BACE immunopositive profiles were quantified with an image analysis system in a column of cortex from the EC and from the FC10.

Morphometry was performed using a Zeiss/Kontron image analysis system. This system has a stage with stepping motors for the 3 axes and a video camera for image capture (512 \times 512 pixels). The histo-

logical section can be moved under program control in order to scan the whole cortical depth along columns going perpendicularly from pia to white matter. For the best acuity, each individual field was viewed at a magnification of \times 125 for EC, which made the counting window 448 μ m wide and 324 μ m high, and at a magnification of \times 250 for FC, which made the counting window 227 μ m wide and 163 μ m high. Three cortical columns were screened in EC and FC10, depending on the available material (table 1). We quantified the number of BACE well-marked neuronal profiles, corresponding to complete cells in the section, using a semiautomatic threshold procedure, based on the optical density of neuronal profiles. The optical density corresponded to the intensity of the transmitted light and was measured on a scale going from 0 (100% transmitted light) to 255 (0% transmitted light) for each pixel. The profile segmentation was performed in an interactive way, including the possibility of visual correction by the user (elimination of artifacts or separation of fused profiles). Criteria of object inclusion were the shape and the size of the neuronal perikarya, as well as a strong immunoreactive status. Parameters such as the position of the neuronal profile in the column and the neuronal surface area were measured by means of our specifically designed software. In parallel, we quantified the number of BACE-immunonegative neurons – including very weakly marked neurons – as well as the number of BACE-immunopositive typical reactive astrocytes. Knowing the surface of the cortical column, we calculated the number of cellular profiles per square millimeter of cortex (densities), in 7- μ m-thick sections (table 4). Indeed, the number of profiles reflects the number of neurons in sections of similar thickness treated with similar procedures. Data were analyzed with the help of the statistical analysis package [23]. As the distributions of densities or surface areas of neuronal profiles did not always fulfill criteria for normality, differences in the densities of neuronal profiles between AD and controls were analyzed with a Kruskal-Wallis non-parametric test and the distribution of surface areas with a χ^2 test.

Results

BACE Protein Immunoreactivity in Control and AD Brains

BACE immunostaining was present in the control brains in all regions examined (fig. 1A–F). It was mainly specific for the neuronal cell bodies and did not mark glial or endothelial cells except in some localizations, where reactive astrocytes with fibrillary prolongations could be observed. The neuronal staining appeared intracytoplasmic, making a ring around the nucleus and often at the basis of the dendrites, which was clearly shown by the blue counterstaining of the nucleus. In the SUB and in the EC, most neurons were marked, but the staining was particularly strong in EC layers 2 and 5. In the hippocampus, all subdivisions were marked including the DG, but the region CA3–4 exhibited the strongest staining, followed by the region CA1. In the FC, BACE staining was present in both available areas 9 and 10 and the intensity was qualitatively similar to that in other regions. Semiquanti-

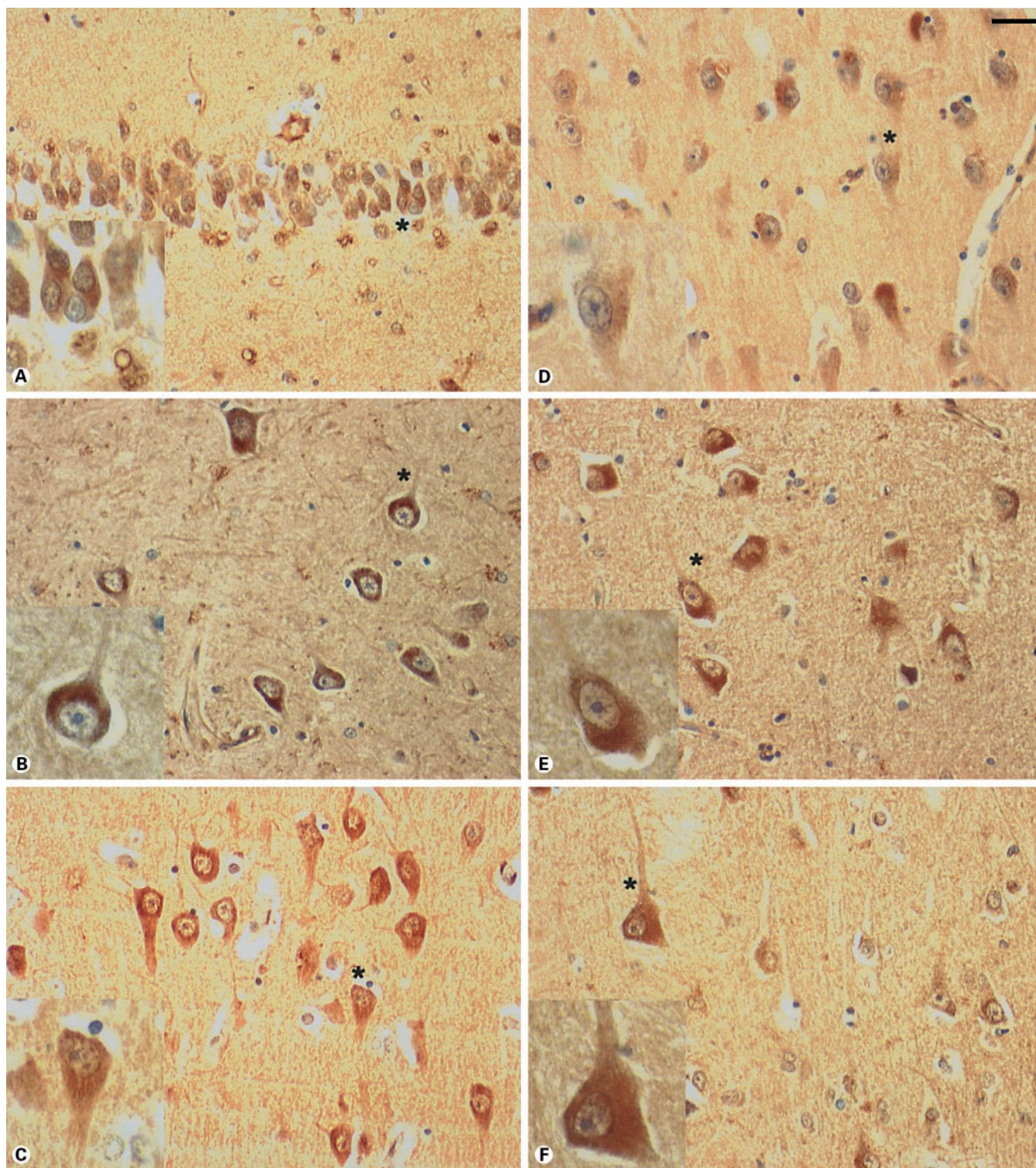

Fig. 1. Photomicrographs of 7- μ m paraffin sections showing BACE immunocytochemical staining with anti-BACE (Chemicon AB5488, dilution 1:2,500) in 6 different regions of control brains. Counter-staining with Mayer hematoxylin and Scott blue. **A** Case No. 15 (table 1): DG. **B** Case No. 8: CA3–4. **C** Case No. 13: CA1. **D** Case

No. 12: SUB. **E** Case No. 8: layer 2 of EC. **F** Case No. 8: layer 5 of FC; inserts show magnification of one neuron in each case (asterisk). Immunocytochemical staining – clearly cytoplasmic – is the strongest in the region CA3–4 (see also fig. 2). Scale: 50 μ m; insert: 25 μ m.

Table 2. Semiquantitative estimation of BACE immunostaining in the entorhinohippocampal region

Case	Sex	Age	Group	DG				CA3-4				CA1				SUB				EC			
				BACE	SP	NFT	GFAP	BACE	SP	NFT	GFAP	BACE	SP	NFT	GFAP	BACE	SP	NFT	GFAP	BACE	SP	NFT	GFAP
2	M	48	C	++	0	0	0	++++	0	0	++	+++	0	0	0	+++	0	0	0	+++	0	0	0
7	F	77	C	+	0	0	0	+++	0	0	++	++	0	0	0	+	0	0	0	+++	0	0	0
8	M	78	C	++	0	0	0	++++	0	0	++++	++	0	0	0	++	0	0	0	++	0	0	0
9	M	78	C	++	0	0	0	+++	0	0	++++	0	0	0	+	0	0	0	0	++	0	+	++
12	F	84	C	++	0	0	0	++++	0	0	++++	+++	0	+	0	++	0	+	0	++	+	+++	+
13	F	87	C	++	0	0	0	+++	0	0	+++	+++	0	0	0	+++	0	0	0	+++	0	++	0
15	F	90	C	++	0	0	0	++++	0	0	+++	++++	0	0	0	++	0	0	0	+++	0	+	0
19	M	69	FAD	++	+	0	0	++++	++	+	+++	++	++	++	0	++	0	++++	++	++	+	+++	++
20	M	71	FAD	0	0	0	0	+	++	++	++++	++	0	+	++++	+	++	+++	++++	0	++	+++	++++
22	F	80	AD	++	0	0	0	++++	0	+	++++	+++	+	+++	0	++	0	++++	+	++	++	+++	++
26	F	87	AD	++	0	0	0	+++	0	0	++++	++	0	++	++	++	0	++++	+++	++	++	++	++
27	F	88	AD	+	0	0	0	+++	+	0	+++	+++	+	0	0	+++	++	++	0	++	+++	++	+
28	F	95	AD	+	0	0	0	++++	0	0	+++	++	+	++	++	++	++	++++	++	++	+++	++	++

M = Male; F = female; C = control case; BACE = immunostaining with the polyclonal antibody goat anti-BACE; SP = senile plaques immunostained with the monoclonal antibody mouse anti-A β ; NFT = neurofibrillary tangles stained with the Gallyas method; GFAP = immunostaining with the polyclonal antibody rabbit antihuman glial fibrillary acidic protein. Semiquantitative estimation data, taking into account both the intensity of staining and the number of stained elements, were graded as 0 = no staining; + = weak; ++ = medium; +++ = strong; ++++ = very strong.

tative data from areas 9 and 10 were pooled (table 3; fig. 2)

The overall staining estimation, taking into account both the staining intensity and the number of stained elements, was not markedly different in control cases from different ages (tables 2, 3), meaning that aging alone does not affect the amount of intraneuronal BACE expression in the studied regions. Similarly, the semiquantitative estimation of BACE immunostaining revealed no marked differences between AD and control brains in any of the regions (tables 2, 3). Kruskal-Wallis analysis confirmed that there were no statistically significant differences between control and AD brains. In both controls and AD patients, greater BACE expression was found in the region CA3-4 compared to other regions (controls: $p = 0.001$; AD patients: $p = 0.03$). Thus, the global neuronal BACE expression did not change in AD, with, however, a trend to lower values for EC, where the probability ($p = 0.056$) was just at the limit of significance.

BACE Protein Immunoreactivity in Relation to SP and NFT

We observed – rarely in old controls, mainly in AD entorhinohippocampal regions – BACE expression in the SP as well as in reactive astrocytes (fig. 3A–C). Using either simple staining with the anti-BACE antibody (fig. 3A) or double staining with both anti-BACE and anti-A β antibodies (fig. 3B), we could observe that BACE expression was localized in the periphery of the plaque,

while the center was strongly positive for A β . There were two different types of SP, with the periphery showing either diffuse BACE reactivity or intermingled A β and BACE reactivity. In addition, reactive BACE-positive astrocytes were also observed at the border of the plaque (fig. 3B). When using a GFAP antibody, similar features were observed, with strong GFAP staining at the periphery of many SP and GFAP-positive astrocytes at the border of SP (fig. 3C).

SP stained with anti-A β and NFT marked with Gallyas were estimated semiquantitatively on sections adjacent to BACE staining estimation (tables 2, 3; fig. 2). Kruskal-Wallis analysis indicated that the increase in SP estimation in AD compared to control cases was statistically significant in all regions except in DG (EC: $p = 0.003$; SUB: $p = 0.001$; CA1: $p = 0.001$; CA3-4: $p = 0.004$; FC: $p < 0.001$). The amount of NFT was also increased in a statistically significant way in all AD regions except in DG (EC: $p = 0.02$; SUB: $p = 0.002$; CA1: $p = 0.005$; CA3-4: $p = 0.001$; FC: $p < 0.001$). In addition, taking into account anatomical landmarks such as capillaries on two adjacent sections permitted to detect that BACE immunostaining and NFT degeneration often concerned similar neuronal populations. In several entorhinohippocampal localizations, but mainly in the SUB, neurons expressing BACE immunocytochemistry were also marked for NFT degeneration. Further, using a two-step procedure for double-labeling on the same section (see Materials and Methods) ascertained that they were exactly the same neurons

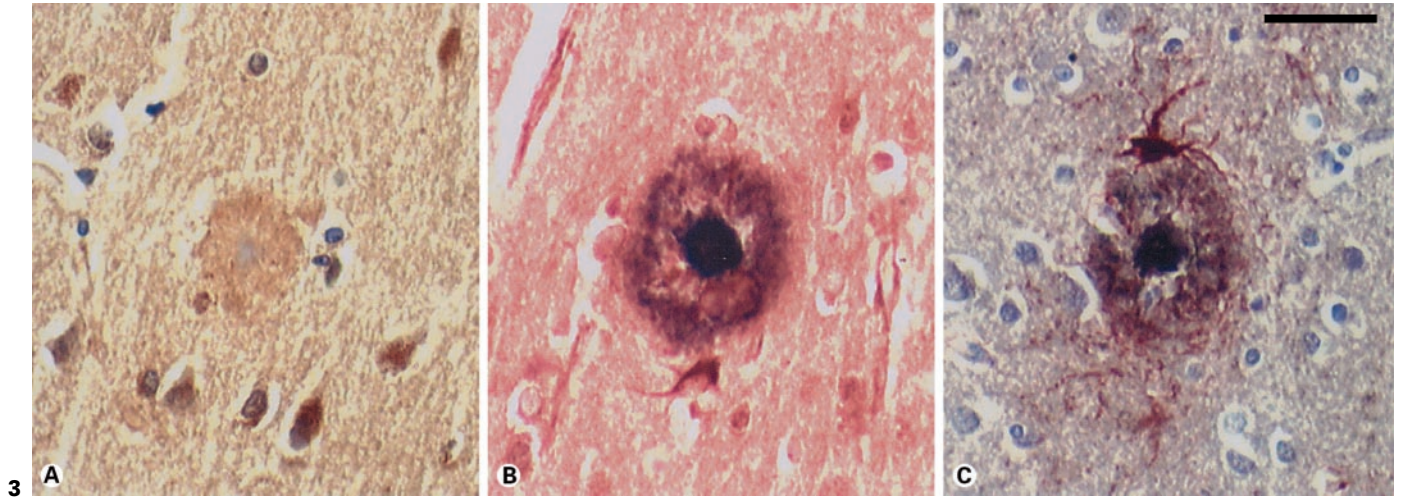

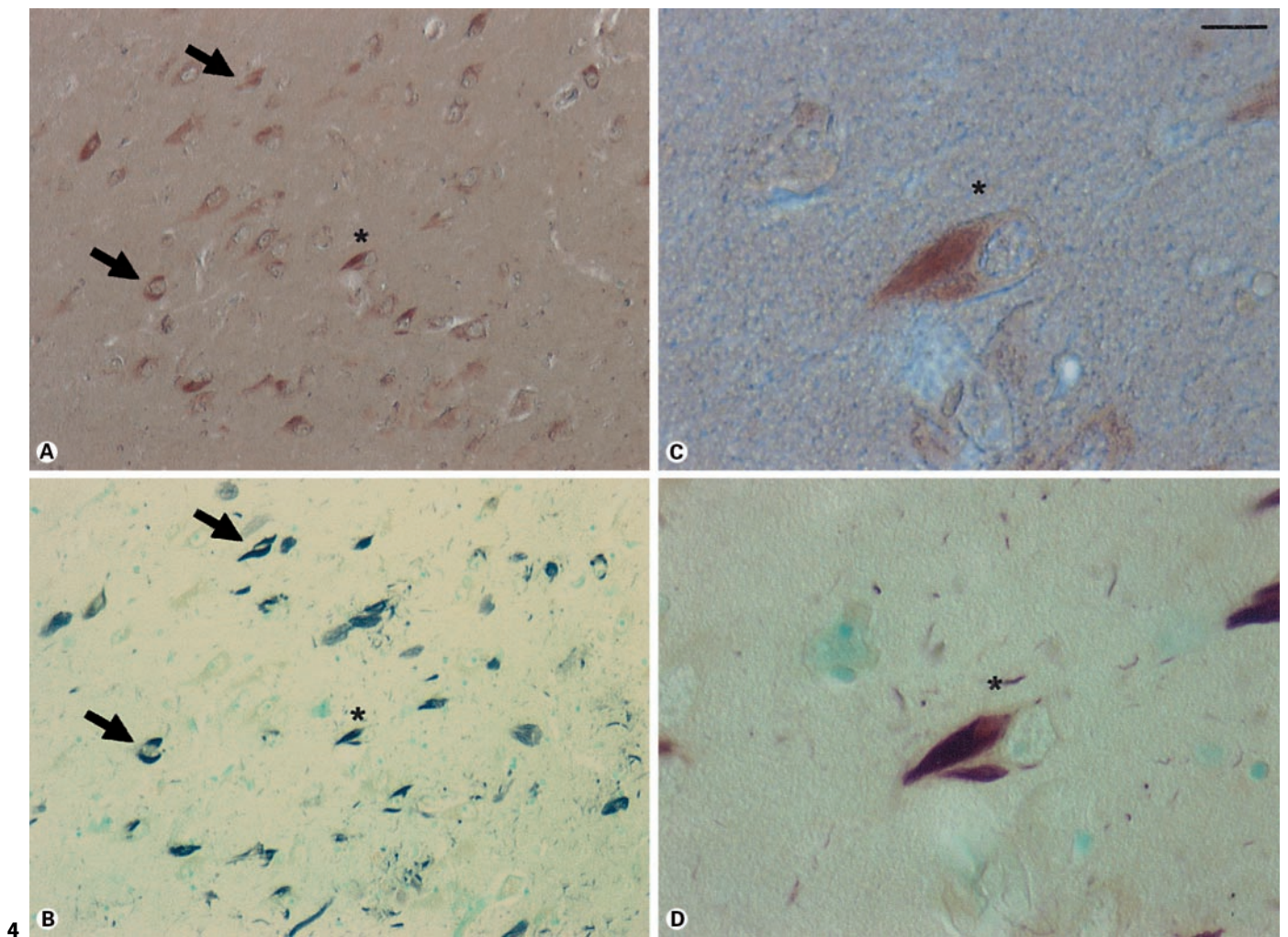

Table 4. Mean (\pm SD) number of cellular profiles per square millimeter of cortex in 7- μ m sections

		Neurons BACE+	Neurons BACE-	Total neurons	Astrocytes BACE+
Entorhinal cortex	C	98.4 \pm 27.4	38.4 \pm 9.8	136.9 \pm 35.7	9.9 \pm 4.7
	AD	82.5 \pm 10.1	16.3 \pm 17.7	98.7 \pm 25.0	74.7 \pm 112.6
Frontal cortex (area 10)	C	182.2 \pm 37.6	81.8 \pm 20.1	264.0 \pm 47.4	7.1 \pm 6.2
	AD	188.5 \pm 51.7	104.2 \pm 50.0	292.8 \pm 83.4	9.8 \pm 8.0

C = Control cases. In the EC, the difference between AD patients and controls is statistically significant only for the number of BACE-negative neuronal profiles ($p = 0.037$) and for the number of BACE-positive astrocytes ($p = 0.005$). In the FC, there are no significant differences.

(fig. 4A–D). Thus, neurons expressing BACE do degenerate in the course of AD, or in other words, degenerating neurons still express intracytoplasmic BACE. Finally, regarding the semiquantitative estimation of GFAP staining, Kruskal-Wallis analysis indicated that in all regions except DG and CA3–4, GFAP expression was significantly higher in AD patients than in controls (EC: $p = 0.007$; SUB: $p = 0.003$; CA1: $p = 0.041$; FC: $p = 0.001$).

We tested the possible correlation between BACE immunostaining and the degree of NFT degeneration or SP deposition in pooled aged controls and AD patients, using a nonparametric Spearman correlation. No significant positive correlation was found between neuronal BACE

expression and the amount of amyloid SP, NFT or GFAP staining. A significant positive correlation between the amount of SP and NFT degeneration was found in all regions except DG (EC: $R = 0.63$, $p = 0.021$; SUB: $R = 0.079$, $p = 0.001$; CA1: $R = 0.77$, $p = 0.002$; CA3–4: $R = 0.89$, $p < 0.001$; FC: $R = 0.81$, $p < 0.001$).

Quantitative Analysis

For quantitative analysis, only EC and FC10 have been taken into account. The number of BACE-positive (strong staining) and BACE-negative (no or very weak staining) neuronal profiles were calculated per square millimeter (see Materials and Methods) and similar data were obtained for BACE-positive reactive astrocytes (table 4). Variations between controls and AD patients were analyzed with a Kruskal-Wallis test. In EC, we observed lower neuronal values in AD patients compared to controls. However, the difference was statistically significant only for BACE-negative neuronal profiles ($p = 0.037$), not for BACE-positive neuronal profiles. The total number of profiles was decreased, but the difference was at the limit of significance ($p = 0.057$). In FC, the densities of BACE-positive, BACE-negative and total neuronal profiles were almost similar and differences were not statistically significant. An interesting feature was the presence of a very high number of BACE-positive reactive astrocytes in EC of AD cases, about 7 times more than in controls ($p = 0.005$), but this was not the case in FC10 (see Discussion). Densities for BACE-positive profiles were also analyzed separately at three different cortical levels corresponding roughly to superficial, medium and deep layers, but Kruskal-Wallis analysis indicated no significant difference between AD patients and controls in the different layers (data not shown). However, there was a significant difference in the surface area frequency distribution of BACE-positive neu-

Fig. 3. Photomicrographs of 7- μ m paraffin sections showing SP in one 84-year-old control (case 12, EC, layer 2; table 1). **A** SP is marked with anti-BACE antibody revealed with DAB; the center is not marked. **B** SP is marked with anti-BACE antibody revealed with Novared, combined with anti-A β revealed with the nickel method; the center is obviously A β positive, while the periphery indicates both BACE and A β positivity; in addition, an astrocyte is clearly BACE positive. **C** SP marked with anti-GFAP antibody revealed with Novared, combined with anti-A β revealed with the nickel method; again the center is obviously A β positive, while the periphery indicates GFAP staining and a reactive positive astrocyte. All sections were counterstained with hematoxylin and Scott blue. Scale = 50 μ m.

Fig. 4. Photomicrographs of 7- μ m paraffin sections showing BACE staining in NFT following a two-step protocol. **A**, **C** SUB marked with anti-BACE antibody revealed with DAB in case 22 (table 1). **B**, **D** SUB stained with Gallyas and light green counterstaining on the same section. **A**, **B** Scale: 100 μ m. **C**, **D** Scale: 25 μ m. Neurons marked with an arrow or asterisk demonstrate clearly that BACE staining is present together with NFT degeneration; the neuron with an asterisk is enlarged in **C** and **D** and shows that BACE immunocytochemical staining seems to parallel NFT degeneration fibrils.

ronal profiles between AD and control cases. A χ^2 test demonstrated more small neuronal profiles than expected in AD compared to controls in the superficial, medium and deep layers of both EC and FC10 ($p < 0.001$).

Discussion

Our data have shown that the immunoexpression of the β -secretase enzyme, BACE, is not increased in vulnerable brain neurons of the entorhinohippocampal regions of AD brains, or in pyramidal neurons of the FC. In addition, BACE expression is strong in CA3–4 pyramidal neurons and present to a lesser degree in granular neurons of the DG, less vulnerable to the neurodegeneration process. Our semiquantitative analysis indicated that in all regions examined, the level of expression was similar for control and AD cases, while the only statistically significant difference was between regions, with a higher BACE expression in CA3–4 for both control and AD groups. However, data in the EC reached the limit of significance and we performed a quantitative analysis of BACE-positive neuronal profiles in EC compared to FC10. Although the estimated mean number of neuronal BACE-positive profiles per square millimeter of cortex was lower in EC of AD cases compared to controls, the results were not statistically significant and confirmed the semiquantitative analysis. As the mean values for BACE-negative and total numbers of profiles were also decreased, this phenomenon is probably due to neuronal loss, which has been clearly demonstrated in AD EC [24]. Degeneration of BACE neuronal profiles was further attested in our data, by their smaller surface area in AD compared to controls and by the localization of BACE in NFT degenerating neurons marked by Gallyas argentation. Another study established that the density of BACE immunoreactivity was significantly decreased in EC of AD cases, while it was not changed in CA4 and SUB, and increased only in CA1 [19], partially in agreement with our estimations. But to our knowledge, our study is the first showing unchanged numbers of BACE neuronal profiles per square millimeter of cortex in EC and FC. Quantification of BACE mRNA showed no significant change in hippocampal sections of AD brains [15, 16], suggesting an equally stable level of protein, although a recent paper indicated some increase [14]. Other studies showed increased BACE expression in AD cerebral cortex by Western blots [13, 14] and/or increased BACE enzymatic activity in the temporal cortex or other regions [14, 17, 18], as well as in normal aging of several species [25].

However, these studies do not distinguish between neuronal BACE profiles and BACE expression in and around SP or in reactive astrocytes. While the EC begins to lose neurons in early AD [24], the temporal cortex appears damaged with progressing AD [26]. Therefore, a raise in BACE enzymatic activity may be explained by increased activity in surviving neurons, or by a glial upregulation, which has not been studied by the authors [17]. In our data, the number of BACE-positive reactive astrocytes in EC has been found highly increased in AD, thus influencing the overall immunoreactivity.

Altered processing of APP is considered a key event in the pathological cascade of AD and BACE is critical in A β biosynthesis, leading to amyloid deposits and SP. BACE has been shown in almost all cellular compartments where APP is found [27], with a maximal activity located within the lumen of acidic intracellular compartments [11]. This may favor the catalytic activity required for A β formation and suggests a positive correlation between the enzymatic expression of BACE and A β deposit [14, 25]. We observed no positive correlation between the immunocytochemical expression of BACE and A β deposit in our cases, but this does not contradict a possible raise in enzymatic activity. Other authors have shown that if BACE activity increased with age, the BACE protein level was unchanged [25]. Interestingly, among the examined structures, the CA3–4 subdivision of the hippocampus has the strongest BACE expression and shows little or no SP and NFT, in spite of many reactive astrocytes. This implies the existence of other functions for BACE than APP processing in humans, in agreement with observations showing that BACE had probably other physiological substrates in cell lines [28]. In FC pyramidal neurons, BACE is also present, without concomitant severe degeneration. Similar BACE staining in intact brain regions was reported by the authors cited above, questioning the role of BACE in healthy neurons.

Altogether, our results suggest that the BACE neuronal level is not the limiting factor in the pathological cascade leading to A β deposit in humans. This appears similar in mice, where no differences in BACE expression were observed between normal and transgenic lines overexpressing APP [29–32]. On the other hand, transgenic mice expressing human BACE showed increased amyloidogenic processing of APP, as demonstrated by increased levels of A β 40 and A β 42, suggesting that the rate-limiting cleavage in the generation of A β was regulated by BACE [32]. Besides, BACE knockout mice have been healthy [12] and BACE knockout mice overexpressing Swedish APP had no A β in the brain, leading to the proposal of a therapeutic

BACE inhibition, aimed to reduce A β in the brain of AD patients [11]. Recently, double transgenic mice, BACE knockout and overexpressing human APP, showed behavioral and electrophysiological rescue correlated with a dramatic decrease in A β deposit [33], further validating BACE inhibition as a therapeutic target. As normal astrocytes exhibit little β -secretase activity [11], the presence of BACE in reactive AD astrocytes – also marked by GFAP – constitutes an intriguing phenomenon, already observed in aged APP transgenic mice [31, 34, 35]. In double transgenic mice, overexpressing both BACE and its substrate APP, BACE-reactive astrocytes were associated with an accelerated amyloid plaque formation [35]. In our data, positive astrocytes were often in the vicinity of A β SP, mainly in the entorhinohippocampal region, suggesting a direct link between SP formation and induction of BACE expression in reactive astrocytes in human. Indeed, under chronic but not acute experimental stress, astrocytes, contrarily to microglial cells, appear to express BACE, which simulates Alzheimer long-term degeneration [34]. A critical step in neurodegeneration seems to be reached when pathological glial activation includes astrocytes in addition to microglia [36]: differentiated reactive astrocytes no longer appear to be able to control microglial nitric oxide production, leading to the production of neurotoxic peroxynitrates, or to maintain extracellular ion homeostase, favoring excitotoxicity. The whole neuronal microenvironment may be troubled, contributing to oxidative stress, the latter being able in turn to increase BACE neuronal production or activity [37].

Finally, the exact mechanism leading to neurodegeneration in sporadic AD is still unknown. Within the dominant conceptual framework of the A β cascade, one should certainly reconsider the competition between β -secretase amyloidogenic and α -secretase nonamyloidogenic cleavage [38]. A pathway involving sumoylation regulating α -mediated versus β -mediated cleavage of APP has been described [39] and puts emphasis on targeting the stimulation of α -secretase as a possible drug to reduce A β . So far, the expression of α -secretase has not been considered predominant in the cascade. But a decrease in α -secretase activity has been shown in the temporal cortex of AD patients without concomitant decrease in immunocytochemical expression [18], while a curious increase in α -secretase mRNA has been shown in AD hippocampus and cerebellum, without relationship to the severity of damage [15]. Yet, modulation of the competition between α - and β -secretase activities for the APP substrate has to be studied in greater details, as in both mice and humans they are colocalized in cortical neurons, together with

APP [40]. The total A β deposit, however, largely depends on A β clearance and degradation, under the influence of factors such as ApoE, α_2 -macroglobulin or insulin-degrading enzyme among others [41]. Against the view of A β as a major causative factor in AD, several papers have described A β deposits in the brain of old controls without dementia [42, 43], but others seem to indicate a correlation between A β deposit and cognitive decline [44, 45]. Further, it has been shown that immunization is able to clear A β from the brain of AD patients [46] and that immunized patients generating antibodies against A β exhibit a slower cognitive decline [47]. Other authors see the production of A β peptide, A β 40 particularly, as a critical requirement for the viability of central neurons, as the presence of A β prevented the toxicity of β - and γ -secretase inhibitors on neuronal cell cultures [48]. In addition, APP processing seems to be involved in synaptic function, with endogenous A β participating in a feedback control of neuronal activity [49]. Therefore, in spite of already existing statin-based peptidomimetic inhibitors of β -secretase [50, 51], the modulation of endogenous A β under the control of secretases should be foreseen with some caution with regard to possible known and unknown side effects. Our study shows that the level of BACE protein expression is not necessarily linked to A β formation but is increased in activated astrocytes from AD brains. Further, strong BACE expression in healthy neurons suggests alternate unknown functions.

Acknowledgments

We thank Prof. P. Magistretti, Prof. P. Giannakopoulos and Dr. M. Gaillard for supporting our work.

References

- Hardy J, Selkoe DJ: The amyloid hypothesis of Alzheimer's disease: Progress and problems on the road to therapeutics. *Science* 2002;297:353–356.
- Vassar R, Bennett BD, Babu-Khan S, Kahn S, Mendiaz EA, Denis P, Teplow DB, Ross S, Amarante P, Loeloff R, Luo Y, Fisher S, Fuller J, Edenson S, Lile J, Jarosinski MA, Biere AL, Curran E, Burgess T, Louis JC, Collins F, Treanor J, Rogers G, Citron M: β -Secretase cleavage of Alzheimer's amyloid precursor protein by the transmembrane aspartic protease BACE. *Science* 1999;286:735–741.
- Bennett BD, Babu-Khan S, Loeloff R, Louis JC, Curran E, Citron M, Vassar R: Expression analysis of BACE2 in brain and peripheral tissues. *J Biol Chem* 2000;275:20647–20651.
- Cai H, Wang Y, McCarthy D, Wen H, Borchelt DR, Price DL, Wong PC: BACE1 is the major beta-secretase for generation of Abeta peptides by neurons. *Nat Neurosci* 2001;4:233–234.
- Murphy T, Yip A, Brayne C, Easton D, Evans JG, Xuereb J, Cairns N, Esiri MM, Rubinstein DC: The BACE gene: Genomic structure and candidate gene study in late-onset Alzheimer's disease. *Neuroreport* 2001;12:631–634.
- Nowotny P, Kwon JM, Chakraverty S, Nowotny V, Morris JC, Goate AM: Association studies using novel polymorphisms in BACE1 and BACE2. *Neuroreport* 2001;12:1799–1802.
- Nicolaou M, Song YQ, Sato CA, Orlacchio A, Kawarai T, Medeiros H, Liang Y, Sorbi S, Richard E, Rogaev EI, Moliaka Y, Bruni AC, Jorge R, Percy M, Duara R, Farrer LA, Georg-Hyslop P, Rogaeva EA: Mutations in the open reading frame of the beta-site APP cleaving enzyme (BACE) locus are not a common cause of Alzheimer's disease. *Neurogenetics* 2001;3:203–206.
- Cruts M, Dermaut B, Rademakers R, Roks G, Van den BM, Munteanu G, Van Duijn CM, Van Broeckhoven C: Amyloid beta secretase gene (BACE) is neither mutated in nor associated with early-onset Alzheimer's disease. *Neurosci Lett* 2001;313:105–107.
- Liu HC, Leu SJ, Chang JG, Sung SM, Hsu WC, Lee LS, Hu CJ: The association of beta-site APP cleaving enzyme (BACE) C786G polymorphism with Alzheimer's disease. *Brain Res* 2003;961:88–91.
- Gold G, Blouin JL, Herrmann FR, Michon A, Mulligan R, Duriaux SG, Bouras C, Giannakopoulos P, Antonarakis SE: Specific BACE1 genotypes provide additional risk for late-onset Alzheimer disease in APOE varepsilon4 carriers. *Am J Med Genet* 2003;119B:44–47.
- Vassar R: Beta-secretase (BACE) as a drug target for Alzheimer's disease. *Adv Drug Deliv Rev* 2002;54:1589–1602.
- Roberds SL, Anderson J, Basi G, Bienkowski MJ, Branstetter DG, Chen KS, Freedman SB, Frigon NL, Games D, Hu K, Johnson-Wood K, Kappenman KE, Kawabe TT, Kola I, Kuehn R, Lee M, Liu W, Motter R, Nichols NF, Power M, Robertson DW, Schenk D, Schoor M, Shopp GM, Shuck ME, Sinha S, Svensson KA, Tatsuno G, Tintrup H, Wijsman J, Wright S, McConlogue L: BACE knockout mice are healthy despite lacking the primary beta-secretase activity in brain: Implications for Alzheimer's disease therapeutics. *Hum Mol Genet* 2001;10:1317–1324.
- Holsinger RM, McLean CA, Beyreuther K, Masters CL, Evin G: Increased expression of the amyloid precursor beta-secretase in Alzheimer's disease. *Ann Neurol* 2002;51:783–786.
- Li R, Lindholm K, Yang LB, Yue X, Citron M, Yan R, Beach T, Sue L, Sabbagh M, Cai H, Wong P, Price D, Shen Y: Amyloid beta peptide load is correlated with increased beta-secretase activity in sporadic Alzheimer's disease patients. *Proc Natl Acad Sci USA* 2004;101:3632–3637.
- Gatta LB, Albertini A, Ravid R, Finazzi D: Levels of beta-secretase BACE and alpha-secretase ADAM10 mRNAs in Alzheimer hippocampus. *Neuroreport* 2002;13:2031–2033.
- Preece P, Virley DJ, Costandi M, Coombes R, Moss SJ, Mudge AW, Jazin E, Cairns NJ: Beta-secretase (BACE) and GSK-3 mRNA levels in Alzheimer's disease. *Brain Res Mol Brain Res* 2003;116:155–158.
- Fukumoto H, Cheung BS, Hyman BT, Irizarry MC: Beta-secretase protein and activity are increased in the neocortex in Alzheimer disease. *Arch Neurol* 2002;59:1381–1389.
- Tyler SJ, Dawbarn D, Wilcock GK, Allen SJ: Alpha- and beta-secretase: Profound changes in Alzheimer's disease. *Biochem Biophys Res Commun* 2002;299:373–376.
- Sun A, Koelsch G, Tang J, Bing G: Localization of beta-secretase memapsin 2 in the brain of Alzheimer's patients and normal aged controls. *Exp Neurol* 2002;175:10–22.
- Gallyas F: Silver staining of Alzheimer's neurofibrillary changes by means of physical development. *Acta Morphol Acad Sci Hung* 1971;19:1–8.
- Kamal A, Almenar-Queralt A, LeBlanc JF, Roberts EA, Goldstein LS: Kinesin-mediated axonal transport of a membrane compartment containing beta-secretase and presenilin-1 requires APP. *Nature* 2001;414:643–648.
- Leuba G, Vernay A, Vu D, Walzer C, Belloir B, Kraftsik R, Bouras C, Savioz A: Differential expression of LMO4 protein in Alzheimer's disease. *Neuropathol Appl Neurobiol* 2004;30:57–69.
- SAS Institute Inc: SAS/GRAPH Software: Reference, vol 1, ed 1. Cary, SAS Institute, 1990.
- Gomez-Isla T, Price JL, McKeel DW, Morris JC, Growdon JH, Hyman BT: Profound loss of layer II entorhinal cortex neurons occurs in very mild Alzheimer's disease. *J Neurosci* 1996;16:4491–4500.
- Fukumoto H, Rosene DL, Moss MB, Raju S, Hyman BT, Irizarry MC: Beta-secretase activity increases with aging in human, monkey, and mouse brain. *Am J Pathol* 2004;164:719–725.
- Gomez-Isla T, Hollister R, West H, Mui S, Growdon JH, Petersen RC, Parisi JE, Hyman BT: Neuronal loss correlates with but exceeds neurofibrillary tangles in Alzheimer's disease. *Ann Neurol* 1997;41:17–24.
- Capell A, Steiner H, Willem M, Kaiser H, Meyer C, Walter J, Lammich S, Multhaup G, Haass C: Maturation and pro-peptide cleavage of beta-secretase. *J Biol Chem* 2000;275:30849–30854.
- Capell A, Meyn L, Fluhrer R, Teplow DB, Walter J, Haass C: Apical sorting of beta-secretase limits amyloid beta-peptide production. *J Biol Chem* 2002;277:5637–5643.
- Bigl M, Apelt J, Luschekina EA, Lange-Dohna C, Rossner S, Schliebs R: Expression of beta-secretase mRNA in transgenic Tg2576 mouse brain with Alzheimer plaque pathology. *Neurosci Lett* 2000;292:107–110.
- Irizarry MC, Locascio JJ, Hyman BT: Beta-site APP cleaving enzyme mRNA expression in APP transgenic mice: Anatomical overlap with transgene expression and static levels with aging. *Am J Pathol* 2001;158:173–177.
- Rossner S, Apelt J, Schliebs R, Perez-Polo JR, Bigl V: Neuronal and glial beta-secretase (BACE) protein expression in transgenic Tg2576 mice with amyloid plaque pathology. *J Neurosci Res* 2001;64:437–446.
- Bodendorf U, Danner S, Fischer F, Stefani M, Sturchler-Pierrat C, Wiederhold KH, Staufenbiel M, Paganetti P: Expression of human beta-secretase in the mouse brain increases the steady-state level of beta-amyloid. *J Neurochem* 2002;80:799–806.
- Ohno M, Sametsky EA, Younkin LH, Oakley H, Younkin SG, Citron M, Vassar R, Disterhoft JF: BACE1 deficiency rescues memory deficits and cholinergic dysfunction in a mouse model of Alzheimer's disease. *Neuron* 2004;41:27–33.
- Hartlage-Rubsamen M, Zeitschel U, Apelt J, Gartner U, Franke H, Stahl T, Gunther A, Schliebs R, Penkowa M, Bigl V, Rossner S: Astrocytic expression of the Alzheimer's disease beta-secretase (BACE1) is stimulus-dependent. *Glia* 2003;41:169–179.
- Mohajeri MH, Saini KD, Nitsch RM: Transgenic BACE expression in mouse neurons accelerates amyloid plaque pathology. *J Neural Transm* 2004;111:413–425.
- Schubert P, Ogata T, Marchini C, Ferroni S: Glia-related pathomechanisms in Alzheimer's disease: A therapeutic target? *Mech Ageing Dev* 2001;123:47–57.
- Tamagno E, Bardini P, Obbili A, Vitali A, Borghi R, Zaccheo D, Pronzato MA, Danni O, Smith MA, Perry G, Tabaton M: Oxidative stress increases expression and activity of BACE in NT2 neurons. *Neurobiol Dis* 2002;10:279–288.

- 38 Neve RL: A new wrestler in the battle between alpha- and beta-secretases for cleavage of APP. *Trends Neurosci* 2003;26:461–463.
- 39 Li Y, Wang H, Wang S, Quon D, Liu YW, Cordell B: Positive and negative regulation of APP amyloidogenesis by sumoylation. *Proc Natl Acad Sci USA* 2003;100:259–264.
- 40 Marcinkiewicz M, Seidah NG: Coordinated expression of beta-amyloid precursor protein and the putative beta-secretase BACE and alpha-secretase ADAM10 in mouse and human brain. *J Neurochem* 2000;75:2133–2143.
- 41 Tanzi RE, Bertram L: New frontiers in Alzheimer's disease genetics. *Neuron* 2001;32:181–184.
- 42 Davis DG, Schmitt FA, Wekstein DR, Markesbery WR: Alzheimer neuropathologic alterations in aged cognitively normal subjects. *J Neuropathol Exp Neurol* 1999;58:376–388.
- 43 Snowdon DA: Aging and Alzheimer's disease: Lessons from the nun study. *Gerontologist* 1997;37:150–156.
- 44 Arends YM, Duyckaerts C, Rozemuller JM, Eikelenboom P, Hauw J: Microglia, amyloid and dementia in Alzheimer disease. A correlative study. *Neurobiol Aging* 2000;21:39–47.
- 45 Näslund J, Haroutunian V, Mohs R, Davis KL, Davies P, Greengard P, Buxbaum JD: Correlation between elevated levels of amyloid beta-peptide in the brain and cognitive decline. *JAMA* 2000;283:1571–1577.
- 46 Nicoll JAR, Wilkinson D, Holmes C, Steart P, Markham H, Weller RO: Neuropathology of human Alzheimer disease after immunization with amyloid-beta peptide: A case report. *Nat Med* 2003;9:448–452.
- 47 Hock C, Konietzko U, Streffer JR, Tracy J, Signorell A, Muller-Tillmanns B, Lemke U, Henke K, Moritz E, Garcia E, Wollmer MA, Umbrecht D, de Quervain DJ, Hofmann M, Madalena A, Papassotiropoulos A, Nitsch RM: Antibodies against beta-amyloid slow cognitive decline in Alzheimer's disease. *Neuron* 2003;38:547–554.
- 48 Plant LD, Boyle JP, Smith IF, Peers C, Pearson HA: The production of amyloid beta peptide is a critical requirement for the viability of central neurons. *J Neurosci* 2003;23:5531–5535.
- 49 Kamenetz F, Tomita T, Hsieh H, Seabrook G, Borchelt D, Iwatsubo T, Sisodia S, Malinow R: APP processing and synaptic function. *Neuron* 2003;37:925–937.
- 50 Hom RK, Fang LY, Mamo S, Tung JS, Guinn AC, Walker DE, Davis DL, Gailunas AF, Thorsett ED, Sinha S, Knops JE, Jewett NE, Anderson JP, John V: Design and synthesis of statine-based cell-permeable peptidomimetic inhibitors of human beta-secretase. *J Med Chem* 2003;46:1799–1802.
- 51 Hu B, Fan KY, Bridges K, Chopra R, Lovering F, Cole D, Zhou P, Ellingboe J, Jin G, Cowling R, Bard J: Synthesis and SAR of bis-statine based peptides as BACE 1 inhibitors. *Bioorg Med Chem Lett* 2004;14:3457–3460.