

UniversitätsSpital Zürich  
Institut für Klinische Pathologie  
Direktor: Prof. Dr. med. H. Moch

---

Arbeit unter Leitung von Dr. med. A. Soltermann

**The epithelial-mesenchymal transition protein periostin correlates with  
grading of neuroendocrine lung tumors**

**Inaugural-Dissertation**

zur Erlangung der Doktorwürde der Medizinischen Fakultät  
der Universität Zürich

vorgelegt von

**Andrej Christopher Atanassoff**  
**von Stäfa ZH**

Genehmigt auf Antrag von Prof. Dr. med. H. Moch  
Zürich 2011

## **Table of contents**

<b>1</b>	<b>Abstract</b>	<b>3</b>
<b>2</b>	<b>Introduction</b>	<b>4</b>
2.1	Objective target	6
<b>3</b>	<b>Materials and methods</b>	<b>7</b>
3.1	Patients and tissue collection	7
3.2	Construction of Tissue Microarray	9
3.3	Immunohistochemistry	11
3.4	Interpretation of results	12
3.5	Statistical analysis	12
<b>4</b>	<b>Results</b>	<b>13</b>
4.1	Pathological-anatomical findings	13
4.2	Immunohistochemical findings	18
4.2.1	Ki-67 (Mib-1)	18
4.2.2	Synaptophysin (syn)	20
4.2.3	Chromogranin A (Cg A)	22
4.2.4	Thyroid transcription factor-1 (TTF-1)	24
4.2.5	Periostin (POSTN)	26
<b>5</b>	<b>Discussion</b>	<b>30</b>
<b>6</b>	<b>References</b>	<b>34</b>
<b>7</b>	<b>Acknowledgements</b>	<b>39</b>
<b>8</b>	<b>Curriculum Vitae</b>	<b>40</b>

# 1 Abstract

**Background:** Among neuroendocrine tumours (NET) of the lung, typical (TC) and atypical (AC) carcinoids represent the low, small cell lung carcinomas (SCLC) and large cell neuroendocrine carcinomas (LCNEC) the high grade spectrum. The N-glycoprotein periostin (POSTN) was recently found to be upregulated in both tumour cell cytoplasm and peritumoural stroma of non-small cell lung carcinomas (NSCLC) in the context of epithelial-mesenchymal transition (EMT). This study aimed at investigating periostin protein expression in NET in these respective compartments.

**Patients and Methods:** Between 1993 and 2007, a retrospective multicenter cohort of 192 patients with surgically resected NET or diagnosed as such at autopsy was investigated on a tissue microarray (TMA) by immunohistochemistry (IHC). Periostin immunoreactivity was semi-quantitatively scored in the cytoplasm of tumour epithelia and in the peritumoural stroma. Data was correlated with neuroendocrine (NE) categories, markers of neuroendocrine (synaptophysin, chromogranin A) or lung (TTF-1) differentiation, and the tumour proliferation rate Mib-1.

**Results:** The cohort consisted of 58 TC, 42 AC, 32 LCNEC and 60 SCLC. Concerning neuroendocrine differentiation, chromogranin A was less tightly associated with it than synaptophysin.

Cytosolic periostin expression was higher in carcinoids than in SCLC or LCNEC ( $p < 0.001$ ). There was no significant difference between POSTN expression in tumour cells and overall survival rate ( $p = 0.139$ ). No (grade 0) or weak (grade 1-2) stromal staining with POSTN was detected in more than half of typical (70.7 %) and atypical carcinoids (54.8 %), whereas strong (grade 5-6) staining was observed in LCNEC (56.3 %) and SCLC (46.7 %). Thus high stromal expression of periostin was associated with higher tumour grade and the SCLC and LCNEC categories, respectively, as well as higher pTNM and therefore correlated with a decreased survival rate ( $p$ -values  $< 0.05$ ). Furthermore, besides proliferation, a correlation between high TTF-1 expression and worse prognosis was seen in high-grade NET.

**Conclusion:** Aggressive clinical behaviour of SCLC and LCNEC corresponds not only with high proliferation rate and high expression of TTF-1 but also with the formation of a prominent desmoplastic stroma containing the EMT protein periostin.

## 2 Introduction

Lung cancer is the most common cancer worldwide and, despite decline, the leading cause of cancer mortality in males. This is largely due to cigarette smoking. Over the past two generations, cancer mortality in females has also increased. It is estimated that approximately 3000 deaths are caused by lung cancer every year in Switzerland.<sup>1</sup>

Nearly all lung cancers are carcinomas and about 80 % of them belong to the non-small cell group (NSCLC), whereas small cell lung cancer (SCLC) constitutes the majority of the rest.<sup>2</sup> In early stages of the disease there are normally no symptoms. Therefore, the diagnosis in most cases will frequently be made too late, and the tumour has often metastasized at the time the patient enters the hospital. In 40-50 % of patients with NSCLC, at the time of diagnosis, the disease has already advanced to stages IIIb or IV.<sup>3</sup>

Referring to an updated World Health Organization (WHO) classification of lung cancer published in 1999<sup>4</sup>, neuroendocrine lung tumours (NET) are a distinct subset sharing certain morphological, ultrastructural, immunohistochemical, and molecular characteristics. The four major categories of morphologically identifiable NET are low-grade typical carcinoids (TC), intermediate-grade atypical carcinoids (AC), and the high-grade small cell lung carcinoma (SCLC) and large cell neuroendocrine carcinoma (LCNEC), respectively. TC is also called well-differentiated neuroendocrine tumour and AC well-differentiated neuroendocrine carcinoma. They all share neuroendocrine features of varying degrees, detectable by light microscopy.<sup>5</sup> Neuroendocrine immunohistochemical markers are usually best performed as a panel consisting of synaptophysin, chromogranin, and CD56 / NCAM. To date, relatively little is known regarding the genetic changes associated with neuroendocrine lung tumours other than SCLC.<sup>6</sup>

Histologically, typical carcinoids (TC) show a low mitotic rate (less than two per ten high-power fields) and lack of necrosis. Compared to TC, atypical carcinoids (AC) have a larger size with greater architectural disorganization and increased pleomorphism, more frequent mitoses (two to ten per ten high-power fields), tumour necrosis, a higher rate of metastases, and a significantly reduced survival rate.

According to Travis *et al.*<sup>4,5,7-8</sup>, large cell neuroendocrine carcinoma (LCNEC) is a tumour composed of large cells characterised by a light microscopic neuroendocrine (NE) appearance such as organoid nesting, trabecular pattern, rosette formation, and basaloid palisading with a high nuclear to cytoplasmic ratio. A frequent presence of prominent macronucleoli, a high mitotic rate (more than 10 mitoses per 10 high power fields), and abundant necrosis is also seen. LCNEC is distinguished from the small cell type (SCLC)

primarily by the nuclear size: If nuclei are 3 times the diameter of a small resting lymphocyte, equal to > 30 micrometer, LCNEC is favoured. Further, a constellation of other criteria, which include larger cell size, abundant cytoplasm, prominent nucleoli, vesicular or coarse chromatin, polygonal shape, and less prominent nuclear moulding is also taken into account.

On the other hand, tumour cells of SCLC have a small round or fusiform shape with salt and pepper chromatin and scant cytoplasm. They grow in sheets or nests with frequent necrosis and their nucleoli are inconspicuous or absent. Decisive for the correct classification of a large cell carcinoma as LCNEC is the detection of at least one immunohistochemical marker or an electron microscopic characterization.<sup>5,8</sup> Several reports suggest that the prognosis of LCNEC is poor, with a variable overall 5-year survival rate ranging from 13% to 45%.<sup>9-10</sup> Another study confirmed that LCNEC shows almost the same prognosis as SCLC,<sup>11</sup> apart from displaying similar histopathologic patterns and common risk factors. Currently, patients with limited SCLC have a 5-year survival rate of 21 %.<sup>12</sup> According to several recent studies, LCNEC responds to cisplatin-based chemotherapeutic regimens similar to those used for SCLC.<sup>13-15</sup> Yet, optimum treatment for LCNEC remains undefined.<sup>16</sup> In many centres a strategy of surgery followed by adjuvant chemotherapy is performed.

Ki-67 (Kiel-67), a non-histone protein, is a DNA-binding nuclear protein expressed throughout the cell cycle in proliferating cells, but not in quiescent (G0) cells. It is detected by the antibody Mib-1 (mitotic labelling index). It has been used to distinguish growing from non-growing cells.<sup>17-19</sup> In small crushed biopsies Ki-67 staining can be helpful to separate TC or AC from high-grade LCNEC or SCLC, which have very high proliferation rates.<sup>20-22</sup>

Thyroid transcription factor-1 (TTF-1) is a nuclear protein playing an important role in the development and morphogenesis of thyroid, lung, and ventral forebrain.<sup>23</sup> In normal adult tissues it is expressed in follicular cells of the thyroid, in Clara cells, type 2 pneumocytes of the lung, and in pituicytes.<sup>23-25</sup> The lung epithelia surface is globally separated into a TTF-1 positive peripheral (alveolar) and a TTF-1 negative central (bronchial) compartment. Therefore, the expression of TTF-1 in tumours deriving from the thyroid, lungs, and neurohypophysis is familiar.

Epithelial-mesenchymal transition (EMT) is defined as transition of epithelial cells into cells with mesenchymal characteristics.<sup>26</sup> During embryogenesis, epithelial cells may lose their epithelial characteristics by dissolving their cell contacts and down-regulating adhesion molecules such as E-cadherin. This permits cells to migrate and pass the basement membrane. Upon reaching their destination they can differentiate into different cells or re-differentiate into epithelial cells (mesenchymal-epithelial transition, MET). A prerequisite for the migration is a polarization of the cell. Moreover, the EMT is associated with cancer

progression and metastasis. Many studies in animals and cell culture experiments have demonstrated that carcinoma cells can acquire a mesenchymal phenotype and express mesenchymal markers (EMT proteins) such as  $\alpha$ -SMA (alpha-smooth muscle actin), FSP1 (fibroblast-specific protein 1), vimentin, and desmin.<sup>27</sup> Particularly interesting among these EMT proteins is periostin (POSTN), a gene encoding a secreted 90 kDa protein showing sequence similarity to the insect adhesion molecule fasciclin I.<sup>28</sup> This protein has been suggested to function as a cell adhesion molecule for preosteoblasts and to participate in osteoblast recruitment, attachment, and spreading.<sup>29-30</sup>

The main goal of this work was to analyze the epithelial-mesenchymal transition protein periostin (POSTN) expression in different NE neoplasms and stromal tissue of the lung by tissue microarray (TMA) immunohistochemistry, using a polyclonal anti-POSTN antibody, and its correlation with established histopathological and prognostic factors.

## **2.1 Objective target**

This work was carried out with the following objectives:

1. Production of a tissue microarray with NET of the lung.
2. Acquisition of pathological and clinical patient data.
3. Immunohistochemical detection and analysis of expression of Ki-67, neuroendocrine markers (synaptophysin, chromogranin A), TTF-1 and POSTN.
4. Statistical analysis of pathological parameters and of expression of the named markers.

### 3 Materials and methods

#### 3.1 Patients and tissue collection

For the time period of 1993 to 2007 a total of 192 patients with surgically resected ( $n = 183$ ) or autopsy diagnosed ( $n = 9$ ) neuroendocrine tumours of the lung were investigated. Concerning SCLC, the data set is thus restricted to patients having limited, operable disease. They were retrieved from the computer databases of the *University Hospital* ( $n = 90$ ) and the *Triemli Hospital in Zurich* ( $n = 29$ ), as well as the *Technical University of Munich* ( $n = 73$ ). The study was examined and accredited by the *Institutional Ethical Review Board of the University Hospital of Zurich* under reference number *StV 29-2009*. Because of insufficient material, 29 patients were excluded from the investigation. Additional information such as age, gender, and tumour size were gathered from pathology reports. Tumour stage, grade, and histological subtype were identified according to the TNM criteria, or as recommended by the *UICC*.<sup>31</sup> Surgical and autopsy samples were processed by formalin-fixation and paraffin-embedding according to the guidelines of the *Swiss* and the *German Society of Pathology*. Survival data from 164 patients was collected from the *Cancer Registry Zurich* (*Dr. med. Dimitri Korol*) and *Munich* (*Prof. Dr. med. Aurel Perren*). One hundred patients (52 %) were men and 92 (48 %) were women. The mean age was 57 years, ranging from 15 to 85 years. A tumour size with a mean diameter of 2.9 cm, ranging from 0.5 to 10 cm, was seen in 170 patients. Table 1 shows an overview of the pathological and clinical parameters of the neuroendocrine lung tumours. In 19 patients, the tumour stage and nodal status could not be determined. Furthermore, survival data from 28 patients were missing.

Table 1. NET cohort of the lung. Pathological and clinical parameters.

		Tissue Samples	
		n	%
<b>Total</b>		192	100
<b>Histology</b>	SCLC	60	31.3
	TC	58	30.2
	AC	42	21.9
	LCNEC	32	16.7
<b>Tumour stage</b>	pT1	104	60.1
	pT2	55	31.8
	pT3	7	4
	pT4	7	4
<b>Nodal status</b>	pNx	19	9.9
	pN0	126	65.6
	pN1	25	13
	pN2	20	10.4
	pN3	2	1
<b>Metastases</b>	cM0	166	94.3
	cM1	10	5.7
<b>Grading</b>	G1	95	49.5
	G2	5	2.6
	G3	92	47.9
<b>Location</b>			
<b>Side</b>	right	93	53.1
	left	81	46.3
	both	1	0.6
<b>Bronchus</b>	main	8	9.3
	upper lobe	36	41.9
	middle lobe	15	17.4
	lower lobe	20	23.3
	> 1	7	8.1
<b>Lobe</b>	upper lobe	77	45.8
	middle lobe	23	13.7
	lower lobe	54	32.1
	> 1	14	8.3
<b>Survival</b>	alive	89	54.3
	dead	75	45.7



### 3.2 Construction of Tissue Microarray

According to a method established by *Kononen et al.*,<sup>32</sup> a tissue microarray (TMA) was set up in order to enable a high-throughput molecular profiling of tumour specimens. The configuration of each tumour tissue and its coordinates were stored in a punch and picture file (see Figure 1). HE-stained slides of all tumours were reviewed and representative areas were selected. These were areas with characteristic histomorphology of the individual tumour. A total of 384 tumour tissue cylinders with a diameter of 0.6 mm were punched out from those areas of the corresponding paraffin blocks. From each tumour, two tissue cylinders were taken. Additionally, 16 punches of different control tissues, including normal tissue of the lung and palatine tonsil as well as neuroendocrine tumour tissue of the portio uteri, ileocecal resectate, and appendix were collected. The complete set, comprising a total of 400 tissue cylinders, was precisely arrayed into a recipient paraffin block using a custom-made, semi-automatic tissue microarray device (Beecher Instruments, Sun Prairie, WI, USA). The device and an overview of the TMA block are displayed in Figure 2.

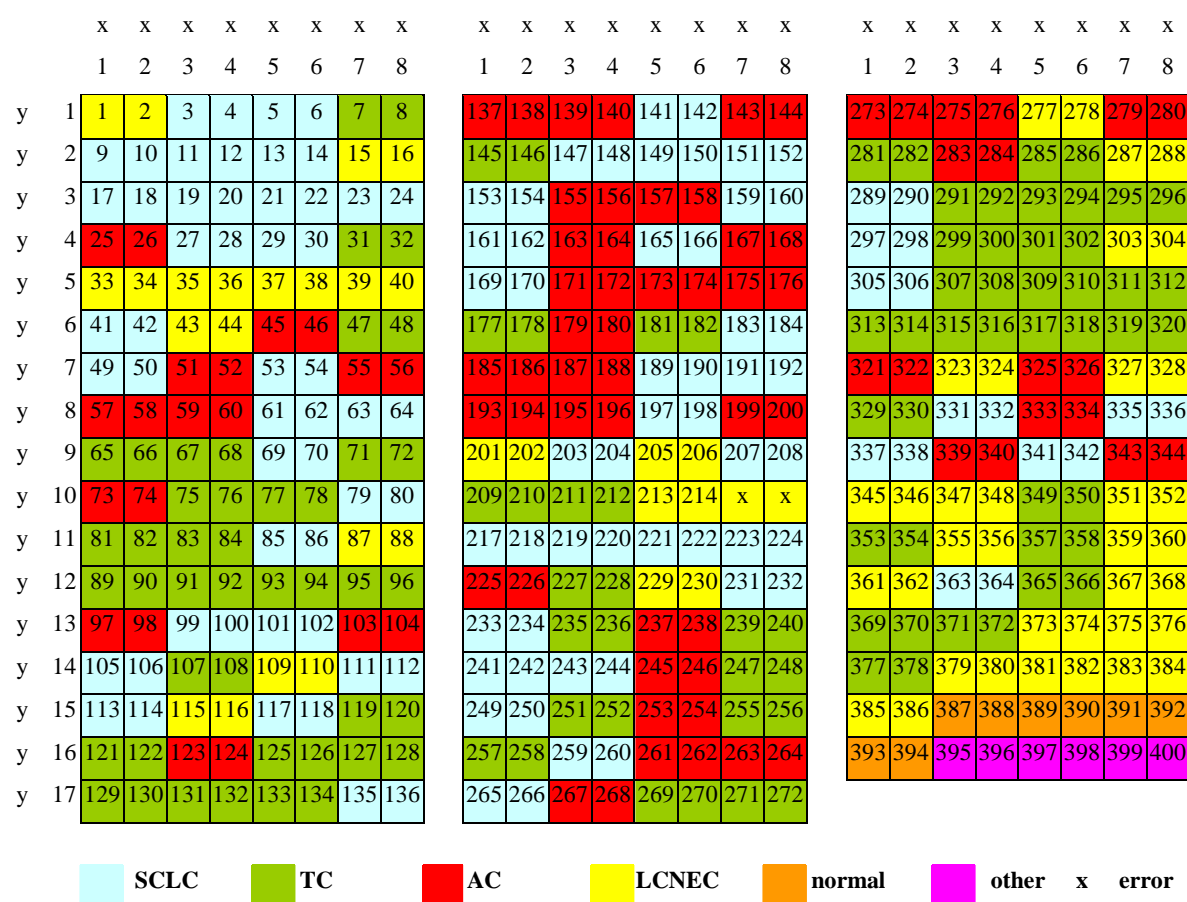

Figure 1. Picture file of TMA.

A



B

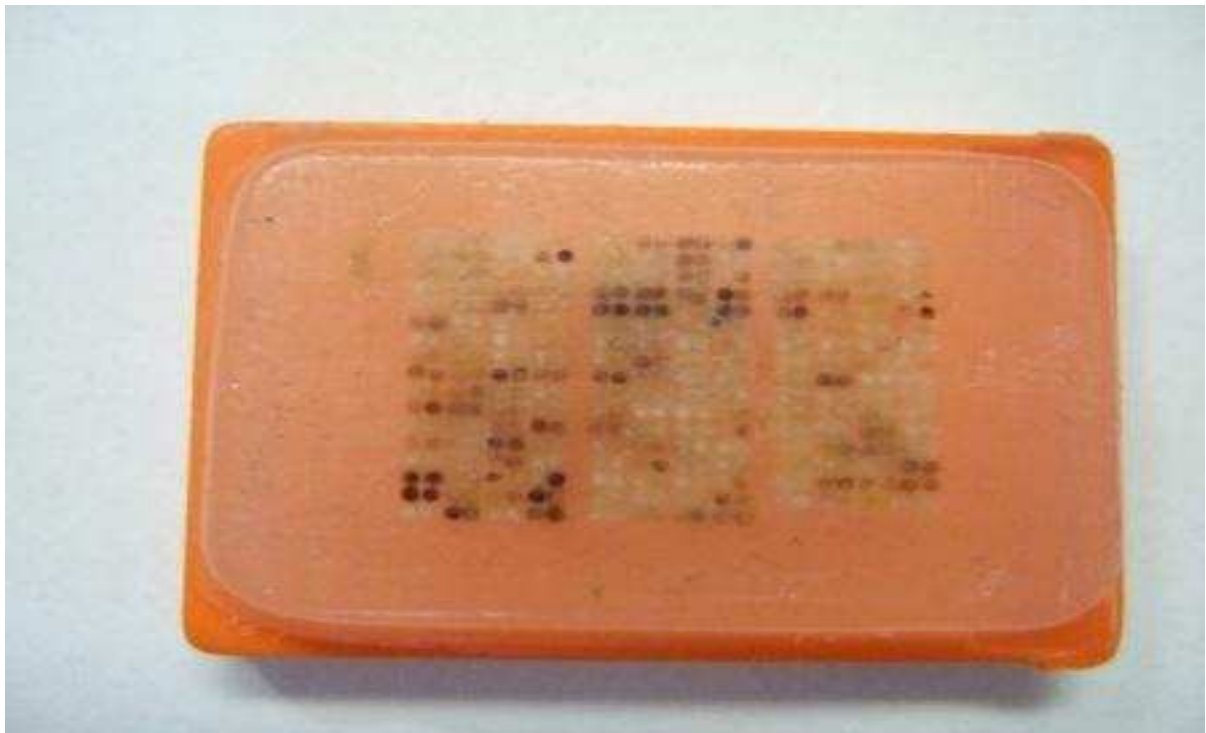

Figure 2. A: Tissue array device for the construction of the TMA.

B: Overview of the tissue microarray block.

### 3.3 Immunohistochemistry

For immunohistochemical analysis, 4- $\mu$ m-thick paraffin sections were cut from the TMA block and mounted on silane-coated glass slides. After incubation at 37°C overnight, deparaffinization in xylene, and rehydration through graded ethanol series, the sections were stained with a *avidin-biotin-peroxidase complex method*<sup>33</sup> using a *Ventana* automat (*Ventana Medical Systems, Tucson, AZ*) for Ki-67, synaptophysin (syn), chromogranin A (cg A), and TTF-1. For POSTN, we used a *Bond* automat (*Vision Biosystems, Melbourne Australia*) according to the following protocol: after boiling in Tris pH 8, containing buffer H2 for 30 min, the slide was incubated with the rabbit polyclonal anti-POSTN antibody for 30 minutes at room temperature. Detection by means of secondary antibodies was performed with *Ultraview Amp* (*Ventana*) and *Refine-DAB* (*Vision Biosystems*) kits. The five antibodies, their dilutions, and the type of pretreatment are listed in Table 2.

Table 2. Antibodies.

Protein	Antibody	Clone	Producer	Dilution	Pretreatment
Ki-67	Mouse	Mib-1	DAKO	1:20	<i>CCIm*</i>
Syn	Mouse	27G12	Ventana	prediluted	<i>CCIm*</i>
Cg A	Mouse	LK2H10	Ventana	prediluted	<i>CCIm*</i>
TTF-1	Mouse	8G7G3/1	DAKO	1:50	<i>CCIm*</i>
POSTN	Rabbit	polyclonal	BioVendor	1:500	None

\**CCI* = Cell conditioning solution 1 (*Ventana Medical Systems, Inc.*): prediluted solution, which is used for the pretreatment for automatic immunostaining of tissue samples on the *Ventana BenchMark*<sup>®</sup> device.

*m* = mild cell condition (30 min boiling).

### 3.4 Interpretation of results

For each core the intensity of immunoreactivity was semi-quantitatively scored on a four tiered scale, with grade 0 equivalent to no staining, grade 1 = weak, grade 2 = moderate, and grade 3 = strong. Epithelial and stromal protein expression of POSTN was scored by *Andrej Atanassoff*. Ki-67 was scored for frequency ranging from 0 to 100 % and intensity from 0 to 4 % equivalent to grade 0, 5-9 % = grade 1, 10-20 % = grade 2, and > 20 % = grade 3 as well as syn, cg A, and TTF-1 for intensity only (0 to 3) by *Andrej Atanassoff* and *Christian Oehlschlegel*. The scores of both cores were summed up to range from 0 to 6 resulting in grade 0, no staining, grade 1-2, weak, grade 3-4, moderate, and grade 5-6 equivalent to strong staining.

### 3.5 Statistical analysis

Of the 221 original patients, 29 were excluded since no adequate tumour tissue was available. Of the 192 remaining patients, 28 were removed from the survival analysis due to lack of data. Survival calculations were thus computed on a total of 164 patients. The correlation between various pathological-anatomical or immunohistochemical parameters was investigated by multi-field for multiple groups or non-parametric *Kruskal-Wallis* test. For all investigations with respect to patient prognosis, the overall survival was chosen as the endpoint. For calculation of the survival time, living patients were evaluated as "censored".

The illustration of the cumulative survival curves was performed by the method of *Kaplan-Meier*. A *log rank* test was used for the statistical assessment of differences between cumulative survival curves. Statistical analyses were performed using the statistical software package *SPSS/PASW 16.0.0* (*SPSS Inc., Chicago, IL, USA*). *P*-values < 0.05 were considered statistically significant in all analyses.

## 4 Results

### 4.1 Pathological-anatomical findings

After completion of the TMA paraffin block, a 4- $\mu$ m thin section was stained with Hematoxylin- Eosin (HE). All tumours were reviewed for morphology and compared with the data in the punch file. Figure 3 shows a digital photo of an HE-stained TMA section. Examples of histomorphological types of NET of the lung are illustrated in Figures 4-7.

Figure 3. HE-stained TMA section. Original size: 2 x 1.3 cm.

A



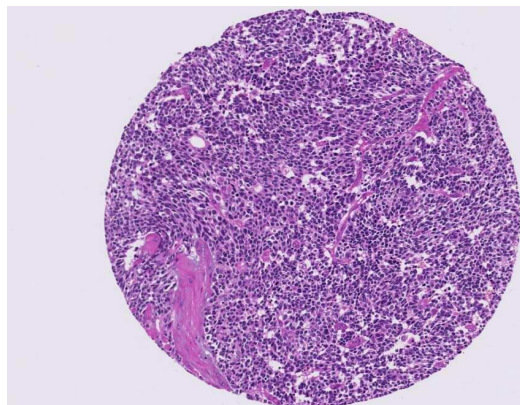

a

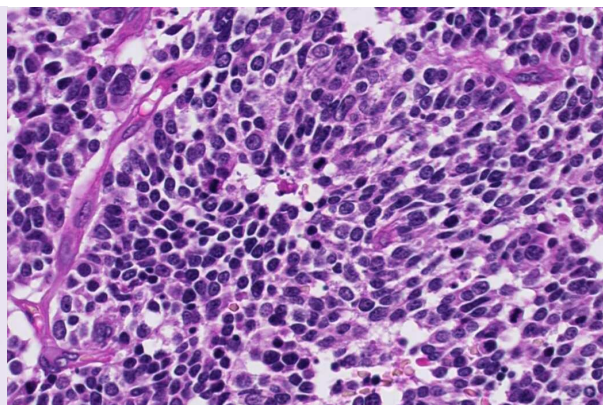

Figure 4. A: SCLC, magnification: 10x; a: magnification: 40x.



B



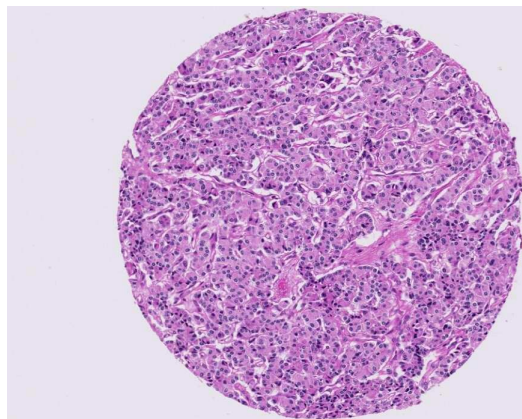

b

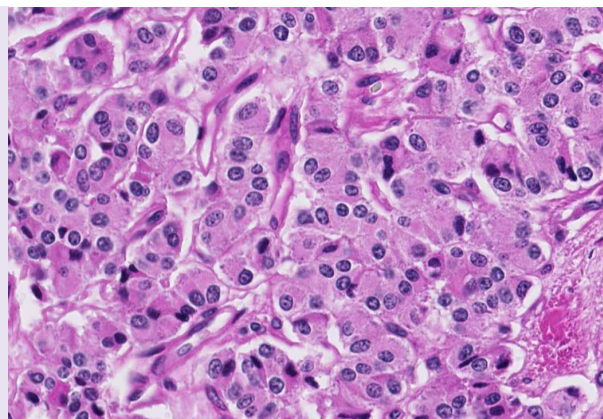

Figure 5. B: TC, magnification: 10x; b: magnification: 40x.

C



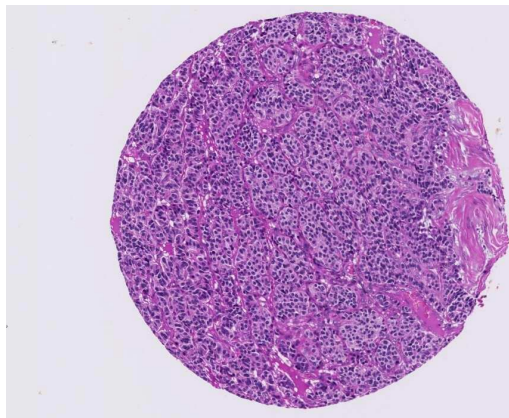

c

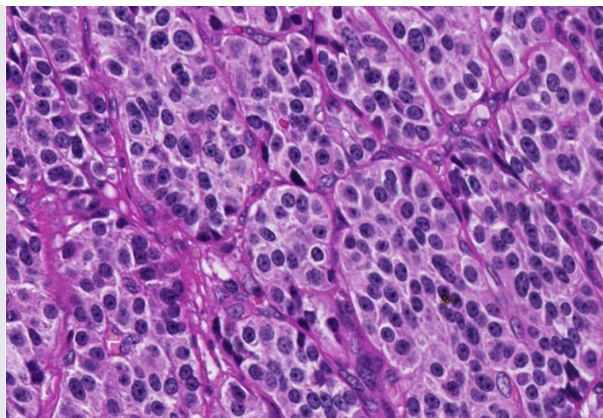

Figure 6. C: AC, magnification: 10x; c: magnification: 40x.

D



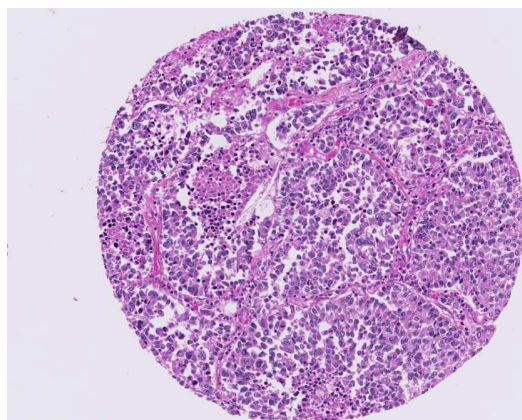

d

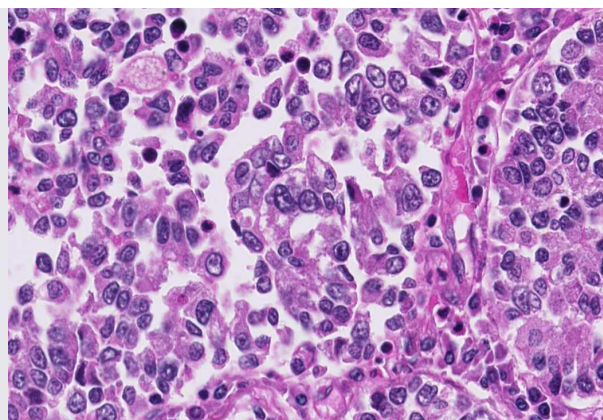

Figure 7. D: LCNEC, magnification: 10x; d: magnification: 40x.

The tumour stage, nodal status, the presence of metastases, and grading were closely associated with the patients` prognosis ( $p < 0.001$ ). Significant differences were also found with the individual types of NET of the lung ( $p < 0.001$ ). The correlations between these parameters and overall survival regardless of the tumour type are shown in Figures 8-11. Figure 12 illustrates overall survival considering well versus poorly differentiated neuroendocrine lung tumours. Table 3 indicates the 5-year survival rate of the four tumour types.

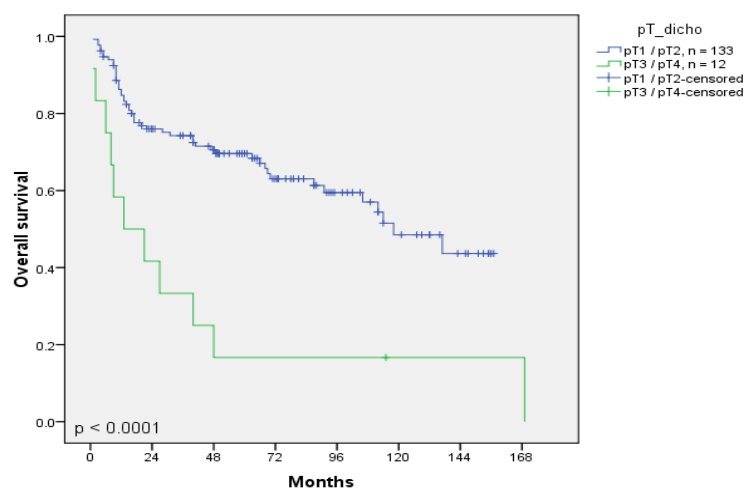

Figure 8. Tumour stage and overall survival.

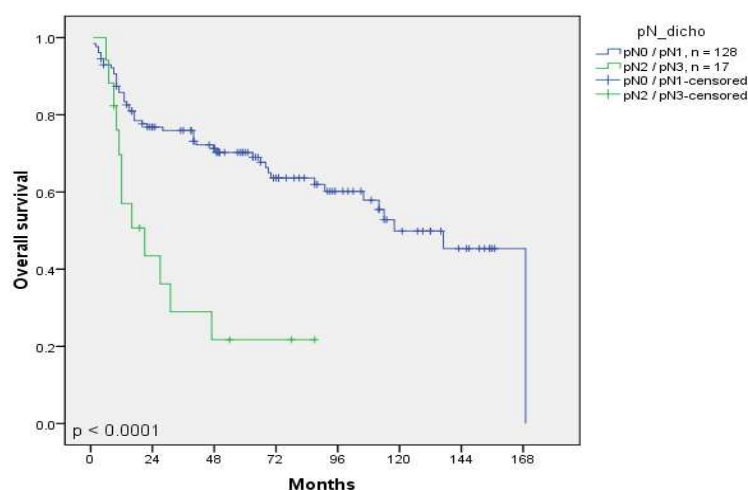

Figure 9. Nodal status and overall survival.

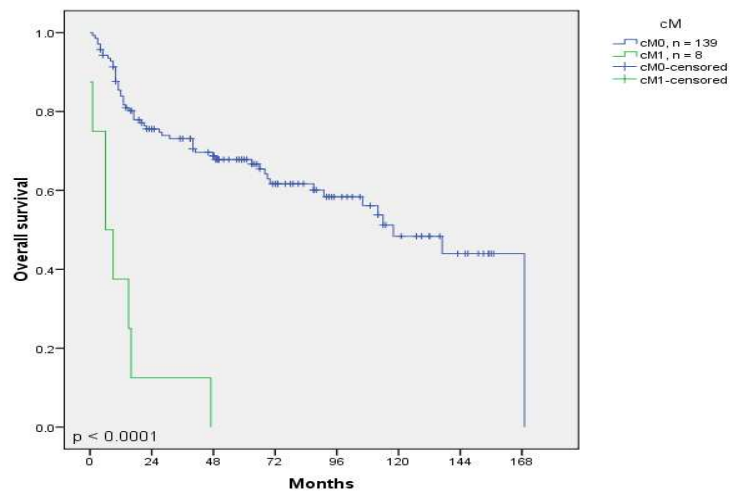

Figure 10. Metastases and overall survival.

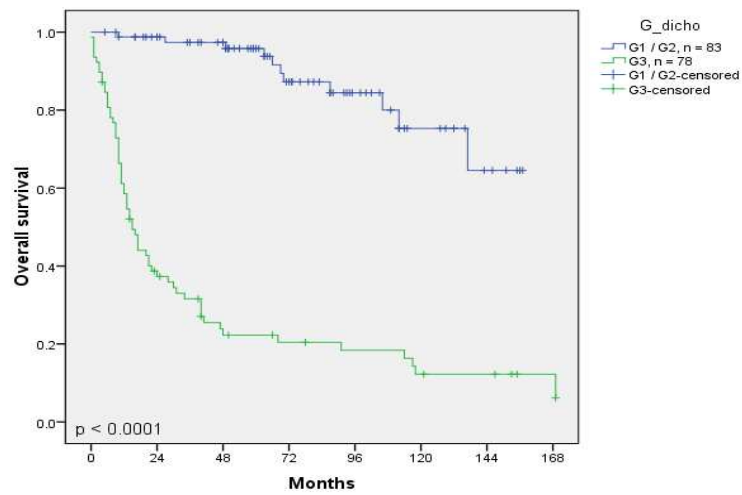

Figure 11. Grading and overall survival.



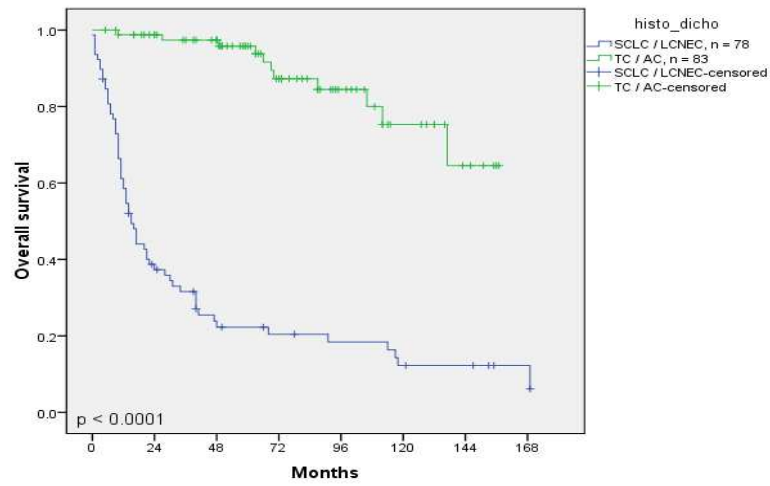

Figure 12. Well versus poorly differentiated NET of the lung and overall survival.

Table 3. Overall 5-year survival according to tumour type.

Type	Overall 5-year survival
SCLC	21.0 %
TC	97.2 %
AC	93.5 %
LCNEC	24.0 %

## 4.2 Immunohistochemical findings

In order to determine the correlation between protein expression and pathological parameters, the data obtained from the analysis with the antibodies Ki-67, synaptophysin, chromogranin A, TTF-1 and periostin was compared with the histological type of tumour. On the basis of survival data, it was possible to calculate the clinical significance of individual molecular parameters. The tumour stage, nodal status, the presence of metastases, and grading were also included in the calculations.

### 4.2.1 Ki-67

Any Ki-67 positivity was observed in 102 of 192 analyzable NET of the lung (53.1 %). A Ki-67 negative AC and a strong Ki-67 positive SCLC is shown in Figure 13. It is known that SCLC and LCNEC have a higher proliferation rate than TC and AC. This is also seen in Table 4. There was a significant positive correlation between strong Ki-67 positivity and high grade NET, higher tumour stage pT3 / pT4, higher nodal stage pN2 / pN3, presence of metastases, and higher grading G3.

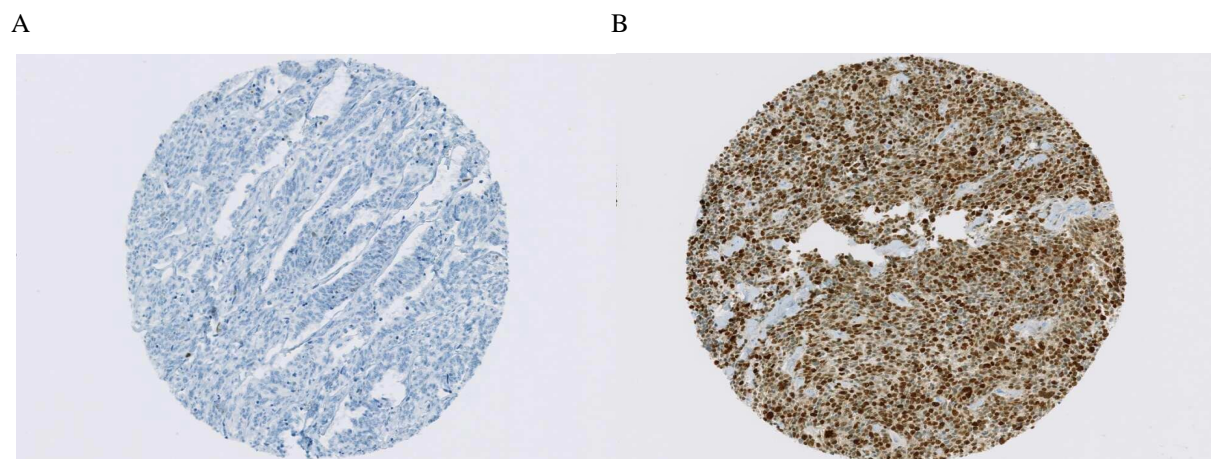

Figure 13. A: Ki-67 negative AC. Magnification: 10x.

B: Strong Ki-67 positive SCLC. Magnification: 10x.

Table 4. Ki-67 expression and histopathological parameters.

		Ki-67 sum intensity scores							
		0	1	2	3	4	5	6	
		n	n (%)	n (%)	n (%)	n (%)	n (%)	n (%)	n (%)
<b>Histology</b>	SCLC	60	4 (6.7)		1 (1.7)	1 (1.7)	4 (6.7)	6 (10.0)	44 (73.3)
p < 0.001	TC	58	54 (93.1)	3 (5.2)			1 (1.7)		
	AC	42	31 (73.8)	4 (9.5)	2 (4.8)		5 (11.9)		
	LCNEC	32	1 (3.1)		1 (3.1)		2 (6.3)	4 (12.5)	24 (75.0)
<b>Tumour stage</b>	pT1 / pT2	159	85 (53.5)	7 (4.4)	3 (1.9)	1 (0.6)	8 (5.0)	8 (5.0)	47 (29.6)
p < 0.001	pT3 / pT4	14	1 (7.1)				2 (14.3)		11 (78.6)
<b>Nodal Status</b>	pN0 / pN1	151	82 (54.3)	7 (4.6)	2 (1.3)	1 (0.7)	5 (3.3)	8 (5.3)	46 (30.5)
p < 0.003	pN2 / pN3	22	4 (18.2)		1 (4.5)		5 (22.7)		12 (54.5)
<b>Metastasis</b>	cM0	166	86 (51.8)	7 (4.2)	3 (1.8)		9 (5.4)	8 (4.8)	53 (31.9)
p < 0.001	cM1	10				1 (10.0)	1 (10.0)		8 (80.0)
<b>Grading</b>	G1 / G2	100	85 (85.0)	7 (7.0)	2 (2.0)		6 (6.0)		
p < 0.001	G3	92	5 (5.4)		2 (2.1)	1 (1.1)	6 (6.5)	10 (10.9)	68 (73.9)

The result of the prognostic significance of Ki-67 mitotic labelling index in NET of the lung is shown in Figure 14. A negative (grade 0) or low (grade 1-2) Ki-67 expression had no clinical significance. But a strong (grade 5-6) Ki-67 positivity was significantly associated with worse prognosis ( $p < 0.001$ ).

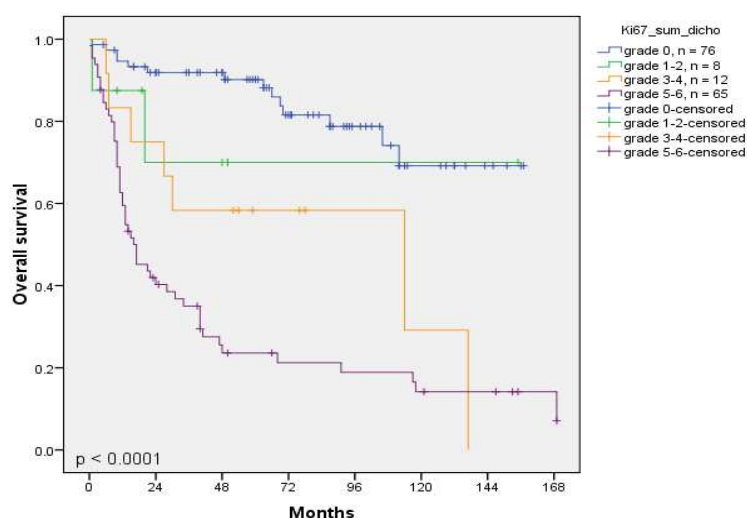

Figure 14. Ki-67 mitotic labelling index and overall survival in lung NET.

#### 4.2.2 Synaptophysin (syn)

Any expression of synaptophysin was detected in a total of 184 of 192 analyzable NET of the lung (95.8 %). Figure 15 illustrates a syn negative LCNEC and a strong syn positive TC. The correlation between syn expression and tumour type is shown in Table 5. There was a significant positive correlation between strong syn positivity and carcinoids, lower tumour stage pT1 / pT2, and lower grading G1 / G2.

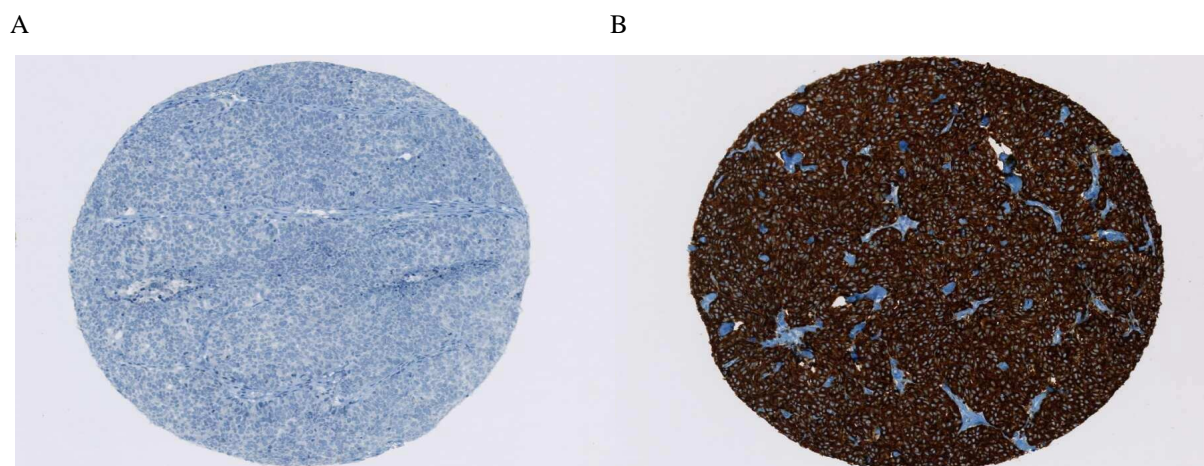

Figure 15. A: Syn negative LCNEC. Magnification: 10x.

B: Strong syn positive TC. Magnification: 10x.

Table 5. Syn expression and histopathological parameters.

		Syn sum intensity scores							
			0	1	2	3	4	5	6
		n	n (%)	n (%)	n (%)	n (%)	n (%)	n (%)	n (%)
<b>Histology</b>	SCLC	60	4 (6.7)	7 (11.7)	13 (21.7)	8 (13.3)	5 (8.3)	2 (3.3)	21 (35.0)
p < 0.001	TC	58	1 (1.7)		2 (3.4)	2 (3.4)	2 (3.4)	4 (6.9)	47 (81.0)
	AC	42			2 (4.8)		1 (2.4)		39 (92.9)
	LCNEC	32	3 (9.4)		6 (18.8)	5 (15.6)	8 (25.0)	3 (9.4)	7 (21.9)
<b>Tumour stage</b>	pT1 / pT2	159	6 (3.8)	5 (3.1)	13 (8.2)	13 (8.2)	13 (8.2)	7 (4.4)	102 (64.2)
p = 0.008	pT3 / pT4	14	1 (7.1)		5 (35.7)	1 (7.1)	2 (14.3)	1 (7.1)	4 (28.6)
<b>Nodal Status</b>	pN0 / pN1	151	7 (4.6)	5 (3.3)	14 (9.3)	13 (8.6)	12 (7.9)	8 (5.3)	92 (60.9)
p = 0.785	pN2 / pN3	22			4 (18.2)	1 (4.5)	3 (13.6)		14 (63.6)
<b>Metastasis</b>	cM0	166	7 (4.2)	4 (2.4)	17 (10.2)	13 (7.8)	15 (9.0)	8 (4.8)	102 (61.4)
p = 0.413	cM1	10		1 (10.0)	2 (20.0)	1 (10.0)		1 (10.0)	5 (50.0)
<b>Grading</b>	G1 / G2	100	1 (1.0)		4 (4.0)	2 (2.0)	3 (3.0)	4 (4.0)	86 (86.0)
p < 0.001	G3	92	7 (7.6)	7 (7.6)	19 (20.7)	13 (14.1)	13 (14.1)	5 (5.4)	28 (30.4)

A negative, weak or moderate (grade 3-4) syn expression was significantly associated with poor prognosis (p < 0.001). The result of this statistical analysis is shown in Figure 16.

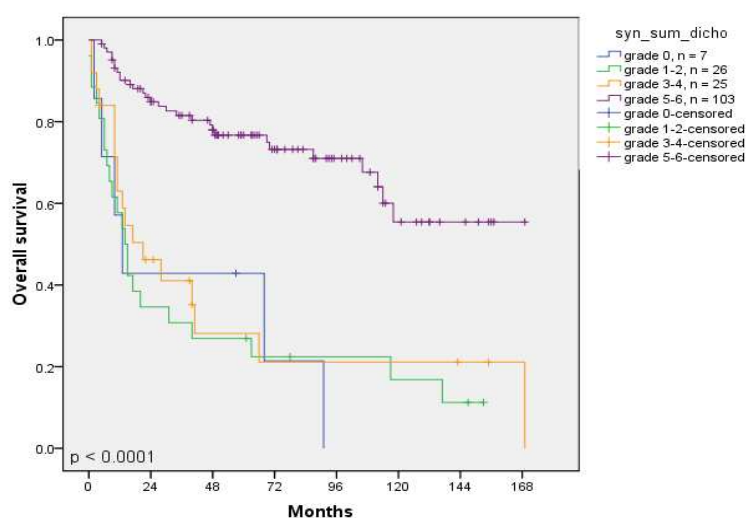

Figure 16. Syn expression and overall survival in lung NET.

### 4.2.3 Chromogranin A (cg A)

Any chromogranin A expression was observed in 148 of 192 analyzable NET of the lung (77.1%). Figure 17 illustrates examples of a cg A negative SCLC and a strong cg A positive TC. The correlation between the expression of cg A and the tumour type is shown in Table 6. There was a significant positive correlation between strong cg A positivity and carcinoids, lower tumour stage pT1 / pT2, lower nodal stage pN0 / pN1, absence of metastases, and lower grading G1 / G2.

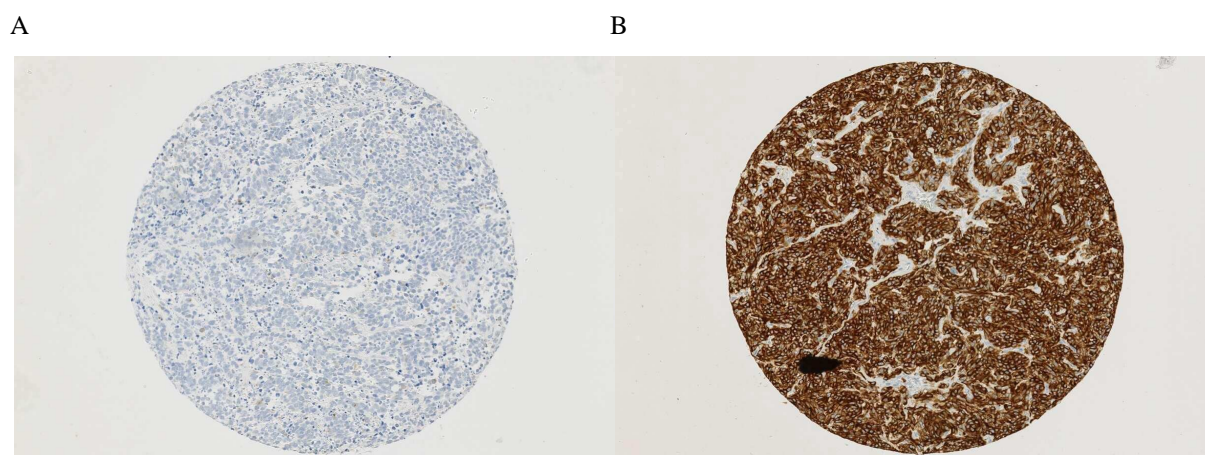

Figure 17. A: Cg A negative SCLC. Magnification: 10x.

B: Strong cg A positive TC. Magnification: 10x.

Table 6. Cg A expression and histopathological parameters.

		Cg A sum intensity scores							
			0	1	2	3	4	5	6
		n	n (%)	n (%)	n (%)	n (%)	n (%)	n (%)	n (%)
<b>Histology</b>	SCLC	60	30 (50.0)	4 (6.7)	19 (31.7)	2 (3.3)	5 (8.3)		
p < 0.001	TC	58	1 (1.7)	1 (1.7)	1 (1.7)	2 (3.4)	11 (19.0)	4 (6.9)	38 (65.5)
	AC	42	1 (2.4)		2 (4.8)	2 (4.8)	13 (31.0)	1 (2.4)	23 (54.8)
	LCNEC	32	12 (37.5)	5 (15.6)	10 (31.3)	3 (9.4)	1 (3.1)		1 (3.1)
<b>Tumour stage</b>	pT1 / pT2	159	32 (20.1)	9 (5.7)	17 (10.7)	8 (5.0)	27 (17.0)	5 (3.1)	61 (38.4)
p = 0.002	pT3 / pT4	14	6 (42.9)		7 (50.0)				1 (7.1)
<b>Nodal Status</b>	pN0 / pN1	151	31 (20.5)	7 (4.6)	18 (11.9)	8 (5.3)	24 (15.9)	5 (3.3)	58 (38.4)
p = 0.022	pN2 / pN3	22	7 (31.8)	2 (9.1)	6 (27.2)		3 (13.6)		4 (18.2)
<b>Metastasis</b>	cM0	166	36 (21.7)	9 (5.4)	20 (12.0)	8 (4.8)	26 (15.7)	5 (3.0)	62 (37.3)
p = 0.043	cM1	10	2 (20.0)	1 (10.0)	5 (50.0)		2 (20.0)		
<b>Grading</b>	G1 / G2	100	2 (2.0)	1 (1.0)	3 (3.0)	4 (4.0)	24 (24.0)	5 (5.0)	61 (61.0)
p < 0.001	G3	92	42 (45.7)	9 (9.8)	29 (31.5)	5 (5.4)	6 (6.5)		1 (1.1)

A negative or weak cg A expression was significantly associated with poor prognosis ( $p < 0.001$ ). The result of this statistical analysis is shown in Figure 18.

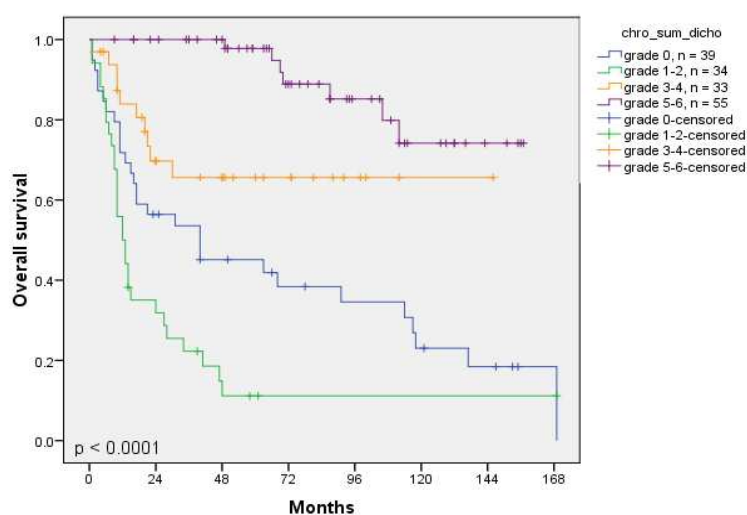

Figure 18. Cg A expression and overall survival in lung NET.



#### 4.2.4 Thyroid transcription factor-1 (TTF-1)

Any TTF-1 expression was detected in a total of 124 of 192 analyzable NET of the lung (64.6 %). Figure 19 illustrates a TTF-1 negative AC and a strong TTF-1 positive LCNEC. The relations between TTF-1 and histopathologic parameters are listed in Table 7. There was a significant positive correlation between strong TTF-1 positivity and high grade NET, presence of metastases, and higher grading G3.

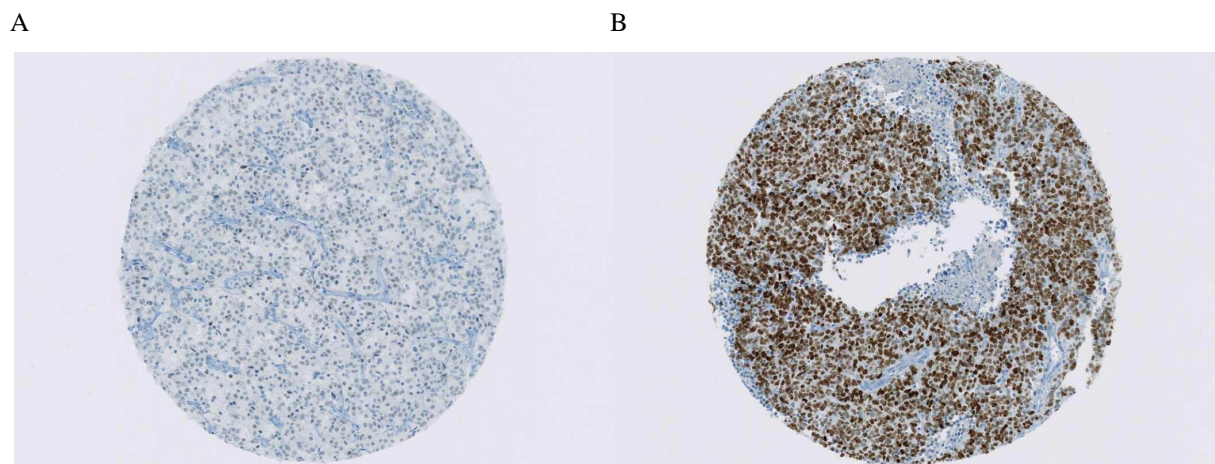

Figure 19. A: TTF-1 negative AC. Magnification: 10x.

B: Strong TTF-1 positive LCNEC. Magnification: 10x.



Table 7. TTF-1 expression and histopathologic parameters.

		TTF-1 sum intensity scores							
			0	1	2	3	4	5	6
		n	n (%)	n (%)	n (%)	n (%)	n (%)	n (%)	n (%)
<b>Histology</b>	SCLC	60	12 (20.0)	3 (5.0)	13 (21.7)	5 (8.3)	9 (15.0)	2 (3.3)	16 (26.7)
p < 0.001	TC	58	32 (55.2)	3 (5.2)	18 (31.0)	2 (3.4)	3 (5.2)		
	AC	42	22 (52.4)	4 (9.5)	13 (31.0)	1 (2.4)	2 (4.8)		
	LCNEC	32	2 (6.3)	5 (15.6)	8 (25.0)	3 (9.4)	4 (12.5)	1 (3.1)	9 (28.1)
<b>Tumour stage</b>	pT1 / pT2	159	59 (37.1)	13 (8.2)	45 (28.3)	9 (5.7)	14 (8.8)	1 (0.6)	18 (11.3)
p = 0.192	pT3 / pT4	14	4 (28.6)	1 (7.1)	2 (14.3)	2 (14.3)	1 (7.1)	1 (7.1)	3 (21.4)
<b>Nodal Status</b>	pN0 / pN1	151	58 (38.4)	10 (6.6)	40 (26.5)	11 (7.3)	13 (8.6)	1 (0.7)	18 (11.9)
p = 0.445	pN2 / pN3	22	5 (22.7)	4 (18.2)	7 (31.8)		2 (9.1)	1 (4.5)	3 (13.6)
<b>Metastasis</b>	cM0	166	63 (38.0)	14 (8.4)	43 (25.9)	9 (5.4)	15 (9.0)	2 (1.2)	20 (12.0)
p = 0.006	cM1	10			4 (40.0)	2 (20.0)	1 (10.0)		3 (30.0)
<b>Grading</b>	G1 / G2	100	54 (54.0)	7 (7.0)	31 (31.0)	3 (3.0)	5 (5.0)		
p < 0.001	G3	92	14 (15.2)	8 (8.7)	21 (22.8)	8 (8.7)	13 (14.1)	3 (3.3)	25 (27.2)

The result of the prognostic significance of TTF-1 expression in NET of the lung is shown in Figure 20. A strong (grade 5-6) TTF-1 expression was significantly associated with worse prognosis ( $p = 0.003$ ).

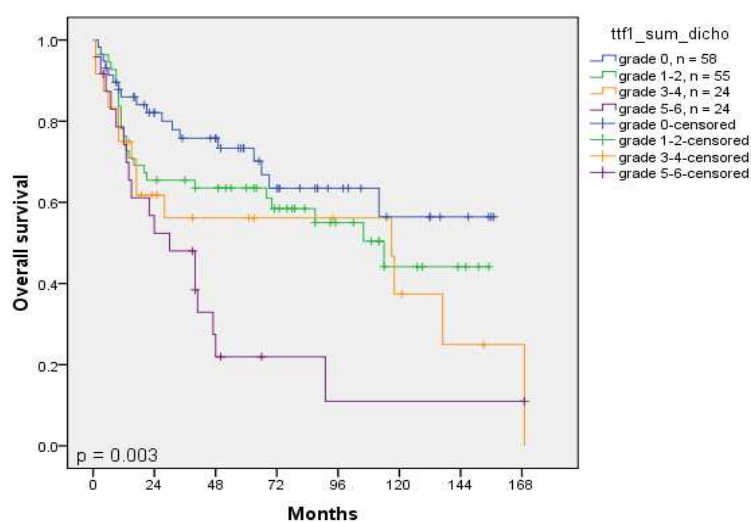

Figure 20. TTF-1 expression and overall survival in lung NET.

#### 4.2.5 Periostin (POSTN)

Any POSTN protein expression in the cytoplasm of tumour epithelia was observed in 183 of 192 analyzable NET of the lung (95.3 %), whereas stromal staining occurred in 165 tumours (85.9 %). A SCLC with POSTN negative cytoplasm and an AC with strong POSTN positive cytoplasm are illustrated in Figure 21a. Figure 21b indicates a TC with POSTN negative peritumoural stroma and a LCNEC with strong POSTN positive peritumoural stroma. The relations between POSTN upregulation in the tumour cell respectively in the peritumoural stroma and the histopathologic parameters are listed in Table 8a and 8b (see also Figure 22). POSTN immunoreactivity in the cytoplasm of carcinoids and LCNEC was higher than in the cytoplasm of SCLC ( $p < 0.001$ ). It was also correlated with lower stage (as a trend,  $p = 0.054$ ), absence of metastases ( $p = 0.047$ ) and lower grade ( $p < 0.001$ ). Inversely, peritumoural periostin expression was higher in SCLC and LCNEC than in carcinoids ( $p < 0.001$ ). Further, high stromal POSTN was correlated with higher stage pT ( $p = 0.048$ ), presence of lymph node ( $p = 0.05$ , as trend) and organ metastases ( $p = 0.006$ ).

Figure 21a. A: SCLC with POSTN negative cytoplasm. Magnification: 10x.

B: AC with strong POSTN positive cytoplasm. Magnification: 10x.

A



B

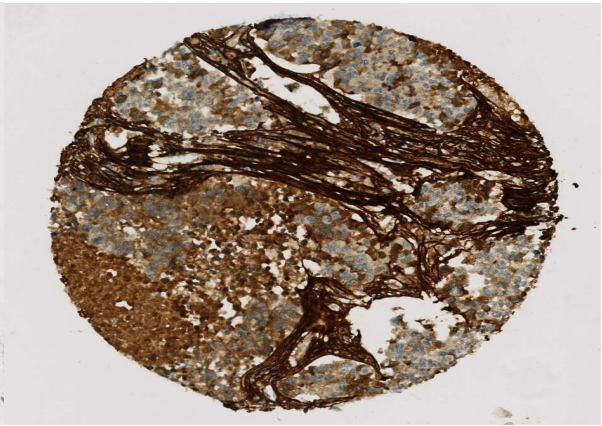

Figure 21b. A: TC with POSTN negative peritumoural stroma. Magnification: 10x.

B: LCNEC with strong POSTN positive peritumoural stroma. Magnification: 10x.

Table 8a. Tumour epithelial expression of POSTN and histopathological parameters.

			POSTN sum intensity scores in tumours						
			0	1	2	3	4	5	6
		n	n (%)	n (%)	n (%)	n (%)	n (%)	n (%)	n (%)
<b>Histology</b>	SCLC	60	6 (10.0)	6 (10.0)	16 (26.7)	11 (18.3)	12 (20.0)	2 (3.3)	7 (11.7)
p < 0.001	TC	58	2 (3.4)	2 (3.4)	2 (3.4)	7 (12.1)	17 (29.3)	5 (8.6)	23 (39.7)
	AC	42	1 (2.4)		1 (2.4)	5 (11.9)	12 (28.6)	3 (7.1)	20 (47.6)
	LCNEC	32		1 (3.1)	3 (9.4)	3 (9.4)	9 (28.1)	11 (34.4)	5 (15.6)
<b>Tumour stage</b>	pT1 / pT2	159	6 (3.8)	5 (3.1)	18 (11.3)	18 (11.3)	44 (27.7)	20 (12.6)	48 (30.2)
p = 0.054	pT3 / pT4	14		3 (21.4)	1 (7.1)	4 (28.6)	3 (21.4)	1 (7.1)	2 (14.3)
<b>Nodal Status</b>	pN0 / pN1	151	3 (2.0)	7 (4.6)	16 (10.6)	21 (13.9)	41 (27.2)	18 (11.9)	45 (29.8)
p = 0.302	pN2 / pN3	22	3 (13.6)	1 (4.5)	3 (13.6)	1 (4.5)	6 (27.3)	3 (13.6)	5 (22.7)
<b>Metastasis</b>	cM0	166	6 (3.6)	8 (4.8)	16 (9.6)	20 (12.0)	46 (27.7)	21 (12.7)	49 (29.5)
p = 0.047	cM1	10	1(10)		4 (40.0)	2 (20.0)	1 (10.0)		2 (20.0)
<b>Grading</b>	G1 / G2	100	3 (3.0)	2 (2.0)	3 (3.0)	12 (12.0)	29 (29.0)	8 (8.0)	43 (43.0)
p < 0.001	G3	92	6 (6.5)	7 (7.6)	19 (20.7)	14 (15.2)	21 (22.8)	13 (14.1)	12 (13.0)

Table 8b. POSTN expression in peritumoural stroma and histopathological parameters.

		POSTN sum intensity scores in peritumoural stroma							
		0	1	2	3	4	5	6	
		n	n (%)	n (%)	n (%)	n (%)	n (%)	n (%)	n (%)
<b>Histology</b>	SCLC	60	1 (1.7)	3 (5.0)	8 (13.3)	10 (16.7)	10 (16.7)	15 (25.0)	13 (21.7)
p < 0.001	TC	58	18 (31.0)	6 (10.3)	17 (29.3)	7 (12.1)	4 (6.9)	5 (8.6)	1 (1.7)
	AC	42	7 (16.7)	7 (16.7)	9 (21.4)	9 (21.4)	5 (11.9)	3 (7.1)	2 (4.8)
	LCNEC	32	1 (3.1)		2 (6.3)	4 (12.5)	7 (21.9)	10 (31.3)	8 (25.0)
<b>Tumour stage</b>	pT1 / pT2	159	26 (16.4)	15 (9.4)	32 (20.1)	25 (15.7)	20 (12.6)	24 (15.1)	17 (10.7)
p = 0.048	pT3 / pT4	14		1 (7.1)	2 (14.3)	2 (14.3)	3 (21.4)	4 (28.6)	2 (14.3)
<b>Nodal Status</b>	pN0 / pN1	151	23 (15.2)	15 (9.9)	33 (21.9)	22 (14.6)	22 (14.6)	21 (13.9)	15 (9.9)
p = 0.05	pN2 / pN3	22	3 (13.6)	1 (4.5)	1 (4.5)	5 (22.7)	1 (4.5)	7 (31.8)	4 (18.2)
<b>Metastasis</b>	cM0	166	26 (15.7)	16 (9.6)	34 (20.5)	26 (15.7)	22 (13.3)	24 (14.5)	18 (10.8)
p = 0.006	cM1	10			1 (10.0)	1 (10.0)	1 (10.0)	5 (50.0)	2 (20.0)
<b>Grading</b>	G1 / G2	100	25 (25.0)	13 (13.0)	26 (26.0)	16 (16.0)	9 (9.0)	8 (8.0)	3 (3.0)
p < 0.001	G3	92	2 (2.2)	3 (3.3)	10 (10.9)	14 (15.2)	17 (18.5)	25 (27.2)	21 (22.8)

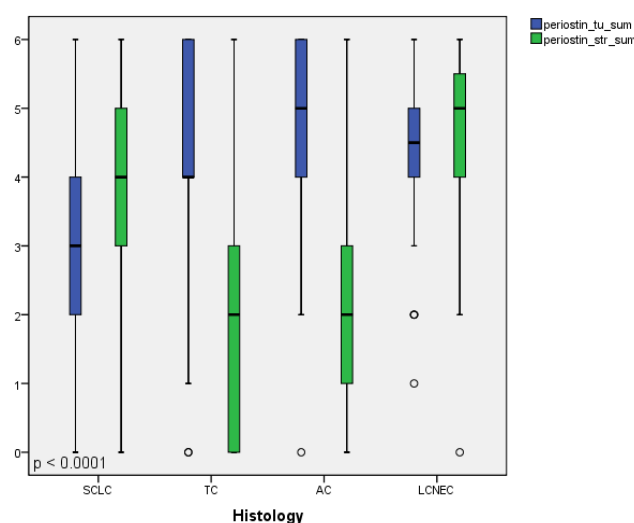

Figure 22. POSTN sum intensity scores in the NET cytoplasm and the surrounding desmoplastic stroma.

As shown in Figure 23a, there was no relevant difference between POSTN expression in epithelial tumour cells and overall survival ( $p = 0.139$ ). But a strong POSTN positivity in the peritumoural stroma was closely associated with worse prognosis, as seen in Figure 23b ( $p = 0.003$ ).

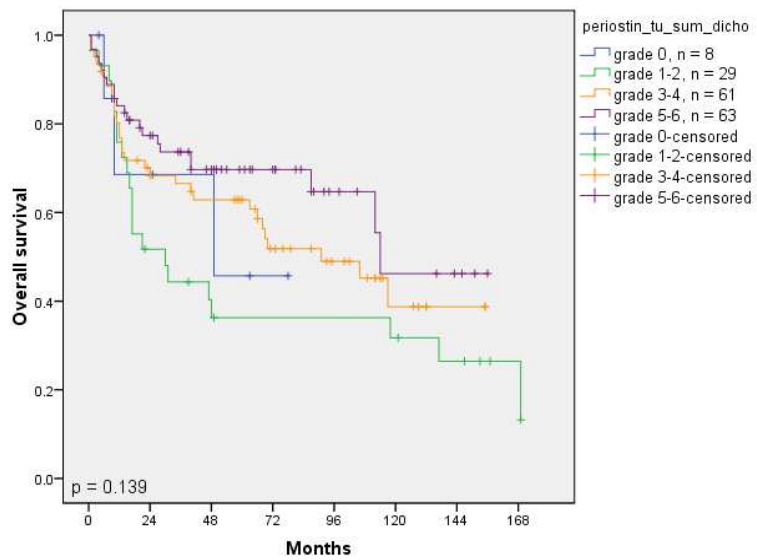

Figure 23a. Epithelial expression of POSTN and overall survival in lung NET.

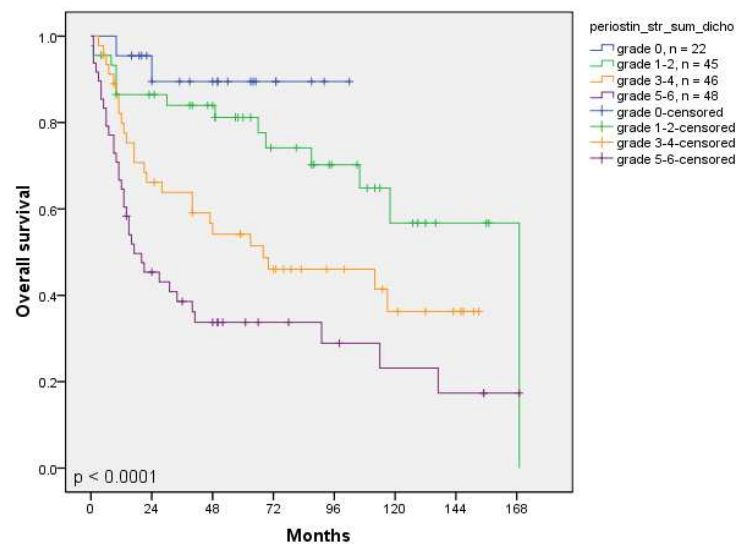

Figure 23b. POSTN expression in peritumoural stroma and overall survival in lung NET.

## 5 Discussion

Tissue microarrays (TMA) allow efficient analysis of molecular markers in malignant human tumours. Using 0.6 mm punch cores, > 600 different tumours may be scored simultaneously within a short a period of time without damaging or depleting too much tissue. Moreover, the costs for fluid agents used for analysis such as fluorescence in situ hybridization (FISH), RNA in situ hybridization (ISH) or immunohistochemistry (IHC) are significantly reduced. For one TMA section the same reaction volume is administered as needed for a single large section. TMAs also allow full anonymity of the tissue samples with preservation of the collected clinical information and simplify the research cooperation between various institutions. Although it must be kept in mind that a potential limitation of TMA is that small core samples might not be representative of an entire tumour, particularly so in heterogeneous cancers,<sup>34</sup> the use of TMA has the advantage of enabling protein profiling, which probably more closely reflects the biologic characteristics of the tumour cells than does RNA detection.

Besides histomorphological criteria, neuroendocrine (NE) markers (synaptophysin (syn), chromogranin A (cg A)) were helpful to classify all tumours. Rarely, both tumour TMA cores, especially considering cases of SCLC or LCNEC, showed no staining for both syn (SCLC 6.7 %, LCNEC 9.4 %) and cg A (SCLC 50 %, LCNEC 37.5 %). These tumours were nevertheless included in the study, since in the archival reports NE differentiation was verified via positivity for syn or cg A or via an additional marker such as CD56 or NSE. Cg A is generally assumed to be less significant than syn concerning NE differentiation.<sup>35</sup> This was also observable in the present cohort. *Rossi et al.*<sup>36</sup> found the following percentage of immunohistochemical expression in LCNEC for cg A (65%) and syn (53%). *Hiroshima et al.*<sup>37</sup> detected the following percentage of immunohistochemical staining with syn and cg A in SCLC (syn 57 %, cg A 36 %) and LCNEC (syn 77 %, cg A 59 %).

Molecular mechanisms associated with neuroendocrine tumours (NET) of the lung and cancer progression in general remain poorly understood. During the past decade, global gene expression profiling studies on various human cancer types, mainly relying on cDNA microarray technology, led to the identification of new candidate genes involved in cancer progression. In this study, special interest was given to the epithelial-mesenchymal transition (EMT) protein periostin (POSTN). Up-regulation of this protein was observed in various cancers such as breast<sup>38</sup>, colon<sup>39</sup>, head and neck<sup>40</sup> and oral<sup>41</sup> cancer. Previous work in non-small cell lung carcinoma (NSCLC) by *Sasaki et al.*<sup>42</sup> showed that POSTN immunoreactivity in serum could be determined using sandwich ELISA (enzyme linked immunosorbent assay).

Furthermore, POSTN mRNA was detected at the border of epithelial tumour cells and surrounding stroma.<sup>43</sup> Recently, *Soltermann et al.*<sup>44</sup> studied the prognostic relevance of this EMT indicator protein POSTN in NSCLC. POSTN was found to correlate with squamous cell histotype, higher pT, larger size and higher grade. Further, it was a prognosticator for decreased progression-free survival on univariate analysis (p-value 0.007). In general, POSTN protein seems to play an important role in invasion, angiogenesis, and metastasis, as demonstrated by using tumour cell lines and mice models. However, another study<sup>45</sup> has shown that the expression of POSTN is significantly downregulated in human bladder cancer tissues and that POSTN suppresses cell invasiveness and metastasis of cancer cells, thus rather acting as a tumour suppressor.

The major objective of this work was to comprehensively investigate both epithelial and stromal periostin (POSTN) expression in all 4 categories of NET of the lung and its correlation with histopathological parameters. Epithelial and stromal staining with any distinct POSTN intensity (grade 1-6) was seen in all four neuroendocrine (NE) categories. Epithelial POSTN expression with strong staining was found as follows: small cell lung carcinoma (SCLC) 15.0 %, typical carcinoid (TC) 48.3 %, atypical carcinoid (AC) 54.8 %, large cell neuroendocrine carcinoma (LCNEC) 50.0 %. POSTN immunoreactivity in the cytoplasm of TC/AC and LCNEC was higher than in the cytoplasm of SCLC. However, this could be primarily due to the fact that SCLCs have very scant cytoplasm. No relation with overall survival was observed. The functional significance of cytosolic POSTN expression in tumour epithelia still remains unclear. It does not seem to be an effect of passive influx, since mRNA is detectable by ISH.<sup>38,42-43</sup> Rather, tumour cells at the invasion front up-regulated expression of EMT proteins themselves in order to facilitate movement into their own newly formed desmoplastic stroma. No or weak stromal staining with POSTN was detected in over half of typical (70.7 %) and atypical carcinoids (54.8 %), whereas strong staining was observed with frequencies of 56.3 % in LCNEC and 46.7 % in SCLC. In other words, strong POSTN positivity in the peritumoural stroma correlates with high-grade NET of the lung ( $p < 0.001$ ). Both tumour entities thus have a highly active desmoplastic stroma. As expected and seen in Fig. 22, LCNEC has somewhat more stromal POSTN expression than SCLC. Large cell carcinomas generally have more prominent desmoplastic stroma than SCLCs, which present more “lymphoid tissue-like” with extensive necrosis. Some authors reported POSTN upregulation in about half of the NSCLC tumours<sup>46</sup> and a slight increase in POSTN serum levels from NSCLC patients.<sup>42</sup> Higher POSTN serum levels were also associated with higher T- or N-stage in SCLC patients;<sup>43</sup> but other authors found a down-regulation of POSTN gene transcription in SCLC tumours by in situ mRNA hybridization.<sup>47</sup> Furthermore, peritumoural



up-regulation of POSTN in SCLC and LCNEC is prognostically significant concerning overall survival ( $p = 0.003$ ). In addition to its prognostic significance.

A strong expression of the proliferation marker Ki-67 is associated with tumour stage, nodal status or grading in various types of tumours. Regardless of classic pathological parameters, presence of Ki-67 is also prognostically relevant in tumours such as bladder<sup>48-49</sup> or prostate cancer,<sup>50</sup> and is therefore routinely used in cancer diagnosis. Often, the Ki-67 labeling index (Mib-1) was adducted for the evaluation of Ki-67. It indicates the percentage of tumour cells expressing Ki-67 in a specific tumour site. An elevated Mib-1 is often associated with late tumour stage or high-grade of differentiation. However, it is difficult to find an optimal threshold, which allows statements about the prognosis. Depending on the analyzed tumour type, but also according to staining intensity and evaluation of each pathologist, the thresholds of Mib-1 vary considerably. To work around this problem, the scores of both cores of each tumour were added up to a sum of 0 to 6, which simplified the statistical calculations in this study.

Based on the present results and early studies<sup>7,13,51</sup> LCNEC have a higher proliferation activity than TC and AC. Thus, Ki-67 helps to distinguish low-grade from high-grade NE lung tumours. Furthermore, Ki-67 expression in SCLC and LCNEC correlates with pathological parameters such as tumour stage, nodal status, presence of metastasis or grading. A strong Ki-67 positivity in high-grade NET is significantly associated with poor survival ( $p < 0.0001$ ).

In lung tumours, thyroid transcription factor-1 (TTF-1) is mainly expressed in adenocarcinoma and high-grade NET (SCLC and LCNEC), but it is absent in squamous cell carcinoma (SCC).<sup>52-55</sup> The frequency of TTF-1 expression in SCLC (80 %), but not in LCNEC (93.7 %), found in this study are similar to the results published by *Folpe et al.*<sup>56</sup> and *Sturm et al.*<sup>57</sup> But there were also found frequencies of TTF-1 in 57 % of SCLC and 24 % of LCNEC.<sup>37</sup> A possible explanation for the high expression of TTF-1 in LCNEC in this study is that different antibody clones and IHC protocols are used. Immunoreactivity of TTF-1 is known to be clone-dependent. Further, these tumours could be combined with other histological tumour types such as SCLC or adenocarcinomas. A strong TTF-1 positivity was observed in high-grade NET, which was significantly associated with poor prognosis ( $p = 0.003$ ). As far as concerning SCLC, this was as well seen by *Hiroshima et al.*<sup>37</sup> This cohort study reported that 44.8 % of TC and 47.6 % of AC were TTF-1 positive. Some authors suggested a high specificity and sensitivity for TTF-1 immunohistochemistry following detection of pulmonary carcinoids<sup>58</sup> while others did not find any TTF-1 expression in typical and atypical carcinoids.<sup>29,37-38,57,59-60</sup> This discrepancy could be related to differences in



immunohistochemical techniques or in assessing the threshold of positivity. However, TTF-1 could be a helpful marker in differentiating pulmonary from gastrointestinal carcinoids.<sup>61-62</sup>

In general, the study shows that the possible heterogeneity within a tumour does not substantially affect the results of TMA analysis. Although the small tissue samples of TMA in individual cases are not always representative of the entire tumour, this error factor due to the large number of well-selected tumours and tumour areas is balanced, so that relevant clinical-pathological correlations remain detectable.<sup>32,63-66</sup>

The growing number of TMA-literature data shows that the TMA technology has become an indispensable tool in cancer research. It is expected that the use of TMA in particular to evaluate the clinical relevance of molecular changes is much easier. Furthermore, collected tumour collectives in large standardized prospective studies could be transferred to a TMA format, from which new opportunities would arise for cooperation, validation of research results and the achievement of an international consensus. For example, a new promising prognostic factor in all existing analog collectives could be verified within a short period of time. Such a decision was recently taken for e.g. the EML4-ALK translocation in NSCLC by ETOP (European Thoracic Oncology Platform). In order to obtain consistent FISH data, all TMAs must have the same design, consisting of 4 cores of 1 mm diameter each per tumour.

In conclusion, this immunohistochemical investigation describes the differential expression in both tumour epithelial and peritumoural stroma of the EMT protein periostin in the 4 major categories of lung NET and its correlation to histopathological and prognostic factors. Aggressive clinical behaviour of SCLC and LCNEC corresponds not only with high mitotic proliferation rate but also with the formation of a prominent desmoplastic stroma with high metabolic activity.

## 6 References

1. Berrut Sylvie, Junker Christoph. Von Generation zu Generation. Entwicklung der Todesursachen 1970 bis 2004. Bundesamt für Statistik, Neuchâtel 2008.
2. Ferlay J, Parkin DM, Teppo L, Thomas DB, Whelan SL. Cancer incidence in five continents, vol VIII. IARC 2002, Lyon.
3. Tomić I, Petrović M, Plavec G, Ilić S. Influence of chemiotherapeutic protocol and neuroendocrine differentiation on metastatic non-small cell lung cancer treatment results. *Vojnosanit Pregl.* 2007 Sep; 64(9): 591-6.
4. Travis WD, Colby TV, Corrin B, Shimosato Y, Brambilla E, Sobin LH. Histological Typing of Lung and Pleural Tumours. 3rd ed. Heidelberg, Germany: Springer; 1999. World Health Organization International Histological Classification of Tumours.
5. Travis W, Brambilla E, Müller-Hermelink H, Harris CC. Pathology and genetics of tumours of the lung, pleura, thymus and heart. IARC 2004, Lyon.
6. Onuki N, Wistuba II, Travis WD, Virmani AK, Yashima K, Brambilla E, Hasleton P, Gazdar AF. Genetic changes in the spectrum of neuroendocrine lung tumors. *Cancer.* 1999 Feb 1; 85(3): 600-7.
7. Travis WD, Linnoila I, Tsokos MG, , Hitchcock CL, Cutler GB Jr, Nieman L, Chrousos G, Pass H, Doppman J. Neuroendocrine tumors of the lung with proposed criteria for large cell neuroendocrine carcinoma. *Am J Surg Pathol.* 1991 Jun; 15(6): 529-53.
8. Travis WD. Advances in neuroendocrine lung tumors. *Ann Oncol.* 2010 Oct; 21 Suppl 7: vii65-vii71.
9. Jiang SX, Kameya T, Shoji M, Dobashi Y, Shinada J, Yoshimura H. Large cell neuroendocrine carcinoma of the lung: a histologic and immunohistochemical study of 22 cases. *Am J Surg Pathol.* 1998 May; 22(5): 526-37.
10. Dresler CM, Ritter JH, Patterson GA, Ross E, Bailey MS, Wick MR. Clinical-pathologic analysis of 40 patients with large cell neuroendocrine carcinoma of the lung. *Ann Thorac Surg.* 1997 Jan; 63(1): 180-5.
11. Asamura H, Kameya T, Matsuno Y, Noguchi M, Tada H, Ishikawa Y, Yokose T, Jiang SX, Inoue T, Nakagawa K, Tajima K, Nagai K. Neuroendocrine Neoplasms of the Lung: A Prognostic Spectrum. *J Clin Oncol.* 2006 Jan 1; 24(1): 70-6.
12. Shao YJ, Wang YY, Meng CT, Wang YZ. Treatment and prognosis of 77 cases of small cell lung cancer. *Zhongguo Yi Xue Ke Xue Yuan Xue Bao.* 2010 Aug; 32(4): 394-7. Chinese.
13. Iyoda A, Hiroshima K, Moriya Y, Takiguchi Y, Sekine Y, Shibuya K, Iizasa T, Kimura H, Nakatani Y, Fujisawa T. Prospective study of adjuvant chemotherapy for pulmonary large cell neuroendocrine carcinoma. *Ann Thorac Surg.* 2006 Nov; 82(5): 1802-7.
14. Rossi G, Cavazza A, Marchioni A, Longo L, Migaldi M, Sartori G, Bigiani N, Schirosi L, Casali C, Morandi U, Facciolo N, Maiorana A, Bavieri M, Fabbri LM, Brambilla E. Role of chemotherapy and the receptor tyrosine kinases KIT, PDGFRa, PDGFRb, and met in large-cell neuroendocrine carcinoma of the lung. *J Clin Oncol.* 2005 Dec; 23(34): 8774-85.
15. Yamazaki S, Sekine I, Matsuno Y, Takei H, Yamamoto N, Kunitoh H, Ohe Y, Tamura T, Kodama T, Asamura H, Tsuchiya R, Saijo N. Clinical responses of large cell neuroendocrine carcinoma of the lung to cisplatin-based chemotherapy. *Lung Cancer.* 2005 Aug; 49(2): 217-23. Epub 2005 Mar 17.

16. Veronesi G, Morandi U, Alloisio M, Terzi A, Cardillo G, Filosso P, Rea F, Facciolo F, Pelosi G, Gandini S, Calabrò F, Casali C, Marulli G, Spaggiari L. Large cell neuroendocrine carcinoma of the lung: a retrospective analysis of 144 surgical cases. *Lung Cancer*. 2006 Jul; 53(1): 111-5. Epub 2006 May 11.
17. Seigneurin D, Guillaud P. Ki-67 antigen, a cell cycle and tumor growth marker. *Pathol Biol*. 1991 (Paris); 39: 1020-8.
18. Guinebretiere JM, Sabourin JC. Ki-67, marker of proliferation. *Ann Pathol*. 1997 Mar; 17(1): 25-30.
19. Scholzen T, Gerdes J. The Ki-67 protein: from the known and the unknown. *J Cell Physiol*. 2000 Mar; 182(3): 311-22.
20. Iyoda A, Hiroshima K, Moriya Y, Mizobuchi T, Otsuji M, Sekine Y, Shibuya K, Iizasa T, Saitoh Y, Fujisawa T. Pulmonary large cell neuroendocrine carcinoma demonstrates high proliferative activity. *Ann Thorac Surg*. 2004 Jun; 77(6): 1891-5, discussion 1895.
21. Pelosi G, Rodriguez J, Viale G, Rosai J. Typical and atypical pulmonary carcinoid tumor overdiagnosed as small-cell carcinoma on biopsy specimens: a major pitfall in the management of lung cancer patients. *Am J Surg Pathol* 2005 Feb; 29(2): 179-87.
22. Aslan DL, Gulbahce HE, Pambuccian SE, Manivel JC, Jessurun J. Ki-67 immunoreactivity in the differential diagnosis of pulmonary neuroendocrine neoplasms in specimens with extensive crush artifact. *Am J Clin Pathol*. 2005 Jun; 123(6): 874-8.
23. Lau SK, Luthringer DJ, Eisen RN. Thyroid transcription factor-1: a review. *Appl Immunohistochem Mol Morphol*. 2002 Jun; 10(2): 97-102.
24. Katoh R, Kawaoi A, Miyagi E, Li X, Suzuki K, Nakamura Y, Kakudo K. Thyroid transcription factor-1 in normal, hyperplastic, and neoplastic follicular thyroid cells examined by immunohistochemistry and nonradioactive in situ hybridization. *Mod Pathol*. 2000 May; 13(5): 570-6.
25. Lee EB, Tihan T, Scheithauer BW, Zhang PJ, Gonatas NK. Thyroid transcription factor 1 expression in sellar tumors: a histogenetic marker? *J Neuropathol Exp Neurol*. 2009 May; 68(5): 482-8.
26. Greenburg G, Hay ED. Epithelia suspended in collagen gels can lose polarity and express characteristics of migrating mesenchymal cells. *J Cell Biol*. 1982 Oct; 95(1): 333-9.
27. Yang J, Weinberg RA. Epithelial-mesenchymal transition: at the crossroads of development and tumor metastasis. *Dev Cell*. 2008 Jun; 14(6): 818-29.
28. Zinn K, McAllister L, Goodman CS. Sequence analysis and neuronal expression of fasciclin I in grasshopper and drosophila. *Cell*. 1988; 53: 577-687.
29. Takeshita S, Kikuno R, Tezuka K, Amann E. Osteoblast-specific factor 2: cloning of putative bone adhesion protein with homology with the insect protein fasciclin I. *Biochem J*. 1993 Aug; 294(Pt 1): 271-8.
30. Horiuchi K, Amizuka N, Takeshita S, Takamatsu H, Katsuura M, Ozawa H, Toyama Y, Bonewald LF, Kudo A. Identification and characterization of a novel protein, periostin, with restricted expression to periosteum and periodontal ligament and increased expression by transforming growth factor beta. *J Bone Miner Res*. 1999 Jul; 14(7): 1239-49.
31. Wittekind C, Meyer HJ, Bootz F. *TNM Klassifikation maligner Tumoren: 6th Edition*. Heidelberg: Springer-Verlag Heidelberg, 2002.

32. Kononen J, Bubendorf L, Kallioniemi A, Bärklund M, Schraml P, Leighton S, Torhorst J, Mihatsch MJ, Sauter G, Kallioniemi OP. Tissue microarrays for high-throughput molecular profiling of tumor specimens. *Nat Med*. 1998 Jul; 4(7): 844-7.
33. Hsu SM, Raine L, Fanger H. A comparative study of the PAP method and avidin-biotin-complex method for studying polypeptide hormones with radioimmunoassay antibodies. *Am J Clin Pathol*. 1981 May; 75(5): 734-8.
34. Shergill IS, Shergill NK, Araya M, Patel HR. Tissue microarrays: a current medical research tool. *Curr Med Res Opin*. 2004 May; 20(5): 707-12.
35. Kasprzak A, Zabel M, Biczysko W. Selected markers (chromogranin A, neuron-specific enolase, synaptophysin, protein gene product 9.5) in diagnosis and prognosis of neuroendocrine pulmonary tumours. *Pol J Pathol*. 2007; 58(1): 23-33.
36. Rossi G, Marchioni A, Milani M, Scotti R, Foroni M, Cesinaro A, Longo L, Migaldi M, Cavazza A. TTF-1, cytokeratin 7, 34betaE12, and CD56/NCAM immunostaining in the subclassification of large cell carcinomas of the lung. *Am J Clin Pathol*. 2004 Dec; 122(6): 884-93.
37. Hiroshima K, Iyoda A, Shida T, Shibuya K, Iizasa T, Kishi H, Tanizawa T, Fujisawa T, Nakatani Y. Distinction of pulmonary large cell neuroendocrine carcinoma from small cell lung carcinoma: a morphological, immunohistochemical, and molecular analysis. *Mod Pathol*. 2006 Oct;19(10):1358-68. Epub 2006 Jul 7.
38. Shao R, Bao S, Bai X, Blanchette C, Anderson RM, Dang T, Gishizky ML, Marks JR, Wang XF. Acquired expression of periostin by human breast cancers promotes tumor angiogenesis through up-regulation of vascular endothelial growth factor receptor 2 expression. *Mol Cell Biol*. 2004 May; 24(9): 3992-4003.
39. Bao S, Ouyang G, Bai X, Huang Z, Ma C, Liu M, Shao R, Anderson RM, Rich JN, Wang XF. Periostin potently promotes metastatic growth of colon cancer by augmenting cell survival via the Akt/PKB pathway. *Cancer Cell*. 2004 Apr; 5(4): 329-39.
40. Kudo Y, Ogawa I, Kitajima S, Kitagawa M, Kawai H, Gaffney PM, Miyauchi M, Takata T. Periostin promotes invasion and anchorage-independent growth in the metastatic process of head and neck cancer. *Cancer Res*. 2006 Jul 15; 66(14): 6928-35.
41. Siriwardena BS, Kudo Y, Ogawa I, Kitagawa M, Kitajima S, Hatano H, Tilakaratne WM, Miyauchi M, Takata T. Periostin is frequently overexpressed and enhances invasion and angiogenesis in oral cancer. *Br J Cancer*. 2006 Nov 20; 95(10): 1396-403. Epub 2006 Oct 24.
42. Sasaki H, Dai M, Auclair D, Fukai I, Kiriya M, Yamakawa Y, Fujii Y, Chen LB. Serum level of the periostin, a homologue of an insect cell adhesion molecule, as a prognostic marker in nonsmall cell lung carcinomas. *Cancer*. 2001 Aug 15; 92(4): 843-8. Erratum in: *Cancer*. 2002 Dec 15; 95(12): 2580.
43. Sasaki H, Yu CY, Dai M, Tam C, Loda M, Auclair D, Chen LB, Elias A. Elevated serum periostin levels in patients with bone metastases from breast but not lung cancer. *Breast Cancer Res Treat*. 2003 Feb; 77(3): 245-52.
44. Soltermann A, Tischler V, Arbogast S, Braun J, Probst-Hensch N, Weder W, Moch H, Kristiansen G. Prognostic significance of epithelial-mesenchymal and mesenchymal-epithelial transition protein expression in non-small cell lung cancer. *Clin Cancer Res*. 2008 Nov 15; 14(22): 7430-7.

45. Kim CJ, Yoshioko N, Tambe Y, Kushima R, Okada Y, Inoue H. Periostin is down-regulated in high grade human bladder cancers and suppresses in vitro cell invasiveness and in vivo metastasis of cancer cells. *Int J Cancer*. 2005 Oct 20; 117(1) :51-8.
46. Sasaki H, Lo KM, Chen LB, Auclair D, Nakashima Y, Moriyama S, Fukai I, Tam C, Loda M, Fujii Y. Expression of Periostin, homologous with an insect cell adhesion molecule, as a prognostic marker in non-small cell lung cancers. *Jpn J Cancer Res*. 2001 Aug; 92(8): 869-73.
47. Yoshioka N, Fuji S, Shimakage M, Kodama K, Hakura A, Yutsudo M, Inoue H, Nojima H. Suppression of anchorage-independent growth of human cancer cell lines by the TRIF52 / periostin / OSF-2 gene. *Exp Cell Res*. 2002 Sept; 279(1): 91-9.
48. Mulder AH, Van Hooftgem JC, Sylvester R, ten Kate FJ, Kurth KH, Ooms EC, Van der Kwast TH. Prognostic factors in bladder carcinoma: histologic parameters and expression of a cell cycle-related nuclear antigen (Ki-67). *J Pathol*. 1992 Jan; 166(1): 37-43.
49. Tsuji M, Kojima K, Murakami Y, Kanayama H, Kagawa S. Prognostic value of Ki-67 antigen and p53 protein in urinary bladder cancer: immunohistochemical analysis of radical cystectomy specimens. *Br J Urol*. 1997 Mar; 79(3): 367-72.
50. Aaltomaa S, Lipponen P, Vesalainen S, Ala-Opas M, Eskelinen M, Syrjanen K. Value of Ki-67 immunolabelling as a prognostic factor in prostate cancer. *Eur Urol*. 1997; 32(4): 410-5.
51. Rusch VW, Klimstra DS, Venkatraman ES. Molecular markers help characterize neuroendocrine lung tumors. *Ann Thorac Surg*. 1996 Sep; 62(3): 798-809; discussion 809-10.
52. Kaufmann O, Dietel M. Thyroid transcription factor-1 is the superior immunohistochemical marker for pulmonary adenocarcinomas and large cell carcinomas compared to surfactant proteins A and B. *Histopathology*. 2000 Jan; 36(1): 8-16.
53. Ordóñez NG. Thyroid transcription factor-1 is a marker of lung and thyroid carcinomas. *Adv Anat Pathol*. 2000 Mar; 7(2):123-7.
54. Sturm N, Lantuejoul S, Laverriere MH, Papotti M, Brichon PY, Brambilla C, Brambilla E. Thyroid transcription factor 1 and cytokeratins 1, 5, 10, 14 (34βE12) expression in basaloid and large-cell neuroendocrine carcinomas of the lung. *Hum Pathol*. 2001 Sep; 32(9): 918-25.
55. Nakamura N, Miyagi E, Murata S, Kawaoi A, Katoh R. Expression of thyroid transcription factor-1 in normal and neoplastic lung tissues. *Mod Pathol*. 2002 Oct; 15(10): 1058-67.
56. Folpe AL, Gown AM, Lamps LW, Garcia R, Dail DH, Zarbo RJ, Schmidt RA. Thyroid transcription factor-1: immunohistochemical evaluation in pulmonary neuroendocrine tumors. *Mod Pathol*. 1999 Jan; 12(1): 5-8.
57. Sturm N, Rossi G, Lantuejoul S, Papotti M, Frachon S, Claraz C, Brichon PY, Brambilla C, Brambilla E. Expression of thyroid transcription factor-1 in the spectrum of neuroendocrine cell lung proliferation with special interest in carcinoids. *Hum Pathol*. 2002 Feb; 33(2): 175-82.
58. Oliveira AM, Tazelaar HD, Myers JL, Erickson LA, Lloyd RV. Thyroid transcription factor-1 distinguishes metastatic pulmonary from well-differentiated neuroendocrine tumors of other sites. *Am J Surg Pathol*. 2001 Jun; 25(6): 815-9.
59. Chang YL, Lee YC, Liao WY, Wu CT. The utility and limitation of thyroid transcription factor-1 protein in primary and metastatic pulmonary neoplasms. *Lung Cancer*. 2004 May; 44(2): 149-57.

60. Zamecnik J, Kodet R. Value of thyroid transcription factor-1 and surfactant apoprotein A in the differential diagnosis of pulmonary carcinomas: a study of 109 cases. *Virchows Arch.* 2002 Apr; 440(4): 353-61. Epub 2001 Oct 19.
61. Saqi A, Alexis D, Remotti F, Bhagat G. Usefulness of CDX2 and TTF-1 in differentiating gastrointestinal from pulmonary carcinoids. *Am J Clin Pathol.* 2005 Mar; 123(3): 394-404.
62. Lin X, Saad RS, Luckasevic TM, Silverman JF, Liu Y. Diagnostic value of CDX-2 and TTF-1 expressions in separating metastatic neuroendocrine neoplasms of unknown origin. *Appl Immunohistochem Mol Morphol.* 2007 Dec; 15(4): 407-14.
63. Moch H, Schraml P, Bubendorf L, Mirlacher M, Kononen J, Gasser T, Mihatsch MJ, Kallioniemi OP, Sauter G. High-throughput tissue microarray analysis to evaluate genes uncovered by cDNA microarray screening in renal cell carcinoma. *Am J Pathol.* 1999 Apr; 154(4): 981-6.
64. Hoos A, Urist MJ, Stojadinovic A, Mastorides S, Dudas ME, Leung DH, Kuo D, Brennan MF, Lewis JJ, Cordon-Cardo C. Validation of tissue microarrays for immunohistochemical profiling of cancer specimens using the example of human fibroblastic tumors. *Am J Pathol.* 2001 Apr; 158(4): 1245-51.
65. Zhang D, Salto-Tellez M, Putti TC, Do E, Koay ES. Reliability of tissue microarrays in detecting protein expression and gene amplification in breast cancer. *Mod Pathol.* 2003 Jan; 16(1): 79-84.
66. Simon R, Mirlacher M, Sauter G. Tissue microarrays. *Biotechniques.* 2004 Jan; 36(1): 98-105.

## **7 Acknowledgements**

I would like to thank the following persons in supporting me with my thesis:

Dr. med. A. Soltermann (supervising tutor)

Prof. Dr. med. H. Moch (Institute for Surgical Pathology, University Hospital Zurich)

Prof. Dr. med. A. Perren (Institute of Pathology, University Hospital Bern)

Prof. Dr. med. P. Komminoth (Institute of Pathology, Triemli Hospital, Zurich)

Dr. med. C. Oehlschlegel (Institute of Pathology, Cantonal Hospital of St. Gallen)

Prof. Dr. med. B. Seifert (Department of Biostatistics, University of Zurich)

Mrs. M. Storz (biomedical analyst)

Mrs. S. Behnke (biomedical analyst)

This work is dedicated to my beloved parents.

## 8 Curriculum Vitae

### **Andrej Christopher Atanassoff, Stäfa ZH**

31.01.1982	Born in Cologne, Germany
1989-1994	Elementary school, Feldmeilen, ZH
1994-1997	Brown Middle School, Madison, CT, USA
1997-1998	Daniel Hand High School, Madison, CT, USA
1998-2002	Gymnasium, Landschulheim Schloss Ising, Chiemsee in Bavaria (Bayrisches Abitur, main subjects: Mathematics and Biology)
2002-2009	School of Medicine, University of Zurich
10/2009	Medical licensure, University of Zurich
2009-2011	Resident in pathology, Cantonal Hospital of Münsterlingen, TG, Switzerland
2011	Resident in radiology, Cantonal Hospital of Baden, AG, Switzerland