



**University of
Zurich**^{UZH}

**Zurich Open Repository and
Archive**

University of Zurich
University Library
Strickhofstrasse 39
CH-8057 Zurich
www.zora.uzh.ch

Year: 2013

Rapidly vanishing hyperthyroidism

Gerber, P A ; Soll, C ; Schmid, C

DOI: <https://doi.org/10.1093/qjmed/hcr248>

Posted at the Zurich Open Repository and Archive, University of Zurich

ZORA URL: <https://doi.org/10.5167/uzh-55535>

Journal Article

Accepted Version

Originally published at:

Gerber, P A; Soll, C; Schmid, C (2013). Rapidly vanishing hyperthyroidism. QJM, 106(1):69-70.

DOI: <https://doi.org/10.1093/qjmed/hcr248>

Rapidly vanishing hyperthyroidism

Philipp A. Gerber¹, MD, Christopher Soll², MD, and Christoph Schmid¹, MD

Department of Endocrinology, Diabetes and Clinical Nutrition, University Hospital Zurich, Switzerland (1) and Department of Visceral and Transplantation Surgery, University Hospital Zurich, Switzerland (2)

Corresponding author:

Philipp A. Gerber, MD

Department of Endocrinology, Diabetes and Clinical Nutrition

University Hospital Zurich

Ramistrasse 100

CH - 8091 Zurich

Switzerland

Phone +41 44 255 97 36

Fax +41 44 255 44 47

E-mail philipp.gerber@usz.ch

Conflict of interest: There is no conflict of interest to declare.

Authorship: All authors had access to the data and participated in writing the manuscript.

Funding: There was no funding supporting this study.

Case 1

A 37-year-old lady known for Graves' disease with persistent hyperthyroidism had been deliberately treated and prepared for planned thyroidectomy with oral iodine (10 mg daily for 5 days), resulting in normal fT4 (free T4) levels before surgery (figure 1, patient 1).

Case 2

A few months later, a 38-year-old lady was admitted to our hospital with symptoms and signs suggestive for acute appendicitis, and laparoscopic emergency surgery was performed. Due to symptoms typical for hyperthyroidism (weight loss of 6kg, sleeplessness, increased perspiration) that had been present for 4 months, thyroid hormones were checked. Indeed, TSH was suppressed, and fT4 was >100 pmol/l (normal range 12.3-20.2 pmol/l) immediately before and still 98.2 pmol/l one day after surgery. The patient was discharged from the hospital and seen 3 days later as an outpatient at the department of endocrinology for further diagnostic evaluation and treatment of hyperthyroidism. At this time, the diagnosis of Graves' disease was made; TSH receptor antibodies were detected. However, since fT4 had dropped to 28.8pmol/l, it was decided to observe the clinical course; at day 12 after surgery, fT4 was 15.2 pmol/l. One week later (day 18 after surgery), fT4 level was >100 pmol/l again. Therapy with carbimazole was started and possible causes of the transient remission of thyrotoxicosis were discussed.

When plotting the fT4 concentration against time (figure 1, patient 2), a striking resemblance to the course of patient 1 appeared, thus suggesting iodine contamination. The only potential source of excessive iodine which could be identified was disinfection

of the patient's intact skin (abdomen) with 200ml of 10% Povidone-Iodine (Betadine®) prior to the appendectomy as well as disinfection of the three trocar entry incisions after closure of the abdominal wall fascia with 5ml of the same substance.

Discussion

Thyroid hormone production is inhibited by acute iodine excess, but resumes after a few days even if the iodine excess persists ("escape").¹ The initial inhibitory effect has been used for the preoperative treatment of Graves' disease for many years.² The case with accidental exposure to Povidone-Iodine (Betadine®) during appendectomy described here did not undergo thyroid surgery, and hyperthyroidism recurred. Of interest, topical iodine exposure by means of an apparently minimal single dose was limited to the intact skin and the incisions made for the three trocars during laparoscopic surgery, resulting in the classical sequence of thyroid hormone changes similar to that observed in patients who are deliberately treated with iodine.

Hyperthyroidism may occasionally follow the administration of iodine-containing radiocontrast agents to subjects with multinodular goiter but euthyroidism or subclinical hyperthyroidism at baseline.³ Transient control and remission of preexisting hyperthyroidism is another potential response to excessive iodine exposure and may be observed incidentally, as illustrated by our unique second case, undergoing abdominal rather than planned thyroid surgery.

References

1. Wolff J, Chaikoff IL. Plasma inorganic iodide as a homeostatic regulator of thyroid function. *The Journal of biological chemistry*. 1948; 174(2): 555-64.
2. Plummer HS. Results of Administering Iodine to Patients Having Exophthalmic Goiter. *JAMA*. 1923; 80(26): 1955.
3. de Bruin TW. Iodide-induced hyperthyroidism with computed tomography contrast fluids. *Lancet*. 1994; 343(8906): 1160-1.

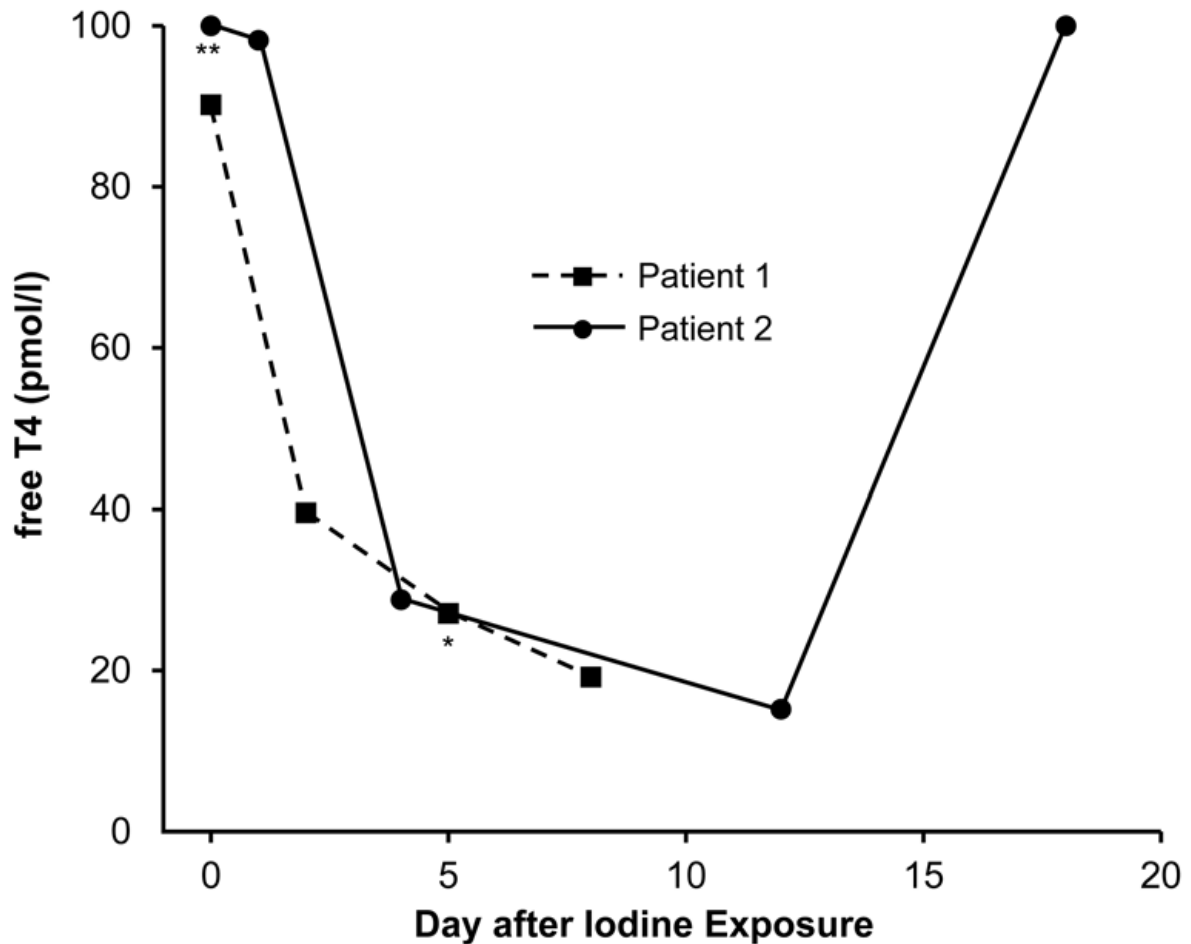

Figure legend, Figure 1

Time course of free T4 in two patients suffering from Graves' disease, one with deliberate exposure to iodine before thyroid surgery (patient 1, squares) at time point 0, and one undergoing laparoscopic surgery with accidental iodine exposure (patient 2,

circles). * indicates the time of thyroidectomy in patient 1, ** indicates the time of appendectomy in patient 2.