



Year: 2012

Pityriasis lichenoides et varioliformis acuta with numerous CD30(+) cells: a variant mimicking lymphomatoid papulosis and other cutaneous lymphomas. A clinicopathologic, immunohistochemical, and molecular biological study of 13 cases

Kempf, Werner ; Kazakov, Dmitry V ; Palmedo, Gabriele ; Fraitag, Sylvie ; Schaerer, Leo ; Kutzner, Heinz

Abstract: Pityriasis lichenoides comprises a clinicopathologic spectrum of cutaneous inflammatory disorders, with the 2 most common variants being pityriasis lichenoides et varioliformis acuta (PLEVA) and pityriasis lichenoides chronica. The aim of the study was to describe 13 cases of a unique PLEVA variant characterized in the conspicuous CD30 component and thus mimicking lymphomatoid papulosis (LyP), a condition currently classified in the spectrum of CD30 lymphoproliferative disorders. The cohort included 10 female and 3 male patients whose ages at diagnosis ranged from 7 to 89 years (mean 41 y; median 39 y). The clinical manifestation was that of PLEVA, with small erythematous macules quickly evolving into necrotic papules. No waxing and waning was seen on follow-up in any of the cases. Histopathologically, typical features of PLEVA were present, but an unusual finding was occurrence of a considerable number of CD30 small lymphocytes as detected immunohistochemically. Over half of the cases also displayed a large number of CD8 cells and showed coexpression of CD8 and CD30 in the intraepidermal and dermal component of the infiltrate. Of the 11 cases of PLEVA studied for T-cell receptor gene rearrangement, 6 evidenced a monoclonal T-cell population, and 5 were polyclonal. Parvovirus B19 (PVB19) DNA was identified in 4 of 10 cases investigated, and positive serology was observed for PVB19 in 2 patients, altogether suggesting that PVB19 is pathogenetically linked to PLEVA at least in a subset of cases. The presence of CD30 lymphocytes and CD8 lymphocytes would be consistent with an inflammatory antiviral response, as CD30, even atypically appearing lymphoid cells have been identified in some viral skin diseases. The main significance of the PLEVA variant is, however, its potential confusion with LyP or some cytotoxic lymphomas. Admittedly, the CD30 PLEVA variant described herein and LyP show considerable overlap if one takes into account all known variations of the 2 conditions recognized in recent years, thus suggesting that LyP and PLEVA may be much more biologically closely related entities than currently thought or can even occur on a clinicopathologic spectrum.

DOI: <https://doi.org/10.1097/PAS.0b013e31824f4f66>

Posted at the Zurich Open Repository and Archive, University of Zurich

ZORA URL: <https://doi.org/10.5167/uzh-67834>

Journal Article

Accepted Version

Originally published at:

Kempf, Werner; Kazakov, Dmitry V; Palmedo, Gabriele; Fraitag, Sylvie; Schaerer, Leo; Kutzner, Heinz (2012). Pityriasis lichenoides et varioliformis acuta with numerous CD30(+) cells: a variant mimicking

lymphomatoid papulosis and other cutaneous lymphomas. A clinicopathologic, immunohistochemical, and molecular biological study of 13 cases. *American Journal of Surgical Pathology*, 36(7):1021-1029.
DOI: <https://doi.org/10.1097/PAS.0b013e31824f4f66>

American Journal of Surgical Pathology

Pityriasis lichenoides et varioliformis acuta with numerous CD30+ cells: a variant mimicking lymphomatoid papulosis and other cutaneous lymphomas. A clinicopathological, immunohistochemical and molecular biological study of 13 cases. --Manuscript Draft--

| | |
|--|---|
| Manuscript Number: | AJSP-D-12-00017R1 |
| Full Title: | Pityriasis lichenoides et varioliformis acuta with numerous CD30+ cells: a variant mimicking lymphomatoid papulosis and other cutaneous lymphomas. A clinicopathological, immunohistochemical and molecular biological study of 13 cases. |
| Article Type: | Original Article |
| Keywords: | cutaneous lymphoma, CD30, lymphomatoid papulosis, pityriasis lichenoides, Parvovirus B19 |
| Corresponding Author: | Werner Kempf, M.D. Kempf und Pfaltz Zurich, SWITZERLAND |
| Corresponding Author Secondary Information: | |
| Corresponding Author's Institution: | Kempf und Pfaltz |
| Corresponding Author's Secondary Institution: | |
| First Author: | Werner Kempf, M.D. |
| First Author Secondary Information: | |
| Order of Authors: | Werner Kempf, M.D. |
| | Dmitry Kazakov |
| | Gabriele Palmedo |
| | Sylvie Fraitag |
| | Leo Schaerer |
| | Heinz Kutzner |
| Order of Authors Secondary Information: | |
| Abstract: | <p>Pityriasis lichenoides comprises a clinicopathological spectrum of cutaneous inflammatory disorders, with the two most common variants, pityriasis lichenoides et varioliformis acuta (PLEVA) and pityriasis lichenoides chronica. The aim of the study is to describe 13 cases of a unique PLEVA variant characterized with a conspicuous CD30+ component and thus mimicking lymphomatoid papulosis (LyP), a condition currently classified with a spectrum of CD30+ lymphoproliferative disorders. The cohort included 10 female and 3 male patients whose age at diagnosis ranged from 7 to 89 years (mean 41 years; median 39 years). The clinical manifestation was that of PLEVA, with small erythematous macules quickly evolving into necrotic papules. There was no waxing and waning course on follow-up in any of the cases.</p> <p>Histopathologically, typical features of PLEVA were present but an unusual finding was occurrence of a considerable number of CD30+ small lymphocytes as detected immunohistochemically. Over half of the cases also displayed a high number of CD8-positive cells and showed co-expression of CD8 and CD30 in the intraepidermal and dermal component of the infiltrate. Of the 11 cases of PLEVA studied for TCR gene rearrangement, 6 evidenced a monoclonal T-cell population and 5 were polyclonal. Parvovirus B19 (PVB19) DNA was identified in 4 of 10 cases investigated and positive serology for PVB19 in two patients, altogether suggesting that PVB19 is pathogenetically linked to PLEVA at least in a subset of cases. The presence of CD30-positive lymphocytes and CD8-positive lymphocytes would be consistent with an inflammatory antiviral response, since CD30-positive, even atypically appearing lymphoid cells have been identified in some viral skin diseases. The main significance</p> |

of the PLEVA variant is however its potential confusion with LyP or some cytotoxic lymphomas. Admittedly, the CD30+ PLEVA variant described herein and LyP show a great overlap if one takes into account all known variations of the two conditions recognized in recent years, thus suggesting that LyP and PLEVA may be much more biologically closely related entities than currently thought or even can occur on a clinicopathological spectrum.

Manuscript revision. AJSP-D-12-00017, entitled "Pityriasis lichenoides et varioliformis acuta with numerous CD30+ cells: a variant mimicking lymphomatoid papulosis and other cutaneous lymphomas. A clinicopathological, immunohistochemical and molecular biological study of 13 cases."

February 6, 2012

Dear Dr Mills,

Enclosed please find the revised version of our manuscript. Following your kind suggestion to make composite figures and thus reduce the cost of color production, please note that we have now added 2 composite figures in the revised version instead of separate parts (Figures 3,4).

We have also added one reference (Ref. 8) – this paper has just been published and we feel this reference would be relevant as it further supports some of our ideas in the Discussion.

These are the only changes made in the revised version. Enclosed please also find our replies to the referees' comments. We thank you and both reviewers for your time and consideration.

Sincerely yours,

Werner Kempf, MD

Replies to reviewers

Reviewer #1:

This is a careful study of what appears to be a subgroup of pityriasis lichenoides, with CD30 positive cells and co-expression of CD8. The authors make a convincing case that this is a different disorder from lymphomatoid papulosis, but also suggest that these may all be closely related diseases. The association with parvovirus B19 is also interesting, supporting the previous study by Tomasini and the long-held suspicions by clinicians that PLEVA may be virally-induced. Further, this group of disorders could represent a family of T-cell dyscrasias induced by parvovirus or other infectious or non-infectious agents.

Our reply:

We thank the reviewer for his/her time and high evaluation of our manuscript. With respect of the hypothesis that the entities we report on might represent a family of T-cell dyscrasias, please note that we did mention this in the original version and have now highlighted red this sentence in the revised version.

Reviewer #2:

The manuscript Pityriasis lichenoides et varioliformis acuta with numerous CD30+ cells: a variant mimicking lymphomatoid papulosis and other cutaneous lymphomas. A clinicopathological, immunohistochemical and molecular biological study of 13 cases

is a description of 13 cases of PLEVA and PLC with an unusual component of CD30+ cells mimicking lymphomatoid papulosis using H and E stains, immunochemistry and polymerase chain reaction. The authors study these cases for Parvovirus 19 and detect its presence in 40% of cases, confirming a single prior study. The authors contrast the clinicopathologic features of these entities.

This paper is well written and precise with excellent photographic representation and extensive up to date refernces. It describes a dilemma that dermatopathologists face and offers sound criteria. Although much of this information has been reported, this paper discusses the overlaps that often occur in the laboratory setting rather than the neat demarcations described in textbooks.

Our reply:

We thank the referee for his/her time and high evaluation of our manuscript.

Pityriasis lichenoides et varioliformis acuta with numerous CD30+ cells: a variant mimicking lymphomatoid papulosis and other cutaneous lymphomas. A clinicopathological, immunohistochemical and molecular biological study of 13 cases.

Werner Kempf, MD (1, 2), Dmitry V. Kazakov, MD, PhD (3), Gabriele Palmedo (4), Sylvie Fraitag (5), Leo Schaerer (4), Heinz Kutzner (4)

(1) Kempf und Pfaltz Histologische Diagnostik, Zurich, Switzerland

(2) Department of Dermatology, University Hospital, Zurich, Switzerland,

(3) Sikl's Department of Pathology, Charles University, Medical Faculty Hospital, Pilsen, Czech Republic

(4) Dermatopathologie Bodensee, Friedrichshafen, Germany

(5) Department of Pathology, Necker-Enfants Malades Hospital, APHP, Universite Paris Descartes, Paris, France

Running title: CD30+ PLEVA

Key words: CD30, pityriasis lichenoides, clonality, parvovirus B19

Corresponding author:

Werner Kempf, MD,
Kempf und Pfaltz Histologische Diagnostik,
Seminarstrasse 1,
CH-8042, Zurich, Switzerland
Tel +41-44-2333377
Fax +41-44-2333378
e-mail kempf@kempf-pfaltz.ch

Abstract

Pityriasis lichenoides comprises a clinicopathological spectrum of cutaneous inflammatory disorders, with the two most common variants, pityriasis lichenoides et varioliformis acuta (PLEVA) and pityriasis lichenoides chronica. The aim of the study is to describe 13 cases of a unique PLEVA variant characterized with a conspicuous CD30+ component and thus mimicking lymphomatoid papulosis (LyP), a condition currently classified with a spectrum of CD30+ lymphoproliferative disorders. The cohort included 10 female and 3 male patients whose age at diagnosis ranged from 7 to 89 years (mean 41 years; median 39 years). The clinical manifestation was that of PLEVA, with small erythematous macules quickly evolving into necrotic papules. There was no waxing and waning course on follow-up in any of the cases. Histopathologically, typical features of PLEVA were present but an unusual finding was occurrence of a considerable number of CD30+ small lymphocytes as detected immunohistochemically. Over half of the cases also displayed a high number of CD8-positive cells and showed co-expression of CD8 and CD30 in the intraepidermal and dermal component of the infiltrate. Of the 11 cases of PLEVA studied for TCR gene rearrangement, 6 evidenced a monoclonal T-cell population and 5 were polyclonal. Parvovirus B19 (PVB19) DNA was identified in 4 of 10 cases investigated and positive serology for PVB19 in two patients, altogether suggesting that PVB19 is pathogenetically linked to PLEVA at least in a subset of cases. The presence of CD30-positive lymphocytes and CD8-positive lymphocytes would be consistent with an inflammatory antiviral response, since CD30-positive, even atypically appearing lymphoid cells have been identified in some viral skin diseases. The main significance of the PLEVA variant is however its potential confusion with LyP or some cytotoxic lymphomas. Admittedly, the CD30+ PLEVA variant described herein and LyP show a great overlap if one takes into account all known variations of the two conditions recognized in recent years, thus suggesting that LyP and PLEVA may be much more biologically closely related entities than currently thought or even can occur on a clinicopathological spectrum.

Key words cutaneous lymphoma, CD30, lymphomatoid papulosis, pityriasis lichenoides, Parvovirus B19

Introduction

Pityriasis lichenoides comprises a clinicopathological spectrum of cutaneous inflammatory disorders, of which the two most common variants, pityriasis lichenoides et varioliformis acuta (PLEVA) or Mucha–Habermann disease and pityriasis lichenoides chronica are usually considered to represent the polar ends, with well-documented intermediate or overlapping forms, including concurrent and sequential occurrence of PLEVA and pityriasis lichenoides chronica in the same patient. (11), (41), (52) Whereas PLEVA is clinically characterized by erythematous papules that rapidly become vesicular and hemorrhagic and finally necrotic and ulcerative, pityriasis lichenoides chronica manifests a more monomorphous eruption of lichenoid brownish-red, mica-like scaling papules. Compared with adults, childhood pityriasis lichenoides has been shown to often run a long-standing and occasionally unremitting course, with greater distribution of the lesions, more dyspigmentation, seasonal variation and a poorer response to conventional treatment modalities. (23), (28), (58), (71) A less common but apparently distinct variation is febrile ulceronecrotic Mucha-Habermann disease characterized by a rapid progression of necrotic papules to large coalescent ulcers with necrotic crusts, pustules or hemorrhagic bullae variably accompanied by systemic manifestations (high fever, abdominal pain, diarrhea, central nervous system symptoms) and laboratory changes (leukocytosis, increased levels of C-protein, anemia etc). Involvement of oral and genital mucosa may be encountered and a few fatal cases of febrile ulceronecrotic PLEVA have been documented. (17), (18), (25), (56), (63), (67), (68)

Similar to the clinical overlap there is also overlap in the histopathological presentation of the above mentioned disease variants. The common features include parakeratosis, spongiosis with occasional spongiotic vesicles, mild to moderate acanthosis, vacuolar alteration at the dermoepidermal junction, necrotic keratinocytes, lymphocytic perivascular inflammatory infiltrate which is often wedge-shaped and obscures the dermoepidermal junction, with variable extension into the deeper reticular dermis, and erythrocyte extravasation. Angiocentric infiltrates and vasculitic changes can also be encountered on occasion. It is the degree of keratinocyte necrosis, erythrocyte extravasation, density of the infiltrate, involvement of the deep dermal vascular plexus and presence/severity of vasculitis that vary in the clinical forms of pityriasis lichenoides. (7), (35), (48), (57)

Immunohistochemically, the lymphocytic population in PLEVA is mostly represented by cytotoxic T cells with the predominance of a memory T-cell subpopulation (CD45RO+, CD2+, CD3+, CD8+, TIA-1+, Granzym B–). (29), (36), (65), (75) Subtle variation of the immunophenotype of the cells between the intraepidermal and intradermal components can be observed. Also, a slight variation in the immunoprofile between individual cases has been reported, as has differences in immunoprofile from different lesions from the same patient. A handful of cases of PLEVA have been reported in which scattered lymphoid cells expressed CD30, (34), (53). Some authors (59) however suggested that these might have in fact represented lymphomatoid papulosis (LyP), a condition currently classified in the spectrum of the primary cutaneous CD30+lymphoproliferative disorders. (20), (1), (12), (39), (55), (77)

In recent years, we have encountered several unusual cases of PLEVA with a conspicuous CD30 +component that warranted, at least from histopathological prospective, a differential

diagnostic consideration of LyP. However, in contrast to LyP, which is characterized by a chronic, recurrent, self-healing papular eruption with a typical waxing and waning course, these clinical features were not observed in any of the CD30+ PLEVA cases. The aim of the study is to describe 13 cases of this unique PLEVA variant, including molecular biological investigations for T-cell clonality and parvovirus B19 (PVB19), and to emphasize its differentiation from LyP and other cutaneous lymphomas. The rationale for studying PVB19 was the conclusions of a recent study on PLEVA in which the authors suggested a causal role of the virus in this condition. (65) We sought to see whether the same can be documented for the PLEVA variant we describe herewith and also studied 20 classic cases of LyP for PVB19 for comparison.

Material and Methods

Inclusion/exclusion criteria

The inclusion criteria were:

- 1) clinical appearances compatible with PLEVA supported by histopathological features typical for the disease,
- 2) lack of waxing and an and waning of the lesions as typical for LyP, and
- 3) presence in the infiltrate of a considerable number of small (or sometimes medium-sized) CD30+ lymphocytes as detected immunohistochemically.

Excluded were cases in which there was at least a single *large* CD30+ cell, even if the clinical features were compatible with PLEVA as well as cases in which the histological features were suggestive for PLEVA but the clinical diagnosis of LyP could not be excluded with certainty. Thus, of 21 cases collected prospectively during 2003-2010, 8 were excluded following the clinicopathological correlation and follow-up studies.

Light microscopic and immunohistochemical studies

In all cases 1 to 18 hematoxylin and eosin stained sections were reviewed. Immunohistochemical studies were performed using the following antibodies: CD2 (1:50, Novocastra/Leica-Microsystems, Heerbrugg, Switzerland), CD3 (1:75, Dako, Glostrup, Denmark), CD4 (1:2, Novocastra/Leica-Microsystems, Heerbrugg, Switzerland), CD7 (1:25, Dako, Glostrup, Denmark), CD8 (1:400, Dako, Glostrup, Denmark), CD20 (1:600, Dako, Glostrup, Denmark), CD30 (1:75; Novocastra/Leica-Microsystems, Heerbrugg, Switzerland), CD45RO (1:100; Novocastra/Leica-Microsystems, Heerbrugg, Switzerland), CD45RA (1:100; Novocastra/Leica-Microsystems, Heerbrugg, Switzerland), CD56 (RTU, Novocastra/Leica-Microsystems, Heerbrugg, Switzerland, TIA (1:50, Immunotech Marseille, France), and EBER in situ hybridization (RTU, Novocastra/Leica-Microsystems, Heerbrugg, Switzerland). Appropriate positive controls were included. The number of antibodies used varied among individual cases depending on the available tissue.

Molecular biologic studies

To ensure uniform results, all cases were studied for TCR clonality and for PVB19 in a single laboratory (Dermatopathology, Friedrichshafen, Germany). The detailed description of the technique was described elsewhere. (44), (65) In brief, the TCR clonality studies were performed by using three multiplex PCRs with different primers from the variable region in

each reaction (reaction 1; Vg1–8, reaction 2; Vg9, and reaction 3: Vg10, Vg11, and Vg12) and the same Cy-5-labeled primers from the conserved region (JGP1/2, JG1/2, and JGP). This approach reliably permits elimination of pseudoclonality. A PCR analysis with the primers specific for VP1/VP2 regions of PVB19 genome was used to study the presence of the virus DNA in the lesional tissue. (65)

Control group

The 20 patients with LyP (10 women and 10 men, age range 12-64 years, mean 40.5) with available tissue blocks were randomly selected from our files. In all cases, clinicopathological correlation ensured the correct diagnosis. The cases were studied for TCR gene rearrangements and PVB19 as described above.

Results

Clinical data

There were 10 female and 3 male PLEVA patients whose age at diagnosis ranged from 7 to 89 years (mean 41 years; median 39 years). The clinical manifestation at the time of biopsy is indicated for each case in Table 1. In many cases, the features were of those PLEVA, with small erythematous macules quickly evolving into necrotic papules (Figures 1, 2). Although the clinical diagnostic consideration in some cases included LyP, there was no waxing and waning course on follow-up in any of the cases.

Histopathologic and immunohistochemical findings

In all cases, there were features of interface dermatitis with vacuolar alteration at the dermoepidermal junction accompanied by a lichenoid infiltrate, keratinocyte necrosis and erythrocyte extravasation. In addition to the lichenoid infiltrate at the junction, in many cases there were perivascular lymphocytes in the deep vascular plexus resulting in an overall wedge-like appearance of the infiltrate. The lymphocytes were small and well-differentiated but in 9 cases few medium sized monomorphic lymphoid cells were also recognized. Only occasional mild pleomorphic lymphocytes were noted, whereas neither large nor strikingly pleomorphic cells were present. Periadnexal distribution of cells has also been noted in some cases. Remarkably, in 8 cases signs of small vessel lymphocytic vasculitis with vascular wall destruction and fibrin deposits were recognized. This was a focal and discrete finding often seen only in step sections. Variably present features included mild acanthosis, focal epidermotropism of lymphocytes or neutrophils, spongiosis, and parakeratosis, and prominent edema in the papillary dermis (Figures 3A, 4A,B).

Immunohistochemically, in 7 cases more than half (60-80%) of small and medium sized lymphocytes expressed CD30 (Figures 3B, 4C). In 4 cases, CD30 labeled around 40% of the cells and in the remaining 2 cases, there were only 15-20% of CD30 positive cells which nevertheless formed small but distinct clusters. Both intradermal and intraepidermal lymphocytes stained for CD30 but in rare biopsy specimens (even from the same patient) there was predominant staining of either component (Figure 5) Eight of the 13 PLEVA cases displayed a high number of CD8-positive cells and showed co-expression of CD8 and CD30 in the intraepidermal and dermal component of the infiltrate (Figures 3C, 4D). The results of staining for the remaining markers are present in Table 1.

Molecular biological findings

Of the 11 cases of PLEVA studied for TCR gene rearrangement, 6 evidenced a monoclonal T-cell population and 5 were polyclonal. PVB19 was identified in 4 of the 10 cases investigated.

In the control LyP group, 7 of the 20 cases manifested monoclonal TCR rearrangements, 10 proved to be polyclonal, and in the remaining 3 cases the quality of the extracted genomic DNA permitted no reliable interpretation. No PVB19 was identified in 17 specimens, whereas inconclusive findings were seen with the remaining 3 specimens, also possibly to suboptimal DNA quality.

Discussion

Histopathologically, all included cases of PLEVA manifested typical features of the disease. An unusual aspect was the presence of CD30 positive cells which required the distinction from LyP. Traditionally, 3 histopathologic subtypes of LyP are recognized, including type A (histiocytic), type B (mycosis fungoides like), and type C (anaplastic large cell lymphoma—like). (21) Recently, a fourth variant, the so-called LyP, type D has been proposed. (59) Saggini et al (59) reported 9 patients (mean age 29 years) who presented with typical clinical features of LyP (waxing and waning, self-resolving papules) but there were unusual histopathological findings, with prominent epidermotropism occasioning a resemblance to pagetoid reticulosis or primary cutaneous aggressive epidermotropic CD8+ cytotoxic T-cell lymphoma. (3)

Our cases further demonstrate a great overlap of PLEVA with some LyP forms but in none of the included cases were there typical clinical features of LyP with waxing and waning course evident on follow-up. Additionally, no large CD30 cells were present. However, if our exclusion criteria are also taken into account, the sharp histopathological demarcation of some cases of PLEVA and LyP appear very difficult and the diagnosis might require clinicopathological correlation or even follow-up. Despite common claims that the two diseases are easily distinguished one from another histopathologically, it becomes evident that with the recognition of new variants the relation between PLEVA and LyP might be closer as traditionally thought. (6), (4), (5), (13), (22) , (69), (70), (78), (79) Although LyP is considered a lymphoma at present, it has an overall survival rate of 100%, and basically the most important argument for classification of the disease as malignant is its rare association with overt and in some cases clonally related cutaneous or extracutaneous lymphomas. (27), (72), (80) Parenthetically, association or progression to mycosis fungoides or another lymphoma type has been documented in PLEVA. (14), (26), (33), (40), (45), (54), (60), (64), (66), (8)

Remarkably, eight of our 13 PLEVA cases (62%) displayed a high number of CD8-positive cells and showed coexpression of CD8 and CD30 in the intraepidermal and dermal component of the infiltrate. Therefore and due to the presence of necrotic keratinocytes, some of our cases histologically simulated primary cutaneous aggressive epidermotropic CD8-positive T-cell lymphoma (CD8+ AECTCL). The simultaneous expression of CD30 in our PLEVA cases, however, differed from CD8+ AECTCL, which is consistently negative ((3)

Emilio Berti, MD, Milan, Italy, personal communication). Finally, the clinical presentation clearly argued against CD8+ AECTCL. Apart from LyP, from a histopathological prospective, another differential diagnosis for the CD30+ PLEVA cases is the small cell variant of CD30+ large cell lymphoma which occurs in the skin extremely rarely and differs from the above PLEVA variant by the clinical manifestation with solitary nodules or tumors. (2), (38), (43).

An interesting observation in our cohort of PLEVA with numerous CD30-positive cells is the frequent occurrence of small vessel vasculitis with fibrinoid necrosis of vessel walls and lymphocytic infiltration, although these findings were discrete. This appears to be in line with the observation of some authors who detected slight vascular deposits of IgM and C3 in most lesions they studied. (16), (49) True lymphocytic vasculitis can occasionally be seen in PLEVA. Leukocytoclastic vasculitis is rare but appears to be overrepresented in cases of the febrile ulceronecrotic variant. In contrast, vasculitis is a rare finding in LyP.

Immune complex mediated vasculitis theory is one of the major theories of the etiology and pathogenesis of PLEVA. (16), (15), (24), (32), (51) The other 2 main hypotheses are (i) the theory of an inflammatory reaction triggered by infectious agents and (ii) **PLEVA representing a lymphoproliferative disorder which has therefore been designated as T-cell dyscrasia by some authors.** (11), (37) As far as the infectious theory is concerned, immunologic or hypersensitivity reaction against an infectious agent in particular, perturbation of the immunological homeostasis of keratinocytes with the subsequent activation of TCR-restricted effector cytotoxic T cells has been suggested as a pathogenetic mechanism. However, the causative agent of the disease remains unknown (for review see (11). Tomasini et al. studied PVB19 in PLEVA and detected the virus in 3 of 10 investigated cases. (65) We identified PVB19 in 4 of the 10 cases tested, and, interestingly, there were 2 patients with known positive serology for the virus. In our control LyP group, in none of the specimens was PVB19 found.

PVB19 is a member of the parvoviridae family, being the causative agent of early childhood fifth disease and papular-purpuric gloves and socks syndrome. (31), (50), (61) An association of PVB19 infection with connective tissue disease-like symptoms has recently been demonstrated. (47) Noteworthy, the authors of that paper showed a consistent constellation of histopathological features including vacuolar interface alteration, a lymphoid lichenoid and a perivascular infiltrate regardless of the clinical presentation of a particular case. (47) Other viruses have been episodically detected in the PLEVA but no firm association has so far been identified. (9), (10) The presence of PVB19 DNA in conjunction with a positive serology in two patients may suggest that PVB19 is pathogenetically linked to PLEVA at least in a subset of cases. The presence of CD30-positive lymphocytes and CD8-positive lymphocytes would be consistent with an inflammatory antiviral response, since CD30-positive, even atypically appearing lymphoid cells have been identified in viral skin diseases such as molluscum contagiosum and herpes virus infections. (39), (76).

Occurrence of clonal T-cells in PLEVA is the main argument to support the theory that the disease represents a lymphoproliferative process. However, the data on the presence of monoclonal T-cell populations in PLEVA are conflicting, with a wide variation between the

1 studies. (19), (42), (46), (62), (73), (74) Tomasini et al. suggested that this can be explained
2 by variations in methodology and histopathological criteria used by different authors. (65) As
3 far as the former aspect is concerned, so called T-cell pseudoclonality can apparently not be
4 excluded in the previous reports. When this bias is eliminated technically, the monoclonality
5 detection rate in PLEVA has been found to be about 10%. (65) . Using the same technique,
6 we detected monoclonal T-cell population in 6 of the 11 cases (55%) studied, the detection
7 rate being higher than in the control LyP group in which 7 of the 17 investigated cases (41%)
8 proved monoclonal. This is in accordance with earlier studies which demonstrated that clonal T
9 cells can only be detected in a minority of LyP cases and appear to be restricted mostly to LyP
10 type C. (30) In the most common LyP, type A, the investigators found no clonal T cells
11 among 9 cases studied. (30) Of the 5 cases of LyP type D studied for TCR gene
12 rearrangements, 2 were monoclonal and 3 polyclonal. (59) Altogether, these findings indicate
13 that the results of clonality studies cannot be a differential diagnostic criterion.
14
15
16
17
18

19 In conclusion, we have described what we believe to represent an unusual variant of PLEVA
20 characterized by the typical clinical features/course but an unusual conspicuous CD30+
21 infiltrate of small to medium sized lymphocytes. Additionally, about half of the cases
22 demonstrated a T-cell clonal population and presence of PVB19 DNA. Although the virus
23 was typically absent in the control group of LyP, the detection rate does not allow to draw a
24 conclusion that PVB19 is a causative agent for PLEVA. The main differential diagnosis
25 condition of this unusual PLEVA variant is LyP, and from a histological point of view also
26 the papular form of mycosis fungoides as well as primary cutaneous aggressive
27 epidermotropic T-cell lymphoma. Admittedly, the CD30+ PLEVA described herein and LyP
28 show a great overlap if one takes into account all known variations. This suggests that LyP
29 and PLEVA may be much more biologically closely related entities than currently thought or
30 even can occur on a clinicopathological spectrum.
31
32
33
34
35
36
37
38

39 Acknowledgments:

40 We are very grateful for the following dermatologists who provided clinical photographs and
41 additional clinical informations on the patients described in this series: Dr. Martin Grob, MD;
42 Dr. Christian Kegel, MD; Dr. Andreas Kühne, MD; Dr. Severin Läuchli, MD; Dr. Heidi
43 Meier, MD; and Dr. Andreas P. Müller, MD.
44
45
46
47
48
49
50
51
52
53
54
55
56
57
58
59
60
61
62
63
64
65

1
2
3
4
5
6
7
8
9
10
11
12
13
14
15
16
17
18
19
20
21
22
23
24
25
26
27
28
29
30
31
32
33
34
35
36
37
38
39
40
41
42
43
44
45
46
47
48
49
50
51
52
53
54
55
56
57
58
59
60
61
62
63
64
65

1
2
3
4
5
6
7
8
9
10
11
12
13
14
15
16
17
18
19
20
21
22
23
24
25
26
27
28
29
30
31
32
33
34
35
36
37
38
39
40
41
42
43
44
45
46
47
48
49
50
51
52
53
54
55
56
57
58
59
60
61
62
63
64
65

Figure legends

Figure 1. Multiple small macules that rapidly evolve into crusted papules (Case 8)

Figure 2. Close-up of necrotic papules with crusts and peripheral collaret (Case 1)

Figure 3. Typical features of pityriasis lichenoides et varioliformis acuta, including parakeratosis, acanthosis, vacuolar alteration at the dermoepidermal junction, spongiosis, occasional necrotic keratinocytes and epidermotropism of small lymphocytes can be recognized (A). Staining for CD30 (B) and CD8 (C). (Case 2)

Figure 4. In this case more severe vacuolar alteration, keratinocyte necrosis and erythrocyte extravasation are evident. Note also occasional medium sized lymphocytes within the epidermis (A, B). Staining for CD30 (C) and CD8 (D) (Case 8)

Figure 5. Predominant staining for CD30 of the intraepidermal component. This is the same patient (Case 2) as depicted in Figure 3.

Figure 6. Monoclonal TCR rearrangement (Case 2) evident as a peak in the upper line. The middle line represent a reference line and the lower line is a negative control.

1. Bekkenk MW, Geelen FA, van Voorst Vader PC, et al. Primary and secondary cutaneous CD30(+) lymphoproliferative disorders: a report from the Dutch Cutaneous Lymphoma Group on the long-term follow-up data of 219 patients and guidelines for diagnosis and treatment. *Blood*. 2000;95:3653-3661.
2. Belousova IE, Kazakov DV, Sosna B, et al. [Small-cell variant of CD30+ -anaplastic large-cell lymphoma of the skin]. *Arkh Patol*. 2008;70:40-43.
3. Berti E, Tomasini D, Vermeer MH, et al. Primary cutaneous CD8-positive epidermotropic cytotoxic T cell lymphomas. A distinct clinicopathological entity with an aggressive clinical behavior. *Am J Pathol*. 1999;155:483-492.
4. Black MM. "Classical" lymphomatoid papulosis. A variant of pityriasis lichenoides. *Am J Dermatopathol*. 1981;3:175-176.
5. Black MM. Lymphomatoid papulosis and pityriasis lichenoides: are they related? *Br J Dermatol*. 1982;106:717-721.
6. Black MM, Jones EW. "Lymphomatoid" pityriasis lichenoides: a variant with histological features simulating a lymphoma. A clinical and histopathological study of 15 cases with details of long term follow up. *Br J Dermatol*. 1972;86:329-347.
7. Black MM, Marks R. The inflammatory reaction in pityriasis lichenoides. *Br J Dermatol*. 1972;87:533-539.
8. Boccara O, Blanche S, de Prost Y, et al. Cutaneous hematologic disorders in children. *Pediatric blood & cancer*. 2012;58:226-232.
9. Boralevi F, Cotto E, Baysse L, et al. Is varicella-zoster virus involved in the etiopathogeny of pityriasis lichenoides? *J Invest Dermatol*. 2003;121:647-648.
10. Boss JM, Boxley JD, Summerly R, et al. The detection of Epstein Barr virus antibody in 'exanthematic' dermatoses with special reference to pityriasis lichenoides. A preliminary survey. *Clin Exp Dermatol*. 1978;3:51-56.
11. Bowers S, Warshaw EM. Pityriasis lichenoides and its subtypes. *Journal of the American Academy of Dermatology*. 2006;55:557-572; quiz 573-556.
12. Burg G, Kempf W, Cozzio A, et al. WHO/EORTC classification of cutaneous lymphomas 2005: histological and molecular aspects. *J Cutan Pathol*. 2005;32:647-674.
13. Cerroni L. Lymphomatoid papulosis, pityriasis lichenoides et varioliformis acuta, and anaplastic large-cell (Ki-1+) lymphoma. *Journal of the American Academy of Dermatology*. 1997;37:287.
14. Child FJ, Fraser-Andrews EA, Russell-Jones R. Cutaneous T-cell lymphoma presenting with 'segmental pityriasis lichenoides chronica'. *Clin Exp Dermatol*. 1998;23:232.
15. Clayton R, Haffenden G. An immunofluorescence study of pityriasis lichenoides. *Br J Dermatol*. 1978;99:491-493.
16. Clayton R, Haffenden G, Du Vivier A, et al. Pityriasis lichenoides--an immune complex disease. *Br J Dermatol*. 1977;97:629-634.
17. Cozzio A, Hafner J, Kempf W, et al. Febrile ulceronecrotic Mucha-Habermann disease with clonality: a cutaneous T-cell lymphoma entity? *J Am Acad Dermatol*. 2004;51:1014-1017.
18. De Cuyper C, Hindryckx P, Deroo N. Febrile ulceronecrotic pityriasis lichenoides et varioliformis acuta. *Dermatology*. 1994;189 Suppl 2:50-53.
19. Dereure O, Levi E, Kadin ME. T-Cell clonality in pityriasis lichenoides et varioliformis acuta: a heteroduplex analysis of 20 cases. *Arch Dermatol*. 2000;136:1483-1486.

20. el-Azhary RA, Gibson LE, Kurtin PJ, et al. Lymphomatoid papulosis: a clinical and histopathologic review of 53 cases with leukocyte immunophenotyping, DNA flow cytometry, and T-cell receptor gene rearrangement studies. *J Am Acad Dermatol*. 1994;30:210-218.
21. El Shabrawi-Caelen L, Kerl H, Cerroni L. Lymphomatoid papulosis: reappraisal of clinicopathologic presentation and classification into subtypes A, B, and C. *Arch Dermatol*. 2004;140:441-447.
22. Erpaiboon P, Mihara I, Niimura M. Lymphomatoid papulosis: clinicopathological comparative study with pityriasis lichenoides et varioliformis acuta. *J Dermatol*. 1991;18:580-585.
23. Ersoy-Evans S, Greco MF, Mancini AJ, et al. Pityriasis lichenoides in childhood: a retrospective review of 124 patients. *Journal of the American Academy of Dermatology*. 2007;56:205-210.
24. Faber WR, van Joost T. Pityriasis lichenoides, an immune complex disease? *Acta Derm Venereol*. 1980;60:259-261.
25. Fink-Puches R, Soyer HP, Kerl H. Febrile ulceronecrotic pityriasis lichenoides et varioliformis acuta. *Journal of the American Academy of Dermatology*. 1994;30:261-263.
26. Fortson JS, Schroeter AL, Esterly NB. Cutaneous T-cell lymphoma (parapsoriasis en plaque). An association with pityriasis lichenoides et varioliformis acuta in young children. *Arch Dermatol*. 1990;126:1449-1453.
27. Gallardo F, Costa C, Bellosillo B, et al. Lymphomatoid papulosis associated with mycosis fungoides: clinicopathological and molecular studies of 12 cases. *Acta Derm Venereol*. 2004;84:463-468.
28. Gelmetti C, Rigoni C, Alessi E, et al. Pityriasis lichenoides in children: a long-term follow-up of eighty-nine cases. *Journal of the American Academy of Dermatology*. 1990;23:473-478.
29. Giannetti A, Girolomoni G, Pincelli C, et al. Immunopathologic studies in pityriasis lichenoides. *Arch Dermatol Res*. 1988;280 Suppl:S61-65.
30. Greisser J, Palmedo G, Sander C, et al. Detection of clonal rearrangement of T-cell receptor genes in the diagnosis of primary cutaneous CD30 lymphoproliferative disorders. *J Cutan Pathol*. 2006;33:711-715.
31. Grilli R, Izquierdo MJ, Farina MC, et al. Papular-purpuric "gloves and socks" syndrome: polymerase chain reaction demonstration of parvovirus B19 DNA in cutaneous lesions and sera. *Journal of the American Academy of Dermatology*. 1999;41:793-796.
32. Hayashi T. Pityriasis lichenoides et varioliformis acuta immunohistopathologic study. *J Dermatol*. 1977;4:173-178.
33. Hermanns-Le T, Pierard GE. Medullary CD30+ T cell lymphoma with eosinophilia and hyper-IgE supervening during the relentless course of pityriasis lichenoides. *Dermatology*. 2000;200:170-172.
34. Herron MD, Bohnsack JF, Vanderhooft SL. Septic, CD-30 positive febrile ulceronecrotic pityriasis lichenoides et varioliformis acuta. *Pediatr Dermatol*. 2005;22:360-365.
35. Hood AF, Mark EJ. Histopathologic diagnosis of pityriasis lichenoides et varioliformis acuta and its clinical correlation. *Arch Dermatol*. 1982;118:478-482.
36. Jang KA, Choi JC, Choi JH. Expression of cutaneous lymphocyte-associated antigen and TIA-1 by lymphocytes in pityriasis lichenoides et varioliformis acuta and lymphomatoid papulosis: immunohistochemical study. *J Cutan Pathol*. 2001;28:453-459.
37. Kadin ME. T-cell clonality in pityriasis lichenoides: evidence for a premalignant or reactive immune disorder? *Arch Dermatol*. 2002;138:1089-1090.

38. Kamiya T, Saga K, Yanagisawa K, et al. Small cell variant of CD30+ primary cutaneous T-cell lymphoma with epidermotropism that completely regressed after incisional skin biopsy. *Br J Dermatol*. 2006;155:484-487.
39. Kempf W. CD30+ lymphoproliferative disorders: histopathology, differential diagnosis, new variants, and simulators. *J Cutan Pathol*. 2006;33 Suppl 1:58-70.
40. Kempf W, Kutzner H, Kettelhack N, et al. Paraneoplastic pityriasis lichenoides in cutaneous lymphoma: case report and review of the literature on paraneoplastic reactions of the skin in lymphoma and leukaemia. *Br J Dermatol*. 2005;152:1327-1331.
41. Khachemoune A, Blyumin ML. Pityriasis lichenoides: pathophysiology, classification, and treatment. *Am J Clin Dermatol*. 2007;8:29-36.
42. Kim JE, Yun WJ, Mun SK, et al. Pityriasis lichenoides et varioliformis acuta and pityriasis lichenoides chronica: comparison of lesional T-cell subsets and investigation of viral associations. *J Cutan Pathol*. 2011;38:649-656.
43. Kinney MC, Collins RD, Greer JP, et al. A small-cell-predominant variant of primary Ki-1 (CD30)+ T-cell lymphoma. *Am J Surg Pathol*. 1993;17:859-868.
44. Kneba M, Bolz I, Linke B, et al. Characterization of clone-specific rearrangement T-cell receptor gamma-chain genes in lymphomas and leukemias by the polymerase chain reaction and DNA sequencing. *Blood*. 1994;84:574-581.
45. Ko JW, Seong JY, Suh KS, et al. Pityriasis lichenoides-like mycosis fungoides in children. *Br J Dermatol*. 2000;142:347-352.
46. Magro C, Crowson AN, Kovatich A, et al. Pityriasis lichenoides: a clonal T-cell lymphoproliferative disorder. *Hum Pathol*. 2002;33:788-795.
47. Magro CM, Dawood MR, Crowson AN. The cutaneous manifestations of human parvovirus B19 infection. *Hum Pathol*. 2000;31:488-497.
48. Marks R, Black MM. The epidermal component of pityriasis lichenoides. *Br J Dermatol*. 1972;87:106-113.
49. Muhlbauer JE, Bhan AK, Harrist TJ, et al. Immunopathology of pityriasis lichenoides acuta. *Journal of the American Academy of Dermatology*. 1984;10:783-795.
50. Naides SJ, Piette W, Veach LA, et al. Human parvovirus B19-induced vesiculopustular skin eruption. *Am J Med*. 1988;84:968-972.
51. Nieboer C, Kalsbeek GL. Immunofluorescence findings in pityriasis lichenoides. *Br J Dermatol*. 1980;103:120-121.
52. Niemczyk UM, Zollner TM, Wolter M, et al. The transformation of pityriasis lichenoides chronica into parakeratosis variegata in an 11-year-old girl. *Br J Dermatol*. 1997;137:983-987.
53. Panhans A, Bodemer C, Macinthyre E, et al. Pityriasis lichenoides of childhood with atypical CD30-positive cells and clonal T-cell receptor gene rearrangements. *Journal of the American Academy of Dermatology*. 1996;35:489-490.
54. Panizzon RG, Speich R, Dazzi H. Atypical manifestations of pityriasis lichenoides chronica: development into paraneoplasia and non-Hodgkin lymphomas of the skin. *Dermatology*. 1992;184:65-69.
55. Paulli M, Berti E, Rosso R, et al. CD30/Ki-1-positive lymphoproliferative disorders of the skin--clinicopathologic correlation and statistical analysis of 86 cases: a multicentric study from the European Organization for Research and Treatment of Cancer Cutaneous Lymphoma Project Group. *J Clin Oncol*. 1995;13:1343-1354.
56. Rivera R, Ortiz P, Rodriguez-Peralto JL, et al. Febrile ulceronecrotic pityriasis lichenoides et varioliformis acuta with atypical cells. *Int J Dermatol*. 2003;42:26-28.
57. Rogers M. Pityriasis lichenoides and lymphomatoid papulosis. *Semin Dermatol*. 1992;11:73-79.
58. Romani J, Puig L, Fernandez-Figueras MT, et al. Pityriasis lichenoides in children: clinicopathologic review of 22 patients. *Pediatr Dermatol*. 1998;15:1-6.

59. Saggini A, Gulia A, Argenyi Z, et al. A variant of lymphomatoid papulosis simulating primary cutaneous aggressive epidermotropic CD8+ cytotoxic T-cell lymphoma. Description of 9 cases. *Am J Surg Pathol*. 2010;34:1168-1175.
60. Samman PD. Poikiloderma and Pityriasis Lichenoides Acuta. *Br J Dermatol*. 1964;76:143-144.
61. Schwarz TF, Wiersbitzky S, Pambor M. Case report: detection of parvovirus B19 in a skin biopsy of a patient with erythema infectiosum. *J Med Virol*. 1994;43:171-174.
62. Shieh S, Mikkola DL, Wood GS. Differentiation and clonality of lesional lymphocytes in pityriasis lichenoides chronica. *Arch Dermatol*. 2001;137:305-308.
63. Smith JJ, Oliver GF. Febrile ulceronecrotic Mucha-Habermann disease associated with herpes simplex virus type 2. *Journal of the American Academy of Dermatology*. 2009;60:149-152.
64. Thomson KF, Whittaker SJ, Russell-Jones R, et al. Childhood cutaneous T-cell lymphoma in association with pityriasis lichenoides chronica. *Br J Dermatol*. 1999;141:1146-1148.
65. Tomasini D, Tomasini CF, Cerri A, et al. Pityriasis lichenoides: a cytotoxic T-cell-mediated skin disorder. Evidence of human parvovirus B19 DNA in nine cases. *J Cutan Pathol*. 2004;31:531-538.
66. Tomasini D, Zampatti C, Palmedo G, et al. Cytotoxic mycosis fungoides evolving from pityriasis lichenoides chronica in a seventeen-year-old girl. Report of a case. *Dermatology*. 2002;205:176-179.
67. Tsianakas A, Hoeger PH. Transition of pityriasis lichenoides et varioliformis acuta to febrile ulceronecrotic Mucha-Habermann disease is associated with elevated serum tumour necrosis factor-alpha. *Br J Dermatol*. 2005;152:794-799.
68. Tsuji T, Kasamatsu M, Yokota M, et al. Mucha-Habermann disease and its febrile ulceronecrotic variant. *Cutis*. 1996;58:123-131.
69. Varga FJ, Vonderheid EC, Olbricht SM, et al. Immunohistochemical distinction of lymphomatoid papulosis and pityriasis lichenoides et varioliformis acuta. *Am J Pathol*. 1990;136:979-987.
70. Vonderheid EC, Kadin ME, Gocke CD. Lymphomatoid Papulosis Followed by Pityriasis Lichenoides: A Common Pathogenesis? *Am J Dermatopathol*. 2011.
71. Wahie S, Hiscutt E, Natarajan S, et al. Pityriasis lichenoides: the differences between children and adults. *Br J Dermatol*. 2007;157:941-945.
72. Wang HH, Myers T, Lach LJ, et al. Increased risk of lymphoid and nonlymphoid malignancies in patients with lymphomatoid papulosis. *Cancer*. 1999;86:1240-1245.
73. Weinberg JM, Kristal L, Chooback L, et al. The clonal nature of pityriasis lichenoides. *Arch Dermatol*. 2002;138:1063-1067.
74. Weiss LM, Wood GS, Ellisen LW, et al. Clonal T-cell populations in pityriasis lichenoides et varioliformis acuta (Mucha-Habermann disease). *Am J Pathol*. 1987;126:417-421.
75. Wenzel J, Gutgemann I, Distelmaier M, et al. The role of cytotoxic skin-homing CD8+ lymphocytes in cutaneous cytotoxic T-cell lymphoma and pityriasis lichenoides. *Journal of the American Academy of Dermatology*. 2005;53:422-427.
76. Werner B, Massone C, Kerl H, et al. Large CD30-positive cells in benign, atypical lymphoid infiltrates of the skin. *J Cutan Pathol*. 2008;35:1100-1107.
77. Willemze R, Jaffe ES, Burg G, et al. WHO-EORTC classification for cutaneous lymphomas. *Blood*. 2005;105:3768-3785.
78. Willemze R, Scheffer E. Clinical and histologic differentiation between lymphomatoid papulosis and pityriasis lichenoides. *Journal of the American Academy of Dermatology*. 1985;13:418-428.

79. Wood GS, Strickler JG, Abel EA, et al. Immunohistology of pityriasis lichenoides et varioliformis acuta and pityriasis lichenoides chronica. Evidence for their interrelationship with lymphomatoid papulosis. *Journal of the American Academy of Dermatology*. 1987;16:559-570.

80. Zackheim HS, Vonderheid EC, Ramsay DL, et al. Relative frequency of various forms of primary cutaneous lymphomas. *J Am Acad Dermatol*. 2000;43:793-796.

Table 1. Main clinicopathological, immunohistochemical and molecular biological data

| Case | Age/Se x | Clinical features/impression | Infiltrate | Lymphocytes | Other dermal changes | Epidermal changes | ICH | TCR | PV B19 |
|---------|-------------|---|----------------------|----------------------------|-------------------------|-------------------------------------|---|-----|------------------|
| Case 1 | M/65 | Crusted papules, purpura. Necrotic vasculitis? | Li, Ep, PV, PA | Small, few medium sized | EE, Vas | A, P, VA, NK, Sp, Neu | CD2 90%; CD3 70%; CD4 50%; CD7 40%; CD8 80%; TIA1 50%;CD30 15%;CD20 5%;CD45RO-; CD45RA-; CD56-;CD123-;EBER- | + | - |
| Case 2 | M/44 | Generalized partly necrotic papules. PLEVA? LyP? | Li, Ep, PV, PA | Small, few medium sized | EE | A, P, VA, NK, Sp, Neu | CD2 90%;CD3 20%; CD4 20%; CD7 80%; CD8 60%; CD30 40%; CD45RA 5%; CD45RO 90%; CD56-; EBER- | + | - |
| Case 3 | F/31 | Multiple lesions on the upper limbs. Lymphoma? | Li, PV | Small, few medium sized | EE, PDE | A, P, VA, NK Subepiderm edema | CD4 20%; CD8 90%; CD30 80% | + | + |
| Case 4 | F/39 | Generalized eruption. PLEVA? LyP? Varicella? | Li, PV, PA syring | Small, few medium sized | EE, Vas | VA, NK | CD4 70%; CD8 90%; TIA1 70%; CD30 70% | + | +(serology +) |
| Case 5 | F/51 | Three month history of partly necrotic pruritic papules and macules. | Lz, PV | Small | EE | P, VA, NK | CD2 90%; CD4 90%; CD7 30%; CD8 60%; TIA1 50%;CD30 80%; CD45RO 50%-; CD45RA10; CD56-; EBER- | - | - |
| Case 6 | F/13 | Generalized papular macular eruption. PLEVA? LyP? PG? Lues? | Li, PV, PA | Small | EE | A, P, VA, Sp, Nk, Neu | CD2 70%; CD3 20%; CD7 70%; CD8 60%; TIA1 60%;CD30 40%; CD45RO 30%; CD45RA 20%; CD56-;; EBER- | + | + |
| Case 7 | M/60 | Two month history of symmetric varioliform papules. | Li, Ep, PV, PA | Small, few medium sized | EE, PDE, Vas | P, VA, Sp, Nk, | CD2 60%; CD3 70 %; CD4 80%; CD8 70 %; TIA1 5%;CD30 60%;CD20 5%; ;EBER- | - | + |
| Case 8 | F/28 | PLEVA? | Li, Ep, PV, PA | Small, medium sized | EE, PDE, Vas | A, P, VA, NK, Sp, Neu | CD2 30 %; CD3 30%; CD4 30%; CD7 40%; CD8 80%; TIA1 10%;CD30 80%;CD20 5%; CD56 -;; EBER- | - | -(serology +) |
| Case 9 | F/7 | Three month history of generalized popular lesions | Li, Ep, PV, | Small | EE, Vas | A, P, VA, NK, Sp, | CD3 %; CD4 20%; CD7 30%; CD8 50%; CD30 40%; EBER- | ND | ND |
| Case 10 | F/14 | Multiple papules | Li, Ep, PV, | Small | EE, Vas | A, P, VA, NK, Sp, Neu | CD8 70%; TIA1 40%;CD30 40%; | ND | ND |
| Case 11 | F/89 | Generalized hemorrhagic papular lesions. Vasculitis? | Li, Ep, PV | Small, few medium sized | EE, PDE, Vas | P, NK, VA, Sp, Neu | CD4 50%; CD8 90%; CD30 60%;; TIA 60% | - | - |
| Case 12 | F/38 | Prurigo simplex acuta? | Li, PV, PA, Ep | Small, few medium sized | EE, Vas | A, P, NK, VA, Sp Neu | CD2 90%; CD3 90%; CD4 40%; CD8 60%; CD30 70 %; CD45RA 10%; CD45R0 100%;; TIA 80%; | + | - |
| Case 13 | F/59 | 9 month history of hyperkeratotic papules and macules on the limbs and trunk. PLEVA? | Li, PV, Ep | Small, few medium sized | EE | A, P, NK, VA, SP, Neu | CD2 90%; CD4 90%; CD7 60%; CD8 60%; CD30 20 %; TIA 10%; | - | ND |

PLEVA pityriasis lichenoides et varioliformis acuta
LyP lymphomatoid papulosis
PG psoriasis gutatte
Li lichenoid
PV perivascular
PA periadenxal

Ep focal epidermotropism
EE erythrocyte extravasation
Vas vasculitis
PDE papillary dermis edema
A acanthosis
P parakeratosis
VA vacuolar alteration
NK necrotic keratinocytes
Sp spongiosis
Neu Neutrophils
TCR T- cell receptor rearrangement studies
PVB 19 Parvovirus B19

Figure 1
[Click here to download high resolution image](#)



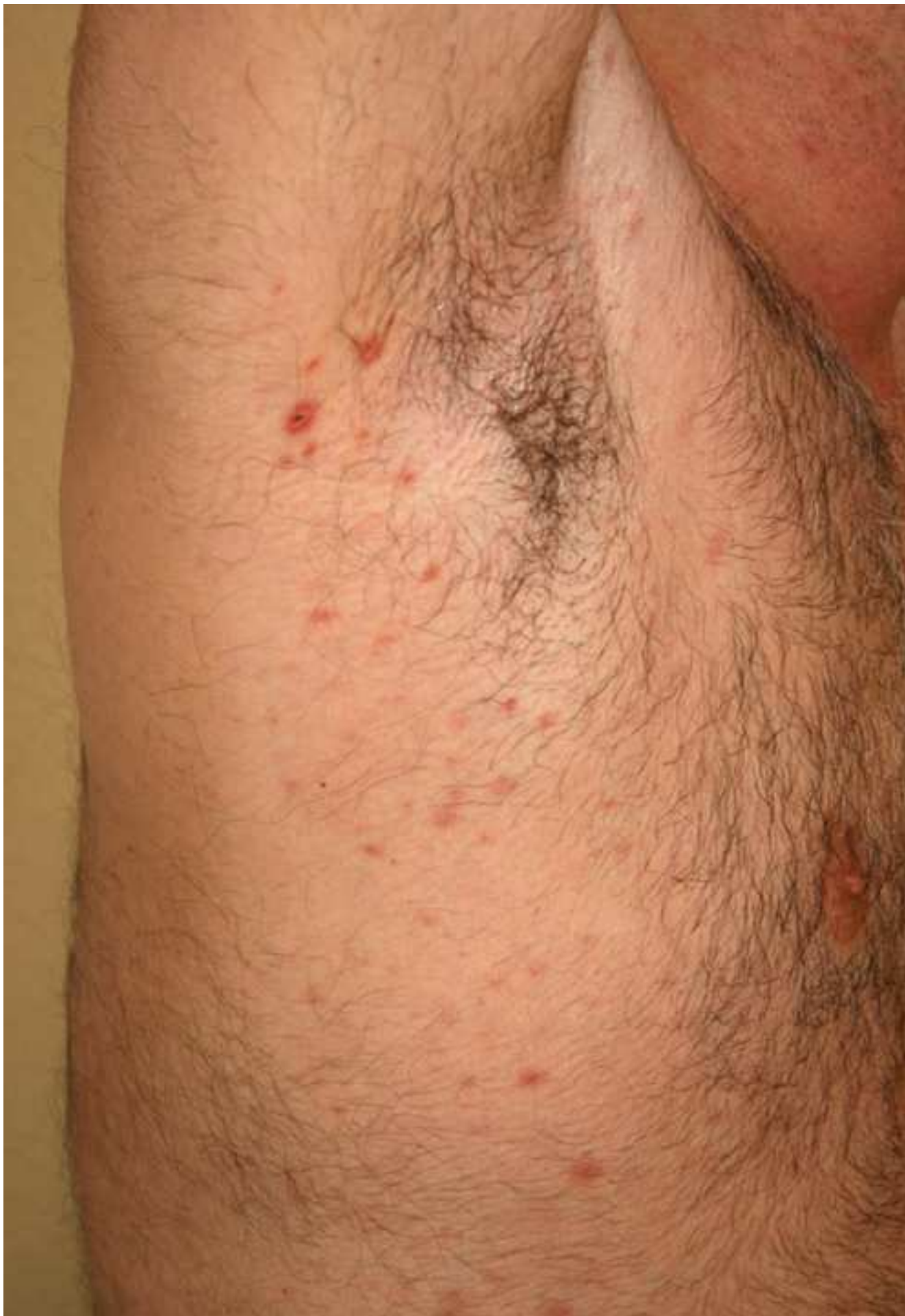

Figure 2
[Click here to download high resolution image](#)



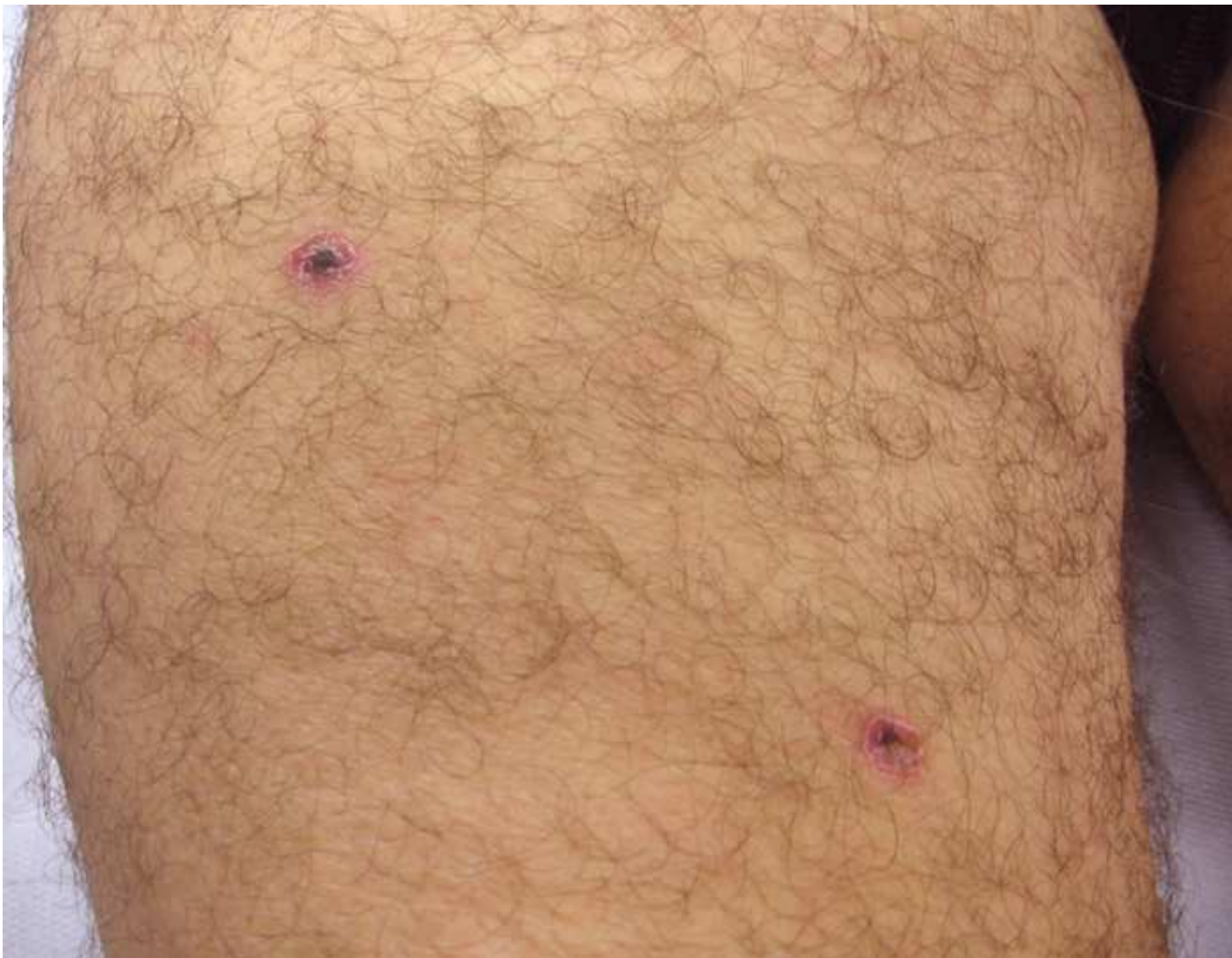

Figure 3
[Click here to download high resolution image](#)

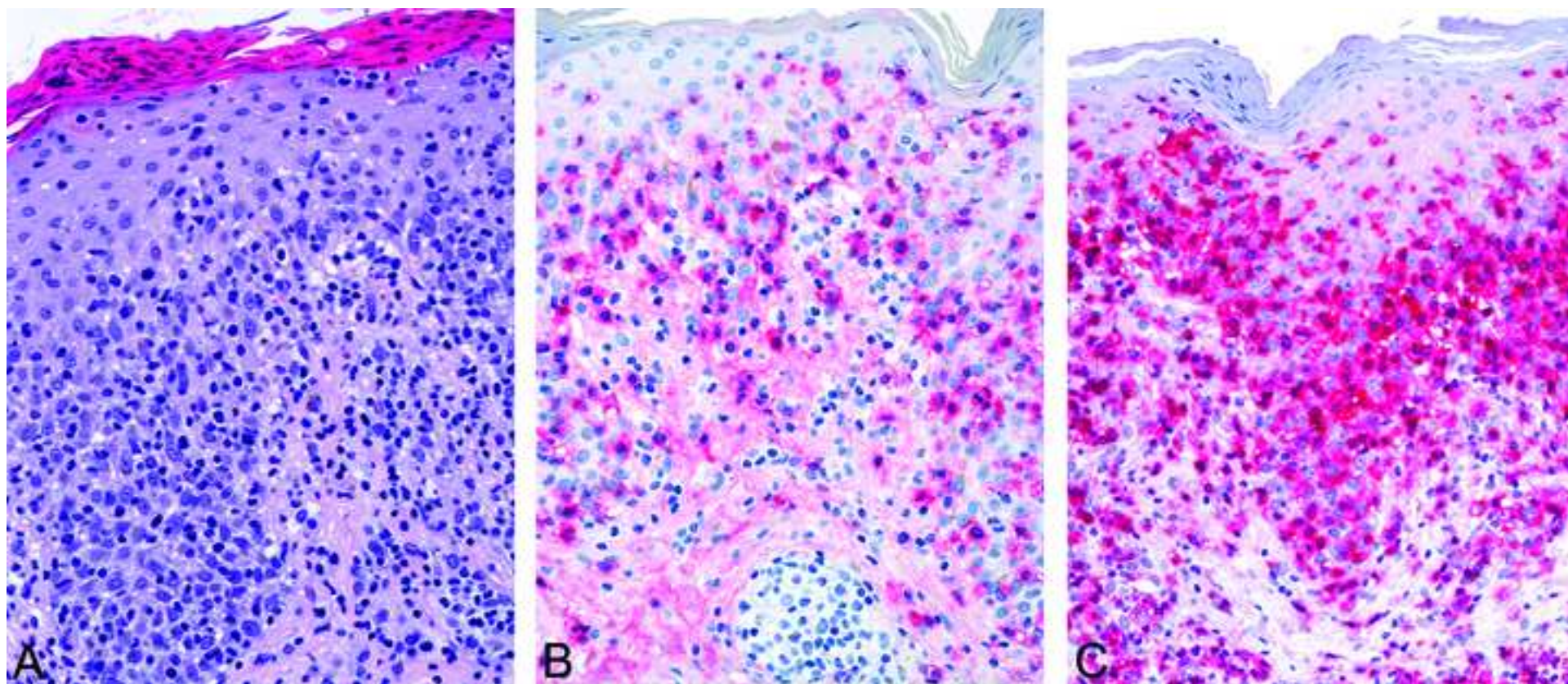

Figure 4
[Click here to download high resolution image](#)

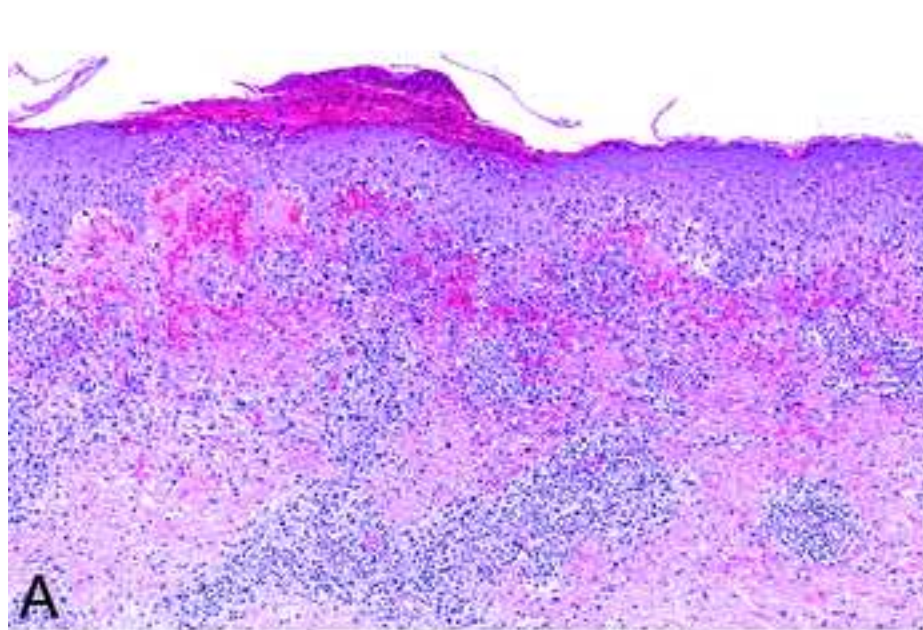

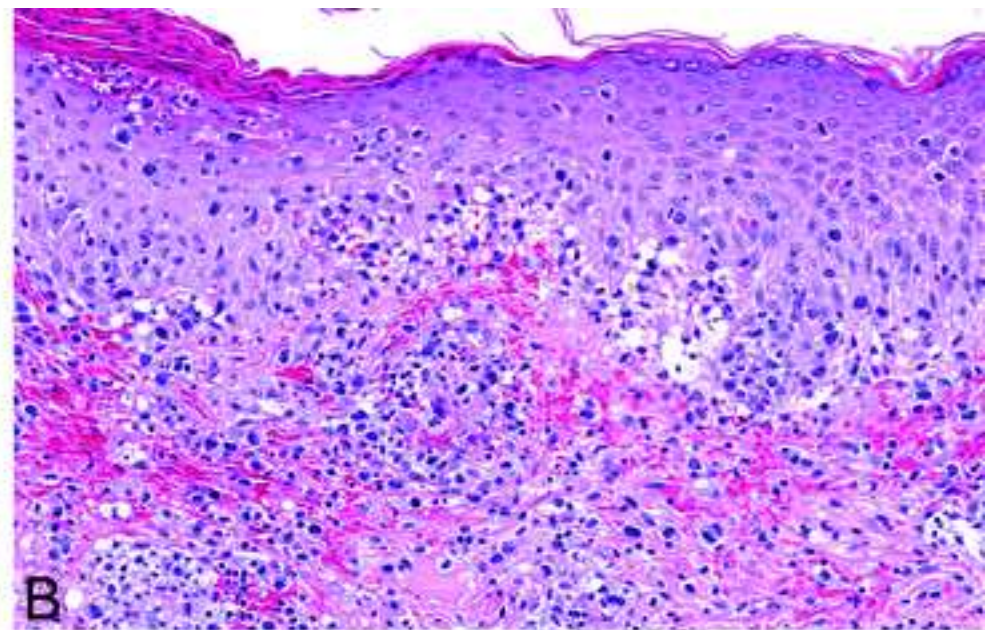

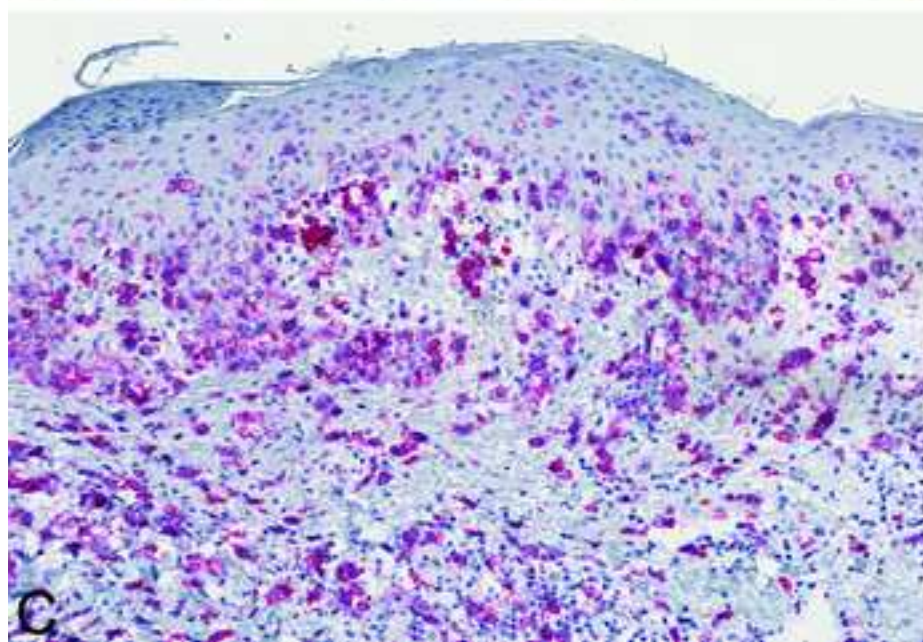

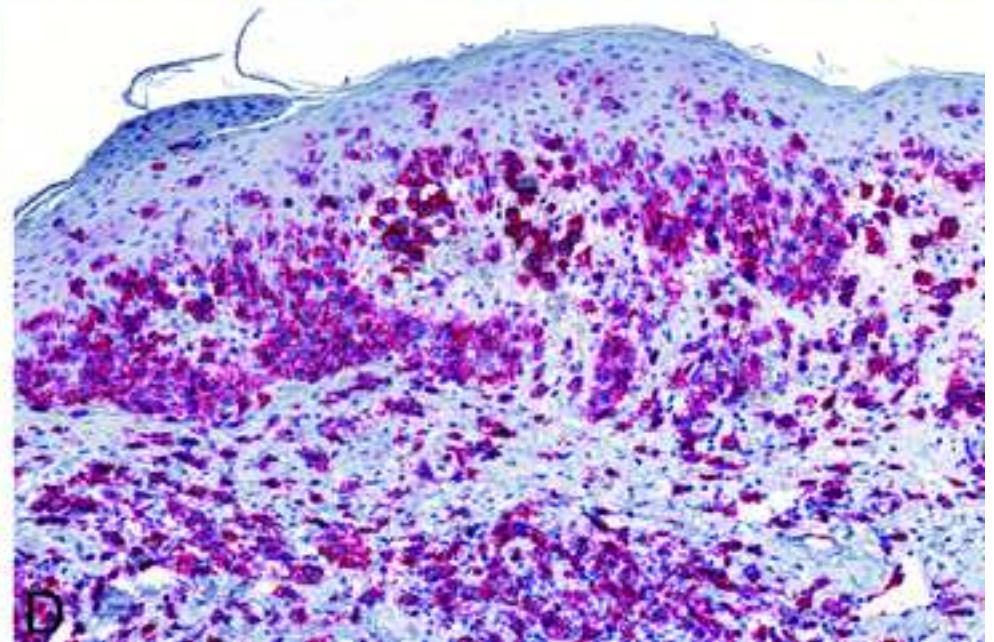

Figure 5
[Click here to download high resolution image](#)

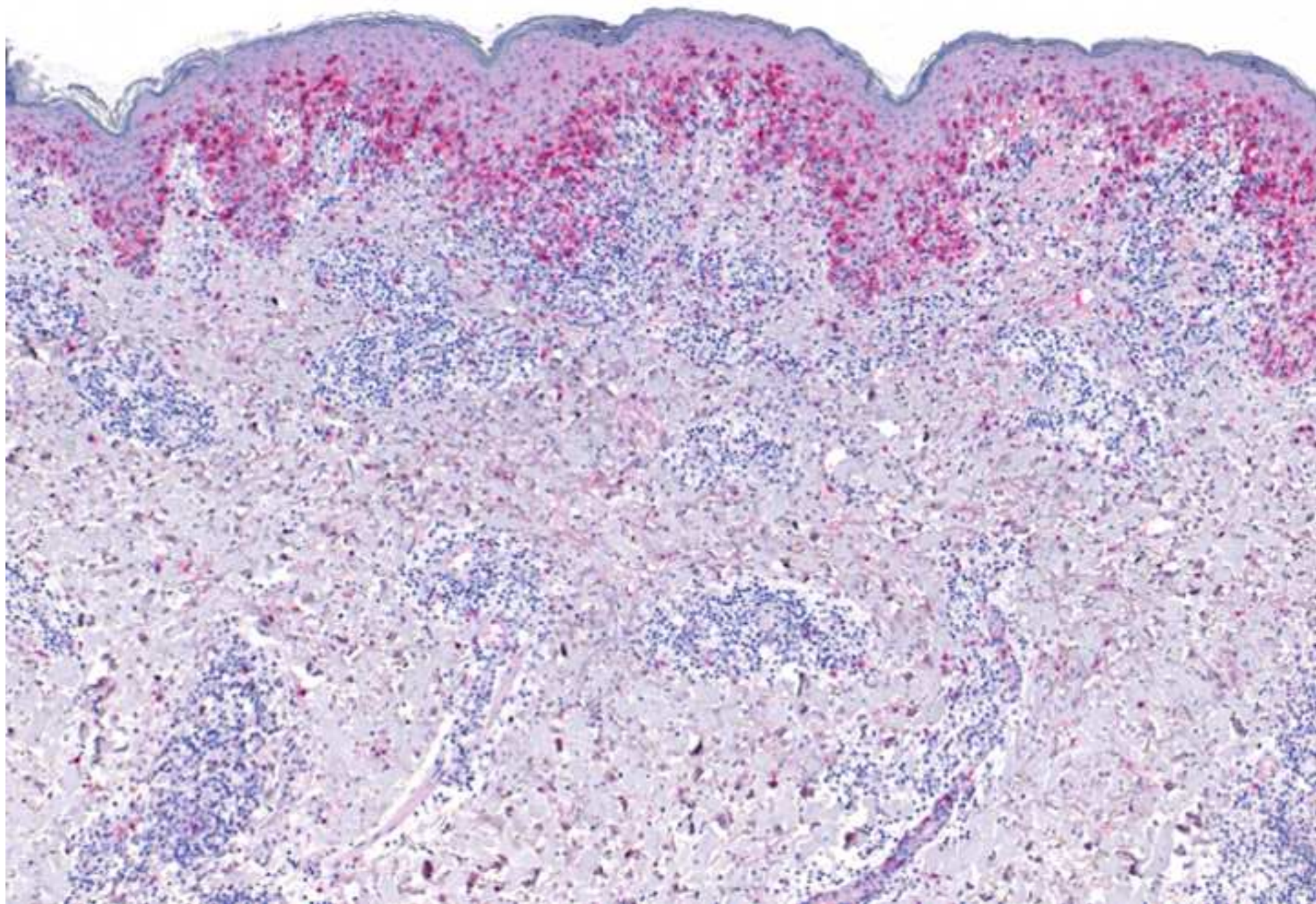

Figure 6
[Click here to download high resolution image](#)



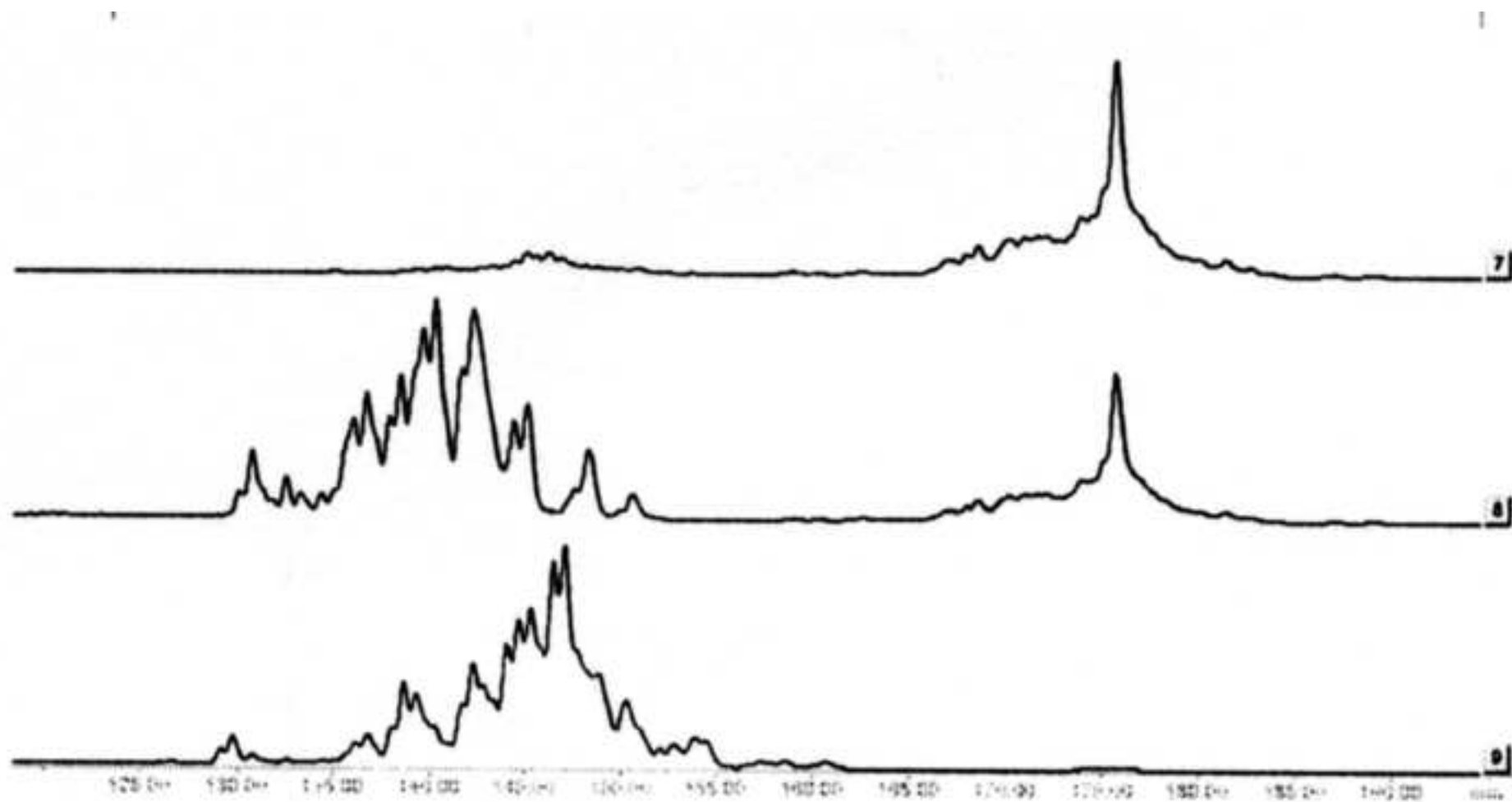

*LWW Copyright Transfer and Disclosure Form

[Click here to download LWW Copyright Transfer and Disclosure Form: Copyright CD30 PLEVA.pdf](#)