



Year: 2013

ATRX loss refines the classification of anaplastic gliomas and identifies a subgroup of IDH mutant astrocytic tumors with better prognosis

Wiestler, B ; Capper, D ; Holland-Letz, T ; Korshunov, A ; von Deimling, A ; Pfister, S M ; Platten, M ; Weller, M ; Wick, W

Abstract: Mutation/loss of alpha-thalassemia/mental retardation syndrome X-linked (ATRX) expression has been described in anaplastic gliomas. The present study explored the role of ATRX status in the molecular classification of anaplastic gliomas and its impact on survival in the biomarker cohort of the NOA-04 anaplastic glioma trial. Patients (n = 133) of the NOA-04 trial were analyzed for ATRX expression using immunohistochemistry. ATRX status was correlated with age, histology, isocitrate dehydrogenase (IDH), 1p/19q, alternative lengthening of telomeres (ALT) and O6-methylguanine-DNA methyltransferase (MGMT) status, and the trial efficacy endpoints. Loss of ATRX expression was detected in 45 % of anaplastic astrocytomas (AA), 27 % of anaplastic oligoastrocytomas (AOA) and 10 % of anaplastic oligodendrogliomas (AO). It was mostly restricted to IDH mutant tumors and almost mutually exclusive with 1p/19q co-deletion. The ALT phenotype was significantly correlated with ATRX loss. ATRX and 1p/19q status were used to re-classify AOA: AOA harboring ATRX loss shared a similar clinical course with AA, whereas AOA carrying 1p/19q co-deletion shared a similar course with AO. Accordingly, in a Cox regression model including ATRX and 1p/19q status, histology was no longer significantly associated with time to treatment failure. Survival analysis showed a marked separation of IDH mutant astrocytic tumors into two groups based on ATRX status: tumors with ATRX loss had a significantly better prognosis (median time to treatment failure 55.6 vs. 31.8 months, p = 0.0168, log rank test). ATRX status helps better define the clinically and morphologically mixed group of AOA, since ATRX loss is a hallmark of astrocytic tumors. Furthermore, ATRX loss defines a subgroup of astrocytic tumors with a favorable prognosis.

DOI: <https://doi.org/10.1007/s00401-013-1156-z>

Posted at the Zurich Open Repository and Archive, University of Zurich

ZORA URL: <https://doi.org/10.5167/uzh-79916>

Journal Article

Published Version

Originally published at:

Wiestler, B; Capper, D; Holland-Letz, T; Korshunov, A; von Deimling, A; Pfister, S M; Platten, M; Weller, M; Wick, W (2013). ATRX loss refines the classification of anaplastic gliomas and identifies a subgroup of IDH mutant astrocytic tumors with better prognosis. *Acta Neuropathologica*:Epubahead of print.

DOI: <https://doi.org/10.1007/s00401-013-1156-z>

ATRX loss refines the classification of anaplastic gliomas and identifies a subgroup of *IDH* mutant astrocytic tumors with better prognosis

Benedikt Wiestler^{1,4}, David Capper^{2,5}, Tim Holland-Letz⁷, Andrey Korshunov^{2,5}, Andreas von Deimling^{2,5}, Stefan Michael Pfister^{3,6}, Michael Platten¹, Michael Weller⁸ and Wolfgang Wick^{1,4}

¹Departments of Neurooncology, ²Neuropathology and ³Pediatric Hematology and Oncology, University of Heidelberg, Im Neuenheimer Feld, and ⁴Clinical Cooperation Unit Neurooncology, ⁵Clinical Cooperation Unit Neuropathology, ⁶Divisions of Pediatric Neurooncology and ⁷Biostatistics, German Cancer Research Center, D-69120 Heidelberg, Germany; ⁸Department of Neurology, University Hospital Zurich, Frauenklinikstrasse, CH-8091 Zürich, Switzerland

Corresponding Author:

Wolfgang Wick, Department of Neurooncology, Neurology Clinic & National Center for Tumor Disease, University of Heidelberg and German Cancer Research Center, Im Neuenheimer Feld 400, D-69120 Heidelberg, phone +49 (0)6221 56 7075, fax +49 (0)6221 56 7554, email: wolfgang.wick@med.uni-heidelberg.de

Key words: ATRX, *IDH*, 1p/19q, anaplastic glioma, *MGMT*

ABSTRACT

Mutation / loss of alpha-thalassemia/mental retardation syndrome X-linked (*ATRX*) expression has been described in anaplastic gliomas. The present study explored the role of *ATRX* status in the molecular classification of anaplastic gliomas and its impact on survival in the biomarker cohort of the NOA-04 anaplastic glioma trial.

Patients (n = 133) of the NOA-04 trial were analyzed for *ATRX* expression using immunohistochemistry. *ATRX* status was correlated with age, histology, isocitrate dehydrogenase (*IDH*), 1p/19q, alternative lengthening of telomeres (*ALT*) and O6-methylguanine-DNA methyltransferase (*MGMT*) status, and the trial efficacy endpoints.

Loss of *ATRX* expression was detected in 45% of anaplastic astrocytomas (AA), 27% of anaplastic oligoastrocytomas (AOA) and 10% of anaplastic oligodendrogliomas (AO). It was mostly restricted to *IDH* mutant tumors and almost mutually exclusive with 1p/19q co-deletion. The *ALT* phenotype was significantly correlated with *ATRX* loss. *ATRX* and 1p/19q status were used to re-classify AOA: AOA harboring *ATRX* loss shared a similar clinical course with AA whereas AOA carrying 1p/19q co-deletion shared a similar course with AO. Accordingly, in a Cox regression model including *ATRX* and 1p/19q status, histology was no longer significantly associated with time to treatment failure. Survival analysis showed a marked separation of *IDH* mutant astrocytic tumors into two groups based on *ATRX* status: Tumors with *ATRX* loss had a significantly better prognosis (median time to treatment failure 55.6 vs. 31.8 months, p = 0.0168, log rank test).

ATRX status helps to better define the clinically and morphologically mixed group of AOA, since *ATRX* loss is a hallmark of astrocytic tumors. Furthermore, *ATRX* loss defines a subgroup of astrocytic tumors with a favorable prognosis.

INTRODUCTION

The WHO classification, based solely on morphological criteria [16], may be increasingly supplemented with defined molecular aberrations [5, 19, 22, 24]. These might help to resolve the discrepancy between classification and clinical outcome. A prototypical example for this discrepancy are anaplastic oligoastrocytomas, which are histologically and molecularly mixed gliomas, displaying both astrocytic and oligodendroglial features [17, 18]. As a result, the diagnosis of oligoastrocytomas is subject to high interobserver variation [12].

The prognostic or predictive impact of mutations of the *isocitrate dehydrogenase 1* and *2* genes (*IDH1/2*), hypermethylation of the *O6-methylguanine-DNA methyltransferase* (*MGMT*) promoter and co-deletion of 1p and 19q have been extensively characterized [26]. Recently, mutations and (consequently) loss of expression of *alpha-thalassemia/mental retardation syndrome X-linked* (*ATRX*) have been reported in one third of pediatric glioblastomas [20] and 7% of adult glioblastomas [7]. Virtually all mutations are inactivating and lead to a loss of protein expression [7, 15]. Mechanistically, loss of *ATRX* and death-domain associated protein (*DAXX*) are important factors for a telomere maintenance mechanism not involving telomerases (alternative lengthening of telomeres (ALT)). A number of studies have analyzed the frequency of *ATRX* mutation / loss of expression and its correlation with molecular markers in glioma: In pediatric diffuse intrinsic pons gliomas, *ATRX* mutation occurred in 2 of 22 cases [10]. High-throughput resequencing revealed *ATRX* mutations to be present in 12 of 32 (37.5%) grade II and III gliomas examined. In this cohort, ~ 70% of *IDH* mutant, 1p/19q intact tumors carried *ATRX* mutations [9]. *ATRX* loss assessed by immunohistochemistry has been reported as 27% in grade II and 41% in grade III astrocytomas in adults, compared to a mutation rate of 33% and 46%, respectively [15]. Another recent study described a

significantly higher mutation rate of 73% in 44 anaplastic astrocytoma [8]. Notably, these studies showed that loss of ATRX expression is more prevalent in astrocytic than in mixed glial tumors and rare in pure oligodendrogliomas. Loss of ATRX expression is highly associated with *IDH* mutation and almost mutually exclusive with 1p/19q co-deletion, the hallmark of oligodendroglial tumors.

The prognostic value of ATRX status in different tumor entities has remained controversial: In pancreatic neuroendocrine tumors, altered ATRX expression has been associated with a more aggressive phenotype [25]. In childhood acute myeloid leukemia carrying *FLT3* mutations, higher ATRX expression was associated with a superior outcome [13]. In gliomas, *ATRX* mutation has been associated with a better prognosis in a retrospective cohort of grade II, III and IV tumors [8].

The Neurooncology Working Group of the German Cancer Society (NOA)-04 trial explored the optimal sequence of radiotherapy and alkylating chemotherapy in patients with newly diagnosed, centrally confirmed anaplastic gliomas. NOA-04 revealed initial radiotherapy or chemotherapy to be comparable and *IDH* mutations as a novel positive prognostic factor in anaplastic gliomas [27]. In the NOA-04 trial cohort, we sought to determine the prognostic value of ATRX status as well as its implications for molecular classification of anaplastic gliomas, especially mixed oligoastrocytomas.

METHODS

Patients, evaluations and ethics

The NOA-04 trial (NCT00717210) compared the efficacy of safety of initial radiotherapy, followed by chemotherapy (temozolomide or procarbazine, lomustine and vincristine) at progression or occurrence of unacceptable toxicity with the inverse sequence in patients with newly diagnosed anaplastic gliomas. In this trial, both sequences achieved similar results. Median follow-up time was 54 months [27]. All patients consented to exploratory molecular analyses performed with study data and materials. The original phase III trial was approved by the Ethics Committee (EC) at the University of Tuebingen, Germany, and subsequently all local EC. NOA-04 enrolled patients after written informed consent including future molecular analyses at 39 German sites.

Molecular analyses

IDH1/2 mutations, *MGMT* promoter methylation and 1p/19q co-deletion were determined as described in the initial trial report [27].

ATRX immunohistochemistry

ATRX immunohistochemistry polyclonal rabbit antibody, dilution 1:400, product code HPA001906, Sigma-Aldrich, St. Louis, MO, USA) was performed using an automated immunostainer (Benchmark Ultra, Ventana, Tucson, AZ, USA) and standard protocols including pretreatment using Cell Conditioning 1 buffer (Ventana) for 52 min and standard Ventana signal amplification. Evaluation was performed by two observers (BW and DC) simultaneously on a multi-headed microscope and scoring was done in consensus. Only nuclear staining was considered for evaluation. Cases with more than 10% positive tumor cells were scored positive. Endothelial cells,

cortical neurons and infiltrating inflammatory cells were generally positive and served as internal positive controls. Cases with negative tumors cells in which vessel cells and neurons were not stained were not evaluated and not considered for further statistical evaluation (n = 13 cases). In cases with inhomogenous immunoreaction, areas with highest staining were scored.

ALT fluorescence *in situ* hybridization

Telomere specific fluorescence *in situ* hybridization (FISH) was done using a standard formalin-fixed paraffin-embedded FISH protocol [20], using a FITC peptide nucleic acid telomere probe from Dako. Large, ultra-bright telomere DNA aggregates/clouds are unique to ALT-positive cells and are significantly larger and brighter than the FISH signals emitted from individual telomeres in the same cell population and control CNS tissue samples.

Statistics

The co-occurrence of ATRX loss and reference histology, ALT, *IDH1/2* and *p53* mutations, *MGMT* promoter methylation and 1p/19q co-deletion was assessed using Fisher's exact test. One-way ANOVA was employed to compare mean age between different groups followed by a pairwise t test comparison with Bonferroni correction. Wilcoxon rank sum test was used for comparing *ATRX* expression data between *ATRX* mutated and wild type groups. Univariate survival analysis was performed using the Kaplan-Meier estimator and log rank test. Multivariate analysis used a Cox proportional hazards model. $p < 0.05$ was considered statistically significant. All tests were two-sided. Analyses were carried out using Stata IC version 12.1 (StataCorp LP, TX, USA).

RESULTS

ATRX loss occurs predominantly in astrocytic tumors with *IDH* mutation and is almost mutually exclusive with 1p/19q co-deletion

The present NOA-04 biomarker cohort comprised 133 of the 274 patients of the NOA-04 intention-to-treat (ITT) population for which unstained paraffin slides were available. Baseline characteristics of the biomarker cohort and the ITT population were similar (**Table 1**).

ATRX immunohistochemistry was positive in 89 of 133 cases with a strong nuclear immunoreaction in most cases (**Fig. 1a**). Loss of ATRX was evident in 44 of 133 cases with the bulk of tumor cells negative for ATRX whereas endothelia and infiltrating inflammatory cells as well as residual neurons retained ATRX expression (**Fig. 1b**). In 13 cases no immunoreaction was observed in the entire tissue, these cases were not scored and consequently not considered for statistical evaluation. As reported earlier, the frequency of ATRX loss was higher in anaplastic astrocytomas (AA, 29 / 65, 45%) than in anaplastic oligoastrocytomas (AOA, 13 / 48, 27%) and low in anaplastic oligodendrogliomas (AO, 2 / 20, 10%, $p = 0.009$, Fisher's exact test). ATRX loss occurred almost exclusively in tumors harboring *IDH* mutations (42 / 98 *IDH* mutated tumors, 43%). Only two patients who were *IDH* wild type had ATRX loss. Patients with ATRX loss and *IDH* mutation were younger (mean age 35.7 years, $n = 42$) than patients with ATRX expression and *IDH* mutation (mean age 46.8 years, $n = 56$, $p < 0.0001$, one-way ANOVA) or *IDH* wild type patients with ATRX expression (mean age 54.1 years, $n = 30$, $p < 0.0001$, one-way ANOVA).

ATRX loss and 1p/19q co-deletion were almost mutually exclusive. Only two AA and one AOA showed both ATRX loss and 1p/19q co-deletion. The two AO with ATRX loss did not have a 1p/19q co-deletion. No association between *MGMT* promoter methylation and ATRX loss was observed ($p = 0.445$, Fisher's exact test, **Table 2**).

We assessed the association of ATRX status and the ALT phenotype by FISH. In a set of 29 randomly chosen samples, we observed ALT in 11 of 15 samples which harbored ATRX loss, but only in 3 of 14 samples with retained ATRX expression ($p = 0.009$, Fisher's exact test).

ATRX loss is a favorable prognostic marker

In a univariate Cox regression model, reference histology was significantly associated with time to treatment failure (TTF), the primary endpoint of the NOA-04 trial (**Table 3a**). Upon incorporation of both ATRX and 1p/19q status into the model (**Table 3b**), the prognostic value of reference histology was no longer significant, while both ATRX loss and 1p/19q co-deletion were associated with TTF. Based on this, we grouped mixed AOA without 1p/19q co-deletion but with ATRX loss and AA (both with and without ATRX loss, but without 1p/19q co-deletion) into “molecular astrocytomas”. Likewise, we combined AOA harboring 1p/19q co-deletion and AO (both with and without 1p/19q co-deletion, but without ATRX loss) into “molecular oligodendrogliomas”. Tumors with *IDH* wild type tumors behaved like “molecular glioblastomas” in analogy to [6] (**Fig. 2**). Kaplan-Meier plots for TTF based on reference histology (**Fig. 3a**) and “molecular histology” (**Fig. 3b-d**) demonstrate the highly similar course for AA and AOA (**Fig. 3c**) as well as AO and AOA (**Fig. 3d**), respectively, when grouped by ATRX expression and 1p/19q co-deletion status.

Survival analysis of the “molecular astrocytomas” demonstrated a marked separation of the clinical course of *IDH* mutant tumors based on ATRX status. Patients with tumors with ATRX loss had a longer time to treatment failure (median TTF 55.6 months [95% CI 45.1 months – to not reached], $n = 40$) than patients with *IDH* mutant tumors with ATRX expression (median TTF 31.8 months [95% CI 2.8 months – to not reached], $n = 9$, $p = 0.0168$, log rank test; **Fig. 3e**). For PFS, similar results were

obtained (median PFS 37.1 vs. 18.1 months, $p = 0.038$, log rank test; **Supplementary Fig. 1**), while for an analysis of OS, the number of events at a median follow-up of 54 months was too small.

To determine predictive properties of the molecular subgrouping, we assessed PFS and TTF for the two treatment arms in “molecular astrocytomas”, “molecular oligodendrogliomas” and “molecular glioblastomas” (**Supplementary Fig. 2**): We observed a trend towards a longer PFS in “molecular astrocytomas” who initially received radiotherapy compared to chemotherapy (median PFS 50.6 vs. 25.1 months, $p = 0.0944$; **Supplementary Fig. 2a**). For TTF, this difference between the groups narrowed (median TTF 55.6 vs. 45.1 months, $p = 0.2784$, log rank test; **Supplementary Fig. 2b**), suggesting that patients who initially were treated with chemotherapy still benefited from radiotherapy at recurrence. Treatment efficacy was similar for radio- and chemotherapy in the other two molecular groups (**Supplementary Figure 2c-f**).

DISCUSSION

Molecular classification of malignant glioma has been receiving increasing attention lately. *ATRX* mutation and loss of expression, which has just recently been discovered in gliomas [7], might further refine this classification. Using immunohistochemistry to assess *ATRX* expression in a subset of the NOA-04 trial patient population, we detected *ATRX* loss in approximately 40% of AA and 25% of mixed AOA. In contrast, *ATRX* loss was rare in AO. *ATRX* loss has been reported before to be scarce in oligodendrogliomas [9, 15] and mutually exclusive with 1p/19q co-deletion in non-astrocytic tumors [8].

Given the separate clinical course [6] and possibly cell of origin [14] of anaplastic tumors which are *IDH* wild type, these tumors should be considered a distinct group and seem most closely related to primary glioblastomas. From the distribution of *ATRX* status and a similar clinical course of *IDH* mutant AA and AOA (**Fig. 3c**), we suggest grouping AA and mixed AOA without 1p/19q co-deletion but with *ATRX* loss as “molecular anaplastic astrocytomas”. 1p/19q co-deletion on the other hand is considered a hallmark of oligodendroglial tumors [21] and was suggested a predictive biomarker for radiochemotherapy with procarbacin, CCNU and vincristin in two independent trials of anaplastic oligodendroglial tumors [2, 4]. Based on the above, AOA which harbor 1p/19q co-deletion and AO can be classified as “molecular anaplastic oligodendroglioma” (**Fig. 4**). Kaplan-Meier curves indeed demonstrated a very similar course for AA and AOA as well as AO and AOA, when grouped as described above (**Fig. 3c-d**). Using this approach, only 9 of 133 tumors (6%) could not be classified. Of these, two samples carried both 1p/19q co-deletion and *ATRX* loss and two had a missing *IDH* status.

Prior studies have reported a discrepancy in the frequency of *ATRX* deficiency: While two studies reported a ~ 70% prevalence of *ATRX* deficiency in *IDH* mutant, 1p/19q

intact tumors [8, 9], another study reported a < 50% prevalence [15]. In the NOA-04 cohort, ATRX loss occurred in 65% of *IDH* mutant, 1p/19q intact cases (28 of 43). As expected, ATRX loss was rare both in 1p/19q co-deleted (3 of 43, 7%) and *IDH* wild type tumors (2 of 32, 6%). The high prevalence of ATRX loss in this tumor subset, as reported by others, argues for ATRX deficiency as a class-defining feature.

NOA-04 showed a highly similar clinical course for AO and AOA [27], which others have questioned. In the EORTC 26951 trial, AOA had a worse outcome compared to pure AO [3]. A retrospective panel review of 150 patients from the EORTC 26951 trial, which did not impose such a restrictive central histology, confirmed on consensus only 8% of the local AOA diagnoses [12]. In NOA-04 on the other hand, a restrictive central histological AOA classification, which required unambiguous oligodendroglial differentiation features probably enriched the group of AOA for AO: Following the above concept of molecularly assisted subgrouping, of the 48 AOA of the NOA-04 trial, 12 AOA would be grouped with the AA, while 23 tumors would be considered as AO. 8 AOA were *IDH* wild type, while 5 AOA could not be re-assigned (for 2 of these, 1p/19q status is missing; **Fig. 2**). Due to the retrospective nature of this study, no DNA of sufficient quality was available for these tumors to sequence *ATRX* and complement 1p/19q testing.

A better prognosis for patients with *ATRX* mutations has been suggested in a retrospective cohort by Jiao et al. [8]: These authors proposed a classification of anaplastic tumors - irrespective of histology - based on *ATRX*, *CIC*, *FUBP1* and *IDH* status and postulated a significantly longer overall survival for patients with either *ATRX* or *CIC* & *FUBP1* mutations (who all carried *IDH* mutations as well) compared to patients with *IDH* mutant tumors which were wild type for *ATRX*, *CIC* and *FUBP1*. We grouped the 133 NOA-04 samples accordingly, resulting in 40 patients with ATRX loss, 40 patients with 1p/19q co-deletion, 17 patients with *IDH* mutation only

and 31 patients who were *IDH* wild type. Five patients could not be classified using this approach (including three patients with both ATRX loss and 1p/19q co-deletion). While median TTF was longer for 1p/19q co-deleted tumors (median TTF not reached), it was similar for tumors with ATRX loss (median TTF 55.6 months) and *IDH* mutation only (58.3 months, $p = 0.3761$, log rank test, **Supplementary Fig. 3**). However, using our approach which incorporates histology (**Fig. 4**), ATRX status separated “molecular astrocytomas” into two groups, with a significantly better prognosis for patients with tumors with ATRX loss (**Fig. 3e**). Given the superior clinical course of oligodendroglial tumors, it seems to be important to evaluate the prognostic value of ATRX status only in astrocytic tumors as we did here. To this extent, ATRX status is important as it both helps to re-classify mixed oligoastrocytic tumors and defines a subgroup of astrocytic tumors with a superior clinical course.

ATRX plays a role in regulating chromatin remodeling [1] and is tightly associated with *IDH* mutations, which are linked with a distinct epigenetic signature [23], the glioma CpG island methylator phenotype (G-CIMP). Thus, epigenetic differences between ATRX expressers vs. non-expressers may underlie the distinct clinical course in astrocytic tumors.

In pediatric glioblastomas, *ATRX* mutations have been identified in tumors with *H3F3A* mutations [20]. However, given that almost all tumors in this NOA-04 biomarker cohort which had ATRX loss were *IDH* mutated (**Table 2**), and *H3F3A* and *IDH* mutations are mutually exclusive [20, 22], we did not test for *H3F3A* mutations. We confirmed the association between ATRX loss and the ALT phenotype. Another mechanism for tumor cell telomere maintenance involves the telomerase reverse transcriptase (TERT). Point mutations in the promoter of the *TERT* gene increase telomerase expression and have been shown to occur frequently in gliomas. In AO

and AOA, *TERT* mutations exclusively occurred in 1p/19 co-deleted tumors. In all anaplastic tumors *TERT* mutations and ATRX losses were mutually exclusive [11].

This study is limited by the rather small sample size and the lack of DNA of sufficient quality to verify *ATRX* mutations. However, the use of immunohistochemistry allows for a broad application of ATRX testing in practice. Furthermore, a good concordance between *ATRX* mutations and loss of ATRX expression (as assessed through IHC) has been reported [7, 15].

ATRX in conjunction with 1p/19q status may help to unequivocally classify mixed gliomas, whose diagnoses are subject to relevant inter-observer variation, as either astrocytic or oligodendroglial. More important than this potential facilitation of the diagnosis is the prognostic value of the molecular classification itself (**Fig. 4**): In this prospective cohort, patients with astrocytic tumors harboring ATRX loss have a significantly better prognosis than *IDH* mutant patients with astrocytic tumors who express ATRX.

ACKNOWLEDGEMENT

The authors (WW, MW) conducting this work represent the Neurooncology Working Group (NOA) of the German Cancer Society.

BW is a scholar of the NCT Heidelberg School of Oncology Postdoc Program.

We gratefully acknowledge the contributions of Ulrike Ernemann, MD and Christoph Meisner, PhD (Tübingen, Germany), Guido Reifenberger, MD and Michael C. Sabel, MD (Düsseldorf, Germany), Susanne Koeppen, MD (Essen, Germany), Otmar Wiestler, MD and Thorsten Pietsch, MD (Bonn, Germany) and Ralf Ketter, MD to the first publication of the study.

We are indebted to Diana Rieker and Tanja Göck for excellent technical assistance with the ATRX immunohistochemistry. The Charitable Hertie Foundation and National Genome Network of the BMBF provided funding.

REFERENCES

1. Bassett AR, Cooper SE, Ragab A & Travers AA (2008) The chromatin remodelling factor dATRX is involved in heterochromatin formation. *PloS One* 3:e2099
2. Van den Bent MJ, Brandes AA, Taphoorn MJB, Kros JM, Kouwenhoven MCM, et al. (2012) Adjuvant Procarbazine, Lomustine, and Vincristine Chemotherapy in Newly Diagnosed Anaplastic Oligodendroglioma: Long-Term Follow-Up of EORTC Brain Tumor Group Study 26951. *Journal of Clinical Oncology*
3. Van den Bent MJ, Carpentier AF, Brandes AA, Sanson M, Taphoorn MJB, et al. (2006) Adjuvant procarbazine, lomustine, and vincristine improves progression-free survival but not overall survival in newly diagnosed anaplastic oligodendrogliomas and oligoastrocytomas: a randomized European Organisation for Research and Treatment of Cancer p. *Journal of clinical oncology*: official journal of the American Society of Clinical Oncology 24:2715–22
4. Cairncross G, Wang M, Shaw E, Jenkins R, Brachman D, et al. (2012) Phase III Trial of Chemoradiotherapy for Anaplastic Oligodendroglioma: Long-Term Results of RTOG 9402. *Journal of Clinical Oncology*
5. Cancer Genome Atlas Research Network (2008) Comprehensive genomic characterization defines human glioblastoma genes and core pathways. *Nature* 455:1061–1068
6. Hartmann C, Hentschel B, Wick W, Capper D, Felsberg J, et al. (2010) Patients with IDH1 wild type anaplastic astrocytomas exhibit worse prognosis than IDH1-mutated glioblastomas, and IDH1 mutation status accounts for the unfavorable prognostic effect of higher age: implications for classification of gliomas. *Acta Neuropathologica* 120:707–718
7. Heaphy CM, de Wilde RF, Jiao Y, Klein AP, Edil BH, et al. (2011) Altered telomeres in tumors with ATRX and DAXX mutations. *Science* 333:425
8. Jiao Y, Killela PJ, Reitman ZJ, Rasheed AB, Heaphy CM, et al. (2012) Frequent ATRX, CIC, and FUBP1 mutations refine the classification of malignant gliomas. *Oncotarget* 3:709–722
9. Kannan K, Inagaki A, Silber J, Gorovets D, Zhang J, et al. (2012) Whole-exome sequencing identifies ATRX mutation as a key molecular determinant in lower-grade glioma. *Oncotarget* 3:1194–2003
10. Khuong-Quang D-A, Buczkowicz P, Rakopoulos P, Liu X-Y, Fontebasso AM, et al. (2012) K27M mutation in histone H3.3 defines clinically and biologically distinct subgroups of pediatric diffuse intrinsic pontine gliomas. *Acta Neuropathologica* 124:439–447

11. Killela PJ, Reitman ZJ, Jiao Y, Bettegowda C, Agrawal N, et al. (2013) TERT promoter mutations occur frequently in gliomas and a subset of tumors derived from cells with low rates of self-renewal. *Proceedings of the National Academy of Sciences of the United States of America* 110:6021–6
12. Kros JM, Gorlia T, Kouwenhoven MC, Zheng P-P, Collins VP, et al. (2007) Panel review of anaplastic oligodendroglioma from European Organization For Research and Treatment of Cancer Trial 26951: assessment of consensus in diagnosis, influence of 1p/19q loss, and correlations with outcome. *Journal of neuropathology and experimental neurology* 66:545–51
13. Lacayo NJ, Meshinchi S, Kinnunen P, Yu R, Wang Y, et al. (2004) Gene expression profiles at diagnosis in de novo childhood AML patients identify FLT3 mutations with good clinical outcomes. *Blood* 104:2646–54
14. Lai A, Kharbanda S, Pope WB, Tran A, Solis OE, et al. (2011) Evidence for sequenced molecular evolution of IDH1 mutant glioblastoma from a distinct cell of origin. *Journal of clinical oncology* □: official journal of the American Society of Clinical Oncology 29:4482–90
15. Liu X-Y, Gerges N, Korshunov A, Sabha N, Khuong-Quang D-A, et al. (2012) Frequent ATRX mutations and loss of expression in adult diffuse astrocytic tumors carrying IDH1/IDH2 and TP53 mutations. *Acta Neuropathologica* 124:615–625
16. Louis DN, Ohgaki H, Wiestler OD, Cavenee WK, Burger PC, et al. (2007) The 2007 WHO classification of tumours of the central nervous system. *Acta Neuropathologica* 114:97–109
17. Maintz D, Fiedler K, Koopmann J, Rollbrocker B, Nechev S, et al. (1997) Molecular genetic evidence for subtypes of oligoastrocytomas. *Journal of Neuropathology and Experimental Neurology* 56:1098–1104
18. Miller CR, Dunham CP, Scheithauer BW & Perry A (2006) Significance of necrosis in grading of oligodendroglial neoplasms: a clinicopathologic and genetic study of newly diagnosed high-grade gliomas. *Journal of Clinical Oncology* 24:5419–5426
19. Noushmehr H, Weisenberger DJ, Diefes K, Phillips HS, Pujara K, et al. (2010) Identification of a CpG island methylator phenotype that defines a distinct subgroup of glioma. *Cancer Cell* 17:510–522
20. Schwartzenruber J, Korshunov A, Liu X-Y, Jones DTW, Pfaff E, et al. (2012) Driver mutations in histone H3.3 and chromatin remodelling genes in paediatric glioblastoma. *Nature* 482:226–231
21. Smith JS, Perry A, Borell TJ, Lee HK, O'Fallon J, et al. (2000) Alterations of chromosome arms 1p and 19q as predictors of survival in oligodendrogliomas, astrocytomas, and mixed oligoastrocytomas. *Journal of Clinical Oncology* 18:636–645

22. Sturm D, Witt H, Hovestadt V, Khuong-Quang D-A, Jones DTW, et al. (2012) Hotspot mutations in H3F3A and IDH1 define distinct epigenetic and biological subgroups of glioblastoma. *Cancer Cell* 22:425–437
23. Turcan S, Rohle D, Goenka A, Walsh LA, Fang F, et al. (2012) IDH1 mutation is sufficient to establish the glioma hypermethylation phenotype. *Nature* 483:479–483
24. Verhaak RGW, Hoadley KA, Purdom E, Wang V, Qi Y, et al. (2010) Integrated genomic analysis identifies clinically relevant subtypes of glioblastoma characterized by abnormalities in PDGFRA, IDH1, EGFR, and NF1. *Cancer Cell* 17:98–110
25. Weisbrod AB, Zhang L, Jain M, Barak S, Quezado MM & Kebebew E (2013) Altered PTEN, ATRX, CHGA, CHGB, and TP53 Expression Are Associated with Aggressive VHL-Associated Pancreatic Neuroendocrine Tumors. *Hormones & cancer* 4:165–75
26. Weller M, Stupp R, Hegi ME, van den Bent M, Tonn JC, et al. (2012) Personalized care in neuro-oncology coming of age: why we need MGMT and 1p/19q testing for malignant glioma patients in clinical practice. *Neuro-oncology* 14 Suppl 4:iv100–iv108
27. Wick W, Hartmann C, Engel C, Stoffels M, Felsberg J, et al. (2009) NOA-04 randomized phase III trial of sequential radiochemotherapy of anaplastic glioma with procarbazine, lomustine, and vincristine or temozolomide. *Journal of Clinical Oncology* 27:5874–5880

FIGURE LEGENDS

Fig. 1 IHC staining for ATRX. (a-b) IHC staining of one tumor sample with retained ATRX expression (a), and another tumor sample with ATRX loss (b). Note the ATRX positive endothelial cells in (b)

Fig. 2 Overview of reference histology, molecular aberrations and molecular diagnosis in NOA-04 patients (n = 133). Every column represents a patient. “Molecular diagnosis” is defined as astrocytoma (*IDH* mutant AOA with ATRX loss and *IDH* mutant AA with or without ATRX loss, but without 1p/19q co-deletion; n = 49), oligodendroglioma (*IDH* mutant AOA with 1p/19q co-deletion and *IDH* mutant AO with or without 1p/19q co-deletion, but without ATRX loss; n = 43), glioblastoma (*IDH* wild type; n = 32) or non-classifiable (n = 9)

Fig. 3 Influence of ATRX on classification and survival. (a) Time to treatment failure, separated by reference histology. (b-d) TTF by molecular diagnosis (b) and for “molecular astrocytomas” (c) and “molecular oligodendrogliomas” (d), separated by reference histology. (e) Time to treatment failure “molecular astrocytoma” grouped by ATRX status

Fig. 4 Proposed molecular classification of anaplastic gliomas based on histology and molecular markers. Length of the green bars represents the proportion of *IDH* wild type tumors, whereas the yellow and blue bars represent *IDH* mutant tumors. Mixed anaplastic oligoastrocytoma harboring *IDH* mutation are molecularly classified as either oligodendrogliomas (carrying 1p/19q co-deletion) or astrocytomas (carrying ATRX loss)

Table 1. Baseline patient characteristics

	NOA-04 Biomarker Cohort		NOA-04 Trial Cohort	
	RT (n = 67)	PCV / TMZ (n = 66)	RT (n = 139)	PCV / TMZ (n = 135)
Median age (range), years	42 (23 – 74)	42 (20 – 71)	44 (23 – 74)	42 (20 – 77)
Astrocytoma, n	33 (49%)	32 (48%)	70 (50%)	74 (55%)
Oligoastrocytoma, n	21 (32%)	27 (41%)	47 (34%)	44 (32%)
Oligodendroglioma, n	13 (19%)	7 (11%)	22 (16%)	17 (13%)
Resection, n				
Total	29 (43.5%)	26 (40%)	53 (38%)	47 (35%)
Subtotal	30 (44.5%)	33 (49%)	61 (44%)	57 (42%)
Biopsy	8 (12%)	7 (11%)	25 (18%)	31 (23%)
1p/19q co-deletion, n				
Yes	23 (40%)	20 (38%)	41 (43%)	33 (38%)
No	34 (60%)	34 (62%)	54 (57%)	53 (62%)
Information missing	10	12	44	49
<i>MGMT</i> promoter, n				
Methylated	33 (52%)	41 (64%)	59 (57%)	64 (64%)
Unmethylated	30 (48%)	23 (36%)	44 (43%)	35 (36%)
Information missing	4	2	36	36
<i>IDH</i> mutation, n				
Yes	50 (76%)	48 (75%)	65 (66%)	68 (70%)
No	16 (24%)	16 (25%)	33 (34%)	29 (30%)
Information missing	1	2	41	38

RT, radiotherapy; PCV, procarbazine, CCNU & vincristine; TMZ, temozolomide

Table 2. Molecular characteristics of anaplastic gliomas by ATRX status

	ATRX expressed (n = 89)	ATRX lost (n = 44)
Astrocytoma, n	36 (40%)	29 (65%)
Oligoastrocytoma, n	35 (40%)	13 (30%)
Oligodendroglioma, n	18 (20%)	2 (5%)
1p/19q co-deletion, n		
Yes	40 (50.5%)	3 (9%)
No	39 (49.5%)	29 (91%)
Information missing	10	12
MGMT promoter, n		
Methylated	52 (61%)	22 (57%)
Unmethylated	33 (39%)	20 (43%)
Information missing	4	2
IDH mutation, n		
Yes	56 (65%)	42 (95.5%)
No	30 (35%)	2 (4.5%)
Information missing	3	0
ALT phenotype, n		
Yes	3 (21%)	11 (75%)
No	11 (79%)	4 (25%)
Information missing	75	29

Table 3. Uni- and multivariate Cox regression models for TTF

a) Univariate Cox model of reference histology

Variable	Hazard Ratio	95% CI	<i>p</i>
AO vs. AA	0.38	0.17 – 0.85	0.019
AOA vs. AA	0.33	0.18 – 0.59	< 0.001

b) Multivariate Cox model of reference histology, ATRX and 1p/19q status

Variable	Hazard Ratio	95% CI	<i>p</i>
AO vs. AA	0.55	0.22 – 1.34	0.19
AOA vs. AA	0.54	0.23 – 1.24	0.147
ATRX loss vs. expression	0.26	0.12 – 0.55	< 0.001
1p/19q co-deletion, yes vs. no	0.17	0.07 – 0.42	< 0.001

AO, anaplastic oligodendroglioma; AOA, anaplastic oligoastrocytoma; AA, anaplastic astrocytoma

a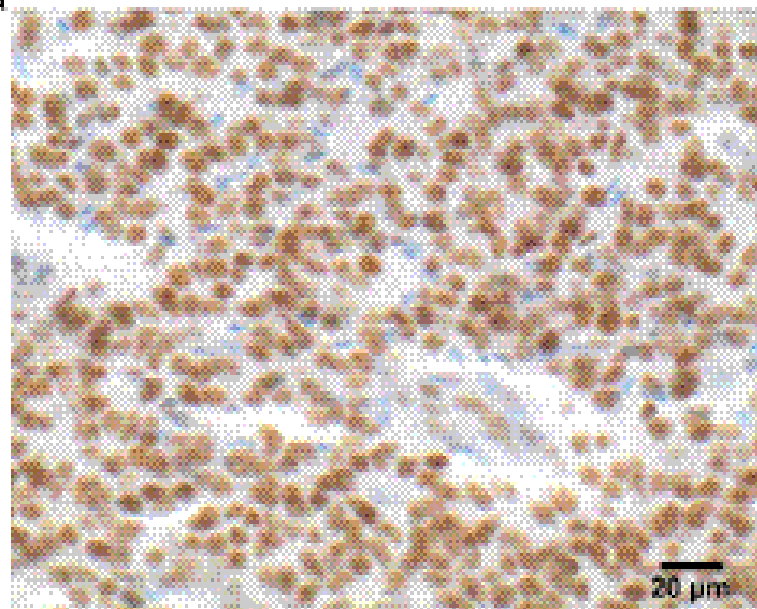 **b**