



**University of  
Zurich**<sup>UZH</sup>

**Zurich Open Repository and  
Archive**

University of Zurich  
University Library  
Strickhofstrasse 39  
CH-8057 Zurich  
[www.zora.uzh.ch](http://www.zora.uzh.ch)

---

Year: 2014

---

## **Chlamydiaceae and Chlamydia-like organisms in the koala (*Phascolarctos cinereus*)-Organ distribution and histopathological findings**

Burach, F ; Pospischil, A ; Hanger, J ; Loader, J ; Pillonel, T ; Greub, G ; Borel, N

**Abstract:** Chlamydial infections in koalas can cause life-threatening diseases leading to blindness and sterility. However, little is known about the systemic spread of chlamydiae in the inner organs of the koala, and data concerning related pathological organ lesions are limited. The aim of this study was to perform a thorough investigation of organs from 23 koalas and to correlate their histopathological lesions to molecular chlamydial detection. To reach this goal, 246 formalin-fixed and paraffin embedded organ samples from 23 koalas were investigated by histopathology, Chlamydiaceae real-time PCR and immunohistochemistry, ArrayTube Microarray for Chlamydiaceae species identification as well as Chlamydiales real-time PCR and sequencing. By PCR, two koalas were positive for Chlamydia pecorum whereas immunohistochemical labelling for Chlamydiaceae was detected in 10 tissues out of nine koalas. The majority of these (n=6) had positive labelling in the urogenital tract related to histopathological lesions such as cystitis, endometritis, pyelonephritis and prostatitis. Somehow unexpected was the positive labelling in the gastrointestinal tract including the cloaca as well as in lung and spleen indicating systemic spread of infection. Uncultured Chlamydiales were detected in several organs of seven koalas by PCR, and four of these suffered from plasmacytic enteritis of unknown aetiology. Whether the finding of Chlamydia-like organisms in the gastrointestinal tract is linked to plasmacytic enteritis is unclear and remains speculative. However, as recently shown in a mouse model, the gastrointestinal tract might play a role being the site for persistent chlamydial infections and being a source for reinfection of the genital tract.

DOI: <https://doi.org/10.1016/j.vetmic.2014.04.022>

Posted at the Zurich Open Repository and Archive, University of Zurich

ZORA URL: <https://doi.org/10.5167/uzh-97894>

Journal Article

Accepted Version

Originally published at:

Burach, F; Pospischil, A; Hanger, J; Loader, J; Pillonel, T; Greub, G; Borel, N (2014). Chlamydiaceae and Chlamydia-like organisms in the koala (*Phascolarctos cinereus*)-Organ distribution and histopathological findings. *Veterinary Microbiology*, 172(1-2):230-240.

DOI: <https://doi.org/10.1016/j.vetmic.2014.04.022>

***Chlamydiaceae* and *Chlamydia*-like organisms in the koala (*Phascolarctos cinereus*) – organ  
distribution and histopathological findings**

FABIENNE BURACH<sup>1</sup>, ANDREAS POSPISCHIL<sup>1</sup>, JON HANGER<sup>2</sup>, JO LOADER<sup>2</sup>, TRESTAN  
PILLONEL<sup>3</sup>, GILBERT GREUB<sup>3</sup>, NICOLE BOREL<sup>1\*</sup>

<sup>1</sup> Institute of Veterinary Pathology, University of Zurich, Vetsuisse Faculty, Winterthurerstrasse  
268, CH-8057 Zurich, Switzerland

<sup>2</sup> Endeavour Veterinary Ecology Pty Ltd, 1695 Pumicestone Rd, Toorbul QLD 4510, Australia

<sup>3</sup> Institute of Microbiology, University Hospital Centre and University of Lausanne, Bugnon 48,  
CH-1011 Lausanne, Switzerland

**Corresponding author:**

Nicole Borel, Prof., DVM, Dipl. ECVP, FVH Pathology  
Institute of Veterinary Pathology, Vetsuisse Faculty  
University of Zurich, Winterthurerstrasse 268  
CH-8057 Zurich, Switzerland  
Tel: +41-44-635-8563  
Fax: +41-44-635-8934  
Email: n.borel@access.uzh.ch

27   **Abstract**

28   Chlamydial infections in koalas can cause life-threatening diseases leading to blindness and  
29   sterility. However, little is known about the systemic spread of chlamydiae in the inner organs of  
30   the koala, and data concerning related pathological organ lesions are limited. The aim of this study  
31   was to perform a thorough investigation of organs from 23 koalas and to correlate their  
32   histopathological lesions to molecular chlamydial detection. To reach this goal, 246 formalin-fixed  
33   and paraffin embedded organ samples from 23 koalas were investigated by histopathology,  
34   *Chlamydiaceae* real-time PCR and immunohistochemistry, ArrayTube Microarray for  
35   *Chlamydiaceae* species identification as well as *Chlamydiales* real-time PCR and sequencing. By  
36   PCR, two koalas were positive for *Chlamydia pecorum* whereas immunohistochemical labelling for  
37   *Chlamydiaceae* was detected in 10 tissues out of nine koalas. The majority of these (n=6) had  
38   positive labelling in the urogenital tract related to histopathological lesions such as cystitis,  
39   endometritis, pyelonephritis and prostatitis. Somehow unexpected was the positive labelling in the  
40   gastrointestinal tract including the cloaca as well as in lung and spleen indicating systemic spread of  
41   infection. Uncultured *Chlamydiales* were detected in several organs of seven koalas by PCR, and  
42   four of these suffered from plasmacytic enteritis of unknown aetiology. Whether the finding of  
43   *Chlamydia*-like organisms in the gastrointestinal tract is linked to plasmacytic enteritis is unclear  
44   and remains speculative. However, as recently shown in a mouse model, the gastrointestinal tract  
45   might play a role being the site for persistent chlamydial infections and being a source for  
46   reinfection of the genital tract.

47

48

49   Key words: *Chlamydia pecorum*, intestinal infection, koala, *Phascolarctos cinereus*, pathology,  
50   uncultured *Chlamydiales*

51

## 52    **Introduction**

53    The koala (*Phascolarctos cinereus*) is an Australian arboreal herbivorous marsupial and the only  
54    living member of the *Phascolarctidae* family. Nowadays, koala free-range populations are mainly  
55    found in coastal areas of the mainland's eastern and southern regions of Australia such as  
56    Queensland, New South Wales, Victoria, and South Australia (Polkinghorne et al., 2013).  
57    Chlamydiae occur worldwide as obligate intracellular gram-negative bacteria with a biphasic  
58    development cycle affecting a wide range of animals, including marsupials, birds and humans.  
59    Target cells for chlamydial replication are mucosal epithelial cells of respiratory, gastrointestinal,  
60    urogenital tract or conjunctival epithelium as well as trophoblastic epithelium of the placenta and  
61    monocytes and macrophages (Shewen, 1980; Longbottom and Coulter, 2003; Pospischil et al.,  
62    2010). To date, the genus *Chlamydia* contains nine species including *C. pneumoniae* and *C.*  
63    *pecorum*, the two chlamydial species that can infect koalas (Everett et al., 1999; Kuo et al., 2011).  
64    *Chlamydia pecorum* is the most prevalent and most virulent chlamydial species in the koala  
65    followed by *Chlamydia pneumoniae*. Novel *Chlamydia*-related bacteria also exist in the koala, but  
66    these remain uncultured and have not yet been formally classified (Jackson et al., 1999; Devereaux  
67    et al., 2003).

68  
69    Chlamydial infection in koalas can manifest as ocular and/or urogenital tract diseases, but can also  
70    cause respiratory infection. Inflammation of the mucosal surface of the eye is characterised by  
71    serous discharge, blepharospasm and hyperaemia of the conjunctiva and sclera followed by purulent  
72    discharge, conjunctival hyperplasia and fibrosis. The cornea can be affected as well in some chronic  
73    cases and shows an opacity caused by oedema, sometimes with pigmentation. In severe cases the  
74    globe may rupture and collapse. Inflammation of the urinary tract is called “wet bottom” or “dirty  
75    tail” because of the brown urine staining and wetness of the fur in this region caused by cystitis  
76    with subsequent incontinence and loss of the bladder function. This might be complicated by a  
77    secondary bacterial and/or yeast dermatitis. However, in females, sterility might be the only hint

that infection of the reproductive tract has taken place (Cockram and Jackson, 1981; McColl et al., 1984; Brown et al., 1987; Dique et al., 2003; Polkinghorne et al., 2013).

The prevalence of chlamydial infections in koala populations in Queensland, New South Wales and Victoria ranges from 0 % (in some isolated island populations that started by translocation of presumably healthy, *Chlamydia*-free animals) up to 100 % in other regions (Polkinghorne et al., 2013). The transmission route of *Chlamydia* in koalas is not entirely clear but clinical observations suggest that the transmission is through sexual contact and from mother to joey (Jackson et al. 1999). Most recent studies investigated ocular and genital swabs by PCR methods and/or described the clinical symptoms (Jackson et al., 1999; Devereaux et al., 2003; Markey et al., 2007). In contrast, fewer data is available on the tissue distribution of *Chlamydia* and related histopathological changes in inner organs. In the present study, we performed investigations of the inner organs of 23 koalas using different PCR methods targeting *Chlamydiaceae*, as well as *Chlamydia*-like organisms, and compared the results with histopathological and immunohistochemical findings.

## Materials and methods

### Sampling

In total, 285 tissue samples embedded in 246 formalin-fixed and paraffin embedded (FFPE) blocks from 23 koalas were investigated in this study. Details of the 23 animals including the type of investigated organs are summarized in Table 1. The first group of koalas (animal nos. 1 to 10) originated from Endeavour Veterinary Ecology, Toorbul QLD, Australia. These animals were necropsied between April 2011 and January 2013. Of these, eight animals had to be euthanised and two animals were found dead. Archived tissue of animals no. 11 and no. 12 dated back from 1995, but did not contain any further information. The last group of koalas (n = 11) (animal nos. 13 to 23) had an unknown clinical history. Of these, organ samples were collected at the Moggill Koala

104 Hospital, Brisbane, QLD, Australia and these animals were either dead on arrival or were  
105 euthanised between February and September 2000.

106

#### 107 **DNA extraction**

108 Thirty micrometer sections of formalin-fixed and paraffin-embedded tissue blocks (n = 246) were  
109 cut and deparaffinised in xylene by centrifugation at 13'800 x g for 5 min. The supernatant  
110 containing the xylene was removed, followed by two repetitions of adding ethanol, centrifugation at  
111 14'800 x g for 5 min and removal of the supernatant. The remaining pellet was lysed with  
112 proteinase K (20 mg/ml, Roche Diagnostics, Mannheim, Germany) on a thermomixer at 55 °C and  
113 550 rpm overnight. Using the commercial DNeasy Blood and Tissue Kit (Qiagen, Hilden,  
114 Germany), DNA was extracted according to the manufacturer's instructions. All samples were  
115 examined with the Nanodrop® 1000 Version 3.7.1 (Thermo Fisher Scientific, Waltham, USA) to  
116 determine DNA quantity and quality.

117

#### 118 ***Chlamydiaceae* real-time PCR**

119 All paraffin block samples (n = 246) were tested in duplicate using a 23S rRNA gene-based  
120 *Chlamydiaceae* family-specific real-time PCR as previously described (Ehrlich et al., 2006) on an  
121 ABI 7500 instrument (Applied Biosystems, Foster City, CA, USA). Primers Ch23S-F (5'-  
122 CTGAAACCAGTAGCTTATAAGCGGT-3'), Ch23S-R (5'-  
123 ACCTCGCCGTTTAACTTAACTCC-3') and probe CH23S-p (FAM-  
124 CTCATCATGCAAAAGGCACGCCG-TAMRA) (Microsynth, Balgach, Switzerland) were used to  
125 generate a 111-bp product specific for members of the family *Chlamydiaceae* as well as a 177-bp  
126 product for the internal amplification control by using primers EGFP-1-F (5'-  
127 GACCAACTACCAGCAGAACAC-3'), EGFP-10-R (3'-CTTGTACAGCTCGTCCATGC-5') and  
128 probe EGFP-HEX (HEX-AGCACCCAGTCCGCCCTGAGCA-BHQ1). To achieve a final volume  
129 of 25 µl for each sample, 2.5 µl of extracted DNA, 12.5 µl of 2x TaqMan® Fast Universal PCR

130 Master Mix (Applied Biosystems) and a final concentration of 5 pmol/μl of each primer and the  
131 probe were added. The cycling program started with the initial denaturation (95 °C for 20 sec),  
132 followed by 45 cycles of denaturation (95 °C for 3 sec) and amplification (60 °C for 30 sec). The  
133 threshold value was calculated automatically. A Ct value <38 was considered as positive, a Ct value  
134 >38 as questionable positive. If the mean Ct value was a questionable positive, the *Chlamydiaceae*  
135 real-time PCR was repeated. All samples with positive PCR results were further tested by the  
136 ArrayTube (AT) Microarray.

137

### 138 ***Chlamydiales* real-time PCR and sequencing**

139 All samples were investigated by a 16S ribosomal DNA (rDNA)-based *Chlamydiales*-specific real-  
140 time PCR (Lienard et al., 2011). All samples with a Ct value < 36 were sequenced and sequences  
141 were compared with the GenBank database using the BLAST server from the National Centre for  
142 Biotechnology (<http://www.ncbi.nlm.nih.gov/blast/>).

143

### 144 **ArrayTube (AT) Microarray for species identification of *Chlamydiaceae***

145 Positive samples by real-time PCR for *Chlamydiaceae* (n = 9) were further investigated by the  
146 species-specific 23S ArrayTube (AT) Microarray (Alere Technologies GmbH, Jena, Germany) as  
147 described previously (Borel et al., 2008).

148

### 149 **Histopathology**

150 For histological investigation, two micrometer sections of formalin-fixed and paraffin-embedded  
151 tissue (FFPE) of all tissue blocks (n = 246) were prepared and stained with haematoxylin and eosin  
152 (HE) with the Tissue-Tek<sup>®</sup> Prisma instrument (Sysmex Digitana AG, Horgen, Switzerland).  
153 Histological lesions were assessed microscopically from HE-stained tissue sections and were  
154 classified according to their degree and type/age in the investigated organs. The degree of tissue  
155 infiltration by inflammatory cells (neutrophils, macrophages, lymphocytes and plasma cells) was

156 assessed semi-quantitatively and was classified as mild, moderate or severe. In mildly inflamed  
157 tissues, scattered (up to 20) leucocytes were present in the tissue parenchyma, in the epithelial layer  
158 and in the lamina propria or both. In moderate inflammation, more leucocytes were present (20-50),  
159 sometimes in aggregates. In severe inflammation, multifocal to confluent (more than 50)  
160 accumulations of leucocytes were present affecting the tissue parenchyma or the epithelial layer  
161 infiltrating the underlying lamina propria and submucosa. The type/age of lesions was grouped into  
162 active, chronic and chronic-active. Active lesions were characterised by neutrophilic infiltration.  
163 Chronic inflammatory lesions had infiltration by macrophages, lymphocytes and plasma cells. The  
164 chronic-active type was a mixture thereof. Additional changes such as loss of epithelial layer by  
165 ulceration and/or necrosis or epithelial proliferation were recorded separately.

166

#### 167 ***Chlamydiaceae* IHC**

168 All FFPE blocks (n = 246) were investigated by immunohistochemistry for the presence of  
169 chlamydial antigen. A *Chlamydiaceae* family-specific mouse monoclonal antibody (Progen  
170 Biotechnik GmbH, Heidelberg, Germany) was used that is directed against the chlamydial  
171 lipopolysaccharide and a Detection kit (Dako ChemMate, Dako, Glostrup, Denmark) according to  
172 the manufacturer's instruction. Briefly, slides were deparaffinised in xylene and rehydrated through  
173 graded ethanol to water followed by a 10-min enzyme digestion using proteinase K (Pronase,  
174 Dako). To block the endogenous peroxidase activity, a peroxidase-blocking solution was applied  
175 for 5 min at room temperature. Then the slides were incubated for 30 min with the primary antibody  
176 (1:200 in antibody diluent) followed by the link-antibody and the horseradish peroxidase-  
177 conjugated streptavidin for 10 min each. Finally, the slides were developed in 2-amino-9-ethyl-  
178 carbazole substrate solution for 10 min and counterstained with haematoxylin. A negative control  
179 was performed for each section by replacing the primary antibody by antibody diluent (Dako).  
180 Experimentally infected intestinal tissue of gnotobiotic piglets with porcine *C. suis* strain S45 were  
181 used for positive control (Guscetti et al., 2000).



182

## 183 **Results**

184 Details of the 15 koalas positive for *Chlamydiales* including clinical history, histopathological  
185 diagnosis, preliminary tests, immunohistochemistry and PCR results for chlamydiae are shown in  
186 Table 2. In summary, two koalas were positive for *C. pecorum* and 11 koalas were positive for  
187 *Chlamydiaceae* by IHC and/or real-time PCR. Positive IHC labeling was present in the urogenital  
188 tract (n=6), gastrointestinal tract (n=2), spleen and lung in one koala. *C. pecorum* was associated  
189 with cystitis and metritis in a female koala (no. 5) and in a male koala (no. 7) with cystitis,  
190 prostatitis and gastroenteritis. Positivity for *Chlamydiaceae* by IHC and/or real-time PCR was  
191 associated with cystitis (n=3), prostatitis (n=2), enteritis/proctitis (n=1) and splenitis/lymphadenitis  
192 (n=1). Uncultured *Chlamydiales* were detected in seven koalas. Positivity of uncultured  
193 *Chlamydiales* was associated with enteritis/typhlocolitis (n=3), cystitis (n=2), prostatitis (n=2),  
194 metritis (n=1) and glomerulonephritis (n=1). Mixed infections with *Chlamydiaceae* and uncultured  
195 *Chlamydiales* were present in five koalas. The remaining eight koalas were negative for  
196 *Chlamydiales* by any post-mortem investigations (Table 3).

197

### 198 ***Chlamydiaceae* real-time PCR and ArrayTube (AT) Microarray**

199 Extracted DNA from 246 samples originating from 23 koalas was investigated for *Chlamydiaceae*  
200 by real-time PCR. Of these, nine samples out of seven koalas were considered as positive.  
201 These nine samples were investigated by the species-specific 23S Array Tube (AT) Microarray.  
202 The presence of *C. pecorum* was confirmed in two out of nine samples from animal No. 7, whereas  
203 in the other seven samples no species determination was possible by AT Microarray.

204

### 205 ***Chlamydiales* real-time PCR and sequencing**

206 All 246 samples were investigated by the 16S ribosomal DNA (rDNA)-based *Chlamydiales*-  
207 specific real-time PCR. A total of 19 samples out of eight animals were considered positive (Ct

value < 36) and were sent for sequencing. *C. pecorum* was detected in one case (koala no. 5). In koalas no. 1, 3, 4, 7, 11, 14 and 20, uncultured *Chlamydiales* were detected. Koala no. 7 showed sequence similarity with *C. pecorum* and uncultured *Chlamydiales* in the urogenital and gastrointestinal tract whereas all other *Chlamydiales* were belonging to the *Chlamydiales* order, but outside the *Chlamydiaceae* family (Supplementary figure). The PCR product of koala no. 20 (eye sample) resulted in two different sequences as indicated in table 2.

**Histopathology**

Histopathological lesions were detected in 20 of the 23 koalas. The affected organs were the urinary bladder (n = 9), the gastrointestinal tract (n = 6), the prostate (n = 5), the kidney (n = 6), the lymph nodes (n = 4), the uterus (n = 3), the eye (n = 3), the spleen (n = 1), the lung (n = 1), and the liver (n = 1). The severity of the cystitis ranged from mild (n = 3) to moderate (n = 6) and the type was chronic (n = 5), chronic-active (n = 3) and active (n = 1). Chronic cystitis was characterised by infiltration with macrophages, lymphocytes and plasma cells. In active cystitis, a moderate number of neutrophils could be seen. Three female koalas suffered from metritis and/or endometritis (Fig. 1A). The type and severity was moderate and chronic (n = 1), moderate and chronic-active (n = 1) and mild suppurative (n = 1). The chronic endometritis case was characterised by infiltration with macrophages, lymphocytes and plasma cells and loss of the epithelial layer. The mild purulent metritis was characterised by a mild infiltration with neutrophils and the chronic-active type was a mixture thereof. In males, five animals had a prostatitis, of which four cases were active to chronic-active, purulent to mixed cellular and ranged from mild to severe (Fig. 2A). The other case was chronic, plasmacytic and mild. One of the male animals showed a moderate chronic urethritis and peri-urethritis. Cystitis without associated lesions in the female or male genital tract was diagnosed in three koalas (Fig. 3A). Pathological changes in the kidney included pan-glomerular sclerosis (n = 2), mild glomerulonephritis (n = 2), chronic interstitial nephritis with a severe chronic-active pyelonephritis (n = 1, Fig. 4A) and mild chronic-active pyelitis (n = 1).

234 Moderate plasmacytic enteritis was present in six koalas whereas one koala showed a moderate  
235 chronic-active proctitis (Fig. 5A). A total of three animals had a (kerato-) conjunctivitis ranging  
236 from mild active suppurative conjunctivitis (n = 1) to severe chronic or chronic-active, ulcerative or  
237 necrotizing and proliferative conjunctivitis. Lymphadenitis was mild and active in one animal and  
238 mild and chronic in another three animals. Rare findings were a mild interstitial hepatitis (n = 1), a  
239 mild interstitial pneumonia (n = 1) and a moderate suppurative splenitis (n = 1). Non-pathological  
240 post-mortem findings included autolysis and congestion (Fig. 6A).

241

## 242 ***Chlamydiaceae* IHC**

243 Immunohistochemistry was performed in all 246 FFPE tissue blocks. Positive labelling was  
244 detected in ten tissues out of nine koalas. The majority of koalas (n = 6) were positive in the  
245 urogenital tract. Koala no. 5 (Fig. 1B) had single cells positively labelled in the lumen of the uterus,  
246 no. 7 (Fig. 2B) showed 2-10 positive cells in the lumen of prostate glands, no. 11 had up to ten  
247 positive epithelial cells in the genital tract (Fig. 3B), 2-10 positive epithelial cells were seen in the  
248 uterus of koala no. 12, and a koala no. 13 displayed 2-10 positive epithelial cells in the epithelium  
249 of the renal pelvis (Fig. 4B). Koala no. 17 showed up to ten positive cells in the epithelium in the  
250 urinary bladder. In the gastrointestinal tract, 2-10 positive cells were labelled in Koala no. 1 and  
251 single positive cells in the epithelium of the cloaca in no. 20 (Fig. 5B). Koala no. 22 (Fig. 6B)  
252 showed 2-10 positive cells in the lung (alveolar epithelial cells) and 2-10 positive cells in the spleen  
253 (mononuclear cells).

254

## 255 **Discussion**

256 In the present study, we investigated 246 FFPE blocks containing 285 organ samples from 23  
257 koalas by histopathology, *Chlamydiaceae* immunohistochemistry, *Chlamydiaceae* real-time PCR,  
258 ArrayTube (AT) Microarray for species identification of *Chlamydiaceae* as well as by  
259 *Chlamydiales* real-time PCR and sequencing. To the author's knowledge, the chlamydial

260 distribution in the inner organs of koalas infected with either *C. pecorum* and/or *C. pneumoniae* is  
261 unknown. Therefore, the present study investigated the distribution of chlamydiae in all inner  
262 organs of the 23 animals and compared these results with previous clinical testing (Clearview test)  
263 and histopathological lesions. Furthermore, the possible involvement of chlamydiae in the  
264 plasmacytic enteritis of koalas was investigated.

265

266 In this study, 16 out of 23 koalas had at least one *Chlamydiales*-positive test result, eight of them  
267 were positive by two or more tests. Notably, uncultured *Chlamydiales* were more often found than  
268 *Chlamydiaceae* and of the latter, two koalas were positive for *C. pecorum* and none for *C.*  
269 *pneumoniae* confirming previous reports showing that *C. pecorum* is more prevalent in koala  
270 populations (Jackson et al., 1999). *C. pecorum*-infections in live koalas are mostly determined by  
271 investigating conjunctival and/or urogenital swab samples by PCR methods or rapid detection tests  
272 (Polkinghorne et al., 2013).

273

274 In this study, the Clearview test was performed in six out of 23 koalas prior to euthanasia. The  
275 Clearview immunoassay is a qualitative, solid-phase direct antigen detection method with an  
276 antibody directed against the *Chlamydiaceae*-family-specific lipopolysaccharide (Hanger et al.,  
277 2013). *Chlamydia*-like organisms are likely not detected by the Clearview test as this test is based  
278 on the chlamydial lipopolysaccharide (LPS) that is present in *Chlamydiaceae* but little is known  
279 about similar LPS-structures in the *Chlamydia*-like organisms. Three out of four Clearview test  
280 positive koalas (koala nos. 4, 5 and 8) were confirmed positive by chlamydial PCR and/or  
281 immunohistochemistry. Koala no. 4 was positive in the urine sediment as well as in the swab taken  
282 from the conjunctival sac by the Clearview test, however, PCR results of the inner organs  
283 (urogenital tract, gastrointestinal tract, lymphatic organs, lung and heart) revealed only sequences of  
284 uncultured *Chlamydiales* and undetermined *Chlamydiaceae* in the liver. Koala no. 5 was positive by  
285 the Clearview test in the urogenital tract and this was in accordance with the *Chlamydiaceae*-

286 positive immunohistochemistry in the uterus. Interestingly, this koala was additionally positive by  
287 the pan-*Chlamydiales* PCR in the gastrointestinal tract and *C. pecorum* could be confirmed by  
288 sequencing. Koala no. 8 was also positive by the Clearview test in the urine sediment and the  
289 conjunctival sac and positive in the gastrointestinal tract and lymphatic organs by *Chlamydiaceae*  
290 PCR. However, the chlamydial species could not be determined in the latter koala by the AT  
291 Microarray possibly due to low DNA copy number or insufficient DNA quality of the FFPE  
292 material.

293

294 In six animals, positive PCR results corresponded with histopathological lesions of chronic  
295 inflammation including lymphocytes, plasma cells and macrophages. The urogenital tract and the  
296 gastrointestinal tract were most often affected. The high infection rate of the female and male  
297 urogenital tract is well known and reported in the literature (Higgins et al., 2005). In contrast,  
298 infections of the gastrointestinal tract, as well as positive labelling in lung and spleen, have not yet  
299 been reported.

300

301 The present study is the first investigation of all inner organs of *Chlamydia*-infected koalas and  
302 showed the systemic spread of *Chlamydiaceae* in nine koalas. *C. pecorum* was found in the  
303 urogenital and gastrointestinal tract of koala no. 5 and 7, *Chlamydiaceae* and uncultured  
304 *Chlamydiales* were detected in the lung, intestine, spleen and liver by IHC and PCR in 14 koalas.  
305 Previous studies focused mainly on the urogenital and gastrointestinal tract of male koalas  
306 (Hemsley and Canfield, 2006). Histopathological lesions in *Chlamydia*-infected koalas consisted of  
307 inflammation of the rectal wall, urinary bladder, glandular and urethral prostate and penile urethra  
308 but no pathological lesions were diagnosed in the small intestine, colon and caeco-colic junction  
309 (Hemsley and Canfield, 2006). Another study investigated the association of uterine and salpingeal  
310 fibrosis and chlamydial Heat shock protein (Hsp) 60 and Hsp10 antigen-specific antibodies in  
311 *Chlamydia*-infected female koalas (Higgins et al., 2005). However, none of these studies performed

312 a comparative analysis of histology, immunohistochemistry and PCR on the inner organs of koalas.  
313 In particular, the present study could show positive labelling for chlamydial antigen in lung and  
314 spleen by IHC in a *Chlamydia*-infected koala (no. 22). Notably, this koala had a necropsy report of  
315 splenitis and lymphadenitis but remained negative in other organs by PCR. Uncultured  
316 *Chlamydiales* were detected in different organs of seven koalas by PCR. A previous study  
317 (Devereaux et al., 2003) reported novel chlamydiae in conjunctival and urogenital swabs and tissues  
318 by 16S rRNA PCR and sequencing. The same authors also found these new uncultured  
319 *Chlamydiales* predominantly as co-infections with *C. pecorum* and/or *C. pneumoniae*. In the present  
320 study, only one koala had a mixed infection with *C. pecorum* and uncultured *Chlamydiales* (no. 7)  
321 in the urogenital and gastrointestinal tract.

322

323 Eight koalas were originally from East Coomera (nos. 1-5, 7, 9-10). Two out of these eight were  
324 positive for *C. pecorum* (25 %) by PCR and/or IHC. Earlier studies (Polkinghorne et al., 2013)  
325 showed prevalence for *C. pecorum* in East Coomera of 33 %. However, data from these studies  
326 cannot be compared as the study by Polkinghorne et al. (2013) investigated swab samples whereas  
327 our study examined archived FFPE material from inner organs. Preliminary clinical testing by the  
328 Clearview test in this study was performed on six koalas from the Australian Zoo Wildlife Hospital  
329 and of those, four koalas were tested positive.

330

331 The relatively low prevalence of *C. pecorum* found in the present study (2 out of 23 koalas positive)  
332 was somehow unexpected and might have different reasons: the affected koalas might have suffered  
333 from a chronic/subclinical infection not readily detectable by the investigation of inner organs. The  
334 low amount of antigen present in the inner organs detected by IHC (often only single positive cells)  
335 might indicate a low level infection. As a consequence, positive labelling might have been lost or  
336 PCR was unable to amplify the desired sequence if sections have been taken from different levels of  
337 the FFPE blocks. This might also explain the occurrence of non-corresponding results obtained by

338 IHC and PCR, respectively. Another limitation of the study was the age of the archived FFPE  
339 blocks. In particular, *C. pecorum* could not be detected in organs of kolas nos. 11 – 23 by PCR  
340 however, these FFPE blocks were more than 10 years old. Preparation and storage of FFPE blocks  
341 leads to physical and chemical changes of DNA of the tissue reducing the length of amplifiable  
342 PCR fragments (Soldati et al., 2004).

343

344 There is no published literature on plasmacytic enteritis in the koala. In the present study, six koalas  
345 suffered from plasmacytic enteritis of unknown aetiology. Two of them were negative for  
346 chlamydiae (nos. 9 and 10), whereas the other four koalas (nos. 1, 3, 4 and 7) were positive for  
347 uncultured *Chlamydiales* by PCR in the gastrointestinal tract and two of these (nos. 1 and 7) were  
348 additionally positive for *Chlamydiaceae* (no. 1 by IHC, no. 7 by PCR). Whether the finding of  
349 *Chlamydiaceae* and *Chlamydia*-like organisms in the gastrointestinal tract is linked to plasmacytic  
350 enteritis is unclear and remains speculative and needs further investigation.

351

352 *Chlamydiales* were detected in the gastrointestinal tract of eight koalas by PCR and/or IHC and of  
353 these, *C. pecorum* in two koalas by PCR (no. 5 and 7). Histologically, the gastrointestinal tract was  
354 normal in both animals and thus an inapparent intestinal infection with *C. pecorum* might have been  
355 present. The gastrointestinal tract is a natural site for chlamydial infections in other animals such as  
356 sheep, pigs, cattle, and birds and is suggested as the site for persistent infections (Pospischil et al.,  
357 2010). The gastrointestinal tract might also be the source for reinfection of the genital tract as  
358 recently shown in a mouse model (Yeruva et al., 2013a). Moreover, antibiotic levels sufficient to  
359 treat genital chlamydial infections are ineffective to cure intestinal chlamydial infections as recently  
360 published by the same authors (Yeruva et al., 2013b).

361

362 **Conclusion**

363 By the investigation of inner organs from 23 koalas (i) it was confirmed that chlamydial infections  
364 are related to cystitis, endometritis, pyelonephritis and prostatitis, (ii) there is evidence of a systemic  
365 spread of chlamydial infection, (iii) *Chlamydiales* might be associated with plasmacytic enteritis  
366 and (iv) inapparent intestinal infections with *C. pecorum* are prevalent. The gastrointestinal tract  
367 might be a reservoir for persistent chlamydial infections in the koala leading to frequent re-  
368 infections of the urogenital tract. This finding might also have implications for therapeutic and  
369 prophylactic strategies such as vaccine development and antibiotic treatment.

## 370 **Acknowledgements**

371 The authors are grateful to the laboratory technical staff (in particular Carmen Kaiser) of the  
372 Institute of Veterinary Pathology, Vetsuisse Faculty, University of Zurich, for technical help. Many  
373 thanks to Sébastien Aeby from the Microbiology Institute of the University of Lausanne for  
374 performing parts of the PCR examination. We thank Peter Timms and Adam Polkinghorne from the  
375 Institute of Health and Biomedical Innovation, Queensland University of Technology, Brisbane,  
376 Australia for helpful input and discussions.

377

## 378 **Conflict of interest statement**

379 The authors declare that they have no conflict of interest with respect to the research, authorship,  
380 and/or publication of this article.

381

## 382 **References**

383

384 Borel, N., Kempf, E., Hotzel, H., Schubert, E., Torgerson, P., Slickers, P., Ehricht, R., Tasara, T.,  
385 Pospischil, A., Sachse, K., 2008. Direct identification of chlamydiae from clinical samples using a  
386 DNA microarray assay: a validation study. Mol. Cell. Probes. 22, 55-64.

387



388 Brown, A.S., Girjes, A.A., Lavin, M.F., Timms, P., Woolcock, J.B., 1987. Chlamydial disease in  
389 koalas. Aust. Vet. J. 64, 246-50.

390

391 Cockram, F.A, Jackson, A.R., 1981. Keratoconjunctivitis of the koala, *Phascolarctos cinereus*,  
392 caused by *Chlamydia psittaci*. J. Wildl. Dis. 5, 497-504.

393

394 Devereaux, L.N., Polkinghorne, A., Meijer, A., Timms, P., 2003. Molecular evidence for novel  
395 Chlamydial infections in the koala (*Phascolarctos cinereus*). Syst. Appl. Microbiol. 26, 245-253.

396

397 Dique, D., Thompson, J., Preece, H.J., Penfold, G.C., de Villiers, D.L., Leslie, R.S., 2003. Koala  
398 mortality on roads in south-east Queensland: the koala speed-zone trial. Wildl. Res. 30, 419-426.

399

400 Ehricht, R., Slickers, P., Goellner, S., Hotzel, H, Sachse, K., 2006. Optimized DNA microarray  
401 assay allows detection and genotyping of single PCR-amplifiable target copies. Mol. Cell. Probes.  
402 20, 60-63.

403

404 Everett, K.D., Bush, R.M., Andersen, A., 1999. Emended description of the order *Chlamydiales*,  
405 proposal of *Parachlamydiaceae* fam. nov. and *Simkaniaceae* fam. nov., each containing one  
406 monotypic genus, revised taxonomy of the family *Chlamydiaceae*, including a new genus and five  
407 new species, and standards for the identification of organism. Int. J. Syst. Bacteriol. 2, 415-440.

408

409 Guscetti, F., Hoop, R., Schiller, I., Corboz, L., Sydler, T., Pospischil, A., 2000. Experimental  
410 enteric infection of gnotobiotic piglets with a *Chlamydia psittaci* strain of avian origin. J. Vet. Med.  
411 B. Infect. Dis. Vet Public. Health. 47, 561-572.

412

413 Hanger, J., Loader, J., Wan, C., Beagley, K.W., Timms, P., Polkinghorne, A., 2013. Comparison of  
 414 antigen detection and quantitative PCR in the detection of chlamydial infection in koalas  
 415 (*Phascolarctos cinereus*). Vet. J. 195, 391-393.  
 416  
 417 Hemsley, S., Canfield, P.J., 2006. Proctitis associated with chlamydial infection in Koala. Aust.  
 418 Vet. J. 74, 148-150.  
 419  
 420 Higgins, D.P., Hemsley, S., Canfield, P.J., 2005. Association of uterine and salpingeal fibrosis with  
 421 chlamydial hsp60 and hsp10 antigen-specific antibodies in *Chlamydia*-infected koalas. Clin. Diagn.  
 422 Lab. Immunol. 12, 632-639.  
 423  
 424 Jackson, M., White, N., Giffard, P., Timms, P., 1999. Epizootiology of *Chlamydia* infections in two  
 425 free-range koala populations. Vet. Microbiol. 65, 255-264.  
 426  
 427 Kuo, C.C., Stephens, R.S., Bavoil, P.M., Kaltenboeck, B., 2011. Genus I. *Chlamydia*. In: Krieg,  
 428 N.R., Staley, J.T., Brow, D.R. (Eds.). Bergey's Manual of Systematic Bacteriology, Springer-  
 429 Verlag, New York, USA, 2<sup>nd</sup> Edition, Vol. 4, pp. 843-865.  
 430  
 431 Lienard, J., Croxatto, A., Aeby, S., Jaton, K., Posfay-Barbe, K., Gervaix, A., Greub, G., 2011.  
 432 Development of a new chlamydiales-specific real-time PCR and its application to respiratory  
 433 clinical samples. J. Clin. Microbiol. 49, 2637-2642.  
 434  
 435 Longbottom, D., Coulter, L.J., 2003. Animal Chlamydioses and zoonotic implications. J. Comp.  
 436 Path. 128, 217-244.  
 437

438 Markey, B., Wan, C., Hanger, J., Phillips, C., Timms, P., 2007. Use of quantitative real-time PCR  
 439 to monitor the shedding and treatment of chlamydiae in the koala (*Phascolarctos cinereus*). Vet.  
 440 Microbiol. 120, 334-342.

441

442 McColl, K.A., Martin, R.W., Gleeson, L.J., Handasyde, K.A., Lee, A.K., 1984. *Chlamydia* infection  
 443 and infertility in the female koala (*Phascolarctos cinereus*). Vet. Rec. 115, 655.

444

445 Polkinghorne, A., Hanger, J., Timms, P., 2013. Recent advances in understanding the biology,  
 446 epidemiology and control of chlamydial infections in koalas. Vet. Microbiol. 65, 214-23.

447

448 Pospischil, A., Borel N., Andersen, A.A., 2010. *Chlamydia*. In: Gyles, C., Prescott, J., Songer, G.  
 449 (Eds.), Pathogenesis of Bacterial Infections in Animals, 4th Edition, Wiley-Blackwell, Hoboken,  
 450 NJ, pp. 575-588.

451

452 Shewen, P.E., 1980. Chlamydial Infection in animals: A Review. Can. Vet. J. 21, 2-11.

453

454 Soldati, G., Lu, Z.H., Vaughan, L., Polkinghorne, A., Zimmermann, D.R., Huder, J.B., Pospischil,  
 455 A., 2004. Detection of mycobacteria and chlamydiae in granulomatous inflammation of reptiles: a  
 456 retrospective study. Vet. Pathol. 41, 388-397.

457

458 Yeruva, L., Spencer, N., Bowlin, A.K., Wang, Y., Rank, R.G., 2013a. Chlamydial infection of the  
 459 gastrointestinal tract: a reservoir for persistent infection. Pathog. Dis. 68, 88-95.

460

461 Yeruva, L., Melnyk, S., Spencer, N., Bowlin, A., Rank, R.G., 2013b. Differential susceptibility to  
 462 azithromycin treatment of chlamydial infection in the gastrointestinal tract and cervix. Antimicrob.  
 463 Agents. Chemother. 57, 6290-6294.

464

## 465    **Figure Legends**

466

467    Figure 1. A. Uterus, koala no. 5. Histopathology of a case positive for *C. pecorum* by pan-  
468    *Chlamydiales* PCR and sequencing (100% homology) in the gastrointestinal tract showing a  
469    chronic-active endometritis. The epithelium and subepithelial layer is infiltrated by macrophages,  
470    lymphocytes and plasma cells. Lumina of uterine glands contain neutrophils. Haematoxylin and  
471    eosin staining. B. Uterus, koala no 5. Immunohistochemistry, positive labelling of single cells  
472    (arrow) in the uterine lumen. AEC/oxidase method, haematoxylin counterstain.

473

474    Figure 2. A. Prostate, koala no. 7. Histopathology of a case positive for *C. pecorum* by ArrayTube  
475    Microarray in the urogenital and gastrointestinal tract showing a chronic-active prostatitis. Lumina  
476    of prostate glands contain numerous neutrophils. The periglandular tissue is focally infiltrated by  
477    macrophages, lymphocytes, plasma cells and neutrophils. Haematoxylin and eosin staining. B.  
478    Prostate, koala no. 5. Immunohistochemistry, positive granular reaction in the cytoplasm of  
479    neutrophils and adjacent epithelium. AEC/oxidase method, haematoxylin counterstain.

480

481    Figure 3. A. Genital tract, koala no. 11. Histopathology of a case positive for uncultured  
482    *Chlamydiales* by pan-*Chlamydiales* PCR and sequencing (94.4 % similarity to JN701140) in the  
483    urogenital tract without pathologic findings in the genital tract. No specific pathological findings  
484    such as inflammatory lesions are present. Haematoxylin and eosin staining. B. Genital tract, koala  
485    no 11. Immunohistochemistry. Positive labelling of epithelial cells. AEC/oxidase method,  
486    haematoxylin counterstain.

487

488    Figure 4. A. Kidney, koala no. 13. Histopathology of a case positive for *Chlamydiaceae*  
489    immunohistochemistry showing a chronic-active pyelonephritis. The urothelium of the renal pelvis  
490    is partially sloughed. The underlying tissue is infiltrated by neutrophils and fewer macrophages and

491 lymphocytes. Haematoxylin and eosin staining B. Kidney, koala no. 13. Immunohistochemistry,  
492 positive labelling of single cells of the epithelium in the renal pelvis. AEC/oxidase method,  
493 haematoxylin counterstain.

494

495 Figure 5. A. Cloaca, koala no. 20. Histopathology of a case positive for uncultured *Chlamydiales* by  
496 pan-*Chlamydiales* PCR and sequencing (100 % similarity to JX317585) in the eye showing a  
497 chronic-active proctitis. The rectal epithelium and subepithelial tissue is diffusely infiltrated by  
498 neutrophils, lymphocytes and fewer macrophages. Haematoxylin and eosin staining. B. Cloaca,  
499 koala no. 20. Immunohistochemistry, positive labelling of single cells in the epithelium.  
500 AEC/oxidase method, haematoxylin counterstain.

501

502 Figure 6. A. Lung, koala no. 22. Histopathology of a case positive for *Chlamydiaceae* by  
503 immunohistochemistry showing no pathologic findings in the lung. The alveolar septae are of  
504 normal architecture, lung capillaries are filled with erythrocytes (congestion). Haematoxylin and  
505 eosin staining. B. Lung, koala no. 22. Immunohistochemistry, positive single cells in the alveolar  
506 walls. AEC/oxidase method, haematoxylin counterstain.

507

508 Supplementary figure

509 Neighbour Joining tree constructed based on the approximately 200 bp region targeted by the

510 *Chlamydiales* real-time PCR using Jukes-*Cantor* model and 100 bootstrap replicates (abbreviated

511 genera: ***Parilichlamydia***, ***Similichlamydia***, ***Amphibiichlamydia***, ***Clavochlamydia***, ***Criblamydia***,

512 ***Syngnamydia***, ***Mesochlamydia***, ***Metachlamydia***, ***Protochlamydia***, ***Parachlamydia***, ***Renichlamydia***,

513 ***Rhabdochlamydia***, ***Fritschea***, ***Simkania***, ***Chlamydia***, ***Waddlia***, ***Piscichlamydia***).

514 Sequences from the 4F and 7C samples were not included because of their short length. Sequencing

515 of the samples 3F, 4G and 4H failed because of their poor quality.

516

517 Full names:

518 *Candidatus* Parilichlamydia carangidicola clone 25YTK11

519 *Candidatus* Similichlamydia latridicola strain 123ST10

520 *Candidatus* Amphibiichlamydia ranarum strain AMCS11/3

521 *Candidatus* Amphibiichlamydia salamandrae strain AMCS11/2

522 *Candidatus* Clavochlamydia salmonicola isolate Br25

523 *Criblamydia sequanensis* CRIB-18

524 *Candidatus* Syngnamydia venezia

525 *Candidatus* Mesochlamydia elodeae strain KV

526 *Candidatus* Metachlamydia lacustris strain CHSL

527 *Candidatus* Protochlamydia amoebophila UWE25

528 *Protochlamydia naegleriophila* strain KNic

529 *Parachlamydia acanthamoebae* UV-7

530 *Candidatus* Renichlamydia lutjani clone ELO

531 *Rhabdochlamydia crassificans* strain CRIB01

532 *Candidatus* Rhabdochlamydia porcellionis

533 *Candidatus* Fritschea eriococci strain Elm

- 534 *Simkania negevensis* Z
- 535 *Waddlia chondrophila* WSU 86-1044
- 536 *Candidatus* Piscichlamydia salmonis clone C093-1
- 537 *Chlamydia trachomatis* D/UW-3/CX
- 538 *Chlamydia psittaci* 6BC
- 539 *Chlamydia pneumoniae* LPCoLN
- 540 *Chlamydia pneumoniae* AR39
- 541 *Chlamydia muridarum* Nigg
- 542 *Chlamydia ibidis* 10-1398/6
- 543 *Chlamydia felis* Fe/C-56
- 544 *Chlamydia caviae* GPICe
- 545 *Chlamydia abortus* strain S26/3
- 546 *Chlamydia pecorum* PV3056/3
- 547 *Chlamydia pecorum* strain Koala type II
- 548 *Chlamydia pecorum* PV3056/3
- 549
- 550
- 551
- 552

Table 1

**Table 1:**  
Details of investigated koalas (n=23) including animal number and identification, sex, origin and number of available organ samples

Animal		sex	Origin	UGT <sup>1</sup>	GIT <sup>2</sup>	Eye	Lymphatic organs <sup>3</sup>	Lung	Liver	Heart	Endo- crine organ <sup>4</sup>	Brain	Skin	Con- nective tissue	Mus- cula- ture
1	B13 003130	F	A	4	3		3	1	1	1	1				
2	B12 023188	F	A	1	5		2		1	1	2		1		
3	B12 030826	F	A	3	6		2	1	2	2	2	2			
4	B11 064511	M	A	2	3		2	1	1	1					
5	B11 027258	F	A	2	4		2	1	1	1	1				
6	B12 047810	M	A	3	5		4	1	1	2	2	2			
7	B12 028638	M	A	6	6		2		1	1					
8	B11 025924	F	A	3	6		4	1	1	1					
9	B11 068025	M	A	3	3		3	1	1			3	2		
10	B11 069090	M	A	2	2		2	1	1	1		4			
11	95/392	F	B	2											
12	95/80	F	B	2	1	1									
13	APO1	M	B	4	4		1	1	1		1				
14	APO2	F	B	2	4		1	1	1	1					
15	APO3	NA	B			1									
16	APO4	NA	B			1									
17	APO5	M	B	4	2		1	1	1	1	1				
18	APO6	M	B	4	3		2	1	1	1					
19	APO7	M	B	4	4		1	1	1	1			1		
20	APO8	F	B	3	5	3	2	1	1	1					
21	APO9	M	B	4	5	2	2	1	1	1					
22	APO10	F	B	3	5	2	2	1	1	1					
23	Koala1	NA	B	1	8		4	1	1		2		2	2	1
<b>Total (n = 23)</b>				<b>62</b>	<b>84</b>	<b>10</b>	<b>42</b>	<b>17</b>	<b>20</b>	<b>18</b>	<b>12</b>	<b>11</b>	<b>6</b>	<b>2</b>	<b>1</b>

NA = not available, F = female, M = male  
A) Endeavour Veterinary Ecology, Toorbul, QLD, Australia  
B) Moggill Koala Hospital, Brisbane, Australia  
1 UGT = urogenital tract (kidney, urinary bladder, uterus, testis, prostate)  
2 GIT = gastrointestinal tract (stomach, small and large intestine, caecum, cloaca)  
3 lymphatic organs: lymph nodes, spleen, thymus  
4 endocrine organs: pancreas, adrenal gland



Table 2

**Table 2:**  
Results of koalas (n = 18) positive for *Chlamydiales* including necropsy findings, previous clinical testing (Clearview test), immunohistochemistry, PCR and sequencing for chlamydiae.

Animal no.	Anamnesis	Diagnosis	Clearview Test	IHC	<i>Chlamydiaceae</i> -PCR	AT	Pan- <i>Chlamydiales</i> PCR	Sequencing
1	kerato-conjunctivitis, metritis	metritis, enteritis	negative	positive <sup>4</sup>	negative	ND	positive <sup>3,4</sup>	Uncultured <i>Chlamydiales</i> (98.1 % sequence similarity with HM444986) <sup>3</sup> , 1F <sup>9</sup> Uncultured <i>Chlamydiales</i> (99.3 % sequence similarity with JN606074) <sup>4</sup> , 1K <sup>9</sup>
3	episodes of seizures and collapse	enteritis, typhlo-colitis	NA	negative	negative	ND	positive <sup>3,4,5,6,8</sup>	Sequencing failed* <sup>3</sup> , 3F <sup>9</sup> Uncultured <i>Chlamydiales</i> (95.4 % sequence similarity with JF660305) <sup>4, 8</sup> , 3H <sup>9</sup> Uncultured <i>Chlamydiales</i> (95.3 % sequence similarity with JN701140) <sup>5,6</sup> , 3D <sup>9</sup>
4	unilateral kerato-conjunctivits, mass in epipubic region	epipubic osteochondroma, enteritis, prostatitis	positive <sup>1,2</sup>	negative	positive <sup>7</sup>	negative	positive <sup>3,4,5,6,7,8</sup>	Sequencing failed* <sup>3,7</sup> , 4G <sup>9</sup> , 4H <sup>9</sup> Uncultured <i>Chlamydiales</i> (100 % sequence similarity with JQ860075) <sup>4</sup> , 4D1 <sup>9</sup> Uncultured <i>Chlamydiales</i> (100 % sequence similarity with HM444977) <sup>5</sup> , 4F <sup>9</sup> Uncultured <i>Chlamydiales</i> (99.3 % sequence similarity with JQ860075) <sup>6,8</sup> , 4B <sup>9</sup>
5	bilateral kerato-conjunctivitis, cystitis, bilateral reproductive tract disease	cystitis, metritis	positive <sup>3</sup>	positive <sup>3</sup>	negative	ND	positive <sup>4</sup>	<i>Chlamydia pecorum</i> (100 % sequence similarity with D85717) <sup>4</sup> , 5F <sup>9</sup>
6	diabetes	septicemia	NA	negative	positive <sup>4</sup>	negative	negative	ND
7	wet bottom	cystitis, prostatitis, typhlocolitis, gastritis, enteritis	NA	positive <sup>3</sup>	positive <sup>3,4</sup>	<i>C. pecorum</i>	positive <sup>3,4</sup>	Uncultured <i>Chlamydiales</i> (89.9 % sequencing similarity with JN701140) <sup>3</sup> , 7I <sup>9</sup> <i>Chlamydia pecorum</i> (94.7 % sequencing similarity with CP004033) <sup>3,4</sup> , 7C <sup>9</sup>
8	poor body condition	cystitis	positive <sup>1,2</sup>	negative	positive <sup>4,5</sup>	negative	negative	ND
10	found dead	plasmacytic enteritis	negative	negative	positive <sup>3</sup>	negative	negative	ND
11	NA	cystitis	NA	positive <sup>3</sup>	negative	ND	positive <sup>3</sup>	Uncultured <i>Chlamydiales</i> (94.4% sequence similarity with JN701140) <sup>3</sup> ,

								K12 <sup>9</sup>
12	NA	cystitis	NA	positive <sup>3</sup>	positive <sup>3</sup>	negative	negative	ND
13	NA	cystitis, prostatitis, nephritis and pyelonephritis	NA	positive <sup>3</sup>	negative	ND	negative	ND
14	NA	glomerulonephritis	NA	negative	negative	ND	positive <sup>3</sup>	Uncultured <i>Chlamydiales</i> (94.4 % sequence similarity with HQ721208) <sup>3</sup> , K06_2 <sup>9</sup>
17	NA	prostatitis, panglomerular sclerosis, interstitial pneumonia	NA	positive <sup>3</sup>	negative	ND	negative	ND
20	NA	interstitial hepatitis, cystitis, glomerulonephritis, endometritis, lymphadenitis, proctitis	NA	positive <sup>4</sup>	positive <sup>6</sup>	negative	positive <sup>2</sup>	Uncultured <i>Chlamydiales</i> (100 % sequence similarity with JX317585) <sup>2</sup> , K110_1 <sup>9</sup> Uncultured <i>Chlamydiales</i> (95.2 % sequence similarity with EF693294) <sup>2</sup> , K110_2 <sup>9</sup>
22	NA	splenitis, lymphadenitis	NA	positive <sup>5,6</sup>	negative	ND	negative	ND

ND = not done / NA = not available

1 urine sediment

2 eye

3 urogenital tract

4 gastrointestinal tract

5 lymphatic organs

6 lung

7 liver

8 heart

9 Designation of sequences as indicated in the Supplementary Figure 1

\* possibly due to autolysis

**Table 3:**  
Results of koalas negative for *Chlamydiales* by all post-mortem investigations (n = 8).

Animal no.	Anamnesis	Diagnosis	Clearview Test
2	bilateral chronic reproductive tract disease, prolapsed cloaca, chronic low-grade cystitis/nephritis	acute toxemia/septicemia	positive <sup>1</sup>
9	found dead	enteritis	NA
15	NA	conjunctivitis	NA
16	NA	conjunctivitis	NA
18	NA	panglomerular sclerosis, urethritis and periurethritis, lymphadenitis	NA
19	NA	pyelitis, prostatitis, cystitis	NA
21	NA	conjunctivitis, prostatitis, cystitis, lymphadenitis	NA
23	NA	npf	NA

NA = not available  
npf = no pathologic findings  
<sup>1</sup> urine sediment

Figure 1A  
[Click here to download high resolution image](#)

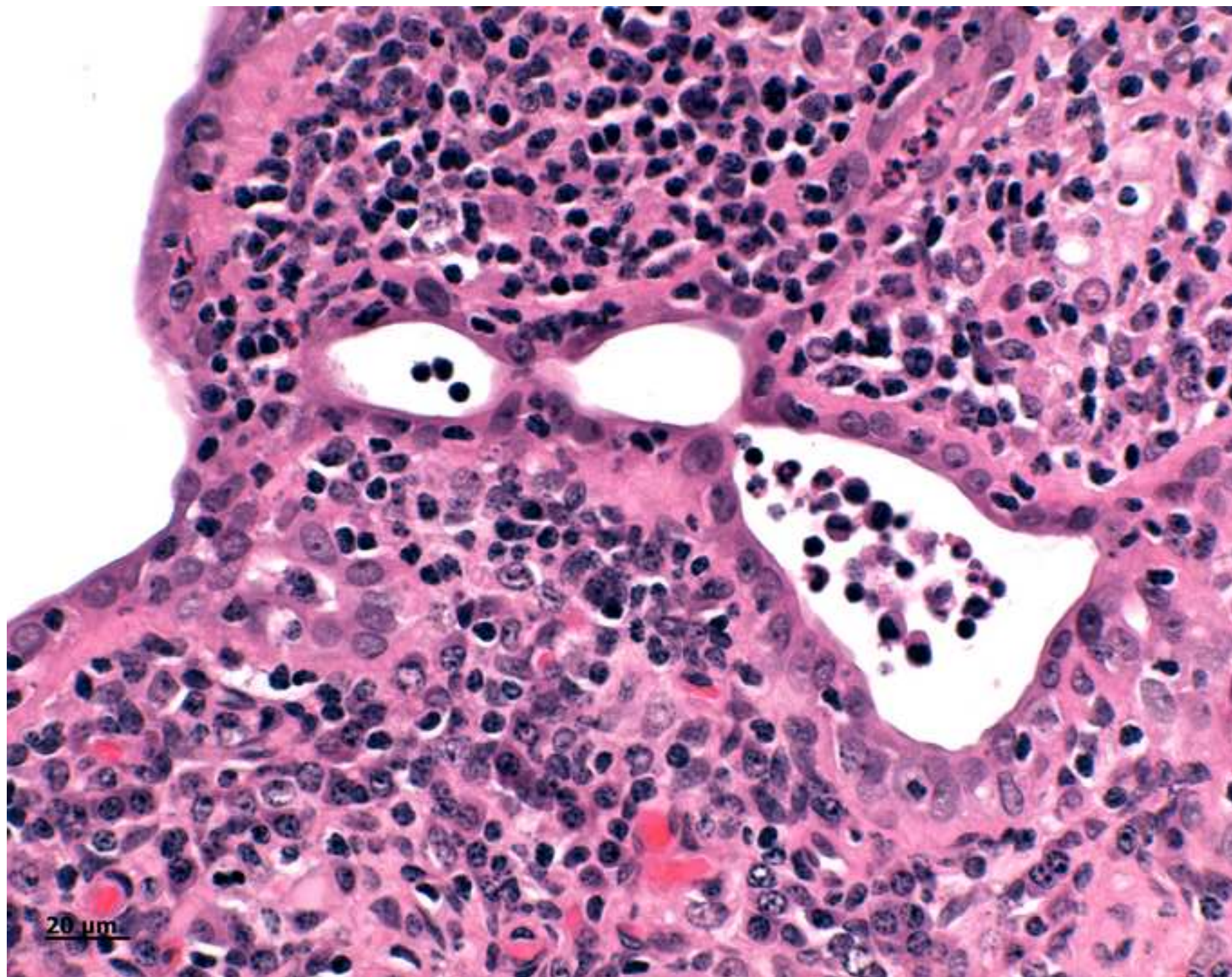

Figure 1B  
[Click here to download high resolution image](#)

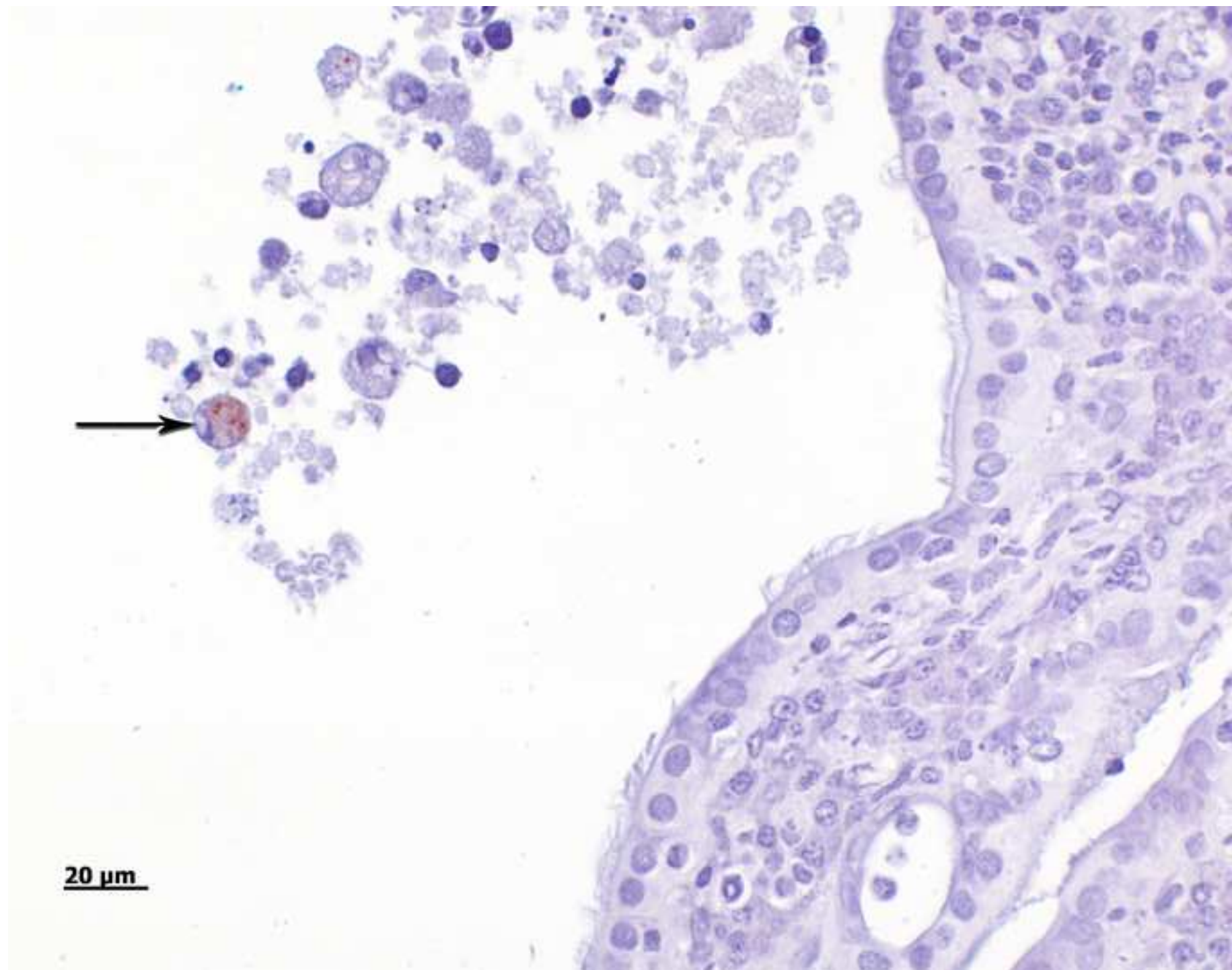

Figure 2A  
[Click here to download high resolution image](#)





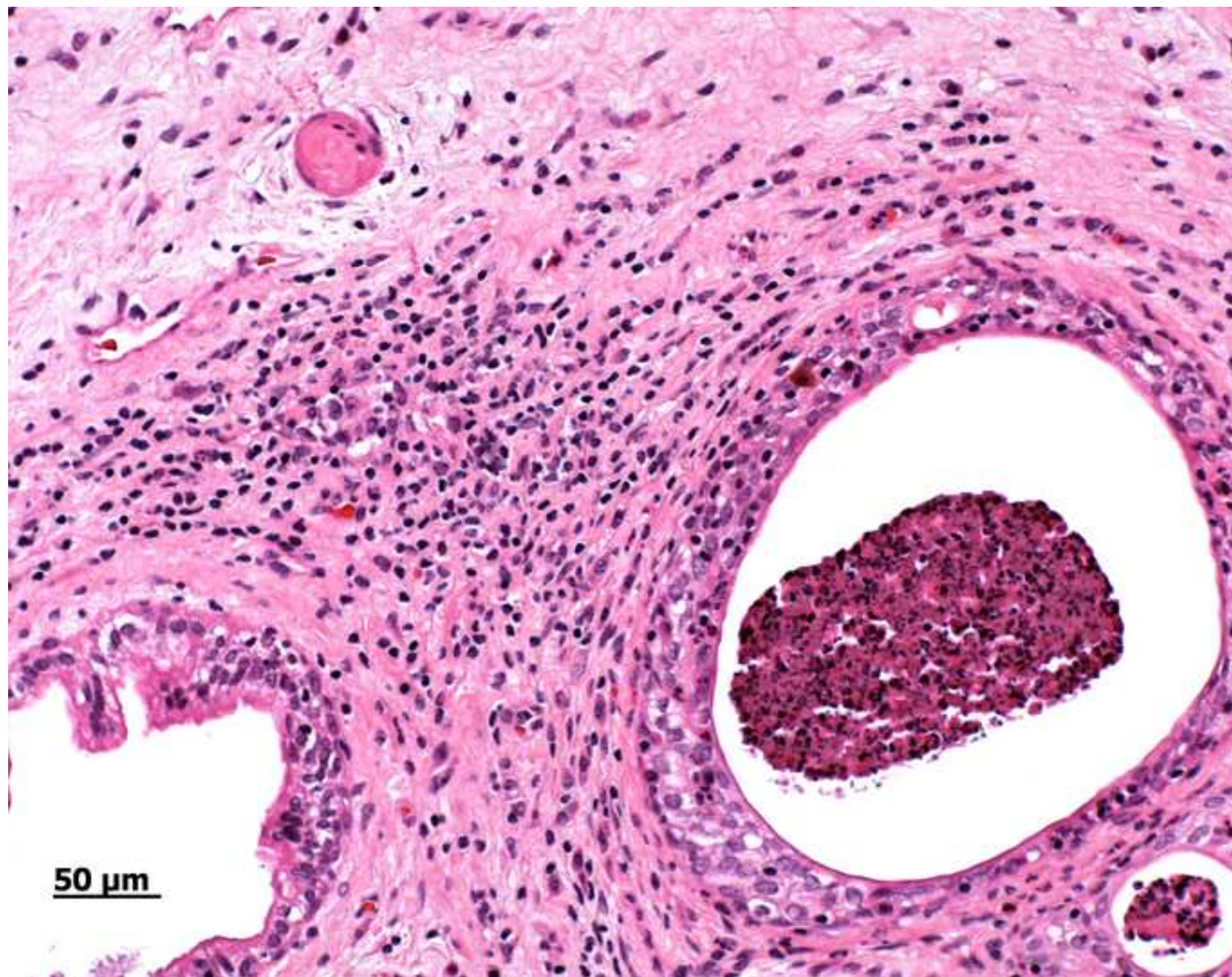

**Figure 2B**  
[Click here to download high resolution image](#)

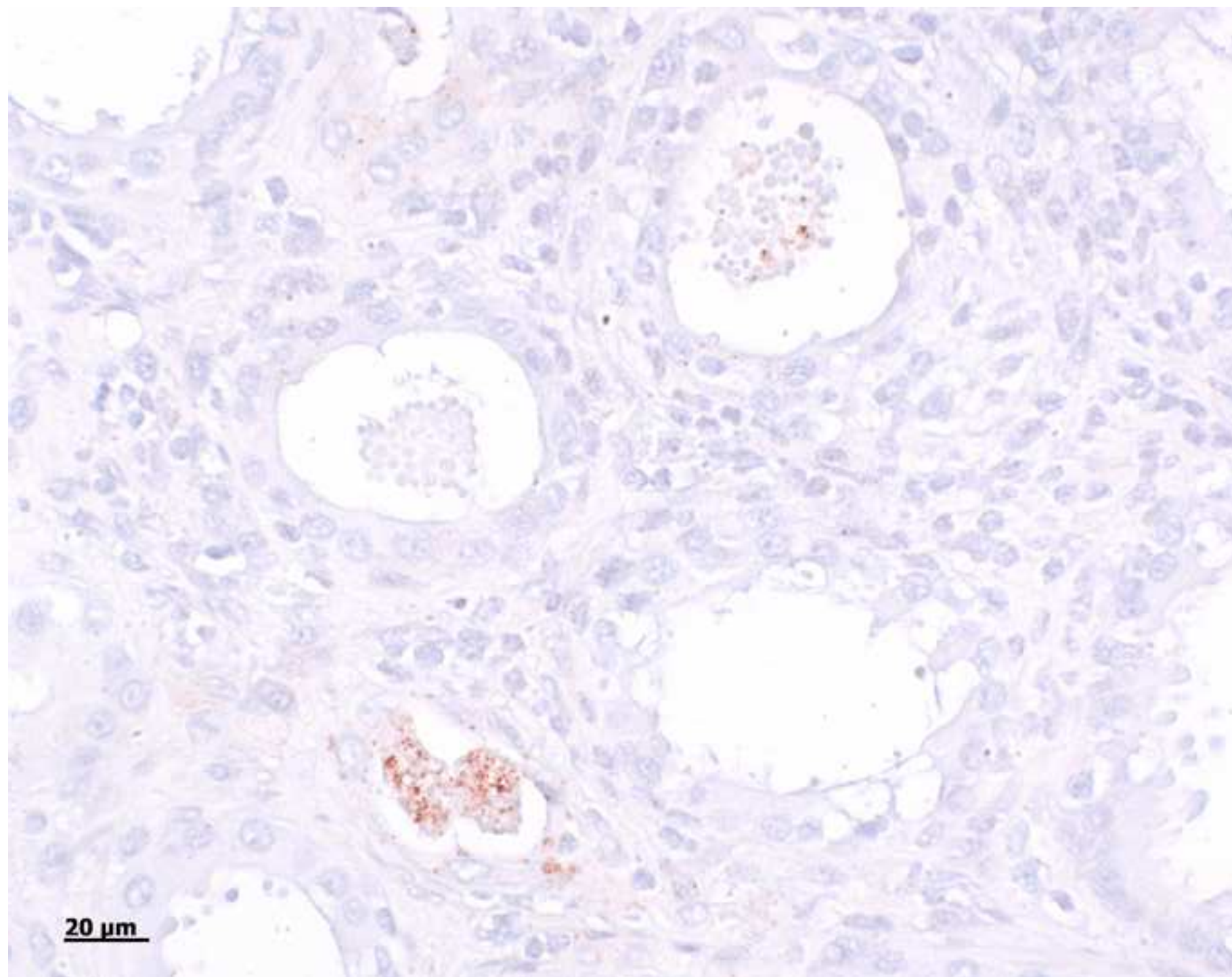

Figure 3A  
[Click here to download high resolution image](#)





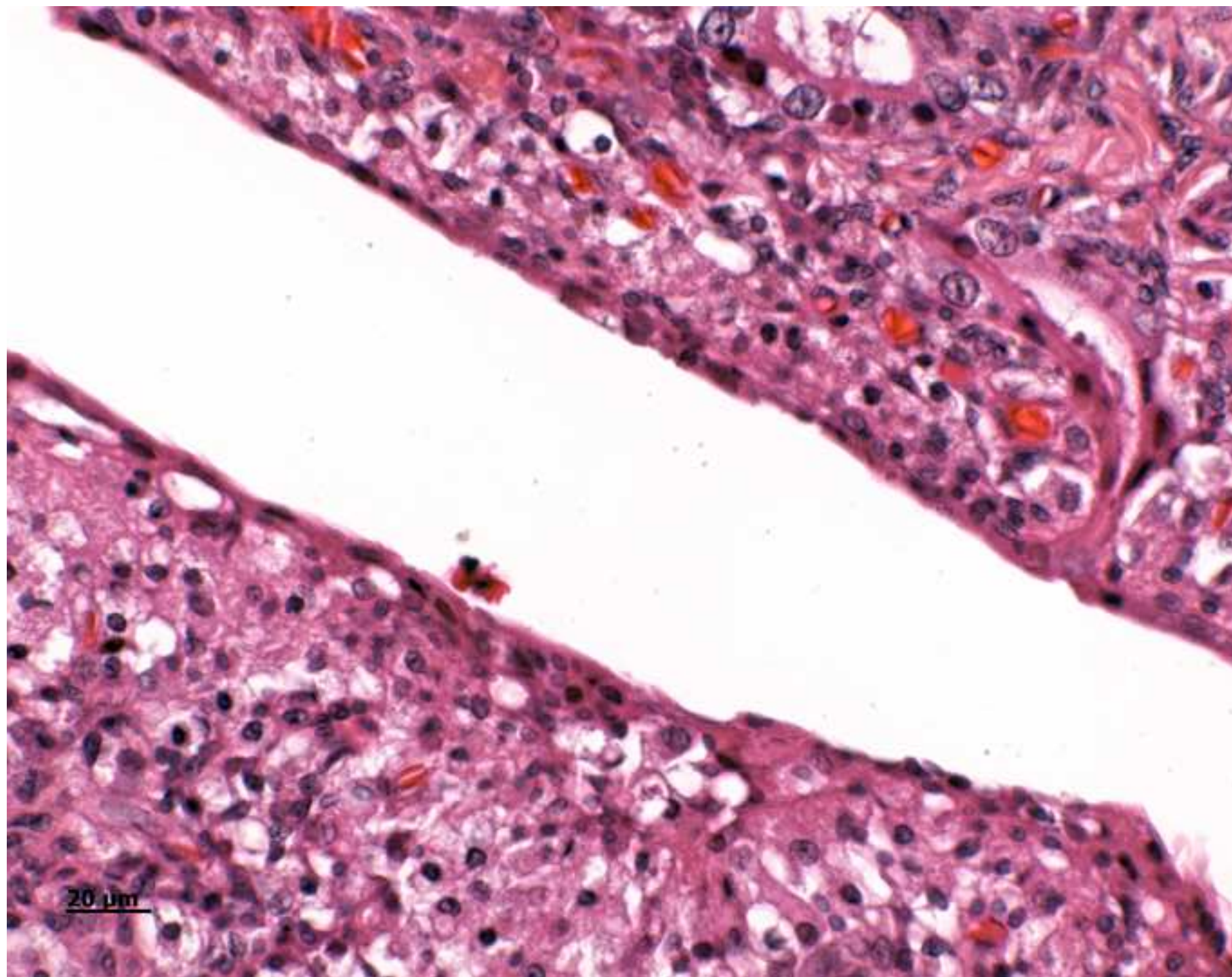

**Figure 3B**  
[Click here to download high resolution image](#)





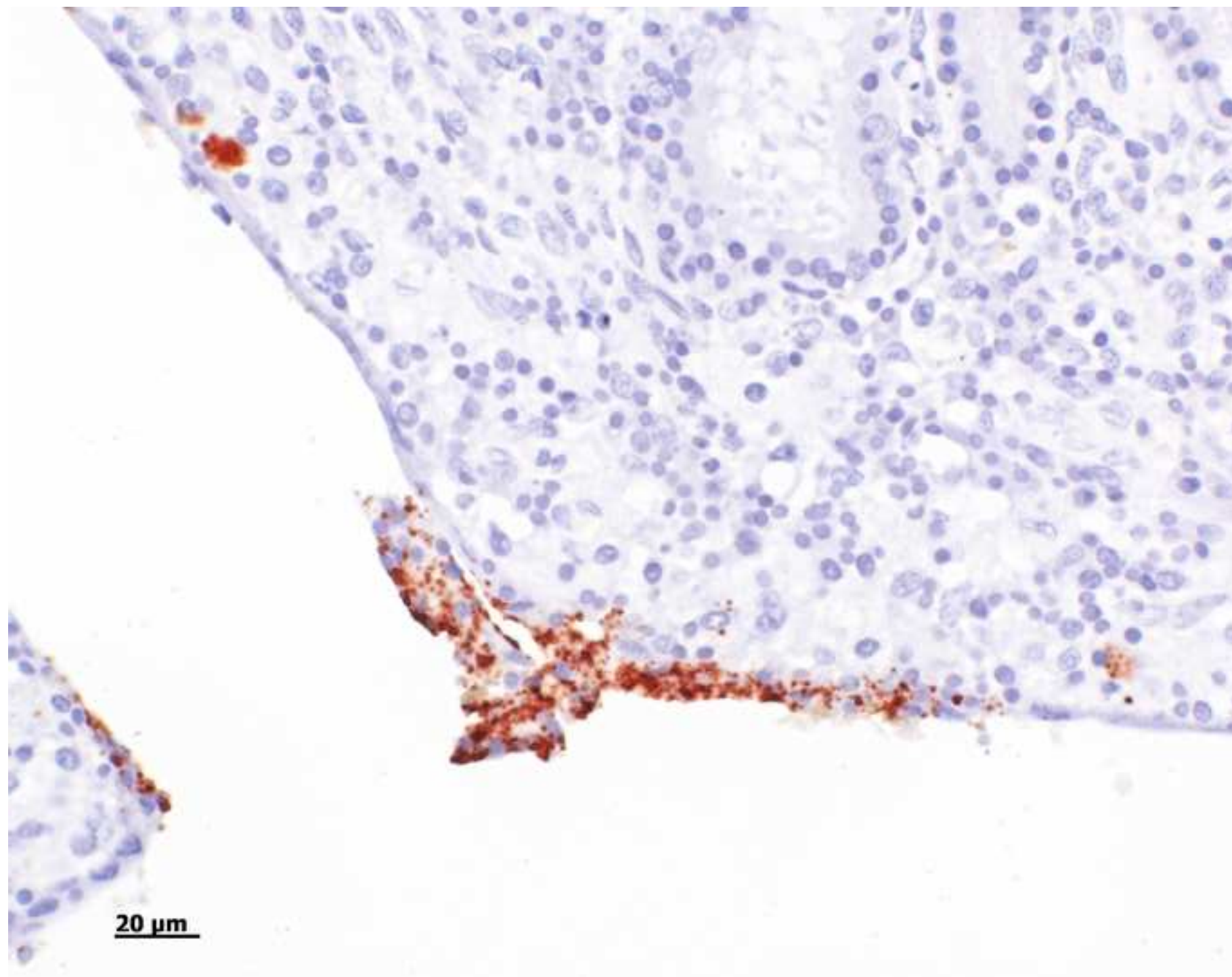

**Figure 4A**  
[Click here to download high resolution image](#)

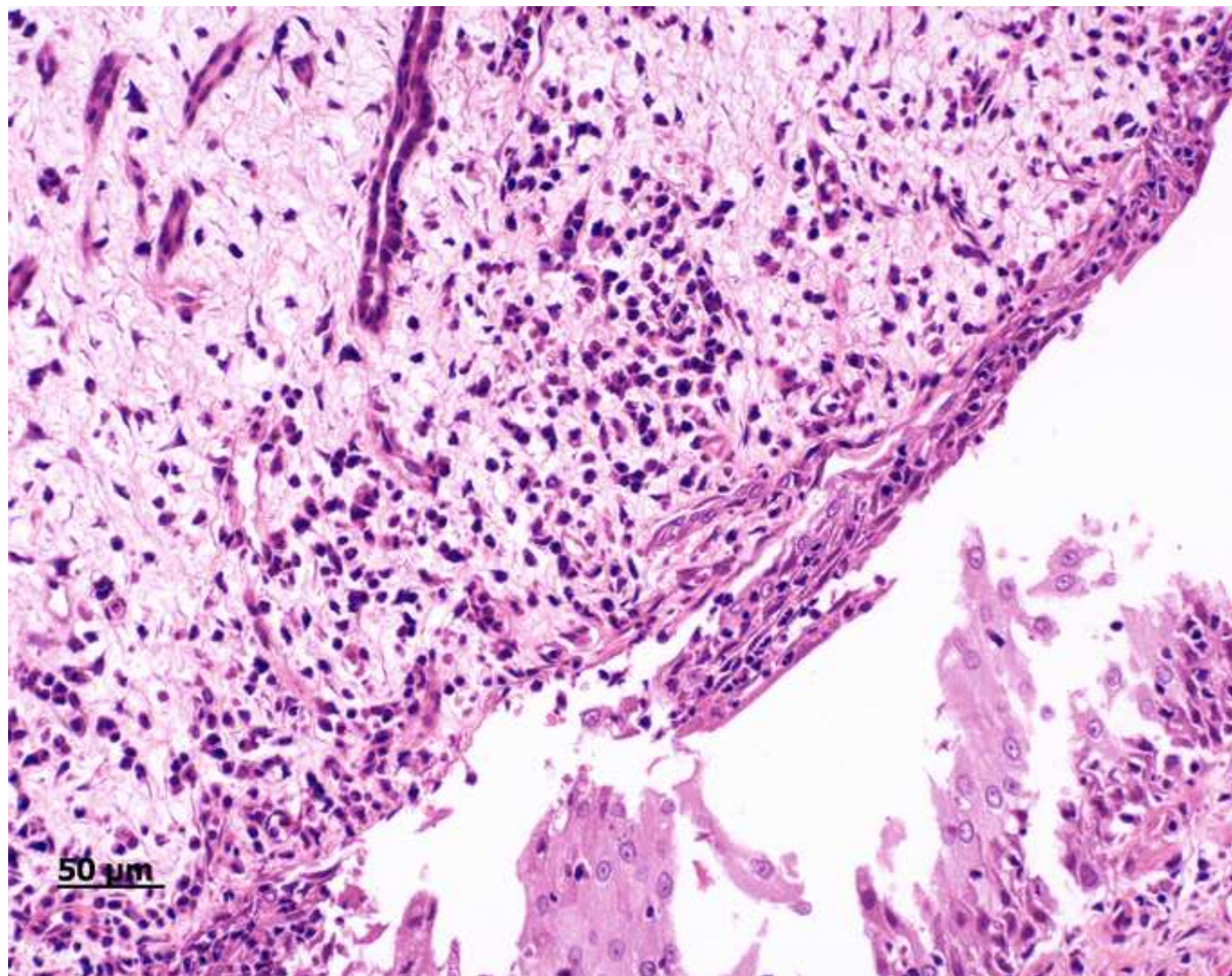

Figure 4B  
[Click here to download high resolution image](#)

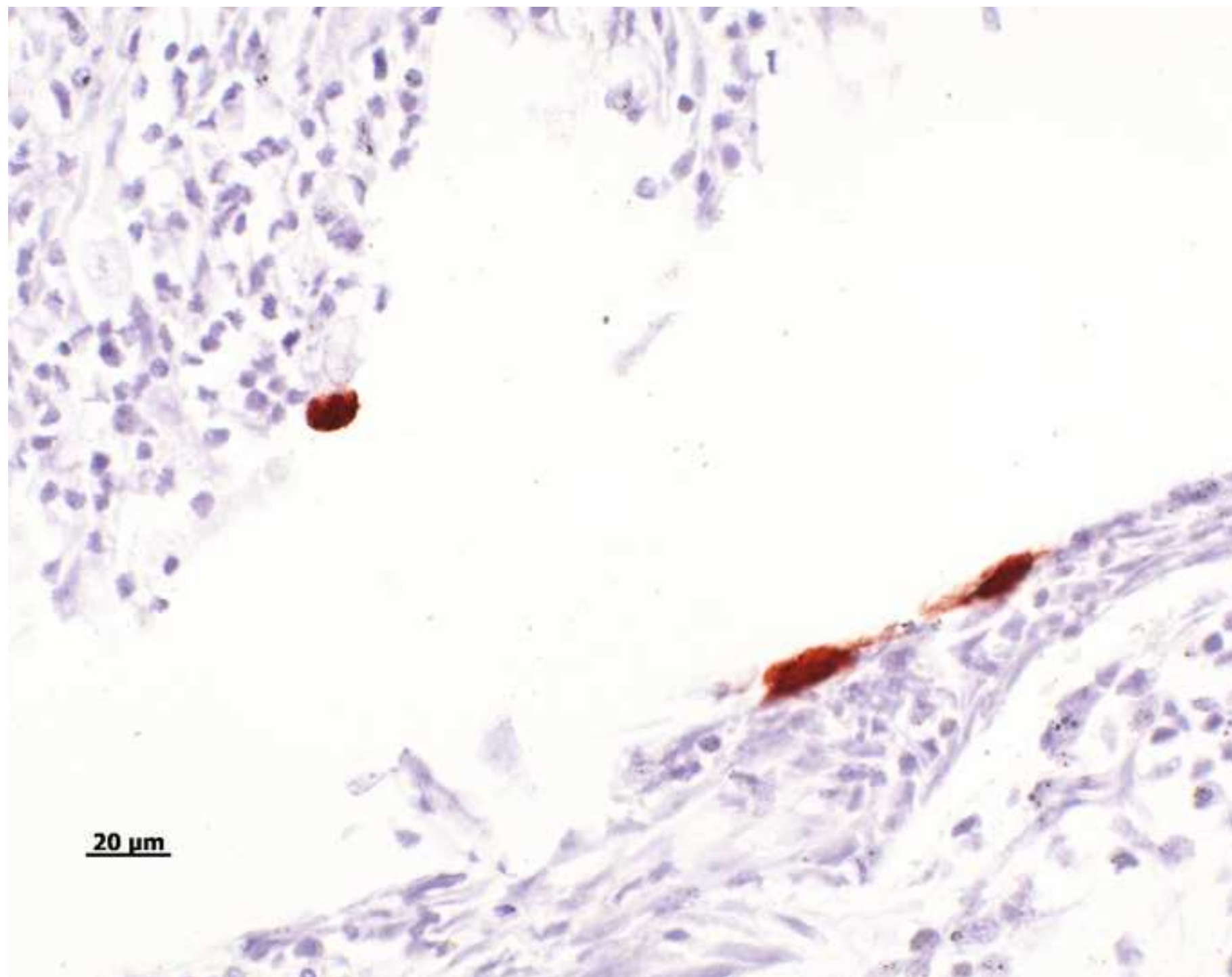

Figure 5A  
[Click here to download high resolution image](#)

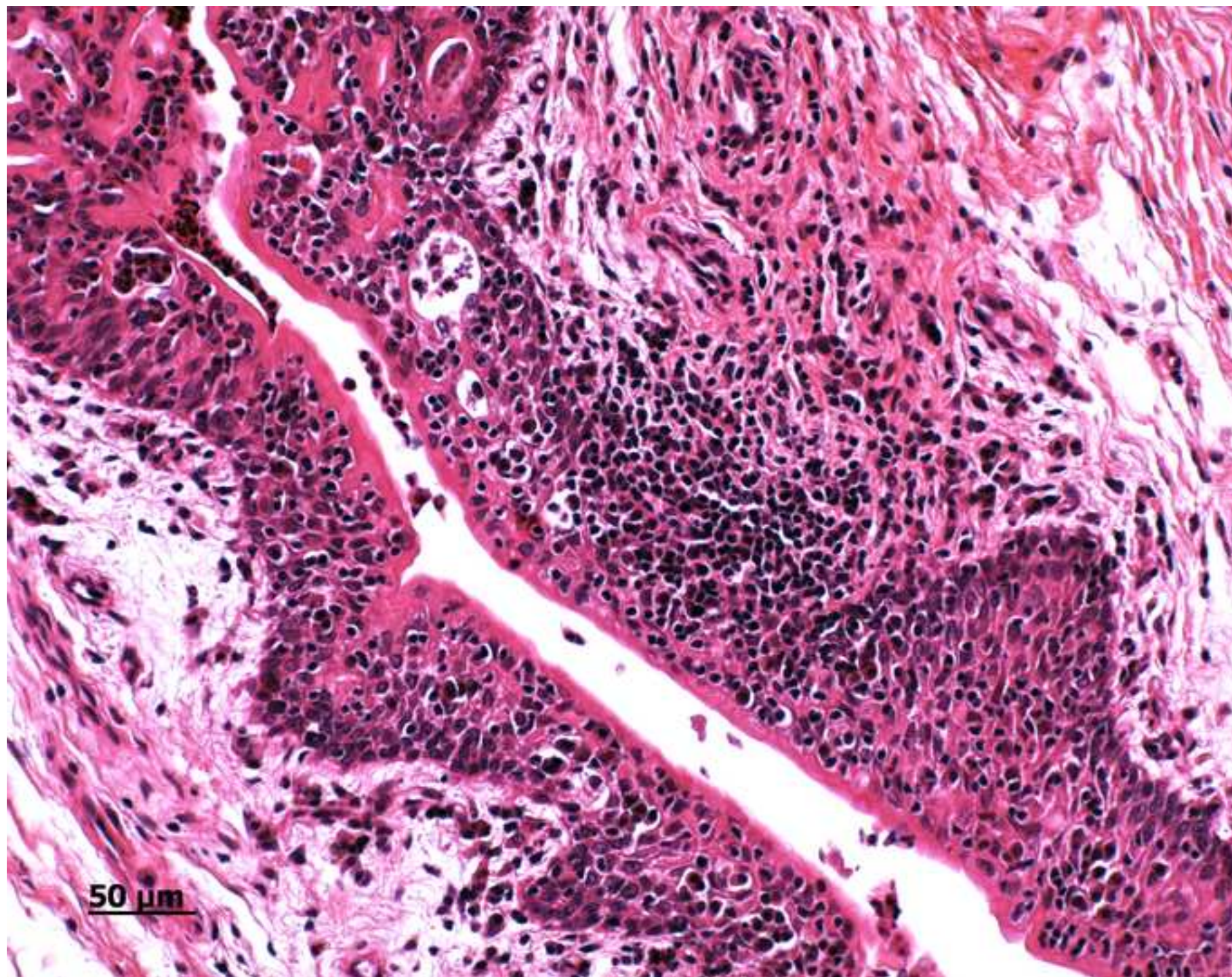

Figure 5B  
[Click here to download high resolution image](#)

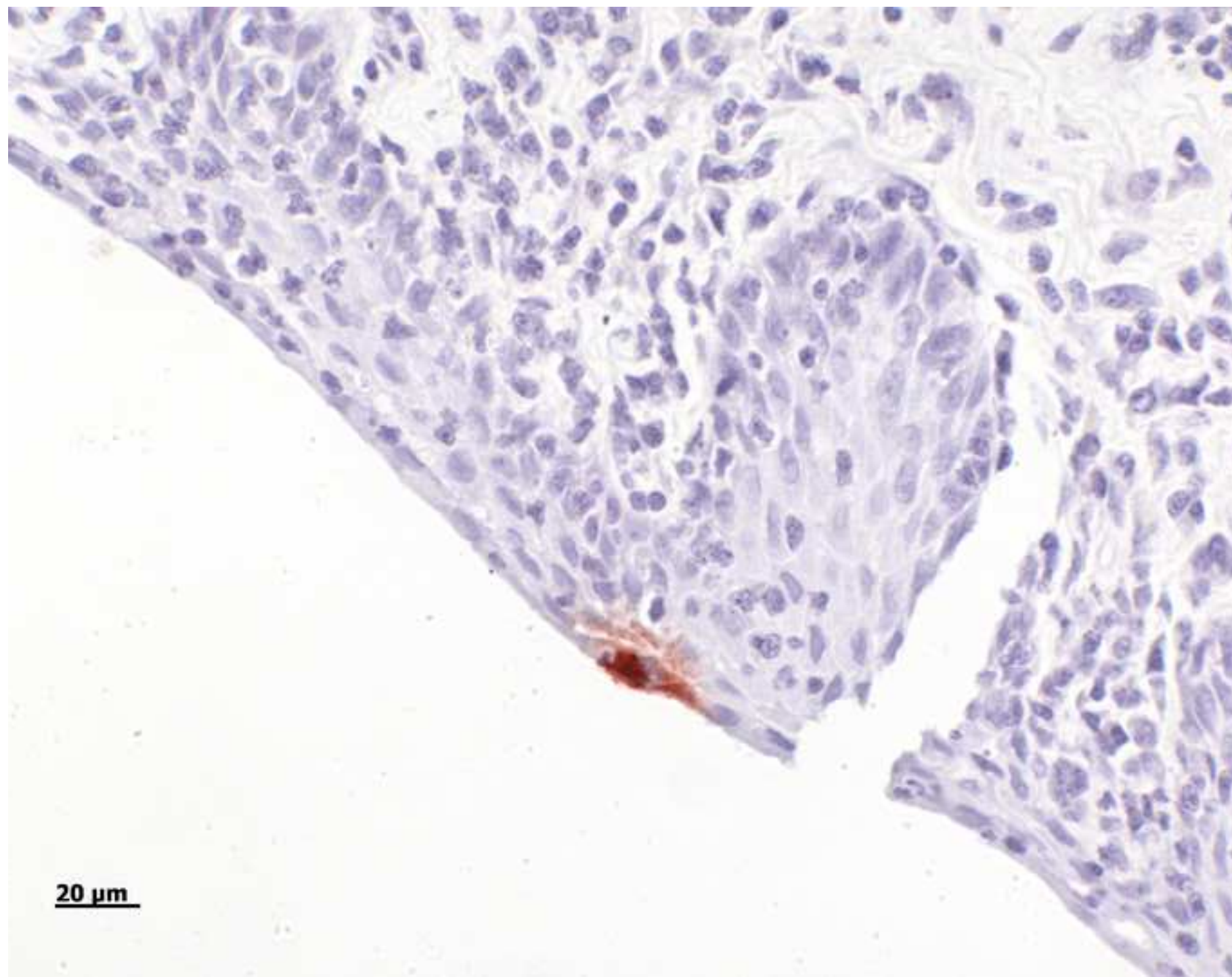

Figure 6A  
[Click here to download high resolution image](#)

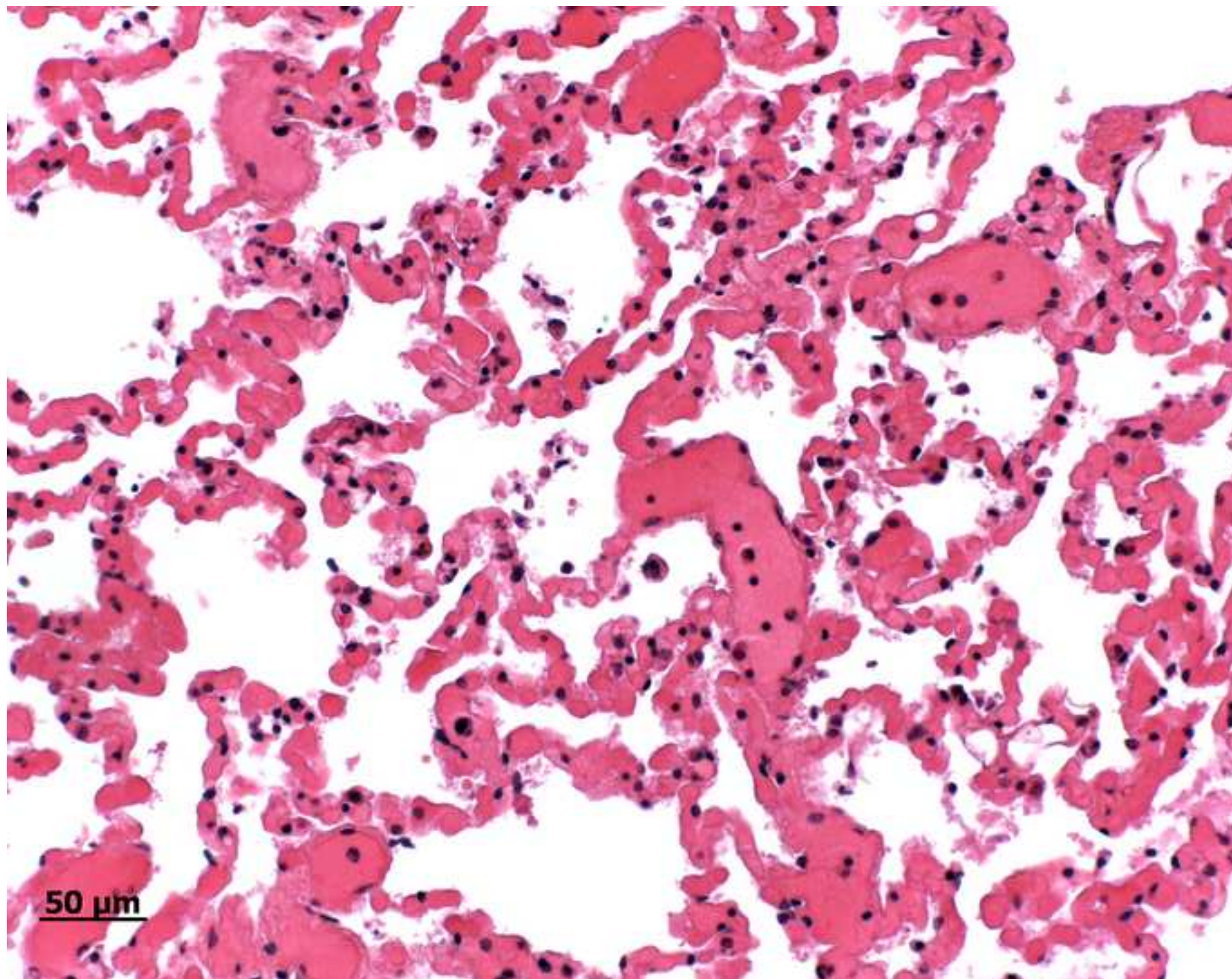

Figure 6B  
[Click here to download high resolution image](#)



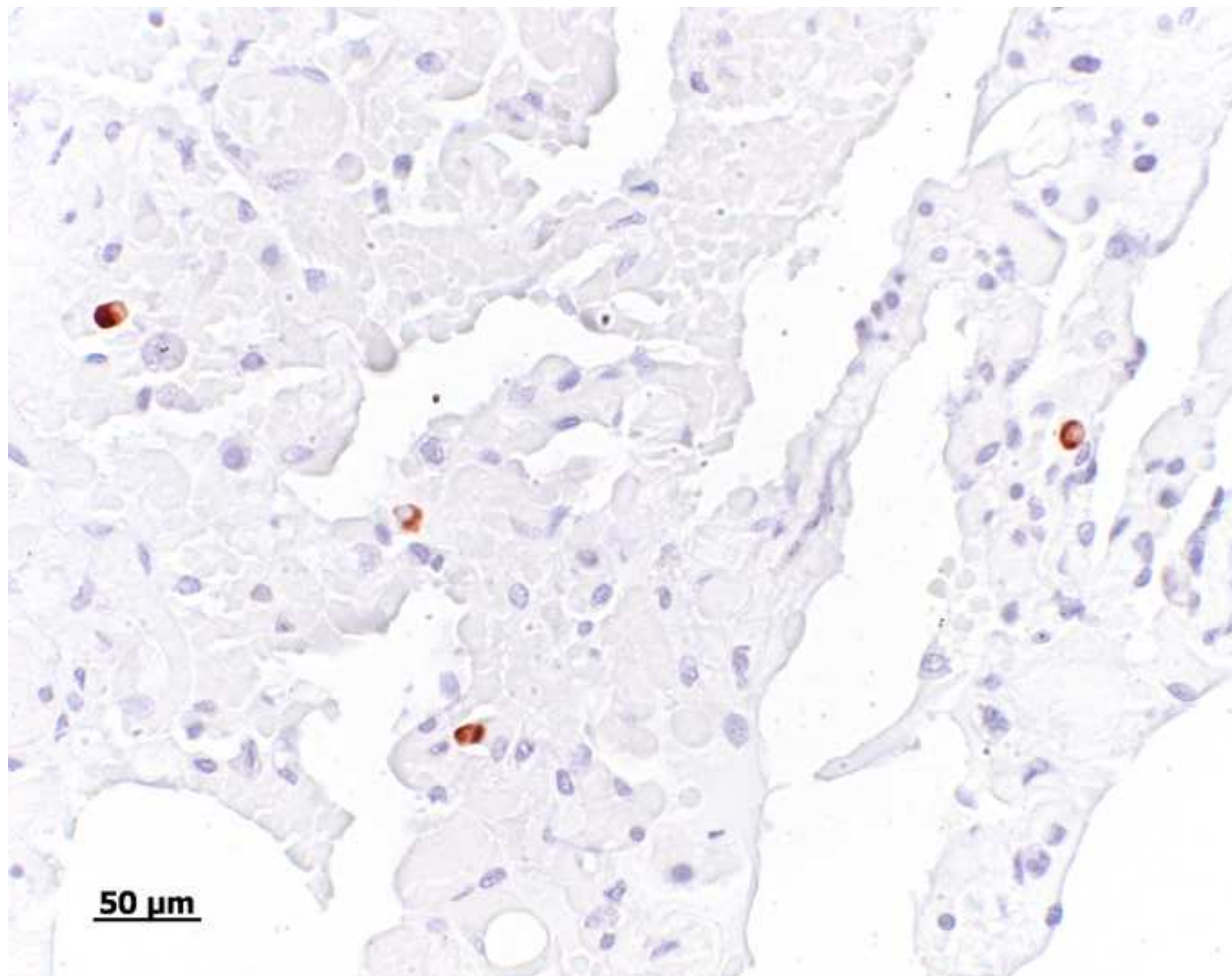

Supplementary Figure  
[Click here to download high resolution image](#)

