



Year: 2017

Long-term outcome following additional rhBMP-7 application in revision surgery of aseptic humeral, femoral, and tibial shaft nonunion

Hackl, Simon ; Hierholzer, Christian ; Friederichs, Jan ; Woltmann, Alexander ; Bühren, Volker ; von Rüden, Christian

Abstract: **BACKGROUND:** Surgical revision concepts for the treatment of aseptic humeral, femoral, and tibial diaphyseal nonunion were evaluated. It was analyzed if the range of time to bone healing was shorter, and if clinical and radiological long-term outcome was better following application of additional recombinant human Bone Morphogenetic Protein-7 (rhBMP-7) compared to no additional rhBMP-7 use. **METHODS.** In a retrospective comparative study between 06/2006 and 05/2013, 112 patients diagnosed with aseptic diaphyseal humerus (22 patients), femur (41 patients), and tibia (49 patients) nonunion were treated using internal fixation and bone graft augmentation. For additional stimulation of bone healing, growth factor rhBMP-7 was locally administered in 62 out of 112 patients. Follow-up studies including clinical and radiological assessment were performed at regular intervals as well as after at least one year following nonunion surgery. **RESULTS:** One hundred and two out of 112 (humerus: 19, femur: 37, tibia: 47) nonunion healed within 12 months after revision surgery without any significant differences between the cohort groups. According to the DASH outcome measure for the humerus ($p = 0.679$), LEFS for the femur ($p = 0.251$) and the tibia ($p = 0.946$) as well as to the SF-12 for all entities, no significant differences between the treatment groups were found. **CONCLUSIONS:** Aseptic diaphyseal nonunion in humerus, femur, and tibia healed irrespectively of additional rhBMP-7 application. Moreover, the results of this study suggest that successful nonunion healing can be linked to precise surgical concepts using radical removal of nonunion tissue, stable fixation and restoration of axis, length and torsion, rather than to the additional use of signaling proteins. **TRIAL REGISTRATION:** This clinical trial was conducted according to ICMJE guidelines as well as to the approval of the National Medical Board (Ethics Committee of the Bavarian State Chamber of Physicians; TRN: 2016-104) and has been retrospectively registered with the German Clinical Trials Register (TRN: DRKS00012652).

DOI: <https://doi.org/10.1186/s12891-017-1704-0>

Posted at the Zurich Open Repository and Archive, University of Zurich

ZORA URL: <https://doi.org/10.5167/uzh-139848>

Journal Article

Published Version



The following work is licensed under a Creative Commons: Attribution 4.0 International (CC BY 4.0) License.

Originally published at:

Hackl, Simon; Hierholzer, Christian; Friederichs, Jan; Woltmann, Alexander; Bühren, Volker; von Rüden, Christian (2017). Long-term outcome following additional rhBMP-7 application in revision surgery of aseptic humeral, femoral, and tibial shaft nonunion. BMC Musculoskeletal Disorders, 18(1):342. DOI: <https://doi.org/10.1186/s12891-017-1704-0>

RESEARCH ARTICLE

Open Access



Long-term outcome following additional rhBMP-7 application in revision surgery of aseptic humeral, femoral, and tibial shaft nonunion

Simon Hackl^{1†}, Christian Hierholzer^{4†}, Jan Friederichs¹, Alexander Woltmann¹, Volker Bühren¹ and Christian von Rueden^{1,2,3*} 

Abstract

Background: Surgical revision concepts for the treatment of aseptic humeral, femoral, and tibial diaphyseal nonunion were evaluated. It was analyzed if the range of time to bone healing was shorter, and if clinical and radiological long-term outcome was better following application of additional recombinant human Bone Morphogenetic Protein-7 (rhBMP-7) compared to no additional rhBMP-7 use.

Methods: In a retrospective comparative study between 06/2006 and 05/2013, 112 patients diagnosed with aseptic diaphyseal humerus (22 patients), femur (41 patients), and tibia (49 patients) nonunion were treated using internal fixation and bone graft augmentation. For additional stimulation of bone healing, growth factor rhBMP-7 was locally administered in 62 out of 112 patients. Follow-up studies including clinical and radiological assessment were performed at regular intervals as well as after at least one year following nonunion surgery.

Results: One hundred and two out of 112 (humerus: 19, femur: 37, tibia: 47) nonunion healed within 12 months after revision surgery without any significant differences between the cohort groups. According to the DASH outcome measure for the humerus ($p = 0.679$), LEFS for the femur ($p = 0.251$) and the tibia ($p = 0.946$) as well as to the SF-12 for all entities, no significant differences between the treatment groups were found.

Conclusions: Aseptic diaphyseal nonunion in humerus, femur, and tibia healed irrespectively of additional rhBMP-7 application. Moreover, the results of this study suggest that successful nonunion healing can be linked to precise surgical concepts using radical removal of nonunion tissue, stable fixation and restoration of axis, length and torsion, rather than to the additional use of signaling proteins.

Trial registration: This clinical trial was conducted according to ICMJE guidelines as well as to the approval of the National Medical Board (Ethics Committee of the Bavarian State Chamber of Physicians; TRN: 2016-104) and has been retrospectively registered with the German Clinical Trials Register (TRN: DRKS00012652).

Keywords: Nonunion, Humerus, Femur, Tibia, Recombinant human bone morphogenetic protein-7 (rhBMP-7), Bone graft, Follow-up, DASH, LEFS, SF-12

* Correspondence: christian.vonrueden@bgu-murnau.de

†Equal contributors

¹Department of Trauma Surgery, BG Trauma Center Murnau, Professor Küntscher Str. 8, 82418 Murnau, Germany

²Institute of Biomechanics, Paracelsus Medical University, Salzburg, Austria

Full list of author information is available at the end of the article



© The Author(s). 2017 **Open Access** This article is distributed under the terms of the Creative Commons Attribution 4.0 International License (<http://creativecommons.org/licenses/by/4.0/>), which permits unrestricted use, distribution, and reproduction in any medium, provided you give appropriate credit to the original author(s) and the source, provide a link to the Creative Commons license, and indicate if changes were made. The Creative Commons Public Domain Dedication waiver (<http://creativecommons.org/publicdomain/zero/1.0/>) applies to the data made available in this article, unless otherwise stated.

Background

Malunion or nonunion after fractures in long bones occurs in about 5–10% of patients [1]. The rate of nonunion ranges from 5% in the radius, 7% in the ulna, 9% in the humerus, 12.5% in the femur, up to 45% in the tibia [2–4]. The relatively high incidence of nonunion in the tibia is related to the thin soft tissue envelope and the resulting insufficient blood supply. Open fractures of the tibia are often associated with complex soft tissue lesions [5]. Another key factor that delays bone healing may be the absence of loading. Loading accelerates bone healing by increasing synthesis, composition, organization, and mechanical properties of bone matrix. Absence of loading may adversely affect differentiation of mesenchymal cells, periosteum formation, and osseous vascularization [6]. Development of nonunion depends not only on the fracture pattern itself. Metabolic and endocrine irregularities are also responsible for delaying osseous healing [7] as well as iron deficiency anemia [8], a variety of medication including non-steroidal anti-inflammatory drugs, and chemotherapeutic medication. Smoking and nicotine abuse directly correlate with delayed bone healing and also increased failure rates after operative nonunion revision using autologous bone grafting [9]. In addition, increased patients' age adversely affects physiological osseous healing [10].

It is not possible to influence injury-related risk factors for the development of aseptic shaft nonunion such as open fractures or severe soft tissue injuries [11]. On the other hand, treatment-related factors can be addressed. Several factors originating from poor surgical technique such as fracture gap, axis deviation, or the application of small diameter nails and interlocking bolts result in instability of the initial osteosynthesis [12].

A successful tool for filling traumatic, segmental bone defects is the interposition of autologous bone graft [13]. In addition, it is well established that autologous bone graft is beneficial for promoting bone healing specifically in nonunion [14]. Various graft forms can be harvested and utilized including non-vascularized or vascularized grafts with or without mechanical, structural support [15]. Although the stimulating effect on bone healing is undisputed, adverse side effects such as donor site morbidity specifically at the iliac crest, risk of infection, and impaired graft incorporation remain problematic [16].

Indications and effects of administration of additional growth factors such as recombinant human Bone Morphogenetic Proteins (rhBMPs) in nonunion treatment have not been clarified [17–19]. Currently, there is only few comparative data on the use of rhBMPs for nonunion in long bones.

To our knowledge, this comparative study represents the only clinical trial reporting aseptic diaphyseal nonunion in three different long bones treated at a single institution using stable internal fixation, and autologous

bone grafting, with and without use of additional rhBMP-7. It was determined if the osseous healing in humeral, femoral, and tibial shaft occurred more frequently, if the range of time to bone healing decreased, and if the long-term outcome was better with or without application of additional rhBMP-7.

Methods

Between 06/2006 and 05/2013, a retrospective cohort study was performed in a single level I trauma center. One-hundred and twelve patients who were treated with long bone fracture (22 x humerus, 41 x femur, and 49 x tibia) and developed aseptic diaphyseal nonunion were included (Table 1). Clinical signs of nonunion included persistent pain, loss of function, osseous deformity, or hardware loosening. Radiological nonunion formation was determined as a lack of radiographic bridging in at least three out of four cortices assessed on anteroposterior and lateral conventional radiologic views. In cases of doubt, a computed-tomography scan was performed to detect radiological nonunion. Nonunion was defined clinically and radiologically as absence of healing at least six months after the initial operative fracture stabilization or evident failure of treatment prior to that [20]. Patients with congenital forms of nonunion or skeletal immaturity as well as patients with previous or consecutive positive bacterial cultures were excluded from the study to restrict the study group to aseptic nonunion. Fractures were classified according to the AO/OTA classification. A total of 62 patients obtained biological augmentation using autologous bone grafting with additional application of one unit of recombinant human Bone Morphogenetic Protein rhBMP-7 (Eptotermine- α , OP-1[®]; Stryker Biotech, Kalamazoo, MI, USA) according to manufacturer's instructions (3.3 mg of lyophilized rhBMP-7 combined with 6.7 mg of bovine collagen type I) in each case. Surgical nonunion revision was performed under the supervision of three senior surgeons using similar concepts for nonunion treatment, which emphasized stable fixation, perfused bone ends, and autologous bone grafting with or without application of additional rhBMP-7. The decision to use additional rhBMP-7 was solely based on the intraoperative discretion of the treating surgeon. RhBMP-7 was available in all cases and the use was not dependent on the belief of the treating surgeon. Also other variables taken from surgery such as patient, fracture, and wound-related criteria did not influence the decision to use rhBMP-7.

Surgical procedure

Humerus

In order to avoid shearing, torsional and distracting forces after revision surgery, locking compression plate (LCP) fixation in combination with complete opening and

Table 1 Patients' data overview

	Humerus		Femur		Tibia	
	with rhBMP-7	without rhBMP-7	with rhBMP-7	without rhBMP-7	with rhBMP-7	without rhBMP-7
Group size	13	9	28	13	21	28
Gender: Male / female	7 / 6	6 / 3	17 / 11	11 / 2	14 / 7	20 / 8
Age [years]	49.0 ± 4.7	51.0 ± 4.2	55.2 ± 2.6	42.4 ± 3.8	51.6 ± 2.7	42.3 ± 2.6
Closed / open fracture	11 / 2	7 / 2	24 / 4	10 / 3	14 / 7	18 / 10
Nicotine abuse	6	2	4	1	10	6
Diabetes mellitus	2	0	2	1	4	0
Steroid therapy	0	0	1	0	0	0
Charlson comorbidity index [33]	0.23 ± 0.12	0.33 ± 0.17	0.41 ± 0.15	0.31 ± 0.17	0.38 ± 0.16	0.14 ± 0.08
Period of time between index operation and revision surgery [months]	14.8 ± 3.8		11.7 ± 1.1		10.3 ± 2.6	

Results are presented as mean ± standard error of the mean (SEM) or median

resection of the nonunion tissue and autologous cancellous bone grafting was used in our standard treatment protocol of atrophic humeral shaft nonunion (Fig. 1a–f) [21, 22].

Femur

The gold standard for treatment of femoral shaft fractures is antegrade intramedullary nailing (Fig. 4a–c) [23]. In our treatment protocol, sequential reaming was performed following removal of the primary, intramedullary nail with the aim of inserting an exchange nail with an increased diameter of 2 mm compared to the initial nail diameter. It was ensured that each exchange nail demonstrated cortical contact and a snug fit, and that any fracture gap or dehiscence was avoided. For exchange nailing, femoral nails were utilized which offered optional interfragmentary compression. Following insertion of distal

interlocking screws, torsion of the femur was considered to be correct if the projection of the femoral head was anterior to the axis of the femoral shaft with two thirds of its circumference [24].

Tibia

Antegrade intramedullary nailing was considered the treatment of choice in tibial shaft fractures [25]. In accordance to the treatment concept for aseptic femoral shaft nonunion, revision surgery of aseptic tibial shaft nonunion included reamed intramedullary exchange nailing (Fig. 6a–c) [26, 27].

Autologous cancellous bone grafting

Autologous bone graft and stable plate fixation was utilized for treatment of traumatic, segmental bone defects [28]. Surgical nonunion therapy includes radical resection

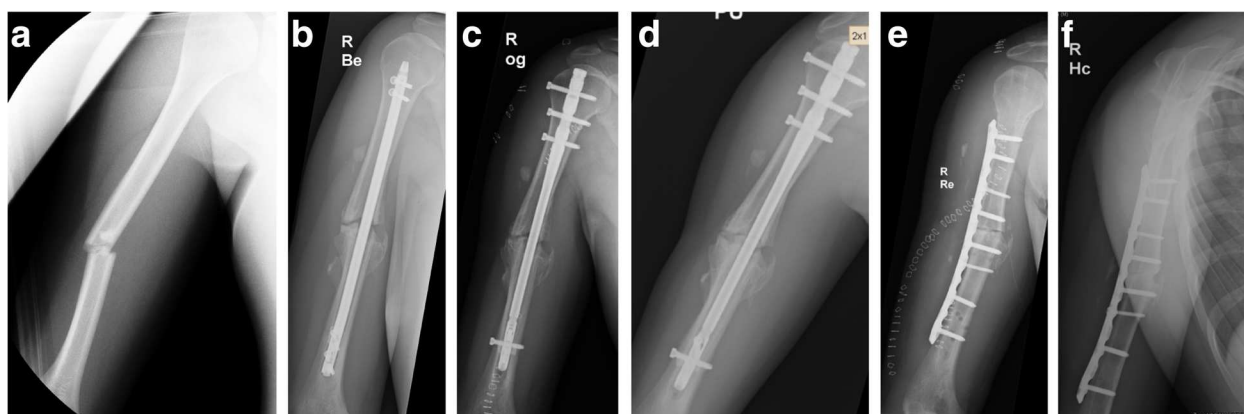

Fig. 1 **a** 36-year-old patient suffering a diaphyseal humerus fracture. **b** Nonunion 9 months after index operation including closed reduction and internal fixation using a retrograde intramedullary nail. **c** Patient rejected open reduction procedure and therefore, closed exchange nailing using a reamed antegrade intramedullary nail with a larger diameter was performed. **d** Persistent nonunion 11 months after primary revision surgery. **e** Secondary revision including resection of the nonunion site, shortening of the humeral shaft, application of reaming graft, and rigid LCP fixation. **f** Complete nonunion healing 6 months after secondary operative revision

of atrophic and fibrotic tissue. For operative stabilization of the nonunion site, it is necessary to apply bridging fixation and to achieve high cortex to cortex stability. These are the prerequisites to promote angiogenesis, migration of osteogenic cells, and integration of autologous bone graft.

Osteogenesis of the bone graft is progressing independently from host-driven osteogenesis. Bone graft cells are competent to promote new bone formation. Thus, autologous bone graft is successfully used to promote bone healing, to fill bone defects, and to restore bone length and alignment.

Follow-up

After discharge, patients were followed up clinically and radiologically at regular office visits, six weeks, three months, six months following nonunion revision, and at the most recent visit in the outpatient department of our hospital at least one year after revision surgery. Each patient was assessed using the following parameters: Ability for weight bearing without pain for the lower limb nonunion, stability at the nonunion site, formation of callus at all four cortices, and elimination of fracture lines [29]. The influence of the treatment outcome on patients subjective and objective health status was assessed using the DASH outcome measure (Disabilities of the Arm, Shoulder and Hand) [30], the Lower Extremity Functional Score (LEFS) [31], and the SF-12 score [32]. The DASH describes the functionality of the upper extremity (maximum score of 100 indicates a greater disability) and the LEFS the functionality of the lower extremity (maximum score of 80 equates to the best functional outcome) [30, 31]. The SF-12 assesses patients' physical and mental state and includes the physical component summary (PCS) and the mental component summary (MCS) (maximum score of 100 equates to the best outcome) [32]. Comorbidities were assessed using the Charlson comorbidity index [33].

Statistical analysis

Statistical analysis was performed using IBM SPSS® Statistics for Windows 19.0 (IBM Corp., Armonk, New York, USA). Results of this study are presented as mean values \pm standard error of the mean (SEM) or median. Significance was statistically calculated based on the Mann Whitney Test. A result was considered to be statistically significant with p -value < 0.05 .

Results

The cohort groups consisted of 76 male and 38 female patients with the age of 48.8 ± 2.1 years (range 18–78 years).

Humerus

Twenty-two patients with a median age of 49.8 ± 3.2 years (range 21–78 years) developed a humeral shaft nonunion (Fig. 1a–f). The median diameter of the extracted humeral nails was 8 mm (range 7–9 mm). Thirteen out of 22 patients were treated using rigid LC plating with autologous cancellous bone grafting, and additional application of rhBMP-7. The remaining 9 patients received LC plating combined with autologous cancellous bone grafting alone. Hereby, the cohort groups consisted of 13 patients (7 male and 6 female) with a median age of 49.0 ± 4.7 years (range 21–78 years) in the group with rhBMP-7, and 9 patients (6 male and 3 female) with a median age of 51.0 ± 4.2 (range 35–73 years) years in the group without rhBMP-7. Two fractures of both cohort groups were classified as open fractures. The median range of time between initial fracture stabilization and surgical revision was 14.8 ± 3.8 months (range 6–29 months). The following comorbidities were found in the study groups: Nicotine abuse was found in 6 patients (46%) with rhBMP-7, and in 2 patients (22%) without rhBMP-7. Two patients (15%) with rhBMP-7 were treated with Diabetes mellitus, but no patient without rhBMP-7. Steroid therapy was performed in none of these patients. The Charlson comorbidity index [33] was 0.23 ± 0.12 points in the group with rhBMP-7 and 0.33 ± 0.17 points in the group without rhBMP-7 ($p = 0.62$). Nineteen out of 22 nonunion healed within 12 months after revision surgery. In two patients of the group with use of additional rhBMP-7, no bone healing was found, whereas in all patients without rhBMP-7 complete nonunion healing was achieved. In one patient of the cohort group treated with LC plating, and autologous cancellous bone grafting but without additional rhBMP-7, a re-fracture occurred after a fall. The range of time between revision surgery and complete nonunion healing was 12.6 ± 2.7 months (range 3–19 months) in all patients, 11.5 ± 2.7 months (range 3–19 months) in the group with additional rhBMP-7 application, and 13.5 ± 1.4 months (range 6–17 months) in the group without use of additional rhBMP-7 ($p = 0.798$) (Table 2; Fig. 2).

According to the DASH outcome measure, no significant differences between the cohort groups were found (with rhBMP-7: 43.2 ± 10.2 points; without rhBMP-7: 50.9 ± 12.4 points, $p = 0.679$) (Fig. 3). According to the PCS of SF-12 score, no significant difference was observed between those groups (with rhBMP-7: 33.2 ± 3.5 points; without rhBMP-7: 32.0 ± 6.6 ; $p = 0.873$). Similar results were detected for the MCS of the SF-12 score (51.1 ± 5.0 points in the cohort group with rhBMP-7, 44.0 ± 4.4 points in the group without rhBMP-7; $p = 0.34$) (Table 2).

Table 2 Functional and radiological results: Overview

	Humerus		Femur		Tibia	
	with rhBMP-7	without rhBMP-7	with rhBMP-7	without rhBMP-7	with rhBMP-7	without rhBMP-7
Radiological bone healing within 12 months after revision [n]	11 / 13	8 / 9	25 / 28	12 / 13	19 / 21	28 / 28
Range of time to bone healing [months]	11.5 ± 2.7	13.5 ± 1.4	16.9 ± 2.2	17.2 ± 1.9	12.0 ± 0.6	13.1 ± 1.4
DASH [points] [30]	43.2 ± 10.2	50.9 ± 12.4	-	-	-	-
LEFS [points] [31]			45.9 ± 5.7	30.8 ± 6.2	50.3 ± 5.0	49.9 ± 3.9
PCS of SF-12 score [points] [32]	33.2 ± 3.5	32.0 ± 6.6	39.7 ± 3.0	33.9 ± 1.7	35.8 ± 3.4	39.0 ± 2.4
MCS of SF-12 score [points] [32]	51.1 ± 5.0	44.0 ± 4.4	50.2 ± 2.2	41.6 ± 6.3	52.6 ± 2.4	46.8 ± 2.9

Results are presented as mean ± standard error of the mean (SEM) or median

Femur

Forty-one patients (median age 51.2 ± 2.3 years; range 22–78; 27 male, 14 female) were treated with the diagnosis of a femoral shaft nonunion (Fig. 4a–c) and were available for follow-up. Twenty-eight out of those 41 patients were treated with application of additional rhBMP-7 whereas the remaining 13 patients did not receive any additional rhBMP-7. Hereby, the cohort groups consisted of 28 patients (17 male and 11 female) with a median age of 55.2 ± 2.6 years (range 22–78 years) in the group with rhBMP-7, and 13 patients (11 male and 2 female) with a median age of 42.4 ± 3.8 (range 22–67 years) years in the group without rhBMP-7. Four fractures in the group with rhBMP-7, and three fractures in the group without rhBMP-7 were classified as open fractures. The median period of time between initial fracture stabilization and surgical revision was 11.7 ± 1.1 months (range 6–26 months). The following comorbidities occurred in the treatment groups: Nicotine abuse was found in 4 (14%) of the patients with

rhBMP-7, and in 1 (8%) of the patients without rhBMP-7. Two patients (7%) with rhBMP-7 and 1 patient (8%) without additional rhBMP-7 were treated with Diabetes mellitus. Steroid therapy was performed in 1 patient (4%) with rhBMP-7, but in none of the patients in the cohort group without rhBMP-7. The Charlson comorbidity index was 0.41 ± 0.15 points in the group with rhBMP-7, and 0.31 ± 0.17 points in the group without rhBMP-7 ($p = 0.68$).

Thirty-seven out of 41 femoral shaft nonunions healed after revision surgery. The median nail diameter of the extracted nails was 10 mm (range 9–13 mm) and the median diameter of the inserted exchange nails was 12 mm (range 10–16 mm). In 3 patients with application of additional rhBMP-7, and in 1 patient of the group without use of rhBMP-7 no bone healing was found. In 1 patient treated with rigid plate fixation and application of rhBMP-7, screw loosening was observed. The range of time between revision surgery and osseous healing was 17.0 ± 0.7 months (range 3–25 months) in all patients, 16.9 ± 2.2 months (range 3–25 months) in the group with additional rhBMP-7, and 17.2 ± 1.9 months (range 10–20 months) in the group without additional rhBMP-7 ($p = 0.922$) (Table 2; Fig. 2).

At the most recent follow-up, the functional outcome according to the LEFS was 45.9 ± 5.7 points in the group with rhBMP-7, and 30.8 ± 6.2 points in the group without rhBMP-7 demonstrated no significant difference ($p = 0.251$) (Fig. 5). According to the PCS of the SF-12 score no significant differences was observed between those both groups (with rhBMP-7: 39.7 ± 3.0 points; without rhBMP-7: 33.9 ± 1.7; $p = 0.404$). The results according to the MCS of the SF-12 also demonstrated no significant differences (with rhBMP-7: 50.2 ± 2.2 points; without rhBMP-7: 41.6 ± 6.3 points; $p = 0.138$) (Table 2).

Tibia

Forty-nine patients (median age 46.3 ± 2.0 years; range 21–77; 34 male, 15 female) suffered tibial shaft



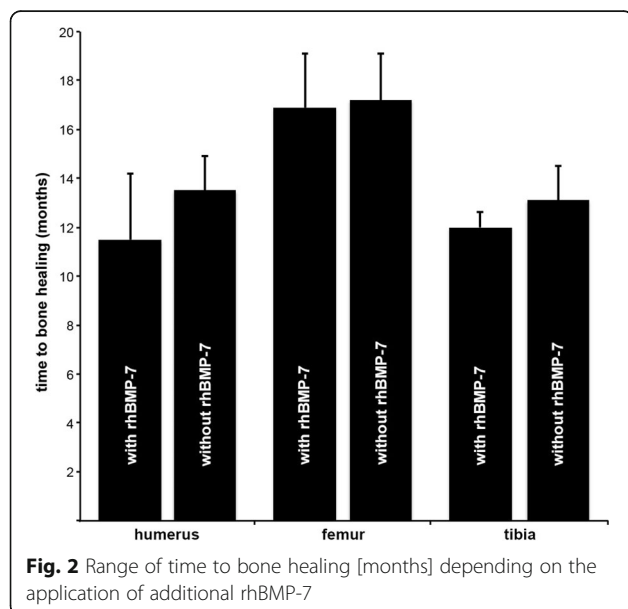

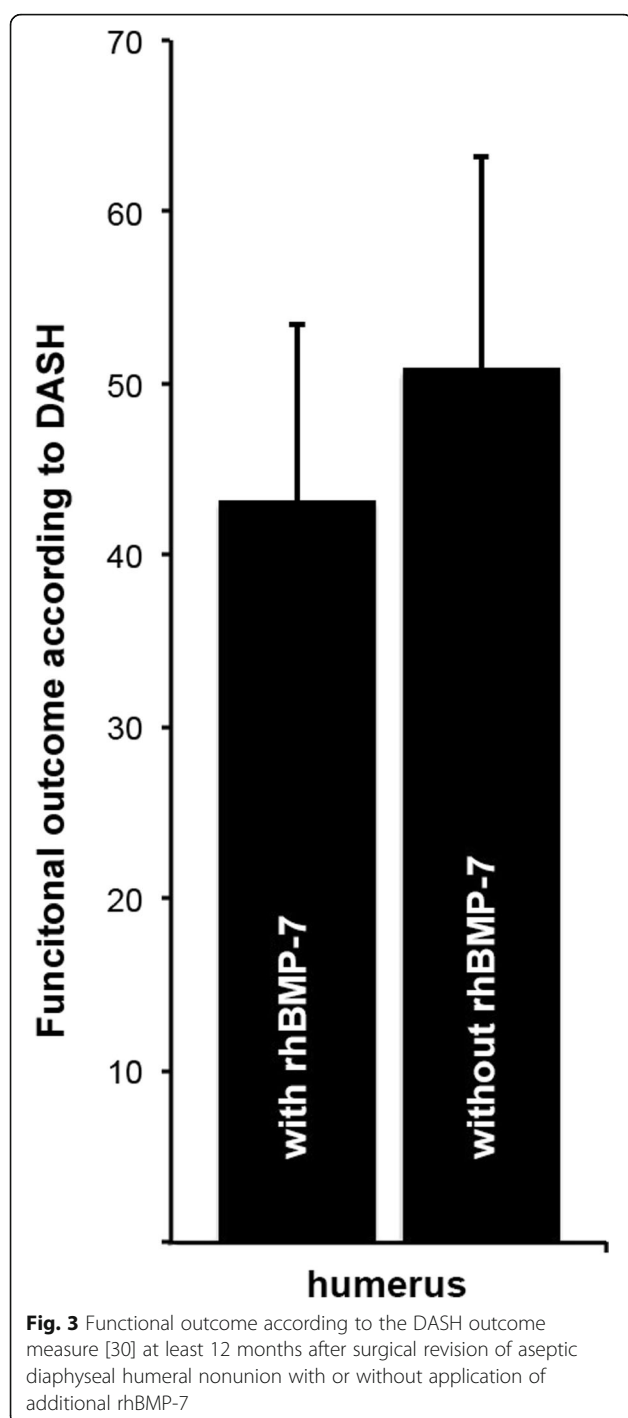

nonunion and were available for follow-up (Fig. 6a–c). Twenty-one out of 49 patients were treated with application of additional rhBMP-7, whereas the remaining 28 patients received surgical treatment without additional rhBMP-7. Hereby, the cohort groups consisted of 21 patients (7 female, 14 male; median age of 51.6 \pm 2.7 years, range 29–77 years) in the group with rhBMP-7, and 28 patients (20 male and 8 female; median age of 42.3 \pm



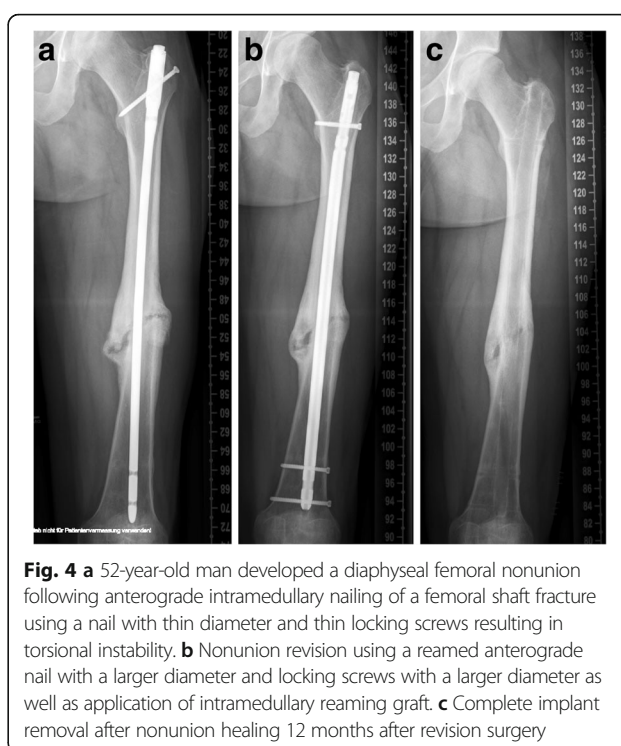

2.6, range 21–60 years) years in the group without rhBMP-7. Seven fractures in the group with rhBMP-7, and 10 fractures in the group without rhBMP-7 were classified as open fractures. The median period of time between initial fracture stabilization and surgical revision was 10.3 \pm 2.6 months (range 6–24 months). The following comorbidities were found in the study groups: Nicotine abuse was found in 10 patients (48%) with rhBMP-7, and in 6 patients (21%) without rhBMP-7. Four patients (19%) with use of additional rhBMP-7 but none of the patients without additional rhBMP-7 suffered from Diabetes mellitus. Steroid therapy was performed in none of these patients. The Charlson comorbidity index was 0.38 \pm 0.16 points in the group with rhBMP-7, and 0.14 \pm 0.08 points in the cohort group without rhBMP-7 ($p = 0.17$). Forty-seven out of these 49 tibial shaft nonunions healed within 12 month after revision surgery. In 1 patient out of the group with use of additional rhBMP-7 no bone healing was found whereas in all patients without utilization of rhBMP-7 complete nonunion healing was achieved. The range of time between revision surgery and complete nonunion healing was 12.6 \pm 1.0 month (range 3–22 months) in all patients, 12.0 \pm 0.6 months (range 3–20 months) in the group with additional rhBMP-7, and 13.1 \pm 1.4 months (range 4–22 months) in the group without additional rhBMP-7 ($p = 0.608$) (Table 2; Fig. 2).

At the most recent follow-up, the functional outcome according to the LEFS was 50.3 \pm 5.0 points in the

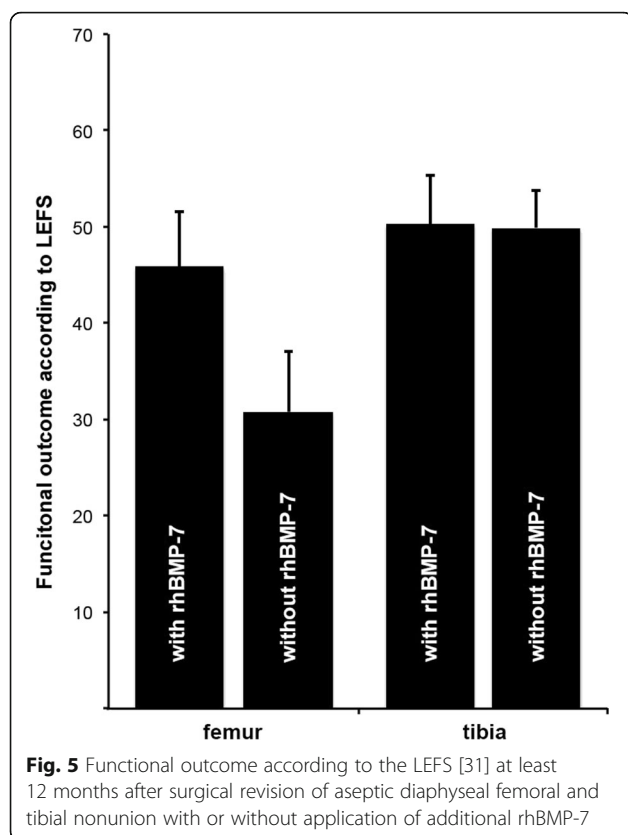

group with rhBMP-7, and 49.9 \pm 3.9 points in the group without rhBMP-7, and did not demonstrate any significant difference ($p = 0.946$) (Fig. 5). According to the PCS of SF-12 score, no significant difference was observed between the treatment groups (with rhBMP-7: 35.8 \pm 3.4 points; without rhBMP-7: 39.0 \pm 2.4; $p = 0.438$). The results according to the MCS of the SF-12 also demonstrated no significant difference (with rhBMP-7: 52.6 \pm 2.4 points; without rhBMP-7: 46.8 \pm 2.9 points; $p = 0.148$) (Table 2).

Discussion

Nonunion in long bones occurs most commonly in the tibia, but also the femur and the humerus are affected. The current study is probably one of the largest to compare the clinical efficacy of application of additional rhBMP-7 in operative revision concepts including resection of the nonunion site, restoration of axis and torsional deviation, stable fixation and autologous bone grafting of diaphyseal aseptic nonunion in those three different long bones. At least one year after revision surgery, radiological results and functional outcome according to the DASH outcome measure in the humerus, to the LEFS in the femur and the tibia, as well as to the SF-12 for all three entities, did not demonstrate significant differences between the cohort groups. Therefore, this study provides clinical support to earlier in vitro data on the osteogenetic activity of rhBMP-7 [34].

In recent literature, no robust data concerning long bone nonunion in the upper and lower limbs is available. Only few retrospective studies and some case reports about nonunion in long bones have been reported [35–37]. Due to the complex pattern of nonunion, comparison of the modalities of effective treatment is difficult. The two leading principles of nonunion treatment include achieving stability with stable internal fixation as well as improving bone biology. A retrospective review described a case series of nine humerus nonunion treated with a locking plate, of which eight received application of additional rhBMP. At a median follow-up of 16 months, seven out of eight patients demonstrated clinical and radiographic signs of union. Complications included postsurgical superficial erythema that resolved after a short course of antibiotic medication [38]. A retrospective comparison of rhBMP and autogenous iliac crest bone grafting evaluated a series of 89 patients with 93 nonunion in humerus, femur, and tibia and found a healing rate of 68.4% in 19 rhBMP sites, and 85.1% in 74 autograft sites [39]. Postoperative infection after autologous bone grafting occurred in 16.2% and therefore, was not significantly higher than in 5.3% following use of additional rhBMP. In a retrospective case series of nine tibial nonunion, bony healing was achieved with a mean time to union of 27.6 weeks using reamer-irrigator-aspirator autogenous bone graft, rhBMP, and intramedullary nail



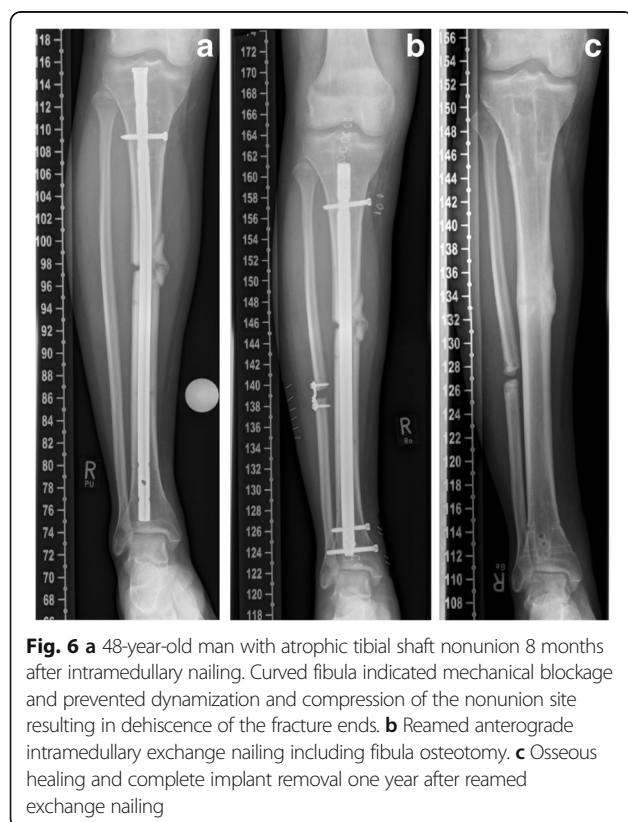

fixation [40]. In terms of lower limb nonunion, a retrospective review included 21 operative revisions of tibia and/or fibula nonunion treated with rhBMP, of which 81% healed [41].

Additional concepts to stimulate bone healing focused on topical application of growth factors such as rhBMPs. RhBMPs promote osteogenesis by enhancing cell signaling, chemotaxis, mitosis, and cellular differentiation and thereby, are beneficial in promoting osteoinduction [14, 15].

Several studies have reported positive effects of rhBMPs on healing of fractures, soft tissue injuries as well as nonunion [14]. The most widespread application of rhBMPs included topical application of rhBMP-7 for spinal fusion surgery, and for tibial shaft nonunion. Previously, adverse effects of rhBMPs on carcinogenesis following topical application of rhBMPs were described. Cahill et al. reported increased risk for postoperative cancer in patients who were treated with spinal arthrodesis and additional use of rhBMP-7 [42]. However, increased cancer risk was not confirmed in recent studies, in which long bone nonunions were treated with additive BMP administration.

In our study, the majority of patients who was treated with additional rhBMP-7 demonstrated successful healing of nonunion. Although the results of our study confirmed earlier investigations [43], no significant differences for the overall rate of nonunion healing were found between the cohort groups. In addition, neither the period of time between initial fracture stabilization and surgical revision, nor the range of time between revision surgery and nonunion healing demonstrated significant differences between the cohort groups.

A few case reports described an inflammatory reaction following application of rhBMPs for nonunion treatment [44]. Development of ectopic ossifications occurred in one case of distal humeral nonunion [45]. Therefore, these authors recommended caution when using rhBMP-7 in the upper extremity in regions with close proximity of soft tissue to bone, and in regions where loss of motion would be problematic. Recently, it was reported that ectopic ossification after the use of rhBMP-7 in nonunion was common but did not compromise the final clinical outcome in most cases, and affected only male patients [46]. Focusing on the structure of the treatment groups in the current study, we were not able to confirm these previous findings, and furthermore, there was no relevant difference concerning comorbidities according to the Charlson comorbidity index between the cohort groups. In addition, no comprehensive data concerning the development of ectopic ossifications or inflammation following application of additional rhBMP-7 was found.

In contrast to earlier studies, the latest research recommended the early use of rhBMPs in treatment of nonunion even in terms of economic aspects specifically

in cases with increased severity of osseous and soft tissue damage [14, 15, 47]. Due to the results of the current study, we cannot recommend the use of additional rhBMP in revision surgery as an effective additive treatment tool for aseptic nonunion in humerus, femur, and tibia shaft. Single autologous bone grafting may be as beneficial, but much less expensive. Although rhBMP-7 was available in our institution, we were not able to prove that its additional use was essential to obtain osseous union.

The limitations of this study include the variety of age of patients, initial fracture treatment, period of time between fracture treatment and nonunion treatment as well as the sequential nature of the two cohort groups. The decision to utilize rhBMP-7 was dependent on the intraoperative assessment, and the discretion of the treating surgeon, and was not subject to randomized or blinded protocol. On the other hand, all patients were managed with a standard treatment protocol in the same hospital by the same group of surgeons.

Conclusions

Application of additional rhBMP-7 for treatment of aseptic diaphyseal long bone nonunion in humerus, femur, and tibia did not prove to promote or accelerate bone healing in this study. In contrast, the results suggest that successful bone healing of aseptic long bone shaft nonunion is more dependent on a standard nonunion treatment protocol using radical resection of nonunion tissue, restoration of axis and torsion, and stable osteosynthesis than on additional application of signaling proteins.

Abbreviations

AO: Arbeitskreis Osteosynthese; DASH: Disabilities of the Arm, Shoulder and Hand; LCP: Locking compression plate; LEFS: Lower Extremity Functional Score; MCS: Mental component summary; NSAID: Nonsteroidal anti-inflammatory drugs; OTA: Orthopaedic Trauma Association; PCS: Physical component summary; rhBMP: recombinant human Bone Morphogenetic Protein; SEM: Standard error of the mean; SF-12: Short Form-12

Acknowledgements

Simon Hackl and Christian Hierholzer contributed equally to this manuscript. The corresponding author is grateful to Professor Alexander Woltmann, Deputy Medical Director at Trauma Center Murnau, for his guidance and support during recent years. The authors thank Alexandra Heckerodt for English proofreading the manuscript.

Funding

No funding was obtained for this study.

Availability of data and materials

All relevant data supporting the conclusions is included within article and tables. The raw data sets used and analyzed for the current study are available from the corresponding author on reasonable request.

Authors' contributions

CVR, SH and CH drafted the manuscript. CVR, SH and CH contributed to the acquisition of data, analysis, and interpretation of data. JF helped to search literature and to finalize the manuscript. AW and CVR participated in the conception, design, and coordination. VB supervised the whole study. All authors read and approved the final manuscript.

Ethics approval and consent to participate

All patients agreed and signed the off-label treatment of rhBMP-7 for this trial. This clinical trial adhered to the tenets of the Helsinki Declaration and its later amendments. It was conducted according to ICMJE guidelines as well as to the approval of the National Medical Board and has been retrospectively registered (German Clinical Trials Register, TRN: DRKS00012652; Ethics Committee of the Bavarian State Chamber of Physicians, TRN: 2016–104).

Consent for publication

Written informed consent for publication of this study and any accompanying images was obtained from all patients.

Competing interests

The authors declare that they have no competing interests.

Publisher's Note

Springer Nature remains neutral with regard to jurisdictional claims in published maps and institutional affiliations.

Author details

¹Department of Trauma Surgery, BG Trauma Center Murnau, Professor Küntscher Str. 8, 82418 Murnau, Germany. ²Institute of Biomechanics, Paracelsus Medical University, Salzburg, Austria. ³Institute of Biomechanics, BG Trauma Center Murnau, Murnau, Germany. ⁴Department of Trauma Surgery, University Hospital Zurich, Zurich, Switzerland.

Received: 16 March 2017 Accepted: 31 July 2017

Published online: 07 August 2017

References

1. Einhorn TA. The cell and molecular biology of fracture healing. *Clin Orthop Relat Res.* 1998;355(Suppl.):S7–S21.
2. von Rüden C, Morgenstern M, Hierholzer C, Hackl S, Gradinger FL, Woltmann A, Bühren V, Friederichs J. The missing effect of human recombinant bone morphogenetic proteins BMP-2 and BMP-7 in surgical treatment of aseptic forearm nonunion. *Injury.* 2016;47(4):919–24.
3. Pihlajamäki HK, Salminen ST, Böstman OM. The treatment of nonunions following intramedullary nailing of femoral shaft fractures. *J Orthop Trauma.* 2002;16(6):394–402.
4. Schmidmaier G, Moghaddam A. Long bone nonunion. *Z Orthop Unfall.* 2015;153:659–76.
5. Moghaddam A, Zietzschmann S, Bruckner T, Schmidmaier G. Treatment of atrophic tibia non-unions according to 'diamond concept': results of one- and two-step treatment. *Injury.* 2015;46(Suppl. 4):S39–50.
6. Buckwalter JA, Grodzinsky AJ. Loading of healing bone, fibrous tissue, and muscle: implications for orthopaedic practice. *J Am Acad Orthop Surg.* 1999; 7:291–9.
7. Macey LR, Kana SM, Jingushi S, Terek RM, Borretos J, Bolander ME. Defects of early fracture-healing in experimental diabetes. *J Bone Joint Surg Am.* 1989;71:722–33.
8. Rothman RH, Klemek JS, Toton JJJ. The effect of iron deficiency anemia on fracture healing. *Clin Orthop Relat Res.* 1971;77:276–283.
9. Lee JJ, Patel R, Biermann JS, Dougherty PJ. The musculoskeletal effects of cigarette smoking. *J Bone Joint Surg Am.* 2013;95:850–9.
10. Tonna EA. Enzyme changes in the ageing periosteum. *Nature.* 1958; 181(4607):486.
11. McQueen MM, Christie J, Court-Brown CM. Acute compartment syndrome in tibial diaphyseal fractures. *J Bone Joint Surg Br.* 1996;78:95–8.
12. Rodriguez-Merchan EC, Forriol F. General principles and experimental data. *Clin Orthop Relat Res.* 2004;419:4–12.
13. Calkins MS, Burkhalter W, Reyes F. Traumatic segmental bone defects in the upper extremity. Treatment with exposed grafts of corticocancellous bone. *J Bone Joint Surg Am.* 1987;69:19–27.
14. Garrison KR, Shemilt I, Donell S, Ryder JJ, Mugford M, Harvey I, Song F, Alt V. Bone morphogenetic protein (BMP) for fracture healing in adults. *Cochrane Database Syst Rev.* 2010;6:CD006950.
15. Hausmann M, Ehnert S, Hofmann V, Döbele S, Freude T, Stöckle U, Nussler A. Use of bone morphogenetic proteins (BMPs) for the treatment of Pseudarthroses - efficiency and therapy failure. *Z Orthop Unfall.* 2014;152(2):144–51.
16. Younger EM, Chapman MW. Morbidity at bone graft donor sites. *J Orthop Trauma.* 1989;3:192–5.
17. Schmidmaier G, Wildemann B. The role of BMPs in current orthopedic practice. *IBMS BoneKey.* 2009;6:244–53.
18. Giannoudis PV, Kanakaris NK, Dimitriou R, et al. The synergistic effect of autograft and BMP-7 in the treatment of atrophic nonunions. *Clin Orthop Relat Res.* 2009;467:3239–48.
19. Janicki P, Schmidmaier G. What should be the characteristics of the ideal bone graft substitute? Combining scaffolds with growth factors and/or stem cells. *Injury.* 2011;42(Suppl 2):S77–81.
20. Tay WH, de Steiger R, Richardson M, Gruen R, Balogh ZJ. Health outcomes of delayed union and nonunion of femoral and tibial shaft fractures. *Injury.* 2014;45:1653–8.
21. Kumar MN, Ravindranath VP, Ravishankar M. Outcome of locking compression plates in humeral shaft nonunions. *Indian J Orthop.* 2013;47(2):150–5.
22. Peters RM, Claessen FM, Doornberg JN, Kolovich GP, Diercks RL, van den Bekerom MP. Union rate after operative treatment of humeral shaft nonunion - a systematic review. *Injury.* 2015;46(12):2314–24.
23. Friederichs J, von Rüden C, Hierholzer C, Bühren V. Antegrade femoral intramedullary nailing in a lateral position. *Unfallchirurg.* 2015;118(4): 295–301.
24. Hierholzer C, Glowalla C, Herrler M, von Rüden C, Hungerer S, Bühren V, Friederichs J. Reamed intramedullary exchange nailing: treatment of choice of aseptic femoral shaft nonunion. *J Orthop Surg Res.* 2014;9:88.
25. Högel F, Gerber C, Bühren V, Augat P. Reamed intramedullary nailing of diaphyseal tibial fractures: comparison of compression and non-compression nailing. *Eur J Trauma Emerg Surg.* 2013;39:73–7.
26. Swanson EA, Garrard EC, O' Connor DP, Brinker MR. Results of a systematic approach to exchange nailing for the treatment of aseptic tibial nonunions. *J Orthop Trauma.* 2015;29(1):28–35.
27. Hierholzer C, Friederichs J, Glowalla C, Woltmann A, Bühren V, von Rüden C. Reamed intramedullary exchange nailing in the operative treatment of aseptic tibial shaft nonunion. *Int Orthop.* 2017;41(8):1647–53.
28. Papanagiotou M, Dailiana ZH, Karachalios T, Varitimidis S, Vlychou M, Hantes M, Malizos KN. RhBMP-7 for the treatment of nonunion of fractures of long bones. *Bone Joint J.* 2015;97-B(7):997–1003.
29. Heckman JD, Ryaby JP, McCabe J, Frey JJ, Kilcoyne RF. Acceleration of tibial fracture-healing by non-invasive, low-intensity pulsed ultrasound. *J Bone Joint Surg Am.* 1994;76-A:26–34.
30. Hudak PL, Amadio PC, Bombardier C. Development of an upper extremity outcome measure: the DASH (disabilities of the arm, shoulder and hand) [corrected]. The upper extremity collaborative group (UECG). *Am J Ind Med.* 1996;29:602–8.
31. Binkley JM, Stratford PW, Lott SA, Riddle DL. The lower extremity functional scale (LEFS): scale development, measurement properties, and clinical application. North American Orthopaedic rehabilitation research network. *Phys Ther.* 1999;79:371–83.
32. Ware J, Kosinski M, Keller SD. A 12-item short-form health survey: construction of scales and preliminary tests of reliability and validity. *Med Care.* 1996;34(3):220–33.
33. Charlson ME, Pompei P, Ales KL, MacKenzie CR. A new method of classifying prognostic comorbidity in longitudinal studies: development and validation. *J Chronic Dis.* 1987;40(5):373–83.
34. Breitbart AS, Grande DA, Mason JM, Barcia M, James T, Grant RT. Gene-enhanced tissue engineering: applications for bone healing using cultured periosteal cells transduced retrovirally with the BMP-7 gene. *Ann Plast Surg.* 1999;42:488–95.
35. Flierl MA, Smith WR, Mauffrey C, Irgit K, Williams AE, Ross E, Peacher G, Hak DJ, Stahel PF. Outcomes and complication rates of different bone grafting modalities in long bone fracture nonunions: a retrospective cohort study in 182 patients. *J Orthop Surg Res.* 2013;8:33.
36. Starman JS, Bosse MJ, Cates CA, Norton HJ. Recombinant human bone morphogenetic protein-2 use in the off-label treatment of nonunions and acute fractures: a retrospective review. *J Trauma Acute Care Surg.* 2012; 72(3):676–81.
37. Aytac SD, Schnetzke M, Hudel I, Studier-Fischer S, Grützner PA, Gühring T. High bone consolidation rates after humeral head-preserving revision surgery in non-unions of the proximal humerus. *Z Orthop Unfall.* 2014;152(6):596–602.
38. Crawford CH, Seligson D. Atrophic nonunion of humeral diaphysis treated with locking plate and recombinant bone morphogenetic protein: nine cases. *Am J Orthop (Belle Mead NJ).* 2009;38(11):567–70.

39. Tressler MA, Richards JE, Sofianos D, Comrie FK, Kregor PJ, Obremskey WT. Bone morphogenetic protein-2 compared to autologous iliac crest bone graft in the treatment of long bone nonunion. *Orthopedics*. 2011;34(12):e877–84.
40. Desai PP, Bell AJ, Suk M. Treatment of recalcitrant, multiply operated tibial nonunions with the RIA graft and rh-BMP2 using intramedullary nails. *Injury*. 2010;41(Suppl 2):S69–71.
41. Hawkins BJ. Biologics in foot and ankle surgery. *Foot Ankle Clin*. 2010; 15(4):577–96.
42. Cahill KS, McCormick PC, Levi AD. A comprehensive assessment of the risk of bone morphogenetic protein use in spinal fusion surgery and postoperative cancer diagnosis. *J Neurosurg Spine*. 2015;23(1):86–93.
43. Dimitriou R, Dahabreh Z, Katsoulis E, Matthews SJ, Branfoot T, Giannoudis PV. Application of recombinant BMP-7 on persistent upper and lower limb non-unions. *Injury*. 2005;36(Suppl 4):51–9.
44. Ronga M, Fagetti A, Canton G, Paiusco E, Surace MF, Cherubino P. Clinical applications of growth factors in bone injuries: experience with BMPs. *Injury*. 2013;44(Suppl 1):S34–9.
45. Wysocki RW, Cohen MS. Ectopic ossification of the triceps muscle after application of bone morphogenetic protein-7 to the distal humerus for recalcitrant nonunion: a case report. *J Hand Surg Am*. 2007;32(5):647–50.
46. Papanagiotou M, Dailiana ZH, Karachalios T, Varitimidis S, Hantes M, Dimakopoulos G, Vlychou M, Malizos KN. Heterotopic ossification after the use of recombinant human bone morphogenetic protein-7. *World J Orthop*. 2017;8(1):36–41.
47. Dahabreh Z, Calori GM, Kanakaris NK, Nikolaou VS, Giannoudis PV. A cost analysis of treatment of tibial fracture nonunion by bone grafting or bone morphogenetic protein-7. *Int Orthop*. 2009;33(5):1407–14.

Submit your next manuscript to BioMed Central and we will help you at every step:

- We accept pre-submission inquiries
- Our selector tool helps you to find the most relevant journal
- We provide round the clock customer support
- Convenient online submission
- Thorough peer review
- Inclusion in PubMed and all major indexing services
- Maximum visibility for your research

Submit your manuscript at
www.biomedcentral.com/submit

