



University of
Zurich^{UZH}

Zurich Open Repository and
Archive

University of Zurich
University Library
Strickhofstrasse 39
CH-8057 Zurich
www.zora.uzh.ch

Year: 2017

Dihydropyrimidine Dehydrogenase Deficiency: Metabolic Disease or Biochemical Phenotype?

Fleger, M ; Willomitzer, J ; Meinsma, R ; Alders, M ; Meijer, J ; Hennekam, R C M ; Huemer, Martina ; van Kuilenburg, A B P

Abstract: Dihydropyrimidine dehydrogenase (DPD) deficiency is an autosomal recessive disorder of pyrimidine metabolism that impairs the first step of uracil und thymine degradation. The spectrum of clinical presentations in subjects with the full biochemical phenotype of DPD deficiency ranges from asymptomatic individuals to severely affected patients suffering from seizures, microcephaly, muscular hypotonia, developmental delay and eye abnormalities. We report on a boy with intellectual disability, significant impairment of speech development, highly active epileptiform discharges on EEG, microcephaly and impaired gross-motor development. This clinical presentation triggered metabolic workup that demonstrated the biochemical phenotype of DPD deficiency, which was confirmed by enzymatic and molecular genetic studies. The patient proved to be homozygous for a novel c.2059-22T>G mutation which resulted in an in-frame insertion of 21 base pairs (c.2059-21_{c.2059-1}) of intron 16 of *DPYD*. Family investigation showed that the asymptomatic carrier status of the mother and the father was confirmed. This finding allowed the diagnosis of Angelman syndrome (AS). This diagnosis explains the patient's clinical presentation.

DOI: https://doi.org/10.1007/8904_2017_14

Posted at the Zurich Open Repository and Archive, University of Zurich

ZORA URL: <https://doi.org/10.5167/uzh-145723>

Journal Article

Published Version

Originally published at:

Fleger, M; Willomitzer, J; Meinsma, R; Alders, M; Meijer, J; Hennekam, R C M; Huemer, Martina; van Kuilenburg, A B P (2017). Dihydropyrimidine Dehydrogenase Deficiency: Metabolic Disease or Biochemical Phenotype? *JIMD Reports*, (37):49-54.

DOI: https://doi.org/10.1007/8904_2017_14

Dihydropyrimidine Dehydrogenase Deficiency: Metabolic Disease or Biochemical Phenotype?

M. Fleger · J. Willomitzer · R. Meinsma · M. Alders ·
J. Meijer · R. C. M. Hennekam · M. Huemer ·
A. B. P. van Kuilenburg

Received: 30 November 2016 / Revised: 23 January 2017 / Accepted: 07 February 2017 / Published online: 09 March 2017
© SSIEM and Springer-Verlag Berlin Heidelberg 2017

Abstract Dihydropyrimidine dehydrogenase (DPD) deficiency is an autosomal recessive disorder of pyrimidine metabolism that impairs the first step of uracil and thymine degradation. The spectrum of clinical presentations in subjects with the full biochemical phenotype of DPD deficiency ranges from asymptomatic individuals to severely affected patients suffering from seizures, microcephaly, muscular hypotonia, developmental delay and eye abnormalities.

We report on a boy with intellectual disability, significant impairment of speech development, highly active epileptiform discharges on EEG, microcephaly and impaired gross-motor development. This clinical presentation triggered metabolic workup that demonstrated the biochemical phenotype of DPD deficiency, which was confirmed by enzymatic and molecular genetic studies. The patient proved to be homozygous for a novel c.2059-22T>G mutation which resulted in an in-frame insertion of 21 base pairs (c.2059-21_c.2059-1) of intron 16 of DPYD.

Family investigation showed that the asymptomatic father was also homozygous for the same mutation and enzymatic and biochemical findings were similar to his severely affected son. When the child deteriorated clinically, exome sequencing was initiated under the hypothesis that DPD deficiency did not explain the phenotype completely. A deletion of the maternal allele on chromosome 15q11.2-13-1 was identified allowing the diagnosis of Angelman syndrome (AS). This diagnosis explains the patient's clinical presentation sufficiently; the influence of DPD deficiency on the phenotype, however, remains uncertain.

Introduction

Dihydropyrimidine dehydrogenase (DPD) deficiency is a rare autosomal recessive disorder that was first described in the 1980s (van Gennip et al. 1981; Bakkeren et al. 1984). Dihydropyrimidine dehydrogenase catalyses the first and rate-limiting step of uracil and thymine degradation. Biochemical hallmark of enzyme deficiency is the excretion of uracil and thymine in urine, which is easily detected by basic metabolic work-up. DPD deficiency has been associated with severe, early-onset neurological symptoms such as seizures, microcephaly, muscular hypotonia, global developmental delay and eye abnormalities (e.g. microcornea, nystagmus and hypoplastic macula) (Yau et al. 2004; Van Kuilenburg et al. 1999; Braakhekke et al. 1987; Bakker et al. 1994). EEG-abnormalities encompass various types of epileptic discharges (Braakhekke et al. 1987). However, the biochemical phenotype has also been observed in asymptomatic individuals (Van Kuilenburg et al. 1999; Braakhekke et al. 1987; Van Gennip et al. 1994).

Communicated by: Verena Peters

M. Fleger · M. Huemer (✉)
Department of Paediatrics, Landeskrankenhaus Bregenz, Carl-Pedenz-Straße 2, 6900 Bregenz, Austria
e-mail: martina.huemer@lkhb.at

J. Willomitzer
Department of Paediatrics, Krankenhaus Dornbirn, Dornbirn, Austria

R. Meinsma · M. Alders · J. Meijer · R.C.M. Hennekam · A.B.P. van Kuilenburg
Departments of Clinical Chemistry, Laboratory Genetic Metabolic Diseases, Department of Pediatrics, and Department of Clinical Genetics, Academic Medical Center, University of Amsterdam, Emma Children's Hospital, Amsterdam, The Netherlands

M. Huemer
Division of Metabolism and Children's Research Center, University Children's Hospital Zürich, Zürich, Switzerland

Brain magnetic resonance imaging (MRI) in individuals with DPD deficiency showed normal brain morphology in some individuals; non-specific findings (e.g. cerebral atrophy or white matter T2-hyperintensity) have also been described (Enns et al. 2004).

Angelman syndrome (AS) has initially been described in 1965 in three unrelated children with “puppet-like” gait, microcephaly, dysmorphic facial features, paroxysms of laughter and severe mental disability (Angelman 1965). AS is caused by loss of function of the ubiquitin protein ligase E3A (UBE3A) gene on the maternally derived chromosome 15. In 75% of cases, an interstitial deletion of the maternal part of the chromosome is causative. Genomic imprinting defects, paternal uniparental disomy of chromosome 15 and intragenic mutations or deletions of UBE3A gene have also been reported as causes for AS (Buiting et al. 2016).

As in DPD deficiency, the MRI-features in AS are rather unspecific. Thinning of the corpus callosum, enlargement of the lateral ventricles and cerebral atrophy with frontal and temporal predominance have been described. The EEG changes in AS encompass three quite distinctive main patterns: rhythmic high amplitude 2–3 Hz activity predominantly over the frontal regions; rhythmic high amplitude 4–6 Hz activity or 4–5 Hz spike waves over the parieto-occipital regions after eye closure. These patterns may appear isolated or in various combinations and often evolve over time in affected individuals (Buiting et al. 2016; Boyd et al. 1988). The major characteristic in AS is, however, neither the MRI nor the EEG but development and behaviour, which can be characterised as severe intellectual disability, absence of speech, paroxysmal periods of laughter, sleeping disturbances including reversal of the day-night rhythm, and extreme hyperactivity which can result in uncontrolled movements due to ataxia.

Case Report

Our patient was the first male child born to healthy, consanguineous (second cousins) Turkish parents (Fig. 1). He was born at term by secondary caesarean section; auxologic parameters were normal and neonatal adaptation uneventful.

At 4 weeks, the child had been hospitalised with an acute infection, feeding difficulties and failure to thrive, and metabolic workup was initiated. Determination of uracil and thymine concentrations in urine using reversed-phase HPLC hyphenated with electrospray tandem mass spectrometry (van Lenthe et al. 2000) demonstrated excessive excretion of uracil and thymine, indicating DPD deficiency (Table 1).

For enzymatic testing, peripheral blood mononuclear (PBM) cells were isolated and the activity of DPD was

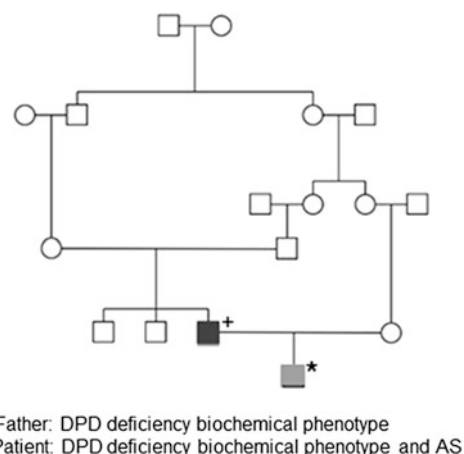

Fig. 1 Family tree over four generations

Table 1 DPD activity and pyrimidine bases in affected family members

	Tissue	DPD activity (nmol/mg/h)	Uracil (μmol/mmol creatinine)	Thymine (μmol/mmol creatinine)
Son	PBM cells	0.2		
	Fibroblasts	< 0.02		
	Urine		562	288
Father	PBM cells	0.1		
	Fibroblasts	<0.02		
	Urine		141	42
Controls	PBM cells ^a	9.9 ± 2.8		
	Fibroblasts ^b	1.1 ± 1.2		
	Urine ^c		11.8 ± 9.1	0.5 ± 0.6

^a Data from van Kuilenburg et al. (2002)

^b Data from van Kuilenburg et al. (2000b)

^c Data from van Kuilenburg et al. (2004b)

determined in a reaction mixture containing 35 mM potassium phosphate (pH 7.4), 2.5 mM MgCl₂, 1 mM dithiothreitol, 250 μM NADPH and 25 μM [4-¹⁴C]-thymine. Separation of radiolabeled thymine from radiolabeled dihydrothymine was performed by reversed-phase HPLC with online detection of the radioactivity, as described before (van Kuilenburg et al. 2000b). The patient showed an almost complete deficiency of DPD activity (Table 1).

DNA was isolated from blood using standard techniques. PCR amplification of all 23 coding exons and flanking intronic regions of DPYD was carried out using intronic primer sets, essentially as described before (van Kuilenburg et al. 2000a). Sequence analysis of genomic fragments

amplified by PCR was carried out on an Applied Biosystems model 3,730 automated DNA sequencer using the dye-terminator method (Applied Biosystems, Nieuwerkerk a/d IJssel, The Netherlands). The DPYD sequence of DPD deficient patients were compared to those observed in controls and the reference sequence of DPYD (Ref Seq NM_000110.3; Ensembl ENST00000370192). Total RNA was isolated from cultured fibroblasts using Trizol extraction (Invitrogen, Carlsbad, CA, USA). Subsequently, cDNA was prepared using a first strand cDNA synthesis kit for RT-PCR (Roche, Mannheim, Germany). PCR amplification of a part of the cDNA sequence containing exon 13–19 was performed using the forward primer (5'-TTGATCTGGTG-GACATTAGTG-3') and reverse primer (5'-GAAACT-GAAGACCACTTTCAG-3'), corresponding to the nucleotides c.1583_1603 (exon 13) and c.2396_2416 (exon 19), respectively. Genetic testing in the patient revealed a novel homozygous mutation in intron 16 (c.2059-22T>G) of the *DPYD* gene, leading to homozygosity for an in-frame insertion of 21 bp (2058_2059ins21) corresponding to the nucleotides c.2059-21_c.2059-1 of intron 16 of *DPYD* (Fig. 2). Consequently, additional seven amino acids (p.

Gln686_Asp687ins7) are included into the mature DPD protein, which most likely has a deleterious effect on protein function.

Work-up of the family showed that the mother was a heterozygous carrier. Surprisingly the completely asymptomatic father was also homozygous for the c.2059-22T>G mutation and had comparable enzymatic and biochemical findings as observed in his affected son (Table 1). The father had never encountered any neurological problems, had completed junior high school and was presently employed as a semiskilled worker.

From the age of 12 months, the paediatrician noticed developmental impairment and generalised muscular hypotonia. At 19 months, the child presented with failure to thrive and microcephaly (body weight and head circumference <3rd centile). He was able to sit unsupported but had not yet started to walk. His movements were poorly coordinated. Speech development, play behaviour and social skills corresponded to a developmental age of approximately 10 months. MRI of the brain revealed unspecific symmetric T2-hyperintense lesions in the occipital white matter region. EEG registered 4–5 Hz

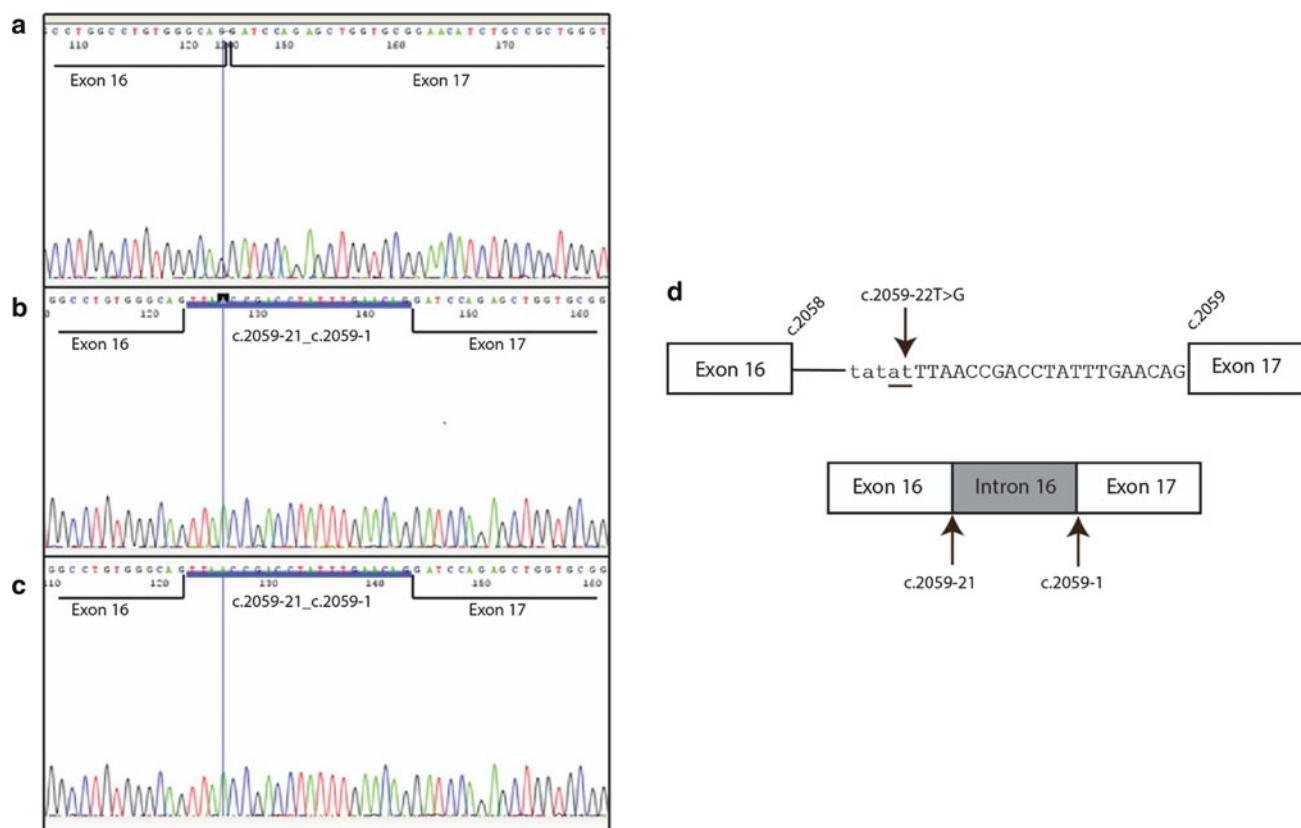

Fig. 2 Alternative DPD pre-mRNA splicing due to the c.2059-22T>G mutation in *DPYD*. The cDNA sequence of part of exon 16 and 17 is shown for a control (panel **a**), the father (panel **b**) and the affected son (panel **c**). The in-frame insertion of 21 base pairs (c.2059-21_c.2059-1) of intron 16 is underlined in blue. Panel (**d**) shows a schematic

representation of the region of intron 16 upstream of exon 17 and the effect of the c.2059-22T>G mutation on splicing of the DPD pre-mRNA. The intronic sequence inserted into the DPD mRNA is indicated in capital letters. The cryptic splice acceptor site is underlined

During the further course, the clinical phenotype of AS evolved more and more. At 3 years, the parents reported paroxysm of laughter, he showed hyperactivity and ataxia, he was microcephalic and the characteristic EEG pattern with rhythmic frontal high amplitude 2–3 Hz activity and rhythmic high amplitude 4–6 Hz activity in addition to the previously described 4–5 Hz spike waves over the parieto-occipital regions was recorded.

In the patient presented here, overall developmental delay triggered basic metabolic work-up, which resulted in the identification of DPD deficiency. Enzymatic and molecular genetic studies were consistent with the biochemical phenotype. However, as the healthy father had the identical genetic and biochemical phenotype and further studies in the index patient showed signs unusual for DPD deficiency, additional studies were performed that finally demonstrated AS. Characteristic signs of AS such as microcephaly, delayed development and characteristic EEG features were encountered in the patient (Buiting et al. 2016).

This broad phenotypic spectrum indicates a variable penetrance of DPD deficiency. Additional factors such as other metabolites in pyrimidine catabolism, and oxidative stress or febrile infections as triggers may be involved in the development of the clinical phenotype and may even lead to sudden, eventually devastating neurologic disease in



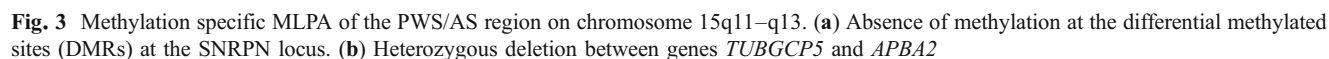

formerly asymptomatic individuals (Fiumara et al. 2003; Van Kuilenburg et al. 2006). The mechanism behind this, however, has not been elucidated yet. Furthermore, it has been suggested that mutations in other, yet unknown genes and epigenetic influences may be linked to mutations in *DPYD* and thus involved in the development of the clinical phenotype (Van Kuilenburg et al. 1999).

Epilepsy is a feature often encountered in DPD deficiency. Therefore, it is an interesting observation that in DPD patients, plasma beta-aminoisobutyric acid (β -AIB), a downstream metabolite in thymine catabolism, is significantly decreased (van Kuilenburg et al. 2004a). The molecular structure of β -AIB is very similar to gamma-aminobutyric acid and glycine, two of the most important inhibitors of neuronal synaptic transmission. It has therefore been hypothesised that β -AIB may also be involved in inhibitory synaptic regulation. Following this line of thought, low β -AIB may contribute to the imbalance between excitatory and inhibitory agents and thus play a role in seizure aetiology in DPD. Since plasma concentrations of β -AIB levels are very low in DPD patients this parameter may unfortunately not be useful to differentiate between mild and severely affected individuals (Van Kuilenburg et al. 2004a).

We conclude that more investigations are necessary to elucidate possible pathogenic mechanisms behind the variable phenotype of DPD. We recommend thorough diagnostic workup of patients with the DPD biochemical phenotype beyond DPD in case the clinical course is suggestive of another disease or not consistent with clinical observations in DPD deficiency.

Compliance with Ethical Guidelines

All procedures followed were in accordance with the Helsinki Declaration of 1975, as revised in 2000.

Conflict of Interest

M. Fleger, J. Willomitzer, R. Meinsma, M. Alders, J. Meijer, R. C. M. Hennekam, A. B. P. van Kuilenburg and M. Huemer declare that they have no relevant conflict of interest.

Details of the Contributions of Individual Authors

M. Fleger, M. Huemer and A. B. P. van Kuilenburg designed the research and drafted the manuscript. R. Meinsma, M. Alders, J. Meijer and R. C. M. Hennekam performed the experiments and critically revised the manuscript. J. Willomitzer provided clinical data and revised the manuscript.

References

- Angelman H (1965) ‘Puppet’ children. A report of three cases. *Dev Med Child Neurol* 7:681–688
- Bakker HD, Rubio Gozalbo ME, Van Gennip AH (1994) Dihydropyrimidine dehydrogenase deficiency presenting with psychomotor retardation and ocular abnormalities. *J Inherit Metab Dis* 17:640–641
- Bakkeren JAJM, De Abreu RA, Sengers RCA, Gabreëls FJM, Maas JM, Reinier WO (1984) Elevated urine, blood and cerebrospinal fluid levels of uracil and thymine in a child with dihydropyrimidine dehydrogenase deficiency. *Clin Chim Acta* 140: 247–256
- Boyd SG, Harden A, Patton MA (1988) The EEG in early diagnosis of the Angelman (happy puppet) syndrome. *Eur J Pediatr* 147: 508–513
- Braakhekke JP, Renier WO, Gabreëls FJ, De Abreu RA, Bakkeren JA, Sengers RC (1987) Dihydropyrimidine dehydrogenase deficiency. Neurological aspects. *J Neurol Sci* 78:71–77
- Buiting K, Williams C, Horsthemke B (2016) Angelman syndrome – insights into a rare neurogenetic disorder. *Nat Rev Neurol* 12: 584–593
- Enns GM, Barkovich AJ, van Kuilenburg ABP (2004) Head imaging abnormalities in dihydropyrimidine dehydrogenase deficiency. *J Inherit Metab Dis* 27:513–522
- Fiumara A, van Kuilenburg ABP, Caruso U et al (2003) Dihydropyrimidine dehydrogenase deficiency and acute neurological presentation. *J Inherit Metab Dis* 26:407–409
- Van Gennip AH, van Bree-Blom EJ, Wadman SK, De Bree PK, Duran M, Beemer FA (1981) Liquid chromatography of urinary pyrimidines for the evaluation of primary and secondary abnormalities of pyrimidine metabolism. In: Hawk GL, Champlin PB, Hutton RF, Mol C (eds) *Biological/biomedical applications of liquid chromatography III, Chromatographic sciences series*, vol 18. Marcel Dekker, New York and Basel, pp 285–296
- Van Gennip AH, Abeling NGGM, Stroomer AEM, van Lenthe H, Bakker HD (1994) Clinical and biochemical findings in six patients with pyrimidine degradation defects. *J Inherit Metab Dis* 17:130–132
- van Kuilenburg ABP, Vreken P, Abeling NGGM et al (1999) Genotype and phenotype in patients with dihydropyrimidine dehydrogenase deficiency. *Hum Genet* 104:1–9
- van Kuilenburg ABP, Haasjes J, Richel DJ et al (2000a) Clinical implications of dihydropyrimidine dehydrogenase (DPD) deficiency in patients with severe 5-fluorouracil-associated toxicity: identification of new mutations in the DPD gene. *Clin Cancer Res* 6:4705–4712
- van Kuilenburg ABP, van Lenthe H, Tromp A, Veltman PCJ, van Gennip AH (2000b) Pitfalls in the diagnosis of patients with a partial dihydropyrimidine dehydrogenase deficiency. *Clin Chem* 46:9–17
- van Kuilenburg ABP, Meinsma R, Zoetekouw L, Van Gennip AH (2002) Increased risk of grade IV neutropenia after administration of 5-fluorouracil due to a dihydropyrimidine dehydrogenase deficiency: high prevalence of the IVS14+1g>a mutation. *Int J Cancer* 101:253–258
- van Kuilenburg ABP, Stroomer AEM, van Lenthe H, Abeling NGGM, van Gennip AH (2004a) New insights in dihydropyrimidine dehydrogenase deficiency: a pivotal role for beta-aminoisobutyric acid? *Biochem J* 379:119–124
- van Kuilenburg ABP, Meinsma R, Beke E et al (2004b) Beta-ureidopropionase deficiency: an inborn error of pyrimidine degradation associated with neurological abnormalities. *Hum Mol Genet* 13: 2793–2801

- van Kuilenburg ABP, Stroomer AEM, Abeling NGGM, van Gennip AH (2006) A pivotal role for beta-aminoisobutyric acid and oxidative stress in dihydropyrimidine dehydrogenase deficiency? *Nucleosides Nucleotides Nucleic Acids* 25:1103–1106
- van Lenthe H, van Kuilenburg ABP, Ito T et al (2000) Defects in pyrimidine degradation identified by HPLC-electrospray tandem mass spectrometry of urine specimens or urine-soaked filter paper strips. *Clin Chem* 46:1916–1922
- Yau EK, Shek CC, Chan KY, Chan AY (2004) Dihydropyrimidine dehydrogenase deficiency: a baby boy with ocular abnormalities, neonatal seizure and global developmental delay. *HK J Paediatr* 9:167–170