



Year: 2017

Clinic application of tissue engineered bronchus for lung cancer treatment

Tan, Qiang ; Liu, Ruijun ; Chen, Xiaoke ; Wu, Jingxiang ; Pan, Yinggen ; Lu, Shun ; Weder, Walter ;
Luo, Qingquan

Abstract: BACKGROUND Delayed revascularization process and substitute infection remain to be key challenges in tissue engineered (TE) airway reconstruction. We propose an "in-vivo bioreactor" design, defined as an implanted TE substitutes perfused with an intra-scaffold medium flow created by an extracorporeal portable pump system for in situ organ regeneration. The perfusate keeps pre-seeded cells alive before revascularization. Meanwhile the antibiotic inside the perfusate controls topical infection. **METHODS** A stage IIIA squamous lung cancer patient received a 5-cm TE airway substitute, bridging left basal segment bronchus to carina, with the in-vivo bioreactor design to avoid left pneumonectomy. Continuous intra-scaffold Ringer's-gentamicin perfusion lasted for 1 month, together with orthotopic peripheral total nucleated cells (TNCs) injection twice a week. **RESULTS** The patient recovered uneventfully. Bronchoscopy follow-up confirmed complete revascularization and reepithelialization four months postoperatively. Perfusate waste test demonstrated various revascularization growth factors secreted by TNCs. The patient received two cycles of chemotherapy and 30 Gy radiotherapy thereafter without complications related to the TE substitute. **CONCLUSIONS** In-vivo bioreactor design combines the traditionally separated in vitro 3D cell-scaffold culture system and the in vivo regenerative processes associated with TE substitutes, while treating the recipients as bioreactors for their own TE prostheses. This design can be applied clinically. We also proved for the first time that TE airway substitute is able to tolerate chemo-radiotherapy and suitable to be used in cancer treatment.

DOI: <https://doi.org/10.21037/jtd.2017.01.50>

Posted at the Zurich Open Repository and Archive, University of Zurich

ZORA URL: <https://doi.org/10.5167/uzh-146533>

Journal Article

Published Version

Originally published at:

Tan, Qiang; Liu, Ruijun; Chen, Xiaoke; Wu, Jingxiang; Pan, Yinggen; Lu, Shun; Weder, Walter; Luo, Qingquan (2017). Clinic application of tissue engineered bronchus for lung cancer treatment. *Journal of Thoracic Disease*, 9(1):22-29.

DOI: <https://doi.org/10.21037/jtd.2017.01.50>

Clinic application of tissue engineered bronchus for lung cancer treatment

Qiang Tan¹, Ruijun Liu¹, Xiaoke Chen¹, Jingxiang Wu², Yinggen Pan³, Shun Lu¹, Walter Weder⁴, Qingquan Luo¹

¹Shanghai Lung Cancer Center, Shanghai Chest Hospital Affiliated to Shanghai Jiao Tong University, Shanghai 200030, China; ²Department of Anesthesia, Shanghai Chest Hospital Affiliated to Shanghai Jiao Tong University, Shanghai 200030, China; ³Department of Plastic Surgery, Qidong People's Hospital, Qidong 226200, China; ⁴Clinic of Thoracic Surgeon, University Hospital Zurich, Zurich, Switzerland

Contributions: (I) Conception and design: Q Tan, W Weder; (II) Administrative support: Q Luo; (III) Provision of study materials or patients: S Lu, Y Pan, J Wu; (IV) Collection and assembly of data: Q Tan, R Liu, X Chen; (V) Data analysis and interpretation: Q Tan, S Lu; (VI) Manuscript writing: All authors; (VII) Final approval of manuscript: All authors.

Correspondence to: Prof. Qiang Tan, M.D. Shanghai Lung Cancer Center, Shanghai Chest Hospital Affiliated to Shanghai Jiao Tong University, West Huaihai Road, No. 241, Shanghai 200030, China. Email: dr_tanqiang@sina.cn.

Background: Delayed revascularization process and substitute infection remain to be key challenges in tissue engineered (TE) airway reconstruction. We propose an “*in-vivo* bioreactor” design, defined as an implanted TE substitutes perfused with an intra-scaffold medium flow created by an extracorporeal portable pump system for *in situ* organ regeneration. The perfusate keeps pre-seeded cells alive before revascularization. Meanwhile the antibiotic inside the perfusate controls topical infection.

Methods: A stage IIIA squamous lung cancer patient received a 5-cm TE airway substitute, bridging left basal segment bronchus to carina, with the *in-vivo* bioreactor design to avoid left pneumonectomy. Continuous intra-scaffold Ringer's-gentamicin perfusion lasted for 1 month, together with orthotopic peripheral total nucleated cells (TNCs) injection twice a week.

Results: The patient recovered uneventfully. Bronchoscopy follow-up confirmed complete revascularization and reepithelialization four months postoperatively. Perfusate waste test demonstrated various revascularization growth factors secreted by TNCs. The patient received two cycles of chemotherapy and 30 Gy radiotherapy thereafter without complications related to the TE substitute.

Conclusions: *In-vivo* bioreactor design combines the traditionally separated *in vitro* 3D cell-scaffold culture system and the *in vivo* regenerative processes associated with TE substitutes, while treating the recipients as bioreactors for their own TE prostheses. This design can be applied clinically. We also proved for the first time that TE airway substitute is able to tolerate chemo-radiotherapy and suitable to be used in cancer treatment.

Keywords: Trachea replacement; tissue engineering; *in-vivo* bioreactor; lung cancer treatment

Submitted Jan 07, 2017. Accepted for publication Jan 09, 2017.

doi: 10.21037/jtd.2017.01.50

View this article at: <http://dx.doi.org/10.21037/jtd.2017.01.50>

Introduction

Long-segment airway defect remains a challenge in clinic (1). Tissue engineering and regenerative medicine provide a promising solution (2-4). Classic TE technique is composed of two absolutely separated stages, namely, *in-vitro*

cell-scaffold three-dimensional (3D) culture and *in-vivo* TE substitute regenerative processes (5). Unfortunately, it has proven to be extremely difficult to reconstruct the capillary net inside the TE organ (6). Previous studies have demonstrated that implanted TE substitute get the

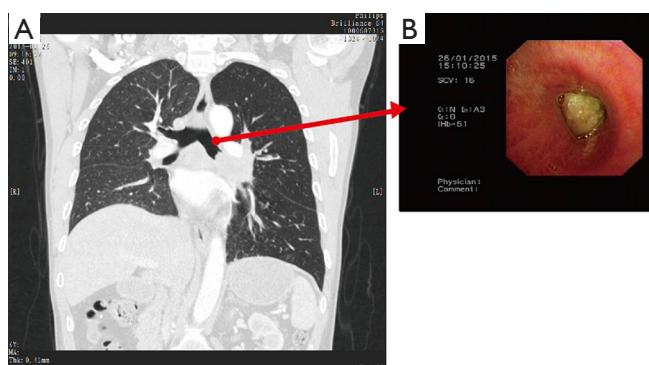

Figure 1 Preoperative tests. (A) Computed tomographic (CT) scan showed centrally located mass invading left main bronchus and enlarged subcarinal lymph node; (B) bronchoscopy demonstrated tumor totally occluded the left main bronchus 2 cm distal from carina.

nutrition initially from tissue fluid infiltration and finally from vessel in-growth from the surround normal tissue. The final revascularization process normally takes several weeks. The central part of the TE substitute suffers from ischemia at the early stage of implantation. The majority of pre-seeded cells will die and the regenerative niche deteriorates (7). Recent dispute in Prof. Paolo Macchiarini's work on TE trachea challenge the rationality of traditional tissue engineering technique application in TE airway reconstruction (8).

To deal with this technical problem, we designed an “*in-vivo* bioreactor” design defined as implanted TE airway substitutes perfused with intra-scaffold medium flow created by an extracorporeal portable pump system for *in situ* organ regeneration (9). In pilot tests, we demonstrated three main advantages of this design. Firstly, continuous medium perfusion keeps the pre-seeded cells alive before final revascularization; secondly, it functions as a cell re-seeding system whereby cells can be harvested and seeded into the implanted TE airway substitute through *in-vivo* bioreactor catheter similar to routine infusion; thirdly, various growth factors can be added into the perfusate as an efficient way to guarantee functional growth factors concentration inside the implanted TE airway (10,11).

In the clinical setting, lung cancer invading the airway is common with around 50% 5-year survival rate after a complete resection (12). TE airway application in lung cancer patients is controversial due to concerns of compromised regenerative process caused by adjuvant

chemo-radiotherapy that is essential in multidisciplinary treatment of lung cancer. Here, we present a late stage lung cancer patient who underwent left main bronchus resection, left upper lobectomy, and left lower superior segment resection. A 5-cm long TE left bronchus with the *in-vivo* bioreactor design was implanted to bridge the left lower basal segmental bronchus to the carina. Revascularization and reepithelialization were confirmed 4 months postoperatively, and the patient underwent chemo-radiotherapy without complications related to the implanted TE substitute.

Methods

The patient

A 57-year-old man who complained of coughing and dyspnea was referred to Shanghai Chest Hospital in January 2015. Computed tomographic (CT) scan showed a centrally located mass at the left upper lobe extending to the left main bronchus with obstructive pneumonia. Positron emission tomographic (PET) indicated subcarinal lymph nodes metastasis. Brain magnetic resonance imaging (MRI) excluded brain metastasis. Bronchoscope discovered that the tumor had invaded the left main bronchus 2 cm distal to the carina and completely occluded the lumen (*Figure 1*). The biopsy confirmed squamous lung cancer, stage IIIA. His situation deteriorated quickly, and the patient suffered from left-sided entire lung atelectasis and hemoptysis. The oncology multidisciplinary team (MDT) decided that the patient was neither suitable for chemotherapy nor radiotherapy. MDT informed the patient that without any treatment his life expectancy was less than 3 months and surgery remained the only choice. Lung function test showed FEV₁ 1.88 64% which indicates high risk for left pneumonectomy. The patient refused left pneumonectomy in fear of poor quality of life postoperatively. On February 5th, 2015, approved by Shanghai Chest Hospital Ethics Committees and with the patient's written informed consent, we decided to perform salvage surgery and used the TE airway substitute to preserve the left lower lobe when necessary.

TE airway substitute reconstruction

We chose porcine acellularized dermis matrix (ADM)

(Unitrump Biotech, Shanghai, China) as the biodegradable scaffold. A nitinol stent (MicroApproach Biotech, Shenzhen, China), 5 cm long and 2 cm in diameter, was enveloped between two layers of ADM to provide laterally rigid and longitudinally flexible characteristics to TE airway substitute. At the beginning of the operation, a 20-cm long, 0.5-cm wide skin strip along the chest incision was harvested. The skin was then cut into small pieces and dissociated into single cell suspension using the GentleMACS™ Dissociator (Miltenyi Biotec, Cologne, Germany). The cell suspension, mainly keratinocytes, was seeded onto the inner surface of the TE airway substitute 1 hour before the implantation (*Figure 2*).

Operation process

Anesthesia and thoracotomy were performed as per routine. The left upper lobe, lower superior segment, and left main bronchus were resected with negative margins at both bronchus sections. The 5 cm long TE left bronchus substitute was implanted to bridge the left lower basal segmental bronchus to the carina. Two PORT-A-CATH (Smiths Medical, London, UK) catheters were inserted into the TE airway substitute between the two ADM layers. The ends of the catheters were pulled out of the thorax and connected to two ports embedded subcutaneously on the left side of chest wall (*Figure 2*). The two anastomoses were then covered with intercostal muscle flap. No air leakage was found during lung inflation with saline filling the thorax. We finally performed lymphadenectomy before closing the chest.

Right after the operation two infusion sets, controlled by two ambulatory infusion peristaltic pumps respectively (Ace Medical Co. Ltd., Seoul, Korea), were connected to the subcutaneous ports. One pump delivered Ringer's solution with 100 ug/mL gentamicin continuously into the TE substitute while the other pump removed the waste. The speed of both pumps was adjusted to 10 mL/hour.

Postoperative treatment

The patient was transferred to the ICU after the operation and extubated the next morning. The patient breathed spontaneously and X-ray showed that the left basal segment

was well inflated. The continuous Ringer's-gentamicin perfusion lasted for 1 month. On the third postoperative day, we harvested 20 cc blood and isolated total nucleated cells (TNCs) with Res-Q™ 60 BMC (Cesca Therapeutics Inc., Rancho Cordova, CA, USA). The TNCs ($0.9\text{--}1.3 \times 10^8$) were injected directly into the implanted TE substitute through the PORT-A-CATH system. Perfusion was paused for 2 hours for TNCs to adhere to the scaffold. The TNCs injection was performed twice a week, namely on every Monday and Thursday lasting for 1 month.

Perfusate waste angiogenesis growth factor test

Perfusate waste were collected every 4 hours and angiogenesis factors were measured by multiplex enzyme-linked immunosorbent assay (ELISA) with Ciraplex™ technology (Aushon BioSystems, Billerica, MA, USA). Ciraplex™ technology is antibody array based detection system that uses chemiluminescence to detect proteins at pg/mL concentrations.

The multiplex ELISAs were performed according to the manufacturer's instructions. Briefly, 50 µL calibration standards or samples were applied to the ELISA plates, which were pre-washed and dried using absorbent paper. After a 2-hour incubation at room temperature on a horizontal orbital micro-plate shaker at 300 rpm and a thorough wash using wash buffer, 50 µL biotinylated antibody reagent was applied to each well of the ELISA plate and incubated for an additional 30 minutes using the same condition. Then, these plates were washed four more times using wash buffer. Streptavidin-HRP reagent (50 µL) was added to each well and incubated for 30 minutes at room temperature at 200 rpm before processing to be imaged using the Cira CCD imaging system and data analyzed using the Cirasoft array analyst software.

Results

The patient recovered uneventfully and was transferred to the normal ward 1 week after the operation. He continued with rehabilitation and spirometry showed 10% lung function improvement versus the preoperative baseline. The patient was discharged 1 month after the surgery and was followed up in outpatient department.

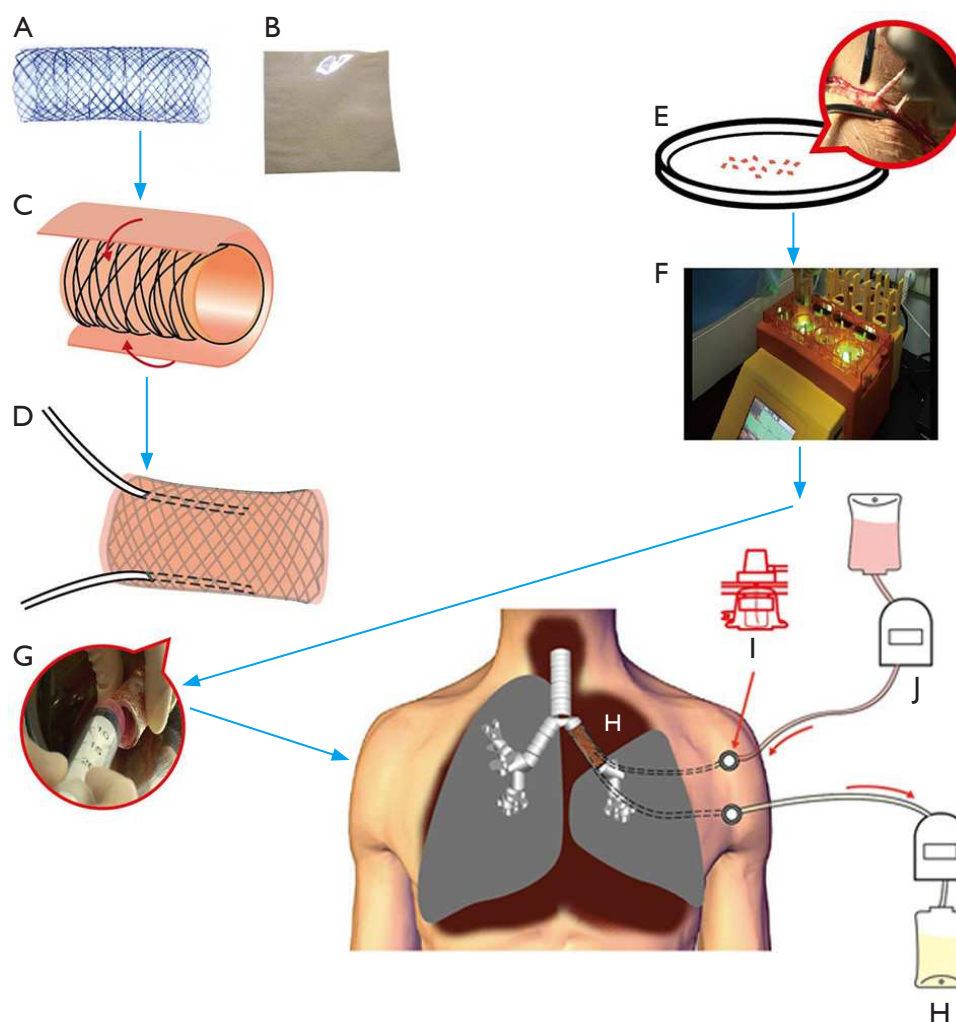

Figure 2 Tissue engineered (TE) airway substitute reconstruction and implantation with *in-vivo* bioreactor design. (A) Nitinol stent, 5 cm long and 2 cm in diameter; (B) porcine acellularized dermis matrix (ADM); (C) enveloped nitinol stent with two layers ADM to form TE airway substitute; (D) inserted two PORT-A-CATH catheters between two layers ADM of TE airway substitute; (E) skin strip harvested along chest incision and cut into small pieces; (F) GentleMACS™ Dissociator dissociated skin into single cell suspension; (G) seeded single cell suspension onto TE trachea substitute inner surface 1 hour before implantation; (H) TE airway substitute bridged left lower basal segmental bronchus to the carina; (I) PORT-A-CATH catheters were connected to two subcutaneously implanted ports that connected through needles to two ambulatory infusion peristaltic pumps respectively; (J) one pump delivered Ringer's solution with 100 µg/mL gentamicin continuously into the TE substitute while the other removed the waste. Both speeds were adjusted to 10 mL/hour.

Bronchoscopy was then checked at 2 weeks, 1 month, 2, 3 and 4 months postoperatively. A revascularization process together with gradual biodegradation of the ADM scaffold was observed through video analysis of the TE airway substitute surface changing. Fully reepithelialization of the TE substitute was confirmed through biopsy 4 months postoperatively (Figure 3).

The histology result confirmed stage IIIA squamous lung cancer. Six months after the operation, CT showed mediastinal lymphonodi implicative to lung cancer relapse. The patient refused both endobronchial ultrasonography (EBUS) and mediastinoscope to confirm the diagnosis. We persuaded him to take two cycles of DP (docetaxol + cisplatin) chemotherapy and 30 Gy radiotherapy. However

adjuvant chemo-radiotherapy had to be stopped due to the patient's severe vomiting. The patient subsequently insisted on taking epidermal growth factor receptor EGFR tyrosine kinase inhibitor, Tarcevo 150 mg q.d., although PCR test failed to find EGFR mutation. The patient eventually died of lung cancer relapse 13 months postoperatively without complications related to the TE substitute.

Perfusate waste angiogenesis growth factor test

Various GFs were founded in the collected perfusate waste, including human promote angiogenin-2 (hAng-2), human alkaline fibroblast growth factor (hFGF)-basic, human heparin combined with epidermal growth factor (hHB-EGF), human hepatocyte growth factor (hHGF), human platelet-derived growth factor-BB (hPDGF-BB), human vascular endothelial growth factor (hVEGF), human placental growth factor (hPIGF). We failed to found human vascular endothelial growth factor C (hVEGF-C) in the perfusate.

Discussion

Airway reconstruction remains a challenge mainly due to two obstacles (13,14). First, the airway is open to the air full of bacteria that invade and grow in the substitute much faster than normal cells do. Any prosthesis with perfect biocompatibility will also make it susceptible to bacterial infection that might lead to lethal pneumonia and stimulate granulation tissue overgrowth obstructing the airway (15). Second, the trachea and bronchus are supplied with a network of small vessels inaccessible to direct revascularization through vessel anastomosis. Animal studies have demonstrated that even immediate autologous orthotropic trachea replacement longer than 2 cm is bound to fail, despite the fact that the fresh autograft substitute is far more physiological than any possible tracheal substitute (16).

The tissue engineering airway reconstruction technique also has to overcome these two obstacles. In our *in-vivo* bioreactor case, infection was controlled by a continuous Ringer's-gentamicin perfusion inside the implanted TE trachea substitute. We hypothesis that it might maintain temporary survival of pre-seeded keratinocytes that might function temporary as the epithelial layer to

prevent bacterial invasion and control granulation tissue regeneration. Without a suitable monitoring method, our results did not show direct evidence of keratinocyte survival and function. A successful revascularization and reepithelialization process without infection or granulation tissue overgrowth indicates the role of pre-seeded keratinocyte.

In-vivo bioreactor design also realized repeated cell seeding after TE substitute implantation. The traditional tissue engineering technique was composed of two absolutely separated stages. The first stage is *in-vitro* substitute 3D culture that is often realized in various kinds of bioreactors mimicking the *in vivo* regenerative niche (17). Ironically, our knowledge of tissue regeneration was too limited to prevent cell dedifferentiation *in vitro* (18). The next stage is regarded as the TE substitute *in-vivo* regeneration phase after implantation. During this stage, implanted TE substitute will go through regenerative and revascularization processes to become compatible to the recipient. The final regenerated tissue proved to be a hybrid of pre-seeded cells and *in situ* regenerative cells (19). This fact challenges the necessity to create a perfect TE substitute with various kinds of cells to maintain the 3D organization associated with normal organ structure. It might be more efficient and feasible to implant cells repeatedly together with various growth factors to take advantage of and even boost the nature regenerative capability. In our case, we use *in-vivo* bioreactor design to combine the two stages and treat the recipient himself as a bioreactor for his own TE left main bronchus reconstruction. Previous studies proved the effect of bone marrow stromal cells (BMSCs) in TE airway reconstruction, either harvested from bone marrow or periphery blood (20). In our study we choose periphery blood originated BMSC, considering that it is much more easier to collect repeatedly. We did not try to isolate and proliferate BMSCs *in vitro* with the concern of limited numbers and quickly dedifferentiation. Instead, we use TNCs with the view to creating synergy amongst them. Various angiogenesis growth factors were found in the perfusate waste. Since we use Ringer's-gentamicin without any growth factor supplements as inlet perfusate, these angiogenesis growth factors should be mainly secreted by re-seeded cells in the ischemia niche of implanted TE trachea substitute. The secretion of growth factors is a

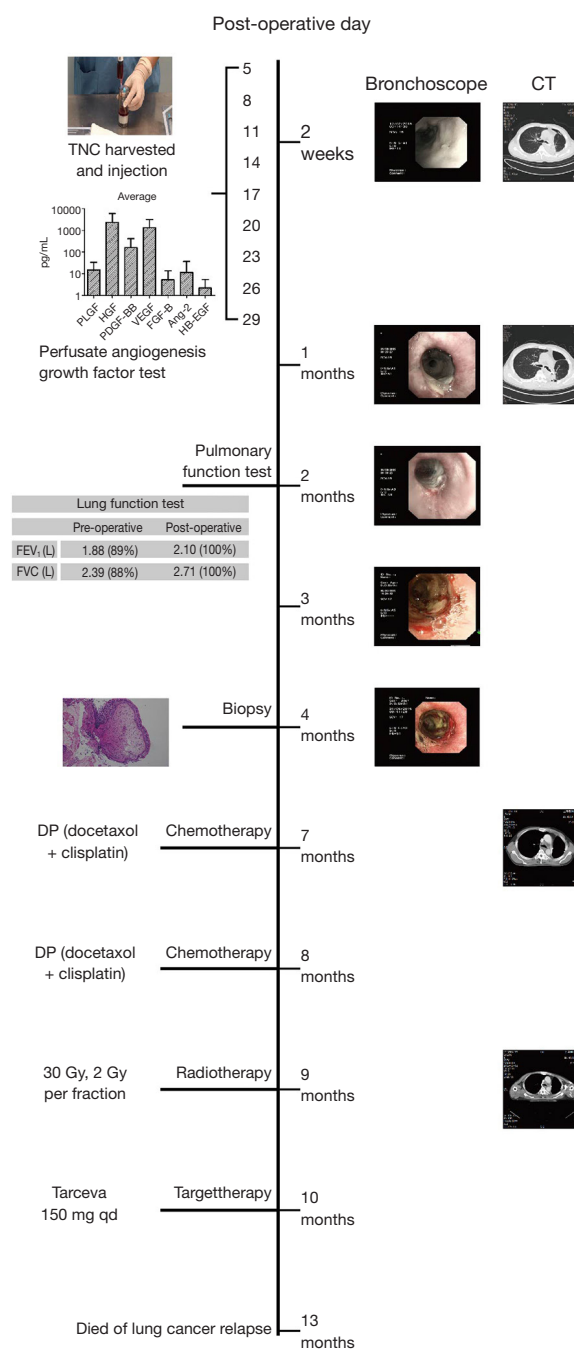

Figure 3 Post-operative treatment. Total nucleated cells (TNCs) ($0.9\text{--}1.3 \times 10^8$) were harvested with Res-QTM 60 BMC and injected into implanted tissue engineered (TE) airway substitute for 9 times. Perfusate wastes were collected every 4 hours and various growth factors were demonstrated. Bronchoscopy follow-up proved a revascularization process together with gradual biodegradation of the ADM scaffold. Biopsy at 4-month postoperatively showed TE airway substitute reepithelialized with ciliary epithelium. Computed tomographic (CT) follow-up demonstrated left lung well inflation and lung function test showed FEV₁ and FVC 10% improvement postoperatively. Six months postoperative follow-up showed mediastinal lymphadenectasis. Two cycles of DP (docetaxol + cisplatin) chemotherapy and 30 Gy radiotherapy were performed and had to stop due to severe vomiting. The patient insisted to take epidermal growth factor receptor (EGFR) tyrosine kinase inhibitor although PCR test failed to find *EGFR* mutation. The patient died of lung cancer relapse 13 months postoperatively without complications related to the TE substitute.

circumstantial evidence of re-seeded cell's contribution to the regeneration of TE trachea substitute.

In lung cancer treatment, lobectomy provides lower postoperative morbidity, lower mortality and better survival results than pneumonectomy for stage AIII patients (21). The lobectomy patients recover quickly and are able to undergo adjuvant chemo-radiotherapy, which is often not tolerated by pneumonectomy patients. For TE airway substitute to be widely applied in lung cancer treatment, evidence must be produced that it does not undermine adjuvant chemo-radiotherapy treatment. Our case is the first TE substitute implantation patient who survived chemo-radiotherapy. This fact indicates a complete left main bronchus regeneration perfectly integrated to normal airway tissue.

Conclusions

Our work proves the possibility of *in-vivo* bioreactor design to be used in airway reconstruction. It modified the traditional TE technique by integrating the *in-vitro* and *in-vivo* stages and treating the recipient as a bioreactor of his own TE airway regeneration. To the best of our knowledge, this is the first report of a TE airway patient tolerating chemo-radiotherapy.

Acknowledgements

Funding: This work was supported by the National Natural Science Foundation of China (grant numbers 81371702, 2014); and the Chinese Ministry of Science and Technology Sino-Swiss International Collaboration project (grant numbers DFG31320, 2012).

Footnote

Conflicts of Interest: The authors have no conflicts of interest to declare.

Ethical Statement: The study was approved by Shanghai Chest Hospital Ethics Committees of No. KS1471 and written informed consent was obtained from all patients.

References

1. Ch'ng S, Wong GL, Clark JR. Reconstruction of the

- trachea. *J Reconstr Microsurg* 2014;30:153-62.
2. Gonfiotti A, Jaus MO, Barale D, et al. The first tissue-engineered airway transplantation: 5-year follow-up results. *Lancet* 2014;383:238-44.
3. Jungebluth P, Alici E, Baiguera S, et al. Tracheobronchial transplantation with a stem-cell-seeded bioartificial nanocomposite: a proof-of-concept study. *Lancet* 2011;378:1997-2004.
4. Macchiarini P, Jungebluth P, Go T, et al. Clinical transplantation of a tissue-engineered airway. *Lancet* 2008;372:2023-30.
5. Langer R, Vacanti JP. Tissue engineering. *Science* 1993;260:920-6.
6. Miller JS, Stevens KR, Yang MT, et al. Rapid casting of patterned vascular networks for perfusable engineered three-dimensional tissues. *Nat Mater* 2012;11:768-74.
7. Jungebluth P, Haag JC, Sjöqvist S, et al. Tracheal tissue engineering in rats. *Nat Protoc* 2014;9:2164-79.
8. Paolo Macchiarini is not guilty of scientific misconduct. *Lancet* 2015;386:932.
9. Tan Q, Steiner R, Heostrup SP, et al. Tissue-engineered trachea: history, problems and the 546 future. *Eur J Cardiothorac Surg* 2006;30:782-6.
10. Tan Q, Steiner R, Yang L, et al. Accelerated 548 angiogenesis by continuous medium flow with vascular endothelial growth factor inside tissue-549 engineered trachea. *Eur J Cardiothorac Surg* 2007;31:806-11.
11. Tan Q, El-Badry A, Contaldo C, et al. The effect of perfluorocarbon-based artificial oxygen carriers on tissue-engineered trachea. *Tissue Eng* 2009;15:2471-80.
12. Yokoi K, Taniguchi T, Usami N, et al. Surgical management of locally advanced lung cancer. *Gen Thorac Cardiovasc Surg* 2014;62:522-30.
13. Grillo HC. The history of tracheal surgery. *Chest Surg Clin N Am* 2003;13:175-89.
14. Delaere P, Vranckx J, Verleden G, et al. Tracheal allotransplantation after withdrawal of immunosuppressive therapy. *N Engl J Med* 2010 ;362:138-45.
15. Delaere PR, Van Raemdonck D. Trachea replacement *J Thorac Dis* 2016;8:S186-96.
16. Behrend M, Kluge E. The fate of homograft tracheal transplants in sheep. *World J Surg* 2008;32:1669-75.
17. Rennert RC, Sorkin M, Wong VW, et al. Organ-level tissue engineering using bioreactor systems ad stem cells: implications for transplant surgery. *Curr Stem Cell Res Ther* 2014;9:2-9.
18. Villa-Diaz LG, Ross AM, Lahann J, et al. Concise review: The evolution of human pluripotent stem cell culture:

- from feeder cells to synthetic coatings. *Stem Cells* 2013;31:1-7.
19. Tilkorn DJ. Angiogenesis, cell differentiation and cell survival in tissue engineering and cancer research. *GMS Interdiscip Plast Reconstr Surg DGPW* 2015;4:Doc08.
20. Seguin A, Baccari S, Holder-Espinasse M, et al. Tracheal regeneration: evidence of bone marrow mesenchymal stem cell involvement. *J Thorac Cardiovasc Surg* 2013;1297-1304.e2.
21. Martinod E, Radu DM, Chouahnia K, et al. Human transplantation of a biologic airway substitute in conservative lung cancer surgery. *Ann Thorac Surg* 2011;91:837-42.

Cite this article as: Tan Q, Liu R, Chen X, Wu J, Pan Y, Lu S, Weder W, Luo Q. Clinic application of tissue engineered bronchus for lung cancer treatment. *J Thorac Dis* 2017;9(1):22-29. doi: 10.21037/jtd.2017.01.50