



**University of
Zurich**^{UZH}

**Zurich Open Repository and
Archive**

University of Zurich
University Library
Strickhofstrasse 39
CH-8057 Zurich
www.zora.uzh.ch

Year: 2017

Vascular malformations - therapeutic options

Clemens, Robert

Posted at the Zurich Open Repository and Archive, University of Zurich

ZORA URL: <https://doi.org/10.5167/uzh-151580>

Conference or Workshop Item

Published Version

Originally published at:

Clemens, Robert (2017). Vascular malformations - therapeutic options. In: Leipzig Interventional Course, Leipzig, 24 January 2017 - 27 January 2017, s.n..



Vascular malformations – therapeutic options

Robert K. Clemens, MD

Clinic for Angiology

University Hospital Zürich



UniversitätsSpital
Zürich

Disclosure

Speaker name:

Robert K. Clemens

I have the following potential conflicts of interest to report:

- ☐ Consulting
- ☐ Employment in industry
- ☐ Stockholder of a healthcare company
- ☐ Owner of a healthcare company
- ☐ Other(s)

- ☒ I do not have any potential conflict of interest

Terminology

- «Cavernous hemangioma» > Venous malformation
- «Cystic hygroma» > Lymphatic malformation
- Term «Hemangioma» misused (71.3%)
- Chance of wrong treatment in 20.3% of cases

Imaging



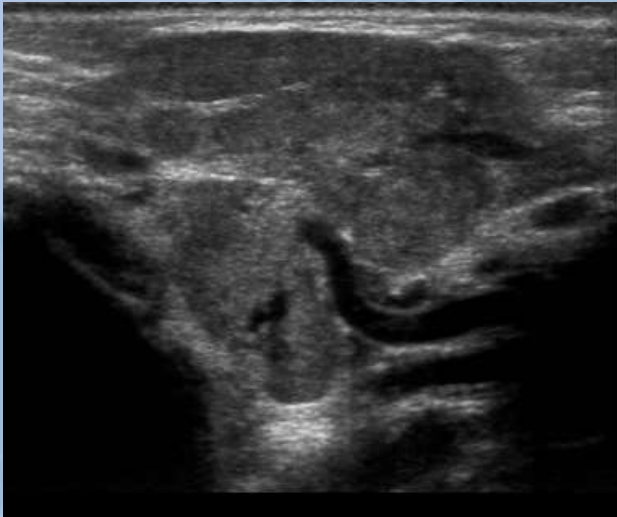

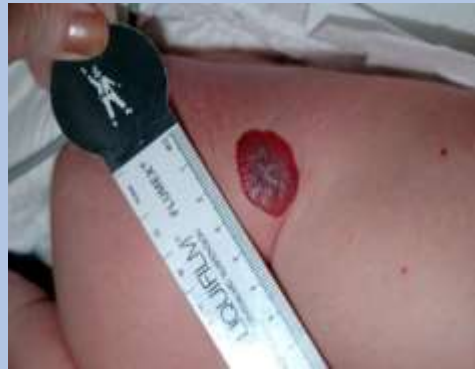

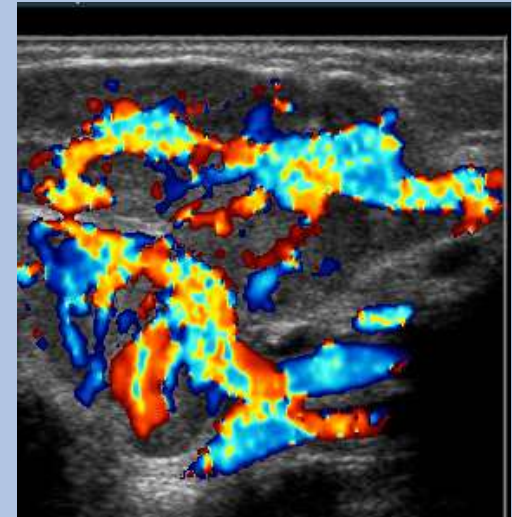

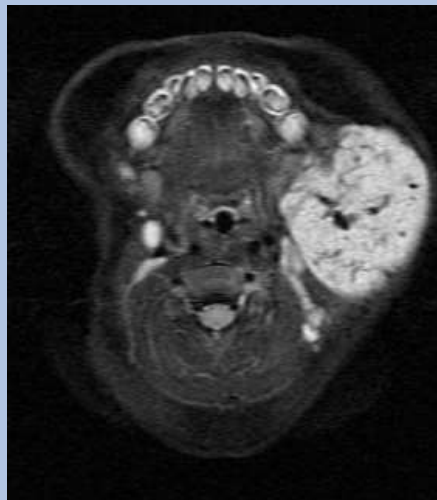

MRI: T2-weighted fat-sat.



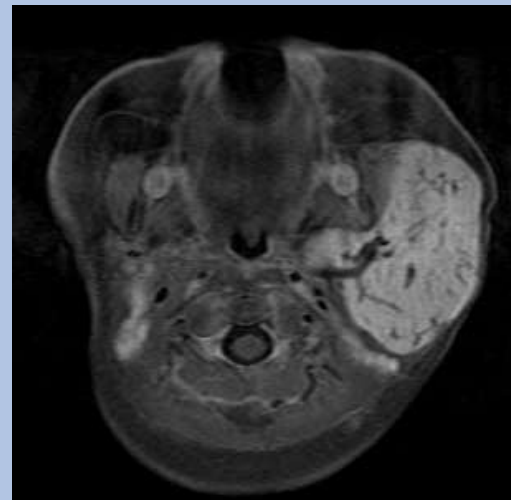

T1-weighted image post KM



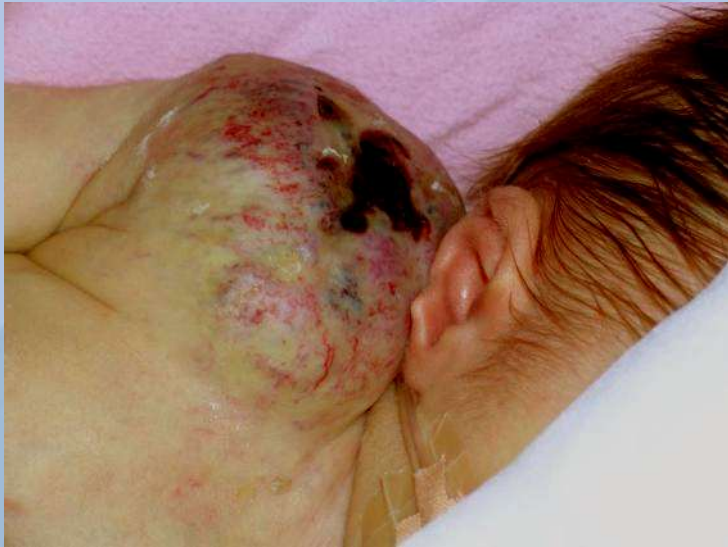

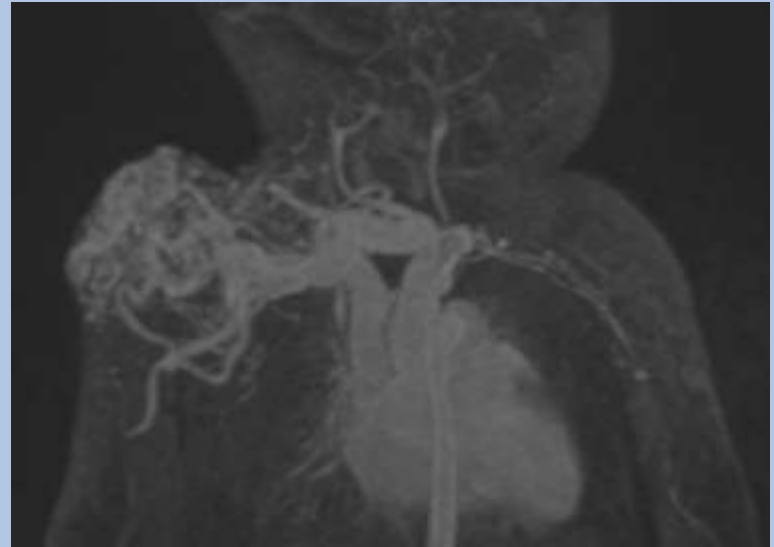

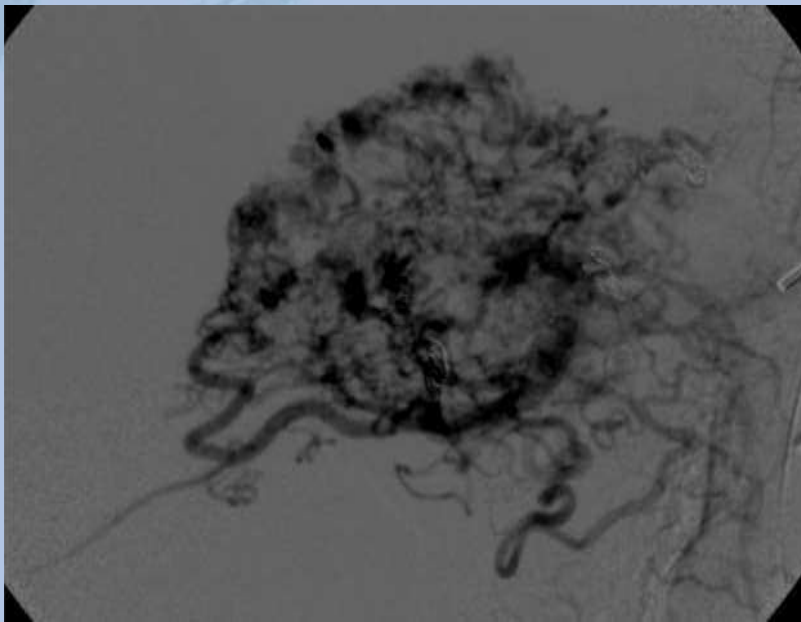

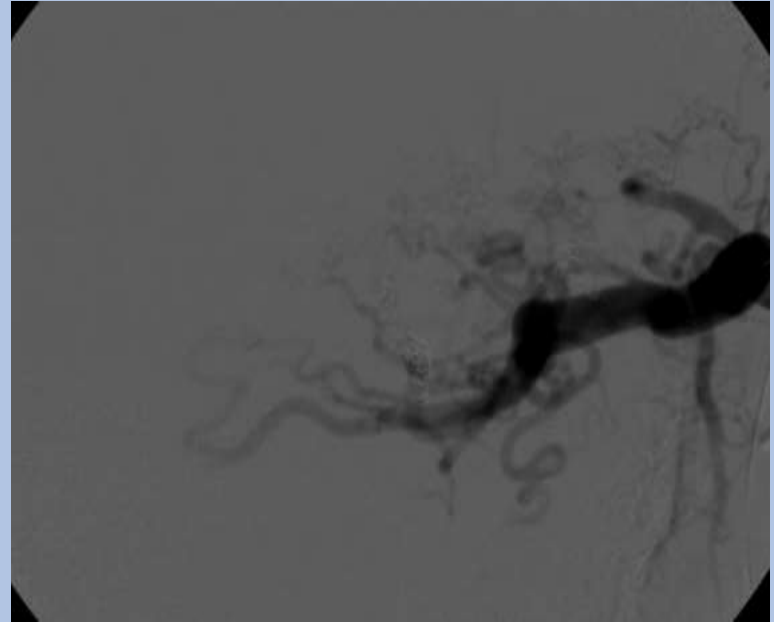

Venous Malformation

- Most frequent slow flow malformation
- Congenital (often seen at birth)
- 90% with cutaneous involvement with bluish appearance of cutaneous lesions
- Somatic mutation (except GVM and cutaneomucosal venous malformations)

Risk of Progression in VM



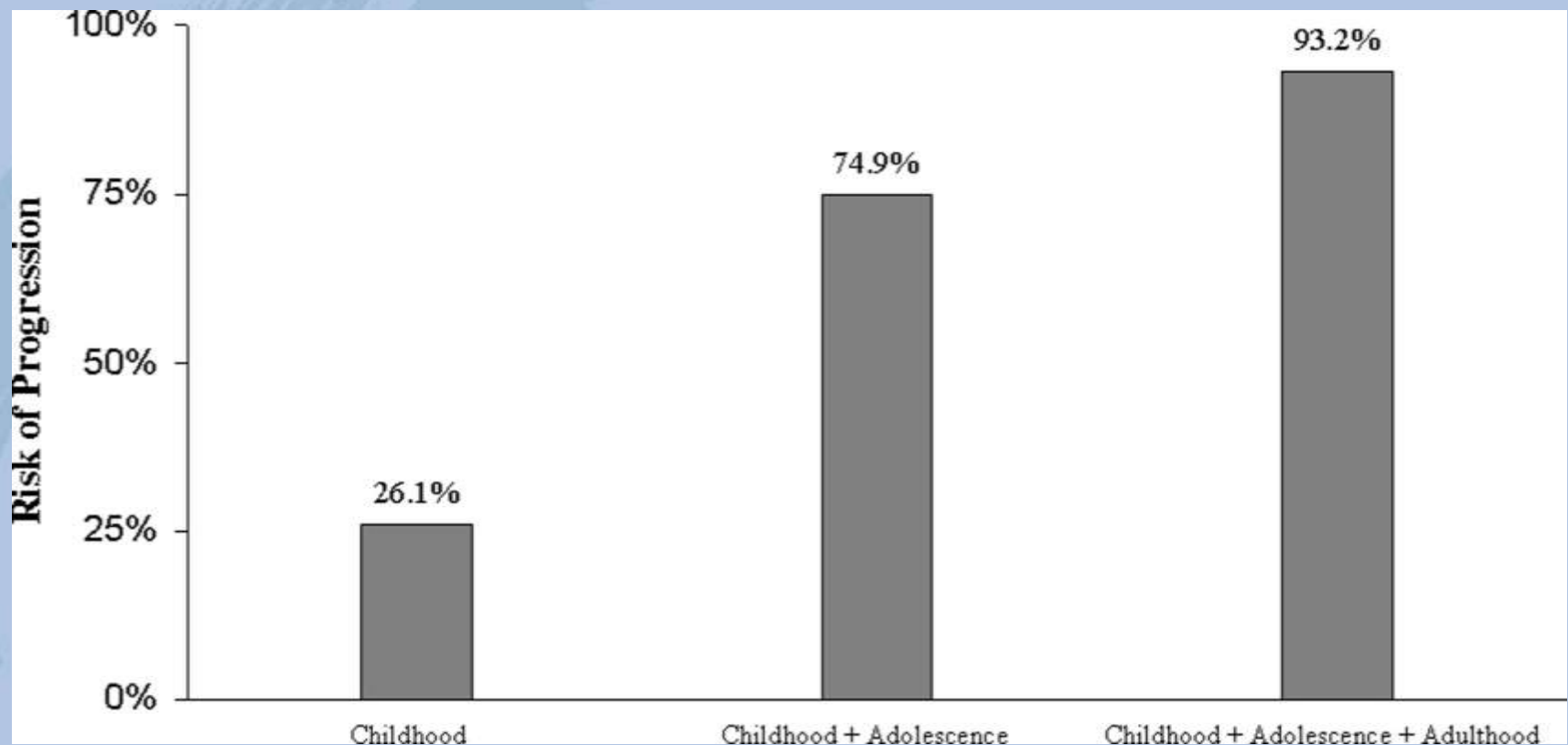

HASSANEIN AH, MULLIKEN JB, FISHMAN SJ ET AL. VENOUS MALFORMATION: RISK OF PROGRESSION DURING CHILDHOOD AND ADOLESCENCE. ANN PLAST SURG. 2012 FEB;68(2):198-201.

Venous Malformation



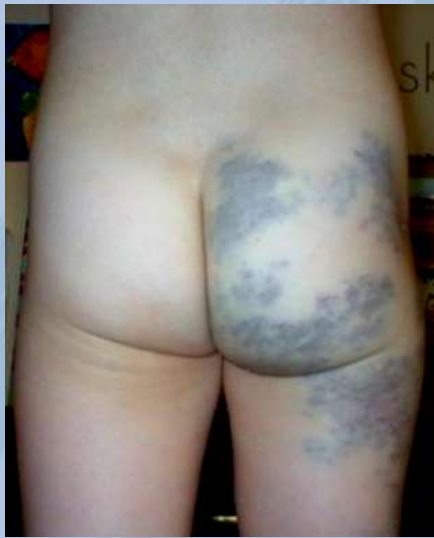

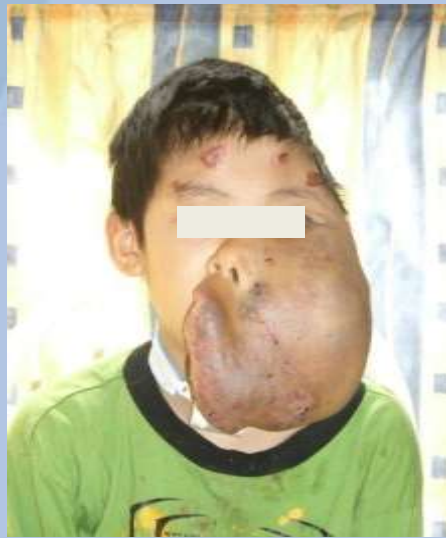

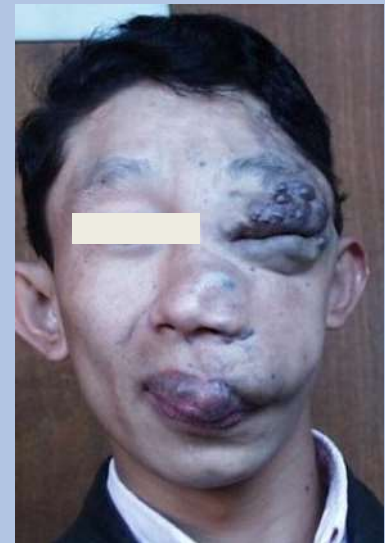

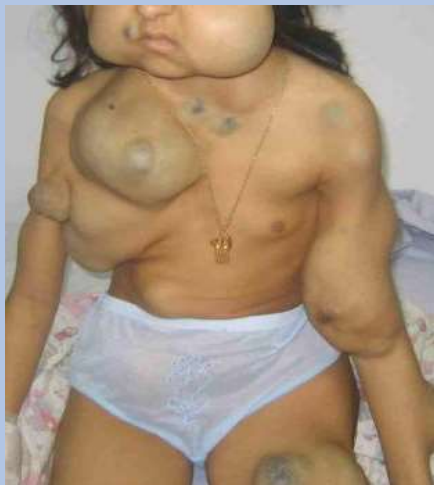

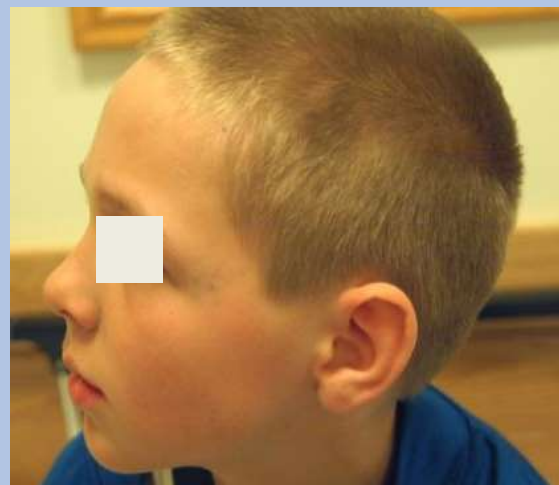

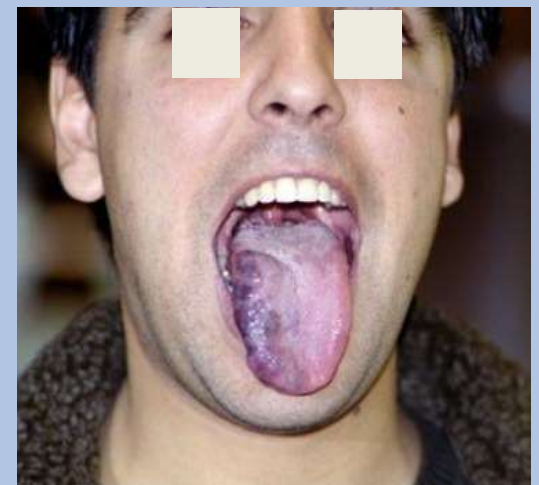

Imaging features

- **MRI:**

- Phleboliths
- Thin membranes
- Fluid filled spaces
- Fluid-Fluid levels

- **US:**

- Compressible
- Slow venous flow, if any



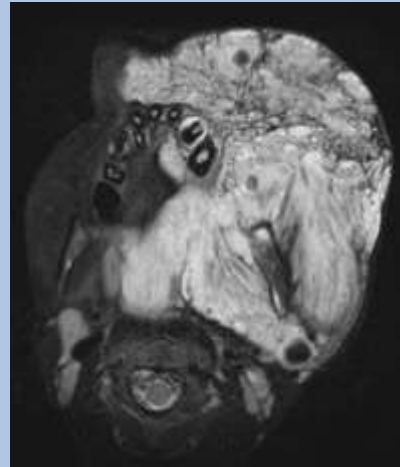

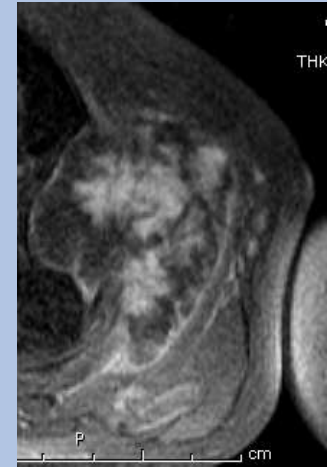

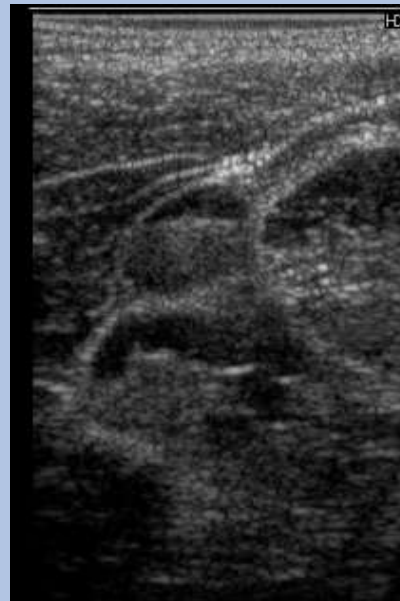

Treatment with Sclerotherapy

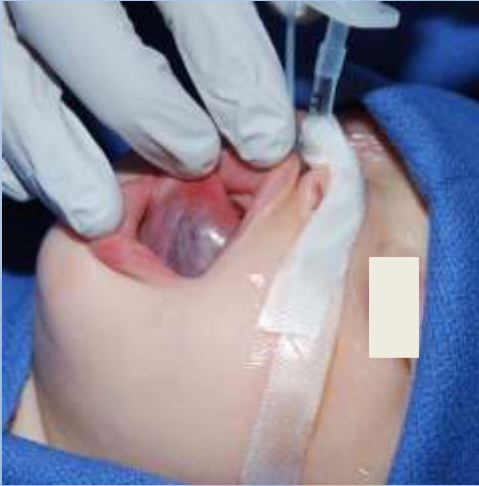

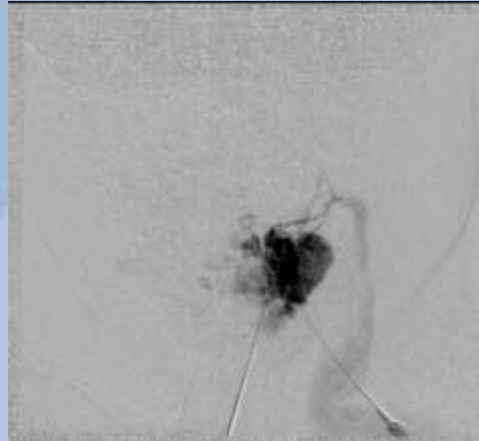

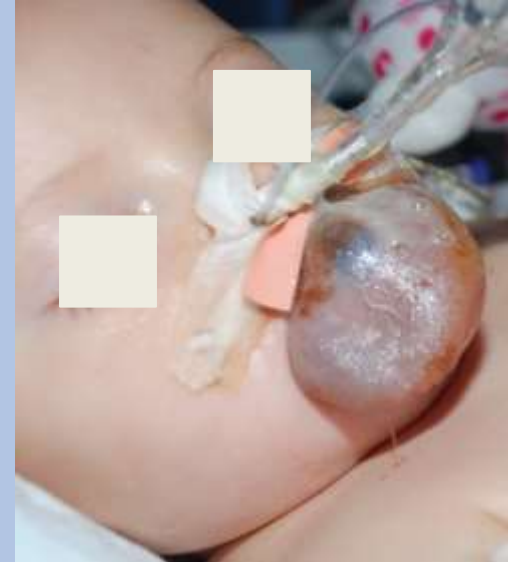

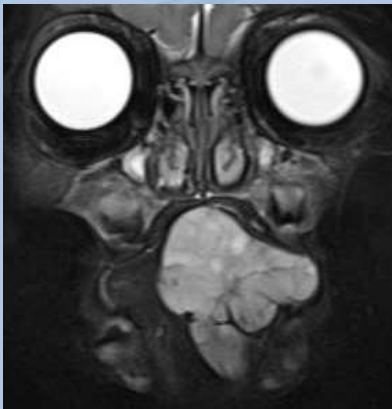

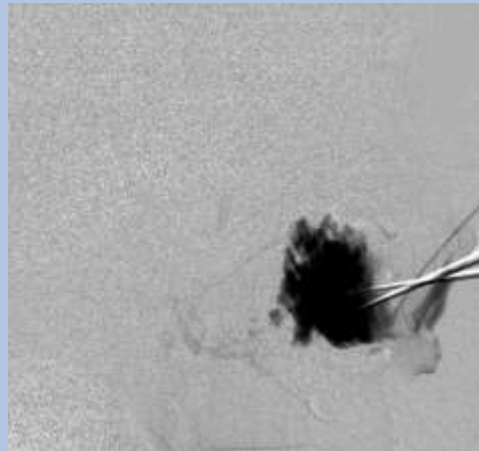

2 YOF with multiple VMs including large tongue lesion.

1st procedure: STS 5 mL, ETOH 3 mL

Lymphatic Malformation

- Abnormal development of the lymphatic vessels
- Common sites: neck, axilla, and pelvis
- Three subtypes:
 - Microcystic, macrocystic, combined
- Intermittent swelling:
 - Intralesional bleeding, Infection, systemic illnesses



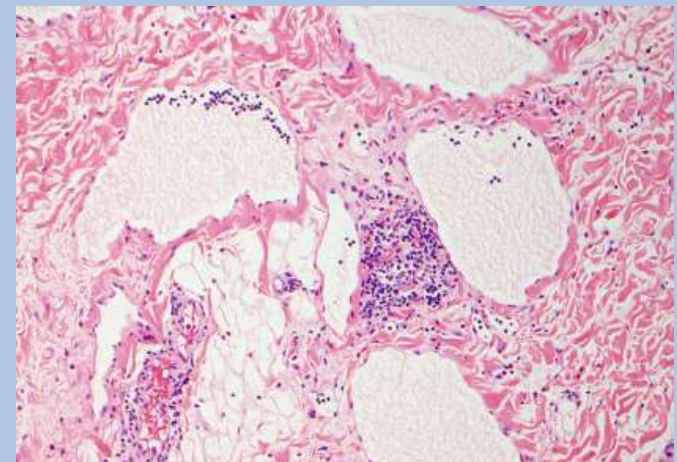

Macrocystic Lymphatic Malformation

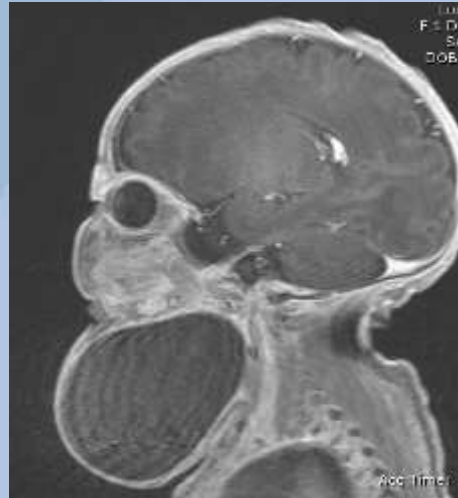

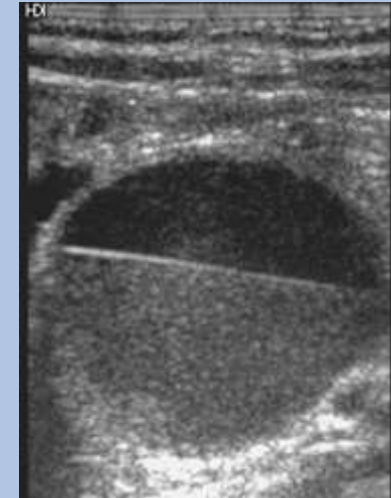

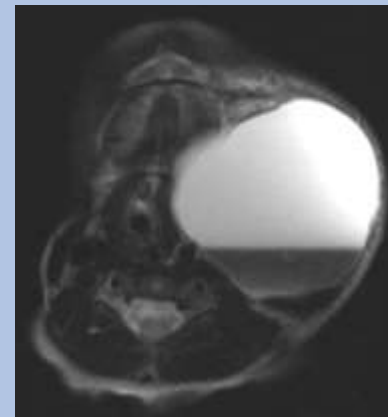

Treatment



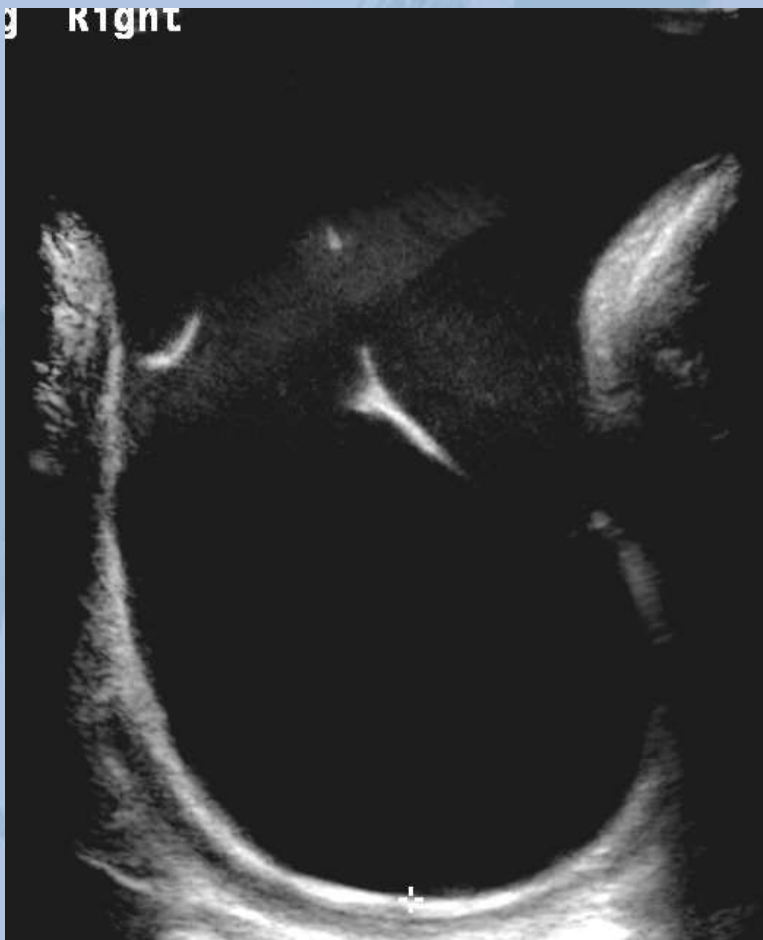

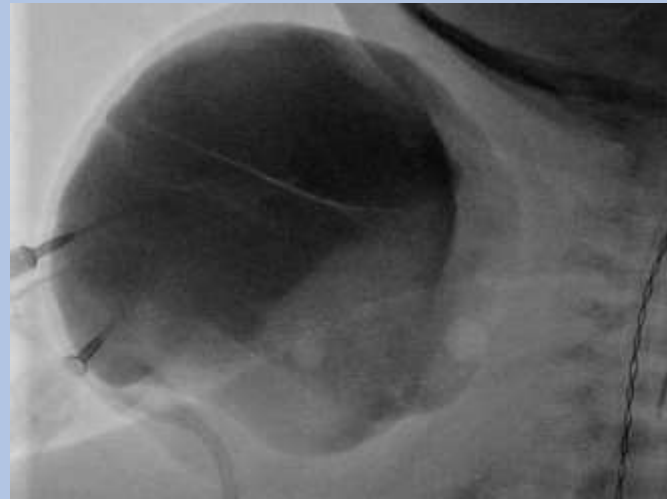

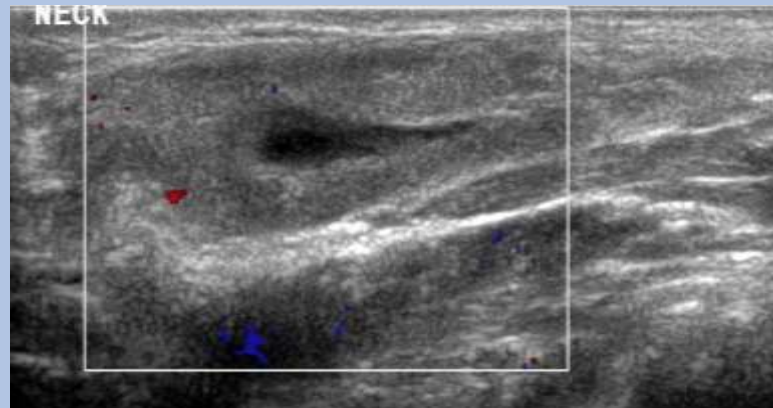

Sclerotherapy: Doxycycline, Ethanol

Microcystic Lymphatic Malformation

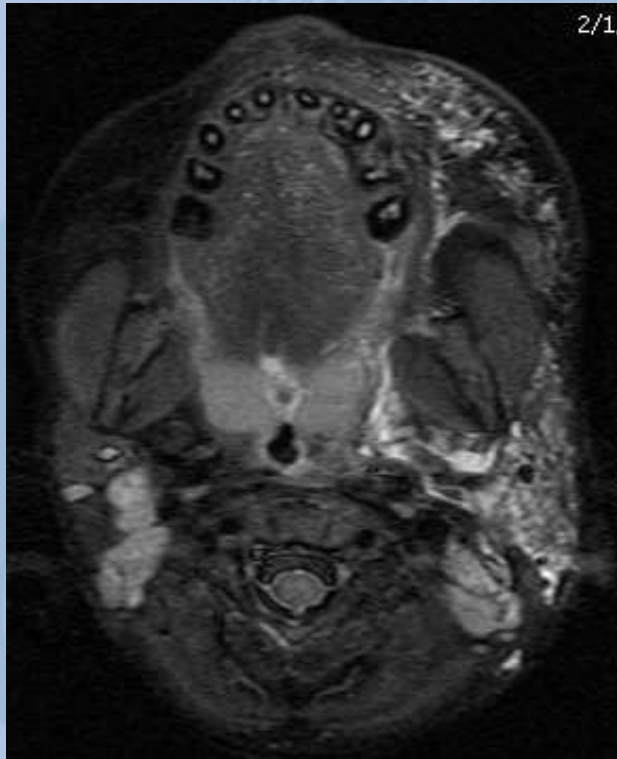

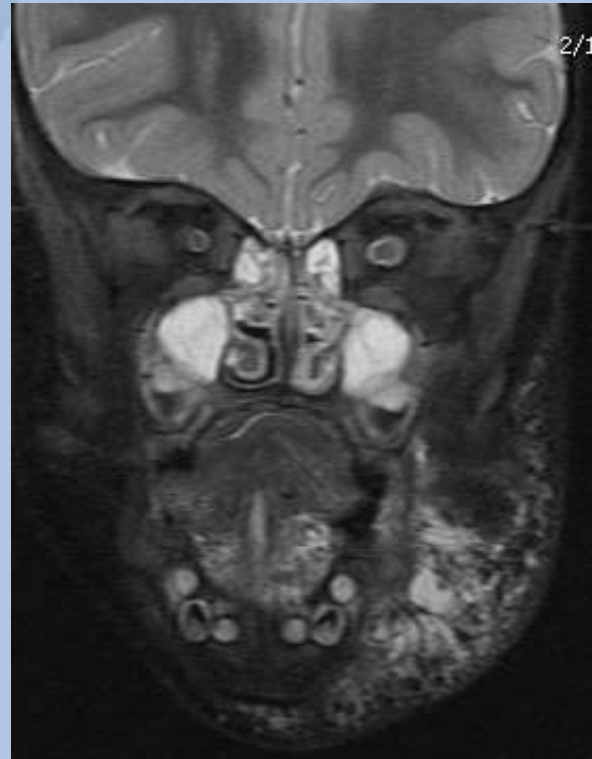

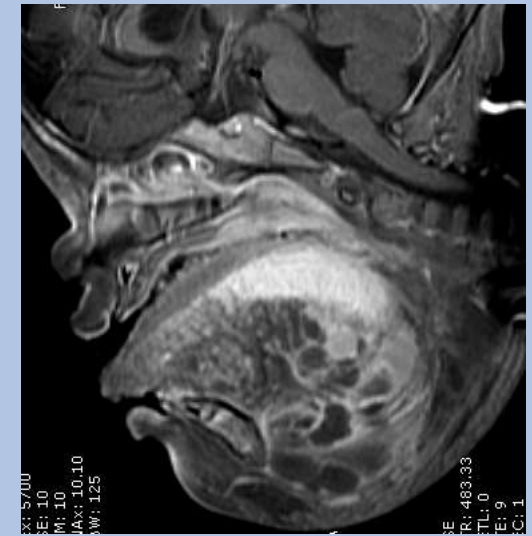

Sclerotherapy: Bleomycin, Doxycycline, Ethanol

Arteriovenous Malformation (AVM)

Four clinical stages (Schobinger):

1. Quiescent
2. Expansion
3. Destruction (ulceration, bleeding and pain)
4. High outflow heart failure (rare)



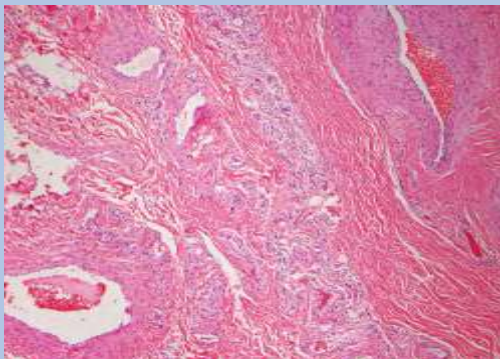

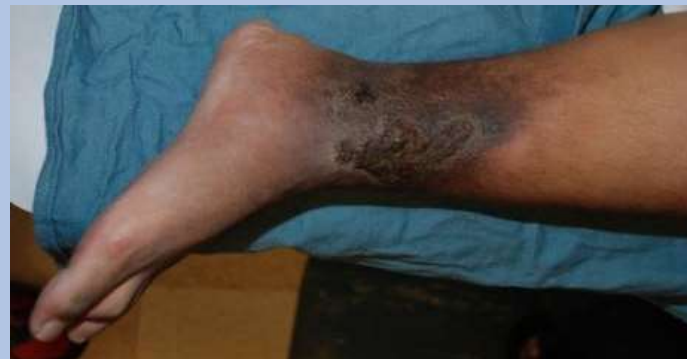

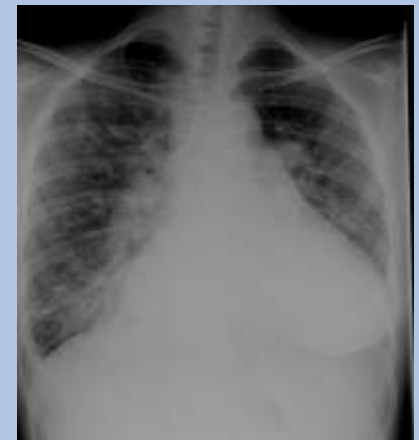

Arteriovenous Malformation (AVM)



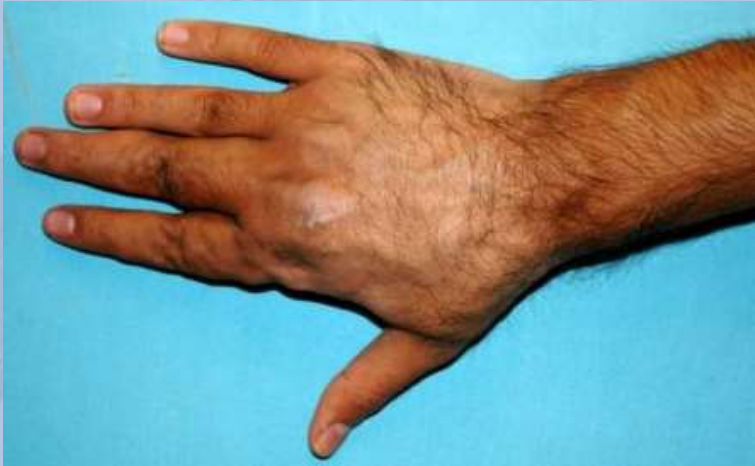

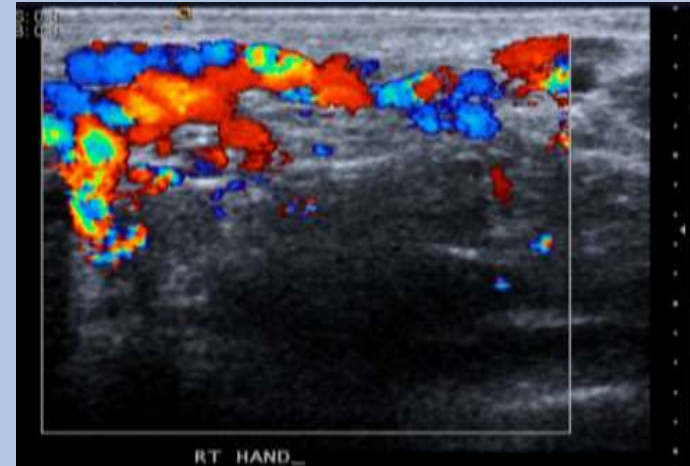

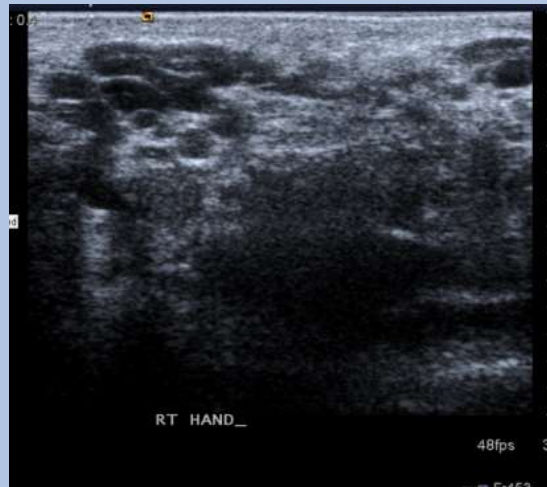

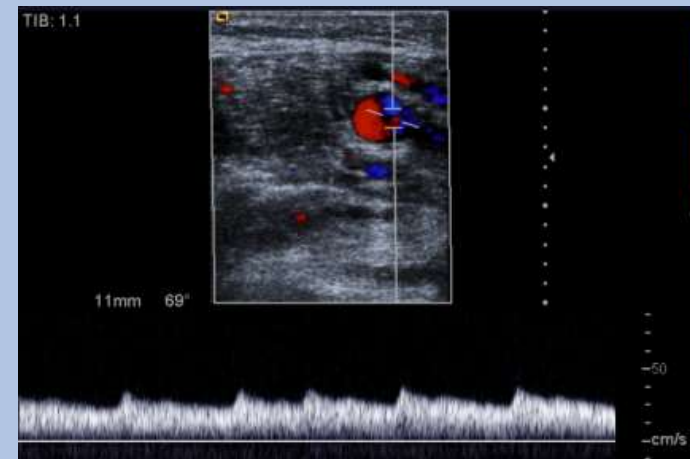

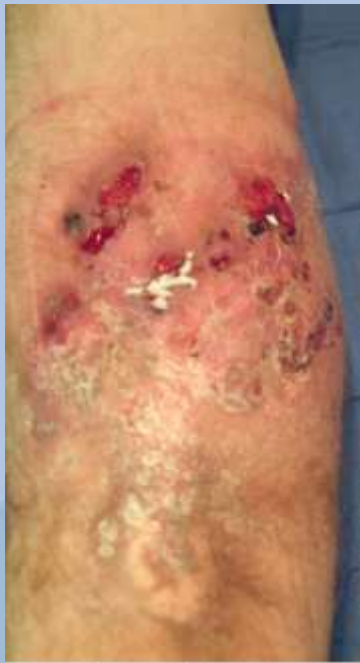

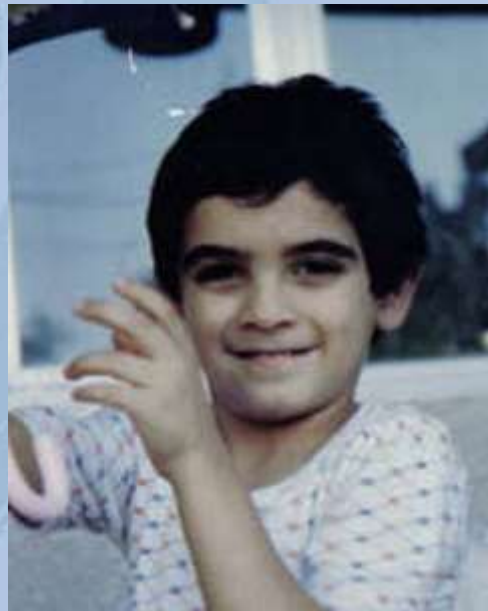

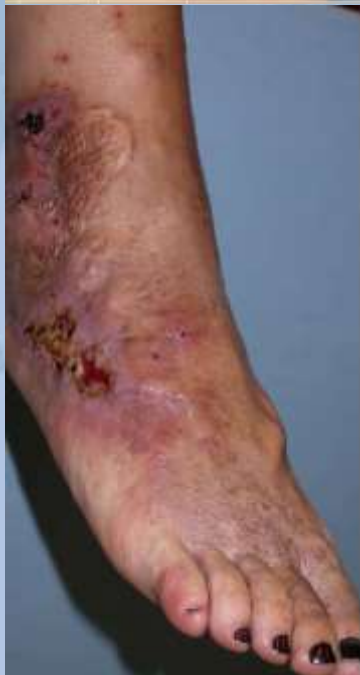

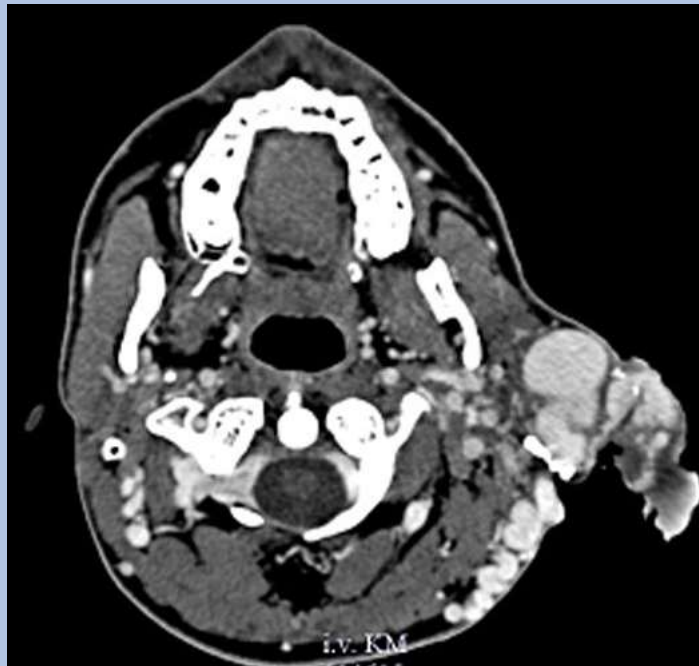

Risk of Recurrence

	Embolization Only (254 Treatments in 102 Patients)		Resection with or without Embolization (118 Treatments in 98 Patients)	
	Probability (%)	95% CI (%)	Probability (%)	95% CI (%)
Overall	98	95–100	81	73–87
Stage I	80	47–94	21	6–52
Stage II	99	95–100	85	73–93
Stage III	99	94–100	81	69–88
Stage IV	100	100–100	—	—

LIU AS, MULLIKEN JB, ZURAKOWSKI D ET AL. EXTRACRANIAL ARTERIOVENOUS MALFORMATIONS: NATURAL PROGRESSION AND RECURRENCE AFTER TREATMENT. PLAST RECONSTR SURG. 2010 APR;125(4):1185-94.

Embolization Nidus (AVM)



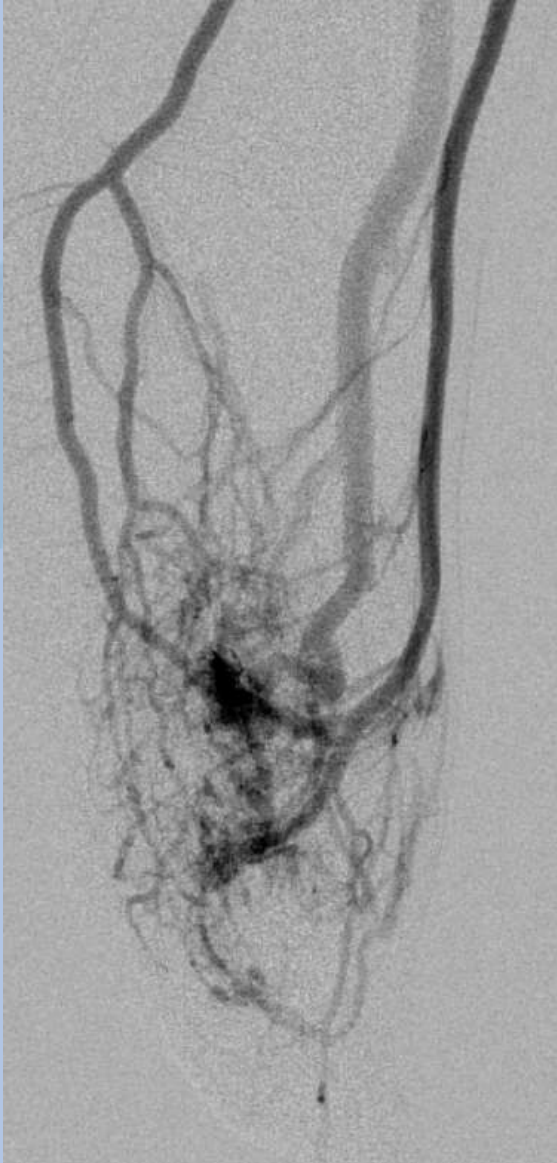

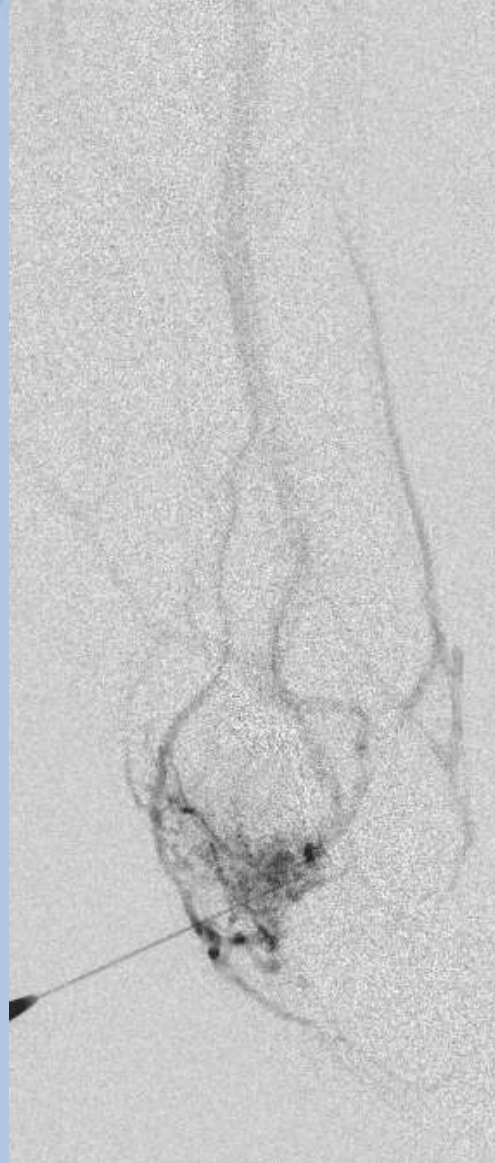

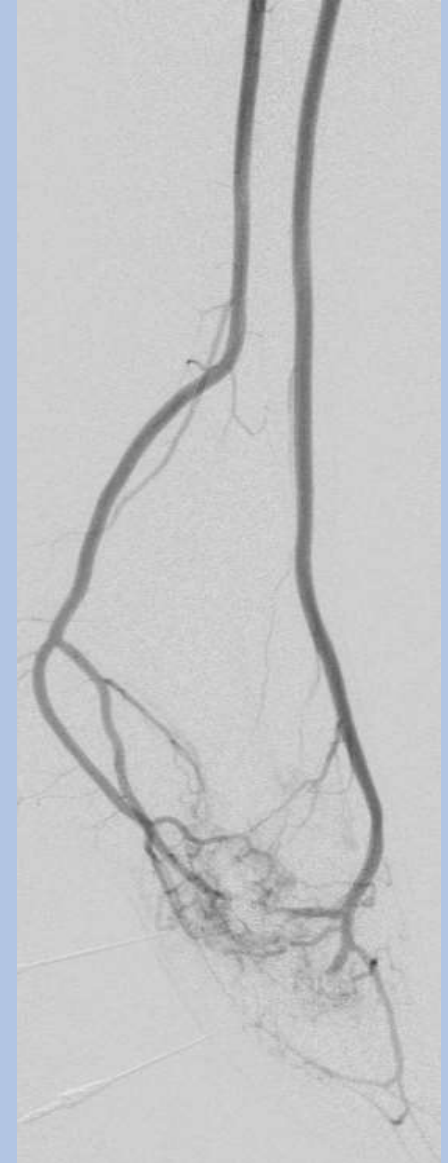

Pre embolization



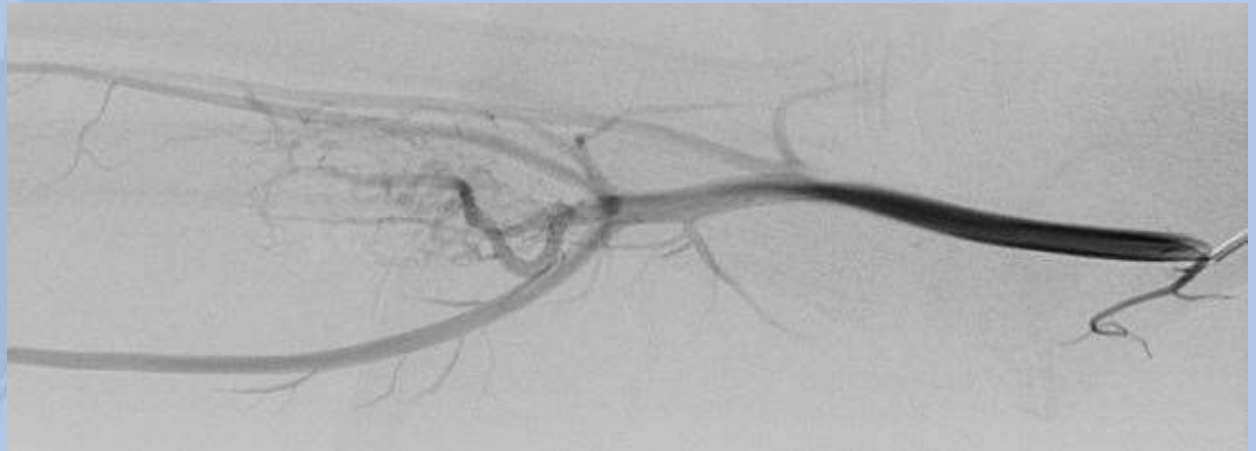

Post embolization



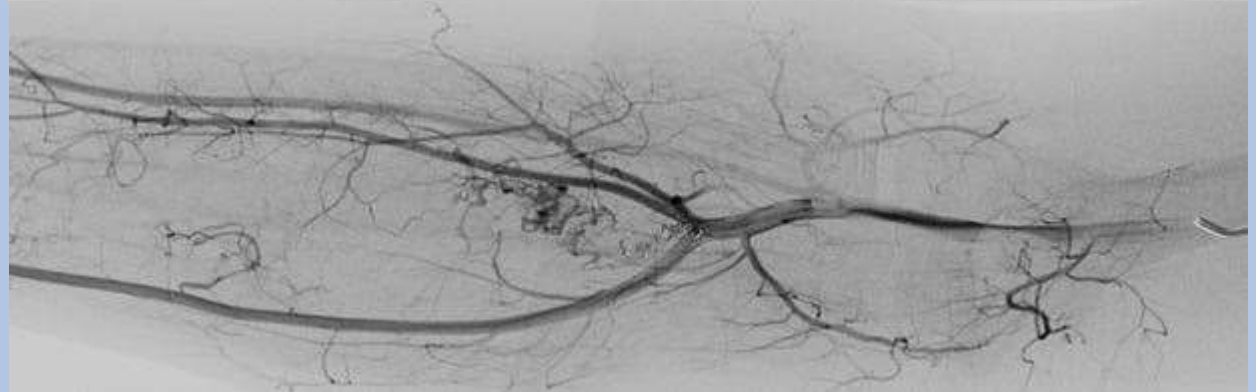

3 months later



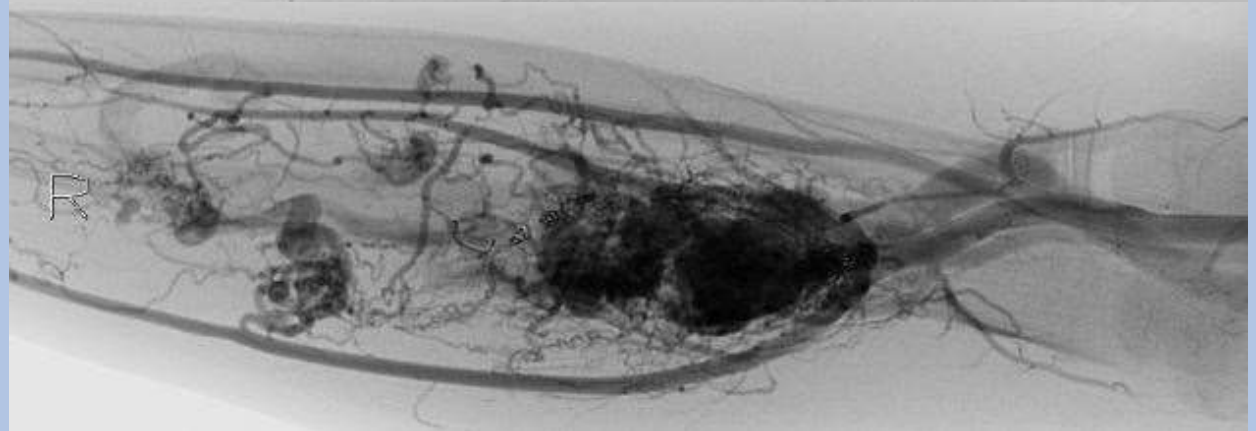

Arteriovenous Malformation (AVM)



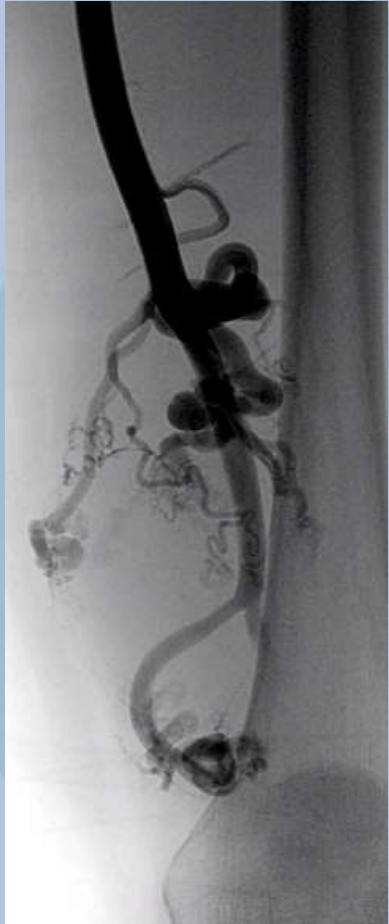

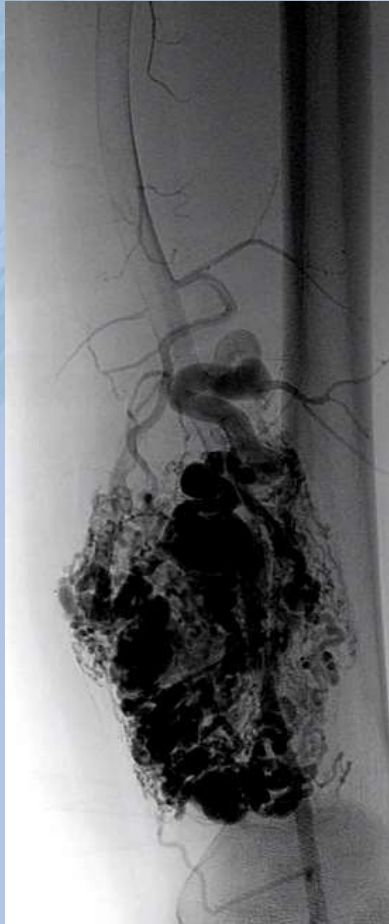

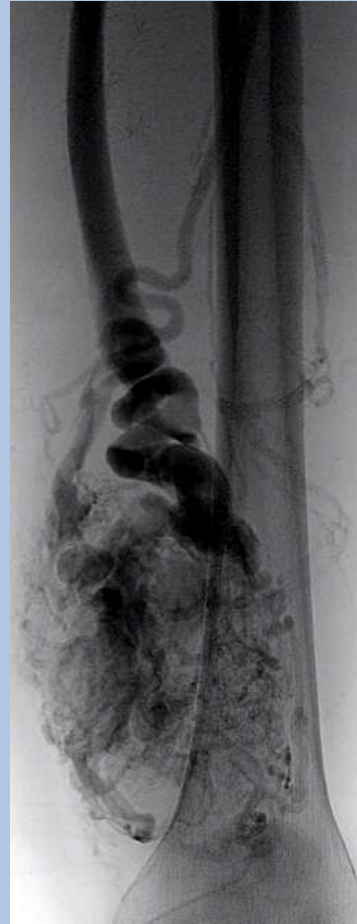

Embolization of draining vein (AVM)

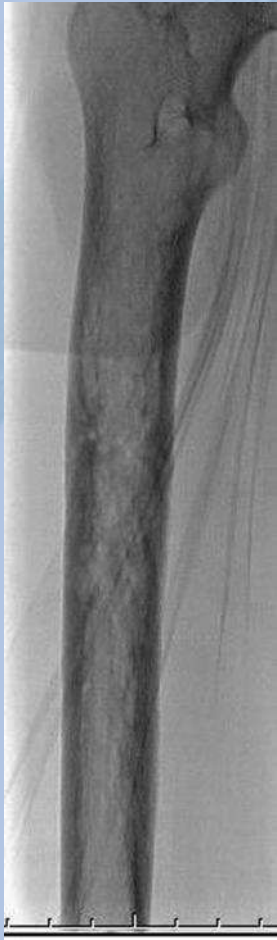

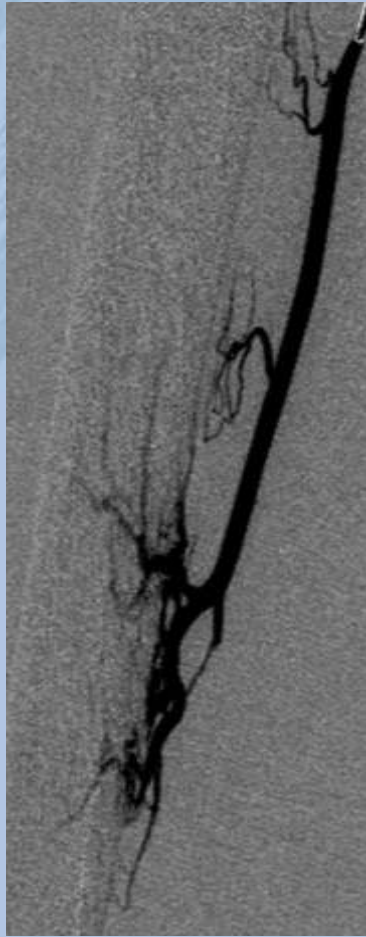

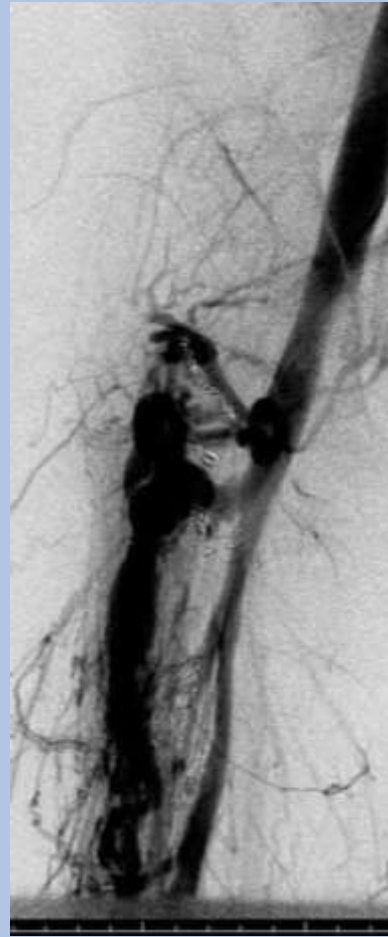

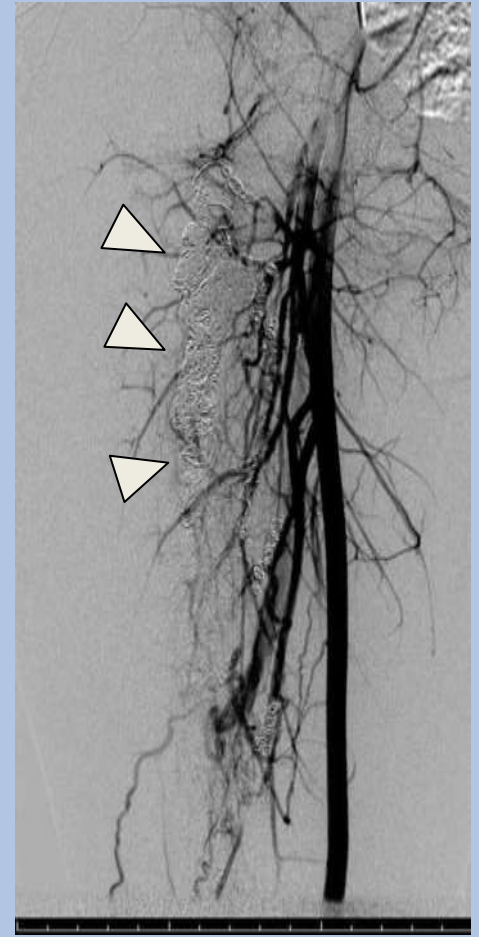

Medical treatment of vascular malformations

- Limited, off-label use
- Addition to surgical and/or interventional treatment
 - Reduce risk of recurrence
 - Enhance primary treatment effect
- m-TOR-inhibitor (Sirolimus) for AVMs and BRBNS
- PI3K inhibitors
- Bevacizumab and interferon reduce venous recanalization

Summary

- **Interventional**
 - First or additional
 - Embolization for fast-flow
 - Sclerotherapy for slow-flow
- **Surgical**
 - Total excision possible
 - Overgrowth, tissue
 - «Deal» > function, esthetic
- **Medical**
 - Limited, additional, off-label use



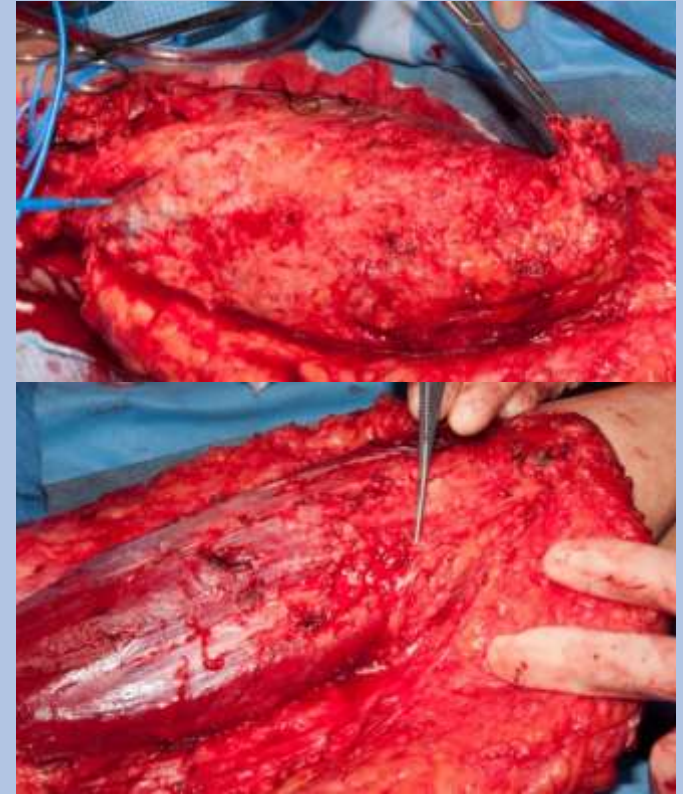

RARELY CURABLE, CONTROL OF SYMPTOMS, MULTIPLE SESSIONS





Vascular malformations – therapeutic options

Robert K. Clemens, MD

Clinic for Angiology

University Hospital Zürich





UniversitätsSpital
Zürich