



Year: 2014

Platelet-derived growth factor receptor- expression in human peritoneum

Seeger, Harald ; Braun, Niko ; Latus, Joerg ; Alscher, M Dominik ; Fritz, Peter ; Edenhofer, Ilka ;
Biegger, Dagmar ; Lindenmeier, Maja ; Wüthrich, Rudolf P ; Segerer, Stephan

Abstract: INTRODUCTION: Simple peritoneal fibrosis and encapsulating peritoneal sclerosis (EPS) are important lesions in the peritoneum of patients on peritoneal dialysis (PD). We have previously described a population of podoplanin-positive myofibroblasts in peritoneal biopsies from patients with EPS. Platelet-derived growth factor receptor- (PDGFR) is a marker of pericytes, and PDGFs might be involved in the fibrotic response of the peritoneum. This study aimed to describe PDGFR in the human peritoneum. METHODS: In this retrospective analysis, we localized PDGFR in peritoneal biopsies from patients with EPS (n = 6) and patients on PD without signs of EPS (n = 5), and compared them with normal peritoneum (n = 4) and peritoneum from uremic patients (n = 5). Consecutive sections were stained for smooth-muscle actin (SMA) and podoplanin. Slides were scored semiquantitatively by 2 observers blinded to the diagnosis. RESULTS: PDGFR was expressed by cells of arterial walls in all biopsies. A prominent population of PDGFR-positive cells was present in the normal peritoneum, which were SMA negative on consecutive sections. In patients on PD, a high number of PDGFR were also positive for SMA. In EPS, the majority of podoplanin-positive cells were positive for PDGFR. In peritoneal biopsies from normal and uremic patients, the expression of SMA was mainly restricted to cells of arterial walls. Podoplanin expression was restricted to lymphatic vessels in normal peritoneum, in uremic patients, and in patients on PD without EPS. CONCLUSIONS: As podoplanin-positive myofibroblasts express PDGFR, these cells might be related to pericytes (rather than other sources of fibroblasts). PDGFR might turn out to be a therapeutic target in EPS. © 2014 S. Karger AG, Basel.

DOI: <https://doi.org/10.1159/000368241>

Posted at the Zurich Open Repository and Archive, University of Zurich

ZORA URL: <https://doi.org/10.5167/uzh-104534>

Journal Article

Published Version

Originally published at:

Seeger, Harald; Braun, Niko; Latus, Joerg; Alscher, M Dominik; Fritz, Peter; Edenhofer, Ilka; Biegger, Dagmar; Lindenmeier, Maja; Wüthrich, Rudolf P; Segerer, Stephan (2014). Platelet-derived growth factor receptor- expression in human peritoneum. *Nephron Clinical Practice*, 128(1-2):178-184.

DOI: <https://doi.org/10.1159/000368241>

Platelet-Derived Growth Factor Receptor- β Expression in Human Peritoneum

Harald Seeger^{a, b} Niko Braun^c Joerg Latus^c M. Dominik Alscher^c Peter Fritz^d
Ilka Edenhofer^{a, b} Dagmar Biegger^e Maja Lindenmeier^{a, b} Rudolf P. Wüthrich^a
Stephan Segerer^{a, b}

^aDivision of Nephrology, University Hospital, and ^bInstitute of Physiology and Zurich Center for Integrative Human Physiology, University of Zurich, Zurich, Switzerland; ^cDivision of General Internal Medicine and Nephrology, Department of Internal Medicine, Robert-Bosch-Hospital, ^dInstitute of Digital Medicine, and ^eMargarete Fischer-Bosch Institute of Clinical Pharmacology, Stuttgart, Germany

Key Words

Platelet-derived growth factor receptor- β · Podoplanin · Encapsulating peritoneal sclerosis · Lymphatic vessels

Abstract

Introduction: Simple peritoneal fibrosis and encapsulating peritoneal sclerosis (EPS) are important lesions in the peritoneum of patients on peritoneal dialysis (PD). We have previously described a population of podoplanin-positive myofibroblasts in peritoneal biopsies from patients with EPS. Platelet-derived growth factor receptor- β (PDGFR β) is a marker of pericytes, and PDGFs might be involved in the fibrotic response of the peritoneum. This study aimed to describe PDGFR β in the human peritoneum. **Methods:** In this retrospective analysis, we localized PDGFR β in peritoneal biopsies from patients with EPS (n = 6) and patients on PD without signs of EPS (n = 5), and compared them with normal peritoneum (n = 4) and peritoneum from uremic patients (n = 5). Consecutive sections were stained for smooth-muscle actin (SMA) and podoplanin. Slides were scored semiquantitatively by 2 observers blinded to the diagnosis. **Results:** PDGFR β was expressed by cells of arterial walls in all biopsies. A prominent population of PDGFR β -

positive cells was present in the normal peritoneum, which were SMA negative on consecutive sections. In patients on PD, a high number of PDGFR β were also positive for SMA. In EPS, the majority of podoplanin-positive cells were positive for PDGFR β . In peritoneal biopsies from normal and uremic patients, the expression of SMA was mainly restricted to cells of arterial walls. Podoplanin expression was restricted to lymphatic vessels in normal peritoneum, in uremic patients, and in patients on PD without EPS. **Conclusions:** As podoplanin-positive myofibroblasts express PDGFR β , these cells might be related to pericytes (rather than other sources of fibroblasts). PDGFR β might turn out to be a therapeutic target in EPS.

© 2014 S. Karger AG, Basel

Introduction

Simple peritoneal fibrosis and encapsulating peritoneal sclerosis (EPS) are important consequences of long-term peritoneal dialysis (PD) with major impact

H.S. and N.B. contributed equally to this work.

on technical and patient survival [1, 2]. We have previously described a population of podoplanin-positive cells in peritoneal biopsies from patients with EPS [3, 4]. These cells coexpress smooth-muscle actin (SMA; a marker of myofibroblasts) and podoplanin. Under normal conditions, podoplanin is expressed by lymphatic endothelial cells and mesothelial cells in the peritoneum. We demonstrated that 15 of 18 biopsies from patients with EPS demonstrated a diffuse accumulation of podoplanin-positive cells [3], whereas these cells were focally present in 3 of 16 specimens from PD patients without signs of EPS, and in none of the 35 controls [3]. Podoplanin-positive cells appear in four morphological patterns [4]. An organized pattern was found in 8 of 24 biopsies, with longitudinal layers of podoplanin-positive cells, a diffuse pattern (in 7 of 24 biopsies) with a random and at times dense podoplanin-positive cell accumulation, and a combination of those two patterns ('mixed' in 5 of 24 biopsies) [4]. As in the previous study, in biopsies of some patients, an accumulation of podoplanin-positive myofibroblasts was not present, but only expression by lymphatic endothelial cells (4 of 24 biopsies, podoplanin 'low') [4]. The diffuse and mixed patterns were associated with higher C-reactive protein levels (as a marker of systemic inflammation) and a shorter time between onset of symptoms and EPS diagnosis [4].

Platelet-derived growth factors (PDGFs) and their receptors (PDGFRs) play pivotal roles in driving fibroblast and vascular smooth muscle cell proliferation, as well as production of extracellular matrix [5]. The two PDGF receptor chains (PDGFR α and PDGFR β) form homodimers and heterodimers. The receptors containing the β -chains (PDGFR $\alpha\beta$ and PDGFR $\beta\beta$) bind the ligands PDGF AB or BB, and PDGF BB or DD, respectively [5, 6].

Pericytes are mesenchymal-derived cells which have been described to be a major source for fibroblasts in renal injury models [7, 8] as well as in other organs [9]. Within the renal tubulointerstitium, the majority of SMA-positive cells were derived from pericytes, which expressed PDGFR β [10]. Several previous studies used PDGFR β to describe the distribution of pericytes, and therefore it is an accepted marker of pericytes [11–13]. The corresponding ligand PDGF B is an important differentiation factor for pericytes [14]. As the source of myofibroblasts in the peritoneal cavity is still poorly described, this study aimed to further characterize the expression of the PDGFR β in the human peritoneum and by doing so to elucidate pericytes as a potential source of podoplanin-positive myofibroblasts.

Materials and Methods

In this retrospective analysis, we included peritoneal biopsies from patients with EPS (n = 6) and patients on PD without signs of EPS (n = 5), and compared them with normal peritoneum (n = 3) and peritoneum from uremic patients (n = 5). Consecutive sections were stained for PDGFR β (Y92, EPITOMICS, Burlingame, Calif., USA), SMA (1A4, DakoCytomation, Glostrup, Denmark), and podoplanin (D2–40, Signet Laboratories, Dedham, Mass., USA) as previously described in detail [3, 4]. Slides were scored semiquantitatively by 2 observers blinded to the diagnosis. The interobserver variability of the scores reflected by weighted κ were 0.61 for PDGFR β , 0.68 for podoplanin and 0.56 for SMA. Illustrated were the mean of the two scores \pm SEM.

The tissue sections were obtained from the peritoneal biopsy registry at the Robert-Bosch-Hospital, Stuttgart, Germany. The collection of human peritoneal tissue, blood and peritoneal dialysate for research purposes was approved by the local ethics committee (#322/2009BO1, Eberhard-Karls University Tübingen, Germany). All patients had given their written informed consent concerning a scientific workup of tissues taken during surgery.

Biopsies from the peritoneum from EPS patients were obtained during peritonectomy and enterolysis. These were formalin-fixed and paraffin-embedded following routine protocols. The clinical information is illustrated in table 1. For the diagnosis of EPS, the clinical criteria described by Nakamoto [15], radiological criteria by Vlijm et al. [16] and histological criteria by Honda et al. [17] were applied. The morphological features of podoplanin staining were used as previously described [4].

Statistics

The nonparametric Kruskal-Wallis was performed with Dunn's multiple comparison (posttest) for the comparison of immunohistochemistry scores using Graph Pad Prism 5 for Windows (version 5.03). A $p < 0.05$ was considered statistically significant. Illustrated in the scatterplots are mean \pm SEM. The interobserver variability was illustrated by calculating weighted κ (using Graphpad Quickcalcs online software at <http://graphpad.com/quickcalcs/kappa1.cfm>).

Results

Localization of PDGFR β in Peritoneal Biopsies

The clinical information of the studied patients is summarized in table 1. As the control groups were small, these were combined in the further analysis (3 biopsies with normal peritoneum and 5 from uremic patients). Looking at the results of the uremic patients separately did not change the results.

PDGFR β was expressed by cells of arterial walls in all biopsies as expected (fig. 1a). In the biopsies with well-preserved peritoneum, a number of PDGFR β -positive cells was scattered throughout the interstitial tissue particularly in the vicinity of larger arteries. These PDGFR β -positive interstitial cells with the appearance of fibroblasts were not positive for SMA or podoplanin on con-

Table 1. Clinical information and laboratory values of study population (n or mean \pm SD)

Variable	Normal biopsies	Uremic patients (not on PD)	PD	EPS
Patients	3	5	5	6
Female/male	2/1	3/2	4/1	5/1
Age, years	50.2 \pm 13.2	54.4 \pm 18.1	64.4 \pm 11.8	51.3 \pm 9.9
PD duration, months			24.2 \pm 19.1	70.5 \pm 22.3
Peritonitis rate, months			1:15	1:47
PDF				
Neutral			4	2
Acidic			0	3
ND			1	1
Icodextrin			2/5	5/6
Transporter status				
High/high average			2	4
Low/low average			1	
ND			2	2
Diabetes	0/3	3/5	3/5	0/6
Smoker	0/3	2/5	2/5	2/6
Hypertension	1/2	3/5	4/5	6/6
Laboratory values				
Hb, g/dl (13–18)	12.9 \pm 2.4	10.6 \pm 1.0	12.3 \pm 2.2	10.0 \pm 1.8
Leukocytes, g/l (4.0–11.3)	4.8 \pm 1.0	8.5 \pm 1.7	6.4 \pm 1.6	6.9 \pm 3.2
Phosphate, mmol/l (0.68–1.68)		1.7 \pm 0.3	1.3 \pm 0.4	1.1 \pm 0.3
Calcium, mmol/l (1.90–2.70)	2.3 \pm 0.1	2.1 \pm 0.1	2.2 \pm 0.1	2.1 \pm 0.2
PTH, pmol/l (1.1–7.3)		34.3 \pm 8.3	31.1 \pm 29	37.2 \pm 47.1
Urea-N, mg/dl (10–25)		65.6 \pm 23.5	44.6 \pm 22.5	37.8 \pm 15.3
Creatinine, mg/dl (0.5–1.4)	0.8 \pm 0.1	5.1 \pm 1.0	5.1 \pm 2.6	6.9 \pm 3.7

PDF = Peritoneal dialysis fluid; Hb = hemoglobin; ND = not determined; PTH = parathyroid hormone. Figures in parentheses indicate normal ranges.

secutive sections. SMA was almost exclusively restricted to arterial walls. Therefore, a population of scattered PDGFR β -positive cells with fibroblastic appearance was found to be SMA negative. In the control biopsies, podoplanin was restricted to mesothelial cells and lymphatic vessels. The semiquantitative scores for PDGFR β -positive cells were higher than for SMA-positive cells in normal peritoneum (due to the described population; fig. 2).

In the 5 biopsies from patients on PD without EPS, a prominent accumulation of PDGFR β -positive cells was present particularly in the submesothelial fibrotic area (fig. 1d–f). An overlapping pattern was seen in these fibrotic areas for SMA. Still, the number of PDGFR β -positive cells outnumbered the SMA-positive cells in many areas (fig. 1d, f). This indicates that at least two populations of PDGFR β are present in the injured peritoneum (the double-positive cells reflect myofibroblasts). Importantly there was also a strong and diffuse accumulation of SMA and PDGFR β -positive cells; no podoplanin staining was present

on consecutive sections (fig. 1e). Therefore, myofibroblasts in simple fibrosis related to PD do not express podoplanin.

Five of the 6 biopsies from patients with EPS demonstrated a diffuse accumulation of podoplanin-positive cells (fig. 1g–i). Both the PDGFR β and the SMA staining demonstrated a very similar pattern. Therefore, in EPS a third population of cells was present expressing all three markers. In EPS, the three markers labelled the same fibroblastic cells, but differed in the labelling of vessel walls and lymphatic vessels (as expected). A significant increase in the PDGFR β , SMA, and podoplanin scores was seen in EPS as compared to controls (fig. 2).

Discussion

Pericytes found major attention as the source for the extracellular matrix producing myofibroblasts [13]. Pericytes are located on the abluminal surface of small vessels,



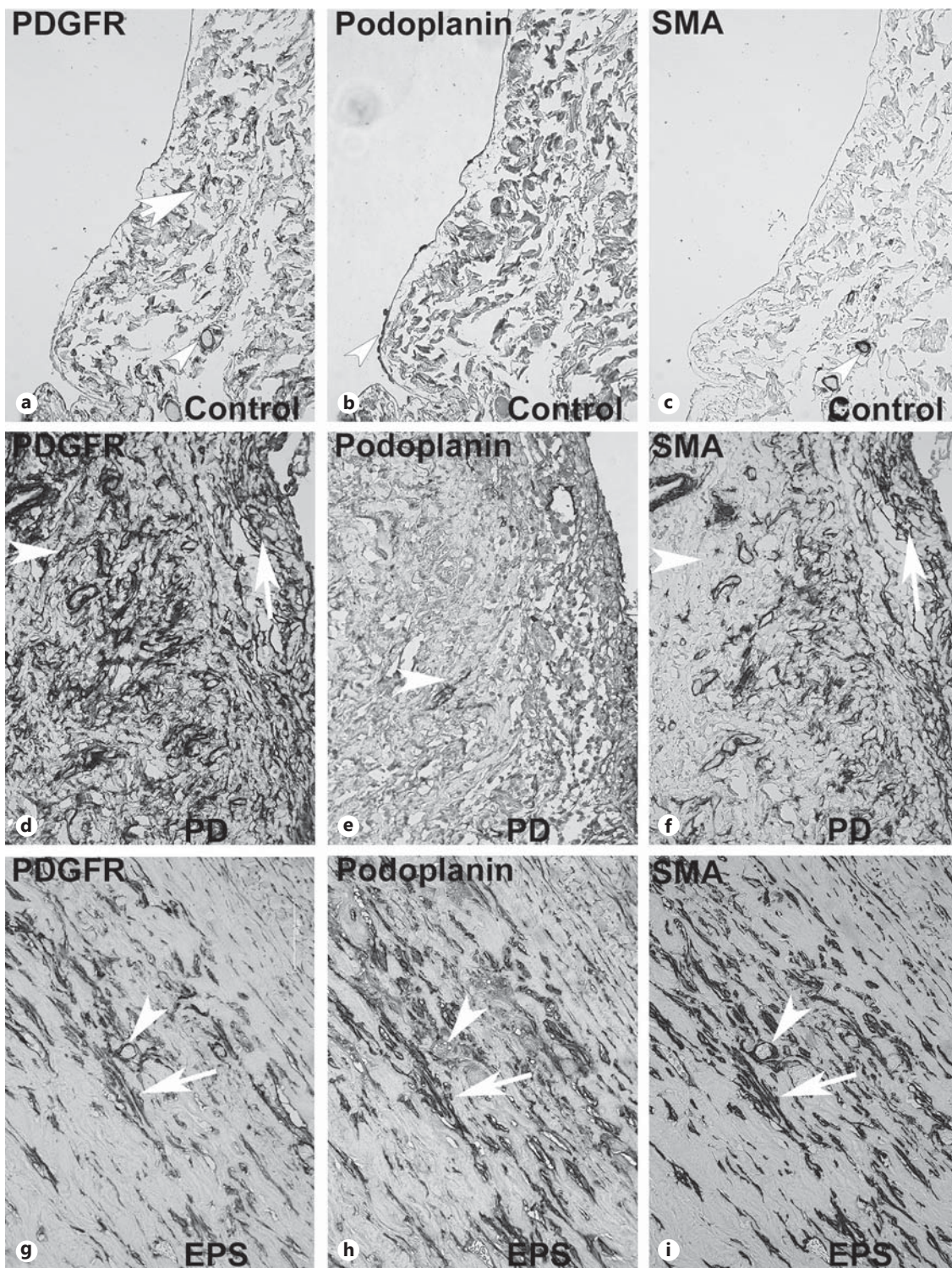

(For legend see next page.)

and are embedded in part in the vascular basement membrane [13]. In several organs including the liver, kidney and skin in systemic sclerosis, the pericyte has been suggested as a major source of myofibroblasts [reviewed in 13]. Furthermore, pericytes play a role in angiogenesis [18]. The distribution of pericytes in the peritoneum from patients on PD has not been illustrated. Furthermore, the source of myofibroblasts during peritoneal injury has not been well defined. Postulated sources are a tissue-resident cell (like a pericyte), bone marrow-derived cells (fibrocytes), cells derived from the epithelium (epithelial-mesenchymal transition, EMT), as well as from endothelial cells [9]. EMT has been given a lot of attention in peritoneal fibrosis as in renal fibrosis [2, 19]. In renal fibrosis, the enthusiasm for EMT as a major contributor to myofibroblasts has decreased as genetic tracing experiments were not consistent with this mechanism [20]. A recent study used cell fate mapping in models of peritoneal injury. It did not find evidence for EMT but described a population of fibroblasts consistent with pericytes as the source of myofibroblasts [21].

To further define the source and potential mechanism of peritoneal fibrosis, this retrospective analysis was performed in the human peritoneum. In the normal peritoneum, a scattered population of PDGFR β -positive cells with fibroblastic appearance was present which did not express SMA. In patients on PD, a high number of PDGFR β -positive cells were present. On consecutive sections, a larger population of these cells colocalized with SMA-positive cells and therefore reflects myofibroblasts. These cells did not express podoplanin. In EPS, the podoplanin-positive cell population demonstrated an overlapping pattern for both SMA and PDGFR β . Therefore, this is the first study which illustrates three different populations of cells with fibroblastic appearance in the human peritoneum. The scattered PDGFR β -positive cells (which neither express podoplanin nor SMA) in the normal peritoneum most likely reflect pericytes. Two populations of myofibroblasts are present in peritoneal fibrosis and EPS. These can be separated by the expression of podoplanin. All three markers come together in EPS. The expression of PDGFR β suggests that the myofibroblasts in perito-

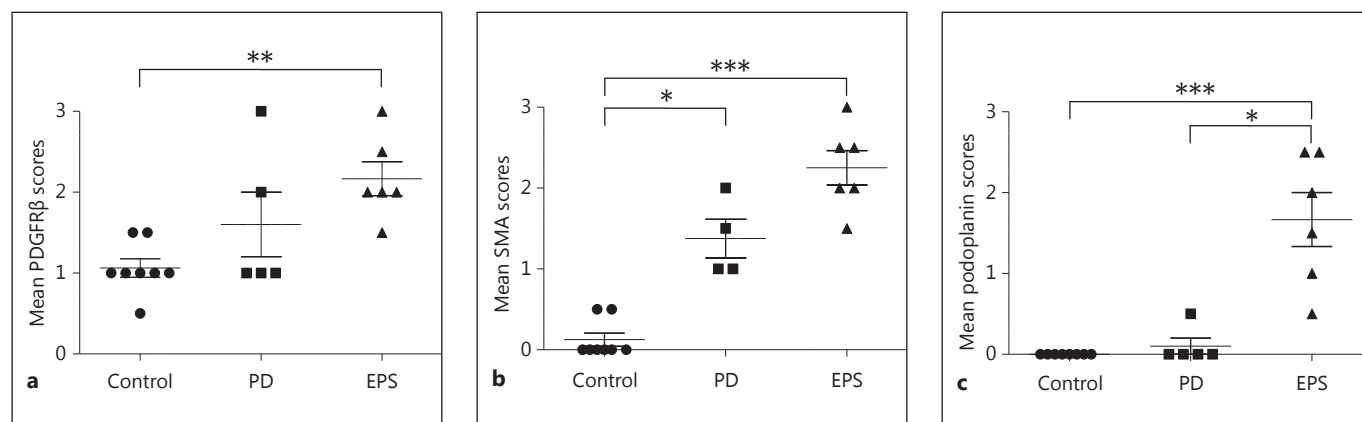

Fig. 2. Illustration of the expression of PDGFR β , SMA and podoplanin in peritoneal biopsies. Mean semiquantitative scores are illustrated as scatter plots. * $p < 0.05$; ** $p < 0.01$; *** $p < 0.001$.

Fig. 1. Illustration of PDGFR β in peritoneal biopsies. Immunohistochemistry was performed on consecutive tissue sections from peritoneal biopsies of patients not on PD (a–c), on PD without signs of EPS (d–f) and on PD with signs of EPS (g–i) for PDGFR β (a, d, g), podoplanin (b, e, h), and smooth muscle actin (SMA; c, f, i). In normal peritoneal biopsies, PDGFR β was found to be expressed in the vessel walls of larger and smaller arteries (as expected for pericytes; arrowhead in a); additionally, a prominent population of interstitial cells with fibroblastic appearance was positive (arrow in a). Podoplanin was expressed by mesothelial cells (ar-

rowhead in b) and SMA in smooth muscle cells of arteries and arterioles (arrowhead in c). A prominent consecutive accumulation of PDGFR β -positive cells and SMA-positive cells was present in the submesothelial fibrotic zone in the patient on PD (arrowhead in d and f). In contrast, PDGFR β -positive cells outnumbered the SMA-positive cells in some areas (arrow in d and f). The podoplanin staining demonstrates only scattered lymphatic vessels (arrowhead in e). In EPS, the podoplanin-positive cell population (arrow in g–i) demonstrated expression of all three markers, whereas no overlap was seen in the vascular cells (arrowhead in g–i).

neal injury are related to pericytes. These data are consistent with a recent study which demonstrated that the majority of myofibroblasts in mice after peritoneal injury come from a local population of fibroblasts [21]. Furthermore, these cells expressed PDGFR β [21].

PDGFR β might not only be a marker, but also a functional player in both peritoneal fibrosis and EPS. This receptor binds PDGF AB, PDGF BB or DD (depending on the second PDGFR chain).

In vitro, it has been demonstrated that PDGF-AB resulted in a time- and dose-dependent proliferation of human peritoneal fibroblasts [22]. Peritoneal dialysate from patients with peritonitis induced proliferation of these cells, which could be partially inhibited by an anti-PDGF antibody [22]. Overexpression of PDGF-B in the peritoneum resulted in angiogenesis, increased collagen gene expression, but only transient fibrogenesis [23, 24]. Imatinib mesylate is a tyrosine kinase inhibitor which inhibits PDGFR signaling and is increasingly used for fibrotic diseases like systemic sclerosis [25], nephrogenic systemic fibrosis [26] and others. Imatinib has been used in the model of chlorhexidine-induced peritoneal injury in rats without a significant effect on peritoneal fibrosis [27]. In contrast, in a model of hypochlorite-induced peritoneal injury, imatinib reduced fibrosis [21]. An important piece of information from the study is that the podoplanin-positive myofibroblasts in EPS also express PDGFR β . Ascites from patients with EPS contained elevated levels of PDGF-AB and induced proliferation of fibroblasts in vitro [28]. Furthermore, proliferation of fibroblasts was partially blocked by a tyrosine kinase inhibitor [28]. This not only implies pericytes as a potential source of this cell population, and PDGF-B as a potential pathogenic factor, but it also provides a therapeutic target.

This retrospective analysis has shortcomings. Most importantly, only a small number of biopsies was included in this analysis. Unfortunately, we have no information on the levels of PDGF AB, BB or DD in the dialysate of these patients. Finally, a general problem is that there is no single marker for pericytes. Therefore, pericytes need to be defined by the combination of ultrastructural analysis and two or more markers of pericytes [e.g. PDGFR β , chondroitin sulfate proteoglycan 4 (NG2), SMA, etc]. Multicolor fluorescence will help in future studies to further define these cells in the peritoneum. Due to restrictions of materials and antibodies which work on archival tissue, we were limited to consecutive sections in the current study.

We suggest that PDGFR β -positive cells might play an important role in human peritoneal injury, and therefore

the pathogenetic role of these cells (pericytes as a source of fibroblasts) and targeting these cells need to be further evaluated.

Acknowledgements

S.S. is supported by a Grant from the CKM Stiftung, a grant from Fundação Pesquisa e Desenvolvimento Humanitario, and by a grant from Baxter; N.B. is supported by the Robert-Bosch Foundation and a grant from Baxter, and J.L. by the Robert-Bosch Foundation. Microscopes were provided by the Center of Microscopy and Image Analysis (University of Zurich). The manuscript was written as part of the European EPS Registry. Members are: M.D. Alscher (Robert Bosch Krankenhaus, Stuttgart, Germany), M. Betjes (Erasmus MC Rotterdam), D.R. Bajo (Hospital Universitario La Paz), N. Braun (Robert Bosch Krankenhaus, Stuttgart, Germany), P. Brenchley (Manchester Institute of Nephrology and Transplantation, UK), S. Davies (University Hospital of North Staffordshire, UK), G. Garosi (Azienda Ospedaliera Universitaria Senese), E. Goffin (UC Louvain), M. Korte (Albert Schweitzer Hospital Dordrecht), M. Lambie (University Hospital of North Staffordshire), B. Lindholm (Karolinska Institute), V. la Milia (A. Manzoni Hospital, Lecco, Italy), A. Rodrigues (Porto, Portugal), G. Del Peso (Hospital Universitario La Paz), S. Segerer (University Hospital Zurich, Switzerland), R. Selgas (Hospital Universitario La Paz), A. Summers (University Hospital of North Staffordshire), C. Verger (Hôpital R. Dubos), D. Uehlinger (Universitätsklinik für Nephrologie und Hypertonie Inselspital Bern, Switzerland), E. Verrina (Giannina Gaslini Institute, Genoa), E. Vidal (University of Padua, Padova, Italy), A. Vychytil (Medical University Vienna, Austria).

Disclosure Statement

The study was supported by a Grant from Baxter. Stephan Segerer receives benefits from Roche as a consultant. Otherwise, the authors have no conflicts of interest.

References

- 1 Pletinck A, Vanholder R, Veys N, Van Biesen W: Protecting the peritoneal membrane: factors beyond peritoneal dialysis solutions. *Nat Rev Nephrol* 2012;8:542–550.
- 2 Devuyst O, Margetts PJ, Topley N: The pathophysiology of the peritoneal membrane. *J Am Soc Nephrol* 2010;21:1077–1085.
- 3 Braun N, Alscher DM, Fritz P, Edenhofer I, Kimmel M, Gaspert A, Reimold F, Bode-Lesniewska B, Ziegler U, Bieggger D, Wuthrich RP, Segerer S: Podoplanin-positive cells are a hallmark of encapsulating peritoneal sclerosis. *Nephrol Dial Transplant* 2011;26:1033–1041.

- 4 Braun N, Alscher MD, Fritz P, Latus J, Edenhofer I, Reimold F, Alper SL, Kimmel M, Biegger D, Lindenmeyer M, Cohen CD, Wuthrich RP, Segerer S: The spectrum of podoplanin expression in encapsulating peritoneal sclerosis. *PLoS One* 2012;7:e53382.
- 5 Donovan J, Abraham D, Norman J: Platelet-derived growth factor signaling in mesenchymal cells. *Front Biosci* 2013;18:106–119.
- 6 Demoulin JB, Essaghir A: PDGF receptor signaling networks in normal and cancer cells. *Cytokine Growth Factor Rev* 2014;25:273–283.
- 7 Murakami M: Signaling required for blood vessel maintenance: molecular basis and pathological manifestations. *Int J Vasc Med* 2012;2012:293641.
- 8 Chen YT, Chang FC, Wu CF, Chou YH, Hsu HL, Chiang WC, Shen J, Chen YM, Wu KD, Tsai TJ, Duffield JS, Lin SL: Platelet-derived growth factor receptor signaling activates pericyte-myofibroblast transition in obstructive and post-ischemic kidney fibrosis. *Kidney Int* 2011;80:1170–1181.
- 9 Greenhalgh SN, Conroy KP, Henderson NC: Healing scars: targeting pericytes to treat fibrosis. *QJM* 2014, Epub ahead of print.
- 10 Humphreys BD, Lin SL, Kobayashi A, Hudson TE, Nowlin BT, Bonventre JV, Valerius MT, McMahon AP, Duffield JS: Fate tracing reveals the pericyte and not epithelial origin of myofibroblasts in kidney fibrosis. *Am J Pathol* 2010;176:85–97.
- 11 Khairoun M, van der Pol P, de Vries DK, Lievers E, Schlagwein N, de Boer HC, Bajema IM, Rotmans JJ, van Zonneveld AJ, Rabelink TJ, van Kooten C, Reinders ME: Renal ischemia-reperfusion induces a dysbalance of angiopoietins, accompanied by proliferation of pericytes and fibrosis. *Am J Physiol Renal Physiol* 2013;305:F901–F910.
- 12 Edwards IJ, Singh M, Morris S, Osborne L, Le Ruez T, Fuad M, Deuchars SA, Deuchars J: A simple method to fluorescently label pericytes in the CNS and skeletal muscle. *Microvasc Res* 2013;89:164–168.
- 13 Armulik A, Genove G, Betsholtz C: Pericytes: developmental, physiological, and pathological perspectives, problems, and promises. *Dev Cell* 2011;21:193–215.
- 14 Hamdan R, Zhou Z, Kleinerman ES: SDF-1 α induces PDGF-b expression and the differentiation of bone marrow cells into pericytes. *Mol Cancer Res* 2011;9:1462–1470.
- 15 Nakamoto H: Encapsulating peritoneal sclerosis – a clinician's approach to diagnosis and medical treatment. *Perit Dial Int* 2005;25(suppl 4):S30–S38.
- 16 Vlijm A, Stoker J, Bipat S, Spijkerboer AM, Phoa SS, Maes R, Struijk DG, Krediet RT: Computed tomographic findings characteristic for encapsulating peritoneal sclerosis: a case-control study. *Perit Dial Int* 2009;29:517–522.
- 17 Honda K, Nitta K, Horita S, Tsukada M, Itabashi M, Nihei H, Akiba T, Oda H: Histologic criteria for diagnosing encapsulating peritoneal sclerosis in continuous ambulatory peritoneal dialysis patients. *Adv Perit Dial* 2003;19:169–175.
- 18 Ponce AM, Price RJ: Angiogenic stimulus determines the positioning of pericytes within capillary sprouts in vivo. *Microvasc Res* 2003;65:45–48.
- 19 Duffield JS, Lupher M, Thannickal VJ, Wynn TA: Host responses in tissue repair and fibrosis. *Annu Rev Pathol* 2013;8:241–276.
- 20 Fragiadaki M, Mason RM: Epithelial-mesenchymal transition in renal fibrosis – evidence for and against. *Int J Exp Pathol* 2011;92:143–150.
- 21 Chen YT, Chang YT, Pan SY, Chou YH, Chang FC, Yeh PY, Liu YH, Chiang WC, Chen YM, Wu KD, Tsai TJ, Duffield JS, Lin SL: Lineage tracing reveals distinctive fates for mesothelial cells and submesothelial fibroblasts during peritoneal injury. *J Am Soc Nephrol* 2014, Epub ahead of print.
- 22 Beavis MJ, Williams JD, Hoppe J, Topley N: Human peritoneal fibroblast proliferation in 3-dimensional culture: modulation by cytokines, growth factors and peritoneal dialysis effluent. *Kidney Int* 1997;51:205–215.
- 23 Patel P, West-Mays J, Kolb M, Rodrigues JC, Hoff CM, Margetts PJ: Platelet derived growth factor b and epithelial mesenchymal transition of peritoneal mesothelial cells. *Matrix Biol* 2010;29:97–106.
- 24 Cina D, Patel P, Bethune JC, Thoma J, Rodriguez-Lecompte JC, Hoff CM, Liu L, Margetts PJ: Peritoneal morphological and functional changes associated with platelet-derived growth factor b. *Nephrol Dial Transplant* 2009;24:448–457.
- 25 Gordon J, Spiera R: Imatinib and the treatment of fibrosis: recent trials and tribulations. *Curr Rheumatol Rep* 2011;13:51–58.
- 26 Elmholt TR, Buus NH, Ramsing M, Olesen AB: Antifibrotic effect after low-dose imatinib mesylate treatment in patients with nephrogenic systemic fibrosis: an open-label non-randomized, uncontrolled clinical trial. *J Eur Acad Dermatol Venereol* 2013;27:779–784.
- 27 Velioglu A, Tugtepe H, Asicioglu E, Yilmaz N, Filinte D, Arian H, Koc M, Tuglular S, Kaya H, Ozener C: Role of tyrosine kinase inhibition with imatinib in an encapsulating peritoneal sclerosis rat model. *Ren Fail* 2013;35:531–537.
- 28 Masunaga Y, Muto S, Asakura S, Akimoto T, Homma S, Kusano E, Asano Y: Ascites from patients with encapsulating peritoneal sclerosis augments NIH/3T3 fibroblast proliferation. *Ther Apher Dial* 2003;7:486–493.