



**University of
Zurich**^{UZH}

**Zurich Open Repository and
Archive**

University of Zurich
University Library
Strickhofstrasse 39
CH-8057 Zurich
www.zora.uzh.ch

Year: 2008

GOLPH2 protein expression as a novel tissue biomarker for prostate cancer: implications for tissue-based diagnostics

Kristiansen, G ; Fritzsche, F R ; Wassermann, K ; Jäger, C ; Tölle, A ; Lein, M ; Stephan, C ; Jung, K ;
Pilarsky, C ; Dietel, M ; Moch, H

Abstract: GOLPH2 is coding the 73-kDa type II Golgi membrane antigen GOLPH2/GP73. Upregulation of GOLPH2 mRNA has been recently reported in expression array analyses of prostate cancer. As GOLPH2 protein expression in prostate tissues is currently unknown, this study aimed at a comprehensive analysis of GOLPH2 protein in benign and malignant prostate lesions. Immunohistochemically detected GOLPH2 protein expression was compared with the basal cell marker p63 and the prostate cancer marker alpha-methylacyl-CoA racemase (AMACR) in 614 radical prostatectomy specimens. GOLPH2 exhibited a perinuclear Golgi-type staining pattern and was preferentially seen in prostatic gland epithelia. Using a semiquantitative staining intensity score, GOLPH2 expression was significantly higher in prostate cancer glands compared with normal glands ($P < 0.001$). GOLPH2 protein was upregulated in 567 of 614 tumours (92.3%) and AMACR in 583 of 614 tumours (95%) (correlation coefficient 0.113, $P = 0.005$). Importantly, GOLPH2 immunohistochemistry exhibited a lower level of intratumoral heterogeneity (25 vs 45%). Further, GOLPH2 upregulation was detected in 26 of 31 (84%) AMACR-negative prostate cancer cases. These data clearly suggest GOLPH2 as an additional ancillary positive marker for tissue-based diagnosis of prostate cancer. *British Journal of Cancer* (2008) 99, 939-948. doi:10.1038/sj.bjc.6604614 www.bjcancer.com.

DOI: <https://doi.org/10.1038/sj.bjc.6604614>

Posted at the Zurich Open Repository and Archive, University of Zurich

ZORA URL: <https://doi.org/10.5167/uzh-11044>

Journal Article

Accepted Version

Originally published at:

Kristiansen, G; Fritzsche, F R; Wassermann, K; Jäger, C; Tölle, A; Lein, M; Stephan, C; Jung, K; Pilarsky, C; Dietel, M; Moch, H (2008). GOLPH2 protein expression as a novel tissue biomarker for prostate cancer: implications for tissue-based diagnostics. *British Journal of Cancer*, 99(6):939-948.

DOI: <https://doi.org/10.1038/sj.bjc.6604614>

GOLPH2 Protein Expression as a novel Tissue Biomarker for Prostate Cancer – Implications for Tissue-based Diagnostics

Glen Kristiansen^a, Florian R. Fritzsche^a, Kirsten Wassermann^b, Christian Jäger^a, Angelika Tölle^c, Michael Lein^c, Carsten Stephan^c, Klaus Jung^c, Christian Pilarsky^d, Manfred Dietel^b, and Holger Moch^a

^a Department of Surgical Pathology, University Hospital Zurich, Zurich, Switzerland

^b Institute of Pathology, Charité - Universitätsmedizin Berlin, Berlin, Germany

^c Department of Urology, Charité - Universitätsmedizin Berlin, Berlin, Germany

^d Department of Surgery, University Hospital Dresden, Dresden, Germany

Running title: GOLPH2 in prostate cancer

Corresponding author:

Dr. Glen Kristiansen, MD

Institute for Surgical Pathology

Department of Pathology

University Hospital Zurich (USZ)

Schmelzbergstr. 12

8091 Zurich, Switzerland

Phone: +41 44 255 34 57

Fax: +41 44 255 44 16

Email: glen.kristiansen@usz.ch

Conflict of Interest: The authors declare no conflicts of interest.

Keywords: GOLPH2, GP73, immunohistochemistry, diagnostic marker, prostate cancer

Word count of text: 3408

Word count of the abstract: 178

Tables: 3

Figures: 4

Abstract

GOLPH2 is coding the 73kDa type II Golgi membrane antigen GOLPH2/GP73. Up-regulation of *GOLPH2* mRNA has been recently reported in expression array analyses of prostate cancer. Because GOLPH2 protein expression in prostate tissues is currently unknown, this study aimed at a comprehensive analysis of GOLPH2 protein in benign and malignant prostate lesions.

Immunohistochemically detected GOLPH2 protein expression was compared with the basal cell marker p63 and the prostate cancer marker alpha-methylacyl-CoA racemase (AMACR) in 614 radical prostatectomy specimens.

GOLPH2 exhibited a perinuclear Golgi type staining pattern and was preferentially seen in prostatic gland epithelia. Using a semiquantitative staining intensity score, GOLPH2 expression was significantly higher in prostate cancer glands compared to normal glands ($p < 0.001$). GOLPH2 protein was up-regulated in 567/614 tumours (92.3%) and AMACR in 583/614 tumours (95%) (correlation coefficient 0.113, $p = 0.005$). Importantly, GOLPH2 immunohistochemistry exhibited a lower level of intratumoural heterogeneity (25% vs. 45%). Further, GOLPH2 upregulation was detected in 26 of 31 (84%) of AMACR-negative prostate cancer cases.

These data clearly suggest GOLPH2 as an additional ancillary positive marker for tissue based diagnosis of prostate cancer.

Keywords: GOLPH2, prostate cancer, diagnostic marker, immunohistochemistry

1. Introduction

The identification of sensitive and specific biomarkers and tissue and serum is of utmost importance to reduce the mortality of prostate cancer (Parekh et al., 2007). Expression arrays, SNP analyses and mass spectrometry are novel tools for biomarker identification (Zheng et al., 2007). Such high throughput analyses have recently identified novel prostate cancer biomarkers, including e.g. HEPSIN, EZH2 and alpha-methyl-Co-racemase (AMACR) (Dhanasekaran et al., 2001; Jiang et al., 2001; Luo et al., 2001; Magee et al., 2001; Parekh et al., 2007; Rhodes et al., 2003; Stamey et al., 2001; Varambally et al., 2002). AMACR has first been found up-regulated in prostate cancer by Xu *et al.* using suppressive subtractive hybridisation and AMACR antibodies have quickly thereafter become available (Jiang et al., 2001; Rubin et al., 2002; Xu et al., 2000). So far, it is the only novel tissue biomarker of prostate cancer that has gained clinical acceptance. AMACR is frequently used in combination with the basal cell markers p63, CK5/6 and 34betaE12. In diagnostic histopathology, absence of these basal cells which usually line the periphery of normal prostate glands is (with very rare exceptions) a defining criterion of invasive tumour growth (Brawer et al., 1985; Kaleem et al., 1998; Signoretti et al., 2000). However, it can be difficult to ascertain a cancer diagnosis in prostate needle biopsies. Use of an additional positive prostate cancer marker is desirable. AMACR immunohistochemistry can show dramatic pictures of strongly positive cancer glands infiltrating perfectly negative benign prostatic parenchyma and in these cases its use may turn a diagnosis of atypical glands into a straightforward diagnosis of cancer (Epstein, 2004; Epstein & Herawi, 2006; Zhou et al., 2004; Zhou et al., 2003). However, it has been recognized that AMACR may be false negative in up to 18 percent of prostate cancer foci on biopsies and even higher in some carcinoma subtypes (Epstein, 2004; Zhou et al., 2004).

80 Recently, *GOLPH2* mRNA expression has been reported up-regulated in prostate cancer
81 tissues (Kristiansen et al., 2005; Lapointe et al., 2004; Luo et al., 2002). *GOLPH2* is a
82 Golgi phosphoprotein of yet unknown function that has until very recently only been
83 described in liver disease as a potential serum marker of hepatocellular carcinoma
84 (Bachert et al., 2007; Iftikhar et al., 2004; Kladney et al., 2000; Kladney et al., 2002a;
85 Marrero et al., 2005). *GOLPH2* mRNA has recently been described as an integral part of
86 a multiplex marker to detect prostate cancer from urine samples which even
87 outperformed a PSA blood test (Laxman et al., 2008).

88 In this study, we performed a comprehensive *GOLPH2* protein expression analysis in a
89 broad spectrum of normal and malignant tissues. Further, *GOLPH2* expression patterns
90 were studied in detail in different prostatic lesions. We demonstrate that *GOLPH2*
91 protein is up-regulated in most prostate cancer cases. In addition to AMACR and p63,
92 *GOLPH2* antibodies will be helpful in correct histological prostate cancer diagnosis.

2. Methods

2.1. Data mining of publicly available prostate cancer mRNA expression data

We interrogated the common gene expression databases *Oncomine* and *Arrayexpress* for differential expression of GOLPH2 mRNA in human prostate cancer and normal tissue (Parkinson et al., 2007; Rhodes et al., 2004). We identified nine studies within *Oncomine* (Dhanasekaran et al., 2001; Dhanasekaran et al., 2005; Lapointe et al., 2004; Luo et al., 2001; Luo et al., 2002; Nanni et al., 2006; Tomlins et al., 2007; Vanaja et al., 2003; Varambally et al., 2005) and one study within *Arrayexpress* (Liu et al., 2006). Altogether, these studies interrogated 305 samples of prostate cancer in combination with 148 of benign prostate tissues. From the *Oncomine* database the normalized expression values for the nine studies were extracted and analyzed using SPSS.

2.2. Prostate cancer patients

Six-hundred-fourteen prostate cancer patients who underwent radical prostatectomy between 1999 and 2005 were enclosed in this study. Patient age ranged between 43 and 74 years (median 62). Pre-operative PSA levels ranged from 0.8 to 39 ng/ml (median 7.2). 44 patients (7.2%) had received gonadotropin-releasing hormone analogues at the discretion of the referring urologist prior to surgery (median 4 weeks, range 2 – 16 weeks). Clinical follow-up data were annually assessed. PSA relapse free survival time was available for 479 patients. The median follow-up time of all cases was 17 months (range 1 – 68 months). The median follow-up time of patients without a PSA relapse was 18 months (range 4 – 68 months). 43 patients (9%) experienced a PSA relapse after a median time of 5 months (range 1 - 52). The Gleason scores (GS) in the cohort were distributed as follows: GS 2-6: 217 (35.3%) GS 7: 291 (47.4%), GS 8-10: 106 (17.3%). Four-hundred-twenty cases had organ confined carcinomas (pT2), 191 cases showed

extracapsular tumour extension (pT3). The surgical margins were clear (R0) in 444 cases, 167 cases had positive margins (R1), 3 cases were Rx. Use this tissue has been approved by the Charité University Ethics Committee under the title 'Retrospektive Untersuchung von Gewebeproben mittels immunhistochemischer Färbung und molekularbiologischer Methoden' ('Retrospective analysis of tissue samples by immunohistochemistry and molecular biological techniques') (EA1/06/2004) on 20 September 2004.

2.3. Screening Tissue Microarray construction

Formalin fixed paraffin embedded material of a representative variety (185 spots) of normal and malignant human tissues and tumour cell lines were compiled and assembled on a single block, as described (Varga et al., 2006).

2.4. Prostate Tissue Microarray construction

Formalin fixed, paraffin embedded tissue blocks of radical prostatectomy specimens were selected according to tissue availability for construction of a TMA. Each case was represented by 5 tissue cores. In all cases, benign prostatic hyperplasia (BPH) or the transitional zone, normal tissue from the peripheral zone, prostatic intraepithelial neoplasia (PIN), if present (otherwise another core from the peripheral zone), and two cores of invasive carcinoma, ideally of primary and secondary Gleason score, were selected for TMA construction. The core diameter was 1.0 mm. All cases were arranged in 40 TMA recipient paraffin blocks.

2.5. Immunohistochemistry

The TMA blocks were freshly cut (3µm) and mounted on superfrost slides (Menzel Gläser). Immunohistochemistry was conducted with the Ventana Benchmark automated

staining system (Ventana Medical Systems, Tucson, AZ) using Ventana reagents for the entire procedure. To detect GOLPH2, two commercially available antibodies (mouse monoclonal, clone 5B10, Abnova Corporation, Taipei, Taiwan, catalog number H00051280-M06, dilution 1:1000 and rabbit polyclonal, Abcam, Cambridge, UK, catalog number Ab22209, dilution 1:100) were diluted in a Ventana diluent. To detect racemase and p63, we created a cocktail of racemase (rabbit polyclonal, Biologo, Kronshagen, Germany, dilution 1:30) and p63 (clone mix 4A4/Y4A3, Neomarkers, dilution 1:200) in a Ventana diluent. Primary antibodies were detected using the UltraVIEW DAB detection kit using the benchmarks CC1m- heat induced epitope retrieval. For the racemase/p63 cocktail the signal was further enhanced with the amplification kit. Slides were counterstained with hematoxylin, dehydrated and mounted.

2.6. Evaluation of the immunohistochemical stainings

Chromogenic immunohistochemistry using both GOLPH2 antibodies was primarily conducted on a multi-tissue array constructed for antibody testing comprising 185 human tissue spots and cell lines. The immunostainings were evaluated by two genitourinary pathologists (GK, FFR) and one histopathology resident (CJ) simultaneously on a multiheaded microscope.

For both GOLPH2 and Racemase we evaluated staining intensity with a four-tiered system: 0 (negative), 1+ (weak), 2++ (moderate), 3+++ (strong) in benign tissue, PIN and invasive carcinoma. To detect also very subtle staining intensity differences, we further created a dichotomous ("tumour>normal") ratio to better indicate upregulation in tumour in comparison to adjacent normal tissue. Equal or less GOLPH2 staining intensity

in carcinomatous tissue was reported as ratio 0, higher staining intensities than in normal glands were regarded as ratio 1.

Heterogeneity of marker expression in invasive carcinoma was also recorded and diagnosed if more than 25% of the tumour showed a variation of staining intensity exceeding one scoring category. P63-immunoreactivity of the racemase/p63-cocktail was sometimes used to clearly distinguish benign and malignant glands.

2.7. Monoclonal and polyclonal GOLPH2 doublestaining by immunofluorescence

GOLPH2 is a Golgi protein. To better assess the specificity of the polyclonal and the monoclonal antibody, a double staining by immunofluorescence was conducted. Primary antibodies (mouse-anti GOLPH2, Abnova Corp., 1:4000; rabbit-anti GOLPH2, Abcam Ltd., 1:200) were co-incubated on a de-paraffinized prostate tissue slide after heat induced antigen retrieval (5 minutes, citrate buffer, pH6.0, 110°C) at room temperature for 30 minutes. Binding was detected by fluorescence labelled secondary antibodies (goat anti-rabbit-Alexa546 and goat anti-mouse-Alexa488, both from Molecular probes, catalog numbers A11010 and A11029) under a fluorescence microscope.

2.8. Antibody preincubation with immunogenic peptide

To further assess antibody specificity, the monoclonal antibody was incubated with an excess of the immunogenic peptide provided by the antibody supplier (partial recombinant protein (NP_057632, 302 a.a. - 402 a.a.) with GST, Abnova Corp., Taipei, Taiwan) at 4°C overnight prior to application to the control tissue (Figure 2F).

190 2.9. *Statistical analysis*

191 Statistical analysis was performed using SPSS, version 15.0. P values < 0.05 were
192 considered significant.

3. Results

3.1. *GOLPH2* mRNA expression in prostate cancer

We reported previously that *GOLPH2* mRNA is overexpressed in microdissected prostate cancer epithelium compared to the adjacent normal prostate epithelium from the same patient by a fold change of 2.2 (Kristiansen et al., 2005). Liu *et al.* described *GOLPH2* mRNA as overexpressed by a fold change of 3.14 in their samples (13 normal; 45 cancer), which did not correlate to tumour differentiation according to Gleason scores (Liu et al., 2006). A comprehensive analysis of the studies from *Oncomine* combining 260 samples from CaP and 135 from benign prostate normal revealed an overexpression of *GOLPH2* by a factor of 2.7 in prostate cancer ($p < 0.001$, Figure 1A).

3.2. *GOLPH2* protein expression in normal and neoplastic human tissue

Both *GOLPH2* antibodies showed identical stainings on a multi-tissue array comprising 185 tissue spots and cell lines (Figure 2A/B). Highest rates of *GOLPH2* expression were seen in adenocarcinomas of the prostate, colon and breast, but also in renal cell cancer and hepatocellular carcinoma (Table 1). Prostate cancer showed the strongest staining. *GOLPH2* expression can be observed in mesenchymal cells and epithelia, but with strongly differing intensities. As can be expected from a Golgi-associated protein, it shows a distinct semi granular dot-like staining pattern, and is localized perinuclear towards the cells apex in epithelia, whereas the rest of the cytoplasm is remarkably clear (Fig. 2A&B, Fig. 3-5). To further cross-validate antibody specificity, a double immunofluorescent staining using both antibodies was conducted and demonstrated a clear co-localisation of the antigens in the Golgi apparatus (Figure 2C-E). Again, the mono- and the polyclonal antibody showed identical staining localisations. The monoclonal antibody was preferred for further immunostaining our prostate cancer

cohort since it yielded slightly less background and a more intense signal at lower concentrations. Also, the pre-incubation of the monoclonal antibody with an excess of recombinant GOLPH2 protein completely abolished immunoreactivity (Figure 2F).

3.3. GOLPH2 immunostaining in prostate tissues

Perinuclear GOLPH2 expression is present in normal and neoplastic prostate glands with unequivocal upregulation in most hyperplastic and neoplastic glands in comparison to normal glands. Some cases of PIN and carcinoma, however, display an attenuation of the Golgi staining and an additional diffuse strong cytoplasmic immunoreactivity which was seen in 68 cases (11.1%) (Figures 3C, F).

Normal prostatic glands show finely granular GOLPH2 staining, in some instances with an almost linear pattern (Figure 3A). The staining intensity is relatively weak yielding a more golden than brownish DAB precipitate. The median GOLPH2 intensity in normal tissue was 1+ (Figure 1B). Hyperplastic glands of benign prostatic hyperplasia show a moderate to strong staining intensity (Figure 3B). Glands with slightly atypical epithelia also show a stronger immunoreactivity than normal glands. This becomes even more pronounced in high grade PIN (median intensity 2+) and invasive carcinoma (median intensity 3+) wherein the granules are much coarser and stain deeply brown which yields a well discernable contrast to adjacent benign glands (Figures 3C-G, 5C,F). The statistical differences between GOLPH2 expression in normal, PIN and carcinoma was highly significant (Figure 1B; Wilcoxon signed rank test, $p < 0.001$).

3.4. GOLPH2, histopathology and survival

GOLPH2 protein expression in prostate cancer was not associated with pT stage, differentiation grade (Gleason score) and preoperative PSA levels. There was no association with disease free survival (Cox regression, relative risk 0.969, $p=0.910$).

3.5. GOLPH2 as a potential tool for prostate cancer diagnosis

The most impressive finding of this expression analysis was a striking difference in GOLPH2 expression in normal and neoplastic prostate glands. In 237 cases (38.6%) GOLPH2 intensity was 2 scoring points higher in tumour epithelia than in normal glands, in another 324 cases (52.8%) tumoural GOLPH2 expression excelled by 1 scoring point, in 51 cases (8.3%) no differences between normal and tumour were noted and in only two cases (0.3%) normal tissue showed a stronger GOLPH2 staining than adjacent tumour. In summary, 91.4% of cases showed an upregulation of GOLPH2 in the tumour by at least 1 scoring point. This rate is even higher in the separately scored “tumour>normal” ratio. This is able to measure even subtle differences: 567/614 cases (92.3%) had a ratio of 1, only 47 cases (7.7%) had a ratio of 0.

To characterize GOLPH2 as a novel diagnostic tissue marker of prostate cancer, we conducted a careful comparison to the well established AMACR immunohistochemistry. As expected, AMACR was found overexpressed in high grade PIN (median score 1+) and invasive prostate cancer (median score 2+), whereas normal tissues were found negative (median score 0) (Figure 1B). AMACR overexpression in the tumour in direct comparison to adjacent normal tissue (“tumour>normal” ratio) was seen in 95% of cases. AMACR expression was significantly but not highly correlated to GOLPH2 expression (Table. 2, Spearman rank correlation coefficient 0.113, $p=0.005$). However, both markers also showed remarkable differences, particularly, when the tumour/normal ratio of GOLPH2

264 and AMACR were considered. Here, twenty-six of 31 AMACR negative cases (84%)
265 were identified by GOLPH2. On the other hand, 42 of 47 cases (89%) without GOLPH2
266 up regulation were AMACR positive. Five cases were concordantly negative, 541 cases
267 were positive for both markers (Table 3). Four of the five cases negative for both
268 markers were of higher Gleason scores. Examples of the comparison of AMACR and
269 GOLPH2 expression in prostate tissues are shown in Figures 4 and 5.

270 The histologically evident intratumoural heterogeneity of prostate cancer is also reflected
271 in biomarker expression. In this study, intratumoural AMACR and GOLPH2
272 heterogeneity of expression was also evaluated. AMACR has a considerably higher
273 degree of heterogeneous expression (45% of cases) than GOLPH2 (25%). This
274 heterogeneity (Figure 4E) can be troublesome in small tumour foci. In forty-three cases
275 one of two TMA tumour cores was completely AMACR negative, whereas the other
276 core of the same case showed some immunoreactivity. Of these AMACR negative cores,
277 GOLPH2 was up-regulated in 36 cases (84%).

278 The combination of GOLPH2 and AMACR showed expression of either marker in 99.2%
279 of cancer cases, which advocates a combined use of AMACR and GOLPH2 as positive
280 confirmative markers of prostate cancer.

4. Discussion

This is the first report on GOLPH2 (Golgi Protein 73, GP73) protein expression in prostate tissues validated on a large cohort of clinically detected prostate cancer specimens following radical prostatectomy. We have recently shown that *GOLPH2* mRNA is among the top up-regulated transcripts in prostate cancer (Kristiansen et al., 2005), which is in line with other profiling studies (Dhanasekaran et al., 2001; Dhanasekaran et al., 2005; Lapointe et al., 2004; Liu et al., 2006; Luo et al., 2001; Luo et al., 2002; Nanni et al., 2006; Tomlins et al., 2007; Vanaja et al., 2003; Varambally et al., 2005). In our meta-analysis of publicly available expression data encompassing 260 prostate cancer cases, a mean change fold of 2.7 for *GOLPH2* upregulation in cancerous tissues was found. However, a detailed tissue based *in situ* analysis of *GOLPH2* protein in prostate tissues was lacking so far. Very recently, this widely acknowledged upregulation of *GOLPH2* was put into practise: Laxman et al. included *GOLPH2* in a multiplex RT-PCR panel of markers composed of transcripts known to be overexpressed in prostate cancer, which, as a urine based screening test, allows detecting prostate cancer with a higher sensitivity than a classical PSA blood test (Laxman et al., 2008).

GOLPH2 is a 73kDa Golgi apparatus associated protein coded by the gene *GOLM1* located on chromosome 9q21.33 and was originally cloned from a library derived from liver tissue of a patient with adult giant-cell hepatitis (Kladney et al., 2000). The initial report also described *GOLPH2* expression in a variety of other human tissues on RNA and protein level and demonstrated colocalization of *GOLPH2* with giantin, a type II Golgi membrane protein, located at the cis – and medial-Golgi compartment. Structurally, *GOLPH2* protein consists of a short cytoplasmic N-terminus, a membrane-spanning region, some coiled-coil domains and a longer luminal C-terminus with several potential glycosylation sites. The functions and the mechanisms of *GOLPH2* regulation in

306 normal and neoplastic tissues are still unclear. It can be generally assumed, that it is
307 either involved in posttranslational protein modification, transport of secretory proteins,
308 cell signalling regulation or simply maintenance of Golgi apparatus function. Functional
309 assays are necessary to clarify, if GOLPH2 overexpression confers pro-tumourigenic
310 properties to tumour cells and how it is regulated. First colocalization experiments with
311 GPP130, another Golgi marker, hinted at a differential colocalization between with
312 GOLPH2 in normal and malignant prostate tissues, which deserves further study.
313 GOLPH2 has several potential glycosylation sites and up to 75% of GOLPH2 secreted
314 from hepatocytes is fucosylated, but so far the glycosylation patterns of GOLPH2 in
315 malignant and normal prostatic epithelia have not been analysed (Norton et al., 2007).
316 In the liver cancer cell line HepG2 GOLPH2 was found strongly up-regulated after
317 adenoviral infection, which suggested GOLPH2 as a marker of viral infection in liver
318 tissue and which was confirmed in following studies incorporating clinical samples
319 (Kladney et al., 2002a; Kladney et al., 2002b). More recently, GOLPH2 was found up-
320 regulated in serum of patients with hepatocellular carcinoma (HCC) compared to
321 healthy individuals and has been proposed as a novel serum marker of HCC, which is
322 more sensitive than alpha-fetoprotein (Block et al., 2005; Marrero et al., 2005).
323 Apparently, GOLPH2 overexpressing hepatocytes secrete this normally membrane bound
324 Golgi protein after cleavage into the serum which can be diagnostically utilized (Bachert
325 et al., 2007). We can confirm the GOLPH2 expression in HCC, however, the finding that
326 adenocarcinomas of the colo-rectum, the breast and the prostate showed equally strong
327 or even stronger immunostainings, argues against GOLPH2/GP73 as a HCC specific
328 tissue marker. This finding also implies, that further serum analysis of non-HCC cancer
329 patients, especially prostate cancer patients, are clearly necessary, before the role of
330 GOLPH2/GP73 as a serum marker specific of HCC can be further established.

331 The histological diagnosis of prostate cancer mainly rests on the conventional
332 parameters of morphological architecture and cytology. PSA serum screening has led to
333 an increase of prostate needle biopsies in the last two decades, which in turn increased
334 the rate of difficult diagnostic situations (small carcinoma infiltrates vs. benign mimickers
335 of carcinoma) where immunohistochemical tests are necessary. Loss of basal cells is a
336 hallmark of prostate cancer hence high molecular weight cytokeratins (HMWCK) and
337 p63 have become widely used basal cell tissue markers. However, even with a loss of
338 basal cells, cancer diagnosis can be problematic in some cases. Additional markers of
339 prostate cancer are desirable. So far only AMACR/racemase has gained wider
340 acceptance as a positive marker of prostate cancer, although it has two well known
341 limitations: intratumoural heterogeneity, which was confirmed in 45% of our cases, and
342 AMACR negative carcinomas (Murphy et al., 2007; Wang et al., 2006). In our series, 31
343 completely AMACR negative carcinomas (5%) and another 43 cases (7%) in which one
344 of both tumour cores on the TMA was negative, were seen. In these 12% of cases,
345 which might have been considered negative on a needle biopsy an additional GOLPH2
346 immunostaining would have allowed a cancer diagnosis in 84% of cases. This is partially
347 due to the considerably lower rate of intratumoural heterogeneity of GOLPH2, which
348 was 25% in our series. These findings clearly advocate the use of GOLPH2 as an
349 additional ancillary positive marker for the histological detection of prostate cancer.
350 Comparable to the introduction of AMACR we would expect that the number of
351 unclear cases can be further lowered by GOLPH2, which would help to avoid costly and
352 unnecessary re-biopsies (Jiang et al., 2004). Although a GOLPH2 immunostaining is not
353 as easy to read as an AMACR staining at first sight, mainly because of the physiological
354 basal GOLPH2 expression in normal tissues, we think that the internal positive control of
355 immunoreactivity in normal tissues can also be seen as an advantage. Also, the

characteristic Golgi pattern is another indicator of specific immunoreactivity, whereas a general overstaining of a slide is often more diffusely cytoplasmic.

In spite of our comprehensive description of GOLPH2 as a positive marker of malignancy, we would hesitate to recommend using GOLPH2 as the primary second-line antibody after basal cell markers for determining malignancy. First, its sensitivity is slightly lower (92.3%) than AMACR (95.0%), which is of course compensated for by its higher homogeneity. Secondly and more importantly, definition of a positive test result requires adjacent normal glands for direct comparison, since high grade PIN and hyperplastic benign glands can also show GOLPH2 upregulation. It can be difficult or even impossible to diagnose an atypical focus which lacks adjacent normal glands by GOLPH2 immunohistochemistry alone. The comparison to normal tissue is mandatory to obtain a valid result. Another caveat stems from the construction of our TMA, which has been compiled after central review of 640 fully embedded prostatectomy specimens in order to allow an immunohistochemical evaluation of representative normal and tumour tissue. Benign cancer mimickers, which can be particularly problematic to diagnose on needle biopsies, were not intentionally sampled. Further validation of the diagnostic value of GOLPH2 in rare cancer variants and benign cancer mimickers is necessary.

In summary, this study is the first to confirm on protein level the GOLPH2 up-regulation in prostate cancer which has been suggested in preceding mRNA profiling studies. The high rate of GOLPH2 protein overexpression which is also seen in AMACR-negative prostate cancer cases suggests its use as an additional ancillary positive tissue marker of prostate cancer.

379 **5. Acknowledgments**

380 We are grateful to Britta Beyer and Silvia Behnke for excellent technical assistance. The
381 photographic support of Norbert Wey and André Wethmar is greatly acknowledged.
382 Thanks to Christian Zuber, PhD, and Jürgen Roth, MD, (Division of Cell and Molecular
383 Pathology, Department of Pathology, USZ) for helpful discussions on the GOLPH2
384 localisation.

385 Table 1 GOLPH2 expression in normal and neoplastic human tissues and cell lines
386
387

Tissue/cell line (n)	GOLPH2 negative	GOLPH2 +	GOLPH2 ++	GOLPH2 +++
Normal testis (2)	0	2	0	0
Seminoma (2)	0	1	1	0
Teratoma (2)	0	1	1	0
Placenta (2)	0	2	0	0
Invasive lobular breast carcinoma (4)	0	0	3	1
Invasive ductal breast cancer (4)	0	1	2	1
Cholangiocarcinoma (2)	0	0	1	1
Hepatocellular carcinoma (HCC) (2)	0	0	1	1
lung Adenocarcinoma (1)	0	0	1	0
lung squamous cell carcinoma (1)	1	0	0	0
lung small cell carcinoma (1)	0	1	0	0
Serous ovarian carcinoma (2)	1	1	0	0
Ovarian endometrioid carcinoma (1)	0	0	1	0
Ovarian mucinous carcinoma (1)	0	0	1	0
Endometrium endometrioid carcinoma (2)	0	1	0	1
Endometrium serous carcinoma (2)	0	1	1	0
Colon adenocarcinoma (4)	0	1	1	2
GIST (1)	0	0	1	0
Skin squamous cell carcinoma (2)	1	1	0	0
Merkel cell carcinoma (1)	0	1	0	0
Anaplastic oligodendroglioma (1)	0	1	0	0
Anaplastic astrocytoma (1)	0	1	0	0
Glioblastoma multiforme (1)	0	0	1	0
Thyroid papillary carcinoma (2)	0	1	0	1
Thyroid follicular carcinoma (1)	0	0	1	0
Thyroid anaplastic carcinoma (1)	0	0	0	1
Normal kidney (2)	0	2	0	0
Clear cell renal cell carcinoma (4)	0	0	0	2
papillary renal cell carcinoma (2)	0	0	0	2
Urothelial carcinoma, bladder (4)	0	0	3	1
Adenocarcinoma, prostate (4)	0	0	1	3
Benign prostatic hyperplasia (2)	0	0	2	0
Normal liver (2)	0	2	0	0
Tonsils (3)	0	3	0	0
Non-Hodgkin Lymphoma (4)	0	2	2	0
Hodgkin Lymphoma (1)	1	0	0	0
Melanoma (1)	0	1	0	0
HA98 (2) (melanoma)	0	0	2	0
HN2004 (2) (melanoma)	0	0	0	2
PF2000 (2) (melanoma)	0	0	2	0
MET5A (2) (mesothelioma)	0	0	2	0
SW480 (2) (colon cancer)	0	2	0	0
786-O (2) (renal cell cancer)	0	0	0	2
H69 (2) (lung cancer)	0	0	2	0
MCF-7 (2) (breast cancer)	0	0	2	0
SK BR 7 (2) (breast cancer)	0	2	0	0
HELA (2) (cervical cancer)	0	2	0	0
PC3 (2) (prostate cancer)	0	2	0	0
293-T (2) (human embryonal kidney)	0	2	0	0

388 Table 2 GOLPH2 protein expression in prostate cancer

	GOLPH2 Expression			p-value
	1+	2+	3+	
All cases	10 (1.6%)	275 (44.8%)	329 (53.6%)	
Age				0.321
≤62	6 (1.9%)	143 (46.3%)	160 (51.8%)	
>62	4 (1.3%)	132 (43.3%)	169 (55.4%)	
Pre-OP PSA*				0.475
≤10ng/ml	5 (1.1%)	197 (44.6%)	240 (54.3%)	
>10ng/ml	5 (3.0%)	73 (44.2%)	87 (52.7%)	
pT-status				0.267
pT2	8 (1.9%)	194 (45.9%)	221 (52.2%)	
pT3/4 ⁺	2 (1.0%)	81 (42.4%)	108 (56.5%)	
Gleason sum				0.264
3-6	1 (0.5%)	92 (42.4%)	124 (57.1%)	
7	7 (2.4%)	136 (46.7%)	148 (50.9%)	
8-10	2 (1.9%)	47 (44.3%)	57 (53.8%)	
Residual tumour**				0.457
R0	6 (1.4%)	206 (46.4%)	232 (52.3%)	
R1	4 (2.4%)	68 (40.7%)	95 (56.9%)	
AMACR expression				0.005
0	2 (10.5%)	7 (36.8%)	10 (52.6%)	
1+	3 (3%)	53 (52.5%)	45 (44.6%)	
2+	2 (0.6%)	152 (47.2%)	168 (52.2%)	
3+	3 (1.7%)	63 (36.6%)	106 (61.6%)	

389 Abbreviations: Preoperative PSA = Pre-Op PSA, tumour stage = pT-status.

390 * Preoperative PSA was not available for seven cases

391 ⁺ One case was pT4

392 ** Three cases were Rx

393

394 Table 3 Tumour/Normal ratio of AMACR and GOLPH2 expression in prostate cancer
 395

		GOLPH2 tumour>normal		Total AMACR
		No	Yes	
AMACR tumour>normal	No	5	26	31 (5%)
	Yes	42	541	583 (95%)
Total GOLPH2		47 (7.7%)	567 (92.3%)	

396

397

Figure Legends

Figure 1. GOLPH2 Expression in prostate tissues on mRNA and protein level

A Boxplot of the combined normalized expression values of the nine studies from Oncomine interrogating normal and cancerous prostate tissues. The fold changes and the respective p-values are indicated above the brackets. FC: fold change; N: normal prostate; CaP: prostate cancer tissue. The open circles indicate outliers. **B** Illustration of the progression of GOLPH2 (on the left) and AMACR expression (on the right) from normal tissue via PIN to invasive carcinoma (immunohistochemical data).

Figure 2. Characterization of GOLPH2 antibodies

A/B Chromogenic immunocytochemistry of the paraffin embedded melanoma cell line PF2000. Both antibodies (**A** - mouse monoclonal, Abnova, **B** – rabbit polyclonal, Abcam) show a strong semi-granular perinuclear staining which is suggestive of a Golgi pattern. **C-D** Immunofluorescent double staining of a prostate cancer gland using both GOLPH2 antibodies (**C** – mouse monoclonal, **D** – rabbit polyclonal). The signal of both antibodies is clearly located to the golgi apparatus, which can now be appreciated by the higher resolution of immunofluorescence. Figure **E** demonstrates the colocalization of the immunoreactivity of both antibodies (plus DAPI staining) and it also shows that the polyclonal antibody (red signal) has a less favourable signal to background ratio. Figure **F1** shows a GOLPH2 immunohistochemistry (monoclonal antibody) of prostate cancer tissue (lower part- malignant glands, upper part- normal glands), in Figure **F2** a consecutive section of the same case was immunostained after pre-incubation of the antibody with an excess of the immunogenic GOLPH2 peptide, which abolishes immunoreactivity.

423

424 **Figure 3. GOLPH2 expression in prostate tissues**

425 **A** Normal secretory epithelium of normal prostate glands (immunoreactivity score 1+). **B**
426 Hyperplastic gland with stronger GOLPH2 expression (score 2+). **C** Transition of normal
427 epithelium (arrowheads) to high grade PIN. Note prominent nucleoli (arrows). This PIN
428 has a strong GOLPH2 immunoreactivity (3+) and shows an additional diffuse cytoplasmic
429 staining. **D** Gleason 3+3=6 adenocarcinoma (central) infiltrating in between normal
430 glands (marked "N"). Note the upregulation of GOLPH2 (3+) in comparison to normal
431 glands. **E** Same case at a higher magnification. Note the characteristic Golgi pattern. **F**
432 Gleason 3+3=6 adenocarcinoma, with a more diffuse cytoplasmic GOLPH2 staining
433 (3+). Note neural invasion (lower left). **G** High grade adenocarcinoma (Gleason score
434 3+4=7) with a strong and coarse GOLPH2 staining (3+).

435

436 **Figure 4. Comparison between AMACR/p63 and GOLPH2 immunohistochemistry**

437 **A** AMACR expression in invasive cancer glands. Epithelium of normal glands, with a
438 p63-positive basal cell layer, is AMACR negative. **B** Sequential section showing GOLPH2
439 up-regulation in matching cancer glands (score 2+), adjacent normal glands are weakly
440 GOLPH2 positive (score 1+). **C** shows an AMACR-negative example of invasive prostate
441 cancer, whereas the same tumour has a significant upregulation of GOLPH2 (**D**) in
442 comparison to normal glands (upper left corner, lower right corner). The case depicted
443 in **E&F** has no included normal glands, but nonetheless a very strong GOLPH2
444 expression (3+), which is rarely seen in normal glands.

445

446 **Figure 5. Two examples (A-C, D-F) of prostate needle biopsies (H&E,**
447 **AMACR/p63, GOLPH2)**

448 **A** Prostate needle biopsy with a small focus of a Gleason 3+3 adenocarcinoma (arrow).
449 Sequential sections of this focus show a lack of p63-positive basal cells and a moderate
450 AMACR-immunoreactivity (**B**). GOLPH2 is moderately-strongly expressed in these glands,
451 compared to adjacent normal glands (arrowheads), which have a weaker GOLPH2
452 staining (**C**).
453 **D** Another example of a prostate needle biopsy with atypical glands, some are macro-
454 acinar (arrow), some (lower right) are smaller (*). **E** The AMACR/p63-cocktail
455 demonstrates a continuous basal cell layer in larger normal gland on top (marked "N"),
456 the macroacinar glands directly adjacent to it and the microacinar proliferates in the
457 lower right corner have no basal cells. In between is a larger gland with a disrupted
458 basal cell layer, probably diagnostic of a high grade PIN. All these glands are strongly
459 positive for AMACR and for GOLPH2 (**F**). It is of importance to note, that in this case
460 both markers (AMACR, GOLPH2) do not differentiate between the high grade PIN and
461 the invasive carcinoma.

462 References

- 463 Bachert, C., Fimmel, C. & Linstedt, A.D. (2007). Endosomal trafficking and proprotein
464 convertase cleavage of cis Golgi protein GP73 produces marker for hepatocellular
465 carcinoma. *Traffic*, **8**, 1415-23.
- 466 Block, T.M., Comunale, M.A., Lowman, M., Steel, L.F., Romano, P.R., Fimmel, C.,
467 Tennant, B.C., London, W.T., Evans, A.A., Blumberg, B.S., Dwek, R.A., Mattu,
468 T.S. & Mehta, A.S. (2005). Use of targeted glycoproteomics to identify serum
469 glycoproteins that correlate with liver cancer in woodchucks and humans. *Proc*
470 *Natl Acad Sci U S A*, **102**, 779-84.
- 471 Brawer, M.K., Peehl, D.M., Stamey, T.A. & Bostwick, D.G. (1985). Keratin
472 immunoreactivity in the benign and neoplastic human prostate. *Cancer Res*, **45**,
473 3663-7.
- 474 Dhanasekaran, S.M., Barrette, T.R., Ghosh, D., Shah, R., Varambally, S., Kurachi, K.,
475 Pienta, K.J., Rubin, M.A. & Chinnaiyan, A.M. (2001). Delineation of prognostic
476 biomarkers in prostate cancer. *Nature*, **412**, 822-6.
- 477 Dhanasekaran, S.M., Dash, A., Yu, J., Maine, I.P., Laxman, B., Tomlins, S.A., Creighton,
478 C.J., Menon, A., Rubin, M.A. & Chinnaiyan, A.M. (2005). Molecular profiling of
479 human prostate tissues: insights into gene expression patterns of prostate
480 development during puberty. *Faseb J*, **19**, 243-5.
- 481 Epstein, J.I. (2004). Diagnosis and reporting of limited adenocarcinoma of the prostate
482 on needle biopsy. *Mod Pathol*, **17**, 307-15.
- 483 Epstein, J.I. & Herawi, M. (2006). Prostate needle biopsies containing prostatic
484 intraepithelial neoplasia or atypical foci suspicious for carcinoma: implications for
485 patient care. *J Urol*, **175**, 820-34.
- 486 Iftikhar, R., Kladney, R.D., Havlioglu, N., Schmitt-Graff, A., Gusmirovic, I., Solomon, H.,
487 Luxon, B.A., Bacon, B.R. & Fimmel, C.J. (2004). Disease- and cell-specific
488 expression of GP73 in human liver disease. *Am J Gastroenterol*, **99**, 1087-95.
- 489 Jiang, Z., Iczkowski, K.A., Woda, B.A., Tretiakova, M. & Yang, X.J. (2004). P504S
490 immunostaining boosts diagnostic resolution of "suspicious" foci in prostatic
491 needle biopsy specimens. *Am J Clin Pathol*, **121**, 99-107.
- 492 Jiang, Z., Woda, B.A., Rock, K.L., Xu, Y., Savas, L., Khan, A., Pihan, G., Cai, F., Babcook,
493 J.S., Rathanaswami, P., Reed, S.G., Xu, J. & Fanger, G.R. (2001). P504S: a new
494 molecular marker for the detection of prostate carcinoma. *Am J Surg Pathol*, **25**,
495 1397-404.
- 496 Kaleem, Z., Swanson, P.E., Vollmer, R.T. & Humphrey, P.A. (1998). Prostatic
497 adenocarcinoma with atrophic features: a study of 202 consecutive completely
498 embedded radical prostatectomy specimens. *Am J Clin Pathol*, **109**, 695-703.
- 499 Kladney, R.D., Bulla, G.A., Guo, L., Mason, A.L., Tollefson, A.E., Simon, D.J., Koutoubi,
500 Z. & Fimmel, C.J. (2000). GP73, a novel Golgi-localized protein upregulated by
501 viral infection. *Gene*, **249**, 53-65.
- 502 Kladney, R.D., Cui, X., Bulla, G.A., Brunt, E.M. & Fimmel, C.J. (2002a). Expression of
503 GP73, a resident Golgi membrane protein, in viral and nonviral liver disease.
504 *Hepatology*, **35**, 1431-40.
- 505 Kladney, R.D., Tollefson, A.E., Wold, W.S. & Fimmel, C.J. (2002b). Upregulation of the
506 Golgi protein GP73 by adenovirus infection requires the E1A CtBP interaction
507 domain. *Virology*, **301**, 236-46.
- 508 Kristiansen, G., Pilarsky, C., Wissmann, C., Kaiser, S., Bruemmendorf, T., Roepcke, S.,
509 Dahl, E., Hinzmann, B., Specht, T., Pervan, J., Stephan, C., Loening, S., Dietel, M.

- & Rosenthal, A. (2005). Expression profiling of microdissected matched prostate cancer samples reveals CD166/MEMD and CD24 as new prognostic markers for patient survival. *J Pathol*, **205**, 359-76.
- Lapointe, J., Li, C., Higgins, J.P., van de Rijn, M., Bair, E., Montgomery, K., Ferrari, M., Egevad, L., Rayford, W., Bergerheim, U., Ekman, P., DeMarzo, A.M., Tibshirani, R., Botstein, D., Brown, P.O., Brooks, J.D. & Pollack, J.R. (2004). Gene expression profiling identifies clinically relevant subtypes of prostate cancer. *Proc Natl Acad Sci U S A*, **101**, 811-6.
- Laxman, B., Morris, D.S., Yu, J., Siddiqui, J., Cao, J., Mehra, R., Lonigro, R.J., Tsodikov, A., Wei, J.T., Tomlins, S.A. & Chinnaiyan, A.M. (2008). A first-generation multiplex biomarker analysis of urine for the early detection of prostate cancer. *Cancer Res*, **68**, 645-9.
- Liu, P., Ramachandran, S., Ali Seyed, M., Scharer, C.D., Laycock, N., Dalton, W.B., Williams, H., Karanam, S., Datta, M.W., Jaye, D.L. & Moreno, C.S. (2006). Sex-determining region Y box 4 is a transforming oncogene in human prostate cancer cells. *Cancer Res*, **66**, 4011-9.
- Luo, J., Duggan, D.J., Chen, Y., Sauvageot, J., Ewing, C.M., Bittner, M.L., Trent, J.M. & Isaacs, W.B. (2001). Human prostate cancer and benign prostatic hyperplasia: molecular dissection by gene expression profiling. *Cancer Res*, **61**, 4683-8.
- Luo, J.H., Yu, Y.P., Cieply, K., Lin, F., Deflavia, P., Dhir, R., Finkelstein, S., Michalopoulos, G. & Becich, M. (2002). Gene expression analysis of prostate cancers. *Mol Carcinog*, **33**, 25-35.
- Magee, J.A., Araki, T., Patil, S., Ehrig, T., True, L., Humphrey, P.A., Catalona, W.J., Watson, M.A. & Milbrandt, J. (2001). Expression profiling reveals hepsin overexpression in prostate cancer. *Cancer Res*, **61**, 5692-6.
- Marrero, J.A., Romano, P.R., Nikolaeva, O., Steel, L., Mehta, A., Fimmel, C.J., Comunale, M.A., D'Amelio, A., Lok, A.S. & Block, T.M. (2005). GP73, a resident Golgi glycoprotein, is a novel serum marker for hepatocellular carcinoma. *J Hepatol*, **43**, 1007-12.
- Murphy, A.J., Hughes, C.A., Lannigan, G., Sheils, O., O'Leary, J. & Loftus, B. (2007). Heterogeneous expression of alpha-methylacyl-CoA racemase in prostatic cancer correlates with Gleason score. *Histopathology*, **50**, 243-51.
- Nanni, S., Priolo, C., Grasselli, A., D'Eletto, M., Merola, R., Moretti, F., Gallucci, M., De Carli, P., Sentinelli, S., Cianciulli, A.M., Mottolese, M., Carlini, P., Arcelli, D., Helmer-Citterich, M., Gaetano, C., Loda, M., Pontecorvi, A., Bacchetti, S., Sacchi, A. & Farsetti, A. (2006). Epithelial-restricted gene profile of primary cultures from human prostate tumors: a molecular approach to predict clinical behavior of prostate cancer. *Mol Cancer Res*, **4**, 79-92.
- Norton, P.A., Comunale, M.A., Krakover, J., Rodemich, L., Pirog, N., D'Amelio, A., Philip, R., Mehta, A.S. & Block, T.M. (2007). N-linked glycosylation of the liver cancer biomarker GP73. *J Cell Biochem*.
- Parekh, D.J., Ankerst, D.P., Troyer, D., Srivastava, S. & Thompson, I.M. (2007). Biomarkers for prostate cancer detection. *J Urol*, **178**, 2252-9.
- Parkinson, H., Kapushesky, M., Shojatalab, M., Abeygunawardena, N., Coulson, R., Farne, A., Holloway, E., Kolesnykov, N., Lilja, P., Lukk, M., Mani, R., Rayner, T., Sharma, A., William, E., Sarkans, U. & Brazma, A. (2007). ArrayExpress--a public database of microarray experiments and gene expression profiles. *Nucleic Acids Res*, **35**, D747-50.

- Rhodes, D.R., Sanda, M.G., Otte, A.P., Chinnaiyan, A.M. & Rubin, M.A. (2003). Multiplex biomarker approach for determining risk of prostate-specific antigen-defined recurrence of prostate cancer. *J Natl Cancer Inst*, **95**, 661-8.
- Rhodes, D.R., Yu, J., Shanker, K., Deshpande, N., Varambally, R., Ghosh, D., Barrette, T., Pandey, A. & Chinnaiyan, A.M. (2004). ONCOMINE: a cancer microarray database and integrated data-mining platform. *Neoplasia*, **6**, 1-6.
- Rubin, M.A., Zhou, M., Dhanasekaran, S.M., Varambally, S., Barrette, T.R., Sanda, M.G., Pienta, K.J., Ghosh, D. & Chinnaiyan, A.M. (2002). alpha-Methylacyl coenzyme A racemase as a tissue biomarker for prostate cancer. *Jama*, **287**, 1662-70.
- Signoretti, S., Waltregny, D., Dilks, J., Isaac, B., Lin, D., Garraway, L., Yang, A., Montironi, R., McKeon, F. & Loda, M. (2000). p63 is a prostate basal cell marker and is required for prostate development. *Am J Pathol*, **157**, 1769-75.
- Stamey, T.A., Warrington, J.A., Caldwell, M.C., Chen, Z., Fan, Z., Mahadevappa, M., McNeal, J.E., Nolley, R. & Zhang, Z. (2001). Molecular genetic profiling of Gleason grade 4/5 prostate cancers compared to benign prostatic hyperplasia. *J Urol*, **166**, 2171-7.
- Tomlins, S.A., Mehra, R., Rhodes, D.R., Cao, X., Wang, L., Dhanasekaran, S.M., Kalyana-Sundaram, S., Wei, J.T., Rubin, M.A., Pienta, K.J., Shah, R.B. & Chinnaiyan, A.M. (2007). Integrative molecular concept modeling of prostate cancer progression. *Nat Genet*, **39**, 41-51.
- Vanaja, D.K., Chevillet, J.C., Iturria, S.J. & Young, C.Y. (2003). Transcriptional silencing of zinc finger protein 185 identified by expression profiling is associated with prostate cancer progression. *Cancer Res*, **63**, 3877-82.
- Varambally, S., Dhanasekaran, S.M., Zhou, M., Barrette, T.R., Kumar-Sinha, C., Sanda, M.G., Ghosh, D., Pienta, K.J., Sewalt, R.G., Otte, A.P., Rubin, M.A. & Chinnaiyan, A.M. (2002). The polycomb group protein EZH2 is involved in progression of prostate cancer. *Nature*, **419**, 624-9.
- Varambally, S., Yu, J., Laxman, B., Rhodes, D.R., Mehra, R., Tomlins, S.A., Shah, R.B., Chandran, U., Monzon, F.A., Becich, M.J., Wei, J.T., Pienta, K.J., Ghosh, D., Rubin, M.A. & Chinnaiyan, A.M. (2005). Integrative genomic and proteomic analysis of prostate cancer reveals signatures of metastatic progression. *Cancer Cell*, **8**, 393-406.
- Varga, Z., Theurillat, J.P., Filonenko, V., Sasse, B., Odermatt, B., Jungbluth, A.A., Chen, Y.T., Old, L.J., Knuth, A., Jager, D. & Moch, H. (2006). Preferential nuclear and cytoplasmic NY-BR-1 protein expression in primary breast cancer and lymph node metastases. *Clin Cancer Res*, **12**, 2745-51.
- Wang, J., Weng, J., Cai, Y., Penland, R., Liu, M. & Ittmann, M. (2006). The prostate-specific G-protein coupled receptors PSGR and PSGR2 are prostate cancer biomarkers that are complementary to alpha-methylacyl-CoA racemase. *Prostate*, **66**, 847-57.
- Xu, J., Stolk, J.A., Zhang, X., Silva, S.J., Houghton, R.L., Matsumura, M., Vedvick, T.S., Leslie, K.B., Badaro, R. & Reed, S.G. (2000). Identification of differentially expressed genes in human prostate cancer using subtraction and microarray. *Cancer Res*, **60**, 1677-82.
- Zheng, S.L., Sun, J., Cheng, Y., Li, G., Hsu, F.C., Zhu, Y., Chang, B.L., Liu, W., Kim, J.W., Turner, A.R., Gielzak, M., Yan, G., Isaacs, S.D., Wiley, K.E., Sauvageot, J., Chen, H.S., Gurganus, R., Mangold, L.A., Trock, B.J., Gronberg, H., Duggan, D., Carpten, J.D., Partin, A.W., Walsh, P.C., Xu, J. & Isaacs, W.B. (2007). Association

606 between two unlinked loci at 8q24 and prostate cancer risk among European
607 Americans. *J Natl Cancer Inst*, **99**, 1525-33.
608 Zhou, M., Aydin, H., Kanane, H. & Epstein, J.I. (2004). How often does alpha-
609 methylacyl-CoA-racemase contribute to resolving an atypical diagnosis on
610 prostate needle biopsy beyond that provided by basal cell markers? *Am J Surg*
611 *Pathol*, **28**, 239-43.
612 Zhou, M., Jiang, Z. & Epstein, J.I. (2003). Expression and diagnostic utility of alpha-
613 methylacyl-CoA-racemase (P504S) in foamy gland and pseudohyperplastic
614 prostate cancer. *Am J Surg Pathol*, **27**, 772-8.
615
616

Figure 1

A



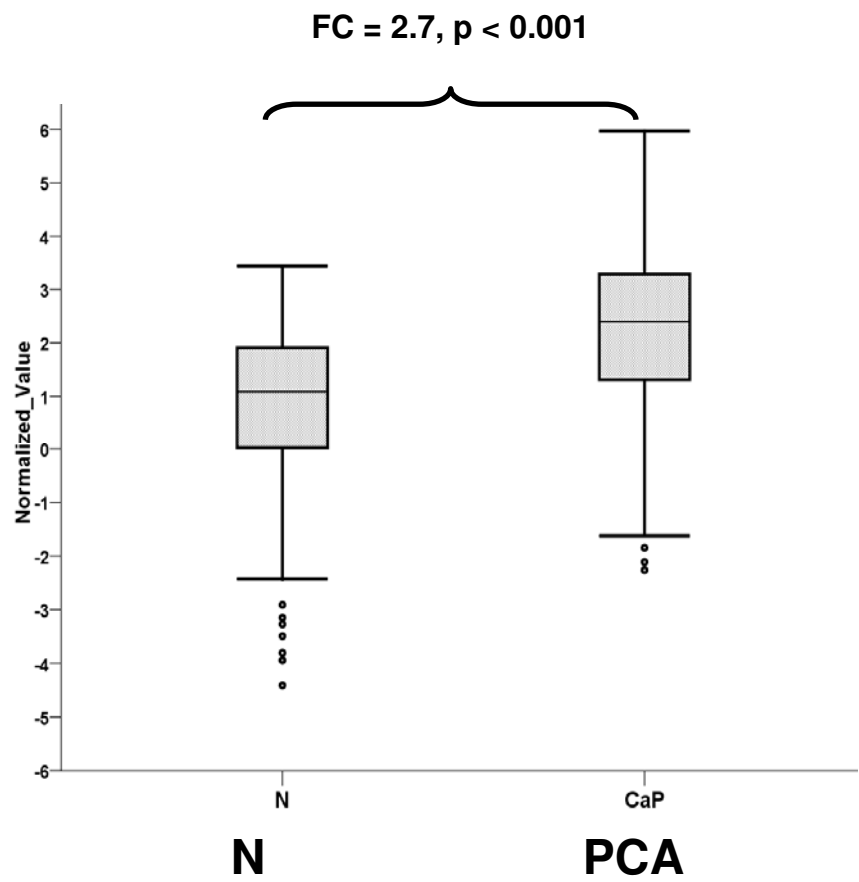

B

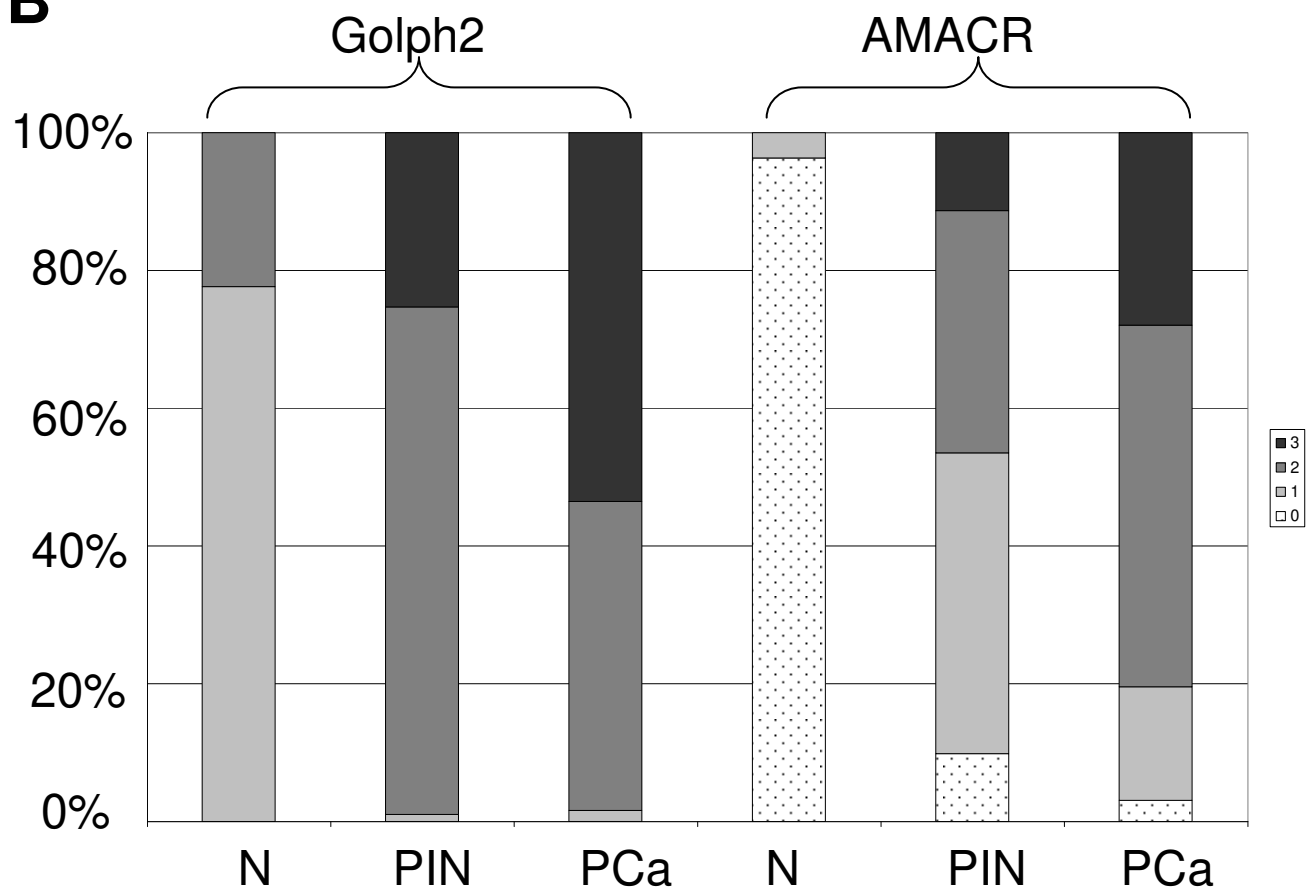

Figure 2

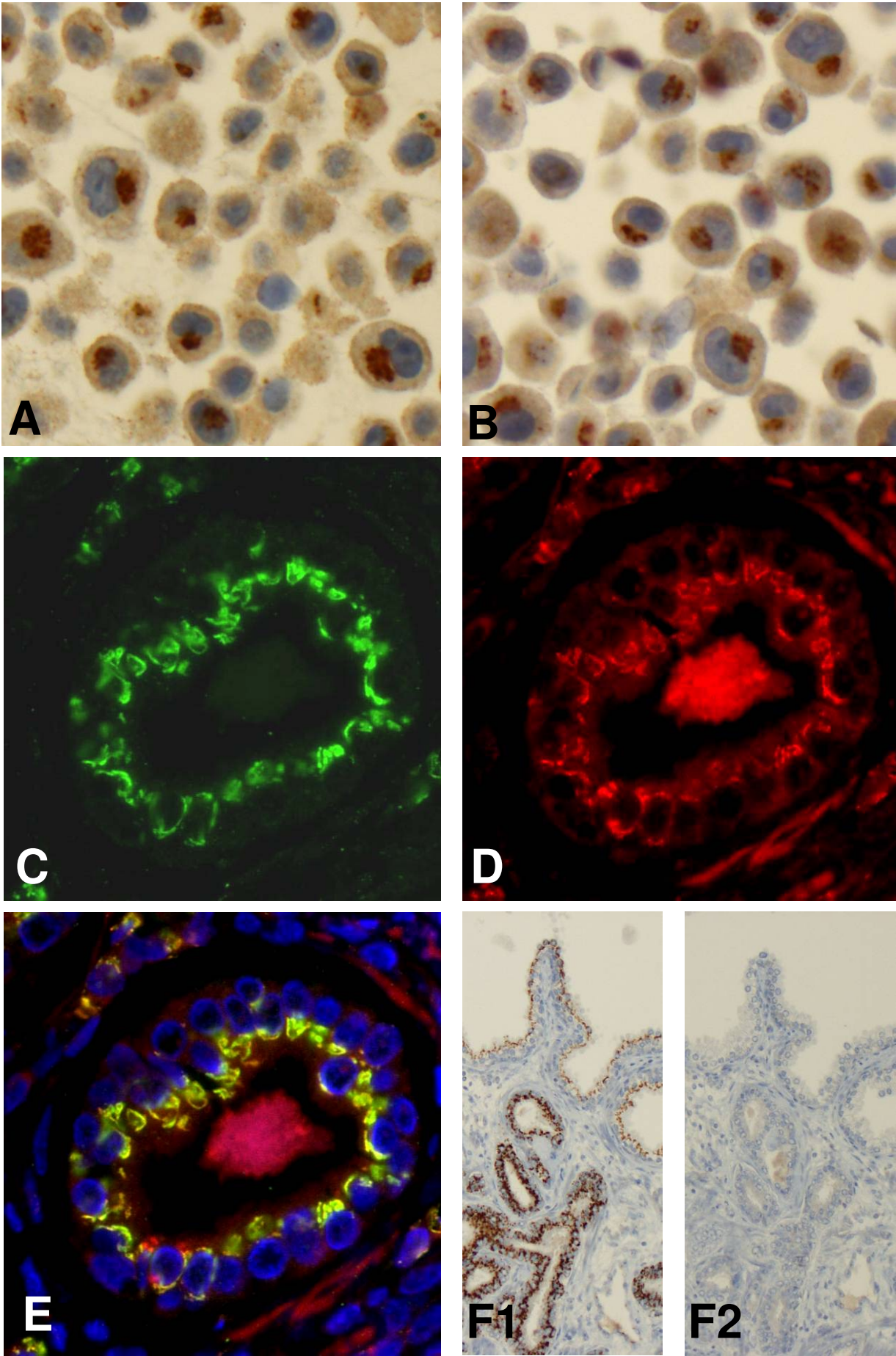

Figure 3

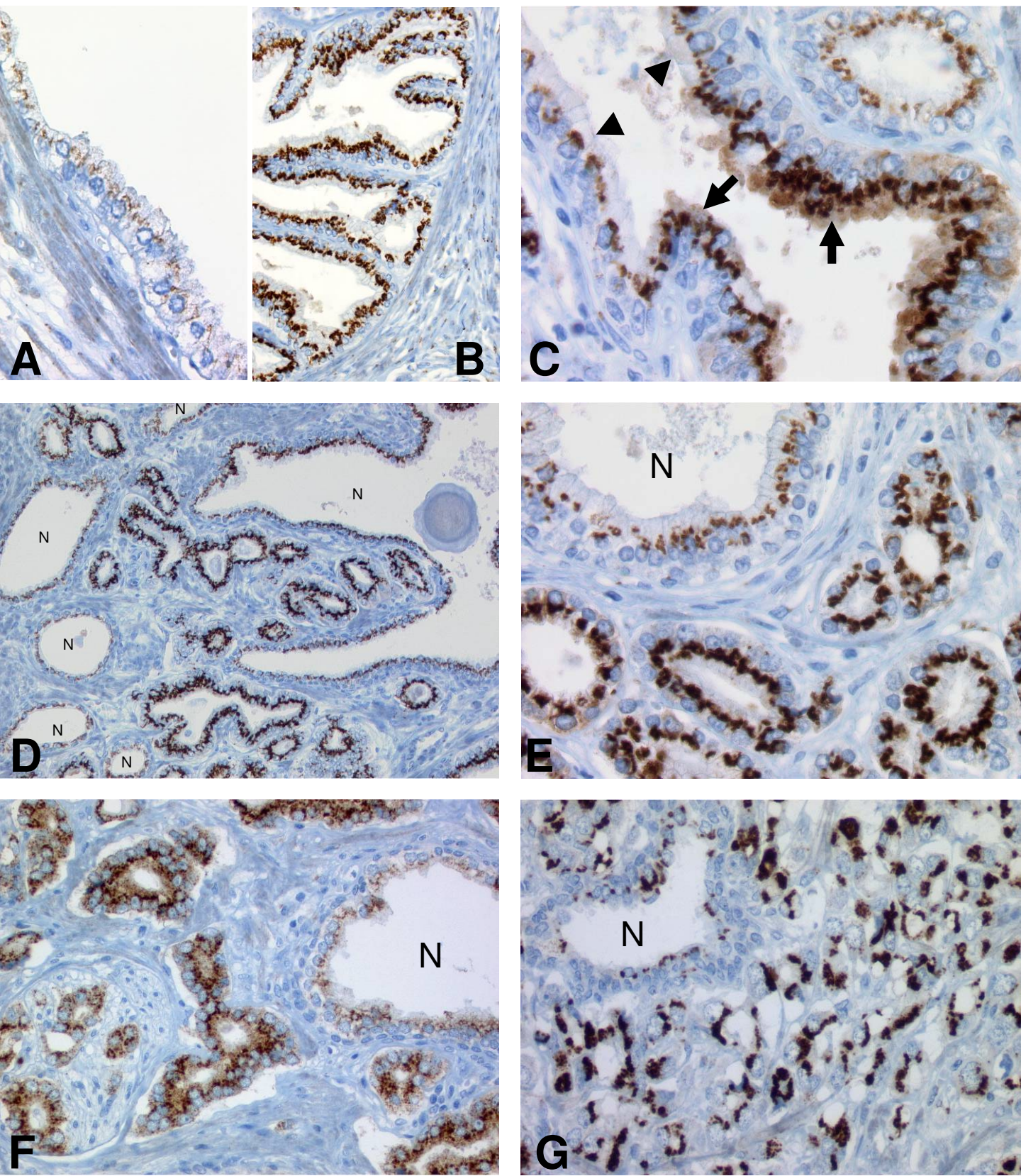

Figure 4

AMACR/p63



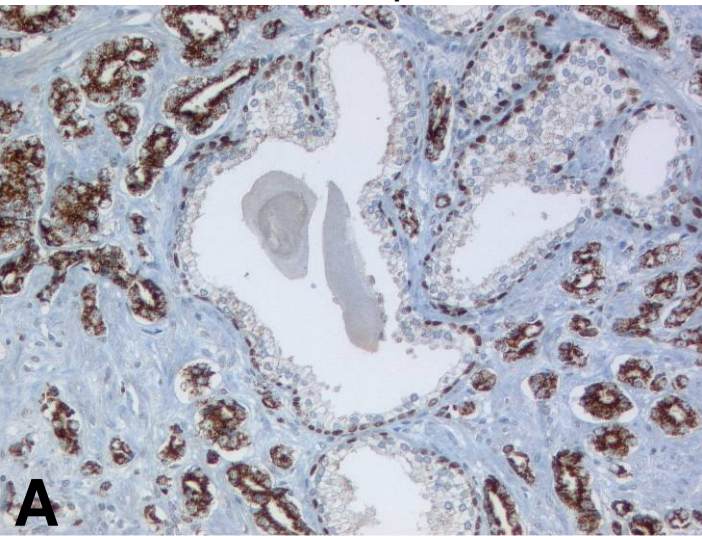

GOLPH2

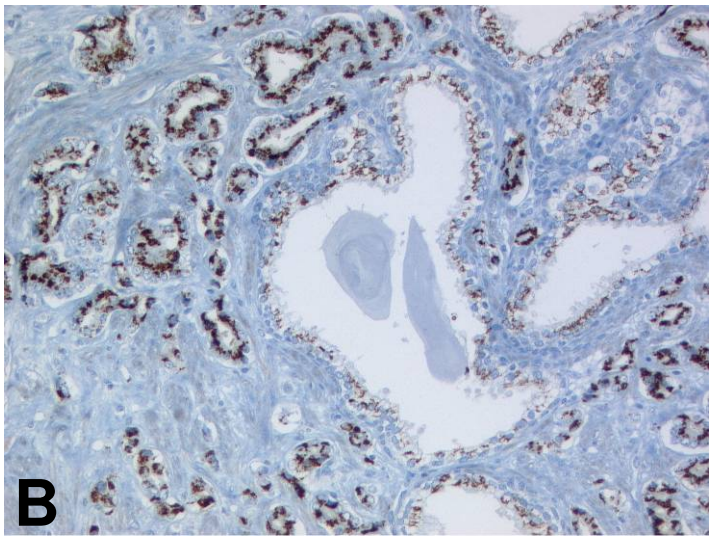

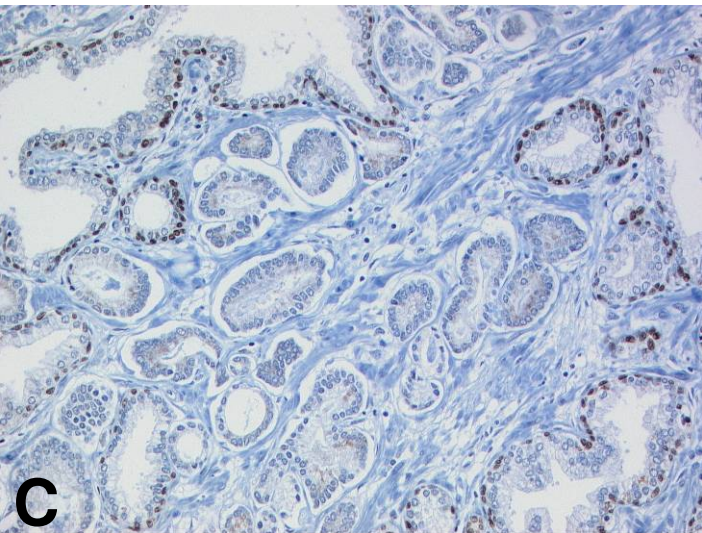

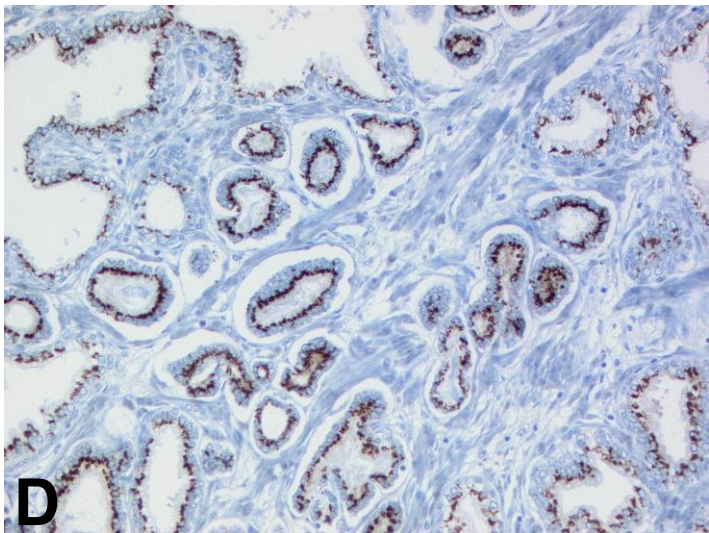

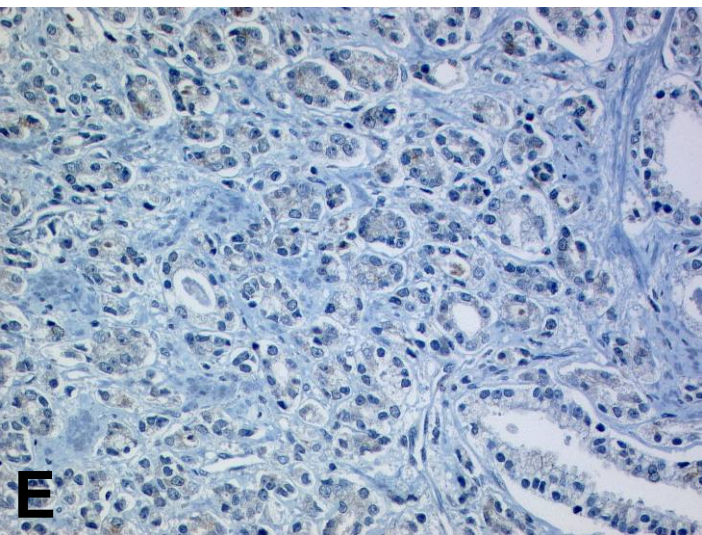

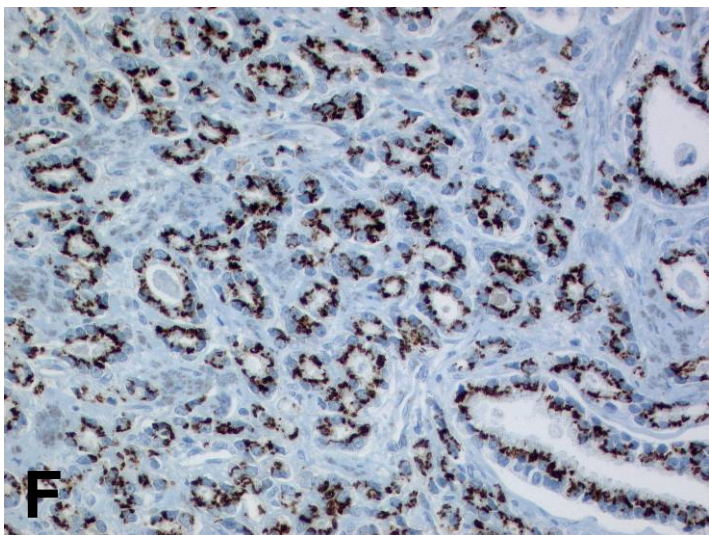

Figure 5

