



**University of
Zurich**^{UZH}

**Zurich Open Repository and
Archive**

University of Zurich
University Library
Strickhofstrasse 39
CH-8057 Zurich
www.zora.uzh.ch

Year: 2015

Ipilimumab-induced adrenalitis: a possible pitfall in 18F-FDG-PET/CT

Bacanovic, Sara ; Burger, Irene A ; Stolzmann, Paul ; Hafner, Jürg ; Huellner, Martin W

Abstract: Ipilimumab is a monoclonal antibody against the inhibitory CTLA-4 receptor expressed on T cells. It provokes an upregulation of the immune system. This substance was approved by the US Food and Drug Administration in 2011 and is since increasingly used as a targeted therapeutic approach for metastasized melanoma. Ipilimumab is known to cause neuroendocrine disorders, such as hypophysitis and adrenal insufficiency. Our case of a 79-year-old patient represents an important imaging pitfall. Imaging findings of newly symmetrically and smoothly enlarged, hypermetabolic adrenal glands in the setting of previous ipilimumab therapy represent drug-induced adrenalitis and not metastatic disease.

DOI: <https://doi.org/10.1097/RLU.0000000000000887>

Posted at the Zurich Open Repository and Archive, University of Zurich

ZORA URL: <https://doi.org/10.5167/uzh-111650>

Journal Article

Published Version

Originally published at:

Bacanovic, Sara; Burger, Irene A; Stolzmann, Paul; Hafner, Jürg; Huellner, Martin W (2015). Ipilimumab-induced adrenalitis: a possible pitfall in 18F-FDG-PET/CT. *Clinical Nuclear Medicine*, 40(11):e518-e519.

DOI: <https://doi.org/10.1097/RLU.0000000000000887>

Ipilimumab-Induced Adrenalitis

A Possible Pitfall in ^{18}F -FDG-PET/CT

Sara Bacanovic, MD,* Irene A. Burger, MD,* Paul Stolzmann, MD,† Jürg Hafner, MD,‡
and Martin W. Huellner, MD†

Abstract: Ipilimumab is a monoclonal antibody against the inhibitory CTLA-4 receptor expressed on T cells. It provokes an upregulation of the immune system. This substance was approved by the US Food and Drug Administration in 2011 and is since increasingly used as a targeted therapeutic approach for metastasized melanoma. Ipilimumab is known to cause neuroendocrine disorders, such as hypophysitis and adrenal insufficiency. Our case of a 79-year-old patient represents an important imaging pitfall. Imaging findings of newly symmetrically and smoothly enlarged, hypermetabolic adrenal glands in the setting of previous ipilimumab therapy represent drug-induced adrenalitis and not metastatic disease.

Key Words: ipilimumab, monoclonal antibody, malignant melanoma, FDG-PET/CT, adverse effect, adrenalitis, neuroendocrine system

(*Clin Nucl Med* 2015;00: 00–00)

Received for publication January 15, 2015; revision accepted May 1, 2015.

From the *Department of Medical Radiology, Division of Nuclear Medicine, University Hospital Zurich, Zurich, Switzerland; †Department of Medical Radiology, Divisions of Nuclear Medicine and Neuroradiology, University Hospital Zurich, Zurich, Switzerland; and ‡Department of Dermatology, University Hospital Zurich, Zurich, Switzerland.

Conflicts of interest and sources of funding: none declared.

Reprints: Martin W. Huellner, MD, Department of Medical Radiology, Divisions of Nuclear Medicine and Neuroradiology, University Hospital Zurich, Rämistrasse 100, Zurich CH-8091, Switzerland. E-mail: martin.huellner@usz.ch.

Copyright © 2015 Wolters Kluwer Health, Inc. All rights reserved.
ISSN: 0363-9762/15/0000-0000

REFERENCES

1. Weber JS, Dummer R, de Pril V, et al. Patterns of onset and resolution of immune-related adverse events of special interest with ipilimumab: Detailed safety analysis from a phase 3 trial in patients with advanced melanoma. *Cancer*. 2013;119:1675–1682.
2. Dillard T, Yedinak CG, Alumkal J, et al. Anti-CTLA-4 antibody therapy associated autoimmune hypophysitis: serious immune related adverse events across a spectrum of cancer subtypes. *Pituitary*. 2010;13:29–38.
3. Hodi FS, O'Day SJ, McDermott DF, et al. Improved survival with ipilimumab in patients with metastatic melanoma. *N Engl J Med*. 2010;363:711–723.
4. Della Vittoria Scarpati G, Fucciello C, Perri F, et al. Ipilimumab in the treatment of metastatic melanoma: Management of adverse events. *Onco Targets Ther*. 2014;7:203–209.
5. van der Hiel B, Blank CU, Haanen JB, et al. Detection of early onset of hypophysitis by (18)F-FDG PET-CT in a patient with advanced stage melanoma treated with ipilimumab. *Clin Nucl Med*. 2013;38:e182–e184.
6. Gilardi L, Colandrea M, Vassallo S, et al. Ipilimumab-induced immunomediated adverse events: possible pitfalls in (18)F-FDG PET/CT interpretation. *Clin Nucl Med*. 2014;39:472–474.
7. Raad RA, Pavlick A, Kannan R, et al. Ipilimumab-induced hepatitis on 18 F-FDG PET/CT in a patient with malignant melanoma. *Clin Nucl Med*. 2014.
8. Lyall A, Vargas HA, Carvajal RD, et al. Ipilimumab-induced colitis on FDG PET/CT. *Clin Nucl Med*. 2012;37:629–630.
9. Goethals L, Wilgenhof S, De Geeter F, et al. 18 F-FDG PET/CT imaging of an anti-CTLA-4 antibody-associated autoimmune pancolitis. *Eur J Nucl Med Mol Imaging*. 2011;38:1390–1391.
10. Nallapaneni NN, Mourya R, Bhatt VR, et al. Ipilimumab-induced hypophysitis and uveitis in a patient with metastatic melanoma and a history of ipilimumab-induced skin rash. *J Natl Compr Canc Netw*. 2014;12:1077–1081.
11. Weber JS, O'Day S, Urba W, et al. Phase I/II study of ipilimumab for patients with metastatic melanoma. *J Clin Oncol*. 2008;26:5950–5956.
12. Min L, Vaidya A, Becker C. Association of ipilimumab therapy for advanced melanoma with secondary adrenal insufficiency: A case series. *Endocr Pract*. 2012;18:351–355.
13. Min L, Ibrahim N. Ipilimumab-induced autoimmune adrenalitis. *Lancet Diabetes Endocrinol*. 2013;1:e15.
14. Yang JC, Hughes M, Kammula U, et al. Ipilimumab (anti-CTLA4 antibody) causes regression of metastatic renal cell cancer associated with enteritis and hypophysitis. *J Immunother*. 2007;30:825–830.
15. Brahmer JR, Tykodi SS, Chow LQ, et al. Safety and activity of anti-PD-L1 antibody in patients with advanced cancer. *N Engl J Med*. 2012;366:2455–2465.

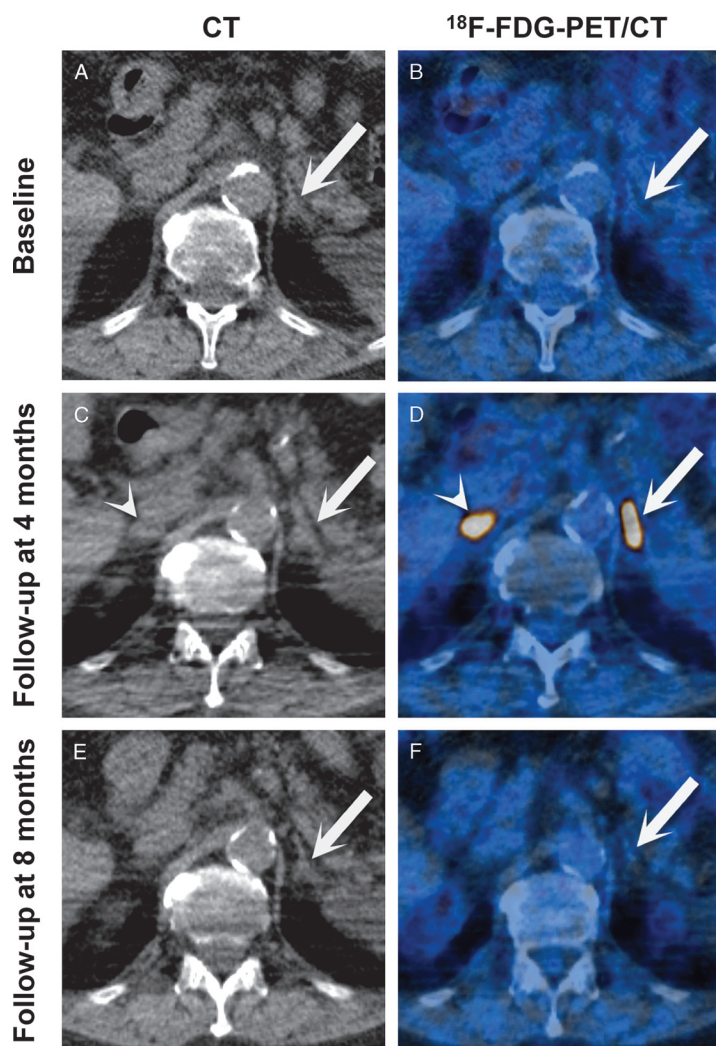

FIGURE 1. ^{18}F -fluorodeoxyglucose positron emission tomography/computed tomography (^{18}F -FDG PET/CT) imaging over 8 months in a 79-year-old man with metastasized melanoma. Axial nonenhanced CT image (A) and axial ^{18}F -FDG-PET/CT image (B) show a normal-sized left adrenal gland with normal FDG uptake (arrow; maximum standardized uptake value (SUV_{max}), 2.4). Adrenocorticotrophic hormone (ACTH) and cortisol concentrations were normal. Therapy with ipilimumab was started 1 month later and continued for a total of two months, corresponding to 4 cycles. Four months after the first ^{18}F -FDG-PET/CT was acquired, follow-up CT image (C) and ^{18}F -FDG-PET/CT image (D) show a smooth thickening of the left adrenal gland with intense FDG uptake (arrow; SUV_{max} , 21.3). The right adrenal gland is seen as well and shows the same imaging features (arrowhead). The lack of nodularity and mass is inconsistent with metastatic disease to the adrenals, which is a major concern in metastasized melanoma. The absence of hyperdensity argues against acute adrenal hemorrhage, which is also known to cause increased FDG uptake, and may occur bilaterally. At this time point, the patient's cortisol level was elevated (579 nmol/L; reference range, 64–327 nmol/L), despite a lack of clinical symptoms. Another 4 months later, shape and metabolic activity of both the left adrenal glands have returned to normal (arrow showing left adrenal gland; SUV_{max} , 2.1; right adrenal partially depicted), as seen on axial nonenhanced CT image (E) and axial ^{18}F -FDG-PET/CT image (F). There was no evidence of adrenal dysfunction at this time point anymore. Endocrinopathy accounts for 4% to 8% of all adverse effects related to ipilimumab treatment.¹ Ipilimumab is well known for the induction of lymphocytic hypophysitis and anterior panhypopituitarism, which may finally lead to secondary adrenal gland insufficiency in severe cases.^{2–5} Other adverse effects include colitis, hepatitis, and reactivation of sarcoid.^{6–9} The usual onset of neuroendocrine disorders occurs between 6 and 12 weeks after initializing treatment.^{10–12} In our patient, the time interval of 3 months between the start of ipilimumab and the advent of enlarged, hypermetabolic adrenal glands is in line with this period. CT findings of ipilimumab-related autoimmune adrenalitis have hitherto been described in one single case report.¹³ Primary adrenal insufficiency is reported as a rare complication in a few clinical studies, probably representing a sequela of previous adrenalitis.^{14,15} In conclusion, ^{18}F -FDG-PET/CT findings of symmetrically and smoothly enlarged, hypermetabolic adrenal glands after ipilimumab therapy should raise the suspicion of drug-induced adrenalitis and may imply a monitoring of the patient's adrenal function.