



University of
Zurich^{UZH}

Zurich Open Repository and
Archive

University of Zurich
University Library
Strickhofstrasse 39
CH-8057 Zurich
www.zora.uzh.ch

Year: 2015

Age- and Gender Dependent Liver Fat Content in a Healthy Normal BMI Population as Quantified by Fat-Water Separating DIXON MR Imaging

Ulbrich, Erika J ; Fischer, Michael A ; Manoliu, Andrei ; Marcon, Magda ; Luechinger, Roger ; Nanz, Daniel ; Reiner, Caecilia S

Abstract: **OBJECTIVES** To establish age- and sex-dependent values of magnetic resonance (MR) liver fat-signal fraction (FSF) in healthy volunteers with normal body-mass index (BMI). **METHODS** 2-point mDIXON sequences (repetition time/echo time, 4.2msec/1.2msec, 3.1msec) at 3.0 Tesla MR were acquired in 80 healthy volunteers with normal BMI (18.2 to 25.7 kg/m²) between 20 and 62 years (10 men/10 women per decade). FSF was measured in 5 liver segments (segment II, III, VI, VII, VIII) based on mean signal intensities in regions of interest placed on mDIXON-based water and fat images. Multivariate general linear models were used to test for significant differences between BMI-corrected FSF among age subgroups. Pearson and Spearman correlations between FSF and several body measures were calculated. **RESULTS** Mean FSF (%) \pm standard deviations significantly differed between women (3.91 ± 1.10) and men (4.69 ± 1.38) and varied with age for women/men (p-value: 0.002/0.027): $3.05 \pm 0.49/3.74 \pm 0.60$ (age group 20-29), $3.75 \pm 0.66/4.99 \pm 1.30$ (30-39), $4.76 \pm 1.16/5.25 \pm 1.97$ (40-49) and $4.09 \pm 1.26/4.79 \pm 0.93$ (50-62). FSF differences among age subgroups were significant for women only (p = 0.003). **CONCLUSIONS** MR-based liver fat content is higher in men and peaks in the fifth decade for both genders.

DOI: <https://doi.org/10.1371/journal.pone.0141691>

Posted at the Zurich Open Repository and Archive, University of Zurich

ZORA URL: <https://doi.org/10.5167/uzh-114876>

Journal Article

Published Version



The following work is licensed under a Creative Commons: Attribution 4.0 International (CC BY 4.0) License.

Originally published at:

Ulbrich, Erika J; Fischer, Michael A; Manoliu, Andrei; Marcon, Magda; Luechinger, Roger; Nanz, Daniel; Reiner, Caecilia S (2015). Age- and Gender Dependent Liver Fat Content in a Healthy Normal BMI Population as Quantified by Fat-Water Separating DIXON MR Imaging. PLoS ONE, 10(11):e0141691.

DOI: <https://doi.org/10.1371/journal.pone.0141691>

RESEARCH ARTICLE

Age- and Gender Dependent Liver Fat Content in a Healthy Normal BMI Population as Quantified by Fat-Water Separating DIXON MR Imaging

Erika J. Ulbrich^{1*}, Michael A. Fischer¹, Andrei Manoliu¹, Magda Marcon¹, Roger Luechinger², Daniel Nanz¹, Caecilia S. Reiner¹

1 Institute for Diagnostic and Interventional Radiology, University Hospital Zurich, Zurich, Switzerland, **2** Institute for Biomedical Engineering, University and ETH Zurich, Zurich, Switzerland

* erika.ulbrich@usz.ch



Abstract

Objectives

To establish age- and sex-dependent values of magnetic resonance (MR) liver fat-signal fraction (FSF) in healthy volunteers with normal body-mass index (BMI).

Methods

2-point mDIXON sequences (repetition time/echo time, 4.2msec/1.2msec, 3.1msec) at 3.0 Tesla MR were acquired in 80 healthy volunteers with normal BMI (18.2 to 25.7 kg/m²) between 20 and 62 years (10 men/10 women per decade). FSF was measured in 5 liver segments (segment II, III, VI, VII, VIII) based on mean signal intensities in regions of interest placed on mDIXON-based water and fat images. Multivariate general linear models were used to test for significant differences between BMI-corrected FSF among age subgroups. Pearson and Spearman correlations between FSF and several body measures were calculated.

Results

Mean FSF (%) \pm standard deviations significantly differed between women (3.91 ± 1.10) and men (4.69 ± 1.38) and varied with age for women/men (p-value: 0.002/0.027): $3.05 \pm 0.49/3.74 \pm 0.60$ (age group 20–29), $3.75 \pm 0.66/4.99 \pm 1.30$ (30–39), $4.76 \pm 1.16/5.25 \pm 1.97$ (40–49) and $4.09 \pm 1.26/4.79 \pm 0.93$ (50–62). FSF differences among age subgroups were significant for women only ($p = 0.003$).

Conclusions

MR-based liver fat content is higher in men and peaks in the fifth decade for both genders.

OPEN ACCESS

Citation: Ulbrich EJ, Fischer MA, Manoliu A, Marcon M, Luechinger R, Nanz D, et al. (2015) Age- and Gender Dependent Liver Fat Content in a Healthy Normal BMI Population as Quantified by Fat-Water Separating DIXON MR Imaging. PLoS ONE 10(11): e0141691. doi:10.1371/journal.pone.0141691

Editor: Zhuoli Zhang, Northwestern University Feinberg School of Medicine, UNITED STATES

Received: June 26, 2015

Accepted: October 9, 2015

Published: November 10, 2015

Copyright: © 2015 Ulbrich et al. This is an open access article distributed under the terms of the [Creative Commons Attribution License](https://creativecommons.org/licenses/by/4.0/), which permits unrestricted use, distribution, and reproduction in any medium, provided the original author and source are credited.

Data Availability Statement: All relevant data are within the paper.

Funding: This project is supported by the University Zürich Research Program “Research Time for clinical research at the Medical Faculty of University Zurich” (Grant number: RT-13-014) to EJU. The funder had no role in study design, data collection and analysis, decision to publish, or preparation of the manuscript.

Competing Interests: The authors have declared that no competing interests exist.

Abbreviations: ANOVA, analysis of variance; BMI, body mass index; BIA, body fat measured by a bathroom-scale like bioelectrical impedance analyzer (TANITA UM-018), body-fat estimation in weight percentage; FSF, fat signal fraction; FSF_{tot}, mean value of all five FSFs; ROI, region of interest; SD, standard deviation; TE, echo time; TR, repetition time; WHR, waist-to-hip ratio.

Introduction

The liver plays a central role in lipid metabolism. About 80% of the liver steatosis cases are due to alcohol [1] while metabolic causes include metabolic syndromes, insulin resistance, nutrition, obesity, medication, and inflammatory processes [2]. Liver steatosis is a risk factor for type II diabetes and cardiovascular disease [3], for the development of liver cirrhosis [4] and hepatocellular carcinoma (HCC) [5] as well as for the development of postoperative complications following liver surgery [6].

Traditionally, biopsy in combination with histopathological analysis is the gold standard for liver fat quantification. In the meanwhile there are several magnetic resonance (MR) imaging techniques available for noninvasive liver fat detection: chemical shift imaging [7–11], frequency-selective imaging [12–14] and MR spectroscopy [15]. Regardless of the MR imaging technique used, the key step for liver fat quantification is to separate the fat- and water-signal contributions of the net MR signal.

The two-point DIXON technique is a technique that can rapidly (within a single breath hold) produce highly resolved separated water-only and fat-only images of extended anatomical volumes [16], e.g., of the liver. DIXON-based liver fat quantification was shown to be of higher accuracy than standard histopathological assessment of liver fat and is therefore increasingly used for liver fat quantification today [17].

Knowledge of the normative MRI-based hepatic fat content of a given age group might allow screening for liver steatosis and help the clinician to better estimate the risk of systemic disease, liver cirrhosis and postoperative complications. Therefore, we prospectively quantified liver fat content in healthy volunteers, assessed as MRI fat signal fraction by two-point DIXON-fat-water-separation MR imaging at 3.0 Tesla.

The aim of this work was to define age- and sex-dependent reference standards of liver-fat-fractions.

Material and Methods

Study subjects and Clinical Examination

This was a prospective single-center study with institutional review-board approval from the cantonal ethics committee (number KEK: 2010–0437) and written informed consent from all study subjects. The study was Health Insurance Portability and Accountability Act (HIPAA) compliant and none of the authors had a financial interest. The present study included study subjects of a larger clinical trial of whole-body MR imaging of healthy volunteers examined between 2011 and 2014 (unpublished data).

A total of 80 healthy volunteers were consecutively imaged with whole-body MRI for a larger clinical trial (40 women; mean age, 39.60 ± 12.16 years; age range, 21–62 years; 40 men; mean age, 39.70 ± 11.23 years; age range, 20–61 years; 10 men/10 women per decade) and included in the current study of liver-fat assessment. One volunteer in each gender group was slightly older than 60 years (f, 62 years; m, 61 years).

Inclusion criteria were (a) normal BMI (18.2 to 25.7 kg/m²) [18]; (b) age between 20 and 62 years; (c) healthy. Exclusion criteria were: (a) contraindication for MR imaging (claustrophobia, metal fragments and implants, stents, pacemaker, pregnancy); (b) surgery, especially osteosynthesis because of the susceptibility artefacts and associated severe fat/water signal swaps; (c) systemic diseases (chronic obstructive pulmonary diseases, diabetes, metabolic diseases, rheumatologic disorders, tumors, chronic pain syndrome); (d) vascular problems (coronary heart disease, peripheral artery disease); (e) alcohol addiction, drug abuse. All subjects had to fill in a questionnaire concerning the above mentioned inclusion and exclusion criteria.

For each subject the following parameters were determined: age, height, weight, BMI, waist and hip circumference and abdominal girth. The body fat was measured with a bioelectrical impedance analyzer (BIA) via the electrical body resistance using foot sensor pads on a bath-room-scale like device (TANITA UM-018, Tanita Corp, Arlington Heights, Ill).

All subjects were screened using ‘(National) Olympics First Sports Medicine Interview’ health survey, including comprehensive questions determining medical history, exercise, weight change (Y/N), smoker (Y/N), alcohol (Y/N) and drug use (Y/N).

Data acquisition and Data Analysis

All MR data were acquired on a 3.0 Tesla MR unit (Ingenia, Philips Healthcare, Best, The Netherlands). The subjects were positioned supine with both arms along the body. A 16 channel posterior coil, which was integrated in the table and automatically centered at the imaged anatomy, and two 16 channel anterior coils were used for signal reception. The scanner’s dual transmit body coil was used for radiofrequency transmission. For each volume a B1 map was acquired and used to optimize RF transition.

The study MR imaging protocol included axial mDIXON-sequences (2-point DIXON fat-water separation) of the whole body. The mDIXON sequence had the following parameters: sequence type, 3D FFE T1; number of echoes, 2; acquired voxel dimensions (mm), 2.0, 2.0, 4.0; reconstructed voxel dimensions (mm), 1.0, 1.0, 2.0; inter-slice gap (mm), 0.0; field of view, 560 x 352; number of sections, 80; TR, 4.2 msec; TE, 1.2 and 3.1 msec; flip angle, 5°; number of signal averages, 2; SENSE acceleration factor (AP/SI), 2.0 and 2.0; fold-over direction, AP; water-fat shift (pixel), 0.292; receiver bandwidth (Hz pixel⁻¹), 1485.1; single series acquisition time per sequence block (sec), 16.4. For this study only the two relevant axial mDIXON sequence blocks containing the parts of the liver were used for the current read-out.

Images were analyzed with the DICOM Viewer Osirix v 5.9 (PIXMEO[®], Geneva, Switzerland) by two board-certified radiologists, one specialized in liver MR imaging with 9 years of experience (CSR) and one with 12 years of experience in Radiology (EJU). Mean dual-echo fat-signal fractions (FSF) of the liver were determined in 5 liver segments: liver segment II (left lobe, superior portion, medial to the left liver vein), III (left lobe, inferior portion, medial to the falciform ligament), VI (right lobe, posteroinferior to the portal vein), VII (right lobe, posterosuperior, dorsal to the right liver vein), VIII (right lobe, anterosuperior, between right and middle liver vein). In each of these 5 liver segments a round region of interest (ROI) with a diameter of 1.5 cm was placed to measure signal intensities. The ROIs were drawn on water signal-only images including liver parenchyma only and avoiding vessels, biliary ducts or areas affected by imaging artefacts, and were then copied to the fat signal-only images (Fig 1).

The mean water (signal_{water}) and fat (signal_{fat}) signal intensities in the respective ROIs were used to calculate the fat signal fraction, FSF, according to the following equation [19]:

$$\text{FSF [\%]} = (\text{signal}_{\text{fat}} / (\text{signal}_{\text{water}} + \text{signal}_{\text{fat}})) \times 100$$

For further analysis the mean value of FSF of the 5 ROIs (= FSF_{tot}) was calculated.

Statistical Analysis

Descriptive statistics of the measured parameters were obtained (reported as mean ± standard deviation) and their distributions tested for normality with the Kolmogorov-Smirnov test.

From a subset of the study cohort (20%; 2 subjects per decade per gender) an intra-class correlation coefficient was calculated to evaluate the interreader agreement—according to Kundel and Polansky [20] an ICC of 0.21–0.40 indicated poor, 0.41–0.60 moderate, 0.61–0.80 good and ≥ 0.81 an excellent agreement (ICC = 1.00, “perfect” agreement).

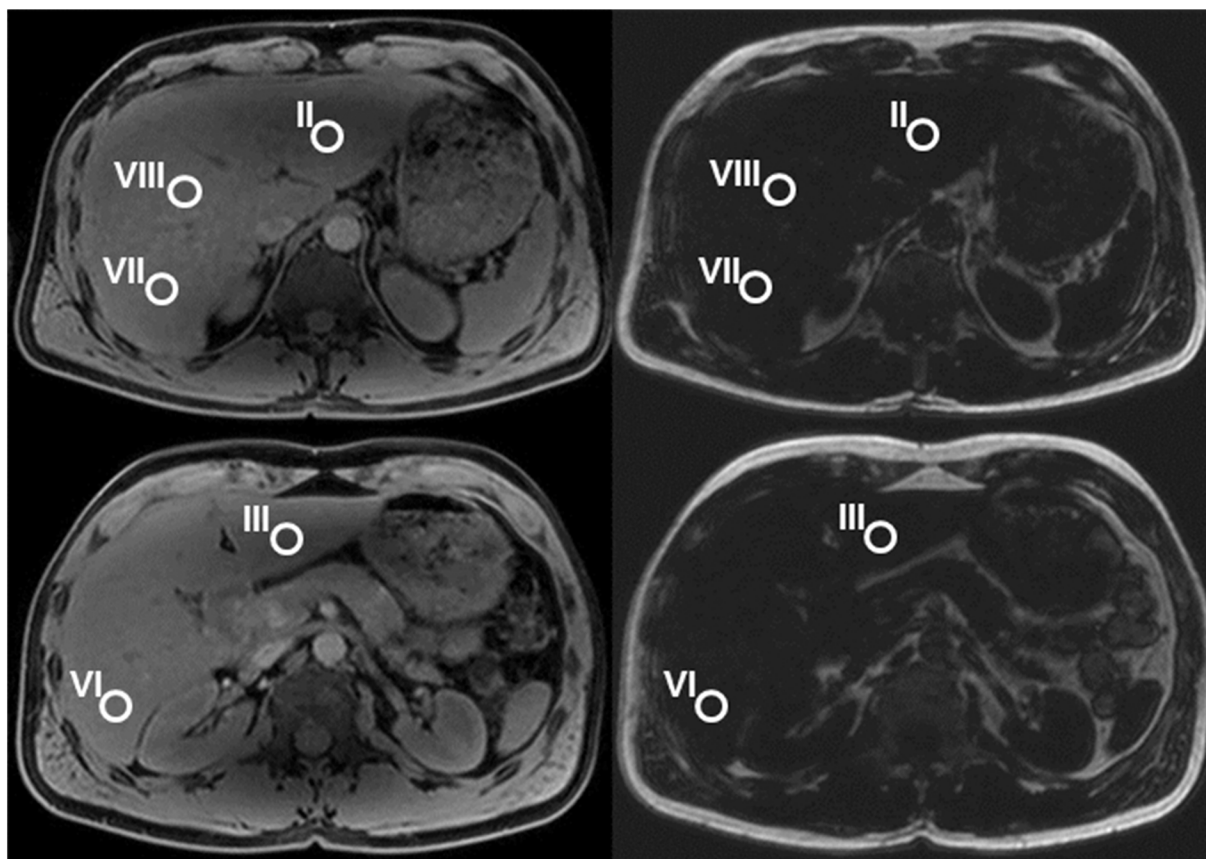

Fig 1. Axial water-signal-only (left side) and fat-signal-only (right side) MR images in a 31-year-old woman. Regions of interest (ROIs) were placed in liver segments II, III, VI, VII and VIII on the water-signal-only images and copied to the fat-signal-only images.

doi:10.1371/journal.pone.0141691.g001

ANOVA analysis was performed to assess potential FSF differences among age subgroups, gender and to each other. In addition, multivariate analysis was performed with FSF as dependent value and BMI as covariate of no interest to account for the potential influence of BMI on liver fat in different age subgroups.

Correlations between MR FSF measurements and age, weight, height, BMI, waist-, hip-, abdominal girth-measurements, waist-to-hip ratio (WHR) and the body fat measured by the BIA, were assessed by Pearson correlation analysis.

Correlations between FSF and the following parameters were assessed with the Spearman rank correlation: age group, weight change, diet, nicotine intake, and alcohol intake. Due to Bonferroni-correction for multiple comparisons ($n = 5$) p -values < 0.01 were deemed statistically significant.

All statistical analyses were performed using commercially available software (SPSS, release 22.0, Chicago, IL USA).

Results

Mean values, standard deviations, and ranges for BMI, WHR, waist-, abdominal- and hip-girth measurements, and body fat percentages from impedance measurements are shown in [Table 1](#).

Age-group specific mean liver FSFs (%) of women and men are shown in [Table 2](#) and graphically summarized in [Figs 2](#) and [3](#). For both genders, FSF_{tot} increased with age and

Table 1. Gender specific descriptive body characteristics of the study-group individuals.

Parameter	Women (n = 40)	Men (n = 40)	p-value (t-test)
BMI / kg m ⁻²	21.7 ± 2.1 (18.2–25.7)	23.0 ± 1.8 (19.4–25.6)	0.005
Waist girth / cm	71.4 ± 5.6 (61–85)	84.1 ± 6.1 (75–99)	< 0.001
Abdominal girth / cm	77.8 ± 7.8 (66–97)	89.0 ± 6.1 (78–102)	< 0.001
Hip girth / cm	93.8 ± 6.9 (78–109)	99.4 ± 11.4 (83–160)	0.010
WHR	0.8 ± 0.1 (0.7–1)	0.9 ± 0.1 (0.5–1)	< 0.001
Body Fat BIA / %	28.0 ± 5.6 (13–39)	17.8 ± 4.7 (5.4–31)	< 0.001

Abbreviations: WHR = waist-to-hip ratio, BMI = body mass index, BIA = body fat measured via fat analyzer

doi:10.1371/journal.pone.0141691.t001

peaked in the age group 40–49 years, followed by a decrease in the older groups. Within the whole age span of 20–62 years, FSFtot for women ranged from 1.80 to 7.56% (mean 3.91% ± 1.10), FSFtot for men ranged from 2.77 to 10.06% (mean 4.69% ± 1.38). FSFtot was significantly different in women and men (F-value = 7.809; p = 0.007). Comparing FSFs in the different segments, averaged over all age groups (20–62), the largest FSF values were measured in liver segment VI in both genders (4.2±1.4% in women and 5.1±1.6% in men), but without the difference reaching statistical significance, therefore suggesting only a trend for segment VI having highest fat content.

Interreader agreement of FSF

The interreader agreement between the two readers was excellent for both gender with an ICC 0.894 for women and 0.972 for men.

Correlation of FSF with age and age subgroups:

Spearman and Pearson correlations of FSFtot with age group and with age were significant for women (p = 0.002 and 0.003), but not for men (p = 0.027, 0.153) (see [Table 3](#)).

The FSF difference among age subgroups for women was significant for FSFtot (p = 0.003; see [Table 4](#)), but not significant after correction for BMI in a multivariate analysis.

There was no FSF difference among age subgroups for men for FSFtot (p = 0.068; see [Table 4](#)) with similar results after correction for BMI in the multivariate analysis.

Correlation of FSF with Body parameters:

There were no significant Pearson correlations of FSFtot with height, weight, BMI, waist-, hip- and abdominal girth-measurements, WHR and body fat measurements by BIA in women (see [Table 3](#)).

Table 2. Age-group and gender-specific mean FSF values. Bold numbers indicate the highest FSF values.

Age [years]	Mean FSF±SD / %	
	Women	Men
20–29	3.05±0.49	3.74±0.60
30–39	3.75±0.66	4.99±1.30
40–49	4.76±1.16	5.25±1.97
50–62	4.09±1.26	4.79±0.93
20–62	3.91±1.10	4.69±1.38

doi:10.1371/journal.pone.0141691.t002

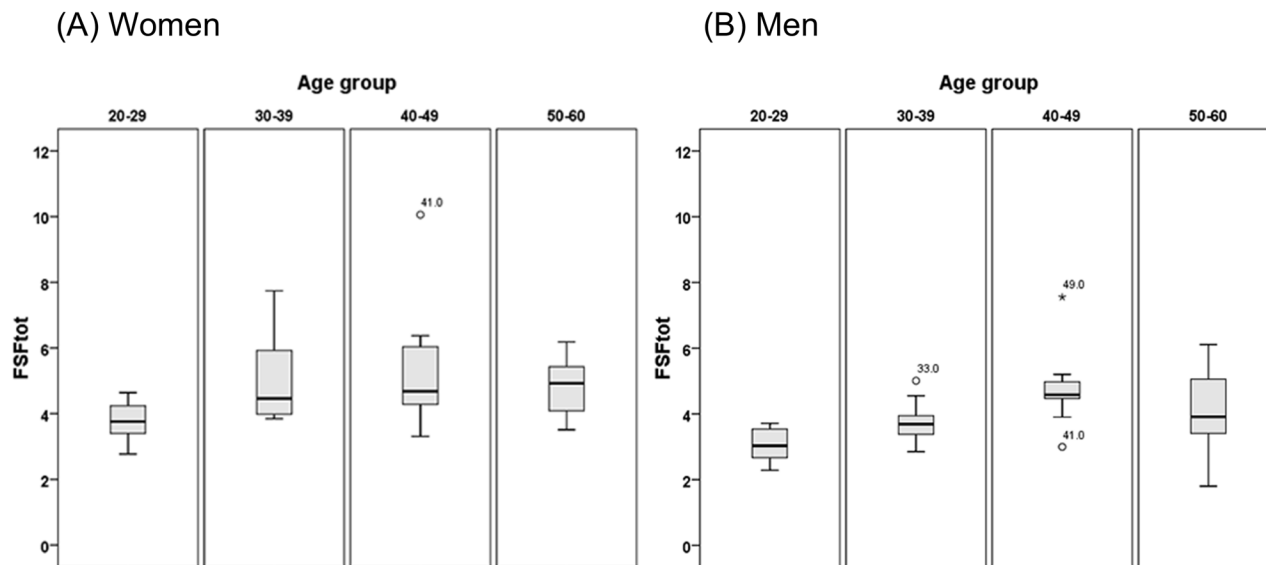

Fig 2. Age group dependence of mean FSFtot in Women (Fig 2a) and Men (Fig 2b) demonstrated in Box-and-Whisker plots. The line within the box represents the median value. Boxes represent 25th to 75th percentiles. The lines outside indicate the 10th and 90th percentiles.

doi:10.1371/journal.pone.0141691.g002

In men, there was significant Pearson correlation only between FSFtot and body fat measurements by BIA ($p = 0.001$) and a tendency towards significant correlations between FSFtot with waist and abdominal girth ($p = 0.016$ and 0.019 ; see [Table 3](#)).

Correlation of FSF with weight change and diet in the last two years, nicotine and alcohol intake

3 women and 2 men declared slight weight changes, 3 women and 1 man declared to be on a diet, 7 women and 7 men were smokers and 11 women and 16 men declared a regular consumption of alcohol in low quantities.

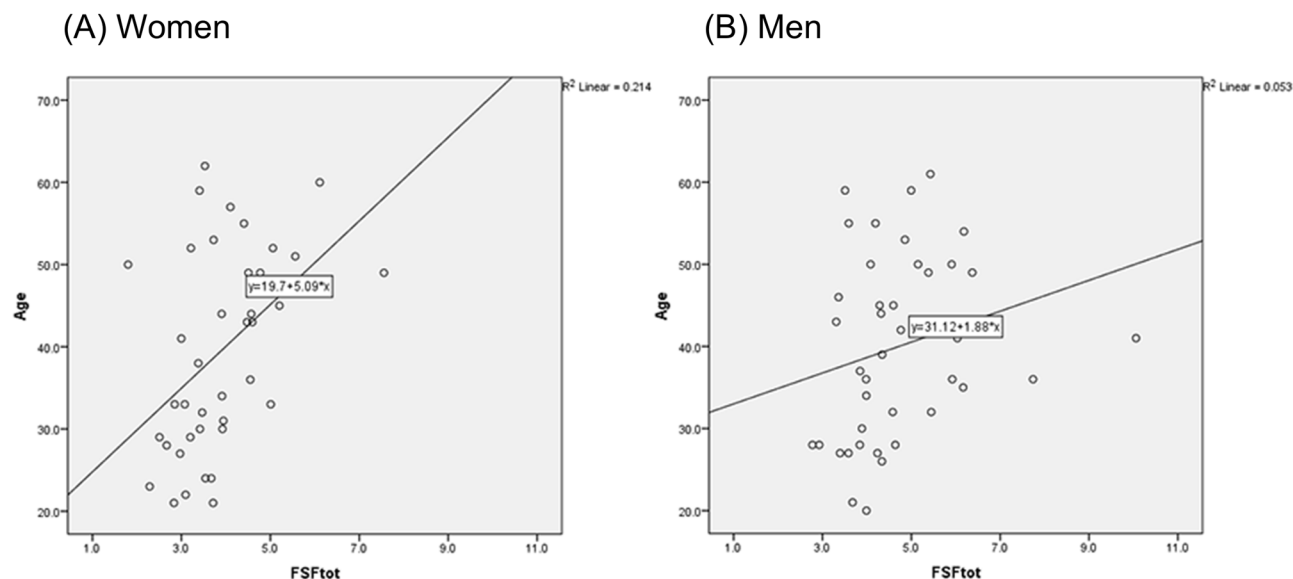

Fig 3. Scatter plots with appropriate fitting lines to present the FSF values in relation to age (Fig 3a: women, Fig 3b: men).

doi:10.1371/journal.pone.0141691.g003

Table 3. Pearson coefficients (R-value) for correlations between mean FSFs and descriptive body parameters (age, height, weight-, waist-, hip-, abdominal-girth measurements, WHR, BMI, BIA) and Spearman coefficients (R-value) for correlations between mean FSFs and age group. Italics indicate statistical significance. P-values < 0.05 (before Bonferroni correction, correction by factor 5) were considered statistically significant.

Parameter	Coefficient	FSF	
		Women	Men
age group	r-value	0.478	0.349
	p-value	0.002	0.027
age	r-value	0.462	0.23
	p-value	0.003	0.153
Height	r-value	0.097	0.033
	p-value	0.552	0.838
Weight	r-value	0.127	0.221
	p-value	0.434	0.17
Waist G	r-value	0.157	0.38
	p-value	0.334	0.016
Abd. G	r-value	0.076	0.368
	p-value	0.639	0.019
Hip G	r-value	0.04	-0.039
	p-value	0.806	0.809
WHR	r-value	0.051	0.307
	p-value	0.753	0.054
BMI	r-value	0.12	0.235
	p-value	0.461	0.145
BIA	r-value	0.12	0.5
	p-value	0.472	0.001

Abbreviations: Waist G, Abd. G, Hip G = waist, abdominal or hip girth, respectively, WHR = waist-to-hip ratio, BMI = body mass index, BIA = body fat measured with a bioelectrical impedance analyzer

doi:10.1371/journal.pone.0141691.t003

Table 4. ANOVA analysis and multivariate analysis (corrected for BMI) of differences of mean FSF values among age groups in both genders (F-value = ratio of mean square values). Italics indicate statistical significance. P-values < 0.05 (before Bonferroni correction, correction by factor 5) were considered statistically significant.

Differences among age groups		FSF	
		Women	Men
ANOVA	F-value	0.561	2.589
	p-value	0.003	0.068
Corrected for BMI	F-value	1.22	0.708
	p-value	0.277	0.406

doi:10.1371/journal.pone.0141691.t004

The Spearman correlations between FSF_{tot} and these lifestyle parameters were not significant.

Discussion

We report two-point mDIXON fat-signal fractions as a measure of liver fat content in a large cohort of healthy volunteers of varying age (20–62 years) and gender. Such data are of critical importance for potential future DIXON-based liver fat quantification in clinical routine, which

needs to distinguish normal from stratified elevated liver-fat content to allow a risk assessment in patients in suspicion of fatty liver disease. A direct conversion of MR imaging derived fat-signal fractions to actual fat content, e.g., in milligram fat per gram liver tissue, is the subject of a large on-going effort in the MR imaging community, which will require a considerable amount of—potentially disease-specific—validation, far beyond the scope of the current study.

Up to now, liver-fat content is most often determined by liver biopsy in combination with histopathological analysis. Due to their invasiveness, biopsies are seldom performed in healthy individuals without a clinical indication and to date no cross-sectional overview of histology-based analysis of liver fat content in a healthy living population has been acquired. Visual biopsy evaluation typically relies on cell counts and results in higher apparent fat-content estimations than volumetric measurements. Evaluation with digital image analysis and computer-assisted morphometry as well as DIXON-based MR imaging typically estimate fat contents that are smaller by a factor of two compared to cell-counting based evaluations [21, 22]. Traditionally, liver fat contents above 50 mg/g (5% by wet weight) are considered diagnostic of hepatic steatosis [23].

Noninvasive methods like localized proton magnetic resonance spectroscopy (MRS) have the potential to accurately measure hepatic triglyceride content [15, 24, 25]. However, in case of non-homogeneous liver tissue, MRS is subject to similar sampling errors like biopsy. Nowadays MR imaging has been promoted as a new gold standard for liver fat quantification as it can measure intrahepatic fat with high accuracy [17, 26]. In contrast to biopsies, this method is non-invasive and offers a representative assessment of the whole liver.

In a larger trial of 2,287 participants, hepatic triglyceride positively correlated with BMI. 95% of the 345 participants with normal BMI and no risk factors for fatty liver disease had less than 5.56% hepatic triglyceride by weight, with a minimum of 1.9% of tissue by weight [2, 27], as measured by MRS. These values seem consistent with our FSF results in healthy volunteers with mean liver FSF values of $3.91\% \pm 1.10$ in women and $4.69\% \pm 1.38$ in men. Observed discrepancies in the maximum range of values might be due to the differences in study subjects and are most probably age related.

Studies in patients with chronic hepatitis C biopsied before therapeutic trials showed correlation of liver steatosis with BMI [28]. In contrast, in patients with morbid obesity (liver biopsied within laparoscopic obesity surgery), the degree of liver steatosis did not correlate significantly with the BMI [29]. Hines et al. [30] reported an exponential relationship between MR fat-signal fraction and BMI using a three-dimensional spoiled gradient echo sequence reconstructed with a T2* corrected IDEAL algorithm (with single peak and with a low flip angle of 5°). In our study we did not find a significant correlation of liver fat signal fraction with BMI, but our healthy population ranged within the normal BMI range only. Moreover, in our study, body fat measurements by BIA correlated only with liver FSFs in men.

According to NIH/WHO BMI guidelines as reported by Gallagher et al [31] international healthy body fat percentages (measured via dual-energy X-ray absorptiometry) increase with age. Although there was no significant correlation between liver FSFs and BMI and body fat (measured with impedance scales) in our study, liver FSFs showed a significant correlation with age for women and a tendency for men indicating that liver fat content increases with age similar to body fat. Interestingly, the FSFs of our study peaked in the fifth decade for both gender (statistically significant for women only) and decreased again thereafter. This is contradictory to the general assumption of steady increase of liver steatosis with aging [32].

In the last years, liver fat was quantified within multiple DIXON-based MR studies. These studies consistently found a strong correlation between MR imaging-based and MR spectroscopy based fat-signal fractions [33, 34] as well as with histopathologic examination [10, 17, 22]. The DIXON sequence and post processing capitalize on the fact that transverse magnetization

of fat and water protons precess at different frequencies (chemical shift) resulting in an echo-time dependent phase shift that allows separation of the signal components, the computation of water-only and fat-only images [16] and, correspondingly of fat signal fraction (FSF) [19]. Typically, an acquisition of at least 2 echoes is required for imaging-based fat-water separation, with more echoes allowing an improved correction of interfering effects, such as T1 bias, due to longer TR, B0-field distortion, or T2*-shortening caused by increased tissue-iron content and concomitant rapid decay of transverse magnetization [35]. In a recent study [22] at 1.5 Tesla, with a dual-echo spoiled gradient-echo sequence (LAVA-FLEX) with TR, 6.9 msec; TE, 2.4, 4.8 msec; flip angle 13°, in patients not suffering from underlying liver disease, such as liver cirrhosis and hemosiderosis, the mean FSF ranged from 3 to 26% (mean 8.3% ± 6.2) with correlating histopathologic hepatosteatosis of <5 to 90% (mean 28% ± 28%). In another 1.5 Tesla-study [36] (dual-echo spoiled gradient-echo sequence (LAVA-FLEX); TR, 6.3–6.7 msec; TE, 3.1–3.2, 6.4–6.5 msec; flip angle 12°) in patients without diffuse liver disease, the FSFs in liver segment II and VIII ranged from 1.0 to 33.9% (mean 9.6% ± 5.2) and from 1.6 to 32.7% (mean 9.3% ± 5.1) respectively. Hines et al [37] (1.5 T, 6-echo spoiled gradient-echo sequence (IDEAL); TR, 13.7 msec; first TE, 1.3 msec; echo spacing, 2.0 msec; flip angle 5°) measured similar FSFs in MR in a mixed patient cohort with a range of 0 to 23% (mean 5.72% ± 6.03) for women and a range of 0.54–36.45% (mean 5.71 ± 9.00%) for men. In our study (3 Tesla; dual-gradient echo spoiled gradient-echo sequence (mDIXON); TR, 4.2 msec; TE, 1.2, 3.1 msec; flip angle 5°), all individuals (with normal BMI) showed a liver fat signal fraction (FSF) range of 1.80 to 7.56% (mean 3.91% ± 1.10) for women and a range of 2.77 to 10.06% (mean 4.69% ± 1.38) in men. As we selected strictly for healthy volunteers in this study, the FSF of our study cohort is lower than in the recent studies with patients [22, 36] even though differences in imaging parameters and field strength have to be taken into account for lower FSFs.

The following study limitations should be noted. In areas of extensive breathing artifacts, especially at the liver dome, no measurements were made. Occasionally, fat-/water swaps occurred, especially in the liver dome (segment VII/VIII), but no ROIs were drawn in these regions for the purpose of the current study. We used a dual-echo sequence for fat quantification which is prone to potentially confounding T1 and T2* relaxation effects [38, 39], but a recent paper [40] showed no difference in dual fat fraction and triple fat fraction in healthy children with a mean value of 2.3±2.0% on dual-echo MRI and 2.9±1.4% on triple-echo MRI. Dual-echo imaging was shown to measure lower FSF values in patients with pathological liver iron deposition [41], an effect, which in part may be corrected with multi-echo imaging [42]. In images acquired with as short echo times relative to the T2* of healthy livers as in our study, it is normally assumed that FSF distortion by interference from T2* decay is negligible [10, 34, 41]. To minimize potential iron interference in our healthy population we excluded pathological liver iron deposition visually on the correlated T1-weighted images (exclusion of signal intensity drop, n = 0/80). To minimize T1 bias [38, 39] the excitation flip angle was lowered to 5°, which is quite effective in approximating proton density-weighting of the image contrast with reasonably low T1 influence. The proton spectrum of physiological hepatic fat, as opposed to that of water, is further known to consist of a multitude of spectral lines [43], potentially also depending on an individually varying and/or disease-specific chemical composition. For fat-water separating liver imaging, the spectrum of hepatic triglycerides is typically modeled to consist of 6 or 7 resolved peaks with the largest peak of mostly methylene protons accounting for ca. 70% of the total signal [43]. An independent modeling of the amplitude of the different peaks in fat-water separating reconstruction requires the acquisition of multiple echoes, which may also allow a correction for T2* decay and multi-peak fat spectrum modelling [42, 44]. Our dual-echo based imaging (two-point mDIXON) had an underlying fat-signal model with a single peak at 1.3 ppm, neglecting the smaller signals, and resulting in a slight underestimation of

fat signal fraction, compare, e.g. the study of Hamilton et al [43]. However, since the dual-echo based approach has been proven quite successful in several studies [17, 22, 36] we decided to acquire only two signal echoes per excitation pulse, which allowed us to keep the repetition time short and to realize a tolerable total data-acquisition time at high spatial resolution.

An advantage of a whole body MRI protocol is the possibility to simultaneously quantify the fat-signal fraction in multiple organs, e.g. beyond the liver also in pancreas, heart, kidneys, or muscles, in addition to allowing the calculation of indices such as total adipose tissue, visceral adipose tissue and abdominal subcutaneous adipose tissue. Thus, such a MR protocol may give a fast overview of the general health status of a patient, which might be valuable in the risk assessment of patients with e.g. coronary heart disease, metabolic syndroms (like diabetes), with a tumor history or sarcopenia

In conclusion, DIXON-based liver fat content is higher in men than in women and peaks in the fifth decade for both genders.

The knowledge of the normative hepatic fat content should help the clinician to better estimate the risk of long-term development of diabetes, cardiovascular disease, cancer and other disabling conditions.

Acknowledgments

We thank our magnetic resonance imaging technicians (Nicole Aebi, Suzanne Potter, and Simone Süess) for performing the MR exams.

Author Contributions

Conceived and designed the experiments: EJU MAF DN CSR. Performed the experiments: EJU MM RL DN. Analyzed the data: EJU AM CSR. Wrote the paper: EJU MAF DN CSR.

References

1. Bellentani S, Bedogni G, Miglioli L, Tiribelli C. The epidemiology of fatty liver. *European journal of gastroenterology & hepatology*. 2004; 16(11):1087–93. PMID: [15489565](#). doi: [10.1007/s00535-009-0024-z](#)
2. Browning JD, Szczepaniak LS, Dobbins R, Nuremberg P, Horton JD, Cohen JC, et al. Prevalence of hepatic steatosis in an urban population in the United States: impact of ethnicity. *Hepatology*. 2004; 40(6):1387–95. doi: [10.1002/hep.20466](#) PMID: [15565570](#).
3. Stefan N, Kantartzis K, Haring HU. Causes and metabolic consequences of Fatty liver. *Endocrine reviews*. 2008; 29(7):939–60. doi: [10.1210/er.2008-0009](#) PMID: [18723451](#).
4. Caldwell SH, Crespo DM. The spectrum expanded: cryptogenic cirrhosis and the natural history of non-alcoholic fatty liver disease. *Journal of hepatology*. 2004; 40(4):578–84. doi: [10.1016/j.jhep.2004.02.013](#) PMID: [15030972](#).
5. Baffy G, Brunt EM, Caldwell SH. Hepatocellular carcinoma in non-alcoholic fatty liver disease: an emerging menace. *Journal of hepatology*. 2012; 56(6):1384–91. doi: [10.1016/j.jhep.2011.10.027](#) PMID: [22326465](#).
6. Clavien PA, Petrowsky H, DeOliveira ML, Graf R. Strategies for safer liver surgery and partial liver transplantation. *The New England journal of medicine*. 2007; 356(15):1545–59. doi: [10.1056/NEJMra065156](#) PMID: [17429086](#).
7. Buxton RB, Wismer GL, Brady TJ, Rosen BR. Quantitative proton chemical-shift imaging. *Magnetic resonance in medicine: official journal of the Society of Magnetic Resonance in Medicine / Society of Magnetic Resonance in Medicine*. 1986; 3(6):881–900. PMID: [3821465](#).
8. Hussain HK, Chenevert TL, Londy FJ, Gulani V, Swanson SD, McKenna BJ, et al. Hepatic fat fraction: MR imaging for quantitative measurement and display—early experience. *Radiology*. 2005; 237(3):1048–55. doi: [10.1148/radiol.2373041639](#) PMID: [16237138](#).
9. Borra RJ, Salo S, Dean K, Lautamaki R, Nuutila P, Komu M, et al. Nonalcoholic fatty liver disease: rapid evaluation of liver fat content with in-phase and out-of-phase MR imaging. *Radiology*. 2009; 250(1):130–6. doi: [10.1148/radiol.2501071934](#) PMID: [19017926](#).

10. d'Assignies G, Ruel M, Khiat A, Lepanto L, Chagnon M, Kauffmann C, et al. Noninvasive quantitation of human liver steatosis using magnetic resonance and bioassay methods. *European radiology*. 2009; 19(8):2033–40. doi: [10.1007/s00330-009-1351-4](https://doi.org/10.1007/s00330-009-1351-4) PMID: [19280194](https://pubmed.ncbi.nlm.nih.gov/19280194/).
11. Mennesson N, Dumortier J, Hervieu V, Milot L, Guillaud O, Scoazec JY, et al. Liver steatosis quantification using magnetic resonance imaging: a prospective comparative study with liver biopsy. *Journal of computer assisted tomography*. 2009; 33(5):672–7. doi: [10.1097/RCT.0b013e318199d883](https://doi.org/10.1097/RCT.0b013e318199d883) PMID: [19820490](https://pubmed.ncbi.nlm.nih.gov/19820490/).
12. Qayyum A, Goh JS, Kakar S, Yeh BM, Merriman RB, Coakley FV. Accuracy of liver fat quantification at MR imaging: comparison of out-of-phase gradient-echo and fat-saturated fast spin-echo techniques—initial experience. *Radiology*. 2005; 237(2):507–11. doi: [10.1148/radiol.2372040539](https://doi.org/10.1148/radiol.2372040539) PMID: [16244259](https://pubmed.ncbi.nlm.nih.gov/16244259/).
13. Cotler SJ, Guzman G, Layden-Almer J, Mazzone T, Layden TJ, Zhou XJ. Measurement of liver fat content using selective saturation at 3.0 T. *Journal of magnetic resonance imaging: JMRI*. 2007; 25(4):743–8. doi: [10.1002/jmri.20865](https://doi.org/10.1002/jmri.20865) PMID: [17347995](https://pubmed.ncbi.nlm.nih.gov/17347995/).
14. Machann J, Thamer C, Schnoedt B, Stefan N, Haring HU, Claussen CD, et al. Hepatic lipid accumulation in healthy subjects: a comparative study using spectral fat-selective MRI and volume-localized 1H-MR spectroscopy. *Magnetic resonance in medicine: official journal of the Society of Magnetic Resonance in Medicine / Society of Magnetic Resonance in Medicine*. 2006; 55(4):913–7. doi: [10.1002/mrm.20825](https://doi.org/10.1002/mrm.20825) PMID: [16506186](https://pubmed.ncbi.nlm.nih.gov/16506186/).
15. Thomsen C, Becker U, Winkler K, Christoffersen P, Jensen M, Henriksen O. Quantification of liver fat using magnetic resonance spectroscopy. *Magnetic resonance imaging*. 1994; 12(3):487–95. PMID: [8007779](https://pubmed.ncbi.nlm.nih.gov/8007779/).
16. Ma J. Dixon techniques for water and fat imaging. *Journal of magnetic resonance imaging: JMRI*. 2008; 28(3):543–58. doi: [10.1002/jmri.21492](https://doi.org/10.1002/jmri.21492) PMID: [18777528](https://pubmed.ncbi.nlm.nih.gov/18777528/).
17. Fischer MA, Raptis DA, Montani M, Graf R, Clavien PA, Nanz D, et al. Liver fat quantification by dual-echo MR imaging outperforms traditional histopathological analysis. *Academic radiology*. 2012; 19(10):1208–14. doi: [10.1016/j.acra.2012.05.009](https://doi.org/10.1016/j.acra.2012.05.009) PMID: [22841289](https://pubmed.ncbi.nlm.nih.gov/22841289/).
18. Organization WH. Obesity: preventing and managing the global epidemic. Report of a WHO consultation on obesity. WHO; Geneva, June 3–5, 1997. Geneva1997.
19. Cassidy FH, Yokoo T, Aganovic L, Hanna RF, Bydder M, Middleton MS, et al. Fatty liver disease: MR imaging techniques for the detection and quantification of liver steatosis. *Radiographics: a review publication of the Radiological Society of North America, Inc*. 2009; 29(1):231–60. doi: [10.1148/rg.291075123](https://doi.org/10.1148/rg.291075123) PMID: [19168847](https://pubmed.ncbi.nlm.nih.gov/19168847/).
20. Kundel HL, Polansky M. Measurement of observer agreement. *Radiology*. 2003; 228(2):303–8. doi: [10.1148/radiol.2282011860](https://doi.org/10.1148/radiol.2282011860) PMID: [12819342](https://pubmed.ncbi.nlm.nih.gov/12819342/).
21. Hall AR, Dhillon AP, Green AC, Ferrell L, Crawford JM, Alves V, et al. Hepatic steatosis estimated microscopically versus digital image analysis. *Liver international: official journal of the International Association for the Study of the Liver*. 2013; 33(6):926–35. doi: [10.1111/iv.12162](https://doi.org/10.1111/iv.12162) PMID: [23560780](https://pubmed.ncbi.nlm.nih.gov/23560780/).
22. Fischer MA, Nanz D, Reiner CS, Montani M, Breitenstein S, Leschka S, et al. Diagnostic performance and accuracy of 3-D spoiled gradient-dual-echo MRI with water- and fat-signal separation in liver-fat quantification: comparison to liver biopsy. *Investigative radiology*. 2010; 45(8):465–70. doi: [10.1097/RLI.0b013e3181da1343](https://doi.org/10.1097/RLI.0b013e3181da1343) PMID: [20479652](https://pubmed.ncbi.nlm.nih.gov/20479652/).
23. Tannapfel A, Denk H, Dienes HP, Langner C, Schirmacher P, Trauner M, et al. [Histopathological diagnosis of non-alcoholic and alcoholic fatty liver disease. Grade 2 consensus-based guidelines]. *Der Pathologe*. 2010; 31(3):225–37. doi: [10.1007/s00292-010-1274-5](https://doi.org/10.1007/s00292-010-1274-5) PMID: [20221762](https://pubmed.ncbi.nlm.nih.gov/20221762/).
24. Cowin GJ, Jonsson JR, Bauer JD, Ash S, Ali A, Osland EJ, et al. Magnetic resonance imaging and spectroscopy for monitoring liver steatosis. *Journal of magnetic resonance imaging: JMRI*. 2008; 28(4):937–45. doi: [10.1002/jmri.21542](https://doi.org/10.1002/jmri.21542) PMID: [18821619](https://pubmed.ncbi.nlm.nih.gov/18821619/).
25. Longo R, Pollesello P, Ricci C, Masutti F, Kvam BJ, Bercich L, et al. Proton MR spectroscopy in quantitative in vivo determination of fat content in human liver steatosis. *Journal of magnetic resonance imaging: JMRI*. 1995; 5(3):281–5. PMID: [7633104](https://pubmed.ncbi.nlm.nih.gov/7633104/).
26. Raptis DA, Fischer MA, Graf R, Nanz D, Weber A, Moritz W, et al. MRI: the new reference standard in quantifying hepatic steatosis? *Gut*. 2012; 61(1):117–27. doi: [10.1136/gutjnl-2011-300155](https://doi.org/10.1136/gutjnl-2011-300155) PMID: [21997548](https://pubmed.ncbi.nlm.nih.gov/21997548/).
27. Szczepaniak LS, Nurenberg P, Leonard D, Browning JD, Reingold JS, Grundy S, et al. Magnetic resonance spectroscopy to measure hepatic triglyceride content: prevalence of hepatic steatosis in the general population. *American journal of physiology Endocrinology and metabolism*. 2005; 288(2):E462–8. doi: [10.1152/ajpendo.00064.2004](https://doi.org/10.1152/ajpendo.00064.2004) PMID: [15339742](https://pubmed.ncbi.nlm.nih.gov/15339742/).
28. Conjeevaram HS, Kleiner DE, Everhart JE, Hoofnagle JH, Zacks S, Afdhal NH, et al. Race, insulin resistance and hepatic steatosis in chronic hepatitis C. *Hepatology*. 2007; 45(1):80–7. doi: [10.1002/hep.21455](https://doi.org/10.1002/hep.21455) PMID: [17187406](https://pubmed.ncbi.nlm.nih.gov/17187406/).

29. Dixon JB, Bhathal PS, O'Brien PE. Nonalcoholic fatty liver disease: predictors of nonalcoholic steatohepatitis and liver fibrosis in the severely obese. *Gastroenterology*. 2001; 121(1):91–100. PMID: [11438497](#).
30. Hines CD, Yu H, Shimakawa A, McKenzie CA, Warner TF, Brittain JH, et al. Quantification of hepatic steatosis with 3-T MR imaging: validation in ob/ob mice. *Radiology*. 2010; 254(1):119–28. doi: [10.1148/radiol.09090131](#) PMID: [20032146](#); PubMed Central PMCID: PMC2797651.
31. Gallagher D, Heymsfield SB, Heo M, Jebb SA, Murgatroyd PR, Sakamoto Y. Healthy percentage body fat ranges: an approach for developing guidelines based on body mass index. *The American journal of clinical nutrition*. 2000; 72(3):694–701. PMID: [10966886](#).
32. Gan L, Chitturi S, Farrell GC. Mechanisms and implications of age-related changes in the liver: nonalcoholic Fatty liver disease in the elderly. *Current gerontology and geriatrics research*. 2011; 2011:831536. doi: [10.1155/2011/831536](#) PMID: [21918648](#); PubMed Central PMCID: PMC3171768.
33. Yokoo T, Bydder M, Hamilton G, Middleton MS, Gamst AC, Wolfson T, et al. Nonalcoholic fatty liver disease: diagnostic and fat-grading accuracy of low-flip-angle multiecho gradient-recalled-echo MR imaging at 1.5 T. *Radiology*. 2009; 251(1):67–76. doi: [10.1148/radiol.2511080666](#) PMID: [19221054](#); PubMed Central PMCID: PMC2663579.
34. Kim H, Taksali SE, Dufour S, Befroy D, Goodman TR, Petersen KF, et al. Comparative MR study of hepatic fat quantification using single-voxel proton spectroscopy, two-point dixon and three-point IDEAL. *Magnetic resonance in medicine: official journal of the Society of Magnetic Resonance in Medicine / Society of Magnetic Resonance in Medicine*. 2008; 59(3):521–7. doi: [10.1002/mrm.21561](#) PMID: [18306404](#); PubMed Central PMCID: PMC2818363.
35. Alabousi A, Al-Attar S, Joy TR, Hegele RA, McKenzie CA. Evaluation of adipose tissue volume quantification with IDEAL fat-water separation. *Journal of magnetic resonance imaging: JMRI*. 2011; 34(2):474–9. doi: [10.1002/jmri.22603](#) PMID: [21780238](#).
36. Fischer MA, Donati OF, Chuck N, Blume IN, Hunziker R, Alkadhi H, et al. Two- versus three-dimensional dual gradient-echo MRI of the liver: a technical comparison. *European radiology*. 2013; 23(2):408–16. doi: [10.1007/s00330-012-2614-z](#) PMID: [22865276](#).
37. Hines CD, Frydrychowicz A, Hamilton G, Tudorascu DL, Vigen KK, Yu H, et al. T(1) independent, T(2) (*) corrected chemical shift based fat-water separation with multi-peak fat spectral modeling is an accurate and precise measure of hepatic steatosis. *Journal of magnetic resonance imaging: JMRI*. 2011; 33(4):873–81. doi: [10.1002/jmri.22514](#) PMID: [21448952](#); PubMed Central PMCID: PMC3130738.
38. Bydder M, Yokoo T, Hamilton G, Middleton MS, Chavez AD, Schwimmer JB, et al. Relaxation effects in the quantification of fat using gradient echo imaging. *Magnetic resonance imaging*. 2008; 26(3):347–59. doi: [10.1016/j.mri.2007.08.012](#) PMID: [18093781](#); PubMed Central PMCID: PMC2386876.
39. Liu CY, McKenzie CA, Yu H, Brittain JH, Reeder SB. Fat quantification with IDEAL gradient echo imaging: correction of bias from T(1) and noise. *Magnetic resonance in medicine: official journal of the Society of Magnetic Resonance in Medicine / Society of Magnetic Resonance in Medicine*. 2007; 58(2):354–64. doi: [10.1002/mrm.21301](#) PMID: [17654578](#).
40. Shin HJ, Kim HG, Kim MJ, Koh H, Kim HY, Roh YH, et al. Normal range of hepatic fat fraction on dual- and triple-echo fat quantification MR in children. *PloS one*. 2015; 10(2):e0117480. doi: [10.1371/journal.pone.0117480](#) PMID: [25659155](#); PubMed Central PMCID: PMC4319769.
41. Westphalen AC, Qayyum A, Yeh BM, Merriman RB, Lee JA, Lamba A, et al. Liver fat: effect of hepatic iron deposition on evaluation with opposed-phase MR imaging. *Radiology*. 2007; 242(2):450–5. doi: [10.1148/radiol.2422052024](#) PMID: [17255416](#).
42. Yu H, McKenzie CA, Shimakawa A, Vu AT, Brau AC, Beatty PJ, et al. Multiecho reconstruction for simultaneous water-fat decomposition and T2* estimation. *Journal of magnetic resonance imaging: JMRI*. 2007; 26(4):1153–61. doi: [10.1002/jmri.21090](#) PMID: [17896369](#).
43. Hamilton G, Yokoo T, Bydder M, Cruite I, Schroeder ME, Sirlin CB, et al. In vivo characterization of the liver fat (1)H MR spectrum. *NMR in biomedicine*. 2011; 24(7):784–90. doi: [10.1002/nbm.1622](#) PMID: [21834002](#); PubMed Central PMCID: PMC3860876.
44. Reeder SB, Robson PM, Yu H, Shimakawa A, Hines CD, McKenzie CA, et al. Quantification of hepatic steatosis with MRI: the effects of accurate fat spectral modeling. *Journal of magnetic resonance imaging: JMRI*. 2009; 29(6):1332–9. doi: [10.1002/jmri.21751](#) PMID: [19472390](#); PubMed Central PMCID: PMC2689318.