



**University of  
Zurich<sup>UZH</sup>**

**Zurich Open Repository and  
Archive**

University of Zurich  
University Library  
Strickhofstrasse 39  
CH-8057 Zurich  
[www.zora.uzh.ch](http://www.zora.uzh.ch)

---

Year: 2002

---

## **Histological, immunological and molecular features of a nasal mucosa primary melanoma associated with nasal melanosis**

Hofbauer, G F L ; Böni, R ; Simmen, D ; Mihic, D ; Nestle, F O ; Burg, G ; Dummer, R

**Abstract:** Nasal mucosa melanoma is a rare entity that may occur together with nasal melanosis. The histological and immunological features and loss of heterozygosity analysis of such lesions have not been reported to date. In the study presented here short-term cell cultures were established from the patient's melanoma and subsequent relapses. Histology, immunohistochemistry, reverse transcription-polymerase chain reaction enzyme-linked immunosorbent assay, human leukocyte antigen analysis, microdissection with subsequent polymerase chain reaction for analysis of loss of heterozygosity were used to characterize the tumour and other cells. Melanoma of the nasal cavity was found, with a surrounding proliferation of atypical melanocytes corresponding to nasal melanosis. Immunoreactivity was found for S-100, gp100, tyrosinase and MelanA protein. Loss of heterozygosity for a p16-flanking marker was found in the tumour and the melanotic cells. Short-term cell cultures expressed tyrosinase and MUC18 at the mRNA level and intercellular adhesion molecule-1 (ICAM-1) and interleukin-12 receptor at the protein level. This is the first time short-term cell cultures have been established and analysed from such a tumour. Melanoma-associated antigens were identified within the tumour. The melanoma and the melanotic cells showed loss of heterozygosity for the p16 gene, which is implicated in melanoma development. This points to a common origin in tumorigenesis. Pathways of tumour escape, such as expression of CD54 and interleukin-10, were observed. The clinical, immunological and molecular features suggest that nasal melanosis should be followed closely.

DOI: <https://doi.org/10.1097/00008390-200202000-00011>

Posted at the Zurich Open Repository and Archive, University of Zurich

ZORA URL: <https://doi.org/10.5167/uzh-118495>

Journal Article

Published Version

Originally published at:

Hofbauer, G F L; Böni, R; Simmen, D; Mihic, D; Nestle, F O; Burg, G; Dummer, R (2002). Histological, immunological and molecular features of a nasal mucosa primary melanoma associated with nasal melanosis. *Melanoma research*, 12(1):77-82.

DOI: <https://doi.org/10.1097/00008390-200202000-00011>

# Histological, immunological and molecular features of a nasal mucosa primary melanoma associated with nasal melanosis

G. F. L. Hofbauer, R. Böni, D. Simmen, D. Mihic, F. O. Nestle, G. Burg and R. Dummer\*

Departments of Dermatology (G. F. L. Hofbauer, R. Böni, F. O. Nestle, G. Burg, R. Dummer), Pathology (D. Mihic) and Otorhinolaryngology (D. Simmen), Head and Neck Surgery, University Hospital, Gloriastrasse 31, 8091 Zürich, Switzerland. Tel: (+41) 1 255 25 07; Fax: (+41) 1 255 89 88; Email: dummer@derm.unizh.ch

Nasal mucosa melanoma is a rare entity that may occur together with nasal melanosis. The histological and immunological features and loss of heterozygosity analysis of such lesions have not been reported to date. In the study presented here short-term cell cultures were established from the patient's melanoma and subsequent relapses. Histology, immunohistochemistry, reverse transcription-polymerase chain reaction enzyme-linked immunosorbent assay, human leukocyte antigen analysis, microdissection with subsequent polymerase chain reaction for analysis of loss of heterozygosity were used to characterize the tumour and other cells. Melanoma of the nasal cavity was found, with a surrounding proliferation of atypical melanocytes corresponding to nasal melanosis. Immunoreactivity was found for S-100, gp100, tyrosinase and MelanA protein. Loss of heterozygosity for a p16-flanking marker was found in the tumour and the melanotic cells. Short-term cell cultures expressed tyrosinase and MUC18 at the mRNA level and intercellular adhesion molecule-1 (ICAM-1) and interleukin-12 receptor at the protein level. This is the first time short-term cell cultures have been established and analysed from such a tumour. Melanoma-associated antigens were identified within the tumour. The melanoma and the melanotic cells showed loss of heterozygosity for the p16 gene, which is implicated in melanoma development. This points to a common origin in tumorigenesis. Pathways of tumour escape, such as expression of CD54 and interleukin-10, were observed. The clinical, immunological and molecular features suggest that nasal melanosis should be followed closely. © 2002 Lippincott Williams & Wilkins

*Key words:* melanoma, melanosis, mucosa, non-cutaneous melanoma, sinonasal melanoma

## Introduction

Mucosal melanosis is a prominent hyperpigmenta-

tion of the basal layer that is accentuated at the tip of the rete ridges.<sup>1</sup> Malignant melanoma of the nasal cavity or paranasal sinus is a rare disorder.<sup>2</sup> Mucosal melanosis of the nasal or paranasal mucosa in association with melanoma is even more uncommon. A relationship between nasal melanosis and increased incidence of nasal and paranasal melanoma has been suggested in persons of African descent<sup>3</sup> and has been documented in one patient.<sup>4</sup> We report a novel case of nasal melanoma in a Caucasian patient with mucosal melanosis that was analysed at the molecular level.

## Case report

A 39-year-old white male presented to the Departments of Head and Neck Surgery and Dermatology at our institution in June 1994. He had a 4-year history of obstructed nose breathing, and complained of a decreased sense of smell and occasional epistaxis. In April 1994 he had noticed a nodule growing in his left nostril. At the time of presentation, an endonasal endoscopic procedure with anterior ethmoidectomy and conchotomy was performed. The histological examination revealed malignant melanoma with mucosal polyposis of the paranasal sinuses.

Imaging studies, including positron emission tomography (PET),<sup>5</sup> were performed for staging purposes: remaining tumour, with no metastases, was detected (pTxN0M0). During an endonasal endoscopic revision of the residual tumour in the left maxillary and anterior ethmoid sinuses, extensive mucosal melanosis was discovered within the left nasal cavity (see Figure 1).

\*To whom correspondence should be addressed



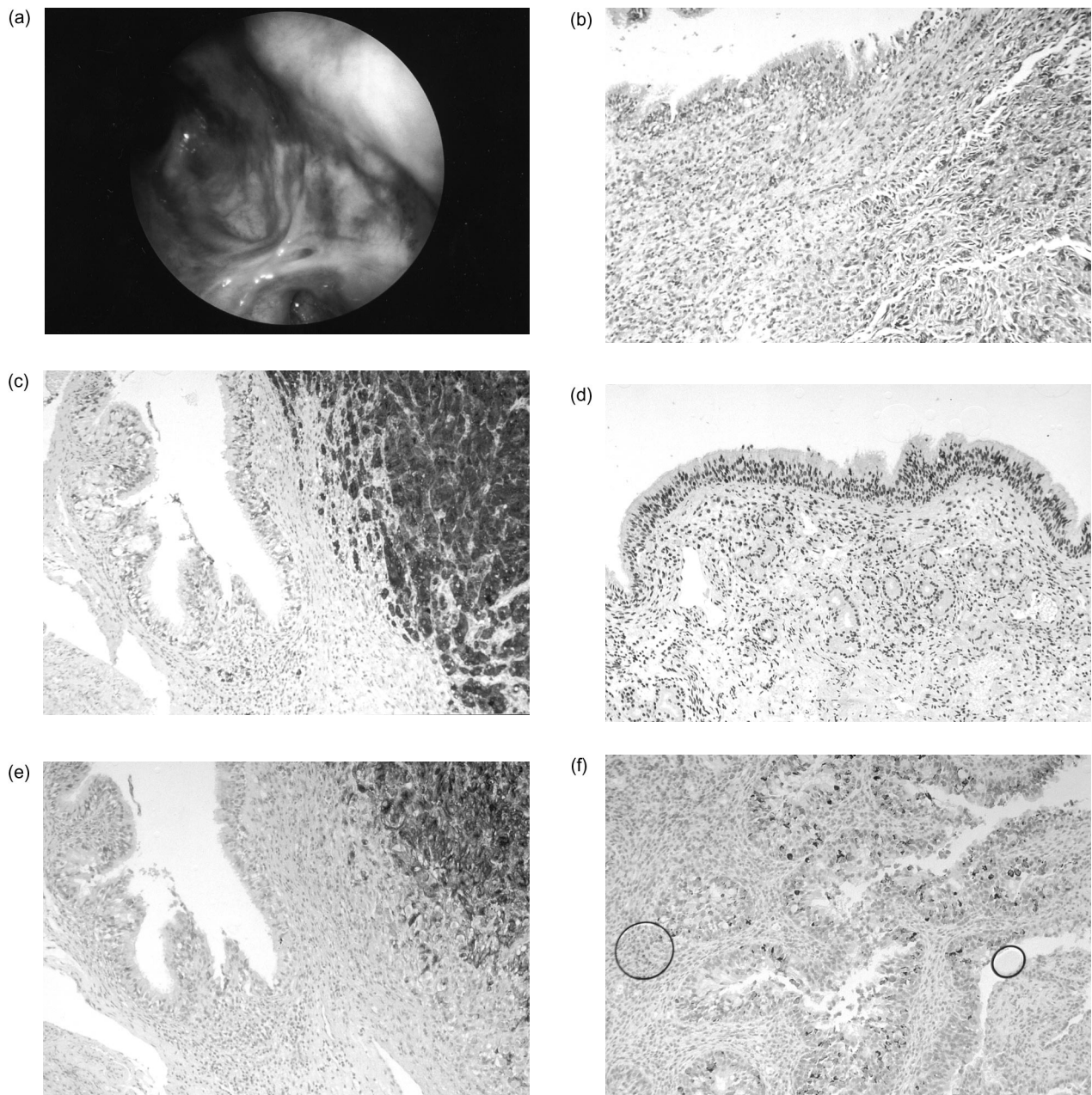

**Figure 1.** (a) Mucosal melanosis of the left nasal septum as seen on endoscopy. Primary melanoma showing the melanosis at periphery stained with hematoxylin-eosin. (b) and stained for S100. (c) gp100. (d) Tyrosinase. (e) and MelanA/MART-1. (f) (original magnification 100×).

In November 1994 a 'second-look' procedure was performed, and a local recurrence and two foci of melanosis were removed. Adjuvant percutaneous radiation therapy (total dose of 54 Gy) was administered to the nose, ethmoid cavity and cervical lymph nodes. In March 1995 a third local recurrence was observed and was again endoscopically removed by the Ear, Nose and Throat Department.

Interferon- $\alpha$ 2b and interleukin-2 were given as adjuvant therapy from April 1995 to March 1996.<sup>6</sup> In September 1995 a fourth local recurrence of the malignant melanoma was treated by revision of the endonasal medial maxillectomy and a subtotal mucosa resection of the nasal septum on the left side. In June 1996 suspicious alterations in lymph nodes were noted on computed tomography (CT) and PET

scan. A left-sided modified radical neck dissection was performed in July 1996. Five of the 34 lymph nodes removed were positive for metastasis. In November 1996 imaging studies showed local and regional recurrence. In December 1996 a cervical lymphadenectomy yielded a positive lymph node and the original tumour site was surgically revised. An additional cervical lymphadenectomy was performed in February 1997, yielding another positive lymph node.

As a part of a clinical study, the patient received dendritic cell vaccination with melanoma-associated antigen peptides.<sup>7</sup> Six injections into the inguinal lymph nodes with gp100-, tyrosinase- and MelanA/MART-1-pulsed dendritic cells were performed between February 1997 and April 1997. The nasal tumour mass decreased on imaging studies, but metastases in the right upper pulmonary lobe, the lingula and the pancreas were observed. In June 1997 another lymphadenectomy, a partial resection of the nasal septum, and extended local revision and resection of a satellite metastasis of the left cheek were performed.

In June 1997 a recombinant canary-pox virus transduced with granulocyte/macrophage colony stimulating factor (GM-CSF) was applied to a subcutaneous metastasis on the left neck as part of a phase I clinical trial. Imaging studies in July 1997 showed progression of pulmonary and abdominal metastases and new metastases to the liver and adrenal glands. Palliative chemoimmunotherapy using dacarbazine, cisplatin, interferon- $\alpha$  and interleukin-2 was initiated in July 1997.<sup>8</sup> The patient received six treatment cycles. Dosage was adjusted to minimize side-effects, which included nausea, emesis, diarrhoea, fatigue, erosive oral ulcerations and acute renal insufficiency with oliguria. The dosage of interferon- $\alpha$  was reduced due to recurring leukopenia. After the last cycle of chemoimmunotherapy in January 1998, imaging studies demonstrated further progressive disease in the maxillary sinus, chest and abdomen, but no new lesions were noted.

In March 1998 the patient developed progressive visual loss and headache. Multiple cerebral metastases, as well as progression of the previously known metastases, were detected on imaging studies. Additionally, the patient suffered a pathological fracture of the right upper arm, which was treated surgically. Systemic steroids were given, and radiotherapy with a total dose of 20 Gy was administered to the brain. The cerebral symptoms improved slightly. In June 1998 the patient succumbed to his disease.

## Methods

Formalin-fixed paraffin-embedded tissue was used for routine histology and for immunohistochemistry using monoclonal antibodies and the alkaline phosphatase-anti-alkaline phosphatase method.<sup>9-11</sup>

Total RNA from short-term melanoma cell cultures established from two lymph node metastases were analysed by reverse transcription-polymerase chain reaction enzyme-linked immunosorbent assay (RT-PCR ELISA) for tyrosinase, MUC18, MAGE-3 and MelanA/MART-1 mRNA expression.<sup>12</sup>

The human leukocyte antigen (HLA) status of peripheral blood lymphocytes and of melanoma cells from metastases was determined using a standard microcytotoxicity assay (Dynal, Milan, La Roche, Switzerland) as described elsewhere.<sup>13</sup> Short-term melanoma cell cultures were analysed for HLA class I, HLA class II molecules, intercellular adhesion molecule-1 (ICAM-1), NCAM and interleukin-12 receptor using flow cytometry.<sup>13</sup>

Between five and 50 atypical melanocytic cells of the respiratory epithelium, corresponding to the area of mucosal melanosis, malignant melanoma tumour cells and normal epidermal cells were microdissected under light microscope visualization (magnification  $\times 200$ ) using a 30 gauge needle from two slides for loss of heterozygosity (LOH) analysis. Procured cells were immediately suspended in 1 g/l proteinase K, pH 8.0, and incubated for 2 days at 37°C. LOH analysis was carried out by PCR amplification of microsatellite polymorphisms using two polymorphic DNA markers at chromosome 9p21, IFNA and D9S171, which are flanking markers of the p16 gene (Research Genetics, Huntsville, Alabama, USA), as described elsewhere.<sup>14</sup>

## Results

### Gross and light microscopic features

The primary tumour measured 1.5 cm in diameter on an area of brown-black pigmented mucosa. The surface was slightly rugged, glistening and dark black, with occasional traces of blood. Microscopically, we found sheets and small nodules of tumour cells in the lamina propria, with ulceration of the covering respiratory epithelium. The tumour was composed of large atypical cells with abundant cytoplasm, large hyperchromatic nuclei and prominent nucleoli. Brown melanin pigment was present within the cytoplasm of these cells. Mitotic figures were numerous and some were atypical. Focally, the

neoplastic pleomorphic cells were more spindle-shaped. Stains for S-100 protein, tyrosinase, MelanA and gp100 were strongly positive. Alongside the malignant melanoma we found areas showing proliferation of atypical melanocytes in the respiratory epithelium. These cells were strongly immunopositive for the same markers as the malignant melanoma.

In subsequent biopsies of local relapses and metastases, melanoma-associated antigens remained detectable on immunohistochemistry. Increased numbers of antigen-specific CD8<sup>+</sup> T cells were isolated from peripheral blood mononuclear cells following dendritic cell vaccine (data not shown).

## LOH

Microdissected atypical melanocytic cells of the respiratory epithelium corresponding to the area of mucosal melanosis showed loss of the lower allele using the polymorphic marker D9S171, whereas the malignant melanoma tumour cells showed loss of both alleles of this flanking marker for the p16 gene (Figure 2). The polymorphic marker IFNA, which is a flanking marker of the p16 gene, was used in the same PCR reaction and showed homozygosity.

## mRNA detection by RT-PCR ELISA

Short-term melanoma cell cultures established from two lymph node metastases showed mRNA expression of tyrosinase and MUC18, and no mRNA expres-

sion of MAGE-3 or MelanA/MART-1 (data not shown). No expression of FasLigand mRNA was found (data not shown).

## HLA status

The HLA status of peripheral blood lymphocytes and melanoma cells from metastases was determined to be HLA-A2, -A3, -B7, -B51 using a standard microcytotoxicity assay. No alteration in HLA status was detected. Short-term melanoma cell cultures from metastases showed constitutive expression of HLA class I and II molecules on flow cytometry, which were upregulated after stimulation with interferon- $\alpha$  and interferon- $\gamma$ .

## Adhesion molecules and cytokine receptors

Short-term melanoma cell cultures from metastases showed constitutive expression of ICAM-1 (CD54), which was upregulated after interferon stimulation. No constitutive expression for NCAM (CD56) was found, but expression was seen after interferon stimulation.<sup>15</sup> Interleukin-12 receptor was detected on unstimulated melanoma cells.<sup>16</sup>

## Discussion

Mucosal melanoma represents only 1.3% of all reported melanomas and shows a higher incidence in African-African compared with white non-Hispanic ethnicity.<sup>2</sup> Melanocytes, which can be found in the nasal cavity,<sup>17</sup> probably develop into melanoma. Melanosis of the nasal cavity with melanoma is exceedingly rare, particularly in Caucasians.<sup>4,18</sup>

The prognosis of patients with intranasal melanoma is poor. Five-year survival rates range from 20 to 60% in historical data; in the most recent study by Chang *et al.*<sup>2</sup> the 5-year survival for mucosal melanoma is 25%, with tumours in the head and neck region faring slightly better at 31.7%. The diagnosis is usually established at an advanced stage of the disease due to the late development of symptoms, thus delaying treatment.<sup>18</sup> Metastasis can occur both haematogeneously and lymphatically.

In this study it was possible for the first time to cultivate melanocytic tumour cells from a nasal mucosa melanoma. The cells presented no HLA changes compared with peripheral blood mononuclear cells and reacted with normal HLA class I



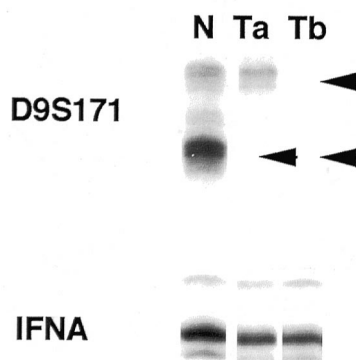

**Figure 2.** Sequence gel analysis results obtained after subsection of microdissected cells to single-step DNA extraction and amplification using the primers D9S171 and IFNA (9p21). Loss of an allele was scored as a >50% reduction of the band intensity (arrow). The polymorphic marker IFNA, which was used in the same PCR reaction, was non-informative (homozygous). N, normal epidermal layer; Ta, mucosal melanosis; Tb, primary melanoma.

and II upregulation to interferon- $\alpha$  and - $\gamma$  stimulation. The cells expressed the melanocytic markers S-100, gp100, tyrosinase and MelanA on immunohistochemistry. Based on our investigations, the tumour cells seemed to present no features inhibiting their recognition by cytotoxic T cells. Therefore dendritic cell vaccination was undertaken. Continued melanoma-associated antigen expression (tyrosinase, MelanA/MART-1, TRP-1 and gp100) on the primary tumour and metastases was found both in biopsies and in short-term tumour cell cultures. Dendritic cell vaccination resulted in an increased frequency of cytotoxic CD8<sup>+</sup> lymphocytes recognizing melanocytic antigens in the peripheral blood.

Nevertheless, the metastases progressed. Several mechanisms of tumour escape can be recognized in this patient. Constitutive expression of ICAM-1 (CD54), as seen in this patient's melanoma cell cultures, might facilitate tumour escape by the release of soluble ICAM-1, which interferes with the attachment of cytotoxic T cells.<sup>19</sup> Increased interleukin-12 receptors on the patient's tumour cells can mediate interleukin-12-induced upregulation of HLA class I, HLA class II and ICAM-1 molecules.<sup>16</sup> However, with HLA class I molecules present on melanoma cells, tumour escape could also be due to deficient antigen processing machinery or to interleukin-10 secretion by melanoma cells.<sup>20</sup>

In the LOH analysis of our patient's melanotic and tumour cells using the polymorphic marker D9S171, which is a flanking marker for the p16 gene, we found LOH in the area of melanosis and complete loss of both alleles within the tumour. Lacking knowledge about our patient's nasal mucosa before the diagnosis of melanoma was made, we have no data on the chronological order of melanosis and melanoma development in this case. The occurrence of LOH as an early event in tumorigenesis, however, points to a common origin for both lesions. The repeated local recurrence of melanoma in the area of melanosis supports this concept. The clinical observation of an increased incidence of mucosal melanosis and mucosal melanoma in people of African descent is also suggestive of nasal melanosis as a premalignant condition.<sup>3</sup> Similar associations have been described in ocular melanosis, which some authors consider to be melanoma *in situ*.<sup>21</sup> Nasal melanosis should therefore be closely followed in affected individuals.

## References

1. Weedon D. *Skin Pathology*. New York: Churchill Livingstone, 1997.
2. Chang AE, Hynds Karnell L, Menck HR. The national cancer data base report on cutaneous and noncutaneous melanoma. *Cancer* 1998; **83**: 1664–1678.
3. Lewis MG, Martin JAM. Malignant melanoma of the nasal cavity in Ugandan Africans: relationship to ectopic pigmentation. *Cancer* 1967; **20**: 1699–1705.
4. Cove H. Melanosis, melanocytic hyperplasia, and primary malignant melanoma of the nasal cavity. *Cancer* 1979; **44**: 1424–1433.
5. Böni R, Huch Böni RA, Steinert H, *et al.* Staging of metastatic melanoma by whole-body positron emission tomography using 2-fluorine-18-fluoro-2-deoxy-D-glucose. *Br J Dermatol* 1995; **132**: 556–562.
6. Dummer R, Hauschild A, Henseler T, Burg G. Combined interferon-alpha and interleukin-2 as adjuvant treatment for melanoma. *Lancet* 1998; **352**: 908–909.
7. Nestle FO, Aljagic S, Gilliet M, *et al.* Vaccination of melanoma patients with peptide- or tumor lysate-pulsed dendritic cells. *Nat Med* 1998; **4**: 328–332.
8. Keilholz U, Goey SH, Punt CJ, *et al.* Interferon alfa-2a and interleukin-2 with or without cisplatin in metastatic melanoma: a randomized trial of the European Organization for Research and Treatment of Cancer Melanoma Cooperative Group. *J Clin Oncol* 1997; **15**: 2579–2588.
9. Hofbauer GFL, Schaefer C, Noppen C, *et al.* MAGE-3 immunoreactivity in formalin-fixed, paraffin-embedded primary and metastatic melanoma: frequency and distribution. *Am J Pathol* 1997; **151**: 1549–1553.
10. Hofbauer GFL, Kamarashev J, Geertsens R, Böni R, Dummer R. MelanA/MART-1 immunoreactivity in formalin-fixed paraffin-embedded primary and metastatic melanoma: frequency and distribution. *Melanoma Res* 1998; **8**: 337–343.
11. Hofbauer GFL, Kamarashev J, Geertsens R, Böni R, Dummer R. Tyrosinase immunoreactivity in formalin-fixed paraffin-embedded primary and metastatic melanoma: frequency and distribution. *J Cutan Pathol* 1998; **25**: 204–209.
12. Hofbauer GFL, Dummer R, Laine E, Burg G. Expression of melanoma-associated antigens in short-term melanoma cultures detected by RT-PCR and subsequent ELISA. *Arch Dermatol Res* 1998; **290**: 458–461.
13. Geertsens R, Hofbauer GFL, Yue FY, Dummer R. Immune escape mechanisms in malignant melanoma. *Int J Mol Med* 1999; **3**: 49–57.
14. Böni R, Matt D, Vortmeyer A, Burg G, Zhuang Z. Chromosomal allele loss in primary cutaneous melanoma is heterogeneous and correlates with proliferation. *J Invest Dermatol* 1998; **110**: 215–217.
15. Geertsens R, Zenklusen R, Kamarashev J, Burg G, Dummer R. Inverse regulation of neuronal cellular adhesion molecule (NCAM) by IFN-gamma in melanoma cell cultures established from CNS lesions. *Int J Cancer* 1999; **83**: 135–140.
16. Yue F, Geertsens R, Hemmi S, *et al.* IL-12 directly up-regulates the expression of HLA class I, HLA class II and ICAM-1 on human melanoma cells: a mechanism for its antitumour activity? *Eur J Immunol* 1999; **29**: 1762–1773.
17. Zak JG, Lawson W. The presence of melanocytes in the nasal cavity. *Ann Otol Rhinol Laryngol* 1974; **83**: 515–519.
18. Köppl H, Köppl R, Maier W, Freudenberg N. Rezidi-

- vierte, primär multifokale maligne Melanome der Schleimhäute des oberen Respirationstraktes. Besonderheiten der in situ-Komponente. *Pathologe* 1999; **20**: 195–199.
19. Becker J, Dummer R, Hartmann A, Burg G, Schmidt R. Shedding of ICAM-1 from human melanoma cell lines induced by IFN-gamma and tumor necrosis factor-alpha. Functional consequences on cell-mediated cytotoxicity. *J Immunol* 1991; **147**: 4398–4401.
20. Yue FY, Dummer R, Geertsen R, *et al.* Interleukin-10 is a growth factor for human melanoma cells and down-regulates HLA class-I, HLA class-II and ICAM-1 molecules. *Int J Cancer* 1997; **71**: 630–637.
21. Ackerman AB. Melanoma in situ and matters that transcend it. *Hum Pathol* 1998; **29**: 4–5.

(Received 10 April 2001; accepted in revised form 5 June 2001)