



**University of
Zurich^{UZH}**

**Zurich Open Repository and
Archive**

University of Zurich
University Library
Strickhofstrasse 39
CH-8057 Zurich
www.zora.uzh.ch

Year: 2016

Infundibulocystic Structures and Prominent Squamous Metaplasia in Sebaceoma-A Rare Feature. A Clinicopathologic Study of 10 Cases

Flux, Katharina ; Kutzner, Heinz ; Rütten, Arno ; Plaza, Jose A ; Gasparov, Slavko ; Michal, Michal ;
Guenova, Emmanuella ; Kazakov, Dmitry V

Abstract: The authors describe 10 cases of sebaceoma that manifested prominent infundibulocystic structures in all cases and, additionally, conspicuous squamous metaplasia in 6 neoplasms. All tumors occurred on the scalp or the face (2 cases lacked clinical information) and presented as a solitary lesion, measuring from 5 to 20 mm. The patients' age ranged from 22 to 89 years. The main component of all tumors was small, uniform basaloid cells (immature sebocytes) intermixed with mature sebocytes clearly arranged in nodules, classifying the lesions as a sebaceoma. In all neoplasms, the tumor cells showed organoid growth patterns of sebaceoma, including rippled, sinusoidal/labyrinthine, and carcinoid-like, occurring alone or in combination. Additionally, numerous infundibulocystic structures were readily noticed and were either distributed multifocally or unilocal within the tumors. In some cases, they were segregated from the main tumor bulk. The authors posit that these structures, which are different from both sebaceous ductal differentiation and squamous metaplasia, represent an authentic follicular differentiation. The infundibulocystic features (combined with squamous metaplasia), when prominent and in a limited biopsy specimen, may cause a confusion with trichoadenoma or even microcystic adnexal carcinoma.

DOI: <https://doi.org/10.1097/DAD.0000000000000494>

Posted at the Zurich Open Repository and Archive, University of Zurich

ZORA URL: <https://doi.org/10.5167/uzh-130116>

Journal Article

Published Version

Originally published at:

Flux, Katharina; Kutzner, Heinz; Rütten, Arno; Plaza, Jose A; Gasparov, Slavko; Michal, Michal; Guenova, Emmanuella; Kazakov, Dmitry V (2016). Infundibulocystic Structures and Prominent Squamous Metaplasia in Sebaceoma-A Rare Feature. A Clinicopathologic Study of 10 Cases. *American Journal of Dermatopathology*, 38(9):678-682.

DOI: <https://doi.org/10.1097/DAD.0000000000000494>

Infundibulocystic Structures and Prominent Squamous Metaplasia in Sebaceoma—A Rare Feature. A Clinicopathologic Study of 10 Cases

Katharina Flux, MD,* Heinz Kutzner, MD,† Arno Rütten, MD,† Jose A. Plaza, MD,‡
Slavko Gasparov, MD,§ Michal Michal, MD,¶|| Emmanuella Guenova, MD, PhD,**
and Dmitry V. Kazakov, MD, PhD¶||**

Abstract: The authors describe 10 cases of sebaceoma that manifested prominent infundibulocystic structures in all cases and, additionally, conspicuous squamous metaplasia in 6 neoplasms. All tumors occurred on the scalp or the face (2 cases lacked clinical information) and presented as a solitary lesion, measuring from 5 to 20 mm. The patients' age ranged from 22 to 89 years. The main component of all tumors was small, uniform basaloid cells (immature sebocytes) intermixed with mature sebocytes clearly arranged in nodules, classifying the lesions as a sebaceoma. In all neoplasms, the tumor cells showed organoid growth patterns of sebaceoma, including rippled, sinusoidal/labyrinthine, and carcinoid-like, occurring alone or in combination. Additionally, numerous infundibulocystic structures were readily noticed and were either distributed multifocally or unilocular within the tumors. In some cases, they were segregated from the main tumor bulk. The authors posit that these structures, which are different from both sebaceous ductal differentiation and squamous metaplasia, represent an authentic follicular differentiation. The infundibulocystic features (combined with squamous metaplasia), when prominent and in a limited biopsy specimen, may cause a confusion with trichoadenoma or even microcystic adnexal carcinoma.

Key Words: adnexal neoplasm, sebaceous tumor, sebaceoma, infundibulocystic

(*Am J Dermatopathol* 2016;38:678–682)

INTRODUCTION

Sebaceoma is a distinct benign tumor with sebaceous differentiation usually arising as a solitary nodule on the face or scalp. It histologically manifests a multinodular architecture without or only focal connection to the epidermis, with neoplastic nodules predominantly composed of small

basaloid immature sebaceous cells admixed with mature sebocytes. Focal sebaceous ductal differentiation can be encountered. Since the introduction of the term “sebaceoma” by Troy and Ackerman in 1984, certain distinctive histopathologic patterns of this benign sebaceous tumor have been described in the literature.^{1–5} Approximately 25%–30% of sebaceomas are estimated to manifest an organoid pattern including labyrinthine/sinusoidal (intricate, extremely complex, often tortuous arrangement of closely packed strands, and cords of neoplastic cells, showing focally wider, sinusoidal spaces of stroma between the neoplastic elements), rippled (arrangement of neoplastic cells in parallel rows resembling Verocay bodies in schwannoma), petaloid, and carcinoid-like (neoplastic cells forming trabeculae, ribbons, rosettes, and pseudorosettes).^{3–9} A rare variant is so-called seboapocrine sebaceoma, occurring sporadically or in association with nevus sebaceus, wherein in addition to a predominant sebaceous component, there are areas with apocrine differentiation.^{10–12} In this study, we describe a rare and underrecognized feature in sebaceoma, namely numerous infundibulocystic structures, occurring alone or in combination with squamous metaplasia. When unduly prominent, this feature may represent a diagnostic pitfall in a limited biopsy specimen.

MATERIAL AND METHODS

The study was based solely on light microscopy. Hematoxylin and eosin-stained slides from approximately 200 sebaceomas were retrieved from our consultation, institutional, and personal files and reviewed. Lesions occurring in association with nevus sebaceus of Jadassohn were excluded.¹³ Ten sebaceomas featuring conspicuous infundibulocystic structures were found, and these represented the basis of this study. The infundibulocystic structures were defined as keratocysts surrounded by a multilayered flattened epithelium of mostly eosinophilic squamous cells containing a thin granular cell layer, an inner mostly concentrically arranged cornified layer, and an outer layer of small basophilic cells, with or without occasional mature sebocytes. The distribution of infundibulocystic structures (multifocal vs. unilocular and scattered vs. grouped) was estimated. We also recorded the occurrence of squamous metaplasia and other unusual features, if present. The clinical information was obtained from original pathology reports and submitting pathologists.

From the *Labor für Dermatohistologie und Oralpathologie, München, Germany; †Dermatopathologie Friedrichshafen, Friedrichshafen, Germany; ‡Miraca Life Science Laboratory, Irving, TX; §Department of Clinical Pathology, University of Zagreb, Zagreb, Croatia; ¶Department of Pathology, Charles University in Prague, Faculty of Medicine in Pilsen, Pilsen, Czech Republic; ||Bioptical Laboratory, Pilsen, Czech Republic; and **Department of Dermatology, University Hospital of Zurich, Zurich, Switzerland.

The authors declare no conflicts of interest.

Reprints: Dmitry V. Kazakov, MD, PhD, Sikl's Department of Pathology, Charles University Medical Faculty Hospital, Alej Svobody 80, 304 60 Pilsen, Czech Republic (e-mail: kazakov@medima.cz).

Copyright © 2016 Wolters Kluwer Health, Inc. All rights reserved.

TABLE 1. Main Clinicopathological Features

Case	Sex	Age	Location	Clinical Diagnosis	Size, mm	Infundibulocystic Structures	Squamous Metaplasia
1	M	31	Temporal	Nevus	11	Multifocal	+
2	M	72	Scalp	NA	10	Unifocal	—
3	M	NA	Forehead	Dermatofibroma	10	Unifocal	+
4	M	64	Scalp	NA	9	Unifocal	+
5	NA	NA	NA	NA	5	Unifocal	—
6	M	39	Scalp	Nevus	10	Unifocal	—
7	M	42	Scalp	Atheroma	15	Unifocal	—
8	M	22	Scalp	NA	14	Multifocal	+
9	F	89	Scalp	Fibroma	20	Multifocal	+
10	NA	NA	NA	NA	20	Multifocal	+

NA, not available.

FIGURE 1. Sebaceoma with a multi-focal distribution of infundibulocystic structures. The major part of the tumor consists of small basaloid cells intermingled with occasional mature sebocytes. Focally, a labyrinthine/sinusoidal-like growth pattern can be recognized (A, B). Note numerous infundibulocystic structures scattered throughout the lesion. A close-up of an infundibulocystic structure: A circular keratocyst surrounded by a multilayered flattened epithelium of eosinophilic cells containing a thin granular cell layer, an inner cornified layer with lamellated keratin, and outer layers of small, basophilic cells that merge with the main sebaceous tumor cells (C).

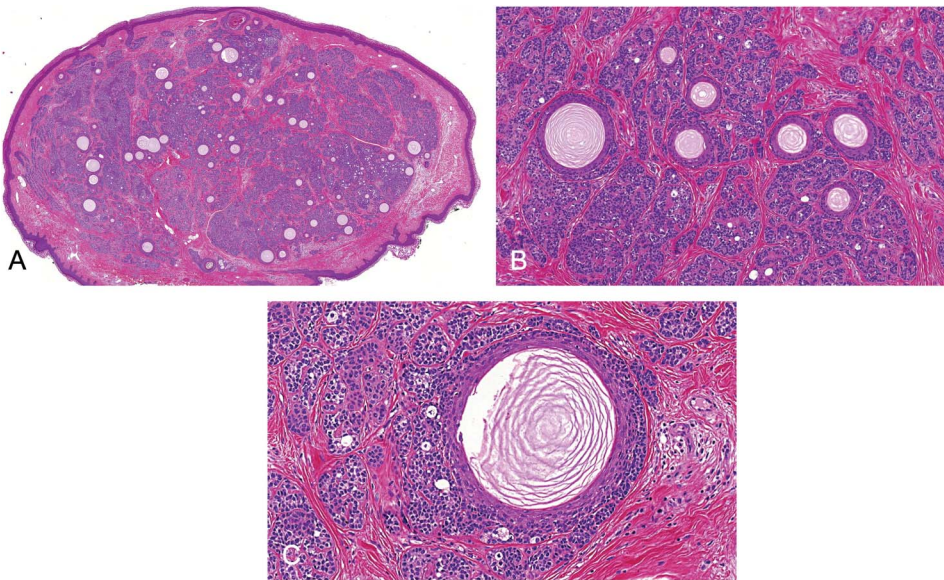

FIGURE 2. Sebaceoma with a mostly unilocular distribution of infundibulocystic structures separated from the main tumor bulk (A, B).



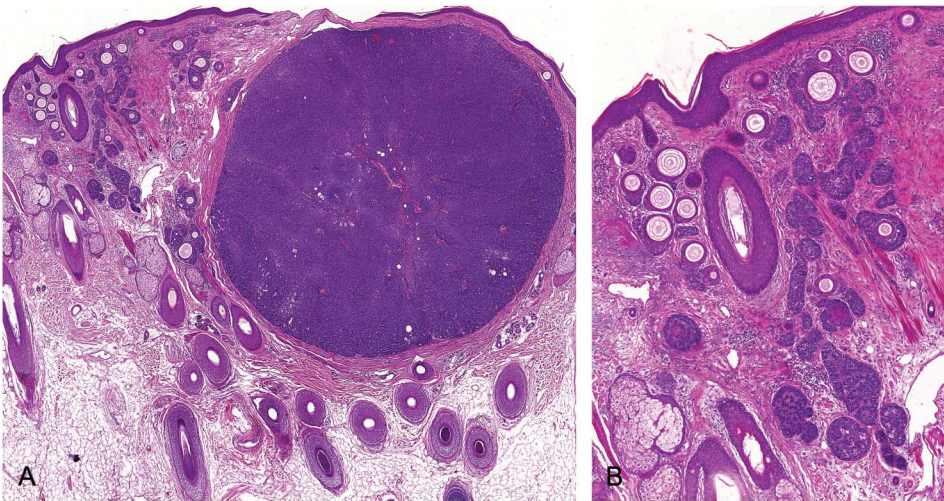

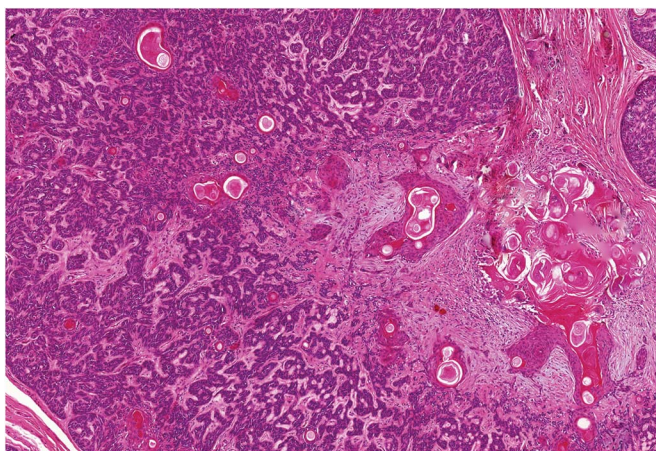

FIGURE 3. Prominent squamous metaplasia in sebaceoma.

RESULTS

Clinical Data

The patients, 7 men and 1 woman (for 2 cases clinical information was not available), clinically presented with a solitary, nonulcerated nodule located on the scalp or face (Table 1). The patient's ages ranged from 22 to 89 years (sex and age were unknown in 2 cases). The nodules appeared rather small, 5 of them between 5 and 10 mm, the biggest 2 tumors reaching 20 mm. Follow-up was not obtained.

Histopathological Findings

All tumors were well circumscribed and composed of multiple, variably sized nodules with smooth borders enveloped by compressed fibrous tissue. The predominant neoplastic cells were monomorphic basaloid cells with scanty cytoplasm (immature sebocytes) admixed with mature sebocytes having

vacuolated cytoplasm and scalloped nuclei. All tumors revealed areas with a cohesive growth of cells and organoid patterns, including labyrinthine/sinusoidal, rippled, or carcinoid-like, occurring alone or in combination. The neoplasms were located in the dermis; focal connection to the epidermis/follicular infundibulum was seen in 4 cases. Ductal differentiation toward sebaceous ducts (small irregular ducts with crenulated inner lining, with or without sebaceous secretion material within the lumina) was evident. In one case, minor glandular formations with decapitation secretion were recognized.

Infundibulocystic structures were found either in a unilocular distribution (6 cases) or multifocally (4 cases) (Figs. 1, 2). They had a relatively thin multilayered wall of flattened eosinophilic squamous cells, granular cells, and an inner lamellated cornified layer. The basal layer was composed of small basaloid cells resembling epidermal basal cells as well as the predominant immature sebocytes, merging with the surrounding tumor cells. Occasionally, mature sebocytes were recognized at the periphery of infundibulocystic structures (Fig. 1C).

Apart from these infundibulocystic features, 6 lesions manifested areas of squamous metaplasia, which appeared as well-demarcated, roundish to irregularly shaped, solid aggregations of squamous cells surrounding central compact or concentrically arranged keratotic masses (Fig. 3). These were usually demarcated from infundibulocystic structures, but in one case, both infundibulocystic structures and metaplastic areas were in close vicinity to each other (Fig. 4). Areas with squamous metaplasia were often focally surrounded by a granulomatous infiltrate (foreign body reaction), and numerous concentric calcifications in the areas with squamous metaplasia were noted in one case.

DISCUSSION

We have presented 10 cases of sebaceoma, which revealed conspicuous infundibulocystic structures distributed

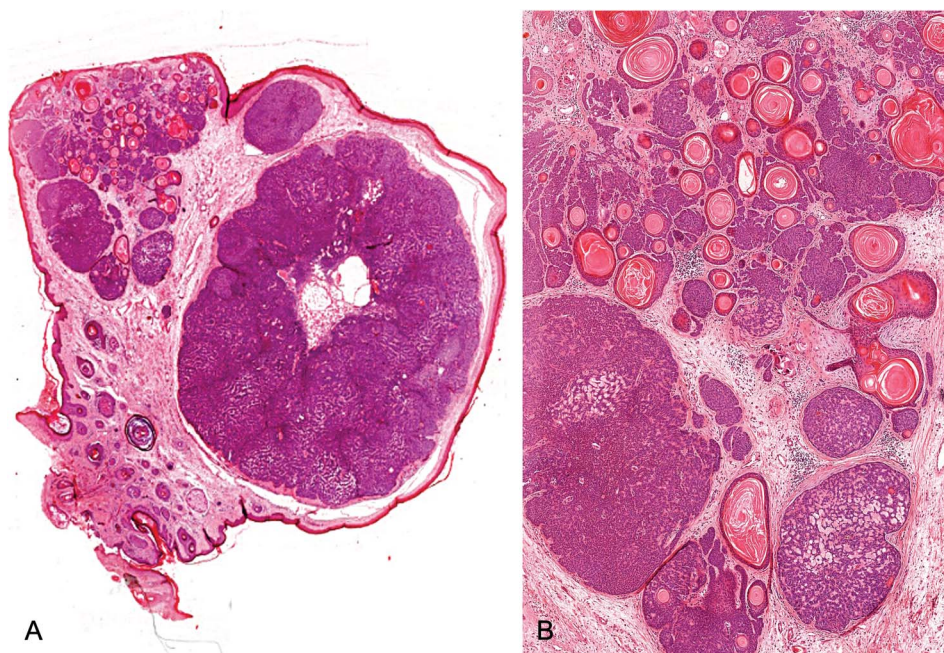

FIGURE 4. A sebaceoma in which infundibulocystic structures and areas of squamous metaplasia are mixed together (A, B).

FIGURE 5. Comparison of infundibulocystic structures (A), areas of squamous metaplasia (B), and sebaceous ductal differentiation (C) in sebaceoma. Infundibulocystic structures are regularly shaped and composed of centrally located, concentric, lamellated keratin, surrounded by a thin granular cell layer, outside of which lie squamous cells surrounded by peripheral basaloid cells (A). In contrast to infundibulocystic structures, in areas with squamous metaplasia, the keratin is more compact, the lumina are more irregular, and no basaloid cells at the periphery is usually seen (B). Differentiation toward a sebaceous duct appears as a slightly irregular duct with a lumen containing eosinophilic masses (holocrine secretion) and lined by slightly crenulated cuticle, with many mature sebocytes in the vicinity.



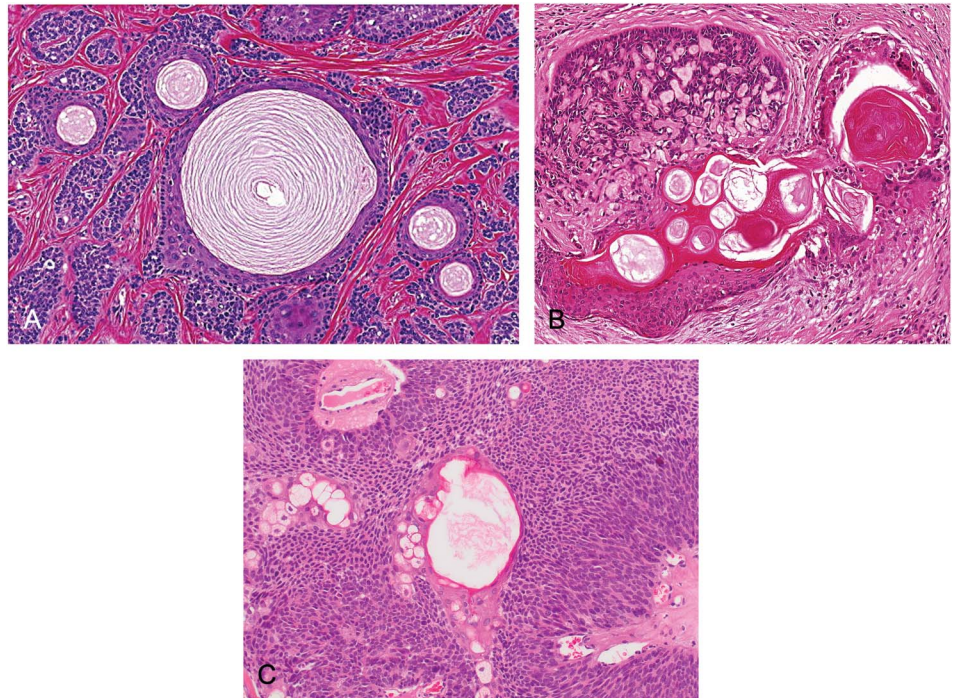

diffusely within the tumors or forming aggregations, occasionally separated from the main tumor bulk. They were usually present in the superficial and peripheral parts of the tumors. These infundibulocystic structures were different from both sebaceous ductal differentiation and areas of squamous metaplasia (Fig. 5). We suggest that these structures represent a true differentiation toward the infundibular (and perhaps isthmic) portion of the hair follicle.^{14,15} It is obviously a rare and under-recognized feature as our review of the literature did not disclose any systematic study on the topic. When unduly prominent, and especially in a limited biopsy specimen, this feature may cause to diagnostic difficulties in classifying these lesions as sebaceoma, as evidenced by 5 of the 10 lesions that represented consultation cases, whereby the submitting pathologists specifically discussed the unusual occurrence of infundibulocystic structures (keratocysts).

Areas wherein the infundibular structures dominated and were aggregated occasioned a resemblance to trichoadenoma.¹⁶ It is unlikely that those cases represented a collision of 2 different adnexal tumor entities because the trichoadenoma-like features were distributed multifocally in 6 cases and merged with the immature sebaceous tumor cells. The latter were the predominant component in all sebaceomas, permitting their straightforward classifications as such. Partly, the neoplastic cells were arranged in a rippled and/or labyrinthine/sinusoidal and/or carcinoid-like pattern, which is a quite distinct feature of a subset of sebaceomas.

Conjoint sebaceous and follicular differentiation in skin adnexal tumors is well known, examples being trichoblastoma with sebaceous differentiation, nevus sebaceus with trichoblastoma/basal cell carcinoma and trichilemmoma with sebaceous differentiation.^{17,18} The divergent, multidirectional differentiation found in one and the same tumor entity is

explained embryologically by the derivation of the sebaceous glands and hair follicles (and apocrine glands) from the common folliculosebaceous-apocrine unit. This dogma is used to explain the occurrence of dual or even tripartite (apocrine, follicular, and sebaceous) differentiation in cutaneous adnexal tumors.^{19–25}

In conclusion, infundibulocystic structures are a rare and underrecognized feature in sebaceoma. Presumably, they represent an authentic follicular differentiation, underscoring the potential of sebaceoma for multilineage differentiation in some cases. When prominent, segregated from the main tumor bulk or occurring in a limited biopsy specimen, these structures (and also prominent squamous metaplasia) may be misinterpreted as trichoadenoma or even microcystic adnexal carcinoma. In an adequate biopsy specimen, no diagnostic difficulties should arise.

REFERENCES

1. Troy JL, Ackerman AB. Sebaceoma. A distinctive benign neoplasm of adnexal epithelium differentiating toward sebaceous cells. *Am J Dermatopathol.* 1984;6:7–13.
2. Misago N, Narisawa Y. Rippled-pattern sebaceoma. *Am J Dermatopathol.* 2001;23:437–443.
3. Ackerman AB, Ball E, Guo Y. Labyrinthine/Sinusoidal pattern in sebaceoma. *Dermatopathol Prac & Conc.* 2002;8. Available at: www.derm101.com. Accessed on October, 2012.
4. Kazakov DV, Spagnolo DV, Kacerovska D, et al. Unusual patterns of cutaneous sebaceous neoplasms. *Diagn Histopathol.* 2010;16:425–431.
5. Kazakov DV, Kutzner H, Rutten A, et al. Carcinoid-like pattern in sebaceous neoplasms: another distinctive, previously unrecognized pattern in extraocular sebaceous carcinoma and sebaceoma. *Am J Dermatopathol.* 2005;27:195–203.
6. Kiyohara T, Kumakiri M, Kuwahara H, et al. Rippled-pattern sebaceoma: a report of a lesion on the back with a review of the literature. *Am J Dermatopathol.* 2006;28:446–448.

7. Kazakov DV, Michal M, Kacerovska D, et al. *Cutaneous Adnexal Tumors*. Philadelphia, PA: Lippincott Williams and Wilkins; 2012.
8. Kawakami Y, Ansai S, Nakamura-Wakatsuki T, et al. Case of rippled-pattern sebaceoma with clinically yellowish surface and histopathological paucity of lipid-containing neoplastic cells. *J Dermatol*. 2012;39:644–646.
9. Steffen C, Ackerman AB. *Neoplasms With Sebaceous Differentiation*. Philadelphia, PA: Lea&Febiger; 1994.
10. Kazakov DV, Calonje E, Rutten A, et al. Cutaneous sebaceous neoplasms with a focal glandular pattern (seboapocrine lesions): a clinicopathological study of three cases. *Am J Dermatopathol*. 2007;29:359–364.
11. Misago N, Narisawa Y. Sebaceous carcinoma with apocrine differentiation. *Am J Dermatopathol*. 2001;23:50–57.
12. Swick BL, Baum CL, Walling HW. Rippled-pattern trichoblastoma with apocrine differentiation arising in a nevus sebaceus: report of a case and review of the literature. *J Cutan Pathol*. 2009;36:1200–1205.
13. Kazakov DV, Calonje E, Zelger B, et al. Sebaceous carcinoma arising in nevus sebaceus of Jadassohn: a clinicopathological study of five cases. *Am J Dermatopathol*. 2007;29:242–248.
14. Ackerman AB, Böer A. *Histopathologic Diagnosis of Adnexal Epithelial Neoplasms*. New York, NY: Ardur Scribendi; 2008.
15. Ackerman BA, Reddy VB, Soyer PH. *Neoplasms with Follicular Differentiation*. New York, NY: Ardur Scribendi, Ltd; 2001.
16. Shimanovich I, Krahel D, Rose C. Trichoadenoma of Nikolowski is a distinct neoplasm within the spectrum of follicular tumors. *J Am Acad Dermatol*. 2010;62:277–283.
17. Misago N, Suse T, Uemura T, et al. Basal cell carcinoma with sebaceous differentiation. *Am J Dermatopathol*. 2004;26:298–303.
18. Tanahashi J, Kashima K, Daa T, et al. A case of sebaceoma with extensive apocrine differentiation. *Am J Dermatopathol*. 2008;30:408–411.
19. Kazakov DV, Belousova IE, Bisceglia M, et al. Apocrine mixed tumor of the skin (“mixed tumor of the folliculosebaceous-apocrine complex”). Spectrum of differentiations and metaplastic changes in the epithelial, myoepithelial, and stromal components based on a histopathologic study of 244 cases. *J Am Acad Dermatol*. 2007;57:467–483.
20. Kazakov DV, Kutzner H, Mukensnabl P, et al. Low-grade adnexal carcinoma of the skin with multidirectional (glandular, trichoblastomatous, spiradenocylindromatous) differentiation. *Am J Dermatopathol*. 2006;28:341–345.
21. Requena L, Kiryu H, Ackerman AB. *Neoplasms with Apocrine Differentiation*. Philadelphia, PA: Lippincott-Raven; 1998.
22. Kazakov DV, Soukup R, Mukensnabl P, et al. Brooke-Spiegler syndrome: report of a case with combined lesions containing cylindromatous, spiradenomatous, trichoblastomatous, and sebaceous differentiation. *Am J Dermatopathol*. 2005;27:27–33.
23. Vazmitel M, Michal M, Mukensnabl P, et al. Syringocystadenoma papilliferum with sebaceous differentiation in an intradermal tubular apocrine component. Report of a case. *Am J Dermatopathol*. 2008;30:51–53.
24. McCalmont TH. A call for logic in the classification of adnexal neoplasms. *Am J Dermatopathol*. 1996;18:103–109.
25. Kazakov DV, Mukensnabl P, Michal M. An unusual hamartoma of the folliculosebaceous-apocrine unit: a case report. *J Cutan Pathol*. 2006;33:365–368.