



**University of
Zurich**^{UZH}

**Zurich Open Repository and
Archive**

University of Zurich
University Library
Strickhofstrasse 39
CH-8057 Zurich
www.zora.uzh.ch

Year: 2017

Two case reports of unexpected tracheal agenesis in the neonate: 3 C's beyond algorithms for difficult airway management

Grass, Beate ; Simma, Leopold ; Reinehr, Michael ; Zimmermann, Urs ; Gysin, Claudine ; Henze, Georg ; Cannizzaro, Vincenzo

Abstract: Background: Handling neonates with postnatal respiratory failure due to congenital airway malformations implies knowledge about emergency management of unexpected difficult airway. In these stressful situations both technical and communication skills of the caretakers are essential. Case presentation: Two cases with prenatally unknown tracheal agenesis are reported. Conclusion: In the presented cases, airway malformation and subsequent difficulties upon endotracheal intubation were not adequately communicated between caretakers. We discuss the aspects of culture, communication, and capnography.

DOI: <https://doi.org/10.1186/s12887-017-0806-z>

Posted at the Zurich Open Repository and Archive, University of Zurich

ZORA URL: <https://doi.org/10.5167/uzh-137730>

Journal Article

Published Version



The following work is licensed under a Creative Commons: Attribution 4.0 International (CC BY 4.0) License.

Originally published at:

Grass, Beate; Simma, Leopold; Reinehr, Michael; Zimmermann, Urs; Gysin, Claudine; Henze, Georg; Cannizzaro, Vincenzo (2017). Two case reports of unexpected tracheal agenesis in the neonate: 3 C's beyond algorithms for difficult airway management. BMC Pediatrics, 17(1):49.

DOI: <https://doi.org/10.1186/s12887-017-0806-z>

CASE REPORT

Open Access



Two case reports of unexpected tracheal agenesis in the neonate: 3 C's beyond algorithms for difficult airway management

Beate Grass^{1,6*}, Leopold Simma^{1,6}, Michael Reinehr², Urs Zimmermann³, Claudine Gysin^{4,6}, Georg Henze^{5,6} and Vincenzo Cannizzaro^{1,6}

Abstract

Background: Handling neonates with postnatal respiratory failure due to congenital airway malformations implies knowledge about emergency management of unexpected difficult airway. In these stressful situations both technical and communication skills of the caretakers are essential.

Case presentation: Two cases with prenatally unknown tracheal agenesis are reported.

Conclusion: In the presented cases, airway malformation and subsequent difficulties upon endotracheal intubation were not adequately communicated between caretakers. We discuss the aspects of culture, communication, and capnography.

Keywords: Case report, Tracheal agenesis, Unexpected difficult airway, Communication, Culture, Capnography

Background

Tracheal agenesis is one of the rarest congenital airway malformations. It was first described by Payne ([1] Payne) in 1900 and later classified in three types by Floyd ([2] Floyd). An incidence of 1:50 000 to 1:100 000 births with male preponderance is reported in the literature ([3] Klotz, [4] van Veenendal). In most cases other malformations are associated ([4] van Veenendal, Evans [5]). Affected neonates present with severe refractory respiratory distress after delivery. Even in neonates with prenatal diagnosis of tracheal agenesis, postnatal airway management is challenging. Despite intensive treatment overall prognosis of this malformation is poor and surgical curative attempts are still experimental ([4] van Veenendal, [6] Hartnick). We report two cases with antenatally unknown tracheal agenesis. Importantly, both neonates were supposedly endotracheally intubated prior to take-over. Correct endotracheal intubation was also supported by positive capnography. Personal and professional skills

training might be a way to counteract the triad of negative safety culture, bad communication, and false positive capnography results.

Case presentation 1

The 24-year-old gravida 1 para 1 mother had her first pregnancy check at 25 weeks of gestational age (GA) and polyhydramnios was detected. At 30 weeks and five days GA a prolapse of the amniotic sac occurred and antenatal steroids were administered to induce lung maturation. During the fetal assessment a major cardiac malformation was diagnosed. At 31 weeks GA a male infant was delivered by caesarean section due to active labour and breech presentation. The infant was severely depressed at birth, with a 1-min Apgar score of 3. He required bag-mask ventilation and was intubated orally with significant difficulty due to impaired vision at 4 min with a 2.5 mm endotracheal tube (ETT). At 5 and 10 min the Apgar was scored 4 and 5, respectively. Following administration of surfactant the oxygenation improved significantly, the neonate was cardiopulmonary stable on low respirator settings and the outborn patient was transferred to our neonatal intensive care unit. The birth weight was 1230 g (10th–25th percentile). Physical

* Correspondence: beate.grass@kispi.uzh.ch

¹Department of Intensive Care Medicine and Neonatology, University Children's Hospital Zurich, Steinwiesstrasse 75, 8032 Zurich, Switzerland

⁶Children's Research Center, University Children's Hospital Zurich, Steinwiesstrasse 75, 8032 Zurich, Switzerland

Full list of author information is available at the end of the article



examination was remarkable for anal atresia, single transverse palmar crease on the right hand and bilateral clinodactyly. The diagnostic work-up included echocardiography, X-ray films, and an abdominal ultrasound showing a balanced double outlet right ventricle, a double-bubble sign and dysplastic S2/S3 vertebrae, and an absent right kidney, respectively.

On the second day of life, the oral ETT was replaced by a nasal ETT due to a significant leak and worsening gas exchange. This elective nasal intubation turned out to be challenging since the vocal cords could not be clearly visualized. However, end-tidal CO₂ was positive, chest excursions and breath sounds were present, and oxygen saturation was normal. The difficulty upon intubation was not communicated in the team. Due to a persisting significant air leak of the 2.5 mm ETT on day of life 6 another exchange to a 3.0 mm ETT was planned. Upon inspection of the larynx vocal cords could be visualised, however the cords were fused and no tube could be passed while ventilation via bag-mask was possible. Hence, we called for an urgent endoscopy of the airway which showed a fistula in the distal oesophagus, opening with every inflation delivered. Computed tomography (CT) of the chest showed complete absence of the trachea and bronchi arising from the oesophagus, known as Floyd Type II tracheal agenesis (Fig. 1). Due to the multiple malformations (airway, cardiac, intestinal) and extremely unfavourable prognosis combined with prematurity, intensive therapy was withdrawn with parental consent. Unfortunately, consent to an autopsy could not be obtained.

Case presentation 2

An outborn male neonate was delivered vaginally at 39 weeks and 2 days GA to a 34-year old gravida 2 para 2 mother. A neonatologist attended birth due to intrauterine diagnosed polyhydramnios and dextrocardia with normal four-chamber-view in fetal echocardiography. The infant developed severe dyspnea immediately after birth requiring intubation. Correct position of the endotracheal tube was confirmed by positive capnography. Apgar scores were 1/3/5 at 1, 5, 10 min, respectively. The birth weight was 3500 g. Our neonatal transport team was informed due to persistent ventilation problems and varying oxygenation resulting in severe combined acidosis. Suspicion of cyanotic congenital heart defect was raised and prostaglandine infusion was started. Upon arrival, we encountered a severely depressed neonate with oxygen saturation of 30% on mechanical ventilation with high inspiratory pressures and fraction of inspired oxygen (FiO₂) of 1.0. To verify correct endotracheal intubation laryngoscopy was performed revealing oesophageal intubation, while the larynx appeared atretic. Indeed, endotracheal intubation could not be achieved. Eventually, hypoxemia led to bradycardia requiring two courses of CPR and high doses of catecholamine support. After placement of a laryngeal mask adequate oxygenation was achieved while ventilation only improved slightly and severe acidosis persisted. Anal atresia without fistula and cryptorchidism was diagnosed clinically. Upon arrival in our tertiary neonatal center, endoscopy revealed laryngeal atresia with an oesophageal fistula to the respiratory system. The CT scan (Fig. 2) confirmed laryngeal atresia and showed long-segment agenesis of the trachea with a

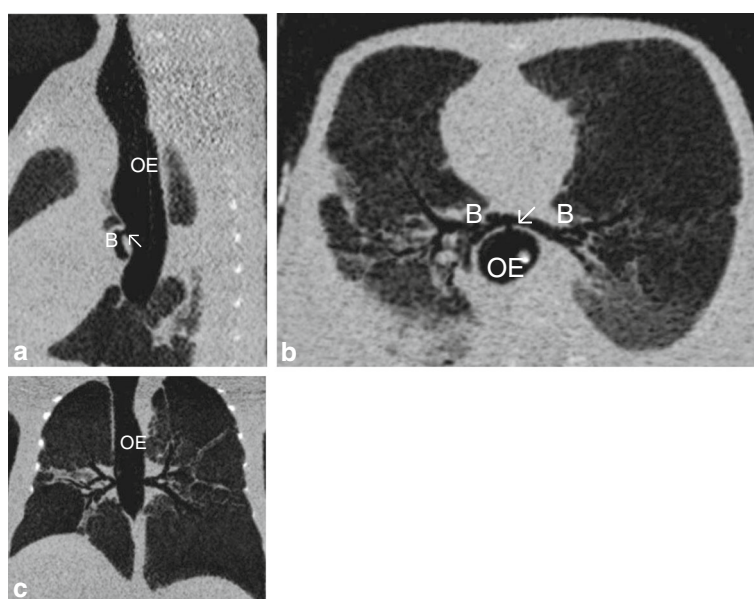

Fig. 1 Chest CT scans (sagittal (a), horizontal (b) and axial (c)) show the absence of the trachea and bronchi (B) arising from the oesophagus (OE) via a fistula (arrow ↖)

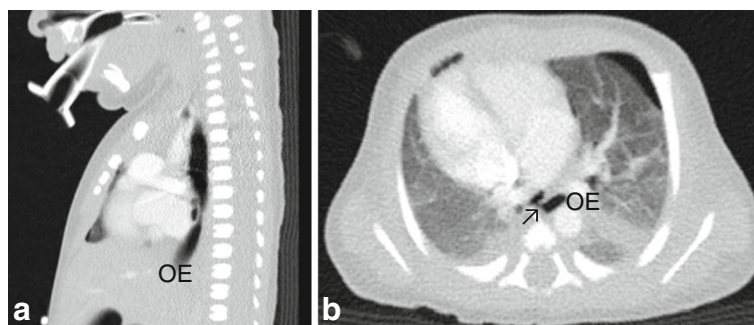

Fig. 2 **a** Sagittal chest CT scan showing long-segment agenesis of the trachea, only oesophagus (OE) visible. **b** Horizontal chest CT scan displaying the fistula (arrow ↗) from the oesophagus (OE) to a ventral distal tracheal pouch (blind proximal ending) at the level of thoracic vertebrae 4–5

fistula from the oesophagus to a distal tracheal pouch (blind proximal ending) at the level of thoracic vertebrae 4–5 and tracheal bifurcation at thoracic vertebra 6, known as Type I tracheal agenesis according to the Floyd classification. Echocardiography confirmed dextrocardia with otherwise normal cardiac structures. Chest and abdominal X-ray showed fusion vertebrae, only 11 pairs of ribs, bony changes of the sacrum and pelvis. Cerebral ultrasound showed cerebral edema. The neonate met the criteria of hypoxic ischemic encephalopathy regarding the resuscitation details and the neurological assessment with a Thompson score of 10. Due to both the absence of a non-experimental therapeutic option to establish a functional airway and severe hypoxic ischemic encephalopathy we redirected care.

In this case, autopsy was performed and confirmed tracheal agenesis. Laryngeal atresia (Fig. 3) was found with total loss of cartilage and connective tissue for the whole segment between larynx and tracheal bifurcation. Both principal bronchi emerged from the distal trachea with a proximal closed pouch (Floyd Type I; Fig. 4). The tracheal pouch itself showed a fistula to the esophagus which was capable of delivering small amounts of oxygen to the lungs during ventilation through a laryngeal mask. Histologically, a blind ending of the larynx at the thyroid level was verified (Fig. 5). A cut section through the fistula

showed a proximally blind-ending laryngeal pouch with overlying respiratory mucosa passing over into a normally structured system of main bronchi (Fig. 6). We confirmed anal atresia and additionally found an incomplete segmentation of the right lung. Because of the severe hypoxia acute neuronal and myocardial necrosis as well as petechial bleeding in serous membranes showed at the autopsy. In the end, cardiorespiratory failure occurred due to acute severe hypoxic injury of heart and brain.

Discussion and conclusions

Our focus in these two reports is on the importance of “3 C’s” beyond algorithms for difficult airway management, namely, the aspects of culture, communication, and capnography. The presented cases emphasize the importance of classification and communication of a difficult airway in neonates with postnatal severe respiratory distress.

Laryngeal atresia and tracheal agenesis are rare congenital conditions that result from the failure of the larynx and trachea to re-canalize during embryogenesis ([6] Hartnick, [7] Ambrosio, [8] Ahmad). Some of the traits are stronger

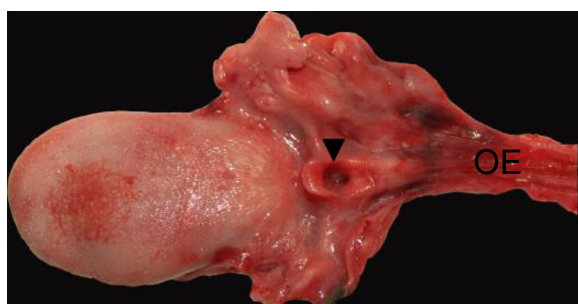

Fig. 3 Surface of the tongue with view directly into the open, blind ending larynx (▼). Tissue at the right side just contains parts of the oesophagus (OE), no trachea

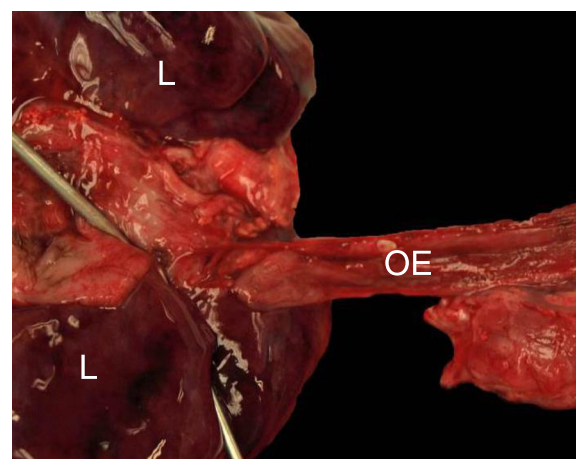

Fig. 4 Oesophagus (OE) coming from the right side to the lung's backside (L). The two metal testing probes are inserted into the two main bronchi (entering through the oesophageal fistula)

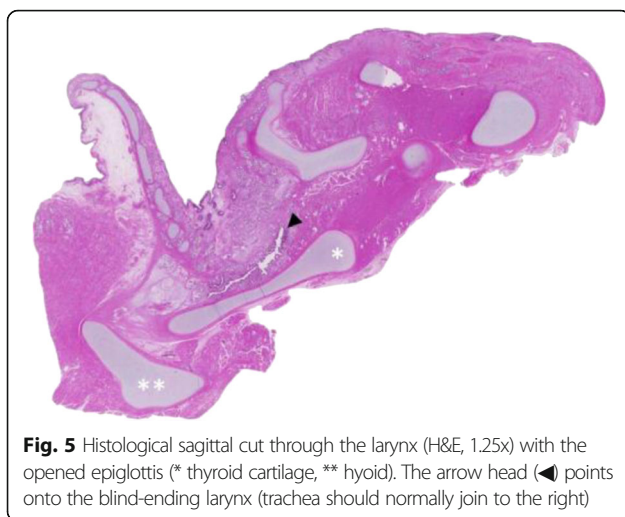

Fig. 5 Histological sagittal cut through the larynx (H&E, 1.25x) with the opened epiglottis (* thyroid cartilage, ** hyoid). The arrow head (◄) points onto the blind-ending larynx (trachea should normally join to the right)

male preponderance, significantly higher rates of premature birth ([4] van Venendaal), more complex heart defects, and intestinal and renal abnormalities. Malformations with tracheal agenesis have common genetic characteristics, but are different from tracheo-oesophageal fistula malformations found with VACTERL-association. Tracheal agenesis can be one malformation in a so-called TACRD (tracheal atresia, complex congenital cardiac abnormalities, radial ray defects, duodenal atresia) association ([5] Evans).

Prenatal diagnosis via ultrasound remains difficult in the presence of an oesophageal-bronchial fistula. In the absence of a fistula, Congenital High Airway Obstruction Syndrome (CHAOS) can be diagnosed in some cases ([9] Groot-van der Morren). Under optimal conditions prenatal ultrasound detects polyhydramnios ([4] van Veenendaal), fetal hydrops, hyperechogenic enlarged lungs, a flattened

or inverted diaphragm, and a fluid-filled dilated airway distal to the obstruction ([8] Ahmad, [9] Groot-van der Morren, [10] Sanford, [11] Oenderoglu). In context of unexplained polyhydramnios associated with congenital malformations suspicion of tracheal agenesis should be raised. In these cases, exploration of the airway by fetal MRI should be considered ([12] Bertholdt). To plan a safe delivery, the ex utero intrapartum treatment (EXIT-procedure) has been shown to be a useful management strategy for the anticipated difficult airway ([6] Hartnick, [10] Sanford, [13] Vaikunth). During the EXIT-procedure, either a (temporary) surgical airway is established or ECMO cannulation is performed to bridge to a later surgical repair.

Respiratory distress and strong respiratory effort in an aphonic cyanotic neonate is the most frequent presentation of tracheal agenesis ([14] Dijkman). In presence of an oesophageal-bronchial fistula the infant can be stabilized by bag mask-ventilation and oesophageal intubation or insertion of a laryngeal mask ([15] Vanzati). In some cases of tracheal agenesis, emergency tracheotomy has been performed, but the procedure is seldom and complex ([16] Krause, [17] De Luca). Overall, tracheal agenesis has a very poor prognosis, even though cases of surviving patients with experimental therapies have been reported in the literature ([18] Hiyama, [19] Soh, [20] Tazuke).

After making the diagnosis of tracheal agenesis, we discussed the cases with all the physicians who were involved in the management. The attending neonatologist who performed the intubation in the delivery room in the first case reported that visualisation of the larynx was difficult due to secretions. Following intubation, thorax excursions and improvement of gas exchange were observed. Moreover, subsequent administration of surfactant resulted in an additional stabilization of the neonate. Hence, the initial doubts regarding correct ETT tube positioning vanished. Nonetheless, “difficult tracheal intubation” was mentioned at hand-over. The next 24 h were characterized by the observation of both a significant airway leak despite adequate ETT size and tracheal suctioning never yielding normal tracheal aspirates but rather saliva-like mucous. Without mentioning particular findings, a paediatric intensivist electively replaced the oral ETT by a nasal ETT. Again, positive capnography was taken as correct tube positioning despite medical history and lacking vision of the typical landmarks during intubation. Both airway classification and difficult airway were not communicated in the team. In the second case, no irregularities with regard to intubation were described. Positive capnography and initial improvement of the neonate were also interpreted as correct endotracheal intubation. We assume that massive air leakage of the oesophageal tube led to worsening oxygenation and insufficient ventilation. Only after placing a laryngeal mask, sufficient air exchange via tracheo-oesophageal fistula was achieved.

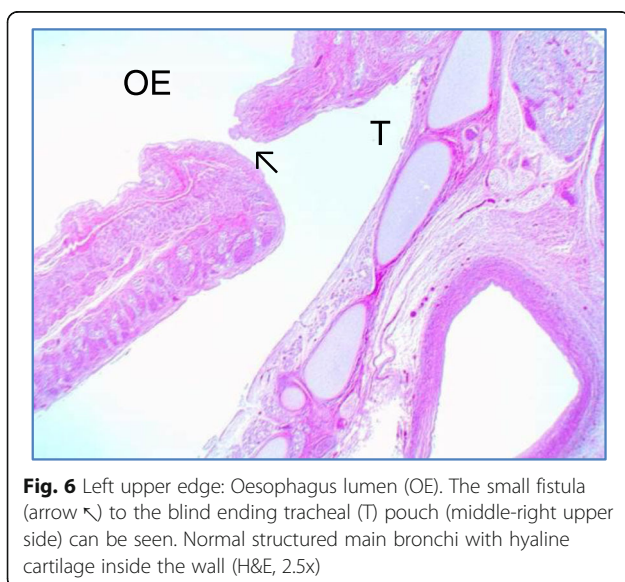

Fig. 6 Left upper edge: Oesophagus lumen (OE). The small fistula (arrow ◄) to the blind ending tracheal (T) pouch (middle-right upper side) can be seen. Normal structured main bronchi with hyaline cartilage inside the wall (H&E, 2.5x)

In the depicted cases, the visibility of the landmarks upon intubation was clearly impaired and tracheal intubation was not under vision. However, positive capnography reassured the clinicians of correct endotracheal intubation. Positive capnography (end tidal CO₂) measurement was achieved by inadvertent oesophageal intubation and ventilation via the oesophageal fistula to the bronchial system. Although end tidal CO₂ is intended to prevent mal-positioning of the endotracheal tube, our cases demonstrate that this is not always true for rare congenital anomalies. Positive capnography can thus be misused in two ways. First, in reassuring oneself despite pathologic view and landmarks and second, to justify correct intubation towards others.

Based on the two cases, we discussed how to proceed and manage future patients. In case of antenatal suspicion of airway malformation, intrauterine referral to a tertiary center would be strongly recommended. Diagnostic imaging via fetal MRI has the potential to demonstrate tracheal agenesis and allow for timely interdisciplinary discussion and counselling of the parents. In case of postnatal suspicion at the referral hospital, securing the difficult airway via laryngeal mask or oesophageal intubation (tracheoesophageal fistula) is mandatory and the priority. After that, expeditious transfer to a tertiary center for urgent diagnostic assessment such as medical imaging and endoscopy of the airway should be organised, followed again by an interdisciplinary case discussion.

In summary, use of airway classification should be encouraged in all specialities dealing with endotracheal intubation. It is routine for anaesthesiologists to formally assess the airway and to communicate airway classification at hand-overs. In contrast, this is not always the case among paediatric intensivists and neonatologists. One likely explanation for this is that broad experience leads to the confidence in naming abnormalities encountered during routine procedures. Describing irregularities upon intubation can thus be seen as an indication of a fund of experience. Ignoring facts inconsistent with a favoured hypothesis, overemphasising positive findings, and discounting negative findings is a known problem in the psychology of clinical problem solving ([21] Elstein). An environment in which team members can speak up using critical language to express concerns promotes good communication culture ([22] Leonard). These human factors in addition to correct use and interpretation of technical devices such as capnography help maximizing patient safety.

Abbreviations

CHAOS: Congenital High Airway Obstruction Syndrome; ECMO: Extracorporeal membrane oxygenation; ETT: Endotracheal tube; EXIT: Ex utero intrapartum treatment; GA: Gestational age; TACRD: Tracheal atresia, complex congenital cardiac abnormalities, radial ray defects, duodenal atresia

Acknowledgements

Not applicable.

Funding

No funding was obtained.

Availability of data and materials

The datasets used and/or analyzed during the current study are available from the corresponding author on reasonable request.

Authors' contributions

BG made the conception and design of the study, was responsible for acquisition of data, data analysis and interpretation, search and review of literature, and drafting of manuscript. LS participated in the acquisition of data, data analysis and interpretation, search and review of literature, drafting of manuscript, and critical review of manuscript. MR and UZ both helped with the acquisition of data, data analysis and interpretation, and critical review of manuscript. CG and GH both participated in data analysis and interpretation, search and review of literature, and critical review of manuscript. VC supervised conception and design of the study, data analysis and interpretation, search and review of literature, and critical review of manuscript. All authors have read and approved the final manuscript.

Competing interests

The authors declare that they have no competing interests.

Consent for publication

Written informed consent was obtained from parents for both patients for the publication of this case report, images and all information contained in it.

Ethics approval and consent to participate

Ethics approval: Not applicable. Consent to participate: Written consent for the standard medical care given to their child as described in this case study was obtained from the parents. We adhered to CARE guidelines/methodology.

Author details

¹Department of Intensive Care Medicine and Neonatology, University Children's Hospital Zurich, Steinwiesstrasse 75, 8032 Zurich, Switzerland. ²Department of Pathology, University Hospital Zurich, Raemistrasse 100, 8091 Zurich, Switzerland. ³Department of Neonatology, Hospital Buelach, Spitalstrasse 24, 8180 Buelach, Switzerland. ⁴Department of Otorhinolaryngology, University Children's Hospital Zurich, Steinwiesstrasse 75, 8032 Zurich, Switzerland. ⁵Department of Anesthesia, University Children's Hospital Zurich, Steinwiesstrasse 75, 8032 Zurich, Switzerland. ⁶Children's Research Center, University Children's Hospital Zurich, Steinwiesstrasse 75, 8032 Zurich, Switzerland.

Received: 22 October 2016 Accepted: 6 February 2017

Published online: 08 February 2017

References

- Payne WA. Congenital absence of the trachea. *Brooklyn Med J*. 1900;14:568.
- Floyd J, Campbell FJ, Dominy DE. Agenesis of the trachea. *Am Rev Respir Dis*. 1962;86:557–60.
- Klotz D, Froelich K, Zollner U, Rehn M, Wirbelauer J. Unexpected respiratory distress in the delivery room – a rare differential diagnosis for the obstetrician and neonatologist. *Z Geburtshilfe Neonatol*. 2013;217(4):144–6.
- vanVeenendaal MB, Liem KD, Marres HA. Congenital absence of the trachea. *Eur J Pediatr*. 2000;159(1–2):8–13.
- Evans JA, Greenberg CR, Erdile L. Tracheal agenesis revisited: analysis of associated anomalies. *Am J Med Genet*. 1999;82(5):415–22.
- Hartnick CJ, Cotton RT. Syndromic and other congenital anomalies of the head and neck. *Otolaryngol Clin North Am*. 2000;33(6):1293–308.
- Ambrosio A, Magit A. Respiratory distress of the newborn: congenital laryngeal atresia. *Int J Pediatr Otorhinolaryngol*. 2012;76(11):1685–7.
- Ahmad SM, Soliman AMS. Congenital anomalies of the larynx. *Otolaryngol Clin North Am*. 2007;40(1):177–91.
- de Groot-van der Mooren MD, Haak MC, Lakeman P, Cohen-Overbeek TE, van der Voorn JP, Bretschneider JH, van Elburg RM. Tracheal agenesis: approach towards this severe diagnosis. Case report and review of the literature. *Eur J Pediatr*. 2012;171(3):425–31.
- Sanford E, Saadai P, Lee H, Slavotinek A. Congenital high airway obstruction sequence (CHAOS): a new case and a review of phenotypic features. *Am J Med Genet A*. 2012;158A(12):3126–36.

11. Oenderoglu L, Saygan Karamuersel B, Bulun A, Kale G, Tunçbilek E. Prenatal diagnosis of laryngeal atresia. *PrenatDiagn.* 2003;23(4):277–80.
12. Bertholdt C, Perdiolle-Galet E, Bach-Segura P, Morel O. Tracheal Agenesis: A Challenging Prenatal Diagnosis – Contribution of Fetal MRI. *Case Rep Obstet Gynecol.* 2015;2015:456028.
13. Vaikunth SS, Morris LM, Polzin W, Gottliebson W, Lim FY, Kline-Faith B, Crombleholme TM. Congenital high airway obstruction syndrome due to complete tracheal agenesis: an accident of nature with clues for tracheal development and lessons in management. *Fetal Diagn Ther.* 2009;26(2):93–7.
14. Dijkman KP, Andriessen P, van Lijnschoten G, Halbertsma FJ. Failed resuscitation of a newborn due to congenital tracheal agenesis: a case report. *Cases J.* 2009;2:7212.
15. Vanzati M, Colnaghi M, Vendettuoli V, Weissmann G, Pierro M, Pugni L, Fumagalli M, Mosca F. An unsuspected congenital laryngeal atresia with an associated tracheo esophageal fistula. *Paediatric Anaesth.* 2011;21(6):704–6.
16. Krause U, Roedel RM, Paul T. Isolated congenital tracheal stenosis in a preterm newborn. *Eur J Pediatr.* 2011;170(9):1217–21.
17. De Luca D, De Carolis MP, Capelli A, Gallini F, Draisci G, Pinto R, Arena V. Tracheal agenesis without esophageal fistula: genetic, resuscitative, and pathological issues. *J Pediatr Surg.* 2008;43(1):e29–32.
18. Hiyama E, Yokoyama T, Ichikawa T, Matsuura Y. Surgical management of tracheal agenesis. *J Thorac Cardiovasc Surg.* 1994;108(5):830–3.
19. Soh H, Kawahara H, Imura K, Yagi M, Yoneda A, Kubota A, Okada A. Tracheal agenesis in a child who survived for 6 years. *J Pediatr Surg.* 1999;34(10):1541–3.
20. Tazuke Y, Okuyama H, Uehara S, Ueno T, Nara K, Yamanaka H, Kawahara H, Kubota A, Usui N, Soh H, Nomura M, Oue T, Sasaki T, Nose S, Saka R. Long-term outcomes of four patients with tracheal agenesis who underwent airway and esophageal reconstruction. *J Pediatr Surg.* 2015;50(12):2009–11.
21. Elstein AS, Schwartz A. Clinical problem solving and diagnostic decision making: selective review of the cognitive literature. *BMJ.* 2002;324(7339):729–32.
22. Leonard M, Graham S, Bonacum D. The human factor: the critical importance of effective teamwork and communication in providing safe care. *Qual Saf Health Care.* 2004;13 Suppl 1:i85–90.

Submit your next manuscript to BioMed Central and we will help you at every step:

- We accept pre-submission inquiries
- Our selector tool helps you to find the most relevant journal
- We provide round the clock customer support
- Convenient online submission
- Thorough peer review
- Inclusion in PubMed and all major indexing services
- Maximum visibility for your research

Submit your manuscript at
www.biomedcentral.com/submit

