



**University of
Zurich**^{UZH}

**Zurich Open Repository and
Archive**

University of Zurich
University Library
Strickhofstrasse 39
CH-8057 Zurich
www.zora.uzh.ch

Year: 2017

UFM1 founder mutation in the Roma population causes recessive variant of H-ABC

Hamilton, Eline M C ; Bertini, Enrico ; Kalaydjieva, Luba ; Morar, Bharti ; Dojčáková, Dana ; Liu, Judy ; Vanderver, Adeline ; Curiel, Julian ; Persoon, Claudia M ; Diodato, Daria ; Pinelli, Lorenzo ; van der Meij, Nathalie L ; Plecko, Barbara ; Blaser, Susan ; Wolf, Nicole I ; Waisfisz, Quinten ; Abbink, Truus E M ; van der Knaap, Marjo S ; Recessive H-ABC Research Group

Abstract: **Objective:** To identify the gene defect in patients with hypomyelination with atrophy of the basal ganglia and cerebellum (H-ABC) who are negative for TUBB4A mutations. **Methods:** We performed homozygosity mapping and whole exome sequencing (WES) to detect the disease-causing variant. We used a Taqman assay for population screening. We developed a luciferase reporter construct to investigate the effect of the promoter mutation on expression. **Results:** Sixteen patients from 14 families from different countries fulfilling the MRI criteria for H-ABC exhibited a similar, severe clinical phenotype, including lack of development and a severe epileptic encephalopathy. The majority of patients had a known Roma ethnic background. Single nucleotide polymorphism array analysis in 5 patients identified one large overlapping homozygous region on chromosome 13. WES in 2 patients revealed a homozygous deletion in the promoter region of UFM1. Sanger sequencing confirmed homozygosity for this variant in all 16 patients. All patients shared a common haplotype, indicative of a founder effect. Screening of 1,000 controls from different European Roma panels demonstrated an overall carrier rate of the mutation of 3%–25%. Transfection assays showed that the deletion significantly reduced expression in specific CNS cell lines. **Conclusions:** UFM1 encodes ubiquitin-fold modifier 1 (UFM1), a member of the ubiquitin-like family involved in posttranslational modification of proteins. Its exact biological role is unclear. This study associates a UFM1 gene defect with a disease and sheds new light on possible UFM1 functional networks.

DOI: <https://doi.org/10.1212/WNL.0000000000004578>

Posted at the Zurich Open Repository and Archive, University of Zurich

ZORA URL: <https://doi.org/10.5167/uzh-141746>

Journal Article

Published Version



The following work is licensed under a Creative Commons: Attribution-NonCommercial-NoDerivatives 4.0 International (CC BY-NC-ND 4.0) License.

Originally published at:

Hamilton, Eline M C; Bertini, Enrico; Kalaydjieva, Luba; Morar, Bharti; Dojčáková, Dana; Liu, Judy; Vanderver, Adeline; Curiel, Julian; Persoon, Claudia M; Diodato, Daria; Pinelli, Lorenzo; van der Meij,

Nathalie L; Plecko, Barbara; Blaser, Susan; Wolf, Nicole I; Waisfisz, Quinten; Abbink, Truus E M; van der Knaap, Marjo S; Recessive H-ABC Research Group (2017). UFM1 founder mutation in the Roma population causes recessive variant of H-ABC. *Neurology*, 89(17):1821-1828.
DOI: <https://doi.org/10.1212/WNL.0000000000004578>

UFM1 founder mutation in the Roma population causes recessive variant of H-ABC

OPEN

Eline M.C. Hamilton, MD
Enrico Bertini, MD
Luba Kalaydjieva, MD, PhD
Bharti Morar, PhD
Dana Dožčaková, PhD
Judy Liu, MD, PhD
Adeline Vanderver, MD
Julian Curiel
Claudia M. Persoon
Daria Diodato, MD, PhD
Lorenzo Pinelli, MD
Nathalie L. van der Meij
Barbara Plecko, MD
Susan Blaser, MD
Nicole I. Wolf, MD, PhD
Quinten Waisfisz, PhD
Truus E.M. Abbink, PhD
Marjo S. van der Knaap, MD, PhD
On behalf of the Recessive
H-ABC Research
Group

Correspondence to
Dr. van der Knaap:
ms.vanderknaap@vumc.nl

Supplemental data
at [Neurology.org](https://www.neurology.org)

ABSTRACT

Objective: To identify the gene defect in patients with hypomyelination with atrophy of the basal ganglia and cerebellum (H-ABC) who are negative for *TUBB4A* mutations.

Methods: We performed homozygosity mapping and whole exome sequencing (WES) to detect the disease-causing variant. We used a Taqman assay for population screening. We developed a luciferase reporter construct to investigate the effect of the promoter mutation on expression.

Results: Sixteen patients from 14 families from different countries fulfilling the MRI criteria for H-ABC exhibited a similar, severe clinical phenotype, including lack of development and a severe epileptic encephalopathy. The majority of patients had a known Roma ethnic background. Single nucleotide polymorphism array analysis in 5 patients identified one large overlapping homozygous region on chromosome 13. WES in 2 patients revealed a homozygous deletion in the promoter region of *UFM1*. Sanger sequencing confirmed homozygosity for this variant in all 16 patients. All patients shared a common haplotype, indicative of a founder effect. Screening of 1,000 controls from different European Roma panels demonstrated an overall carrier rate of the mutation of 3%–25%. Transfection assays showed that the deletion significantly reduced expression in specific CNS cell lines.

Conclusions: *UFM1* encodes ubiquitin-fold modifier 1 (UFM1), a member of the ubiquitin-like family involved in posttranslational modification of proteins. Its exact biological role is unclear. This study associates a *UFM1* gene defect with a disease and sheds new light on possible *UFM1* functional networks. *Neurology*® 2017;89:1821–1828

GLOSSARY

H-ABC = hypomyelination with atrophy of the basal ganglia and cerebellum; **LOD** = logarithm of the odds; **MLPA** = multiplex ligation-dependent probe amplification; **SNP** = single nucleotide polymorphism; **UBA5** = UFM1 activating enzyme 5; **UBL** = ubiquitin-like; **UFM1** = ubiquitin-fold modifier 1; **WES** = whole exome sequencing.

Hypomyelination with atrophy of the basal ganglia and cerebellum (H-ABC) (MIM 612438) is a rare leukodystrophy that was identified by MRI pattern analysis.¹ The 2 most important MRI features are hypomyelination and a very small or absent putamen. The disease is associated with dominant de novo mutations in the *TUBB4A* gene (MIM 602662), encoding tubulin β -4A.^{2,3} In the Amsterdam Database of Leukoencephalopathies, a small number of patients fulfilling the MRI criteria of H-ABC did not harbor a pathogenic *TUBB4A* mutation, suggesting that mutations in at least one other gene are involved in the disease. In this study, we aimed at identifying the causal genetic defect in this group of unsolved H-ABC cases.

From the Department of Child Neurology (E.M.C.H., N.I.W., T.E.M.A., M.S.v.d.K.), Amsterdam Neuroscience (E.M.C.H., N.I.W., T.E.M.A., M.S.v.d.K.), Department of Clinical Genetics (C.M.P., Q.W.), Department of Functional Genomics, Center for Neurogenetics and Cognitive Research (M.S.v.d.K.), VU University and VU University Medical Center, Amsterdam, the Netherlands; Unit of Neuromuscular and Neurodegenerative Disorders (E.B., D. Diodato), Laboratory of Molecular Medicine, “Bambino Gesù” Children’s Hospital, IRCCS, Rome, Italy; Harry Perkins Institute of Medical Research and Centre for Medical Research (L.K., B.M.), University of Western Australia, Perth; Department of Biology (D. Dožčaková), Faculty of Humanities and Natural Sciences, University of Presov, Slovakia; Center for Neuroscience Research (J.L., J.C.), Children’s Research Institute; Department of Neurology, Center for Genetic Medicine Research (A.V.), Children’s National Medical Center, Washington, DC; Department of Neuroradiology (L.P.), Section of Pediatric Neuroradiology, Spedali Civili, Brescia, Italy; MRC Holland (N.L.v.d.M.), Amsterdam, the Netherlands; Division of Neurology (B.P.), Children’s Hospital, University of Zurich, Switzerland; and Division of Pediatric Neuroradiology (S.B.), Hospital for Sick Children, Toronto, Canada.

Coinvestigators are listed at [Neurology.org](https://www.neurology.org).

Go to [Neurology.org](https://www.neurology.org) for full disclosures. Funding information and disclosures deemed relevant by the authors, if any, are provided at the end of the article. The Article Processing Charge was funded by VU University Medical Center.

This is an open access article distributed under the terms of the Creative Commons Attribution-NonCommercial-NoDerivatives License 4.0 (CC BY-NC-ND), which permits downloading and sharing the work provided it is properly cited. The work cannot be changed in any way or used commercially without permission from the journal.

METHODS **Standard protocol approvals, registrations, and patient consents.** We received approval from the ethical standards committee for gene identification research on patients with unclassified leukoencephalopathies at the VU University Medical Center Amsterdam. Written informed consent was obtained from the guardians of the patients participating in this study.

Patients. Sixteen patients from 14 families fulfilled the following MRI criteria for H-ABC: (1) hypomyelination, defined as a mildly elevated T2 signal intensity of most cerebral white matter in combination with mild T1 hypointensity, T1 isointensity, or mild T1 hyperintensity relative to the cortex⁴; and (2) very small or absent putamen without signal abnormality indicating lesion or scarring in the region where the putamen should be. We obtained DNA from all patients, parents, and unaffected siblings and obtained clinical data by a standardized form for physicians. We performed Kaplan-Meier analysis in SPSS version 22 (SPSS Inc., Chicago, IL) to estimate the median survival. For each patient, at least one MRI was available. Two investigators evaluated MRIs by visual assessment, as previously described.³

Analysis of the *TUBB4A* gene. Sanger sequencing of the *TUBB4A* gene was performed in 16 patients as previously described.³ In addition, we performed multiplex ligation-dependent probe amplification (MLPA) analysis of the *TUBB4A* gene in 9 patients according to manufacturer's instructions (MRC-Holland, Amsterdam, the Netherlands; complete description of the MLPA probe mix is available upon request).

Single nucleotide polymorphism (SNP) array analysis. We executed SNP array analysis (CytoScan HD array; Affymetrix, Santa Clara, CA) according to the manufacturer's protocol in 5 patients to identify runs of homozygosity larger than 1 Mb and overlapping regions (Nexus version 7 [BioDiscovery, Hawthorne, CA]). SNP array-based genotypes were created using Chromosome Analysis Suite 2.1.0.16 (Affymetrix).

Whole exome sequencing (WES). We performed WES on genomic DNA from 2 patients and analyzed data as previously described.⁵ Based on family data indicating consanguinity and shared Roma (Gypsy) ethnic background for several families, variant filtering was executed under the hypothesis of a homozygous recessive inheritance model. We focused on rare variants, exonic as well as intronic, located in the identified overlapping homozygous region, filtering for a minor allele frequency of less than 1% in public databases (dbSNP, 1000 Genomes Project, Exome Variant Server, and NHLBI Exome Sequencing Project) as well as an occurrence below 1% in the heterozygous state and absence in the homozygous state in our in-house WES control database.

Segregation of the *UFM1* variant and exclusion of other mutations in the region of interest. After identification of the Chr13 (GRCh38): g.38349765_38349767del *UFM1* variant by WES, hereafter called c.-273_-271delTCA (NM_001286704.1), we performed segregation analysis in all patients, parents, and healthy siblings by Sanger sequencing. In 3 patients, we investigated all exons and intron-exon boundaries of the protein-encoding genes present in the overlapping homozygous region that was identified by SNP array analysis by Sanger sequencing. Primers were designed using Primer 3, V.0.4.0 (tables e-1 and e-2 at Neurology.org).⁶

Microsatellite marker haplotype analysis. To analyze a possible founder effect in all patients and see if the shared haplotype identified by SNP array analysis could be further narrowed down,

we genotyped microsatellite and SNP markers spanning 2.4 Mb around *UFM1* (table e-3) in 16 patients, 24 parents, and 6 siblings. For the microsatellite marker analysis, we analyzed PCR products with an Applied Biosystems (Mulgrave, Australia) Genetic Analyzer 3730 with GS-500 Liz as a size standard. For the SNP marker analysis, we performed Sanger sequencing. We used control DNA from CEPH individual 1347-02 as a reference and analyzed the data with GeneMapper v3.7 software.

Carrier frequency rate analysis. We tested a panel of 670 Roma controls from a range of subisolates collected for population genetic and genetic epidemiology studies⁷ for the c.-273_-271delTCA *UFM1* mutation using custom-designed TaqMan SNP Genotyping Assays (Applied Biosystems; primers in table e-4). Because one individual originating from a community in Eastern Slovakia was homozygous for the variant, we subsequently screened an additional panel of 273 samples from Roma adults from Eastern Slovakia⁸ and a panel of 57 samples from inhabitants of the community in question.

Logarithm of the odds (LOD) score. Upon identification of the candidate variant, we calculated a LOD score on the basis of the following assumptions: autosomal recessive pattern of inheritance, complete penetrance, and equal distribution between male and female participants. We applied 2 calculations, one based on all 12 families in which DNA of both parents was available, and one excluding the families that were used for the original candidate region and candidate variant selection to avoid possible ascertainment bias. Unaffected siblings were also included.

Construction of *UFM1* promoter reporters and transfections. We cloned the wild-type and mutant *UFM1* promoter (c.-1889 to c.-1 of NM_001286704.1) into the pNL1.1 reporter (Promega, Madison, WI) using the infusion protocol (Clontech, Mountain View, CA; oligonucleotide primers in table e-5). The pNL1.1 plasmid encodes nanoluciferase, a sensitive reporter protein for chemiluminescence-based assays (Promega). We transfected the *UFM1* promoter reporters into HeLa (cervix carcinoma), SY-5Y (neuroblastoma), H02-F2 (oligodendrocytoma), and U373 (astroglioma) cell lines. The pNL1.1 empty vector was included as negative control. To normalize for transfection differences, we cotransfected the pGL3 plasmid (Promega) that expresses firefly luciferase driven by the SV40 promoter (Promega). All cells were grown in DMEM/F-12 with 10% fetal bovine serum at 37°C under 5% CO₂. We performed the transfections in white, half area 96-well plates with clear bottom. One day before transfection, we seeded 3,000 cells per well. We transfected 5 ng pNL1.1-based vector and 75 ng pGL3 vector using Eugene 6 (1:3 ratio of Eugene 6:DNA; Promega). We measured firefly luciferase and nanoluciferase activity with a microplate reader (Victor2; Perkin-Elmer Life Sciences, Waltham, MA) 40 hours post-transfection according to the manufacturer's protocol. Nanoluciferase activity was normalized to firefly luciferase activity. Results were expressed as mean of 2 independent experiments performed in duplicate. Factor correction was applied to eliminate between-session variation.⁹ Differences were analyzed by Student *t* test.

RESULTS Sixteen patients from 14 families were included in the study; 3 patients had similarly affected deceased siblings, for whom we did not have DNA. Parental consanguinity was reported in 7 families and 2 families were related. All but 2 families were known to originate from the Roma population, which led us to suspect a common founder effect. In our search

strategies, we therefore chose to focus on a rare variant with homozygous autosomal recessive inheritance.

The clinical phenotype consists of a severe encephalopathy with early death. Detailed clinical characteristics of all patients are described in table e-6. In table 1, we compared the present cohort with our published cohort

of 41 patients with H-ABC with *TUBB4A* mutations, separately considering patients with the common *TUBB4A* mutation and patients with a different mutation, who exhibited a more severe phenotype.³ All current patients demonstrated severe developmental delay, typically without intentional movements and language development. Almost all patients exhibited spasticity

Table 1 Clinical data on *TUBB4A*- and *UFM1*-mutated patients with hypomyelination with atrophy of the basal ganglia and cerebellum

General characteristics	<i>TUBB4A</i> common mutation (c.745G>A) ^a	Other <i>TUBB4A</i> mutations ^a	<i>UFM1</i> founder mutation
No. of patients	25	16	16
Sex, male/female	12/13	7/8	8/8
Median age (range) ^b	14 y (2–29 y)	10 y (3–25 y)	18 mo (3 mo–7 y)
Patients with affected siblings	1	0	7 (5 families)
Median age at first signs (range)	1.5 y (3 mo–3.0 y)	3 mo (birth–6 mo)	2 mo (birth–3 mo)
Neurologic development, %			
Maximum motor milestone			
Walking without support	76	0	0
Sitting to walking with support	24	50	0
Touching/grasping/holding	0	25	6
No intentional movements	0	25	94
Maximum language			
Single words up to normal language	100	6	0
None	0	94	100
Maximum level of comprehension			
Normal or decreased intelligence	100	44	0
Social awareness only	0	56	100
Neurologic symptomatology, %			
Spasticity	96	94	81
Ataxia	88	31 (remainder NE)	NE
Extrapyramidal movements	96	100	75
Seizures	12	53	75 (100 ≥18 mo)
Current speech			
Normal or dysarthric speech	48	0	0
No speech	52	100	100
Current level of comprehension			
Decreased intelligence	100	19	0
Social awareness only	0	81	100
Other characteristics, %			
Tube feeding (range age at start)	46 (11–26 y)	75 (1–9 y)	81 (6 mo–4 y)
Tracheostomy (range age at start)	0	6 (15 y)	38 (10–17 mo)
Height <2 SD	40	87	73
Weight <2 SD	48	88	62
Microcephaly	9	69	100
Deceased patients (age range)	4 (12 y)	13 (20–25 y)	56 (7 mo–7 y)

Abbreviation: NE = not evaluable because of lack of intentional movements.

^aData from Hamilton et al.³

^bAge at time of obtaining clinical characteristics.

and extrapyramidal movement abnormalities, mostly dystonia. Seizures were frequent and present in all patients 18 months and older. The epilepsy was often severe and drug-resistant, including West syndrome. Stunted growth was frequent and all patients had microcephaly. Six patients underwent tracheostomy between 6 and 17 months, 4 of whom were on intermittent or permanent ventilation. Median survival was 2 years. Nine patients died at ages between 7 months and 7 years, most often due to respiratory insufficiency. Compared to the cohort of *TUBB4A*-mutated patients,

the present patients were all at the most severe end of the H-ABC spectrum.

MRI shows severe hypomyelination, putamen atrophy, and distinctive caudate nucleus abnormalities. Detailed MRI findings are outlined in table e-7, and a summary is presented in table 2, comparing the MRI characteristics of this cohort of patients to the early MRI characteristics in *TUBB4A*-mutated patients with H-ABC.³

The first MRIs invariably revealed severe lack of myelin (figure 1) suggesting hypomyelination, although a single MRI does not allow an MRI-based diagnosis of hypomyelination in infants. None of the patients showed a normal putamen and in all patients the caudate nucleus was small. In all, the lateral part of the head of the caudate nucleus showed an area of abnormally high signal on T2-weighted images, resulting in a signal intensity similar to the hypomyelinated white matter. By contrast, in patients with *TUBB4A* mutations, the caudate nucleus signal was normal (74%) or hyperintense throughout (26%).³ Atrophy of the caudate nucleus led to widening of the anterior horns of the lateral ventricles. In addition, in 50% of patients there was a moderate dilation of lateral and third ventricles. On the first MRI, 56% of patients had mild cerebellar atrophy, restricted to the vermis.

The follow-up MRIs showed slight progress of myelination after 3–13 months in 3 out of 5 patients with a follow-up scan, but myelination remained severely deficient, confirming hypomyelination. In 2 patients, progression of the cerebral atrophy was observed. In 4 patients who initially lacked cerebellar atrophy, follow-up MRIs revealed cerebellar atrophy after 3–15 months.

Genetic analysis identifies *UFM1* as the only candidate gene. Sanger sequencing was negative for *TUBB4A* mutations in 16 patients, and MLPA analysis revealed neither *TUBB4A* deletions nor duplications in the 9 patients who were investigated.

An SNP array identified a 0.8-Mb overlapping homozygous region on chromosome 13q13 (genomic coordinates 37,940,556–38,786,096 GRCh38) shared by all 5 patients in whom the SNP array was performed (figure 2A). This region encompasses long intergenic noncoding RNAs, the *UFM1* gene and the first 6 exons of the *FREM2* gene (NM_207361.5). *UFM1* encodes ubiquitin fold modifier 1. *FREM2* encodes FRAS1-related extracellular matrix protein 2 and is associated with Fraser syndrome, a developmental and malformative disorder involving multiple organs.

WES analysis of 2 patients revealed a single homozygous 3 bp deletion in the promoter of *UFM1* (MIM 610553) as candidate causal mutation: c.-273_-271delTCA (NM_001286704.1, dbSNP rs747359907). No other rare variants were detected in the candidate region. The variant has been reported to dbSNP in heterozygous state by 2

Table 2 Early MRI findings in *TUBB4A*- and *UFM1*-mutated patients

	<i>TUBB4A</i> -mutated patients MRI <2 y after onset ^a	<i>UFM1</i> -mutated patients
No. of patients	23	16
Age of patients ^b	6 mo–5 y	3 mo–2 y
Myelination, % ^c		
Moderate lack of myelin ^d	52	0
Severe lack of myelin ^e	35	87
Almost complete lack of myelin ^f	13	13
Basal ganglia, %		
Putamen		
Normal	30.5	0
Atrophic	39	13
Not visible	30.5	87
Caudate nucleus		
Normal	70	0
Atrophic	26	100
Not visible	4	0
Abnormal signal of lateral aspect head	0	100
Atrophy, %		
Cerebral atrophy		
Absent	78	37
Present	22	63
Atrophy corpus callosum		
Absent	83	69
Present	17	31
Cerebellar atrophy		
Absent	9	19
Present	91	81

^aData from Hamilton et al.³

^bAge at MRI (for the *UFM1*-mutated patients, in the case of multiple MRIs, the latest MRI is ranked).

^cIn patients <12 months, myelination is scored relative to calendar age.

^dDefined as hyperintense signal of the cerebral hemispheric white matter on T1-weighted images and hyperintense signal on T2-weighted images relative to cortex.

^eDefined as isointense signal of the cerebral hemispheric white matter on T1-weighted images and hyperintense signal on T2-weighted images relative to cortex.

^fDefined as hypointense signal of the cerebral hemispheric white matter on T1-weighted images and hyperintense signal on T2-weighted images relative to cortex.

Figure 1 MRI findings in *TUBB4A* (left) and *UFM1* (right) mutated patient with hypomyelination with atrophy of the basal ganglia and cerebellum



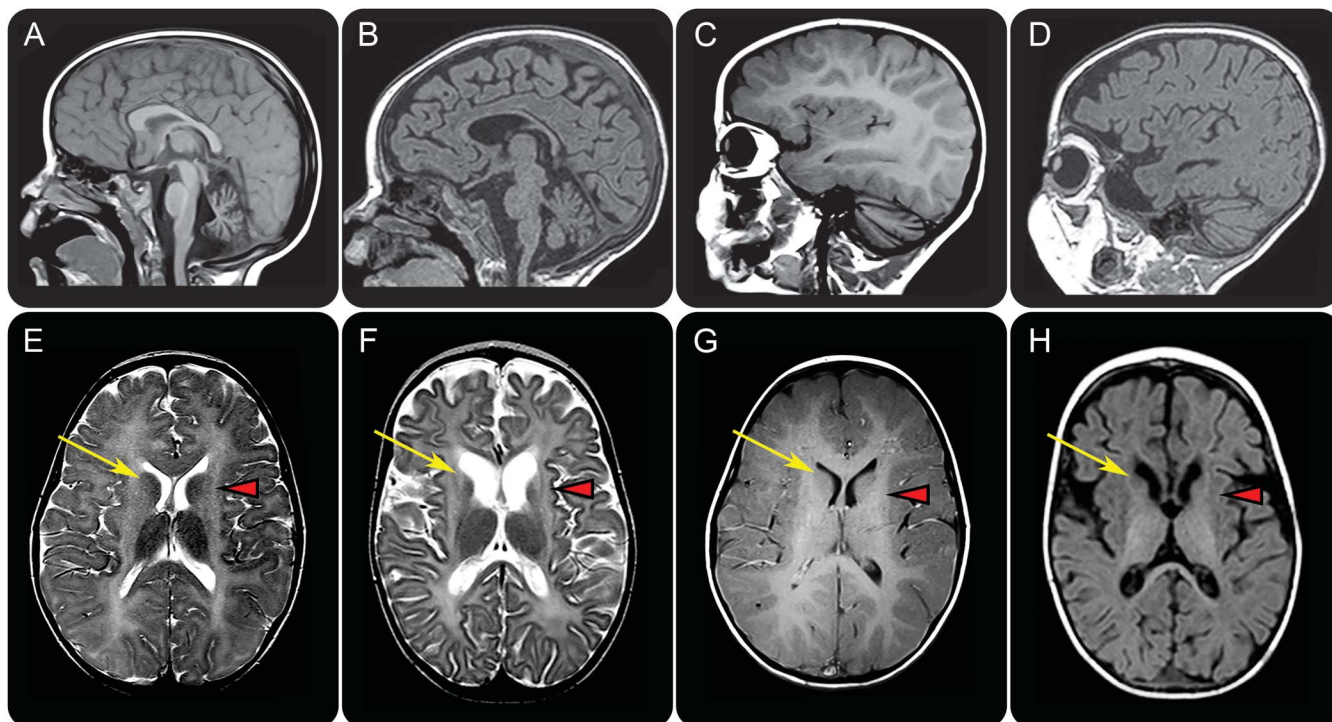

Sagittal T1-weighted (A–D) and axial T2-weighted (E, F) and T1-weighted (G, H) images in a patient with the common dominant c.745 G>A *TUBB4A* mutation at age 3 years (A, C, E, G) and a patient with the homozygous recessive *UFM1* mutation at age 13 months (B, D, F, H). The patient with the common *TUBB4A* mutation shows a mildly hyperintense white matter signal on T1-weighted (C, G) and T2-weighted (E) images, indicating a moderate lack of myelin. In the *UFM1*-mutated patient, the white matter T1 signal is hypointense, indicating a profound lack of myelin (D, H). This patient also shows mild cerebellar atrophy (F, H). Both patients have a mild cerebellar atrophy (A–D), most notable at the vermis (A, B). In both patients, there is no putamen visible and there is no visible lesion in this region (arrowheads in E–H). In the *TUBB4A*-mutated patient, the caudate nucleus has a normal signal (arrow in E). In the *UFM1*-mutated patient, the caudate nucleus is atrophic and the lateral part of the head has an abnormal hyperintense T2 signal (arrow in F) and hypointense T1 signal (arrow in H).

independent submitters with unknown allele frequency. *UFM1* mutations have not been associated with a disease phenotype. The deleted nucleotides are moderately to highly conserved based on PhyloP conservation scores ranging from 0.32 to 2.09 and Phast conservation scores from 0.89 to 0.98.

Sanger sequencing confirmed that segregation of the *UFM1* deletion was in perfect agreement with inheritance of the disease in all families.

Sanger sequencing of all exons and intron–exon boundaries in the shared haplotype in 3 patients revealed no other possible pathogenic variants.

Figure 2 Founder mutation haplotype analysis



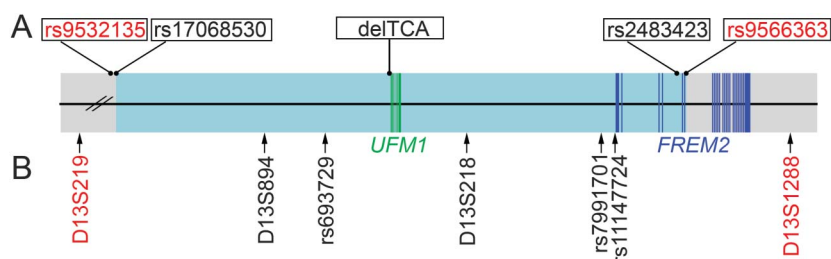

Schematic representation of the candidate region on chromosome 13q13 containing *UFM1* and part of *FREM2*. The area of overlapping haplotype is highlighted in light blue: section A depicts the results of the single nucleotide polymorphism (SNP) array in 5 patients: 238 overlapping homozygous SNPs starting with rs17068530 and ending with rs248423 (shown in black), flanked by rs9532135 and rs9566363 (shown in red). Section B depicts the microsatellite and SNP markers analyzed in the candidate region, which confirmed the presence of a common haplotype in all patients (markers depicted in black), flanked by microsatellite markers D13S219 and D13S1288 (shown in red).

LOD score calculation confirms linkage and haplotype analysis reveals a founder effect. LOD score calculations for the *UFM1* variant showed a maximum LOD score of 9.18 when all 12 families were included in the calculation, and a maximum LOD score of 5.32 when the families used for identification of the *UFM1* variant were excluded.

Haplotype analysis showed that all patients were homozygous for an identical haplotype containing the *UFM1* mutation, indicative of a founder effect (table e-3). The smallest putative shared region was flanked by microsatellite markers D13S219 and D13S1288 (figure 2B).

Population screening reveals high carrier rates in Roma subisolates. An important step for validation was to prove absence of homozygosity for the *UFM1* deletion among healthy Roma individuals. Screening of 670 Roma controls revealed 30 carriers with an overall carrier rate of 4.5% among different Roma communities across Europe and one individual who was homozygous for the deletion. Retrospective review of this case revealed that this sample was derived from a boy with severe encephalopathy with spasticity, who had died at age 2.5 years and had erroneously been included among the controls. He had a similarly affected sibling, who had also died. No imaging had been performed, but the severe phenotype was similar to that of the patients in this study. The child lived in an endogamous community in Eastern Slovakia with a high rate of consanguinity. An additional panel of Eastern Slovak Roma samples revealed a carrier frequency of 3.3% (9 out of 273). Subsequent investigation of the carrier rate in the specific community where the homozygous individual came from revealed a carrier rate of approximately 25% (14 out of 57 individuals).

The promoter mutation reduces reporter gene expression in specific CNS cell lines. To study the effect of the deletion on promoter activity in different cell types, the candidate promoter sequence with or without the deletion was cloned into luciferase vectors and transfected into different cell lines to test its activity. The deletion significantly reduced promoter activity in SY-5Y and U373 but not in HeLa and HOG-F2 cell lines (figure 3).

DISCUSSION This study, focused on identifying the mutated gene in patients with H-ABC without *TUBB4A* mutations, revealed a homozygous 3-bp deletion in the *UFM1* promoter area, which perfectly segregates with the disease. Most patients were known to have a Roma background, and haplotype analysis indicated that the shared *UFM1* deletion originates from a common ancestor. Within the candidate region, the *UFM1* promoter deletion was the only candidate. The Taqman screening assay confirmed a high carrier frequency and absence of homozygosity for the mutation among healthy Roma controls. Worldwide, our centers in Amsterdam and Washington know by far the highest number of patients with H-ABC and up until now we have not identified other *UFM1* mutations in unrelated families. The genetically isolated Roma population harbors several unique autosomal recessive disorders caused by “private” founder mutations in genes, in which no other mutations have been found until now.^{10,11} In a luciferase assay, we showed that the *UFM1* promoter deletion results in a significantly reduced transcription activity only in selected neural but not in other cell lines. This finding supports the pathogenicity of the mutation and suggests a cell-specific effect.

Figure 3 c.-271_-271delTCA reduces *UFM1* promoter activity in SY-5Y neuroblastoma and U373 astrogloma cell lines



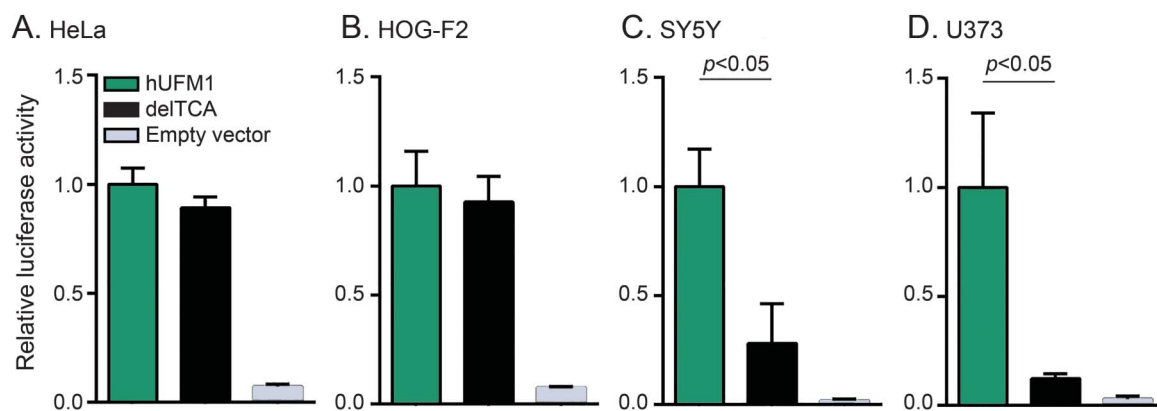

(A-D) c.-273_-271delTCA in human *UFM1* (hUFM1) promoter significantly reduces reporter gene expression in SY5Y ($p = 0.001$) and U373 ($p = 0.014$) but not in HeLa (cervix carcinoma) or HOG-F2 (oligodendrocytoma) cell lines. Promoter activity was measured with dual luciferase reporter assays. The nano-luciferase/firefly luciferase ratio measured in cells transfected with wildtype hUFM1 was arbitrarily set at 1 on the y-axis. delTCA indicates cells transfected with human *UFM1* promoter harboring c.-273_-271delTCA. Data represent mean \pm SD values obtained from 2 independent experiments testing the luciferase activity in duplo and were analyzed by 2-tailed t test.

UFM1 encodes ubiquitin-fold modifier 1 (UFM1), a ubiquitin-like (UBL) protein, which is ubiquitously expressed, including in brain.¹² UFM1 is hypothesized to post-translationally modify (“ufmylate”) proteins in a manner analogous to ubiquitination.^{12,13} Ubiquitin and UBL pathways are involved in control of numerous functions, including signal transduction, transcriptional regulation, and stress response.¹⁴ Several studies indicate an association between the UFM1 pathway and both neurodevelopment and neurodegeneration.^{15,16} Its exact biological role and working mechanism are poorly understood. Most evidence points to a role of UFM1 in endoplasmic reticulum homeostasis and protection against apoptosis.^{17–19}

Genetic defects in the ubiquitin-proteasome system have been associated with several neurologic disorders, particularly cerebellar ataxias.^{20,21} Recently, various recessive mutations in *UBA5*, encoding UFM1 activating enzyme 5 (UBA5), were associated with a progressive, childhood-onset cerebellar ataxia.^{19,22,23} The most severe variants presented with infantile onset encephalopathy with hypotonia, spasticity, movement abnormalities, refractory epilepsy, microcephaly, failure to thrive, and cerebellar atrophy,^{19,22} similar to the encephalopathy in our patients. Strikingly, biochemical and experimental findings indicated that the described *UBA5* mutations result in UFM1 system impairment.^{19,22,23} *Drosophila* models with knockdown of *UBA5* and *UFM1* homologues exhibited a neurologic phenotype with reduced motor activity and shortened lifespan, with *UFM1* knockdown resulting in the most severe phenotype.²³ CNS-specific knockout of *Ufm1* in mice caused neonatal death with microcephaly and apoptosis of neurons in specific brain regions.²²

Altogether, existing data suggest that the UFM1 system is crucial for neuronal development, function, and protection against apoptosis.^{14–19,22,23} This concept is substantiated by the current study, showing association of *UFM1* mutations with an infantile-onset, severe epileptic encephalopathy and failure of development. Intriguingly, while the *Ufm1* knockout mouse showed apoptosis in restricted brain areas, MRI also suggests apoptosis of selected neuronal cell populations in both *TUBB4A*- and *UFM1*-related H-ABC, substantiated by histopathology in the first.^{1,24} Muona et al.²² suggest that ufmylation may be spatiotemporally regulated and cell type-specific. Specificity is reinforced by the results of our transfection studies showing that only selective neural cell lines are vulnerable for the promoter mutation.

The relationship between H-ABC caused by monoallelic *TUBB4A* mutations and H-ABC caused by biallelic *UFM1* mutations is unclear. *TUBB4A* mutations are associated with a disease spectrum ranging from early infantile, severe encephalopathy to adult-onset

dystonia type 4, with a strong genotype–phenotype correlation.³ All patients with the c.-273_-271delTCA *UFM1* promoter mutation have an early infantile, severe encephalopathy with early death. Although the *UFM1*-mutated patients fulfill the MRI criteria of H-ABC, they consistently have an additional feature: signal abnormality of the lateral part of the head of the caudate nucleus suggestive of local apoptosis. This feature has not been observed in *TUBB4A*-related H-ABC and may be pathognomonic for *UFM1*-related H-ABC. Whether *UFM1*-related disease and *TUBB4A*-related disease are basically variants of one disease or unrelated phenocopies is still to be clarified. The striking similarity between the 2 suggests that the encoded proteins may be at least partially involved in the same processes. A possible link could be that ufmylation is involved in the regulation of microtubule dynamics, which has been shown for other UBLs.²⁵ Recently, recessive *ZNF335* mutations were described in a single family, in which patients displayed features compatible with early-onset severe H-ABC.²⁶ Further confirmation and characterization are necessary, but if the finding is confirmed in other families, studies focused on possible crossroads of tubulin β -4A, ubiquitin-fold modifier 1, and zinc finger protein 335 are warranted. Considering that a few patients with H-ABC are presently still genetically unclassified despite targeted Sanger sequencing and whole exome and genome sequencing, some more genes and proteins may be added.

The current study sheds new light on possible UFM1 functional networks and directly benefits patients and families. The identification of the disease-causing variant enables better clinical and genetic counseling, the possibility of prenatal testing, and the option of carrier testing in populations with a high carrier frequency.

AUTHOR CONTRIBUTIONS

Eline M.C. Hamilton collected and analyzed patient and imaging data, analyzed the genetic data, and wrote the manuscript. Enrico Bertini collected and analyzed patient and imaging data and identified the disease in Italy. Luba Kalaydjieva performed carrier frequency analysis. Bharti Morar performed carrier frequency analysis. Dana Dojčáková performed carrier frequency analysis. Judy Liu performed laboratory experiments to substantiate the pathogenicity of the mutation. Adeline Vanderver performed laboratory experiments to substantiate the pathogenicity of the mutation. Julian Curiel performed laboratory experiments to substantiate the pathogenicity of the mutation. Claudia M. Persoon performed laboratory experiments to substantiate the pathogenicity of the mutation. Daria Diodato collected and analyzed patient and imaging data and contributed to the genetic studies. Lorenzo Pinelli collected and analyzed patient and imaging data and contributed to the genetic studies. Nathalie L. van der Meij performed genetic analyses. Barbara Plecko collected and analyzed patient and imaging data and contributed to the genetic studies. Susan Blaser collected and analyzed patient and imaging data and contributed to the genetic studies. Nicole I. Wolf contributed to disease concept formation and collected and analyzed patient and imaging data. Quinten Waisfisz performed genetic analyses and analyzed the genetic data. Truus E.M. Abbink performed genetic analyses, performed laboratory experiments to substantiate the pathogenicity of the mutation, and

wrote the manuscript. Marjo S. van der Knaap conceptualized and coordinated the project, collected and analyzed patient and imaging data, and wrote the manuscript.

ACKNOWLEDGMENT

The authors thank the patients and families for their cooperation and contributions; Carola G. van Berkel, Emiel Polder, and Nienke L. Postma, technicians, Department of Child Neurology, Marjan M. Weiss, molecular geneticist, Department of Clinical Genetics, and Robbert Zalm, technician, Department of Functional Genomics, VU University Medical Center, Amsterdam, the Netherlands, for laboratory assistance; Matthijs Verhage, head of the Department of Functional Genomics, VU University Medical Center, for the use of his laboratory; Zoltán Bochnanovits, Department of Clinical Genetics, VU University Medical Center, for statistics advice; Marzia Pollazzon, Clinical Genetics Unit, Arcispedale S. Maria Nuova-Reggio Emilia, Italy, and Francisco Menor, Radiología Infantil Hospital Universitari i Politecnec La Fe, Valencia, Spain, for contribution to the acquisition of clinical data; and Chiara Aiello and Lorena Travaglini, Unit of Neuromuscular and Neurodegenerative Disorders, Laboratory of Molecular Medicine, "Bambino Gesù" Children's Hospital, Rome, Italy, for their contribution to the genetic testing.

STUDY FUNDING

This study received financial support from the ZonMw TOP grant 91211005 (M.S.v.d.K.), the Optimix Foundation for Scientific Research (E.M.C.H., M.S.v.d.K.), and the Italian Ministry of Health (E.B.).

DISCLOSURE

E. Hamilton, E. Bertini, L. Kalaydjieva, B. Morar, D. Dojčáková, J. Liu, A. Vanderver, J. Curiel, C. Persoon, D. Diodato, and L. Pinelli report no disclosures relevant to the manuscript. N. van der Meij is an employee of MRC-Holland, provider of commercially available MLPA assays. B. Plecko, S. Blaser, N. Wolf, Q. Waisfisz, T. Abbink, and M. van der Knaap report no disclosures relevant to the manuscript. Go to Neurology.org for full disclosures.

Received April 28, 2017. Accepted in final form August 2, 2017.

REFERENCES

- van der Knaap MS, Naidu S, Pouwels PJ, et al. New syndrome characterized by hypomyelination with atrophy of the basal ganglia and cerebellum. *AJNR Am J Neuroradiol* 2002;23:1466–1474.
- Simons C, Wolf NI, McNeil N, et al. A de novo mutation in the beta-tubulin gene TUBB4A results in the leukoencephalopathy hypomyelination with atrophy of the basal ganglia and cerebellum. *Am J Hum Genet* 2013;92:767–773.
- Hamilton EM, Polder E, Vanderver A, et al. Hypomyelination with atrophy of the basal ganglia and cerebellum: further delineation of the phenotype and genotype-phenotype correlation. *Brain* 2014;137:1921–1930.
- Schiffmann R, van der Knaap MS. Invited article: an MRI-based approach to the diagnosis of white matter disorders. *Neurology* 2009;72:750–759.
- Wolf NI, Salomons GS, Rodenburg RJ, et al. Mutations in RARS cause hypomyelination. *Ann Neurol* 2014;76:134–139.
- Koressa T, Remm M. Enhancements and modifications of primer design program Primer3. *Bioinformatics* 2007;23:1289–1291.
- Kalaydjieva L, Morar B, Chaix R, Tang H. A newly discovered founder population: the Roma/Gypsies. *Bioessays* 2005;27:1084–1094.
- Bozikova A, Gabrikova D, Sovicova A, et al. The frequency of factor V Leiden and prothrombin G20210A mutations in Slovak and Roma (Gypsy) ethnic group of Eastern Slovakia. *J Thromb Thrombolysis* 2012;34:406–409.

- Ruijter JM, Thygesen HH, Schoneveld OJ, Das AT, Berkhout B, Lamers WH. Factor correction as a tool to eliminate between-session variation in replicate experiments: application to molecular biology and retrovirology. *Retrovirology* 2006;3:2.
- Varon R, Gooding R, Steglich C, et al. Partial deficiency of the C-terminal-domain phosphatase of RNA polymerase II is associated with congenital cataracts facial dysmorphism neuropathy syndrome. *Nat Genet* 2003;35:185–189.
- Hantke J, Chandler D, King R, et al. A mutation in an alternative untranslated exon of hexokinase 1 associated with hereditary motor and sensory neuropathy: Russe (HMSNR). *Eur J Hum Genet* 2009;17:1606–1614.
- Komatsu M, Chiba T, Tatsumi K, et al. A novel protein-conjugating system for Ufm1, a ubiquitin-fold modifier. *EMBO J* 2004;23:1977–1986.
- Tatsumi K, Sou YS, Tada N, et al. A novel type of E3 ligase for the Ufm1 conjugation system. *J Biol Chem* 2010;285:5417–5427.
- Hershko A, Ciechanover A. The ubiquitin system. *Annu Rev Biochem* 1998;67:425–479.
- Homrich M, Wobst H, Laurini C, Sabrowski J, Schmitz B, Diestel S. Cytoplasmic domain of NCAM140 interacts with ubiquitin-fold modifier-conjugating enzyme-1 (Ufc1). *Exp Cell Res* 2014;324:192–199.
- Martin DD, Ladha S, Ehrnhoefer DE, Hayden MR. Autophagy in Huntington disease and huntingtin in autophagy. *Trends Neurosci* 2015;38:26–35.
- Lemaire K, Moura RF, Granvik M, et al. Ubiquitin fold modifier 1 (UFM1) and its target UFBP1 protect pancreatic beta cells from ER stress-induced apoptosis. *PLoS One* 2011;6:e18517.
- Zhang Y, Zhang M, Wu J, Lei G, Li H. Transcriptional regulation of the Ufm1 conjugation system in response to disturbance of the endoplasmic reticulum homeostasis and inhibition of vesicle trafficking. *PLoS One* 2012;7:e48587.
- Colin E, Daniel J, Ziegler A, et al. Biallelic variants in UBA5 reveal that disruption of the UFM1 cascade can result in early-onset encephalopathy. *Am J Hum Genet* 2016;99:695–703.
- Ciechanover A, Brundin P. The ubiquitin proteasome system in neurodegenerative diseases: sometimes the chicken, sometimes the egg. *Neuron* 2003;40:427–446.
- Ronnebaum SM, Patterson C, Schisler JC. Emerging evidence of coding mutations in the ubiquitin-proteasome system associated with cerebellar ataxias. *Hum Genome Var* 2014;1:14018.
- Muona M, Ishimura R, Laari A, et al. Biallelic variants in UBA5 link dysfunctional UFM1 ubiquitin-like modifier pathway to severe infantile-onset encephalopathy. *Am J Hum Genet* 2016;99:683–694.
- Duan R, Shi Y, Yu L, et al. UBA5 mutations cause a new form of autosomal recessive cerebellar ataxia. *PLoS One* 2016;11:e0149039.
- van der Knaap MS, Linnankivi T, Paetau A, et al. Hypomyelination with atrophy of the basal ganglia and cerebellum: follow-up and pathology. *Neurology* 2007;69:166–171.
- Lytle BL, Peterson FC, Qiu SH, et al. Solution structure of a ubiquitin-like domain from tubulin-binding cofactor B. *J Biol Chem* 2004;279:46787–46793.
- Sato R, Takanashi J, Tsuyusaki Y, et al. Association between invisible basal ganglia and ZNF335 mutations: a case report. *Pediatrics* 2016;138:e20160897.

Neurology®

UFMI founder mutation in the Roma population causes recessive variant of H-ABC

Eline M.C. Hamilton, Enrico Bertini, Luba Kalaydjieva, et al.

Neurology 2017;89;1821-1828 Published Online before print September 20, 2017

DOI 10.1212/WNL.0000000000004578

This information is current as of September 20, 2017

Updated Information & Services	including high resolution figures, can be found at: http://www.neurology.org/content/89/17/1821.full.html
Supplementary Material	Supplementary material can be found at: http://www.neurology.org/content/suppl/2017/09/20/WNL.0000000000004578.DC1 http://www.neurology.org/content/suppl/2017/09/20/WNL.0000000000004578.DC2
References	This article cites 26 articles, 7 of which you can access for free at: http://www.neurology.org/content/89/17/1821.full.html##ref-list-1
Subspecialty Collections	This article, along with others on similar topics, appears in the following collection(s): All Genetics http://www.neurology.org/cgi/collection/all_genetics All Pediatric http://www.neurology.org/cgi/collection/all_pediatric Leukodystrophies http://www.neurology.org/cgi/collection/leukodystrophies MRI http://www.neurology.org/cgi/collection/mri
Permissions & Licensing	Information about reproducing this article in parts (figures, tables) or in its entirety can be found online at: http://www.neurology.org/misc/about.xhtml#permissions
Reprints	Information about ordering reprints can be found online: http://www.neurology.org/misc/addir.xhtml#reprintsus

Neurology® is the official journal of the American Academy of Neurology. Published continuously since 1951, it is now a weekly with 48 issues per year. Copyright Copyright © 2017 The Author(s). Published by Wolters Kluwer Health, Inc. on behalf of the American Academy of Neurology. All rights reserved. Print ISSN: 0028-3878. Online ISSN: 1526-632X.

