



**University of  
Zurich**<sup>UZH</sup>

**Zurich Open Repository and  
Archive**

University of Zurich  
University Library  
Strickhofstrasse 39  
CH-8057 Zurich  
[www.zora.uzh.ch](http://www.zora.uzh.ch)

---

Year: 2018

---

**Case: Removal of tilted IVC filter (aortic penetration) and reconstruction of  
the IVC and iliac veins**

Kucher, Nils

Posted at the Zurich Open Repository and Archive, University of Zurich

ZORA URL: <https://doi.org/10.5167/uzh-151583>

Conference or Workshop Item

Published Version

Originally published at:

Kucher, Nils (2018). Case: Removal of tilted IVC filter (aortic penetration) and reconstruction of the IVC and iliac veins. In: Leipzig Interventional Course, Leipzig, 30 January 2018 - 2 February 2018, s.n..

LINC

# Case: Removal of tilted IVC filter (aortic penetration) and reconstruction of the IVC and iliac veins

LINC Live case 2017

Prof. Dr. med. Nils Kucher/ Bern

Prof. Greg Walker / Boston



## Disclosure

Speaker name:

Nils Kucher

☒ I have the following potential conflicts of interest to report:

☒ Consulting/Honoraria: BTG, Optimed, Cook, BSCI, BARD

☐ Employment in industry

☐ Stockholder of a healthcare company

☐ Owner of a healthcare company

☐ Other(s)

☐ I do not have any potential conflict of interest

# Case: Removal of tilted IVC filter (aortic penetration) and reconstruction of the IVC and iliac veins (female, 48 yrs)

## Past medical history

- Protein S deficiency and factor V Leiden mutation
- Ongoing anticoagulation therapy
- Recurrent ilio-femoral thrombosis despite medical therapy
- Implantation of permanent Simon™ filter (2004 / USA)

# Case: Removal of tilted IVC filter (aortic penetration) and reconstruction of the IVC and iliac veins (female, 48 yrs)

Present complaints:

Chronic venous insufficiency both legs with:

- venous claudication
- varicose veins
- hyperpigmentation
- leg swelling

 Villalta-Score: 6 points

# Case: Removal of tilted IVC filter (aortic penetration) and reconstruction of the IVC and iliac veins (female, 48 yrs)

CT scan: Filter struts penetrate infrarenal aorta





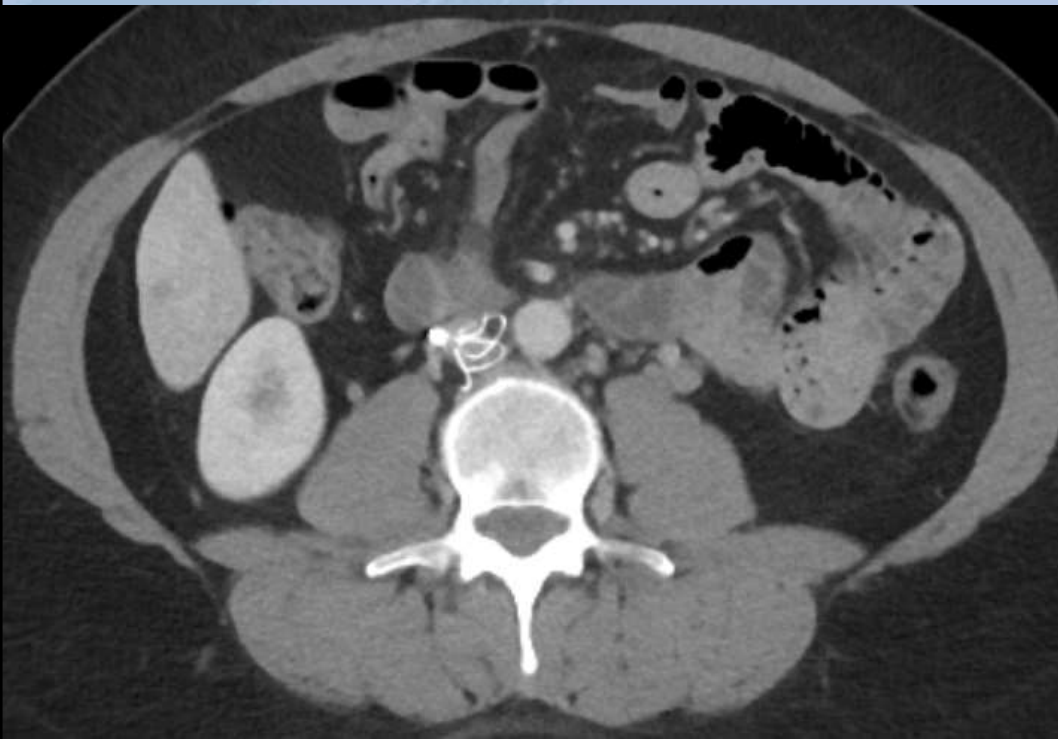

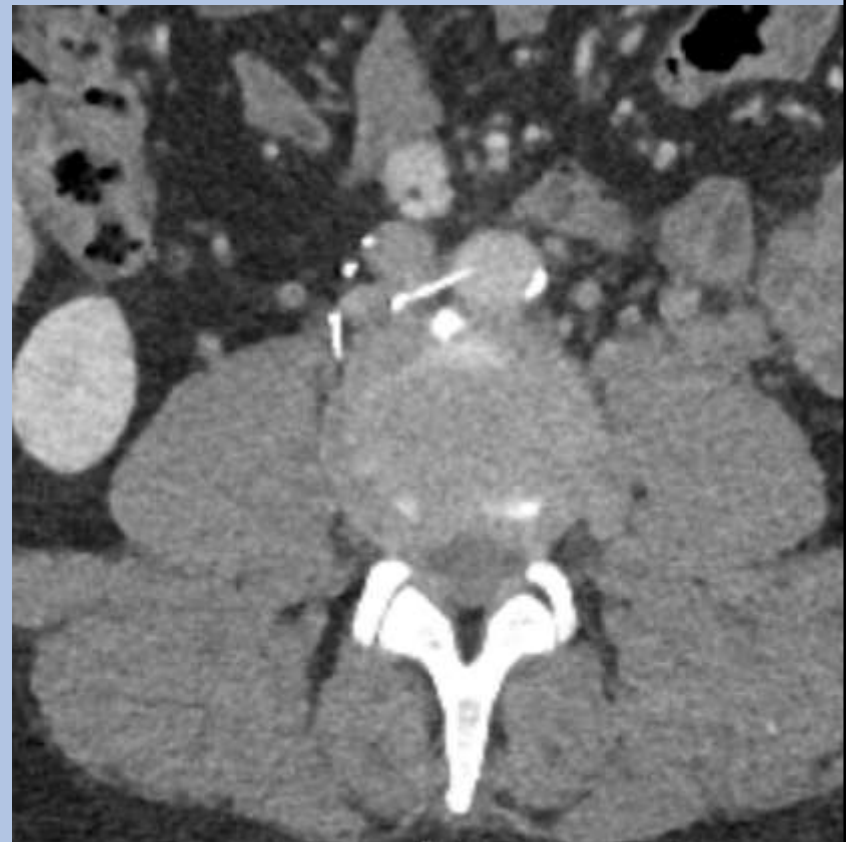

# Case: Removal of tilted IVC filter (aortic penetration) and reconstruction of the IVC and iliac veins (female, 48 yrs)

CT scan: filter tilting with hub against IVC wall



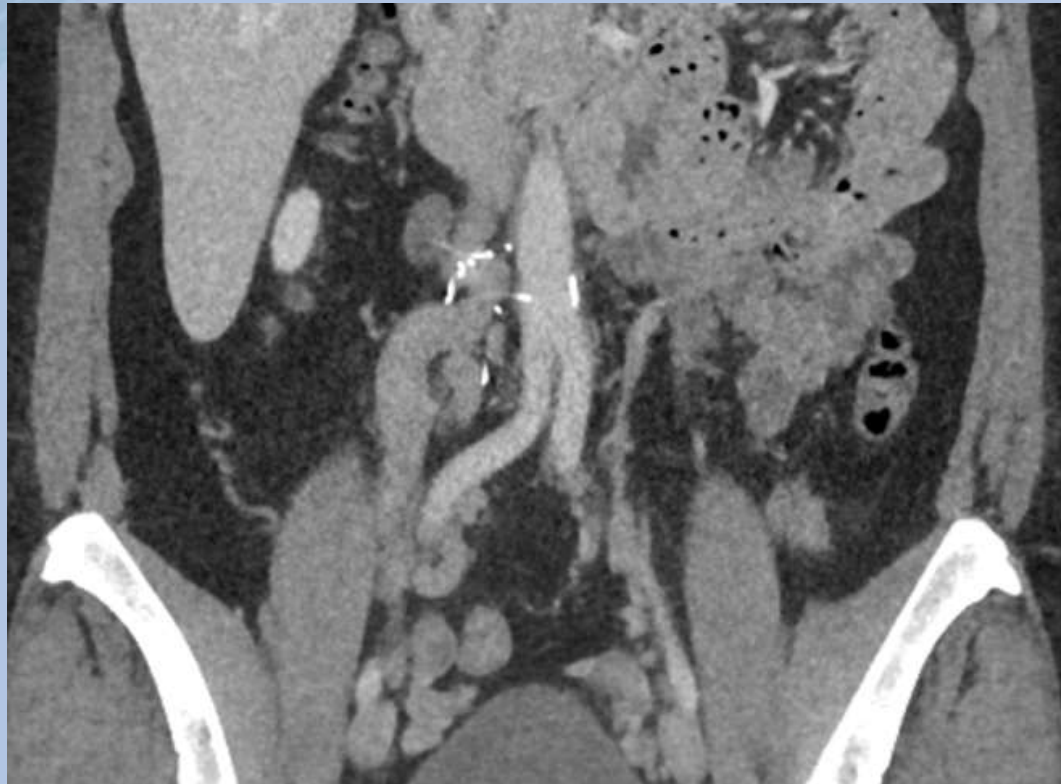

Case: Removal of tilted IVC filter (aortic penetration) and reconstruction of the IVC and iliac veins (female, 48 yrs)

Venography: occlusion of IVC and iliac veins





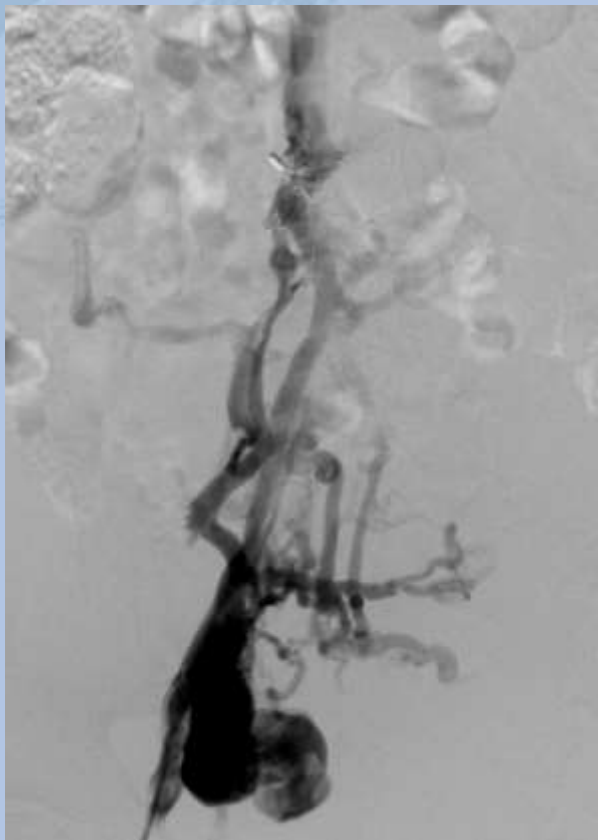

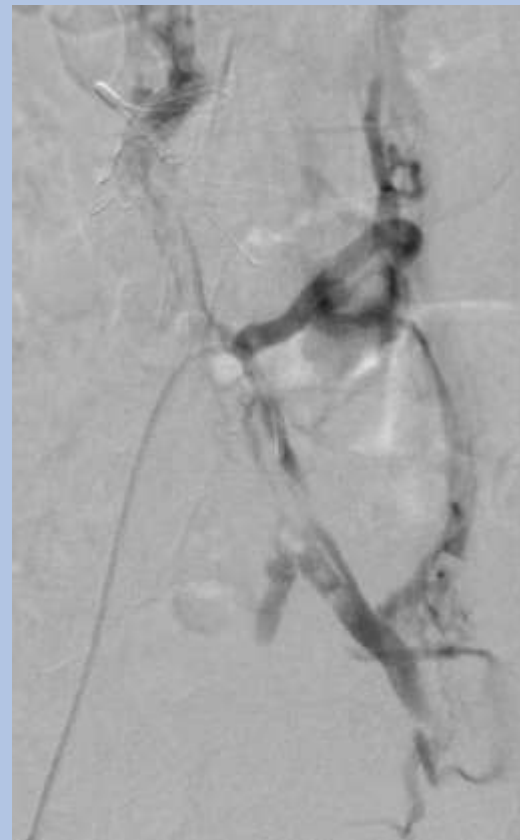

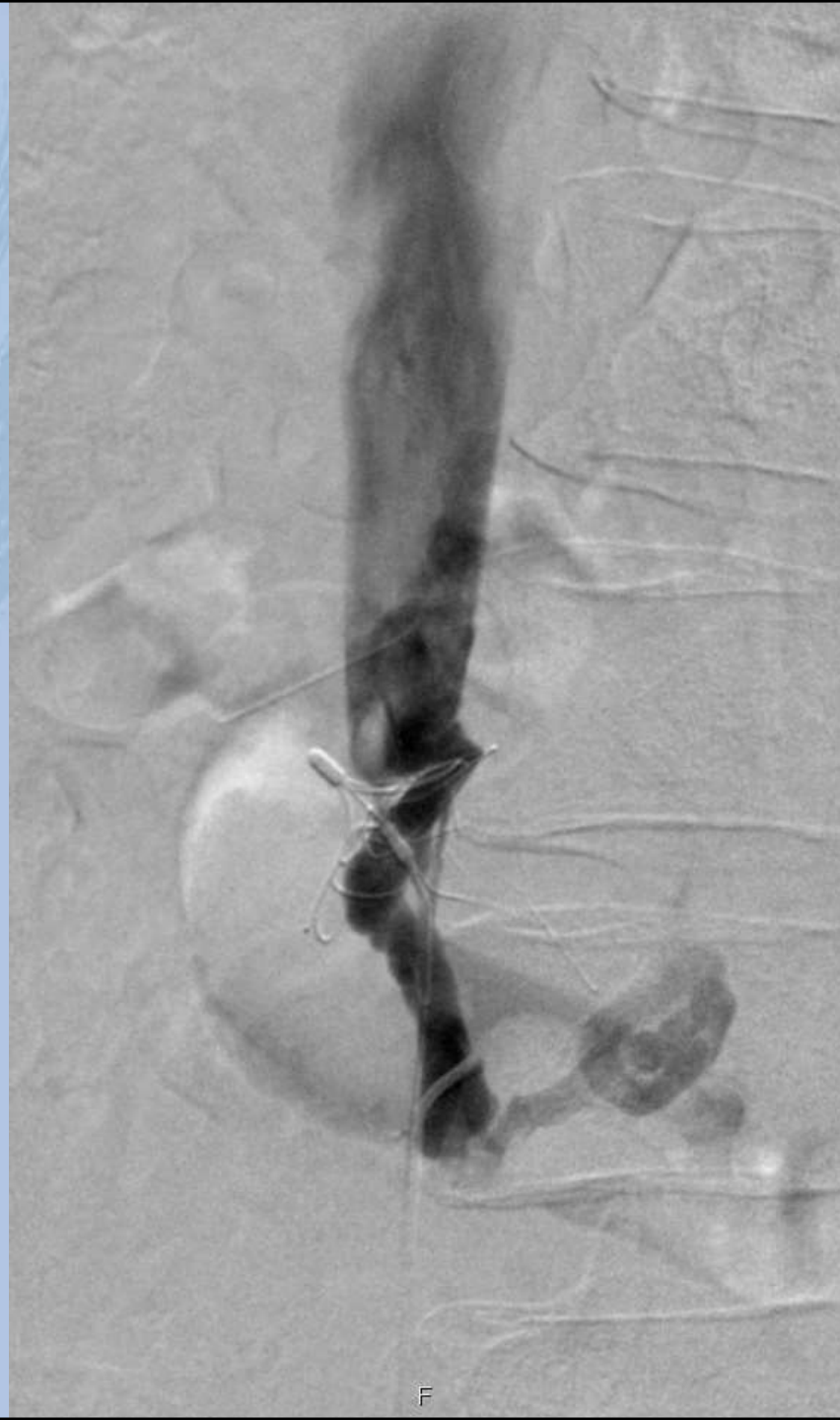

# Case: Removal of tilted IVC filter (aortic penetration) and reconstruction of the IVC and iliac veins (female, 48 yrs)

## Procedural steps:

- *General anaesthesia, supine position, urinary catheter*
- *Venous access with ultrasound guidance in both femoral veins (10F sheath)*
- *Venous access IJ (26 F Dry seal sheath, Gore)*
- *Arterial access 6F right CFA*
- *Filter extraction with endobronchial forceps from IJ access: FORCEPS ALLIGATOR 2.5MMX55CM HARD FOREIGN BODY DOUBLE ACTION (Karl Storz)*
- *Reconstruction of IVC and iliac veins*
- *Pre-dilation: Atlas Balloon 14-20mm (Bard)*
- *Implantation of dedicated IVC and Iliac vein stents:*
  - *IVC: Sinus XL 22mm (OptiMed),*
  - *Iliac veins: Sinus-XL Flex 14mm (OptiMed)*
- *High-pressure post-dilation of stents: Atlas Balloon 14-20 (Bard)*

# IVC filter retrieval algorithm

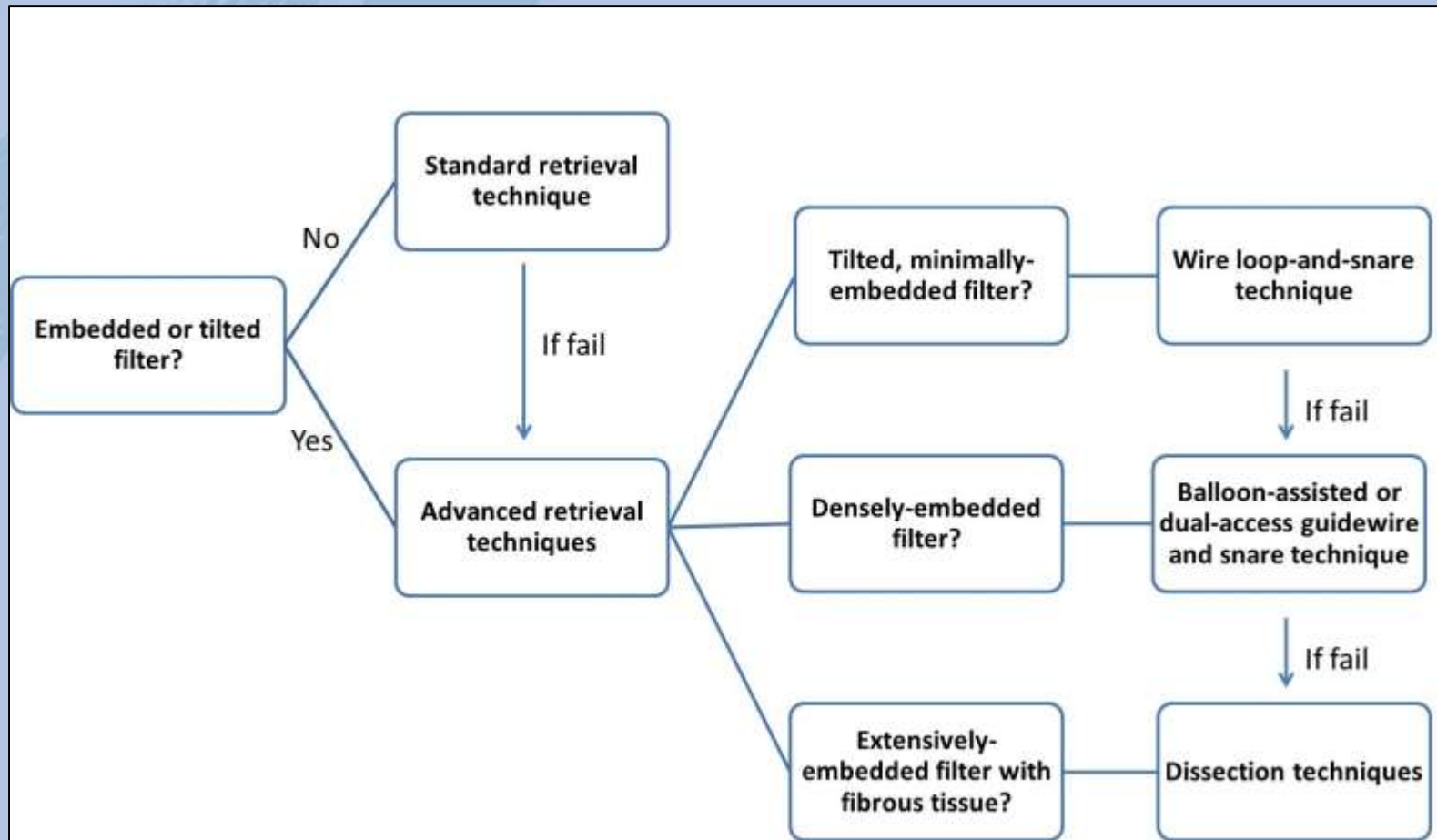

# Retrieval of embedded filter using endobronchial forceps







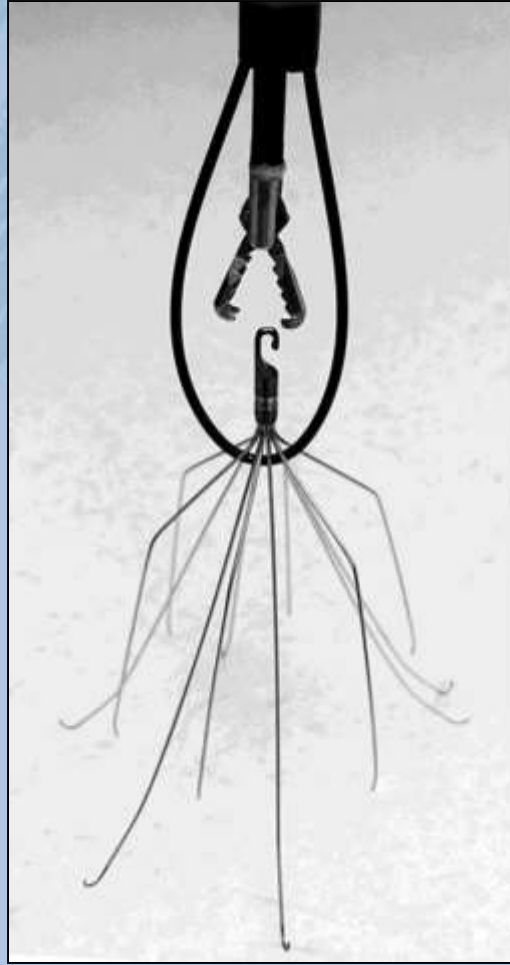

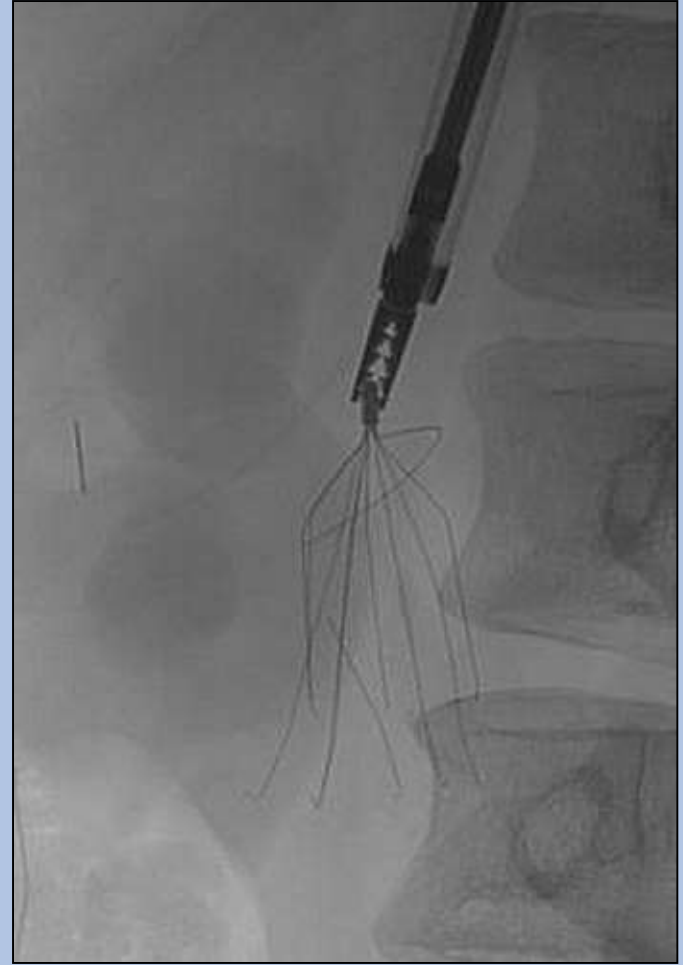

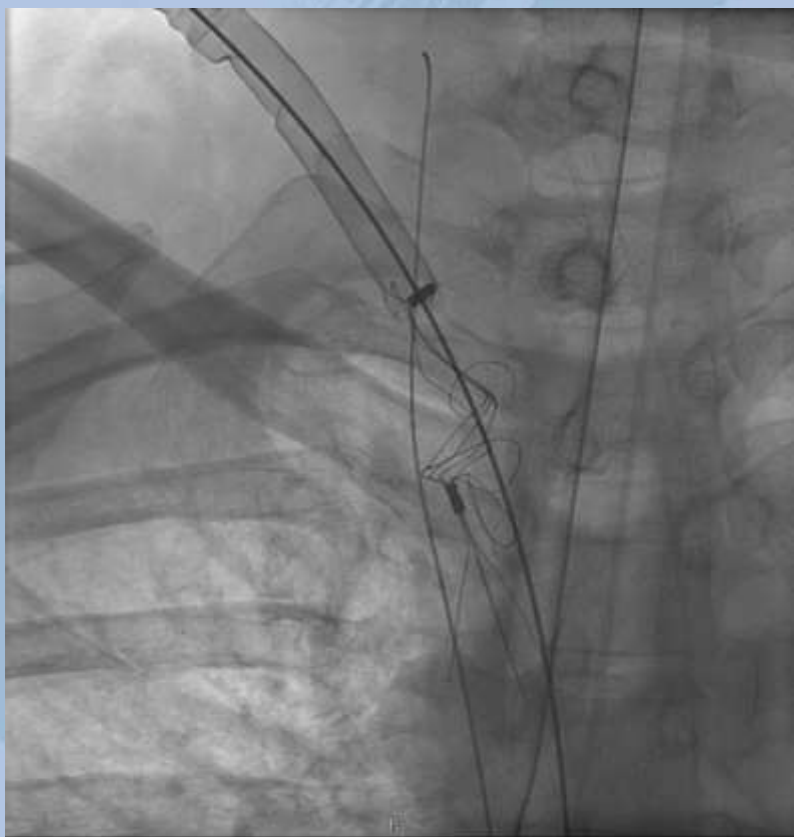

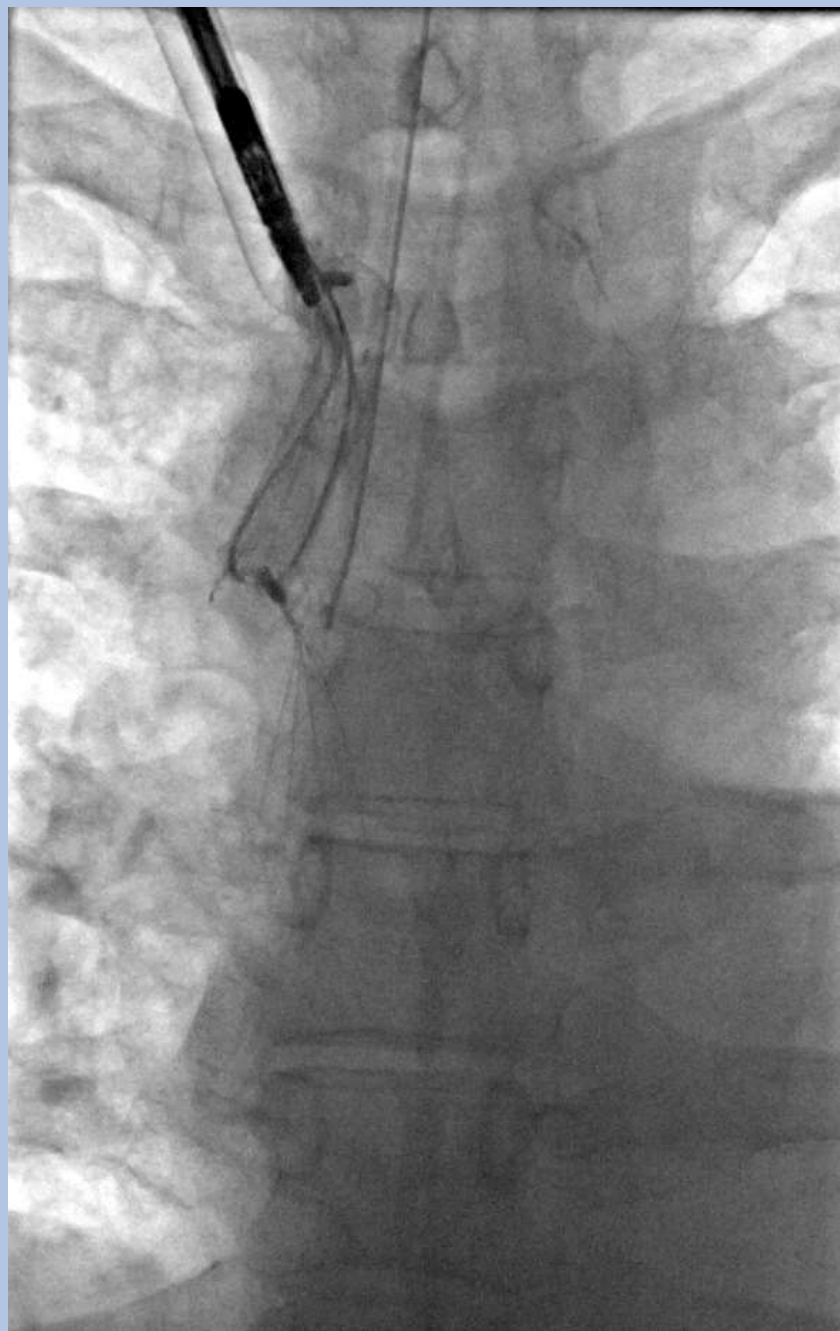

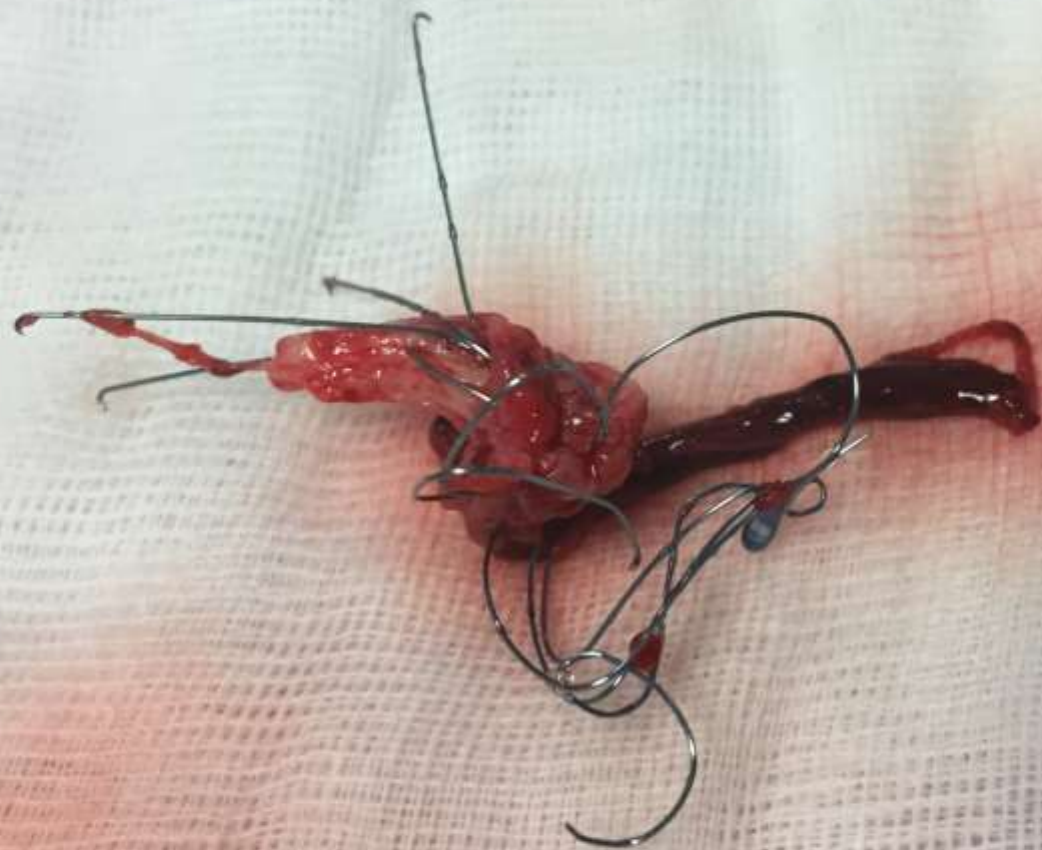

**Case: Removal of tilted IVC filter (aortic penetration)  
and reconstruction of the IVC and iliac veins:  
Large retroperitoneal hematoma  
1 day post retrieval**



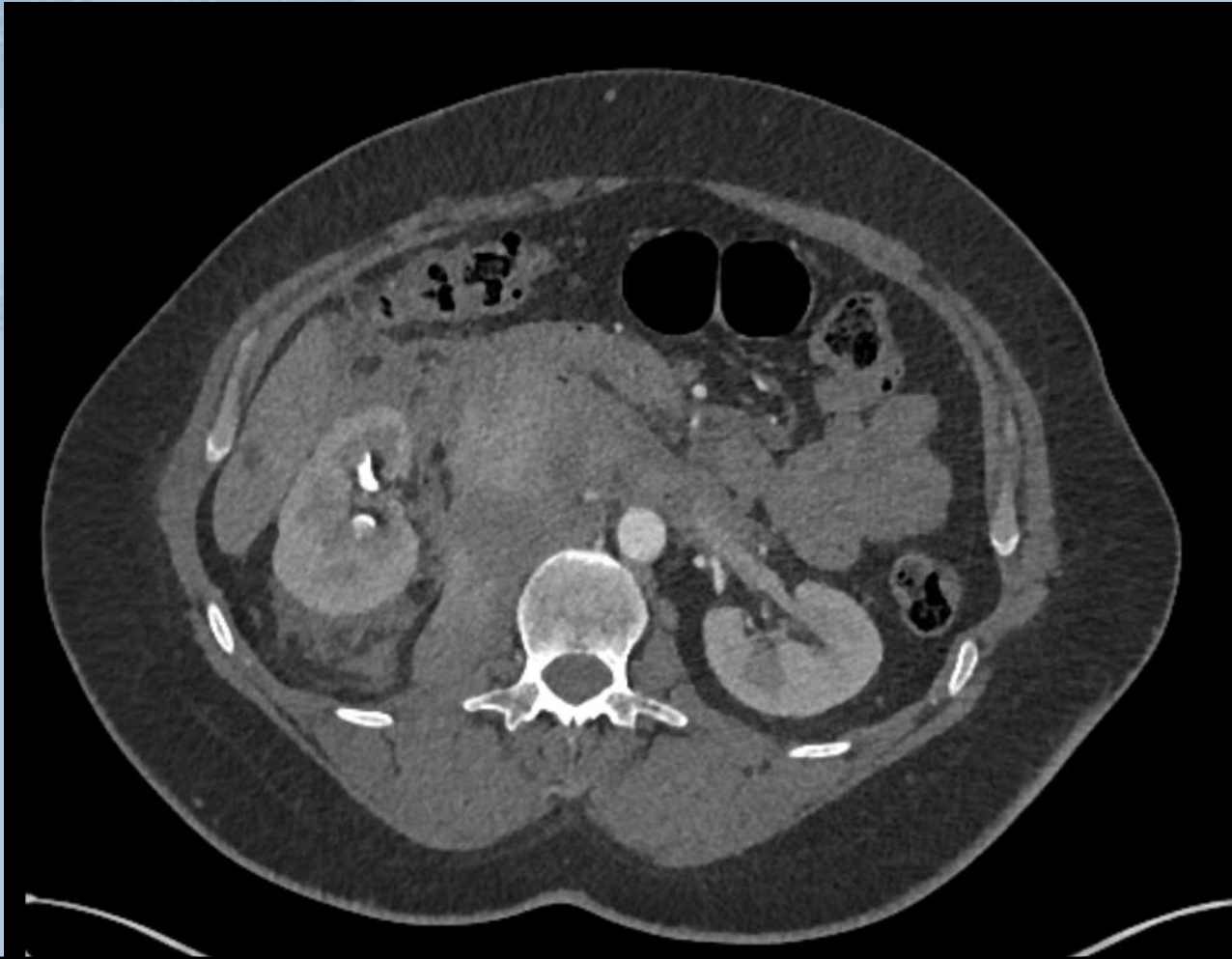

**Case: Removal of tilted IVC filter (aortic penetration)  
and reconstruction of the IVC and iliac veins:  
Residual retroperitoneal hematoma  
3months post retrieval**



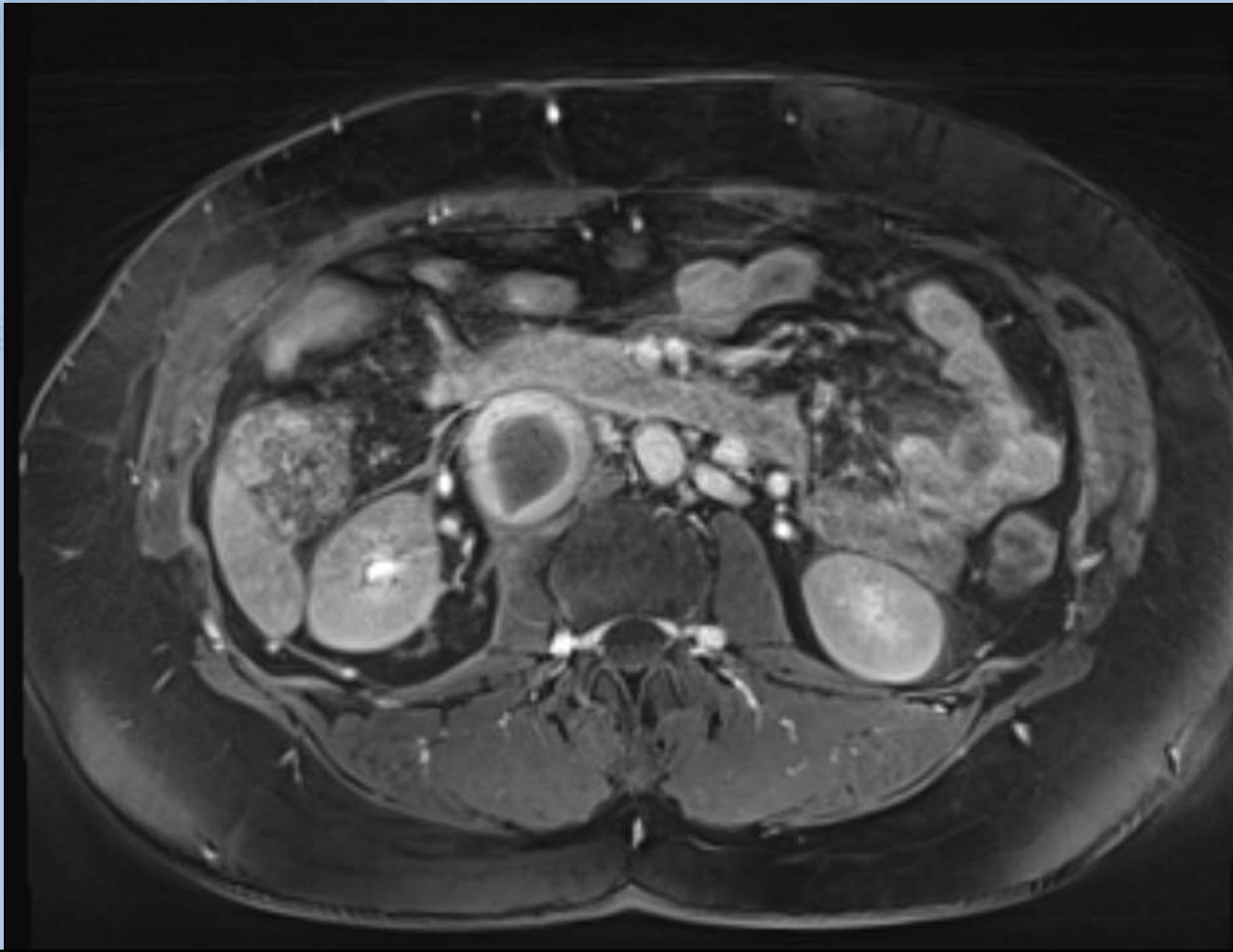

# Case: Reconstruction of the IVC and iliac veins: 3 months post IVC filter retrieval



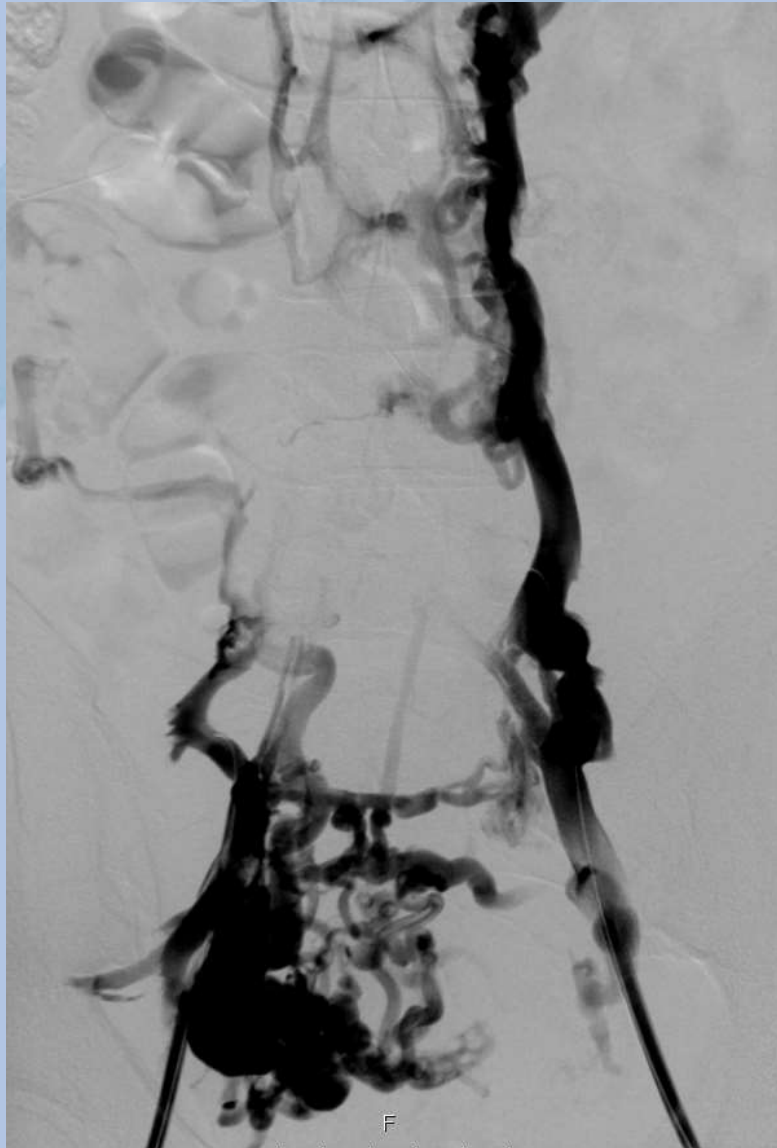

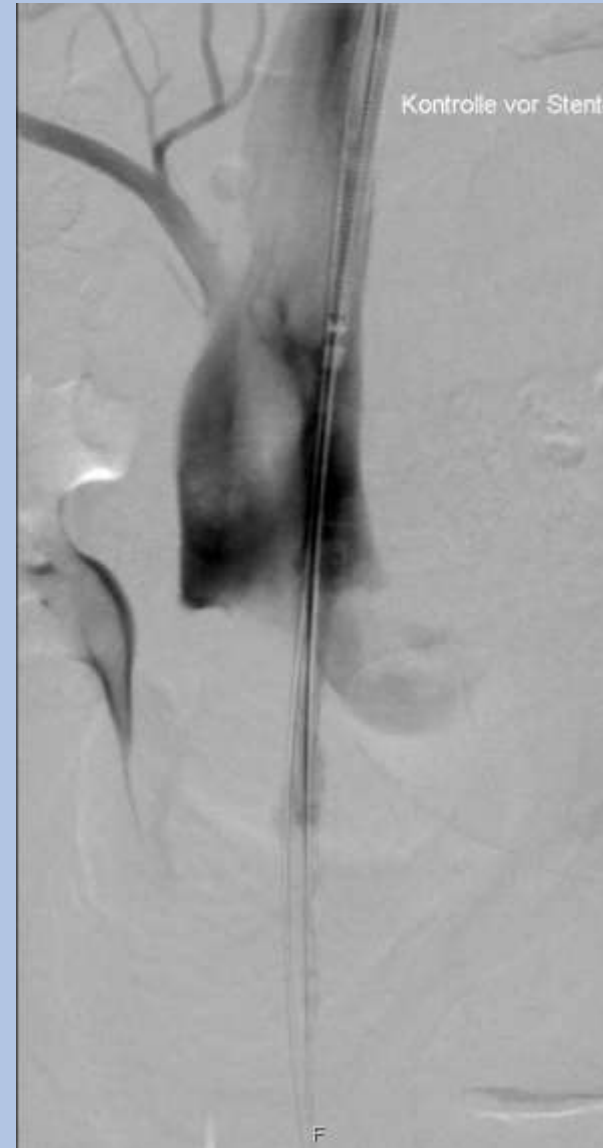

# Case: Reconstruction of the IVC and iliac veins: 3 months post IVC filter retrieval



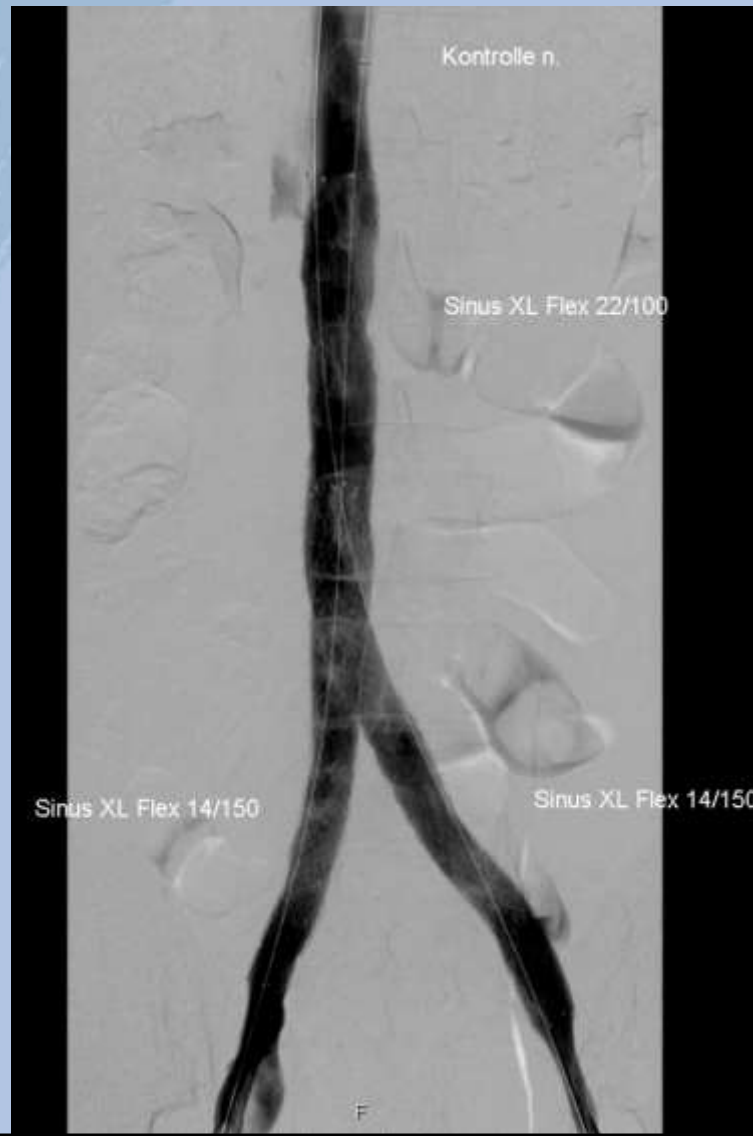

# Endovascular IVC reconstruction with new generation nitinol stents: Patency at 24 months (n = 62)



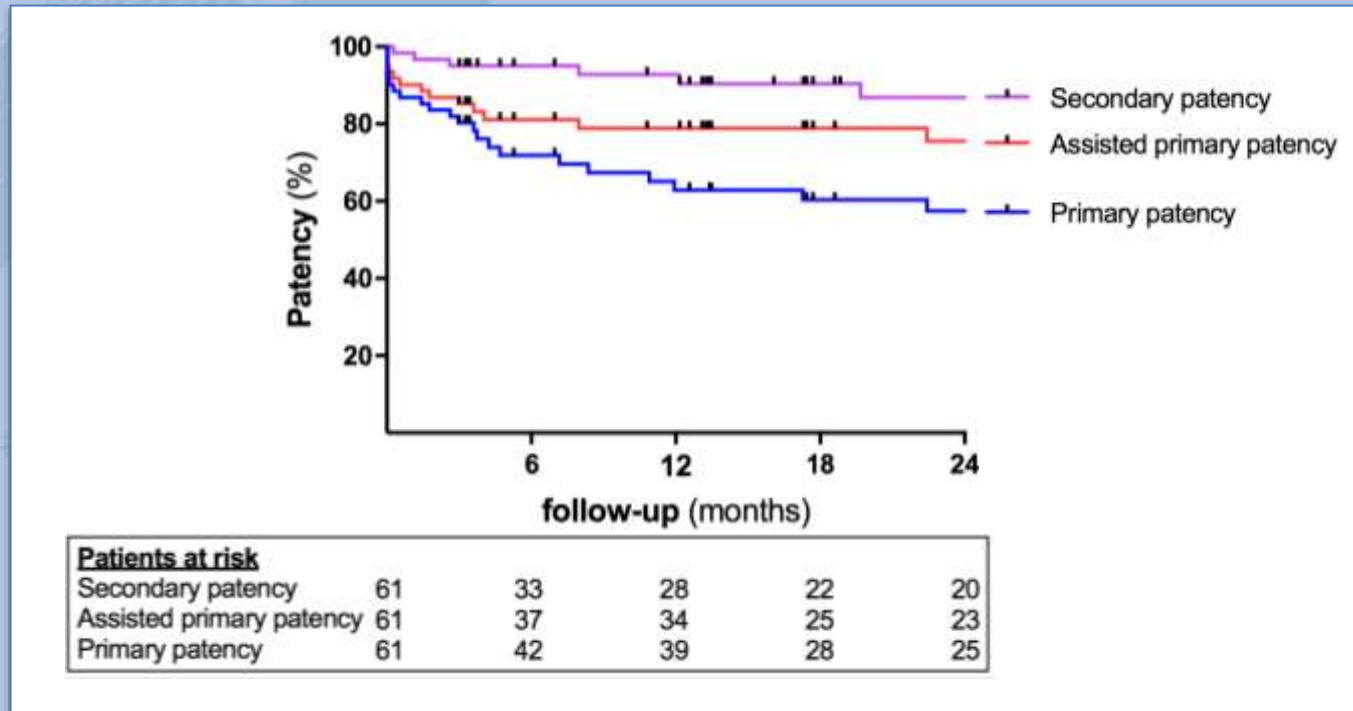

Primary Patency: 57% (95%CI 50% - 73%)  
Assisted Primary Patency: 76% (95% CI 65% - 86%)  
Secondary Patency: 87% (95%CI 80% - 95%)



# Endovascular IVC reconstruction: Patency at 24 months Distal stent landing zones

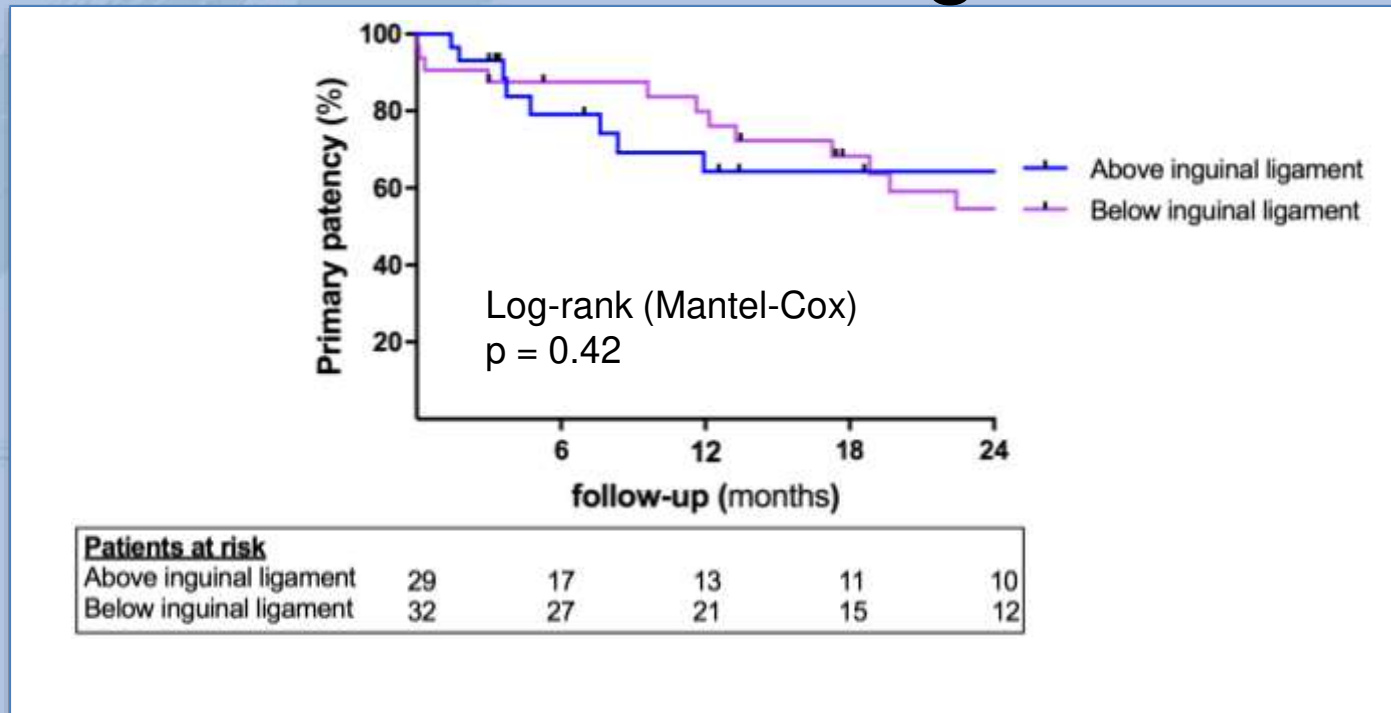

Stents above ligament: 64% (95%CI 54% - 85%)

Stents below ligament: 55% (95%CI 36% - 69%)



# Endovascular IVC reconstruction: Patency at 24 months Postthrombotic leg inflow veins



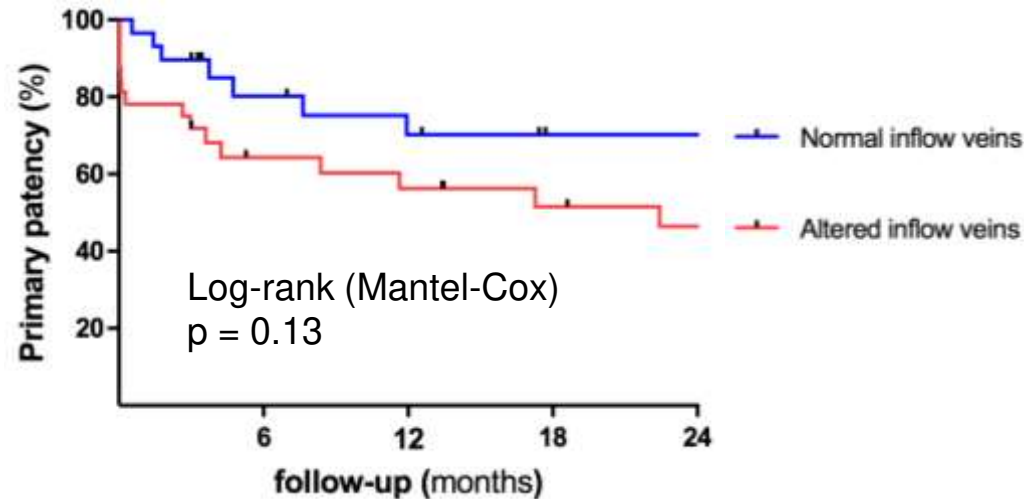

## Patients at risk

Normal inflow veins	29	17	14	11	11
Altered inflow veins	32	17	14	11	9

Normal inflow: 70% (95%CI 54% - 85%)  
Postthrombotic inflow: 46% (95%CI 36% - 69%)

# Venous Intervention



```
graph TD; A[Venous Intervention] --> B["Acute DVT treatment<br/>Catheter-directed thrombolysis<br/>+/- Stenting"]; A --> C["Chronic DVT treatment (PTS)<br/>Endovascular reconstruction<br/>Stenting"];
```

Acute DVT treatment  
Catheter-directed thrombolysis  
+/- Stenting

Chronic DVT treatment (PTS)  
Endovascular reconstruction  
Stenting

LINC

# Case: Removal of tilted IVC filter (aortic penetration) and reconstruction of the IVC and iliac veins

LINC Live case 2017

Prof. Dr. med. Nils Kucher/ Bern

Prof. Greg Walker / Boston

