



**University of  
Zurich**<sup>UZH</sup>

**Zurich Open Repository and  
Archive**

University of Zurich  
University Library  
Strickhofstrasse 39  
CH-8057 Zurich  
[www.zora.uzh.ch](http://www.zora.uzh.ch)

---

Year: 2018

---

## **68Ga-PSMA PET/MR-positive, histopathology-proven prostate cancer in a patient with negative multiparametric prostate MRI**

Muehlematter, Urs J ; Rupp, Niels J ; Mueller, Julia ; Eberli, Daniel ; Burger, Irene A

**Abstract:** Multiparametric MRI incorporating T2-weighted, diffusion-weighted, and dynamic contrast material-enhanced sequences is currently used for detection and localization of clinically important prostate cancer (PCa). The Ga-labeled PET tracer targeting the prostate-specific membrane antigen (PSMA, Ga-PSMA-11) is a promising diagnostic approach for staging and restaging PCa. Recent studies suggest that Ga-PSMA could also be used for primary PCa detection and localization. We report a case of a Ga-PSMA PET/MR-positive lesion of the peripheral zone in a 73-year-old man with a negative preceding multiparametric MRI. Radical prostatectomy and subsequent histopathologic examination confirmed a Gleason 4 + 4 PCa.

DOI: <https://doi.org/10.1097/RLU.0000000000002143>

Posted at the Zurich Open Repository and Archive, University of Zurich

ZORA URL: <https://doi.org/10.5167/uzh-152849>

Journal Article

Published Version

Originally published at:

Muehlematter, Urs J; Rupp, Niels J; Mueller, Julia; Eberli, Daniel; Burger, Irene A (2018). 68Ga-PSMA PET/MR-positive, histopathology-proven prostate cancer in a patient with negative multiparametric prostate MRI. *Clinical Nuclear Medicine*, 43(8):e282-e284.

DOI: <https://doi.org/10.1097/RLU.0000000000002143>

# <sup>68</sup>Ga-PSMA PET/MR–Positive, Histopathology-Proven Prostate Cancer in a Patient With Negative Multiparametric Prostate MRI

Urs J. Muehlematter, MD,\* Niels J. Rupp, MD,† Julian Mueller, MD,‡  
Daniel Eberli, MD, PhD,§ and Irene A. Burger, MD,‡

**Abstract:** Multiparametric MRI incorporating T2-weighted, diffusion-weighted, and dynamic contrast material-enhanced sequences is currently used for detection and localization of clinically important prostate cancer (PCa). The <sup>68</sup>Ga-labeled PET tracer targeting the prostate-specific membrane antigen (PSMA, <sup>68</sup>Ga-PSMA-11) is a promising diagnostic approach for staging and restaging PCa. Recent studies suggest that <sup>68</sup>Ga-PSMA could also be used for primary PCa detection and localization. We report a case of a <sup>68</sup>Ga-PSMA PET/MR-positive lesion of the peripheral zone in a 73-year-old man with a negative preceding multiparametric MRI. Radical prostatectomy and subsequent histopathologic examination confirmed a Gleason 4 + 4 PCa.

**Key Words:** <sup>68</sup>Ga-PSMA, PET/MRI, prostate cancer, multiparametric MRI (*Clin Nucl Med* 2018;43: e282–e284)

Received for publication February 25, 2018; revision accepted April 7, 2018.  
From the Departments of \*Diagnostic and Interventional Radiology, †Pathology and Molecular Pathology, ‡Nuclear Medicine, and §Urology, University Hospital Zurich, University of Zurich, Zurich.

Conflicts of interest and sources of funding: none declared.

Correspondence to: Urs J. Muehlematter, MD, Department of Diagnostic and Interventional Radiology, University Hospital Zurich, University of Zurich, Rämistrasse 100, 8091 Zürich, Switzerland. E-mail: urs.muehlematter@usz.ch.

Copyright © 2018 Wolters Kluwer Health, Inc. All rights reserved.

ISSN: 0363-9762/18/4308–e282

DOI: 10.1097/RLU.0000000000002143

## REFERENCES

- Weinreb JC, Barentsz JO, Choyke PL, et al. PI-RADS prostate imaging—reporting and data system: 2015, version 2. *Eur Urol*. 2016;69:16–40.
- Eiber M, Nekolla SG, Maurer T, et al. (68)Ga-PSMA PET/MR with multimodality image analysis for primary prostate cancer. *Abdom Imaging*. 2015;40:1769–1771.
- Perner S, Hofer MD, Kim R, et al. Prostate-specific membrane antigen expression as a predictor of prostate cancer progression. *Hum Pathol*. 2007;38:696–701.
- Hoeks CM, Barentsz JO, Hambrock T, et al. Prostate cancer: multiparametric MR imaging for detection, localization, and staging. *Radiology*. 2011;261:46–66.
- Boesen L, Chabanova E, Løgager V, et al. Apparent diffusion coefficient ratio correlates significantly with prostate cancer Gleason score at final pathology. *J Magn Reson Imaging*. 2015;42:446–453.
- Oto A, Kayhan A, Jiang Y, et al. Prostate cancer: differentiation of central gland cancer from benign prostatic hyperplasia by using diffusion-weighted and dynamic contrast-enhanced MR imaging. *Radiology*. 2010;257:715–723.
- Simpkin CJ, Morgan VA, Giles SL, et al. Relationship between  $T_2$  relaxation and apparent diffusion coefficient in malignant and non-malignant prostate regions and the effect of peripheral zone fractional volume. *Br J Radiol*. 2013;86:20120469.
- Zelhof B, Pickles M, Liney G, et al. Correlation of diffusion-weighted magnetic resonance data with cellularity in prostate cancer. *BJU Int*. 2009;103:883–888.
- Filson CP, Natarajan S, Margolis DJ, et al. Prostate cancer detection with magnetic resonance-ultrasound fusion biopsy: The role of systematic and targeted biopsies. *Cancer*. 2016;122:884–892.
- Borofsky S, George AK, Gaur S, et al. What are we missing? False-negative cancers at multiparametric MR imaging of the prostate. *Radiology*. 2017;286:186–195.
- Eiber M, Weirich G, Holzapfel K, et al. Simultaneous <sup>68</sup>Ga-PSMA HBED-CC PET/MRI improves the localization of primary prostate cancer. *Eur Urol*. 2016;70:829–836.
- Simopoulos DN, Natarajan S, Jones TA, et al. Targeted prostate biopsy using <sup>68</sup>Gallium PSMA-PET/CT for image guidance. *Urol Case Rep*. 2017;14:11–14.



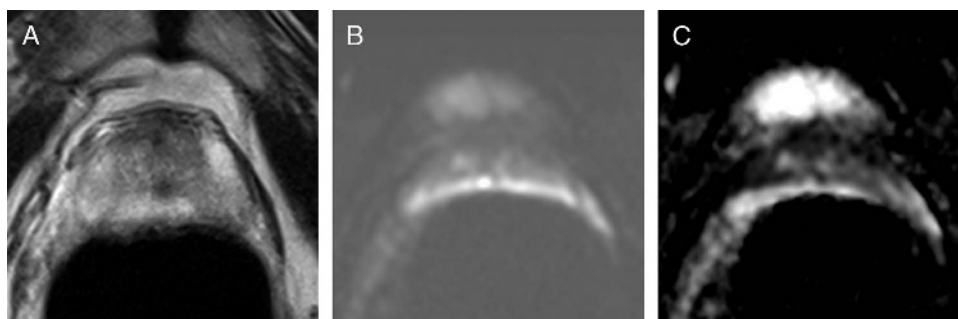

**FIGURE 1.** Multiparametric MRI (mpMRI). A 73-year-old man with newly diagnosed surge of prostate-specific antigen from 2.15 to 2.85 ng/mL. Transverse T2-weighted images (A) show slight hypointense signal in the peripheral zone basal posterior on both sides. Prostate Imaging Reporting and Data System (PI-RADS) version 2<sup>1</sup> using information from diffusion-weighted imaging (B) apparent diffusion coefficient (ADC) map (shown in C) and dynamic contrast-enhanced imaging (not shown) resulted in a PI-RADS scores of 2 for the right and left basal sextant. However, rectal gas limited image interpretation, especially because of artifacts in the diffusion-weighted images.



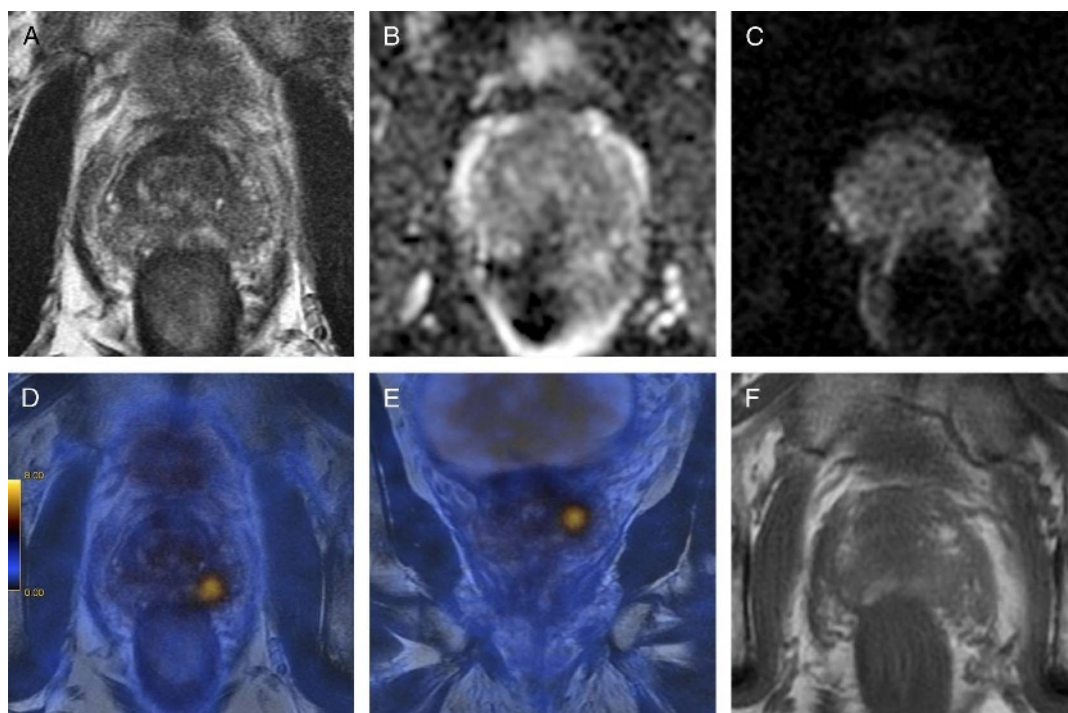

**FIGURE 2.** <sup>68</sup>Ga prostate-specific membrane antigen (PSMA) PET/MRI scan 1 month after a template biopsy and 8 months after the initial mpMRI of the prostate. Template biopsy revealed an adenocarcinoma of the prostate with Gleason score (GS) 4 + 4 = 8 in 2 of 33 cores. Prostate-specific antigen level was 3.82 ng/mL at scan time of the PET/MRI. Transverse T2-weighted images (A) show diffuse hypointense signal in the peripheral zone basal posterior on both sides, diffusion-weighted imaging (B) and ADC map shown in (C) do not demonstrate restricted diffusion. Axial (D) and coronal fused (E) <sup>68</sup>Ga-PSMA PET/MRI scans show a single PSMA-positive prostatic lesion of 6 × 6 × 6 mm in the left basal sextant with an SUV<sub>max</sub> of 6.9. There was no evidence of local or distant metastasis. T1-weighted image (F) shows several postbiopsy changes that are reported not to influence the PET.<sup>2</sup>



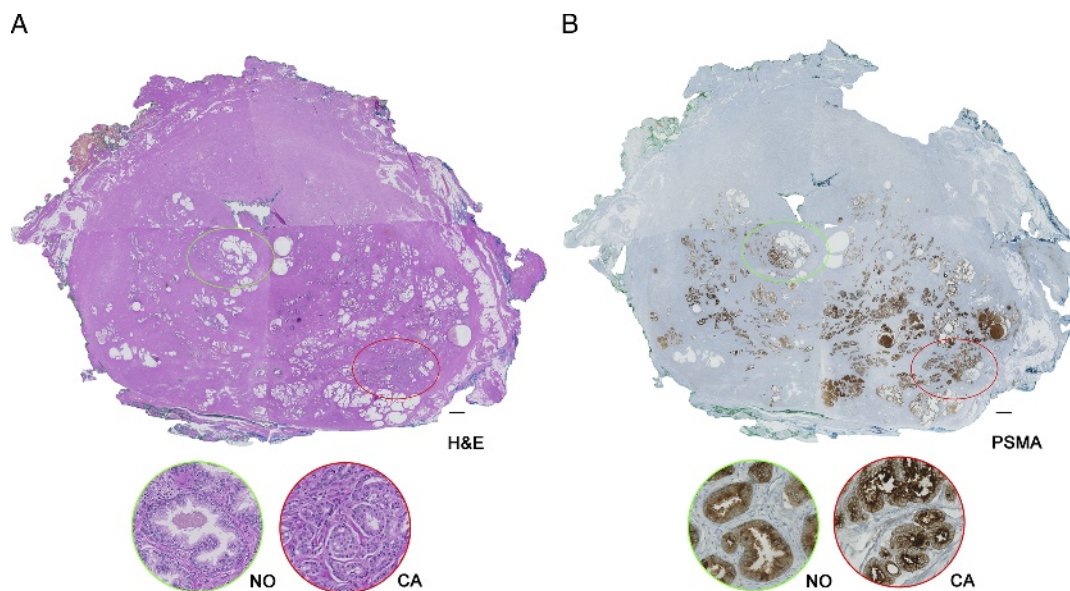

**FIGURE 3.** Reconstructed histopathological slices of the corresponding prostate after radical prostatectomy and pelvic lymph node (LN) dissection. H&E-stained (A) and PSMA-stained slice (B) show a GS 4 + 4 prostate cancer (PCa) of the left basal sextant that match the PSMA-positive lesion. Note the mainly membranous staining in PCa, whereas the benign tissue (NO) shows a predominant cytoplasmic staining<sup>3</sup> (insets). No positive LN was found in the LN dissection specimen. Despite multiple publications showing a good correlation between mpMRI with ADC and higher GS PCa,<sup>4–8</sup> cases with clinically relevant PCa and false-negative mpMRI have been reported.<sup>9,10</sup> More recently, cases with clinically relevant PCa, false-negative mpMRI, and true-positive PSMA PET have been reported.<sup>11,12</sup> PSMA PET/MR has been described as a potential tool for staging of high-risk PCa with improved sensitivity for LN and distant metastasis.<sup>2</sup> In our case, PSMA PET/MR clearly delineated the highly aggressive tumor, not detected on mpMRI and therefore improved the sensitivity for the local tumor. Furthermore, LN and distant metastasis could be ruled out. PSMA PET/MR might be used as a “trouble shooter” in selected cases with discrepancies between mpMRI and biopsy results.