



**University of
Zurich**^{UZH}

**Zurich Open Repository and
Archive**

University of Zurich
University Library
Strickhofstrasse 39
CH-8057 Zurich
www.zora.uzh.ch

Year: 2018

The expression of the cancer testis antigen MAGE A4: A favorable prognostic biomarker in salivary gland carcinomas related to low tumor grading

Vital, Domenic ; Ikenberg, Kristian ; Moch, Holger ; Roessle, Matthias ; Huber, Gerhard F

Abstract: Background Aim was to analyze the expression of different cancer testis antigens (CTA) and to assess its prognostic value in salivary gland carcinomas. Methods Patients with salivary gland carcinomas diagnosed 1994 to 2010 were included. Baseline characteristics, pathohistological, clinical, and outcome data were assessed. Tissue microarrays were constructed and immunohistochemistry for different CTA (NY-ESO1, NY-BR1, MAGE A1, MAGE A3, MAGE A4, MAGE C1/CT7, and MAGE C2/CT10) was performed. CTA expression was assessed and statistically correlated with pathological and outcome data. Results Expression rates of CTA in salivary gland tumors ranged from 0% to 40%. MAGE A4 expression was associated with a lower tumor grade tumor grading ($p = .017$), and a favorable recurrence-free ($p = .003$), disease-specific ($p = .046$) and overall survival ($p = .028$). Conclusions MAGE A4 is a highly significant prognostic marker in salivary gland carcinoma; its expression is associated with low-grade histology, a low rate of distant metastasis and a favorable survival. Level of Evidence 4.

DOI: <https://doi.org/10.1002/lio2.160>

Posted at the Zurich Open Repository and Archive, University of Zurich

ZORA URL: <https://doi.org/10.5167/uzh-153159>

Journal Article

Published Version




The following work is licensed under a Creative Commons: Attribution-NonCommercial-NoDerivatives 4.0 International (CC BY-NC-ND 4.0) License.

Originally published at:

Vital, Domenic; Ikenberg, Kristian; Moch, Holger; Roessle, Matthias; Huber, Gerhard F (2018). The expression of the cancer testis antigen MAGE A4: A favorable prognostic biomarker in salivary gland carcinomas related to low tumor grading. *Laryngoscope Investigative Otolaryngology*, 3(3):182-190.

DOI: <https://doi.org/10.1002/lio2.160>

The Expression of the Cancer Testis Antigen MAGE A4: A Favorable Prognostic Biomarker in Salivary Gland Carcinomas Related to Low Tumor Grading

Domenic Vital, MD* ; Kristian Ikenberg, MD*; Holger Moch, MD; Matthias Roessle, MD[†];
Gerhard F. Huber, MD, MSc[†]

Background: Aim was to analyze the expression of different cancer testis antigens (CTA) and to assess its prognostic value in salivary gland carcinomas.

Methods: Patients with salivary gland carcinomas diagnosed 1994 to 2010 were included. Baseline characteristics, pathohistological, clinical, and outcome data were assessed. Tissue microarrays were constructed and immunohistochemistry for different CTA (NY-ESO1, NY-BR1, MAGE A1, MAGE A3, MAGE A4, MAGE C1/CT7, and MAGE C2/CT10) was performed. CTA expression was assessed and statistically correlated with pathological and outcome data.

Results: Expression rates of CTA in salivary gland tumors ranged from 0% to 40%. MAGE A4 expression was associated with a lower tumor grade tumor grading ($P = .017$), and a favorable recurrence-free ($P = .003$), disease-specific ($P = .046$) and overall survival ($P = .028$).

Conclusions: MAGE A4 is a highly significant prognostic marker in salivary gland carcinoma; its expression is associated with low-grade histology, a low rate of distant metastasis and a favorable survival.

Key Words: Cancer testis antigen, salivary gland carcinoma, prognostic marker, outcome, MAGE A4.

Level of Evidence: 4

INTRODUCTION

Cancer testis antigens (CTAs) are a family of more than 204 immunogenic proteins, which are expressed in various malignant tumors, but usually not in normal tissue except testis, placenta, or fetal tissues.^{1–3} Short peptide segments of CTAs are presented on the human leukocyte antigen (HLA) receptor and recognized by cytotoxic T lymphocytes, inducing cellular and humoral immune responses and tumor rejection.^{1–5}

The relevance of CTAs as prognostic biomarkers has been demonstrated in many malignant tumors such

as breast, lung, thyroid, and head and neck squamous cell carcinoma.^{1,6–8} In contrast, there are only few studies investigating the role of CTAs in salivary gland carcinomas.^{2–4} Most of these investigated the role of CTAs as diagnostic markers in a relatively small number of patients and did not focus on prognostic relevance of CTAs.^{2–4} Another study analyzed the promoting effect of the CTA XAGE-1b on proliferation and metastasis of adenoid cystic carcinoma (ACC) tumor cells in vitro and in a mouse model.⁹

Since salivary gland carcinomas and breast cancer show histopathological similarities and CTAs have been shown to have prognostic relevance with regard to the latter, we hypothesized the existence of a relationship between the expression of CTA and the prognosis in salivary gland carcinomas.¹⁰ Therefore, aim of this study was to investigate the expression of various CTAs in different salivary gland carcinomas. The latter could improve a future, patient-tailored treatment according to the predicted patterns of aggressiveness.

MATERIALS AND METHODS

Patients

The study protocol obtained approval by the local ethics committee (KEK-ZH-Nr. 2010-0206/0). All patients with malignant tumors of the salivary glands diagnosed and treated between January 1, 1994 and December 31, 2010 (17 years) were included in this study. Exclusion criteria were incomplete data sets and poor tissue quality or quantity to perform further analysis. All medical charts were retrospectively reviewed for the following parameters: age at initial diagnosis, sex, tumor

This is an open access article under the terms of the Creative Commons Attribution-NonCommercial-NoDerivs License, which permits use and distribution in any medium, provided the original work is properly cited, the use is non-commercial and no modifications or adaptations are made.

From the Department of Otorhinolaryngology, Head and Neck Surgery (D.V.); the Department of Pathology and Molecular Pathology (K.I., H.M.); University Hospital of Zurich, University of Zurich (M.R.), Zurich, Switzerland; the Institute of Pathology (M.R.), Kantonsspital Graubünden, Chur, Switzerland; and the the Department of Otorhinolaryngology, Head and Neck Surgery (G.F.H.), Kantonsspital St. Gallen, St. Gallen, Switzerland

Editor's Note: This Manuscript was accepted for publication 19 March 2018.

*shared first authorship

†shared last authorship

We would like to express our gratitude to Dr. Claudia Sandra Weber, MD, who contributed significantly to build up the clinical database of patients with salivary gland carcinomas.

Send correspondence to Gerhard F. Huber, Department of Otorhinolaryngology, Head and Neck Surgery, Kantonsspital St. Gallen, Rorschacher Strasse 95, CH-9007 St. Gallen, Switzerland. Email: gerhard.huber@kssg.ch

DOI: 10.1002/liv.2.160

entity, and localization, TNM classification, Union for International Cancer Control (UICC)/American Joint Committee on Cancer stages, tumor grading, resection margins, extracapsular spread of lymph node metastasis, perineural invasion, blood and lymphatic vessel invasion, recurrence and survival. The histopathological slides were all reviewed by an experienced head and neck pathologist (M.R.). Unfortunately, there is no commonly accepted grading system for the different tumor types, so we used the grading system according to Brandwein et al.¹¹ for mucoepidermoid carcinoma (MEC) and the grading system according to Szanto et al.¹² for acinic cell carcinoma (AcCC). All other subtypes were graded according to their similarity to their normal counterpart tissue, the grade of anaplasia and pleomorphism, the amount of vascular and perineural invasion, and their mitotic activity. Patients included in this study were treated surgically and with postoperative radiation therapy in case of T \geq 3, N \geq 2a, high-grade histology, close or positive margins, and/or extracapsular spread of lymph node metastasis. Recurrence-free survival (RFS) was defined as the length of time after primary treatment, in which a patient survived without any signs of cancer. Disease-specific survival (DSS) and overall survival (OS) were defined as the time period from the last day of therapy to death from disease or any cause, respectively. Posttreatment follow-up examinations were all performed at the Department of Otorhinolaryngology, Head and Neck Surgery, University Hospital of Zurich and consisted of clinical examinations and routine use of ultrasonography, MRI and/or PET-CT. The disease status and survival parameters of all patients were routinely documented in the patient chart. Standardized follow up time in patients with salivary gland carcinomas is 10 years.

Tissue Microarray Construction/Immunohistochemistry

Antibody staining protocols have been developed in our laboratory. Our scoring algorithms of all CTA have been used in more than 2500 malignant tumors and been reported in previous publications.^{13–22} We used sections of a previously described tissue microarray (TMA)²³ for this study. In brief, two core tissue biopsies (diameter, 0.6 mm; length, 3–4 mm) were taken from a morphologically representative region of interest of the paraffin “donor” blocks and arrayed precisely into a new “recipient” paraffin block using a stereomicroscope and the Beecher TMA instrument (Beecher Instruments, Sun Prairie, Wisconsin, U.S.A.).²⁴ The newly constructed blocks were cut into 3.0 μ m sections and used for further analysis.

CTA immunohistochemistry was performed on automated, biotin-free staining systems according to the manufacturers’ instructions as followed: NY-ESO1 (clone E978, mouse, monoclonal; dilution 1:10; Zymed Laboratories Inc., San Francisco, California, U.S.A.), NY-BR1 (clone NY-BR1, mouse, monoclonal, dilution 1:200; ThermoFisher Scientific, Waltham, Massachusetts, U.S.A.), MAGE-A4 (polyclonal antibody aa24–38, rabbit, dilution 1:50; Lifespan Biosciences Inc., Seattle, Washington, U.S.A.), MAGE-C1/CT7 (clone CT7–33, mouse, monoclonal, dilution 1:80; DAKO; Glostrup, Denmark) and MAGE-C2/CT10 (polyclonal antibody, rabbit, dilution 1:500; ProteinTech Group, Inc., Chicago, Illinois, U.S.A.) on Ventana Benchmark System (Ventana Medical Systems, Tucson, Arizona, U.S.A.), and MAGE-A1 (clone MA454, mouse, monoclonal, dilution 1:200; Abnova Corporation, Taipei, Taiwan) and MAGE-A3 (recombinant reverse chimeric antibody 21B4rc antibody, dilution 1:5000; CT Atlantic, Schlieren, Switzerland) on the Bond Max System (Leica, Mannheim, Germany). To ensure specificity, controls were included in all staining runs.

The percentage of positive cells (PP) was analyzed independently by two different authors (M.R. and D.V.), who were

TABLE I.
The Different CTA and the Fraction of Stained Cells in Salivary Gland Carcinomas.

	Stained cells (%)	
	Mean \pm SD	Median (min–max)
NY-ESO1	0.54 \pm 3.25	0 (0–37)
NY-BR1	1.33 \pm 9.81	0 (0–87)
MAGE A3	7.22 \pm 22.26	0 (0–99)
MAGE A1	1.80 \pm 10.89	0 (0–97)
MAGE C2/CT10	4.90 \pm 12.83	0 (0–84)
MAGE A4	3.84 \pm 11.92	0 (0–92)
MAGE C1/CT7	1.28 \pm 8.84	0 (0–86)

CTA = cancer testis antigen; max = maximum; min = minimum; SD = standard deviation.

both blinded for the pathoclinical and outcome data, by manual counting of cytoplasmic stained tumor cells and all tumor cells of a tissue core, respectively. PP for multiple cores from each patient was averaged and rounded to the nearest whole number. Patient-level averages were used in the analysis.

Statistics

Descriptive statistics were used. Statistical differences among baseline characteristics were assessed using analysis of variance (ANOVA) and chi-square tests. The cutoff point between positivity and negativity for the different CTAs was defined by receiver operator characteristics (ROC). The relationship between the CTA expression and the TNM classification, the UICC staging, the tumor grading, the presence of lymphatic vessel, blood vessel or perineural invasion, the presence of lymph node metastasis, extracapsular spread of lymph node metastasis, local recurrence and distant metastasis was analyzed using cross tabulation and chi-square test. Variables such as TNM, UICC, or tumor grading were used in its nondichotomized form. A Kaplan-Meier survival analysis with calculation of log rank statistics was performed to compare recurrence-free survival (RFS), DSS, and OS. Cox proportional hazard model was used to relate risk factors to RFS, DSS, and OS. SPSS statistics (IBM Corp; Armonk, New York, U.S.A.), version 20, was used for statistical analysis. *P*-values <.05 were considered statistically significant.

RESULTS

Altogether, 167 patients with malignant salivary gland tumors were identified. Mean age of these patients was 57.2 \pm 18.9 years (mean \pm standard deviation, range 8–95 years). Eighty-three patients were female (49.7%) and 84 were male (50.3%). Tumors were in the parotid gland in 118 cases (70.6%), in the submandibular gland in 18 cases (10.8%), in the sublingual gland in one case (0.6%), and in other/accessory salivary glands in 30 patients (18.0%). Due to missing data and/or inadequate tissue, 10 patients (6.0%) with malignant tumors of the salivary glands (7 with ACC, 2 with AcCC, and 1 with MEC) had to be excluded from further analysis. Mean follow-up was 68.9 months (95% CI 60.2–77.7 months, range 0–271 months).

The tumors of the remaining 157 patients (94.0%) had mean and median percentage of stained cells as

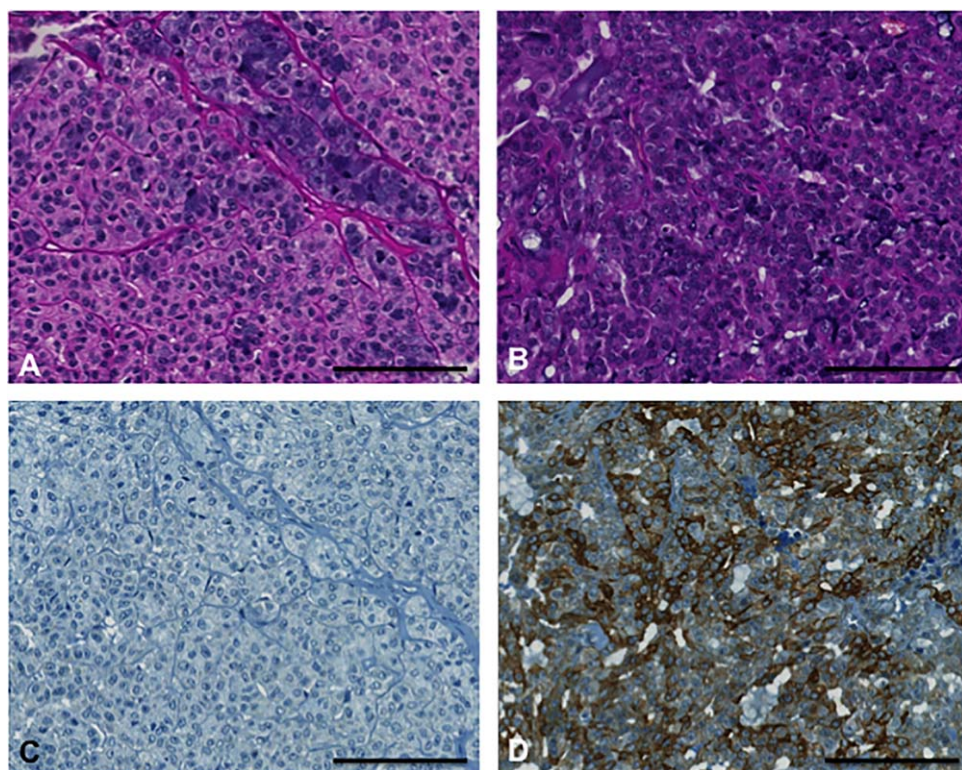

Fig. 1. Hematoxylin and eosin stains (A and B) and MAGE A4 immunohistochemical stains (C and D) of two different acinic cell carcinomas. The left one demonstrates MAGE A4 negativity and the right one positivity. Scale bar 100 μ m.

shown in Table I. ROC analysis was performed to assess the median's quality to serve as a "cutoff value", distinguishing between "positivity" and "negativity" for the different CTAs. Since the median of the percentage of stained cells was 0 and results were rounded to whole

numbers, the "cutoff value" was set to $\geq 1\%$ and any specific staining was considered to be significant. The expression of NY-ESO1, NY-BR1, MAGE-A1, MAGE-C2/CT10, MAGE-A4 (Fig. 1) and MAGE-C1/CT7 in relation to the different tumor entities is depicted in Table II.

TABLE II.
CTA Expression and the Different Entities of Salivary Gland Carcinomas.

	NY-ESO1	NY-BR1	MAGE A3	MAGE A1	MAGE C2/CT10	MAGE A4	MAGE C1/CT7
Acinic cell carcinoma, AcCC (n = 26)	2 (7.7%)	2 (7.7%)	3 (10.7%)	1 (3.6%)	9 (32.1%)	14 (50.0%)	0
Mucoepidermoid carcinoma, MEC (n = 35)	9 (25.7%)	0	4 (12.9%)	1 (2.9%)	11 (32.4%)	9 (25.7%)	2 (5.7%)
Adenoid cystic carcinoma, ACC (n = 29)	1 (3.5%)	1 (3.5%)	5 (17.3%)	1 (3.5%)	7 (24.1%)	3 (10.3%)	0
Polymorphous low-grade adenocarcinoma (n = 29)	0	0	0	0	2 (28.6%)	2 (28.6%)	0
Epithelial-myoepithelial carcinoma (n = 11)	1 (9.1%)	0	1 (9.1%)	0	5 (45.5%)	3 (27.2%)	0
Basal cell adenocarcinoma (n = 3)	1 (33.3%)	0	0	0	1 (33.3%)	1 (33.3%)	0
Cystadenocarcinoma (n = 1)	0	0	0	0	1 (100.0%)	1 (100.0%)	0
Oncocytic carcinoma (n = 2)	1 (50.0%)	0	0	0	0	1 (50.0%)	0
Salivary duct carcinoma (n = 10)	2 (20.0%)	0	2 (20.0%)	0	5 (50.0%)	1 (10.0%)	1 (10.0%)
Adenocarcinoma NOS (n = 12)	1 (8.3%)	0	1 (8.3%)	0	2 (16.7%)	5 (41.7%)	1 (8.3%)
Myoepithelial carcinoma (n = 2)	0	0	1 (50.0%)	1 (50.0%)	0	0	0
Carcinoma ex pleomorphic adenoma (n = 10)	2 (20.0%)	0	1 (10.0%)	0	3 (30.0%)	1 (10.0%)	1 (10.0%)
Carcinomsarcoma (n = 1)	0	0	0	0	0	0	0
Squamous cell carcinoma (n = 2)	0	0	1 (50.0%)	1 (50.0%)	0	0	0
Small cell carcinoma (n = 2)	0	0	1 (50.0%)	0	1 (50.0%)	0	0
Large cell carcinoma (n = 1)	0	0	0	0	0	0	1 (100.0%)
Lymphoepithelial carcinoma (n = 1)	0	0	0	0	0	0	0

CTA expression in salivary gland tissue was defined as $\geq 1\%$ of the cells with immunolabeling.
CTA = cancer testis antigen.

TABLE III.
Pathological Baseline Characteristics of Patients with Malignant Salivary Gland Tumors (n = 157).

Pathological characteristic	Number of patients (%)
T1	34 (21.6%)
T2	40 (25.5%)
T3	40 (25.5%)
T4a	20 (12.7%)
T4b	2 (1.3%)
Tx	21 (13.4%)
N0	64 (40.8%)
N1	6 (3.8%)
N2a	8 (5.1%)
N2b	27 (17.2%)
N2c	0
N3	0
Nx	52 (33.1%)
ECS	21 (13.4%)
M1	33 (21.0%)
G1	61 (38.8%)
G2	32 (20.4%)
G3	64 (40.8%)
Pn1	77 (49.0%)
L1	41 (26.1%)
V1	18 (11.5%)

ECS = extracapsular spread (of lymph node metastasis); G = histological grading; L = lymphatic vessel invasion; M = distant metastasis; N = lymph node metastasis; n/a = not available; Pn = perineural invasion; T = T-classification; V = blood vessel invasion.

While MAGE-C2/CT10 and MAGE-A4 were expressed in a relevant fraction of 20% to 40% of the analyzed salivary gland tumors, the prevalence was about half as much in NY-ESO1 and MAGE-A3 and only minimal in NY-BR1, MAGE-A1, and MAGE-C1/CT7.

The correlation of baseline characteristics and pathological data (Table III) of malignant salivary gland neoplasms with CTA expression revealed significant relationships with tumor grading for MAGE-A1 and -A4 (Table IV). While positivity for MAGE-A4 was

associated with a lower tumor grading ($P = .017$), expression of MAGE-A1 was present in tumors with high-grade histology ($P = .025$). Furthermore, the rate of distant metastasis was significantly higher in patients with negativity for MAGE-A4, compared with MAGE-A4 positive tumors ($P = .003$). For both CTAs (MAGE-A1 and -A4), no further correlations with pathological data or baseline characteristics were found, as well as for the other CTAs.

Overall mean estimated RFS was 121.2 months (95% CI 105.5–137.0 months), DSS 225.7 months (95% CI 208.5–242.9 months), and OS 174.0 months (95% CI 152.4–195.5 months). Both UICC stage and tumor grading had a highly significant impact on RFS (Fig. 2A, 2B), DSS (Fig. 3A, 3B), and OS (Fig. 4A, 4B). In line with the findings for MAGE-A4 stated above, patients with MAGE-A4 expression showed a significantly better RFS ($P = .003$, Fig. 5), DSS ($P = .046$, Fig. 6), and OS ($P = .028$, Fig. 7). Subgroup analysis among the different tumor entities could not attribute these findings to certain tumor types or find an overrepresentation of certain tumor types in the fraction of MAGE-A4 positive or negative tumors. Evaluation of RFS, DSS, and OS separately for each different tumor type did not reveal statistically significant results. Cox proportional hazard regression analysis identified UICC stage as an independent risk factor for RFS, DSS, and OS, hazard ratio (HR) 2.246, (95% CI 1.554–3.246), $P < .001$ for RFS; HR 3.273 (95% CI 1.362–7.868), $P = .008$ for DSS; HR 1.706 (95% CI 1.249–2.331), $P = .001$ for OS). Tumor grading and MAGE A4 status were not independent from each other (Table V).

Expression of MAGE-C1 and MAGE-A1 had an inverse effect on survival, resulting in a significantly worse OS ($P = .003$) and RFS ($P = .023$), respectively. The low number of MAGE-A1 and MAGE-C1 positive tumors made subgroup analysis nonfeasible. There were no further significant correlations of CTA expression with outcome parameters.

DISCUSSION

To our knowledge, this is the first study analyzing the value of CTAs in a large number of salivary gland

TABLE IV.
CTA Expression Versus Pathological Baseline Parameters (P -values).

	NY-ESO1	NY-BR1	MAGE A3	MAGE A1	MAGE C2/CT10	MAGE A4	MAGE C1/CT7
T	.721	.504	.587	.448	.552	.396	.272
G	.706	.432	.906	.025*	1.000	.017*	.087
Pn	.474	1.000	.638	.697	.394	.147	1.000
L	.786	.167	.596	.112	.700	.839	1.000
V	.473	.308	.473	1.000	1.000	.159	.141
N	.558	.560	.559	1.000	.838	.378	.078
ECS	.398	.488	.607	.488	1.000	1.000	1.000
M	.376	.112	.572	1.000	.094	.003*	.344

**Statistical significance $P < .05$ (Fisher's Exact and Chi-Square Test).

ECS = extracapsular spread (of lymph node metastasis); G = histological grading; L = lymphatic vessel invasion; M = distant metastasis; N = lymph node metastasis; Pn = perineural invasion; T = T-classification; V = blood vessel invasion.

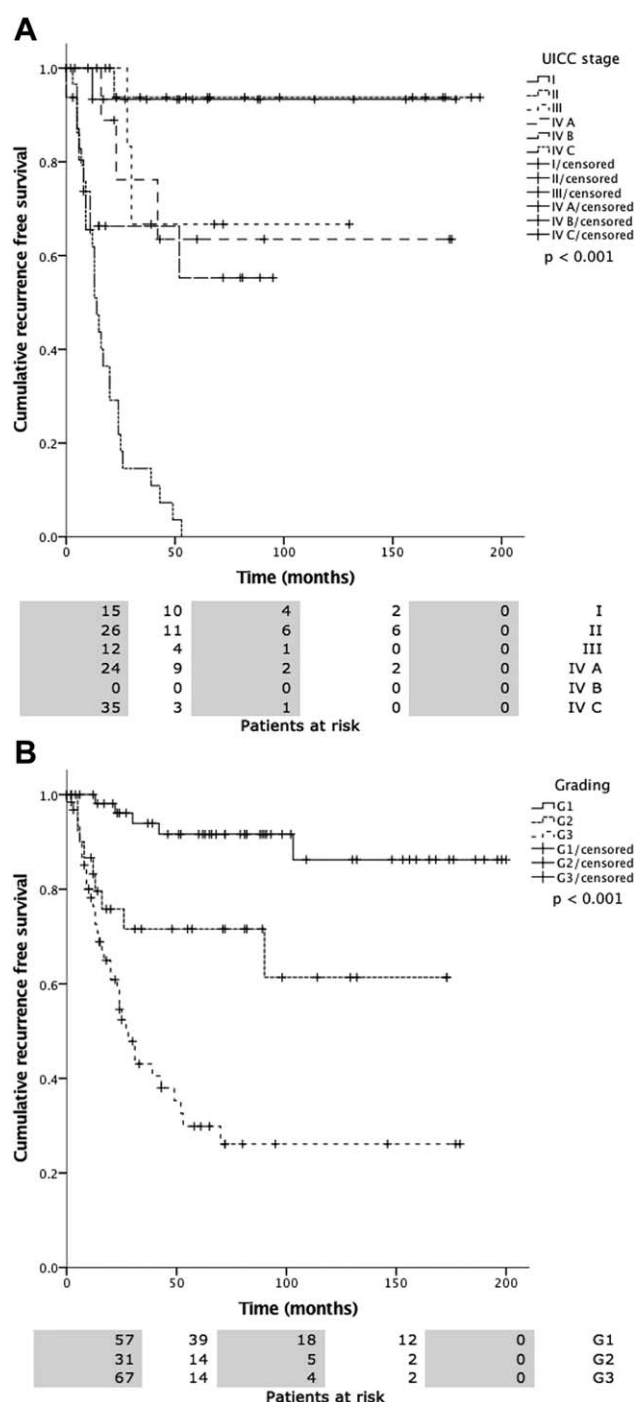

Fig. 2. 2A, 2B. Recurrence free survival (RFS) versus UICC stage (a) and tumor grading (b). Statistical analysis both revealed statistically significant differences ($P < .0001$).

carcinomas and the only study correlating CTAs expression with pathological data and outcome parameters. We report the following major findings:

- The prevalence of CTA expression in malignant salivary gland tumors is low to moderate and ranges from 0% to 40%.
- Expression of MAGE-A4 is associated with low-grade tumor histology and a favorable outcome. The negative prognostic

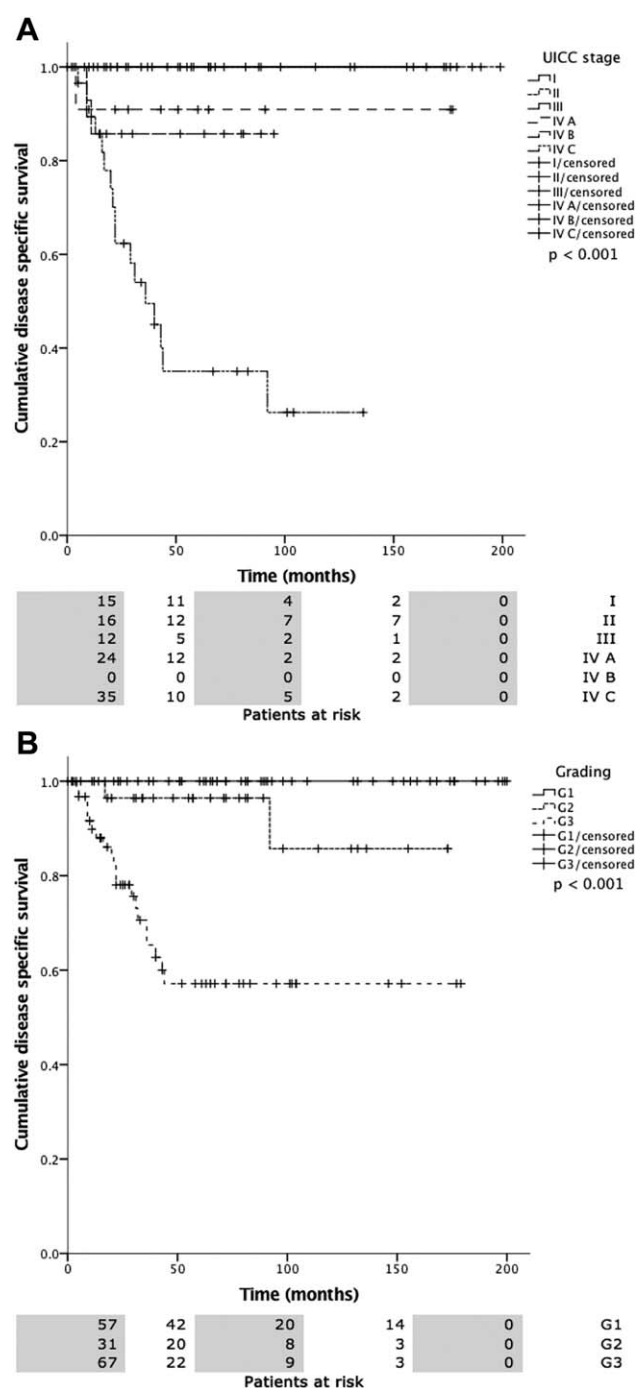

Fig. 3. 3A, 3B. Disease specific survival (DSS) versus UICC stage (a) and tumor grading (b). Statistical analysis both revealed statistically significant differences ($P < .0001$).

value of MAGE-C1 and MAGE-A1 has to be interpreted carefully since both biomarkers show low expression rates.

CTAs were reported to be highly specific for malignant tumors and silent in benign neoplasms and normal tissue.^{2,3,9,25} Therefore, authors suggested that CTAs might be useful in differential diagnosis of salivary gland tumors, eg, to distinguish ACC from pleomorphic adenoma (PA).² In 58 patients whose tissue was analyzed by Park et al.,² MAGE-A4 expression was detected

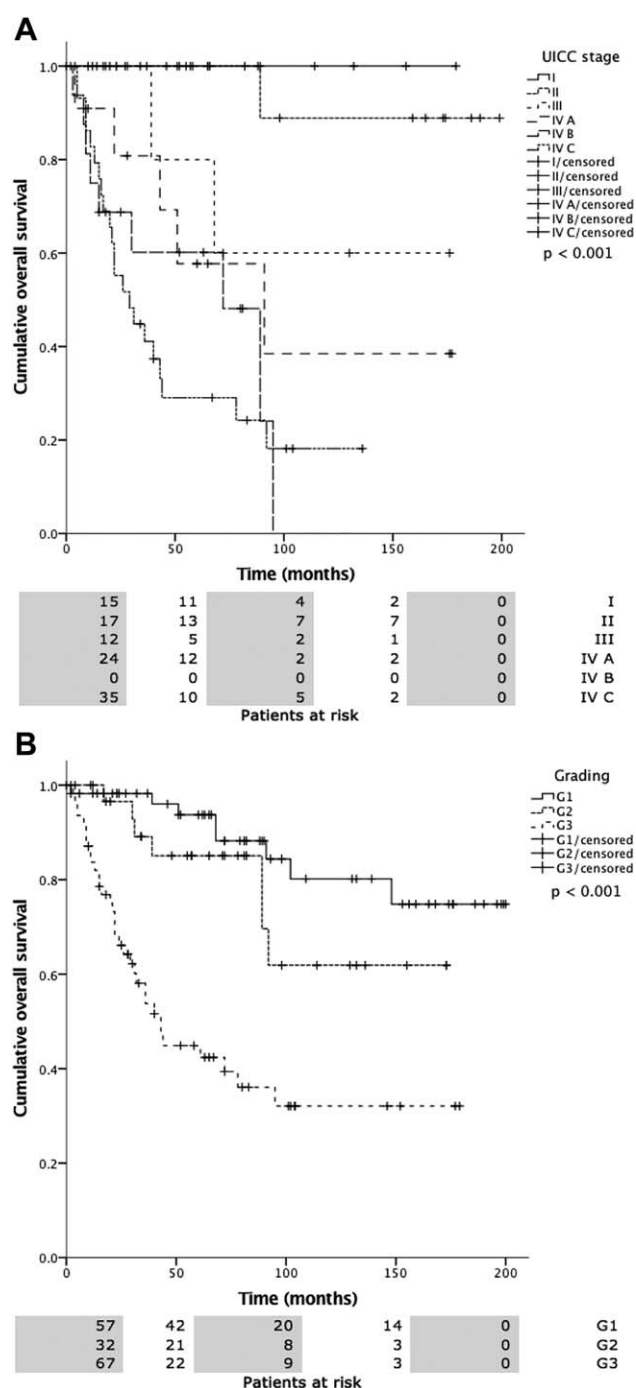

Fig. 4. 4A, 4B. Overall survival (OS) versus UICC stage (a) and tumor grading (b). Statistical analysis both revealed statistically significant differences ($P < .0001$).

in 94% of the patients with ACC and in only 3% of the patients with PA.² Liu et al.³ observed a prevalence of 50% and 61% for MAGE-A1 and MAGE-A3 expression, respectively, in their 18 patients with salivary gland carcinomas and no presence of CTAs in the 19 patients with nonmalignant salivary gland tissue. The group of Nagel et al.,⁴ on the other hand, observed low overall expression rates (12.5% for MAGE 1 and 8.75% for MAGE 3, respectively, in malignant salivary gland

tumors) and therefore concluded the usefulness of CTAs as diagnostic markers in salivary gland tumors to be low. Based on our data, we agree with the latter author's statement due to low to moderate expression rates.

CTA and especially overexpression of the MAGE A family is generally associated with advanced tumor stage, high-grade histology, and reduced survival.^{1,5,7,26–29} It is hypothesized that MAGE alters p53 function and inhibits DNA-damage induced apoptosis, resulting in tumor progression, treatment resistance, and worse outcome.^{1,7,27} However, in the context of salivary gland carcinomas, there is a lack of studies considering the correlation of CTA expression with pathological and outcome data. Only Liu et al.³ stated a potential relationship of MAGE-A1 and MAGE-A3 with poor differentiation and metastasis. In head and neck squamous cell carcinoma, overexpression of MAGE-A3 and MAGE-A4 was associated with poor survival, while MAGE-A1, MAGE-C1/CT7, MAGE-C2/CT10, and NY-ESO1 did not show any correlation with outcome.^{7,27,28}

A prognostic relevance could be attributed to three of the CTA, which were analyzed in our study: MAGE-A1, MAGE-C1, and MAGE-A4. The negative predictive role of MAGE-A1 and MAGE-C1 on survival, however, must be interpreted carefully since both CTA show low expression rates of 4.5% and 3.8%, respectively, in malignant salivary gland tumors. On the other hand, MAGE-A4 is expressed more frequently in better differentiated tumors. Subsequently, it is a positive prognostic factor, which is (independently of the tumor entity) associated with a favorable RFS, DSS, and OS. These findings, which are contrary to results of the groups mentioned above, could be explained by the results of Peikert et al.³⁰ and Nagao et al.³¹ These authors analyzed the role of MAGE-A4 in non-small cell lung cancer and hypothesized that it could function as tumor suppressor protein and induce apoptosis of tumor cells via the caspase pathway and p53-dependent and p53-independent mechanisms. It was furthermore observed that MAGE-A4 is able to inactivate the oncoprotein gankyrin,³¹ which has negative prognostic implications in tumors such as hepatocellular carcinoma, ovarian cancer, non-small cell lung cancer and sarcoma.^{31–34} Since our work did not include an analysis of the molecular pathways associated with CTA expression and the mechanisms stated above were not studied in salivary gland carcinomas, a comprehensive explanation of our findings is not possible at this point. Future studies should clarify the role of CTAs in salivary gland carcinomas, especially the function of MAGE-A1, MAGE-C1, and MAGE-A4.

The value of cancer testis antigens as diagnostic markers in salivary gland carcinomas is limited due to overall low to moderate expression rates. MAGE-A4, on the other hand, figures as a positive prognostic biomarker, which is associated with low-grade tumor histology, a low rate of distant metastasis and a favorable survival, and could improve a further, patient-tailored treatment according to the predicted patterns of aggressiveness. The molecular mechanisms of this surprising result, however, remain to be elucidated in detail and evaluated by further studies.

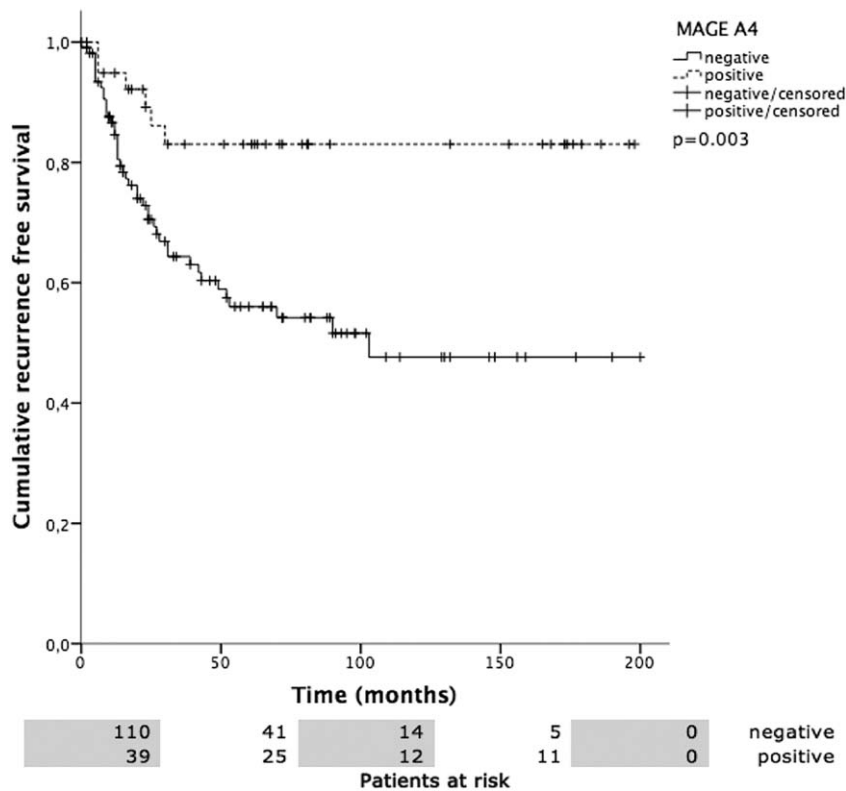

Fig. 5. Recurrence free survival (RFS) versus MAGE-A4 positivity. Patients with MAGE-A4 positivity showed a mean RFS of 167.5 ± 11.4 months, MAGE-A4 negative patients 112.2 ± 10.0 months ($P=.003$).

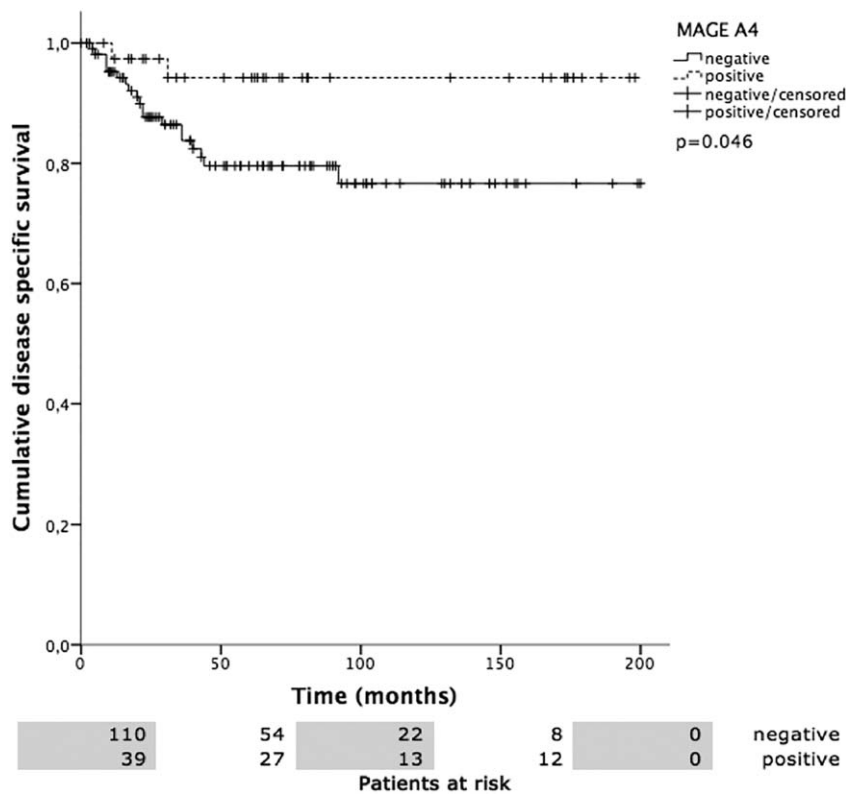

Fig. 6. MAGE-A4 positivity versus disease specific survival (DSS). DSS was 187.8 ± 7.0 months in MAGE-A4 positive and 160.8 ± 8.1 months in MAGE-A4 negative patients ($P=.046$).

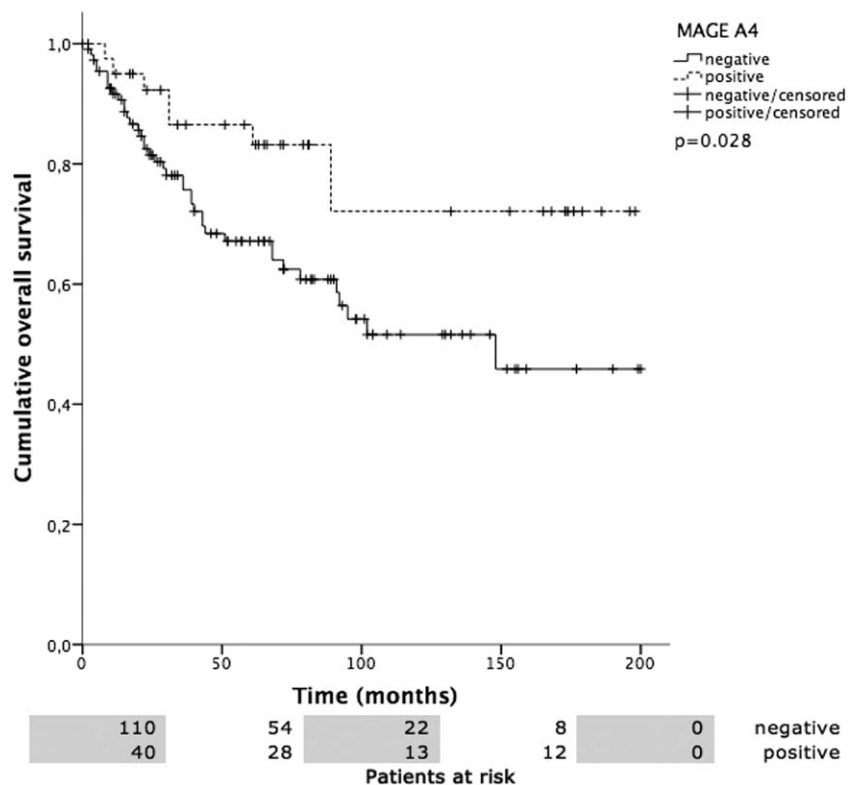

Fig. 7. MAGE-A4 versus overall survival (OS). OS was 157.5 ± 12.6 months in MAGE-A4 positive patients compared to 121.4 ± 9.3 months in negative patients ($P = .028$).

TABLE V.

Cox Proportional Hazard Regression Analysis for RFS, DSS, and OS in Relation to UICC Stage, Tumor Grading and MAGE A4 Status.

	Covariate	HR (95% CI)	P-value
RFS	UICC	2.246 (1.554–3.246)	<.001
	G	1.074 (0.567–2.036)	.827
	MAGE A4	0.867 (0.346–2.175)	.761
DSS	UICC	3.273 (1.362–7.868)	.008
	G	2.964 (0.663–13.252)	.155
	MAGE A4	1.424 (0.290–6.988)	.663
OS	UICC	1.706 (1.249–2.331)	.001
	G	1.570 (0.834–2.955)	.162
	MAGE A4	1.055 (0.403–2.758)	.914

P-value <.05 considered significant.

CI = confidence interval; DSS = disease specific survival; G = tumor grading; HR = hazard ratio; MAGE A4 = MAGE A4 status; OS = overall survival; RFS = recurrence free survival; UICC = UICC staging.

BIBLIOGRAPHY

- Li X, Hughes SC, Wevrick R. Evaluation of melanoma antigen (MAGE) gene expression in human cancers using The Cancer Genome Atlas. *Cancer Genet* 2015;208:25–34.
- Park JH, Do NY, Han SI, Lim SC. Usefulness of the melanoma antigen gene (MAGE) in making the differential diagnosis between pleomorphic adenoma and adenoid cystic carcinoma. *J Otolaryngol Head Neck Surg* 2012;41:20–29.
- Liu J, Wang G, Okutomi T, Chen Z. Expression of MAGE-A1 and MAGE-A3 genes in human salivary gland carcinomas. *Chin Med J (Engl)* 2003; 116:897–900.
- Nagel H, Laskawi R, Eiffert H, Schlott T. Analysis of the tumour suppressor genes, FHIT and WT-1, and the tumour rejection genes, BAGE, GAGE-1/2, HAGE, MAGE-1, and MAGE-3, in benign and malignant neoplasms of the salivary glands. *Mol Pathol* 2003;56:226–231.

- Bhan S, Chuang A, Negi SS, Glazer CA, Califano JA. MAGEA4 induces growth in normal oral keratinocytes by inhibiting growth arrest and apoptosis. *Oncol Rep* 2012;28:1498–1502.
- Zamuner FT, Karia BT, de Oliveira CZ, Santos CR, Carvalho AL, Vettore AL. A comprehensive expression analysis of cancer testis antigens in head and neck squamous cell carcinoma reveals MAGEA3/6 as a marker for recurrence. *Mol Cancer Ther* 2015;14:828–834.
- Laban S, Atanackovic D, Luetkens T, et al. Simultaneous cytoplasmic and nuclear protein expression of melanoma antigen-A family and NY-ESO-1 cancer-testis antigens represents an independent marker for poor survival in head and neck cancer. *Int J Cancer* 2014;135:1142–1152.
- Montoro JR, Mamede RC, Nader Serafini L, et al. Expression of cancer-testis antigens MAGE-A4 and MAGE-C1 in oral squamous cell carcinoma. *Head Neck* 2012;34:1123–1128.
- Zhou B, Li T, Liu Y, Zhu N. Promoting effects on the proliferation and metastasis of ACC tumor cell with XAGE-1b overexpression. *Oncol Rep* 2013;30:2323–2335.
- Triantafyllou A, Hunt JL, Devaney KO, Ferlito A. A perspective of comparative salivary and breast pathology. Part I: microstructural aspects, adaptations and cellular events. *Eur Arch Otorhinolaryngol* 2014;271: 647–663.
- Brandwein MS, Ferlito A, Bradley PJ, Hille JJ, Rinaldo A. Diagnosis and classification of salivary neoplasms: pathologic challenges and relevance to clinical outcomes. *Acta Otolaryngol* 2002;122:758–764.
- Szanto PA, Luna MA, Tortoledo ME, White RA. Histologic grading of adenoid cystic carcinoma of the salivary glands. *Cancer* 1984;54:1062–1069.
- Bode PK, Thielken A, Brandt S, et al. Cancer testis antigen expression in testicular germ cell tumorigenesis. *Mod Pathol* 2014;27:899–905.
- Zimmermann AK, Imig J, Klar A, et al. Expression of MAGE-C1/CT7 and selected cancer/testis antigens in ovarian borderline tumours and primary and recurrent ovarian carcinomas. *Virchows Arch* 2013;462:565–574.
- Curioni-Fontecedro A, Nuber N, Mihic-Probst D et al. Expression of MAGE-C1/CT7 and MAGE-C2/CT10 predicts lymph node metastasis in melanoma patients. *PLoS One* 2011;6:e21418.
- Nuber N, Curioni-Fontecedro A, Matter C, et al. Fine analysis of spontaneous MAGE-C1/CT7-specific immunity in melanoma patients. *Proc Natl Acad Sci U S A* 2010;107:15187–15192.
- Riener MO, Wild PJ, Soll C, et al. Frequent expression of the novel cancer testis antigen MAGE-C2/CT-10 in hepatocellular carcinoma. *Int J Cancer* 2009;124:352–357.
- Theurillat JP, Ingold F, Frei C, et al. NY-ESO-1 protein expression in primary breast carcinoma and metastases: correlation with CD8+ T-cell and CD79a+ plasmacytic/B-cell infiltration. *Int J Cancer* 2007;120: 2411–2417.
- Theurillat JP, Zurrer-Härdi U, Varga Z, et al. Distinct expression patterns of the immunogenic differentiation antigen NY-BR-1 in normal breast,

- testis and their malignant counterparts. *Int J Cancer* 2008;122:1585–1591.
20. Tinguely M, Jenni B, Knights A, et al. MAGE-C1/CT-7 expression in plasma cell myeloma: sub-cellular localization impacts on clinical outcome. *Cancer Sci* 2008;99:720–725.
 21. Varga Z, Theurillat JP, Filonenko V, et al. Preferential nuclear and cytoplasmic NY-BR-1 protein expression in primary breast cancer and lymph node metastases. *Clin Cancer Res* 2006;12:2745–2751.
 22. von Boehmer L, Keller L, Mortezavi A, et al. MAGE-C2/CT10 protein expression is an independent predictor of recurrence in prostate cancer. *PLoS One* 2011;6:e21366.
 23. Rössle M, Cathomas G, Bonapace L, et al. Interleukin-33 expression indicates a favorable prognosis in malignant salivary gland tumors. *Int J Surg Pathol* 2016;24:394–400.
 24. Storz-Schweizer M, Moch H. Tissue microarrays and biomarker validation. In: L C, DY Z, eds. *Molecular Genetic Pathology*. Bern: Humana Press, 2008:133–140.
 25. Piotti KC, Scognamiglio T, Chiu R, Chen YT. Expression of cancer/testis (CT) antigens in squamous cell carcinoma of the head and neck: evaluation as markers of squamous dysplasia. *Pathol Res Pract* 2013;209:721–726.
 26. Figueiredo DL, Mamede RC, Spagnoli GC, et al. High expression of cancer testis antigens MAGE-A, MAGE-C1/CT7, MAGE-C2/CT10, NY-ESO-1, and gage in advanced squamous cell carcinoma of the larynx. *Head Neck* 2011;33:702–707.
 27. Cuffel C, Rivals JP, Zaugg Y, et al. Pattern and clinical significance of cancer-testis gene expression in head and neck squamous cell carcinoma. *Int J Cancer* 2011;128:2625–2634.
 28. Ries J, Mollaoglu N, Vairaktaris E, Neukam FW, Nkenke E. Diagnostic and therapeutic relevance of NY-ESO-1 expression in oral squamous cell carcinoma. *Anticancer Res* 2009;29:5125–5130.
 29. Pastorcic-Grgic M, Sarcevic B, Dosen D, Juretic A, Spagnoli GC, Grgic M. Prognostic value of MAGE-A and NY-ESO-1 expression in pharyngeal cancer. *Head Neck* 2010;32:1178–1184.
 30. Peikert T, Specks U, Farver C, Erzurum SC, Comhair SA. Melanoma antigen A4 is expressed in non-small cell lung cancers and promotes apoptosis. *Cancer Res* 2006;66:4693–4700.
 31. Nagao T, Higashitsuji H, Nonoguchi K, et al. MAGE-A4 interacts with the liver oncoprotein gankyrin and suppresses its tumorigenic activity. *J Biol Chem* 2003;278:10668–10674.
 32. Wang WP, Yan XL, Li WM, et al. Clinicopathologic features and prognostic implications of Gankyrin protein expression in non-small cell lung cancer. *Pathol Res Pract* 2015;211:939–947.
 33. Chen J, Bai M, Ning C, et al. Gankyrin facilitates follicle-stimulating hormone-driven ovarian cancer cell proliferation through the PI3K/AKT/HIF-1 α /cyclin D1 pathway. *Oncogene* 2016;35:2506–2517.
 34. Hwang JA, Yang HM, Hong DP, et al. Gankyrin is a predictive and oncogenic factor in well-differentiated and dedifferentiated liposarcoma. *Oncotarget* 2014;5:9065–9078.