



**University of
Zurich**^{UZH}

**Zurich Open Repository and
Archive**

University of Zurich
University Library
Strickhofstrasse 39
CH-8057 Zurich
www.zora.uzh.ch

Year: 2018

Aggressive Rare T-cell Lymphomas with Manifestation in the Skin: A Monocentric Cross-sectional Case Study

Brüggen, Marie-Charlotte ; Kerl, Katrin ; Haralambieva, Eugenia ; Schanz, Urs ; Chang, Yun-Tsan ;
Ignatova, Desislava ; Dummer, Reinhard ; Cozzio, Antonio ; Hoetzenecker, Wolfram ; French, Lars E ;
Guenova, Emmanuella

Abstract: Rare T- or NK-cell lymphomas with cutaneous manifestation may display a highly aggressive clinical course and major diagnostic/therapeutic challenges. This report describes our experiences with different lymphomas of this rare category and the therapeutic options used. This retrospective, descriptive, monocentric, cross-sectional case study, identified 4 rare aggressive T-/NK-cell lymphomas with manifestation in the skin, which were diagnosed in a tertiary care centre over a period of 4 years. Two patients had an Epstein-Barr virus-associated extranodal NK/T-cell lymphoma and 2 patients had a primary cutaneous CD8+ aggressive epidermotropic cytotoxic T-cell lymphoma. Concomitant extracutaneous involvement was observed in 2 of all 4 patients. Two patients had fulminant disease progression and resistance to chemotherapy. Two patients underwent allogeneic haematopoietic stem cell transplantation, which resulted in one complete remission and one partial remission. This report emphasizes the importance of an early diagnostic work-up and a prompt aggressive therapeutic approach.

DOI: <https://doi.org/10.2340/00015555-2950>

Posted at the Zurich Open Repository and Archive, University of Zurich

ZORA URL: <https://doi.org/10.5167/uzh-153233>

Journal Article

Published Version

Originally published at:

Brüggen, Marie-Charlotte; Kerl, Katrin; Haralambieva, Eugenia; Schanz, Urs; Chang, Yun-Tsan; Ignatova, Desislava; Dummer, Reinhard; Cozzio, Antonio; Hoetzenecker, Wolfram; French, Lars E; Guenova, Emmanuella (2018). Aggressive Rare T-cell Lymphomas with Manifestation in the Skin: A Monocentric Cross-sectional Case Study. *Acta Dermato-Venereologica*, 98(9):835-841.

DOI: <https://doi.org/10.2340/00015555-2950>

Aggressive Rare T-cell Lymphomas with Manifestation in the Skin: A Monocentric Cross-sectional Case Study

Marie-Charlotte BRÜGGEN^{1,2}, Katrin KERL^{1,2}, Eugenia HARALAMBIEVA^{1,3}, Urs SCHANZ^{1,4}, Yun-Tsan CHANG^{1,2}, Desislava IGNATOVA^{1,2}, Reinhard DUMMER^{1,2}, Antonio COZZIO⁵, Wolfram HOETZENECKER^{1,2,6}, Lars E. FRENCH^{1,2} and Emmanuella GUENOVA^{1,2,5}

¹Faculty of Medicine, ²Department of Dermatology, ³Institute of Pathology, ⁴Center of Oncology and Hematology, University Hospital Zurich, Zurich, ⁵Department of Dermatology, Kantonsspital St Gallen, St Gallen, Switzerland, and ⁶Department of Dermatology, Kepler University Hospital, Linz, Austria

Rare T- or NK-cell lymphomas with cutaneous manifestation may display a highly aggressive clinical course and major diagnostic/therapeutic challenges. This report describes our experiences with different lymphomas of this rare category and the therapeutic options used. This retrospective, descriptive, monocentric, cross-sectional case study, identified 4 rare aggressive T-/NK-cell lymphomas with manifestation in the skin, which were diagnosed in a tertiary care centre over a period of 4 years. Two patients had an Epstein-Barr virus-associated extranodal NK/T-cell lymphoma and 2 patients had a primary cutaneous CD8⁺ aggressive epidermotropic cytotoxic T-cell lymphoma. Concomitant extracutaneous involvement was observed in 2 of all 4 patients. Two patients had fulminant disease progression and resistance to chemotherapy. Two patients underwent allogeneic haematopoietic stem cell transplantation, which resulted in one complete remission and one partial remission. This report emphasizes the importance of an early diagnostic work-up and a prompt aggressive therapeutic approach.

Key words: lymphoma; manifestation in the skin; ENKTL; PC-AETCL; allogeneic hematopoietic stem cell transplantation.

Accepted Apr 24, 2018; Epub ahead of print Apr 24, 2018

Acta Derm Venereol 2018; XX: XX-XX.

Corr: Emmanuella Guenova, Department of Dermatology, University Hospital Zurich, Gloriastrasse 31, CH-8091 Zurich, Switzerland. E-mail: emmanuella.guenova@usz.ch

Mature T- and NK-cell malignancies are rare. However, in the skin, approximately 75% of all cutaneous lymphoma are of T-cell (approximately 65%) and NK-cell (approximately 10%) origin (1–5). Most of the T-cell lymphomas manifesting in the skin are primary cutaneous, i.e. originating from cells with skin-homing capacity that either permanently resides in the skin or recirculates through the blood (6, 7). Skin manifestation occurs in rare cases as the first clinical appearance of peripheral T-cell lymphomas (8, 9).

The 2008 WHO classification, revised in 2016, recognizes extranodal NK/T-cell lymphoma (ENKTL) as one of the prototypes of virally associated Epstein-Barr virus (EBV)-positive T-cell or NK-cell lymphoma (9–12). ENKTL, nasal type affects adult individuals and is more

SIGNIFICANCE

Aggressive T-cell lymphomas with primary manifestation in the skin are rare and often harbour major diagnostic/therapeutic challenges. In this retrospective descriptive monocentric cross-sectional case study over a period of 4 years, we identified a total of 4 patients suffering from aggressive T-cell lymphomas with primary manifestation in the skin. This corresponded to <1% of all newly diagnosed cutaneous lymphoma cases. We observed an aggressive disease course in all our patients and disease progression and resistance to chemotherapy in two of them. Our report emphasizes the importance of an early extensive diagnostic work-up and a prompt aggressive therapeutic approach.

frequent in Asia, Mexico and South America, where it accounts for up to 6% of all cases of non-Hodgkin's lymphomas (13). Males are affected 2–3 times more often than females (14). ENKTL nasal type manifests mostly in the nasal/paranasal area and can further involve the skin, gastrointestinal tract and, in rare cases, the bone marrow (15). An extranasal manifestation of ENKTL is less common, resulting in the suggestion of some authors that, in most cases of extranasal ENKTL, an occult nasal involvement was missed on initial evaluation/staging (9, 16–18). The prototypic immunophenotype of ENKTL is CD2⁺CD56⁺. Surface CD3 and other common T-cell antigens (CD4, CD8, CD5) are usually negative with positivity for cytoplasmic CD3ε. Some tumours express α/β-T-cell receptor (α/β-TCR). γ/δ TCR expression has rarely been reported and molecular analysis only rarely detects a monoclonal rearrangement of the TCR gene (19). Overall patient survival and clinical features seem to be similar in T- and NK-cell phenotype ENKTL (20). Characteristically, EBV can be detected in almost all cases of ENKTL (21).

The prognosis of ENKTL depends on the disease stage. Disease manifestation outside the site of initial tumour manifestation is associated with poor prognosis (15). Elevated levels of lactate dehydrogenase and systemic symptoms of fever, malaise and weight loss are additional, independent poor prognostic factors (22).

Primary cutaneous CD8⁺ aggressive epidermotropic cytotoxic T-cell lymphoma (PC-AETCL) has been

recognized as a provisional entity in the 2016 revision of the WHO classification of lymphoid neoplasms (9, 12). CD8⁺ cytotoxic T lymphocytes with pronounced epidermotropism and an aggressive clinical course are hallmarks of this lymphoma entity. The tumour affects adult individuals, but a case of primary cutaneous CD8⁺ PC-AETCL in a child has been reported (23). The prototypic immunophenotype of this lymphoma entity is CD3⁺/CD4⁻/CD8⁺ with monoclonal rearrangement of the TCR gene. Tumour cells express cytotoxic molecules (TIA-1⁺, granzyme B⁺) and the α/β -TCR. NK cell markers (CD56) and γ/δ TCR are not expressed, and EBV is not detectable, in neoplastic cells. In some cases, expression of pan-T-cell-markers may be lost (24). The estimated 5-year survival of patients with PC-AETCL is 0%.

Other rare types of aggressive NK/T-cell lymphomas that can primarily manifest in the skin include angioimmunoblastic T-cell lymphoma, primary cutaneous γ/δ T-cell lymphoma and severe hydroa vacciniforme-like T-cell lymphoma (a sub-entity in the group of hydroa vacciniforme-like lymphoproliferative disease) (25–27).

The diagnostic and therapeutic handling of these rare aggressive cutaneous T- and NK-cell lymphomas represents a major hurdle in clinical practice. The aim of this report is to describe our experiences with different lymphoma cases of this category, emphasizing their very particular clinical features and/or therapeutic approaches.

METHODS

For this retrospective, descriptive, monocentric, cross-sectional case study, a comprehensive search of the patients' data repository of a tertiary care centre covering a population of approximately 1.6 million people (University Hospital Zurich: approximately 1.5 million; Kantonsspital St Gallen: approximately 0.1 million) was performed for the period between 1 January 2013 and 1 January

2017. All identified patients with aggressive rare T-cell lymphomas with primary manifestation in the skin (definition according to the International Classification of Diseases, Tenth Revision code C84.4) were included in the study. We identified a total of 4 individuals with aggressive rare T-cell lymphomas with primary manifestation in the skin.

RESULTS AND CLINICAL REPORTS

Between 1 January 2013 and 1 January 2017 a total of 53 cutaneous T-cell lymphomas were diagnosed at our tertiary cutaneous lymphoma centre, which covers a population of approximately 1.6 million people (incidence: 0.83 per 100,000 person-years). Four of these were aggressive rare T-cell lymphomas with primary manifestation in the skin, thus accounting for <1% of all newly diagnosed cutaneous T-cell lymphomas. The following 4 aggressive rare T-cell lymphomas with primary manifestation in the skin were identified (**Table I**): (i) EBV-associated ENKTL nasal type with γ/δ TCR expression; (ii) EBV-associated extranasal ENKTL; (iii) PC-AETCL with an aberrant phenotype; and (iv) PC-AETCL. The mean age of the patients was 67.75 years (ranging from 51 to 87 years). Three out of 4 patients were female, 1 was male. The mean time from the first clinical symptoms to final diagnosis was 5.75 months (range 2–12 months). All patients had an initial skin manifestation, with a concomitant extracutaneous involvement of the spine, bone marrow and/or lymph nodes in 2 out of 4 cases.

In 2 of the patients, fulminant disease progression and resistance to chemotherapy led to the patients' death 64 and 93 days after diagnosis, respectively. In 2 of the patients, allogeneic haematopoietic stem cell transplantation (HSCT) resulted in complete/partial remission for 9 months and 18 months followed by a relapse. Apart from mild mixed acute and chronic graft-versus-host-disease

Table I. Patient characteristics and disease courses

	Case 1	Case 2	Case 3	Case 4
Demographics				
Age at diagnosis, years	87	51	69	56
Mean: 67.75 years (51–87)				
Sex	F	F	F	M
Diagnostic details				
Diagnosis	Nasal-type EBER+ENKTL	Extranasal EBER+ ENKTL	PC-AETCL, aberrant phenotype	PC-AETCL
Time to diagnosis (months)	2	2.5	3	4
Systemic involvement	Palatine tonsil, left mandible, spine	No	No	Bone marrow, lymph nodes
Treatments				
Treatment 1	None	Radiation therapy (6×20 Gy)	Class IV corticosteroids disinfectants	R-CHOEP
Treatment 2		MTX s.c. (15 mg/week)	Bexarotene (300 mg/day)	Allogeneic HSCT (HLA-identical)
		Interferon (3×3 million I.U.)	MTX (20 mg/week)	
		Radiotherapy	Radiotherapy	
Treatment 3		MTX/Asp/Dexa	Caelyx (20 mg/m ²)	
Treatment 4		SMILE (with Pep-Arg)		
Treatment 5		Allogeneic HSCT		
Current status	Death from progress	Death from progress	Death from sepsis	Death from progress and sepsis
Time after diagnosis, days	64	704	93	599

EBER: Epstein-barr virus-encoded small nuclear RNA; ENKTL: extranodal NK/T-cell lymphoma; PC-AETCL: primary cutaneous CD8⁺ aggressive epidermotropic cytotoxic T-cell lymphoma; HLA: human leukocyte antigen; SMILE: ; s.c.: subcutaneous; MTX/Asp/Dexa: ; I.U.: international units; MTX: methotrexate; HSCT: hematopoietic stem cell transplantation; R-CHOEP: rituximab, cyclophosphamide, doxorubicin, vincristine, etoposide, dexamethasone.

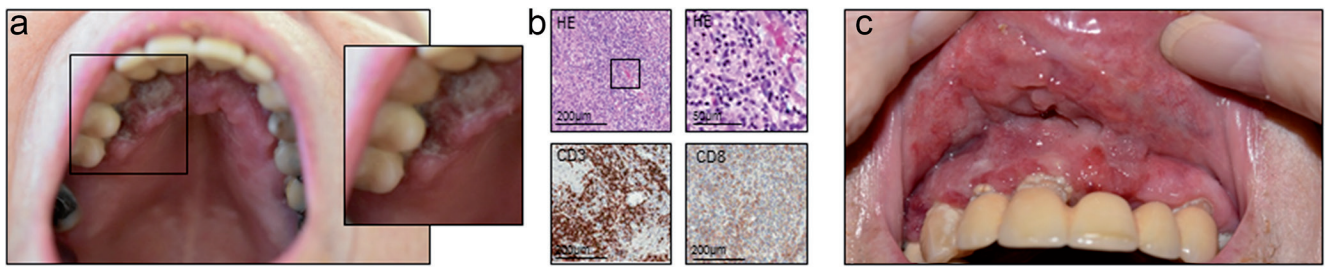

Fig. 1. Case 1. (A) Initial clinical presentation. (B) Immunohistopathological features (HE: haematoxylin and eosin) and expression of immunophenotypical markers. (C) Clinical presentation after 3 weeks.

(GVHD) in one of the patients, no serious transplantation-related complications have occurred.

Case 1

An 87-year-old woman presented with necrotizing gingivitis of unknown origin. She reported an approximately 2-month history of painful oral aphthous stomatitis and gingival bleeding. Initial treatment with disinfecting rinsing agents (for aphthous stomatitis) remained ineffective. Clinical examination (**Fig. 1a**) revealed a solitary greyish, infiltrated and ulcerated plaque on the upper palate and multiple enoral small aphthous ulcerations. An enoral biopsy was performed (**Fig. 1b**), which showed a CD3⁺/CD2⁺, cytotoxic (perforin⁺/granzyme B⁺/TIA1⁺/TdT⁺), highly proliferative infiltrate. The cells exhibited partial (30%) co-expression of CD30 and CD56, but were completely negative for CD4, CD8, CD5 and CD7. TCR γ/δ gamma (but not TCR- β -F1) and EBV-encoded small nuclear RNA (EBER) was found on/in the tumoural cells, thus allowing us to diagnose an EBV-associated

ENKTL nasal type with γ/δ TCR expression. Positron emission tomography-computed tomography (PET-CT) showed multiple metabolically active focuses and bone lesions (spine).

Because of the aberrant CD30 expression, we aimed for systemic treatment with brentuximab-vedotin, an antibody-drug conjugate of an anti-CD30 monoclonal antibody and the proapoptotic anti-tubulin agent monomethyl auristatin E (28–30). However, the patient declined any lymphoma-specific intervention, and died from disease progression (**Fig. 1c**) and sepsis 64 day after diagnosis.

Case 2

A 51-year-old woman presented with a corticosteroid-resistant nodule on her right lower leg. The patient was otherwise asymptomatic and related the nodule to a mosquito bite received a few weeks earlier. Clinical examination (**Fig. 2a**) showed a solitary erythematous subcutaneous nodule on the right calf, which was firm

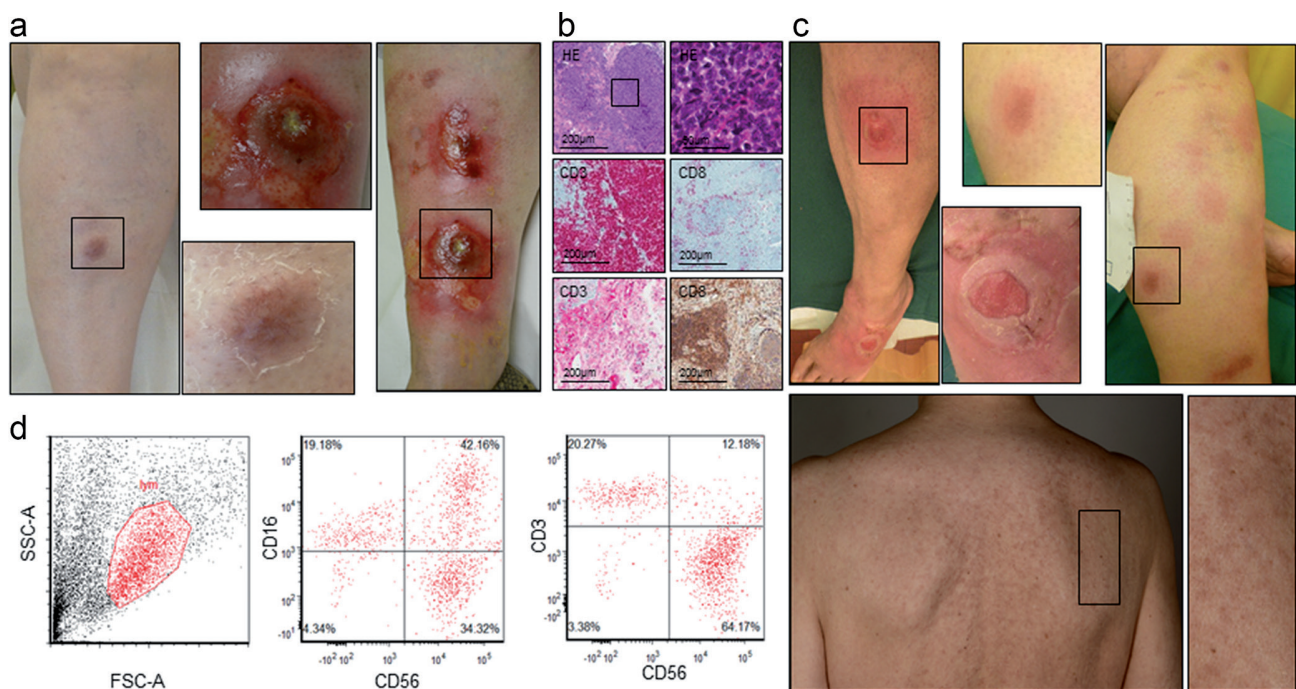

Fig. 2. Case 2. (A) Initial clinical presentation. (B) Immunohistopathological features (HE: haematoxylin and eosin) and expression of immunophenotypical markers. (C) Clinical presentation after 2.5 years (left), lichenoid features of cutaneous graft-versus-host disease.

and painful on palpation. There was no additional cutaneous involvement and no lymphadenopathy.

Skin biopsy (Fig. 2b) revealed a small-to-medium-sized pleomorphic, highly proliferative CD3⁺/CD2⁺ T-cell population with CD8 expression in approximately 30% of all T cells. Skin flow cytometry (Fig. 2d) demonstrated a clearly defined CD16⁺/CD56⁺ NK-cell population. Molecular analysis did not detect any clonal rearrangement of the TCR, immunohistochemistry was negative for TCR γ/δ or β -F1 (TCR α/β) and EBV *in situ* hybridization was highly positive. PET-CT excluded nasal involvement and systemic dissemination, confirming our diagnosis of an extranasal EBV⁺ ENKTL.

Following initially successful radiation therapy (6×20 Gy), a local relapse occurred (Fig. 2a). Our subsequent therapeutic approaches with combined methotrexate/interferon/percutaneous radiotherapy and methotrexate/asparaginase/dexamethasone remained ineffective. Following 2 cycles of SMILE chemotherapy (dexamethasone, methotrexate, ifosfamide, Peg-asparaginase, and etoposide) and an allogeneic HSCT with reduced intensity conditioning, the patient achieved a partial remission, accompanied by an acute and, subsequently, chronic cutaneous GVHD (superficial sclerosis, lichenoid oral involvement). The patient remained relapse-free for 18 months (Fig. 2c) before a massive pericardial effusion with tumour cells occurred and she died from progressive disease.

Case 3

A 69-year-old woman presented with newly developed generalized ulcerations and pruritus. The patient reported

a 3-month history of weight loss and night sweats. Multiple sharply demarcated targetoid erythematous patches and plaques were found on the trunk and extremities, most of them centrally ulcerated, and painful upon palpation (Fig. 3a). Mucosal sites were not involved.

Skin biopsy (Fig. 3b) revealed a prominent lymphocytic infiltrate exhibiting an aberrant cytotoxic phenotype. The tumour cells were negative for CD3, CD4, CD30, CD7 and CD56, and EBV (EBER1) with low CD8, but high expression of the cytotoxic molecules perforin and granzyme B. TCR genotyping revealed 2 clonal fragments (201/202bp and 204/205bp). Chromosomal translocation analysis was unremarkable. A PC-AETCL was diagnosed with an aberrant immune phenotype and partial loss of CD8 expression. Examination of the peripheral blood and the bone marrow showed no abnormalities, and a total body CT further excluded extracutaneous organ involvement (Fig. 3d). Skin-directed treatment with class IV topical corticosteroids, polidocanol and disinfectant baths remained ineffective. Administration of bexarotene (300 mg/d) and methotrexate (20 mg/week) combined with local radiotherapy resulted in partial healing of the lesions. Two months later, the patient developed generalized painful, centrally necrotic plaques (Fig. 3c) with high metabolic activity in PET-CT. Following 1 cycle of chemotherapy with pegylated liposomal doxorubicin (20 mg/m²), her condition deteriorated and she developed new ulcerating lesions, extensive oral candidiasis, fever, leukocytopenia and hyperchromic macrocytic anaemia. The patient died from a skin infection with *S. aureus* and subsequent sepsis 93 days after the initial diagnosis of PC-AETCL.

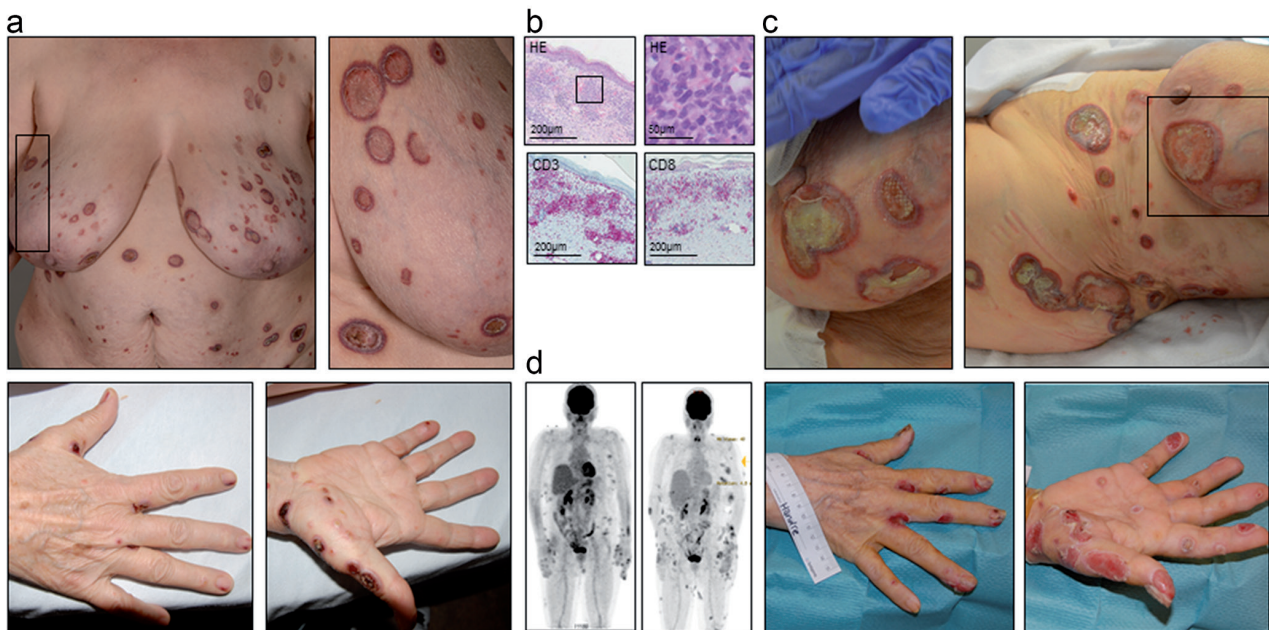

Fig. 3. Case 3. (A) Initial clinical presentation. (B) Immunohistopathological features (HE: haematoxylin and eosin) and expression of immunophenotypical markers. (C) Clinical presentation after 3 months. (D) Positron emission tomography-computed tomography (PET-CT) at initial staging and 3.5 months after diagnosis.

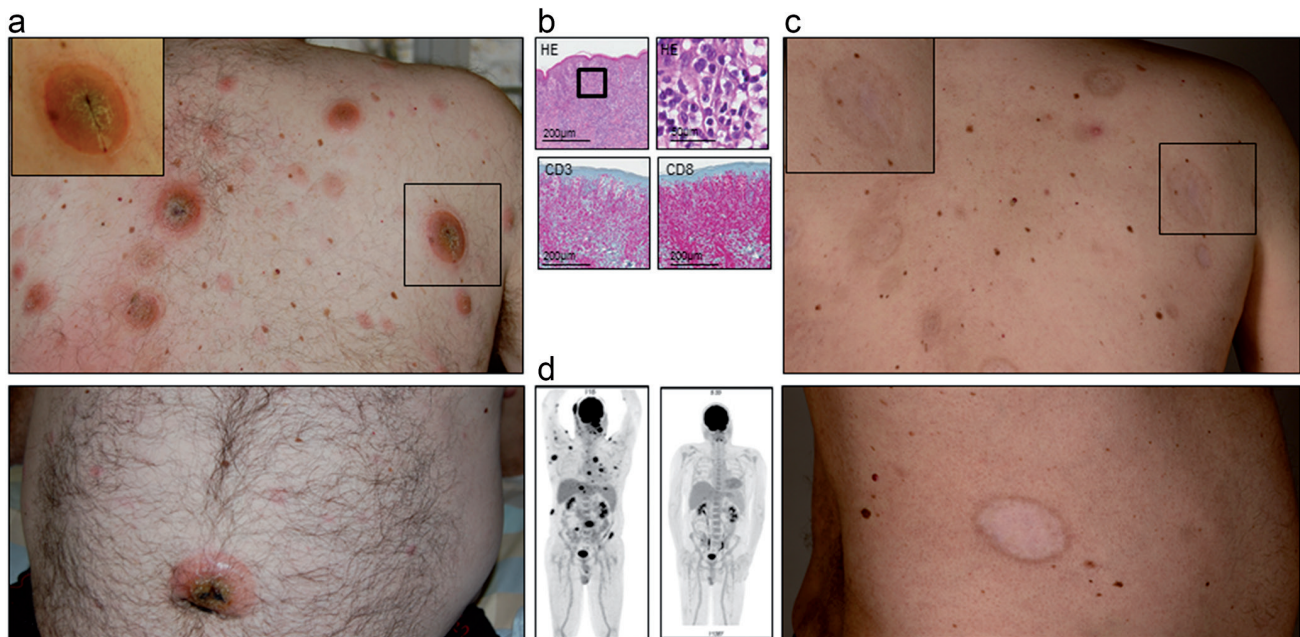

Fig. 4. Case 4. (A) Initial clinical presentation. (B) Immunohistopathological features (HE: haematoxylin and eosin) and expression of immunophenotypical markers. (C) Clinical presentation after 4 months. (D) Positron emission tomography–computed tomography (PET-CT) at initial staging and after 6 months following haematopoietic stem cell transplantation.

Case 4

A 56-year-old man presented with disseminated ulcerating skin nodules, oral necrotic ulcerations and axillary and cervical lymphadenopathy. The oral ulcerations had appeared 4 months earlier and had been treated unsuccessfully with disinfecting solution. The lesions on the trunk and extremities had developed approximately 1 month later (Fig. 4a). In addition, the patient had a 2-week history of decreased appetite, weight loss and night sweats. The detailed medical history revealed chronic lymphocytic leukaemia followed up with watchful waiting during the last 6 years. Clinical examination (Fig. 4a) revealed disseminated, painful, centrally ulcerating nodular lesions (up to 5 cm in size), one large oral necrotic plaque and generalized lymphadenopathy.

A skin biopsy (Fig. 4b) revealed a CD3⁺/CD8⁺/CD4⁺/TCRβ⁺F1⁺ proliferative infiltrate of small atypical lymphocytes accumulating in the perivascular and periadnexal areas. Molecular analysis demonstrated a clonal rearrangement of the TCR. PET-CT (Fig. 4d) revealed multiple metabolically active cutaneous and subcutaneous lesions and generalized lymphadenopathy. Histology confirmed further T-cell lymphoma involvement in the lymph nodes and in the bone marrow. The patient was diagnosed with a PC-AETCL as a composite lymphoma with B-cell chronic lymphocytic leukemia (CLL) and initiated treatment with R-CHOEP (rituximab, cyclophosphamide, doxorubicin, vincristine, etoposide and dexamethasone). After 6 cycles, the patient achieved complete remission, which allowed for a reduced conditioning regimen (fludarabine 30 mg/m², busulfan 4×1

mg/kg and ATG 10 mg/kg), and an allogeneic HSCT of a human leukocyte antigen (HLA)-identical donor (the patient's brother). The first 9 months of follow-up were uneventful (Fig. 4c, d). Afterwards, the CLL relapsed and the patient developed a spontaneous bacterial peritonitis with a septic shock and died.

DISCUSSION

This monocentric cross-sectional case study aimed to summarize our experience with aggressive rare T-cell lymphomas with skin manifestation. In 4 consecutive years, we observed 4 cases: 2 with ENKTL and 2 with PC-AETCL. All cases harboured major diagnostic and therapeutic challenges.

The particular oral manifestation of the ENKTL (case number 1) and the PC-AETCL (case number 4) led to a significant diagnostic and therapeutic delay. In contrast, the cutaneous ENKTL nodule (case number 2) and the fulminant skin ulcerations of the PC-AETCL (case number 3) were clinically much more suggestive of lymphoma and thus immediately biopsied (31). This emphasizes the importance of a rapid histological examination on encountering treatment-refractory oral lesions.

Treatment modalities for ENKTL include radiotherapy, chemotherapy, or a combination of both (32). L-asparaginase has shown good *in vitro* anti-NK-cell lymphoma activity, and the introduction of chemotherapeutic regimens including L-asparaginase has improved the outcome of ENKTL (32). Allogeneic HSCT is reserved for patients with relapsed/refractory disease; in a cohort of 18 patients, allogeneic HSCT resulted in a 5-year-

progression-free survival of 57% (33). Our patient with ENKTL (case 2) achieved and maintained remission for approximately 18 months.

In terms of therapy with the anti-CD30 brentuximab vedotin, the significance of CD30 expression in ENKTL is still under debate. While Feng et al. found that CD30 expression (observed in 47.3% of a cohort of 91 patients) did not correlate with clinicopathological or prognostic features (34), Wang et al. reported an association with shorter overall and progression-free survival (35). The use of the anti-CD30 brentuximab vedotin has resulted in complete remission in 2 cases reported so far (28, 30).

PC-AETCLs constitute a rare, poorly characterized subgroup of cutaneous lymphoma and are, according to the 2016 WHO classification, still considered as a provisional entity (9). A recent analysis of data from 34 patients with PC-AETCL confirms poor prognosis, with a 5-year survival rate of 32% and a median survival of only 12 months (36). Autologous/allogeneic HSCT has shown promising results in several recently published cases (36, 37). One of our 2 PC-AETCL patients (case number 3) did not respond well to treatment with bexarotene, methotrexate, local radiotherapy and pegylated liposomal doxorubicin and died of progressive disease and sepsis. Our second patient with PC-AETCL (case number 4) achieved a remission of at least 9 months after R-CHOEP and allogeneic HSCT.

In conclusion, our experience with rare ENKTL and PC-AETCL emphasizes the importance of an early extensive diagnostic work-up and prompt aggressive therapeutic approach including allogeneic HSCT.

ACKNOWLEDGEMENTS

This study was supported by the Helmut Horten Stiftung (to E.G.), the Promedica Stiftung (1406/M and 1412/M to E.G.), the Krebsliga Schweiz (KFS-4243-08-2017 to E.G.), the Forschungskredit of the University of Zurich (FK-15-040 to W.H. and FK-17-023 to Y.T.C.), the Jubiläumsstiftung von SwissLife (to E. G.) and the Hochspezialisierte Medizin Schwerpunkt Immunologie (HSM-2 Immunologie to W.H.) Schweiz. The funders had no role in the study design, data collection and analysis, decision to publish, or preparation of the manuscript.

The authors have no conflicts of interest to declare.

REFERENCES

1. Bouaziz JD, Bastuji-Garin S, Poszepczynska-Guigne E, Wechsler J, Bagot M. Relative frequency and survival of patients with primary cutaneous lymphomas: data from a single-centre study of 203 patients. *Br J Dermatol* 2006; 154: 1206–1207.
2. Bradford PT, Devesa SS, Anderson WF, Toro JR. Cutaneous lymphoma incidence patterns in the United States: a population-based study of 3884 cases. *Blood* 2009; 113: 5064–5073.
3. Dores GM, Anderson WF, Devesa SS. Cutaneous lymphomas reported to the National Cancer Institute's surveillance, epidemiology, and end results program: applying the new WHO-European Organisation for Research and Treatment of Cancer classification system. *J Clin Oncol* 2005; 23: 7246–7248.
4. Eder J, Kern A, Moser J, Kitzwogger M, Sedivy R, Trautinger F. Frequency of primary cutaneous lymphoma variants in Austria: retrospective data from a dermatology referral centre between 2006 and 2013. *J Eur Acad Dermatol Venereol* 2015; 29: 1517–1523.
5. Jenni D, Karpova MB, Seifert B, Golling P, Cozzio A, Kempf W, et al. Primary cutaneous lymphoma: two-decade comparison in a population of 263 cases from a Swiss tertiary referral centre. *Br J Dermatol* 2011; 164: 1071–1077.
6. Campbell JJ, Clark RA, Watanabe R, Kupper TS. Sezary syndrome and mycosis fungoides arise from distinct T-cell subsets: a biologic rationale for their distinct clinical behaviors. *Blood* 2010; 116: 767–771.
7. DeSimone JA, Sodha P, Ignatova D, Dummer R, Cozzio A, Guenova E. Recent advances in primary cutaneous T-cell lymphoma. *Curr Opin Oncol* 2015; 27: 128–133.
8. Mangold AR, Thompson AK, Davis MD, Saulite I, Cozzio A, Guenova E, et al. Early clinical manifestations of Sezary syndrome: a multicenter retrospective cohort study. *J Am Acad Dermatol* 2017; 77: 719–727.
9. Swerdlow SH, Campo E, Pileri SA, Harris NL, Stein H, Siebert R, et al. The 2016 revision of the World Health Organization classification of lymphoid neoplasms. *Blood* 2016; 127: 2375–2390.
10. Swerdlow SH, Campo E, Harris NL, Jaffe ES, Pileri SA, Stein H, et al. World Health Organization classification of tumors of haematopoietic and lymphoid tissues. 4th edn. Lyon: IARC; 2008.
11. Willemze R, Jaffe ES, Burg G, Cerroni L, Berti E, Swerdlow SH, et al. WHO-EORTC classification for cutaneous lymphomas. *Blood* 2005; 105: 3768–3785.
12. Swerdlow SH, Campo E, Harris NL, Jaffe ES, Pileri SA, Stein H, et al. World Health Organization classification of tumours of haematopoietic and lymphoid tissues, revised 4th edition. Lyon: IARC; 2017.
13. Linke-Serinsoz E, Fend F, Quintanilla-Martinez L. Human immunodeficiency virus (HIV) and Epstein-Barr virus (EBV) related lymphomas, pathology view point. *Semin Diagn Pathol* 2017; 34: 352–363.
14. Vose J, Armitage J, Weisenburger D, International TCLP. International peripheral T-cell and natural killer/T-cell lymphoma study: pathology findings and clinical outcomes. *J Clin Oncol* 2008; 26: 4124–4130.
15. Suzuki R. Pathogenesis and treatment of extranodal natural killer/T-cell lymphoma. *Semin Hematol* 2014; 51: 42–51.
16. Jhuang JY, Chang ST, Weng SF, Pan ST, Chu PY, Hsieh PP, et al. Extranodal natural killer/T-cell lymphoma, nasal type in Taiwan: a relatively higher frequency of T-cell lineage and poor survival for extranasal tumors. *Hum Pathol* 2015; 46: 313–321.
17. Shet T, Suryawanshi P, Epari S, Sengar M, Rangarajan V, Menon H, et al. Extranodal natural killer/T cell lymphomas with extranasal disease in non-endemic regions are disseminated or have nasal primary: a study of 84 cases from India. *Leuk Lymphoma* 2014; 55: 2748–2753.
18. Guenova E, Ghoreschi K, Hotzenecker W, Mailhammer R, Weindl G, Sauer K, et al. Systemic IL-4 therapy abrogates IL-23 secretion and Th17 responses in psoriasis. *Exp Dermatol* 2009; 18: 293.
19. Kato S, Asano N, Miyata-Takata T, Takata K, Elsayed AA, Satou A, et al. T-cell receptor (TCR) phenotype of nodal Epstein-Barr virus (EBV)-positive cytotoxic T-cell lymphoma (CTL): a clinicopathologic study of 39 cases. *Am J Surg Pathol* 2015; 39: 462–471.
20. Hong M, Lee T, Young Kang S, Kim SJ, Kim W, Ko YH. Nasal-type NK/T-cell lymphomas are more frequently T rather than NK lineage based on T-cell receptor gene, RNA, and protein studies: lineage does not predict clinical behavior. *Modern Pathol* 2016; 29: 430–443.
21. Pongpruttipan T, Sukpanichnant S, Assanasen T, Wannakrairot P, Boonsakan P, Kanoksil W, et al. Extranodal NK/T-cell lymphoma, nasal type, includes cases of natural killer cell and alphabeta, gammadelta, and alphabeta/gammadelta T-cell

- origin: a comprehensive clinicopathologic and phenotypic study. *Am J Surg Pathol* 2012; 36: 481–499.
22. Takata K, Hong ME, Sitthinamsuwan P, Loong F, Tan SY, Liao JY, et al. Primary cutaneous NK/T-cell lymphoma, nasal type and CD56-positive peripheral T-cell lymphoma: a cellular lineage and clinicopathologic study of 60 patients from Asia. *Am J Surg Pathol* 2015; 39: 1–12.
 23. Kikuchi Y, Kashii Y, Gunji Y, Morimoto A, Masuzawa A, Takatsuka Y, et al. Six-year-old girl with primary cutaneous aggressive epidermotropic CD8+ T-cell lymphoma. *Pediatr Int* 2011; 53: 393–396.
 24. Berti E, Tomasini D, Vermeer MH, Meijer CJ, Alessi E, Willemze R. Primary cutaneous CD8-positive epidermotropic cytotoxic T cell lymphomas. A distinct clinicopathological entity with an aggressive clinical behavior. *Am J Pathol* 1999; 155: 483–492.
 25. Mangana J, Guenova E, Kerl K, Urosevic-Maiwald M, Amann VC, Bayard C, et al. Angioimmunoblastic T-cell lymphoma mimicking drug reaction with eosinophilia and systemic symptoms (DRESS syndrome). *Case Rep Dermatol* 2017; 9: 74–79.
 26. Magana M, Massone C, Magana P, Cerroni L. Clinicopathologic features of hydroa vacciniforme-like lymphoma: a series of 9 patients. *Am J Dermatopathol* 2016; 38: 20–25.
 27. Fardet L, Galicier L, Vignon-Pennamen MD, Regnier S, Noguera ME, de Labarthe A, et al. Frequency, clinical features and prognosis of cutaneous manifestations in adult patients with reactive haemophagocytic syndrome. *Br J Dermatol* 2010; 162: 547–553.
 28. Poon LM, Kwong YL. Complete remission of refractory disseminated NK/T cell lymphoma with brentuximab vedotin and bendamustine. *Ann Hematol* 2016; 95: 847–849.
 29. Kim HK, Moon SM, Moon JH, Park JE, Byeon S, Kim WS. Complete remission in CD30-positive refractory extranodal NK/T-cell lymphoma with brentuximab vedotin. *Blood Res* 2015; 50: 254–256.
 30. Kim WY, Nam SJ, Kim S, Kim TM, Heo DS, Kim CW, et al. Prognostic implications of CD30 expression in extranodal natural killer/T-cell lymphoma according to treatment modalities. *Leuk Lymphoma* 2015; 56: 1778–1786.
 31. Jo JC, Yoon DH, Kim S, Lee BJ, Jang YJ, Park CS, et al. Clinical features and prognostic model for extranasal NK/T-cell lymphoma. *Eur J Haematol* 2012; 89: 103–110.
 32. Tse E, Kwong YL. The diagnosis and management of NK/T-cell lymphomas. *J Hematol Oncol* 2017; 10: 85.
 33. Tse E, Chan TS, Koh LP, Chng WJ, Kim WS, Tang T, et al. Allogeneic haematopoietic SCT for natural killer/T-cell lymphoma: a multicentre analysis from the Asia Lymphoma Study Group. *Bone Marrow Transplant* 2014; 49: 902–906.
 34. Feng Y, Rao H, Lei Y, Huang Y, Wang F, Zhang Y, et al. CD30 expression in extranodal natural killer/T-cell lymphoma, nasal type among 622 cases of mature T-cell and natural killer-cell lymphoma at a single institution in South China. *Chin J Cancer* 2017; 36: 43.
 35. Wang GN, Zhao WG, Li L, Zhang DD, Gao XZ, Zhou J, et al. Prognostic significance of CD30 expression in nasal natural killer/T-cell lymphoma. *Oncol Lett* 2017; 13: 1211–1215.
 36. Guitart J, Martinez-Escala ME, Subtil A, Duvic M, Pulitzer MP, Olsen EA, et al. Primary cutaneous aggressive epidermotropic cytotoxic T-cell lymphomas: reappraisal of a provisional entity in the 2016 WHO classification of cutaneous lymphomas. *Modern Pathol* 2017; 30: 761–772.
 37. Plachouri KM, Weishaupt C, Metze D, Evers G, Berdel WE, Kempf W, et al. Complete durable remission of a fulminant primary cutaneous aggressive epidermotropic CD8+ cytotoxic T-cell lymphoma after autologous and allogeneic hematopoietic stem cell transplantation. *JAAD Case Rep* 2017; 3: 196–199.