



Year: 2018

Anaplastic astrocytoma with piloid features, a novel molecular class of IDH wildtype glioma with recurrent MAPK pathway, CDKN2A/B and ATRX alterations

Reinhardt, Annekathrin ; Stichel, Damian ; Schrimpf, Daniel ; et al ; Gramatzki, Dorothee

Abstract: Tumors with histological features of pilocytic astrocytoma (PA), but with increased mitotic activity and additional high-grade features (particularly microvascular proliferation and palisading necrosis) have often been designated anaplastic pilocytic astrocytomas. The status of these tumors as a separate entity has not yet been conclusively demonstrated and molecular features have only been partially characterized. We performed DNA methylation profiling of 102 histologically defined anaplastic pilocytic astrocytomas. T-distributed stochastic neighbor-embedding (t-SNE) and hierarchical clustering analysis of these 102 cases against 158 reference cases from 12 glioma reference classes revealed that a subset of 83 of these tumors share a common DNA methylation profile that is distinct from the reference classes. These 83 tumors were thus denominated DNA methylation class anaplastic astrocytoma with piloid features (MC AAP). The 19 remaining tumors were distributed amongst the reference classes, with additional testing confirming the molecular diagnosis in most cases. Median age of patients with MC AAP was 41.5 years. The most frequent localization was the posterior fossa (74%). Deletions of CDKN2A/B (66/83, 80%), MAPK pathway gene alterations (49/65, 75%, most frequently affecting NF1, followed by BRAF and FGFR1) and mutations of ATRX or loss of ATRX expression (33/74, 45%) were the most common molecular alterations. All tumors were IDH1/2 wildtype. The MGMT promoter was methylated in 38/83 tumors (45%). Outcome analysis confirmed an unfavorable clinical course in comparison to PA, but better than IDH wildtype glioblastoma. In conclusion, we show that a subset of histologically defined anaplastic pilocytic astrocytomas forms a separate DNA methylation cluster, harbors recurrent alterations in MAPK pathway genes in combination with alterations of CDKN2A/B and ATRX, affects patients who are on average older than those diagnosed with PA and has an intermediate clinical outcome.

DOI: <https://doi.org/10.1007/s00401-018-1837-8>

Posted at the Zurich Open Repository and Archive, University of Zurich

ZORA URL: <https://doi.org/10.5167/uzh-153707>

Journal Article

Accepted Version

Originally published at:

Reinhardt, Annekathrin; Stichel, Damian; Schrimpf, Daniel; et al; Gramatzki, Dorothee (2018). Anaplastic astrocytoma with piloid features, a novel molecular class of IDH wildtype glioma with recurrent MAPK pathway, CDKN2A/B and ATRX alterations. *Acta Neuropathologica*, 136(2):273-291.

DOI: <https://doi.org/10.1007/s00401-018-1837-8>

Anaplastic astrocytoma with piloid features, a novel molecular class of IDH wildtype glioma with recurrent MAPK pathway, CDKN2A/B and ATRX alterations

Annekathrin Reinhardt^{1,2}, Damian Stichel^{1,2}, Daniel Schrimpf^{1,2}, Felix Sahm^{1,2}, Andrey Korshunov^{1,2}, David E. Reuss^{1,2}, Christian Koelsche^{1,2}, Kristin Huang^{1,2}, Annika K. Wefers^{1,2}, Volker Hovestadt^{3,4}, Martin Sill^{4,44}, Dorothee Gramatzki²⁷, Joerg Felsberg⁹, Guido Reifenberger^{9,28}, Arend Koch⁷, Ulrich-W. Thomale³³, Albert Becker⁸, Volkmar H. Hans¹⁰, Marco Prinz^{11,43}, Ori Staszewski¹¹, Till Acker¹², Hildegard Dohmen¹², Christian Hartmann¹³, Wolf Mueller¹⁴, Muin S. A. Tuffaha³⁴, Werner Paulus¹⁵, Katharina Heß¹⁵, Benjamin Brokinkel¹⁵, Jens Schittenhelm¹⁶, Camelia-Maria Monoranu¹⁷, Almuth Friederike Kessler³⁵, Mario Loehr³⁵, Rolf Buslei^{18,19}, Martina Deckert²⁰, Christian Mawrin²¹, Patricia Kohlhof²², Ekkehard Hewer²³, Adriana Olar²⁴, Fausto J. Rodriguez²⁵, Caterina Giannini²⁶, Amulya A. NageswaraRao²⁶, Uri Tabori^{36,37}, Nuno Miguel Nunes³⁷, Michael Weller²⁷, Ute Pohl²⁹, Zane Jaunmuktane³⁰, Sebastian Brandner³⁰, Andreas Unterberg³⁸, Daniel Hänggi³⁹, Michael Platten^{40,41}, Stefan M. Pfister^{4,5,6,44}, Wolfgang Wick^{31,4}, Christel Herold-Mende³², David T. W. Jones^{4,44,45#}, Andreas von Deimling^{1,2,4#}, David Capper^{1,2,4,42,46#}

1 Department of Neuropathology, University Hospital Heidelberg, Heidelberg, Germany

2 Clinical Cooperation Unit Neuropathology, German Cancer Research Center (DKFZ), Heidelberg, Germany

3 Division of Molecular Genetics, German Cancer Research Center (DKFZ), Heidelberg, Germany

4 German Cancer Consortium (DKTK), Core Center Heidelberg, Germany

5 Division of Pediatric Neurooncology, German Cancer Research Center (DKFZ), Heidelberg, Germany

6 Department of Pediatric Oncology and Hematology, University Hospital Heidelberg, Germany

7 Department of Neuropathology of the Charité Universitätsmedizin Berlin, Berlin, Germany

8 Department of Neuropathology of the University of Bonn, Bonn, Germany

9 Institute for Neuropathology, Heinrich Heine University Düsseldorf, Germany

10 Institute for Neuropathology of the University of Essen, Essen, Germany

11 Institute of Neuropathology, Medical Faculty, University of Freiburg, 79106 Freiburg, Germany

12 Institute of Neuropathology, University of Giessen, Giessen, Germany

13 Department of Neuropathology of the Hannover Medical School, Hannover, Germany

14 Department of Neuropathology, Leipzig University, Liebigstr. 26, 04103 Leipzig, Germany

15 Institute of Neuropathology, University Hospital Münster, Münster, Germany

16 Institute for Pathology and Neuropathology of the University of Tübingen, Comprehensive Cancer Center Tübingen, Germany

17 Institute of Pathology, Department of Neuropathology, University of Würzburg, Comprehensive Cancer Center Mainfranken, Würzburg, Germany

- 18 Institute for Pathology, Sozialstiftung Bamberg, Bamberg, Germany
- 19 Institute for Neuropathology of the Friedrich-Alexander University of Erlangen-Nuernberg (FAU), Erlangen, Germany
- 20 Department of Neuropathology, University Hospital of Cologne, Cologne, Germany
- 21 Institute for Neuropathology of the University of Magdeburg, Magdeburg, Germany
- 22 Institute for Pathology, Katharinenhospital Stuttgart, Stuttgart, Germany
- 23 Institute of Pathology, University of Bern, Bern, Switzerland
- 24 Depts. of Pathology and Laboratory Medicine and Neurosurgery, Medical University of South Carolina & Hollings Cancer Center Charleston, SC, USA
- 25 Division of Neuropathology of the Johns Hopkins School of Medicine in Baltimore, Baltimore, USA
- 26 Division of Pediatric Hematology/Oncology, Mayo Clinic, Rochester, Minnesota, USA
- 27 Department of Neurology, University Hospital and University of Zuerich, Zuerich, Switzerland
- 28 German Cancer Consortium (DKTK), partner site Essen/Duesseldorf, German Cancer Research Center (DKFZ), Heidelberg, Germany
- 29 Department of Cellular Pathology, Queen's Hospital, Romford, UK
- 30 Division of Neuropathology, UCL Institute of Neurology and the National Hospital for Neurology and Neurosurgery, University College London Hospitals; London WC1N 3BG, London, UK
- 31 Neurology Clinic, University of Heidelberg Medical Center, Heidelberg, Germany
- 32 Division of Experimental Neurosurgery, Department of Neurosurgery, Ruprecht-Karls-University Heidelberg, Heidelberg, Germany
- 33 Clinic for Pediatric Neurosurgery, Charité Universitaetsmedizin Berlin, Berlin, Germany
- 34 Institute of Pathology of the Carl-Thiem-Klinikum Cottbus, Cottbus, Germany
- 35 Department of Neurosurgery, University Hospital of Wuerzburg, Wuerzburg, Germany
- 36 Department of Pediatrics, University of Toronto, Toronto, ON, Canada; Division of Hematology/Oncology, University of Toronto, Toronto, ON, Canada
- 37 Genetics & Genomic Biology Program, University of Toronto, Toronto, ON, Canada. The Arthur and Sonia Labatt Brain Tumour Research Centre, The Hospital for Sick Children, Toronto, Ontario, Canada.
- 38 Clinic for Neurosurgery, University Hospital Heidelberg, Heidelberg, Germany
- 39 Clinic for Neurosurgery, University of Mannheim, Mannheim, Germany
- 40 Department of Neurology, Medical Faculty Mannheim, Heidelberg University
- 41 Clinical Cooperation Unit Neuroimmunology and Brain Tumor Immunology, German Cancer Research Center (DKFZ), Heidelberg
- 42 Charité – Universitaetsmedizin Berlin, corporate member of Freie Universitaet Berlin, Humboldt-Universitaet zu Berlin, and Berlin Institute of Health, Department of Neuropathology, Berlin, Germany
- 43 BIOS Centre for Biological Signaling Studies, University of Freiburg, 79104 Freiburg, Germany
- 44 Hopp Children's Cancer Center at the NCT Heidelberg (KITZ), 69120 Heidelberg, Germany
- 45 Pediatric Glioma Research Group, German Cancer Research Center (DKFZ), 69120 Heidelberg, Germany
- 46 German Cancer Consortium (DKTK), Partner Site Berlin, German Cancer Research Center (DKFZ), Heidelberg, Germany

these authors share senior authorship

Correspondence:

Prof. Dr. David Capper

Institut für Neuropathologie, Charité - Universitätsmedizin Berlin

Charitéplatz 1, 10117 Berlin

Tel. +49 30 450 536498 / Fax +49 30 450 536940

E-mail: david.capper@charite.de

Acknowledgements

We thank the Genomics and Proteomics Core Facility of the German Cancer Research Center (DKFZ) for the performance of methylation analyses and Dr. Stefan Uhrig and Dr. Gnana Prakash Balasubramanian for the help with the detection of gene fusions in the gene panel sequencing raw data. Part of this work was undertaken at UCLH/ UCL which received funding from the National Institute of Health Research (NIHR) (Sebastian Brandner). We thank the DKFZ Heidelberg Center for Personalized Oncology (DKFZ-HIPO) for technical support and funding through HIPO_036. In other parts, this work was supported by an Illumina Medical Research Grant and the German Cancer Consortium (DKTK) joint funding project 'Next Generation Molecular Diagnostics of Malignant Gliomas'.

Abstract

Tumors with histological features of pilocytic astrocytoma (PA), but with increased mitotic activity and additional high-grade features (particularly microvascular proliferation and palisading necrosis) have often been designated anaplastic pilocytic astrocytomas. The status of these tumors as a separate entity has not yet been conclusively demonstrated and molecular features have only been partially characterized. We performed DNA methylation profiling of 102 histologically defined anaplastic pilocytic astrocytomas. T-distributed stochastic neighbor embedding (t-SNE) and hierarchical clustering analysis of these 102 cases against 158 reference cases from 12 glioma reference classes revealed that a subset of 83 of these tumors share a common DNA methylation profile that is distinct from the reference classes. These 83 tumors were thus denominated DNA methylation class anaplastic astrocytoma with piloid features (MC AAP). The 19 remaining tumors were distributed amongst the previous reference classes, with additional testing confirming the molecular diagnosis in most cases. Median age of patients with MC AAP was 41.5 years. The most frequent localization was the posterior fossa (74%). Deletions of *CDKN2A/B* (66/83, 80%), MAPK pathway gene alterations (49/65, 75%, most frequently affecting *NF1*, followed by *BRAF* and *FGFR1*) and mutations of *ATRX* or loss of *ATRX* expression (33/74, 45%) were the most common molecular alterations. All tumors were *IDH1/2* wildtype. The *MGMT* promoter was methylated in 38/83 tumors (45%). Outcome analysis confirmed an unfavorable clinical course in comparison to PA, but better than *IDH* wildtype glioblastoma (GBM). In conclusion, we show that a subset of histologically defined anaplastic pilocytic astrocytomas forms a separate DNA methylation cluster, harbors recurrent alterations in MAPK pathway genes in combination with alterations of *CDKN2A/B* and *ATRX*, affects patients who are on average older than those diagnosed with PA and has an intermediate clinical outcome.

Key words

anaplastic pilocytic astrocytoma; pilocytic astrocytoma with anaplasia; methylation profile based classification; panel sequencing; *ATRX*; *BRAF*; *NF1*; *FGFR1*; *MGMT*; *CDKN2A/B*; molecular characterization; DNA copy number alterations

Introduction

PA accounts for approximately 5% of gliomas across all age groups and for approximately 25% of all brain tumors encountered in pediatric neurosurgical practice [8, 50], thereby representing the most common primary brain tumor in patients of 0 to 19 years of age. In contrast, the majority of gliomas in adults are either diffuse gliomas with *IDH1* mutation (either 1p19q co-deleted or 1p19q intact) or highly malignant GBMs [54]. Where gross total resection is feasible, clinical outcome of PA is usually favorable with 10 year overall survival rates of around 95% [8, 9, 13, 44]. The vast majority of PAs harbor single genetic alterations in genes encoding proteins of the mitogen-activated protein kinase (MAPK) pathway, with the most frequent findings being fusions of *BRAF* with *KIAA1549* or rarely other genes, *BRAF* V600E point mutation, or alterations of *NF1*, *FGFR1* or *NTRK* family genes [24]. Different localizations of PA are associated with different frequencies of molecular alterations, with posterior fossa tumors harboring a *BRAF* fusion in up to 80-90% of cases and supratentorial lesions showing this alteration in only about 60% of cases [20, 21]. Of further interest is the reported age association of *BRAF* fusions that seem to be less frequent in the adult population (e.g. 30% of patients of 31-40 years and 7% of patients older than 40 years of age) [16, 21]. To date, *BRAF* fusions are considered a molecular hallmark of WHO grade I PA with a typically favorable outcome [17, 20, 46]. Rare cases of PA, particularly in older patients, can have a more aggressive clinical behavior [3, 5, 43, 44, 50, 57]. The tumors of these patients may show anaplastic histological features including increased nuclear atypia, increased mitotic activity, prominent endothelial proliferation and/or palisading necrosis and have been discussed to represent a separate entity or subentity [44]. In the WHO classification 2016, this glioma subgroup is designated pilocytic astrocytoma with anaplasia. The identification of this particular subset of more aggressively behaving tumors is challenging, as the histological features described in the WHO classification do not exclude the diagnosis of conventional PA WHO grade I [8, 44], while histological overlap with pleomorphic xanthoastrocytoma/anaplastic pleomorphic xanthoastrocytoma and GBM is also evident. Moreover, according to the WHO classification, grading and nomenclature of pilocytic astrocytoma with anaplasia are still to be conclusively defined [29]. One study on the molecular characterization of clinically aggressive/recurrent or **histologically defined anaplastic pilocytic astrocytomas** revealed a heterozygous *PTEN*/10q loss in 6 of 19 (32%) and a homozygous *CDKN2A/B* deletion in 3 of 15 (20%) cases with *BRAF* fusions identified in 63% of cerebellar lesions [43]. A different study observed an association with neurofibromatosis type I in 28% of **histologically defined anaplastic pilocytic astrocytomas** [15]. Nevertheless, more comprehensive approaches are necessary to establish the characteristic molecular profile of this tumor class.

Recently, DNA methylation profiling has become an important adjunct tool for tumor classification and identification of molecular subclasses [18, 31, 34, 35, 45, 48, 51, 52]. To molecularly characterize histologically defined anaplastic pilocytic astrocytomas, we analyzed a retrospective series of 102 cases with histological features of this putative entity by DNA methylation profiling, DNA copy number analysis, next generation gene panel sequencing as well as by histological characterization and correlated these data with clinical information. Herein, we report that a major subset (83/102, 81%) of these tumors show a common DNA methylation profile, harbor frequent MAPK pathway gene alterations and have additional molecular and clinical features that clearly distinguish them from WHO grade I PAs as well as from other adult diffuse gliomas.

Materials and Methods

Tissue samples

102 cases which received the institutional or differential diagnosis of histologically defined anaplastic pilocytic astrocytoma between 1990 and 2016 were included in the study. The original diagnosis was taken for case selection for the series, so some selection bias due to changes in diagnostic criteria over the years cannot be excluded. Formalin fixed and paraffin embedded tissue of these cases was retrieved from the archives of the following Neuropathology departments: Heidelberg, Mannheim, Charité Berlin, Bonn, Duesseldorf, Essen, Freiburg, Giessen, Hannover, Cologne, Leipzig, Muenster, Tuebingen, Wuerzburg, Zurich and from the following institutions: the Institute of Pathology, University of Bern; the Division of Neuropathology of the Johns Hopkins School of Medicine, Baltimore, Maryland, USA; the Mayo Clinic, Rochester, Minnesota, USA; the Division of Neuropathology, UCL Institute of Neurology in London; the Department of Cellular Pathology, Queen's Hospital, Romford. In addition, we obtained material via the German Glioma Network. Tissue collection and processing as well as data collection were performed in compliance with local ethics regulations and approval.

Clinical data

The following clinical data were acquired, when possible: institutional diagnosis, patient gender, age at current diagnosis of histologically defined anaplastic pilocytic astrocytoma, localization, disease stage (primary surgery or re-resection), history of a precursor lesion, history of irradiation, presence of a tumor predisposition syndrome, time to re-surgery and overall survival. Time to recurrence was not uniformly available due to different definitions of recurrence and different modes of follow-up implemented in the various contributing centers.

Criteria for outcome analyses are defined below.

Histological examination

Hematoxylin and eosin (HE)-stained slides of 74/83 tissue samples of the MC AAP as well as all 19 tissue samples of the re-classified tumors were systematically reviewed for morphological criteria: general morphological growth pattern, cellularity, nuclear pleomorphism, mitoses, necrosis, vascular proliferation, eosinophilic granular bodies or Rosenthal fibers and infiltration pattern. The purpose of histological examination was to establish, as far as possible, histological features typical for the MC AAP.

Immunohistochemistry

For cases with available tissue, immunohistochemistry with antibodies specific for ATRX (n=54), H3 K27M (n=47), IDH1 R132H (n=45) or BRAF V600E (n=51) was performed on a Ventana BenchMark XT Immunostainer (Ventana Medical Systems, Tucson, Arizona, USA) using established protocols. For dilutions and antibody details, see Online Resource 1.

BRAF V600E, IDH1 R132H and H3 K27M immunohistochemistry was scored as either positive or negative. For all three antibodies, nonspecific staining of macrophages, eosinophilic granular bodies and calcified deposits was excluded from analysis. Staining of vessels or reactive glia was also not considered. Loss of nuclear ATRX expression was scored as specific, if over 80% of tumor cell nuclei showed loss of expression, while nuclei of non-neoplastic cells, such as endothelia, microglia, lymphocytes and reactive astrocytes, were positive. Of note, weak to moderate staining of tumor cell cytoplasm was occasionally seen and was considered as non-specific [42]. Slides were scanned on a NanoZoomer Digital Slide Scanner (Hamamatsu, Hamamatsu, Japan) and photographed using Aperio ImageScope software (v11.0.2.725, Aperio Technologies, Vista, California, USA).

DNA extraction and quantification

DNA was extracted from FFPE tissue using the automated Maxwell system (Promega, Fitchburg, Massachusetts, USA) according to the manufacturer's instructions. DNA concentration was determined using the Qubit dsDNA BR Assay kit (Invitrogen, Carlsbad, California, USA) following the producer's guidelines.

Generation of DNA methylation array data and copy number profile calculation

From each tissue sample, 200 to 500 ng of DNA were processed for DNA methylation analysis. The Infinium HumanMethylation450 Bead-Chip (450k) array (Illumina, Carlsbad, California, USA) was used to determine the DNA methylation status of 482,421 CpG sites according to the manufacturer's instructions at the Genomics and Proteomics Core Facility of the German Cancer Research Center (DKFZ). A copy number profile (CNP) was calculated from the methylation array data as previously described [19] using the 'conumee' package in R (<http://bioconductor.org/packages/release/bioc/html/conumee.html>). Amplifications in DNA copy number profile were defined as focal regions of copy number gain with a notably higher amplitude than regions of suspected single-copy gains.

***H3F3A*, *BRAF*, *IDH1*, *IDH2* and *TERT* promoter mutation analysis by Sanger sequencing**

Primer design and sequencing were performed according to standard protocols. Primer sequences and Refseq NM accession numbers for the respective genes are listed in Online Resource 2. For the amplification reaction, the following reagents were used: 12.5 µl of Go Taq G2 DNA polymerase (Promega), 1.25 µl forward primer (10 pmol/µl), 1.25 µl reverse primer (10 pmol/µl), 8.0 µl nuclease free water and 2 µl template DNA (approximately 25 ng/µl). PCR conditions are listed in Online Resource 3.

Assessment of MGMT promoter methylation status

MGMT promoter methylation status was calculated from the methylation data as described by Bady et al. [4] with modifications: for each probe, an individual confidence interval for *MGMT* promoter methylation was calculated. If the calculated confidence interval included the cutoff value of 0.358 determined by Bady et al., *MGMT* promoter methylation status was defined as not determinable. For cases with an *MGMT* promoter methylation status not determinable by 450k methylation analysis additional pyrosequencing was performed using the thetascreen® *MGMT* Pyro® kit (QIAGEN®) and the PyroMark® Q24 system (QIAGEN®) according to the manufacturer's protocol. Bisulfite conversion was done with the EpiTect fast DNA bisulfite kit (QIAGEN®). According to studies published by Quillien et al., Felsberg et al.

and Reifenger et al. [11, 38, 40], the cutoff value for *MGMT* promoter methylation status was set as follows: a mean *MGMT* promoter methylation percentage < 8% across the investigated CpG sites was considered as non-methylated and a value \geq 8% was considered as methylated.

Gene panel sequencing

Gene panel sequencing was performed and resulting data were analyzed as previously described [47]. In brief, extracted DNA was sheared on a M220 Focused-ultrasonicator™ (Covaris®, Woburn, Massachusetts, USA). DNA integrity and fragment size were determined by the Bioanalyzer 2100 (Agilent, Santa Clara, California, USA). Sequencing was performed on a NextSeq 500 instrument (Illumina, Carlsbad, USA) with a mean coverage of 645 reads (with a standard deviation of 455 reads). Gene panel sequencing data were automatically annotated using annovar software that integrates information from databases such as dbSNP, the 1000 Genomes Project and COSMIC, as well as with SIFT and PolyPhen2 scores to infer the possible biological relevance of an alteration [55]. Gene panel sequencing data were then filtered applying the following criteria: firstly, exonic and splicing variants were selected. Among these, synonymous and stoploss variants were not further considered. Thereafter, variants with a frequency not exceeding 1% in the healthy population as well as undescribed variants were selected according to the 1000 Genomes Project database. Variants described as known polymorphisms in the Single Nucleotide Polymorphism database (dbSNP, version 138:

https://www.ncbi.nlm.nih.gov/projects/SNP/snp_summary.cgi?view+summary=view+summary&build_id=138) were not considered. Insertions and deletions were filtered for exonic frameshift changes that were not yet detected in the healthy population according to the 1000 Genomes Project database and that were not present in the Single Nucleotide Polymorphism database (dbSNP). The remaining items (nonsynonymous, stopgain or splice-site variants, frameshift insertions and frameshift deletions) were evaluated for their potential clinic-pathological relevance using the COSMIC database (<http://cancer.sanger.ac.uk/cosmic>) and the ClinVar database (<http://www.ncbi.nlm.nih.gov/clinvar/>). According to these databases, variants were categorized with regard to the probable consequences on protein function as follows: damaging, possibly damaging, likely not relevant or no applicable information. Variants assessed as damaging or possibly damaging were considered as mutations. Variants assessed as likely not relevant or with lack of information about clinical relevance were not considered. For the assessment of mutations in genes of the MAPK pathway, we considered *NF1*, *BRAF*, *FGFR1*, *KRAS*, *NRAS*, *HRAS*, *NTRK2* and *PTPN11*. A full list of the genes represented in the applied gene panel is provided in Online Resource 4. The deFuse

software tool (<https://sourceforge.net/projects/defuse/>, [32]) was used to identify *KIAA1549:BRAF*, *FAM131B:BRAF*, *FGFR1:TACC1* and *FGFR3:TACC3* fusions and to screen for *NTRK2* fusions (*QKI:NTRK2*, *NACC2:NTRK2*). Other gene fusions - among these other *BRAF* fusions with rare fusion partners (*RNF130:BRAF*, *CLCN6:BRAF*, *MKRN1:BRAF*, *GNAI1:BRAF*) - were not sufficiently covered by this approach and, hence, were not identifiable by the applied methods.

Reference datasets

Reference datasets for t-SNE, clustering and copy number analyses: for t-SNE and hierarchical clustering, the following glioma reference classes were included: diffuse midline glioma, *H3 K27* mutant (DMG K27; 14 cases); high-grade neuroepithelial tumor, *H3 G34* mutant (GBM G34; 11 cases); GBM of the midline (GBM MID; 10 cases); GBM, mesenchymal subtype (GBM MES; 15 cases); GBM, RTK I subtype (GBM RTK I; 15 cases); GBM, RTK II subtype (GBM RTK II; 8 cases); pleomorphic xanthoastrocytoma (PXA; 17 cases); PA of the supratentorial hemispheres (PA SUP; 12 cases); PA of the posterior fossa (PA PF; 15 cases); PA of the midline (PA MID; 18 cases); dysembryoplastic neuroepithelial tumor (DNET; 13 cases) and diffuse leptomeningeal glioneuronal tumor (DLGNT; 10 cases). Detailed descriptions of the reference methylation classes used in this study are outlined under <https://www.molecularneuropathology.org> [6], (Capper, Jones, Sill, Hovestadt et al., Nature 2018, in press).

Reference sets for the Kaplan Meier analysis: Outcome data were available for 41/83 of the MC AAP patients. For patients with an initial diagnosis of a lower-grade glioma, the date of the first diagnosis of histologically defined anaplastic pilocytic astrocytoma was considered as starting point for the outcome analysis. Kaplan Meier analysis was performed in comparison to survival data from additional 281 glioma patients of 5 reference classes: 82 PAs WHO grade I, 18 PXAs, 26 anaplastic astrocytomas, *IDH* mutant (AIII *IDH* mut), 90 GBMs, *IDH* mutant (GBM *IDH* mut) and 56 GBMs, *IDH* wildtype (GBM *IDH* wt).

Statistical analyses

The DNA methylation array data were processed with the R/Bioconductor package minfi (version 1.20) [2]. For unsupervised hierarchical clustering of histologically defined anaplastic pilocytic astrocytomas and reference samples, we selected the 20,000 most variably methylated CpG sites across the dataset according to median absolute deviation. Pairwise similarity of samples was calculated using Euclidean distance. Clusters were then linked according to the Ward's linkage method. The t-SNE plot was computed via the R package Rtsne [28] using the 20,000 most variable CpG sites according to standard deviation, 2,000

iterations and a perplexity value of 20. To define the MC AAP, cutoffs for the X and the Y values were deduced from the t-SNE plot (Fig 1) as follows: $-10 < Y < 10$ and $-20 < X < 2$. Survival data of MC AAP and reference group patients were evaluated via Kaplan-Meier analysis using the JMP software (SAS Institute, Cary, North Carolina, USA). Outcome analyses were calculated from the time point of the first histological diagnosis of anaplastic pilocytic astrocytoma. Observation time for the Kaplan-Meier analysis was cut at ten years (120 months) for all subgroup analyses due to very small numbers of patients remaining under observation beyond this. To verify differences of the survival distributions between the respective patient groups, the Log-rank test was applied.

Results

A subset of histologically defined anaplastic pilocytic astrocytomas share a common DNA methylation profile

We performed DNA methylation analysis of 102 gliomas with the institutional or differential diagnosis of anaplastic pilocytic astrocytoma. Unsupervised t-SNE analysis of their DNA methylation profiles against 158 reference cases from 12 different glioma DNA methylation classes revealed a DNA methylation cluster comprising 83 of these 102 tumors (81%; Fig 1). Subgroups within the main group of 83 tumors did not become apparent in the t-SNE analysis. The 19 remaining tumors grouped to (or close to) one of the reference classes. Two of these showed high similarity to high-grade glioma reference classes (one to DMG K27 and the other to GBM MID), two to the PXA reference class and 15 cases were similar to the low-grade glioma reference classes comprising PAs and DNETs. The 83 tumors in the cohort of histologically defined anaplastic pilocytic astrocytomas, henceforth denominated DNA methylation class anaplastic astrocytoma with piloid features (MC AAP), were further characterized by integration of clinical and molecular features. Of note, the MC AAP also contained two tumors with a H3 K27M mutation. Indeed, these lesions were located near the midline (one in the third and lateral ventricle and the other in the cerebellum), but did not otherwise show histological features of DMG K27, as both cases had a piloid morphology. Notably, the MC AAP showed similarity with the methylation profiles of the DLGNT reference class. Furthermore, two PA MID reference cases clustered to the MC AAP.

In addition, we performed an unsupervised clustering analysis of the same cohort as analyzed by t-SNE (Online Resource 5). This analysis revealed a cluster in which 81 tumors were congruent with the 83 MC AAP tumors identified by t-SNE, confirming the assignment as a separate DNA methylation cluster. Within this methylation cluster, two subclusters A and B (Online Resource 5) were putatively identified. There was, however, no high consistency in

repeated clustering analyses and no obvious clinical, histological or molecular differences to further suggest treating these as two independent subclusters.

Re-classification of tumors with histologically defined anaplastic pilocytic astrocytomas, but divergent DNA methylation profile

t-SNE and clustering analysis revealed that 19 of the 102 tumors with histological features of anaplastic pilocytic astrocytoma displayed a DNA methylation profile that differed from the MC AAP (Fig 1 and Online Resource 5). In keeping with our experience with other series [52], (Capper, Jones, Sill, Hovestadt et al., Nature 2018, in press), the majority of these tumors could be re-classified on the basis of re-evaluation of histology and orthogonal molecular findings (immunohistochemistry for BRAF V600E, H3 K27M, copy number profile analysis): six tumors were downgraded to PA WHO grade I, one case was re-classified as PXA, one as diffuse midline glioma with H3 K27M mutation, one as GBM, *IDH* wildtype and two as low grade gliomas, not elsewhere classified (NEC). The remaining eight cases could not be definitely classified. Online Resources 6, 7 and 8 give details and show examples of re-classified and non-classifiable cases.

Clinical characteristics of the MC AAP

The tumors in the MC AAP (n=83) were preferentially located in the posterior fossa (74%), most frequently in the cerebellum (63%). 17% were located supratentorially, two cases (2%) had a supra- and infratentorial localization and 5 cases (7%) were located in the spinal compartment (Fig 2a). Median patient age at resection was 41.5 years with only 8 out of 76 tumors (11%) occurring in patients below the age of 20 years (Fig 2b). The distribution of male and female patients was balanced (male:female ratio of 1.1; n=83). Of 67 patients with available data, 42 patients (63%) presented with primary surgery and without previously known lesions, whereas the investigated tumors of 25 patients (37%) originated from a re-resection (Fig 2c). For 8 of these cases (12%) a low-grade primary tumor was known, 3 cases (4%) were initially diagnosed with histologically defined anaplastic pilocytic astrocytoma and 14 cases (17%) had primary tumors with unknown initial grade. Of the 8 patients with a reported low-grade precursor tumor, 6 had been historically diagnosed as PA, one as oligodendroglioma and one as diffuse astrocytoma. Unfortunately, material of these cases was not available for histological or molecular re-evaluation. For the 25 re-resected lesions, second surgery was performed within 10 years in 18 cases (72%), whereas time to re-surgery was longer than 10 years in four cases (16%) and was unknown for another three cases (12%). Median overall survival after the first diagnosis of histologically defined anaplastic pilocytic astrocytoma was 23.6 months (n=41/83) with a range from 19 days up to 10.9 years. Median time to re-surgery was 1.2 years with a range from 66 days up to 28.3 years. For patients with a low-grade primary tumor, median time to re-surgery was 3.2 years

(n=6/8), whereas in patients with a high-grade primary tumor, median time to re-surgery was only 0.9 years (n=3/3). For only 5% (4 cases) of the patients in the whole cohort, previous brain irradiation was documented. A diagnosis of neurofibromatosis type 1 was clinically known in one patient and clinically suspected in a second patient. We further cannot exclude that some of the other *NF1* mutations identified in the tumor series (see below) may have also been present in the germline. Other hereditary tumor predisposition syndromes were not documented.

Histological and immunohistochemical characteristics of MC AAP tumors

We were able to comprehensively evaluate 74/83 cases of the MC AAP histologically including the assessment of growth and infiltration pattern, cellularity, nuclear pleomorphism, mitotic count, presence of necrosis, vascular proliferation and presence of eosinophilic granular bodies and/or Rosenthal fibers. The remaining 9 tumors were not comprehensively evaluable because of limited paraffin material. Results are summarized in Fig 3. Examples for histological features of the MC AAP are shown in Fig 4a, 4b and 4c. In our series features of cortical dysplasia adjacent to the tumors were not obvious in any of the cases.

Immunohistochemical analysis included assessment of the glioma markers ATRX, BRAF V600E, H3 K27M and IDH1 R132H. In 44% (24/54) of MC AAP lesions nuclear ATRX expression was lost in the tumor cells (Fig 4d). BRAF immunohistochemistry revealed only one positive case (1/51, 2%). By H3 K27M immunohistochemistry and confirmatory Sanger sequencing analysis, one case (1/47, 2%) with a *H3 K27M* mutation was identified (Online Resource 9). For all the remaining cases tested by immunohistochemistry, H3 K27M (Fig 4e) and BRAF V600E were negative. IDH1 R132H immunohistochemistry was negative in all cases investigated (45/45) (Fig 4f).

DNA copy number aberrations in the MC AAP - *CDKN2A/B* deletion represents the most frequent structural aberration

Copy number profile analysis of the MC AAP tumors disclosed numerous, partially complex chromosomal alterations: in 73 of 83 cases (88%), more than three structural aberrations were found, whereas a small subset of 10 cases (12%) exhibited three or fewer alterations. Fig 5a illustrates a representative copy number profile of a PA in the posterior fossa, whereas in Fig 5b, an example of a copy number profile for a tumor of the MC AAP is shown. Fig 5c and d show a summary plot of chromosomal aberrations of 45 PA reference cases (comprising 15 cases of posterior fossa PA, 18 cases of midline PA and 12 cases of supratentorial PA) and from all 83 tumors of the MC AAP. The most frequent aberration in the MC AAP (66/83 cases, 80%) was a deletion of *CDKN2A/B*, which was frequently associated with broader deletions or complex changes on chromosome arm 9p (41/83 cases, 49%). A further significant finding was a *BRAF* fusion indicated by a focal low level peak

indicative of a tandem duplication on chromosome 7q in 15 out of 74 assessed cases (20%) (Fig 5b, 5d, 6). Other recurrent copy number aberrations were gains and/or complex changes on chromosome arms 12q (27%) and 17q (33%) as well as deletions on chromosomes 1p (19%), 8p (23%) and 19q (22%). A *CDK4* amplification was detected in seven cases (8%) and this was associated with a concomitant *MDM2* amplification in four cases (5%). Other recurrent amplifications more commonly seen in GBM (e.g. of *MDM4*, *PDGFRα*, *EGFR*, *CDK6*, *MET*) were not observed.

MC AAP tumors harbor mutations in MAPK pathway genes

Alterations affecting genes encoding members of the mitogen-activated protein kinase (MAPK) pathway have previously been found to occur in up to 100% of WHO grade I PAs [21-23]. By combining immunohistochemistry, panel sequencing and copy number analysis, we were able to comprehensively examine the status of MAPK pathway gene alterations for 65 of 83 tumors of the **MC AAP** (Fig 6). In 49 out of these 65 cases (75%), at least one characteristic MAPK pathway gene alteration was detected. In notable contrast to typical PAs, the most frequently affected gene was *NF1*, being altered in 20 of 67 lesions (30%). In total, five tumors exhibited a deletion, 10 cases harbored a mutation (including one clinically known NF1 syndrome patient) and three cases showed both, a deletion in the copy number profile and a mutation of the *NF1* gene. The remaining two tumors showed immunohistochemical loss of NF1 protein expression and a balanced *NF1* gene dosage in the copy number profile. Since matching constitutional DNA was unfortunately lacking for most cases, we cannot comment on the rate of germline *versus* somatic *NF1* alterations in the series. *BRAF* was the second most frequently altered MAPK pathway gene: 15 of 74 cases (20%) harbored a *BRAF* fusion and one case (1%) a *BRAF* V600E mutation. In 12 out of 64 cases (19%) an *FGFR1* alteration was detected. Among these, 11 of 64 tumors (17%) had a point mutation at one of the known hotspots (K656E/N, N546D/K) and one case (2%) exhibited an *FGFR1:TACC1* fusion. In another two of 64 cases (3%) a *KRAS* point mutation (Q61H in one and V14A in the other) was detected (Fig 6). MAPK pathway gene alterations were mutually exclusive with the exception of one case harboring both an *NF1* and an *FGFR1* alteration (Fig 6). The deFuse software tool was used to identify *KIAA1549:BRAF*, *FAM131B:BRAF* and *FGFR1:TACC1* fusions and to screen for *NTRK2* fusions. Other gene fusions were not sufficiently covered by our gene panel and were thus not identifiable by our approach. RNA sequencing was not performed.

MC AAP tumors frequently display alterations of *ATRX*, but rarely of *TERT*

Alterations in mechanisms of telomere maintenance are well known drivers of tumor progression in a variety of entities. In particular, *TERT* promoter and *ATRX* mutations are frequently described in diffuse gliomas and have been established as useful markers for their

classification and prognostication [37, 41, 42]. Unexpectedly, we found a high rate of *ATRX* alterations in the MC AAP. 74 cases were evaluable for *ATRX* alterations either by immunohistochemical stainings and/or by panel sequencing analysis. From these 74 tumors, 33 (45%) displayed either a loss of *ATRX* expression and/or an *ATRX* mutation. In 15 of 64 tumors (23%) mutant *ATRX* was detected by panel sequencing and 24 of 54 tumors (44%) showed an immunohistochemical loss of nuclear *ATRX* expression. For 21 of the latter 24 cases panel sequencing data were also available: among these, an *ATRX* mutation was confirmed in 12 cases (57%). In the 18 cases with retained nuclear *ATRX* expression and with available panel sequencing data, no *ATRX* mutation was detected. In summary, an *ATRX* mutation was confirmed in a subset of tumors with immunohistochemical loss of *ATRX* expression by gene panel sequencing. Hence, the sensitivity of our gene panel sequencing approach to predict *ATRX* protein loss was 57%, the specificity being 100%. In a study on *IDH* mutant gliomas, *ATRX* gene alterations were also not found in a subset of cases with a loss of nuclear *ATRX* expression, suggesting alternative mechanisms of inactivation [58].

ATRX alterations and *TERT* promoter mutations are known to occur in a mutually exclusive manner in gliomas [25, 42]. To determine the rate of *TERT* promoter mutations in the MC AAP and to explore, whether these are mutually exclusive with *ATRX* alterations in this newly defined tumor class, we performed Sanger sequencing of the *TERT* promoter region for 74 tumors of the MC AAP from which 31 cases carried an *ATRX* alteration (Fig 6). Two tumors (3%) with a *TERT* promoter mutation, both with the nucleotide exchange C228T, were identified. Both tumors did not harbor an *ATRX* alteration. While gain of chromosome 5p was observed in approximately 10% of MC AAP tumors, no focal *TERT* amplifications were seen (Fig 5c).

MGMT promoter hypermethylation is a frequent finding in MC AAP tumors

In 38 out of 83 tumors of the MC AAP (46%), the *MGMT* promoter was hypermethylated. Another 38 tumors (46%) showed a non-methylated *MGMT* promoter and in 7 tumors (8%), the *MGMT* promoter methylation status as assessed by array analysis was not determinable and *MGMT* promoter pyrosequencing could not be performed due to lack of material (Fig 6).

Comparison of the MC AAP with the molecular subtypes of glioma previously described by Ceccarelli et al.

Ceccarelli et al have recently identified a subset of adult diffuse *IDH* wildtype gliomas within The Cancer Genome Atlas (TCGA) data showing a DNA methylation profile distinct from the classic-like and mesenchymal-like GBM defined by Sturm et al. [7, 53]. This subset of tumors has been shown to be further subdivided into two DNA methylation subclasses, of which one shows similarity to GBM and the other to PA. These DNA methylation subclasses have been designated “LGm6-GBM” and “PA-like low-grade gliomas” (LGG) [7]. To explore the

relatedness of DNA methylation profiles of our **MC AAP** (n=83) to the PA-like LGG cohort of the TCGA series (n=29 tumors of 26 patients), we performed a t-SNE analysis of the two series together with the established reference classes (Fig 7). While 5 of 29 PA-like LGG clustered more closely to GBM and 14 of 29 clustered more closely to low-grade glioma reference classes, the DNA methylation profiles of 10 of these 29 TCGA tumors (7 patients) showed high similarity to the **MC AAP**. Interestingly, the tumors of these 7 patients were also enriched for *ATRX*, but not for *BRAF* alterations [7]. Among the 5 TCGA tumors which fell into the GBM reference classes, one with a H3 G34 and one with a H3 K27 mutation was reported [7]. Indeed, these two cases clustered as expected to the GBM G34 and the DMG K27 reference methylation class, respectively.

Outcome analyses

As this study is a retrospective analysis, availability of clinical data was limited. Outcome data were available for 41 of the 83 patients with an **MC AAP tumor**: by the date of last follow-up, 18 patients (44%) had died and 23 patients (56%) were alive. Median overall survival was 720 days (23.6 months). Kaplan Meier analysis of these 41 patients against outcome data of five glioma reference classes showed a survival probability inferior to patients with conventional PA, PXA and *IDH* mutant anaplastic astrocytoma and comparable outcome to patients with *IDH* mutant GBM, but superior to patients with *IDH* wildtype GBM (Fig 8a). Of note, univariate outcome analysis of patients of the **MC AAP** with a characteristic MAPK pathway gene alteration identified in this study compared to patients for whom such an alteration was not detected showed a significantly better prognosis ($p=0.032$, Fig 8b). Kaplan-Meier analysis for the detected individual MAPK pathway gene alterations alone was also performed and showed no significant differences of survival probabilities between patients with *BRAF*, *NF1* or *FGFR1* altered tumors and patients negative for a characteristic MAPK pathway gene alteration (Online Resource 10). No significant outcome differences were seen in patients with *MGMT* methylated *versus* non-methylated tumors ($p=0.922$) as well as in patients with *ATRX* altered *versus* *ATRX* wildtype tumors ($p=0.685$) (Fig 8c, d). Furthermore, outcome analysis dependent on histological criteria (presence/absence of necrosis, mitotic count) was performed (n=38). No significant difference in survival probability between tumors with *versus* without necrosis ($p=0.468$) or with 0, 1-2 *versus* more than 2 mitoses ($p=0.383$) was evident (Online Resource 11). Among the 38 cases with available survival data and comprehensive histological review, only two cases showed palisading necrosis. Therefore, separate testing for this feature in outcome analysis was not feasible. Kaplan Meier analysis was also performed separately for patients with tumors diagnosed with histologically defined anaplastic pilocytic astrocytoma on first resection vs. those that were diagnosed with histologically defined anaplastic pilocytic astrocytoma on re-resection (Online Resource 12). Survival of these two groups did not differ significantly. Due to

retrospective inquiry of clinical data for the patient cohort in this study, treatment information such as extent of surgery, application of chemotherapy or preoperative performance status were not documented in a systematic or standardized fashion. Therefore, a comprehensive data set concerning these factors could not be compiled.

Discussion

In this study we report a novel class of glial tumors with a common DNA methylation profile including many cases with a morphological overlap with PA with anaplasia as described in the WHO classification 2016 [29]. However, detailed histological evaluation shows a wide range of morphological features that would occasionally be more in line with other tumor entities (especially high-grade glioma/GBM). Thus, as with a growing number of CNS tumors, the tumor class defined here by DNA methylation profiling (MC AAP) is not exactly congruent with PA with anaplasia as defined in the current WHO classification [29].

Initially, t-SNE and cluster analysis of the DNA methylation profiles were performed and consistently revealed a DNA methylation cluster denominated MC AAP (anaplastic astrocytoma with piloid features). The closest resemblance of the DNA methylation profiles of these tumors was evident with the reference DNA methylation class of DLGNT (Fig 1, Online Resource 5). Indeed, these tumors may be somehow related to PA with anaplasia, since they also frequently harbor BRAF fusions, but additionally show other alterations not typically found in classical PA (e.g. 1p loss) [6]. In the t-SNE analysis, two cases with H3 K27M mutation also clustered to the MC AAP, indicating that this mutation may also occur in these tumors. This adds to the notion that H3 K27M mutations are not 100% specific for DMG K27 but may also occur in other tumors [59]. Further two PA MID reference tumors clustered among the MC AAP. This may indicate a certain degree of closer relation of these tumors to the MC AAP, but may also be related to technical limitations of t-SNE analyses to classify individual tumors. Analysis of a higher number of cases is required to further explore the profiles of such histologically low grade lesions clustering to the MC AAP and to identify possible subgroups within the MC AAP.

Our further investigations focused on the clinical, histological and molecular characterization of the MC AAP. As also previously reported for a series of histologically defined anaplastic pilocytic astrocytomas [44], we observed a higher median patient age in the MC AAP than in conventional PAs [5]. In fact, gliomas belonging to the MC AAP mostly arise in adults. Only 11% (8/76) of these tumors occurred in patients less than 20 years of age. The most frequent tumor localization in our series was the posterior fossa (74%) with 63% of the tumors originating in the cerebellum. Compared to a previously reported series of histologically defined anaplastic pilocytic astrocytomas [44], the posterior fossa localization seems even

more frequent among gliomas of the MC AAP. Importantly, clinical history of radiotherapy was reported in only 5% (4/83) of the patients. Thus, the role of irradiation in progression from conventional PA to anaplasia (and indeed, whether such progression occurs at all as opposed to *de novo* occurrence of an anaplastic lesion) may require additional investigation [1, 44]. Another issue of interest was the exploration of differences in the molecular profiles between tumors which were primarily anaplastic and tumors reported to develop from lower grade lesions (secondarily anaplastic). Differences between these two groups were not obvious in this study. We are currently compiling a series of classic PAs that later recurred as anaplastic tumors to explore if the initial tumor already harbored specific molecular features.

As shown in Fig 3, we observed a wide spectrum of histological features in our series: most of the tumors in the MC AAP showed a piloid or GBM-like general morphological pattern, were moderately cellular, had moderate nuclear pleomorphism, at least 1 mitosis per 10 HPF and microvascular proliferation. Around one third of the tumors exhibited areas of necrosis and one third showed eosinophilic granular bodies or Rosenthal fibers, respectively. In summary, morphological characteristics of the MC AAP were not particularly specific and may overlap with other low and high-grade gliomas. Despite evidence of typical histological features of anaplasia in a small subset of tumors, our investigations revealed that the histology of the majority of cases in our series appears rather inconspicuous. Thus, in an analogous fashion to other tumors such as *IDH* mutant gliomas, molecular analysis may be required in order to come to a final, integrated diagnosis. With regard to immunohistochemistry, the most interesting finding was a loss of nuclear ATRX expression in a subset of MC AAP tumors. Besides, Ebrahimi et al. previously did not detect *ATRX* alterations in conventional PAs, but identified one case of histologically defined anaplastic pilocytic astrocytoma and one case of *BRAF*-fused cerebellar GBM with loss of ATRX expression [10]. Notably, an *ATRX* mutation was verified in only a major subset of MC AAP tumors. As in a previous study on *IDH* mutant gliomas, an *ATRX* mutation was not found in all cases with lost ATRX expression. It therefore appears likely that other mechanisms besides exonic mutations, such as small deletions, may also result in a functional (and immunohistochemical) loss of ATRX protein [58].

MGMT promoter methylation status has been shown to have predictive and prognostic value, particularly for patients with GBM [14, 26, 33]. This study revealed that *MGMT* promoter hypermethylation was present in approximately half of MC AAP tumors, whereas in a control cohort of conventional PAs (n=45), the *MGMT* status was either non-methylated in most of the cases (35/45, 78%) or not determinable in a small subset (10/45, 22%) of tumors. These data indicate that *MGMT* promoter methylation status may be of some diagnostic relevance in terms of distinguishing conventional PA from AAP. However, the present data do not

provide any evidence for an association of MGMT promoter methylation status with OS amongst the MC AAP. Admittedly, the prognostic value of this outcome analysis is very limited, as clinical information about previous chemotherapy and applied pharmaceuticals (e.g. temozolomide) were not available for most of the cases.

Another important finding of this study was that the distribution of MAPK pathway gene alterations in MC AAP clearly differed from that known for conventional PA. In particular, *BRAF* fusions are known to be the most abundant molecular alteration in conventional PAs with a frequency of up to 75%, depending on tumor localization and patient age. The second most common alteration in approximately 7% of PAs involves the *NF1* gene followed by activating *BRAF* mutations (5%) and *FGFR1* hotspot mutations (5%). Rarely (about 1 up to 2% each) *NTRK2* fusions, *PTPN11* mutations and *RAF1* fusions were described [21, 24]. In contrast, with a frequency of only 20%, *BRAF* fusions were surprisingly rare in the MC AAP, whereas *NF1* turned out to be the most frequently affected gene being altered in 30% of the tumors. It was not possible to determine germline *NF1* status in most cases. Furthermore, a substantial fraction (19%) of tumors harbored an *FGFR1* alteration. Among these, in one tumor, an *FGFR1:TACC1* fusion was detected, as previously reported in pediatric low-grade as well as in high-grade gliomas. This aberration has also been shown to transform primary astrocytes into highly proliferating glial tumors [49, 59]. *NTRK2* fusions and *PTPN11* mutations were not observed and a *KRAS* mutation was detectable in only two cases (3%). *FGFR1* alterations have been described to be preferentially found in extra-cerebellar and especially in midline gliomas [8, 24]. However, in the present series, the majority of *FGFR1* mutant cases were located in the posterior fossa (Fig 6). Hence, these data indicate that *FGFR1* alterations may not be restricted to supratentorial midline localizations. *BRAF* alterations have been described to be less frequent (36% of cases) in adult compared to juvenile PAs [36]. In a study conducted by Hasselblatt et al., comparable results were obtained with a fraction of *BRAF* fusions of 30% in patients aged 31-40 years and of 7% in patients older than 40 years [16]. As MC AAP is also characterized by a higher patient age, the age distribution of *BRAF* fusions may explain the comparably low fraction of tumors positive for a *BRAF* fusion in the present series. By analysis of copy number profiles of classical PAs and MC AAP tumors we observed that *CDKN2A/B* deletion in a *BRAF* fusion positive astrocytic glioma is highly suggestive for the diagnosis of AAP and makes the diagnosis of WHO grade I PA highly unlikely.

Aberrant activation of the MAPK pathway in PA, particularly by *BRAF* or *RAS* activation and *NF1* inactivation, is thought to trigger oncogene-induced senescence (OIS) via engagement of the cyclin dependent kinase inhibitors p16^{Ink4a}, the gene product of *CDKN2A*, and/or p21^{Waf1}. As these proteins trigger cell cycle arrest, they are thought to be associated with the

indolent biological and clinical behavior of conventional PAs [21]. Rodriguez et al. observed a loss of p16^{Ink4a} in a subset of PAs with anaplastic features [43]. Another study revealed that PA patients with immunohistochemical loss of p16^{Ink4a} expression had a shorter overall survival than PA patients with retained p16^{Ink4a} expression [39]. These findings raised the question, whether the prognosis of patients with an MC AAP tumor may be associated with the presence or absence of p16^{Ink4a}. Due to the low case number of only 4 patients with a balanced *CDKN2A/B* copy number and available survival data, outcome analysis for this parameter could not be performed. Approximately half of the tumors comprising the MC AAP displayed a MAPK pathway gene alteration in combination with a *CDKN2A/B* deletion. For these tumors, impairment of OIS may be likely. ATRX has recently been suggested to also play a role in oncogene induced senescence: Kovatcheva et al. showed that ATRX binds to oncogene induced senescence-associated gene loci, particularly to the *HRAS* gene locus, and represses their activity. Conversely, high expression of *HRAS* is supposed to prevent senescence induction [27]. Based on these data, it could be hypothesized, that acquisition of an *ATRX* alteration may represent another mechanism of impairing oncogene induced senescence in MAPK-altered tumors, and that this may contribute to the adverse biological and clinical behavior of AAPs.

Existence of anaplastic features in PA has previously been found to be associated with decreased overall survival. In one series, outcomes of patients with histologically defined anaplastic pilocytic astrocytomas were indeed less favorable in comparison to conventional PA patients. Survival data were stated as comparable to WHO grade II and III diffusely infiltrative astrocytomas, but still better than grade WHO IV GBMs [44]. Another study suggested that patients with histologically defined anaplastic pilocytic astrocytomas may have a better prognosis than other high-grade gliomas in adult patients [12]. However, Kaplan Meier analysis of MC AAP patients in the present series revealed a survival probability worse than patients with *IDH* mutant anaplastic astrocytoma, WHO grade III and comparable to patients with *IDH* mutant GBM, WHO grade IV (although better than patients with *IDH* wildtype GBM, WHO grade IV). Median overall survival of approximately 720 days (23.6 months) was consistent with the results of other authors [44]. Notably, the comparability of the outcome data discussed above may be limited, as cases for previously performed analyses were selected by histological criteria, whereas for the present series, molecular data were additionally taken into account and may have led to a higher discrimination selectivity against other glioma entities. Another notable finding of this study was that patients with tumors, in which a characteristic MAPK pathway gene alteration was detected by the applied methods, were found to survive significantly longer than patients with tumors carrying no characteristic MAPK pathway gene alteration. The status of MAPK pathway genes in the present series was assessed by copy number profile analysis, Sanger

sequencing and panel sequencing. Admittedly, these methods do not cover all rare *BRAF* (e.g. *RNF130:BRAF*, *CLCN6:BRAF*, *MKRN1:BRAF*, *GNAI1:BRAF* etc.) or *RAF1* fusions or other rarer events. In contrast, Jones et al. detected MAPK pathway gene alterations in 96/96 PAs when applying RNA and whole-genome sequencing [24]. Therefore, it is possible that some of the MC AAP tumors without a characteristic MAPK pathway gene alteration rather harbor rare alterations that we were not able to detect using our approach. Hence, further analyses, such as RNA and whole-genome sequencing, are required to explore possible alternative alterations in the tumors of the MC AAP and, when indicated, to reappraise, whether the absence of MAPK pathway gene alterations may indeed be associated with a worse outcome.

For diagnostic practice it is important to appreciate that the tumors allotted to the MC AAP show overlapping histological and/or molecular features to PA, pilocytic astrocytoma with anaplastic features, PXA and – to some extent – to DMG K27 and to GBM. In particular, PXAs frequently harbor alterations of *BRAF* (typically V600E mutation) combined with loss of *CDKN2A/B* [26, 56] and PAs frequently show a range of MAPK gene alterations [16, 20, 21]. Hence, distinction between the above-named entities may become challenging [30]. Fig 9 provides a suggestion of an algorithm for the diagnosis of AAP. As indicated, immunohistochemical and single parameter molecular analysis may at least help to exclude other glioma classes. Nonetheless, comprehensive molecular investigations (such as DNA methylation profiling and/or gene panel sequencing) may be necessary to definitively confirm this diagnosis.

In conclusion, we demonstrate that MC AAP tumors are characterized by a common DNA methylation profile and recurrent alterations of *NF1*, *BRAF* or *FGFR1* together with *CDKN2A/B* and *ATRX* loss as well as MGMT promoter hypermethylation. AAP most often arises as a primary tumor in the posterior fossa of young to middle-aged adults, although it may possibly also develop secondarily in the context of a lower grade tumor. Further investigations are required, in particular on the clinical behavior of these rare tumors, as our retrospective data is rather fragmented. Nonetheless, our attempt to molecularly characterize histologically defined anaplastic pilocytic astrocytomas may provide a basis for establishing the position of the MC AAP in brain tumor classifications and may – at some stage – enable a refinement of stratification of patients for clinical trials.

References

- 1 Alpers CE, Davis RL, Wilson CB (1982) Persistence and late malignant transformation of childhood cerebellar astrocytoma. Case report. J Neurosurg 57: 548-551 Doi 10.3171/jns.1982.57.4.0548
- 2 Aryee MJ, Jaffe AE, Corrada-Bravo H, Ladd-Acosta C, Feinberg AP, Hansen KD, Irizarry RA (2014) Minfi: a flexible and comprehensive Bioconductor package for the

- analysis of Infinium DNA methylation microarrays. *Bioinformatics* 30: 1363-1369 Doi 10.1093/bioinformatics/btu049
- 3 Azad A, Deb S, Cher L (2009) Primary anaplastic pilocytic astrocytoma. *J Clin Neurosci* 16: 1704-1706 Doi 10.1016/j.jocn.2009.04.012
- 4 Bady P, Sciuscio D, Diserens AC, Bloch J, van den Bent MJ, Marosi C, Dietrich PY, Weller M, Mariani L, Heppner F et al (2012) MGMT methylation analysis of glioblastoma on the Infinium methylation BeadChip identifies two distinct CpG regions associated with gene silencing and outcome, yielding a prediction model for comparisons across datasets, tumor grades, and CIMP-status. *Acta Neuropathol* 124: 547-560 Doi 10.1007/s00401-012-1016-2
- 5 Burkhard C, Di Patre PL, Schuler D, Schuler G, Yasargil MG, Yonekawa Y, Lutolf UM, Kleihues P, Ohgaki H (2003) A population-based study of the incidence and survival rates in patients with pilocytic astrocytoma. *J Neurosurg* 98: 1170-1174 Doi 10.3171/jns.2003.98.6.1170
- 6 Capper DS, D. (2016) MolecularNeuropathology.org - The platform for next generation neuropathology. Reference set (classifier version: 11b2) <https://www.molecularneuropathology.org2016>
- 7 Ceccarelli M, Barthel FP, Malta TM, Sabedot TS, Salama SR, Murray BA, Morozova O, Newton Y, Radenbaugh A, Pagnotta S et al (2016) Molecular Profiling Reveals Biologically Discrete Subsets and Pathways of Progression in Diffuse Glioma. *Cell* 164: 550-563 Doi 10.1016/j.cell.2015.12.028
- 8 Collins VP, Jones DT, Giannini C (2015) Pilocytic astrocytoma: pathology, molecular mechanisms and markers. *Acta Neuropathol* 129: 775-788 Doi 10.1007/s00401-015-1410-7
- 9 Cyrine S, Sonia Z, Mounir T, Badderedine S, Kalthoum T, Hedi K, Moncef M (2013) Pilocytic astrocytoma: a retrospective study of 32 cases. *Clin Neurol Neurosurg* 115: 1220-1225 Doi 10.1016/j.clineuro.2012.11.009
- 10 Ebrahimi A, Skardelly M, Bonzheim I, Ott I, Muhleisen H, Eckert F, Tabatabai G, Schittenhelm J (2016) ATRX immunostaining predicts IDH and H3F3A status in gliomas. *Acta Neuropathol Commun* 4: 60 Doi 10.1186/s40478-016-0331-6
- 11 Felsberg J, Thon N, Eigenbrod S, Hentschel B, Sabel MC, Westphal M, Schackert G, Kreth FW, Pietsch T, Löffler M et al (2011) Promoter methylation and expression of MGMT and the DNA mismatch repair genes MLH1, MSH2, MSH6 and PMS2 in paired primary and recurrent glioblastomas. *Int J Cancer* 129: 659-670 Doi 10.1002/ijc.26083
- 12 Fiechter M, Hewer E, Knecht U, Wiest R, Beck J, Raabe A, Oertel MF (2016) Adult anaplastic pilocytic astrocytoma - a diagnostic challenge? A case series and literature review. *Clin Neurol Neurosurg* 147: 98-104 Doi 10.1016/j.clineuro.2016.06.005
- 13 Gessi M, Engels AC, Lambert S, Rothamel T, von Hornstein S, Collins VP, Denkhaus D, Gnekow A, Pietsch T (2016) Molecular characterization of disseminated pilocytic astrocytomas. *Neuropathol Appl Neurobiol* 42: 273-278 Doi 10.1111/nan.12256
- 14 Groenendijk FH, Taal W, Dubbink HJ, Haarloo CR, Kouwenhoven MC, van den Bent MJ, Kros JM, Dinjens WN (2011) MGMT promoter hypermethylation is a frequent, early, and consistent event in astrocytoma progression, and not correlated with TP53 mutation. *J Neurooncol* 101: 405-417 Doi 10.1007/s11060-010-0274-x
- 15 Gutmann DH, McLellan MD, Hussain I, Wallis JW, Fulton LL, Fulton RS, Magrini V, Demeter R, Wylie T, Kandoth C et al (2013) Somatic neurofibromatosis type 1 (NF1) inactivation characterizes NF1-associated pilocytic astrocytoma. *Genome Res* 23: 431-439 Doi 10.1101/gr.142604.112
- 16 Hasselblatt M, Riesmeier B, Lechtape B, Brentrup A, Stummer W, Albert FK, Sepehrnia A, Ebel H, Gerss J, Paulus W (2011) BRAF-KIAA1549 fusion transcripts are less frequent in pilocytic astrocytomas diagnosed in adults. *Neuropathol Appl Neurobiol* 37: 803-806 Doi 10.1111/j.1365-2990.2011.01193.x
- 17 Hawkins C, Walker E, Mohamed N, Zhang C, Jacob K, Shirinian M, Alon N, Kahn D, Fried I, Scheinmann K et al (2011) BRAF-KIAA1549 fusion predicts better clinical

- outcome in pediatric low-grade astrocytoma. *Clin Cancer Res* 17: 4790-4798 Doi 10.1158/1078-0432.CCR-11-0034
- 18 Hovestadt V, Remke M, Kool M, Pietsch T, Northcott PA, Fischer R, Cavalli FM, Ramaswamy V, Zapatka M, Reifemberger Get al (2013) Robust molecular subgrouping and copy-number profiling of medulloblastoma from small amounts of archival tumour material using high-density DNA methylation arrays. *Acta Neuropathol* 125: 913-916 Doi 10.1007/s00401-013-1126-5
 - 19 Hovestadt V, Zapatka, M. conumee: Enhanced copy-number variation analysis using Illumina DNA methylation arrays. R package version 1.9.0 <http://bioconductor.org/packages/conumee/>
 - 20 Jeuken JW, Wesseling P (2010) MAPK pathway activation through BRAF gene fusion in pilocytic astrocytomas; a novel oncogenic fusion gene with diagnostic, prognostic, and therapeutic potential. *J Pathol* 222: 324-328 Doi 10.1002/path.2780
 - 21 Jones DT, Gronych J, Lichter P, Witt O, Pfister SM (2012) MAPK pathway activation in pilocytic astrocytoma. *Cell Mol Life Sci* 69: 1799-1811 Doi 10.1007/s00018-011-0898-9
 - 22 Jones DT, Hutter B, Jager N, Korshunov A, Kool M, Warnatz HJ, Zichner T, Lambert SR, Ryzhova M, Quang DAet al (2013) Recurrent somatic alterations of FGFR1 and NTRK2 in pilocytic astrocytoma. *Nat Genet* 45: 927-932 Doi 10.1038/ng.2682
 - 23 Jones DT, Kocalkowski S, Liu L, Pearson DM, Ichimura K, Collins VP (2009) Oncogenic RAF1 rearrangement and a novel BRAF mutation as alternatives to KIAA1549:BRAF fusion in activating the MAPK pathway in pilocytic astrocytoma. *Oncogene* 28: 2119-2123 Doi 10.1038/onc.2009.73
 - 24 Jones DTW, Hutter B, Jager N, Korshunov A, Kool M, Warnatz HJ, Zichner T, Lambert SR, Ryzhova M, Quang DAKet al (2013) Recurrent somatic alterations of FGFR1 and NTRK2 in pilocytic astrocytoma. *Nature Genetics* 45: 927-U295 Doi 10.1038/ng.2682
 - 25 Killela PJ, Reitman ZJ, Jiao Y, Bettegowda C, Agrawal N, Diaz LA, Jr., Friedman AH, Friedman H, Gallia GL, Giovannella BCet al (2013) TERT promoter mutations occur frequently in gliomas and a subset of tumors derived from cells with low rates of self-renewal. *Proc Natl Acad Sci U S A* 110: 6021-6026 Doi 10.1073/pnas.1303607110
 - 26 Komine C, Watanabe T, Katayama Y, Yoshino A, Yokoyama T, Fukushima T (2003) Promoter hypermethylation of the DNA repair gene O6-methylguanine-DNA methyltransferase is an independent predictor of shortened progression free survival in patients with low-grade diffuse astrocytomas. *Brain Pathol* 13: 176-184
 - 27 Kovatcheva M, Liao W, Klein ME, Robine N, Geiger H, Crago AM, Dickson MA, Tap WD, Singer S, Koff A (2017) ATRX is a regulator of therapy induced senescence in human cells. *Nature Communications* 8: Doi ARTN 38610.1038/s41467-017-00540-5
 - 28 Krijthe JH (2015) Rtsne: T-Distributed Stochastic Neighbor Embedding using a Barnes-Hut Implementation <https://github.com/jkrijthe/Rtsne>
 - 29 Louis DN, Ohgaki H, Wiestler OD, Cavenee WK (2016) World Health Organization Histological Classification of Tumours of the Central Nervous System. International Agency for Research on Cancer, Lyon, France
 - 30 Matyja E, Grajkowska W, Stepień K, Naganska E (2016) Heterogeneity of histopathological presentation of pilocytic astrocytoma - diagnostic pitfalls. A review. *Folia Neuropathol* 54: 197-211
 - 31 Mazar T, Pankov A, Johnson BE, Hong C, Hamilton EG, Bell RJ, Smirnov IV, Reis GF, Phillips JJ, Barnes MJ et al (2015) DNA Methylation and Somatic Mutations Converge on the Cell Cycle and Define Similar Evolutionary Histories in Brain Tumors. *Cancer Cell* 28: 307-317 Doi 10.1016/j.ccell.2015.07.012
 - 32 McPherson A, Hormozdiari F, Zayed A, Giuliany R, Ha G, Sun MG, Griffith M, Heravi Moussavi A, Senz J, Melnyk Net al (2011) deFuse: an algorithm for gene fusion discovery in tumor RNA-Seq data. *PLoS Comput Biol* 7: e1001138 Doi 10.1371/journal.pcbi.1001138
 - 33 Mellai M, Monzeglio O, Piazzini A, Caldera V, Annovazzi L, Cassoni P, Valente G, Cordera S, Mocellini C, Schiffer D (2012) MGMT promoter hypermethylation and its

- associations with genetic alterations in a series of 350 brain tumors. *J Neurooncol* 107: 617-631 Doi 10.1007/s11060-011-0787-y
- 34 Olar A, Wani KM, Wilson CD, Zadeh G, DeMonte F, Jones DT, Pfister SM, Sulman EP, Aldape KD (2017) Global epigenetic profiling identifies methylation subgroups associated with recurrence-free survival in meningioma. *Acta Neuropathol* 133: 431-444 Doi 10.1007/s00401-017-1678-x
 - 35 Pajtler KW, Witt H, Sill M, Jones DT, Hovestadt V, Kratochwil F, Wani K, Tatevossian R, Punchihewa C, Johann Pet al (2015) Molecular Classification of Ependymal Tumors across All CNS Compartments, Histopathological Grades, and Age Groups. *Cancer Cell* 27: 728-743 Doi 10.1016/j.ccell.2015.04.002
 - 36 Pathak P, Kumar A, Jha P, Purkait S, Faruq M, Suri A, Suri V, Sharma MC, Sarkar C (2017) Genetic alterations related to BRAF-FGFR genes and dysregulated MAPK/ERK/mTOR signaling in adult pilocytic astrocytoma. *Brain Pathol* 27: 580-589 Doi 10.1111/bpa.12444
 - 37 Pekmezci M, Rice T, Molinaro AM, Walsh KM, Decker PA, Hansen H, Sicotte H, Kollmeyer TM, McCoy LS, Sarkar Get al (2017) Adult infiltrating gliomas with WHO 2016 integrated diagnosis: additional prognostic roles of ATRX and TERT. *Acta Neuropathol* 133: 1001-1016 Doi 10.1007/s00401-017-1690-1
 - 38 Quillien V, Lavenu A, Karayan-Tapon L, Carpentier C, Labussiere M, Lesimple T, Chinot O, Wager M, Honnorat J, Saikali Set al (2012) Comparative assessment of 5 methods (methylation-specific polymerase chain reaction, methylight, pyrosequencing, methylation-sensitive high-resolution melting, and immunohistochemistry) to analyze O6-methylguanine-DNA-methyltransferase in a series of 100 glioblastoma patients. *Cancer* 118: 4201-4211 Doi 10.1002/cncr.27392
 - 39 Raabe EH, Lim KS, Kim JM, Meeker A, Mao XG, Nikkhah G, Maciaczyk J, Kahlert U, Jain D, Bar Eet al (2011) BRAF activation induces transformation and then senescence in human neural stem cells: a pilocytic astrocytoma model. *Clin Cancer Res* 17: 3590-3599 Doi 10.1158/1078-0432.CCR-10-3349
 - 40 Reifenberger G, Hentschel B, Felsberg J, Schackert G, Simon M, Schnell O, Westphal M, Wick W, Pietsch T, Loeffler Met al (2012) Predictive impact of MGMT promoter methylation in glioblastoma of the elderly. *Int J Cancer* 131: 1342-1350 Doi 10.1002/ijc.27385
 - 41 Reuss DE, Kratz A, Sahm F, Capper D, Schrimpf D, Koelsche C, Hovestadt V, Bewerunge-Hudler M, Jones DT, Schittenhelm Jet al (2015) Adult IDH wild type astrocytomas biologically and clinically resolve into other tumor entities. *Acta Neuropathol* 130: 407-417 Doi 10.1007/s00401-015-1454-8
 - 42 Reuss DE, Sahm F, Schrimpf D, Wiestler B, Capper D, Koelsche C, Schweizer L, Korshunov A, Jones DT, Hovestadt Vet al (2015) ATRX and IDH1-R132H immunohistochemistry with subsequent copy number analysis and IDH sequencing as a basis for an "integrated" diagnostic approach for adult astrocytoma, oligodendroglioma and glioblastoma. *Acta Neuropathol* 129: 133-146 Doi 10.1007/s00401-014-1370-3
 - 43 Rodriguez EF, Scheithauer BW, Giannini C, Ryneerson A, Cen L, Hoesley B, Gilmer-Flynn H, Sarkaria JN, Jenkins S, Long Jet al (2011) PI3K/AKT pathway alterations are associated with clinically aggressive and histologically anaplastic subsets of pilocytic astrocytoma. *Acta Neuropathol* 121: 407-420 Doi 10.1007/s00401-010-0784-9
 - 44 Rodriguez FJ, Scheithauer BW, Burger PC, Jenkins S, Giannini C (2010) Anaplasia in pilocytic astrocytoma predicts aggressive behavior. *Am J Surg Pathol* 34: 147-160 Doi 10.1097/PAS.0b013e3181c75238
 - 45 Rohrich M, Koelsche C, Schrimpf D, Capper D, Sahm F, Kratz A, Reuss J, Hovestadt V, Jones DT, Bewerunge-Hudler Met al (2016) Methylation-based classification of benign and malignant peripheral nerve sheath tumors. *Acta Neuropathol* 131: 877-887 Doi 10.1007/s00401-016-1540-6
 - 46 Roth JJ, Santi M, Rorke-Adams LB, Harding BN, Busse TM, Tooke LS, Biegel JA (2014) Diagnostic application of high resolution single nucleotide polymorphism array

- analysis for children with brain tumors. *Cancer Genet* 207: 111-123 Doi 10.1016/j.cancergen.2014.03.002
- 47 Sahm F, Schrimpf D, Jones DT, Meyer J, Kratz A, Reuss D, Capper D, Koelsche C, Korshunov A, Wiestler B et al (2016) Next-generation sequencing in routine brain tumor diagnostics enables an integrated diagnosis and identifies actionable targets. *Acta Neuropathol* 131: 903-910 Doi 10.1007/s00401-015-1519-8
- 48 Sahm F, Schrimpf D, Stichel D, Jones DTW, Hielscher T, Schefzyk S, Okonechnikov K, Koelsche C, Reuss DE, Capper D et al (2017) DNA methylation-based classification and grading system for meningioma: a multicentre, retrospective analysis. *Lancet Oncol* 18: 682-694 Doi 10.1016/S1470-2045(17)30155-9
- 49 Singh D, Chan JM, Zoppoli P, Niola F, Sullivan R, Castano A, Liu EM, Reichel J, Porrati P, Pellegatta S et al (2012) Transforming fusions of FGFR and TACC genes in human glioblastoma. *Science* 337: 1231-1235 Doi 10.1126/science.1220834
- 50 Stuer C, Vilz B, Majores M, Becker A, Schramm J, Simon M (2007) Frequent recurrence and progression in pilocytic astrocytoma in adults. *Cancer* 110: 2799-2808 Doi 10.1002/cncr.23148
- 51 Sturm D, Bender S, Jones DT, Lichter P, Grill J, Becher O, Hawkins C, Majewski J, Jones C, Costello JF et al (2014) Paediatric and adult glioblastoma: multiform (epi)genomic culprits emerge. *Nat Rev Cancer* 14: 92-107 Doi 10.1038/nrc3655
- 52 Sturm D, Orr BA, Toprak UH, Hovestadt V, Jones DT, Capper D, Sill M, Buchhalter I, Northcott PA, Leis I et al (2016) New Brain Tumor Entities Emerge from Molecular Classification of CNS-PNETs. *Cell* 164: 1060-1072 Doi 10.1016/j.cell.2016.01.015
- 53 Sturm D, Witt H, Hovestadt V, Khuong-Quang DA, Jones DT, Konermann C, Pfaff E, Tonjes M, Sill M, Bender S et al (2012) Hotspot mutations in H3F3A and IDH1 define distinct epigenetic and biological subgroups of glioblastoma. *Cancer Cell* 22: 425-437 Doi 10.1016/j.ccr.2012.08.024
- 54 Theeler BJ, Yung WK, Fuller GN, De Groot JF (2012) Moving toward molecular classification of diffuse gliomas in adults. *Neurology* 79: 1917-1926 Doi 10.1212/WNL.0b013e318271f7cb
- 55 Wang K, Li M, Hakonarson H (2010) ANNOVAR: functional annotation of genetic variants from high-throughput sequencing data. *Nucleic Acids Res* 38: e164 Doi 10.1093/nar/gkq603
- 56 Weber RG, Hoischen A, Ehrler M, Zipper P, Kaulich K, Blaschke B, Becker AJ, Weber-Mangal S, Jauch A, Radlwimmer B et al (2007) Frequent loss of chromosome 9, homozygous CDKN2A/p14(ARF)/CDKN2B deletion and low TSC1 mRNA expression in pleomorphic xanthoastrocytomas. *Oncogene* 26: 1088-1097 Doi 10.1038/sj.onc.1209851
- 57 Yong EX, McKelvie P, Murphy M, Wang YY (2014) Anaplastic pilocytic astrocytoma. *J Clin Neurosci* 21: 1993-1996 Doi 10.1016/j.jocn.2014.02.014
- 58 Zacher A, Kaulich K, Stepanow S, Wolter M, Kohrer K, Felsberg J, Malzkorn B, Reifenberger G (2017) Molecular Diagnostics of Gliomas Using Next Generation Sequencing of a Glioma-Tailored Gene Panel. *Brain Pathol* 27: 146-159 Doi 10.1111/bpa.12367
- 59 Zhang J, Wu G, Miller CP, Tatevossian RG, Dalton JD, Tang B, Orisme W, Punchihewa C, Parker M, Qaddoumi I et al (2013) Whole-genome sequencing identifies genetic alterations in pediatric low-grade gliomas. *Nat Genet* 45: 602-612 Doi 10.1038/ng.2611

Figure 1

t-SNE analysis of 102 cases with histological features compatible with the diagnosis of anaplastic pilocytic astrocytoma, indicated in black, and 158 reference cases of established glioma methylation classes, indicated in different colors. Tumors of the same class are depicted in one color. For this analysis the 20,000 most variably methylated CPG islands were used. 83 of the histologically defined anaplastic pilocytic astrocytomas (colored in black) formed one group intermixed by only few other cases and were designated as DNA methylation class anaplastic astrocytoma with piloid features (AAP). 19 histologically defined anaplastic pilocytic astrocytomas showed similarities to reference methylation classes and therefore grouped within these classes in the t-SNE. Reference methylation classes: GBM G34 - glioblastoma, IDH wildtype, H3 G34 mutant; DMG K27 - diffuse midline glioma, H3 K27M mutant; GBM MID - glioblastoma, IDH wildtype, subclass midline; GBM MES - glioblastoma, IDH wildtype, subclass mesenchymal; GBM RTK I - glioblastoma, IDH wildtype, subclass RTK I; GBM RTK II - glioblastoma, IDH wildtype, subclass RTK II; PXA - (anaplastic) pleomorphic xanthoastrocytoma; DLGNT - diffuse leptomeningeal glioneuronal tumor; PA SUP - low grade glioma, subclass hemispheric pilocytic astrocytoma and ganglioglioma; PA MID - low grade glioma, subclass midline pilocytic astrocytoma; PA PF - low grade glioma, subclass posterior fossa pilocytic astrocytoma; DNET - low grade glioma, dysembryoplastic neuroepithelial tumor.

Figure 2

Clinical characteristics of the DNA methylation class AAP: a) tumor localization throughout the central nervous system; b) age distribution; c) distribution of clinical presentation as either primary lesion or as lesion with either high grade, low grade or unknown grade precursor lesion.

Figure 3

Histological features of the DNA methylation class AAP: in n=74 cases sufficient material for evaluation was available.

Figure 4

Histology and immunohistochemistry of DNA methylation class AAP (MC AAP): a) HE stained section depicting a moderately cell dense, moderately pleomorphic glioma with multiple eosinophilic granular bodies (black arrows), a mitotic figure (white arrow in the inset) and a Rosenthal fiber (white asterisk in the inset; 400-fold magnification); b) HE of another MC AAP tumor with glomeruloid vessel proliferation (asterisks; 400-fold magnification); c) HE of another, more piloid MC AAP tumor with patchy necrosis in the lower left of the micrograph (400-fold magnification); d) ATRX immunohistochemistry (400-fold magnification), the tumor cell nuclei show loss of ATRX expression, whereas nuclear ATRX expression in vessels and inflammatory cells is retained; e) H3 K27M immunohistochemistry (400-fold magnification), negative H3 K27M staining in all but one case; f) IDH1 R132H

immunohistochemistry (400-fold magnification), all investigated lesions were negative for IDH1 R132H.

Figure 5

Single case examples and summary copy number profiles (CNPs) of conventional pilocytic astrocytoma (PA) and the methylation class anaplastic astrocytoma with piloid features (MC AAP): a) example of a CNP of conventional PA, the blue arrow indicates a *KIAA1549:BRAF* fusion, other CNP aberrations are rare; b) example of a CNP of an MC AAP tumor, the blue arrows indicate a *KIAA1549:BRAF* fusion and a *CDKN2A/B* deletion, numerous further chromosomal gains and losses are apparent; c) summary CNP of conventional PA indicating a high fraction of cases with a *KIAA1549:BRAF* fusion (blue arrow) and whole chromosomal gains in rare cases, other chromosomal aberrations including chromosomal losses are rarely encountered; d) summary CNP of MC AAP with a smaller proportion of cases harboring *KIAA1549:BRAF* and a high proportion of cases with *CDKN2A/B* deletion (both indicated by blue arrows), numerous further chromosomal gains and losses are observed, particularly gains of chromosome 12q and 17q, losses of chromosomes 1p, 8p and 19q as well as gains, losses or complex changes on chromosome 9p.

Figure 6

Summary of molecular alterations and patient characteristics for the methylation class anaplastic astrocytoma with piloid features. For molecular alterations, black fields indicate the presence and blue fields the absence of the respective alteration. Grey fields indicate that the lesion was not tested for the specific alteration or that the respective parameter was not determinable. Abbreviations: mut – mutation, del – deletion, fus – fusion, meth – methylated.

Figure 7

t-SNE of DNA methylation profiles of 102 cases with histological features compatible with the diagnosis of anaplastic pilocytic astrocytoma (APA hist; blue) and 158 reference gliomas colored identically to Figure 1 together with 29 “PA like low-grade gliomas” (PA-like LGG) from The Cancer Genome Atlas [8] (black triangles) using the 20,000 most variably methylated CPG islands. Ten of 29 PA-like LGG tumors (7 patients*) showed highest similarity to the MC AAP (falling in the same area within the t-SNE) while 14 tumors show higher similarities with low-grade glioma reference classes and 5 tumors show methylation profile similarities with glioblastoma classes. For group abbreviations see legend of Figure 1.

* Two patients are represented with primary tumor and recurrence(s): 1/1*/1** – primary tumor/first recurrence/second recurrence of patient 1; 2/2* – primary tumor/recurrence of patient 2

Figure 8

Outcome analysis of patients with tumors of the methylation class anaplastic astrocytoma with piloid features (MC AAP): a) Kaplan Meier analysis of overall survival of MC AAP in comparison to reference glioma classes indicates an intermediate outcome reminiscent of IDH mutant glioblastoma; b) MC AAP outcome stratified by detection of a characteristic MAPK pathway alteration in this study indicates a worse outcome when no such alteration is detected; c) no associations with outcome were observed for MGMT promoter methylation status or for d) stratification into cases with altered or retained ATRX. From 41 cases with survival data, information about the presence or absence of a MAPK alteration was available for 34 patients, information about methylation or non-methylation of the MGMT promoter was available for 39 patients and information about ATRX status was available for 38 patients.

Abbreviations: PA – conventional pilocytic astrocytoma; PXA – pleomorphic xanthoastrocytoma; A III IDH – anaplastic astrocytoma, IDH mutant, WHO grade III; GBM IDH mut – glioblastoma, IDH mutant, WHO grade IV; GBM IDH wt – glioblastoma, IDH wildtype, WHO grade IV; mut – mutation; alt – alteration; charact. – characteristic; meth – methylated; unmeth – unmethylated, wt- wildtype; OS – overall survival

Figure 9

Diagnostic considerations for the classification of anaplastic astrocytoma with piloid features (AAP): PA – conventional pilocytic astrocytoma; PXA – pleomorphic xanthoastrocytoma; GBM – glioblastoma; DMG – diffuse midline glioma; MC AAP – methylation class anaplastic astrocytoma with piloid features

Online Resource 1

Antibodies used for immunohistochemistry.

Online Resource 2

Primers used for targeted sequencing.

Online Resource 3

PCR conditions for targeted sequencing.

Online Resource 4

List of genes examined by panel sequencing.

Online Resource 5

Unsupervised clustering of DNA methylation patterns of 102 cases with histological features compatible with the diagnosis of anaplastic pilocytic astrocytoma with 158 reference gliomas from reference methylation classes (as in Figure 1 and 7) using the 20,000 most variably methylated CpG islands. Methylation classes are given as colored bars under “Case Category”. Localization and MGMT promoter methylation status are shown as colored bars below. Unsupervised clustering demonstrates that the majority of histologically defined anaplastic pilocytic astrocytomas (APA hist) fall into one DNA methylation cluster. Notably,

DLGNTs and single cases of DMG K27 show a high relatedness to this cluster and divide the MC AAP into two possible subclusters (A and B). Further molecular analysis did not identify differences between these putative subclusters and the subclusters were not stable when clustering was repeated with other specifications. As in the t-SNE analysis a fraction of the histologically defined anaplastic pilocytic astrocytomas cluster into other molecular classes. These cases are highly overlapping with the cases that were re-classified by t-SNE. Abbreviations: GBM G34 - glioblastoma, IDH wildtype, H3 G34 mutant; DMG K27 - diffuse midline glioma, H3 K27M mutant; GBM MID - glioblastoma, IDH wildtype, subclass midline; GBM MES - glioblastoma, IDH wildtype, subclass mesenchymal; GBM RTK I - glioblastoma, IDH wildtype, subclass RTK I; GBM RTK II - glioblastoma, IDH wildtype, subclass RTK II; PXA - (anaplastic) pleomorphic xanthoastrocytoma; DLGNT - diffuse leptomeningeal glioneuronal tumor; PA SUP - low grade glioma, subclass hemispheric pilocytic astrocytoma and ganglioglioma; PA MID - low grade glioma, subclass midline pilocytic astrocytoma; PA PF - low grade glioma, subclass posterior fossa pilocytic astrocytoma; DNET - low grade glioma, dysembryoplastic neuroepithelial tumor.

Online Resource 6

Re-classified and non-classifiable cases of the initial series of 102 histologically defined anaplastic pilocytic astrocytomas (see also Online Resources 7 and 8). A Legend with abbreviations is listed below. (NEC – not elsewhere classified)

Online Resource 7

Examples of re-classified and non-classifiable cases (see also Online Resource 6): a) HE (400-fold magnification) and copy number profile (CNP) of a lesion (case 4* in Online Resource 6) which was re-classified as conventional PA and displays only few chromosomal aberrations, except for a KIAA1549:BRAF fusion (blue arrow); b) HE (400-fold magnification) and CNP of a lesion (case 9* in Online Resource 6) which was re-classified as glioblastoma of the midline and displays numerous chromosomal aberrations, among these a *PDGFRα* amplification (blue arrow), this patient is known to suffer from NF1; c) HE (400-fold magnification) and CNP of a tumor (case 18* in Online Resource 6) which was non-classifiable, as histologic features were reminiscent of a pleomorphic astrocytic glioma, methylation profile was allotted to the reference group of dysembryoplastic neuroepithelial tumor and the CNP showed numerous whole chromosomal gains.

Online Resource 8

Examples of re-classified and non-classifiable cases (see also Online Resource 6): a) HE and b) BRAF V600E immunohistochemistry (both 400-fold magnification) of a tumor which was re-classified as pleomorphic xanthoastrocytoma due to methylation profile, positivity for BRAF V600E and a *CDKN2A/B* deletion (case 7* in Online Resource 6); c) HE and d) H3 K27M immunohistochemistry (both 400-fold magnification) of a case which fell into the methylation class DMG K27, showed a H3 K27M mutation and was accordingly re-classified as DMG K27 (case 8* in Online Resource 6); e) HE and f) ATRX immunohistochemistry (both 400-fold magnification) of a lesion which was non-classifiable, as DNA methylation profile was allotted to PA SUP, morphology was PXA like and no *BRAF* alterations, but ATRX and *CDKN2A/B* loss were apparent (case 14* in Online Resource 6).

Online Resource 9

- a) HE and b) H3 K27M immunohistochemistry (400-fold magnification) of a case out of the methylation class anaplastic astrocytoma with piloid features with H3 K27M mutation.

Online Resource 10

Kaplan-Meier analysis of patients with MC AAP tumors stratified for characteristic MAPK pathway gene alterations. From 41 cases with survival data, a sum of 32 patients had either exactly one of the indicated MAPK gene alterations or no characteristic MAPK gene alteration. Differences between the groups were not statistically significant. alt - alteration, fus - fusion, charact. – characteristic; OS – overall survival

Online Resource 11

Kaplan-Meier analysis of patients with MC AAP tumors stratified by histological criteria: a) by presence or absence of necrosis; b) by mitotic count. Among 41 patients with survival data comprehensive histological re-evaluation could be performed in 38 cases. Differences in overall survival were not statistically significant. (OS – overall survival)

Online Resource 12

Kaplan-Meier analysis of patients with MC AAP tumors stratified for tumors with histological diagnoses as anaplastic pilocytic astrocytoma on first resection vs. those that were histologically diagnosed as anaplastic pilocytic astrocytoma on re-resection. Among 41 patients with survival data information about the kind of resection (1st or other) was available in 39 cases. Differences in overall survival were not statistically significant. (OS – overall survival)

Fig 1

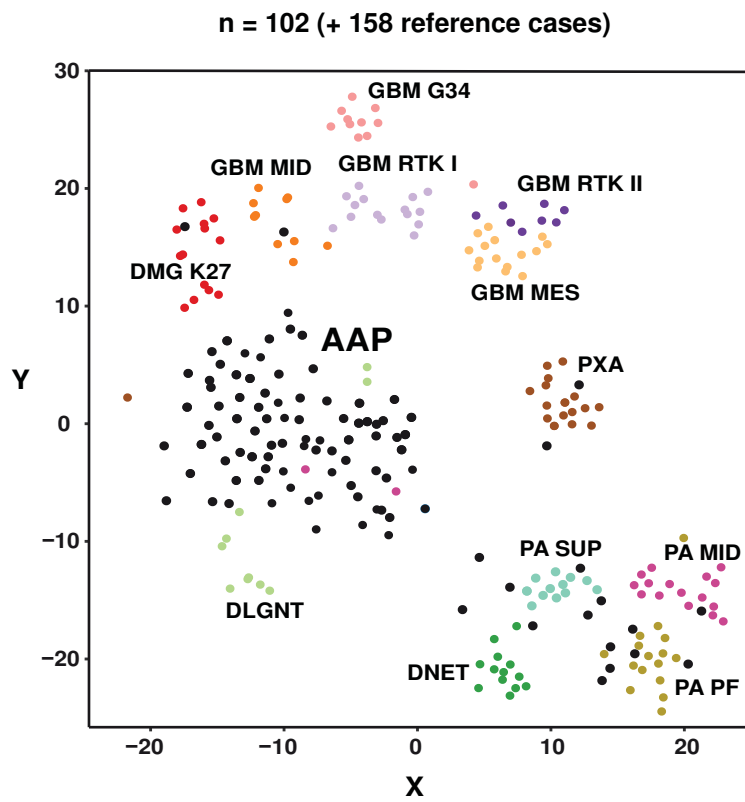

Fig 2

a



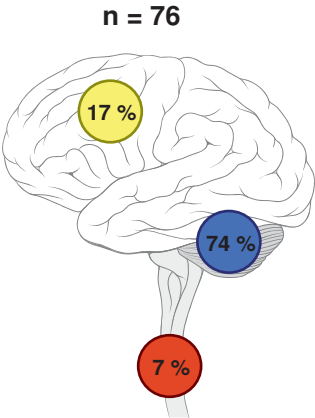

b



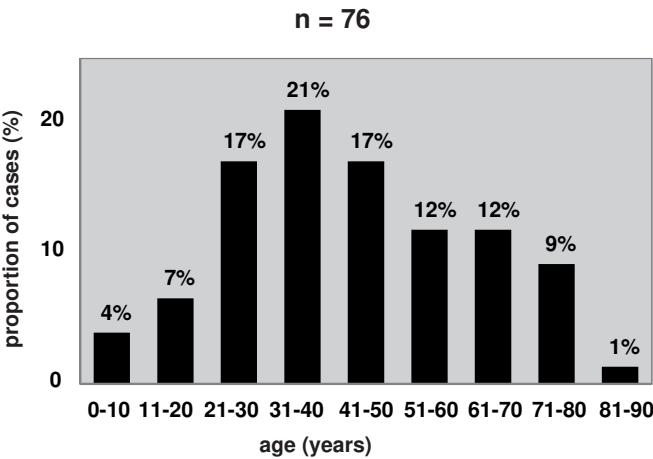

c

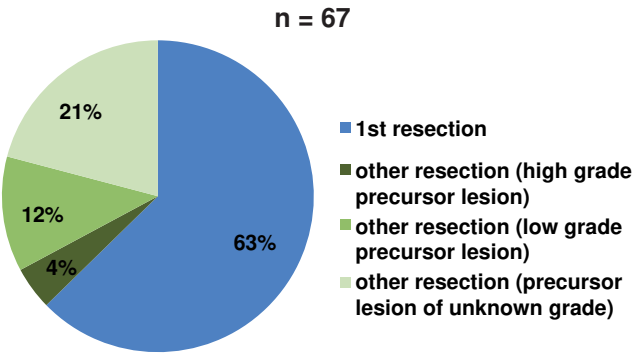

Fig 3

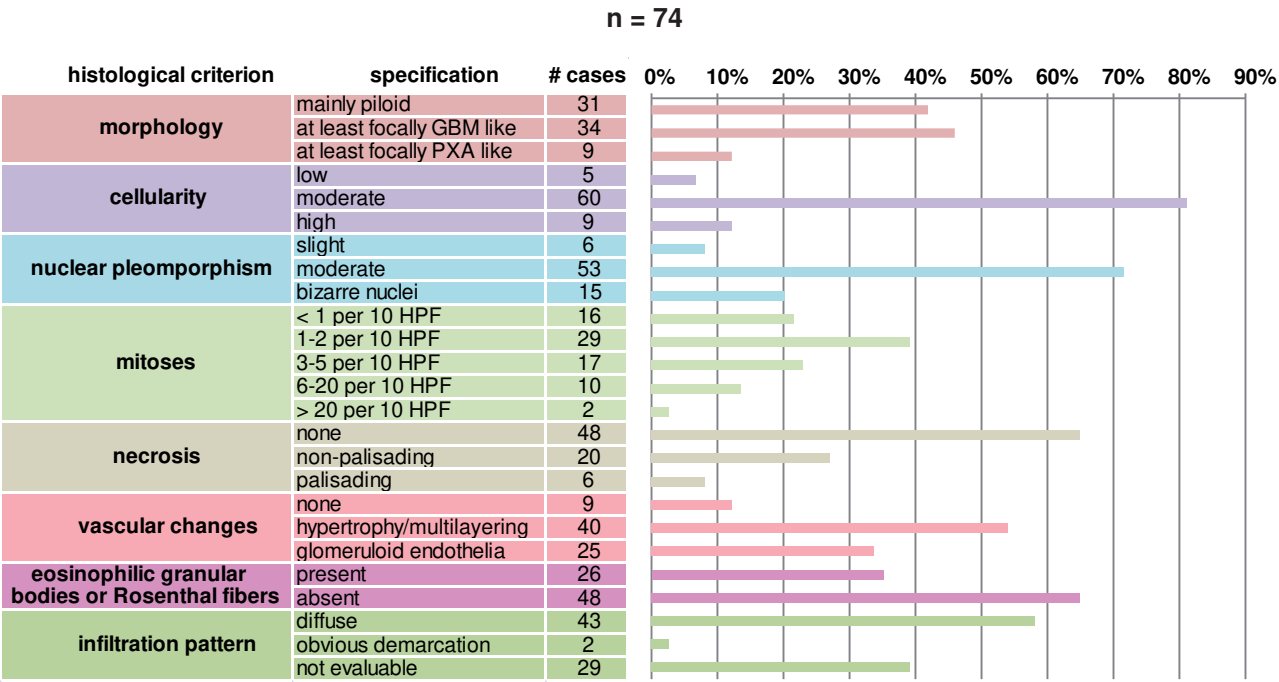

Fig 4

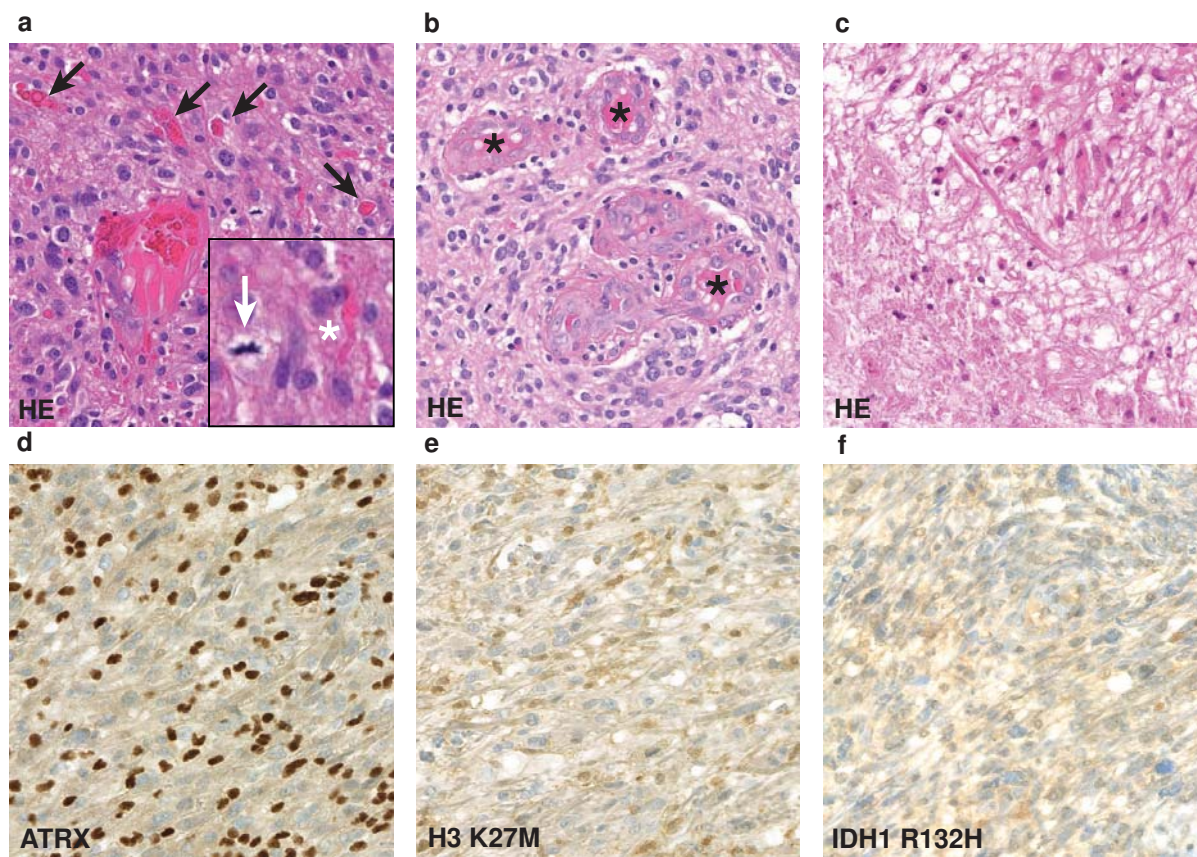

Fig 5

a



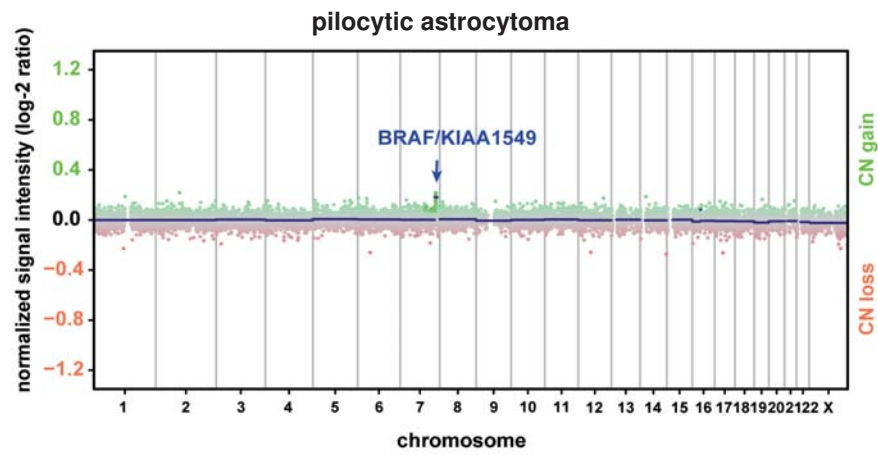

b



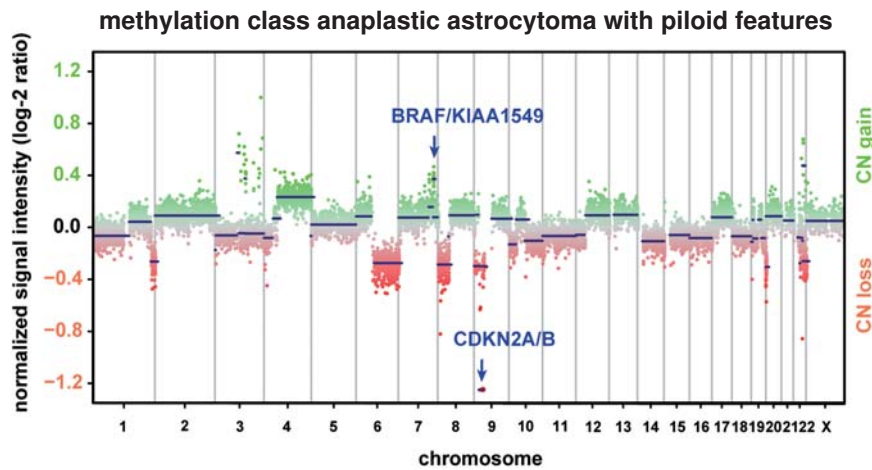

c



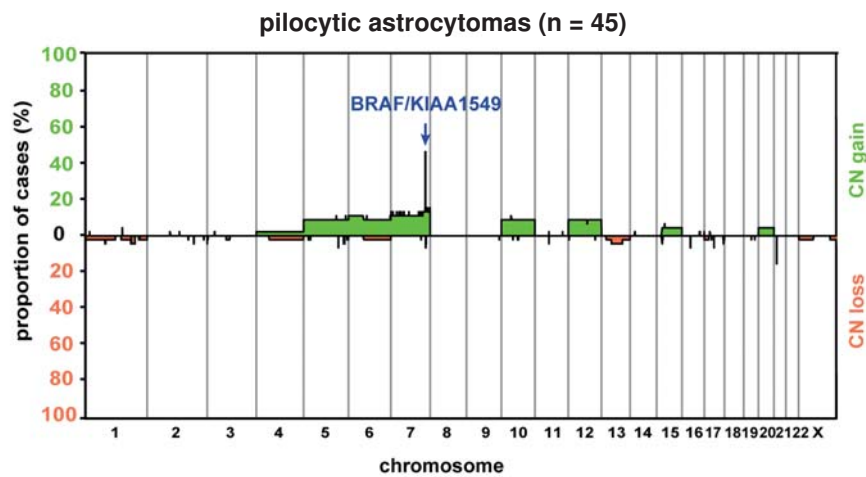

d

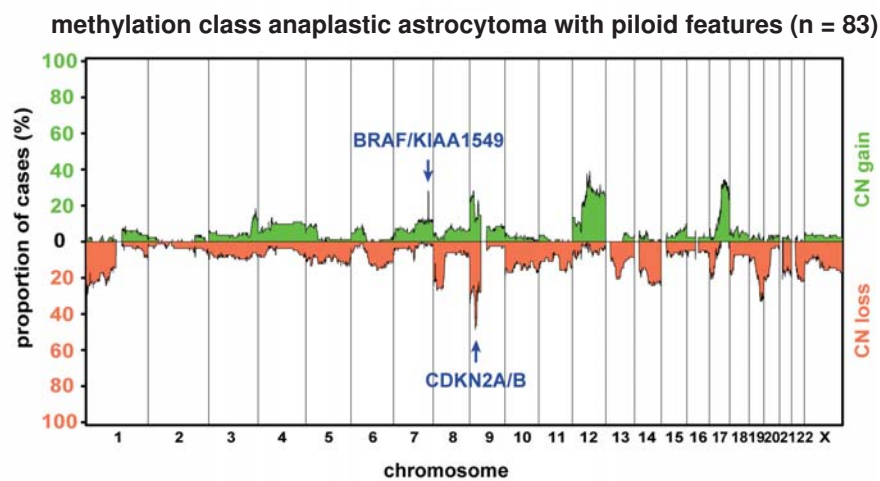

Fig 6

n = 83

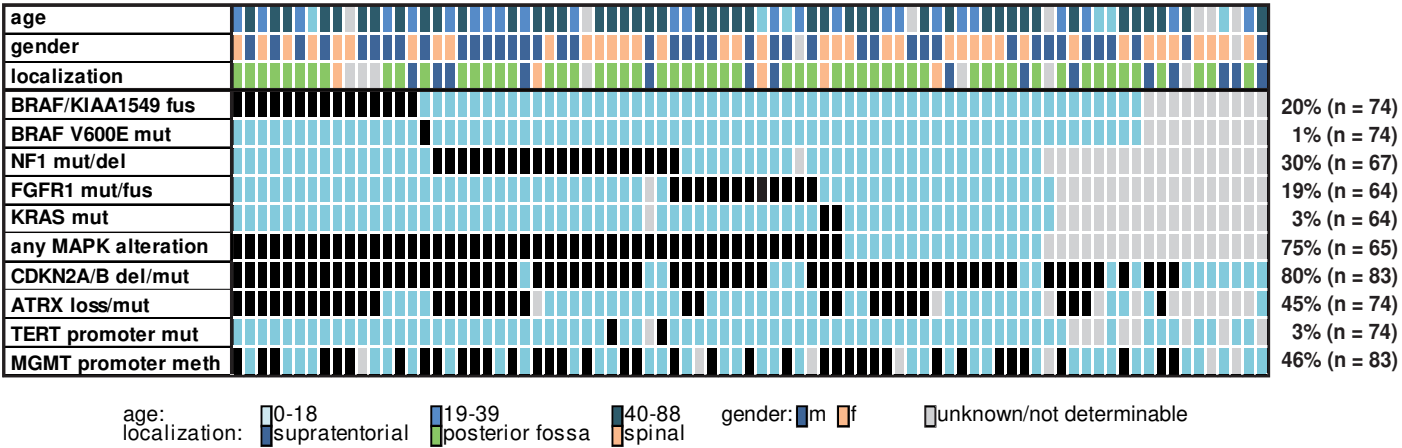

Fig 7

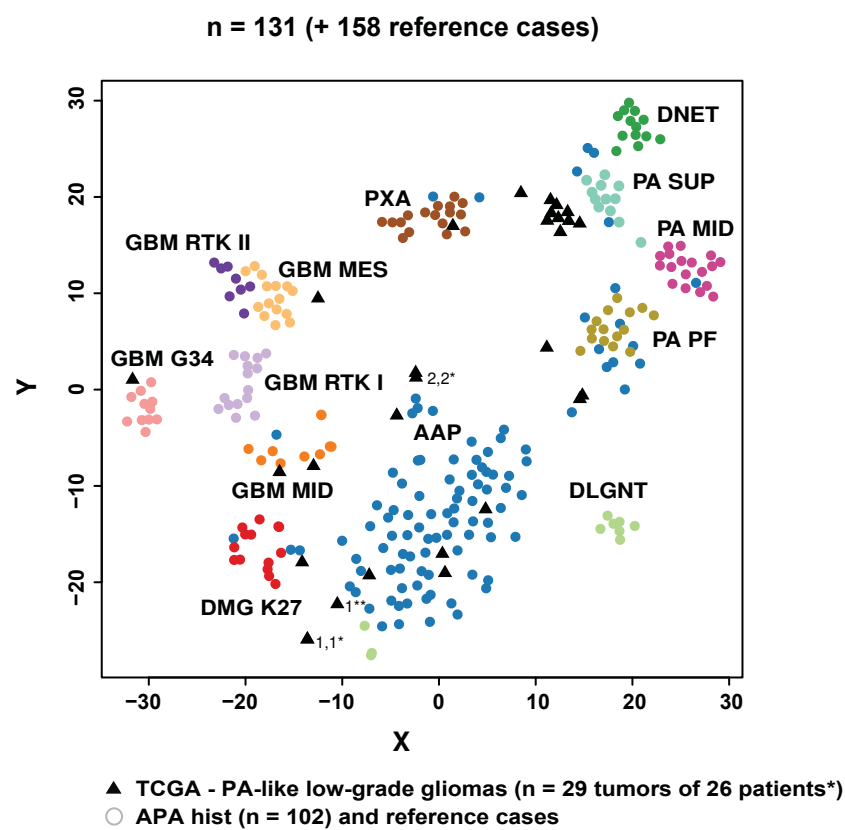

Fig 8

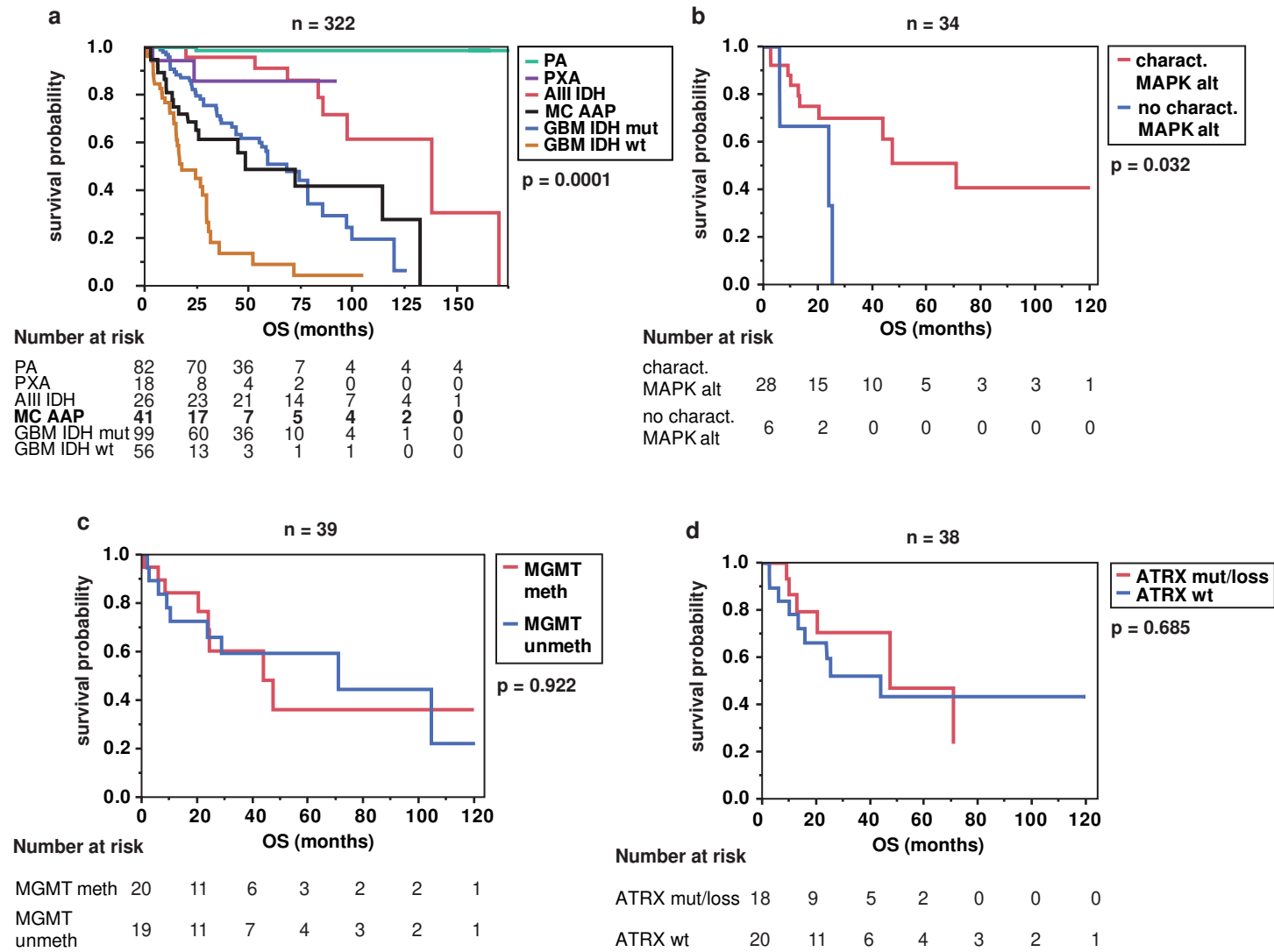

Fig 9



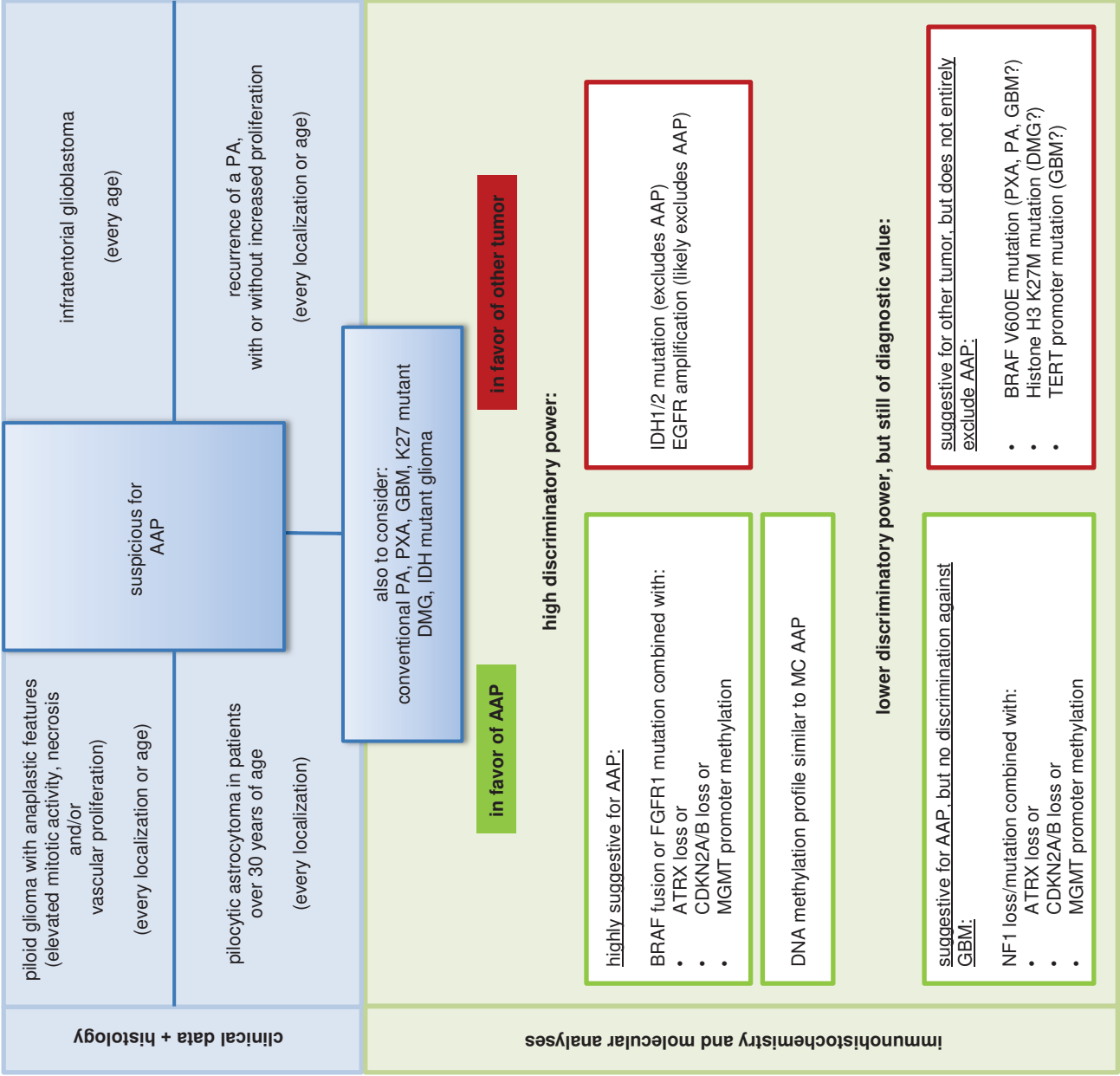

Online Recource 1: Antibodies used for immunohistochemistry

Antibody	Manufacturer	Clone	Catalogue No.	Pretreatment	Antibody dilution	Antibody incubation
ATRX	Sigma-Aldrich	poly-clonal	HPA001906	CC1, 90 min	1:200	120 min
H3.3 K27M	Merck Millipore	poly-clonal	ABE419	CC1, 64 min	1:500	32 min
IDH1 R132H	Dianova	H09	DIA-H09	CC1, 64 min	1:25	32 min
BRAF V600E	Roche	VE1	790-4855	CC1, 64 min	1:5	32 min

"Anaplastic astrocytoma with piloid features, a novel molecular class of IDH wildtype glioma with recurrent MAPK pathway, CDKN2A/B and ATRX alterations", Acta Neuropathologica, Reinhardt et al., correspondence: Prof. Dr. David Capper, Institut für Neuropathologie, Charité - Universitätsmedizin Berlin, Charitéplatz 1, 10117 Berlin, Tel. +49 30 450 536498 / Fax +49 30 450 536940, E-mail: david.capper@charite.de

Online Resource 2: Primers used for Sanger Sequencing (amplification)

gene	accession number	primer sequence
H3F3A	NM_002107.4	forward 5'-CATGGCTCGTACAAAGCAGA-3'
		reverse 5'-CAAGAGAGACTTTGTCCCATTTTT-3'
BRAF	NM_004333	forward 5'- TCATAATGCTTGCTCTGATAGGA-3'
		reverse 5'-GGCCAAAAATTTAATCAGTGGA-3'
IDH1	NM_005896	forward 5'-TGATGAGAAGAGGGTTGAGGA-3'
		reverse 5'-GCAAAATCACATTATTGCCAAC-3'
IDH2	NM_002168	forward 5'-GCTGCAGTGGGACCACTATT-3'
		reverse 5'-CTCCACCCTGGCCTACCT-3'
TERT promoter	NC_000005.9	forward 5'-TTCGCGGGCACAGACG-3'
		reverse 5'-GGCCGCGGAAAGGAAG-3'

"Anaplastic astrocytoma with piloid features, a novel molecular class of IDH wildtype glioma with recurrent MAPK pathway, CDKN2A/B and ATRX alterations", Acta Neuropathologica, Reinhardt et al., correspondence: Prof. Dr. David Capper, Institut für Neuropathologie, Charité - Universitätsmedizin Berlin, Charitéplatz 1, 10117 Berlin, Tel. +49 30 450 536498 / Fax +49 30 450 536940, E-mail: david.capper@charite.de

Online Resource 3: PCR conditions for Sanger Sequencing

amplification step	temperature (°C)	duration (s)	cycles
initial denaturation	95	120	1
denaturation	94	30	35-36
annealing	57 (62 for TERT)	30	35-36
elongation	72	25	35-36

"Anaplastic astrocytoma with piloid features, a novel molecular class of IDH wildtype glioma with recurrent MAPK pathway, CDKN2A/B and ATRX alterations", Acta Neuropathologica, Reinhardt et al., correspondence: Prof. Dr. David Capper, Institut für Neuropathologie, Charité - Universitätsmedizin Berlin, Charitéplatz 1, 10117 Berlin, Tel. +49 30 450 536498 / Fax +49 30 450 536940, E-mail: david.capper@charite.de

Online Resource 4: Panel genes

ABL1	FGFR4	NBN
ACVR1	FLT3	NDRG2
AKT1	FOXO3	NF1
AKT2	FUBP1	NF2
AKT3	GABRA6	NOTCH1
ALK	GNA11	NOTCH2
APC	GNAQ	NRAS
ARID1A	GNAS	NTRK2
ARID1B	H2AFX	PCDH8
ARID2	H3F3A	PDGFRA
ATM	HDAC2	PIK3C2G
ATR	HIST1H3B	PIK3CA
ATRX	HIST1H3C	PIK3R1
BCOR	HNF1A	PPM1D
BRAF	HRAS	PRKAR1A
BRCA1	IDH1	PTCH1
BRCA2	IDH2	PTCH2
BRPF1	IDO2	PTEN
BRPF3	JAK2	PTPN11
C11ORF95	JAK3	Rad50
CCND1	KDM6A	RAF1
CCND2	KDR	RB1
CDH1	KIAA0182	RET
CDK4	KIT	SETD2
CDK6	KLF4	SMAD4
CDKN2A	KLK1	SMARCA2
CDKN2B	KRAS	SMARCA4
CDKN2C	LDB1	SMARCB1
CHEK2	LZTR1	SMARCD1
CHEK2	MDM2	SMARCD2
CIC	MDM4	SMARCE1
CREBBP	MET	SMO
CSF1R	MGMT	STAG2
CTNNB1	MLH1	SUFU
D2HGDH	MLL2	TBR1
DAXX	MPL	TCF4
DDX3X	MRE11A	TERT
DICER1	MSH2	TP53
EGFR	MSH6	TRAF7
EZH2	MYB	TSC1
FBXW7	MYBL1	TSC2
FGFR1	MYC	VHL
FGFR2	MYCN	
FGFR3	MYL1	

“Anaplastic astrocytoma with piloid features, a novel molecular class of IDH wildtype glioma with recurrent MAPK pathway, CDKN2A/B and ATRX alterations”, Acta Neuropathologica, Reinhardt et al., correspondence: Prof. Dr. David Capper, Institut für Neuropathologie, Charité - Universitätsmedizin Berlin, Charitéplatz 1, 10117 Berlin, Tel. +49 30-450 536498 / Fax -450 536940, E-mail: david.capper@charite.de

n = 102 (+ 158 reference cases)



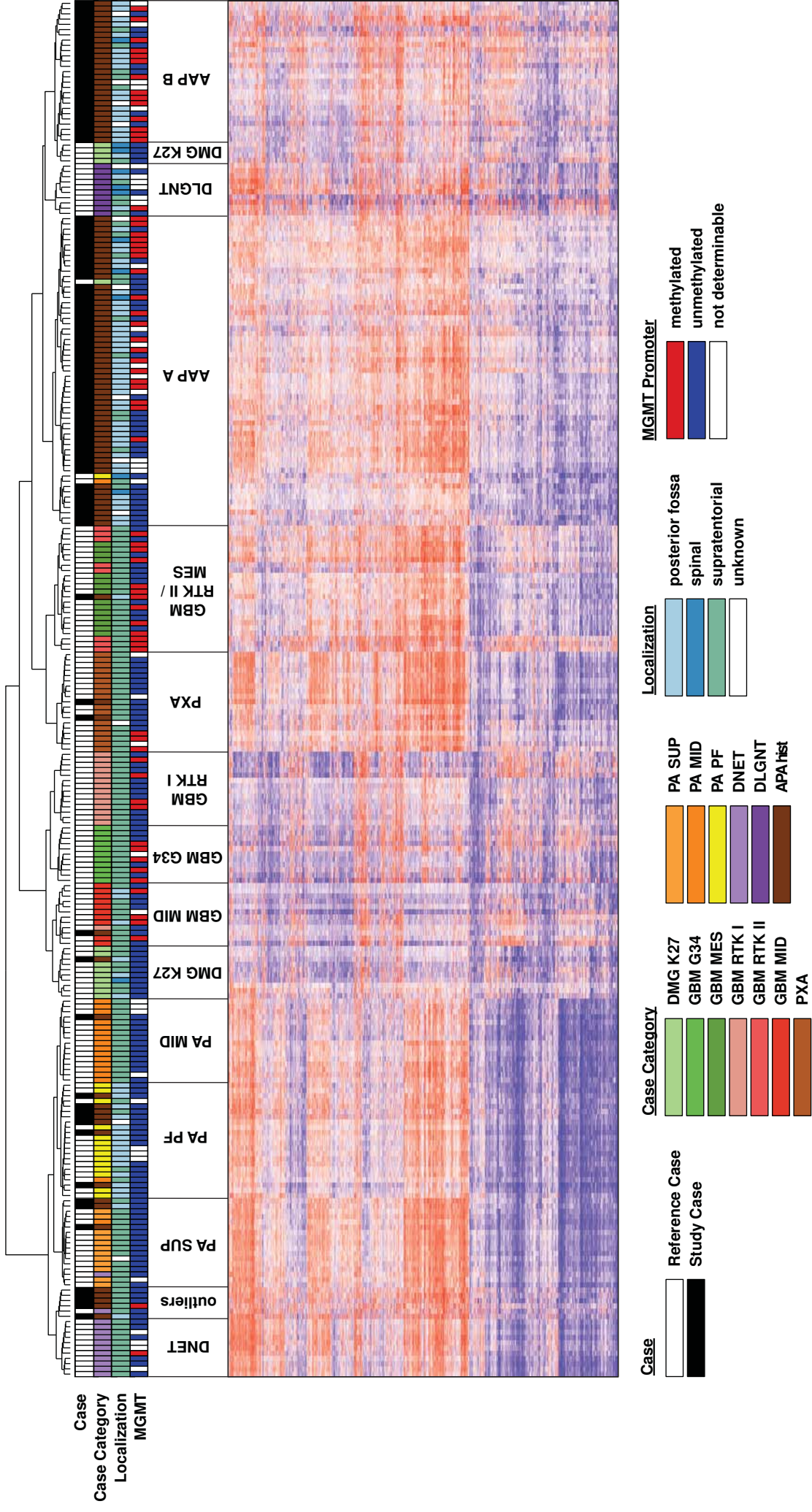

"Anaplastic astrocytoma with piloid features, a novel molecular class of IDH wildtype glioma with recurrent MAPK pathway, CDKN2A/B and ATRX alterations", Acta Neuropathologica, Reinhardt et al., correspondence: Prof. Dr. David Capper, Institut für Neuropathologie, Charité - Universitätsmedizin Berlin, Charitéplatz 1, 10117 Berlin, Tel. +49 30 450 536498 / Fax +49 30 450 536940, E-mail: david.capper@charite.de

Online Resource 6: Re-classified and non-classifiable tumors

case	Cluster (t-SNE)	Methylation Class	Location	Age	Comment on Histology	Molecular Findings	Clinical Data	Integrated Diagnosis
1	PA PF	PA PF	x	x	c.w. PA	BRAF:K1AA1549	x	PA I
2	PA PF	PA PF	PF	12	c.w. PA	BRAF wt	NF1	PA I
3	PA PF	PA PF	PF	5	c.w. PA	FAM131B:BRAF	x	PA I
4*	PA PF	PA PF	PF	2	c.w. PA	K1AA1549:BRAF	x	PA I
5	PA PF	PA PF	PF	26	c.w. PA	BRAF V600E	x	PA I
6	PA MID	PA MID	SH	0	c.w. PA	BRAF V600E	x	PA I
7*	PXA	PXA	SH	5	c.w. PXA	BRAF V600E, CDKN2A/B loss	x	PXA II
8*	DMG K27	DMG K27	PF	8	c.w. GBM	H3 K27M	died within 1 year p.o.	DMG K27 IV
9*	GBM MID	GBM MID	SH	27	c.w. GBM	H3F3A K27 wt / HIST1H3B wt, PDGFRα amp	NF1	GBM MID IV
10	PA PF	not classifiable	SD	25	DLGNT-like	BRAF wt, whole chromosomal gains	x	LGG, NEC
11	PA SUP	DLGNT	SH	12	c.w. PA (focally DLGNT-like)	BRAF wt, whole chromosomal gains	x	LGG, NEC
12	PA PF	PA PF	PF	15	pleomorphic astrocytic glioma, pseudopallisading necroses	partial gain of chromosome 7 including BRAF locus	x	non resolvable
13	PA PF	PA PF	PF	32	c.w. PA	BRAF wt, CDKN2A/B loss	x	non resolvable
14*	PA SUP	AAP	SD, PF	23	PXA-like	BRAF wt, CDKN2A/B loss, ATRX loss	NF1	non resolvable
15	PA SUP	PA SUP	SH	16	pleomorphic astrocytic glioma, pseudopallisading necroses	BRAF wt, whole chromosomal gains	NF1	non resolvable
16	PA SUP	not classifiable (HS: PA SUP)	SH	13	inc. (PA-like)	BRAF V600E, whole chromosomal gains/losses	state after RCT	non resolvable
17	PA SUP	not classifiable (HS: PXA)	SH	25	c.w. PA, but also with PXA	BRAF V600E, CDKN2A/B loss, ATRX loss	x	non resolvable
18*	DNET	RGNT	PF	43	pleomorphic astrocytic glioma	BRAF wt, whole chromosomal gains	x	non resolvable
19	PXA	not classifiable	SH	52	pilomyxoid tumor with anaplastic features	BRAF wt, CDKN2A/B loss, ATRX loss	x	non resolvable

*	cases illustrated in Online Resources 7 and 8	SD	supratentorial, diencephalic
c.w.	compatible with	NF1	Neurofibromatosis Type 1
inc.	inconclusive	wt	wildtype
RCT	radiochemotherapy	amp	amplification
PF	posterior fossa	x	not known/not available
SH	supratentorial, hemispheric	HS	highest classifier score

“Anaplastic astrocytoma with piloid features, a novel molecular class of IDH wildtype glioma with recurrent MAPK pathway, CDKN2A/B and ATRX alterations”, Acta Neuropathologica, Reinhardt et al., correspondence: Prof. Dr. David Capper, Institut für Neuropathologie, Charité – Universitätsmedizin Berlin, Charitéplatz 1, 10117 Berlin, Tel. +49 30 450 536498 / Fax +49 30 450 536940, E-mail: david.capper@charite.de

Online Resource 7: Examples of re-classified and non-classifiable cases



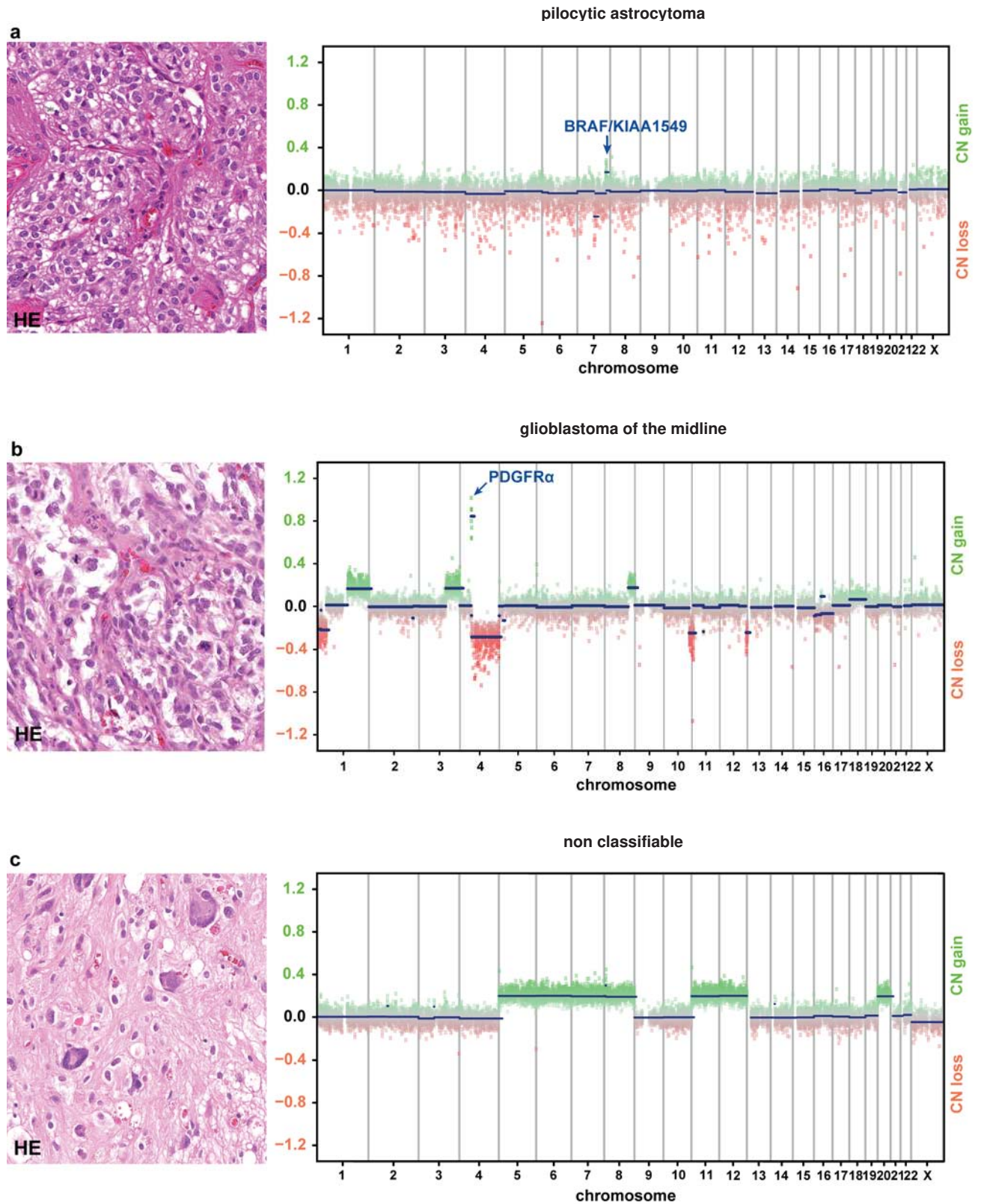

"Anaplastic astrocytoma with piloid features, a novel molecular class of IDH wildtype glioma with recurrent MAPK pathway, CDKN2A/B and ATRX alterations", Acta Neuropathologica, Reinhardt et al., correspondence: Prof. Dr. David Capper, Institut für Neuropathologie, Charité - Universitätsmedizin Berlin, Charitéplatz 1, 10117 Berlin, Tel. +49 30 450 536498 / Fax +49 30 450 536940, E-mail: david.capper@charite.de

Online Resource 8: Examples of re-classified and non-classifiable cases



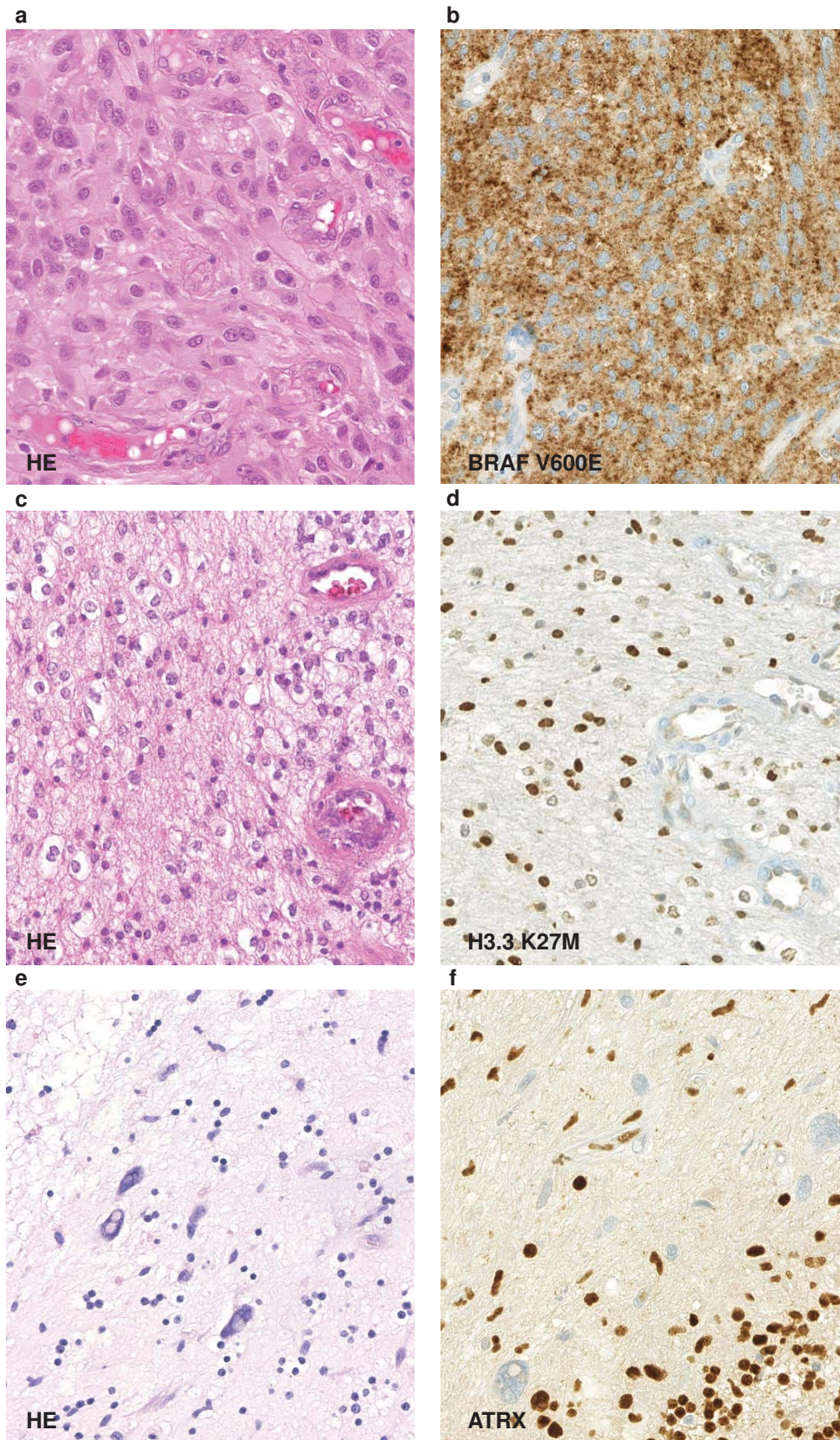

“Anaplastic astrocytoma with piloid features, a novel molecular class of IDH wildtype glioma with recurrent MAPK pathway, CDKN2A/B and ATRX alterations”, Acta Neuropathologica, Reinhardt et al., correspondence: Prof. Dr. David Capper, Institut für Neuropathologie, Charité - Universitätsmedizin Berlin, Charitéplatz 1, 10117 Berlin, Tel. +49 30 450 536498 / Fax +49 30 450 536940, E-mail: david.capper@charite.de

Online Resource 9: MC AAP case with H3 K27M mutation



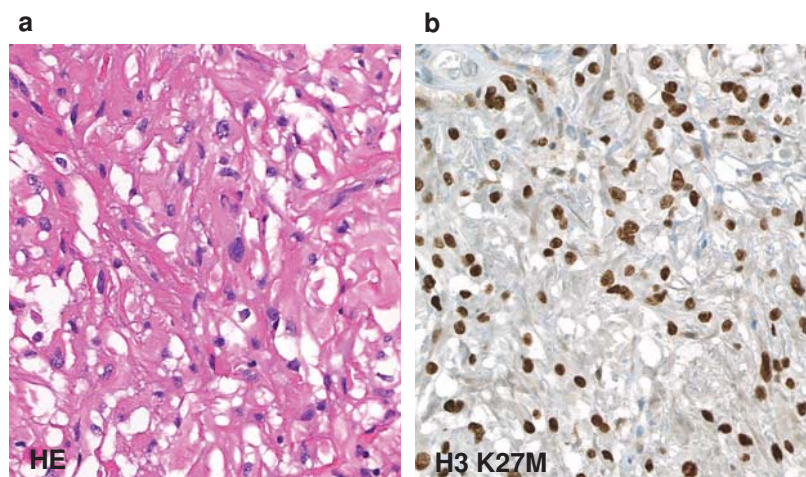

“Anaplastic astrocytoma with piloid features, a novel molecular class of IDH wildtype glioma with recurrent MAPK pathway, CDKN2A/B and ATRX alterations”, Acta Neuropathologica, Reinhardt et al., correspondence: Prof. Dr. David Capper, Institut für Neuropathologie, Charité - Universitätsmedizin Berlin, Charitéplatz 1, 10117 Berlin, Tel. +49 30 450 536498 / Fax +49 30 450 536940, E-mail: david.capper@charite.de

Online Resource 10: Survival analysis of MC AAP cases stratified for MAPK pathway gene alterations (n = 32)



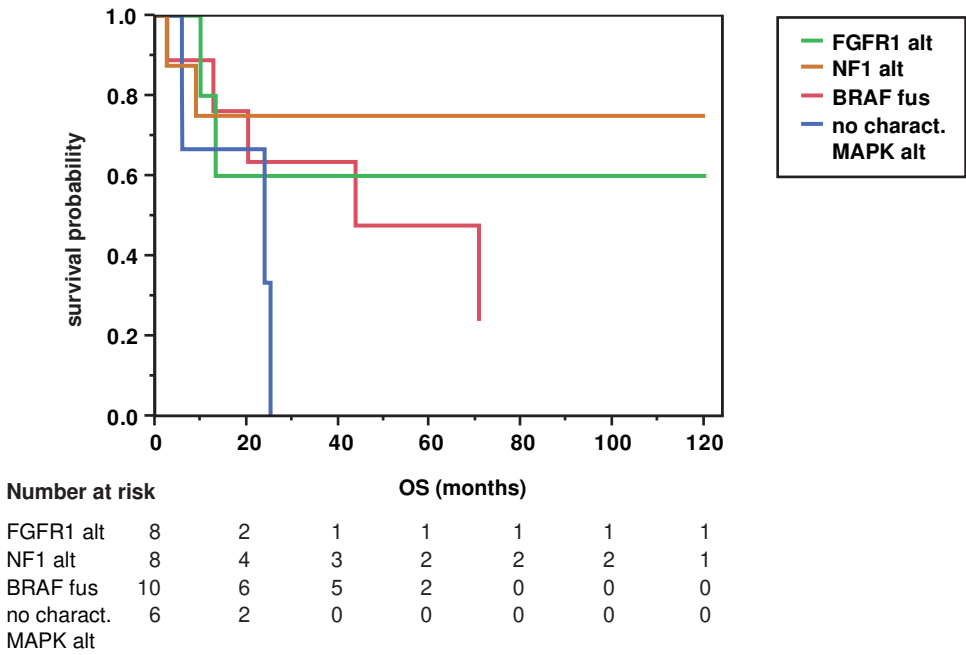

“Anaplastic astrocytoma with piloid features, a novel molecular class of IDH wildtype glioma with recurrent MAPK pathway, CDKN2A/B and ATRX alterations”, Acta Neuropathologica, Reinhardt et al., correspondence: Prof. Dr. David Capper, Institut für Neuropathologie, Charité - Universitätsmedizin Berlin, Charitéplatz 1, 10117 Berlin, Tel. +49 30 450 536498 / Fax +49 30 450 536940, E-mail: david.capper@charite.de

Online Resource 11: Survival analysis of MC AAP cases stratified for necrosis and mitosis (n = 38)



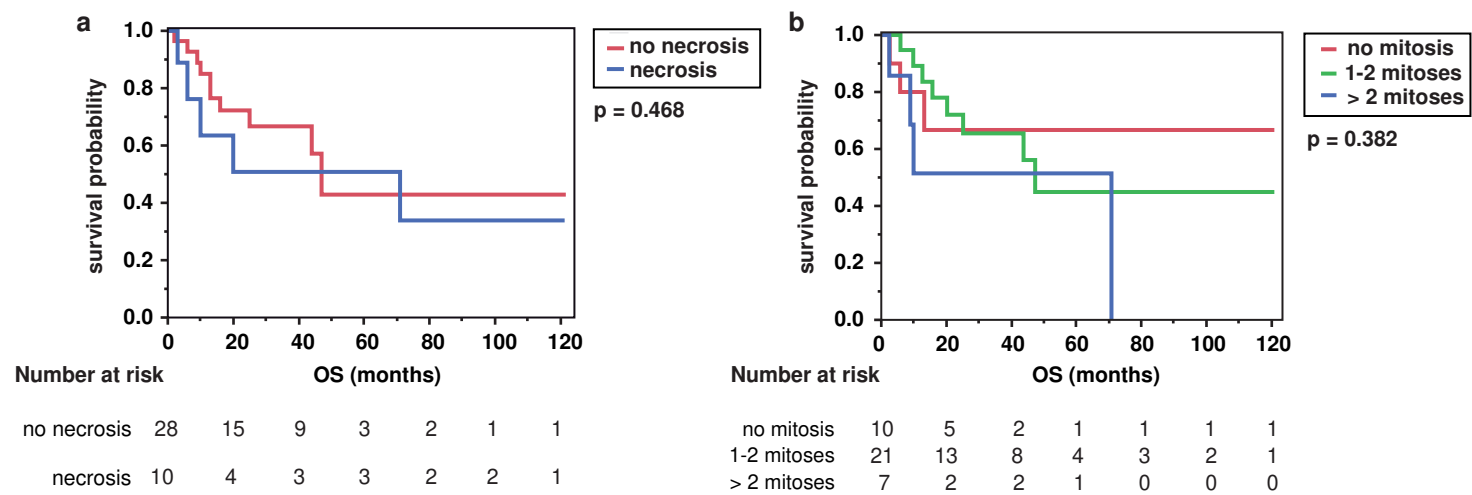

"Anaplastic astrocytoma with piloid features, a novel molecular class of IDH wildtype glioma with recurrent MAPK pathway, CDKN2A/B and ATRX alterations", *Acta Neuropathologica*, Reinhardt et al., correspondence: Prof. Dr. David Capper, Institut für Neuropathologie, Charité - Universitätsmedizin Berlin, Charitéplatz 1, 10117 Berlin, Tel. +49 30 450 536498 / Fax +49 30 450 536940, E-mail: david.capper@charite.de

Online Resource 12: Survival analysis of MC AAP cases stratified for diagnosis of anaplasia at first resection (n = 17) and diagnosis of anaplasia at other than first resection (n = 22)



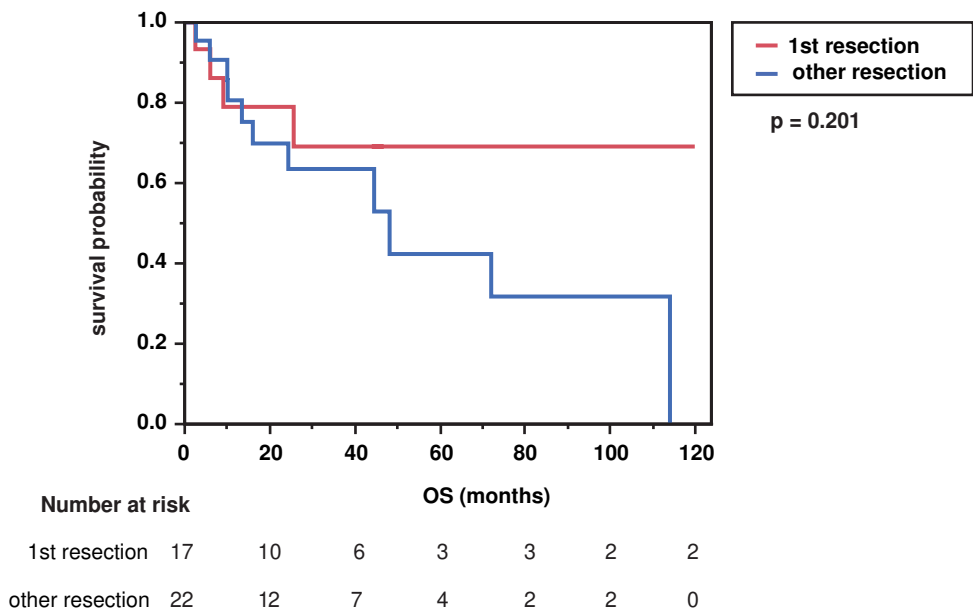

"Anaplastic astrocytoma with piloid features, a novel molecular class of IDH wildtype glioma with recurrent MAPK pathway, CDKN2A/B and ATRX alterations", Acta Neuropathologica, Reinhardt et al., correspondence: Prof. Dr. David Capper, Institut für Neuropathologie, Charité - Universitätsmedizin Berlin, Charitéplatz 1, 10117 Berlin, Tel. +49 30 450 536498 / Fax +49 30 450 536940, E-mail: david.capper@charite.de

Acta Neuropathologica

Anaplastic astrocytoma with piloid features, a novel molecular class of IDH wildtype glioma with recurrent MAPK pathway, CDKN2A/B and ATRX alterations --Manuscript Draft--

Manuscript Number:	ANEU-D-17-00955R2
Full Title:	Anaplastic astrocytoma with piloid features, a novel molecular class of IDH wildtype glioma with recurrent MAPK pathway, CDKN2A/B and ATRX alterations
Article Type:	Original Paper
Keywords:	anaplastic pilocytic astrocytoma; pilocytic astrocytoma with anaplasia; methylation profile based classification; panel sequencing; ATRX; BRAF; NF1; FGFR1; MGMT; CDKN2A/B; molecular characterization; DNA copy number alterations
Corresponding Author:	David Capper Charite Universitätsmedizin Berlin Berlin, GERMANY
Corresponding Author Secondary Information:	
Corresponding Author's Institution:	Charite Universitätsmedizin Berlin
Corresponding Author's Secondary Institution:	
First Author:	Annekathrin Reinhardt
First Author Secondary Information:	
Order of Authors:	Annekathrin Reinhardt
	Damian Stichel
	Daniel Schrimpf
	Felix Sahm
	Andrey Korshunov
	David E. Reuss
	Christian Koelsche
	Kristin Huang
	Annika K. Wefers
	Volker Hovestadt
	Martin Sill
	Dorothee Gramatzki
	Joerg Felsberg
	Guido Reifenberger
	Arend Koch
	Ulrich-W. Thomale
	Albert Becker
	Volkmar H. Hans
	Marco Prinz
	Ori Staszewski
	Till Acker

	Hildegard Dohmen	
	Christian Hartmann	
	Wolf Mueller	
	Muin S. A. Tuffaha	
	Werner Paulus	
	Katharina Heß	
	Benjamin Brokinkel	
	Jens Schittenhelm	
	Camelia-Maria Monoranu	
	Almuth Friederike Kessler	
	Mario Loehr	
	Rolf Buslei	
	Martina Deckert	
	Christian Mawrin	
	Patricia Kohlhof	
	Ekkehard Hewer	
	Adriana Olar	
	Fausto J. Rodriguez	
	Caterina Giannini	
	Amulya A. NageswaraRao	
	Uri Tabori	
	Nuno Miguel Nunes	
	Michael Weller	
	Ute Pohl	
	Zane Jaunmuktane	
	Sebastian Brandner	
	Andreas Unterberg	
	Daniel Hänggi	
	Michael Platten	
	Stefan M. Pfister	
	Wolfgang Wick	
	Christel Herold-Mende	
	David T. W. Jones	
	Andreas von Deimling	
	David Capper	
Order of Authors Secondary Information:		
Funding Information:	DKFZ Heidelberg, HIPO_036	Not applicable
	Illumina	Not applicable
	German Cancer Consortium (DKTK)	Not applicable

	National Institute for Health Research	Prof. Sebastian Brandner
Abstract:	<p>Tumors with histological features of pilocytic astrocytoma (PA), but with increased mitotic activity and additional high-grade features (particularly microvascular proliferation and palisading necrosis) have often been designated anaplastic pilocytic astrocytomas. The status of these tumors as a separate entity has not yet been conclusively demonstrated and molecular features have only been partially characterized. We performed DNA methylation profiling of 102 histologically defined anaplastic pilocytic astrocytomas. T-distributed stochastic neighbor embedding (t-SNE) and hierarchical clustering analysis of these 102 cases against 158 reference cases from 12 glioma reference classes revealed that a subset of 83 of these tumors share a common DNA methylation profile that is distinct from the reference classes. These 83 tumors were thus denominated DNA methylation class anaplastic astrocytoma with piloid features (MC AAP). The 19 remaining tumors were distributed amongst the previous reference classes, with additional testing confirming the molecular diagnosis in most cases. Median age of patients with MC AAP was 41.5 years. The most frequent localization was the posterior fossa (74%). Deletions of CDKN2A/B (66/83, 80%), MAPK pathway gene alterations (49/65, 75%, most frequently affecting NF1, followed by BRAF and FGFR1) and mutations of ATRX or loss of ATRX expression (33/74, 45%) were the most common molecular alterations. All tumors were IDH1/2 wildtype. The MGMT promoter was methylated in 38/83 tumors (45%). Outcome analysis confirmed an unfavorable clinical course in comparison to PA, but better than IDH wildtype glioblastoma (GBM). In conclusion, we show that a subset of histologically defined anaplastic pilocytic astrocytomas forms a separate DNA methylation cluster, harbors recurrent alterations in MAPK pathway genes in combination with alterations of CDKN2A/B and ATRX, affects patients who are on average older than those diagnosed with PA and has an intermediate clinical outcome.</p>	

March 14, 2018

Re: Resubmission of the manuscript entitled "*Anaplastic pilocytic astrocytoma is characterized by a distinct DNA methylation profile and high rates of MAPK pathway, CDKN2A/B and ATRX alterations*", ANEU-D-17-00955

Werner Paulus
Editor-in-Chief, Acta Neuropathologica

Institute of Neuropathology
University Hospital Muenster
Pottkamp 2
D-48149 Muenster
Germany

Dear Professor Paulus, dear Werner,

we would like to thank the reviewer for the constructive suggestions and we would like to thank you for the opportunity to re-revise our manuscript with the updated title "*Anaplastic astrocytoma with piloid features, a novel molecular class of IDH wildtype glioma with recurrent MAPK pathway, CDKN2A/B and ATRX alterations*". We believe that the suggested edits have led to substantial improvement.

Please find our point-by-point reply to the editorial and reviewer comments below including how and where the manuscript has been modified. All text changes are marked in yellow in the re-revised manuscript.

We hope that the manuscript is acceptable for publication in Acta Neuropathologica in the current from.

Thank you for your consideration,

Yours sincerely on behalf of the authors,

Annekathrin Reinhardt and David Capper

Point-by-point replies to the reviewer's comments:

Reviewer 2

The authors have provided a point-by-point reply to the comments. The responses are interpreted as follows

1. This reviewer believes that there is still a circular argument to define the term Anaplastic Pilocytic Astrocytoma on methylation profiling. While methylation profiling can be a strong tool to characterize, the authors' figure 1 demonstrates that the methylation profiles of tumors classified as Anaplastic Pilocytic Astrocytoma spans a much larger area compared to other tumors and includes a few other tumors such as diffuse midline glioma and diffuse leptomeningeal glioneuronal tumor. It is more prudent to have considered methylation profiling in this study as the test rather than the gold standard, since considering the methylation profile as the diagnostic criterion provides a circular argument about other (genetic and phenotypic) characteristics of these tumors. The authors' answer to this section creates even further circular arguments about the definition of anaplastic pilocytic astrocytomas, which confirm the possibility that this group may represent more than one entity. The manuscript should represent this uncertainty and the lack of gold standard: There are data in this manuscript that MAPK altered tumors had a different overall survival probability from non-MAPK tumors as reported through KM analysis. The additional in comparison to TCGA data also shows that the group identified as MC APA may harbor other entities that cluster genetically with other low (or high) grade gliomas. All these suggest that the methylation profiling may have classified a number of tumors in the APA category, whereas these tumors could have been classified as other entities based on histology and genomic alterations. It is still advisable to acknowledge the healthy level of uncertainty for individual tumors based on methylation profiling. Finally, I believe if the authors begin with a group of cases with a specific methylation pattern, they should also retitle their manuscript to suggest that they characterize a series of tumors with a methylation profile referred to as "MC APA" that show high rates of MAPK, CDKN2A and ATRX alterations and often with an anaplastic pilocytic astrocytoma phenotype/morphology. This may eliminate the criticism that some of the tumors they have included in the study may not have been correctly classified as APA.

Reply: We thank the reviewer for that critical point of view that we conveyed in our manuscript by the following changes.

- a) We mentioned in the results and in the discussion section that the methylation cluster defined in this work may show overlaps with the methylation profiles of tumors of other entities and acknowledged technical limitations of t-SNE analysis to classify individual tumors.*

Changes in the results section:

"Notably, the MC AAP showed similarity with the methylation profiles of the DLGNT

reference class. Furthermore, two PA MID reference cases clustered to the MC AAP.”

Changes in the discussion section:

“The closest resemblance of the DNA methylation profiles of these tumors was evident with the reference DNA methylation class of DLGNT ... In the t-SNE analysis, two cases with H3 K27M mutation also clustered to the MC AAP, indicating that this mutation may also occur in these tumors. This adds to the notion that H3 K27M mutations are not 100% specific for DMG K27 but may also occur in other tumors [59]. Further two PA MID reference tumors clustered among the MC AAP. This may indicate a certain degree of closer relation of these tumors to the MC AAP, but may also be related to technical limitations of t-SNE analyses to classify individual tumors. Analysis of a higher number of cases is required to further explore the profiles of such histologically low grade lesions clustering to the MC AAP and to identify possible subgroups within the MC AAP.”

- b) *To avoid confusion with the morphological diagnosis of anaplastic pilocytic astrocytoma/pilocytic astrocytoma with anaplastic features and to clearly demarcate the methylation cluster we described from these histological terms, we changed the name of the methylation cluster from “methylation class anaplastic pilocytic astrocytoma” (“MC APA”) to “methylation class anaplastic astrocytoma with piloid features” (“MC AAP”) throughout the manuscript. Furthermore, discussions with clinicians also revealed that the wording “pilocytic” may be clinically misleading with respect to the adverse prognosis of the cases investigated. This also prompted us to change the designation “MC APA” to “MC AAP”.*

2. The authors acknowledge lack of comprehensive clinical data in the manuscript, which is acceptable.

Reply: We would like to thank the reviewer again for mentioning this point and we thank the reviewer for the appreciation.

3. Lack of treatment information should be acknowledged in outcome analysis- it is acceptable that the authors have little or no treatment information, but this should be acknowledged on page 16 (outcome analysis) since it can impact outcome analysis

Reply: We thank the reviewer for the indication. Accordingly, we announced the lack of treatment information also on page 16.

Changes on page 16:

“As this study is a retrospective analysis, availability of clinical data was limited. ... Due to retrospective inquiry of clinical data for the patient cohort in this study, treatment information such as extent of surgery, application of chemotherapy or preoperative performance status were not documented in a systematic or standardized fashion. Therefore, a comprehensive data set concerning these factors could not be compiled.”

4. For the selection of cases, a selection bias should be acknowledged. Since the authors collected cases from a long period (1990-2016) and diagnostic criteria may have changed numerous times over this period, the cases they have identified may be subjected to a selection bias. Otherwise, their response is acceptable.

Reply: We thank the reviewer for the advice and acknowledged the problem of changing diagnostic criteria in the materials and methods section.

Changes in the materials and methods section:

“102 cases which received the institutional or differential diagnosis of histologically defined anaplastic pilocytic astrocytoma between 1990 and 2016 were included in the study. The original diagnosis was taken for case selection for the series, so a selection bias due to changes in diagnostic criteria over the years is possible”

5. Changes made are acceptable.

Reply: Thanks for acknowledging our efforts.

6. Additional data are helpful to understand this, but the provided KM graph is somewhat erroneous. It shows that all 39 patients died at month 130. The latter part of the graph is probably a plotting error rather than all patients dying in both groups. Also, the lack of statistical between two groups is probably due to limited number of occurrences in the 1st resection group (red-line) rather than actuarial equality of survival probabilities. There is also a minor problem with the KM analysis. The authors state outcome information available for 41 cases but the graph includes 39 cases. Why were two cases excluded?

Reply: We appreciate the detailed review of the Kaplan Meier analyses. Indeed, from 41 cases with available outcome data, manifestation (first diagnosis or recurrence) was known for only 39 cases. Hence, the two cases from which manifestation was unknown were excluded. Moreover, we added a comment to each legend of a figure showing a Kaplan Meier analysis clarifying how many of the 41 cases with outcome data were evaluable for the respective parameters investigated. To avoid misunderstandings, we determined an observation time of ten years (120 months) for the Kaplan Meier analyses and mentioned this in the materials and methods section. We also added a table with the number of patients at risk in online resources 11 and 12.

Changes in the figure legends:

Legend figure 8:

“From 41 cases with survival data, information about the presence or absence of a MAPK alteration was available for 34 patients, information about methylation or non-methylation of the MGMT promoter was available for 39 patients and information about ATRX status was available for 38 patients.”

Legend online resource 10:

“From 41 cases with survival data, a sum of 32 patients had either exactly one of the indicated MAPK gene alterations or no characteristic MAPK gene alteration.”

Legend online resource 11:

“Among 41 patients with survival data comprehensive histological re-evaluation could be performed in 38 cases.”

Legend online resource 12:

“Among 41 patients with survival data information about the kind of resection (1st or other) was available in 39 cases.”

Changes in the materials and methods section:

“Observation time for the Kaplan-Meier analysis was cut at ten years (120 months) for all subgroup analyzes due to very small numbers of patients remaining under observation beyond this.”

7. See item 6, I think there is a problem with either the number of cases with adequate follow-up or the cases included in the KM analysis.

Reply: We would like to refer to the explanations in our reply to comment 6.

8. The explanations are acceptable

Reply: Thanks for acknowledging our explanations.

9. The explanations are acceptable. However as stated in #1, it may be wiser to retitle the study to suggest that particular methylation profile is used as the standard.

Reply: We are thankful for this important advice. To avoid confusion with the terms anaplastic pilocytic astrocytoma and pilocytic astrocytoma with piloid features which are rather used as a morphological diagnosis and to clarify that the tumor group we characterized in this manuscript resulted from molecular analyzes we retitled our manuscript as follows:

“Anaplastic astrocytoma with piloid features, a novel molecular class of IDH wildtype glioma with recurrent MAPK pathway, CDKN2A/B and ATRX alterations”.

Additionally, we would like to refer to the explanations in our reply to comment 1.

11. Changes are acceptable.

Reply: We thank the reviewer for accepting the changes.

12. Explanations are acceptable. The authors can mention this in their discussion about future prospects (not necessary).

Reply: We would like to thank the reviewer for this important proposal. Accordingly, we added a paragraph to the discussion section addressing the issue of molecular differences between initially low grade and initially anaplastic AAPs and between pairs of firstly and re-resected tumors from the same patient.

Added paragraph to the discussion section:

“Another issue of interest was the exploration of differences in the molecular profiles between tumors which were primarily anaplastic and tumors reported to develop from lower grade lesions (secondarily anaplastic). Differences between these two groups were not obvious in this study. We are currently compiling a series of classic PAs that later recurred as anaplastic tumors to explore if the initial tumor already harbored specific molecular features.”

13. The explanations are acceptable.

Reply: Thanks for acknowledging our explanations.

14. The explanations are acceptable. However, the authors do not clearly acknowledge in the manuscript that there may be other entities or groups within the MC APA category, as they acknowledge in their response. This reviewer suggests the use of a clear designation of a most reasonable gold standard (histological or other), and compare this gold standard with the methylation profile to validate the methylation pattern.

Reply: We would like to thank the reviewer for mentioning this issue. To our knowledge, there is no further gold standard to unmistakably and comprehensively identify AAP. This tumor group was defined by unsupervised clustering analysis and t-SNE of methylation profiles and was subsequently described by clinical data, histological features and molecular alterations. Indeed, histological overlap with anaplastic pilocytic astrocytomas or – as defined in the WHO classification 2016 – pilocytic astrocytomas with anaplastic features, was evident. We furthermore acknowledged in the manuscript, that the methylation cluster described here contains a subset of uncharacterized tumors and few tumors of other entities (see also our reply to comment 1). In summary we would like to recommend taking clinical information, histology, methylation profile and molecular alterations into account to come to an integrated diagnosis.

Other changes in the manuscript

We modified and shifted one paragraph from the results to the discussion section:

“Notably, an ATRX mutation was verified in only a major subset of MC AAP tumors. As in a previous study on IDH mutant gliomas, an ATRX mutation was not found in all cases with lost ATRX expression. It therefore appears likely that other mechanisms besides exonic mutations, such as small deletions, may also result in a functional (and immunohistochemical) loss of ATRX protein [58].”

[Click here to view linked References](#)

Anaplastic astrocytoma with piloid features, a novel molecular class of IDH wildtype glioma with recurrent MAPK pathway, CDKN2A/B and ATRX alterations

Annekathrin Reinhardt^{1,2}, Damian Stichel^{1,2}, Daniel Schrimpf^{1,2}, Felix Sahm^{1,2}, Andrey Korshunov^{1,2}, David E. Reuss^{1,2}, Christian Koelsche^{1,2}, Kristin Huang^{1,2}, Annika K. Wefers^{1,2}, Volker Hovestadt^{3,4}, Martin Sill^{4,44}, Dorothee Gramatzki²⁷, Joerg Felsberg⁹, Guido Reifenberger^{9,28}, Arend Koch⁷, Ulrich-W. Thomale³³, Albert Becker⁸, Volkmar H. Hans¹⁰, Marco Prinz^{11,43}, Ori Staszewski¹¹, Till Acker¹², Hildegard Dohmen¹², Christian Hartmann¹³, Wolf Mueller¹⁴, Muin S. A. Tuffaha³⁴, Werner Paulus¹⁵, Katharina Heß¹⁵, Benjamin Brokinkel¹⁵, Jens Schittenhelm¹⁶, Camelia-Maria Monoranu¹⁷, Almuth Friederike Kessler³⁵, Mario Loehr³⁵, Rolf Buslei^{18,19}, Martina Deckert²⁰, Christian Mawrin²¹, Patricia Kohlhof²², Ekkehard Hewer²³, Adriana Olar²⁴, Fausto J. Rodriguez²⁵, Caterina Giannini²⁶, Amulya A. NageswaraRao²⁶, Uri Tabori^{36,37}, Nuno Miguel Nunes³⁷, Michael Weller²⁷, Ute Pohl²⁹, Zane Jaunmuktane³⁰, Sebastian Brandner³⁰, Andreas Unterberg³⁸, Daniel Hänggi³⁹, Michael Platten^{40,41}, Stefan M. Pfister^{4,5,6,44}, Wolfgang Wick^{31,4}, Christel Herold-Mende³², David T. W. Jones^{4,44,45#}, Andreas von Deimling^{1,2,4#}, David Capper^{1,2,4,42,46#}

1 Department of Neuropathology, University Hospital Heidelberg, Heidelberg, Germany

2 Clinical Cooperation Unit Neuropathology, German Cancer Research Center (DKFZ), Heidelberg, Germany

3 Division of Molecular Genetics, German Cancer Research Center (DKFZ), Heidelberg, Germany

4 German Cancer Consortium (DKTK), Core Center Heidelberg, Germany

5 Division of Pediatric Neurooncology, German Cancer Research Center (DKFZ), Heidelberg, Germany

6 Department of Pediatric Oncology and Hematology, University Hospital Heidelberg, Germany

7 Department of Neuropathology of the Charité Universitätsmedizin Berlin, Berlin, Germany

8 Department of Neuropathology of the University of Bonn, Bonn, Germany

9 Institute for Neuropathology, Heinrich Heine University Düsseldorf, Germany

10 Institute for Neuropathology of the University of Essen, Essen, Germany

11 Institute of Neuropathology, Medical Faculty, University of Freiburg, 79106 Freiburg, Germany

12 Institute of Neuropathology, University of Giessen, Giessen, Germany

13 Department of Neuropathology of the Hannover Medical School, Hannover, Germany

14 Department of Neuropathology, Leipzig University, Liebigstr. 26, 04103 Leipzig, Germany

15 Institute of Neuropathology, University Hospital Münster, Münster, Germany

16 Institute for Pathology and Neuropathology of the University of Tübingen, Comprehensive Cancer Center Tübingen, Germany

17 Institute of Pathology, Department of Neuropathology, University of Würzburg, Comprehensive Cancer Center Mainfranken, Würzburg, Germany

- 18 Institute for Pathology, Sozialstiftung Bamberg, Bamberg, Germany
- 19 Institute for Neuropathology of the Friedrich-Alexander University of Erlangen-Nuernberg (FAU), Erlangen, Germany
- 20 Department of Neuropathology, University Hospital of Cologne, Cologne, Germany
- 21 Institute for Neuropathology of the University of Magdeburg, Magdeburg, Germany
- 22 Institute for Pathology, Katharinenhospital Stuttgart, Stuttgart, Germany
- 23 Institute of Pathology, University of Bern, Bern, Switzerland
- 24 Depts. of Pathology and Laboratory Medicine and Neurosurgery, Medical University of South Carolina & Hollings Cancer Center Charleston, SC, USA
- 25 Division of Neuropathology of the Johns Hopkins School of Medicine in Baltimore, Baltimore, USA
- 26 Division of Pediatric Hematology/Oncology, Mayo Clinic, Rochester, Minnesota, USA
- 27 Department of Neurology, University Hospital and University of Zuerich, Zuerich, Switzerland
- 28 German Cancer Consortium (DKTK), partner site Essen/Duesseldorf, German Cancer Research Center (DKFZ), Heidelberg, Germany
- 29 Department of Cellular Pathology, Queen's Hospital, Romford, UK
- 30 Division of Neuropathology, UCL Institute of Neurology and the National Hospital for Neurology and Neurosurgery, University College London Hospitals; London WC1N 3BG, London, UK
- 31 Neurology Clinic, University of Heidelberg Medical Center, Heidelberg, Germany
- 32 Division of Experimental Neurosurgery, Department of Neurosurgery, Ruprecht-Karls-University Heidelberg, Heidelberg, Germany
- 33 Clinic for Pediatric Neurosurgery, Charité Universitaetsmedizin Berlin, Berlin, Germany
- 34 Institute of Pathology of the Carl-Thiem-Klinikum Cottbus, Cottbus, Germany
- 35 Department of Neurosurgery, University Hospital of Wuerzburg, Wuerzburg, Germany
- 36 Department of Pediatrics, University of Toronto, Toronto, ON, Canada; Division of Hematology/Oncology, University of Toronto, Toronto, ON, Canada
- 37 Genetics & Genomic Biology Program, University of Toronto, Toronto, ON, Canada. The Arthur and Sonia Labatt Brain Tumour Research Centre, The Hospital for Sick Children, Toronto, Ontario, Canada.
- 38 Clinic for Neurosurgery, University Hospital Heidelberg, Heidelberg, Germany
- 39 Clinic for Neurosurgery, University of Mannheim, Mannheim, Germany
- 40 Department of Neurology, Medical Faculty Mannheim, Heidelberg University
- 41 Clinical Cooperation Unit Neuroimmunology and Brain Tumor Immunology, German Cancer Research Center (DKFZ), Heidelberg
- 42 Charité – Universitaetsmedizin Berlin, corporate member of Freie Universitaet Berlin, Humboldt-Universitaet zu Berlin, and Berlin Institute of Health, Department of Neuropathology, Berlin, Germany
- 43 BIOS Centre for Biological Signaling Studies, University of Freiburg, 79104 Freiburg, Germany
- 44 Hopp Children's Cancer Center at the NCT Heidelberg (KITZ), 69120 Heidelberg, Germany
- 45 Pediatric Glioma Research Group, German Cancer Research Center (DKFZ), 69120 Heidelberg, Germany
- 46 German Cancer Consortium (DKTK), Partner Site Berlin, German Cancer Research Center (DKFZ), Heidelberg, Germany

these authors share senior authorship

Correspondence:

Prof. Dr. David Capper

Institut für Neuropathologie, Charité - Universitätsmedizin Berlin

Charitéplatz 1, 10117 Berlin

Tel. +49 30 450 536498 / Fax +49 30 450 536940

E-mail: david.capper@charite.de

Acknowledgements

We thank the Genomics and Proteomics Core Facility of the German Cancer Research Center (DKFZ) for the performance of methylation analyses and Dr. Stefan Uhrig and Dr. Gnana Prakash Balasubramanian for the help with the detection of gene fusions in the gene panel sequencing raw data. Part of this work was undertaken at UCLH/ UCL which received funding from the National Institute of Health Research (NIHR) (Sebastian Brandner). We thank the DKFZ Heidelberg Center for Personalized Oncology (DKFZ-HIPO) for technical support and funding through HIPO_036. In other parts, this work was supported by an Illumina Medical Research Grant and the German Cancer Consortium (DKTK) joint funding project 'Next Generation Molecular Diagnostics of Malignant Gliomas'.

Abstract

Tumors with histological features of pilocytic astrocytoma (PA), but with increased mitotic activity and additional high-grade features (particularly microvascular proliferation and palisading necrosis) have often been designated anaplastic pilocytic astrocytomas. The status of these tumors as a separate entity has not yet been conclusively demonstrated and molecular features have only been partially characterized. We performed DNA methylation profiling of 102 histologically defined anaplastic pilocytic astrocytomas. T-distributed stochastic neighbor embedding (t-SNE) and hierarchical clustering analysis of these 102 cases against 158 reference cases from 12 glioma reference classes revealed that a subset of 83 of these tumors share a common DNA methylation profile that is distinct from the reference classes. These 83 tumors were thus denominated DNA methylation class anaplastic astrocytoma with piloid features (MC AAP). The 19 remaining tumors were distributed amongst the previous reference classes, with additional testing confirming the molecular diagnosis in most cases. Median age of patients with MC AAP was 41.5 years. The most frequent localization was the posterior fossa (74%). Deletions of *CDKN2A/B* (66/83, 80%), MAPK pathway gene alterations (49/65, 75%, most frequently affecting *NF1*, followed by *BRAF* and *FGFR1*) and mutations of *ATRX* or loss of *ATRX* expression (33/74, 45%) were the most common molecular alterations. All tumors were *IDH1/2* wildtype. The *MGMT* promoter was methylated in 38/83 tumors (45%). Outcome analysis confirmed an unfavorable clinical course in comparison to PA, but better than *IDH* wildtype glioblastoma (GBM). In conclusion, we show that a subset of histologically defined anaplastic pilocytic astrocytomas forms a separate DNA methylation cluster, harbors recurrent alterations in MAPK pathway genes in combination with alterations of *CDKN2A/B* and *ATRX*, affects patients who are on average older than those diagnosed with PA and has an intermediate clinical outcome.

Key words

anaplastic pilocytic astrocytoma; pilocytic astrocytoma with anaplasia; methylation profile based classification; panel sequencing; *ATRX*; *BRAF*; *NF1*; *FGFR1*; *MGMT*; *CDKN2A/B*; molecular characterization; DNA copy number alterations

Introduction

PA accounts for approximately 5% of gliomas across all age groups and for approximately 25% of all brain tumors encountered in pediatric neurosurgical practice [8, 50], thereby representing the most common primary brain tumor in patients of 0 to 19 years of age. In contrast, the majority of gliomas in adults are either diffuse gliomas with *IDH1* mutation (either 1p19q co-deleted or 1p19q intact) or highly malignant GBMs [54]. Where gross total resection is feasible, clinical outcome of PA is usually favorable with 10 year overall survival rates of around 95% [8, 9, 13, 44]. The vast majority of PAs harbor single genetic alterations in genes encoding proteins of the mitogen-activated protein kinase (MAPK) pathway, with the most frequent findings being fusions of *BRAF* with *KIAA1549* or rarely other genes, *BRAF* V600E point mutation, or alterations of *NF1*, *FGFR1* or *NTRK* family genes [24]. Different localizations of PA are associated with different frequencies of molecular alterations, with posterior fossa tumors harboring a *BRAF* fusion in up to 80-90% of cases and supratentorial lesions showing this alteration in only about 60% of cases [20, 21]. Of further interest is the reported age association of *BRAF* fusions that seem to be less frequent in the adult population (e.g. 30% of patients of 31-40 years and 7% of patients older than 40 years of age) [16, 21]. To date, *BRAF* fusions are considered a molecular hallmark of WHO grade I PA with a typically favorable outcome [17, 20, 46]. Rare cases of PA, particularly in older patients, can have a more aggressive clinical behavior [3, 5, 43, 44, 50, 57]. The tumors of these patients may show anaplastic histological features including increased nuclear atypia, increased mitotic activity, prominent endothelial proliferation and/or palisading necrosis and have been discussed to represent a separate entity or subentity [44]. In the WHO classification 2016, this glioma subgroup is designated pilocytic astrocytoma with anaplasia. The identification of this particular subset of more aggressively behaving tumors is challenging, as the histological features described in the WHO classification do not exclude the diagnosis of conventional PA WHO grade I [8, 44], while histological overlap with pleomorphic xanthoastrocytoma/anaplastic pleomorphic xanthoastrocytoma and GBM is also evident. Moreover, according to the WHO classification, grading and nomenclature of pilocytic astrocytoma with anaplasia are still to be conclusively defined [29]. One study on the molecular characterization of clinically aggressive/recurrent or **histologically defined anaplastic pilocytic astrocytomas** revealed a heterozygous *PTEN*/10q loss in 6 of 19 (32%) and a homozygous *CDKN2A/B* deletion in 3 of 15 (20%) cases with *BRAF* fusions identified in 63% of cerebellar lesions [43]. A different study observed an association with neurofibromatosis type I in 28% of **histologically defined anaplastic pilocytic astrocytomas** [15]. Nevertheless, more comprehensive approaches are necessary to establish the characteristic molecular profile of this tumor class.

Recently, DNA methylation profiling has become an important adjunct tool for tumor classification and identification of molecular subclasses [18, 31, 34, 35, 45, 48, 51, 52]. To molecularly characterize histologically defined anaplastic pilocytic astrocytomas, we analyzed a retrospective series of 102 cases with histological features of this putative entity by DNA methylation profiling, DNA copy number analysis, next generation gene panel sequencing as well as by histological characterization and correlated these data with clinical information. Herein, we report that a major subset (83/102, 81%) of these tumors show a common DNA methylation profile, harbor frequent MAPK pathway gene alterations and have additional molecular and clinical features that clearly distinguish them from WHO grade I PAs as well as from other adult diffuse gliomas.

Materials and Methods

Tissue samples

102 cases which received the institutional or differential diagnosis of histologically defined anaplastic pilocytic astrocytoma between 1990 and 2016 were included in the study. The original diagnosis was taken for case selection for the series, so some selection bias due to changes in diagnostic criteria over the years cannot be excluded. Formalin fixed and paraffin embedded tissue of these cases was retrieved from the archives of the following Neuropathology departments: Heidelberg, Mannheim, Charité Berlin, Bonn, Duesseldorf, Essen, Freiburg, Giessen, Hannover, Cologne, Leipzig, Muenster, Tuebingen, Wuerzburg, Zurich and from the following institutions: the Institute of Pathology, University of Bern; the Division of Neuropathology of the Johns Hopkins School of Medicine, Baltimore, Maryland, USA; the Mayo Clinic, Rochester, Minnesota, USA; the Division of Neuropathology, UCL Institute of Neurology in London; the Department of Cellular Pathology, Queen's Hospital, Romford. In addition, we obtained material via the German Glioma Network. Tissue collection and processing as well as data collection were performed in compliance with local ethics regulations and approval.

Clinical data

The following clinical data were acquired, when possible: institutional diagnosis, patient gender, age at current diagnosis of histologically defined anaplastic pilocytic astrocytoma, localization, disease stage (primary surgery or re-resection), history of a precursor lesion, history of irradiation, presence of a tumor predisposition syndrome, time to re-surgery and overall survival. Time to recurrence was not uniformly available due to different definitions of recurrence and different modes of follow-up implemented in the various contributing centers.

Criteria for outcome analyses are defined below.

Histological examination

Hematoxylin and eosin (HE)-stained slides of 74/83 tissue samples of the MC AAP as well as all 19 tissue samples of the re-classified tumors were systematically reviewed for morphological criteria: general morphological growth pattern, cellularity, nuclear pleomorphism, mitoses, necrosis, vascular proliferation, eosinophilic granular bodies or Rosenthal fibers and infiltration pattern. The purpose of histological examination was to establish, as far as possible, histological features typical for the MC AAP.

Immunohistochemistry

For cases with available tissue, immunohistochemistry with antibodies specific for ATRX (n=54), H3 K27M (n=47), IDH1 R132H (n=45) or BRAF V600E (n=51) was performed on a Ventana BenchMark XT Immunostainer (Ventana Medical Systems, Tucson, Arizona, USA) using established protocols. For dilutions and antibody details, see Online Resource 1.

BRAF V600E, IDH1 R132H and H3 K27M immunohistochemistry was scored as either positive or negative. For all three antibodies, nonspecific staining of macrophages, eosinophilic granular bodies and calcified deposits was excluded from analysis. Staining of vessels or reactive glia was also not considered. Loss of nuclear ATRX expression was scored as specific, if over 80% of tumor cell nuclei showed loss of expression, while nuclei of non-neoplastic cells, such as endothelia, microglia, lymphocytes and reactive astrocytes, were positive. Of note, weak to moderate staining of tumor cell cytoplasm was occasionally seen and was considered as non-specific [42]. Slides were scanned on a NanoZoomer Digital Slide Scanner (Hamamatsu, Hamamatsu, Japan) and photographed using Aperio ImageScope software (v11.0.2.725, Aperio Technologies, Vista, California, USA).

DNA extraction and quantification

DNA was extracted from FFPE tissue using the automated Maxwell system (Promega, Fitchburg, Massachusetts, USA) according to the manufacturer's instructions. DNA concentration was determined using the Qubit dsDNA BR Assay kit (Invitrogen, Carlsbad, California, USA) following the producer's guidelines.

Generation of DNA methylation array data and copy number profile calculation

From each tissue sample, 200 to 500 ng of DNA were processed for DNA methylation analysis. The Infinium HumanMethylation450 Bead-Chip (450k) array (Illumina, Carlsbad, California, USA) was used to determine the DNA methylation status of 482,421 CpG sites according to the manufacturer's instructions at the Genomics and Proteomics Core Facility of the German Cancer Research Center (DKFZ). A copy number profile (CNP) was calculated from the methylation array data as previously described [19] using the 'conumee' package in R (<http://bioconductor.org/packages/release/bioc/html/conumee.html>). Amplifications in DNA copy number profile were defined as focal regions of copy number gain with a notably higher amplitude than regions of suspected single-copy gains.

H3F3A, *BRAF*, *IDH1*, *IDH2* and *TERT* promoter mutation analysis by Sanger sequencing

Primer design and sequencing were performed according to standard protocols. Primer sequences and Refseq NM accession numbers for the respective genes are listed in Online Resource 2. For the amplification reaction, the following reagents were used: 12.5 µl of Go Taq G2 DNA polymerase (Promega), 1.25 µl forward primer (10 pmol/µl), 1.25 µl reverse primer (10 pmol/µl), 8.0 µl nuclease free water and 2 µl template DNA (approximately 25 ng/µl). PCR conditions are listed in Online Resource 3.

Assessment of *MGMT* promoter methylation status

MGMT promoter methylation status was calculated from the methylation data as described by Bady et al. [4] with modifications: for each probe, an individual confidence interval for *MGMT* promoter methylation was calculated. If the calculated confidence interval included the cutoff value of 0.358 determined by Bady et al., *MGMT* promoter methylation status was defined as not determinable. For cases with an *MGMT* promoter methylation status not determinable by 450k methylation analysis additional pyrosequencing was performed using the thetascreen® *MGMT* Pyro® kit (QIAGEN®) and the PyroMark® Q24 system (QIAGEN®) according to the manufacturer's protocol. Bisulfite conversion was done with the EpiTect fast DNA bisulfite kit (QIAGEN®). According to studies published by Quillien et al., Felsberg et al.

and Reifemberger et al. [11, 38, 40], the cutoff value for *MGMT* promoter methylation status was set as follows: a mean *MGMT* promoter methylation percentage < 8% across the investigated CpG sites was considered as non-methylated and a value \geq 8% was considered as methylated.

Gene panel sequencing

Gene panel sequencing was performed and resulting data were analyzed as previously described [47]. In brief, extracted DNA was sheared on a M220 Focused-ultrasonicator™ (Covaris®, Woburn, Massachusetts, USA). DNA integrity and fragment size were determined by the Bioanalyzer 2100 (Agilent, Santa Clara, California, USA). Sequencing was performed on a NextSeq 500 instrument (Illumina, Carlsbad, USA) with a mean coverage of 645 reads (with a standard deviation of 455 reads). Gene panel sequencing data were automatically annotated using annovar software that integrates information from databases such as dbSNP, the 1000 Genomes Project and COSMIC, as well as with SIFT and PolyPhen2 scores to infer the possible biological relevance of an alteration [55]. Gene panel sequencing data were then filtered applying the following criteria: firstly, exonic and splicing variants were selected. Among these, synonymous and stoploss variants were not further considered. Thereafter, variants with a frequency not exceeding 1% in the healthy population as well as undescribed variants were selected according to the 1000 Genomes Project database. Variants described as known polymorphisms in the Single Nucleotide Polymorphism database (dbSNP, version 138:

https://www.ncbi.nlm.nih.gov/projects/SNP/snp_summary.cgi?view+summary=view+summary&build_id=138) were not considered. Insertions and deletions were filtered for exonic frameshift changes that were not yet detected in the healthy population according to the 1000 Genomes Project database and that were not present in the Single Nucleotide Polymorphism database (dbSNP). The remaining items (nonsynonymous, stopgain or splice-site variants, frameshift insertions and frameshift deletions) were evaluated for their potential clinic-pathological relevance using the COSMIC database (<http://cancer.sanger.ac.uk/cosmic>) and the ClinVar database (<http://www.ncbi.nlm.nih.gov/clinvar/>). According to these databases, variants were categorized with regard to the probable consequences on protein function as follows: damaging, possibly damaging, likely not relevant or no applicable information. Variants assessed as damaging or possibly damaging were considered as mutations. Variants assessed as likely not relevant or with lack of information about clinical relevance were not considered. For the assessment of mutations in genes of the MAPK pathway, we considered *NF1*, *BRAF*, *FGFR1*, *KRAS*, *NRAS*, *HRAS*, *NTRK2* and *PTPN11*. A full list of the genes represented in the applied gene panel is provided in Online Resource 4. The deFuse

software tool (<https://sourceforge.net/projects/defuse/>, [32]) was used to identify *KIAA1549:BRAF*, *FAM131B:BRAF*, *FGFR1:TACC1* and *FGFR3:TACC3* fusions and to screen for *NTRK2* fusions (*QKI:NTRK2*, *NACC2:NTRK2*). Other gene fusions - among these other *BRAF* fusions with rare fusion partners (*RNF130:BRAF*, *CLCN6:BRAF*, *MKRN1:BRAF*, *GNAI1:BRAF*) - were not sufficiently covered by this approach and, hence, were not identifiable by the applied methods.

Reference datasets

Reference datasets for t-SNE, clustering and copy number analyses: for t-SNE and hierarchical clustering, the following glioma reference classes were included: diffuse midline glioma, *H3 K27* mutant (DMG K27; 14 cases); high-grade neuroepithelial tumor, *H3 G34* mutant (GBM G34; 11 cases); GBM of the midline (GBM MID; 10 cases); GBM, mesenchymal subtype (GBM MES; 15 cases); GBM, RTK I subtype (GBM RTK I; 15 cases); GBM, RTK II subtype (GBM RTK II; 8 cases); pleomorphic xanthoastrocytoma (PXA; 17 cases); PA of the supratentorial hemispheres (PA SUP; 12 cases); PA of the posterior fossa (PA PF; 15 cases); PA of the midline (PA MID; 18 cases); dysembryoplastic neuroepithelial tumor (DNET; 13 cases) and diffuse leptomeningeal glioneuronal tumor (DLGNT; 10 cases). Detailed descriptions of the reference methylation classes used in this study are outlined under <https://www.molecularneuropathology.org> [6], (Capper, Jones, Sill, Hovestadt et al., Nature 2018, in press).

Reference sets for the Kaplan Meier analysis: Outcome data were available for 41/83 of the MC AAP patients. For patients with an initial diagnosis of a lower-grade glioma, the date of the first diagnosis of histologically defined anaplastic pilocytic astrocytoma was considered as starting point for the outcome analysis. Kaplan Meier analysis was performed in comparison to survival data from additional 281 glioma patients of 5 reference classes: 82 PAs WHO grade I, 18 PXAs, 26 anaplastic astrocytomas, *IDH* mutant (AIII *IDH* mut), 90 GBMs, *IDH* mutant (GBM *IDH* mut) and 56 GBMs, *IDH* wildtype (GBM *IDH* wt).

Statistical analyses

The DNA methylation array data were processed with the R/Bioconductor package minfi (version 1.20) [2]. For unsupervised hierarchical clustering of histologically defined anaplastic pilocytic astrocytomas and reference samples, we selected the 20,000 most variably methylated CpG sites across the dataset according to median absolute deviation. Pairwise similarity of samples was calculated using Euclidean distance. Clusters were then linked according to the Ward's linkage method. The t-SNE plot was computed via the R package Rtsne [28] using the 20,000 most variable CpG sites according to standard deviation, 2,000

iterations and a perplexity value of 20. To define the MC AAP, cutoffs for the X and the Y values were deduced from the t-SNE plot (Fig 1) as follows: $-10 < Y < 10$ and $-20 < X < 2$. Survival data of MC AAP and reference group patients were evaluated via Kaplan-Meier analysis using the JMP software (SAS Institute, Cary, North Carolina, USA). Outcome analyses were calculated from the time point of the first histological diagnosis of anaplastic pilocytic astrocytoma. Observation time for the Kaplan-Meier analysis was cut at ten years (120 months) for all subgroup analyses due to very small numbers of patients remaining under observation beyond this. To verify differences of the survival distributions between the respective patient groups, the Log-rank test was applied.

Results

A subset of histologically defined anaplastic pilocytic astrocytomas share a common DNA methylation profile

We performed DNA methylation analysis of 102 gliomas with the institutional or differential diagnosis of anaplastic pilocytic astrocytoma. Unsupervised t-SNE analysis of their DNA methylation profiles against 158 reference cases from 12 different glioma DNA methylation classes revealed a DNA methylation cluster comprising 83 of these 102 tumors (81%; Fig 1). Subgroups within the main group of 83 tumors did not become apparent in the t-SNE analysis. The 19 remaining tumors grouped to (or close to) one of the reference classes. Two of these showed high similarity to high-grade glioma reference classes (one to DMG K27 and the other to GBM MID), two to the PXA reference class and 15 cases were similar to the low-grade glioma reference classes comprising PAs and DNETs. The 83 tumors in the cohort of histologically defined anaplastic pilocytic astrocytomas, henceforth denominated DNA methylation class anaplastic astrocytoma with piloid features (MC AAP), were further characterized by integration of clinical and molecular features. Of note, the MC AAP also contained two tumors with a H3 K27M mutation. Indeed, these lesions were located near the midline (one in the third and lateral ventricle and the other in the cerebellum), but did not otherwise show histological features of DMG K27, as both cases had a piloid morphology. Notably, the MC AAP showed similarity with the methylation profiles of the DLGNT reference class. Furthermore, two PA MID reference cases clustered to the MC AAP.

In addition, we performed an unsupervised clustering analysis of the same cohort as analyzed by t-SNE (Online Resource 5). This analysis revealed a cluster in which 81 tumors were congruent with the 83 MC AAP tumors identified by t-SNE, confirming the assignment as a separate DNA methylation cluster. Within this methylation cluster, two subclusters A and B (Online Resource 5) were putatively identified. There was, however, no high consistency in

repeated clustering analyses and no obvious clinical, histological or molecular differences to further suggest treating these as two independent subclusters.

Re-classification of tumors with histologically defined anaplastic pilocytic astrocytomas, but divergent DNA methylation profile

t-SNE and clustering analysis revealed that 19 of the 102 tumors with histological features of anaplastic pilocytic astrocytoma displayed a DNA methylation profile that differed from the MC AAP (Fig 1 and Online Resource 5). In keeping with our experience with other series [52], (Capper, Jones, Sill, Hovestadt et al., Nature 2018, in press), the majority of these tumors could be re-classified on the basis of re-evaluation of histology and orthogonal molecular findings (immunohistochemistry for BRAF V600E, H3 K27M, copy number profile analysis): six tumors were downgraded to PA WHO grade I, one case was re-classified as PXA, one as diffuse midline glioma with H3 K27M mutation, one as GBM, *IDH* wildtype and two as low grade gliomas, not elsewhere classified (NEC). The remaining eight cases could not be definitely classified. Online Resources 6, 7 and 8 give details and show examples of re-classified and non-classifiable cases.

Clinical characteristics of the MC AAP

The tumors in the MC AAP (n=83) were preferentially located in the posterior fossa (74%), most frequently in the cerebellum (63%). 17% were located supratentorially, two cases (2%) had a supra- and infratentorial localization and 5 cases (7%) were located in the spinal compartment (Fig 2a). Median patient age at resection was 41.5 years with only 8 out of 76 tumors (11%) occurring in patients below the age of 20 years (Fig 2b). The distribution of male and female patients was balanced (male:female ratio of 1.1; n=83). Of 67 patients with available data, 42 patients (63%) presented with primary surgery and without previously known lesions, whereas the investigated tumors of 25 patients (37%) originated from a re-resection (Fig 2c). For 8 of these cases (12%) a low-grade primary tumor was known, 3 cases (4%) were initially diagnosed with histologically defined anaplastic pilocytic astrocytoma and 14 cases (17%) had primary tumors with unknown initial grade. Of the 8 patients with a reported low-grade precursor tumor, 6 had been historically diagnosed as PA, one as oligodendroglioma and one as diffuse astrocytoma. Unfortunately, material of these cases was not available for histological or molecular re-evaluation. For the 25 re-resected lesions, second surgery was performed within 10 years in 18 cases (72%), whereas time to re-surgery was longer than 10 years in four cases (16%) and was unknown for another three cases (12%). Median overall survival after the first diagnosis of histologically defined anaplastic pilocytic astrocytoma was 23.6 months (n=41/83) with a range from 19 days up to 10.9 years. Median time to re-surgery was 1.2 years with a range from 66 days up to 28.3 years. For patients with a low-grade primary tumor, median time to re-surgery was 3.2 years

(n=6/8), whereas in patients with a high-grade primary tumor, median time to re-surgery was only 0.9 years (n=3/3). For only 5% (4 cases) of the patients in the whole cohort, previous brain irradiation was documented. A diagnosis of neurofibromatosis type 1 was clinically known in one patient and clinically suspected in a second patient. We further cannot exclude that some of the other *NF1* mutations identified in the tumor series (see below) may have also been present in the germline. Other hereditary tumor predisposition syndromes were not documented.

Histological and immunohistochemical characteristics of MC AAP tumors

We were able to comprehensively evaluate 74/83 cases of the MC AAP histologically including the assessment of growth and infiltration pattern, cellularity, nuclear pleomorphism, mitotic count, presence of necrosis, vascular proliferation and presence of eosinophilic granular bodies and/or Rosenthal fibers. The remaining 9 tumors were not comprehensively evaluable because of limited paraffin material. Results are summarized in Fig 3. Examples for histological features of the MC AAP are shown in Fig 4a, 4b and 4c. In our series features of cortical dysplasia adjacent to the tumors were not obvious in any of the cases.

Immunohistochemical analysis included assessment of the glioma markers ATRX, BRAF V600E, H3 K27M and IDH1 R132H. In 44% (24/54) of MC AAP lesions nuclear ATRX expression was lost in the tumor cells (Fig 4d). BRAF immunohistochemistry revealed only one positive case (1/51, 2%). By H3 K27M immunohistochemistry and confirmatory Sanger sequencing analysis, one case (1/47, 2%) with a *H3 K27M* mutation was identified (Online Resource 9). For all the remaining cases tested by immunohistochemistry, H3 K27M (Fig 4e) and BRAF V600E were negative. IDH1 R132H immunohistochemistry was negative in all cases investigated (45/45) (Fig 4f).

DNA copy number aberrations in the MC AAP - *CDKN2A/B* deletion represents the most frequent structural aberration

Copy number profile analysis of the MC AAP tumors disclosed numerous, partially complex chromosomal alterations: in 73 of 83 cases (88%), more than three structural aberrations were found, whereas a small subset of 10 cases (12%) exhibited three or fewer alterations. Fig 5a illustrates a representative copy number profile of a PA in the posterior fossa, whereas in Fig 5b, an example of a copy number profile for a tumor of the MC AAP is shown. Fig 5c and d show a summary plot of chromosomal aberrations of 45 PA reference cases (comprising 15 cases of posterior fossa PA, 18 cases of midline PA and 12 cases of supratentorial PA) and from all 83 tumors of the MC AAP. The most frequent aberration in the MC AAP (66/83 cases, 80%) was a deletion of *CDKN2A/B*, which was frequently associated with broader deletions or complex changes on chromosome arm 9p (41/83 cases, 49%). A further significant finding was a *BRAF* fusion indicated by a focal low level peak

indicative of a tandem duplication on chromosome 7q in 15 out of 74 assessed cases (20%) (Fig 5b, 5d, 6). Other recurrent copy number aberrations were gains and/or complex changes on chromosome arms 12q (27%) and 17q (33%) as well as deletions on chromosomes 1p (19%), 8p (23%) and 19q (22%). A *CDK4* amplification was detected in seven cases (8%) and this was associated with a concomitant *MDM2* amplification in four cases (5%). Other recurrent amplifications more commonly seen in GBM (e.g. of *MDM4*, *PDGFRα*, *EGFR*, *CDK6*, *MET*) were not observed.

MC AAP tumors harbor mutations in MAPK pathway genes

Alterations affecting genes encoding members of the mitogen-activated protein kinase (MAPK) pathway have previously been found to occur in up to 100% of WHO grade I PAs [21-23]. By combining immunohistochemistry, panel sequencing and copy number analysis, we were able to comprehensively examine the status of MAPK pathway gene alterations for 65 of 83 tumors of the **MC AAP** (Fig 6). In 49 out of these 65 cases (75%), at least one characteristic MAPK pathway gene alteration was detected. In notable contrast to typical PAs, the most frequently affected gene was *NF1*, being altered in 20 of 67 lesions (30%). In total, five tumors exhibited a deletion, 10 cases harbored a mutation (including one clinically known NF1 syndrome patient) and three cases showed both, a deletion in the copy number profile and a mutation of the *NF1* gene. The remaining two tumors showed immunohistochemical loss of NF1 protein expression and a balanced *NF1* gene dosage in the copy number profile. Since matching constitutional DNA was unfortunately lacking for most cases, we cannot comment on the rate of germline *versus* somatic *NF1* alterations in the series. *BRAF* was the second most frequently altered MAPK pathway gene: 15 of 74 cases (20%) harbored a *BRAF* fusion and one case (1%) a *BRAF* V600E mutation. In 12 out of 64 cases (19%) an *FGFR1* alteration was detected. Among these, 11 of 64 tumors (17%) had a point mutation at one of the known hotspots (K656E/N, N546D/K) and one case (2%) exhibited an *FGFR1:TACC1* fusion. In another two of 64 cases (3%) a *KRAS* point mutation (Q61H in one and V14A in the other) was detected (Fig 6). MAPK pathway gene alterations were mutually exclusive with the exception of one case harboring both an *NF1* and an *FGFR1* alteration (Fig 6). The deFuse software tool was used to identify *KIAA1549:BRAF*, *FAM131B:BRAF* and *FGFR1:TACC1* fusions and to screen for *NTRK2* fusions. Other gene fusions were not sufficiently covered by our gene panel and were thus not identifiable by our approach. RNA sequencing was not performed.

MC AAP tumors frequently display alterations of *ATRX*, but rarely of *TERT*

Alterations in mechanisms of telomere maintenance are well known drivers of tumor progression in a variety of entities. In particular, *TERT* promoter and *ATRX* mutations are frequently described in diffuse gliomas and have been established as useful markers for their

classification and prognostication [37, 41, 42]. Unexpectedly, we found a high rate of *ATRX* alterations in the MC AAP. 74 cases were evaluable for *ATRX* alterations either by immunohistochemical stainings and/or by panel sequencing analysis. From these 74 tumors, 33 (45%) displayed either a loss of *ATRX* expression and/or an *ATRX* mutation. In 15 of 64 tumors (23%) mutant *ATRX* was detected by panel sequencing and 24 of 54 tumors (44%) showed an immunohistochemical loss of nuclear *ATRX* expression. For 21 of the latter 24 cases panel sequencing data were also available: among these, an *ATRX* mutation was confirmed in 12 cases (57%). In the 18 cases with retained nuclear *ATRX* expression and with available panel sequencing data, no *ATRX* mutation was detected. In summary, an *ATRX* mutation was confirmed in a subset of tumors with immunohistochemical loss of *ATRX* expression by gene panel sequencing. Hence, the sensitivity of our gene panel sequencing approach to predict *ATRX* protein loss was 57%, the specificity being 100%. In a study on *IDH* mutant gliomas, *ATRX* gene alterations were also not found in a subset of cases with a loss of nuclear *ATRX* expression, suggesting alternative mechanisms of inactivation [58].

ATRX alterations and *TERT* promoter mutations are known to occur in a mutually exclusive manner in gliomas [25, 42]. To determine the rate of *TERT* promoter mutations in the MC AAP and to explore, whether these are mutually exclusive with *ATRX* alterations in this newly defined tumor class, we performed Sanger sequencing of the *TERT* promoter region for 74 tumors of the MC AAP from which 31 cases carried an *ATRX* alteration (Fig 6). Two tumors (3%) with a *TERT* promoter mutation, both with the nucleotide exchange C228T, were identified. Both tumors did not harbor an *ATRX* alteration. While gain of chromosome 5p was observed in approximately 10% of MC AAP tumors, no focal *TERT* amplifications were seen (Fig 5c).

MGMT promoter hypermethylation is a frequent finding in MC AAP tumors

In 38 out of 83 tumors of the MC AAP (46%), the *MGMT* promoter was hypermethylated. Another 38 tumors (46%) showed a non-methylated *MGMT* promoter and in 7 tumors (8%), the *MGMT* promoter methylation status as assessed by array analysis was not determinable and *MGMT* promoter pyrosequencing could not be performed due to lack of material (Fig 6).

Comparison of the MC AAP with the molecular subtypes of glioma previously described by Ceccarelli et al.

Ceccarelli et al have recently identified a subset of adult diffuse *IDH* wildtype gliomas within The Cancer Genome Atlas (TCGA) data showing a DNA methylation profile distinct from the classic-like and mesenchymal-like GBM defined by Sturm et al. [7, 53]. This subset of tumors has been shown to be further subdivided into two DNA methylation subclasses, of which one shows similarity to GBM and the other to PA. These DNA methylation subclasses have been designated “LGm6-GBM” and “PA-like low-grade gliomas” (LGG) [7]. To explore the

relatedness of DNA methylation profiles of our MC AAP (n=83) to the PA-like LGG cohort of the TCGA series (n=29 tumors of 26 patients), we performed a t-SNE analysis of the two series together with the established reference classes (Fig 7). While 5 of 29 PA-like LGG clustered more closely to GBM and 14 of 29 clustered more closely to low-grade glioma reference classes, the DNA methylation profiles of 10 of these 29 TCGA tumors (7 patients) showed high similarity to the MC AAP. Interestingly, the tumors of these 7 patients were also enriched for *ATRX*, but not for *BRAF* alterations [7]. Among the 5 TCGA tumors which fell into the GBM reference classes, one with a H3 G34 and one with a H3 K27 mutation was reported [7]. Indeed, these two cases clustered as expected to the GBM G34 and the DMG K27 reference methylation class, respectively.

Outcome analyses

As this study is a retrospective analysis, availability of clinical data was limited. Outcome data were available for 41 of the 83 patients with an MC AAP tumor: by the date of last follow-up, 18 patients (44%) had died and 23 patients (56%) were alive. Median overall survival was 720 days (23.6 months). Kaplan Meier analysis of these 41 patients against outcome data of five glioma reference classes showed a survival probability inferior to patients with conventional PA, PXA and *IDH* mutant anaplastic astrocytoma and comparable outcome to patients with *IDH* mutant GBM, but superior to patients with *IDH* wildtype GBM (Fig 8a). Of note, univariate outcome analysis of patients of the MC AAP with a characteristic MAPK pathway gene alteration identified in this study compared to patients for whom such an alteration was not detected showed a significantly better prognosis ($p=0.032$, Fig 8b). Kaplan-Meier analysis for the detected individual MAPK pathway gene alterations alone was also performed and showed no significant differences of survival probabilities between patients with *BRAF*, *NF1* or *FGFR1* altered tumors and patients negative for a characteristic MAPK pathway gene alteration (Online Resource 10). No significant outcome differences were seen in patients with *MGMT* methylated versus non-methylated tumors ($p=0.922$) as well as in patients with *ATRX* altered versus *ATRX* wildtype tumors ($p=0.685$) (Fig 8c, d). Furthermore, outcome analysis dependent on histological criteria (presence/absence of necrosis, mitotic count) was performed ($n=38$). No significant difference in survival probability between tumors with versus without necrosis ($p=0.468$) or with 0, 1-2 versus more than 2 mitoses ($p=0.383$) was evident (Online Resource 11). Among the 38 cases with available survival data and comprehensive histological review, only two cases showed palisading necrosis. Therefore, separate testing for this feature in outcome analysis was not feasible. Kaplan Meier analysis was also performed separately for patients with tumors diagnosed with histologically defined anaplastic pilocytic astrocytoma on first resection vs. those that were diagnosed with histologically defined anaplastic pilocytic astrocytoma on re-resection (Online Resource 12). Survival of these two groups did not differ significantly. Due to

retrospective inquiry of clinical data for the patient cohort in this study, treatment information such as extent of surgery, application of chemotherapy or preoperative performance status were not documented in a systematic or standardized fashion. Therefore, a comprehensive data set concerning these factors could not be compiled.

Discussion

In this study we report a novel class of glial tumors with a common DNA methylation profile including many cases with a morphological overlap with PA with anaplasia as described in the WHO classification 2016 [29]. However, detailed histological evaluation shows a wide range of morphological features that would occasionally be more in line with other tumor entities (especially high-grade glioma/GBM). Thus, as with a growing number of CNS tumors, the tumor class defined here by DNA methylation profiling (MC AAP) is not exactly congruent with PA with anaplasia as defined in the current WHO classification [29].

Initially, t-SNE and cluster analysis of the DNA methylation profiles were performed and consistently revealed a DNA methylation cluster denominated MC AAP (anaplastic astrocytoma with piloid features). The closest resemblance of the DNA methylation profiles of these tumors was evident with the reference DNA methylation class of DLGNT (Fig 1, Online Resource 5). Indeed, these tumors may be somehow related to PA with anaplasia, since they also frequently harbor BRAF fusions, but additionally show other alterations not typically found in classical PA (e.g. 1p loss) [6]. In the t-SNE analysis, two cases with H3 K27M mutation also clustered to the MC AAP, indicating that this mutation may also occur in these tumors. This adds to the notion that H3 K27M mutations are not 100% specific for DMG K27 but may also occur in other tumors [59]. Further two PA MID reference tumors clustered among the MC AAP. This may indicate a certain degree of closer relation of these tumors to the MC AAP, but may also be related to technical limitations of t-SNE analyses to classify individual tumors. Analysis of a higher number of cases is required to further explore the profiles of such histologically low grade lesions clustering to the MC AAP and to identify possible subgroups within the MC AAP.

Our further investigations focused on the clinical, histological and molecular characterization of the MC AAP. As also previously reported for a series of histologically defined anaplastic pilocytic astrocytomas [44], we observed a higher median patient age in the MC AAP than in conventional PAs [5]. In fact, gliomas belonging to the MC AAP mostly arise in adults. Only 11% (8/76) of these tumors occurred in patients less than 20 years of age. The most frequent tumor localization in our series was the posterior fossa (74%) with 63% of the tumors originating in the cerebellum. Compared to a previously reported series of histologically defined anaplastic pilocytic astrocytomas [44], the posterior fossa localization seems even

more frequent among gliomas of the MC AAP. Importantly, clinical history of radiotherapy was reported in only 5% (4/83) of the patients. Thus, the role of irradiation in progression from conventional PA to anaplasia (and indeed, whether such progression occurs at all as opposed to *de novo* occurrence of an anaplastic lesion) may require additional investigation [1, 44]. Another issue of interest was the exploration of differences in the molecular profiles between tumors which were primarily anaplastic and tumors reported to develop from lower grade lesions (secondarily anaplastic). Differences between these two groups were not obvious in this study. We are currently compiling a series of classic PAs that later recurred as anaplastic tumors to explore if the initial tumor already harbored specific molecular features.

As shown in Fig 3, we observed a wide spectrum of histological features in our series: most of the tumors in the MC AAP showed a piloid or GBM-like general morphological pattern, were moderately cellular, had moderate nuclear pleomorphism, at least 1 mitosis per 10 HPF and microvascular proliferation. Around one third of the tumors exhibited areas of necrosis and one third showed eosinophilic granular bodies or Rosenthal fibers, respectively. In summary, morphological characteristics of the MC AAP were not particularly specific and may overlap with other low and high-grade gliomas. Despite evidence of typical histological features of anaplasia in a small subset of tumors, our investigations revealed that the histology of the majority of cases in our series appears rather inconspicuous. Thus, in an analogous fashion to other tumors such as *IDH* mutant gliomas, molecular analysis may be required in order to come to a final, integrated diagnosis. With regard to immunohistochemistry, the most interesting finding was a loss of nuclear ATRX expression in a subset of MC AAP tumors. Besides, Ebrahimi et al. previously did not detect *ATRX* alterations in conventional PAs, but identified one case of histologically defined anaplastic pilocytic astrocytoma and one case of *BRAF*-fused cerebellar GBM with loss of ATRX expression [10]. Notably, an *ATRX* mutation was verified in only a major subset of MC AAP tumors. As in a previous study on *IDH* mutant gliomas, an *ATRX* mutation was not found in all cases with lost ATRX expression. It therefore appears likely that other mechanisms besides exonic mutations, such as small deletions, may also result in a functional (and immunohistochemical) loss of ATRX protein [58].

MGMT promoter methylation status has been shown to have predictive and prognostic value, particularly for patients with GBM [14, 26, 33]. This study revealed that *MGMT* promoter hypermethylation was present in approximately half of MC AAP tumors, whereas in a control cohort of conventional PAs (n=45), the *MGMT* status was either non-methylated in most of the cases (35/45, 78%) or not determinable in a small subset (10/45, 22%) of tumors. These data indicate that *MGMT* promoter methylation status may be of some diagnostic relevance in terms of distinguishing conventional PA from AAP. However, the present data do not

provide any evidence for an association of MGMT promoter methylation status with OS amongst the MC AAP. Admittedly, the prognostic value of this outcome analysis is very limited, as clinical information about previous chemotherapy and applied pharmaceuticals (e.g. temozolomide) were not available for most of the cases.

Another important finding of this study was that the distribution of MAPK pathway gene alterations in MC AAP clearly differed from that known for conventional PA. In particular, *BRAF* fusions are known to be the most abundant molecular alteration in conventional PAs with a frequency of up to 75%, depending on tumor localization and patient age. The second most common alteration in approximately 7% of PAs involves the *NF1* gene followed by activating *BRAF* mutations (5%) and *FGFR1* hotspot mutations (5%). Rarely (about 1 up to 2% each) *NTRK2* fusions, *PTPN11* mutations and *RAF1* fusions were described [21, 24]. In contrast, with a frequency of only 20%, *BRAF* fusions were surprisingly rare in the MC AAP, whereas *NF1* turned out to be the most frequently affected gene being altered in 30% of the tumors. It was not possible to determine germline *NF1* status in most cases. Furthermore, a substantial fraction (19%) of tumors harbored an *FGFR1* alteration. Among these, in one tumor, an *FGFR1:TACC1* fusion was detected, as previously reported in pediatric low-grade as well as in high-grade gliomas. This aberration has also been shown to transform primary astrocytes into highly proliferating glial tumors [49, 59]. *NTRK2* fusions and *PTPN11* mutations were not observed and a *KRAS* mutation was detectable in only two cases (3%). *FGFR1* alterations have been described to be preferentially found in extra-cerebellar and especially in midline gliomas [8, 24]. However, in the present series, the majority of *FGFR1* mutant cases were located in the posterior fossa (Fig 6). Hence, these data indicate that *FGFR1* alterations may not be restricted to supratentorial midline localizations. *BRAF* alterations have been described to be less frequent (36% of cases) in adult compared to juvenile PAs [36]. In a study conducted by Hasselblatt et al., comparable results were obtained with a fraction of *BRAF* fusions of 30% in patients aged 31-40 years and of 7% in patients older than 40 years [16]. As MC AAP is also characterized by a higher patient age, the age distribution of *BRAF* fusions may explain the comparably low fraction of tumors positive for a *BRAF* fusion in the present series. By analysis of copy number profiles of classical PAs and MC AAP tumors we observed that *CDKN2A/B* deletion in a *BRAF* fusion positive astrocytic glioma is highly suggestive for the diagnosis of AAP and makes the diagnosis of WHO grade I PA highly unlikely.

Aberrant activation of the MAPK pathway in PA, particularly by *BRAF* or *RAS* activation and *NF1* inactivation, is thought to trigger oncogene-induced senescence (OIS) via engagement of the cyclin dependent kinase inhibitors p16^{Ink4a}, the gene product of *CDKN2A*, and/or p21^{Waf1}. As these proteins trigger cell cycle arrest, they are thought to be associated with the

indolent biological and clinical behavior of conventional PAs [21]. Rodriguez et al. observed a loss of p16^{Ink4a} in a subset of PAs with anaplastic features [43]. Another study revealed that PA patients with immunohistochemical loss of p16^{Ink4a} expression had a shorter overall survival than PA patients with retained p16^{Ink4a} expression [39]. These findings raised the question, whether the prognosis of patients with an MC AAP tumor may be associated with the presence or absence of p16^{Ink4a}. Due to the low case number of only 4 patients with a balanced *CDKN2A/B* copy number and available survival data, outcome analysis for this parameter could not be performed. Approximately half of the tumors comprising the MC AAP displayed a MAPK pathway gene alteration in combination with a *CDKN2A/B* deletion. For these tumors, impairment of OIS may be likely. ATRX has recently been suggested to also play a role in oncogene induced senescence: Kovatcheva et al. showed that ATRX binds to oncogene induced senescence-associated gene loci, particularly to the *HRAS* gene locus, and represses their activity. Conversely, high expression of *HRAS* is supposed to prevent senescence induction [27]. Based on these data, it could be hypothesized, that acquisition of an *ATRX* alteration may represent another mechanism of impairing oncogene induced senescence in MAPK-altered tumors, and that this may contribute to the adverse biological and clinical behavior of AAPs.

Existence of anaplastic features in PA has previously been found to be associated with decreased overall survival. In one series, outcomes of patients with histologically defined anaplastic pilocytic astrocytomas were indeed less favorable in comparison to conventional PA patients. Survival data were stated as comparable to WHO grade II and III diffusely infiltrative astrocytomas, but still better than grade WHO IV GBMs [44]. Another study suggested that patients with histologically defined anaplastic pilocytic astrocytomas may have a better prognosis than other high-grade gliomas in adult patients [12]. However, Kaplan Meier analysis of MC AAP patients in the present series revealed a survival probability worse than patients with *IDH* mutant anaplastic astrocytoma, WHO grade III and comparable to patients with *IDH* mutant GBM, WHO grade IV (although better than patients with *IDH* wildtype GBM, WHO grade IV). Median overall survival of approximately 720 days (23.6 months) was consistent with the results of other authors [44]. Notably, the comparability of the outcome data discussed above may be limited, as cases for previously performed analyses were selected by histological criteria, whereas for the present series, molecular data were additionally taken into account and may have led to a higher discrimination selectivity against other glioma entities. Another notable finding of this study was that patients with tumors, in which a characteristic MAPK pathway gene alteration was detected by the applied methods, were found to survive significantly longer than patients with tumors carrying no characteristic MAPK pathway gene alteration. The status of MAPK pathway genes in the present series was assessed by copy number profile analysis, Sanger

sequencing and panel sequencing. Admittedly, these methods do not cover all rare *BRAF* (e.g. *RNF130:BRAF*, *CLCN6:BRAF*, *MKRN1:BRAF*, *GNAI1:BRAF* etc.) or *RAF1* fusions or other rarer events. In contrast, Jones et al. detected MAPK pathway gene alterations in 96/96 PAs when applying RNA and whole-genome sequencing [24]. Therefore, it is possible that some of the MC AAP tumors without a characteristic MAPK pathway gene alteration rather harbor rare alterations that we were not able to detect using our approach. Hence, further analyses, such as RNA and whole-genome sequencing, are required to explore possible alternative alterations in the tumors of the MC AAP and, when indicated, to reappraise, whether the absence of MAPK pathway gene alterations may indeed be associated with a worse outcome.

For diagnostic practice it is important to appreciate that the tumors allotted to the MC AAP show overlapping histological and/or molecular features to PA, pilocytic astrocytoma with anaplastic features, PXA and – to some extent – to DMG K27 and to GBM. In particular, PXAs frequently harbor alterations of *BRAF* (typically V600E mutation) combined with loss of *CDKN2A/B* [26, 56] and PAs frequently show a range of MAPK gene alterations [16, 20, 21]. Hence, distinction between the above-named entities may become challenging [30]. Fig 9 provides a suggestion of an algorithm for the diagnosis of AAP. As indicated, immunohistochemical and single parameter molecular analysis may at least help to exclude other glioma classes. Nonetheless, comprehensive molecular investigations (such as DNA methylation profiling and/or gene panel sequencing) may be necessary to definitively confirm this diagnosis.

In conclusion, we demonstrate that MC AAP tumors are characterized by a common DNA methylation profile and recurrent alterations of *NF1*, *BRAF* or *FGFR1* together with *CDKN2A/B* and *ATRX* loss as well as MGMT promoter hypermethylation. AAP most often arises as a primary tumor in the posterior fossa of young to middle-aged adults, although it may possibly also develop secondarily in the context of a lower grade tumor. Further investigations are required, in particular on the clinical behavior of these rare tumors, as our retrospective data is rather fragmented. Nonetheless, our attempt to molecularly characterize histologically defined anaplastic pilocytic astrocytomas may provide a basis for establishing the position of the MC AAP in brain tumor classifications and may – at some stage – enable a refinement of stratification of patients for clinical trials.

References

- 1 Alpers CE, Davis RL, Wilson CB (1982) Persistence and late malignant transformation of childhood cerebellar astrocytoma. Case report. J Neurosurg 57: 548-551 Doi 10.3171/jns.1982.57.4.0548
- 2 Aryee MJ, Jaffe AE, Corrada-Bravo H, Ladd-Acosta C, Feinberg AP, Hansen KD, Irizarry RA (2014) Minfi: a flexible and comprehensive Bioconductor package for the

- analysis of Infinium DNA methylation microarrays. *Bioinformatics* 30: 1363-1369 Doi 10.1093/bioinformatics/btu049
- 3 Azad A, Deb S, Cher L (2009) Primary anaplastic pilocytic astrocytoma. *J Clin Neurosci* 16: 1704-1706 Doi 10.1016/j.jocn.2009.04.012
- 4 Bady P, Sciuscio D, Diserens AC, Bloch J, van den Bent MJ, Marosi C, Dietrich PY, Weller M, Mariani L, Heppner F et al (2012) MGMT methylation analysis of glioblastoma on the Infinium methylation BeadChip identifies two distinct CpG regions associated with gene silencing and outcome, yielding a prediction model for comparisons across datasets, tumor grades, and CIMP-status. *Acta Neuropathol* 124: 547-560 Doi 10.1007/s00401-012-1016-2
- 5 Burkhard C, Di Patre PL, Schuler D, Schuler G, Yasargil MG, Yonekawa Y, Lutolf UM, Kleihues P, Ohgaki H (2003) A population-based study of the incidence and survival rates in patients with pilocytic astrocytoma. *J Neurosurg* 98: 1170-1174 Doi 10.3171/jns.2003.98.6.1170
- 6 Capper DS, D. (2016) MolecularNeuropathology.org - The platform for next generation neuropathology. Reference set (classifier version: 11b2) <https://www.molecularneuropathology.org2016>
- 7 Ceccarelli M, Barthel FP, Malta TM, Sabedot TS, Salama SR, Murray BA, Morozova O, Newton Y, Radenbaugh A, Pagnotta S et al (2016) Molecular Profiling Reveals Biologically Discrete Subsets and Pathways of Progression in Diffuse Glioma. *Cell* 164: 550-563 Doi 10.1016/j.cell.2015.12.028
- 8 Collins VP, Jones DT, Giannini C (2015) Pilocytic astrocytoma: pathology, molecular mechanisms and markers. *Acta Neuropathol* 129: 775-788 Doi 10.1007/s00401-015-1410-7
- 9 Cyrine S, Sonia Z, Mounir T, Badderedine S, Kalthoum T, Hedi K, Moncef M (2013) Pilocytic astrocytoma: a retrospective study of 32 cases. *Clin Neurol Neurosurg* 115: 1220-1225 Doi 10.1016/j.clineuro.2012.11.009
- 10 Ebrahimi A, Skardelly M, Bonzheim I, Ott I, Muhleisen H, Eckert F, Tabatabai G, Schittenhelm J (2016) ATRX immunostaining predicts IDH and H3F3A status in gliomas. *Acta Neuropathol Commun* 4: 60 Doi 10.1186/s40478-016-0331-6
- 11 Felsberg J, Thon N, Eigenbrod S, Hentschel B, Sabel MC, Westphal M, Schackert G, Kreth FW, Pietsch T, Löffler M et al (2011) Promoter methylation and expression of MGMT and the DNA mismatch repair genes MLH1, MSH2, MSH6 and PMS2 in paired primary and recurrent glioblastomas. *Int J Cancer* 129: 659-670 Doi 10.1002/ijc.26083
- 12 Fiechter M, Hewer E, Knecht U, Wiest R, Beck J, Raabe A, Oertel MF (2016) Adult anaplastic pilocytic astrocytoma - a diagnostic challenge? A case series and literature review. *Clin Neurol Neurosurg* 147: 98-104 Doi 10.1016/j.clineuro.2016.06.005
- 13 Gessi M, Engels AC, Lambert S, Rothamel T, von Hornstein S, Collins VP, Denkhau D, Gnekow A, Pietsch T (2016) Molecular characterization of disseminated pilocytic astrocytomas. *Neuropathol Appl Neurobiol* 42: 273-278 Doi 10.1111/nan.12256
- 14 Groenendijk FH, Taal W, Dubbink HJ, Haarloo CR, Kouwenhoven MC, van den Bent MJ, Kros JM, Dinjens WN (2011) MGMT promoter hypermethylation is a frequent, early, and consistent event in astrocytoma progression, and not correlated with TP53 mutation. *J Neurooncol* 101: 405-417 Doi 10.1007/s11060-010-0274-x
- 15 Gutmann DH, McLellan MD, Hussain I, Wallis JW, Fulton LL, Fulton RS, Magrini V, Demeter R, Wylie T, Kandoth C et al (2013) Somatic neurofibromatosis type 1 (NF1) inactivation characterizes NF1-associated pilocytic astrocytoma. *Genome Res* 23: 431-439 Doi 10.1101/gr.142604.112
- 16 Hasselblatt M, Riesmeier B, Lechtape B, Brentrup A, Stummer W, Albert FK, Sepehrnia A, Ebel H, Gerss J, Paulus W (2011) BRAF-KIAA1549 fusion transcripts are less frequent in pilocytic astrocytomas diagnosed in adults. *Neuropathol Appl Neurobiol* 37: 803-806 Doi 10.1111/j.1365-2990.2011.01193.x
- 17 Hawkins C, Walker E, Mohamed N, Zhang C, Jacob K, Shirinian M, Alon N, Kahn D, Fried I, Scheinmann K et al (2011) BRAF-KIAA1549 fusion predicts better clinical

- outcome in pediatric low-grade astrocytoma. *Clin Cancer Res* 17: 4790-4798 Doi 10.1158/1078-0432.CCR-11-0034
- 18 Hovestadt V, Remke M, Kool M, Pietsch T, Northcott PA, Fischer R, Cavalli FM, Ramaswamy V, Zapatka M, Reifemberger Get al (2013) Robust molecular subgrouping and copy-number profiling of medulloblastoma from small amounts of archival tumour material using high-density DNA methylation arrays. *Acta Neuropathol* 125: 913-916 Doi 10.1007/s00401-013-1126-5
 - 19 Hovestadt V, Zapatka M. conumee: Enhanced copy-number variation analysis using Illumina DNA methylation arrays. R package version 1.9.0 <http://bioconductor.org/packages/conumee/>
 - 20 Jeuken JW, Wesseling P (2010) MAPK pathway activation through BRAF gene fusion in pilocytic astrocytomas; a novel oncogenic fusion gene with diagnostic, prognostic, and therapeutic potential. *J Pathol* 222: 324-328 Doi 10.1002/path.2780
 - 21 Jones DT, Gronych J, Lichter P, Witt O, Pfister SM (2012) MAPK pathway activation in pilocytic astrocytoma. *Cell Mol Life Sci* 69: 1799-1811 Doi 10.1007/s00018-011-0898-9
 - 22 Jones DT, Hutter B, Jager N, Korshunov A, Kool M, Warnatz HJ, Zichner T, Lambert SR, Ryzhova M, Quang DAet al (2013) Recurrent somatic alterations of FGFR1 and NTRK2 in pilocytic astrocytoma. *Nat Genet* 45: 927-932 Doi 10.1038/ng.2682
 - 23 Jones DT, Kocalkowski S, Liu L, Pearson DM, Ichimura K, Collins VP (2009) Oncogenic RAF1 rearrangement and a novel BRAF mutation as alternatives to KIAA1549:BRAF fusion in activating the MAPK pathway in pilocytic astrocytoma. *Oncogene* 28: 2119-2123 Doi 10.1038/onc.2009.73
 - 24 Jones DTW, Hutter B, Jager N, Korshunov A, Kool M, Warnatz HJ, Zichner T, Lambert SR, Ryzhova M, Quang DAKet al (2013) Recurrent somatic alterations of FGFR1 and NTRK2 in pilocytic astrocytoma. *Nature Genetics* 45: 927-U295 Doi 10.1038/ng.2682
 - 25 Killela PJ, Reitman ZJ, Jiao Y, Bettegowda C, Agrawal N, Diaz LA, Jr., Friedman AH, Friedman H, Gallia GL, Giovannella BCet al (2013) TERT promoter mutations occur frequently in gliomas and a subset of tumors derived from cells with low rates of self-renewal. *Proc Natl Acad Sci U S A* 110: 6021-6026 Doi 10.1073/pnas.1303607110
 - 26 Komine C, Watanabe T, Katayama Y, Yoshino A, Yokoyama T, Fukushima T (2003) Promoter hypermethylation of the DNA repair gene O6-methylguanine-DNA methyltransferase is an independent predictor of shortened progression free survival in patients with low-grade diffuse astrocytomas. *Brain Pathol* 13: 176-184
 - 27 Kovatcheva M, Liao W, Klein ME, Robine N, Geiger H, Crago AM, Dickson MA, Tap WD, Singer S, Koff A (2017) ATRX is a regulator of therapy induced senescence in human cells. *Nature Communications* 8: Doi ARTN 38610.1038/s41467-017-00540-5
 - 28 Krijthe JH (2015) Rtsne: T-Distributed Stochastic Neighbor Embedding using a Barnes-Hut Implementation <https://github.com/jkrijthe/Rtsne>
 - 29 Louis DN, Ohgaki H, Wiestler OD, Cavenee WK (2016) World Health Organization Histological Classification of Tumours of the Central Nervous System. International Agency for Research on Cancer, Lyon, France
 - 30 Matyja E, Grajkowska W, Stepień K, Naganska E (2016) Heterogeneity of histopathological presentation of pilocytic astrocytoma - diagnostic pitfalls. A review. *Folia Neuropathol* 54: 197-211
 - 31 Mazor T, Pankov A, Johnson BE, Hong C, Hamilton EG, Bell RJ, Smirnov IV, Reis GF, Phillips JJ, Barnes MJ et al (2015) DNA Methylation and Somatic Mutations Converge on the Cell Cycle and Define Similar Evolutionary Histories in Brain Tumors. *Cancer Cell* 28: 307-317 Doi 10.1016/j.ccell.2015.07.012
 - 32 McPherson A, Hormozdiari F, Zayed A, Giuliany R, Ha G, Sun MG, Griffith M, Heravi Moussavi A, Senz J, Melnyk Net al (2011) deFuse: an algorithm for gene fusion discovery in tumor RNA-Seq data. *PLoS Comput Biol* 7: e1001138 Doi 10.1371/journal.pcbi.1001138
 - 33 Mellai M, Monzeglio O, Piazzini A, Caldera V, Annovazzi L, Cassoni P, Valente G, Cordera S, Mocellini C, Schiffer D (2012) MGMT promoter hypermethylation and its

- associations with genetic alterations in a series of 350 brain tumors. *J Neurooncol* 107: 617-631 Doi 10.1007/s11060-011-0787-y
- 34 Olar A, Wani KM, Wilson CD, Zadeh G, DeMonte F, Jones DT, Pfister SM, Sulman EP, Aldape KD (2017) Global epigenetic profiling identifies methylation subgroups associated with recurrence-free survival in meningioma. *Acta Neuropathol* 133: 431-444 Doi 10.1007/s00401-017-1678-x
- 35 Pajtler KW, Witt H, Sill M, Jones DT, Hovestadt V, Kratochwil F, Wani K, Tatevossian R, Punchihewa C, Johann Pet al (2015) Molecular Classification of Ependymal Tumors across All CNS Compartments, Histopathological Grades, and Age Groups. *Cancer Cell* 27: 728-743 Doi 10.1016/j.ccell.2015.04.002
- 36 Pathak P, Kumar A, Jha P, Purkait S, Faruq M, Suri A, Suri V, Sharma MC, Sarkar C (2017) Genetic alterations related to BRAF-FGFR genes and dysregulated MAPK/ERK/mTOR signaling in adult pilocytic astrocytoma. *Brain Pathol* 27: 580-589 Doi 10.1111/bpa.12444
- 37 Pekmezci M, Rice T, Molinaro AM, Walsh KM, Decker PA, Hansen H, Sicotte H, Kollmeyer TM, McCoy LS, Sarkar Get al (2017) Adult infiltrating gliomas with WHO 2016 integrated diagnosis: additional prognostic roles of ATRX and TERT. *Acta Neuropathol* 133: 1001-1016 Doi 10.1007/s00401-017-1690-1
- 38 Quillien V, Lavenu A, Karayan-Tapon L, Carpentier C, Labussiere M, Lesimple T, Chinot O, Wager M, Honnorat J, Saikali Set al (2012) Comparative assessment of 5 methods (methylation-specific polymerase chain reaction, methylight, pyrosequencing, methylation-sensitive high-resolution melting, and immunohistochemistry) to analyze O6-methylguanine-DNA-methyltransferase in a series of 100 glioblastoma patients. *Cancer* 118: 4201-4211 Doi 10.1002/cncr.27392
- 39 Raabe EH, Lim KS, Kim JM, Meeker A, Mao XG, Nikkhah G, Maciaczyk J, Kahlert U, Jain D, Bar Eet al (2011) BRAF activation induces transformation and then senescence in human neural stem cells: a pilocytic astrocytoma model. *Clin Cancer Res* 17: 3590-3599 Doi 10.1158/1078-0432.CCR-10-3349
- 40 Reifenberger G, Hentschel B, Felsberg J, Schackert G, Simon M, Schnell O, Westphal M, Wick W, Pietsch T, Loeffler Met al (2012) Predictive impact of MGMT promoter methylation in glioblastoma of the elderly. *Int J Cancer* 131: 1342-1350 Doi 10.1002/ijc.27385
- 41 Reuss DE, Kratz A, Sahm F, Capper D, Schrimpf D, Koelsche C, Hovestadt V, Bewerunge-Hudler M, Jones DT, Schittenhelm Jet al (2015) Adult IDH wild type astrocytomas biologically and clinically resolve into other tumor entities. *Acta Neuropathol* 130: 407-417 Doi 10.1007/s00401-015-1454-8
- 42 Reuss DE, Sahm F, Schrimpf D, Wiestler B, Capper D, Koelsche C, Schweizer L, Korshunov A, Jones DT, Hovestadt Vet al (2015) ATRX and IDH1-R132H immunohistochemistry with subsequent copy number analysis and IDH sequencing as a basis for an "integrated" diagnostic approach for adult astrocytoma, oligodendroglioma and glioblastoma. *Acta Neuropathol* 129: 133-146 Doi 10.1007/s00401-014-1370-3
- 43 Rodriguez EF, Scheithauer BW, Giannini C, Ryneerson A, Cen L, Hoesley B, Gilmer-Flynn H, Sarkaria JN, Jenkins S, Long Jet al (2011) PI3K/AKT pathway alterations are associated with clinically aggressive and histologically anaplastic subsets of pilocytic astrocytoma. *Acta Neuropathol* 121: 407-420 Doi 10.1007/s00401-010-0784-9
- 44 Rodriguez FJ, Scheithauer BW, Burger PC, Jenkins S, Giannini C (2010) Anaplasia in pilocytic astrocytoma predicts aggressive behavior. *Am J Surg Pathol* 34: 147-160 Doi 10.1097/PAS.0b013e3181c75238
- 45 Rohrich M, Koelsche C, Schrimpf D, Capper D, Sahm F, Kratz A, Reuss J, Hovestadt V, Jones DT, Bewerunge-Hudler Met al (2016) Methylation-based classification of benign and malignant peripheral nerve sheath tumors. *Acta Neuropathol* 131: 877-887 Doi 10.1007/s00401-016-1540-6
- 46 Roth JJ, Santi M, Rorke-Adams LB, Harding BN, Busse TM, Tooke LS, Biegel JA (2014) Diagnostic application of high resolution single nucleotide polymorphism array

- analysis for children with brain tumors. *Cancer Genet* 207: 111-123 Doi 10.1016/j.cancergen.2014.03.002
- 47 Sahm F, Schrimpf D, Jones DT, Meyer J, Kratz A, Reuss D, Capper D, Koelsche C, Korshunov A, Wiestler B et al (2016) Next-generation sequencing in routine brain tumor diagnostics enables an integrated diagnosis and identifies actionable targets. *Acta Neuropathol* 131: 903-910 Doi 10.1007/s00401-015-1519-8
- 48 Sahm F, Schrimpf D, Stichel D, Jones DTW, Hielscher T, Schefzyk S, Okonechnikov K, Koelsche C, Reuss DE, Capper D et al (2017) DNA methylation-based classification and grading system for meningioma: a multicentre, retrospective analysis. *Lancet Oncol* 18: 682-694 Doi 10.1016/S1470-2045(17)30155-9
- 49 Singh D, Chan JM, Zoppoli P, Niola F, Sullivan R, Castano A, Liu EM, Reichel J, Porrati P, Pellegatta S et al (2012) Transforming fusions of FGFR and TACC genes in human glioblastoma. *Science* 337: 1231-1235 Doi 10.1126/science.1220834
- 50 Stuer C, Vilz B, Majores M, Becker A, Schramm J, Simon M (2007) Frequent recurrence and progression in pilocytic astrocytoma in adults. *Cancer* 110: 2799-2808 Doi 10.1002/cncr.23148
- 51 Sturm D, Bender S, Jones DT, Lichter P, Grill J, Becher O, Hawkins C, Majewski J, Jones C, Costello JF et al (2014) Paediatric and adult glioblastoma: multiform (epi)genomic culprits emerge. *Nat Rev Cancer* 14: 92-107 Doi 10.1038/nrc3655
- 52 Sturm D, Orr BA, Toprak UH, Hovestadt V, Jones DT, Capper D, Sill M, Buchhalter I, Northcott PA, Leis I et al (2016) New Brain Tumor Entities Emerge from Molecular Classification of CNS-PNETs. *Cell* 164: 1060-1072 Doi 10.1016/j.cell.2016.01.015
- 53 Sturm D, Witt H, Hovestadt V, Khuong-Quang DA, Jones DT, Konermann C, Pfaff E, Tonjes M, Sill M, Bender S et al (2012) Hotspot mutations in H3F3A and IDH1 define distinct epigenetic and biological subgroups of glioblastoma. *Cancer Cell* 22: 425-437 Doi 10.1016/j.ccr.2012.08.024
- 54 Theeler BJ, Yung WK, Fuller GN, De Groot JF (2012) Moving toward molecular classification of diffuse gliomas in adults. *Neurology* 79: 1917-1926 Doi 10.1212/WNL.0b013e318271f7cb
- 55 Wang K, Li M, Hakonarson H (2010) ANNOVAR: functional annotation of genetic variants from high-throughput sequencing data. *Nucleic Acids Res* 38: e164 Doi 10.1093/nar/gkq603
- 56 Weber RG, Hoischen A, Ehrler M, Zipper P, Kaulich K, Blaschke B, Becker AJ, Weber-Mangal S, Jauch A, Radlwimmer B et al (2007) Frequent loss of chromosome 9, homozygous CDKN2A/p14(ARF)/CDKN2B deletion and low TSC1 mRNA expression in pleomorphic xanthoastrocytomas. *Oncogene* 26: 1088-1097 Doi 10.1038/sj.onc.1209851
- 57 Yong EX, McKelvie P, Murphy M, Wang YY (2014) Anaplastic pilocytic astrocytoma. *J Clin Neurosci* 21: 1993-1996 Doi 10.1016/j.jocn.2014.02.014
- 58 Zacher A, Kaulich K, Stepanow S, Wolter M, Kohrer K, Felsberg J, Malzkorn B, Reifenberger G (2017) Molecular Diagnostics of Gliomas Using Next Generation Sequencing of a Glioma-Tailored Gene Panel. *Brain Pathol* 27: 146-159 Doi 10.1111/bpa.12367
- 59 Zhang J, Wu G, Miller CP, Tatevossian RG, Dalton JD, Tang B, Orisme W, Punchihewa C, Parker M, Qaddoumi I et al (2013) Whole-genome sequencing identifies genetic alterations in pediatric low-grade gliomas. *Nat Genet* 45: 602-612 Doi 10.1038/ng.2611

Fig 1

n = 102 (+ 158 reference cases)



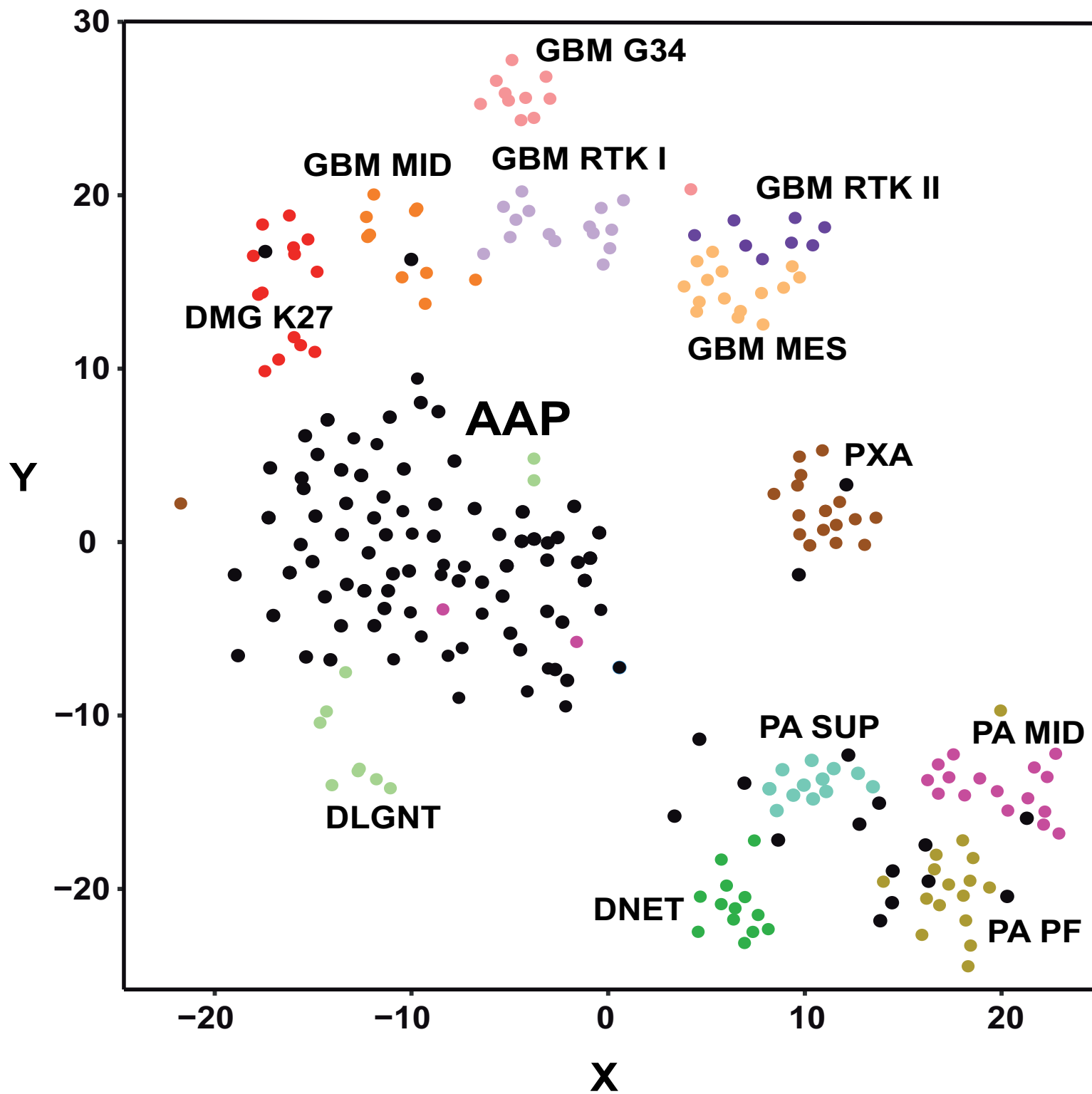

a



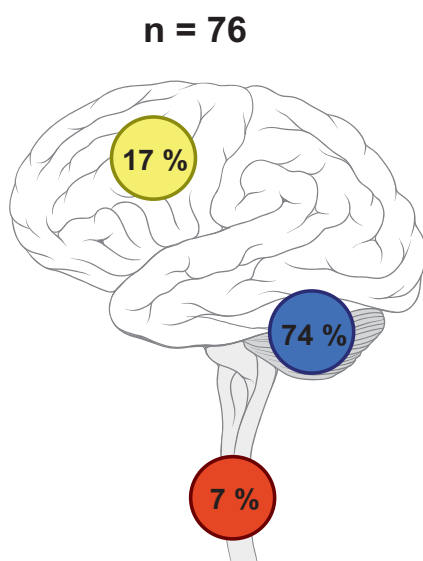

b



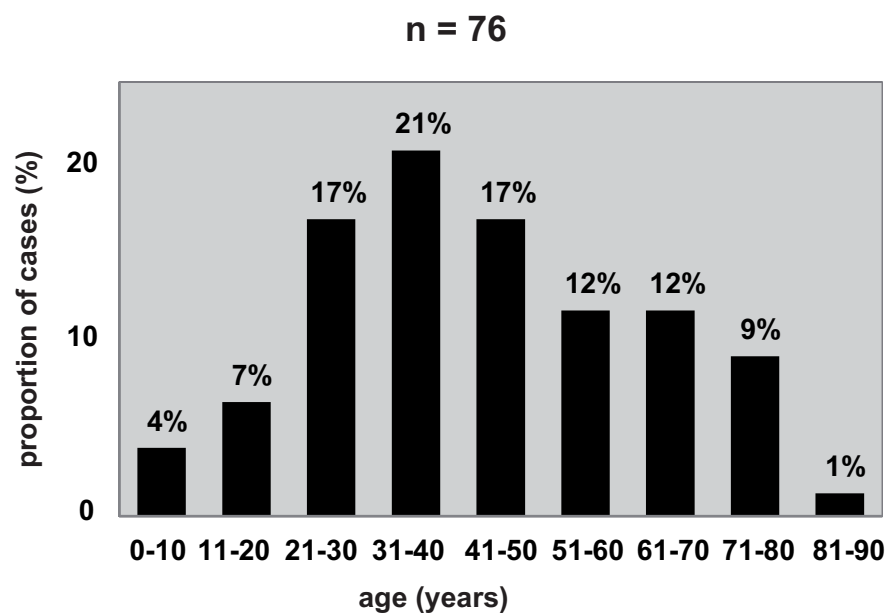

c

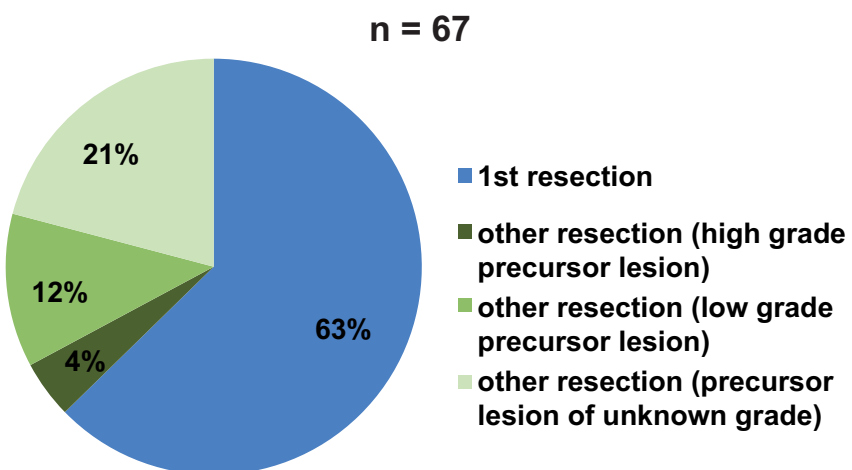

Fig 3

n = 74

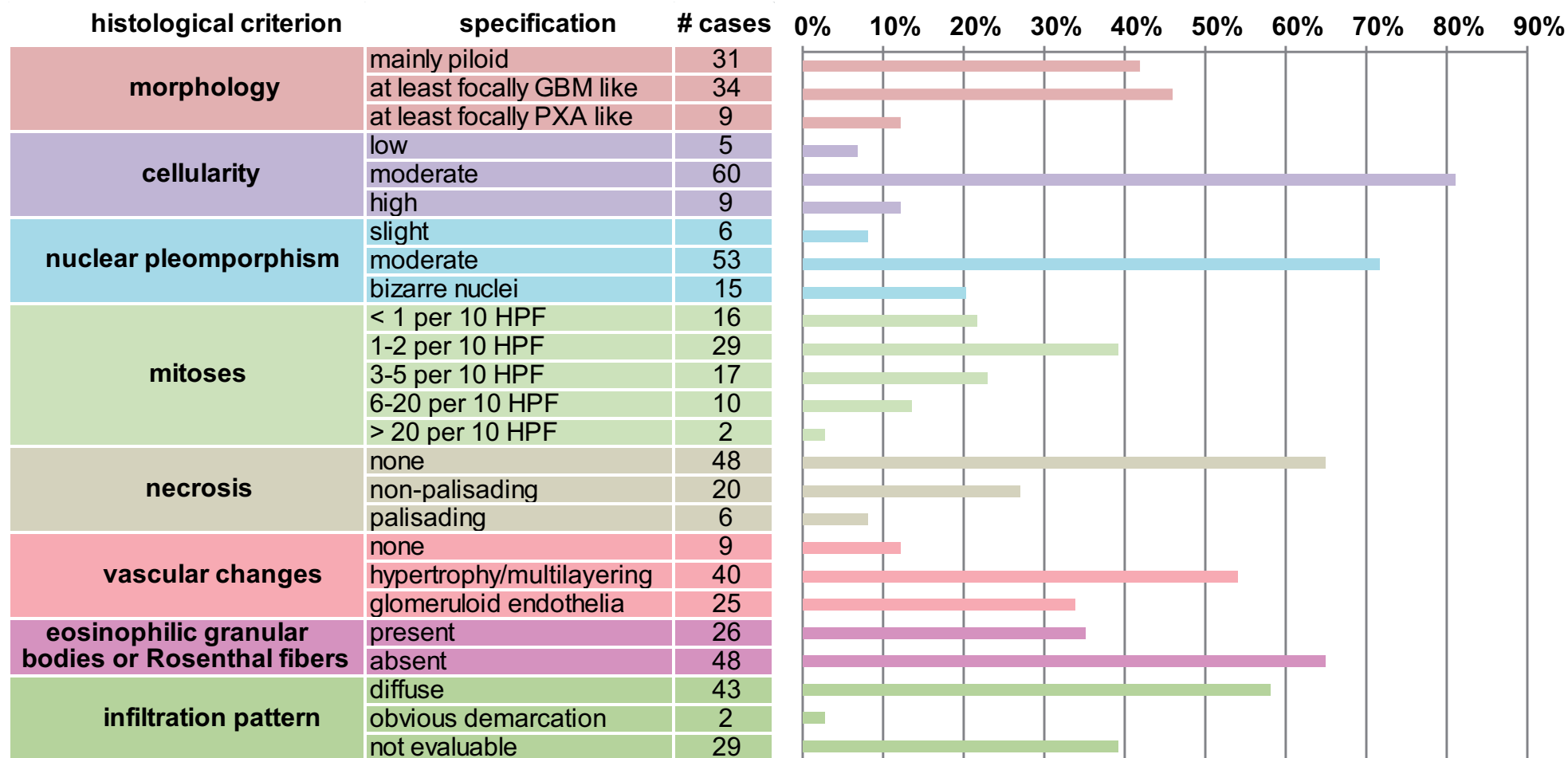

Fig 4**a**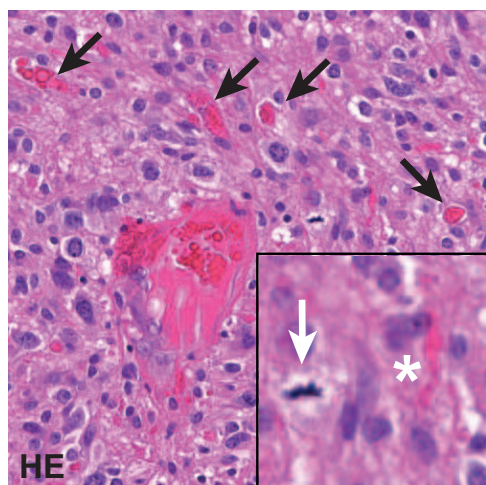 **d**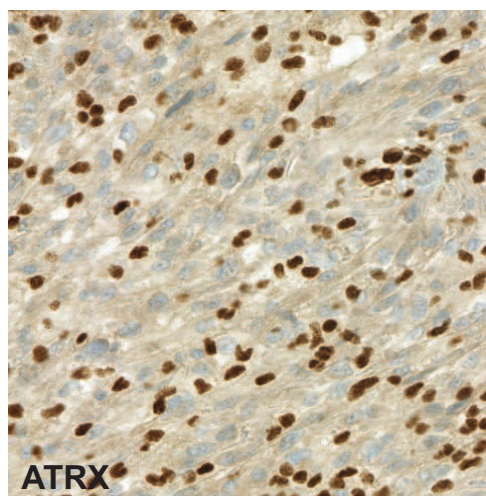 **b**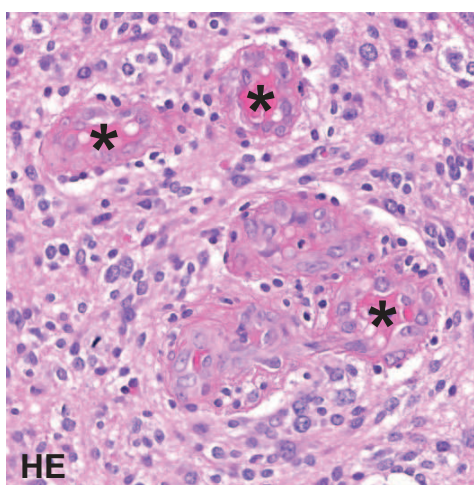 **e**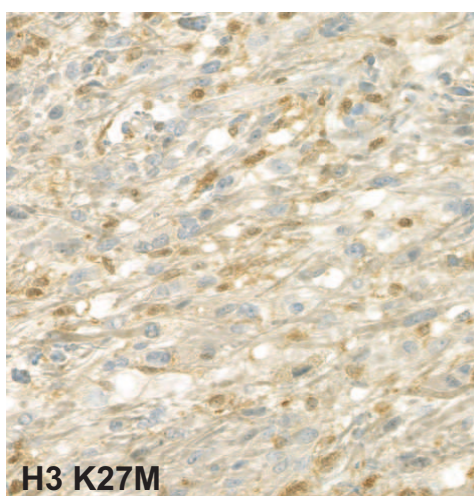 **c**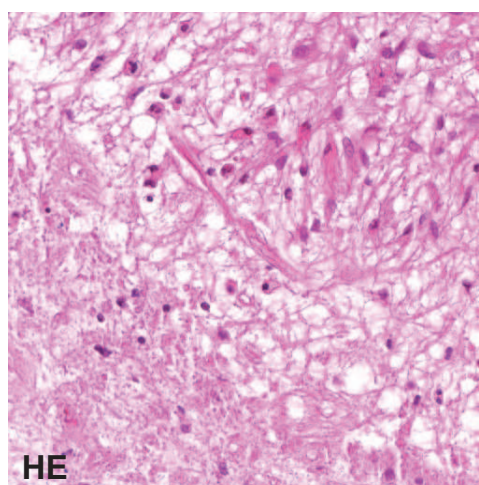 **f**



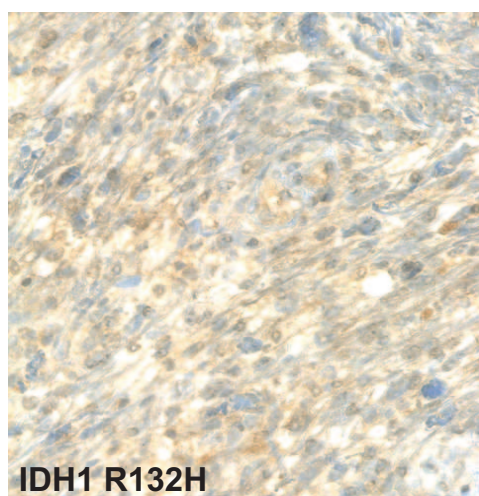

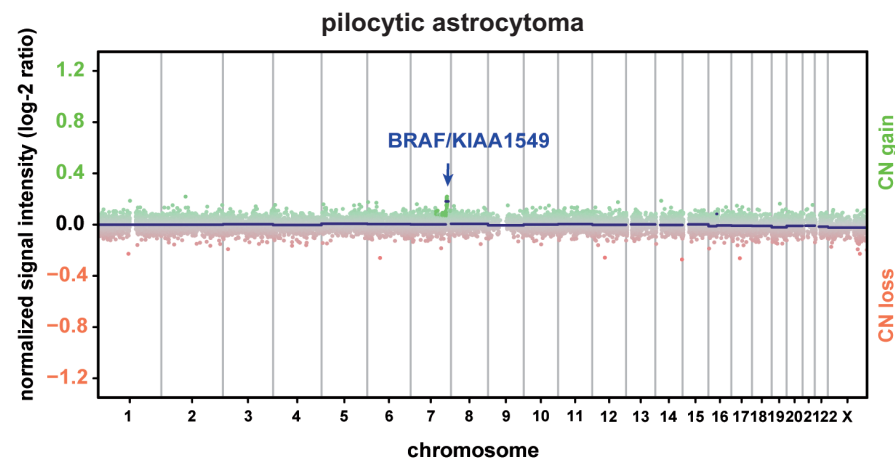

b



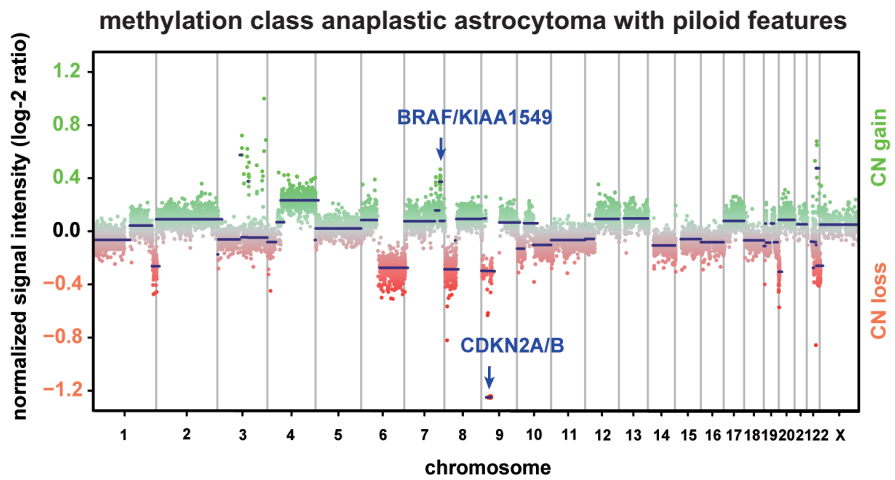

c



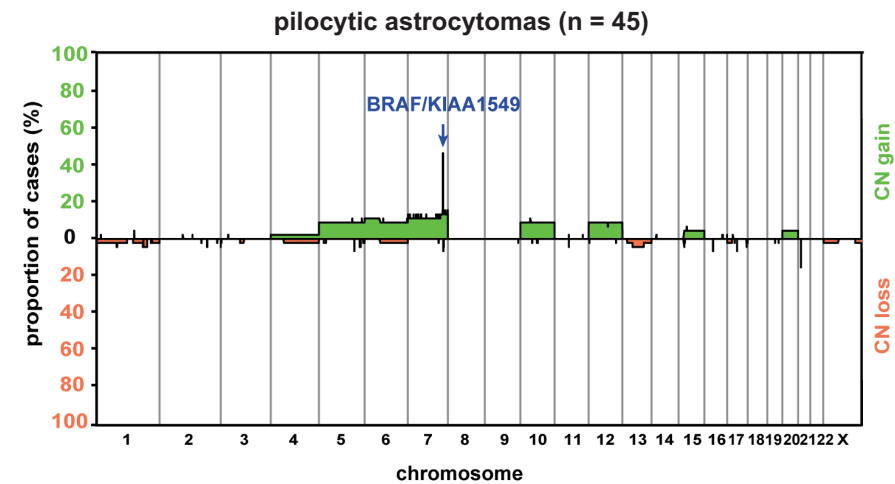

d

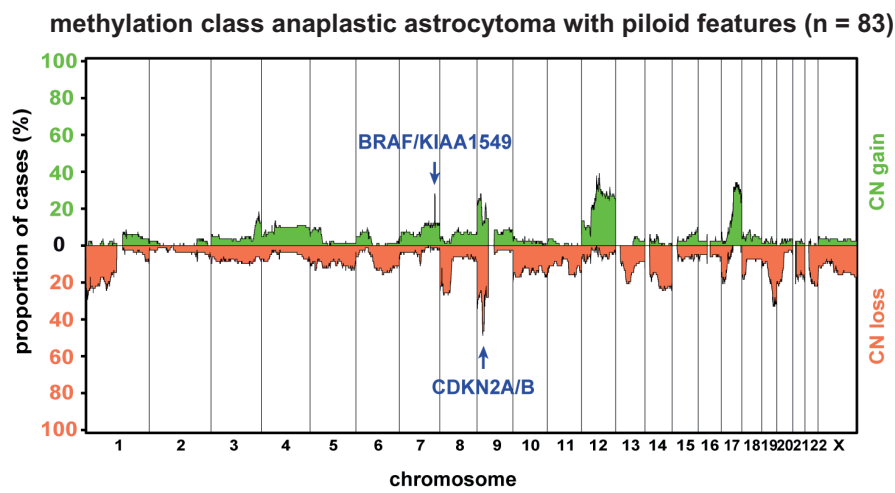

Fig 6

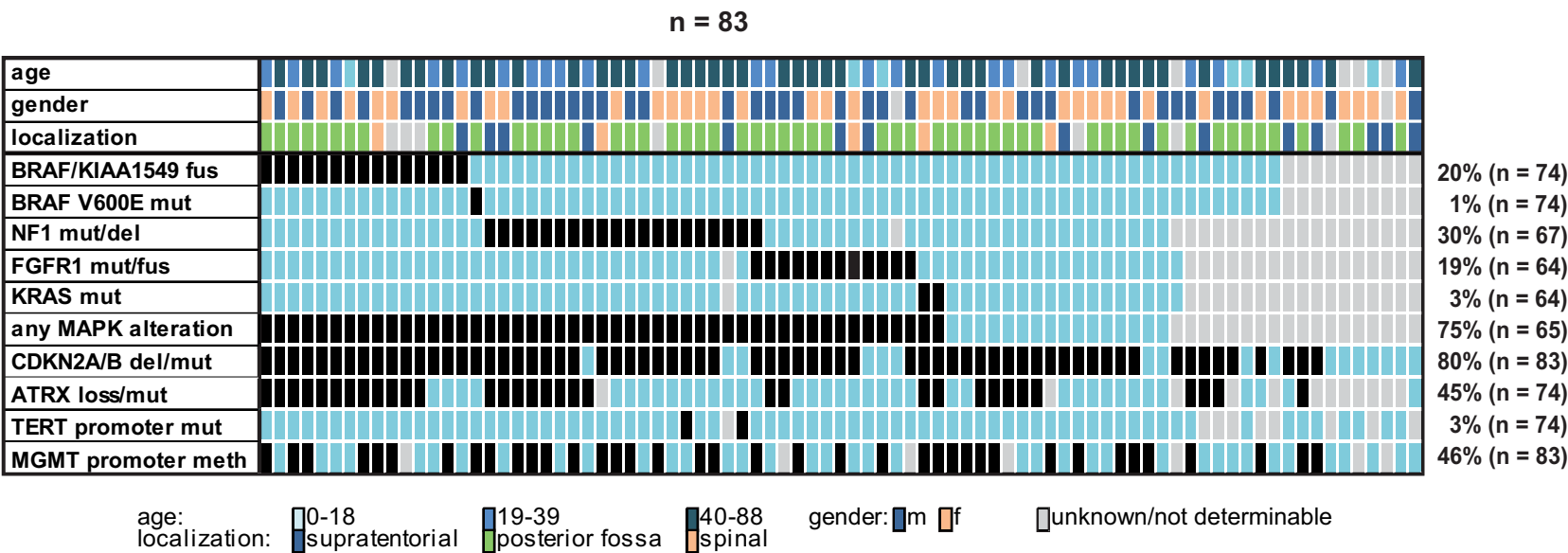

Fig 7

n = 131 (+ 158 reference cases)

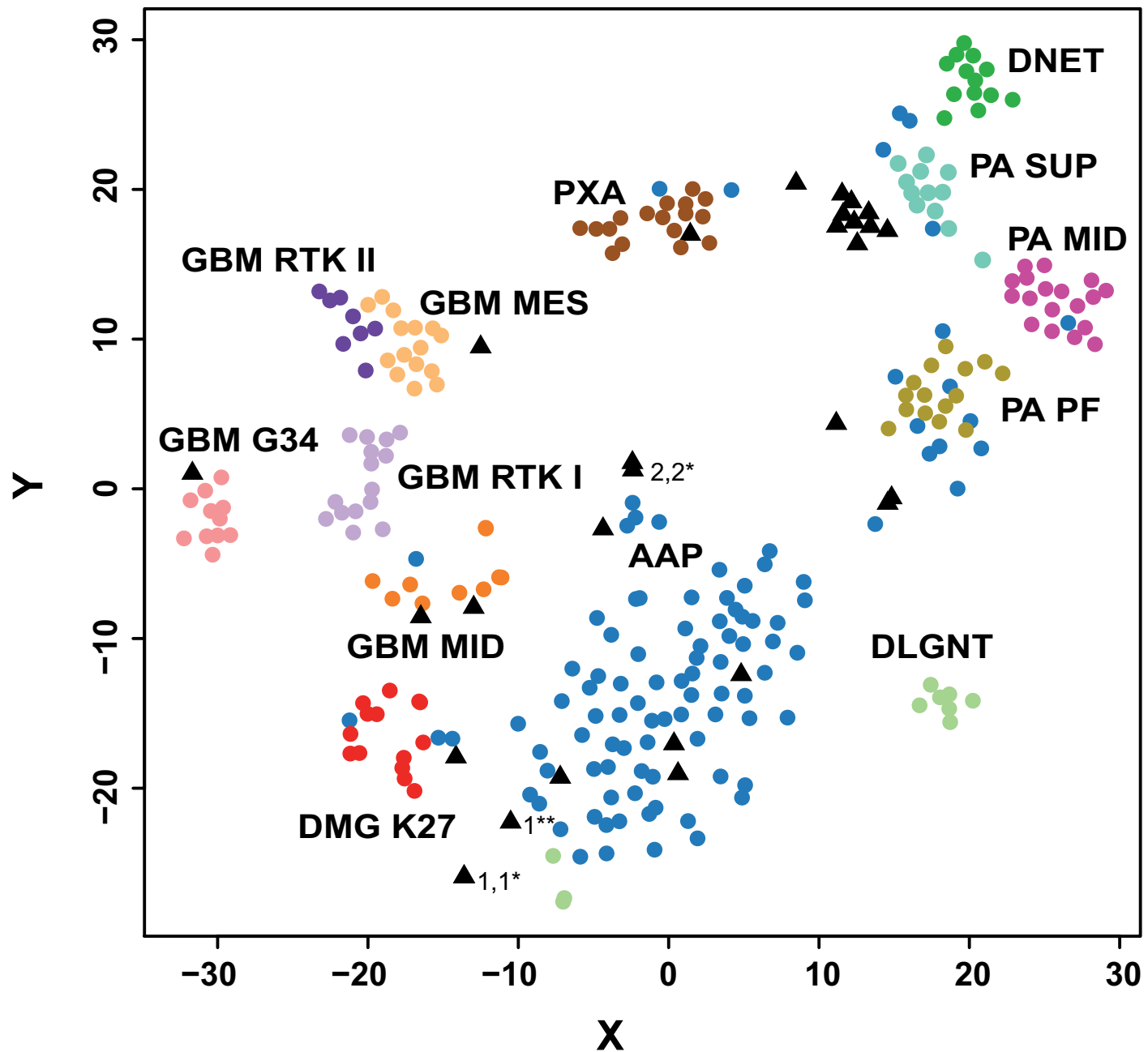

▲ TCGA - PA-like low-grade gliomas (n = 29 tumors of 26 patients*)

○ APA hist (n = 102) and reference cases

fig 8





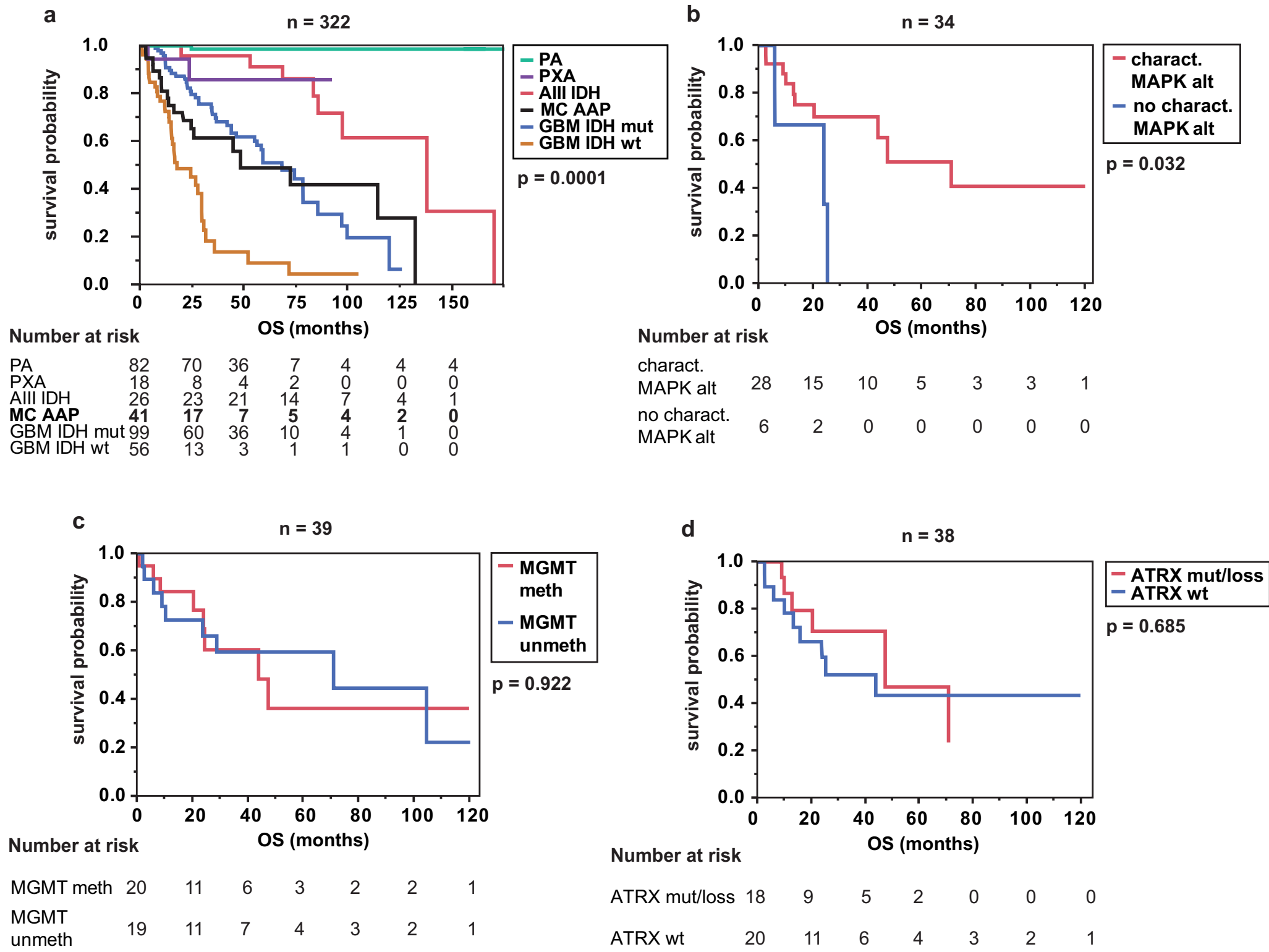

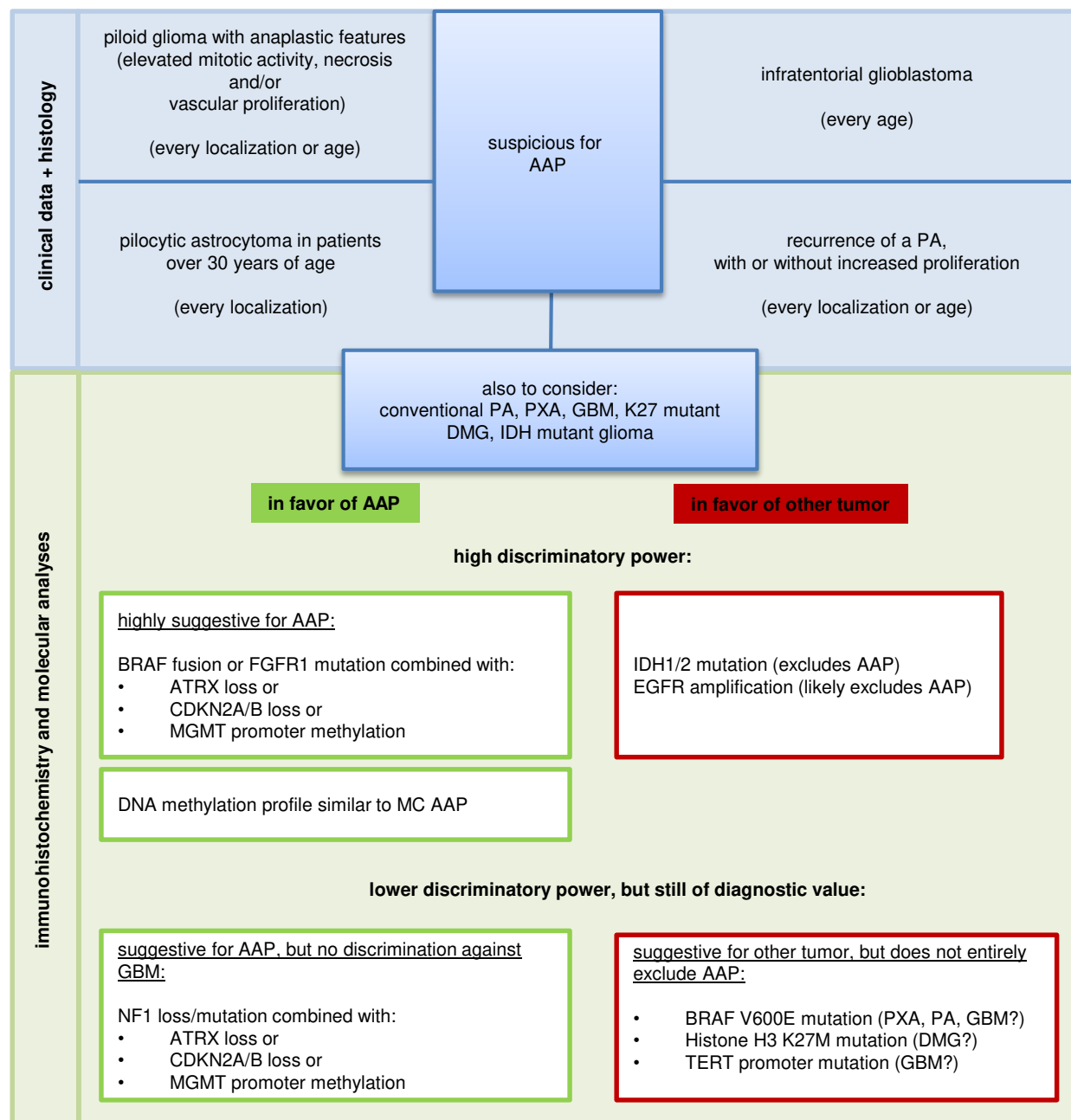

attachment to manuscript

[Click here to view linked References](#)



Click here to access/download
attachment to manuscript
14.03.18_APA_FigureTableLegends_FINAL_Revision2.d
OCX



Click here to access/download
electronic supplementary material
ESM01_Revision2.docx





Click here to access/download
electronic supplementary material
ESM02_Revision2.docx



Click here to access/download
electronic supplementary material
ESM03_Revision2.docx



Click here to access/download
electronic supplementary material
ESM04_Revision2.xlsx



Click here to access/download
electronic supplementary material
ESM06_Revision2.eps



Click here to access/download
electronic supplementary material
ESM05_Revision2.eps



Click here to access/download
electronic supplementary material
ESM07_Revision2.eps



Click here to access/download
electronic supplementary material
ESM08_Revision2.eps



Click here to access/download
electronic supplementary material
ESM09_Revision2.eps





Click here to access/download
electronic supplementary material
ESM10_Revision2.eps





Click here to access/download
electronic supplementary material
ESM11_Revision2.eps





Click here to access/download
electronic supplementary material
ESM12_Revision2.eps

