



**University of
Zurich**^{UZH}

**Zurich Open Repository and
Archive**

University of Zurich
University Library
Strickhofstrasse 39
CH-8057 Zurich
www.zora.uzh.ch

Year: 2015

Type B dissection reveals a rare anomaly of left cervical arch of Haughton D type

Zientara, Alicja ; Genoni, Michele ; Schwegler, Igor

DOI: <https://doi.org/10.1093/ejcts/ezu304>

Posted at the Zurich Open Repository and Archive, University of Zurich

ZORA URL: <https://doi.org/10.5167/uzh-153889>

Journal Article

Published Version

Originally published at:

Zientara, Alicja; Genoni, Michele; Schwegler, Igor (2015). Type B dissection reveals a rare anomaly of left cervical arch of Haughton D type. *European Journal of Cardio-Thoracic Surgery*, 47(6):1109.

DOI: <https://doi.org/10.1093/ejcts/ezu304>

Cite this article as: Zientara A, Genoni M, Schwegler I. Type B dissection reveals a rare anomaly of left cervical arch of Haughton D type. Eur J Cardiothorac Surg 2015;47:1109.

Type B dissection reveals a rare anomaly of left cervical arch of Haughton D type

Alicja Zientara*, Michele Genoni and Igor Schwegler

Department of Cardiac and Vascular Surgery, Triemli Hospital, Zürich, Switzerland

* Corresponding author. Department of Cardiac Surgery, City Hospital Triemli, Birmensdorferstrasse 497, 8063 Zürich, Switzerland. Tel: +41-44-4661650; fax: +41-44-4662745; e-mail: alicja_zientara@web.de (A. Zientara).

Received 1 May 2014; received in revised form 26 June 2014; accepted 27 June 2014

Keywords: Left cervical arch aneurysm • Vascular malformations • Thoracic aorta • Mediastinum

A 32-year-old woman with a history of lumbar-vertebral syndrome presented with acute back pain. The imaging showed a rare anomaly of a left cervical arch of Haughton D type complicated by

a dissection arising from the arch aneurysm (Fig. 1) to both iliac arteries (Fig. 2A and B).



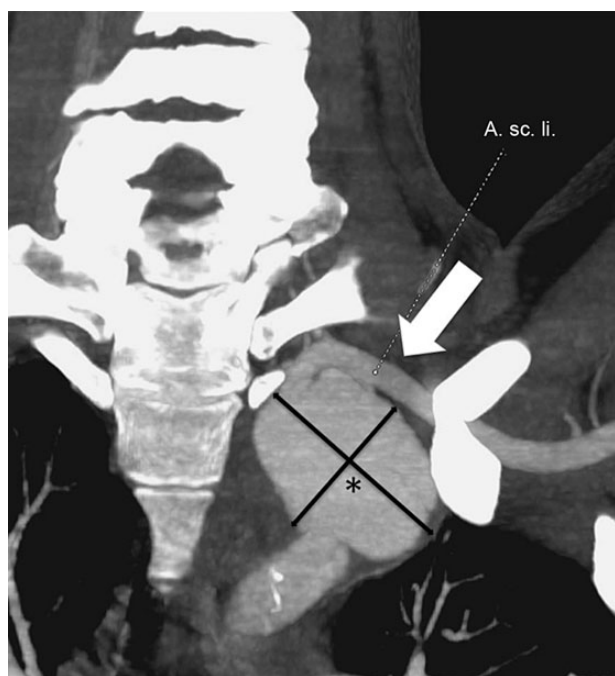

Figure 1: Computed tomography; arrow points to the left subclavian artery arising from the arch aneurysm (*greatest extent of 41 mm).

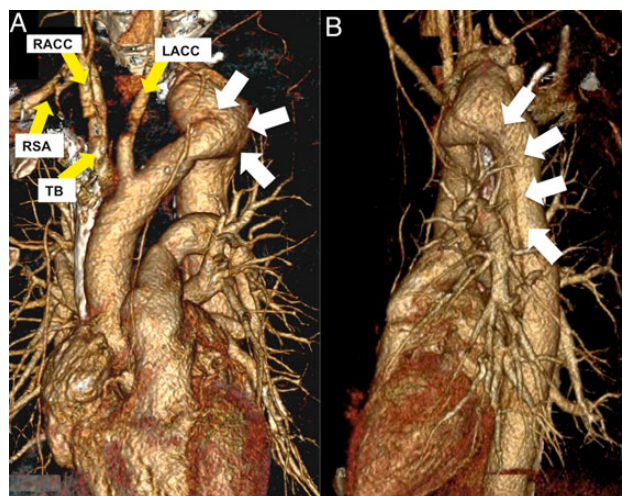

Figure 2: (A and B) Computed tomography reconstruction of the aortic arch; arrows show the course of the dissecting membrane, which starts from the aneurysm. LACC: left common carotid artery; RACC: right common carotid artery; TB: truncus brachiocephalicus; RSA: right subclavian artery.