



**University of
Zurich**^{UZH}

**Zurich Open Repository and
Archive**

University of Zurich
University Library
Strickhofstrasse 39
CH-8057 Zurich
www.zora.uzh.ch

Year: 1981

Estimation of left ventricular volume from apical orthogonal 2-D echocardiograma

Jenni, R ; Vieli, A ; Hess, O ; Anliker, M ; Krayenbuehl, H P

Abstract: In 42 consecutive patients undergoing biplane left ventricular cine-angiography, left ventricular volumes were first determined ultrasonically using a phased array transducer. To this end, two orthogonal apical long axis views were recorded one illustrating all four chambers, the other being the 'RAO equivalent' view. Left ventricular volumes were estimated by applying the area-length method to both two-dimensional echocardiograms and cine-angiograms, consistently including in the former the left ventricular outflow tract of the 'RAO equivalent' view. The echocardiographic approach employed was shown to yield good predictions of the angiographic results. For the end-diastolic volume the correlation is characterized by $r=0.98$ and SEE 21 ml or 9.7% of the angiographic mean and for the end-systolic volume by $r=0.97$ and SEE 17 ml or 18.1% of the mean. The correlation for the ejection fraction showed an r value of 0.87 and a SEE of 5.4%. Equally good correlations were obtained in the subgroup with wall motion disorders for which the r values of the end-diastolic and end-systolic volumes were both 0.98 and that of the ejection fraction was 0.89.

DOI: <https://doi.org/10.1093/oxfordjournals.eurheartj.a061197>

Posted at the Zurich Open Repository and Archive, University of Zurich

ZORA URL: <https://doi.org/10.5167/uzh-154479>

Journal Article

Published Version

Originally published at:

Jenni, R; Vieli, A; Hess, O; Anliker, M; Krayenbuehl, H P (1981). Estimation of left ventricular volume from apical orthogonal 2-D echocardiograma. *European Heart Journal*, 2(3):217-225.

DOI: <https://doi.org/10.1093/oxfordjournals.eurheartj.a061197>

Estimation of left ventricular volume from apical orthogonal 2-D echocardiograms*

R. JENNI, A. VIELI, O. HESS, M. ANLIKER AND H. P. KRAYENBUEHL

Department of Internal Medicine, Medical Policlinic, Cardiology and Institute of Biomedical Engineering, University of Zürich and Federal Institute of Technology (ETH), Switzerland

KEY WORDS: Two-dimensional ultrasonic echocardiography, 'RAO equivalent' view, left ventricular ejection fraction, biplane cine-angiography.

In 42 consecutive patients undergoing biplane left ventricular cine-angiography, left ventricular volumes were first determined ultrasonically using a phased array transducer. To this end, two orthogonal apical long axis views were recorded, one illustrating all four chambers, the other being the 'RAO equivalent' view. Left ventricular volumes were estimated by applying the area-length method to both two-dimensional echocardiograms and cine-angiograms, consistently including in the former the left ventricular outflow tract of the 'RAO equivalent' view.

The echocardiographic approach employed was shown to yield good predictions of the angiographic results. For the end-diastolic volume the correlation is characterized by $r=0.98$ and SEE 21 ml or 9.7% of the angiographic mean and for the end-systolic volume by $r=0.97$ and SEE 17 ml or 18.1% of the mean. The correlation for the ejection fraction showed an r value of 0.87 and a SEE of 5.4%. Equally good correlations were obtained in the subgroup with wall motion disorders for which the r values of the end-diastolic and end-systolic volumes were both 0.98 and that of the ejection fraction was 0.89.

Recently, attempts have been made to determine the left ventricular volume and ejection fraction from various 2-D tomographic images [1-4]. Whereas the echocardiographic ejection fraction compared favourably with the ejection fraction estimated from mono-[3] and biplane[1,2] cine-angiograms the left ventricular volumes were smaller than those obtained cine-angiographically. This systematic underestimation by 2-D echo was noted when a long axis view was combined with one or two short axis views to calculate volumes[1,3] as well as when the parasternal short axis and the apical two-chamber views were used for biplane volumetry[2].

It appeared to us that two strictly orthogonal views obtained with the same transducer location and transecting the left ventricle longitudinally would probably produce more realistic determinations of its volume. To assess this, we initiated a prospective study involving patients with and without localized wall motion disorders. In each case we calculated the volumes by a modified procedure

from the classical apical four-chamber view and the 'RAO equivalent' view[5], orthogonal to the former. Thereafter, we determined the volumes from biplane right (RAO) and left (LAO) anterior oblique cine-angiograms. Our echocardiographic approach differs from that of Silverman *et al.*[4] in paediatric patients insofar as the plane of our 'RAO equivalent' view transects the true anterior and the inferior walls of the left ventricle and does not contain portions of the right ventricle.

Methods

Fifty-four patients undergoing routine catheterization and biplane cine-angiography were studied by 2-D echocardiography the day before the invasive procedure. Forty-two patients had satisfactory investigations with both methods and form the material of the present study (Table 1). Twelve patients were excluded because the 2-D echoes were not satisfactory, because of ectopic beats during cine-angiography, or the heart rate differed more than ± 15 b.p.m. between the two investigations. All patients were in sinus rhythm.

ECHOCARDIOGRAPHIC IMAGES

Two-dimensional echocardiograms were ob-

Received for publication 18 December 1980.

Requests for reprints to: R. Jenni, M.D., Medical Policlinic, Cardiology, 8091 Zürich, Switzerland.

*This work was supported by a grant from the Swiss National Science Foundation.

Table 1 Clinical data in 42 patients studied by 2-D echo and biplane cine-angiography

Mean age (years) (range 16 to 65)	45
Male	34
Female	8
Diagnoses:	
Valvular disease	21
CAD with wall motion abnormalities	14
Hypertrophic cardiomyopathy	4
AV canal	1
Constrictive pericarditis	1
Persistent ductus arteriosus	1

Abbreviations: CAD=coronary artery disease; AV=atrioventricular.

tained using an ultrasonic phased array sector scanner equipment (Varian V3000) with a 2.2 MHz 32 element or a 3.5 MHz 20 element transducer. The angle of the echo sector was always 84° and the image depth 21 cm. All images contained 1 cm markers in both horizontal and vertical directions. The echocardiogram and a peripheral lead of the electrocardiogram were recorded on a one inch video tape (Grundig recorder BK 204) for later playback, frame by frame or stop action analysis. For playback, a high resolution TV monitor (Tektronix 632) was used.

The echocardiograms were carried out in the left lateral decubitus position with the echotransducer placed at the site of the apical impulse. Two orthogonal apical views were obtained (Fig. 1). First, the classical apical four-chamber view was recorded in the plane of both mitral and tricuspid valves (Fig. 2a,b). Then, from the same transducer location, the imaging plane was rotated counter-clockwise through 90° to obtain the orthogonal apical long axis view (Fig. 3a,b). The landmarks of this view were the appearance of the aorta and the left ventricular (LV) outflow tract of the bottom right and of the left atrium at the bottom left. This plane runs parallel to the septum and transects the anterior free wall (displayed to the right) and the inferior wall (displayed to the left). It then lies *between* the ordinary apical long axis view, the imaging plane of which passes through the septum and the posterior wall, and the so-called apical two-chamber view²¹. This particular orthogonal apical long axis view is the 'RAO equivalent' view³¹. It is felt that this view deserves the designation 'RAO equivalent' much more than does the apical two-chamber view²¹ which certainly is not strictly comparable to the RAO

cine-angiogram since the LV outflow tract is not visualized. The inclusion of the outflow tract in the LV silhouette appears essential for the accurate determination of volume.

For *quantitative evaluation*, the 2-D echocardiographic images were replayed on the Tektronix monitor in stop mode and the endocardial border of the left ventricle was traced with a light pen connected to a microprocessor unit (Varian). Calibration was carried out by means of the markers in the horizontal and vertical direction. End-diastolic images were defined as those occurring at the peak of the R-wave of the ECG and end-systolic images were traced at the end of the T-wave (Figs 4 and 5). Parallax errors were avoided by having the observer keep his head at a constant height in front of the Tektronix monitor. If portions of the endocardium could not be visualized properly in the stopped frame, slow motion or frame by frame viewing was helpful in defining the internal LV boundaries. The papillary muscles intruding into the LV cavity were excluded by tracing through their base. The ventricular long

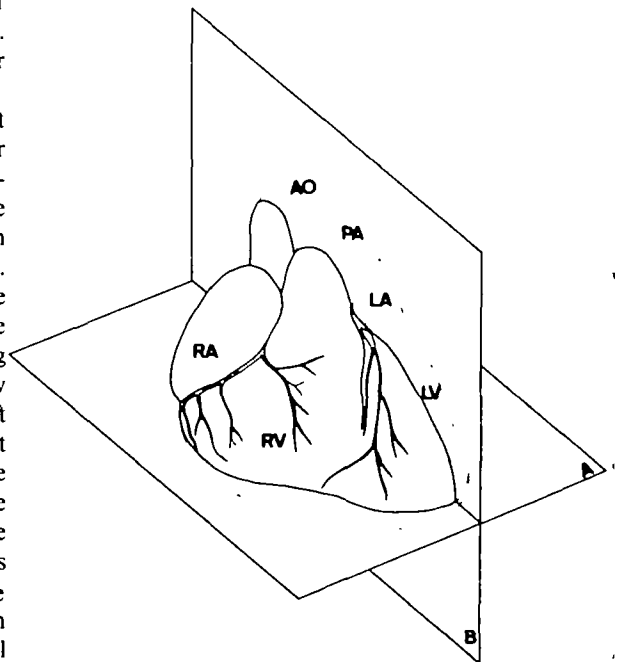

Figure 1 Diagram of the two orthogonal imaging planes for estimation of left ventricular volumes. A-plane: apical four-chamber view. B-plane: apical 'RAO equivalent'. Abbreviations: AO=aorta; PA=pulmonary artery; RV=right ventricle; LV=left ventricle; LA=left atrium; RA=right atrium.

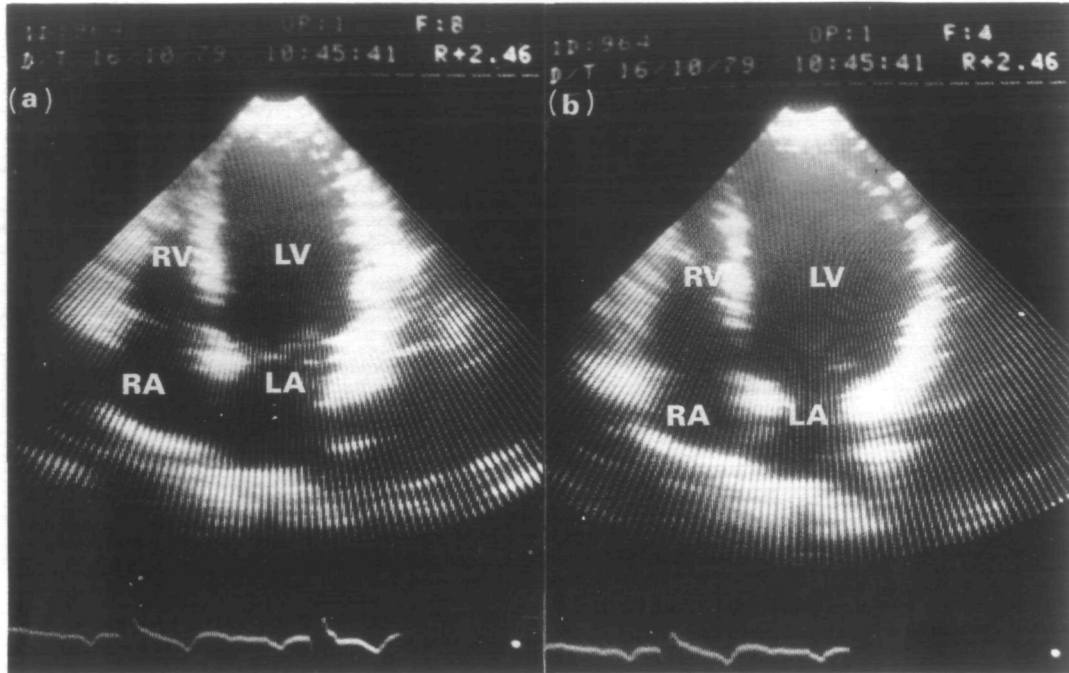

Figure 2 (a) End-systolic and (b) end-diastolic frames of the left ventricle in the apical four-chamber view (plane A in Fig. 1) in a patient with severe aortic insufficiency. The left ventricular apex is at the top of the fan. Abbreviations: LA = left atrium; LV = left ventricle; RV = right ventricle; RA = right atrium.

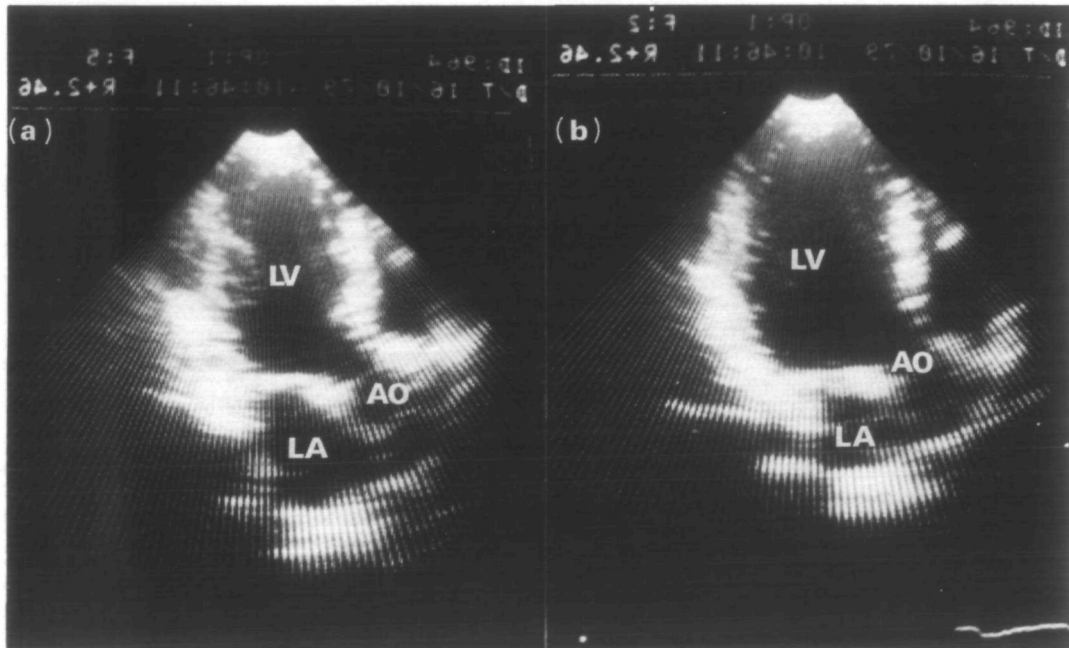

Figure 3 (a) End-systolic and (b) end-diastolic frames of the left ventricle in the 'RAO equivalent' view of the same patient as in Fig. 2 (plane B in Fig. 1). The apex is at the top of the fan. Abbreviations: as in Fig. 2; AO = ascending aorta.

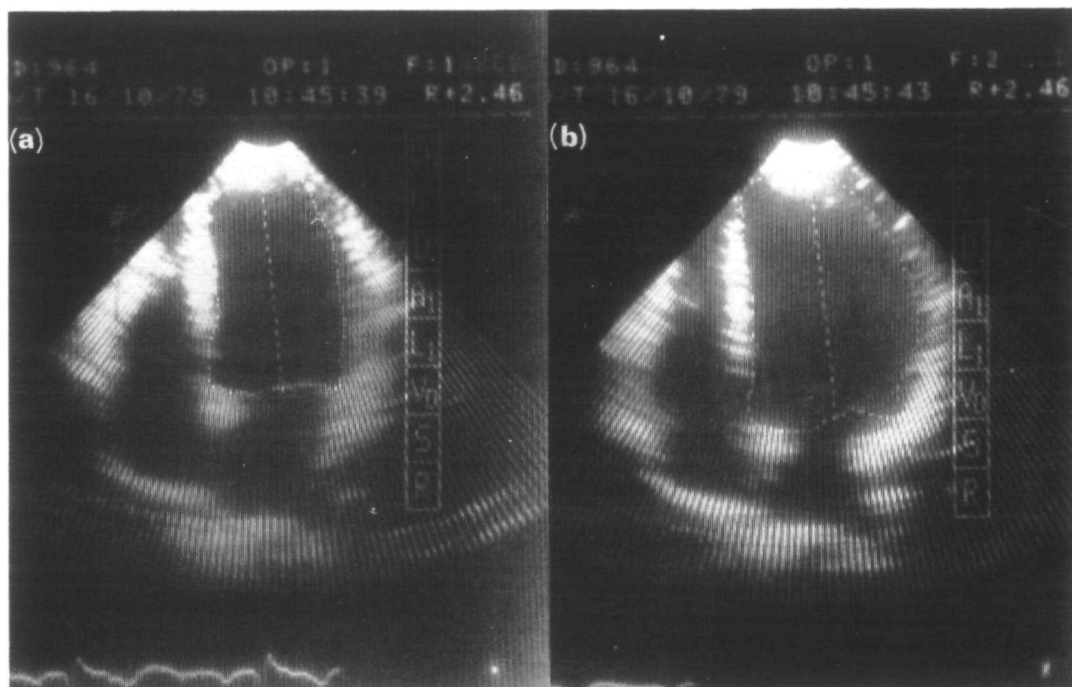

Figure 4 (a) End-systolic and (b) end-diastolic light-pen tracing of the ventricular silhouette in the four-chamber view. The long axis from the apex to the midpoint of the mitral valve is also shown (same patient as in Fig. 2).

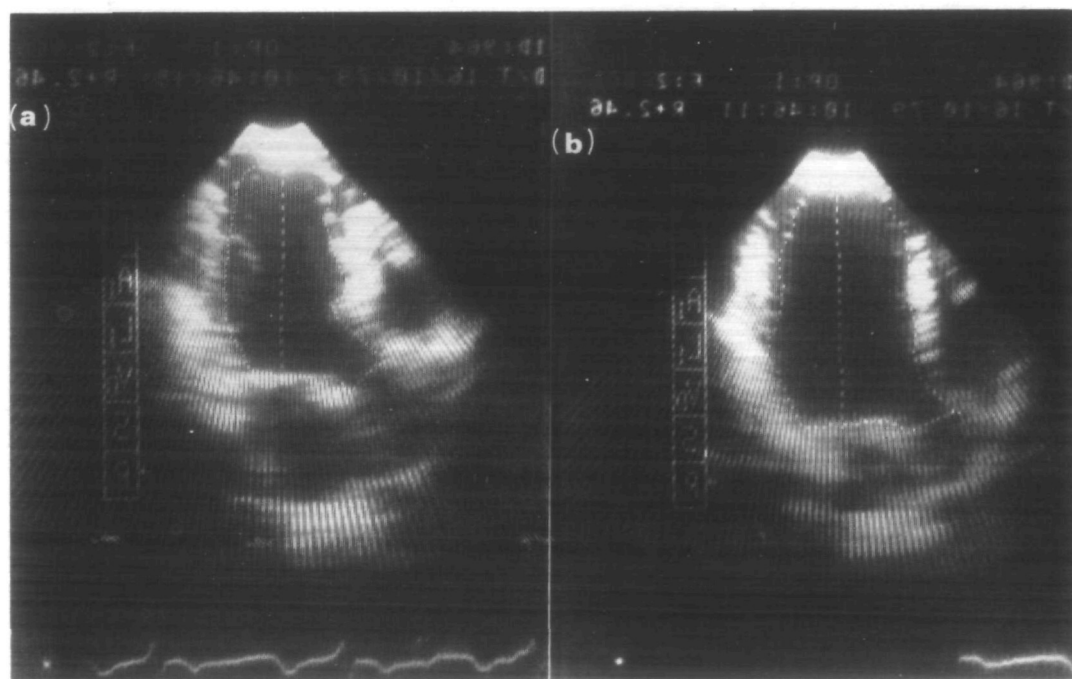

Figure 5 (a) End-systolic and (b) end-diastolic light-pen tracing of the ventricular silhouette in the 'RAO equivalent' view. The long axis from the apex to the midpoint of the mitral valve is also shown (same patient as in Fig. 3).

axis was inscribed at end-diastole and end-systole in both the apical four-chamber as well as in the orthogonal 'RAO equivalent' view from the apex to the midpoint of the mitral valve. The ventricular long axis is the same in the two planes and represents their line of intersection.

All echocardiograms were traced by one of us (R.J.) without knowing the results of angiographic volumetry. In the first 20 patients the 2-D tomographic images were traced in four consecutive cardiac cycles. The volumes calculated from these four individual cycles agreed within $\pm 4\%$. It was, therefore, decided subsequently to use only the first cycle for the presentation of the results of the entire group (42 patients).

VOLUMETRIC CALCULATIONS FROM 2-D ECHOS

For the calculation of volume the left ventricle was assumed to be an ellipsoid. It was defined by the two orthogonal ellipses whose long axis was the same and whose short axes were obtained by applying the area-length technique to the two orthogonal LV images. The LV outflow tract was always included in the LV silhouette of the 'RAO equivalent' view. All calculations were carried out by the microprocessor unit once the following raw data had been entered by the light pen tracing:

L_1 = LV long axis common to both apical orthogonal views,

A_1 = LV endocardial surface in the apical four-chamber view,

A_2 = LV endocardial surface in the 'RAO equivalent' view.

The LV volume (V) was obtained as:

$$V = \frac{8}{3\pi} \frac{A_1 A_2}{L_1}$$

MODEL EXPERIMENT TO TEST THE ACCURACY OF THE ECHO-LIGHT PEN-MICROPROCESSOR SYSTEM

Waterfilled plastic spheres with volumes of 54 and 160 ml respectively, were immersed in a waterbath and their 2-D echocardiographic images were recorded in various portions of the 84° echo fan. Two observers traced the contours of the two spheres 10 times with the light pen. For the small sphere the mean values of the two observers differed 1 ml (1.9%) and 0.1 ml (-0.2%) from the true volume, and for the large sphere the differences were 1.9 ml (-1.2%) and 4.4 ml (-2.7%), respectively. Intraobserver variability for individual determinations was -2.2 to +8% (small sphere) and -3.6 to +2.1% (large sphere) for observer 1 and -5 to +4.8% and -6.4 to +2.6%, respectively, for observer 2. Thus the echo-light pen-microprocessor system appeared to be acceptably accurate.

CINE-ANGIOGRAPHY

Quantitative analysis of the biplane RAO and LAO LV cine-angiograms was carried out according to the area-length technique⁽⁶⁾. In contrast to the evaluation of the 2-D echos the long ventricular axis was inscribed from the aorto-mitral junction to the apex of the left ventricle since, at least in a normally shaped ventricle, this line separates the LV silhouette better in two approximately equal parts than the more eccentrically located axis from the midpoint of the mitral valve to the apex. The extent of regional wall shortening of superior and inferior hemiaxes is greatly influenced by the position of the long ventricular axis. The angiographic volumetric measurements are, however, not invalidated because for any silhouette-area a somewhat shorter

Table 2 Comparison between echo (y) and angio (x) data

Parameter	Slope	Intercept	r	SEE	Mean _{echo}	Mean _{angio}	% Δ of means	SEE in % of mean _{angio}
(a) All Patients (n = 42)								
EDV (ml)	0.94	-3.7	0.98	21	200	217	-7.8	9.7
ESV (ml)	0.90	+7.2	0.97	17	92	94	-2.1	18.1
EF (%)	0.80	+9.4	0.87	5.4	57	59	-3.4	9.2
(b) Subgroup of 14 patients with regional wall motion disorders								
EDV (ml)	0.93	-8.0	0.98	22	220	246	-10.6	8.9
ESV (ml)	0.89	+2.8	0.98	18	116	128	-9.4	14.1
EF (%)	0.81	+8.3	0.89	6.4	51	53	-3.8	12.1

Abbreviations: EDV = biplane left ventricular end-diastolic volume; ESV = biplane left ventricular end-systolic volume; EF = biplane left ventricular ejection fraction; r = correlation coefficient; SEE = standard error of estimate.

Table 3 Comparison between echocardiographic and angiographic axes and areas (mean values \pm 1 s.d. of 42 patients)

Angiography								Echocardiography							
RAO				LAO				'RAO equivalent' view						Four-chamber view	
Long axis (cm)		Short axis (cm)		Area (cm ²)		Short axis (cm)		Long axis (cm)		Short axis (cm)		Area (cm ²)		Short axis (cm)	
ED	ES	ED	ES	ED	ES	ED	ES	ED	ES	ED	ES	ED	ES	ED	ES
10.8 \pm 1.3*	9.2 \pm 1.5*	6.2 \pm 1.2***	4.1 \pm 1.3**	54.9** \pm 16.4	31.4† \pm 16.9	6.1† \pm 1.2	4.4† \pm 1.1	10.0 \pm 1.7*	7.9 \pm 1.6*	6.0 \pm 1.3***	4.4 \pm 1.3**	51.2** \pm 18.6	30.4† \pm 13.3	5.9† \pm 1.1	4.4† \pm 1.2

Abbreviations: ED = end-diastolic axis; ES = end-systolic axis; RAO = right anterior oblique; LAO = left anterior oblique. * $P < 0.001$; ** $P < 0.005$; *** $P < 0.05$.
†NS = not significant.

Table 4 Comparison of the echo-angio correlations in the paediatric patients of Silverman et al.^[4] with those of the present study (area-length calculations)

	Slope	Intercept (ml)	r	SEE (ml)	Mean _{echo} (ml)	Mean _{angio} (ml)	% Δ of means	SEE in % mean _{angio}
EDV (Silverman)	0.95	+1.14	0.94	15	52	53	-1.9	28.3
EDV (Jenni)	0.94	-3.74	0.98	21	200	217	-7.8	9.7
ESV (Silverman)	1.15	+1.68	0.91	7	20	16	+25	43.7
ESV (Jenni)	0.90	+7.18	0.97	17	92	94	-2.1	18.1

Abbreviations: as in Table 2.

Note: The data of Silverman in this table were obtained by recalculation using their raw data.

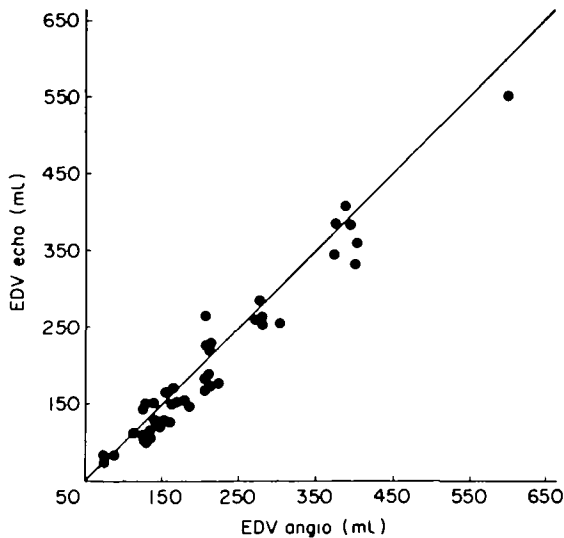

Figure 6 Biplane angiographic (angio) end-diastolic volumes (EDV) plotted against biplane echocardiographic (echo) end-diastolic volumes in 42 patients. The line of identity is shown. $y = 0.94x - 3.74$, $n = 42$, $r = 0.98$, $SEE = 21$.

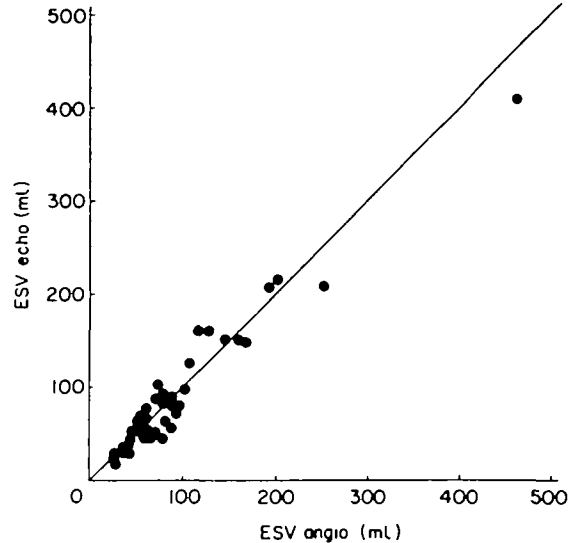

Figure 7 Biplane angiographic (angio) end-systolic volumes (ESV) plotted against biplane echocardiographic (echo) end-systolic volumes in 42 patients. The line of identity is shown. $y = 0.90x + 7.18$, $n = 42$, $r = 0.97$, $SEE = 17$.

length of the axis from the mitral midpoint to the apex is compensated by a correspondingly larger short ellipsoidal axis defined by the area-length concept. Thus the different definition of the long ventricular axis in the angio and echo calculations should not have invalidated the volumetric comparison.

End-diastolic and end-systolic angiographic silhouettes were traced at the peak of the R-wave of the ECG and at the end of the T-wave, respectively. Synchronization between the ECG and the angiographic frames was achieved by a numerical code with marker intervals of 0.01 s. Care was taken to ensure that the patients were rotated to exactly the same position during cine-angiography as they were during 2-D echocardiography the previous day.

Results

The results are summarized in Tables 2 and 3.

The comparison between the echocardiographic and angiographic volumetric measurements yielded excellent correlation coefficients which amounted to 0.98 for the end-diastolic (EDV) and 0.97 for the end-systolic (ESV) volumes. Both linear regressions are shown in Figs 6 and 7. The mean values showed a significant ($P < 0.001$) but small underestimation of EDV by echocardiography of 8%. The mean

values of ESV showed no significant difference. When the data of the subgroup of patients with wall motion disorders were compared separately, the correlation coefficients for EDV and ESV were

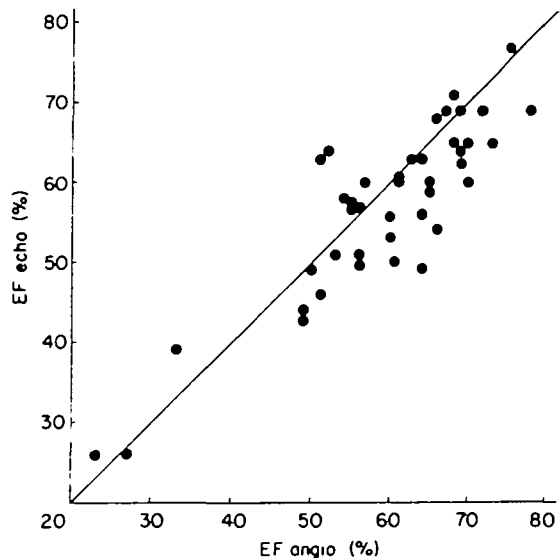

Figure 8 Biplane angiographic (angio) ejection fraction (EF) is plotted against the biplane echocardiographic (echo) ejection fraction in 42 patients. The line of identity is shown. $y = 0.80x + 9.40$, $n = 42$, $r = 0.87$, $SEE = 5.36$.

similar to those of the whole group of 42 patients.

The echocardiographic ejection fraction correlated with the angiographic ejection fraction giving a correlation coefficient of 0.87. A systematic deviation ($P < 0.01$) from the line of identity was observed (Fig. 8). In the patients with regional wall motion disorders a similar good correlation between the echo and angiographic ejection fraction was obtained ($r = 0.89$), without a systematic deviation from the line of identity.

The comparisons between the angiographic (RAO long- and short axis and LAO short axis) and the echocardiographic axes ('RAO equivalent' long- and short axis, four-chamber view short axis) are summarized in Table 3. In the 'RAO equivalent' view, the long axis is underestimated (7 resp. 14%, $P < 0.001$). The short axis in this view is also underestimated at end-diastole (3.0%, $P < 0.05$) but overestimated at end-systole (7%, $P < 0.005$). The comparison of the short axis in the four-chamber view with the short axis in the LAO-projection yielded no significant differences. The comparison of the area in the 'RAO equivalent' view with the area in the angio RAO-projection yielded a significant underestimation at end-diastole (7%, $P < 0.005$). At end-systole there was no significant difference between the two areas.

Discussion

The comparison of volumetric measurements from 2-D echo and cine-angiography is hampered by the fact that the raw data, namely the echocardiographic cross-sectional images and the angiographic silhouettes, generally do not provide the same information. In contrast to the echo images, which yield information from one given plane and not more, the angiographic silhouettes represent the maximal boundaries of the ventricle perpendicular to the X-ray beams. It is obvious that the areas of biplane echocardiographic ellipses tend to be smaller than the corresponding angiographic biplane silhouettes and hence lead to an underestimation of volumes. In the particular situation where the line of intersection of the two orthogonal views coincides with the true long axis of the LV ellipsoid the underestimation should however be minimized. The two orthogonal images we have chosen, i.e. the classical apical four-chamber view and the 'RAO equivalent' view, appear to fulfill this requirement because the lengths of the long ventricular axes in both echocardiographic views were practically identical and, most importantly,

these axes differed only by about 10% from the long axis obtained from the RAO angiographic silhouettes. Thus we feel that we have, by the choice of the two orthogonal apical views, eliminated the major cause responsible for the lack of agreement between 2-D echo and angio volumes in the past. The correlation coefficients we have obtained for the volumetric comparisons were indeed excellent (0.98 for EDV and 0.97 for ESV) and there was only a small deviation from the line of identity for EDV (Fig. 6). The scatter of the individual data that remained is most likely due to the non-simultaneous recording of the 2-D echos and cine-angiograms and the difference in individual heart rates (up to 15 b.p.m.), both of which may have led to true differences in left ventricular volume. Another factor which has to be considered is the interobserver variability in tracing echo- and angiographic contours and hence in estimating volumes. In the model experiment where contours of a defined geometrical shape (circles) were evaluated, the interobserver differences were small. The maximal individual difference of the two observers (intraobserver variability) amounted to 6 and 8%, respectively, of the true cross-sectional images. The interobserver variability is larger. In one study^[4] it was reported to be $\pm 10\%$. It is clear that the interobserver variability in evaluating angiographic silhouettes must also be taken into account. We have found^[7] that 88% of the dimensional measurements from angiographic silhouettes agree within the 10% limits. Larger differences were observed especially in the evaluation of end-systolic frames. Thus some of the scatter in the regression analyses in Figs 6 to 8 and Table 2 must certainly be attributed to angiographic interobserver variability.

The findings of the present study are difficult to compare with other echo-angio volumetric comparisons since in these investigations different tomographic images^[1-3] or monoplane cine-angiography^[3] were used. Of interest, however, is the study of Silverman *et al.*^[4] in paediatric patients which is based on similar two orthogonal apical echo views and in which biplane cine-angiograms in the RAO and LAO projection were also available. In Table 4 their data obtained by the area-length method are compared with those of the present study; the similarity of the correlation coefficients for EDV and ESV are noteworthy. On the other hand SEE as a percentage of the angiographic mean values was, however, sizably larger in the paediatric population than in our adult patients. Thus it appears that the reli-

ability of 2-D echocardiographic volumes was superior in our study.

In summary, it is concluded that 2-D apical orthogonal views provide suitable raw data for non-invasive left ventricular volumetry and that the application of an ellipsoidal model to these data in combination with area-length calculations yield volumes which are close to those obtained by biplane cine-angiography.

The authors wish to thank Miss M. T. Brunner and Mrs M. Brunner for technical assistance and secretarial work and Miss R. Messmer for preparing the figures.

References

- [1] Carr KW, Engler RL, Forsythe JR, Johnson AD, Gosink B. Measurement of left ventricular ejection fraction by mechanical cross-sectional echocardiography. *Circulation* 1979; 59: 1196-206.
- [2] Schiller NB, Acquatella H, Ports TA, *et al.* Left ventricular volume from paired biplane two-dimensional echocardiography. *Circulation* 1979; 60: 547-55.
- [3] Folland ED, Parisi AF, Moynihan PF, Jones DR, Feldman CL, Tow DE. Assessment of left ventricular ejection fraction and volumes by real-time, two-dimensional echocardiography. A comparison of cine-angiographic and radionuclide techniques. *Circulation* 1979; 60: 760-6.
- [4] Silverman NH, Ports TA, Snider AR, *et al.* Determination of left ventricular volume in children: echocardiographic and angiographic comparisons. *Circulation* 1980; 62: 548-57.
- [5] Tajik AJ, Seward JB, Hagler DJ, Mair DD, Lie JT. Two-dimensional real-time ultrasonic imaging of the heart and great vessels. *Mayo Clin Proc* 1978; 53: 271-303.
- [6] Dodge HT, Sandler H, Baxley WA, Hawley RR. Usefulness and limitations of radiographic methods for determining left ventricular volume. *Am. J. Cardiol* 1966; 18: 10-24.
- [7] Steiger U, Krayenbuehl HP, Brunner HH, Schönbeck M, Rutishauser W. Einfache quantitative Kineangiographie zur Bestimmung von Ventrikelfunktionsparametern. *Schweiz Med Wochenschr* 1973; 50: 1778-80.