



**University of
Zurich**^{UZH}

**Zurich Open Repository and
Archive**

University of Zurich
University Library
Strickhofstrasse 39
CH-8057 Zurich
www.zora.uzh.ch

Year: 2004

**Pseudoaneurysm of the left ventricle near the non-coronary sinus valsalvae
after aortic valve replacement**

Muller, J

DOI: <https://doi.org/10.1016/j.ejcts.2003.10.020>

Posted at the Zurich Open Repository and Archive, University of Zurich

ZORA URL: <https://doi.org/10.5167/uzh-154764>

Journal Article

Published Version

Originally published at:

Muller, J (2004). Pseudoaneurysm of the left ventricle near the non-coronary sinus valsalvae after aortic valve replacement. *European Journal of Cardio-Thoracic Surgery*, 25(2):283.

DOI: <https://doi.org/10.1016/j.ejcts.2003.10.020>



ELSEVIER

European Journal of Cardio-thoracic Surgery 25 (2004) 283

EUROPEAN JOURNAL OF
CARDIO-THORACIC
SURGERY

www.elsevier.com/locate/ejcts

Images in cardio-thoracic surgery

Pseudoaneurysm of the left ventricle near the non-coronary sinus valsalvae after aortic valve replacement

J.P. Muller^{a,*}, O. Reuthebuch^a, R. Jenni^b, M.I. Turina^a

^aDepartment of Cardio-Vascular Surgery, University Hospital Zurich, Raemistrasse 100, CH-8008 Zurich ZH, Switzerland

^bDepartment of Cardiology, University Hospital Zurich, Zurich ZH, Switzerland

Received 18 September 2003; accepted 20 October 2003

Keywords: Aortic valve replacement; Pseudoaneurysm; Transesophageal echocardiography

Fourteen days after aortic valve replacement a 60-year-old male patient presented with sternal infection. Subsequent transesophageal echocardiography revealed a huge and pulsatile pseudoaneurysm near the non-coronary sinus of

Valsalva. To prevent potential rupture pseudoaneurysm was resected and aortic root replaced with a homograft. Under antibiotic therapy postoperative course was uneventful (Figs. 1 and 2).

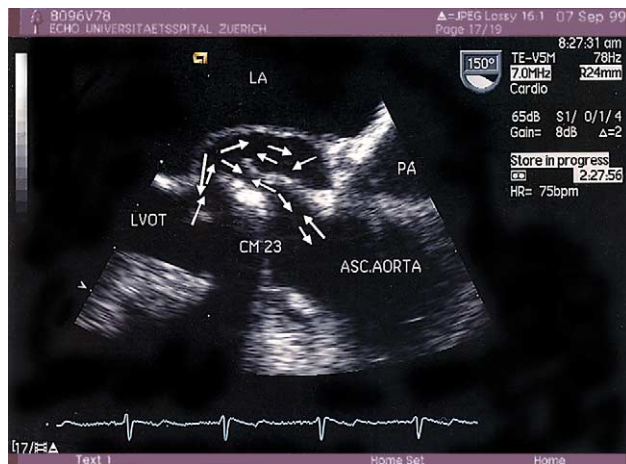

Fig. 1. TEE: CM 23, artificial aortic valve (Carbomedics®); L, left atrium; LVOT, left ventricular outlet tract; PA, pulmonary artery; →, in-flow from the LVOT to the pseudoaneurysm.

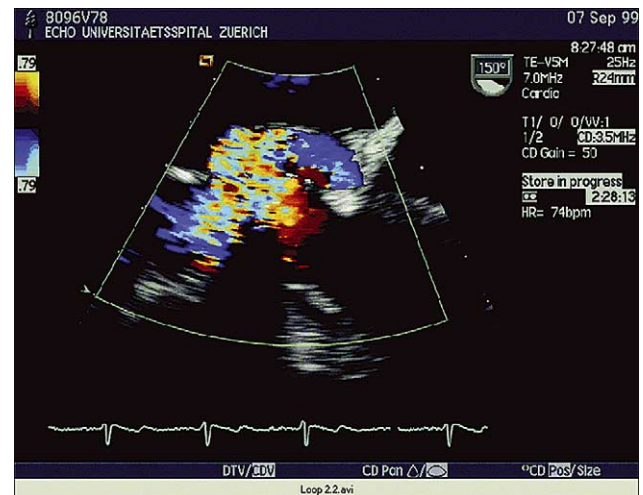

Fig. 2. Doppler-TEE of the pseudoaneurysm.

* Corresponding author. Tel.: +41-1-255-1111; fax: +41-1-255-8920.
E-mail address: juergp.mueller@usz.ch (J.P. Muller).