



**University of  
Zurich**<sup>UZH</sup>

**Zurich Open Repository and  
Archive**

University of Zurich  
University Library  
Strickhofstrasse 39  
CH-8057 Zurich  
[www.zora.uzh.ch](http://www.zora.uzh.ch)

---

Year: 2007

---

## **Mediastinal tumor? — Gibson-Mikulicz tampon**

Weber, Alberto ; Schnider, Annelies ; Odavic, Dragan ; Genoni, Michele

DOI: <https://doi.org/10.1016/j.ejcts.2006.11.028>

Posted at the Zurich Open Repository and Archive, University of Zurich

ZORA URL: <https://doi.org/10.5167/uzh-154994>

Journal Article

Published Version

Originally published at:

Weber, Alberto; Schnider, Annelies; Odavic, Dragan; Genoni, Michele (2007). Mediastinal tumor? — Gibson-Mikulicz tampon. *European Journal of Cardio-Thoracic Surgery*, 31(2):308.

DOI: <https://doi.org/10.1016/j.ejcts.2006.11.028>

## Images in cardio-thoracic surgery

### Mediastinal tumor? – Gibson-Mikulicz tampon

Alberto Weber<sup>a,\*</sup>, Annelies Schnider<sup>b</sup>, Dragan Odavic<sup>a</sup>, Michele Genoni<sup>a</sup>

<sup>a</sup> Department of General Surgery, Triemli City Hospital, Zurich, Switzerland

<sup>b</sup> Department of Cardiac Surgery, Triemli City Hospital, Zurich, Switzerland

Received 31 August 2006; received in revised form 31 October 2006; accepted 7 November 2006; Available online 18 December 2006

**Keywords:** Mediastinal tumor; Foreign body; Tuberculosis

An 83-year-old man with intermittent atrial fibrillation and atrio-ventricular blockade grade-III was evaluated for epicardial pacemaker implantation through left thoracotomy because of history of tricuspid valve replacement (Hancock

31 mm) and PFO occlusion in 1981. He also underwent a wedge resection of the upper left lobe in 1950 because of tuberculosis (Figs. 1–2).

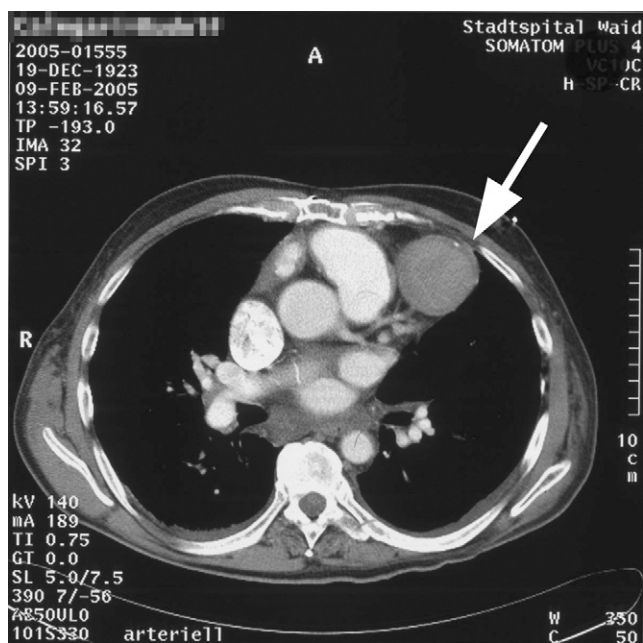

Fig. 1. Thoracic CT scan showing a para-median left 9 cm oval, encapsulated and slightly calcified formation, adjacent to the left ventricle and pulmonary trunk.



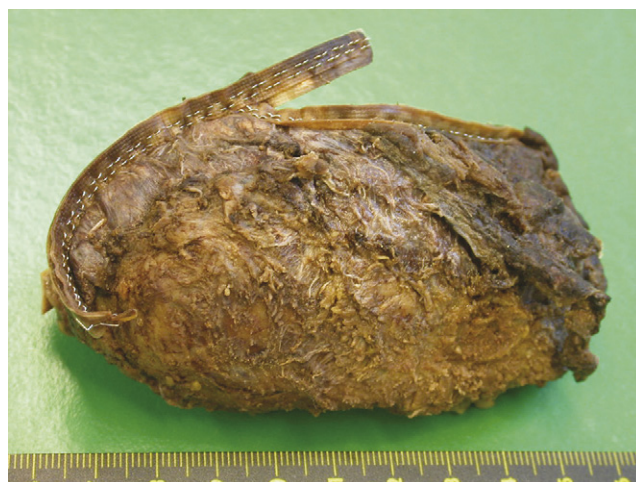

Fig. 2. This was stapler-dissected and removed via left thoracotomy before placing the epicardial electrodes and it turned out to be an old firm pack of plain gauze inside a rubber dam thought as a modified Gibson or Mikulicz hemostatic drainage after TBC-wedge resection! This was confirmed in the histology examination.

\* Corresponding author. Tel.: +41 44 2558861; fax: +41 79 5711902.  
E-mail address: alberto.weber@usz.ch (A. Weber).