



**University of
Zurich**^{UZH}

**Zurich Open Repository and
Archive**

University of Zurich
University Library
Strickhofstrasse 39
CH-8057 Zurich
www.zora.uzh.ch

Year: 2007

COX-2 mRNA expression is significantly increased in acid-exposed compared to nonexposed squamous epithelium in gastroesophageal reflux disease

Lurje, Georg ; Vallbohmer, Daniel ; Collet, Peter H ; Xi, Huan ; Baldus, Stephan E ; Brabender, Jan ; Metzger, Ralf ; Heitmann, Michaela ; Neiss, Susanne ; Drebber, Ute ; Holscher, Arnulf H ; Schneider, Paul M

Abstract: Background: Little is known about the role of cyclooxygenase (COX)-2 in gastroesophageal reflux disease (GERD) and the development of Barrett's metaplasia. The objectives of this study were to further analyze COX-2 mRNA expression in patients with GERD compared to Barrett's esophagus (BE) and Barrett's cancer (BC). Methods: Tissue samples from 110 patients with GERD (n = 43), BE (n = 20), and BC (n = 47) were obtained in routine upper GI endoscopy. Expression levels of COX-2 were measured by quantitative real-time reverse transcriptase polymerase chain reaction (RT-PCR). Also, 24-h pH monitoring was performed in all patients of the GERD study group and the DeMeester composite score was used to match COX-2 mRNA expression with the severity of acid exposure in the lower esophagus. Results: COX-2 mRNA is progressively upregulated within the metaplasia-dysplasia-adenocarcinoma (MDA) sequence (p = 0.001). COX-2 levels of the squamous epithelium in the distal esophagus from patients with GERD and a pathologic mean DeMeester score (>14.72) were significantly higher than in patients with normal DeMeester scores (p = 0.01). Conclusion: In summary our findings suggest that alterations in COX-2 mRNA expression occur independently of endoscopic or histologic signs of GERD in the acid-exposed squamous epithelium of the distal esophagus. However, this early COX-2 increase in GERD is further upregulated within the MDA sequence for yet unknown reasons

DOI: <https://doi.org/10.1007/s11605-007-0210-3>

Posted at the Zurich Open Repository and Archive, University of Zurich

ZORA URL: <https://doi.org/10.5167/uzh-155925>

Journal Article

Published Version

Originally published at:

Lurje, Georg; Vallbohmer, Daniel; Collet, Peter H; Xi, Huan; Baldus, Stephan E; Brabender, Jan; Metzger, Ralf; Heitmann, Michaela; Neiss, Susanne; Drebber, Ute; Holscher, Arnulf H; Schneider, Paul M (2007). COX-2 mRNA expression is significantly increased in acid-exposed compared to nonexposed squamous epithelium in gastroesophageal reflux disease. *Journal of Gastrointestinal Surgery*, 11(9):1105-1111.

DOI: <https://doi.org/10.1007/s11605-007-0210-3>

COX-2 mRNA Expression is Significantly Increased in Acid-exposed Compared to Nonexposed Squamous Epithelium in Gastroesophageal Reflux Disease

Georg Lurje · Daniel Vallbohmer · Peter H. Collet ·
Huan Xi · Stephan E. Baldus · Jan Brabender ·
Ralf Metzger · Michaela Heitmann · Susanne Neiss ·
Ute Drebber · Arnulf H. Holscher · Paul M. Schneider

Received: 1 June 2007 / Accepted: 1 June 2007 / Published online: 10 July 2007
© 2007 The Society for Surgery of the Alimentary Tract

Abstract

Background Little is known about the role of cyclooxygenase (COX)-2 in gastroesophageal reflux disease (GERD) and the development of Barrett's metaplasia. The objectives of this study were to further analyze COX-2 mRNA expression in patients with GERD compared to Barrett's esophagus (BE) and Barrett's cancer (BC).

Methods Tissue samples from 110 patients with GERD ($n=43$), BE ($n=20$), and BC ($n=47$) were obtained in routine upper GI endoscopy. Expression levels of COX-2 were measured by quantitative real-time reverse transcriptase polymerase chain reaction (RT-PCR). Also, 24-h pH monitoring was performed in all patients of the GERD study group and the DeMeester composite score was used to match COX-2 mRNA expression with the severity of acid exposure in the lower esophagus.

Results COX-2 mRNA is progressively upregulated within the metaplasia–dysplasia–adenocarcinoma (MDA) sequence ($p=0.001$). COX-2 levels of the squamous epithelium in the distal esophagus from patients with GERD and a pathologic mean DeMeester score (>14.72) were significantly higher than in patients with normal DeMeester scores ($p=0.01$).

Conclusion In summary our findings suggest that alterations in COX-2 mRNA expression occur independently of endoscopic or histologic signs of GERD in the acid-exposed squamous epithelium of the distal esophagus. However, this early COX-2 increase in GERD is further upregulated within the MDA sequence for yet unknown reasons.

Keywords GERD · COX-2 · Esophageal cancer ·
Chemoprevention

G. Lurje · D. Vallbohmer · P. H. Collet · H. Xi · J. Brabender ·
R. Metzger · M. Heitmann · S. Neiss · A. H. Holscher ·
P. M. Schneider
Department of Visceral and Vascular Surgery,
University of Cologne,
Cologne, Germany

S. E. Baldus · U. Drebber
Institute of Pathology, University of Cologne,
Cologne, Germany

S. E. Baldus
Institute of Pathology, Heinrich Heine University Duesseldorf,
Duesseldorf, Germany

P. M. Schneider (✉)
Department of Visceral and Transplantation Surgery,
University Hospital Zurich,
Raemistrasse 100,
8091 Zurich, Switzerland
e-mail: paul.schneider@usz.ch

Present address:
P. H. Collet
Section of Endoscopy and Sonography,
Department of Surgery,
University of Mannheim,
Mannheim, Germany

Present address:
H. Xi
Department of General Surgery,
Beijing Hospital,
Beijing, People's Republic of China

Introduction

Gastroesophageal reflux disease (GERD) is a common disease that affects up to 30% of the Western population.¹ It is associated with esophageal adenocarcinoma, a rapidly increasing cancer in the Western world.^{2–4} Cancer development is a multistep process that starts with the mucosal injury of the squamous epithelium of the distal esophagus by GERD and progresses through intestinal metaplasia and dysplasia to invasive adenocarcinoma.³ Molecular events associated with the pathogenesis of esophageal adenocarcinoma have recently been identified.⁵ Whereas most efforts have been directed at the metaplasia–dysplasia–adenocarcinoma (MDA) sequence, little is known about the molecular changes that occur in the early progression of disease, i.e., the transformation of squamous epithelium in the distal esophagus to metaplastic Barrett's epithelium.

Cyclooxygenase (COX) is the rate-limiting enzyme in the conversion of arachidonic acid to prostaglandins. The isoform COX-1 is thought to be constitutively expressed in a variety of tissues, whereas COX-2 is induced by cytokines, growth factors, mitogens, and oncoproteins. COX-2 is involved in the regulation of a broad range of cellular processes, including angiogenesis, apoptosis, and cell proliferation. Recently, overexpression of COX-2 has been reported in various types of tumors, including esophageal adenocarcinoma.^{6–8} Several studies revealed an increased COX-2 expression in the MDA sequence, suggesting COX-2 to be involved Barrett's cancer (BC) development.^{9–11}

Less is known about the role of COX-2 in the initial phase, the conversion of squamous epithelium to Barrett's metaplasia. Whereas studies dealing with severe reflux in rodents confirmed that inhibition of COX-2 with selective inhibitors resulted in a reduced incidence of intestinal metaplasia and cancer development, further insights in the process of COX-2 upregulation at the earliest stages of esophageal carcinogenesis might lead to new therapeutic strategies for patients with GERD.

To further elucidate the role of COX-2 in GERD and Barrett's development, we analyzed the mRNA expression in biopsy specimens of GERD patients with and without the presence of Barrett's metaplasia.

Material and Methods

Patients

Tissue samples of 110 consecutive patients with GERD, Barrett's esophagus (BE), and BC were obtained at upper GI endoscopy between June 1997 and November 2002. For normal tissue controls, for each study group paired biopsies

from the proximal esophagus were obtained. Biopsy specimens were immediately bisected and snap-frozen in liquid nitrogen and stored at -70°C until further processing. One biopsy half was routinely fixed in 4% buffered formalin and paraffin-embedded overnight. Representative sections (beginning, middle, and end of sectioning) were stained with hematoxylin and eosin by a standard method and were examined by two experienced staff pathologists. For total RNA extraction and reverse transcriptase polymerase chain reaction (RT-PCR), fresh frozen biopsy halves were used without performing laser-captured microdissection.

Detailed clinicopathologic data of the GERD, BE, and BC group are shown in Tables 1, 3, and 4.

- (1) *GERD group*: Patients were considered to have gastroesophageal reflux based on the presence of typical reflux symptoms, which included heartburn, regurgitation, and epigastric pain. None of the GERD study patients showed atypical symptoms of GERD, such as new-onset bronchial asthma, chronic cough, and symptomatology from ear, nose, and throat regions. Tissue samples from 43 patients of squamous epithelium from the distal and proximal esophagus were taken. Twenty (47.5%) patients had positive 24-h pH studies, 35 (81.4%) had evidence of histologic esophagitis, and 33 (76.8%) had endoscopic signs of esophagitis (Tables 1 and 2).
- (2) *Barrett's esophagus group*: Samples were from 20 patients with histologically confirmed BE. Squamous epithelium from the proximal esophagus was collected as paired control tissue. Fifteen (75%) patients had no dysplasia, 4 (20%) had low grade dysplasia, and 1

Table 1 Clinicopathologic Parameters of GERD Patients

Parameters	
Patients (<i>n</i>)	
Total	43
Male	15 (34.9%)
Female	28 (65.1%)
Median age in years (min–max)	52.9 (17.7–82.5)
DeMeester Score (pH) ¹⁴	
<14.72	23 (52.5%)
>14.72	20 (47.5%)
Histology ¹³	
Grade 0	8 (18.6%)
Grade 1	26 (60.5%)
Grade 2	6 (13.9%)
Grade 3	3 (7.0%)
Endoscopy ²⁴	
Grade 0	10 (23.2%)
Grade 1	23 (53.5%)
Grade 2	6 (14.0%)
Grade 3	4 (9.3%)

Table 2 Distribution of the DeMeester Score with Histologic and Endoscopic Signs of Reflux

DeMeester score	Histology (n) ¹³				Endoscopy (n) ²⁴			
	Grade 0	Grade 1	Grade 2	Grade 3	Grade 0	Grade 1	Grade 2	Grade 3
<14.72 (n=23)	6 ^a	14	2	1	8 ^a	12	3	0
>14.72 (n=20)	2	12	4	2	2	11	3	4

^a No patient was negative for histology and endoscopy at the same time.

(5%) patient had high-grade dysplasia. Patients with evidence of dysplasia were not included in the statistical analysis because of low patient numbers (Table 3).

- (3) *Barrett's cancer group*: Samples were from 47 patients showing esophageal adenocarcinoma in BE. Normal squamous epithelium was taken from the proximal esophagus as paired control tissue (Table 4).

Informed consent was obtained from each patient in accordance to the requirements of our institution's board of ethics.

Definition of Reflux Esophagitis by Endoscopy and Histopathology

The criteria by Savary and Miller¹² were used to define endoscopic GERD into grades I–IV. Morphologic criteria reported by Elster¹³ were applied for histopathologic classification of reflux esophagitis into grades 0–3 (Tables 1 and 2).

All tissue specimens were evaluated by two experienced staff pathologists (S.E.B. and U.D.).

PH Monitoring

Twenty-four-hour pH monitoring was performed by positioning a glass pH electrode (Medtronic Inc., Minneapolis,

MN, USA) 5 cm above the manometrically measured upper border of the lower esophageal sphincter. The electrode was connected to a digital recording device (Medtronic Inc./Synectics Medical, Esophogram Reflux Analysis, version 2.01, Minneapolis, MN, USA) and the pH was continuously monitored for 24 h. The following parameters were measured: total percentage of time with pH less than 4, percentage of time the pH was less than 4 when subject was upright, percentage of time the pH was less than 4 when subject was supine, total number of GERD episodes longer than 5 min, time of the longest GERD episode, and composite score based on these parameters.¹⁴

Table 3 Clinicopathologic Parameters of Barrett's Patients

Parameters	
Patients (n)	
Total	20
Male	17 (85%)
Female	3 (15%)
Median Age (min–max)	58.9 (20.6–81.3)
Barrett's length (n)	
<1 cm (ultrashort)	5 (25%)
1–3 cm (short)	7 (35%)
>3 cm (long)	8 (40%)
Dysplasia (n)	
No dysplasia	15 (75%)
Low-grade dysplasia	4 (20%)
High grade dysplasia	1 (5%)

Table 4 Clinicopathologic Parameters of BC Patients

Parameters	
Patients (n)	
Total	47 (85.1%)
Male	45 (95.7%)
Female	2 (4.3%)
Median Age (min./max.)	60.9 (41.4–81.2)
Residual tumor category	
R0	40 (85.1%)
R1	0 (0%)
R2	1 (2.1%)
not resected	6 (12.8%)
c/pT category	
T1	20 (42.6%)
T2	12 (25.5%)
T3	14 (29.8%)
T4	1 (2.1%)
c/pN category	
N0	29 (61.7%)
N1	18 (38.3%)
c/pM category	
M0	38 (80.9%)
M1a	5 (10.6%)
M1b	4 (8.5%)
Grading	
G1	3 (6.4%)
G2	33 (70.2%)
G3	11 (23.4%)

Tumor–Node–Metastasis (pTNM) Pathological Classification: c/pT = primary tumor, c/pN = regional lymph node metastasis, c/pM = distant metastasis, G = grade of differentiation, R = residual tumor category

RNA Isolation and cDNA Synthesis

Biopsy specimens were bisected and snap-frozen in liquid nitrogen. Representative sections (beginning, middle, and end of sectioning) were stained with hematoxylin and eosin by a standard method and examined by two experienced staff pathologists.

Total RNA was isolated from fresh frozen biopsy halves using the Trizol-Kit (Life Technologies/GIBCO, Grand Island, NY, USA) according to the manufacturer's instructions. After the generation of cDNA using oligo (dT)18 primers and Moloney murine leukemia virus reverse transcriptase (Clontech Advantage™ Kit, Clontech Lab. Inc., Palo Alto, CA, USA), direct quantitative real-time RT-PCR (*TaqMan*™, ABI PRISM 7900HT Sequence Detection System Applied Biosystems, Darmstadt, Germany) assays were performed in triplicates to determine COX-2 mRNA expression levels.

Quantitative Real-time RT-PCR

The primers and probes for COX-2 used in the study were previously reported.¹⁵ Thermal cycling conditions for COX-2 were 120 s at 50°C and 10 min at 95°C for initial denaturation followed by 40 cycles at 95°C for 15 s and 60°C for 60 s. We used serial dilutions of standard cDNA synthesized from human placenta total cellular RNA (Clontech Lab. Inc.). Triplicates of the tissue samples were assayed in each run. COX-2 levels were standardized with β -actin (ratio COX-2/ β -actin) to account for loading differences. Gene expression levels (mRNA) were reported using the median as point estimator and the range of values.

Statistical Analysis

COX-2 mRNA levels and endoscopic and histopathological data were analyzed by nonparametric testing (Wilcoxon rank test, Mann–Whitney test, Kruskal–Wallis test, and Friedmann test). The level of significance was set to $p < 0.05$ and p values are given for two-sided testing. All

statistical tests were performed using the software package SPSS for Windows, version 11.0, Chicago, IL, USA.

Results

COX-2 Expression in Different Study Groups

COX-2 mRNA expression was detectable by quantitative real-time RT-PCR in all 110 tissue samples. According to the histopathologic group, median COX-2 mRNA expression was lowest in normal squamous epithelium of the distal esophagus (median 0.35, range 0.08–7.8), intermediate in BE (median 0.86, range 0.08–9.61), and highest in esophageal adenocarcinoma (median 1.62, range 0.001–99.21) ($p=0.001$). The median value and range of expression levels of COX-2 mRNA in the three study groups are listed in Table 5.

In patients with BE without dysplasia, COX-2 expression was significantly higher in metaplastic tissue compared to paired normal squamous epithelium ($p=0.03$).

Esophageal cancer patients had higher COX-2 mRNA expression levels in cancer tissues compared to paired normal squamous epithelium and BE ($p=0.001$).

The mean COX-2 mRNA expression of squamous epithelium in all three study groups did not show any significant difference ($p=0.10$). Furthermore, COX-2 mRNA expression in biopsy specimens obtained from histologically and endoscopically classified GERD did not show a significant difference in distal acid-exposed tissues and paired squamous epithelium control tissues ($p=0.63$). No significant difference in COX-2 mRNA expression of metaplastic Barrett's epithelium in patients with BE and patients with BC was detected ($p=0.29$).

COX-2 Expression and Clinicopathological Factors of Patients with GERD

Biopsy specimens obtained from patients with a mean DeMeester score >14.72 showed significantly upregulated median COX-2 mRNA levels in the distal acid-exposed ($p=0.01$) esophagus compared with patients having a

Table 5 COX-2 mRNA Expression in Study Groups

		Median	Min	Max	p value
GERD ^a ($n=43$)	Proximal ($n=39$)	0.3835	0.1058	5.9145	0.63
	Distal ($n=43$)	0.3562	0.0853	7.8081	
BE ($n=15$)	Squamous epithelium ($n=10$)	0.4412	0.0754	2.0350	0.03
	Intestinal metaplasia ($n=15$)	0.8600	0.0838	9.6151	
Barrett's adenocarcinoma ($n=47$)	Squamous epithelium ($n=38$)	0.2824	0.0001	3.0755	0.001
	Intestinal metaplasia ($n=15$)	1.2295	0.2689	8.8384	
	Barrett's carcinoma ($n=45$)	1.6210	0.0001	99.218	

^a Defined by clinical reflux symptoms and positive histology and/or endoscopy

Figure 1 COX-2 mRNA in GERD associated to DeMeester score.



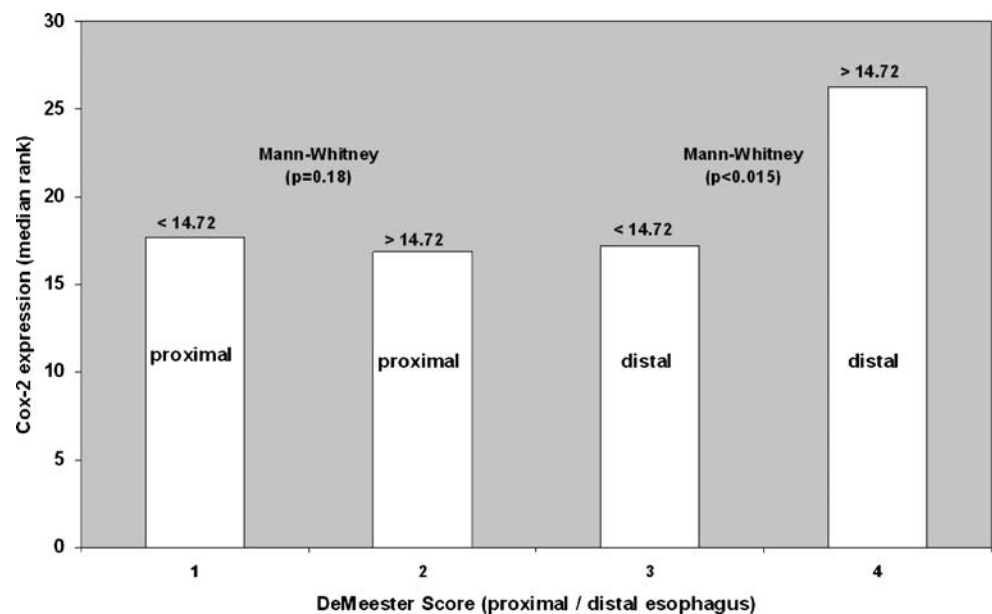

negative DeMeester score (Fig. 1). No significant correlation was detected between COX-2 expression and endoscopic or histologic findings ($p=0.63$) (Table 5).

COX-2 Expression and Clinicopathological Factors of Patients with Barrett's Adenocarcinoma

Overexpression of COX-2 mRNA in patients with Barrett's adenocarcinoma was not associated with grading ($p=0.58$), T category ($p=0.95$), N category ($p=1.0$), or patients' survival (log-rank test, $p=0.70$).

Discussion

We present a study on mRNA expression of COX-2 in the reflux MDA sequence. We could reconfirm that progression of BE to esophageal adenocarcinoma is accompanied by an increase in COX-2 expression as reported by other groups.^{10,11} As previously described by Hamoui et al., we could demonstrate that COX-2 expression was significantly correlated with exposure of the distal esophagus to acid reflux, suggesting alteration of COX-2 expression to be one of the earliest specific changes in the reflux MDA sequence.

Epidemiologic studies revealed that the use of COX-2 inhibitors was associated with a decreased risk for esophageal cancer. Much interest was focused on the potential role of COX-2 in esophageal carcinogenesis.^{7,8} Previous studies analyzed the expression pattern of COX-2 in the MDA sequence. Our group recently demonstrated that COX-2 protein expression by immunohistochemistry was progressively increased in metaplastic, dysplastic, and cancer tissue with the most significant differences between

squamous epithelium and metaplasia and from low-grade to high-grade dysplasia.¹⁶ Kuramochi et al.⁹ measured the gene expression of COX-2 by real-time quantitative polymerase chain reaction in the pathogenesis of Barrett's adenocarcinoma and also showed a stepwise increase of COX-2 mRNA expression at the different stages. Our results are in agreement with these findings, showing that median COX-2 mRNA expression is stepwise upregulated in Barrett's metaplasia and adenocarcinoma.

The development of esophageal adenocarcinoma is a multistep process that starts with the mucosal injury of the squamous epithelium of the distal esophagus by GERD and progresses through intestinal metaplasia, dysplasia, to cancer.^{2,3} Whereas several molecular events associated with the progression from metaplastic to cancer tissue have been identified in recent years, little is known about the molecular changes that occur in the beginning of disease.⁵ This first step, conversion of squamous mucosa to columnar mucosa, is perhaps the most critical because adenocarcinoma cannot develop within squamous mucosa.³ Therefore, we additionally examined COX-2 mRNA expression in esophageal biopsies from patients with GERD. We were able to show that COX-2 expression in biopsies obtained from patients with a positive DeMeester score >14.72 was significantly upregulated compared to patients with a negative DeMeester score. These findings are in agreement with a recent study by Hamoui et al.¹⁷ In their study, expression levels of several known genes were compared with the degree of acid exposure in the lower esophagus found on 24-h esophageal pH monitoring of 61 patients with GERD. They demonstrated that the expression levels of COX-2 correlated positively with the 24-h pH score, whereas there was no correlation between the expression of other tested genes and esophageal acid

exposure. Therefore, acid reflux disease alters gene expression in esophageal mucosa, and leads to overexpression of COX-2, representing one of the earliest changes associated with gastroesophageal reflux, because in our study the increase in COX-2 expression was independent of the endoscopic or histologic findings in the squamous mucosa. To examine the specificity of this observation, we additionally examined COX-2 mRNA expression in paired specimens derived from proximal esophageal tissue samples, which appeared “normal” on endoscopy and histopathology, although cervical 24-h pH monitoring was not performed. Our GERD study patients showed no clinical symptoms of cervical or extra esophageal reflux disease, suggesting that the proximal esophageal epithelium was not exposed to acid reflux. Although dual channel 24-h pH monitoring was not performed, our data suggest that COX-2 mRNA expression was significantly upregulated only in the acid-exposed squamous epithelium of the distal esophagus. A field effect as shown for other genes¹⁸ could not be detected in our study, thus indicating that COX-2 upregulation is probably an immediate response to acid exposure in the distal esophagus rather than a genetic variation of the entire esophagus.

Chemoprevention strategies might therefore be applied earlier in the neoplastic process because the use of selective COX-2 inhibitors might prevent progression of disease at an early stage.^{19–21} In fact, studies about severe reflux in rodents confirmed that inhibition of COX-2 with selective inhibitors resulted in a reduced rate of intestinal metaplasia and cancer development.^{22,23}

Large prospective trials with the inclusion of cervical 24-h pH monitoring are needed to validate these preliminary findings.

Conclusion

In summary our findings suggest that alterations in COX-2 mRNA expression occur independently of endoscopic or histologic signs of GERD in the acid-exposed squamous epithelium of the distal esophagus. However, this early COX-2 increase in GERD is further upregulated in Barrett's metaplasia and BC development for yet unknown reasons.

Acknowledgement This study was supported by the Deutsche Krebshilfe/Dr. Mildred Scheel Stiftung (German Barrett Cancer Project: 70-2789-Si3, Teilprojekt G1b).

References

1. Sandler RS, Everhart JE, Donowitz M, Adams E, Cronin K, Goodman C, Gemmen E, Shah S, Avdic A, Rubin R. The burden of selected digestive diseases in the United States. *Gastroenterology* 2002;122:1500–1511.
2. Lagergren J, Bergstrom R, Lindgren A, Nyren O. Symptomatic gastroesophageal reflux as a risk factor for esophageal adenocarcinoma. *N Engl J Med* 1999;340:825–831.
3. Peters JH, Hagen JA, DeMeester SR. Barrett's esophagus. *J Gastrointest Surg* 2004;8:1–17.
4. Pohl H, Welch HG. The role of overdiagnosis and reclassification in the marked increase of esophageal adenocarcinoma incidence. *J Natl Cancer Inst* 2005;97:142–146.
5. Wijnhoven BP, Tilanus HW, Dinjens WN. Molecular biology of Barrett's adenocarcinoma. *Ann Surg* 2001;233:322–337.
6. Buskens CJ, Ristimaki A, Offerhaus GJ, Richel DJ, van Lanschot JJ. Role of cyclooxygenase-2 in the development and treatment of oesophageal adenocarcinoma. *Scand J Gastroenterol Suppl* 2003;87–93.
7. Funkhouser EM, Sharp GB. Aspirin and reduced risk of esophageal carcinoma. *Cancer* 1995;76:1116–1119.
8. van Rees BP, Ristimaki A. Cyclooxygenase-2 in carcinogenesis of the gastrointestinal tract. *Scand J Gastroenterol* 2001;36:897–903.
9. Kuramochi H, Vallbohmer D, Uchida K, Schneider S, Hamoui N, Shimizu D, Chandrasoma PT, DeMeester TR, Danenberg KD, Danenberg PV, Peters JH. Quantitative, tissue-specific analysis of cyclooxygenase gene expression in the pathogenesis of Barrett's adenocarcinoma. *J Gastrointest Surg* 2004;8:1007–1016.
10. Shirvani VN, Ouatu-Lascar R, Kaur BS, Omary MB, Triadafilopoulos G. Cyclooxygenase 2 expression in Barrett's esophagus and adenocarcinoma: Ex vivo induction by bile salts and acid exposure. *Gastroenterology* 2000;118:487–496.
11. Wilson KT, Fu S, Ramanujam KS, Meltzer SJ. Increased expression of inducible nitric oxide synthase and cyclooxygenase-2 in Barrett's esophagus and associated adenocarcinomas. *Cancer Res* 1998;58:2929–2934.
12. Savary M, Miller G. L'oesophage. Manuel et atlas d'endoscopie. 1977.
13. Elster K. [Reflux esophagitis-morphology (author's transl)]. *Langenbecks Arch Chir* 1978;347:267–270.
14. Johnson LF, DeMeester TR. Twenty-four-hour pH monitoring of the distal esophagus. A quantitative measure of gastroesophageal reflux. *Am J Gastroenterol* 1974;62:325–332.
15. Xi H, Baldus SE, Wamecke-Eberz U, Brabender J, Neiss S, Metzger R, Ling FC, Dienes HP, Bollschweiler E, Moenig S, Mueller RP, Hoelscher AH, Schneider PM. High cyclooxygenase-2 expression following neoadjuvant radiochemotherapy is associated with minor histopathologic response and poor prognosis in esophageal cancer. *Clin Cancer Res* 2005;11:8341–8347.
16. Ling FC, Baldus SE, Khochfar J, Xi H, Neiss S, Brabender J, Metzger R, Drebber U, Dienes HP, Bollschweiler E, Hoelscher AH, Schneider PM. Association of COX-2 expression with corresponding active and chronic inflammatory reactions in Barrett's metaplasia and progression to cancer. *Histopathology* 2007;50:203–209.
17. Hamoui N, Peters JH, Schneider S, Uchida K, Yang D, Vallbohmer D, Hagen JA, DeMeester SR, DeMeester TR, Danenberg K, Danenberg P. Increased acid exposure in patients with gastroesophageal reflux disease influences cyclooxygenase-2 gene expression in the squamous epithelium of the lower esophagus. *Arch Surg* 2004;139:712–716.
18. Brabender J, Lord RV, Metzger R, Park J, Salonga D, Danenberg KD, Danenberg PV, Holscher AH, Schneider PM. Differential SPARC mRNA expression in Barrett's oesophagus. *Br J Cancer* 2003;89:1508–1512.
19. Altorki N. COX-2: A target for prevention and treatment of esophageal cancer. *J Surg Res* 2004;117:114–120.
20. Dannenberg AJ, Altorki NK, Boyle JO, Dang C, Howe LR, Weksler BB, Subbaramaiah K. Cyclo-oxygenase 2: a pharmacologic

- logical target for the prevention of cancer. *Lancet Oncol* 2001;2:544–551.
21. Taketo MM. Cyclooxygenase-2 inhibitors in tumorigenesis (part I). *J Natl Cancer Inst* 1998;90:1529–1536.
22. Buttar NS, Wang KK, Leontovich O, Westcott JY, Pacifico RJ, Anderson MA, Krishnadath KK, Lutzke LS, Burgart LJ. Chemo-prevention of esophageal adenocarcinoma by COX-2 inhibitors in an animal model of Barrett's esophagus. *Gastroenterology* 2002;122:1101–1112.
23. Oyama K, Fujimura T, Ninomiya I, Miyashita T, Kinami S, Fushida S, Ohta T, Koichi M. A COX-2 inhibitor prevents the esophageal inflammation–metaplasia–adenocarcinoma sequence in rats. *Carcinogenesis* 2005;26:565–570.
24. Savary M. L'oesophage. Manuel et atlas d'endoscopie. 1977.