



**University of  
Zurich<sup>UZH</sup>**

**Zurich Open Repository and  
Archive**

University of Zurich  
University Library  
Strickhofstrasse 39  
CH-8057 Zurich  
[www.zora.uzh.ch](http://www.zora.uzh.ch)

---

Year: 2007

---

## **MR arthrography in calcific tendinitis of the shoulder: diagnostic performance and pitfalls**

Zubler, Christoph ; Mengiardi, Bernard ; Schmid, Marius R ; Hodler, Juerg ; Jost, Bernhard ; Pfirrmann, Christian W A

**Abstract:** The purpose was to assess the diagnostic performance of MR arthrography to diagnose calcific tendinitis of the shoulder and to assess the reasons for diagnostic errors. Standard MR arthrograms of 22 patients with calcific tendinitis and 61 controls were retrospectively analyzed by two independent and blinded radiologists. All cases were consecutively collected from a database. Conventional radiographs were available in all cases serving as gold standard. The supraspinatus was involved in 16, the infraspinatus in four and the subscapularis in two patients. All diagnostic errors were analyzed by two additional readers. Reader 1 correctly detected 12 of the 22 shoulders with and 42 of the 61 shoulders without calcific tendinitis (sensitivity 0.55, specificity 0.66). The corresponding values for reader 2 were 13 of 22 and 40 of 61 cases (sensitivity 0.59, specificity 0.69). Inter-rater agreement (kappa-value) was 0.42. Small size of the calcific deposits and isointensity compared to the surrounding tissue were the most important reasons for false negative results. Normal hypointense areas within the supraspinatus tendon substance and attachment were the main reason for false positive results. In conclusion, MR arthrography is insufficient in the diagnosis of calcific tendinitis. Normal hypointense parts of the rotator cuff may mimic calcific deposits and calcifications may not be detected when they are isointense compared to the rotator cuff. Therefore, MR imaging should not be interpreted without corresponding radiographs

DOI: <https://doi.org/10.1007/s00330-006-0428-6>

Posted at the Zurich Open Repository and Archive, University of Zurich

ZORA URL: <https://doi.org/10.5167/uzh-155931>

Journal Article

Published Version

Originally published at:

Zubler, Christoph; Mengiardi, Bernard; Schmid, Marius R; Hodler, Juerg; Jost, Bernhard; Pfirrmann, Christian W A (2007). MR arthrography in calcific tendinitis of the shoulder: diagnostic performance and pitfalls. *European Radiology*, 17(6):1603-1610.

DOI: <https://doi.org/10.1007/s00330-006-0428-6>

Christoph Zubler  
Bernard Mengiardi  
Marius R. Schmid  
Juerg Hodler  
Bernhard Jost  
Christian W. A. Pfirrmann

## MR arthrography in calcific tendinitis of the shoulder: diagnostic performance and pitfalls

Received: 12 February 2006  
Revised: 27 May 2006  
Accepted: 1 August 2006  
Published online: 12 October 2006  
© Springer-Verlag 2006

C. Zubler · B. Mengiardi ·  
M. R. Schmid · J. Hodler ·  
C. W. A. Pfirrmann (✉)  
Radiology,  
University Hospital Balgrist,  
Balgrist, Forchstrasse 340,  
CH-8008 Zurich, Switzerland  
e-mail: christian@pfirrmann.ch  
Tel.: +41-1-3863305  
Fax: +41-1-3863319

B. Jost  
Orthopedic Surgery,  
University Hospital Balgrist,  
Balgrist, Forchstrasse 340,  
CH-8008 Zurich, Switzerland

**Abstract** The purpose was to assess the diagnostic performance of MR arthrography to diagnose calcific tendinitis of the shoulder and to assess the reasons for diagnostic errors. Standard MR arthrograms of 22 patients with calcific tendinitis and 61 controls were retrospectively analyzed by two independent and blinded radiologists. All cases were consecutively collected from a database. Conventional radiographs were available in all cases serving as gold standard. The supraspinatus was involved in 16, the infraspinatus in four and the subscapularis in two patients. All diagnostic errors were analyzed by two additional readers. Reader 1 correctly detected 12 of the 22 shoulders with and 42 of the 61 shoulders without calcific tendinitis (sensitivity 0.55, specificity 0.66). The corresponding values for reader 2 were 13 of 22 and 40 of 61 cases (sensitivity 0.59, spec-

ificity 0.69). Inter-rater agreement (kappa-value) was 0.42. Small size of the calcific deposits and isointensity compared to the surrounding tissue were the most important reasons for false negative results. Normal hypointense areas within the supraspinatus tendon substance and attachment were the main reason for false positive results. In conclusion, MR arthrography is insufficient in the diagnosis of calcific tendinitis. Normal hypointense parts of the rotator cuff may mimic calcific deposits and calcifications may not be detected when they are isointense compared to the rotator cuff. Therefore, MR imaging should not be interpreted without corresponding radiographs.

**Keywords** Calcification · Joint · Magnetic resonance imaging · Shoulder · Tendons

### Introduction

Approximately 50% of patients with calcific tendinitis have shoulder pain [1, 2]. Acute calcific tendinitis of the rotator cuff clinically is characterized by acute onset of severe shoulder pain, local tenderness and limited range of motion. The diagnosis is typically made based on standard radiographs of the shoulder. In the acute phase calcifications tend to be cloudy and may even become apparent in the subacromial/subdeltoid bursa. In most cases, clinical symptoms resolve spontaneously within 7–10 days. However, the disease may become chronic [3]. In patients with chronic calcific tendinitis symptoms are often uncharacter-

istic with painful restriction of range of motion and limitation of activities of daily living. These patients will eventually be referred to an imaging center for further evaluation. Since symptoms are uncharacteristic and differ from the classic symptoms of rotator cuff lesions and instability, MR imaging of the shoulder is often requested. MR imaging answers many of the typical questions such as rotator cuff tears. MR arthrography may diagnose additional, often subtle abnormalities which may be associated with uncharacteristic clinical symptoms including biceps tendinopathy [4], pulley lesions [5], lesions of the biceps anchor [6], abnormalities of the rotator cuff interval [7] and cartilage abnormalities [8]. In our

institution MR arthrography is the standard examination to address these questions. Standard radiographs are sometimes not available to the radiologists at the time of reporting or calcifications are not visible on the radiographs because of their localization or due to insufficient quality of the radiographs. In such situations it would be desirable to be able to suggest a calcific tendinitis on standard MR images or a MR arthrogram.

To our knowledge, no reports about the diagnostic performance and the diagnostic pitfalls of MR imaging in the detection of calcific tendinitis of the rotator cuff have been published in the radiology literature.

The purpose of our study was to assess the sensitivity and specificity of MR arthrography for the detection of calcific tendinitis in the rotator cuff tendons and to assess the reasons for diagnostic errors.

## Materials and methods

### Patients and control subjects

Twenty-two patients with a final clinical diagnosis of calcific tendinitis were included in a consecutive fashion using a database. Following inclusion criteria used: (a) availability of a standardized set of radiographs of the shoulder performed at our institution (anteroposterior radiograph with the humerus in neutral and position and in internal rotation, a supraspinatus outlet view and an axillary view) demonstrating unequivocally a calcific deposit, (b) availability of MR arthrography of the shoulder performed at our institution, (c) no prior shoulder surgery, (d) no full thickness rotator cuff tear. There were 8 men and 14 women. The patients' age was between 36 to 85 years (mean, 52.1 years). The age range of the women was 36 to 59 years (mean, 47.6 years) and for the men 44 to 85 years (mean, 59.0 years). There were 15 right and seven left shoulders.

The control group was chosen during the same period of time based on the following criteria: (a) availability of a standardized set of radiographs of the shoulder performed at our institution (anteroposterior radiograph with the humerus in neutral and position and in internal rotation, a supraspinatus outlet view and an axillary view), (b) availability of MR arthrography of the shoulder performed at our institution within three months from the conventional radiographs, (c) no calcific tendinitis, (d) no full thickness rotator cuff tear, (e) no prior shoulder surgery. There were 61 patients (21 women and 40 men). The patients' age was between 16 and 76 years (mean, 43.2). The age range for women was 16 to 76 years (mean, 49 years) and for men was 18 to 61 years (mean, 40.4 years). There were 33 right and 28 left shoulders.

Our institutional review board does not require its approval or informed consent for the review of patient records or images. Patient rights are protected by a law that requires patients to be informed at the time of examination

about the possibility that their medical records and radiographs will be reviewed for scientific purposes.

### MR protocol

MR imaging was performed with a 1.5T system (Symphony; Siemens Medical Solutions, Erlangen, Germany). All examinations were performed according to a standard protocol. 10 mL of diluted (2 mmol/L) gadopentetate dimeglumine (Magnevist; Schering, Berlin, Germany), were injected under fluoroscopic control after verification of intraarticular needle position with 1 mL iodinated contrast material. The MR examination was performed with a 4-channel shoulder coil. The arm position was standardized, with the thumb pointing upward. The MR protocol included oblique coronal proton density-weighted fat saturated fast spin-echo images (TR 2350 ms/TE 13 ms) and T2-weighted fat saturated fast spin-echo images (TR 3000 ms/TE 91 ms; section thickness, 3 mm; field of view, 16 cm), oblique coronal T1-weighted fat saturated spin-echo images (TR 792 ms/TE 12 ms; section thickness, 3 mm; field of view, 16 cm); oblique sagittal T1-weighted spin echo images (TR 500 ms/TE 12 ms; section thickness, 4 mm; field of view, 16 cm) and transverse T1-weighted spin echo images (TR 500 ms/TE 12 ms; section thickness, 3 mm; field of view, 16 cm). The data acquisition matrix was 512×512 pixels.

### Standard radiographs

Radiographs of the shoulder were obtained in a standardized fashion using a digital computed radiography system: A neutral and an internally rotated anteroposterior radiograph, a cross-table view and a supraspinatus outlet view were obtained.

### Analysis of MR images

The MR images were evaluated separately by two readers (a fellowship trained musculoskeletal radiologist with three years experience in musculoskeletal MR (B.M.) and a staff radiologist (M.R.S.) with six years experience in musculoskeletal MR) blinded with regard to clinical and radiographic findings in a randomized fashion. The evaluation was performed on a PACS workstation. All sequences were available and used for the analysis. The evaluation was performed after a teaching session including six patients with different appearances of calcific tendinitis. These six cases were not included in the study group because they did not fulfill at least one of the inclusion criteria (most cases did not have all four plain radiographs available). Both readers were unaware of the number of cases with calcific tendinitis and the number of control cases.

The following qualitative findings were evaluated. The criteria were chosen by one of the authors based on own clinical experiences. This author was not involved in the image analysis:

- (a) signal abnormalities consistent with calcific tendinitis [0: no focal signal alteration, 1: hypointensity on T1- and T2-weighted images in comparison to the surrounding tendon, and 2: mixture of hypo- and hyperintensity on T1- and T2-weighted images (salt and pepper appearance)],
- (b) potential ancillary signs of calcific tendinitis [focal swelling of the tendon, bursal fluid (0: none, 1: up to 2 mm and 2: equal or more than 2 mm)],
- (c) general appearance of the tendon (normal, tendinopathy, and partial tear).

If a calcification was found the readers noted the location of the deposit within the tendon (bursal/central or articular) and measured its medio-lateral, cranio-caudal and antero-posterior dimensions to the nearest millimeter. A tendinopathy was defined by altered signal on T1w images and normal signal on fluid sensitive sequences, without contrast material entering the tendon substance. Partial tears were diagnosed with additional high signal within the tendon substance on fluid sensitive sequences or contrast material entering the tendon substance.

#### Analysis of standard radiographs

All measurements described below were performed by one of the authors (Z.Z.) on a PACS workstation. The following findings were noted: Localization of calcific deposits (supraspinatus, infraspinatus, subscapularis). The calcific deposits were localized using the three dimensions which were available by the different projections of the radiographs of the shoulder which were perpendicular to each other (anteroposterior, a cross-table and supraspinatus outlet). The medio-lateral, cranio-caudal and antero-posterior dimensions of the largest calcification was measured to the nearest millimeter.

#### Error analysis

Two of the authors not involved in the evaluation of the MR images and the radiographs (C.W.A.P. with eight years and C.Z. two years experience of musculoskeletal imaging) reviewed the MR images in the presence of the standard radiographs. This evaluation was the basis of the error analysis in which the following types of false negative errors were differentiated:

- (a) Small size of calcific deposits
- (b) Signal of calcific deposits isointense to surrounding tendon tissue on all sequences

The following sources for false positive results were differentiated:

- (a) Focal hypointensity of the supraspinatus near the humeral insertion, seen on all sequences and probably representing a normal variation of the tendon.
- (b) Focal area of thickening and hypointensity on all sequences at the anterior aspect of the supraspinatus.
- (c) Hypointense spots seen on all sequences at the transition between supra- and infraspinatus tendons mimicking a salt and pepper appearance.
- (d) Sclerotic, irregular bone changes at the greater tuberosity.

#### Statistics

The standard radiographs were used as the standard of reference. Sensitivity, specificity, accuracy, positive and negative predictive value were calculated for both blinded readers. Inter-rater agreement was described with kappa values.

## Results

The diagnostic performance of MR imaging is presented in Table 1. Reader 1 detected 12 of the 22 cases with calcific tendinitis and made a correctly negative diagnosis in 42 of 61 control patients (sensitivity of 0.55, specificity 0.66, accuracy 0.63). The corresponding values for reader 2 were 13 of 22 cases and 40 of 61 cases (sensitivity 0.59, specificity 0.69, accuracy 0.66). Inter-rater agreement (kappa value) was moderate (0.42).

Calcific tendinitis was localized in the supraspinatus tendon in 16 (73%) shoulders (bursal side: 7, central location: 6, articular side: 3). The infraspinatus was involved four (18%) times (all central). The subscapularis was involved twice (9%, both central). In 14 shoulders (64%) with calcific tendinitis a bursal fluid collection (Fig. 1) was present, in four of these the maximum width was more than 2 mm. In the control group 21 cases (34%) presented with

**Table 1** Diagnostic accuracy of MR arthrography for the diagnosis of calcific tendinitis

	Reader 1	Reader 2
True positive	12	13
True negative	40	42
False positive	21	19
False negative	10	9
Sensitivity	54.5%	59.1%
Specificity	65.6%	68.9%
Accuracy	62.7%	66.3%
Negative predictive value	36.4%	40.6%
Positive predictive value	80.0%	82.4%





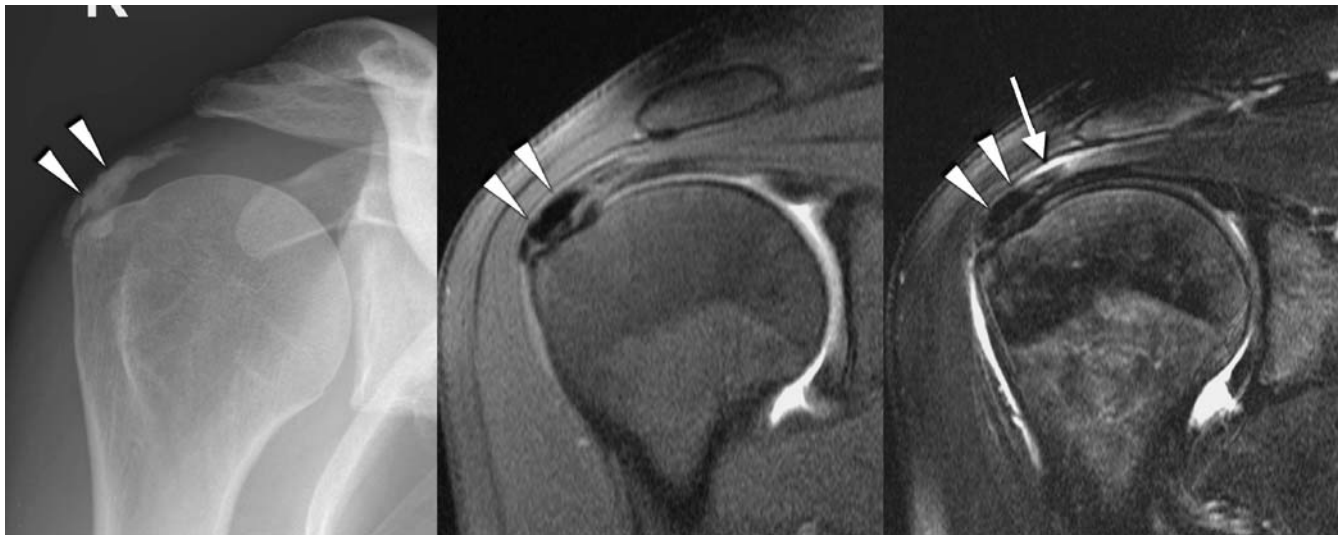

**Fig. 1** 39-year-old woman with a true positive calcific tendinitis of the supraspinatus tendon: The anteroposterior radiograph (left image) demonstrates a large calcific deposit (arrowheads). The corresponding coronal oblique T1-weighted fat-saturated (792/12) (middle image) and coronal oblique T2-weighted fat-saturated (3000/91) (right image)

MR images demonstrate the calcification as a hypointense structure within the tendon substance of the supraspinatus near the bursal surface and thickening of the tendon. Note small fluid collection in the subdeltoid bursa (arrow)

bursal fluid which measured more than 2 mm in five cases. Tendinopathy was diagnosed in ten cases (45%) with calcific tendinitis. In nine shoulders (41%) a partial tear was diagnosed. In the control group eight cases (13%) had a tendinopathy and 32 (52%) had a partial tear. Focal thickening of a rotator cuff tendon (Fig. 2) was seen in eight (36%) cases with calcific tendinitis and in four cases (7%) in the control group.

On MR images the calcific deposits were hypointense in comparison to the surrounding tendon in 16 of the 22 cases. In three cases the calcific deposits were irregular with a salt and pepper appearance (Fig. 3). Three calcific deposits were isointense with regard to the surrounding tissue on both T1- and T2-weighted sequences (Fig. 4).

The mean size of the calcific deposits was  $9.5 \times 2.9 \times 5.8$  ([mm] medio-lateral  $\times$  [mm] cranio-caudal  $\times$  [mm] antero-



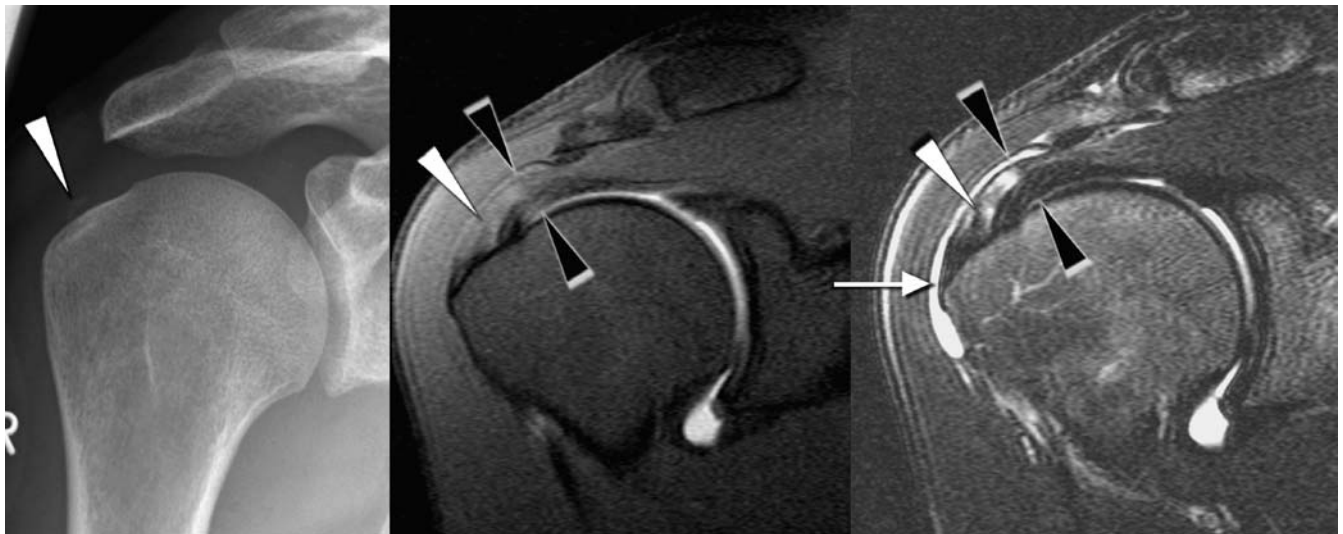

**Fig. 2** 42-year-old woman with a true positive calcific tendinitis of the supraspinatus tendon. The anteroposterior radiograph (left image) demonstrates a small calcific deposit (arrowheads). The corresponding coronal oblique T1-weighted fat-saturated (792/12) (middle image) and coronal oblique T2-weighted fat-saturated (3000/91)

(right image) MR images demonstrate the calcification as a small hypointense structure (white arrowhead) within the tendon substance. Note thickening of the tendon (black arrowheads) and fluid collection in the subdeltoid bursa (arrow)



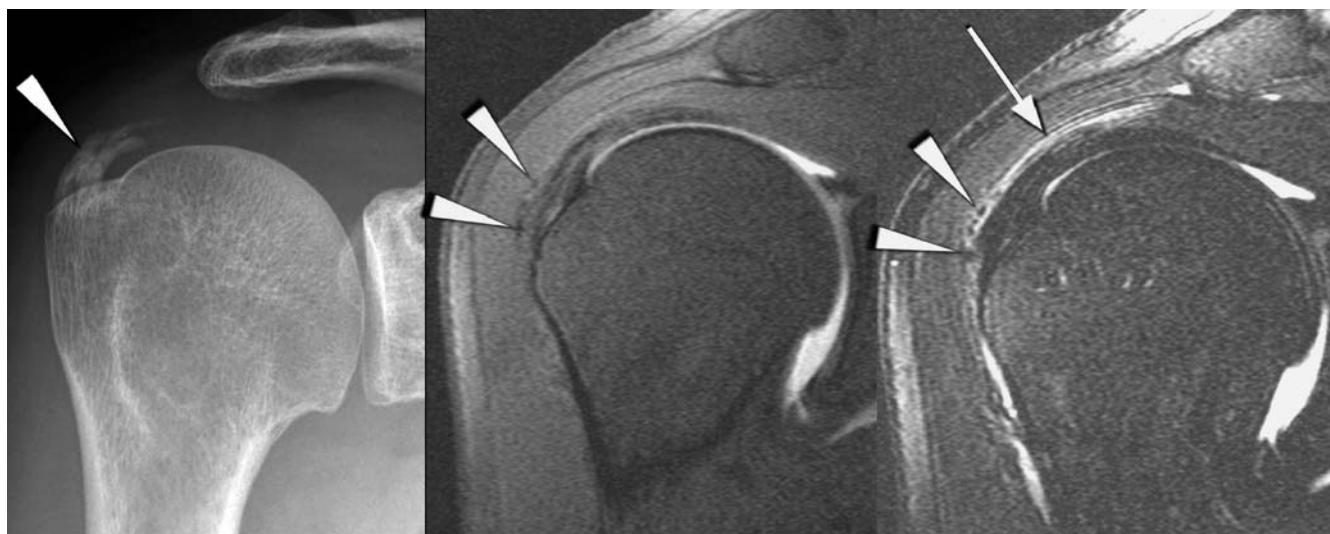

**Fig. 3** 52-year-old man with a true positive calcific tendinitis of the supraspinatus tendon: The anteroposterior radiograph (left image) demonstrates longitudinal calcific deposit (arrowheads). The corresponding coronal oblique T1-weighted fat-saturated (792/12) (middle image) and coronal oblique T2-weighted fat-saturated (3000/91) (right

image) MR images demonstrate the calcification as a small hypointense dots structure (salt and pepper appearance, arrowheads) at the bursal surface of the supraspinatus tendon and within the subdeltoid bursa. Note small fluid collection in the subdeltoid bursa (arrow)

posterior diameter) on standard radiographs and  $8.1 \times 4.6 \times 6.5$ , on the MR images. The size of the calcific deposits not detected on MR images was  $5.3 \times 2.9 \times 3.9$  mm.

#### Error analysis

The results of the error analysis are summarized in Table 2. There were more false positive than false negative results.

#### False negative cases

False negative results were diagnosed in nine (reader 1) and ten cases (reader 2). In six (reader 1) and in seven cases (reader 2), the diagnostic error was considered to be caused by small size of the calcific deposits. In three cases (for both readers) the signal of the calcific deposits was isointense to the surrounding tissue and could not be detected even retrospectively (Fig. 4).



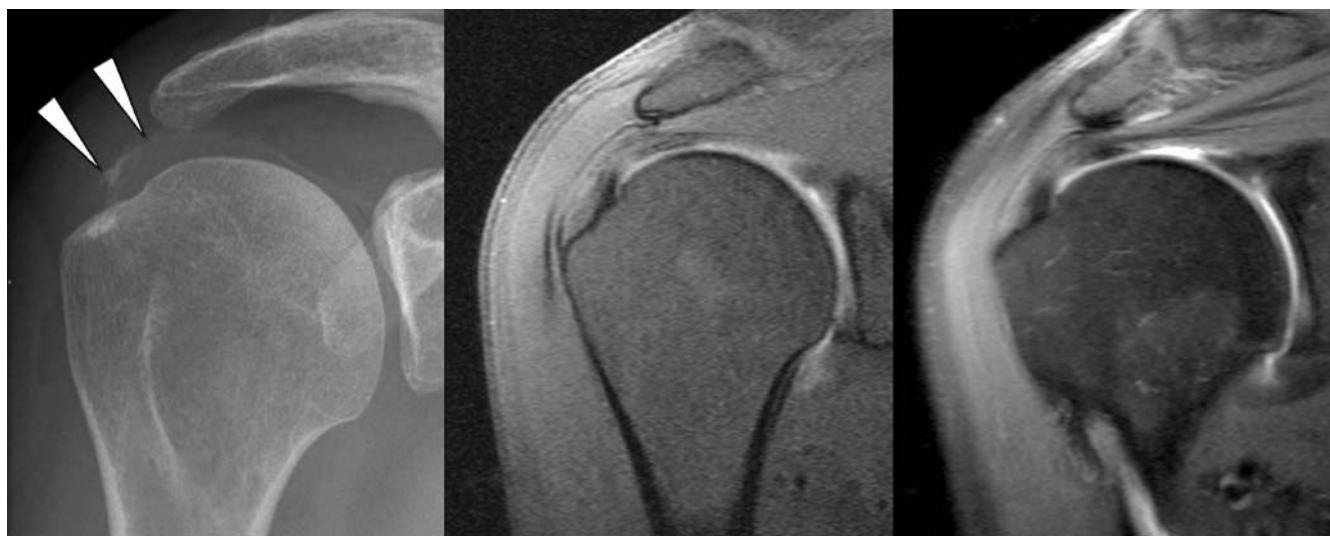

**Fig. 4** 32-year-old woman with a false negative calcific tendinitis of the supraspinatus tendon: The anteroposterior radiograph (left image) demonstrates a calcific deposit (arrowheads). In the corresponding

coronal oblique T1-weighted fat-saturated (792/12) (middle image) and coronal oblique PD-weighted fat-saturated (2350/13) (right image) MR images the calcification was not visible

**Table 2** Results of the error analysis

	Reader 1		Reader 2	
False negatives	Cases	%	Cases	%
Calcific deposit probably too small to detect	7	70.0	6	66.7
Signal of calcific deposits isointense to surrounding tendon tissue on all sequences	3	30.0	3	33.3
Total false negatives	10	100.0	9	100.0
False positives	Cases	%	Cases	%
Focal area of hypointensity at undersurface near footprint of supraspinatus on all sequences	15	71.4	14	73.7
Focal area of hypointensity at anterior aspect of Supraspinatus tendon substance on all sequences	4	19.0	5	26.3
Hypointense spots seen at the transition between supra- and infraspinatus tendons on oblique coronal images.	1	4.8		
Sclerotic bone change at greater tubercle.	1	4.8		
Total false positives	21	100.0	19	100.0

### False positive cases

Reader 1 had 19 and reader 2, 21 false positive results. The most common error (reader 1: n=14, reader 2: n=15) related to a focal area of hypointensity at the undersurface of the supraspinatus tendon near the humeral insertion (Fig. 5). This hypointensity is seen on both T1- and T2-weighted sequences. The second most common presumed source for false positive results (reader 1: n=5, reader 2: n=4 cases) was a hypointensity seen within the substance of the supraspinatus tendon anteriorly (Fig. 6).

### Discussion

In 1907, Painter described calcifications in the shoulder [9]. McCarty and Gatter first recognized that these calcifications are composed of hydroxyapatite (HA) [10, 11]. HA

crystals are well recognized as a cause of a painful periarticular inflammatory condition. Some investigators also found HA crystals in the joint fluid which may lead to articular symptoms. This has been experimentally proven by intra-articular injection of HA which resulted in an acute inflammation in animal models [12].

In the acute phase of calcific tendinitis, spontaneous resorption may occur within a period of two to three weeks [2, 13]. This course may be typical for calcium deposits that appear translucent or cloudy and are not clearly circumscribed on standard radiographs [14]. Biopsy specimens from 18 patients suffering from calcific tendinitis have demonstrated cell-mediated calcification of living tissue. The process resembles incomplete endochondral ossification [15]. There is a significant correlation between severity of pain and histological signs of resorption [16]. In patients with chronic calcific tendinitis,

**Fig. 5** 33-year-old woman with a false positive result: A focal area of hypointensity (arrow-heads) at undersurface near insertion of supraspinatus is seen on all sequences [coronal oblique intermediate-weighted fat-saturated (2350/13) (left image) and corresponding coronal oblique T1-weighted fat-saturated (792/12) (right image)]





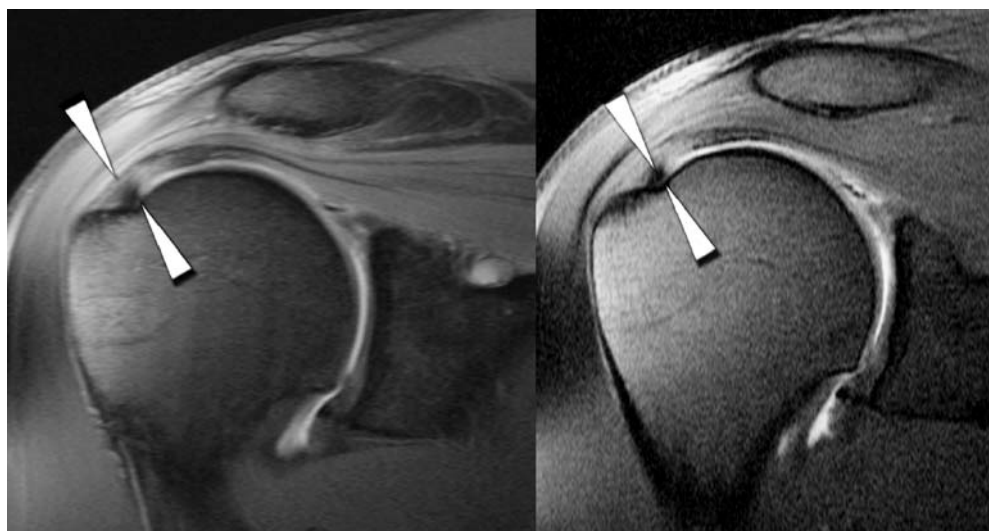

**Fig. 6** 41-year-old woman with a false positive result: A focal area of hypointensity (arrow-heads) is seen at anterior aspect of supraspinatus tendon substance on all sequences [coronal oblique intermediate-weighted fat-saturated (2350/13) (left image) and corresponding sagittal oblique T1-weighted (500/12) image (right image)]



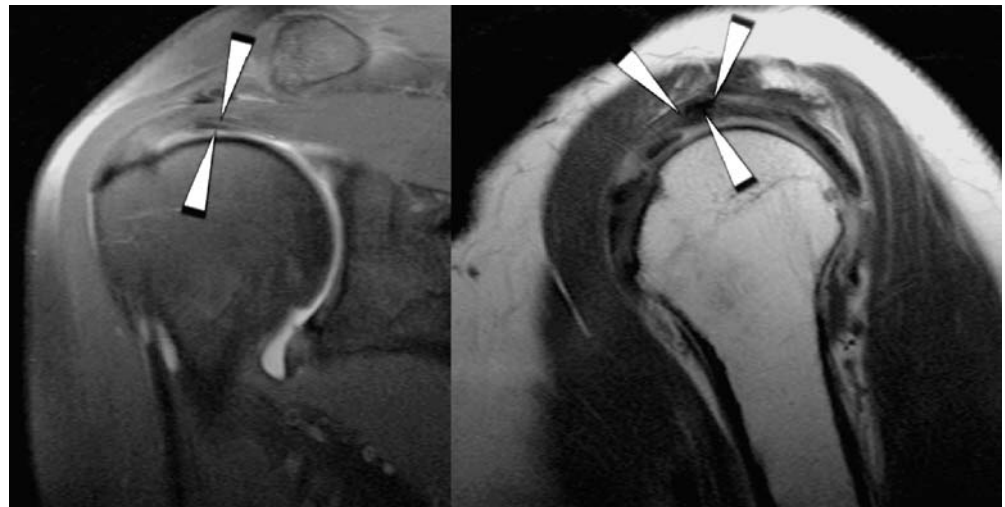

calcifications are still present in more than 90 percent after three years [1, 14].

Calcific tendinitis of the rotator cuff is common with a reported prevalence of 2.7% [1]. In 20 to 30 percent of patients with calcific tendinitis of the shoulder, both shoulders are involved [1]. The deposits are more common on the right side and are most frequently found in the supraspinatus tendon. Calcific tendinitis may remain asymptomatic [17], be associated with chronic pain or lead to acute exacerbation. It is important to recognize the imaging features of this condition to avoid unnecessary investigations and treatment [18].

The diagnosis of calcific tendinitis is typically made on standard radiographs. Axillary or supraspinatus outlet views are often required to identify involvement of the infraspinatus and subscapularis. Ultrasound (US) has been employed for diagnosis. On US images, calcification is seen as an echogenic focus with or without acoustic shadow. The presence of calcification can interfere with the diagnosis of a rotator cuff tear on US scans [19].

Calcific deposits are most typically associated with signal intensity loss on MR images. At high calcium concentrations (above 30–40%) susceptibility effects and decreases in proton density dominate, leading to signal intensity loss [20]. However, T1 shortening effects resulting in hyperintensity on T1-weighted images also are present. They have been attributed to surface interaction of protons with calcified tissue. At lower concentrations of calcium, T1 shortening effects dominate, resulting in isointensity or even hyperintensity [20]. Three of our patients had calcific deposits that were isointense to the surrounding tissue.

Gradient-echo sequences such as fast low angle shot (FLASH) or spoiled GRASS (SPGR) may better demonstrate calcific deposits than spin-echo, or STIR sequences due to an artifact consisting of a halo of hyperintense signal surrounding black dots [21]. Gradient-echo sequences may improve sensitivity of MR imaging in calcific tendinitis but are not part of our standard protocol.

Calcific tendinitis of the rotator cuff usually resolves with conservative therapy. In patients with acute or recurrent symptoms in the resorptive phase, needling and lavage can provide relief [22]. Due to scarring associated with this procedure orthopedic surgeons prefer arthroscopic removal of the calcific deposits [23]. Recent studies have demonstrated promising results with extracorporeal shock wave therapy [24].

There are some study limitations to be considered. In our study we only used MR arthrography which is the standard examination to address the painful shoulder in our institution. Since calcific tendinitis is usually an intra tendinous process, intra-articular contrast material will have little effect on the appearance. Therefore, the same results may also be valid for standard MR examination. We have only used MR examinations which are done no longer than three month from the conventional radiographs. However, calcific deposits may change over time. This may be the reason for some diagnostic errors.

In conclusion, MR imaging is insufficient for the diagnosis of calcific tendinitis. Hypointense areas normally present within the rotator cuff may mimic calcific deposits. Calcifications may be invisible because of the isointense signal compared to the rotator cuff. Therefore, MR imaging should not be interpreted without corresponding radiographs.



## References

1. Bosworth BM (1941) Calcium deposits in shoulder and subacromial bursitis: survey of 12,122 shoulders. *JAMA* 116:2477–2482
2. McKendry RJ, Uhthoff HK, Sarkar K, Hyslop PS (1982) Calcifying tendinitis of the shoulder: prognostic value of clinical, histologic, and radiologic features in 57 surgically treated cases. *J Rheumatol* 9:75–80
3. Ark JW, Flock TJ, Flatow EL, Bigliani LU (1992) Arthroscopic treatment of calcific tendinitis of the shoulder. *Arthroscopy* 8:183–188
4. Zanetti M, Weishaupt D, Gerber C, Hodler J (1998) Tendinopathy and rupture of the tendon of the long head of the biceps brachii muscle: Evaluation with MR Arthrography. *AJR* 170:1557–1561
5. Weishaupt D, Zanetti M, Tanner A, Gerber C, Hodler J (1999) Lesions of the reflection pulley of the long biceps tendon. MR arthrographic findings. *Invest Radiol* 34:463–469
6. Bencardino JT, Beltran J, Rosenberg ZS, Rokito A, Schmehmann S, Mota J, Mellado JM, Zuckerman J, Cuomo F, Rose D (2000) Superior labrum anterior-posterior lesions: diagnosis with MR arthrography of the shoulder. *Radiology* 214:267–271
7. Chung CB, Dwek JR, Cho GJ, Lektrakul N, Trudell D, Resnick D (2000) Rotator cuff interval: evaluation with MR imaging and MR arthrography of the shoulder in 32 cadavers. *J Comput Assist Tomogr* 24:738–743
8. Sanders TG, Tirman PF, Linares R, Feller JF, Richardson R (1999) The glenolabral articular disruption lesion: MR arthrography with arthroscopic correlation [see comments]. *AJR Am J Roentgenol* 172:171–175
9. Painter CF (1907) Subdeltoid bursitis. *Boston Med Surg J* 156:345–349
10. McCarty DJ, Gatter RA (1964) Identification of calcium hydrogen phosphate dihydrate crystals in human fibrocartilage. *Nature* 201:391–392
11. McCarty DJ, Gatter RA (1966) Recurrent acute inflammation associated with focal apatite crystal deposition. *Arthritis Rheum* 9:804–819
12. Dieppe PA, Crocker P, Huskisson EC, Willoughby DA (1976) Apatite deposition disease. A new arthropathy. *Lancet* 1:266–269
13. Harmon PH (1958) Methods and results in the treatment of 2,580 painful shoulders, with special reference to calcific tendinitis and the frozen shoulder. *Am J Surg* 95:527–544
14. Gartner J, Heyer A (1995) Calcific tendinitis of the shoulder. *Orthopade* 24:284–302
15. Uhthoff HK (1975) Calcifying tendinitis, an active cell-mediated calcification. *Virchows Arch A Pathol Anat Histol* 366:51–58
16. Uhthoff HK, Sarkar K, Maynard JA (1976) Calcifying tendinitis: a new concept of its pathogenesis. *Clin Orthop* 164–168
17. Wright V, Haq AM (1976) Periarthritis of the shoulder. I. Aetiological considerations with particular reference to personality factors. *Ann Rheum Dis* 35:213–219
18. Hurt G, Baker CL Jr (2003) Calcific tendinitis of the shoulder. *Orthop Clin North Am* 34:567–575
19. Farin PU, Rasanen H, Jaroma H, Harju A (1996) Rotator cuff calcifications: treatment with ultrasound-guided percutaneous needle aspiration and lavage. *Skeletal Radiol* 25:551–554
20. Henkelman RM, Watts JF, Kucharczyk W (1991) High signal intensity in MR images of calcified brain tissue. *Radiology* 179:199–206
21. Beltran J, Marty-Delfaut E, Bencardino J, Rosenberg ZS, Steiner G, Aparisi F, Padron M (1998) Chondrocalcinosis of the hyaline cartilage of the knee: MRI manifestations. *Skeletal Radiol* 27:369–374
22. Farin PU, Jaroma H, Soimakallio S (1995) Rotator cuff calcifications: treatment with US-guided technique. *Radiology* 195:841–843
23. Jerosch J, Strauss JM, Schmiel S (1998) Arthroscopic treatment of calcific tendinitis of the shoulder. *J Shoulder Elbow Surg* 7:30–37
24. Gerdesmeyer L, Wagenpfeil S, Haake M, Maier M, Loew M, Wortler K, Lampe R, Seil R, Handle G, Gassel S, Rompe JD (2003) Extracorporeal shock wave therapy for the treatment of chronic calcifying tendonitis of the rotator cuff: a randomized controlled trial. *Jama* 290:2573–2580