



**University of
Zurich**^{UZH}

**Zurich Open Repository and
Archive**

University of Zurich
University Library
Strickhofstrasse 39
CH-8057 Zurich
www.zora.uzh.ch

Year: 2005

Progressive scoliosis in central core disease

Mertz, Kirsten D ; Jost, Bernhard ; Glatzel, Markus ; Min, Kan

Abstract: Central core disease (CCD) is a rare congenital myopathy with autosomal dominant inheritance. Here, we report on two cases of progressive scoliosis in CCD, pointing out the value of a muscle biopsy to establish the correct diagnosis. The first case involves a 13-year-old boy with severe progressive scoliosis and joint contractures. The patient was initially diagnosed with arthropgryposis multiplex congenita. The second case involves a 45-year-old man with severe scoliosis that had slowly progressed over the years. Both patients suffered from unexplained muscle weakness and severe restriction of pulmonary function. The correct diagnoses were established through muscle biopsies taken from the paravertebral musculature during scoliosis surgery. Correction of the spinal deformities was achieved through posterior instrumentation in both patients, with prior anterior release in one patient. Although scoliosis is a common feature in CCD, the correct diagnosis can be missed in scoliosis patients. Therefore, we recommend a muscle biopsy in patients with scoliosis, unexplained muscle weakness and multiple joint problems

DOI: <https://doi.org/10.1007/s00586-005-0938-y>

Posted at the Zurich Open Repository and Archive, University of Zurich

ZORA URL: <https://doi.org/10.5167/uzh-156104>

Journal Article

Published Version

Originally published at:

Mertz, Kirsten D; Jost, Bernhard; Glatzel, Markus; Min, Kan (2005). Progressive scoliosis in central core disease. *European Spine Journal*, 14(9):900-905.

DOI: <https://doi.org/10.1007/s00586-005-0938-y>

Kirsten D. Mertz
Bernhard Jost
Markus Glatzel
Kan Min

Progressive scoliosis in central core disease

Received: 30 September 2004
Revised: 5 March 2005
Accepted: 12 March 2005
Published online: 31 May 2005
© Springer-Verlag 2005

K. D. Mertz · M. Glatzel
Institute of Neuropathology,
University Hospital Zurich,
Schmelzbergstrasse 12,
CH, 8091 Zurich, Switzerland

B. Jost · K. Min (✉)
Balgrist Clinic, Department of Orthopedics,
University of Zurich, Forchstrasse 340,
CH, 8008 Zurich, Switzerland
E-mail: kan.min@balgrist.ch
Tel.: +0041-1-3861111
Fax: +0041-1-3861609

Present address: K. D. Mertz
Brigham and Women's Hospital
Department of Pathology,
Eugene Braunwald Research Center 414,
221 Longwood Avenue,
Boston, MA, 02115

Abstract Central core disease (CCD) is a rare congenital myopathy with autosomal dominant inheritance. Here, we report on two cases of progressive scoliosis in CCD, pointing out the value of a muscle biopsy to establish the correct diagnosis. The first case involves a 13-year-old boy with severe progressive scoliosis and joint contractures. The patient was initially diagnosed with arthrogryposis multiplex congenita. The second case involves a 45-year-old man with severe scoliosis that had slowly progressed over the years. Both patients suffered from unexplained muscle weakness and severe restriction of pulmonary function. The correct diagnoses were established through muscle biopsies taken from the paravertebral musculature during scoliosis surgery. Correction of the spinal

deformities was achieved through posterior instrumentation in both patients, with prior anterior release in one patient. Although scoliosis is a common feature in CCD, the correct diagnosis can be missed in scoliosis patients. Therefore, we recommend a muscle biopsy in patients with scoliosis, unexplained muscle weakness and multiple joint problems.

Keywords Scoliosis · Central core disease · Arthrogryposis · Muscle biopsy

Introduction

Central core disease (CCD) is a rare but benign congenital myopathy, first described by Shy and Magee in 1956 [10]. Inheritance is usually autosomal dominant [10, 17], but putative autosomal recessive inheritance has been described [5, 11]. While the overall incidence of CCD is rare, recent reports have documented a broader clinical spectrum of this disorder, suggesting that the actual incidence of CCD may be considerably higher than previously perceived [16, 19].

Clinical presentation of CCD includes proximal muscle weakness without or with slow progression and

hypotonia during infancy that can persist throughout adolescence/adulthood. Symptoms can include delayed motor development, reduced muscle bulk and skeletal alterations such as congenital hip dislocation, flat feet, and deformities or contractures of the joints [5, 9, 13–15, 17]. However, phenotypic presentation varies considerably from no visible disability to totally dependent ambulation [16].

In this article we describe the clinical and pathological features of two affected individuals where the diagnosis of CCD was made via a muscle biopsy taken during scoliosis surgery. Both patients presented with severe progressive scoliosis and unexplained muscle

weakness. In the literature, only a few patients have been reported who present scoliosis as the predominant skeletal feature of CCD [13, 15]. The purpose of this report is to highlight potential difficulties in establishing the correct diagnosis of CCD in scoliosis patients.

Case reports

Patient 1, a 13-year-old white male, was referred to our hospital with severe kyphoscoliosis. He had hypotonic muscles, normal mental development, but delayed motor development. He was able to walk only a few steps with orthopedic walking aids. Joint contractures of hips and knees developed very early so that the initial diagnosis of arthrogryposis multiplex congenita had been made. Scoliosis developed at the age of 4 years. At age ten, he had a right thoracic curve T2–T12 of 74 degrees with pulmonary vital capacity of 65% of normal. At the time of presentation, the deformity had progressed to 80 degrees of scoliosis and 100 degrees of kyphosis (Fig. 1). The vital capacity of the lung had decreased to 26%. Deep tendon reflexes in the upper extremities were hypoactive and missing in the lower extremities. All extremities exhibited reduced muscle tone with muscle weakness. Serum creatine kinase level was within normal limits: 47 IU/l (normal < 110 IU/l). When the family history was researched, the father and paternal grandmother of this patient were known to have slight unexplained muscle weakness and joint

problems. The father had undergone muscle biopsy in 1985, having suffered from multiple musculoskeletal problems since childhood. He was able to walk normally, but complained of muscle weakness and increasing problems with shortened tendons and hypermobile joints, especially in the lower extremities. The grandmother of this patient had presented with various musculoskeletal problems at a young age and was therefore diagnosed with poliomyelitis. The pedigree of the family is depicted in Fig. 2.

The kyphoscoliosis of Patient 1 was treated with posterior instrumentation and fusion from T1 to L5. During surgery, a muscle biopsy was taken from the erector spinae muscle at the convex side of the curve. We reexamined the muscle biopsy of this patient's father, which had been judged inconclusive in 1985. The father's muscle biopsy evidenced the typical pattern of CCD. The features were similar to those observed in the biopsy of Patient 1: structural abnormalities of the muscle fibers with accumulation of basophilic material in the center of the majority of muscle fibers were observed in the hematoxylin and eosin (HE) stain (Fig. 3).

Patient 2, a 45-year-old white male, presented with severe scoliosis, which was evident since childhood. The scoliosis deformity had progressed slowly over the years. His motor skills have always been poor; he had never been as physically active as his peers. Many examinations had been made in several European countries without conclusive results. Because of his tall, thin stature, he underwent examinations to exclude

Fig. 1 Pre-operative ap and lateral radiographs of Patient 1. Note the severe thoraco-lumbar kyphoscoliosis



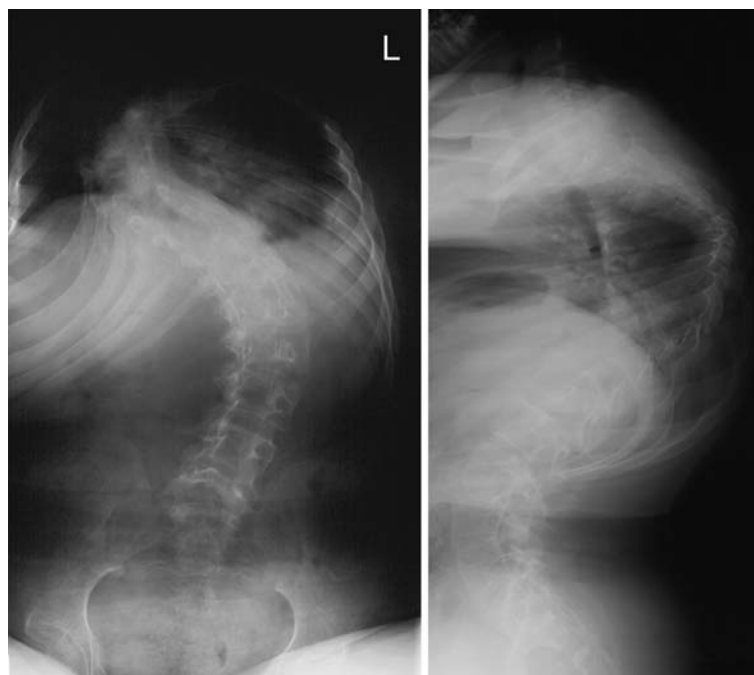

Fig. 2 Pedigree of Family 1. Three of the family members, the paternal grandmother, the father and the son, show typical clinical features of central core disease. In case of the father (2) and the son (1) this was confirmed by muscle biopsy (black). In case of the paternal grandmother (3), who is deceased, similar musculoskeletal problems were reported by the family members. The diagnosis of central core disease is probable but not confirmed by muscle biopsy (grey).

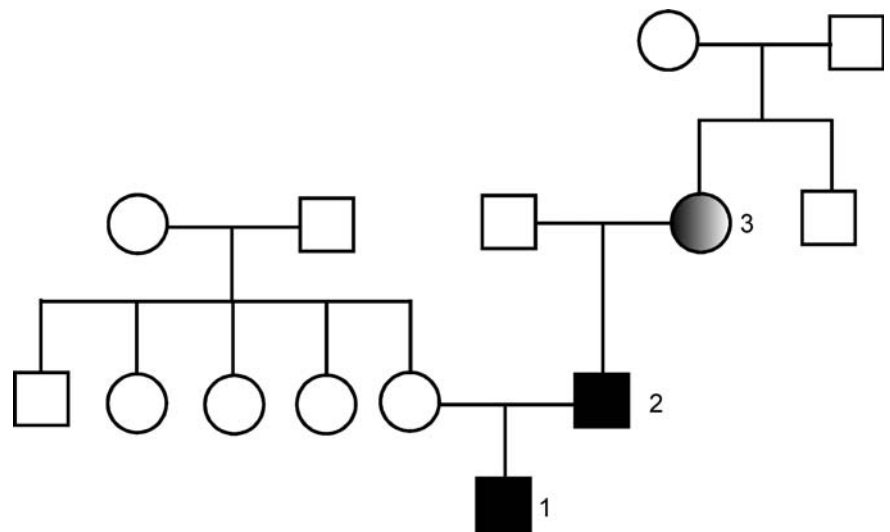

Fig. 3 (a) Immunohistochemical stain for desmin of the biopsy taken from patient 1. There is a disturbance of the normal architecture of the muscle fibers with single and central cores (asterix). (b) Electron microscopic examination of the biopsy taken from patient 1. Note the accumulation of electron dense material within the central region of the muscle fibers. The insert shows a magnification of the border zone between intact (triangle) and disturbed myofibrils (arrow). (c) Nicotinic acid-dehydrogenase (NADH) stain of the biopsy taken from patient 1. In the area of the central cores (asterix) there is no enzymatic activity detectable, while the rest of the muscle fibers show normal enzyme activity. (d) Periodic Acid Schiff (PAS) stain of the biopsy taken from the

Marfan Syndrome. He was presented to our hospital with the diagnosis of severe idiopathic scoliosis. At the time of scoliosis surgery, he had a right thoracic curve T1–T10 of 75 degrees and a left lumbar curve T11–L4 of 80 degrees (Fig. 4). He suffered from restricted pulmonary function with a vital capacity of 53%. Previous lung function tests were not available, but Patient 2 complained of progressive shortness of breath in the last 3–4 years. Physical examination revealed that he had slight weakness of proximal muscle groups in the upper limbs as well as atrophy of shoulder and

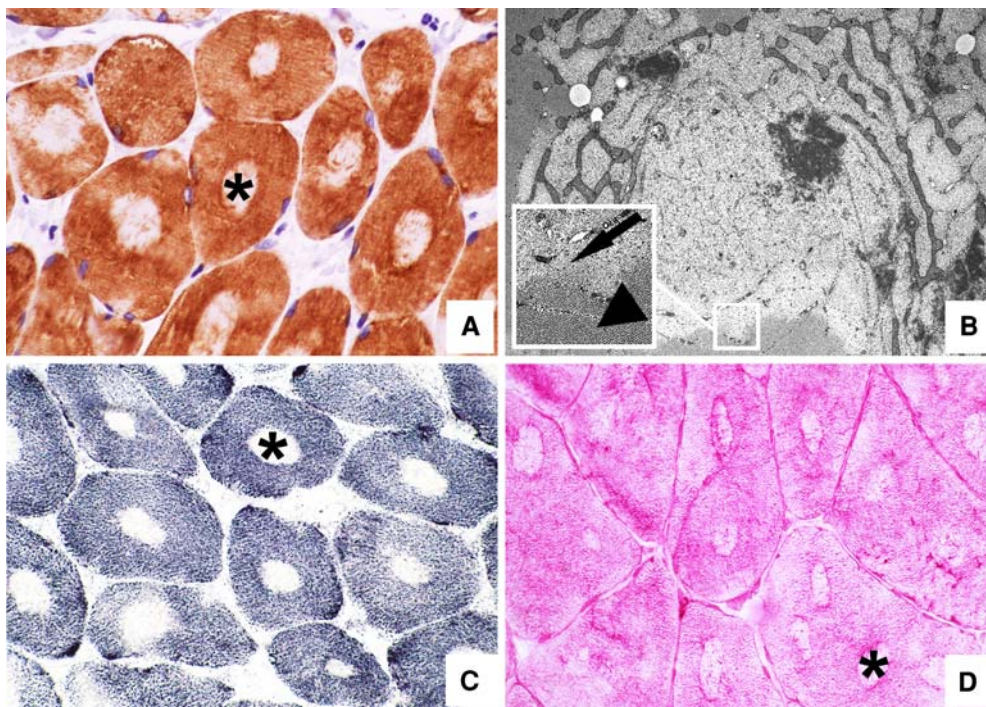

Fig. 4 Pre-operative ap and lateral radiographs of Patient 2 showing severe thoraco-lumbar scoliosis



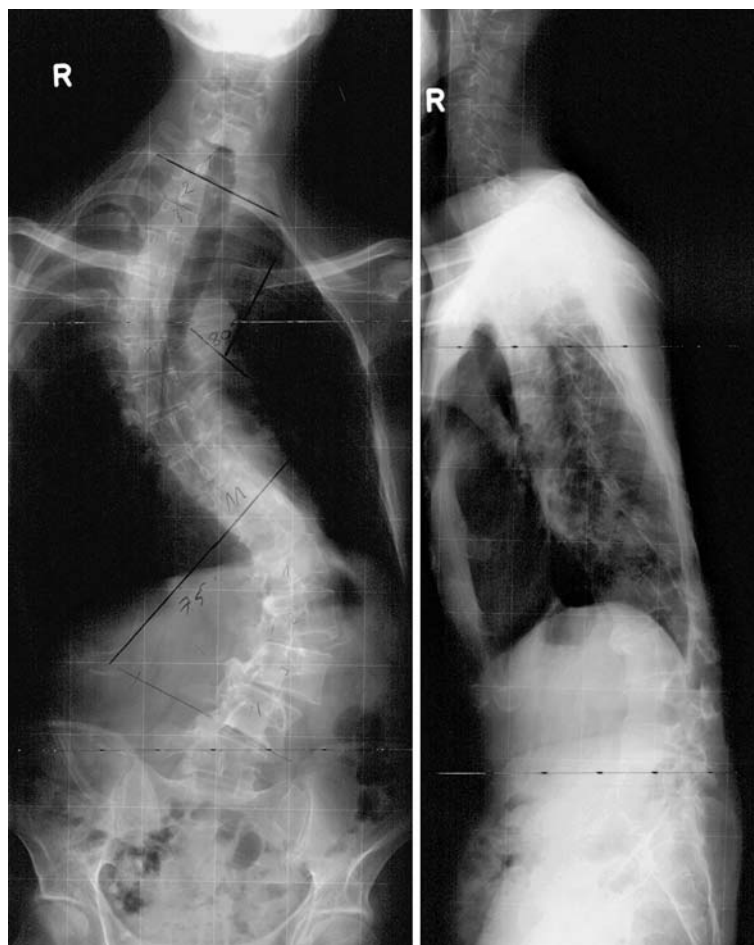

parascapular musculature. Deep tendon reflexes were absent in the upper limbs, but normal in the lower limbs. Serum creatine kinase level was normal: 59 IU/l (normal < 110 IU/l). He had no family history of neuromuscular disease or scoliosis. A staged ventral release from T7 to L2 and dorsal instrumentation with fusion from T4 to L4 were performed to adjust the scoliosis deformity. A muscle biopsy was taken from the lateral vastus during this operation. The muscle biopsy of Patient 2 evidenced features similar to Patient 1 and his father (Fig. 3).

Scoliosis surgery did not cause any complications in either patient; there were no signs of malignant hyperthermia during general anesthesia, nor any neurological complications. Intraoperative neuromonitoring with sensory and motor evoked potentials revealed no pathological activity. Scoliosis was adjusted to 50 degrees in Patient 1, and to 35 degrees thoracic and 35 degrees lumbar in Patient 2. Three years after our initial examination, pulmonary vital capacity of Patient 1 was 30% of normal, and 41% of normal in Patient 2.

Discussion

Although scoliosis is a common musculoskeletal feature in patients with neuromuscular diseases, usually apparent in advanced stages of the disease, the correct diagnosis of CCD is often missed in scoliosis patients [13, 15]. Both patients in our report suffered from severe progressive scoliosis and showed further clinical signs of CCD [16], namely the symmetrical muscle weakness with varying pattern and extent, involving the trunk and the proximal muscles of the limbs more than the distal groups, and decreased or absent deep tendon reflexes, but normal sensation. In addition, Patient 1 had multiple joint contractures, another common musculoskeletal problem in CCD [5, 17]. Patient 2 had only slight weakness of proximal muscles of the upper limbs, muscular atrophy in his shoulders, and absent deep tendon reflexes in the upper limbs.

These case reports illustrate the wide spectrum of clinical appearance of CCD, even within the same family, ranging from apparently clinically normal to

severely disabled individuals. To our knowledge, respiratory insufficiency has not been reported as a feature of CCD. Therefore, the findings of both patients might be considered unusual. In conjunction with their muscle biopsy findings, the symptoms of the patients presented could have led to the incorrect diagnosis of mini-core myopathy, a condition with autosomal recessive inheritance, having no linkage with malignant hyperthermia, but association with nocturnal hypoventilation. Examination of the father of Patient 1 suggested an autosomal dominant disorder in this family. The muscle biopsy of Patient 1 confirmed the diagnosis of CCD. An interesting finding in CCD is that children are usually more severely affected than their parents [16].

The level of serum creatine phosphokinase was normal in both patients, a finding consistent with documented reports [14]. Cases with elevated levels of serum creatine phosphokinase have also been described [9, 15] which can be associated with episodes of malignant hyperthermia [2, 4]. Inherited as a dominant trait, malignant hyperthermia is now considered to be a genetically heterogeneous skeletal muscle disorder characterized by a hypermetabolic response to common inhalational anesthetics and depolarizing muscle relaxants [1]. Reliable diagnosis of the malignant hyperthermia phenotype is made using an in vitro contracture test (IVCT), where contractile responses to caffeine and halothane are measured in muscle biopsies obtained from individuals suspected to be susceptible to malignant hyperthermia [3, 8]. Genetic analysis has indicated that mutations in the ryanodine receptor gene of the skeletal muscle (*RYR1*), encoding the calcium release channel in the

sarcoplasmic reticulum, may be responsible for both malignant hyperthermia and CCD [6, 20, 21]. To date, over 35 mutations/deletions in the *RYR1* gene have been identified as co-segregating with the CCD trait [12, 18]. Out of these, twelve have been definitively shown as resulting in susceptibility to malignant hyperthermia. Thus, it seems likely that some mutations in *RYR1* may lead to CCD in the absence of malignant hyperthermia. Nevertheless, CCD has been shown to be closely linked with malignant hyperthermia and CCD patients should not be anesthetized with any malignant hyperthermia-triggering agents [2, 4].

Conclusions

The patients described in this report highlight the importance of examining children and adults with progressive scoliosis of unknown etiology and a family history of musculoskeletal problems such as muscle weakness and joint disorders. In such cases, we recommend a muscle biopsy which, in case of CCD, allows an easy and correct diagnosis due to the typical histological pattern. It is important for patients and treating physicians to know that CCD does not necessarily indicate a shortened life expectancy, but rather the possibility of a slow progression of the disease [7]. Furthermore, the autosomal dominant mode of inheritance and the increased susceptibility to malignant hyperthermia should be considered when advising individuals affected by this disease.

References

1. Denborough M (1998) Malignant hyperthermia. *Lancet* 352:1131–1136
2. Denborough MA, Dennett X, Anderson RM (1973) Central-core disease and malignant hyperpyrexia. *Br Med J* 1:272–273
3. Ellis FR, Harriman DG (1973) A new screening test for susceptibility to malignant hyperpyrexia. *Br J Anaesth* 45:638
4. Frank JP, Harati Y, Butler IJ et al (1980) Central core disease and malignant hyperthermia syndrome. *Ann Neurol* 7:11–17
5. Gamble JG, Rinsky LA, Lee JH (1988) Orthopaedic aspects of central core disease. *J Bone Joint Surg Am* 70:1061–1066
6. Gillard EF, Otsu K, Fujii J et al (1991) A substitution of cysteine for arginine 614 in the ryanodine receptor is potentially causative of human malignant hyperthermia. *Genomics* 11:751–755
7. Lamont PJ, Dubowitz V, Landon DN et al (1998) Fifty year follow-up of a patient with central core disease shows slow but definite progression. *Neuromuscular Disord* 8:385–391
8. Larach MG (1989) Standardization of the caffeine halothane muscle contracture test. North American Malignant Hyperthermia Group. *Anesth Analg* 69:511–515
9. Ma JS, Mak SC, Liu AM et al (1997) Central core disease associated with scoliosis: report of one case. *Zhonghua Min Guo Xiao Er Ke Yi Xue Hui Za Zhi* 38:297–299
10. Magee KR, Shy GM (1956) A new congenital non-progressive myopathy. *Brain* 79:610–621
11. Manzur AY, Sewry CA, Ziprin J et al (1998) A severe clinical and pathological variant of central core disease with possible autosomal recessive inheritance. *Neuromuscular Disord* 8:467–473
12. McCarthy TV, Quane KA, Lynch PJ (2000) Ryanodine receptor mutations in malignant hyperthermia and central core disease. *Hum Mutat* 15:410–417
13. Merlini L, Mattutini P, Bonfiglioli S et al (1987) Non-progressive central core disease with severe congenital scoliosis: a case report. *Dev Med Child Neurol* 29:106–109

-
14. Nagai T, Tsuchiya Y, Maruyama A et al (1994) Scoliosis associated with central core disease. *Brain Dev* 16:150–152
 15. Pozio G, De Giorgi G, Trizio W et al (1985) Central core disease and congenital scoliosis. Study of one case. *Acta Neurol (Napoli)* 7:425–431
 16. Quinlivan RM, Muller CR, Davis M et al (2003) Central core disease: clinical, pathological, and genetic features. *Arch Dis Child* 88:1051–1055
 17. Ramsey PL, Hensinger RN (1975) Congenital dislocation of the hip associated with central core disease. *J Bone Joint Surg Am* 57:648–651
 18. Scacheri PC, Hoffman EP, Fratkin JD et al (2000) A novel ryanodine receptor gene mutation causing both cores and rods in congenital myopathy. *Neurology* 55:1689–1696
 19. Sewry CA, Muller C, Davis M et al (2002) The spectrum of pathology in central core disease. *Neuromuscular Disord* 12:930–938
 20. Urwyler A, Deufel T, McCarthy T et al (2001) Guidelines for molecular genetic detection of susceptibility to malignant hyperthermia. *Br J Anaesth* 86:283–287
 21. Zhang Y, Chen HS, Khanna VK et al (1993) A mutation in the human ryanodine receptor gene associated with central core disease. *Nat Genet* 5:46–50