



**University of  
Zurich**<sup>UZH</sup>

**Zurich Open Repository and  
Archive**

University of Zurich  
University Library  
Strickhofstrasse 39  
CH-8057 Zurich  
[www.zora.uzh.ch](http://www.zora.uzh.ch)

---

Year: 2013

---

## **Differentiated dysplasia is a frequent precursor or associated lesion in invasive squamous cell carcinoma of the oral cavity and pharynx**

Arsenic, Ruza ; Kurrer, Michael O

**Abstract:** The source of precursor lesions of squamous cell carcinoma (SCC) of the oral cavity and pharynx, their classification, and grading are controversial. In contrast, vulvar and penile cancer precursor lesions are known to be related to human papillomavirus or chronic inflammation and can be described using the vulvar intraepithelial neoplasia (VIN) classification system (VIN 1-3) or as differentiated vulvar intraepithelial neoplasia (dVIN), respectively. Oral and pharyngeal SCC precursor lesions are more etiologically diverse, and the spectrum of lesions may thus be wider. No international consensus exists regarding the histological types of precursor lesions or the significance of individual types. We therefore reviewed resection specimens and preceding biopsies of 155 patients with SCC of the oral cavity and pharynx (excluding tonsils) and identified five basic patterns of SCC-associated or precursor lesions: (1) pleomorphic (22/155), (2) basaloid (5/155), (3) differentiated (63/155), (4) mixed (42/155), and (5) verrucous (12/155). Keratinization was a common but variable feature in differentiated, mixed, and verrucous dysplasia. In 11/155 patients, no precursor lesion could be identified. Progression of isolated differentiated dysplasia (ranging from months to years) was documented in 13/155 (8%) of patients. Our data suggest that full-thickness epithelial dysplasia of pleomorphic or basaloid type is present in <20% of oral and pharyngeal SCC, and differentiated dysplasia is a frequent precursor or associated in situ lesion. Failure to recognize differentiated dysplasia results in the underdiagnosis of many patients at risk for invasive carcinoma. These results indicate a need to refine criteria to distinguish differentiated dysplasia from morphologically related lichenoid lesions

DOI: <https://doi.org/10.1007/s00428-013-1412-6>

Posted at the Zurich Open Repository and Archive, University of Zurich

ZORA URL: <https://doi.org/10.5167/uzh-156203>

Journal Article

Published Version

Originally published at:

Arsenic, Ruza; Kurrer, Michael O (2013). Differentiated dysplasia is a frequent precursor or associated lesion in invasive squamous cell carcinoma of the oral cavity and pharynx. *Virchows Archiv*, 462(6):609-617.

DOI: <https://doi.org/10.1007/s00428-013-1412-6>

# Differentiated dysplasia is a frequent precursor or associated lesion in invasive squamous cell carcinoma of the oral cavity and pharynx

Ruza Arsenic · Michael O. Kurrer

Received: 16 November 2012 / Revised: 29 March 2013 / Accepted: 2 April 2013 / Published online: 16 April 2013  
© Springer-Verlag Berlin Heidelberg 2013

**Abstract** The source of precursor lesions of squamous cell carcinoma (SCC) of the oral cavity and pharynx, their classification, and grading are controversial. In contrast, vulvar and penile cancer precursor lesions are known to be related to human papillomavirus or chronic inflammation and can be described using the vulvar intraepithelial neoplasia (VIN) classification system (VIN 1–3) or as differentiated vulvar intraepithelial neoplasia (dVIN), respectively. Oral and pharyngeal SCC precursor lesions are more etiologically diverse, and the spectrum of lesions may thus be wider. No international consensus exists regarding the histological types of precursor lesions or the significance of individual types. We therefore reviewed resection specimens and preceding biopsies of 155 patients with SCC of the oral cavity and pharynx (excluding tonsils) and identified five basic patterns of SCC-associated or precursor lesions: (1) pleomorphic (22/155), (2) basaloid (5/155), (3) differentiated (63/155), (4) mixed (42/155), and (5) verrucous (12/155). Keratinization was a common but variable feature in differentiated, mixed, and verrucous

dysplasia. In 11/155 patients, no precursor lesion could be identified. Progression of isolated differentiated dysplasia (ranging from months to years) was documented in 13/155 (8 %) of patients. Our data suggest that full-thickness epithelial dysplasia of pleomorphic or basaloid type is present in <20 % of oral and pharyngeal SCC, and differentiated dysplasia is a frequent precursor or associated in situ lesion. Failure to recognize differentiated dysplasia results in the underdiagnosis of many patients at risk for invasive carcinoma. These results indicate a need to refine criteria to distinguish differentiated dysplasia from morphologically related lichenoid lesions.

**Keywords** Oropharyngeal cancer · Cancer precursor lesions · Dysplasia · Differentiated dysplasia of squamous epithelium

## Abbreviations

SCC	Squamous cell carcinoma
VIN	Vulvar intraepithelial neoplasia
dVIN	Differentiated vulvar intraepithelial neoplasia
HPV	Human papilloma virus
CIN	Cervical intraepithelial neoplasia
PeIN	Perineal intraepithelial neoplasia

R. Arsenic  
Institute of Pathology, Cantonal Hospital Aarau,  
Aarau, Switzerland

M. O. Kurrer  
University of Zurich, Zurich, Switzerland

R. Arsenic (✉)  
Institute for Pathology, University Hospital Charité, Charitéplatz 1,  
10117 Berlin, Germany  
e-mail: ruza.arsenic@charite.de

M. O. Kurrer (✉)  
Gemeinschaftspraxis für Pathologie, Cäcilienstrasse 3,  
Postfach 1520, 8032 Zurich, Switzerland  
e-mail: michael.kurrer@hin.ch

## Introduction

The grading of invasive squamous cell carcinoma (SCC) can be traced back to Broders [1], and the grading of SCC precursor lesions, to Papanicolaou [2]. Subsequently, the progression from mild to moderate to severe dysplasia in the squamocolumnar epithelial junction of the uterine cervix has been considered paradigmatic. This paradigm still influences concepts of cancer precursor lesions in various epithelia [3–5].

Historically, cervical cancer precursor lesions were graded according to the cervical intraepithelial neoplasia (CIN) system (CIN 1–3), where dysplastic changes are confined to the lower third of the epithelium in CIN 1, found in the lower two thirds of the epithelium in CIN 2, and involve the full thickness of the epithelium in CIN 3. Although later challenged by patient follow-up studies, epidemiological data were interpreted as evidence that progression from CIN 1 to invasive SCC was a stepwise process with single-step intervals of approximately 7 years. Eventually, it was recognized that this concept does not reflect biology [6]. The different grades of dysplasia are due to low- and high-risk human papillomavirus (HPV) types, which are responsible for more than 99 % of cervical dysplasia. Low-risk HPV types cause low-grade squamous intraepithelial lesions and can give rise to condylomata, whereas high-risk HPV types cause high-grade squamous intraepithelial lesions. Viral proteins E6 and E7 of the high-risk HPV types form complexes with cellular p53, resulting in p53 inactivation and the accumulation of mutations, leading to invasive SCC. The concept of stepwise progression from CIN 1 to 3 appears to represent an exception to the rule, typically reflecting an infection with both high- and low-risk HPVs [7]. Therefore, the traditional idea of morphological progression is, at least in the uterine cervix, a reflection of independent etiologies rather than a true biological progression [8–12].

In vulvar cancer, different etiologies are associated with distinct morphological features. HPV-associated carcinogenesis can be classified by using the traditional vulvar intraepithelial neoplasia (VIN) grading system (VIN 1–3), which is gradually being replaced by the low/high-grade squamous intraepithelial lesion system. Chronic inflammation-associated carcinogenesis (e.g., lichen planus or lichen sclerosus) is classified using the simplex or differentiated VIN system. In vulvar carcinogenesis, conventional high-grade dysplasia associated with high-risk HPV has been linked to higher-grade invasive SCC (G2/3), whereas inflammation-associated differentiated dysplasia most often gives rise to lower grades of invasive SCC (G1/2) [6, 13–18]. Analogous findings have been reported for penile SCC and its precursor lesions [19–24].

The recognition and grading of SCC precursor lesions of the upper aerodigestive tract is controversial [3–5, 25]. Many facets appear heavily influenced by the traditional cervical cancer precursor lesion progression paradigm, and innovation, as reflected by internationally accepted classification schemes, appears limited [26].

The field is complicated by a wider spectrum of etiological agents, namely, HPV, inflammation (e.g., oral lichen planus), smoking, alcohol consumption, and substance chewing (e.g., areca nut and betel quid) [27].

Accordingly, a wider spectrum of histological precursor lesions could be expected that do not well fit into the one-dimensional cervical cancer precursor lesion progression paradigm. Additionally, a wide spectrum of clinical lesions has been recognized, including leukoplakia, erythroplakia, lichenoid lesions, and proliferative verrucous leukoplakia, which do not correlate well with histological precursor lesions and cancer risk [28, 29].

The current grading system considers full- or near-full-thickness dysplasia with significant nuclear atypia as high grade and high risk for invasive SCC development, and non-full-thickness dysplasia with milder nuclear atypia as low risk. Non-full-thickness dysplasia can be categorized as high grade/high risk if basal/suprabasal atypia is significant [3]. Other lesions are predominantly defined by clinical features, such as proliferative verrucous leukoplakia [30] and lichenoid dysplasia [31, 32]. These defy classification within a conventional grading system and carry an ill-defined but often high risk of progression to invasive SCC.

We carried out this retrospective study of 155 patients with oral and pharyngeal SCC to obtain an unbiased overview of precursor lesions adjacent to invasive or preceding SCC. We addressed the following questions: (1) What are the relative frequencies of conventional full-thickness dysplasia versus non-full-thickness dysplasia adjacent to invasive SCC? (2) Are full-thickness dysplasia and non-full-thickness dysplasia associated with distinct carcinoma types? (3) What is the role of full-thickness dysplasia in the progression of precursor lesions to invasive SCC?

## Patients, materials, and methods

### Patient selection

We searched the database of the Institute of Pathology of the Cantonal Hospital Aarau for patients with SCC of the oral cavity and pharynx (excluding tonsils). The search covered the period from 1990 to 2009. We retrieved all excision specimens and preceding biopsies on file. Mean patient age was 59.6 years (median 59 years), and the male/female ratio was 2:1 (Table 1). We did not have anamnestic data regarding carcinogen exposure or HPV status.

### Histological review

We evaluated the excision specimens of invasive cancer for cancer grade and adjacent cancer precursor lesions. The preceding biopsies without invasive carcinoma were evaluated for carcinoma precursor lesions. We classified the carcinoma-associated or preceding lesions as full- versus non-full-thickness dysplasia. The series was reviewed three times by two independent pathologists. Invasive SCC was

**Table 1** Precursor lesions according to patient characteristics

Precursor lesion	Patient age, years			Sex		M/F ratio
	Mean	Median	SD	Men	Women	
Basaloid	59.6	59	8.4	4	1	4.0
Pleomorphic	61.5	60	11.1	14	8	1.7
Mixed	58.8	58	14.2	30	12	2.5
Differentiated	62.2	61	14.8	40	23	1.7
Verrucous	57.0	58	9.5	8	4	2.0
Total				96	48	2.0

graded according to Anneroth's multifactorial grading system [43].

### Dysplasia categories

Dysplasia was divided into five categories (Table 2, Figs. 1 and 2). Full-thickness dysplasia was divided into basaloid and pleomorphic types, both of which are considered severe dysplasia by conventional grading. Non-full-thickness dysplasia was divided into differentiated, verrucous, and a mixed form of non-full-thickness dysplasia with either isolated basal and suprabasal dysplasia with regular superficial maturation or additional superficial features of differentiated or verrucous dysplasia. Differentiated dysplasia has previously been referred to as lichenoid or simplex dysplasia, and verrucous dysplasia shares features with proliferative verrucous leukoplakia. Cases of mixed dysplasia included cases of moderate dysplasia according to the World Health Organization grading system and cases of keratinizing dysplasia.

### Time course in patients with sequential biopsies

Special attention was paid to patients who did not show invasive SCC on the initial biopsy. Review of clinical information ascertained that the specimen showing invasive carcinoma originated from the same anatomical location as the earlier biopsy.

## Results

In our retrospective series of 155 patients, we determined the number and relative frequency of each SCC precursor lesion type adjacent to or preceding invasive SCC of the oral cavity and pharynx (Table 3). Full-thickness forms of SCC precursor lesions were observed in only 17 % of cases with detectable dysplasia. Even when adding mixed dysplasia to basaloid and pleomorphic dysplasia to represent conventional forms of dysplasia, they comprised less than half of our cases (44 %). Non-full-thickness forms of dysplasia

(i.e., mixed, differentiated, and verrucous) represented more than 80 % of all dysplasia. Differentiated forms of dysplasia were identified as the sole associated cancer precursor lesion in nearly half of the cases with identifiable dysplasia. This suggests that development of invasive SCC of the oral cavity and pharynx via conventional full-thickness dysplasia represents the exception, whereas development via non-full-thickness dysplasia represents the rule.

Table 4 shows precursor lesions according to grade of invasive SCC. Full-thickness forms of dysplasia were exclusively associated with higher grades of invasive SCC, with basaloid dysplasia associated mainly with poorly differentiated (G3) SCC, and pleomorphic dysplasia associated with both G2 and G3 SCCs.

Non-full-thickness forms of dysplasia (i.e., mixed, differentiated, and verrucous) showed a heterogeneous pattern. Mixed dysplasia was associated primarily with G2 SCC, whereas differentiated and verrucous dysplasia were associated primarily with G1 and G2 SCC. This suggests that full-thickness dysplasia leads to higher-grade SCC, whereas non-full-thickness dysplasia, specifically differentiated and verrucous dysplasia, leads to lower-grade SCC.

We next evaluated the progression from dysplasia to invasive SCC in 24 patients. Most patients had invasive SCC on the initial biopsy. Figure 3 shows only those patients who did not show invasive SCC on their initial biopsy. Of these 24 patients, four had clinically obvious malignant lesions and underwent a second biopsy within weeks. Twenty patients had initial diagnoses including hyperplasia, inflammation, and mild/moderate dysplasia and underwent additional biopsies at variable intervals. The initial biopsy was used to categorize precursor lesions. In accordance with the study design, all patients eventually developed invasive SCC within the time range shown in Fig. 3.

In all but five cases, the category of dysplasia adjacent to the invasive carcinoma was identical to the dysplasia category on the first biopsy specimen. In one case of mixed dysplasia on initial biopsy, the next excision specimen with invasive SCC showed adjacent pleomorphic dysplasia. In another case of mixed dysplasia, the excision specimen 2 years later showed both mixed and verrucous dysplasia.

**Table 2** Features of squamous cell carcinoma precursor lesions

	Compartment/epithelial layer			
	Superficial maturation	Basal	Suprabasal	Superficial
Basaloid	None	Densely packed basaloid cells in all layers, with their long axis perpendicular to the epithelial surface, scant cytoplasm, hyperchromatic ovoid to elongated nuclei, coarse chromatin, no or indistinct nucleoli		Keratinization
Pleomorphic	Minimal	Pleomorphic cells, variation in internuclear spacing (i.e., variable cytoplasm), nuclear orientation (i.e., polarity), size, shape, and membrane thickness, chromatin coarseness, nucleolar size, shape, distribution, and number. Atypical mitoses could often be found but were not required		Typically none or minimal
Mixed	Distinct	Similar to “pleomorphic,” <i>discernable at low power magnification</i>	Variable, either similar to pleomorphic, “differentiated,” “verrucous,” or regular squamous mucosa	Often present
Differentiated	Yes	<i>Distinct clustering of often small basal cells, with small nuclei, either hyperchromatic or with open chromatin with small but distinct nucleoli, variable nuclear atypia</i>	Large cells, abundant eosinophilic cytoplasm, distinct desmosomes, distinctly large nuclei with open chromatin with distinct large nucleoli, <i>nuclear atypia with variable binucleation, variation in nuclear shape, membrane thickness, chromatin structure, nucleolar size, shape, distribution, and number. Atypical mitosis and dyskeratosis could be found but were not required</i>	Often minimal changes of verrucous
Verrucous	Yes	No or minimal atypia	At most minimal changes of differentiated	Striking expansion of cells with moderate to abundant pale eosinophilic cytoplasm and nuclei with irregular thin membrane with membrane folding
				Often present and striking





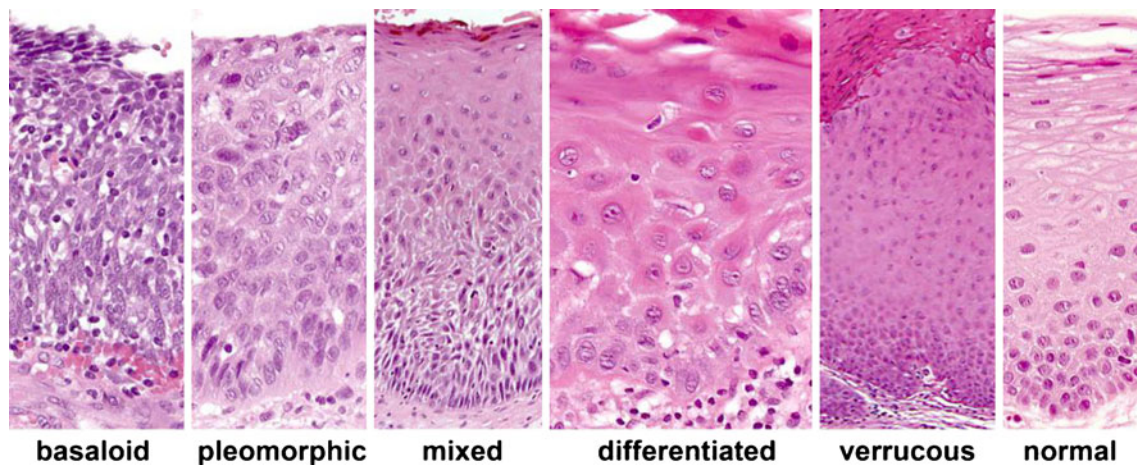

**Fig. 1** Representative examples of squamous cell carcinoma precursor lesions

In two cases of differentiated dysplasia, the excision specimen obtained years later showed both differentiated and verrucous dysplasia. In one case of differentiated dysplasia, the precursor lesion shifted or progressed to mixed dysplasia. This suggests that dysplasia tends to remain in the same category over time rather than progress from one category to another. Specifically, there is no evidence for progression from non-full- to full-thickness dysplasia in the development of invasive SCC. Table 4 shows that verrucous and differentiated dysplasia tended to develop into lower-grade (G1 and G2) invasive SCC, mixed dysplasia into G2 SCC, and pleomorphic and basaloid dysplasia into both G2 and G3 SCCs, even if detection or development of invasive SCC was delayed after the initial biopsy.

## Discussion

We analyzed a series of 155 patients with invasive SCC of the oral cavity and pharynx to evaluate associated adjacent or preceding cancer precursor lesions. We categorized precursor lesions into five different groups rather than grades of dysplasia. Grading can be applied within individual categories, each category with its own cytological and architectural grading criteria. A precedent for this can be found in data on the oral cavity and squamous epithelia of the penile and vulvar mucosa [19, 21, 23, 24], encompassing the conventional VIN/penile intraepithelial neoplasia (PeIN) and differentiated VIN/differentiated PeIN paradigms, and in colorectal cancer, in which sessile serrated adenomas have

**Fig. 2** Microphotographs of different features of dysplasia. **a–c** Examples of cellular features of the superficial compartment in verrucous dysplasia; **d–f** examples of cellular features of the suprabasal compartment in differentiated dysplasia, showing atypical mitosis (**d**), nuclear and nucleolar atypia with irregularities in number, shape, size, and distribution (**e**), as well as dyskeratosis; **g–i** examples of basal cell atypia with hyperchromasia and smaller size or variability in size as well as nuclear and nucleolar irregularities with clustering of basal cells; **j, k** examples of differentiated dysplasia to show that they could both be found in thin and thick hyperplastic epithelias



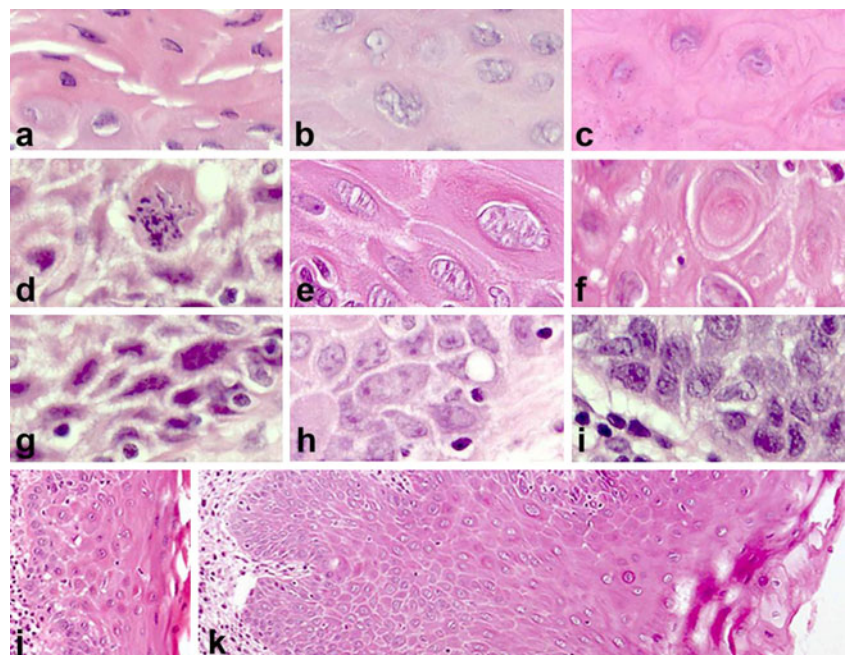

**Table 3** Absolute and relative frequencies of invasive squamous cell carcinoma (SCC) associated and preceding lesions among our cohort of 155 patients

	Category of SCC precursor lesion					
	Basaloid	Pleomorphic	Mixed	Differentiated	Verrucous	None
Number of patients	5	22	42	63	12	11
Percentage of cases with dysplasia (%)	3	15	29	44	8	–
Percentage of total (%)	3	14	27	41	8	7

recently been separated from the traditional adenomatous pathway [33]. In both organ systems, grading criteria are specific to the individual morphological pathways.

The Japanese Society of Oral Pathology (JSOP) advocates a system with three categories (i.e., basaloid, differentiated, and mixed), which is similar to our system [26, 29]. In contrast to the JSOP system, we divided full-thickness dysplasia into basaloid and pleomorphic types, which we hypothesize to have distinct etiologies and molecular carcinogenic pathways [34]. In a recent study, the spectrum of mixed and differentiated dysplasia was addressed by Kobayashi et al. [35] and referred to as orthokeratotic dysplasia. We chose to separate differentiated dysplasia from verrucous dysplasia, which is known as proliferative verrucous leukoplakia [30, 36, 37] but has also been referred to as verrucous hyperplasia [38–40]. Within penile and vulvar squamous epithelia, the separation of differentiated dysplasia (including warty or verrucous forms) from basaloid or pleomorphic dysplasia is well established.

In contrast to Chaux et al. [24], we categorized cases with striking basal and/or suprabasal atypia apparent at low magnification as mixed dysplasia, reserving the categories of differentiated and warty/verrucous dysplasia to cases with more subtle and/or suprabasal atypia, most of which are easily detected at higher magnification.

van de Nieuwenhof [15] recognized differentiated dysplasia in vulvar squamous epithelium by the presence of

elongated rete ridges with anastomosis, a disorderly basal cell layer with dyskeratosis, parakeratosis, prominent nucleoli, and atypical mitoses. We recognized a disordered basal cell layer or basal layer atypia in the presence of distinct clustering of three to five often small basal cells with small nuclei, either hyperchromatic or with open chromatin and small but distinct nucleoli. Unlike van de Nieuwenhof, we required distinct changes in the suprabasal cell layer, with large cells containing abundant eosinophilic cytoplasm, distinct desmosomes, large nuclei with open chromatin and large prominent nucleoli, nuclear atypia with variable binucleation, and variation in nuclear shape, membrane thickness, chromatin structure, nucleolar size, shape, distribution, and number. Atypical mitosis and dyskeratosis were sometimes observed but not required for diagnosis.

The criteria for the differentiated dysplasia referred to by Kobayashi et al. [35] as orthokeratotic dysplasia included “disturbed basal cell alignment, conspicuous pleomorphic, or atypical cellular features,” and “atypical cells with bizarre nuclei were occasionally scattered in the lower prickle cell layer.” We extended these criteria to include the distinct clustering of (often small) basal cells.

Our data show that conventional full-thickness dysplasia represents the exception in oral and pharyngeal SCC development, and non-full-thickness dysplasia (including mixed, differentiated, and verrucous forms) represent the rule. This is consistent with penile and vulvar carcinogenesis, in which differentiated dysplasia represent approximately half of cancer precursor lesions [19, 41]. Similarly, the JSOP reported that most premalignant lesions of the oral mucosa show superficial maturation and differentiation [26], and Kobayashi et al. [35] reported orthokeratotic dysplasia (i.e., mixed and differentiated dysplasia) in approximately one third of the oral leukoplakia-type SCC cases assessed. In our study, basaloid dysplasia was uncommon. We attribute this result to our exclusion of tonsils, where basaloid carcinomas predominate.

In our series, conventional full-thickness dysplasia is associated with higher-grade SCC, whereas non-full-thickness dysplasia is associated with lower-grade SCC. This is similar to penile and vulvar carcinogenesis, in which differentiated dysplasia are typically associated with well-differentiated

**Table 4** Number of precursor lesions according to squamous cell carcinoma (SCC) grade

Precursor lesion	Invasive SCC		
	G1	G2	G3
None	3	7	1
Basaloid	0	1	4
Pleomorphic	0	12	10
Mixed	6	29	7
Differentiated	37	23	3
Verrucous	6	5	1
Total	52	77	26

**Fig. 3** Time line for the progression of the distinct forms of dysplasia to invasive squamous cell carcinoma in the subset of 24 of our 155 patients, not showing invasive squamous cell carcinoma on the first biopsy specimen (basaloid,  $n=1$ ; pleomorphic,  $n=3$ ; mixed,  $n=5$ ; differentiated,  $n=13$ ; verrucous;  $n=2$ ). Each case of later invasive squamous cell carcinoma is identified in the figure by its grade (G1, G2, or G3). Cases are placed on the time line corresponding to the relevant dysplasia category to show the time interval in months between the first biopsy and eventual tissue diagnosis of invasive squamous cell carcinoma on repeat biopsy or excision. In most cases, the category of dysplasia adjacent to the invasive carcinoma was identical to the category observed in the first biopsy specimen. In cases, where the category of dysplasia adjacent to the invasive carcinoma differed from the category retained on the first biopsy specimen, this latter category of dysplasia is indicated by a foot note



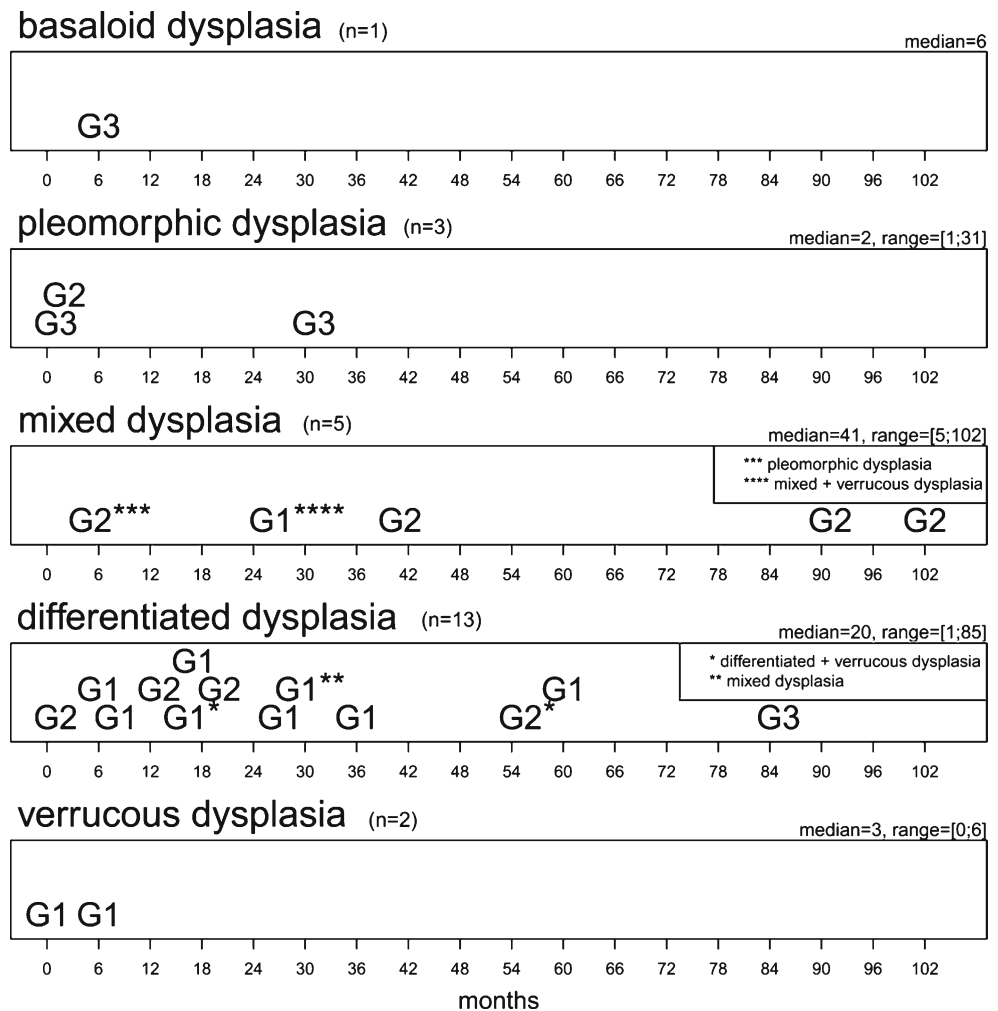

carcinomas [6, 13–18]. Similarly, in penile and vulvar carcinogenesis, conventional high-grade dysplasia has no role in well-differentiated invasive SCC [19–22, 24].

We acknowledge that the categories used in this study and those described by others [19] were defined within a morphological continuum. However, we hypothesize that different categories may be associated with distinct etiologies and molecular pathways [19, 21, 22, 24, 42], and it is likely that carcinogenesis is caused by more than one carcinogen and involves more than one pathway. Our results indicate that regardless of the carcinogen and molecular pathway involved, the associated morphological changes and dysplasia category tend to remain stable over time. When sequential biopsies were available over longer periods of time, the initial biopsies showed precursor categories that were almost always identical to the precursor lesion found adjacent to the invasive carcinoma. This supports the concept that morphological findings in dysplasia primarily relate to dysplasia categories, rather than dysplasia grades.

We recruited our patients by searching the pathology database for invasive SCC. Therefore, patients with dysplasia on biopsy and subsequent complete excision were not

included in this study because they would not have developed invasive SCC. For this reason, our study cannot estimate the relative proportion of each dysplasia category in all patients but focuses on dysplasia categories in cases that progressed to invasive SCC. Our findings are consistent with a previous report [26].

Likewise, our study does not provide definitive data on the dynamics (likelihood and time course) of progression of non-full-thickness dysplasia, specifically differentiated dysplasia, to invasive carcinoma. The JSOP [26, 29] suggests that differentiated dysplasia progress to invasive carcinoma within 5 years, whereas conventional dysplasia progress within 6 months. This is in line with our data showing that isolated pleomorphic and basaloid dysplasia typically progressed to invasive carcinoma within 6 months, whereas mixed and differentiated categories progressed to invasive carcinoma over longer intervals ( $\geq 8$  years), with most progressing within 3 years. The more rapid progression of verrucous precursor lesions supports their relationship to proliferative verrucous leukoplakia.

We did not address the morphological criteria used to distinguish differentiated forms of dysplasia from changes



observed in reactive lesions, such as lichen planus and regenerative squamous epithelium. Instead, we applied criteria used in our daily practice and influenced by the literature on penile and vulvar neoplasia [6, 8, 11, 13, 14, 17–20]. However, under study conditions, these morphological changes may also represent a continuum, as both lichen planus and chronic regeneration can eventually lead to dysplasia and invasive carcinoma. Until further study, it may be better to limit definitive diagnoses of differentiated forms of dysplasia to cases that do not show significant interface inflammation or causes of regenerative response such as ulceration, chronic trauma, or fungal infection. Alternatively, the criteria for diagnosing differentiated forms of dysplasia may need to be applied stringently.

Nevertheless, we feel confident that the criteria of significant basal cell atypia for mixed dysplasia, basal cell clustering and suprabasal atypia in differentiated dysplasia, and shriveled nuclei in a hyperplastic superficial layer for verrucous dysplasia can provide relevant clinical information. Clinically suspicious lesions that later progress to invasive carcinoma typically show changes that we and others [15, 22] have variably referred to as differentiated forms of dysplasia, simplex dysplasia, or lichenoid dysplasia. The data should thus sensitize both clinicians and pathologists to the relevance of differentiated forms of dysplasia in general and to subtler forms detectable only at high magnification using cytological criteria.

Finally, our data support a conceptual shift, previously suggested by others [14, 26, 42], away from primary dysplasia grades to SCC precursor categories that may be associated with specific but overlapping carcinogenic and molecular pathways. We hope that this shift will help to overcome the dissatisfaction [3, 4] with the current classification systems of SCC precursor lesions of the oral cavity and pharynx.

**Acknowledgments** We thank Prof. Dr. Manfred Dietel and Dr. Anja Schmitt for their critical reading of the manuscript.

**Conflict of interest** The authors declare that they have no conflict of interest.

## References

1. Broders AC (1920) Squamous-cell epithelioma of the lip: a study of five hundred and thirty-seven cases. *JAMA* 74:656–664
2. Papanicolaou GN, Traut HF (1997) The diagnostic value of vaginal smears in carcinoma of the uterus. 1941. *Arch Pathol Lab Med* 121:211–224
3. Warnakulasuriya S, Reibel J, Bouquot J, Dabelsteen E (2008) Oral epithelial dysplasia classification systems: predictive value, utility, weaknesses and scope for improvement. *J Oral Pathol Med* 37:127–133
4. Fleskens S, Slootweg P (2009) Grading systems in head and neck dysplasia: their prognostic value, weaknesses and utility. *Head Neck Oncol* 1:11
5. Bouquot JE, Speight PM et al (2006) Epithelial dysplasia of the oral mucosa—diagnostic problems and prognostic features. *Curr Diagn Pathol* 12:11–21
6. Pinto AP, Crum CP (2000) Natural history of cervical neoplasia: defining progression and its consequence. *Clin Obstet Gynecol* 43:352–362
7. Chen EY, Tran A, Raho CJ et al (2010) Histological ‘progression’ from low (LSIL) to high (HSIL) squamous intraepithelial lesion is an uncommon event and an indication for quality assurance review. *Mod Pathol* 23:1045–1051
8. Ostor AG (1993) Natural history of cervical intraepithelial neoplasia: a critical review. *Int J Gynecol Pathol* 12:186–192
9. Ibeanu OA (2011) Molecular pathogenesis of cervical cancer. *Cancer Biol Ther* 11:295–306
10. Gravitt PE (2011) The known unknowns of HPV natural history. *J Clin Invest* 121:4593–4599
11. Crum CP, McLachlin CM (1995) Cervical intraepithelial neoplasia. *J Cell Biochem Suppl* 23:71–79
12. Bamford PN, Beilby JO, Steele SJ, Vlies R (1983) The natural history of cervical intraepithelial neoplasia as determined by cytology and colposcopic biopsy. *Acta Cytol* 27:482–484
13. Yang B, Hart WR (2000) Vulvar intraepithelial neoplasia of the simplex (differentiated) type: a clinicopathologic study including analysis of HPV and p53 expression. *Am J Surg Pathol* 24:429–441
14. van der Avoort IA, Shirango H, Hoevenaars BE et al (2006) Vulvar squamous cell carcinoma is a multifactorial disease following two separate and independent pathways. *Int J Gynecol Pathol* 25:22–29
15. van de Nieuwenhof HP, Bulten J et al (2011) Differentiated vulvar intraepithelial neoplasia is often found in lesions, previously diagnosed as lichen sclerosus, which have progressed to vulvar squamous cell carcinoma. *Mod Pathol* 24:297–305
16. Nascimento AF, Granter SR, Cviko A et al (2004) Vulvar acanthosis with altered differentiation: a precursor to verrucous carcinoma? *Am J Surg Pathol* 28:638–643
17. Medeiros F, Nascimento AF, Crum CP et al (2005) Early vulvar squamous neoplasia: advances in classification, diagnosis, and differential diagnosis. *Adv Anat Pathol* 12:20–26
18. Kokka F, Singh N, Farugi A et al (2011) Is differentiated vulvar intraepithelial neoplasia the precursor lesion of human papillomavirus-negative vulvar squamous cell carcinoma? *Int J Gynecol Cancer* 21:1297–1305
19. Velazquez EF, Chaux A, Cubilla AL (2012) Histologic classification of penile intraepithelial neoplasia. *Semin Diagn Pathol* 29:96–102
20. Soskin A, Vieillefond A, Carlotti A et al (2012) Warty/basaloid penile intraepithelial neoplasia is more prevalent than differentiated penile intraepithelial neoplasia in nonendemic regions for penile cancer when compared with endemic areas: a comparative study between pathologic series from Paris and Paraguay. *Hum Pathol* 43:190–196
21. Renaud-Vilmer C, Cavelier-Balloy B et al (2009) Analysis of alterations adjacent to invasive squamous cell carcinoma of the penis and their relationship with associated carcinoma. *J Am Acad Dermatol* 62:284–290
22. Oertell J, Caballero C, Iglesias M et al (2011) Differentiated precursor lesions and low-grade variants of squamous cell carcinomas are frequent findings in foreskins of patients from a region of high penile cancer incidence. *Histopathology* 58:925–933
23. Chaux A, Cubilla AL (2012) Diagnostic problems in precancerous lesions and invasive carcinomas of the penis. *Semin Diagn Pathol* 29(2):72–82

24. Chaux A, Velazquez EF et al (2012) Distribution and characterization of subtypes of penile intraepithelial neoplasia and their association with invasive carcinomas: a pathological study of 139 lesions in 121 patients. *Hum Pathol* 43:1020–1027
25. Fleskens SA, Bergshoeff VE, Voogd AC et al (2011) Interobserver variability of laryngeal mucosal premalignant lesions: a histopathological evaluation. *Mod Pathol* 24:892–898
26. Izumo T (2011) Oral premalignant lesions: from the pathological viewpoint. *Int J Clin Oncol* 16:15–26
27. van der Waal I (2009) Potentially malignant disorders of the oral and oropharyngeal mucosa; terminology, classification and present concepts of management. *Oral Oncol* 45:317–323
28. Ferlito A, Devaney KO, Woolgar JA et al (2012) Squamous epithelial changes of the larynx: diagnosis and therapy. *Head Neck* 34:1810–1816
29. Amagasa T, Yamashiro M, Uzawa N (2011) Oral premalignant lesions: from a clinical perspective. *Int J Clin Oncol* 16:5–14
30. Bagan J, Scully C, Jimenez Y, Martorell M (2010) Proliferative verrucous leukoplakia: a concise update. *Oral Dis* 16:328–332
31. van der Meij EH, Mast H, van der Waal I (2007) The possible premalignant character of oral lichen planus and oral lichenoid lesions: a prospective five-year follow-up study of 192 patients. *Oral Oncol* 43:742–748
32. Gonzalez-Moles MA, Scully C, Gil-Montoya JA (2008) Oral lichen planus: controversies surrounding malignant transformation. *Oral Dis* 14:229–243
33. Torlakovic EE, Gomez JD et al (2008) Sessile serrated adenoma (SSA) vs. traditional serrated adenoma (TSA). *Am J Surg Pathol* 32:21–29
34. Chernock RD, Lewis JS Jr, Zhang Q et al (2010) Human papillomavirus-positive basaloid squamous cell carcinomas of the upper aerodigestive tract: a distinct clinicopathologic and molecular subtype of basaloid squamous cell carcinoma. *Hum Pathol* 41:1016–1023
35. Kobayashi T, Maruyama S, Abe T et al (2012) Keratin 10-positive orthokeratotic dysplasia: a new leukoplakia-type precancerous entity of the oral mucosa. *Histopathology* 61:910–920
36. van der Waal I, Reichart PA (2008) Oral proliferative verrucous leukoplakia revisited. *Oral Oncol* 44:719–721
37. Batsakis JG, Suarez P, el-Naggar AK (1999) Proliferative verrucous leukoplakia and its related lesions. *Oral Oncol* 35:354–359
38. Zhu LK, Ding YW, Liu W et al (2012) A clinicopathological study on verrucous hyperplasia and verrucous carcinoma of the oral mucosa. *J Oral Pathol Med* 41:131–135
39. Wang YP, Chen HM, Kuo RC et al (2009) Oral verrucous hyperplasia: histologic classification, prognosis, and clinical implications. *J Oral Pathol Med* 38:651–656
40. Shear M, Pindborg JJ (1980) Verrucous hyperplasia of the oral mucosa. *Cancer* 46:1855–1862
41. Chiesa-Vottero A, Dvoretzky PM, Hart WR (2006) Histopathologic study of thin vulvar squamous cell carcinomas and associated cutaneous lesions: a correlative study of 48 tumors in 44 patients with analysis of adjacent vulvar intraepithelial neoplasia types and lichen sclerosis. *Am J Surg Pathol* 30:310–318
42. Pinto AP, Lin MC, Sheets EE et al (2000) Allelic imbalance in lichen sclerosis, hyperplasia, and intraepithelial neoplasia of the vulva. *Gynecol Oncol* 77:171–176
43. Anneroth G, Hansen LS (1984) A methodologic study of histologic classification and grading of malignancy in oral squamous cell carcinoma. *Scand J Dent Res* 92:448–468