



**University of  
Zurich**<sup>UZH</sup>

**Zurich Open Repository and  
Archive**

University of Zurich  
University Library  
Strickhofstrasse 39  
CH-8057 Zurich  
[www.zora.uzh.ch](http://www.zora.uzh.ch)

---

Year: 2004

---

## **Transvenous Biopsy of Cavo-Atrial Tumors with the Quick-Core Needle**

Hechelhammer, Lukas ; Schertler, Thomas ; Seebach, Jörg D ; Kurrer, Michael O ; Marincek, Borut ; Pfammatter, Thomas

**Abstract:** A variant application of the renal Quick-Core needle in 3 patients with cavo-atrial tumors is reported. In all 3 patients either a transjugular or transfemoral venous biopsy approach with this device yielded sufficient tissue for histological diagnosis at the first attempt. Bioptic diagnoses were confirmed either by surgery or radiological and clinical response to a specific chemotherapy. There were no procedure-related complications

DOI: <https://doi.org/10.1007/s00270-003-0142-6>

Posted at the Zurich Open Repository and Archive, University of Zurich

ZORA URL: <https://doi.org/10.5167/uzh-156243>

Journal Article

Published Version

Originally published at:

Hechelhammer, Lukas; Schertler, Thomas; Seebach, Jörg D; Kurrer, Michael O; Marincek, Borut; Pfammatter, Thomas (2004). Transvenous Biopsy of Cavo-Atrial Tumors with the Quick-Core Needle. Cardiovascular and Interventional Radiology, 27(3):251-253.

DOI: <https://doi.org/10.1007/s00270-003-0142-6>

## TECHNICAL NOTES

# Transvenous Biopsy of Cavo-Atrial Tumors with the Quick-Core Needle

Lukas Hechelhammer,<sup>1</sup> Thomas Schertler,<sup>1</sup> Jörg D. Seebach,<sup>2</sup> Michael O. Kurrer,<sup>3</sup> Borut Marincek,<sup>1</sup> Thomas Pfammatter<sup>1</sup>

<sup>1</sup>Institute of Diagnostic Radiology, University Hospital, Zürich, Switzerland

<sup>2</sup>Department of Internal Medicine, University Hospital, Zürich, Switzerland

<sup>3</sup>Institute of Diagnostic Pathology, University Hospital, Zürich, Switzerland

## Abstract

A variant application of the renal Quick-Core needle in 3 patients with cavo-atrial tumors is reported. In all 3 patients either a transjugular or transfemoral venous biopsy approach with this device yielded sufficient tissue for histological diagnosis at the first attempt. Bioptic diagnoses were confirmed either by surgery or radiological and clinical response to a specific chemotherapy. There were no procedure-related complications.

**Key words:** Cavo-atrial tumor—Transvenous biopsy—Quick-Core needle

The differential diagnosis of masses extending from the superior or inferior vena cava to the right atrium or vice versa includes benign conditions such as thrombus or myxoma as well as primary or secondary malignant neoplasms of the vena cava or the heart [1]. Although CT- or MR-imaging and echocardiography provide accurate assessment of the size, location and point of attachment of these tumors, tissue characterization is not possible [2, 3]. Therefore, a variety of transluminal techniques such as forceps biopsy [4, 5], brushing [6], aspiration [7, 8] or scoop biopsy [9] have been utilized to obtain tissue for histological or cytological examination of cavo-atrial tumors. However, there are several known causes of erroneous or non-diagnostic samplings associated with some of these techniques including superficial apposition clots, low cellularity of the lesion or crushing artefacts.

A high diagnostic yield combined with a low complication rate has been repeatedly reported for transjugular liver or kidney biopsies using a specifically designed automated tru-cut needle (Quick-Core Liver or Kidney Access and Biopsy Set, Cook Europe, Bjæverskov, Denmark) [10–13].

Biopsy with this device achieved a high diagnostic yield due to better tissue penetration and an excellent specimen quality. Accordingly, we used the same transvenous Quick-Core needle to establish a diagnosis in 3 patients with cavo-atrial tumors. Bioptic diagnoses

were confirmed by surgery in 2 patients and by the response to a specific chemotherapy in the third patient.

## Case 1

A 76-year-old woman with a history of an intraocular B-cell-lymphoma presented with a 2-month history of night sweat, loss of appetite and weakness. The chest CT showed a mass within the superior vena cava and the right atrial cavity (Fig. 1). To exclude a secondary neoplasm, a biopsy was performed. After local anesthesia, the right internal jugular vein was punctured and a 9-French sheath was introduced. A superior cavogram was obtained with a pigtail catheter in two planes to guide fluoroscopy-guided biopsy using soft tissue and bony landmarks. The next steps of the procedure were the same for all patients. The diagnostic pigtail catheter was removed over a 0.035" stiff guidewire (Amplatz stiff wire guide). Then, the angled 14-gauge metallic guiding cannula was assembled with the 7-French outer protection sheath of the biopsy set and introduced over the guidewire. After bringing the sheathed cannula into the desired position, the guidewire was withdrawn. The final location was fluoroscopically confirmed by contrast injection through the cannula. Finally, the transjugular renal Quick-Core needle (Cook Europe, Bjæverskov, Denmark), which is a 19-gauge, blunt-tipped tru-cut needle with a 2 cm throw length, was advanced through the cannula. In this case, two passes were performed, obtaining 3 tissue cores with a maximal length of 11 mm. The histology confirmed a relapse of the non-Hodgkin's lymphoma. Chemotherapy with cyclophosphamid, vincristin, doxorubicin and prednisolone was started, leading to rapid clinical and radiological improvement.

## Case 2

A 51-year-old woman with a history of a breast carcinoma and left nephrectomy for trauma presented with retrosternal pressure lasting for one year. After cardiac causes were ruled out, a chest CT was performed to exclude pulmonary embolism. Surprisingly, a mass expanding from the hepatic vena cava segment to the right atrium was found but no evidence of pulmonary emboli. Gadolinium-enhanced magnetic resonance imaging showed a lobular tumor which seemed to either infiltrate locally or originate from the dorsal caval wall at the level of the uncinate process of the pancreas. To plan further treatment, a transvenous biopsy was performed.

Right transfemoral venous access was chosen, as we felt the attachment point was next to the pancreas, in order to reduce tumor manipulation and avoid biopsy of a possible apposition clot. After local anesthesia, a 9-French sheath was introduced, a 5-French pigtail catheter was advanced into the inferior vena cava and a digital subtraction cavography was performed in 2 planes. Attention was paid to obtain also the intravenous digital subtraction



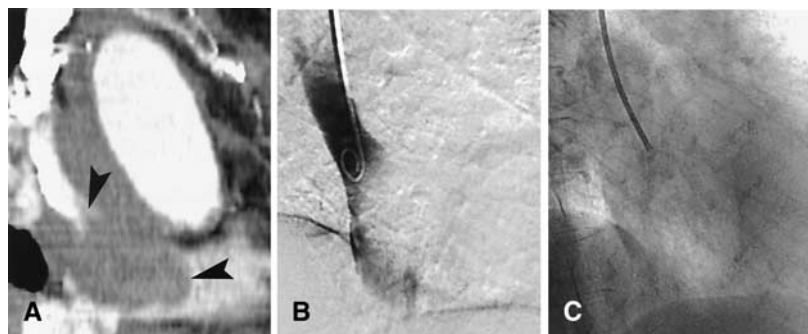

**Fig. 1.** Case 1. Sagittal reconstruction of the cardiac multidetector-row CT showing mass protruding into the right atrial cavity (arrowheads) **(A)**. Corresponding venogram with a pigtail catheter in the superior vena cava **(B)**. Transjugular biopsy guiding cannula directed anteriorly towards the mass **(C)**. Histology revealed non-Hodgkin's lymphoma.



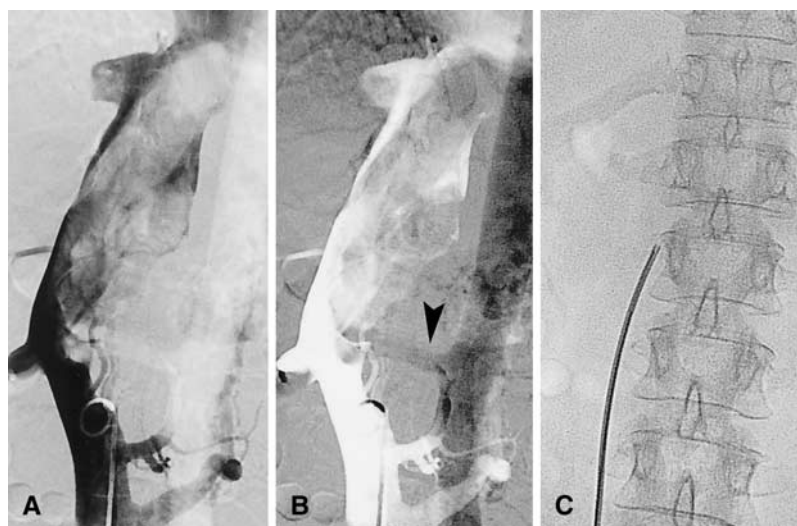

**Fig. 2.** Case 2. Digital subtraction cavogram demonstrates expansile filling defect in the suprarenal segment **(A)**. In the late phase the aorta and right renal artery (arrowhead) are opacified. The left kidney had been removed years before because of trauma **(B)**. Transfemorally inserted 14-gauge angulated stiffening cannula providing directional control. The coaxially passed Quick-Core needle is not seen **(C)**. Histology revealed highly differentiated leiomyosarcoma.



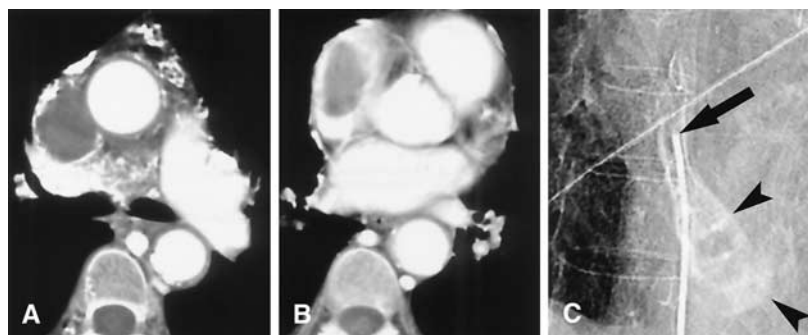

**Fig. 3.** Case 3. Transversal CT scan at the aortic root showing an occlusion of the superior vena cava **(A)**. The homogeneous nonenhancing mass extends into the right atrium **(B)**. Cine-spot-image after atriography with intracavitary floating mass (arrowheads) and tip of transfemorally inserted biopsy cannula at the attachment of the mass (arrow) **(C)**. Histology revealed adenocarcinoma.

arteriogram for renal artery localization in order to avoid inadvertent renal arterial puncture (Fig. 2). The cavogram showed filling defects beginning at the level of the right renal vein reaching into the right atrium. Under fluoroscopic guidance the renal Quick-Core needle was easily steered transfemorally to the tumor, using bony landmarks and contrast. Three passes were performed, yielding tissue cores with a maximal length of 8 mm. Histological examination of the biopsy revealed a highly differentiated leiomyosarcoma. A diagnosis which was confirmed histologically after resection of the tumor.

### Case 3

A 75-year-old woman presented with a 8-month history of dyspnea and signs of a superior vena cava syndrome. CT scanning demonstrated an occlusive tumor in the superior vena cava in continuity with a right atrial

intracavitary mass and evidence of acute pulmonary embolism. The echocardiographical findings were atypical for an atrial myxoma leading to superior caval thrombosis, therefore a preoperative biopsy was requested.

As both innominate veins were occluded, a transfemoral route was selected. The right atriogram showed a lobular spherical mass attached to the mouth of the superior vena cava. Visualization of the mass under fluoroscopy was facilitated by the pooling of the contrast agent in the corrugated tumor surface (Fig. 3). Using a hepatic 18-gauge Quick Core needle, two passes were performed. After removal the Quick Core Needle was replaced by an endomyocardial biopsy forceps (5.5 Fr, Cordis, Miami, FL, USA) and 2 additional biopsy specimens were obtained. The Quick-Core-specimen had a maximal length of 12 mm whereas the forceps specimen was only 3 mm in the biggest dimension. In contrast to the forceps specimen showing fibrin with a few dispersed cells of an adenocarcinoma,

in the tru-cut biopsy specimen cardiac myocytes with bands of loose connective tissue were also visible by light microscopy. A day after the procedure the patient complained of right shoulder pain and paresis of the right arm and a destructive process in the fifth cervical vertebral body with compression of the medulla was demonstrated by a CT of the neck. A surgical resection of the cavo-atrial tumor and the cervical metastasis was performed, and, the operative specimen confirmed the diagnosis of an adenocarcinoma.

The patient died 3 weeks later, and postmortem examination revealed a 0.4 cm pancreatic adenocarcinoma which most likely represented the origin of the metastatic disease.

The coagulation parameters for all 3 patients were within normal limits. There were no biopsy-related complications immediately after the procedure and during the following time of hospital stay. The Institutional Review Board did not require approval for the procedure.

## Discussion

High diagnostic yield, ease of the procedure, cost-effectiveness and safety are important determinants of any biopsy technique. Although cavo-atrial tumors are rare, a variety of biopsy techniques ranging from percutaneous CT-guided fine needle aspiration to more complex procedures such as transesophageal echocardiographically-guided transfemoral forceps biopsy have been described [8, 14]. As the pertinent literature consists mostly of case reports, no conclusion can be drawn regarding the technique that should be chosen for cavo-atrial tumors. Moreover, as these tumors are often coated with appositional clots, a false-positive diagnosis of thrombus may mask an underlying malignant tumor [6, 9, 15, 16].

To our knowledge, transcaval biopsy of an inferior vena caval tumor was first reported in 1972 using a gastroscopic biopsy forceps [4]. A complication rate of 6% and a mortality rate of 0.3% has been reported for transvenous right ventricular endomyocardial forceps biopsy in a large series of patients with cardiomyopathy [17]. Myocardial perforation resulting in tamponade was the cause of biopsy-related death in 2 cases. Therefore, procedures yielding even larger samples such as the Quick-Core needle require good steerability to minimize complications due to unintentional perforation of the vena cava or the right atrium. Successful transjugular Quick-Core biopsy of an inferior vena caval tumor has been described in a single case [18]. In our experience the Quick-Core needle could be directed equally well from a jugular or femoral venous access towards the desired cavo-atrial biopsy site. The angulation of the tru-cut needle can be modified by bending or straightening the metallic guiding cannula. The modifications made by the manufacturer to adapt the liver system for renal biopsies (19-gauge, blunt-tip) may further reduce possible complications.

A small risk of tumor cell seeding is inherent to any tumor manipulation including biopsies. However, as tissue specimens are encapsulated at withdrawal the probability of tissue embolization might even be lower using the Quick-Core needle in comparison to forceps-assisted procedures.

The biopsies obtained with the Quick-Core needle reported here in 3 cases of cavo-atrial tumors contained sufficient tissue for histological diagnosis at the first attempt. Consequently thoracotomy, which hitherto was performed for diagnosis of cardiac non-Hodgkin's lymphoma, could have been avoided in case 1 [19]. Further, retrospectively, thoracotomy should also have been deferred in the patient with metastatic adenocarcinoma of unknown

origin (Case 3) in the light of the transvenous Quick-Core biopsy result.

In conclusion, there were no biopsy-related complications in 3 consecutive cases of cavo-atrial tumors of unknown origin. The histological results of the biopsies were essential to the establishment of a diagnosis and influenced treatment. Therefore, our limited experience suggests that transfemoral or transjugular biopsies using a Quick-Core needle represent a safe, expeditious and reliable sampling procedure for cavo-atrial tumors.

## References

- Burke A, Virmani R (1996) Tumors of the heart and great vessels. In: Atlas of tumor pathology, 3rd series, fasc 16. Washington DC. Armed Forces Institute of Pathology 1–11, 221–223
- Grebenc ML, Rosado-de-Christenson ML, Green CE, et al. (2002) Cardiac myxoma: imaging features in 83 patients. *Radiographics* 22(3): 673–689
- Blum U, Wildanger G, Windfuhr M, et al. (1995) Preoperative CT and MR imaging of inferior vena cava leiomyosarcoma. *Eur J Radiol* 20(1):23–27
- Robins JM, Bookstein JJ (1972) Percutaneous transcaval biopsy technique in the evaluation of inferior vena cava occlusion. *Radiology* 105(2):451–452
- Adachi K, Tanaka H, Toshima H, et al. (1988) Right atrial angiosarcoma diagnosed by cardiac biopsy. *Am Heart J* 115(2):482–485
- Mills SR, Doppman JL, Head GL, et al. (1978) Transcatheter brush biopsy of intravenous tumor thrombi. *Radiology* 127(3):667–670
- Wendth AJ Jr., Garlick WB, Pantoja GE, et al. (1976) Transcatheter biopsy of renal carcinoma invading the inferior vena cava. *J Urol* 115(3):331–332
- Moriarty AT, Nelson WA, McGahey B (1990) Fine needle aspiration of rhabdomyosarcoma of the heart. Light and electron microscopic findings and histologic correlation. *Acta Cytol* 34(1):74–78
- Kishi K, Sonomura T, Terada M, et al. (1997) Scoop biopsy of intracaval tumor thrombi: a preliminary report of a minimally invasive technique to obtain large samples. *Eur J Radiol* 24(3):263–268
- Little AF, Zajko AB, Orons PD (1996) Transjugular liver biopsy: a prospective study in 43 patients with the Quick-Core biopsy needle. *J Vasc Interv Radiol* 7(1):127–131
- Banares R, Alonso S, Catalina MV, et al. (2001) Randomized controlled trial of aspiration needle versus automated biopsy device for transjugular liver biopsy. *J Vasc Interv Radiol* 12(5):583–587
- Cluzel P, Martinez F, Bellin MF, et al. (2000) Transjugular versus percutaneous renal biopsy for the diagnosis of parenchymal disease: comparison of sampling effectiveness and complications. *Radiology* 215(3):689–693
- Sofocleous CT, Bahramipour P, Mele C, et al. (2002) Transvenous transjugular renal core biopsy with a redesigned biopsy set including a blunt-tipped needle. *Cardiovasc Intervent Radiol* 25(2):155–157
- Rubin DC, Ziskind AA, Hawke MW, et al. (1994) Transesophageal echocardiographically guided percutaneous biopsy of a right atrial cardiac mass. *Am Heart J* 127(4 Pt 1):935–936
- Nitta R, Sakomura Y, Tanimoto K, et al. (1998) Primary cardiac angiosarcoma of the right atrium undiagnosed by transvenous endocardial tumor biopsy. *Intern Med* 37(12):1023–1026
- Withers CE, Casola G, Herba MJ, et al. (1988) Intravascular tumors: transvenous biopsy. *Radiology* 167(3):713–715
- Deckers JW, Hare JM, Baughman KL (1992) Complications of transvenous right ventricular endomyocardial biopsy in adult patients with cardiomyopathy: a seven-year survey of 546 consecutive diagnostic procedures in a tertiary referral center. *J Am Coll Cardiol* 19(1):43–47
- D'Altorio RA, Elliott JZ, Reiser M, et al. (2001) Transjugular biopsy of inferior vena caval tumor. *J Urol* 165(6 Pt 1):1988–1989
- Chalabreysse L, Berger F, Loire R, et al. (2002) Primary cardiac lymphoma in immunocompetent patients: a report of three cases and review of the literature. *Virchows Arch* 441(5):456–461