



**University of
Zurich**^{UZH}

**Zurich Open Repository and
Archive**

University of Zurich
University Library
Strickhofstrasse 39
CH-8057 Zurich
www.zora.uzh.ch

Year: 2003

Clostridium septicum Aortitis in a Patient with Colon Carcinoma

Liechti, M E ; et al

DOI: <https://doi.org/10.1007/s10096-003-1009-0>

Posted at the Zurich Open Repository and Archive, University of Zurich

ZORA URL: <https://doi.org/10.5167/uzh-156543>

Journal Article

Published Version

Originally published at:

Liechti, M E; et al (2003). Clostridium septicum Aortitis in a Patient with Colon Carcinoma. European Journal of Clinical Microbiology Infectious Diseases, 22(10):632-634.

DOI: <https://doi.org/10.1007/s10096-003-1009-0>

M. E. Liechti · O. Schöb · G. M. Kael · B. Caduff

***Clostridium septicum* Aortitis in a Patient with Colon Carcinoma**

Published online: 25 September 2003
© Springer-Verlag 2003

Clostridium septicum is an anaerobic, spore-forming and toxin-producing gram-positive rod with peritrichous flagella. Septicemia due to this organism is severe and has an overall mortality rate of 33–64% [1, 2]. *Clostridium septicum* is a known cause of gas gangrene. However, the clinical importance of *Clostridium septicum* septicemia lies in its association with gastrointestinal or hematologic malignancy, with the most common site being adenocarcinoma of the right colon [3]. Vascular infection with *Clostridium septicum* has rarely been reported and might occur when circulating bacteria infect an atheromatous lesion during bacteremia [4, 5]. Here, we describe a patient with occult adenocarcinoma of the colon who presented with early-stage clostridial aortitis that progressed to an infected aneurysm.

A 55-year-old man was admitted to hospital with abdominal pain and fever in August 2002. He had a 3-year-history of primary biliary cirrhosis, and 20 years previously a seminoma had been treated with radiotherapy. On examination, he had a temperature of 38°C. The abdomen was tender with no palpable masses.

Blood tests showed a raised leukocyte count of $13 \times 10^3/\text{mm}^3$ with 75% neutrophils and 39% band forms, an elevated C-reactive protein level of 194 mg/l, and raised alkaline phosphatase of 235 U/l and gamma glutamyltransferase of 176 U/l. The hemoglobin concentration was 6.1 g/dl. Blood cultures grew an anaerobic rod identified as *Clostridium septicum*. Computed tomography (CT) showed an infrarenal periaortic mass (Fig. 1). The differential diagnosis included infectious aortitis, retroperitoneal lymphadenopathy, fibrosis, or neoplasm. Intravenous therapy with amoxicillin clavulanate and metronidazole was initiated, and the patient's condition improved rapidly.

Colonoscopy and CT revealed a large adenocarcinoma of the transverse colon. After 2 weeks of antibiotic therapy the transverse colon was surgically resected. Histology confirmed the presence of an ulcerating adenocarcinoma without lymph node involvement. An intraoperative periaortic lymph node biopsy showed

M. E. Liechti · B. Caduff
Department of Medicine,
Limmattal Hospital,
8952 Zurich, Switzerland

O. Schöb
Department of Surgery,
Limmattal Hospital,
8952 Zurich, Switzerland

G. M. Kael
Department of Radiology and Nuclear Medicine,
Limmattal Hospital,
8952 Zurich, Switzerland

M. E. Liechti (✉)
Department of Internal Medicine,
University Hospital Zurich,
Rämistrasse 100, 8091 Zurich, Switzerland
e-mail: matthias.liechti@usz.ch
Tel.: +41-1-2551111
Fax: +41-1-2554445



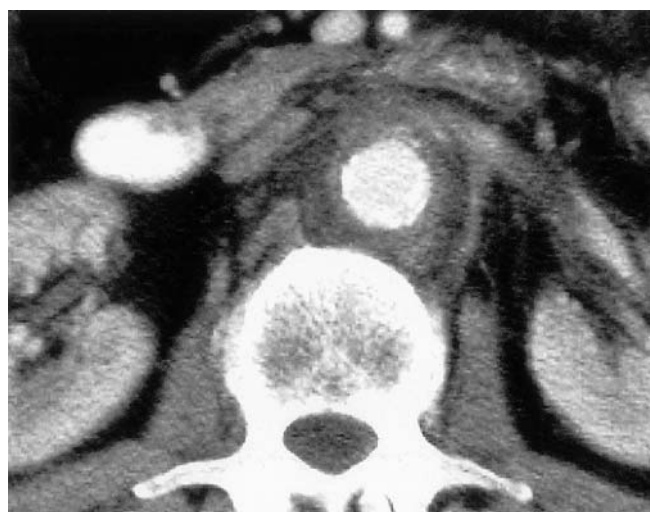

Fig. 1 Abdominal computed tomography scan showing circumferential soft-tissue thickening around the aorta (early-stage aortitis) at hospital admission



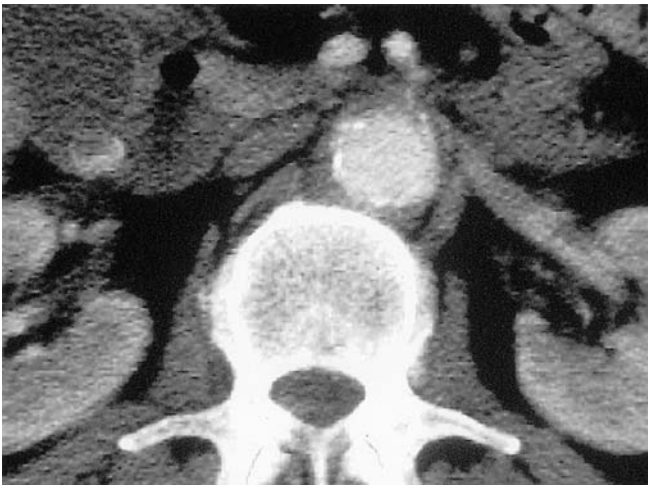

Fig. 2 Complete regression of the periaortic tissue thickening after 1 month of antibiotic treatment



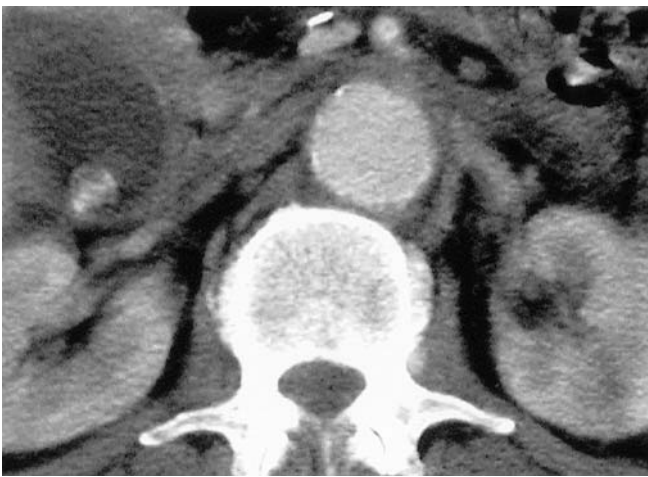

Fig. 3 Expansion of the aorta indicating progressing aortitis 3 months after admission

chronic inflammation but no bacteria or neoplasia. Therapy with amoxicillin/clavulanate and metronidazole was continued for a total of 4 weeks followed by levofloxacin for 3 weeks. A CT scan performed 4 weeks after initiation of antimicrobial therapy showed regression of the periaortic swelling (Fig. 2), but 3 months after admission, the patient again complained of increasing abdominal pain. There was no fever, but his leukocyte count and C-reactive protein level were elevated, and blood cultures grew *Clostridium septicum*. Computed tomography showed an increase in the size of the periaortic mass, expansion of the infrarenal aorta (up to 3 cm), and an anterior disruption of the aortic mural calcification (Fig. 3).

On surgical exploration, a saccular aneurysm of the inflamed aorta was found close to the renal arteries. Aortic graft placement was not performed, however, because the necessary clamping of the renal and mesen-

teric arteries was considered of high risk at that time, given the patient's reduced general condition. Instead, antibiotic therapy with levofloxacin was reinstated. Nevertheless, in the following weeks the patient's condition worsened. The patient refused further treatment and died 5 months after hospital admission from uncontrolled sepsis.

At present, 18 cases of *Clostridium septicum* aortic or iliac infections have been reported in the literature [4, 5, 6, 7, 8, 9]. These cases were diagnosed during late-stage disease or at autopsy with infected aneurysms and gas in the surrounding tissues [4] or in connection with a dissecting or ruptured aneurysm [6]. All patients were older than 60 years (mean age, 73.6 years). Adenocarcinoma or polyps were found in the colon of 13 patients. Hematologic malignancy was present in one patient. Most of the patients had diabetes and severe atherosclerosis. Atherosclerotic lesions appear to facilitate hematogenous seeding of the arterial wall during bacteremia from the distant focus. Eleven patients died, most of them soon after diagnosis of the aortic infection. All eight patients who survived were treated with a combination of surgery and antibiotic therapy.

The patient we describe here was distinct from the patients reported previously in that the diagnosis of aortitis was made at an early stage in a comparatively young patient and prompt antibiotic treatment led to rapid clinical improvement and regression of the aortitis on CT. Initially, antibiotic treatment was considered sufficient and graft replacement was not performed. However, a false aneurysm developed, despite prolonged antibiotic treatment, and *Clostridium septicum* septicemia recurred, leading to death.

A periaortic soft tissue mass, increased contrast enhancement, and a normal-sized aorta, as observed in our patient, are the characteristic findings of early aortic infection on CT [10]. Rapid disease progression with expansion of the aortic lumen, formation of saccular aneurysms, and aortic rupture has been documented previously [5]. The present case illustrates that once *Clostridium septicum* becomes established in arteriosclerotic lesions, it cannot be eradicated with antibiotic therapy alone. Infection of the aorta should therefore be treated by both debridement of the infected segment, with proper reconstruction, and indefinite antibiotic therapy. In addition, the identification of *Clostridium septicum* in blood cultures should always prompt a search for associated occult malignancy.

References

1. Pelletier JPR, Plumbley JA, Rouse EA, Cina SJ (2000) The role of *Clostridium septicum* in paraneoplastic sepsis. Arch Pathol Lab Med 124:353–356
2. Pelfrey TM, Turk RP, Peoples JB, Elliott DW (1984) Surgical aspects of *Clostridium septicum* septicemia. Arch Surg 119:546–550
3. Alpern RJ, Dowell VR (1969) *Clostridium septicum* infections and malignancy. JAMA 209:385–388

4. Morrison RC, DiMuzio PJ, Kahn M, Carabasi RA, Bailey W, Edie RN (2001) Clostridial mycotic aneurysm of the thoraco-abdominal aorta. *Vasc Surg* 35:303–310
5. Messa CA, Kulkarni M, Arous E (1995) Double clostridial mycotic aneurysms of the aorta. *Cardiovasc Surg* 3:687–692
6. Upchurch GR, Clair DG, Whittemore AD, Mannick JA (1995) *Clostridium septicum* bacteremia associated with aortic graft infection. *J Vasc Surg* 22:493–495
7. Sailors DM, Eidt JF, Gagne PJ, Barnes RW, Barone GW, McFarland DR (1996) Primary *Clostridium septicum* aortitis: a rare cause of necrotizing suprarenal aortic infection—a case report and review of the literature. *J Vasc Surg* 23:714–718
8. Munshi IA, Rhee SW, Pane T, Granowitz E (2002) *Clostridium septicum* mycotic aortic aneurysm. *Am J Surg* 184:54–55
9. Zenati MA, Bonanomi G, Kostov D, Lee R (2002) Fulminant *Clostridium septicum* aortitis. *Circulation* 105:1871
10. Sueyoshi E, Sakamoto I, Kawahara Y, Hayashi K (1998) Infected abdominal aortic aneurysm: early CT findings. *Abdom Imaging* 23:645–648