



**University of
Zurich**^{UZH}

**Zurich Open Repository and
Archive**

University of Zurich
University Library
Strickhofstrasse 39
CH-8057 Zurich
www.zora.uzh.ch

Year: 2010

Prevention of Acute Hematoma After Face-Lifts

Beer, G M ; Goldscheider, E ; Weber, A ; Lehmann, K

Abstract: Acute hematoma remains one of the most frequently encountered complications after face-lift surgery. Several risk factors inherent to the patient and omission of certain intraoperative regimens are considered to cause hematoma. Significant risk factors include high blood pressure and male gender. Possible intraoperative regimens for the prevention of hematoma include tumescence infiltration without adrenaline, clotting of raw surfaces with fibrin glue, usage of drains, and application of compression bandages. However, little attention has been paid to postoperative measures. To examine whether different regimens in the postoperative phase can influence the incidence of hematoma, all face-lift patients who underwent surgery by a single surgeon in two different clinics (n=376) with two different postoperative regimens were evaluated over the course of 3years. In group 1 (n=308), all postoperative medication was administered on request including medication for pain control, blood pressure stabilization, and prevention of nausea and vomiting as well as postoperative restlessness and agitation. In group 2 (n=68), this medication was administered prophylactically at the end of the operation before extubation. The hematoma rate was 7% in group 1 and 0% in group 2. This study showed that the prophylactic use of medications (e.g., analgesics, antihypertensives, antiemetics, and sedatives) during the postoperative phase is superior to making drugs available to patients on request and can decrease the occurrence of acute hematoma in face-lift patients

DOI: <https://doi.org/10.1007/s00266-010-9488-8>

Posted at the Zurich Open Repository and Archive, University of Zurich

ZORA URL: <https://doi.org/10.5167/uzh-156724>

Journal Article

Published Version

Originally published at:

Beer, G M; Goldscheider, E; Weber, A; Lehmann, K (2010). Prevention of Acute Hematoma After Face-Lifts. *Aesthetic Plastic Surgery*, 34(4):502-507.

DOI: <https://doi.org/10.1007/s00266-010-9488-8>

Prevention of Acute Hematoma After Face-Lifts

G. M. Beer · E. Goldscheider · A. Weber ·
K. Lehmann

Received: 9 August 2009 / Accepted: 20 February 2010 / Published online: 24 March 2010
© Springer Science+Business Media, LLC and International Society of Aesthetic Plastic Surgery 2010

Abstract Acute hematoma remains one of the most frequently encountered complications after face-lift surgery. Several risk factors inherent to the patient and omission of certain intraoperative regimens are considered to cause hematoma. Significant risk factors include high blood pressure and male gender. Possible intraoperative regimens for the prevention of hematoma include tumescence infiltration without adrenaline, clotting of raw surfaces with fibrin glue, usage of drains, and application of compression bandages. However, little attention has been paid to postoperative measures. To examine whether different regimens in the postoperative phase can influence the incidence of hematoma, all face-lift patients who underwent surgery by a single surgeon in two different clinics ($n = 376$) with two different postoperative regimens were evaluated over the course of 3 years. In group 1 ($n = 308$), all postoperative medication was administered on request including medication for pain control, blood pressure stabilization, and prevention of nausea and vomiting as well as postoperative restlessness and agitation. In group 2 ($n = 68$), this

medication was administered prophylactically at the end of the operation before extubation. The hematoma rate was 7% in group 1 and 0% in group 2. This study showed that the prophylactic use of medications (e.g., analgesics, anti-hypertonics, antiemetics, and sedatives) during the postoperative phase is superior to making drugs available to patients on request and can decrease the occurrence of acute hematoma in face-lift patients.

Keywords Acute hematoma · Face-lift · Postoperative phase · Prophylactic medication

Hematoma remains one of the most frequently encountered acute complications after face-lift surgery [1–4]. A large expanding hematoma may endanger the vascularity of skin flaps (Fig. 1) and, at minimum, delay postoperative recovery due to edema, bruising, or seroma. The long-term course may even lead to regional hyperpigmentation and contour changes due to subcutaneous scarring. In the case of skin necrosis, hematoma may lead to a complicated healing process requiring secondary surgical interventions. The reported incidence of hematoma ranges from 2% [5] to 9% [6], but these numbers reflect only large and expanding hematomas requiring surgical evacuation.

The occurrence of hematoma is attributed to several causes. A review of 1,078 face-lifts [2] showed significant associations between hematoma formation and anterior platysmaplasty, high systolic blood pressure, male gender, aspirin or nonsteroidal antiinflammatory drugs intake, and smoking. Among these indicated risk factors, high systolic blood pressure and male gender have been confirmed repeatedly [7, 8]. Even patients with such evident risk factors are not routinely excluded from face-lift surgery. Thus, numerous strategies have been attempted in an effort

G. M. Beer (✉)
Clinic of Aesthetic Plastic Surgery, Toblerstrasse 51,
8044 Zürich, Switzerland
e-mail: gertrude.beer@access.uzh.ch

E. Goldscheider
Division of Anesthesia, Anheggerstrasse 2 D (Römerpark),
88131 Lindau, Germany

A. Weber
Division of General Surgery, Kantonsspital Appenzell
Innerrhoden, Sonnenhalde 2a/c, 9050 Appenzell, Switzerland

K. Lehmann
Division of Anesthesia, Kantonsspital Appenzell Innerrhoden,
Sonnenhalde 2a/c, 9050 Appenzell, Switzerland



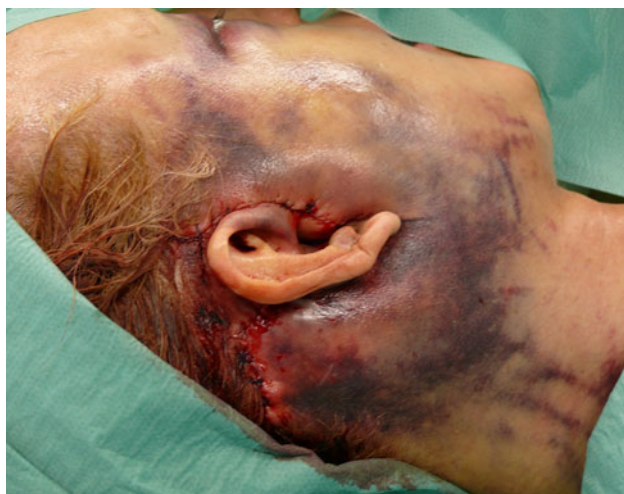

Fig. 1 A large, acute expanding hematoma on the right side in a woman with drastic edema and bruising 12 h after the operation (the patient was not from this study; published with permission of the surgeon)

to prevent hematoma. These strategies include tumescence infiltration without adrenaline, clotting of raw surfaces with fibrin glue, usage of drains, and application of compression bandages.

Surgeons may use particular strategies out of habit. Each approach has supporters and opponents. For example, many authors support the use of fibrin glue [9, 10]. Marchac and Sandor [6] reported a statistically significant decrease in the rate of major hematoma formation associated with the use of fibrin glue in a study of 200 patients. Jones et al. [11] found that the use of intrawound vacuum drains during the first 24 h after surgery significantly decreased the rate of seroma formation. The occurrence of hematoma also was reduced, but less dramatically and not significantly.

In contrast, Huang et al. [12] found that the routine use of continuous suction drains for patients undergoing rhytidoplasty probably is unnecessary. Similarly, Jones and Grover [1] found no significant difference in the rate of hematoma with the use of drains, fibrin, or dressings. However, a significant reduction was observed in the incidence of hematoma after withdrawal of adrenaline from the tumescence infiltration.

Although various controversial studies have investigated risk factors for the development of hematoma and various intraoperative measurements for the prevention of hematoma, little attention has been paid to postoperative measurements for hematoma prevention. However, the majority of acute hematomas develop within the first 24 h postoperatively, even if none of the addressed risk factors is present, and all suggested preventative intraoperative measures have been performed.

To examine whether different medical regimens in the postoperative phase can influence the incidence of hematoma, all face-lift patients who underwent surgery by a single surgeon in two different clinics were evaluated with regard to risk factors, preventative ancillary intraoperative measures, and medication during the first 24 h of the postoperative phase.

Patients and Methods

All 376 patients who underwent face-lifts from January 2005 until December 2008 were evaluated retrospectively. The study included all patients who underwent an open, classical cheek–neck lift with lateral removal of the superficial muscular aponeurotic system [3] combined with additional submental liposuction when indicated. It excluded patients with minilifts and frontal face-lifts as well as those with an open submental lipectomy or an anterior platysmaplasty. It also excluded patients who had taken aspirin or nonsteroidal antiinflammatory drugs during the past 7 days and all patients with an American Society of Anesthesiologists (ASA) score of 3 (severe systemic disease, not incapacitating). Data collection included patient age, gender, blood pressure, concomitant medical disease and medication, smoking habits, type of face-lift, and whether the face-lift was a primary or secondary procedure.

All the operations were performed by a single surgeon (G.M.B.). All patients received low-molecular-weight heparin prophylaxis because they had surgery under general anesthesia. The heparin prophylaxis started 12 h before the operation, then was continued every 24 h until complete mobilization. Anesthesia was induced using fentanyl combined with propofol and/or sevoflurane. Endotracheal intubation was performed with the patient under rocuronium, and anesthesia was maintained with propofol or sevoflurane using 100% oxygen. To prevent urinary retention, Foley catheters were used for women.

During the operation, systolic blood pressure was kept constant between 90 and 110 mmHg. Before the face-lift operation, we infiltrated the areas to be dissected with an adrenaline–saline solution (2 mg adrenaline in 500 ml of 0.9% saline solution, 50 ml on each side of the face). We routinely used the technique of “second look closure” [3]. This technique involves suturing the first side only after dissection of the other side, thus allowing a return to the first side for a “second look” and meticulous hemostasis before the final closure and after the adrenaline has worn off completely. On each side of the face, an 8-mm suction drain was inserted and left in place for 48 h. All patients were supplied with a head compression bandage for 24 h.

In group 1 ($n = 308$), all necessary postoperative medications were administered at the patient's request. The medications included those for pain control, blood pressure stabilization, prevention of nausea and vomiting, and prevention of postoperative restlessness and agitation. In group 2 ($n = 68$), this medication was administered prophylactically at the end of the operation and before extubation. The prophylactic treatment consisted of 1 g perfolgan (to control pain), 150 μ g clonidine (to stabilize blood pressure and prevent agitation), and 4 mg ondansetron (to prevent nausea and vomiting). All patients were additionally observed and monitored carefully for the first 24 h.

The level of care was comparable in the two clinics. This included the number of nurses during the day and night watches, the machined monitoring, the number of face-lift patients per day (1 or a maximum of 2), and the number of plastic surgeons on duty. In cases of recurrent pain, perfolgan was administered repeatedly every 6 h. In cases of severe pain, morphine was added as an externally controlled intravenous analgesia. When the systolic blood pressure increased beyond 130 mmHg, additional clonidine was given intravenously. If the patient was known to experience hypertension, the usual antihypertensive medication also was added. In addition to monitoring blood pressure, we recorded qualitative observations of nausea and vomiting as well as restlessness and agitation.

The patients from groups 1 and 2 were arbitrarily assigned to one of the two clinics. Hematomas were subclassified into acute clinical and subclinical hematomas. Whereas the former necessitated surgical evacuation within the first 24 h, the latter were so small that they were left for spontaneous resorption. [13] Only acute clinical hematomas were collected for this study.

The results were analyzed using SPSS 13.0 (SPSS, Chicago, IL, USA). Continuous variables were summarized as mean \pm standard deviation and compared between groups using the Mann–Whitney test. Nominal variables were presented as n (%), and differences were compared using Fisher's exact test. All p values of 0.05 or less were considered significant (two-tailed test).

Results

The 376 patients in this study included 356 women (95%) and 20 men (5%) ranging in age from 27 to 89 years (mean, 58 ± 9 years). In total, 49 patients (13%) had high blood pressure, 73 patients (19%) were smokers, and 56 patients (15%) had undergone a secondary face-lift.

The two groups separately (308 patients in group 1 and 68 patients in group 2) showed no significant differences in terms of age, gender distribution, or significant risk factors. However, group 1 had more smokers. Furthermore, more patients in group 1 experienced nausea and vomiting as well as postoperative restlessness and agitation. The data for both groups are listed in Table 1.

In group 1, 22 patients (7%) experienced acute clinical hematoma that necessitated surgical evacuation. In group 2, the clinical hematoma incidence was zero, making the difference in the hematoma rates between the two groups statistically significant ($p = 0.029$).

The mean age of the 22 hematoma patients in group 1 was exactly the same as that of the entire group. Further comparison with the entire group of patients showed that the hematoma group had more male patients (14%; $p = 0.07$) and more patients with a history of high blood pressure (23%; $p = 0.12$). In the hematoma group, 18% of the patients were smokers and 18% had received a secondary face-lift. One patient displayed two significant risk factors (male gender and high blood pressure). None of the 11 patients (50%) who experienced acute hematoma had significant risk factors.

Discussion

This study showed that the incidence of acute clinical hematoma for the 308 patients undergoing an open face-lift (group 1) was 7%. For the 68 patients in group 2, the incidence of hematoma was zero. Regarding significant risk factors for the development of hematoma in both groups, the number of patients with high blood pressure

Table 1 Characteristics of the 376 patients receiving face-lifts in two different clinics

	Group 1 ($n = 308$, 82%)	Group 2 ($n = 68$, 18%)	p
Age	59 ± 9 (38–89)	57 ± 10 (27–78)	NS
Sex (F/M)	292/16 (95%/5%)	64/4 (94%/6%)	NS
Secondary lift	48 (16%)	8 (12%)	NS
Blood pressure (high)	40 (13%)	9 (13%)	NS
Nicotine	67 (22%)	6 (9%)	0.02
Nausea & vomiting	11 (5%) VP*	1 (1.5%)	NS
Agitation & restlessness	56 (17%) VP*	7 (10%)	NS
Hematoma	22 (7%)	0	0.03

* VP, valid percent ($n = 213$); NS, nonsignificant

and male gender was comparable high in relation to other studies [2].

The intraoperative surgical and anesthetic regimen was comparable across the two groups, and all the patients in both groups underwent surgery by the same surgeon, which guaranteed an identical operating style. Additionally, the patients who had taken aspirin or nonsteroidal antiinflammatory drugs during the preceding 7 days were excluded from the operation. Nevertheless, all the patients received low-molecular-weight heparin for thrombosis prophylaxis. In a recent survey by Broughton et al. [14], only 49% of surgeons performing face-lifts used such a prophylaxis on a continual basis. Yet, the general guidelines in Europe and America [15, 16], which are increasingly accepted, state that operations with patients under general anesthesia lasting longer than 1 h already have a “moderate” risk for the development of thromboembolic complications (thromboembolic risk categories: low, moderate, high, highest [17]). For patients older than 40 years and those with additional predisposing and exposing risk factors (e.g., history of deep venous thrombosis, use of oral contraceptives, recent surgery requiring general anesthesia, obesity), the risk of thromboembolic complications increases to “high” or “highest.” Thus, patients with a face-lift under general anesthesia have at least a “moderate risk,” which means the guidelines dictate the application of low-molecular-weight heparin for prophylaxis.

Concomitantly to the administration of prophylactic heparin the question arises whether the rate of bleeding-related complications increases, and if so, whether the risk-to benefit ratio justified in face-lift operations. The reports on this item differ [15]. In one report [18] on “low-molecular-weight heparin and postoperative bleeding in rhytidectomy,” the authors observed a bleeding rate of 16% in a low-molecular-weight heparin group of 37 patients. This high hematoma rate likely is related to the timing of the prophylaxis in this group, which was begun 2 h before surgery. Such a stringent timely regimen has been known to increase major bleeding [19] and is preserved for the highest-risk groups in surgery, such as elective hip surgery. In contrast, we started the prophylaxis 12 h before surgery (a milder regimen), which results in a hematoma rate of zero for group 2.

Other studies [20] also found no significant increase in the hematoma rate after the prophylactic administration of low-molecular-weight heparin. However, the timing of this administration also was different in that it was begun postoperatively.

Concerning the general postoperative phase, medication was administered at the patient’s request in group 1 and prophylactically in group 2. Thus, the postoperative medical regimen was the only significantly differing variable in the two groups.

The postoperative regimen (the phase of postanesthesia recovery) comprises the control of pain, blood pressure, nausea and vomiting, and restlessness and agitation. The intensity of pain after face-lifts usually is moderate. Marin-Bertolin et al. [21] stated that after superficial operations on the head and neck, the majority of patients had moderate pain, with baseline pain scores lower than 4 on a visual analog scale ranging from 0 to 10, and only 5% to 15% of patients experienced severe pain.

Despite the expected moderate level of pain, effective postoperative pain treatment is of major importance. However, this issue is largely neglected, as observed by Popping et al. [22] in a recent survey of 19,000 postoperative patients. Thus, even moderate pain may initiate a dangerous vicious circle insofar as pain enhances blood pressure, perhaps initiating nausea and vomiting [23] and leading to restlessness and agitation. All these factors may ultimately contribute to the development of acute hematoma.

The medication recommended most frequently for the control of moderate pain is paracetamol or metamizol. Either of these two analgesics should be preferred over aspirin and nonsteroidal antiinflammatory analgesics because the adverse effects on the clotting function of thrombocytes is negligibly small [24]. Saray et al. [26] compared metamizol and diclofenac (a nonsteroidal anti-inflammatory analgesic) and noted a reduction in platelet number and prolongation of bleeding time for the majority of the patients receiving diclofenac. They concluded that metamizol also is superior to diclofenac for reducing postoperative pain after plastic surgery. The same applies to paracetamol [25], which is a safe and effective drug for the treatment of postoperative pain. Regardless which of these analgesics is chosen, the most effective manner of treatment is to administer them prophylactically rather than on demand. Saray et al. [26] even stated that modern medical practice dictates the generous use of analgesic agents as an adjunct or substitute to minimize deleterious postoperative effects and to facilitate an earlier return to work and daily activities. Our patients in group 2 reported that they woke up after the operation with virtually no pain.

Regarding blood pressure in the early postoperative period, every prophylactic measurement should be undertaken to prevent its elevation. This claim is unchallenged in the literature. In representative studies, postoperative blood pressure was found to be significantly associated with hematoma after face-lifts [2, 27, 28]. Berner et al. [28] described a “reactive hypertension” 3–5 h after rhytidectomy that was particularly evident in older patients, which represent the majority of face-lift clientele (average age of our patients, 58 years). This is an additional argument that adequate antihypertensive medication (and analgesia and sedation) must be applied to reduce the magnitude of “reactive hypertension.”

A striking example showing that postoperative hematoma can be hindered by adequate prophylactic antihypertensive medication is provided by a study on neurosurgical patients by Vassilouthis et al. [29]. In their study, 526 consecutive patients underwent craniotomy under a strict anesthesiologic protocol based on deep analgesia that virtually eliminated any acute elevations of arterial pressure during craniotomy and immediately afterward. It was concluded that postoperative hematoma probably is an avoidable complication of intracranial surgery. This should also apply to face-lift surgery. Prophylaxis with clonidine in the group 2 patients seemed to help achieve this goal.

The prevention of nausea and vomiting is another major goal of postoperative care. The factors affecting nausea and vomiting are patient characteristics, surgical procedure, anesthetic technique, and postoperative care. Kovac [23] stated that the overall incidence of postoperative nausea and emesis is estimated to be 25% to 30%. Female patients have a 1.5- to 3-fold greater incidence of nausea and vomiting than males. However, the exact reason for this difference is unknown [30]. These rates were confirmed in a study (unpublished) we conducted with 151 patients (63% women and 37% men). In this study nausea was experienced by 34% of the men and 16% of the women, and vomiting, respectively, by 26% and 6%.

Because most of our patients undergoing face-lifts are women, we consider the prophylactic administration of antiemetic medications such as ondansetron justified, especially considering that the costs are paid by the patients themselves. Patients experience postoperative nausea and vomiting as two of the most distressing complications. Similarly, Watcha and White [31] stated that vomiting should not be considered an unavoidable part of the perioperative experience. The availability of an emesis basin for every patient during postanesthesia recovery is a reflection of the limited success obtained with the available therapeutic techniques. Kovac [23] reported that antiserotonin (i.e., ondansetron) is highly effective at preventing postoperative nausea and vomiting for 24 h postoperatively compared with traditional antiemetics (droperidol and metoclopramide). We observed the same trend in our group 2 patients.

Emergence agitation is a postoperative behavior that may be experienced by patients undergoing general anesthesia [32]. The treatment of choice involves sedatives such as clonidine and benzodiazepines. The evidence is convincing [33–36] that clonidine leads to evident sedation, anxiolysis, central anesthesia, and reduced pain sensitivity at peripheral nerve endings. Thus, it has antihypertensive properties as well as sedative and analgesic effects. Clonidine has therefore become our drug of choice during the postoperative phase. Yet, due to a potential for additive effects such as bradycardia and atrioventricular block,

caution is warranted for patients receiving clonidine concomitantly with agents known to affect sinus node function or atrioventricular nodal conduction (e.g., calcium-channel blockers and beta-blockers). Yet, the administration of such medication presents no absolute contraindication because clonidine can be titrated according the pulse rate of the patient.

The identity of the clonidine effects most responsible for preventing hematoma remains obscure. This is one shortcoming of the current retrospective study. The same applies to some of the quantitatively collected data in this study. During the postoperative phase, blood pressure was recorded quantitatively, whereas the other factors were recorded qualitatively. Thus, the contribution of factors such as nausea and vomiting or agitation and restlessness to the occurrence of hematoma remains obscure.

Despite these shortcomings, this survey showed that the prophylactic administration of postoperative medications such as analgesics, antihypertensives, antiemetics, and sedatives is superior to administration of these drugs at the request of the patient. Prophylactic administration can decrease the occurrence of acute hematoma in face-lift patients, even in patients who routinely receive low-molecular-weight heparin for thrombosis prophylaxis. The associated higher costs for prophylactic postoperative medication will be balanced by the benefits to the patients, which include a pain-free and convenient postoperative recovery, with fewer days spent recuperating and reduced suffering due to chronic pain [24].

References

1. Jones BM, Grover R (2004) Avoiding hematoma in cervicofacial rhytidectomy: a personal 8-year quest: reviewing 910 patients. *Plast Reconstr Surg* 113:381–387 discussion 388–390
2. Grover R, Jones BM, Waterhouse N (2001) The prevention of haematoma following: a review of 1, 078 consecutive facelifts. *Br J Plast Surg* 54:481–486
3. Baker DC (1997) Lateral SMA Sectomy. *Plast Reconstr Surg* 100:509–513
4. Griffin JE, Jo C (2007) Complications after superficial plane cervicofacial rhytidectomy: a retrospective analysis of 178 consecutive face-lifts and review of the literature. *J Oral Maxillofac Surg* 65:2227–2234
5. Rees TD, Barone CM, Valauri FA et al (1994) Hematomas requiring surgical following face-lift surgery. *Plast Reconstr Surg* 93:1185–1190
6. Marchac D, Sandor G (1994) Face-lifts and sprayed fibrin glue: an outcome analysis of 200 patients. *Br J Plast Surg* 47:306–309
7. Baker DC, Stefani WA, Chiu ES (2005) Reducing the incidence of hematoma requiring surgical evacuation following male rhytidectomy: a 30-year review of 985 cases. *Plast Reconstr Surg* 116:1973–1985 discussion 1986–1987
8. Zoumalan R, Rizk SS (2008) Hematoma rates in drainless deep-plane face-lift surgery with and without the use of fibrin glue. *Arch Facial Plast Surg* 10:103–107

9. Fezza JP, Cartwright M, Mack W et al (2002) The use of aerosolized fibrin glue in face-lift surgery. *Plast Reconstr Surg* 110:658–664 discussion 665–666
10. Kamer FM, Nguyen DB (2007) Experience with fibrin glue in rhytidectomy. *Plast Reconstr Surg* 120:1045–1051 discussion 1052
11. Jones BM, Grover R, Hamilton S (2007) The efficacy of surgical drainage in cervicofacial rhytidectomy: a prospective, randomized, controlled trial. *Plast Reconstr Surg* 120:263–270
12. Huang TT, Blackwell SJ, Lewis SR (1987) Routine use of a suction drain in facial rhytidoplasty. *Ann Plast Surg* 18:30–33
13. Asplund OA, Davies DM (1996) Vertical scar breast reduction with medial flap or glandular transposition of the nipple-areola. *Br J Plast Surg* 49:507–514
14. Broughton G II, Rios JL, Rohrich RJ et al (2007) Deep venous thrombosis prophylaxis practice and treatment strategies among plastic surgeons: survey results. *Plast Reconstr Surg* 119:157–174
15. Patronella CK, Ruiz-Razura A, Newall G et al (2008) Thromboembolism in high-risk aesthetic surgery: experience with 17 patients in a review of 3, 871 consecutive cases. *Aesthet Surg J* 28:648–655
16. Bick RL, Haas SK (1998) International consensus recommendations: summary statement and additional suggested guidelines. European Consensus Conference, November 1991. American College of Chest Physicians consensus statement of 1995. International Consensus Statement, 1997. *Med Clin North Am* 82:613–633
17. Davison SP, Venturi ML, Attinger CE et al (2004) Prevention of venous thromboembolism in the plastic surgery patient. *Plast Reconstr Surg* 114:43E–51E
18. Durnig P, Jungwirth W (2006) Low-molecular-weight heparin and postoperative bleeding in rhytidectomy. *Plast Reconstr Surg* 118:502–507 discussion 508–509
19. Hull RD, Pineo GF, MacIsaac S (2001) Low-molecular-weight heparin prophylaxis: preoperative versus postoperative initiation in patients undergoing elective hip surgery. *Thromb Res* 101:V155–V162
20. Kim EK, Eom JS, Ahn SH et al (2009) The efficacy of prophylactic low-molecular-weight heparin to prevent pulmonary thromboembolism in immediate breast reconstruction using the TRAM flap. *Plast Reconstr Surg* 123:9–12
21. Marin-Bertolin S, De Andres J, Gonzalez-Martinez R et al (1997) A controlled, randomized, double-blind study of ketorolac for postoperative analgesia after plastic surgery. *Ann Plast Surg* 38:478–484
22. Popping DM, Zahn PK, Van Aken HK et al (2008) Effectiveness and safety of postoperative pain management: a survey of 18, 925 consecutive patients between 1998 and 2006 (2nd revision): a database analysis of prospectively raised data. *Br J Anaesth* 101:832–840
23. Kovac AL (2000) Prevention and treatment of postoperative nausea and vomiting. *Drugs* 59:213–243
24. Brodner G, Mertes N, Buerkle H et al (2000) Acute pain management: analysis, implications, and consequences after prospective experience with 6, 349 surgical patients. *Eur J Anaesthesiol* 17:566–575
25. Weil K, Hooper L, Afzal Z et al. (2007) Paracetamol for pain relief after surgical removal of lower wisdom teeth. *Cochrane Database Syst Rev* (3):CD004487
26. Saray A, Buyukkocak U, Cinel I et al (2001) Diclofenac and metamizol in analgesia in plastic surgery. *Acta Chir Plast* 43:71–76
27. Straith RE, Raju DR, Hipps CJ (1977) The study of hematomas in 500 consecutive face-lifts. *Plast Reconstr Surg* 59:694–698
28. Berner RE, Morain WD, Noe JM (1976) Postoperative hypertension as an etiological factor in hematoma after rhytidectomy: prevention with chlorpromazine. *Plast Reconstr Surg* 57:314–319
29. Vassilouthis J, Anagnostaras S, Papandreou A et al (1999) Is postoperative haematoma an avoidable complication of intracranial surgery? *Br J Neurosurg* 13:154–157
30. Fujii Y (2009) Postoperative nausea and vomiting and their sex differences. *Masui* 58:59–66
31. Watcha MF, White PF (1992) Postoperative nausea and vomiting: its etiology, treatment, and prevention. *Anesthesiology* 77:162–184
32. Abu-Shahwan I (2008) Effect of propofol on emergence behavior in children after sevoflurane general anesthesia. *Paediatr Anaesth* 18:55–59
33. Striebel HW, Koenigs D, Heil T (1993) The role of clonidine in anesthesia. *Der Anaesthesist* 42:131–141
34. Quan DB, Wandres DL, Schroeder DJ (1993) Clonidine in pain management. *Ann Pharmacother* 27:313–315
35. Man D (1994) Premedication with oral clonidine for facial rhytidectomy. *Plast Reconstr Surg* 94:214–215
36. Beer GM, Spicher I, Seifert B et al (2001) Oral premedication for operations on the face under local anesthesia: a placebo-controlled double-blind trial. *Plast Reconstr Surg* 108:637–643