



**University of
Zurich**^{UZH}

**Zurich Open Repository and
Archive**

University of Zurich
University Library
Strickhofstrasse 39
CH-8057 Zurich
www.zora.uzh.ch

Year: 2017

Intra-voxel incoherent motion MRI of the living human foetus: technique and test-retest repeatability

Jakab, András ; Tuura, Ruth ; Kottke, Raimund ; Kellenberger, Christian J ; Scheer, Ianina

Abstract: Background Our purpose was to test the within-subject (test-retest) reproducibility of the perfusion fraction, diffusion coefficient, and pseudo-diffusion coefficient measurements in various foetus organs and in the placenta based on the intra-voxel incoherent motion (IVIM) principle. Methods In utero diffusion-weighted IVIM magnetic resonance imaging (MRI) was performed in 15 pregnant women (pregnancy age 21-36 weeks) on 1.5-T and 3.0-T clinical scanners with b-factors in the range of 0-900 s/mm in 16 steps. A bi-exponential model was fitted on the volume-averaged diffusion values. Perfusion fraction (f), diffusion coefficient (d), and pseudo-diffusion coefficient (D*) were calculated. Within-subject reproducibility was evaluated as test-retest variability (VAR %) of the IVIM parameters in the foetal frontal cortex, frontal white matter, cerebellum, lungs, kidneys, liver, and in the placenta. Results For the foetal lungs, liver and the placenta, test-retest variability was in the range of 14-20% for f, 12-14% for d, and 17-25% for D*. The diffusion coefficients of the investigated brain regions were moderately to highly reproducible (VAR 5-15%). However, f and D* showed inferior reproducibility compared to corresponding measures for the lungs, liver, and placenta. The IVIM parameters of the foetal kidney were revealed to be highly variable across scans. Conclusions IVIM MRI potentially provides a novel method for examining microvascular perfusion and diffusion in the developing human foetus. However, reproducibility of perfusion and diffusion parameters depends greatly upon data quality, foetal and maternal movements, and foetal-specific image post-processing.

DOI: <https://doi.org/10.1186/s41747-017-0031-4>

Posted at the Zurich Open Repository and Archive, University of Zurich

ZORA URL: <https://doi.org/10.5167/uzh-157630>

Journal Article

Published Version



The following work is licensed under a Creative Commons: Attribution 4.0 International (CC BY 4.0) License.

Originally published at:

Jakab, András; Tuura, Ruth; Kottke, Raimund; Kellenberger, Christian J; Scheer, Ianina (2017). Intra-voxel incoherent motion MRI of the living human foetus: technique and test-retest repeatability. *European Radiology Experimental*, 1:26.

DOI: <https://doi.org/10.1186/s41747-017-0031-4>

ORIGINAL ARTICLE

Open Access



Intra-voxel incoherent motion MRI of the living human foetus: technique and test–retest repeatability

András Jakab^{1,2*} , Ruth Tuura¹, Raimund Kottke³, Christian J Kellenberger³ and Ianina Scheer³

Abstract

Background: Our purpose was to test the within-subject (test–retest) reproducibility of the perfusion fraction, diffusion coefficient, and pseudo-diffusion coefficient measurements in various foetus organs and in the placenta based on the intra-voxel incoherent motion (IVIM) principle.

Methods: In utero diffusion-weighted IVIM magnetic resonance imaging (MRI) was performed in 15 pregnant women (pregnancy age 21–36 weeks) on 1.5-T and 3.0-T clinical scanners with b-factors in the range of 0–900 s/mm² in 16 steps. A bi-exponential model was fitted on the volume-averaged diffusion values. Perfusion fraction (f), diffusion coefficient (d), and pseudo-diffusion coefficient (D*) were calculated. Within-subject reproducibility was evaluated as test–retest variability (VAR %) of the IVIM parameters in the foetal frontal cortex, frontal white matter, cerebellum, lungs, kidneys, liver, and in the placenta.

Results: For the foetal lungs, liver and the placenta, test–retest variability was in the range of 14–20% for f, 12–14% for d, and 17–25% for D*. The diffusion coefficients of the investigated brain regions were moderately to highly reproducible (VAR 5–15%). However, f and D* showed inferior reproducibility compared to corresponding measures for the lungs, liver, and placenta. The IVIM parameters of the foetal kidney were revealed to be highly variable across scans.

Conclusions: IVIM MRI potentially provides a novel method for examining microvascular perfusion and diffusion in the developing human foetus. However, reproducibility of perfusion and diffusion parameters depends greatly upon data quality, foetal and maternal movements, and foetal-specific image post-processing.

Keywords: Diffusion-weighted imaging (DWI), Foetus, Intra-voxel incoherent motion (IVIM), Magnetic resonance imaging (MRI), Repeatability (reproducibility), Test–retest variability

Key points

- Foetal IVIM imaging portrays foetal organ and placental microvascular perfusion
- Repeatability of IVIM-derived values are moderate for the placenta, foetal lungs and liver
- Current protocols do not allow repeatable foetal brain and kidney IVIM measurements

- Foetal IVIM imaging requires advanced image post-processing and analysis

Background

Biological tissues exhibit complex diffusion characteristics due to the presence of multiple micro-scale anatomical compartments and structural barriers. During diffusion-weighted imaging (DWI) obtained with magnetic resonance imaging (MRI) [1], this may result in multiple diffusion coefficients coexisting in the elementary imaging units, so that the most commonly used mono-exponential model of diffusion may not unambiguously represent the underlying physiological phenomena. The intra-voxel incoherent motion (IVIM) concept describes micro-scale translational

* Correspondence: andras.jakab@kispi.uzh.ch

¹Center for MR-Research, University Children's Hospital, Steinwiesstrasse 75, 8032 Zurich, Switzerland

²Computational Imaging Research Lab (CIR), Department of Biomedical Imaging and Image-guided Therapy, Medical University of Vienna, Lazarettgasse 14, 1090 Vienna, Austria

Full list of author information is available at the end of the article

movements within imaging voxels with a bi-exponential model. While thermally driven Brownian motion results in relatively low apparent diffusion coefficients in human tissues, water protons undergo an order of magnitude larger displacement per unit time as a result of their perfusion-driven flow across the microvascular network. The possible applicability of the IVIM concept in diagnostic imaging was initially suggested in 1989 by Le Bihan et al. [2, 3]. More recently, faster MRI sequences have paved the way for clinical applications of IVIM [4–6].

IVIM relies on the assumption that the fast-moving component arises from blood flowing across the vascular bed in such a way that it mimics a random—incoherent—walk. Studies based on IVIM report that the separation of diffusion and perfusion allows more accurate estimation of tissue diffusivity, quantified as the slow diffusion coefficient or real diffusion and indicated as d or slow apparent diffusion coefficient (ADC_{slow}) in organs that are intrinsically highly perfused, such as the liver, kidney, or placenta [7–10]. The diffusion coefficient corresponding to the fast, perfusion-driven component is regarded as the pseudo-diffusion coefficient or fast diffusion coefficient: D^* or ADC_{fast} while the perfusion fraction (f) describes the fraction of incoherent signal arising from the vascular compartment in each voxel. The parameter f is more likely to represent the relative amount of blood flowing through the vascular bed rather than the flow velocity itself [2]. Preliminary studies demonstrated the use of the IVIM imaging in pregnancy [11] by characterising the effect of pathological conditions on the IVIM parameters, such as the alteration of the perfusion fraction associated with intrauterine growth retardation [12–14]. Similarly, arterial spin labelling by means of flow-sensitive alternating inversion recovery has been shown to offer a method for evaluating the transit of blood across the placenta [13].

The successful adaptation of the IVIM technique to the prenatal imaging setting would have important implications for clinical decision-making. For example, the perfusion in the microvascular compartment of the developing foetal lungs, brain, kidneys, or other organs may serve as an indicator of vascular development and organ viability. However, the acquisition of high-quality imaging data with DWI or other echo-planar imaging-based sequences in utero is extremely challenging due to subject motion and the complex anatomical and biochemical environment.

While previous prenatal studies focused on foetal DWI with relatively high b-factors (e.g. 500–800 s/mm²) [7, 15–19], we assume that additional lower b-factors may allow the separation of real diffusion and perfusion effects, improving the specificity for pathological changes in microvascular perfusion of the foetal organs in utero. Thus, our purpose was to test the within-subject (test–retest) repeatability of the perfusion fraction, diffusion coefficient, and

pseudo-diffusion coefficient in various foetal organs and in the placenta.

Methods

Study design

This pilot study was conducted by retrospective enrolment of patients between January 2016 and July 2017. The mothers gave written informed consent for the use of their clinical data for research purposes prior to the examination. The study was approved by the regional ethics committee in Zürich (decision number: 2017-00167).

Patients

Foetal MRI, including within-session repetition of an IVIM sequence, was performed in 15 pregnancies (maternal age 33.7 ± 5.2 years (mean \pm standard deviation [SD], range 24.6–40.8 years). In two cases, a follow-up foetal MRI was performed at two different time points during gestation with 2 and 2.5 weeks between scans and each follow-up scan included with-session repeated IVIM scans. These two measurements of the same cases were treated as independent samples, resulting in 17 IVIM datasets in total for repeatability analysis. The gestational age of the fetuses in the repeatability analysis was 26.3 ± 3.7 weeks (range 21–36 weeks). Foetal MRI was clinically indicated in all cases to rule out or confirm suspected pathologies detected during prenatal screening by ultrasonography. The clinical indication for MRI was isolated mild cerebral ventriculomegaly ($n = 5$), myelomeningocele ($n = 8$), sacrococcygeal teratoma ($n = 1$) and congenital bronchial atresia ($n = 1$).

To illustrate the IVIM technique in clinically relevant pathologies, we included two cases without within-session or across-gestation repeated IVIM data. These two fetuses were diagnosed: one with congenital diaphragmatic hernia (gestational age = 28 weeks) and the other with congenital cystic adenomatous malformation of the lungs (gestational age = 33 weeks).

MRI protocol

Foetal MRI was performed on two different clinical systems as part of the routine clinical assessment: 12 datasets with a 1.5-T Discovery MR450 unit, six datasets with a 3.0-T Discovery MR750 unit (General Electric Healthcare, Milwaukee, WI, USA). The assignment of the cases to an individual scanner was not controlled in the current study, but based on the availability of free scanner time. IVIM data were collected from January 2016 until March 2017 at the University Children's Hospital Zürich. Pregnant women were examined in the supine position, feet first, and no contrast agents or sedatives were administered. In order to obtain optimal signal from the foetal head and body within the same session, the coil was readjusted to the position of the foetal structures investigated.

For each foetus, the IVIM imaging sequence was repeated twice with identical settings. The sequence relied on a DWI sequence optimised for foetal imaging, modified to accommodate more b-factors within a clinically feasible imaging time. Slices were positioned in the axial plane relative to the foetal brainstem for brain imaging and in the coronal plane relative to the foetal body for other organs and the placenta.

A dual spin-echo echo-planar sequence was used with echo time/relaxation time of 2200/75 ms, acquisition matrix 80×100 , voxel size 2×2 mm, slice thickness 3 or 4 mm, slice gap 0.5 mm, number of slices 8–14, and 1 excitation. The tetra (tetrahedral) DW orientation scheme was used, which utilises four different combinations of x, y, and z diffusion gradients [20]. b-factor values were increased in 16 steps and one b_0 image was acquired (b-factors: 0, 10, 20, 30, 40, 60, 80, 100, 150, 200, 300, 400, 500, 600, 700, 800 and 900 s/mm²). This scheme resulted in 64 DW images and one b_0 image for each IVIM image series. The actual imaging time depended on the number of slices, which was adjusted to the size of the foetus and to the focus of the investigation, or specifically whether the brain (8–12 slices) or the whole foetal body and placenta (10–15 slices) were the most important organs for clinical decision-making. Imaging time per IVIM acquisition ranged from 1 min 40 s to 3 min 20 s.

IVIM post-processing

Post-processing was carried out using an in-house developed script written in BASH language for Linux. It utilised image processing algorithms from the Functional Magnetic Resonance Imaging of the Brain (FMRIB) Software Library (FSL) [21], C3D [22], and NIFTIREG [23] software packages for image registration and re-sampling. The image analysis script is available as online supplement material to this manuscript.

First, the raw IVIM data were viewed using the *fslview* command of the FSL software and the image frames with the most excessive subject motion were marked and removed from the analysis. This step was followed by a non-linear, free-form deformation-based registration of image frames with the *reg_f3d* command in the NIFTIREG tool, the registration steps of which are illustrated in Fig. 1. This image registration step used a fine deformation grid with a grid spacing of $6 \times 6 \times 6$ mm for the low b-factor image frames and $12 \times 12 \times 12$ mm grid for the high b-factor frames.

Volume of interest definition

After processing IVIM data, averaged images for low b-factors ($b < 250$ s/mm²) and high b-factors (500–900 s/mm²) were generated. Using the manual segmentation tool in the medical imaging interaction toolkit (MITK)

[24], volumes of interest (VOIs) were placed over the central part of the placenta, on the foetal liver, lung parenchyma excluding the hili, kidneys bilaterally, cerebellum and brainstem, frontal or frontoparietal cortical mantle, and white matter of the frontal and parietal lobes (Fig. 2). All VOIs were drawn manually by one observer with four years of experience in foetal MRI. Three-dimensional interpolation in the MITK software was then used to smooth the borders of the delineated organ labels. For the kidneys and the placenta, better visual discrimination from surrounding tissues was achieved by delineating the VOIs by viewing the diffusion images with higher b-factors, while for the other structures we used the diffusion images averaged over lower b-factors.

IVIM model fitting

The IVIM parameters f , d , and D^* were estimated based on the VOI-averaged signal intensity values to achieve a better signal-to-noise ratio (SNR). The analysis of diffusion and perfusion parameters with the IVIM model assumed two compartments without interactions [5]. A bi-exponential model (Eq. 1) was fitted in two steps on the averaged signal intensity over the VOIs:

$$\frac{S}{S_0} = f * e^{-bD^*} + (1-f) * e^{-bd} \quad (1)$$

where S is the measured signal intensity, S_0 is the signal intensity without diffusion-weighting, d is the diffusion coefficient, D^* is the pseudo diffusion coefficient, f is the perfusion fraction, and b is the b-factor.

First, the measurements were fitted for b-values higher than 250 s/mm² to estimate the parameter d using a mono-exponential term. Then, f and D^* were estimated keeping d fixed at the previously fitted value. The IVIM model fitting was carried out with the MITK diffusion toolkit.

Repeatability analysis

Repeatability of f , d , and D^* over the repeated scans was measured as the test–retest variability:

$$VAR\% = 100 * \frac{1}{N} \sum_{i=1}^N \frac{|TEST_i - RETEST_i|}{(TEST_i + RETEST_i)/2} \quad (2)$$

where N is the number of individuals and $TEST_i$ and $RETEST_i$ are the duplicate measurements for subject i .

Next, we tested whether the variability of the IVIM parameters is affected by possible confounds. Multiple, univariate analysis of variance (ANOVA) was carried out with the ‘General linear model’ module in SPSS v22.0 for Windows (Mathworks inc., Nattick, MA, USA). In this analysis, the test–retest difference (that is: $\frac{|TEST_i - RETEST_i|}{(TEST_i + RETEST_i)/2}$) of f , d , and D^* of each organ served as the dependent

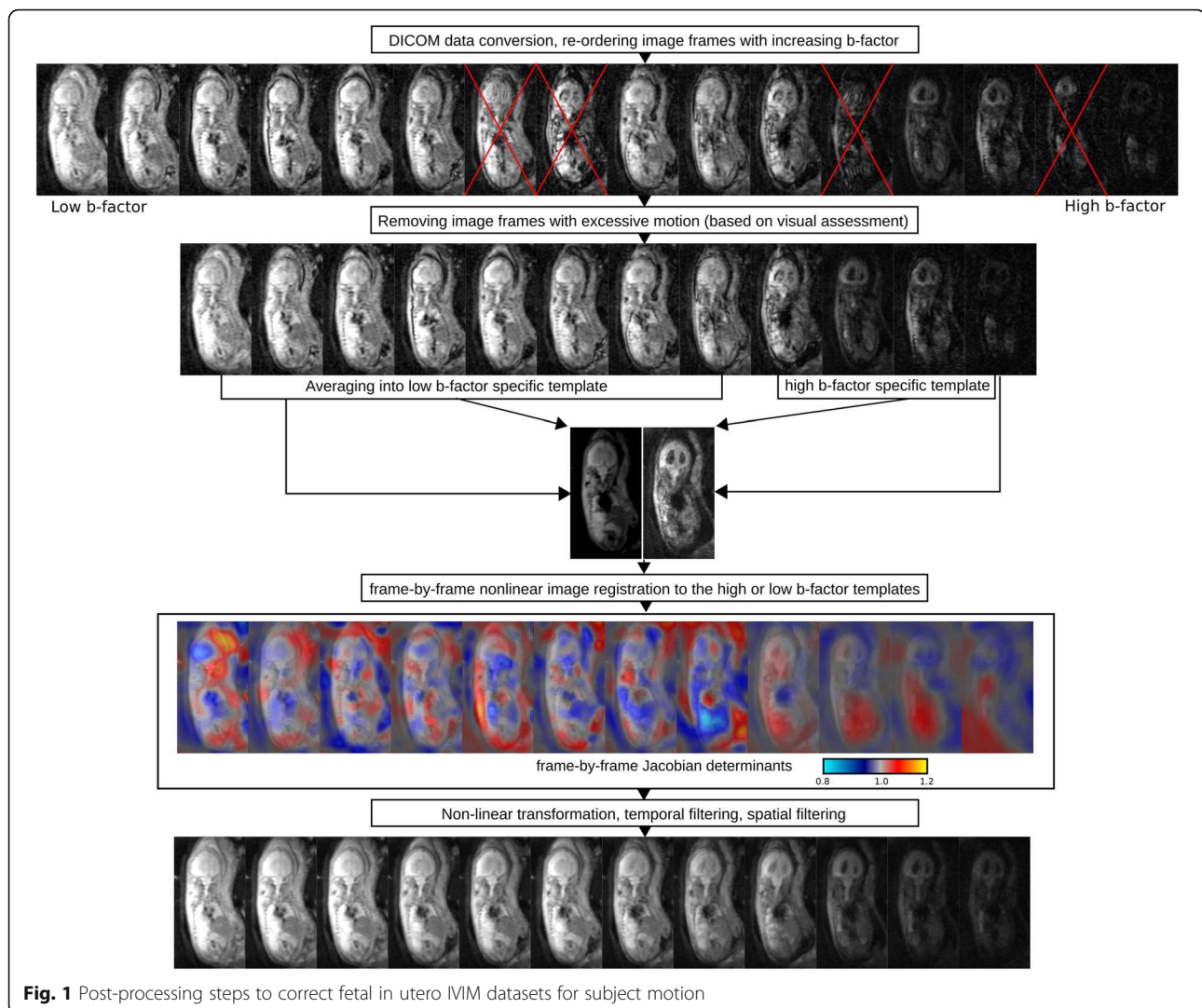

Fig. 1 Post-processing steps to correct fetal in utero IVIM datasets for subject motion

variable. We evaluated the effect of gestational age, maternal age, scanner field strength, and number of removed image frames on the test–retest difference of each IVIM parameter of the investigated organs. To reveal interactions between the IVIM parameters and the assumed confounds, we report results of the ANOVA tests. Values of $p < 0.050$ were considered significant.

Results

IVIM characteristics of fetal tissues and placenta

The typical appearance of the DW foetal images using an IVIM sequence in well-perfused organs is shown in Fig. 3a: increasing the b-value, the signal intensity decreases exponentially, especially with $b > 250 \text{ s/mm}^2$. In the lower b-factor range ($< 250 \text{ s/mm}^2$), the faster diffusion determines a higher S/S_0 ratio than that would be expected by extrapolating the mono-exponential fitting (black dots and black regression line). The IVIM images in the low b-factor range show predominantly T2

characteristics and most foetal organs were easy to delineate. With increasing b-factor, only the brain, kidneys, placenta, and the muscular layer of the uterus remained distinguishable from the background noise.

We found a high microvascular perfusion fraction in the foetal liver ($f = 0.346 \pm 0.101$, mean \pm SD) and lungs ($f = 0.33 \pm 0.112$). The liver appeared as a homogeneously and highly perfused organ on the IVIM parametric maps. The central (hilar) parts of the lungs displayed a higher f than their periphery, while f was not as prominently high as in the adjacent heart and great vessels, which typically had f values over 0.5. The central part of the placenta was moderately and homogeneously perfused (population average $f = 0.28 \pm 0.105$), with a tendency towards a higher perfusion near the basal layer (Fig. 4b and e, asterisk). The kidneys were also moderately perfused ($f = 0.153 \pm 0.09$). We found high heterogeneity and putative partial volume artifacts caused by the movement of these organs relative to the imaging

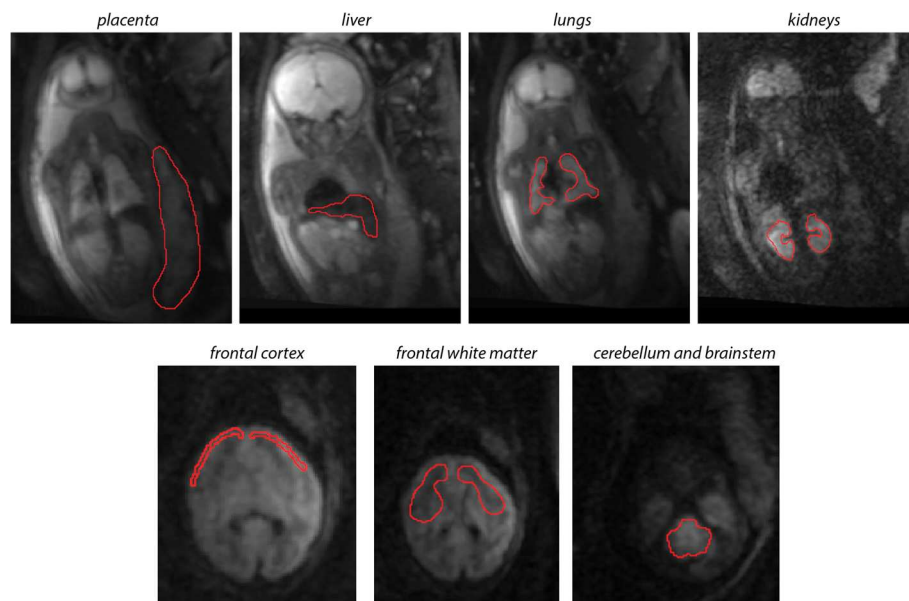

Fig. 2 VOI delineation of various foetal organs and the placenta. VOIs have been manually delineated to test the within-subject repeatability of the parameters that are calculated from IVIM data. Red overlay: manual outlines of the organs. Background image: coronal or axial DW images

plane due to maternal breathing, foetal breathing, and foetal trunk movements.

We investigated two lung pathologies: a congenital diaphragmatic herniation and a cystic adenomatoid malformation of the lung (Fig. 5). The hypoplastic lung in congenital diaphragmatic herniation demonstrated a global reduction of the microvascular perfusion fraction (Fig. 5c). Despite the low SNR, the microvascular perfusion map in the foetal lungs in the cystic adenomatoid malformation f was decreased locally over a demarcated spot in the inferior lobe of the lung (Fig. 5f), this spot being co-localised with the hyperintensity on the T2-weighted image (Fig. 5d).

All the three brain regions demonstrated a low microvascular perfusion (frontal white matter, $f = 0.087 \pm 0.106$; frontal cortex, $f = 0.142 \pm 0.133$; cerebellum, $f = 0.135 \pm 0.122$). Interestingly, in many cases f and D^* in the foetal brain were estimated to be 0, which is most likely an artefact due to the insufficient data quality for estimating low perfusion values, or D^* was estimated to be smaller than d . Compared to the neighbouring central placenta or basal plate (Fig. 4f), the foetal brain, especially the white matter, appeared to be almost non-perfused (Fig. 4c). We measured higher f values in the foetal brain frontal cortex; however, this is likely to arise from partial volume effects with the adjacent cerebrospinal fluid spaces, which inherently displayed a sharp signal decay in DWI experiments due to the bulk movement of proton spins.

Within-subject (test–retest) repeatability

Images acquired with this IVIM protocol were prone to three main sources of motion and consequent artifacts (maternal breathing, foetal body movements, and physiological movements of foetal internal organs), which can be identified by looking at the raw DW images or observing the outlier points of the bi-exponential curve fitting (Fig. 6c).

The effect of large movements of the foetal body was partially mitigated by removing 6.1 ± 7.4 image frames with excessive motion before the analysis. Of the IVIM parameters, the diffusion coefficient showed the highest repeatability for all the investigated foetal structures and the placenta in terms of VAR% (frontal cortex 4.8%, placenta 12.2%), as estimated by the mono-exponential decay of signal intensities corresponding to image frames with a b-factor > 250 s/mm². In contrast, f and D^* values were twice as variable across repeated scans as was d . Only three organs, the placenta, foetal liver and lungs were found to show moderately repeatable perfusion fractions and pseudo-diffusion coefficients (Table 1), while f and D^* of brain areas and kidneys showed a poor repeatability, with a test–retest variability over 25%.

Factors influencing the repeatability of IVIM parameters

In our experiments, the number of frames removed was indicative of the subject motion; a positive correlation was found between the within-subject variability of two IVIM parameters and the number of frames

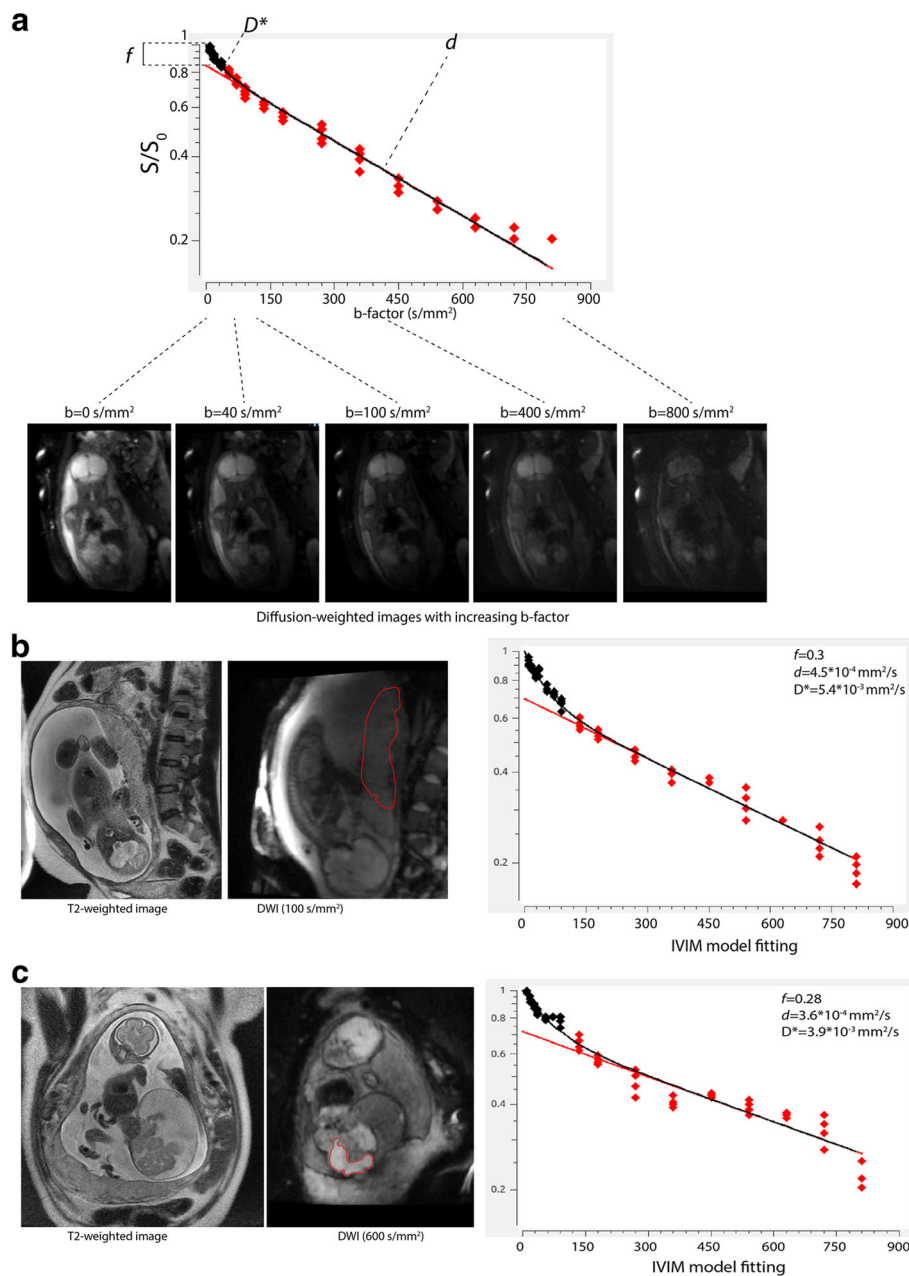

Fig. 3 IVIM imaging in utero. **a** Bi-exponential model fitting on the DWI measurements that have been acquired with increasing b-factor. **b** IVIM imaging of the placenta. *Left*: coronal T2-weighted image; *middle*: DW image (placenta delineated); *right*: IVIM signal and estimates of the diffusion coefficient d , pseudo-diffusion coefficient D^* and the microvascular perfusion fraction f , based on VOI-averaged values. **c** IVIM image of a sacrococcygeal teratoma

removed. The number of frames removed also influenced the repeatability of the diffusion coefficient of the frontal cortex (ANOVA, $F=6.28$, $p=0.046$, $\beta=0.0032$) and that of the perfusion fraction of the cerebellum (ANOVA, $F=25.68$, $p=0.007$, $\beta=0.026$). Fetuses at later ages of gestation showed a higher within-subject variability of the perfusion fraction of the cerebellum (ANOVA, $F=14.625$, $p=0.019$, $\beta=$

0.0042). Scanner type (1.5-T or 3.0-T field strength) and maternal age were not found to correlate with any of the repeatability measurements.

Discussion

Within-subject, repeated in utero IVIM from 15 pregnancies demonstrated that f , d , and D^* can be reliably measured in foetal lungs, liver, and placenta. For these

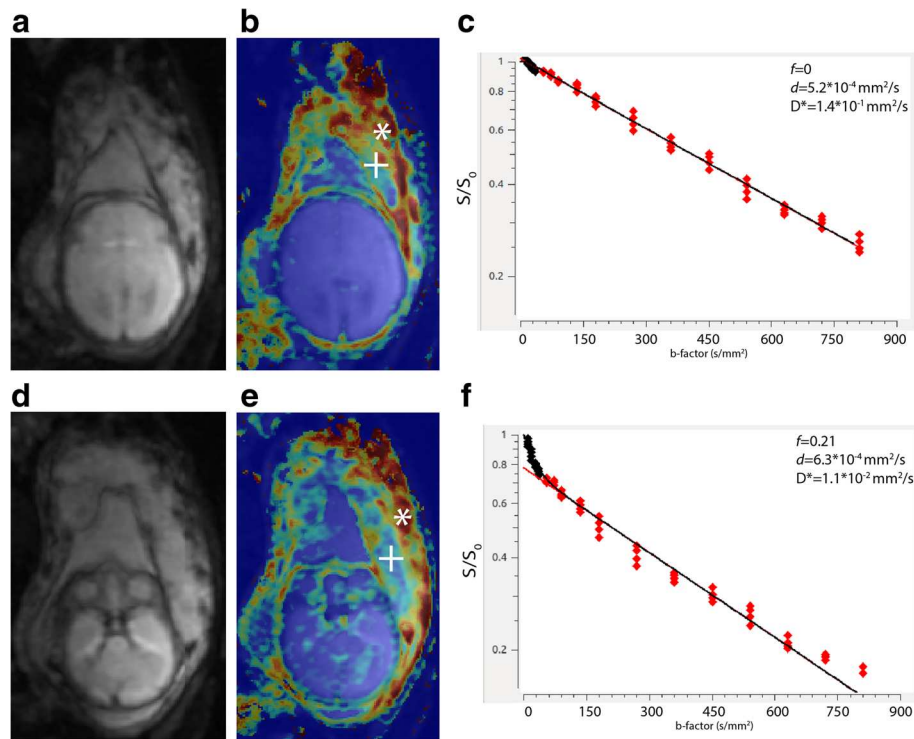

Fig. 4 Foetal brain. **a** DW axial images showing the foetal brain at the level of the third ventricle. **b** Perfusion fraction map at the same level. **c** IVIM model fitting curve of the foetal brain based on a frontal white matter VOI. **d** DW axial images showing the foetal brain and the central part of the placenta. **e** Perfusion fraction map at the same level. **f** IVIM curve of the central placenta. Cross: central part of the placenta, asterisk: basal plate of the placenta

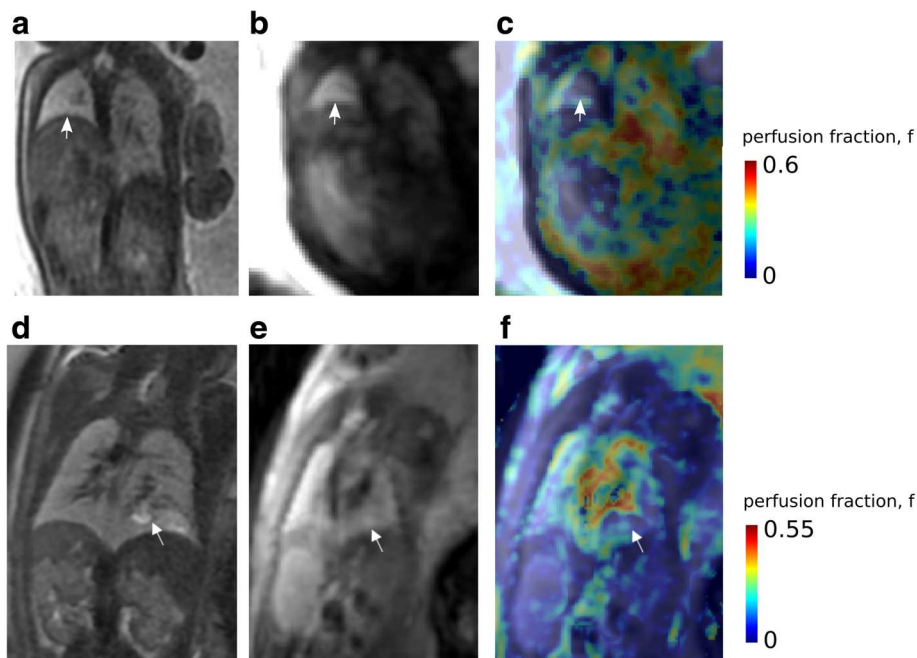

Fig. 5 **a–c** Congenital diaphragmatic hernia: hypoplastic left lung (arrow); normal right lung. **a** T2-weighted coronal image. **b** DWI, b-factor = 0 image. **c** IVIM perfusion fraction map showing decreased microvascular perfusion fraction in the hypoplastic left lung. **d–f** Congenital cystic adenomatoid formation of the right lung. **d** Coronal T2-weighted image showing a hyperintense abnormality at the inferior lobe of the right lung. **e** DWI, b-factor = 0 image. **f** IVIM perfusion fraction map showing a demarcated zone of decreased microvascular perfusion fraction in the affected region of the inferior lobe (arrow)

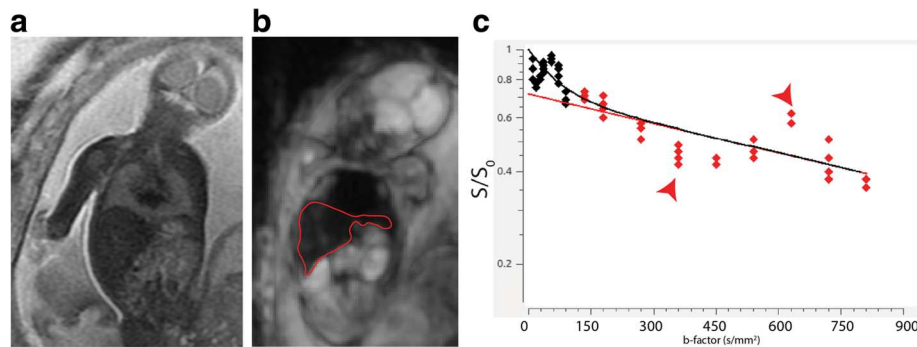

Fig. 6 IVIM imaging of a foetus that has moved considerably during the acquisition. **a** T2-weighted image. **b** DW image. **c** Bi-exponential fitting based on the IVIM measurements. Sudden changes in position and foetal breathing movements cause particularly large displacements of foetal abdominal organs, such as the liver (red outline, middle image), and increase or decrease the measured signal intensity (red arrows)

organs, within-subject variability during test–retest imaging was in the range of 14.4–20.4% for f , 12.2–14.1% for d , and 16.8–25.3% for D^* . The diffusion coefficients of the investigated brain regions were moderately to highly repeatable (variability of 4.8–15.2%). However, f and D^* showed inferior repeatability compared with corresponding measures derived for lungs, liver, and placenta. The IVIM-based parameters of the foetal kidney were revealed to be highly variable across scans.

Quality of foetal IVIM data: repeatability and confounds

The adaptation of diffusion MRI techniques to the foetal age faces numerous challenges [25]. The IVIM approach is based on an echo-planar sequence, more susceptible to image artifacts than standard anatomical MRI [26].

Our study adds more knowledge to the body of previous reports evaluating the reproducibility of the IVIM-derived parameters [27] and extends them by providing initial results about repeatability in utero. An important part of our analysis tested whether acquisition-related or subject-related confounding factors cause significant variability in tissue diffusivity and perfusion. The slow diffusion coefficient d —the parameter most commonly referred to as ADC in clinical studies—was the most repeatable (VAR%, placenta 4.8, liver 13.8%). This finding is in good agreement with previous abdominal IVIM studies reporting that d is twice as reproducible as the microvascular perfusion fraction f or D^* [8]. This is partially due to the fact that the mono-exponential component is estimated by us using numerous measurement points with higher, well separated diffusion-weightings (we used ten measurement points for high b-values, Fig. 3a). Images acquired with higher b-values are less prone to the effects of T2 relaxation [28].

The pseudo-diffusion coefficient D^* and microvascular perfusion fraction f were twice as variable as d , highlighting the uncertainty in estimating the faster

diffusion component, as previously reported [29]. The lower SNR in estimating the fast diffusion component reduces the diagnostic value of such parameters and a further confounding factor arises from the impossibility to reach the desired low diffusion-weighting because of limitations of the scanner hardware [26]. Regarding repeatability, considerable differences were found between foetal organs, with the brain (frontal cortex, white matter, and cerebellum) and the kidney having insufficient repeatability for further analysis. The foetal kidneys were exceedingly prone to motion-related artifacts and their small size putatively increased partial volume errors.

The brain in the developing foetus appeared to have very low D^* and f values, which can reflect low microvascular perfusion. In the adult brain, the capillary blood volume fraction is known to be very low (2–4%) compared to that in other organs [5, 6], determining the need for a very good SNR to reproducibly quantify D^* and f . Furthermore, the immaturity of cerebral capillary vasculature network in the foetus may contribute to the observed low D^* and f values and their low reproducibility. In mid-gestation, the developing cortex and subcortex show lower vessel density and vasculature is more dominated by penetrating arteries running orthogonal to the pial surface rather than long-range cortico-cortical vessels [30]. This may breach one of the important assumptions of IVIM imaging, namely the presence of randomly oriented vascular segments within the imaged voxels, resulting in a low IVIM signal in the foetal brain. However, the most likely explanation for the brain low (or zero) IVIM values lies in the poor data quality of these measurements. For the brain, placenta, and kidney, f was estimated to be zero due to the insufficient fitting of the bi-exponential function from 6.3% of the cases for placenta to 62.5% of the cases for frontal white matter.

We identified a number of additional limiting factors affecting IVIM data quality. The availability of data for test–retest repeatability was restricted by the limited visibility of some of the organs due to the selective placement of the

Table 1 Foetal IVIM parameters and their repeatability across the study population

Structure and number (n) of individuals where the structure was repeatedly imaged	IVIM measurements		Within-subject variability (VAR%)				Subjects where bi-exponential fitting was insufficient, f and $D^* = 0$ (n (%))
	Perfusion fraction f	Diffusion coefficient d (mm ² /s)	Pseudo-diffusion coefficient D^* (mm ² /s)	Perfusion fraction f (%)	Diffusion coefficient d (%)	Pseudo-diffusion coefficient D^* (%)	
Brain, frontal cortex (n = 11)	0.142 ± 0.133 (0–0.54) ^a	$4.7 \times 10^{-4} \pm 9.9 \times 10^{-5}$ (2.9×10^{-4} – 7.7×10^{-4})	$9.5 \times 10^{-3} \pm 2.9 \times 10^{-2}$ (1×10^{-3} – 1.5×10^{-1})	23.5	48	19.9	2 (18.2)
Brain, frontal white matter (n = 8)	0.087 ± 0.106 (0–0.377) ^a	$5.2 \times 10^{-4} \pm 1.3 \times 10^{-4}$ (2.9×10^{-4} – 7.8×10^{-4})	$7.3 \times 10^{-3} \pm 2.8 \times 10^{-2}$ (1×10^{-3} – 1.5×10^{-1})	33.6	12.8	27.9	5 (62.5)
Cerebellum (n = 9)	0.135 ± 0.122 (0–0.419) ^a	$4.6 \times 10^{-4} \pm 1.1 \times 10^{-4}$ (2.3×10^{-4} – 6.9×10^{-4})	$9.4 \times 10^{-3} \pm 3.0 \times 10^{-2}$ (1×10^{-3} – 1.5×10^{-1})	33.5	15.2	28.2	3 (33.3)
Placenta (n = 16)	0.28 ± 0.105 (0–0.479) ^a	$5.4 \times 10^{-4} \pm 8.2 \times 10^{-5}$ (2.9×10^{-4} – 6.8×10^{-4})	$4.7 \times 10^{-3} \pm 3.8 \times 10^{-3}$ (2.5×10^{-3} – 2.3×10^{-2})	16.9	12.2	17	1 (6.3)
Liver (n = 8)	0.346 ± 0.101 (0.149–0.479)	$3.7 \times 10^{-4} \pm 8.7 \times 10^{-5}$ (2.3×10^{-4} – 5.9×10^{-4})	$2.6 \times 10^{-3} \pm 2.4 \times 10^{-3}$ (0 – 9.9×10^{-3})	14.4	13.8	16.8	0 (0)
Lung (n = 9)	0.33 ± 0.112 (0.108–0.548)	$5.5 \times 10^{-4} \pm 9.2 \times 10^{-5}$ (4×10^{-4} – 8.1×10^{-4})	$2.5 \times 10^{-3} \pm 1.3 \times 10^{-3}$ (1×10^{-3} – 5.5×10^{-1})	20.4	14.1	25.3	0 (0)
Kidneys (n = 5)	0.153 ± 0.09 (0–0.307) ^a	$4.2 \times 10^{-4} \pm 8.6 \times 10^{-5}$ (3.1×10^{-4} – 6.4×10^{-4})	$1.7 \times 10^{-2} \pm 4.2 \times 10^{-2}$ (1×10^{-3} – 1.5×10^{-1})	36.2	17	30.1	2 (40)

Data are given as mean ± SD and range, while repeatability is expressed as test–retest variability (VAR%, see Eq. 2) of repeated measurements

^aCases where the number for assessing the variability of f was further reduced due to the insufficient fitting of the bi-exponential curve (in such cases, f and D^* were equal to zero); the number of missing data entries is given in the last column of the table

imaging field of view. Liver and lung microvascular perfusion fractions were estimated to be larger on the 3.0-T magnet compared to the 1.5-T magnet, as previously reported [4, 31, 32]. This might be the consequence of the dependence of microvascular perfusion fraction on the echo time [4], since longer echo times cause greater signal decay at low b-values. MRI at 3.0 T is associated with larger magnetic field inhomogeneity and more susceptibility artifacts, which are exaggerated by the complex chemical environment of the amniotic fluid, the maternal organs and skeletal structures [33]. Multicentre studies [34, 35] have revealed a larger inter-scanner variability than intra-scanner variability for diffusion measures, which calls for a careful interpretation of studies conducted on different scanners. To overcome this limitation, VOI-based or organ-based estimation of IVIM parameters should be used instead of voxel level curve fitting. It was also shown that the quality of IVIM parameters is greatly observer-dependent and additionally depends on sequence parameters and scanner field strength [36] as well as on the mathematical model estimating the parameters [37, 38].

In the in utero setting, the usability is further limited by considerable data dropout. The need to visually control each and every image frame for motion artifacts before image post-processing limits the applicability of the method for diagnostic purposes. This step during the processing work-flow would optimally be replaced with the automatic evaluation of frame-to-frame motion based on similarity metrics [39], but such metrics are challenging to implement in practice due to the gradually changing image contrast with increasing b-values during the acquisition scheme.

In conclusion, IVIM potentially provides a novel method for examining microvascular perfusion and diffusion in the developing human foetus. However, repeatability of perfusion and diffusion parameters depends greatly upon data quality, foetal and maternal movements, and foetal-specific image post-processing.

Abbreviations

ADC: Apparent diffusion coefficient; ANOVA: Analysis of variance; DWI: Diffusion-weighted imaging; FSL: FMRIB software library; IVIM: Intravoxel incoherent motion; MITK: Medical imaging interaction toolkit; MRI: Magnetic resonance imaging; SD: Standard deviation; SNR: signal-to-noise-ratio; VAR: Variability; VOI: Volume of interest

Acknowledgements

The authors thank the radiographer team of the Center for MR-Research for their technical assistance during the project.

Funding

AJ is supported by the OPO Foundation, the Foundation for Research in Science and the Humanities at the University of Zurich, the Hasler Foundation and the Forschungszentrum für das Kind Grant (FZK). AJ and RT are supported by the EMDO Foundation (grant no. 928).

Availability of data and materials

Access restrictions apply to the data underlying the findings as consent was not obtained for the sharing of data outside of the research team.

Authors' contributions

Study concept: AJ, RT, IS; manuscript preparation: AJ, CK, RK, RT; data acquisition: RK, IS; measurements: AJ. All authors read and approved the final manuscript.

Ethics approval and consent to participate

The mothers gave written informed consent before the MRI examination and the Ethical Commission of Canton Zürich approved the study (EK no. 2017-00167).

Consent for publication

Not applicable.

Competing interests

The authors declare that they have no competing interests.

Publisher's Note

Springer Nature remains neutral with regard to jurisdictional claims in published maps and institutional affiliations.

Author details

¹Center for MR-Research, University Children's Hospital, Steinwiesstrasse 75, 8032 Zurich, Switzerland. ²Computational Imaging Research Lab (CIR), Department of Biomedical Imaging and Image-guided Therapy, Medical University of Vienna, Lazarettgasse 14, 1090 Vienna, Austria. ³Department of Diagnostic Imaging, University Children's Hospital, Steinwiesstrasse 75, 8032 Zurich, Switzerland.

Received: 30 August 2017 Accepted: 3 November 2017

Published online: 22 December 2017

References

- Merboldt KD, Hanicke W, Frahm J (1991) Diffusion imaging using stimulated echoes. *Magn Reson Med* 19:233–239
- Le Bihan D, Turner R (1992) The capillary network: a link between IVIM and classical perfusion. *Magn Reson Med* 27:171–178
- Le Bihan D, Breton E, Lallemand D, Aubin ML, Vignaud J, Laval-Jeantet M (1988) Separation of diffusion and perfusion in intravoxel incoherent motion MR imaging. *Radiology* 168:497–505
- Lemke A, Laun FB, Simon D, Stieltjes B, Schad LR (2010) An in vivo verification of the intravoxel incoherent motion effect in diffusion-weighted imaging of the abdomen. *Magn Reson Med* 64:1580–1585
- Federau C, Maeder P, O'Brien K, Browaeys P, Meuli R, Hagmann P (2012) Quantitative measurement of brain perfusion with intravoxel incoherent motion MR imaging. *Radiology* 265:874–881
- Le Bihan D (2012) Diffusion, confusion and functional MRI. *Neuroimage* 62:1131–1136
- Moore RJ, Strachan B, Tyler DJ, Baker PN, Gowland PA (2001) In vivo diffusion measurements as an indication of foetal lung maturation using echo planar imaging at 0.5 T. *Magn Reson Med* 45:247–253
- Barbieri S, Donati OF, Froehlich JM, Thoeny HC (2016) Comparison of intravoxel incoherent motion parameters across MR imagers and field strengths: evaluation in upper abdominal organs. *Radiology* 279:784–794
- lima M, Le Bihan D (2016) Clinical intravoxel incoherent motion and diffusion MR imaging: Past, present, and future. *Radiology* 278:13–32
- Li YT, Cercueil JP, Yuan J, Chen W, Loffroy R, Wang YX (2017) Liver intravoxel incoherent motion (IVIM) magnetic resonance imaging: a comprehensive review of published data on normal values and applications for fibrosis and tumor evaluation. *Quant Imaging Med Surg* 7:59–78
- Moore RJ, Issa B, Tokarczuk P et al (2000) In vivo intravoxel incoherent motion measurements in the human placenta using echo-planar imaging at 0.5 T. *Magn Reson Med* 43:295–302
- Alison M, Chalouhi GE, Autret G et al (2013) Use of intravoxel incoherent motion MR imaging to assess placental perfusion in a murine model of placental insufficiency. *Invest Radiol* 48:17–23
- Derwig I, Lythgoe DJ, Barker GJ et al (2013) Association of placental perfusion, as assessed by magnetic resonance imaging and uterine artery Doppler ultrasound, and its relationship to pregnancy outcome. *Placenta* 34:885–891

14. Siauve N, Chalouhi GE, Deloison B et al (2015) Functional imaging of the human placenta with magnetic resonance. *Am J Obstet Gynecol* 213:103–114
15. Righini A, Bianchini E, Parazzini C et al (2003) Apparent diffusion coefficient determination in normal foetal brain: a prenatal MR imaging study. *AJNR Am J Neuroradiol* 24:799–804
16. Savelli S, Di Maurizio M, Perrone A et al (2007) MRI with diffusion-weighted imaging (DWI) and apparent diffusion coefficient (ADC) assessment in the evaluation of normal and abnormal foetal kidneys: preliminary experience. *Prenat Diagn* 27:1104–1111
17. Balassy C, Kasprian G, Brugger PC et al (2008) Diffusion-weighted MR imaging of the normal foetal lung. *Eur Radiol* 18:700–706
18. Schneider MM, Berman JL, Baumer FM et al (2009) Normative apparent diffusion coefficient values in the developing foetal brain. *AJNR Am J Neuroradiol* 30:1799–1803
19. Lee W, Krisko A, Shetty A et al (2009) Non-invasive foetal lung assessment using diffusion-weighted imaging. *Ultrasound Obstet Gynecol* 34:673–677
20. Conturo TE, McKinstry RC, Akbudak E, Robinson BH (1996) Encoding of anisotropic diffusion with tetrahedral gradients: a general mathematical diffusion formalism and experimental results. *Magn Reson Med* 35:399–412
21. Jenkinson M, Beckmann CF, Behrens TE, Woolrich MW, Smith SM (2012) FSL. *Neuroimage* 62:782–790
22. Yushkevich A, Piven J, Hazlett HC et al (2006) User-guided 3D active contour segmentation of anatomical structures: Significantly improved efficiency and reliability. *Neuroimage* 31:1116–1128
23. Modat M, Ridgway GR, Taylor ZA et al (2010) Fast free-form deformation using graphics processing units. *Comput Methods Programs Biomed* 98:278–284
24. Wolf I, Vetter M, Wegner I et al (2005) The medical imaging interaction toolkit. *Med Image Anal* 9:594–604
25. Kasprian G, Del Rio M, Prayer D (2010) foetal diffusion imaging: pearls and solutions. *Top Magn Reson Imaging* 21:387–394
26. Le Bihan D, Poupon C, Amadon A, Lethimonnier F (2006) Artifacts and pitfalls in diffusion MRI. *J Magn Reson Imaging* 24:478–488
27. Grech-Sollars M, Hales PW, Miyazaki K et al (2015) Multi-centre reproducibility of diffusion MRI parameters for clinical sequences in the brain. *NMR Biomed* 28:468–485
28. Geijer B, Sundgren PC, Lindgren A, Brockstedt S, Ståhlberg F, Holtås S (2001) The value of b required to avoid T2 shine-through from old lacunar infarcts in diffusion-weighted imaging. *Neuroradiology* 43:511–517
29. Pekar J, Moonen CT, van Zijl PC (1992) On the precision of diffusion/perfusion imaging by gradient sensitization. *Magn Reson Med* 23:122–129
30. Miyawaki T, Matsui K, Takashima S (1998) Developmental characteristics of vessel density in the human foetal and infant brains. *Early Hum Dev* 53:65–72
31. Rosenkrantz AB, Oei M, Babb JS, Niver BE, Taouli B (2011) Diffusion-weighted imaging of the abdomen at 3.0 Tesla: image quality and apparent diffusion coefficient reproducibility compared with 1.5 Tesla. *J Magn Reson Imaging* 33:1–135
32. Park HJ, Sung YS, Lee SS et al (2016) Intravoxel incoherent motion diffusion-weighted MRI of the abdomen: The effect of fitting algorithms on the accuracy and reliability of the parameters. *J Magn Reson Imaging* 45:1637–1647
33. Huang SY, Seethamraju RT, Patel P et al (2015) Body MR imaging: artifacts, k-space, and solutions. *Radiographics* 35:1439–1460
34. Sasaki M, Yamada K, Watanabe Y et al (2008) Variability in absolute apparent diffusion coefficient values across different platforms may be substantial: a multivendor, multi-institutional comparison study. *Radiology* 249:624–630
35. Fox RJ, Sakaie K, Lee JC et al (2012) A validation study of multicenter diffusion tensor imaging: reliability of fractional anisotropy and diffusivity values. *AJNR Am J Neuroradiol* 33:695–700
36. Dyvorne HA, Galea N, Nevers T et al (2013) Diffusion-weighted imaging of the liver with multiple b values: effect of diffusion gradient polarity and breathing acquisition on image quality and intravoxel incoherent motion parameters—a pilot study. *Radiology* 266:920–929
37. Conklin J, Heyn C, Roux M, Cerny M, Wintermark M, Federac C (2016) A simplified model for intravoxel incoherent motion perfusion imaging of the brain. *AJNR Am J Neuroradiol* 37:2251–2257
38. Merisaari H, Movahedi P, Perez IM et al (2017) Fitting methods for intravoxel incoherent motion imaging of prostate cancer on region of interest level: Repeatability and Gleason score prediction. *Magn Reson Med* 77:1249–1264
39. Morris D, Nossin-Manor R, Taylor MJ (2011) Preterm neonatal diffusion processing using detection and replacement of outliers prior to resampling. *Magn Reson Med* 66:92–101

Submit your manuscript to a SpringerOpen[®] journal and benefit from:

- Convenient online submission
- Rigorous peer review
- Open access: articles freely available online
- High visibility within the field
- Retaining the copyright to your article

Submit your next manuscript at ► springeropen.com