



Rivaroxaban or vitamin-K antagonists following early endovascular thrombus removal and stent placement for acute iliofemoral deep vein thrombosis

Sebastian, Tim ; Hakki, Lawrence O ; Spirk, David ; Baumann, Frederic A ; Périard, Daniel ; Banyai, Martin ; Spescha, Rebecca S ; Kucher, Nils ; Engelberger, Rolf P

Abstract: Background The optimal anticoagulant following catheter-based therapy of acute iliofemoral deep vein thrombosis (IFDVT) is unknown. Methods From the Swiss Venous Stent registry, an ongoing prospective cohort study, we performed a subgroup analysis of patients with acute IFDVT who underwent catheter-based early thrombus removal followed by nitinol stent placement. Duplex ultrasound and Villalta scores were used to determine patency rates and incidence of the post-thrombotic syndrome (PTS) in patients treated with either rivaroxaban ($n = 73$) or a vitamin K-antagonist (VKA; $n = 38$) for a minimum duration of 3 months. Results Mean follow-up duration was 24 ± 19 months (range 3 to 77 months). Anticoagulation therapy was time-limited (3 to 12 months) in 56% of patients (47% in the rivaroxaban group and 58% in the VKA group, $p = 0.26$), with shorter mean duration of anticoagulation in the rivaroxaban group (180 ± 98 days versus 284 ± 199 days, $p = 0.01$). Overall, primary and secondary patency rates at 24 months were 82% (95%CI, 71–89%) and 95% (95%CI, 87–98%), respectively, with no difference between the rivaroxaban (87% [95%CI, 76–94%] and 95% [95%CI, 85–98%]) and the VKA group (72% [95%CI, 52–86%] and 94% [95%CI, 78–99%]; $p > 0.10$ for both). Overall, 86 (86%) patients were free from PTS at latest follow-up, with no difference between the rivaroxaban and the VKA groups (57 [85%] versus 29 [88%]; $p = 0.76$). Two major bleeding complications (1 in each group) occurred in the peri-interventional period, without any major bleeding thereafter. Conclusions In patients with acute IFDVT treated with catheter-based early thrombus removal and venous stent placement, the effectiveness and safety of rivaroxaban and VKA appear to be similar.

DOI: <https://doi.org/10.1016/j.thromres.2018.10.027>

Posted at the Zurich Open Repository and Archive, University of Zurich

ZORA URL: <https://doi.org/10.5167/uzh-157698>

Journal Article

Accepted Version



The following work is licensed under a Creative Commons: Attribution-NonCommercial-NoDerivatives 4.0 International (CC BY-NC-ND 4.0) License.

Originally published at:

Sebastian, Tim; Hakki, Lawrence O; Spirk, David; Baumann, Frederic A; Périard, Daniel; Banyai, Martin; Spescha, Rebecca S; Kucher, Nils; Engelberger, Rolf P (2018). Rivaroxaban or vitamin-K antagonists

following early endovascular thrombus removal and stent placement for acute iliofemoral deep vein thrombosis. *Thrombosis research*, 172:86-93.
DOI: <https://doi.org/10.1016/j.thromres.2018.10.027>

Rivaroxaban or vitamin-K antagonists following early endovascular thrombus removal and stent placement for acute iliofemoral deep vein thrombosis

Short title: Anticoagulation after endovascular therapy of acute IFDVT

Revision 2 (September 15th, 2018)

Tim Sebastian, MD^{*1}; Lawrence O. Hakki, MB^{†1}; David Spirk, MD^{‡1}; Frederic A Baumann, MD^{*}; Daniel Périard, MD[§]; Martin Banyai, MD^{*}; Rebecca S. Spescha^{*}; Nils Kucher, MD^{*}; and Rolf P. Engelberger, MD^{§†}

^{*}Clinic for Angiology, University Hospital Zurich, Switzerland

[†] Medical Faculty, University of Bern, Switzerland

[‡] Institute of Pharmacology, University of Bern, Switzerland

[§]Division of Angiology, Cantonal Hospital Fribourg, Fribourg, Switzerland

¹T.S., L.O.H. and D.S. contributed equally to the present work.

Total words: 6548

Abstract: 237

Corresponding Author:

Prof. Nils Kucher, M.D.

Director

- 1 Clinic of Angiology
- 2 University Hospital Zurich
- 3 Raemistrasse 100
- 4 8091 Zurich, Switzerland
- 5 Phone: +41 44 255 33 44
- 6 Fax: +41 44 255 43 75
- 7 ORCID-ID: 0000-0002-7352-8709
- 8 Email: nils.kucher@usz.ch

Abstract

Background: The optimal anticoagulant following catheter-based therapy of acute iliofemoral deep vein thrombosis (IFDVT) is unknown.

Methods: From the Swiss Venous Stent registry, an ongoing prospective cohort study, we performed a subgroup analysis of patients with acute IFDVT who underwent catheter-based early thrombus removal followed by nitinol stent placement. Duplex ultrasound and Villalta scores were used to determine patency rates and incidence of the post-thrombotic syndrome (PTS) in patients treated with either rivaroxaban (n=73) or a vitamin K-antagonist (VKA; n=38) for a minimum duration of 3 months.

Results: Mean follow-up duration was 24 ± 19 months (range 3 to 77 months). Anticoagulation therapy was time-limited (3 to 12 months) in 56% of patients (47% in the rivaroxaban group and 58% in the VKA group, $p=0.26$), with shorter mean duration of anticoagulation in the rivaroxaban group (180 ± 98 days versus 284 ± 199 days, $p=0.01$). Overall, primary and secondary patency rates at 24 months were 82% (95%CI, 71-89%) and 95% (95%CI, 87-98%), respectively, with no difference between the rivaroxaban (87% [95%CI, 76-94%] and 95% [95%CI, 85-98%]) and the VKA group (72% [95%CI, 52-86%] and 94% [95%CI, 78-99%]; $p>0.10$ for both). Overall, 86 (86%) patients were free from PTS at latest follow-up, with no difference between the rivaroxaban and the VKA groups (57 [85%] versus 29 [88%]; $p=0.76$). Two major bleeding complications (1 in each group) occurred in the peri-interventional period, without any major bleeding thereafter.

1 Conclusions: In patients with acute IFDVT treated with catheter-based early thrombus
2 removal and venous stent placement, the effectiveness and safety of rivaroxaban and
3 VKA appear to be similar.

4

5 Clinical Trial Registration: The study is registered on the National Institutes of Health
6 website (ClinicalTrials.gov; identifier NCT02433054).

7

8 Keywords: Anticoagulation; catheter-directed thrombolysis; deep vein thrombosis;
9 post-thrombotic syndrome; rivaroxaban

1 **Introduction**

2 Deep vein thrombosis (DVT) is associated with severe morbidity and mortality. It is the
3 most frequent type of venous thromboembolism (VTE) and responsible for
4 approximately 800.000 deaths per year in the European Union and the United States
5 combined.[1, 2] The most important long term complications of DVT are the post-
6 thrombotic syndrome (PTS) and recurrent VTE. Patients with iliofemoral DVT (IFDVT)
7 are at particularly high risk, with up to 50% of these patients suffering from the PTS,[3-
8 5] most likely due to the strategic anatomic location with low recanalization rates of
9 these veins.[6] Furthermore, patients with IFDVT have a twofold higher risk for
10 recurrent VTE under therapeutic anticoagulation therapy than patients with more distal
11 DVT.[7]

12 Early endovascular thrombus removal therapy, i.e. catheter-directed thrombolysis
13 (CDT) or pharmacomechanical thrombectomy (PMT), reduces the risk of moderate or
14 severe PTS by removing the occluding thrombus and by preventing secondary venous
15 valve damage.[8-10] Up to 80% of patients with IFDVT have an underlying obstructive
16 iliac vein lesion,[11, 12] which can be treated by stent placement once the acute
17 thrombus has been removed.[13] Venous patency rates 6-24 months after catheter-
18 based thrombus removal with or without stent placement in patients with IFDVT ranged
19 between 72% and 100%.[14-16] Based on the results of small randomized-controlled
20 trials and prospective cohort studies, clinical practice guidelines suggest the use of
21 early thrombus removal strategies and adjunctive use of venous stents for residual
22 obstructive vein lesions as first-line therapy in selected patients with acute IFDVT and
23 low bleeding risk.[17-20]

24 Anticoagulation therapy remains the cornerstone for patients with DVT. Recently,
25 direct oral anticoagulants (DOAC), including rivaroxaban, have replaced vitamin K-

1 antagonists (VKA) as first-line therapy in most DVT patients, due to reduced risk of
2 major bleeding [21-24] and increased patient comfort. DOACs may become an
3 alternative to low-molecular-weight heparins (LMWH) in patients with cancer-
4 associated thrombosis and low risk of bleeding.[25, 26] However, the optimal type and
5 duration of anticoagulant therapy after early thrombus removal for acute IFDVT,
6 particularly in the presence of venous stents, is still unclear. Several studies have
7 investigated the efficacy and safety of early thrombus removal and venous stent
8 placement, but little attention has been paid to exploration and verification of
9 antithrombotic therapy.[3, 9, 13, 15, 27-32] The majority of available studies reported
10 time-limited anticoagulation with VKA after catheter-based therapy, but stent
11 placement rates varied significantly between the studies (7% – 100%). Although there
12 is a consensus that anticoagulation therapy is preferable to antiplatelet therapy, it
13 remains unclear whether DOAC are equally effective as VKA in this setting.
14 Unfortunately, recent large randomized controlled trials comparing the different
15 DOACs with LMWH/VKA systematically excluded patients undergoing early thrombus
16 removal or stent placement.[22, 24, 33, 34]. At present, consensus statement
17 guidelines do not specifically address anticoagulant therapy in patients undergoing
18 endovascular treatment of DVT.[19, 35]

19 The aim of our study was to report the effectiveness and safety of rivaroxaban and
20 VKA in patients with early endovascular thrombus removal and stent placement for
21 acute IFDVT.

Methods

Study design

We performed a subgroup analysis derived from the Swiss Venous Stent registry, an ongoing prospective study enrolling consecutive patients who received venous nitinol stents at the University Clinic of Angiology in Bern since July 2011. We included all patients with acute IFDVT who underwent endovascular thrombus removal therapy (CDT and/or PMT) followed by stent placement. All patients had at least one clinical visit and duplex ultrasound study. Exclusion criteria were the inability to provide informed consent, age below 18 years, estimated life expectancy <3 months, endovascular therapy without stent placement, and post-interventional anticoagulation therapy other than rivaroxaban or VKA. For the current analysis, 11 patients who underwent endovascular therapy for IFDVT but received parenteral anticoagulation therapy only due to cancer associated IFDVT were excluded. During the study period, the stent placement rate in patients with IFDVT treated with early thrombus removal was 80%.[13, 16] The registry and participant consent form were approved by the Swiss Ethics Committee on research involving humans. The study is registered on the National Institutes of Health website (ClinicalTrials.gov; identifier NCT02433054). All authors had full access to all the data in the study.

Data and subgroup definitions

For all enrolled patients, baseline demographic information, disease-specific information (thrombosis localization, involved venous segments, symptom onset, recurrence), comorbid conditions, risk factors, and anticoagulation therapy (anticoagulant type, treatment duration, bleeding complications) were recorded using

a standardized case report form. Procedural data included type of catheter intervention (CDT/PMT), duration, dose and success of thrombolysis, and type and number of implanted stents.

For the purpose of the present analysis, we predefined two patient subgroups:

1. Patients treated with rivaroxaban for a minimum of 3 months.
2. Patients treated with VKA (targeting INR of 2.0 – 3.0) for a minimum of 3 months.

Diagnosis and anticoagulation therapy

IFDVT was objectively confirmed by duplex ultrasound or contrast-enhanced computed tomography. Acute DVT was defined as symptom duration ≤ 14 days; subacute DVT as thrombosis for which symptoms were present for 15 to 28 days. DVT was defined as provoked in the presence of recent immobilization (bed ridden for >72 h, plaster cast, or long-distance travel of >6 h), postoperative, trauma, hormone therapy (oral contraceptives, postmenopausal hormonal replacement, tamoxifen use), active cancer, pregnancy or postpartal period, or after acute medical illness (e.g. pneumonia, congestive heart failure).[36]

On admission, an intravenous bolus of heparin of 80 units per kg body weight was administered. If the patient was already on full anticoagulation therapy, the initial bolus was omitted. In case of CDT, patients were treated with intravenous heparin administered through the venous access sheath throughout the thrombolysis until time of second look venography, adjusted to target a factor Xa inhibition activity of 0.3 to 0.7 IU/ml. Within 24 h after full completion of the endovascular therapy, heparin was converted to either VKA (with overlapping LMWH for at least 5 days) or rivaroxaban. The choice of anticoagulation therapy was up to the treating vascular specialist, and there was no predefined algorithm for the allocation of the anticoagulation therapy.

VKA dosage was adapted by the general practitioner and we did not collect data on the time in the therapeutic range in the VKA group. We did not prescribe antiplatelet therapy after venous stenting by default, unless otherwise indicated.

Catheter-based therapy

Details on the CDT and PMT procedures have been published previously.^[13, 37] In patients with thrombus extension into the popliteal veins or into the inferior vena cava, initial CDT was performed with a standard multi-sidehole catheter (e.g. Craig-McNamara®, ev3 Endovascular, Plymouth, MN, USA) or an ultrasound-assisted catheter system (EkoSonic MACH4 Endovascular System®, EKOS Corporation, Bothell, WA, USA) according a standardized catheter thrombolysis protocol (20 mg recombinant tissue plasminogen activator [Actilyse; Boehringer Ingelheim, Ingelheim am Rhein, Germany] over 15 h).^[13, 16] In case of residual thrombi, either prolonged CDT or additional PMT using an AngioJet device (Boston Scientific, Minneapolis, MN, USA) was performed. If the thrombus burden was less extensive, single session PMT with an AngioJet device without prior CDT was an option.^[37] Significant residual vein stenosis (visualized by digital subtraction venography in two orthogonal views, or by intravascular ultrasound if venography was equivocal), defined as luminal narrowing >50%, absent antegrade flow, or presence of collateral flow at the site of suspected stenosis, were treated by balloon angioplasty and stent implantation as previously described.^[37]

Clinical follow-up

Clinical follow-up visits were routinely performed at our outpatient clinic by vascular specialists at 3, 6, 12 months, followed by yearly visits. At each visit, symptoms and

clinical signs of PTS were recorded using the Villalta score and revised venous clinical severity scores (rVCSS).[38, 39] Current anticoagulation therapy and recent VTE complications were assessed. Patients received a standardized duplex sonography examination at each follow-up visit, scanning for thrombotic and post-thrombotic changes of both the treated stent segments and the inflow vessels.

Definition of outcomes

Technical success was defined as antegrade flow and maximal luminal stenosis of $\leq 30\%$ at termination of the procedure by venography, and evidence of spontaneous flow in the treated vein segment by duplex sonography.[13] *Primary patency rate* was defined as the percentage of patients with primary treatment success and without the occurrence of either thrombosis of the treated segment or re-intervention to maintain patency of the treated segment. *Primary assisted patency rate* was defined as the percentage of patients with primary treatment success and without the occurrence of thrombosis of the treated segment, irrespectively of any interval therapy. *Secondary patency rate* was defined as the percentage of patients with primary treatment success and without the occurrence of permanent loss of flow in the treated segment, irrespectively of any interval therapy.[40]

In order to distinguish between the bleeding complications due to the endovascular intervention and those due to the anticoagulation therapy thereafter, we defined *peri-interventional bleeding complications* as bleeding complications within the first 72 h and *post-interventional bleeding complications* as bleeding complications ≥ 72 h after the end of the catheter-based treatment. Bleeding complications were classified according to the International Society on Thrombosis and Haemostasis, where major bleedings are either 1) fatal bleeding, 2) symptomatic bleeding in a critical area or

organ, such as intracranial, intraspinal, intraocular, retroperitoneal, intraarticular or pericardial, or intramuscular with compartment syndrome, and/or 3) bleeding causing a drop in hemoglobin level of 20g/L, or leading to transfusion of ≥ 2 units of packed red blood cells. Minor bleedings are less severe bleedings not included in the definition of major bleedings.[41]

Presence of PTS was defined as a total Villalta score of ≥ 5 points, or the presence of a venous ulcer. PTS was classified as mild (Villalta score of 5 to 9 points), moderate (10 to 14 points), or severe (≥ 15 points, or presence of venous ulcers).

Statistical analysis

Data are presented as means \pm standard deviations or absolute numbers and percentages for continuous and categorical variables, respectively. Categorical outcomes are presented as percentage with 95% confidence intervals (95%CI).

P-values for differences between the groups were calculated from unpaired t-tests or Wilcoxon rank test where appropriate for continuous variables, and chi-square test for categorical variables. The cumulative risks of patency rates were estimated with the Kaplan–Meier method, and compared by use of a univariate Cox-regression analysis. In addition, we compared time to events for primary and secondary patency rates between the groups using the log-rank test. A p-value < 0.05 was considered statistically significant. Data were analyzed using STATA 14.1 software (STATACorp LP, College Station, TX, USA).

Results

Baseline characteristics and thrombosis extension

A total of 111 patients with a mean age of 46 ± 20 years were included. Baseline characteristics were similar in both groups except for age, immobilization, hormone therapy and duration of symptoms (Table 1). All patients had thrombotic occlusion of the common or the external iliac veins, with thrombus extension to the common femoral, femoral, popliteal veins or the inferior vena cava in 79 (71%), 51 (46%), 38 (34%) and 22 (20%) patients, respectively, without difference between both study groups (Table 1).

Procedural data

Primary treatment success was achieved in all patients. CDT alone or in combination with PMT was performed in 102 (92%) patients, with no difference between the two study groups (Table 2). Procedural details including treatment duration, dose, thrombolysis success and number of stents were similar in both groups (Table 2).

Anticoagulation therapy

All patients received anticoagulation therapy for a minimum duration of three months, with 73 (66%) patients being treated with rivaroxaban and 38 (34%) patients with VKA (Table 2). Anticoagulation was prescribed for a limited duration in 56 (50%) of patients, and for extended duration in 44 (40%) of patients. In 11 (10%) patients, the duration (limited or extended) of anticoagulation therapy was not yet determined at the last follow-up visit. In patients with anticoagulation of limited duration, mean duration of anticoagulation therapy was shorter in the rivaroxaban group than in the VKA group

(180±98 days versus 284±199 days, $p=0.01$). At baseline, a total of 11 (10%) patients were on antiplatelet therapy, 7 (9.7%) in the rivaroxaban group and 4 (10.5%) in the VKA group ($p=0.89$). In the post-interventional period, 17 (15.5%) patients were treated with antiplatelet therapy in addition to anticoagulation, with more patients treated in the VKA group than in the rivaroxaban group (11 [28.9%] versus 6 [8.3%]; $p=0.004$), for a median duration of 152 days (range 87 to 1123 days). A total of 5 (4.5%) patients received antiplatelet therapy during follow-up (3 [4.2%] in the rivaroxaban group versus 2 [5.3%] in the VKA group; $p=0.79$).

Patency rates

The mean follow-up duration was 24±19 months (range 3 to 77 months), with a shorter follow-up duration in the rivaroxaban group (22±16 months) than in the VKA group (31±23 months, $p=0.02$). Overall, primary patency rates at 12 and 24 months were 88% (95%CI, 80-93%) and 82% (95%CI, 71-89%), respectively, with no difference between the rivaroxaban group (90% [95%CI, 80-95%] and 87% [95%CI, 76-94%]) and the VKA group (85% [95%CI, 68-94%] and 72% [95%CI, 52-86%], $p=0.12$, Figure 1), with a non-significant hazard ratio of 0.49 (95%CI; 0.20-1.20) in favour of rivaroxaban in univariate Cox regression analysis. Among the baseline characteristics from Table 1, only active malignancy (hazard ratio of 10.2; 95%CI 2.9-36.4) was significantly associated with reduced primary patency.

Overall, primary assisted patency rates at 12 and 24 months group were 90% (95%CI, 82-95%) and 88% (95%CI, 80-94%), respectively, with no difference between the rivaroxaban group (91% [95%CI, 82-96%] and 89% [95%CI, 79-95%]) and the VKA group (88% [95%CI, 71-95%] and 88% [95%CI, 71-95%], $p=0.34$). Overall, secondary patency rates at 12 and 24 months were 96% (95%CI, 89-98%) and 95% (95%CI, 87-

98%), respectively, with no difference between the rivaroxaban group (97% [95%CI, 89-99%] and 95% [95%CI, 85-98%]) and the VKA group (94% [95%CI, 78-98%] and 94% [95%CI, 78-99%], $p=0.83$, Figure 2).

Clinical outcomes and complications during follow-up

Clinical follow-up data were available for 100 (90%) patients. In 11 (10%) patients with available duplex ultrasound examinations, the Villalta score could not be calculated because of missing data for individual score items. Overall, 86 (86%) patients were free from PTS at latest follow-up, with no difference between the rivaroxaban and the VKA groups (57 [85%] versus 29 [88%]; $p=0.76$; Table 3): 13 (13%) patients (9 [13%] in the rivaroxaban versus 4 [12%] in the VKA group; $p=0.85$) developed a mild PTS, and 1 (1%) patient in the rivaroxaban group developed a moderate PTS. None developed severe PTS or leg ulcers. Overall, the final mean Villalta score was 1.6 ± 2.1 (1.8 ± 2.3 in the rivaroxaban versus 1.5 ± 2.0 in the VKA group; $p=0.55$) and the mean rVCSS was 2.4 ± 2.4 (2.6 ± 2.6 in the rivaroxaban versus 2.0 ± 2.1 in the VKA group; $p=0.30$) at latest follow-up (Table 3).

Overall, 15 (14%) patients developed a recurrent VTE during follow-up: 13 (12%) had thrombotic stent reocclusion, with 5 (5%; 3 [4%] in the rivaroxaban and 2 [5%] in the VKA group; $p=0.78$) patients having an early stent thrombosis (within 30 days), and 8 (4 [5%] in the rivaroxaban and 4 [11%] in the VKA group; $p=0.33$) patients had late stent thrombosis (after 30 days). One (1%) patient in the rivaroxaban group had a symptomatic non-fatal pulmonary embolism, and 1 (1%) patient in the VKA group had a contralateral DVT.

1 Bleeding complications occurred in 11 (10%) patients, with 6 (8%) in the rivaroxaban
2 and 5 (13%) in the VKA group ($p=0.41$). Major bleeding complications occurred in 2
3 (2%) patients, both in the peri-interventional period, with 1 (1%; retroperitoneal
4 hemorrhage requiring 4 U of packed blood cells) in the rivaroxaban and 1 (3%,
5 bleeding complication at the inguinal puncture site requiring re-intervention with
6 delayed wound healing) in the VKA group ($p=0.64$). Minor bleeding complications
7 occurred in 9 (8%) patients, with 5 (7%) in the rivaroxaban and 4 (11%) in the VKA
8 group ($p=0.50$). Four (44%) of them occurred in the peri-interventional period (all minor
9 bleeding complications at the venous puncture site), and 5 (56%) in the post-
10 interventional period (increased menstrual bleedings, epistaxis, bleeding after venous
11 blood sampling).

Discussion

We report the first larger, prospective cohort study on post-intervention anticoagulation therapy following catheter-based early thrombus removal and stent placement in patients with acute IFDVT. We found that the effectiveness and safety of rivaroxaban appeared to be at least as good as VKA to preserve stent patency without an increased risk for bleeding complications or VTE recurrence.

Currently, anticoagulation therapy remains standard of care for the treatment of DVT, and there is an ongoing debate whether an additional early thrombus removal strategy is superior to conservative therapy, at least in selected patients at high risk of PTS.

Several studies have linked early thrombus removal therapy to decreased occurrence of PTS.[3, 13, 15, 27-29] The randomized controlled *TORPEDO* (Thrombus Obliteration by Rapid Percutaneous Endovenous Intervention in Deep Venous Occlusion) and *CaVenT* (Catheter-directed Venous Thrombolysis) trials showed a 23% and 28% absolute risk reduction in PTS occurrence after 30 and 60 months, respectively.[15, 27] In contrast, the largest, most recent *ATTRACT* (Thrombus Removal with Adjunctive Catheter-Directed Thrombolysis Randomized Trial) study failed to confirm these findings, as catheter-based therapy only prevented moderate-to-severe PTS.[10] None of these trials specifically reported on patency or clinical outcomes according to different anticoagulation treatment regimens. To our knowledge, there are no other studies available comparing the efficacy and safety of various anticoagulation therapy regimens in the setting of early thrombus removal for acute IFDVT.

The average age in our study population (46 years) was somewhat lower than in the three previous trials (53-61 years).[10, 15, 28] In the *CaVenT*, *TORPEDO*, and *ATTRACT* trials, VKA were the most frequently prescribed anticoagulants. The mean duration of anticoagulation therapy in patients with limited duration anticoagulation in

1 the *ATTRACT* trial (211 days) was similar compared to our study (219 days), the two
2 other trials did not report on the duration of anticoagulation therapy. In contrast to our
3 cohort of IFDVT patients, of whom all received a venous stent, only 17%, 30%, and
4 24% of patients included in the aforementioned trials received venous stents,
5 respectively. Unfortunately, the *ATTRACT* trial did not investigate venous patency.
6 While the presence of a stent as foreign body in the venous system might be
7 considered a risk factor for early re-thrombosis on one hand, the elimination of the
8 obstructing vein lesion is likely to reduce the long-term risk of ipsilateral recurrent DVT
9 on the other. It remains unknown if venous stent placement in this setting has an effect
10 on VTE recurrence and as a consequence on the required duration of anticoagulation
11 therapy.

12 Currently, there is a great inconsistency in the use of antithrombotic agents after
13 endovascular therapy of IFDVT. According to a recent international survey completed
14 by 106 experts, half of them reported to use LMWH then VKA for 6 to 12 months for a
15 presented case scenario of an acute IFDVT treated with CDT and venous stent
16 placement, and one third of the experts reported the use of DOACs. Antiplatelet agents
17 were used in combination with either DOACs or VKA by 27% and long-term
18 anticoagulation with either DOACs or VKA was used by 12% of the experts.[42]

19 The standard of care for decades with VKA (with concomitant LMWH for the first few
20 days) for the management of acute DVT has recently been replaced by DOACs, either
21 directly after the diagnosis (e.g. rivaroxaban and apixaban) or preceded by LMWH for
22 5-10 days (e.g. dabigatran and edoxaban).[35] However, none of the DOACs has been
23 tested in patients treated with early thrombus removal or venous stenting.[22, 24, 33,
24 34] Our study results add to the current knowledge that rivaroxaban, started within 24
25 hours after the end of the endovascular procedure, appears to be at least as effective
26 and safe as the combination LMWH/VKA without an increase in bleeding complications.

1 Most bleeding complications occurred in the peri-procedural period and are certainly
2 due to the endovascular intervention itself, while in the post-interventional period only
3 few minor bleedings occurred in both study groups.

4 The clinical outcomes were favourable in both study groups, with only 14% of patients
5 having a PTS after a mean follow-up of 24 months. Our results confirm the previous
6 report from the pooled data of the randomized controlled *BERNUTIFUL* (BERN
7 Ultrasound-assisted Thrombolysis for Ilio-Femoral deep vein thrombosis versus
8 standard catheter directed thrombolysis) trial, which reported an overall incidence of
9 PTS at 12 months follow-up of 11%.[16] These results are in contrast with the relatively
10 high incidence of PTS at 24 months in the interventional study arms of the *CaVenT*
11 (41%) and *ATTRACT* (31%) trials, [3, 10] which might be due to the much higher stent
12 placement rate in the *BERNUTIFUL* trial (80%) and the present study.[16]

13 Our study has several limitations. First, it was not randomized, and selection bias may
14 have been present since anticoagulation choice was left to the treating physician.
15 Second, patients in the VKA group had longer symptom duration, and INR levels and
16 time in therapeutic range were not assessed. This may have influenced patency rates
17 and the incidence of the PTS. Third, sample size was moderate, and group sizes were
18 unequal. In a post-hoc analysis, the power to detect meaningful differences between
19 the study groups based on our sample size and the observed primary patency rates
20 was only 50%. Therefore, our results are hypothesis generating only and do not allow
21 statements regarding the superiority of the various treatments. Fourth, patients with
22 early thrombus removal without venous stent placement were not included in the Swiss
23 Venous Stent registry. Last, the study was conducted in a single Swiss tertiary hospital,
24 therefore limiting the generalizability of our findings.

- 1 In conclusion, rivaroxaban initiated after early thrombus removal and venous stent
- 2 placement for acute IFDVT appeared to have similar effectiveness and rates of
- 3 bleeding compared to standard therapy with LMWH as a bridge to VKA.

References

- 1 Cohen AT, Agnelli G, Anderson FA, Arcelus JI, Bergqvist D, Brecht JG, Greer
2 IA, Heit JA, Hutchinson JL, Kakkar AK, Mottier D, Oger E, Samama MM, Spannagl M,
3 Europe VTEIAGi. Venous thromboembolism (VTE) in Europe. The number of VTE
4 events and associated morbidity and mortality. *Thromb Haemost.* 2007; **98**: 756-64.
- 5
6 2 Heit JA, Cohen AT, Anderson FA. Estimated Annual Number of Incident and
7 Recurrent, Non-Fatal and Fatal Venous Thromboembolism (VTE) Events in the US.
8 *Blood.* 2005; **106**: 910-.
- 9 3 Enden T, Haig Y, Klow NE, Slagsvold CE, Sandvik L, Ghanima W, Hafsahl G,
10 Holme PA, Holmen LO, Njaastad AM, Sandbaek G, Sandset PM, CaVen TSG. Long-
11 term outcome after additional catheter-directed thrombolysis versus standard
12 treatment for acute iliofemoral deep vein thrombosis (the CaVenT study): a
13 randomised controlled trial. *Lancet.* 2012; **379**: 31-8. 10.1016/S0140-6736(11)61753-
14 4.
- 15 4 Kahn SR, Shrier I, Julian JA, Ducruet T, Arsenault L, Miron MJ, Roussin A,
16 Desmarais S, Joyal F, Kassis J, Solymoss S, Desjardins L, Lamping DL, Johri M,
17 Ginsberg JS. Determinants and time course of the postthrombotic syndrome after
18 acute deep venous thrombosis. *Ann Intern Med.* 2008; **149**: 698-707.
- 19 5 Ziegler S, Schillinger M, Maca TH, Minar E. Post-thrombotic syndrome after
20 primary event of deep venous thrombosis 10 to 20 years ago. *Thromb Res.* 2001; **101**:
21 23-33.
- 22 6 Fraser DG, Moody AR, Morgan PS, Martel A. Iliac compression syndrome and
23 recanalization of femoropopliteal and iliac venous thrombosis: a prospective study with
24 magnetic resonance venography. *J Vasc Surg.* 2004; **40**: 612-9.
25 10.1016/j.jvs.2004.05.029.

7 Douketis JD, Crowther MA, Foster GA, Ginsberg JS. Does the location of
thrombosis determine the risk of disease recurrence in patients with proximal deep
vein thrombosis? *Am J Med.* 2001; **110**: 515-9.

8 Haig Y, Enden T, Slagsvold CE, Sandvik L, Sandset PM, Klow NE. Residual
rates of reflux and obstruction and their correlation to post-thrombotic syndrome in a
randomized study on catheter-directed thrombolysis for deep vein thrombosis. *J Vasc
Surg Venous Lymphat Disord.* 2014; **2**: 123-30. 10.1016/j.jvsv.2013.10.054.

9 Sillesen H, Just S, Jorgensen M, Baekgaard N. Catheter directed thrombolysis
for treatment of ilio-femoral deep venous thrombosis is durable, preserves venous
valve function and may prevent chronic venous insufficiency. *Eur J Vasc Endovasc
Surg.* 2005; **30**: 556-62. 10.1016/j.ejvs.2005.06.012.

10 Vedantham S, Goldhaber SZ, Julian JA, Kahn SR, Jaff MR, Cohen DJ,
Magnuson E, Razavi MK, Comerota AJ, Gornik HL, Murphy TP, Lewis L, Duncan JR,
Nieters P, Derfler MC, Filion M, Gu CS, Kee S, Schneider J, Saad N, Blinder M, Moll
S, Sacks D, Lin J, Rundback J, Garcia M, Razdan R, VanderWoude E, Marques V,
Kearon C, Investigators AT. Pharmacomechanical Catheter-Directed Thrombolysis for
Deep-Vein Thrombosis. *N Engl J Med.* 2017; **377**: 2240-52. 10.1056/NEJMoa1615066.

11 Birn J, Vedantham S. May-Thurner syndrome and other obstructive iliac vein
lesions: meaning, myth, and mystery. *Vasc Med.* 2015; **20**: 74-83.
10.1177/1358863X14560429.

12 Chung JW, Yoon CJ, Jung SI, Kim HC, Lee W, Kim YI, Jae HJ, Park JH. Acute
iliofemoral deep vein thrombosis: evaluation of underlying anatomic abnormalities by
spiral CT venography. *J Vasc Interv Radiol.* 2004; **15**: 249-56.

13 Engelberger RP, Fahrni J, Willenberg T, Baumann F, Spirk D, Diehm N, Do DD,
Baumgartner I, Kucher N. Fixed low-dose ultrasound-assisted catheter-directed

thrombolysis followed by routine stenting of residual stenosis for acute ilio-femoral deep-vein thrombosis. *Thromb Haemost.* 2014; **111**: 1153-60. 10.1160/TH13-11-0932.

14 Elsharawy M, Elzayat E. Early results of thrombolysis vs anticoagulation in iliofemoral venous thrombosis. A randomised clinical trial. *Eur J Vasc Endovasc Surg.* 2002; **24**: 209-14.

15 Haig Y, Enden T, Grotta O, Klow NE, Slagsvold CE, Ghanima W, Sandvik L, Hafsahl G, Holme PA, Holmen LO, Njaaastad AM, Sandbaek G, Sandset PM, CaVen TSG. Post-thrombotic syndrome after catheter-directed thrombolysis for deep vein thrombosis (CaVenT): 5-year follow-up results of an open-label, randomised controlled trial. *Lancet Haematol.* 2016; **3**: e64-71. 10.1016/S2352-3026(15)00248-3.

16 Engelberger RP, Stuck A, Spirk D, Willenberg T, Haine A, Periard D, Baumgartner I, Kucher N. Ultrasound-assisted versus conventional catheter-directed thrombolysis for acute iliofemoral deep vein thrombosis: 1-year follow-up data of a randomized-controlled trial. *J Thromb Haemost.* 2017; **15**: 1351-60. 10.1111/jth.13709.

17 Meissner MH, Gloviczki P, Comerota AJ, Dalsing MC, Eklof BG, Gillespie DL, Lohr JM, McLafferty RB, Murad MH, Padberg F, Pappas P, Raffetto JD, Wakefield TW, Society for Vascular S, American Venous F. Early thrombus removal strategies for acute deep venous thrombosis: clinical practice guidelines of the Society for Vascular Surgery and the American Venous Forum. *J Vasc Surg.* 2012; **55**: 1449-62. 10.1016/j.jvs.2011.12.081.

18 Jaff MR, McMurtry MS, Archer SL, Cushman M, Goldenberg N, Goldhaber SZ, Jenkins JS, Kline JA, Michaels AD, Thistlethwaite P, Vedantham S, White RJ, Zierler BK, American Heart Association Council on Cardiopulmonary CCP, Resuscitation, American Heart Association Council on Peripheral Vascular D, American Heart Association Council on Arteriosclerosis T, Vascular B. Management of massive and submassive pulmonary embolism, iliofemoral deep vein thrombosis, and chronic

1 thromboembolic pulmonary hypertension: a scientific statement from the American
2 Heart Association. *Circulation*. 2011; **123**: 1788-830. 10.1161/CIR.0b013e318214914f.

3 19 Kearon C, Akl EA, Ornelas J, Blaivas A, Jimenez D, Bounameaux H, Huisman
4 M, King CS, Morris TA, Sood N, Stevens SM, Vintch JRE, Wells P, Woller SC, Moores
5 L. Antithrombotic Therapy for VTE Disease: CHEST Guideline and Expert Panel
6 Report. *Chest*. 2016; **149**: 315-52. 10.1016/j.chest.2015.11.026.

7 20 Stefanescu A, Alatri A, Periard D, Kucher N, Mazzolai L, Engelberger RP.
8 Suitability for catheter-directed thrombolysis in patients with acute lower extremity
9 deep vein thrombosis according to various international consensus guidelines. *Thromb*
10 *Res*. 2018. 10.1016/j.thromres.2018.01.029.

11 21 Prins MH, Lensing AW, Bauersachs R, van Bellen B, Bounameaux H, Brighton
12 TA, Cohen AT, Davidson BL, Decousus H, Raskob GE, Berkowitz SD, Wells PS,
13 Investigators E. Oral rivaroxaban versus standard therapy for the treatment of
14 symptomatic venous thromboembolism: a pooled analysis of the EINSTEIN-DVT and
15 PE randomized studies. *Thromb J*. 2013; **11**: 21. 10.1186/1477-9560-11-21.

16 22 Agnelli G, Buller HR, Cohen A, Curto M, Gallus AS, Johnson M, Masiukiewicz
17 U, Pak R, Thompson J, Raskob GE, Weitz JI, Investigators A. Oral apixaban for the
18 treatment of acute venous thromboembolism. *N Engl J Med*. 2013; **369**: 799-808.
19 10.1056/NEJMoa1302507.

20 23 Schulman S, Kakkar AK, Goldhaber SZ, Schellong S, Eriksson H, Mismetti P,
21 Christiansen AV, Friedman J, Le Maulf F, Peter N, Kearon C, Investigators R-CIT.
22 Treatment of acute venous thromboembolism with dabigatran or warfarin and pooled
23 analysis. *Circulation*. 2014; **129**: 764-72. 10.1161/CIRCULATIONAHA.113.004450.

24 24 Hokusai VTEI, Buller HR, Decousus H, Grosso MA, Mercuri M, Middeldorp S,
25 Prins MH, Raskob GE, Schellong SM, Schwocho L, Segers A, Shi M, Verhamme P,

1 Wells P. Edoxaban versus warfarin for the treatment of symptomatic venous
2 thromboembolism. *N Engl J Med*. 2013; **369**: 1406-15. 10.1056/NEJMoa1306638.

3 25 Young A, Phillips J, Hancocks H, Hill C, Joshi N, Marshall A, Grumett J, Dunn
4 JA, Lokare A, Chapman O. OC-11 - Anticoagulation therapy in selected cancer
5 patients at risk of recurrence of venous thromboembolism. *Thromb Res*. 2016; **140**
6 **Suppl 1**: S172-3. 10.1016/S0049-3848(16)30128-1.

7 26 Hirsh J, Ginsberg JS. Edoxaban for the Treatment of Venous Thromboembolism
8 in Patients with Cancer. *N Engl J Med*. 2018; **378**: 673-4. 10.1056/NEJMe1800041.

9 27 Sharifi M, Bay C, Mehdipour M, Sharifi J, Investigators T. Thrombus Obliteration
10 by Rapid Percutaneous Endovenous Intervention in Deep Venous Occlusion
11 (TORPEDO) trial: midterm results. *J Endovasc Ther*. 2012; **19**: 273-80. 10.1583/11-
12 3674MR.1.

13 28 Sharifi M, Mehdipour M, Bay C, Smith G, Sharifi J. Endovenous therapy for deep
14 venous thrombosis: the TORPEDO trial. *Catheter Cardiovasc Interv*. 2010; **76**: 316-25.
15 10.1002/ccd.22638.

16 29 Haig Y, Enden T, Slagsvold CE, Sandvik L, Sandset PM, Klow NE.
17 Determinants of early and long-term efficacy of catheter-directed thrombolysis in
18 proximal deep vein thrombosis. *J Vasc Interv Radiol*. 2013; **24**: 17-24; quiz 6.
19 10.1016/j.jvir.2012.09.023.

20 30 Ming ZB, Li WD, Yuan RF, Li XQ, Ding WB. Effectiveness of catheter directed
21 thrombolysis and stent implantation on iliofemoral vein thrombosis caused by iliac vein
22 compression. *J Thromb Thrombolysis*. 2017; **44**: 254-60. 10.1007/s11239-017-1515-
23 z.

24 31 O'Sullivan GJ, Semba CP, Bittner CA, Kee ST, Razavi MK, Sze DY, Dake MD.
25 Endovascular management of iliac vein compression (May-Thurner) syndrome. *J Vasc*
26 *Interv Radiol*. 2000; **11**: 823-36.

32 AbuRahma AF, Perkins SE, Wulu JT, Ng HK. Iliofemoral deep vein thrombosis: conventional therapy versus lysis and percutaneous transluminal angioplasty and stenting. *Ann Surg.* 2001; **233**: 752-60.

33 Investigators E, Bauersachs R, Berkowitz SD, Brenner B, Buller HR, Decousus H, Gallus AS, Lensing AW, Misselwitz F, Prins MH, Raskob GE, Segers A, Verhamme P, Wells P, Agnelli G, Bounameaux H, Cohen A, Davidson BL, Piovella F, Schellong S. Oral rivaroxaban for symptomatic venous thromboembolism. *N Engl J Med.* 2010; **363**: 2499-510. 10.1056/NEJMoa1007903.

34 Schulman S, Kearon C, Kakkar AK, Mismetti P, Schellong S, Eriksson H, Baanstra D, Schnee J, Goldhaber SZ, Group R-CS. Dabigatran versus warfarin in the treatment of acute venous thromboembolism. *N Engl J Med.* 2009; **361**: 2342-52. 10.1056/NEJMoa0906598.

35 Mazzolai L, Aboyans V, Ageno W, Agnelli G, Alatri A, Bauersachs R, Brekelmans MP, Buller HR, Elias A, Farge D, Konstantinides S, Palareti G, Prandoni P, Righini M, Torbicki A, Vlachopoulos C, Brodmann M. Diagnosis and management of acute deep vein thrombosis: a joint consensus document from the European society of cardiology working groups of aorta and peripheral circulation and pulmonary circulation and right ventricular function. *Eur Heart J.* 2017. 10.1093/eurheartj/ehx003.

36 Goldhaber SZ, Bounameaux H. Pulmonary embolism and deep vein thrombosis. *Lancet.* 2012; **379**: 1835-46. 10.1016/S0140-6736(11)61904-1.

37 Dopheide JF, Sebastian T, Engelberger RP, Haine A, Kucher N. Early clinical outcomes of a novel rheolytic directional thrombectomy technique for patients with iliofemoral deep vein thrombosis. *Vasa.* 2018; **47**: 56-62. 10.1024/0301-1526/a000666.

38 Villalta SB, P.; Piccioli, A.; Lensing A.W. , Prins M.H., Prandoni P. . Assessment of validity and reproducibility of a clinical scale for the post-thrombotic syndrome (abstract). *Haemostasis.* 1994; **24** 158a.

39 Vasquez MA, Rabe E, McLafferty RB, Shortell CK, Marston WA, Gillespie D,
Meissner MH, Rutherford RB, American Venous Forum Ad Hoc Outcomes Working G.
Revision of the venous clinical severity score: venous outcomes consensus statement:
special communication of the American Venous Forum Ad Hoc Outcomes Working
Group. *J Vasc Surg.* 2010; **52**: 1387-96. 10.1016/j.jvs.2010.06.161.

40 Vedantham S, Grassi CJ, Ferral H, Patel NH, Thorpe PE, Antonacci VP, Janne
d'Othee BM, Hofmann LV, Cardella JF, Kundu S, Lewis CA, Schwartzberg MS, Min
RJ, Sacks D, Technology Assessment Committee of the Society of Interventional R.
Reporting standards for endovascular treatment of lower extremity deep vein
thrombosis. *J Vasc Interv Radiol.* 2009; **20**: S391-408. 10.1016/j.jvir.2009.04.034.

41 Schulman S, Kearon C, Subcommittee on Control of Anticoagulation of the S,
Standardization Committee of the International Society on T, Haemostasis. Definition
of major bleeding in clinical investigations of antihemostatic medicinal products in non-
surgical patients. *J Thromb Haemost.* 2005; **3**: 692-4. 10.1111/j.1538-
7836.2005.01204.x.

42 Milinis K, Thapar A, Shalhoub J, Davies AH. Antithrombotic Therapy Following
Venous Stenting: International Delphi Consensus. *Eur J Vasc Endovasc Surg.* 2018.
10.1016/j.ejvs.2018.01.007.

Figures

Figure 1: Primary patency in the VKA and DOAC group



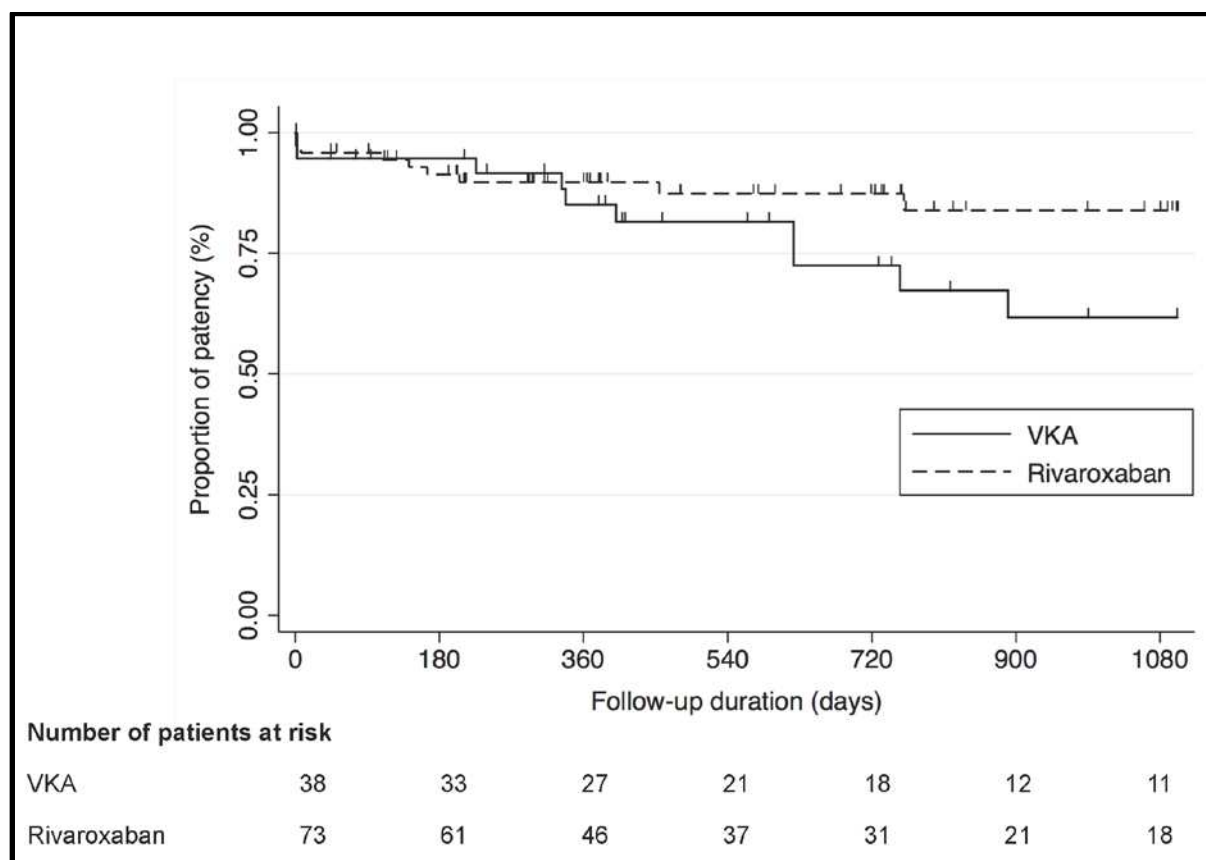

Kaplan-Meier curves with primary patency rates for the VKA and rivaroxaban groups [log-rank, $p=0.11$]. The reported standard error was 8.6% for the VKA group and 4.3% for the rivaroxaban group at 2 years follow up. Standard error for VKA group exceeds 10% at 3 years follow up (10.1%).

Figure 2: Secondary patency in the VKA and DOAC group



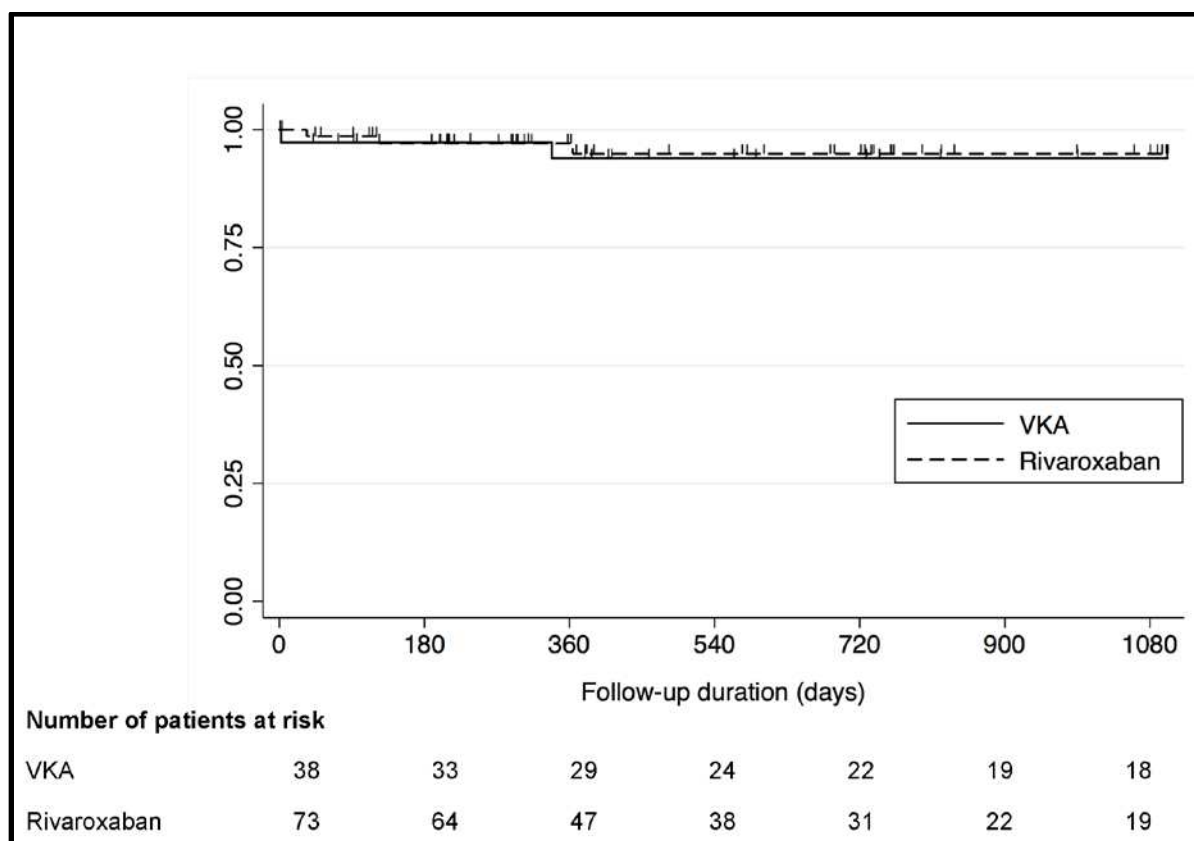

Kaplan-Meier curves with secondary patency rates for the VKA and the rivaroxaban groups [log-rank, $p=0.83$]. The reported standard error was 4.2% for VKA group and 3.0% for the rivaroxaban group at 3 years follow up.

Table 1. Baseline characteristics

	Total	Rivaroxaban	VKA	<i>P</i>
	(n = 111)	(n = 73)	(n = 38)	Value
Demographics				
Age (years)	46 ± 20	49 ± 21	40 ± 18	0.02
Women	70 (63)	42 (58)	28 (74)	0.09
Body mass index (kg/m2)	26.3 ± 5.6	26.6 ± 5.9	25.0 ± 3.9	0.26
Risk factors and comorbidities				
Immobilization* (< 3 months)	42 (38)	33 (45)	9 (24)	0.02
Current smoking	12 (11)	8 (11)	4 (11)	0.86
Hormone therapy †	35 (32)	19 (26)	16 (42)	0.07
Obesity	23 (21)	16 (22)	7 (18)	0.69
Arterial hypertension	24 (22)	19 (26)	5 (13)	0.15
Recent hospitalization (< 3 months)	22 (20)	17 (23)	5 (13)	0.21
Varicose veins or previous surgery for varicose veins	17 (15)	13 (18)	4 (11)	0.31
Known previous VTE	26 (23)	19 (26)	7 (18)	0.41
Known thrombophilia	17 (15)	9 (12)	8 (21)	0.24
Dyslipidemia	8 (7)	6 (8)	2 (5)	0.33
Chronic pulmonary disease	7 (6)	4 (5)	3 (8)	0.62
Severe infection or sepsis (< 3 months)	9 (8)	4 (5)	5 (13)	0.16
Peripheral artery disease	5 (5)	3 (4)	2 (5)	0.78

Active cancer or treatment (< 6 months)	4	(4)	3	(4)	1	(3)	0.69
Recent trauma (< 4 weeks)	7	(6)	6	(8)	1	(3)	0.26
Coronary artery disease	3	(3)	3	(4)	0	(0)	0.20
Diabetes	9	(8)	7	(10)	2	(5)	0.45
Acute rheumatic disease (< 3 months)	3	(3)	3	(4)	0	(0)	0.21
Recent surgery (< 4 weeks)	10	(9)	9	(12)	1	(3)	0.10
Provoked DVT	78	(70)	50	(68)	28	(74)	0.57

Affected leg

Left leg DVT	79	(71)	51	(70)	28	(74)	0.67
Right leg DVT	24	(22)	17	(23)	7	(18)	0.55
Bilateral DVT	8	(7)	5	(7)	3	(8)	0.84

Symptoms duration

Acute (≤ 14 days)	97	(87)	68	(93)	29	(76)	0.01
Subacute (15 to 28 days)	14	(13)	5	(7)	9	(24)	

Thrombus, involved vein segments

Inferior vena cava	22	(20)	16	(22)	6	(16)	0.44
Common iliac vein	82	(74)	54	(74)	28	(74)	0.97
External iliac vein	91	(82)	62	(85)	29	(76)	0.26
Common femoral vein	79	(71)	54	(74)	25	(66)	0.37
Femoral vein	51	(46)	37	(51)	14	(37)	0.17

Popliteal vein	38	(34)	25	(34)	13	(34)	0.99
Lower leg veins	12	(11)	8	(11)	4	(11)	0.94

Note: data presented as mean \pm SD or number (%). * defined as bed ridden for > 72h, plaster cast, or long-distance travel of > 6h; [†] oral contraceptive pill, hormone replacement therapy or Tamoxifen use; DVT, deep vein thrombosis; VKA vitamin K-antagonist; VTE, venous thromboembolism

Table 2. Procedural data and anticoagulation therapy

	Total		Rivaroxaban		VKA		<i>P</i>
	(n = 111)		(n = 73)		(n = 38)		Value
Type of catheter intervention							0.20
CDT* alone	54	(49)	40	(55)	14	(37)	
PMT alone	9	(8)	5	(7)	4	(11)	
Combination of CDT and PMT	48	(43)	28	(38)	20	(53)	
Catheter thrombolysis details							
Thrombolysis duration (h)	17.5	± 6.9	17.9	± 7.3	16.9	± 6.0	0.49
Thrombolysis dose (mg of r-tPA)	21.9	± 7.6	22.7	± 8.0	20.4	± 6.9	0.17
Thrombolysis success (% of thrombus load reduction)							
Complete (>90%)	45	(41)	30	(41)	15	(39)	0.97
> 50%	40	(36)	27	(37)	13	(34)	
< 50%	15	(14)	10	(14)	5	(13)	
None	2	(2)	1	(1)	1	(3)	
Angioplasty and Venous stenting [†]							
- Mean number of stents	1.7	± 1.1	1.6	± 0.9	2.0	± 1.4	0.09
Anticoagulation, duration							
Limited duration	56	(50)	34	(47)	22	(58)	0.26
- 3 months	22	(20)	17	(23)	5	(13)	
- 6 months	20	(18)	11	(15)	9	(24)	
- 12 months	14	(13)	6	(8)	8	(21)	
- Mean duration of therapy (days)	219	± 151	180	± 98	284	± 199	0.01
Extended duration	44	(40)	33	(45)	11	(29)	0.10

<i>Duration not determined yet</i>	11	(10)	6	(8)	5	(13)	0.41
---	----	------	---	-----	---	------	------

Note: data presented as mean \pm SD or number (%). *including ultrasound-assisted CDT; † Angioplasty without stenting was not performed. CDT, catheter-directed thrombolysis; LMWH, low-molecular-weight heparin; PMT, pharmacomechanical thrombectomy; r-tPA, recombinant tissue plasminogen activator; VKA, vitamin K-antagonist

Table 3. Clinical outcomes at 6, 12, and 24 months follow-up

	Total			Rivaroxaban			VKA			<i>P</i>
	(n = 111)			(n = 73)			(n = 38)			Value
At 6 month follow-up	n=86			n=60			n=26			
Mean Villalta score	1.6	±	2.0	1.8	±	2.1	1.3	±	1.7	0.27
No PTS	78		(91)	53		(88)	25		(96)	0.50
Mild PTS	7		(8)	6		(10)	1		(4)	
Moderate PTS	1		(1)	1		(2)	0		(0)	
Severe PTS	0		(0)	0		(0)	0		(0)	
Mean rVCSS	2.5	±	2.2	2.6	±	2.3	2.2	±	1.8	0.39
At 12 month follow-up	n=80			n=49			n=31			
Mean Villalta score	1.5	±	1.7	1.5	±	1.7	1.5	±	1.6	0.84
No PTS	75		(94)	46		(94)	29		(94)	0.95
Mild PTS	5		(6)	3		(6)	2		(6)	
Moderate PTS	0		(0)	0		(0)	0		(0)	
Severe PTS	0		(0)	0		(0)	0		(0)	
Mean rVCSS	2.1	±	2.1	2.2	±	2.5	2.0	±	1.6	0.73
At 24 month follow-up	n=56			n=36			n=20			
Mean Villalta score	1.6	±	2.2	1.6	±	2.5	1.8	±	1.8	0.86
No PTS	50		(89)	31		(86)	19		(95)	0.55
Mild PTS	5		(9)	4		(11)	1		(5)	
Moderate PTS	1		(2)	1		(3)	0		(0)	
Severe PTS	0		(0)	0		(0)	0		(0)	

Mean rVCSS	2.2 ± 2.7	2.2 ± 3.0	2.5 ± 2.4	0.78
------------	-----------	-----------	-----------	------

Note: data presented as mean ± SD or number (%). PTS, post-thrombotic syndrome;
rVCSS, revised venous clinical severity score; VKA, vitamin-K antagonist