

Departement für Pferde
Klinik für Pferdechirurgie
der Vetsuisse-Fakultät Universität Zürich

Direktor: Prof. Dr. med. vet. Anton Fürst, Dipl. ECVS

Arbeit unter Leitung von Prof. em. Dr. med. vet. Jörg A. Auer

**Evaluation of a press-fit Osteochondral Poly(ester-urethane) Scaffold
in a Rabbit Defect Model**

Inaugural-Dissertation

zur Erlangung der Doktorwürde
der Vetsuisse-Fakultät Universität Zürich

vorgelegt von

Iska Miriam Dresing

Tierärztin

aus Düsseldorf, Deutschland

genehmigt auf Antrag von

Prof. em. Dr. med. vet. Jörg A. Auer, Hauptreferent

PD Dr. med. Mohammad Tezval, Korreferent

Zürich 2013

Departement für Pferde
Klinik für Pferdechirurgie
der Vetsuisse-Fakultät Universität Zürich

Direktor: Prof. Dr. med. vet. Anton Fürst, Dipl. ECVS

Arbeit unter Leitung von Prof. em. Dr. med. vet. Jörg A. Auer

**Evaluation of a press-fit Osteochondral Poly(ester-urethane) Scaffold
in a Rabbit Defect Model**

Inaugural-Dissertation

zur Erlangung der Doktorwürde
der Vetsuisse-Fakultät Universität Zürich

vorgelegt von

Iska Miriam Dresing

Tierärztin

aus Düsseldorf, Deutschland

genehmigt auf Antrag von

Prof. em. Dr. med. vet. Jörg A. Auer, Hauptreferent

PD Dr. med. Mohammad Tezval, Korreferent

Zürich 2013

Contents

TITLE.....	2
AUTHORS.....	2
ABSTRACT:.....	3
KEYWORDS:	3
INTRODUCTION:.....	4
MATERIALS AND METHODS:.....	7
Poly(ester-urethane) and Scaffolds Preparation.	7
Imaging.....	8
In vivo Study	8
Histological evaluation	10
Statistical analysis.	11
RESULTS	11
Scaffolds Characterizations.....	11
In vivo Study.....	12
Macroscopic evaluation:.....	12
Microscopic evaluation:	13
DISCUSSION.....	15
CONCLUSION	20
ACKNOWLEDGMENTS.....	20
Reference List	21
Figure 1.....	24
Figure 2.....	24
Figure 3.....	25
Figure 4.....	25
Figure 5.....	26
Table 1.	27
Table 2	28
Table 3.	29
Table 4.	29

TITLE: Evaluation of a press-fit Osteochondral Poly(ester-urethane) Scaffold in a Rabbit Defect Model

AUTHORS: Iska Dresing¹, Stephan Zeiter¹, Jörg Auer², Mauro Alini¹, David Eglin¹

1. AO Research Institute Davos, Clavadelerstrasse 8, 7270 Davos Platz, Switzerland.

2. Vetsuisse-Fakultät Universität Zürich, Winterthurerstrasse 204, 8057 Zürich,
Switzerland

ABSTRACT:

The purpose of this study was to evaluate the impact on osteochondral healing of press-fitted multiphasic osteochondral scaffolds consisting of poly(ester-urethane) and hydroxyapatite into a cylindric osteochondral defect in the distal non-weight bearing femoral trochlear ridge of the rabbit.

Two scaffolds were investigated, one with and one without an intermediate microporous membrane between the cartilage and the bone compartment of the scaffold. A control group without a scaffold placed into the defect was included. After 12 weeks macroscopic and histomorphometric analyses were performed.

The scaffold was easily press-fitted and provided a stable matrix for tissue repair. The membrane did not demonstrate a detrimental effect on tissue healing compared with the scaffold without membrane. However, the control group had statistically superior healing as reflected by histological differences in the cartilage and subchondral bone compartment between control group and each scaffold group. A closer analysis revealed that the difference was localized in the bone compartment healing.

However, given the observed degree of healing in some of the animals in this study with the scaffold, the ease of its insertion and its stability, biodegradable elastomeric PUR/nHA scaffolds should be further investigated as potentially suitable carriers for a regenerative approach of articular cartilage injuries.

KEYWORDS: Osteochondral defect; Poly(ester-urethane);scaffold ;*In vivo* study;

Cartilage

INTRODUCTION:

Articular cartilage is a very specialized connective tissue that functions as a natural weight bearing material, absorbing and transmitting loads across diarthrodial joints¹. Once damaged due to trauma or diseases, articular cartilage has little self-healing capacity and this can lead to degenerative arthritis^{2, 3}. It is estimated that every fifth individual in industrialized countries is affected by arthritis or, numerically, 103 million Europeans, 6 million Canadians, and 46 million Americans suffer from osteoarthritis⁴⁻⁶.

The treatment of chondral or osteochondral defects in the articular surface consists of a step-by-step approach. The different treatment options, depend on the severity of the damage. Surgical interventions vary in their invasiveness and include different lavage techniques, debridement, abrasion chondroplasty, priedie drilling, microfracturing, corrective osteotomy or as end-stage treatment total joint replacement. Another approach involves the use of biologics such as autologous chondrocyte transplantation, mosaicplasty or allogenic grafting⁷. Unfortunately, all these approaches have significant limitations including inferior quality of repair tissue, difficult surgical interventions, disease transmission, donor morbidity or donor availability. Tissue engineering represents a promising treatment option to overcome at least some of these limitations⁸. The basis of tissue engineering involves the construction of a scaffold to provide a mechanical framework facilitating optimal tissue ingrowth and eventually repair.

No consensus has yet been reached regarding the optimal design principles for osteochondral grafts, whether they are of autologous or tissue engineered origin. Scaffolds and their different compartments are engineered to provide mechanical stability, accommodate cells and drugs, and then guide tissue formation while resorbing with time and creating minimal adverse inflammatory reaction. With respect to tissue engineering solutions, various strategies have been developed for the scaffold material; from the preparation of mono- to multi-phasic structures⁹. To mimic this anatomy of the osteochondral structure, monophasic scaffolds are insufficient.

A tissue engineered bi-phasic scaffold made of an engineered cartilage and a calcium phosphate ceramic plug has been shown to be potentially superior for the repair of critical-size osteochondral defects *in vivo*^{10, 11}. However, the authors reported that correct positioning of the implant, with respect to both the cartilage and bone regions, was important for optimal repair and that the interface stability between the cartilage and bone compartment was critical.

To avoid damage of the surrounding tissue as a result of interaction with the fixation technique (e.g. glue, suturing) of the scaffolds, scaffolds can be implanted using press-fit technique. This causes direct contact between tissue and scaffold and thereby improve the healing of the defect, and on the other hand avoid any negative interference with the native tissue. However, in the above study applying high force to press-fit the ceramic plug caused implant breakage and damage to the surrounding tissue.

Segmented biodegradable Polyester-Urethane (PUR) have shown to be well suited for the fabrication of bone and cartilage grafts¹²⁻¹⁴. PUR scaffolds have superior biocompatibility, tuneable porosity, interconnected pores and elasticity¹⁴⁻¹⁶. The latter permits the use of press-fit technique to position the scaffold as previously discussed. The introduction of nano-size hydroxyapatite particles (nHA) as fillers in the PUR scaffold and the formation of an organic-inorganic composite lead to the improvement of both mechanical properties as well as of osteoconductive property^{12, 15, 17, 18}. This has been shown in rabbits and sheep^{19,20}.

Thus, the objective of this study was to compare a multiphasic osteochondral PUR scaffold to a biphasic scaffold and a control, consisting of a cartilage region and a bone osteoconductive region that can easily be press-fitted into an osteochondral defect. The difference between the two scaffolds is the addition of an intermediate barrier membrane in one of the scaffold types, incorporated to allow diffusion of nutrition, but no vessel ingrowth and therewith prevent unwanted cartilage ossification and separate the needs of the two different tissues involved.

The scaffold consists of PUR in the cartilage and membrane compartment and of PUR with nHA in the bone compartment, differing in its porosity.

The scaffolds with and without membrane were implanted in an osteochondral defect in the distal non-weight bearing articular surface of the femur for 12 weeks. Macroscopic and histomorphometric analyses were performed to assess stability and press-fit of the scaffolds, the influence of the membrane and the different scaffold compartments on the inflammation response as well as tissue repair.

MATERIALS AND METHODS:

Poly(ester-urethane) and Scaffolds Preparation.

Unless stated otherwise, the chemicals were from Sigma-Aldrich, Milwaukee, WI.

Degradable PUR was synthesized in a one-step solution polycondensation as described in the literature¹². The PUR and nHA/PUR scaffolds were prepared by adapting a salt leaching-phase inverse technique already described in the literature¹².

¹². The PUR and nHA/PUR blocks were water-jet cut (CUTEC AG, Basel-CH) to cylinders of 3 mm diameter and 0.5 mm and 5 mm height for the PUR and nHA/PUR scaffold respectively. The porous PUR membrane was prepared as follows: a polymer solution was prepared by dissolving 2 g of PUR in 10 g of solvent mixture composed of DMF and acetone with a ratio of 9:1 v:v. The PUR solution was released from a horizontally oriented syringe fitted with a steel needle (diameter 0.8 mm), charged to 10kV. The end of the needle was positioned 0.2 m away from the collecting surface, which consisted of a stationary copper plate covered with aluminum foil and charged to 5 kV.

The osteochondral scaffolds were assembled using a solvent welding technique. A DMF:acetone solvent mixture (1:3 v:v) was prepared, the tip of the nHA/PUR scaffold was soaked briefly in the solution and promptly pressed against the PUR membrane or scaffold. The same operation was performed after drying of the nHA/PUR-membrane scaffold for the welding of the PUR scaffold. After drying of the final osteochondral scaffolds for 24 hr in air, each sample was trimmed with a scalpel for removal of imperfections and washed in an ethanol/ddH₂O (1:1 volume

per volume) solution for 15 min and dried at room temperature, 30-40% humidity and finally under vacuum at 40°C. The scaffolds were sterilized with ethylene oxide in a cold cycle (37°C) and degassed under vacuum for at least 5 days prior to implantation.

Imaging

Osteochondral scaffold structures were imaged with a high-resolution micro-computed X-ray system (μ CT 40, Scanco Medical, Brüttisellen, Switzerland) as already reported¹². The specimens were scanned at an energy of 45 kV and an intensity of 176 μ A. An integration time of 300 ms and 2-times averaging were used to enhance the signal-to-noise ratio to account for the low adsorption coefficient of PUR.

In vivo Study

The entire study was approved by the Veterinary Commission of the Canton of Grisons, Switzerland.

Eighteen skeletally mature (32 ± 4 weeks old), female New Zealand White rabbits, weighing 4 ± 0.4 kg were enrolled in this study. The rabbits were randomly allocated into 3 (n=6/group) groups. Group 1 served as control group, in group 2 a biphasic scaffold and group 3 a biphasic scaffold with a separating membrane between the two scaffold compartments was implanted.

Following premedication (medetomidin, midazolam, fentanyl) and induction (propofol 2%) the rabbits underwent general anesthesia (isoflurane in oxygen).

Perineural analgesia (lidocain 2% + bupivacain 0.5%) was administered to the sciatic and femoral nerves.

The animals were placed in dorsal recumbency and the left stifle was prepared for aseptic surgery. A medial parapatellar arthrotomy was performed and the patella was luxated laterally to access the joint cavity with the leg in flexed position. A 1.25 mm diameter Kirschner-wire (Synthes no. 292.120) was inserted to the center of the medial trochlear ridge and overdrilled with a canulated 2.7 mm drill bit (Synthes, no. 310.670) with a fixed custom made drill depth limiter to create a 4 mm deep defect (Fig. 1). During this procedure the defect was continuously flushed with isotonic saline to avoid thermal damage of the surrounding tissue. Remaining tissue at the edges of the defect was carefully removed. A scaffold was either press-fit inserted into the defect, or the defect was left empty, depending on the group allocation (Fig. 1).

After reduction of the patella, the joint was closed routinely in three layers with absorbable suture material. Post operatively, the rabbits received buprenorphine (0,05mg/kg i.m/ q 12 hrs, Reckitt Benckiser AG) for 12 hrs, had a fentanyl patch (2 µg/kg/hr, Mepha Pharma AG) in place for 72 days and received carprofen (4 mg/kg s.c./ q 24 hrs, Pfizer AG) for 5 days. Immediately after surgery the rabbits were allowed to fully weight-bear and were housed in single cages. After one week they were then group-housed for the duration of the study. Clinical examinations were performed twice a day for the first 3 days, daily up to 7 days and weekly thereafter.

The animals were euthanized 12 weeks after surgery via an intravenous overdose of a pentobarbital. The external body surface, all orifices and the external aspect of the surgery site were evaluated macroscopically by a veterinarian. Then the joint cavity was carefully opened and the defect macroscopically scored by two independent examiners using the "ICRS Cartilage Repair Assessment System" (Tab. 1)^{21, 22}. The best possible score was 12 points. Depending on the score results, the healing was classified as normal (12), nearly normal (11-8), abnormal (7-4) or severely abnormal (3-1).

Histological evaluation

After macroscopic evaluation, the distal femora were immediately fixed in 70% methanol for 13-16 days, decalcified with a 12.5% ethylenediaminetetraacetic acid + 1.25% sodium hydroxide solution for 51-54 days and dehydrated with 50% ethanol. The samples were bisected perpendicular to the joint surface through the middle of the defect and embedded in paraffin. These embedded samples were then further sectioned in 5 µm (Microm cool cut; model: HM 3555) slices and stained with either Haematoxylin and Eosin (H&E) or Safranin-O and Fast green.

Histological findings were scored using a bright field light microscope (BX 40, Olympus, equipped with discussion unit U-DO3) with a score system (Tab. 2) adapted from O'Driscoll and the "Visual Histological Assessment Scale" by the International Cartilage Repair Society^{23, 24}. Additionally the authors appended evaluation of scaffold resorption and inflammation around the scaffold to these

scales. This adapted score gives the opportunity to evaluate each slide in more detail and reproducibly.

The maximum score, indicative of normal healing, was 26 points, composed of a maximum score of 19 for the cartilage compartment and 7 for the subchondral bone. Additionally, the scaffold impact was scored with a maximum of 11 points for a fully resorbed scaffold without any granulomatous inflammation. Thus, the higher the score, the better the healing of the osteochondral defect.

In addition the defect closure was defined in percentage of the defect size. A fully closed defect (100%) was stated with a score of 3, 50% closure as a score of 2, 25% as a score of 1 and a closure under 25% was assigned to a score of 0.

Statistical analysis.

For statistical evaluation (SPSS) a Kruskal Wallis test followed by a Mann Whitney U Post-hoc test was performed ($p < 0.05$). For multiple comparisons, Bonferroni correction was used to determine, if post hoc tests were significant. The following items were analysed comparing all 3 groups: ICRS macroscopic score values, healing of cartilage and/ or bone department. Overall microscopic score values including scaffold resorption and inflammation were compared between group 2 and 3 only.

RESULTS

Scaffolds Characterizations

The data on porosity, average pore size and stiffness of the cartilage and bone compartments as well as mechanical testing are reported in Table 3 and the architecture of the osteochondral scaffolds in Figure 2.

The cartilage compartment had a lower average pore size than the bone compartment with a similar porosity. The stiffness value of the bone compartment was higher than for the cartilage compartment even if the latter had a lower pore size value.

The cartilage region of the osteochondral scaffolds had qualitatively a lower pore size compared to the bone compartment. The nHA/PUR scaffold present regions of higher density, higher X-ray absorption and brighter intensity in the images compared to the PUR scaffold (Figs. 2 a and c). Quantitative analysis of the osteochondral scaffold was not performed due to the small size of the construct. However, the μ CT analysis performed suggested conservation of the scaffold region structures except at the interface between the cartilage and bone compartments, where solvent welding may have caused the collapse of the pores structure.

In vivo Study.

All rabbits recovered well from surgery and all clinical exams were within normal limits for the duration of the entire study.

Macroscopic evaluation: No pathologic changes were detected neither in the surrounding cartilage nor macroscopic inflammation was observed in the joint cavity. At necropsy, no scaffold material was detected in the stifle joint in groups 2 or 3. In group 1, the median ICRS score was 10, with a range from 8.5 to 11 points,

ranking the group as nearly normally healed. In group 2, the median score was 7.75 with score values ranging from 1 to 8.5 points, consistent with a marginally abnormal healing. Group 3, showed a macroscopic healing classified as abnormal healing with a median score of 5.25 and score values ranging from 2 to 11.5 points. The difference between groups 1 and 2 was statistically significant ($p=0.004$).

Microscopic evaluation: The histological assessment scores for the 3 groups are reported in Table 4 and Figure 4. Group 1 had a median histological score of 19, with a score range of 16 to 22 points. In the 6 animals of the control group, the defect closure was scored with 3 at week 12. The cartilage compartment showed notably good healing especially in terms of cellular morphology, structural integrity and thickness compared with the normal adjacent cartilage. Group 1 had shown the highest score of all 3 groups, despite the fact that the differentiation of the cartilage was not completed (Fig. 4). In the bone compartment, bone tissue was filling the defect in most of the cases (4/6). In one sample the defect was filled with fibrous tissue and with bone remodeling starting at the bottom of the defect. An intermediate state of healing was seen in one sample, where increased bone remodeling in form of an endochondral ossification was observed at the interface between bone and cartilage of the defect.

Group 2 showed a median healing with an average histological score of 15.5, and a range between 6 and 18. The closure of the defect was scored with 2.5, with a range between 0 and 3. The cartilage compartment was clearly distinguishable with 2 of the 6 animals already showing hyaline like articular cartilage. In 2 cases, incompletely

differentiated mesenchyme was observed and in the last two fibrous tissues was seen. In comparison, in the bone compartment of all 6 defects only granulation tissue was found. Bone ingrowth was starting in 2 out of 6 animal. Although bone tissue was not dominant yet. In 1 defect, the developing cartilage seemed to compress the scaffold and the scaffold was compressed into the bone compartment. In all rabbits the resorption of the scaffolds had started. Granulomatous inflammation in the cartilage compartment was in 1 animal high and moderate in 1 animal. However, no inflammation was seen in the cartilage compartment of the defect in 4 out of 6 rabbits. Only in 1 case was there no inflammation in the bone compartment. The average total inflammation score values were 7, ranging from 6 to 10.

In group 3, the median healing score value was 13.5, ranging from 6 to 20 (Fig. 4). The defect closure value was 2, with a range from 0 to 3 points. The cartilage compartment showed in half of the cases hyaline-like cartilage, and in 2 cases, undifferentiated mesenchyme (2/6). In 1 of the animals, fibrous tissue filling the cartilage area of the defect was documented. In 1 of the animals, the scaffold seemed to compress into the bone area and was not visible in the cartilage compartment. In another one, the scaffold was compressed laterally by the ingrowing tissue. The median cartilage score was 9.5 with a range from 3 to 14. In the bone compartment, granulation tissue was filling the bone area of the defect (6/6). In two rabbits cartilage-like tissue was visible in the granulation tissue, masking the scaffold. In half of the defects bone formation started, especially at the edges. Overall, granulation tissue was dominant. The bone compartment of all samples was histologically scored

with 3. Finally, in all samples the resorption of the scaffold had started. Analyzing the foreign body reaction to the scaffold, the cartilage compartment reacted similar to group 2. In summary, the median score of the inflammation component of the scoring system was 6.5 with a range from 2 to 10. In 2 defects no inflammation could be seen and cartilage-like cells were covering the scaffold (as described above). In the other samples, moderate to high granulomatous inflammation was detected.

Statistical analysis of the histomorphometric scores of the cartilage and subchondral bone compartment indicated a significant difference between groups 1 and 2 ($p=0.006$) and 1 and 3 ($p=0.009$). Analysing the two compartments separately, a significant difference between groups 1 and 2 ($p=0.015$) and 1 and 3 ($p=0.015$) was found for the subchondral bone compartment only. All other analyses of the histomorphometric score values did not show a significant difference.

DISCUSSION

Osteochondral defects in the medial trochlear ridge of the rabbit are a good model for proof-of-concept *in vivo* studies, screening therapeutic interventions aimed at cartilage healing^{25, 26}. The disadvantages of the model are the physical size limitations, the thin hyaline cartilage layer, and the potential spontaneous healing of rabbit cartilage even in large defect sizes.

Reviewing the literature regarding this spontaneous healing in rabbits uncovers controversial findings. On the one hand, the perception is that all tissues in rabbits heal despite critical size defects^{26, 27}. Others report that a complete healing does not

take place^{26, 28}. Wei *et al.* reported for a defect of 3mm in diameter and 3mm depth that adult (34 ± 2.5 weeks) rabbits had a lower healing score compared to younger rabbits²⁹. To minimize the influence of age on spontaneous healing on the study results, mature (32±4 weeks) rabbits were used in this study. Skeletal maturity of rabbits is believed to occur within 16 to 39 weeks²⁵. It is also intuitive that the size of an osteochondral defect influences the healing capacity. Osteochondral defects reported in the literature have a diameter range of 3 mm to 5 mm and a depth of 2 to 5.5 mm^{24, 27, 30, 31}.

In this study, a 2.7 mm diameter, 3 mm in deep osteochondral defect was considered to be appropriate to assess the press-fit scaffold stability in the defect and the tissues' reaction to the scaffold materials and architectures. To assess the influence of the scaffold on the healing process, a control group without a scaffold filling the defect was included in this study.

Inserting the PUR/nHA/PUR scaffolds by press-fitting provided uniform, direct and tight contact between scaffold material and host tissue and it increased mechanical stability without the need of sutures or a glue that could further damage tissue or impede tissue repair^{31, 32}. None of the implanted scaffolds had migrated into the knee cavity after 12 weeks of implantation. This was similar to what was found by Hannink *et al.*, suggesting that elastomeric scaffolds provide an excellent press-fit and *in vivo* stability in relatively large osteochondral defects²⁰.

While there was no significance between the scaffold groups at 12 weeks, there was a significant difference of lower macroscopic score values for the scaffold groups

compared to the control. This is not surprising considering that in a similar *in vivo* study it was shown that after 12 weeks the remains of a slow resorbable poly(ϵ -caprolactone) scaffold could influence cartilage repair tissue appearance³¹.

Microscopic histological evaluation indicated again a significant difference with a lower score for the scaffold groups compared to the control group. Further, the hypothesized beneficial effect of a micro-porous separating membrane between the two compartments of the scaffold could not be shown. No significant differences in histological evaluation of the cartilage compartment was found between groups 2 and 3. The histological evaluation revealed that in most of the animals the cartilage-bone interface of the scaffold with or without membrane was not positioned at the cartilage-subchondral bone interface, but deeper in the defect, and not properly aligned and often undulated. Presumably this occurred because of (size) limitations of the animal model and the scaffold fabrication. The cartilage thickness of the distal medial trochlea in rabbits is $306 \pm 30 \mu\text{m}$ thick, which makes it very challenging to reproduce with the fabrication techniques used for the PUR scaffolds³³; in this study the cartilage compartment was nearly twice as thick. It is very likely that even without considering cartilage thickness variations in rabbits, the interface of the multiphasic scaffolds could seldom be adjusted to the osteochondral tissue architecture. Moreover, the press-fitting of the 3 mm diameter scaffold into the 2.7 mm diameter defect is likely the cause the membrane undulation (Fig. 4, group 3).

In this study a cell-free approach was chosen to test only the scaffolds. However, it is likely that the combination of a cell and osteochondral scaffold matrix approach

may be needed for successful healing of articular cartilage and osteochondral defects³⁴. If the scaffold is seeded with cells, the effect of the membrane should be reevaluated. Clearly, precise and high-resolution fabrication techniques (e.g. Stereolithography) would be needed for creating multiphasic scaffolds in the small dimensions needed for use in rabbits. Alternatively, the problem may be solved when using large animal models or in human clinical cases, due to thicker cartilage layer and the larger defect sizes^{8, 25, 33}.

The histological evaluation also yielded further information on the healing process and the influence of the scaffolds. The cartilage compartment of groups 2 and 3 yielded wider ranges of score values that were more similar to those seen for the bone compartment scores. In fact, the repair score for the bone compartment was consistently 3 for groups 2 and 3. Granulation tissue had grown into the bone compartment of the scaffold with, in some cases, cartilage-like tissue covering the scaffold. The bony ingrowth in the distal part and the edges of the multiphasic scaffolds occurred via endochondral ossification³⁵. This suggests that the nHA/PUR scaffolds do not induce significant bone ingrowth and may have poor osteoconductive property even in the presence of nHA particles at the macro-pore surfaces. This may also be related to the relatively low mechanical properties of the HA/PUR scaffolds compared to bone tissue, even if a reinforcing effect of the nanoparticles of hydroxyapatite in the polymeric phase could be previously shown (Tab. 3). The low stiffness of the scaffolds may direct the repair-cells mobilized in the

defect during the injury (mesenchymal stromal cells) toward cartilaginous and fibrous tissues.

However, a potentially more important finding is the immunologic response to the material implanted in the defect. In a previous study by Laschke *et al.*, PUR and nHA/PUR scaffolds were tested in a dorsal skin chamber model of BALB/c mice. Good biocompatibility was observed^{17, 18}. In contrast, in the present study, signs of inflammation in both PUR and nHA/PUR scaffold compartments were observed. Multinucleated giant cells as a sign of a chronic granulomatous inflammation and foreign body reaction were seen histologically. After 12 weeks, low granulomatous inflammation around the scaffolds was detected in a few samples. Some other samples did have a moderate or high amount of multinucleated giant cells, indicating ongoing inflammation. Although the observed inflammation towards the scaffold is adverse for tissue healing, inflammation is an important step towards tissue repair. Schlichting *et al.* detected a large number of polynuclear giant cells phagocytosing after 12 weeks and a large volume of remaining scaffold in the presence of good tissue regeneration. After 6 months, only a small amount of scaffold was present at the base of the defect³⁶. Thus, it may be expected that repair of the osteochondral defect in the presence of the PUR scaffolds could heal similarly if given more time. This is very possible as the authors observed several instances where inflammation was overcome and cartilage-like cells were covering the scaffold. Given more time, endochondral ossification could have filled the subchondral bone compartment with new bone .

CONCLUSION

The present study demonstrates that an elastomeric PUR scaffold can easily be press-fitted into an osteochondral defect and provide a stable matrix for tissue repair. However, the multi-phasic scaffold did not provide a clear advantage for tissue healing here, mainly due to the difficulty in accurately aligning the complex scaffold with the host tissue. Future investigations should refine the bone phase of the implant to increase its stiffness, biocompatibility and osseoconductive activity, and a more precise fabrication technique would be necessary.

ACKNOWLEDGMENTS

Markus Glarner for his help in the synthesis and preparation of Poly(ester-urethane) scaffolds. Dr. Giuseppino Fortunato from EMPA St-Gallen, Switzerland for the processing of the electrospun PUR membranes, Dr. Dirk Nerhbass and Nora Goudsouzian for the help with the histological processing and analysis of the samples. And the team of the Preclinical Facility of the AO-Research Institute for the support while performing the *in vivo* part of this study. The authors are supported by a consortium grant from the AO Exploratory Research Board.

We wish to confirm that there are no known conflicts of interest associated with this publication and there has been no significant financial support for this work that could have influenced its outcome.

Reference List

1. Muir H. The chondrocyte, architect of cartilage. *Biomechanics, structure, function and molecular biology of cartilage matrix macromolecules*. Bioessays 1995;17:1039-1048.
2. Bonzani IC, George JH, Stevens MM. Novel materials for bone and cartilage regeneration. *Curr Opin Chem Biol* 2006;10:568-575.
3. Chiang H, Jiang CC. Repair of articular cartilage defects: review and perspectives. *J Formos Med Assoc* 2009;108:87-101.
4. Brittberg M, Lindahl A, Nilsson A, Ohlsson C, Isaksson O, Peterson L. Treatment of deep cartilage defects in the knee with autologous chondrocyte transplantation. *N Engl J Med* 1994;331:889-895.
5. Dunlop DD, Manheim LM, Yelin EH, Song J, Chang RW. The costs of arthritis. *Arthritis Rheum* 2003;49:101-113.
6. Helmick CG, Felson DT, Lawrence RC, Gabriel S, Hirsch R, Kwoh CK, Liang MH, Kremers HM, Mayes MD, Merkel PA and others. Estimates of the prevalence of arthritis and other rheumatic conditions in the United States. Part I. *Arthritis Rheum* 2008;58:15-25.
7. Hunziker EB. Articular cartilage repair: basic science and clinical progress. A review of the current status and prospects. *Osteoarthritis Cartilage* 2002;10:432-463.
8. Martin I, Miot S, Barbero A, Jakob M, Wendt D. Osteochondral tissue engineering. *J Biomech* 2007;40:750-765.
9. Noeaid P, Salih V, Beier JP, Boccaccini AR. Osteochondral tissue engineering: scaffolds, stem cells and applications. *J Cell Mol Med* 2012;16:2247-2270.
10. Kandel RA, Gryn timer M, Pilliar R, Lee J, Wang J, Waldman S, Zalzal P, Hurtig M. Repair of osteochondral defects with biphasic cartilage-calcium polyphosphate constructs in a sheep model. *Biomaterials* 2006;27:4120-4131.
11. Schaefer DJ, Klemm C, Zhang XH, Stark GB. [Tissue engineering with mesenchymal stem cells for cartilage and bone regeneration]. *Chirurg* 2000;71:1001-1008.
12. Boissard CI, Bourban PE, Tami AE, Alini M, Eglin D. Nanohydroxyapatite/poly(ester urethane) scaffold for bone tissue engineering. *Acta Biomater* 2009;5:3316-3327.
13. Eglin D, Grad S, Gogolewski S, Alini M. Farnesol-modified biodegradable polyurethanes for cartilage tissue engineering. *J Biomed Mater Res A* 2010;92:393-408.
14. Grad S, Kupcsik L, Gorna K, Gogolewski S, Alini M. The use of biodegradable polyurethane scaffolds for cartilage tissue engineering: potential and limitations. *Biomaterials* 2003;24:5163-5171.
15. Hofmann A, Ritz U, Verrier S, Eglin D, Alini M, Fuchs S, Kirkpatrick CJ, Rommens PM. The effect of human osteoblasts on proliferation and neo-vessel formation of human umbilical vein endothelial cells in a long-term 3D co-culture on polyurethane scaffolds. *Biomaterials* 2008;29:4217-4226.

16. Lee CR, Grad S, Gorna K, Gogolewski S, Goessl A, Alini M. Fibrin-polyurethane composites for articular cartilage tissue engineering: a preliminary analysis. *Tissue Eng* 2005;11:1562-1573.
17. Laschke MW, Strohe A, Scheuer C, Eglin D, Verrier S, Alini M, Pohlemann T, Menger MD. In vivo biocompatibility and vascularization of biodegradable porous polyurethane scaffolds for tissue engineering. *Acta Biomater* 2009;5:1991-2001.
18. Laschke MW, Strohe A, Menger MD, Alini M, Eglin D. In vitro and in vivo evaluation of a novel nanosize hydroxyapatite particles/poly(ester-urethane) composite scaffold for bone tissue engineering. *Acta Biomater* 2010;6:2020-2027.
19. Deplaine H, Lebourg M, Ripalda P, Vidaurre A, Sanz-Ramos P, Mora G, Prosper F, Ochoa I, Doblare M, Gomez Ribelles JL and others. Biomimetic hydroxyapatite coating on pore walls improves osteointegration of poly(L-lactic acid) scaffolds. *J Biomed Mater Res B Appl Biomater* 2013;101:173-186.
20. Hannink G, de Mulder EL, van Tienen TG, Buma P. Effect of load on the repair of osteochondral defects using a porous polymer scaffold. *J Biomed Mater Res B Appl Biomater* 2012;100:2082-2089.
21. Brittberg M, Winalski CS. Evaluation of cartilage injuries and repair. *J Bone Joint Surg Am* 2003;85-A Suppl 2:58-69.
22. van den Borne MP, Raijmakers NJ, Vanlauwe J, Victor J, de Jong SN, Bellemans J, Saris DB. International Cartilage Repair Society (ICRS) and Oswestry macroscopic cartilage evaluation scores validated for use in Autologous Chondrocyte Implantation (ACI) and microfracture. *Osteoarthritis Cartilage* 2007;15:1397-1402.
23. Mainil-Varlet P, Aigner T, Brittberg M, Bullough P, Hollander A, Hunziker E, Kandel R, Nehrer S, Pritzker K, Roberts S and others. Histological assessment of cartilage repair: a report by the Histology Endpoint Committee of the International Cartilage Repair Society (ICRS). *J Bone Joint Surg Am* 2003;85-A Suppl 2:45-57.
24. O'Driscoll SW, Keeley FW, Salter RB. Durability of regenerated articular cartilage produced by free autogenous periosteal grafts in major full-thickness defects in joint surfaces under the influence of continuous passive motion. A follow-up report at one year. *J Bone Joint Surg Am* 1988;70:595-606.
25. Ahern BJ, Parvizi J, Boston R, Schaer TP. Preclinical animal models in single site cartilage defect testing: a systematic review. *Osteoarthritis Cartilage* 2009;17:705-713.
26. Rudert M. Histological evaluation of osteochondral defects: consideration of animal models with emphasis on the rabbit, experimental setup, follow-up and applied methods. *Cells Tissues Organs* 2002;171:229-240.
27. Shapiro F, Koide S, Glimcher MJ. Cell origin and differentiation in the repair of full-thickness defects of articular cartilage. *J Bone Joint Surg Am* 1993;75:532-553.
28. Furukawa T, Eyre DR, Koide S, Glimcher MJ. Biochemical studies on repair cartilage resurfacing experimental defects in the rabbit knee. *J Bone Joint Surg Am* 1980;62:79-89.

29. Wei X, Gao J, Messner K. Maturation-dependent repair of untreated osteochondral defects in the rabbit knee joint. *J Biomed Mater Res* 1997;34:63-72.
30. Frenkel SR, Bradica G, Brekke JH, Goldman SM, Ieska K, Issack P, Bong MR, Tian H, Gokhale J, Coutts RD and others. Regeneration of articular cartilage--evaluation of osteochondral defect repair in the rabbit using multiphasic implants. *Osteoarthritis Cartilage* 2005;13:798-807.
31. Shao X, Goh JC, Hutmacher DW, Lee EH, Zigang G. Repair of large articular osteochondral defects using hybrid scaffolds and bone marrow-derived mesenchymal stem cells in a rabbit model. *Tissue Eng* 2006;12:1539-1551.
32. Kock NB, Van Susante JL, Buma P, Van KA, Verdonchot N. Press-fit stability of an osteochondral autograft: Influence of different plug length and perfect depth alignment. *Acta Orthop* 2006;77:422-428.
33. Frisbie DD, Cross MW, McIlwraith CW. A comparative study of articular cartilage thickness in the stifle of animal species used in human pre-clinical studies compared to articular cartilage thickness in the human knee. *Vet Comp Orthop Traumatol* 2006;19:142-146.
34. Yang PJ, Temenoff JS. Engineering orthopedic tissue interfaces. *Tissue Eng Part B Rev* 2009;15:127-141.
35. Zoetis T, Tassinari MS, Bagi C, Walthall K, Hurtt ME. Species comparison of postnatal bone growth and development. *Birth Defects Res B Dev Reprod Toxicol* 2003;68:86-110.
36. Schlichting K, Schell H, Kleemann RU, Schill A, Weiler A, Duda GN, Epari DR. Influence of scaffold stiffness on subchondral bone and subsequent cartilage regeneration in an ovine model of osteochondral defect healing. *Am J Sports Med* 2008;36:2379-2391.

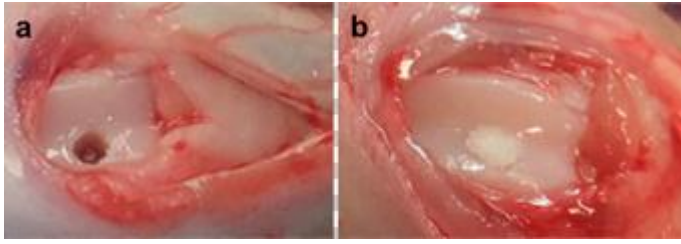

Figure 1. Left femur intra operative, medial trochlear ridge with defect, a: empty defect; b: scaffold in-situ.

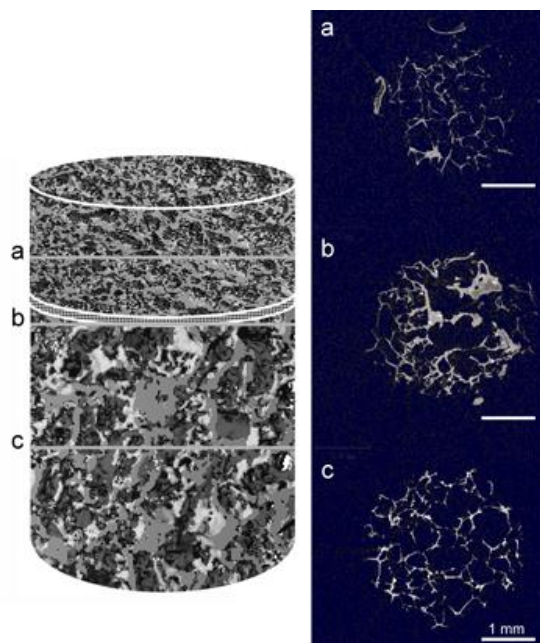

Figure 2. Schematic of the osteochondral scaffolds with a cartilage compartment (a), an intermediate membrane (b) and a bone compartment, and representative μ CT slice of the respective scaffold regions (Contrast in the μ CT images was enhanced *a posteriori* for improved viewing).

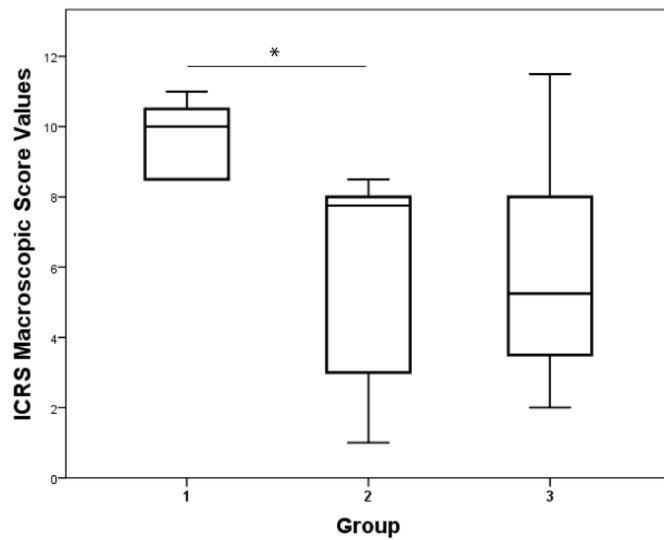

Figure 3. Box plots of ICRS ME Score values of group 1, group 2 and group 3; n=6/group, statistic: On-way ANOVA and Bonferroni Post-hoc tests at ($p < 0.05$) did not indicate differences between groups.

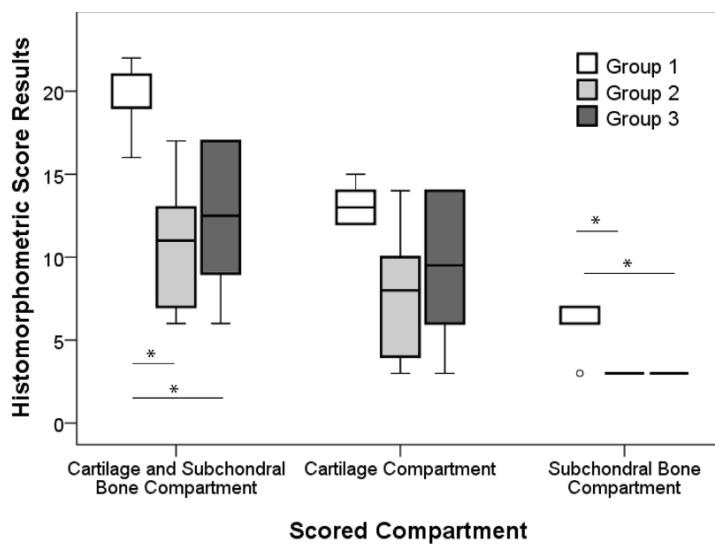

Figure 4. Bar diagramm of the histomorphometric scores of group 1, group 2 and group 3 showing the reached scores for the cartilage and bone compartment in summary and for each compartment.

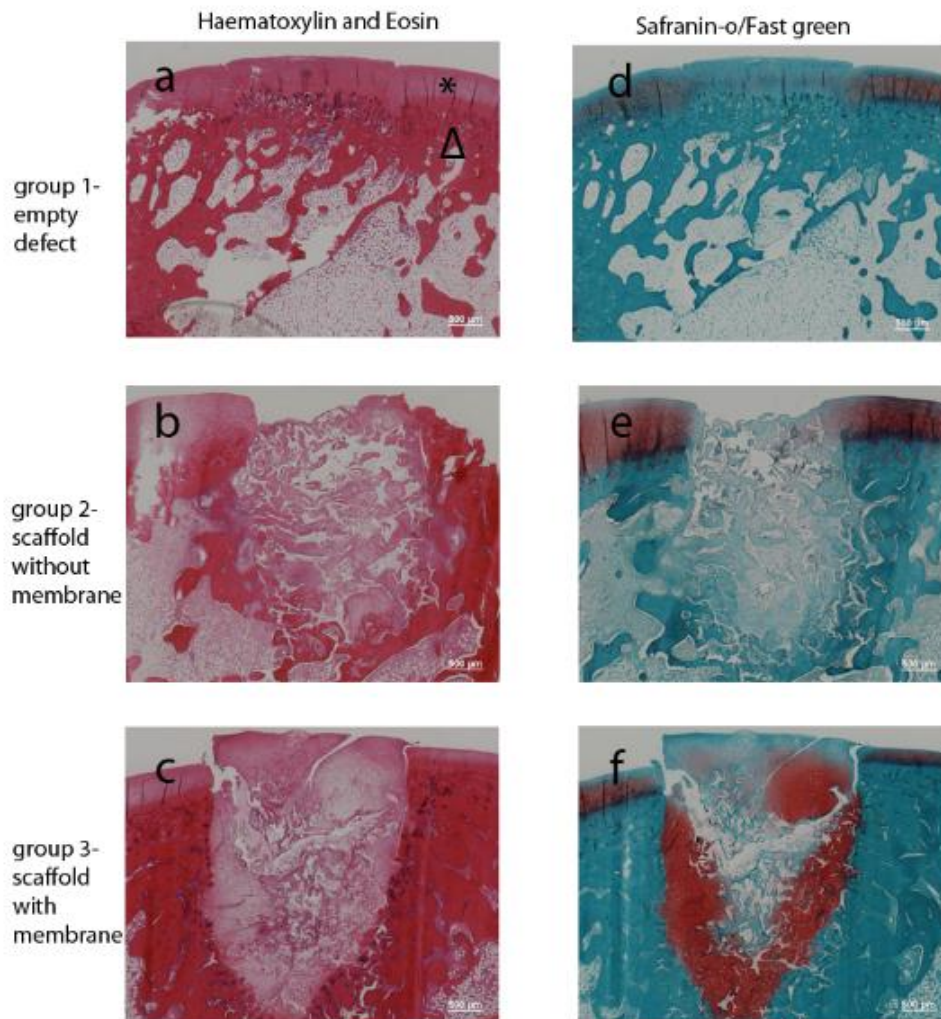

Figure 5. Representative Hematoxylin and Eosin and Safranin-O Fast green stained histological images of the osteochondral defect at 12 weeks post op with the histological score the closest to the average value of the respective groups: group 1 (a,d); group 2 (b,e) and group 3 (c,f). Magnification x25 (* cartilage compartment ;Δ subchondral bone compartment).

Table 1. "ICRS Cartilage Repair Assessment System" for macroscopic evaluation of the defect healing^{21, 22}.

ICRS cartilage repair assessment	Score
<i>Degree of defect repair</i>	
In level with surrounding cartilage	4
75% repair of defect depth	3
50% repair of defect depth	2
25% repair of defect depth	1
0% repair of defect depth	0
<i>Integration to border zone</i>	
Complete integration with surrounding cartilage	4
Demarcating border < 1 mm	3
¾ of graft integrated, ¼ with notable border > 1 mm width	2
½ of graft integrated with surrounding cartilage, ½ with notable border > 1 mm	1
From no contact to ¼ of graft integrated with surrounding cartilage	0
<i>Macroscopic appearance</i>	
Intact smooth surface	4
Fibrillated surface	3
Small, scattered fissures or cracks	2
Several small or few but large fissures	1
Total degeneration of grafted area	0
<i>Overall repair assessment</i>	
Grade I: normal	12
Grade II: nearly normal	11-8
Grade III: abnormal	7-4
Grade IV: severely abnormal	3-1

Table 2. Histological grading score adapted from O`Driscoll and ICRS^{23, 24}

Histomorphometric score system to evaluate osteochondral defect repair		
<i>Staining: H&E, Safranin-O</i>		Score
Nature of the predominant tissue		
<i>I cartilage compartment</i>		/19
I.1. Cellular morphology		
	Hyaline articular cartilage	4
	Incompletely differentiated mesenchyme	2
	Fibrous tissue or bone	0
	<i>Safranin-O staining of the matrix</i>	
	Normal or nearly normal	3
	Moderate	2
	Slight	1
	None	0
I.2. Structural characteristics		
I.2.1. Surface regularity		
	Smooth and intact	3
	Superficial horizontal lamination	2
	Fissures 25-100% of thickness	1
	Severe disruption, including fibrillation	0
I.2.2. Structural integrity		
	Normal or nearly normal	2
	Slight disruption, including cysts	1
	Severe disintegration	0
I.2.3. Thickness		
	100% of normal adjacent	2
	50-100% of normal cartilage	1
	<50% of normal cartilage	0
I.3. Bonding to the adjacent cartilage		
I.3.1. Hypocellularity		
	Normal cellularity	3
	Slight hypocellularity	2
	Moderate hypocellularity	1
	Severe hypocellularity	0
I.3.2. chondrocyte clustering		
	No cluster	2
	< 25 % of the cells	1
	25-100% of the cells	0
<i>II Subchondral bone</i>		/7
II.1. Appearance		
	Normal	3
	Increased remodeling	2
	Bone necrosis/granulation tissue	1
	Detached/fracture/callus at base	0
II.2. Cellular morphology		
	Bone	4
	Fibrous tissue	2
<i>III Scaffold</i>		/11
III.1. Resorption		
	Totally resorbed	3
	Beginning degradation	2
	Amount unchanged	1

III.2. Granulomatous inflammation		
III.2.1. Cartilage compartment		
	No	4
	Low	3
	Moderate	2
	High	1
III.2.2. Bone compartment		
	No	4
	Low	3
	Moderate	2
	High	1

Table 3. List of structural and mechanical properties of PUR and nHA/PUR scaffolds and membrane properties ¹².

Scaffold Region	Material	Average pore size (µm)	Porosity (%)	Stiffness (N/mm)
Cartilage	PUR Salt leaching	121	85	0.98 (0.04)
Subchondral bone	Electrospun PUR	Micron-size fibers with pore size ≤10 µm, 0.1 mm thickness		
Cortical bone	nHA/PU Salt Leaching	251	87	2.18 (0.06)

Table 4. Table of the histomorphometric scores of group 1, group 2 and group 3 showing the reached scores for scaffold resorption, foreign body inflammation and defect closure.

	Group 1			Group 2			Group 3		
	med	min	max	med	mini	max	med	min	max
Scaffold resorption	/	/	/	2	2	2	2	2	2
Foreign body inflammation	/	/	/	7	6	12	5.5	2	8
Defect closure	3	3	3	2.5	0	3	2	0	3

Curriculum Vitae

Name, Vorname	Iska Miriam Dresing
Geburtsdatum	29. August 1986
Geburtsort	Düsseldorf, Deutschland
Nationalität	Deutsch

Schulausbildung

August 1999 – Juli 2005	Theodor-Heuss-Gymnasium, Göttingen/D
August 1997 – Juli 1999	Orientierungsstufe Göttingen-Nord, Göttingen/D
April 1995 – Juli 1997	Freie Waldorfschule Göttingen, Göttingen/D
August 1994 – Juli 1994	Grundschule Kaiserswerth, Düsseldorf/D

Höchster Schulabschluss

24. Juni 2005	Abitur
---------------	--------

Studium

Okt. 2005 – März 2011	Tiermedizin, Tierärztliche Hochschule Hannover/D
-----------------------	--

Abschlussprüfung vet. med.

10. März 2011	Staatsexamen, Tierärztliche Hochschule Hannover/D
---------------	---

Anfertigung der Dissertation

August 2012 – Mai 2013	unter Leitung von Prof. em. Dr. med. vet. Jörg Auer, Department für Pferde, Vetsuisse-Fakultät UZH
------------------------	---

Fachrelevanten Anstellungen

nach Abschluss des Vet-Med.-Studiums

April 2011-Sept. 2011	AO Research Institute, Research Fellow Focus Area Surgery, Preclinical Services, Davos/CH
Seit Okt. 2011	AO Research Institute, Junior Project Leader Focus Area Surgery, Preclinical Services, Davos/CH