

Institut für Veterinärpathologie  
der Vetsuisse-Fakultät Universität Zürich

Direktorin: Prof. Dr. med. vet. Anja Kipar

Immunohistochemical expression of Bax and Bak in canine  
non-neoplastic tissues

Inaugural-Dissertation

zur Erlangung der Doktorwürde der  
Vetsuisse-Fakultät Universität Zürich

vorgelegt von

**Martina Croci**

Tierärztin  
von Mendrisio TI, Schweiz

genehmigt auf Antrag von

Prof. med. vet. Franco Guscelli, Referent

Zürich 2013



## **Inhaltsverzeichnis**

Abstract.....	5
Introduction.....	6
Material and methods.....	7
Results.....	9
Discussion.....	19
Conclusions.....	23
Acknowledgements.....	23
Conflict of interest statement.....	23
References.....	24
Supplemental material.....	26
Danksagung	
Curriculum Vitae	

The following text is published in the Veterinary Journal

M. Croci, M. Dettwiler, L. Vaughan, F. Guscetti. Immunohistochemical expression of Bax and Bak in canine non-neoplastic tissues. Vet. J; in press, available online 26.8.2013, doi: 10.1016/j.tvjl.2013.07.029.





# **Immunohistochemical expression of BAX and Bak in canine non-neoplastic tissues**

## **Abstract**

Apoptosis is critical for embryonic development, maintenance of tissue homeostasis and protection against malignant transformation. The Bcl-2 family of proteins plays a key role in intrinsic apoptosis by controlling the integrity of the outer mitochondrial membrane, and the multidomain pro-apoptotic Bcl-2 family members Bax and Bak are essential components of this pathway. The aim of this study was to provide data on the expression of these proteins in normal canine tissues. Two antibodies against Bax recognising different conformations of the protein and one antibody against Bak were validated by immunohistochemistry and immunoblotting using canine recombinant proteins and keratinocytes treated with ultraviolet light. The antibodies were used immunohistochemically to label a wide panel of histologically normal tissues assembled on tissue microarrays. In addition, a subset of the tissues was evaluated by Western blot analysis.

Immunohistochemical and Western blot analyses revealed that both Bax and Bak are widely expressed in non-neoplastic tissues from adult dogs. Immunohistochemistry showed almost exclusively cytoplasmic labelling and prominent labelling of epithelial cells. In lymph nodes, immunohistochemical labelling was diffuse for both proteins and showed enhanced intensities in the mantle zones for Bax and the germinal centres for Bak. Strong reactivity for the active conformation of Bax was detected only in enterocytes and Leydig cells and in scattered lymphocytes. These data indicate widespread expression of Bax and Bak in normal canine tissues. Knowledge of the expression of Bax and Bak in normal tissues is a prerequisite in assessing the role of these proteins in canine neoplastic disease.

*Keywords:* Apoptosis; Bak; BAX; Dog; Epithelial; Immunohistochemistry; Normal tissue; UV-light; Western blot.

## Introduction

Apoptosis is a genetically controlled cell death program critical for embryonic development, maintenance of tissue homeostasis and protection against malignant transformation (Cory et al., 2003; Elmore, 2007). Two main apoptotic pathways are known, the extrinsic or death-receptor pathway, which is triggered by extracellular ligands, and the intrinsic or mitochondrial pathway. Intrinsic apoptosis is induced by many different intracellular signals and is regulated by the Bcl-2 protein family, which controls the integrity of the outer mitochondrial membrane (OMM) through interactions between members of its three major subgroups. One group comprises the effector multidomain pro-apoptotic members BAX (BCL2-associated X protein) and Bak (BCL2-homologous antagonist/killer) that are gateway proteins essential to intrinsic apoptosis (Wei et al., 2001). Upon an adequate pro-apoptotic stimulus, BAX and Bak are activated, change their conformation and BAX translocates from the cytoplasm to the OMM, where Bak already resides. There they form homooligomeric pores which allow the release into the cytosol of cytochrome c and other proteins that induce the demise of the cell (Letai, 2008). The members of the anti-apoptotic subgroups (with Bcl-2 as the prototype) can bind BAX and Bak hindering their activation. Proteins of the third subgroup, the BH3-only proteins inhibit the anti-apoptotic proteins and, under some circumstances, can directly activate BAX or Bak (Cory et al., 2003).

Studies with knock-out animals suggest an extensive functional overlap between Bax and Bak but also their combined functions to be essential for normal development (Knudson et al., 1995; Lindsten et al., 2000). Expression studies in humans based either on mRNA or protein assays, including immunohistochemistry, point to a widespread tissue distribution of these two proteins (Oltvai et al., 1993; Krajewski et al., 1994; Kiefer et al., 1995; Krajewski et al., 1996). This notion is supported by immunohistochemical data from a publicly accessible repository (The Human Protein Atlas<sup>1</sup>). Accordingly, BAX is most strongly expressed in the epithelial cells of the gastrointestinal tract and trachea, urothelium, renal tubuli, breast, and prostate gland, in the testis and endocrine glands (thyroid, parathyroid and adrenal glands). Similarly, Bak is most strongly expressed in epithelial cells of the epidermis, gastrointestinal tract and trachea, urothelium, as well as in the lymphatic system and adrenal gland (Oltvai et al., 1993; Krajewski et al., 1994; Kiefer et al., 1995; Krajewski et al., 1996; The Human Protein Atlas<sup>1</sup>).

Deregulation of apoptosis is a recognised mechanism contributing to tumorigenesis and resistance to therapy. Three specific blocks of apoptosis have been postulated at the level

---

<sup>1</sup> The Human Protein Atlas, <http://www.proteinatlas.org> (version 11, accessed august 2011)

of the Bcl-2 family of proteins, including (1) overexpression of anti-apoptotic members; (2) functional impairment or expression loss of key BH3-only proteins, or functional impairment or expression loss of BAX and Bak (Letai, 2008). Thus, knowledge about the expression of these proteins in non-neoplastic tissues is necessary to characterize their role in tumorigenesis. To our knowledge, there is no immunohistochemical data available yet on the expression of BAX and Bak in normal canine tissues. The present tissue microarray (TMA)-based study using thoroughly validated antibodies against total BAX, activated BAX and total Bak, contributes to closing this gap. Catalogues of the immunohistochemical expression of these proteins, partially validated through western blot analyses, are provided for future reference e.g. in oncological studies.

## **Material and methods**

### *Recombinant proteins*

cDNAs coding for canine Bak (GenBank accession number AAY19401) and Bax (sequence identical to GenBank BAC56139) cloned into a pGEX4t2 vector (Invitrogen) were available from a concomitant study (de Brot et al., unpublished data). They were expressed as fusion proteins with N-terminal glutathione S-transferase (GST) in BL21 Star *E. coli* (Invitrogen) as described previously (Keller et al., 2007). For western blot analysis, lysates from liquid cultures of bacteria expressing GST-Bak or GST-BAX were purified using glutathione Sepharose beads as described previously (Wimmershoff et al., 2010). For immunohistochemistry, bacteria fixed for 24 h in 4% neutral buffered formaldehyde were embedded in paraffin wax (Wimmershoff et al., 2010). To create a representative array, cylinders of 0.6 mm diameter (cores) of each paraffin block containing bacteria were transferred to a recipient block using a manual tissue arrayer (Beecher Instruments).

### *Cultured keratinocytes*

Canine normal keratinocytes (Bskin cell line) were grown in Dulbecco's Modified Eagles medium, irradiated with 100 mJ UVC light using a cross linker, harvested and processed for western blot analysis and immunohistochemistry as described by Dettwiler et al. (2013).

### *Canine tissues*

For immunohistochemical analysis, TMAs containing normal organs originating each from at least three different adult dogs were available (Wimmershoff et al., 2010). Two

additional TMAs were assembled with various organs and lymph nodes, respectively, all freshly sampled from seven further dogs euthanised in the context of an unrelated experiment. These animals were free of neoplastic disease. All tissues were fixed in 4% neutral buffered formaldehyde for 24 h, routinely embedded into paraffin wax, and were free of histopathological lesions (i.e. normal). Whole sections of skin and lymph nodes were used to confirm TMA findings. For western blot analysis, selected tissues of these dogs were snap frozen in liquid nitrogen and stored at -80 °C.

### *Antibodies*

Commercially available antibodies against human BAX and Bak were selected based on homology of the immunogen with the canine sequences and/or reactivity with recombinant canine proteins. They included: (1) a rabbit polyclonal anti-BAX antibody clone A20 (DB005, Delta Biolabs; immunogen: amino acids (aa) 11-30) denominated henceforth BAX-AbA20; (2) a mouse monoclonal anti-BAX antibody clone 2D2 (MS-711-P0, NeoMarkers; immunogen: aa 3-16) called henceforth BAX-Ab2D2; and (3) a polyclonal anti-Bak antibody 06-535 (Upstate; immunogen: aa 22-38) denominated henceforth Bak-AbNT. In addition, anti- $\beta$ -actin antibody ab8227 (Abcam) was used to normalize western blot results.

### *Western blots*

The procedure was performed as described by Dettwiler et al. (2013), but with slight modifications. Equal amounts (100  $\mu$ g) of protein for each sample were measured with NanoDrop (Thermo Fisher Scientific) and diluted in a sodium dodecyl sulfate (SDS) loading buffer, run in 15% SDS gels and blotted onto PVDF membranes. Primary antibodies Bak-AbNT (0.5  $\mu$ g/mL) or BAX-AbA20 (0.5  $\mu$ g/mL) or BAX-Ab2D2 (0.4  $\mu$ g/mL) or ab8227 (0.3  $\mu$ g/mL) were applied for either 1 h at room temperature or over night at 4 °C. Polyclonal and monoclonal antibodies were diluted in Tris-buffered saline and 0.1% Tween 20 (TBST) containing 1% skimmed milk or 1% BSA, respectively. Secondary antibodies, either goat anti-mouse-horseradish peroxidase (HRP) labelled (Geno Technologies) or goat anti-rabbit-HRP labelled (Jackson ImmunoResearch), were applied in a 1:7500 dilution. Negative controls included omitting the primary antibody and antibody preincubation were performed as described below in the antibody preincubation section.

### *Immunohistochemistry*

Sections of 2  $\mu\text{m}$  were deparaffinized, rinsed in deionised water and subjected to antigen retrieval consisting of heating in a steamer (Pascal S2800, Dako) in EDTA buffer, pH9.0, for 20 min at 98 °C (Bak-AbNT and BAX-AbA20), and for 2 min at 125 °C (BAX-Ab2D2). Primary antibodies diluted in Antibody Diluent (S2002, Dako) were incubated in a moist chamber 1 h at room temperature for BAX-Ab2D2 (2  $\mu\text{g/mL}$ ) and Bak-AbNT (0.5  $\mu\text{g/mL}$ ) or over night at 4 °C for BAX-AbA20 (2  $\mu\text{g/mL}$ ). Peroxidase blocking solution (S2023, Dako) was applied for 10 min. The signal was visualized using the DAKO Detection kit (Detection system, Dako) according to the manufacturer's instructions. Negative controls included omitting the primary antibody and antibody preincubation as described below in the next section. The immunohistochemical reactions were scored based on labelling intensities as follows: 0 = signal absent, 0.5 = very weak, 1 = weak, 2 = moderate, and 3 = strong signal.

### *Antibody preincubation*

Polyclonal antibodies Bak-AbNT and BAX-AbA20 were mixed by inversion over night at 4 °C with purified GST-Bak or GST-BAX at a 100:1 antigen-antibody ratio, respectively, as described (Wimmershoff et al., 2010) and used as preincubated negative control for immunohistochemistry.

## **Results**

Antibodies against human BAX and Bak, polyclonal BAX-AbA20 and Bak-AbNT and monoclonal BAX-Ab2D2, also recognise canine BAX and Bak expressed as Glutathione-S-Transferase (GST) fusion proteins in bacteria. In western blots (Fig. 1A), all antibodies labelled bands corresponding to the full-length products (BAX: 55 kDa; Bak: 57 kDa, although the latter product was inconsistently present) and degradation products (as deduced from reactivity with an anti-GST antibody, not shown). Furthermore, immunohistochemistry with formalin-fixed, paraffin-embedded bacteria showed that all antibodies specifically reacted with formalin-resistant canine epitopes (Fig. 1B).

Upon staining keratinocytes, BAX-AbA20 elicited a weak cytoplasmic punctate to diffuse signal that was enhanced after UV treatment (Fig. 1C). BAX-Ab2D2 elicited no signal in untreated, non-apoptotic cells and a strong, granular cytoplasmic signal in treated apoptotic cells (Fig. 1C). Western blot analysis with BAX-Ab2D2 revealed a specific band (21 kDa) that was more pronounced after irradiation (Fig. 1D). Bak-AbNT showed a cytoplasmic punctate immunohistochemical signal that was enhanced after UV-treatment (Fig. 1C).

Western blot analysis revealed a specific band (24 kDa) that was enhanced in treated cells (Fig. 1D). Data from a detailed time course experiment documenting enhancement of the signals after UV-treatment is reported in Appendix A, Supplementary material.

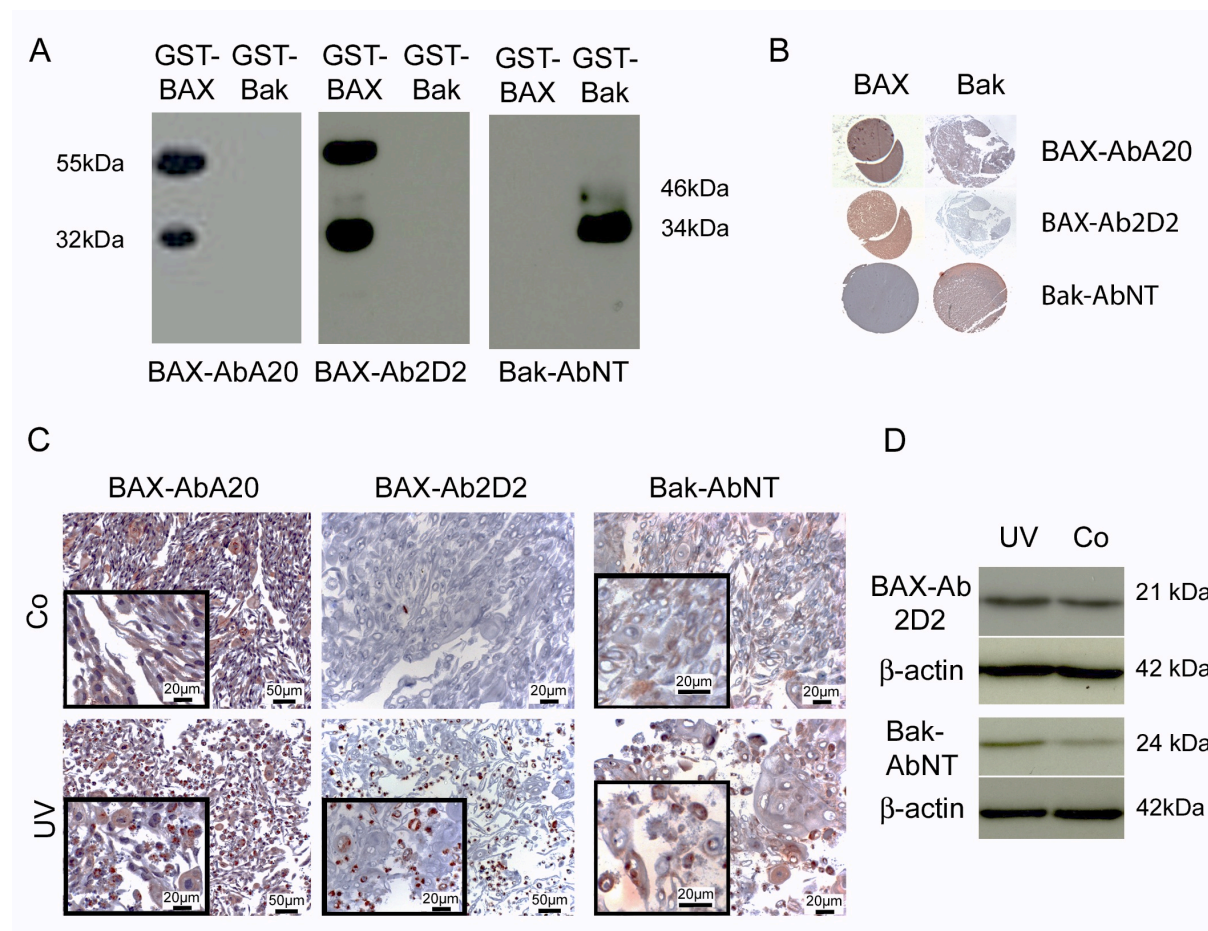

**Fig. 1** Validation of Bax-AbA20, BAX-Ab2D2 and Bak-AbNT antibodies using (A, B) recombinant canine proteins and (C, D) cultured canine keratinocytes  
A. Western blots with lysates of bacteria expressing indicated Glutathione-S-Transferase (GST) fusion protein; B. Immunohistochemistry with formalin-fixed, paraffin-embedded bacteria (0.6 mm cores) expressing indicated GST fusion protein; C. Immunohistochemistry of canine cultured keratinocytes collected at 12 h after irradiation (UV) and non-irradiated controls (Co). All reactions were done using indicated antibodies; all immunohistochemical reactions visualized with AEC chromogen, hematoxylin counterstain; D. Western blots with lysates of keratinocytes collected at 12 h after irradiation (UV) and non-irradiated controls (Co).

The antibodies were specific for canine BAX and Bak and labelled these proteins at physiological levels, with labelling intensities appearing to be proportional to the intracellular protein amounts detected. More importantly, BAX-Ab2D2 appeared to label immunohistochemically a form of BAX present only in cells committed to apoptosis.

Using normal canine organs in TMAs, labelling with BAX-AbA20 was observed almost exclusively in the cytoplasm (Table 1). The signal intensities ranged from moderate to





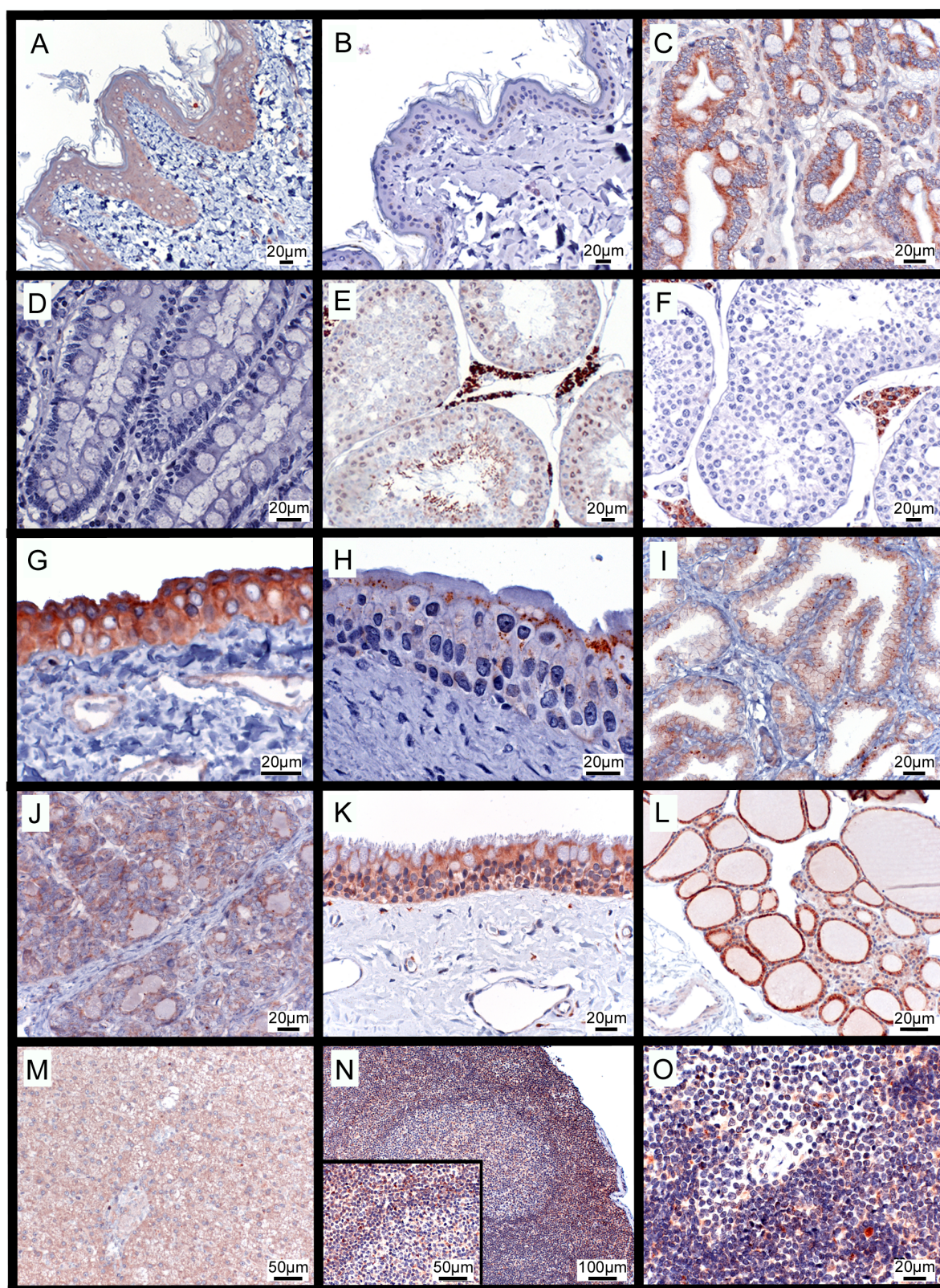

**Fig. 2** Immunohistochemistry of canine tissues using BAX-AbA20 antibody

A. Skin: epidermis diffusely labelled with weak-to-moderate intensity; B. Skin, BAX-AbA20 preabsorbed with GST-BAX protein: complete absence of signal; C. Small intestine: strong labelling of enterocytes; D. Small intestine, BAX-AbA20 preabsorbed: complete absence of signal; E. Testis: Leydig's cells strongly labelled, weak-to-moderate cytoplasmic and intranuclear signal in most spermatid maturation stadia; F. Testis, BAX-AbA20 preabsorbed: residual signal in the Leydig's cells; G. Urethra: labelling intensity gradient from weak (basal) to strong (apical) throughout all urothelial layers; H. Urinary bladder, BAX-AbA20 preabsorbed: residual

**Cont'd Fig2.** granular signal in the apical urothelial cells; I. Prostata: weak-to-moderate labelling of epithelial cells; J.Mammary gland: weak labelling of epithelial cells; K. Trachea: gradient from moderate (basal) to strong (apical)throughout the epithelium; L. Thyroid: strong labelling of follicular epithelial cells; M. Liver: weak-to-moderate labelling of hepatocytes; N. Lymph node (cortex): labelling strong in the mantle zone and interfollicular region and weak in the germinal center; insert: detail view of the boundary between germinal center, mantle zone, and interfollicular region; O. Lymph node (medulla): weakly labelled lymphocytes. All reactions visualized with AEC chromogen, hematoxylin counterstain.

**Table 1. Immunohistochemical expression of BAX in canine non-neoplastic tissues**

Organ system	Organ	Cell type	Signal intensity score with indicated antibody		
			BAX-AbA20	BAX-Ab2D2	Bax-AbA20 preabsorbed
<b>Integument</b>	Skin	Epidermis	2	0.5 (<1%) <sup>e</sup>	0
		Sweat/Sebaceous glands	0	0-2	0
		Fibroblasts	0	0	0
<b>Digestive</b>	Esophagus	Epithelial cells	2	0-0.5	0
	Salivary glands	Serous acini	1-2	0.5-1	0
		Mucous acini	1-2	0.5-1	0
	Stomach	Parietal cells	2 <sup>i</sup>	2 <sup>i</sup>	2 <sup>i</sup>
		Chief cells	0	0	0
	Small intestine (duodenum, jejunum)	Enterocytes	1 to 2-3 <sup>a</sup>	2-3 <sup>a</sup>	0
		Smooth muscle (L. muscularis )	0	0	0
		Brunner's glandular cells	0	0	0
	Large intestine	Enterocytes	1-2	0-3 <sup>a</sup>	0
	Liver	Hepatocytes and stellate cells	1-2	0.5-1	0
	Pancreas	endocrine and exocrine	0.5	0.5	0
<b>Respiratory</b>	Trachea	Epithelial cells	2-3 <sup>b</sup>	0-3 <sup>b</sup>	0
		Submucosal fibroblasts	0	0	0
	Bronchi	Epithelial cells	0.5-1	0	0
	Alveoli	Pneumocytes	0	0	0
		Macrophages	1-2	0.5-2	0
<b>Urinary</b>	Kidney	Glomeruli	0-0.5	0	0
		Proximal tubules	1-3 <sup>i</sup>	1-2 <sup>i</sup>	1-2 <sup>c,i</sup>
		Distal tubules	2-3 <sup>i</sup>	1-2 <sup>i</sup>	1-2 <sup>c,i</sup>
	Bladder	Epithelial cells	1-2 <sup>b,c</sup>	0.5-1 <sup>a</sup>	1-2 (<5%) <sub>d,e</sub>
		Smooth muscle	0-0.5	0	0
	Urethra	Epithelial cells	2-3 <sup>b</sup>	0-1	0
<b>Reproductive</b>	Ovary	Parenchyma	0-0.5 <sup>c</sup>	0-1	n.a.
		Connective tissue	0	0	n.a.
	Uterus	Endometrium	0.5-2	2	n.a.
		Myometrium	0	0	n.a.
		Stroma	0	0	n.a.
	Mammary gland	Glandular epithelial cells	1 <sup>e</sup>	0	0
		Myoepithelial cells	0	0	0



	Prostate gland	Glandular epithelial cells	1-3	0	0
		Basal cell layer	1-3	0.5-1	0
	Testis	Spermatogonia	0.5-1 <sup>g</sup>	0	0
		Spermatocytes	0.5-1 <sup>g</sup>	0	0
		Spermatids	0.5-1 <sup>g</sup>	0	0
		Sertoli cells	0.5-1	0-0.5 (<5%) <sup>e</sup>	0
		Leydig's cells	1-3	3	1-2 (<5%) <sub>d,e</sub>
	Vagina	Epithelial cells	1-3 <sup>a</sup>	0.5	n.a.
<b>Muscular</b>	Heart muscle	Cardiomyocytes	0-0.5	0	n.a.
	Skeletal muscle	Myocytes	0	0	0
<b>Lymphatic</b>	Lymph node	Medullar lymphocytes	0-1	3 (10-20%) <sup>e</sup>	0
		Interfollicular lymphocytes	0-1 <sup>f</sup>	3 (10-20%) <sup>e</sup>	0
		Follicular germinal center	0.5-1 <sup>f</sup>	3 (10-20%) <sup>e</sup>	0
		Follicular mantle zone	1-3 <sup>f</sup>	3 (10-20%) <sup>e</sup>	0
		Macrophages	2-3	0	1-2
		Plasma cells	2-3	0	1-2
	Bone marrow	All cell types	1 <sup>f</sup>	3 (50%) <sup>e</sup>	0
	Spleen	Parenchyma (red/white pulp)	0-0.5	3 (10-20%) <sup>e</sup>	0
		Connective tissue	0	0	0
		Leukocytes other than lymphocytes	2-3	3	0
	Palatine tonsil	Lymphocytes	0-3 <sup>f</sup>	3 (10-20%) <sup>e</sup>	0
		Epithelial cells	1-2	0	0
		Macrophages	2	3	0
	Thymus	Lymphocytes	0-0.5	3 (10-20%) <sup>e</sup>	0
<b>Endocrine</b>	Adrenal gland	All cortical zones	1	1	0
		Medulla	0	0	0
	Thyroid	Follicular and medullary cells	2-3	0	0
	Parathyroid	Glandular cells	0.5	0	0
<b>Nervous System</b>	Spinal cord (various regions)	Gray matter	1 (<5%) <sup>e,h</sup>	0	n.a.
		White matter	0	0	n.a.
	Brain (various regions)	Gray matter	2 (<5%) <sup>e,h</sup>	0	n.a.
		White matter	0	0	n.a.
	Cerebellum	Purkinje cells	2	0	n.a.
		Granular cells	0	0	n.a.

<sup>a</sup>: gradient from basal stronger to apical weaker

<sup>b</sup>: gradient from basal weaker to apical stronger

<sup>c</sup>: additional granular pattern (score 2-3)

<sup>d</sup>: exclusively granular pattern

<sup>e</sup>: percentages refer to approx. portion of cells with indicated score

<sup>f</sup>: including some (up to 20%) stronger staining cells (score 2-3)

<sup>g</sup>: in addition nuclear signal (score 0-3)

<sup>h</sup>: diffuse weak signal (score 0.5) of the neuropil and axons

<sup>i</sup>: weak residual signal (score 1 in the parietal cells and 0.5 elsewhere) in the negative control without primary antibody

n.a.= not available



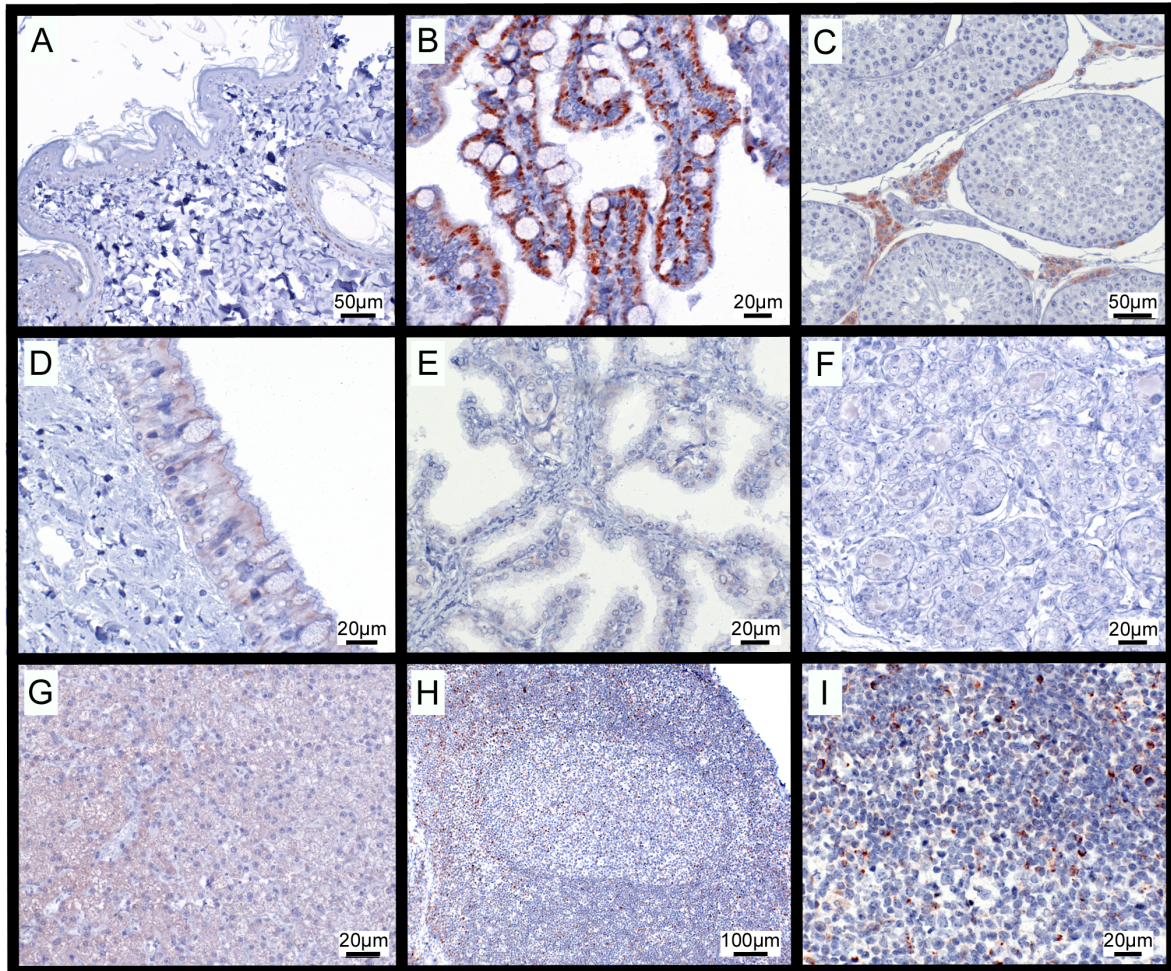

**Fig. 3** Immunohistochemistry of canine tissues using BAX-Ab2D2 antibody

A. Skin: almost complete absence of signal in the epidermis; B. Small intestine: strong labelling of villous enterocytes; C. Testis: strong labelling of the Leydig's cells; D. Trachea: very weak signal in all epithelial cell layers; E. Prostate: almost complete absence of signal; F. Mammary gland: complete absence of signal; G. Liver: weakly labelled hepatocytes; H. Lymph node (cortex): strongly labelled scattered lymphocytes (approx. 10-20%); I. Lymph node (medulla): strongly labelled scattered lymphocytes. All reactions visualized with AEC chromogen, hematoxylin counterstain.

strong (score 2-3) in intestinal, urethral, urinary bladder and tracheal epithelia, and in Leydig's cells. An exception was a moderate to strong intranuclear signal in some of the spermatogonia and spermatocytes. A weak to moderate cytoplasmic signal (score 1-2) was observed in the epidermis, in esophageal, renal tubular and prostatic epithelia, and in fewer than 5% of the neurons, with only a weak signal evident (score 0-1) in mammary gland epithelia and part of the spermatogonia and Sertoli cells (Fig. 2). Renal glomeruli and adrenal medulla were negative or very weakly labelled. The tracheal epithelium and the urothelium showed an intensity gradient increasing from basal to apical, while in the intestinal epithelium the gradient appeared to be inversed. In the lymph nodes BAX-AbA20 elicited a diffuse labelling of lymphocytes with enhanced intensity in the mantle zone. Negative controls showed occasional residual staining as detailed in Table 1 and Fig. 2.

BAX-Ab2D2 showed overall less reactivity than BAX-AbA20 (Table 1) and elicited a moderate to strong specific cytoplasmic signal only in enterocytes and Leydig's cells. A very weak signal was observed in tracheal, urinary bladder and urethral epithelia, prostatic basal cell layers and alveolar macrophages. In lymph nodes, BAX-Ab2D2 intensely labelled scattered individual cells accounting for 10-20% of lymphocytes (Fig. 3H and I). The remaining tissues were negative.

Immunoreactivity with Bak-AbNT was exclusively cytoplasmic (Table 2). The signal intensity ranged from moderate to strong in intestinal, urethral, mammary gland and tracheal epithelia, from weak to moderate in the epidermis and esophageal and prostatic epithelia and was weak in most of the spermatogonia, Sertoli cells and cardiomyocytes (Fig. 4). Neurons, renal glomeruli and adrenal medulla were negative or very weak. Labelling of whole skin sections elicited a diffuse cytoplasmic signal in all epidermal layers with intensities varying between samples from weak to moderate. Basal and spinous layers sometimes showed a superimposed punctate pattern with further cell types in the skin labelled variably, including endothelia of capillaries, fibroblasts and mast cells (Fig. 4A). The signal intensity in lymph node tissues was moderate to strong in germinal centers, moderate in the paracortex, and weak in the mantle zone and medullary cords (Fig. 4M-O). Results of the negative controls are detailed in Table 2 and Fig. 4.

These results indicated a widespread expression of BAX and Bak in canine adult normal tissues. Immunohistochemical reactivity with antibody BAX-Ab2D2, which *in vitro* reacted immunohistochemically mainly with keratinocytes committed to apoptosis was clearly weaker than that of the total BAX marker BAX-AbA20, with a few exceptions.

**Table 2. Immunohistochemical expression of Bak in canine non-neoplastic tissues**

Organ system	Organ	Cell type	Signal intensity score with indicated antibody	
			Bak-AbNT	Bak-AbNT preabsorbed
<b>Integument</b>	Skin	Epidermis	1-2	0-0.5
		Sweat/Sebaceous glands	1-2	0
		Fibroblasts	2	0
<b>Digestive</b>	Esophagus	Epithelial cells	1-2	0
	Salivary glands	Serous acini	1	0
		Mucous acini	2	0
	Stomach	Pits and necks	0.5	0
		Parietal cells	3 <sup>e</sup>	1 <sup>e</sup>
		Chief cells	0.5-1	0
	Small intestine (duodenum, jejunum)	Enterocytes	2-3	0
		Smooth muscle (L. muscularis )	0.5-1	0
		Brunner's glandular cells	0.5	0
	Large intestine	Enterocytes	2-3	0
	Liver	Hepatocytes and stellate cells	1-2	1-2
	Pancreas	endocrine and exocrine	1-2	0
<b>Respiratory</b>	Trachea	Epithelial cells	3	0
		Submucosal fibroblasts	0-3	0
	Bronchi	Epithelial cells	1-2	0
	Alveoli	Pneumocytes	0-1	0
		Macrophages	1-3	2
<b>Urinary</b>	Kidney	Glomeruli	0	0
		Proximal tubules	2 <sup>b,e</sup>	0.5-1 <sup>b,e</sup>
		Distal tubules	2-3 <sup>b,e</sup>	0.5-1 <sup>b,e</sup>
	Bladder	Epithelial cells	1-2 <sup>a</sup>	0
		Smooth muscle	0.5	0
	Urethra	Epithelial cells	2-3	0
<b>Reproductive</b>	Ovary	Parenchyma	1	n.a.
		Connective tissue	0 (50%) -1 <sup>d</sup>	n.a.
	Uterus	Endometrium	2	n.a.
		Myometrium	0.5	n.a.
		Stroma	0	n.a.
	Mammary gland	Glandular epithelial cells	2-3	0
		Myoepithelial cells	0	0
	Prostate gland	Glandular epithelial cells	0.5-1	0
		Basal cell layer	2-3	0
	Testis	Spermatogonia	0.5-1	0
		Spermatocytes	0	0
		Spermatids	0	0
		Sertoli cells	0.5-1	0
		Leydig's cells	2	1-2 (only granules)
	Vagina	Epithelial cells	1-2 <sup>a</sup>	n.a.

<b>Muscular</b>	Heart muscle	Cardiomyocytes	0.5-1	n.a.
	Skeletal muscle	Myocytes	0.5	0
<b>Lymphatic</b>	Lymph node	Medullar lymphocytes	0.5	0
		Interfollicular lymphocytes	1-2	0
		Follicular germinal center	2	0
		Follicular mantle zone	1	0
		Macrophages	2-3	2
		Plasma cells	0-2	0
		All cell types	1-3 (50%) <sup>d</sup>	0
	Bone marrow	Parenchyma (red/white pulp)	0.5	0
	Spleen	Connective tissue	0.5	0
		Leukocytes other than lymphocytes	0.5	0
		Lymphocytes	0-1	0
	Palatine tonsil	Epithelial cells	1-2	0
		Macrophages	3	0
		Lymphocytes	0-1	0
<b>Endocrine</b>	Adrenal gland	Zona glomerulosa	2-3 <sup>b</sup>	0.5-1
		Zona fasciculata	2 <sup>b</sup>	0.5-1
		Zona reticularis	2 <sup>b</sup>	0.5-1
		Medulla	0-0.5	0
	Thyroid	Follicular and medullary cells	2-3	0.5
	Parathyroid	Glandular cells	1	0
<b>Nervous System</b>	Spinal cord (various regions)	Gray matter	0 <sup>c</sup>	n.a.
		White matter	0 <sup>c</sup>	n.a.
	Brain (various regions)	Gray matter	0 <sup>c</sup>	n.a.
		White matter	0 <sup>c</sup>	n.a.
	Cerebellum	Purkinje cells	0	n.a.
		Granular cells	0	n.a.

<sup>a</sup>: gradient from basal stronger to apical weaker

<sup>b</sup>: additional granular pattern (score 2-3)

<sup>c</sup>: diffuse weak signal (score 0.5) of the neuropil and axons

<sup>d</sup>: percentages refer to approx. portion of cells with indicated score

<sup>e</sup>: a weak residual signal (score 1 in the parietal cells and 0.5 elsewhere) is present in the negative control without primary antibody

n.a. = not available





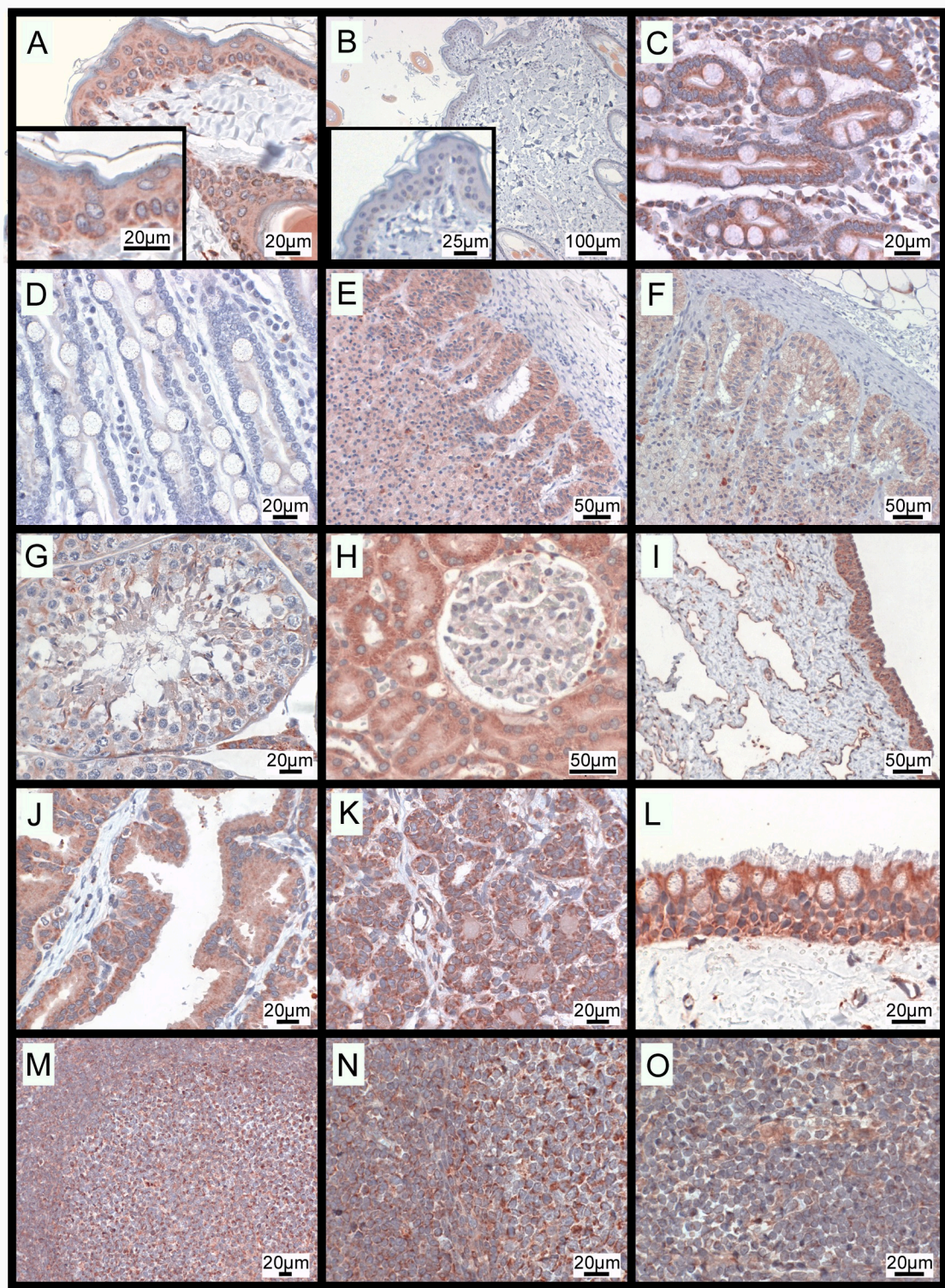

**Fig. 4** Immunohistochemistry of canine tissues using Bak-AbNT antibody

A. Skin: epidermis diffusely labelled; B. Skin, replicate immunohistochemistry using BakAbNT preabsorbed with GST-Bak: almost complete absence of signal; C. Small intestine: strongly labelled enterocytes; D. Small intestine, Bak-AbNT preabsorbed with GST-Bak fusion protein: complete absence of signal; E. Cortical adrenal gland: moderate labelling; F. Cortical adrenal gland, Bak-AbNT preabsorbed: weak residual signal; G. Testis: labelling strong in the Leydig's cells and weak in some maturation stages of spermatids and in Sertoli cells; H. Kidney: tubuli strongly labelled, glomerulum almost negative; I. Urethra: moderate-to-strong labelling of all layers of the urothelium; J. Prostate: weak-to-moderate labelling of the glandular cells; K. Mammary gland: moderate-to-strong labelling of the glandular cells; L. Tracheal epithelium: strong labelling; M. Lymph node (cortex): moderate-to-strong labelling of the germinal center lymphocytes; N. Lymph node (cortex): detail view

of the boundary between germinal center and mantle zone showing differences in signal intensity between the **Cont'd Fig4.** two regions; O. Lymph node (medulla): weak labelling of the lymphocytes. All reactions visualized with AEC chromogen, hematoxylin counterstain.

---

Lysates of selected organs were analysed by immunoblotting to further support the immunohistochemical findings. Western blot analysis of skin lysates showed specific bands supporting the notion that these tissues express both BAX and Bak (Fig. 5A). Identity of the 24 kDa band was confirmed with an additional anti-Bak antibody not otherwise used due to low affinity (not shown). In contrast to keratinocytes, in whole skin lysates Bak-AbNT additionally cross-reacted with 50 and 70 kDa products (Fig. 5A, 3rd panel, lane 2), indicating that there may be cross-reactions outside of the epidermal compartment.

Analysis of lysates of further tissues showed a very good agreement between both anti-BAX antibodies (Fig. 5B) and suggested a limited propensity to react unspecifically for BAX-AbA20 varying between organs and minimal for instance in palatine tonsil and lymph node lysates. The relative signal intensities of BAX-AbA20 matched well between immunoblotting and immunohistochemistry. Analysis of the same tissues with Bak-AbNT showed overall presence of a specific band (Fig. 5B). A further 70 kDa band was especially marked in extracts of liver, tonsil, lymph node and musculature and weak in spleen, kidney and testis. In summary, western blot analyses supported the notion that BAX and Bak are widely expressed in canine non-neoplastic tissues and confirmed the immunohistological findings for BAX.

## Discussion

In this study, an immunohistochemical expression analysis of pro-apoptotic BAX and Bak was conducted in normal canine tissues with the aim of providing comprehensive catalogues of the expression of these proteins. The present data indicate that both BAX and Bak, similar to previous reports on human tissues (Oltvai et al., 1993; Krajewski et al., 1994; Kiefer et al., 1995; Krajewski et al., 1996), are expressed at high levels in epithelial cells or tissues containing epithelia in the dog and suggest that both proteins have a role in these organs under physiological conditions. In some epithelia, as for instance enterocytes (BAX) and the urothelium (Bak), a gradient of reactivity paralleling cell differentiation was observed. A possible role of these proteins in the differentiation and/or turnover of these tissues has been suggested (Krajewski et al., 1996; Penault-Llorca et al., 1998; Gao and Wang, 2009). In contrast to some studies with human tissues (Tomková et al., 1998; Batinac et al., 2007), but in agreement with others (Krajewski et al., 1994; Penault-Llorca et al., 1998), no gradient was



observed for BAX in the canine epidermis. Similarly, no gradient was observed for Bak in the canine colon, skin, trachea, and prostate gland, in contrast to descriptions of some human studies (Krajewski et al., 1996; Tomková et al., 1998; Batinac et al., 2007; Duckworth and



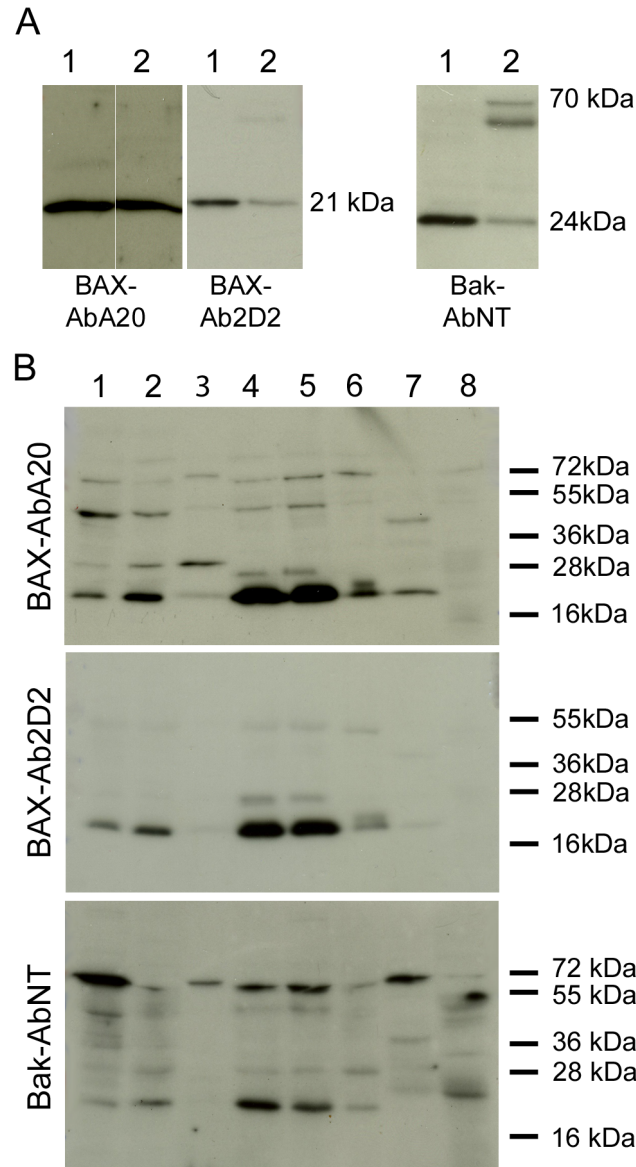

**Fig. 5** Western blot analysis of BAX and Bak expression in canine tissues and cultured keratinocytes

A. Western blots of canine cultured keratinocytes (lane 1) and canine skin (lane 2) with indicated antibodies; all antibodies label a band of expected size (BAX: 21 kDa; Bak: 24 kDa) in all panels; in skin lysate (3rd panel, lane 2) Bak-AbNT additionally labels bands at 50 and 70 kDa; B. Western blot of canine tissues: lane 1: liver; lane 2: kidney; lane 3: spleen; lane 4: tonsil; lane 5: lymph node; lane 6: testis; lane 7: skeletal musculature; lane 8: pancreas. Both anti-BAX antibodies label a specific marked band at 21 kDa (lanes 1, 2, 4, 5, 6, 7) and weak bands at 26 kDa (lanes 4, 5) and 23 kDa (lane 6) interpreted as BAX isoforms; polyclonal BAX-AbA20 weakly labels additional bands at 28, 40 and 70 kDa in some organs. Labelling with Bak-AbNT antibody variably shows two major bands at 24 kDa (corresponding to the expected size of Bak) and 70 kDa. An occasional faint additional band around 50 kDa (1st and 3rd panel) was attributed, at least partially, to the secondary antibody (not shown). All reactions were done using indicated antibodies.



Pritchard, 2009). The ability to demonstrate such gradients may depend upon technical factors such as the antibody concentration. Other possible causes of inter-study differences include differences in antibodies, antigen retrieval and visualization methods.

It is noteworthy in this context that BAX-AbA20 labelling in canine lymph nodes was stronger in the mantle zone than in the germinal centers, as confirmed using whole sections. This contrasts with human and murine reports indicating either a stronger expression in the germinal centers compared to the remaining regions (Krajewski et al., 1994; Penault-Llorca et al., 1998; Agarwal and Naresh, 2002) or no differences between the lymph node compartments (The Human Protein Atlas<sup>1</sup>). The expression of Bak in canine lymph nodes was stronger in germinal centers than in interfollicular regions, similar to some studies with human tissues (Agarwal and Naresh, 2002) but unlike others indicating either predominance of labelling in the mantle zone (Krajewski et al., 1996) or no differences (The Human Protein Atlas<sup>1</sup>). This underlines the importance of species specific studies to establish normal distributions as a basis for interpreting pathological changes in disease.

Knowledge of the expression of apoptotic-related proteins in normal tissues is a prerogative to study their role in disease. Defects in the regulation of apoptosis have been described in various diseases including autoimmune and degenerative disorders, as well as cancer (Elmore, 2007). The expression data for the multidomain pro-apoptotic proteins BAX and Bak, which are essential for intrinsic apoptosis, and the reagents for their detection in canine tissues presented here provide useful tools for future studies of such diseases. For instance, the alteration of the expression of several apoptosis-related proteins including BAX and/or Bak has been implicated in the genesis, progression and resistance to therapy of several cancer types under experimental conditions and in spontaneous disease (Cory et al., 2003; Deng et al., 2007; Olejniczak et al., 2008; Duckworth and Pritchard, 2009). Thus, assessment of the expression of these proteins might be important to characterize the pathogenesis of these diseases and, in future, to inform therapeutic interventions.

Since the use of antibodies raised against heterologous antigens, which is a recurrent situation in studies including companion animals, can be problematic (Keller et al., 2007; Dettwiler et al., 2013) and BAX-Ab2D2 does not cross-react with murine BAX (Hsu and Youle, 1997), all antibodies used here were thoroughly validated. They were formally demonstrated to react with the recombinant canine homologues and to label endogenous levels of protein in a semi-quantitative manner in UV-irradiated keratinocytes. Moreover, substantial differences in the immunohistochemical reactivities between the two anti-BAX antibodies were apparent. BAX-AbA20 and BAX-Ab2D2 bind different N-terminal epitopes

of BAX (within amino acid (aa) 11-30 (first alpha-helix) and aa 3-16, respectively). BAX-AbA20 immunohistochemically labelled both non-irradiated and irradiated cells, while BAX-Ab2D2 only labelled irradiated keratinocytes undergoing apoptosis, as described in non-neoplastic human skin exposed to UV-light (Zuliani et al., 2008).

This study suggested that BAX-Ab2D2 recognizes an epitope accessible immunohistochemically only in the active BAX conformation. Western blot data and the widespread punctate immunohistochemical labelling pattern observed with BAX-Ab2D2 in canine tissues support this notion. However, the real basis of this reactivity is not clear, since in biochemical studies antibodies against the very N-terminal end, such as clone 2D2, bound BAX independently of its conformation (Hsu and Youle, 1997). Intriguingly, Lalier et al. (2011) reported that antibodies targeting a region roughly corresponding to the immunogen of BAX-AbA20 only reacted with active BAX, while in another study both types of antibodies labelled BAX only after staurosporine treatment (Makin et al., 2001). The present findings and those of a previous immunohistochemical study indicate, however, that antibodies such as BAX-AbA20 label total BAX in tissues (Zuliani et al., 2007).

To the best of our knowledge this is the first immunohistochemical analysis of a wide range of tissues using antibodies directed against different conformations of BAX. Interestingly, most organs were negative or very weakly positive for BAX-Ab2D2, although in some cell types (i.e. enterocytes, Leydig's cells), a marked reactivity was observed. This might indicate the presence of activated BAX in these tissues.

We document here the widespread expression of BAX and Bak in normal canine tissues based on immunohistochemical analysis and supported by western blot data of the corresponding tissue extracts. Whereas immunoblot analysis indicated high levels of specificity for BAX-Ab2D2 and BAX-AbA20, there were varying levels of specificity between tissues for Bak-AbNT. Concomitant analysis of skin and keratinocytes indicated presence of a cross-reacting protein outside of the epidermal compartment but pointed to a specific labelling of the epidermis. Thus, although western blot analysis showed Bak protein to be present in all tissues analysed, further investigations are required to unequivocally identify the cell types expressing Bak. Such studies could include either the separate analysis of isolated tissue components or the use of antibodies against different epitopes of Bak or complementary methods such as *in situ* hybridisation. We identified an additional antibody cross-reacting with canine Bak that could not be used due to low affinity (not shown).

Besides its value for antibody validation and for confirming immunohistochemical findings, western blot analysis might also be useful to explain intriguing findings. One of

these was the presence, in maturation stages of spermatids only, of an intranuclear immunohistochemical signal detected using BAX-AbA20. This was the only instance of intranuclear BAX labelling in this study and this finding is in agreement with a previous investigation of human testes (Oldereid et al., 2001). The presence of two distinct bands specific for BAX (at 21 and 23 kDa) in the western blot of canine testicular extracts point to the occurrence of different isoforms of the protein which might have different subcellular localizations in this tissue.

## **Conclusions**

Widespread expression of the pro-apoptotic proteins BAX and Bak was found in canine normal tissues. The immunohistochemical signals were almost exclusively cytoplasmic and were particularly prominent in epithelial cells. In addition, enterocytes and Leydig's cells, as well as scattered lymphocytes were markedly labelled by an antibody likely recognizing the active conformational form of BAX in tissues. The detailed catalogues of the expression of these proteins in canine tissues provided here are usable references for studies investigating apoptosis-related diseases.

## **Conflict of interest statement**

None of the authors of this paper has a financial or personal relationship with other people or organizations that could inappropriately influence or bias the content of the paper. MC received partial financial support through a grant from Bayer HealthCare (Bayer Vital GmbH). Bayer HealthCare (Bayer Vital GmbH) played no role in the study design or in the collection, analysis and interpretation of data, or in the decision to submit the manuscript for publication.

## **Acknowledgements**

We are very grateful to Sabina Wunderlin for excellent technical help. We are indebted to Prof. E.J. Müller and Prof. MM. Suter, University of Berne, Switzerland, for providing the Bskin cell line. The financial support from Bayer HealthCare is kindly acknowledged.

## References

- Agarwal B., Naresh K.H., 2002. Bcl-2 Family of Proteins in indolent B-Cell Non-Hodgkin's Lymphoma: Study of 116 Cases. *American Journal of Hematology* 70, 278-282.
- Batinac T., Zamolo G., Hadzisejdić I., Zauhar G., Brumini G., Ruzić A., Persić V., 2007. Expression of Bcl-2 family proteins in psoriasis. *Croatian Medical Journal* 48, 319-326.
- Cory S., Huang D.C., Adams J.M., 2003. The Bcl-2 family: roles in cell survival and oncogenesis. *Oncogene* 22, 8590-8607.
- Deng J., Carlson N., Takeyama K., Dal Cin P., Shipp M., Letai A., 2007. BH3 profiling identifies three distinct classes of apoptotic blocks to predict response to ABT-737 and conventional chemotherapeutic agents. *Cancer Cell* 12, 171-85.
- Dettwiler M., Croci M., Vaughan L., Guscetti F., 2013. Immunohistochemical expression study of pro-apoptotic BH3-only protein Bad in canine non-neoplastic tissues and canine lymphomas. *Veterinary Pathology*. <http://dx.doi.org/10.1177/0300985813478212>.
- Duckworth C.A., Pritchard D.M., 2009. Suppression of apoptosis, crypt hyperplasia, and altered differentiation in the colonic epithelia of bak-null mice. *Gastroenterology* 136, 943-952.
- Elmore S., 2007. Apoptosis: a review of programmed cell death. *Toxicological Pathology* 35, 495-516.
- Gao C., Wang A.Y., 2009. Significance of increased apoptosis and Bax expression in human small intestinal adenocarcinoma. *Journal of Histochemistry and Cytochemistry* 57, 1139-1148.
- Hsu Y.T., Youle R.J., 1997. Nonionic detergents induce dimerization among members of the Bcl-2 family. *Journal of Biological Chemistry* 272, 13829-13834.
- Keller S.M., Schade B., Rickenbacher A.B., Brugnera E., Wergin M.C., Müller E.J., Suter M.M., Guscetti F., 2007. A comprehensive test system to identify suitable antibodies against p53 for immunohistochemical analysis of canine tissues. *Journal of Comparative Pathology* 137, 59-70.
- Kiefer M.C., Brauer M.J., Powers V.C., Wu J.J., Umansky S.R., Tomei L.D., Barr P.J., 1995. Modulation of apoptosis by the widely distributed Bcl-2 homologue Bak. *Nature* 374, 736-739.
- Knudson C.M., Tung K.S., Tourtellotte W.G., Brown G.A., Korsmeyer S.J., 1995. Bax-deficient mice with lymphoid hyperplasia and male germ cell death. *Science* 270, 96-99.
- Krajewski S., Krajewska M., Shabaik A., Miyashita T., Wang H.G., Reed J.C., 1994. Immunohistochemical determination of in vivo distribution of Bax, a dominant inhibitor of Bcl-2. *American Journal of Pathology* 145, 1323-1336.
- Krajewski S., Krajewska M., Reed J.C., 1996. Immunohistochemical analysis of in vivo patterns of Bak expression, a proapoptotic member of the Bcl-2 protein family. *Cancer research* 56, 2849-2855.
- Lalier L., Cartron P.F., Olivier C., Logé C., Bougras G., Robert J.M., Oliver L., Vallette F.M., 2011. Prostaglandins antagonistically control Bax activation during apoptosis. *Cell Death and Differentiation* 18, 528-537.
- Letai A.G., 2008. Diagnosing and exploiting cancer's addiction to blocks in apoptosis. *Nature Reviews Cancer* 8, 121-132.

- Lindsten T., Ross A.J., King A., Zong W.X., Rathmell J.C., Shiels H.A., Ulrich E., Waymire K.G., Mahar P., Frauwirth K., Chen Y., Wei M., Eng V.M., Adelman D.M., Simon M.C., Ma A., Golden J.A., Evan G., Korsmeyer S.J., MacGregor G.R., Thompson C.B., 2000. The combined functions of proapoptotic Bcl-2 family members bak and bax are essential for normal development of multiple tissues. *Molecular Cell* 6, 1389-1399.
- Makin G.V.J., Corfe B.M., Griffiths G.J., Thistletwaite A., Hickman J.A., Dive C., 2001. Damage-induced Bax N-terminal change, translocation to mitochondria and formation of Bax dimers/complexes occur regardless of cell fate. *The EMBO Journal* 20, 6306-6315.
- Oldereid N.B., Angelis P.D., Wiger R., Clausen O.P., 2001. Expression of Bcl-2 family proteins and spontaneous apoptosis in normal human testis. *Molecular Human Reproduction* 7, 403-408.
- Olejniczak S.H., Hernandez-Ilizaliturri F.J., Clements J.L., Czuczman, 2008. Acquired resistance to rituximab is associated with chemotherapy resistance resulting from decreased Bax and Bak expression. *Clinical Cancer research* 14, 1550-1560.
- Oltvai Z.N., Millman C.L., Korsmeyer S.J., 1993. Bcl-2 heterodimerizes in vivo with a conserved homolog, Bax, that accelerates programmed cell death. *Cell* 74, 609-619.
- Penault-Llorca F., Bouabdallah R., Devillard E., Charton-Bain M.C., Hassoun J., Birg F., Xerri J.L., 1998. Analysis of BAX expression in human tissues using the anti-BAX, 4F11 monoclonal antibody on paraffin sections. *Pathology-Research and Practice* 194, 457-464.
- Tomková H., Fujimoto W., Arata J., 1998. Expression of the bcl-2 homologue bax in normal human skin, psoriasis vulgaris and non-melanoma skin cancers. *European Journal of Dermatology* 8, 256-260.
- Wei M.C., Zong W.X., Cheng E.H., Lindsten T., Panoutsakopoulou V., Ross A.J., Roth K.A., MacGregor G.R., Thompson C.B., Korsmeyer S.J., 2001. Proapoptotic BAX and BAK: A requisite Gateway to Mitochondrial Dysfunction and Death. *Science* 292, 727-730.
- Wimmershoff J., Polkinghorne A., Grest P., Schade B., Marchal T., Keller S.M., Guscetti F., 2010. Immunohistochemical detection of survivin in canine lymphoma. *Journal of Comparative Pathology* 142, 311-322.
- Zuliani T., Obriot H., Tual M., Lachmann-Weber N., Dumas M., Formstecher P., Polakowska R., Ratinaud M.H., 2008. Variable Bax antigenicity is linked to keratinocyte position within epidermal strata and UV-induced apoptosis. *Experimental Dermatology* 17, 125-132.

## Appendix A: Supplemental material

Can also be found at: <http://dx.doi.org/10.1016/j.tvjl.2013.07.029>.

### Immunohistochemical and western blot analysis of keratinocytes collected in a time course after treatment with UV light

Antibodies BAX-AbA20, BAX-Ab2D2 and Bak-AbNT were used to label keratinocytes either untreated or treated with UV (100 mJ) and harvested at 30 min, 4 h, 8 h, 12 h and 24 h after treatment (Fig. S1). The majority of the cells underwent apoptosis and presented extensive immunohistochemical reactivity for cleaved caspase-3 (not shown) within 24 h of treatment. BAX-AbA20 elicited a faint immunohistochemical cytoplasmic punctate to diffuse signal in over 50% of the untreated cells (Fig. S1, first row), while BAX-Ab2D2 elicited no signal in untreated, non-apoptotic cells (Fig. S1, second row). Bak-AbNT showed a cytoplasmic punctate signal in untreated cells (Fig. S1, third row). Intensity of the immunohistochemical signal elicited by BAX-AbA20 appeared to be enhanced after treatment. This enhancement affected a large portion of cells showing morphological signs of apoptotic cell death. Of note, cells in an advanced state of dismantlement, i.e. with marked fragmentation of the nucleus, often were negative (Fig. S1, first row). Cells showing squamous differentiation presented in the controls and early after UV irradiation a faint diffuse cytoplasmic labelling with sometimes a moderate punctate pattern; at 12 h and, more pronounced, at 24 h after irradiation, a large number of these cells showed a much stronger multifocal cytoplasmic granular staining despite absence of morphological signs of cell death. Using BAX-Ab2D2, a strong, granular cytoplasmic signal became visible in treated cells showing morphological signs of apoptosis. The intensity of this signal did not noticeably increase with time, while the number of positive cells increased markedly from a few cells at 30 min to large numbers of cells at 12 h and 24 h. Cells in an advanced state of dismantlement showed only a very faint signal. Most of the cells showing squamous differentiation failed to display a signal. Western blot analysis of cell lysates with antibody BAX-Ab2D2 revealed an increase of the amount of BAX after irradiation (Fig. S1B) in the 2 to 4-fold range after normalizing with  $\beta$ -actin (Fig. S1C). The BAX/ $\beta$ -actin ratio was calculated after scanning and measuring the intensity of each band using the ImageJ program (<http://rsb.info.nih.gov/ij/index.html>).

Using Bak-AbNT, the intensity of the immunohistochemical signal was enhanced after treatment and especially in cells showing morphological signs of apoptotic cell death (Fig. S1A). In contrast, cells in an advanced state of dismantlement were negative. Cells showing squamous differentiation and not undergoing apoptosis showed a faint labelling independent of treatment. In a western blot, after normalizing with  $\beta$ -actin, the relative amount of Bak labelled by Bak-AbNT appeared to be approximately increased by 2-fold in treated cells compared to untreated cells (Fig. S1B and C).



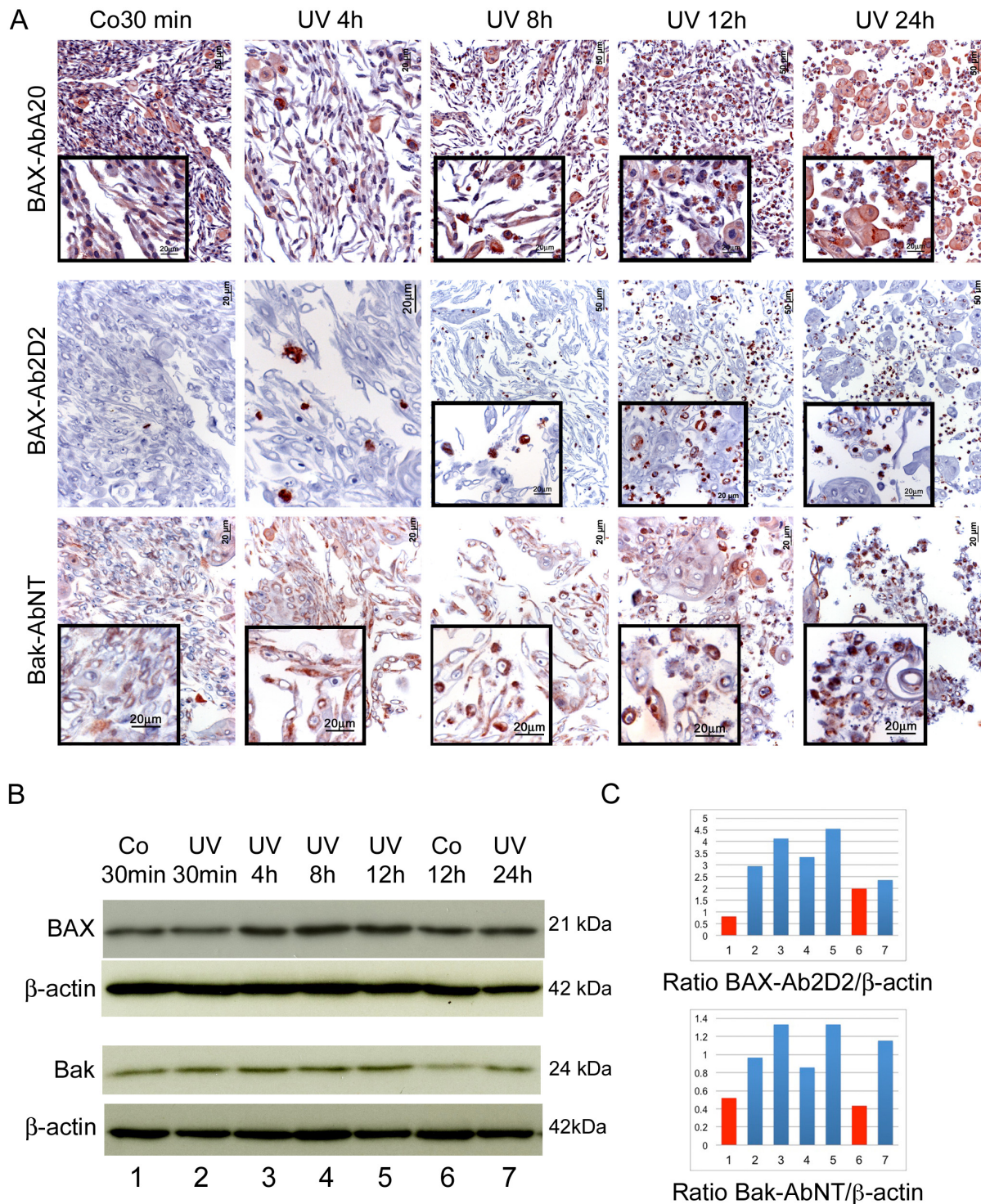

**Fig. S1** Validation of BAX-AbA20, BAX-Ab2D2 and Bak-AbNT antibodies using UV-irradiated canine keratinocytes

A. Immunohistochemistry with indicated antibody of keratinocytes collected at indicated time points after irradiation; Co 30min indicate non-irradiated controls collected at 30 min after irradiation; reactions were done using the indicated antibodies; B. Western blot of lysates of keratinocytes collected at indicated time points after UV irradiation reacted with BAX-Ab2D2, Bak-AbNT and for beta-actin; Co indicate non-irradiated controls collected at indicated time points; C. Ratios of the density of the bands for BAX respectively Bak and beta-actin shown in B (same numbering); values of controls are indicated in red.





## **Danksagung**

Ich möchte mich besonders herzlich bei Prof. Franco Guscetti bedanken, der mir die Gelegenheit zur Anfertigung dieser so vielfältigen und spannenden Dissertation gegeben hat. Ausserdem bedanke ich mich für die gute Betreuung und Hilfe bei dieser Arbeit. Grazie mille!

Mein besonderer herzlicher Dank gilt auch an Prof. Andreas Pospischil, dem früheren Direktor des Institutes für seine Unterstützung bei dieser Arbeit und während meiner gesamten Zeit in der Pathologie.

Des weiteren möchte ich Prof. Lloyd Vaughan für seine oft auch spontane Hilfe im Labor herzlich danken.

Auch Martina Dettwiler danke ich sehr herzlich für die Unterstützung im Labor.

Vielen Dank an Sabina Wunderlin, ebenfalls für ihre Hilfe im Labor, bei der Immunhistochemie und besonders für die super schönen Leerschnitte von den TMAs.

Zum Schluss danke ich auch noch sehr herzlich meinen Eltern, meinem Bruder und meinem Freund Alex, die immer für mich da sind und mich immer unterstützt haben!



## Curriculum Vitae

Name, Vorname: Croci, Martina

Geburtsdatum: 31.1.1982

Geburtsort: Mendrisio

Nationalität: Schweiz

Heimatort: Mendrisio

9/1988 – 6/1993 Scuola elementare Mendrisio, Tessin, Schweiz

9/1993 – 6/1998 Scuola media Mendrisio/Scuola media Elvetico Lugano,  
Tessin, Schweiz

9/1998 - 7/2003 Liceo cantonale Lugano 1 (Schwerpunkt Biologie-Chemie),  
Tessin, Schweiz

7/2003 Matura, Liceo cantonale Lugano 1, Tessin, Schweiz

10/2003 - 10/2008 Studium, Veterinärmedizin, Universität Zürich, Schweiz

20/10/2008 Eidgenössisches Diplom Veterinärmedizin, Universität  
Zürich, Schweiz

1/2009 - 7/2013 Anfertigung der Dissertation  
unter Leitung von Prof. Dr. med. vet. Franco Guscetti  
am Institut für Veterinärpathologie Zürich der Vetsuisse  
Fakultät Zürich

Direktorin Prof. Dr. med. vet. Anja Kipar