



## **The effects of hard and soft tissue grafting and individualization of healing abutments at immediate implants: an experimental study in dogs**

Thoma, Daniel S ; Jung, Ui-Won ; Gil, Alfonso ; Kim, Myong Ji ; Paeng, Kyeong-Won ; Jung, Ronald E ; Fickl, Stefan

**Abstract:** Purpose To evaluate the effects of intra-alveolar socket grafting, subepithelial connective tissue grafts, and individualized abutments on peri-implant hard and soft tissue outcomes following immediate implant placement. **Methods** This randomized experimental study employed 5 mongrel dogs, with 4 sites per dog (total of 20 sites). The mesial roots of P3 and P4 were extracted in each hemimandible and immediate dental implants were placed. Each site was randomly assigned to 1 of 4 different treatment groups: standardized healing abutment (control group), alloplastic bone substitute material (BSS) + standardized healing abutment (SA group), BSS + individualized healing abutment (IA group), and BSS + individualized healing abutment + a subepithelial connective tissue graft (IAG group). Clinical, histological, and profilometric analyses were performed. The intergroup differences were calculated using the Bonferroni test, setting statistical significance at  $<0.05$ . **Results** Clinically, the control and SA groups demonstrated a coronal shift in the buccal height of the mucosa ( $0.88 \pm 0.48$  mm and  $0.37 \pm 1.1$  mm, respectively). The IA and IAG groups exhibited an apical shift of the mucosa ( $-0.7 \pm 1.15$  mm and  $-1.1 \pm 0.96$  mm, respectively). Histologically, the SA and control groups demonstrated marginal mucosa heights of  $4.1 \pm 0.28$  mm and  $4.0 \pm 0.53$  mm relative to the implant shoulder, respectively. The IA and IAG groups, in contrast, only showed a height of 2.6 mm. In addition, the height of the mucosa in relation to the most coronal buccal bone crest or bone substitute particles was not significantly different among the groups. Volumetrically, the IA group ( $-0.73 \pm 0.46$  mm) lost less volume on the buccal side than the control ( $-0.93 \pm 0.44$  mm), SA ( $-0.97 \pm 0.73$  mm), and IAG ( $-0.88 \pm 0.45$  mm) groups. **Conclusions** The control group demonstrated the most favorable change of height of the margo mucosae and the largest dimensions of the peri-implant soft tissues. However, the addition of a bone substitute material and an individualized healing abutment resulted in slightly better preservation of the peri-implant soft tissue contour.

DOI: <https://doi.org/10.5051/jpis.2019.49.3.171>

Posted at the Zurich Open Repository and Archive, University of Zurich

ZORA URL: <https://doi.org/10.5167/uzh-176101>

Journal Article

Published Version



The following work is licensed under a Creative Commons: Attribution-NonCommercial 4.0 International (CC BY-NC 4.0) License.

Originally published at:

Thoma, Daniel S; Jung, Ui-Won; Gil, Alfonso; Kim, Myong Ji; Paeng, Kyeong-Won; Jung, Ronald E; Fickl, Stefan (2019). The effects of hard and soft tissue grafting and individualization of healing abutments at immediate implants: an experimental study in dogs. *Journal of Periodontal Implant Science*, 49(3):171-184.  
DOI: <https://doi.org/10.5051/jpis.2019.49.3.171>

Research Article  
Implant Science



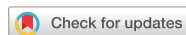

# The effects of hard and soft tissue grafting and individualization of healing abutments at immediate implants: an experimental study in dogs

Daniel S. Thoma <sup>1</sup>, Ui-Won Jung <sup>2,\*</sup>, Alfonso Gil<sup>1</sup>, Myong Ji Kim <sup>2</sup>, Kyeong-Won Paeng <sup>2</sup>, Ronald E. Jung <sup>1</sup>, Stefan Fickl<sup>3</sup>

<sup>1</sup>Clinic of Fixed and Removable Prosthodontics and Dental Material Science, University of Zurich, Zürich, Switzerland

<sup>2</sup>Department of Periodontology, Research Institute for Periodontal Regeneration, Yonsei University College of Dentistry, Seoul, Korea

<sup>3</sup>Department of Periodontology, Julius-Maximilians-University of Würzburg, Würzburg, Germany

OPEN ACCESS

Received: Mar 4, 2019

Revised: Apr 16, 2019

Accepted: May 21, 2019

\*Correspondence:

Ui-Won Jung

Department of Periodontology, Research Institute for Periodontal Regeneration, Yonsei University College of Dentistry, 50-1 Yonsei-ro, Seodaemun-gu, Seoul 03722, Korea.

E-mail: DRJEW@yuhs.ac

Tel: +82-2-2228-3185

Fax: +82-2-392-0398

Copyright © 2019. Korean Academy of Periodontology

This is an Open Access article distributed under the terms of the Creative Commons Attribution Non-Commercial License (<https://creativecommons.org/licenses/by-nc/4.0/>).

ORCID iDs

Daniel S. Thoma   
<https://orcid.org/0000-0002-1764-7447>

Ui-Won Jung   
<https://orcid.org/0000-0001-6371-4172>

Myong Ji Kim   
<https://orcid.org/0000-0001-7254-1883>

Kyeong-Won Paeng   
<https://orcid.org/0000-0001-7262-7345>

Ronald E. Jung   
<https://orcid.org/0000-0003-2055-1320>

## ABSTRACT

**Purpose:** To evaluate the effects of intra-alveolar socket grafting, subepithelial connective tissue grafts, and individualized abutments on peri-implant hard and soft tissue outcomes following immediate implant placement.

**Methods:** This randomized experimental study employed 5 mongrel dogs, with 4 sites per dog (total of 20 sites). The mesial roots of P3 and P4 were extracted in each hemimandible and immediate dental implants were placed. Each site was randomly assigned to 1 of 4 different treatment groups: standardized healing abutment (control group), alloplastic bone substitute material (BSS) + standardized healing abutment (SA group), BSS + individualized healing abutment (IA group), and BSS + individualized healing abutment + a subepithelial connective tissue graft (IAG group). Clinical, histological, and profilometric analyses were performed. The intergroup differences were calculated using the Bonferroni test, setting statistical significance at  $P < 0.05$ .

**Results:** Clinically, the control and SA groups demonstrated a coronal shift in the buccal height of the mucosa ( $0.88 \pm 0.48$  mm and  $0.37 \pm 1.1$  mm, respectively). The IA and IAG groups exhibited an apical shift of the mucosa ( $-0.7 \pm 1.15$  mm and  $-1.1 \pm 0.96$  mm, respectively). Histologically, the SA and control groups demonstrated marginal mucosa heights of  $4.1 \pm 0.28$  mm and  $4.0 \pm 0.53$  mm relative to the implant shoulder, respectively. The IA and IAG groups, in contrast, only showed a height of 2.6 mm. In addition, the height of the mucosa in relation to the most coronal buccal bone crest or bone substitute particles was not significantly different among the groups. Volumetrically, the IA group ( $-0.73 \pm 0.46$  mm) lost less volume on the buccal side than the control ( $-0.93 \pm 0.44$  mm), SA ( $-0.97 \pm 0.73$  mm), and IAG ( $-0.88 \pm 0.45$  mm) groups.

**Conclusions:** The control group demonstrated the most favorable change of height of the margo mucosae and the largest dimensions of the peri-implant soft tissues. However, the addition of a bone substitute material and an individualized healing abutment resulted in slightly better preservation of the peri-implant soft tissue contour.

**Keywords:** Connective tissue graft; Immediate implants; Individualized healing abutment; Socket grafting

#### Author Contributions

Conceptualization: Daniel S. Thoma; Formal analysis: Alfonso Gil; Investigation: Myong Ji Kim, Kyeong-Won Paeng; Methodology: Ui-Won Jung; Project administration: Ronald Jung, Stefan Fickl; Writing - original draft: Daniel S. Thoma; Writing-original draft: Daniel S. Thoma, Alfonso Gil.

#### Conflict of Interest

No potential conflict of interest relevant to this article was reported.

## INTRODUCTION

Immediate implant placement after tooth extraction has been shown to yield implant survival rates similar to those of delayed implant placement [1,2], and immediate replacement has been reported to be convenient for the patient because it shortens the treatment time [3]. Although the timing of implant placement does not itself necessarily affect the implant survival rate, other parameters appear to be more clinically relevant in the decision-making process regarding the choice of a specific time-point for implant placement. Among those factors, the preservation of hard and soft tissues—with implications for esthetic outcomes—can be affected by the timing of implant placement [4,5].

Contour changes, as a consequence of resorption and remodeling processes at the extraction site following tooth extraction and immediate implant placement, predominantly result in (partial) loss of the buccal bone wall [6,7] and the frequent development of buccal mucosal dehiscence [8].

Various therapeutic concepts have been developed to minimize the above-mentioned changes following immediate implant placement, including hard tissue grafting, soft tissue grafting, and immediate provisionalization [9].

Most commonly, the gap between the facial bone wall and the implant is grafted with a bone substitute material. This approach has been demonstrated to decrease the buccolingual resorption rate of the bone [10,11], thereby providing tissue stability. The use of a connective tissue graft in conjunction with an immediately placed implant can further support tissue stability, leading to a more stable marginal mucosal level and less recession [12-14]. It has also been speculated (and, to some extent, proven) that immediate provisionalization supports the peri-implant soft tissues in a beneficial way by yielding higher soft tissue thickness and height, as well as stable papillae levels [15-17].

Limited data are currently available on the additional benefits of hard tissue grafting, soft tissue grafting, and/or immediate provisionalization for peri-implant tissue stability at immediate implant sites.

The aim of the present study was therefore to evaluate the effects of intra-alveolar socket grafting, subepithelial connective tissue grafting, and individualized abutments on peri-implant hard and soft tissue outcomes following immediate implant placement.

## MATERIALS AND METHODS

This study was designed as a randomized experimental study employing 5 mongrel dogs, and was approved by the local ethics committee (2017-0332). The study was performed at Yonsei University, Seoul, Korea, according to the local guidelines of animal keeping. The data analysis was performed at the Clinic for Fixed and Removable Prosthodontics and Dental Material Science at the University of Zurich. Prior to the beginning of the study, the experimental protocol (performed according to the ARRIVE—Animal research: reporting in vivo experiments—guidelines [18]) was approved by the local ethics committee.

### Surgical procedures

All surgical procedures were performed under local anesthesia in an operating room. On the day of surgery, the dogs were premedicated with cefazolin (20 mg/kg, intravenous) and meloxicam (1 mg/kg, subcutaneous). Subsequently, general anesthesia was induced by injection of Zoletil (5 mg/kg, intravenous) and Rompun (2 mg/kg, intravenous). Isoflurane (1.5%–2%) and O<sub>2</sub> (100%) were used as inhaled anesthetics. The animals were routinely monitored and further analgesia was given if necessary within the first days following all surgical procedures.

### Extractions

After disinfection of the surgical site with 0.2% chlorhexidine solution (Hexamedine; Bukwang Pharmaceutical, Seoul, Korea), local anesthetics (lidocaine HCl [2%] with epinephrine [1:100,000]; Huons, Seongnam, Korea) were administered by infiltration at the respective buccal and lingual sites. On both sides of the mandible, the mesial roots of P3 and P4 were extracted. Root canal treatment was performed for the distal roots of P3 and P4.

### Implant placement

Immediate 2-piece dental implants (Neobiotech, Seoul, Korea) were placed slightly lingually of the center of the extraction socket, without raising a flap and with the implant shoulder (IS) placed flush with the lingual bone crest (IBC). The horizontal and vertical position of the implant was recorded. Subsequently, the following 4 treatment modalities were randomly applied to the 4 sites in the lower jaw (mesial roots of P3 and P4 on both sides):

- Standardized healing abutment: control group
- Alloplastic bone substitute material (BSS) + standardized healing abutment: SA group
- BSS + individualized healing abutment: IA group
- BSS + subepithelial connective tissue graft (SCTG) + individualized healing abutment: IAG group

In the control group, a standardized healing abutment was connected to the implant. In the SA, IA, and IAG groups, an alloplastic bone substitute material (polylactic-co-glycolic acid-coated biphasic calcium phosphate particles consisting of 60% hydroxyapatite [HA] and 40% beta-tricalcium phosphate [ $\beta$ -TCP]) (GUIDOR *easy-graft* CRYSTAL; Sunstar Suisse SA, Etoy, Switzerland), was applied to fill the intra-alveolar bone defect between the walls of the extraction site and the implant. In the SA group, a standardized healing abutment was placed. In the IA and IAG groups, an individualized healing abutment was positioned. The healing abutment was modified to create an optimal emergence profile mimicking that of a natural tooth using flowable composite. The buccal height of the individualized healing abutment was slightly higher than the margo mucosae (MM). In the IAG group, an SCTG was harvested from the palate and placed on the buccal side of the implant site. For that purpose, a split-thickness flap was prepared on the buccal side of the extraction socket. Sutures were used to stabilize the graft. In all groups, the implants were left to heal transmucosally. Sutures were removed 7–10 days later.

### Sacrifice

Following a healing period of 4 months, all dogs were painlessly sacrificed using an overdose of pentobarbital. The implants and surrounding soft tissues were macroscopically inspected. Local inflammation, necrosis, hemorrhage, dehiscence, or the presence of any other lesion was recorded. Following dissection, the 2 hemimandibles were block-resected and fixed by immersion in 10% formaldehyde in phosphate buffer at pH 7.

### Clinical measurements

Clinical measurements were recorded in millimeters with a caliper after immediate implant placement and after sacrifice. These measurements included the distance from the top of the healing abutment to the buccal and lingual MM post-implant placement and at sacrifice. Moreover, the change in the distance between those 2 time-points was calculated and recorded as the primary outcome (Figure 1).

### Histological preparation

X-rays were taken of each site in order to accurately determine the cutting planes. The 20 sites (4 per animal) were fixed in buffered 4% formaldehyde solution, followed by dehydration, and embedded in a methyl methacrylate solution (Sigma-Aldrich M55909-1L).

The tissue blocks were cut into 200- $\mu$ m-thick sections using a diamond band saw (Exakt Apparatebau, Norderstedt, Germany). The sections were ground and polished to a thickness of 60–80  $\mu$ m. All the sections were stained with Van Gieson Elastica (VG-El).



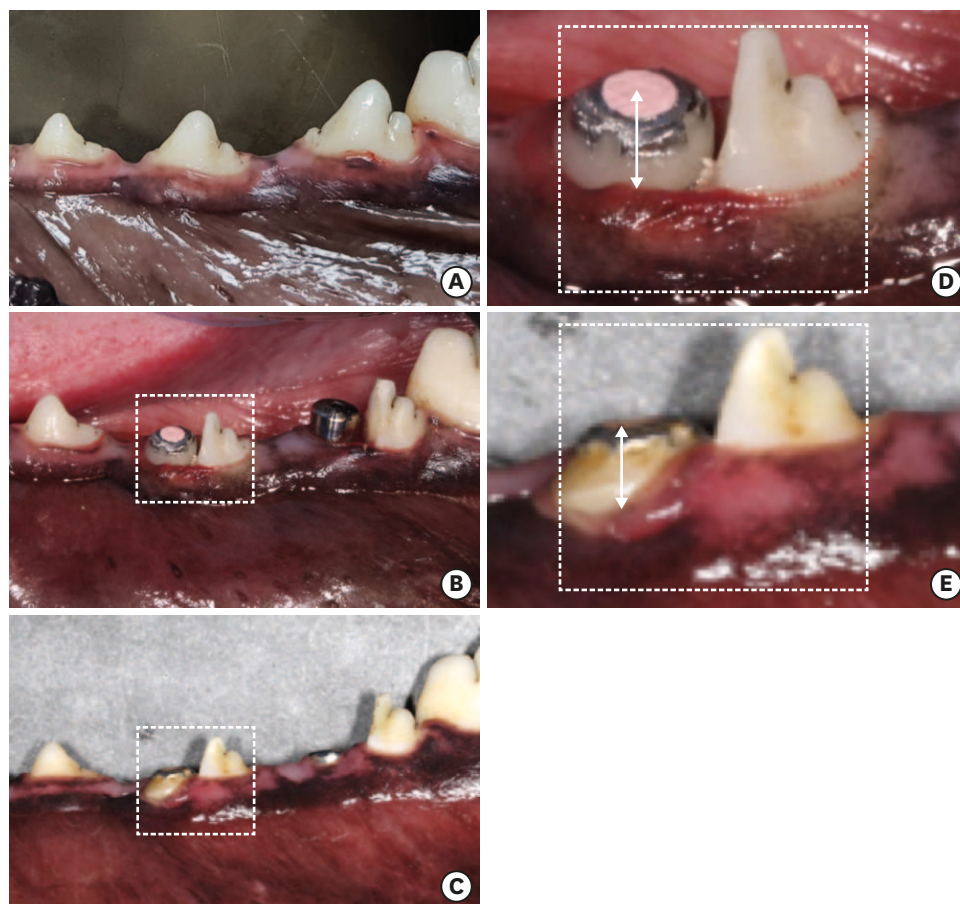

**Figure 1.** Clinical case from the IA and SA treatment groups at (A) baseline (before tooth extraction), (B) post-implant placement, and at (C) sacrifice. The dashed-line rectangle shows the P3 site corresponding to group IA at (D) post-implant placement and (E) sacrifice. The line with arrows shows the distance from the top of the healing abutment to the margo mucosae on the buccal side of the implant.



### Histomorphometric analyses

For the histomorphometric analyses, digital images were evaluated using Leica Application Suite (LAS) version 4.3 (Leica Mikrosysteme, Wetzlar, Germany) and for the first round of image processing, Photoshop CS6 was used (Adobe Inc., San Jose, CA, USA). All images were photographed with a Leica DM6000 B microscope (Leica Mikrosysteme, Wetzlar, Germany) and a Leica DFC 450 digital camera (Leica Mikrosysteme, Wetzlar, Germany). The digital software used to make the histological linear measurements was the LAS version 4.3 Interactive Measurement Module (Leica Mikrosysteme). All measurements were performed by 2 blinded examiners, and thereafter compared and discussed to establish a consensus.

The following histomorphometric landmarks were identified at sacrifice (Figure 2):

- First bone-to-implant contact (fBIC) on the buccal side (Figure 2A)
- Buccal bone crest (BBC) or the most coronal location of bone substitute particles on the buccal side (Figure 2B)
- IS on the buccal side (Figure 2C)
- Most coronal level of the MM on the buccal side (Figure 2D)
- LBC (Figure 2E)

The following distances were calculated on the buccal side of the implant at sacrifice: height from the margo mucosae to the implant shoulder (MM-IS), height from the margo mucosae to the first bone-to-implant contact (MM-fBIC), height from the margo mucosae to the buccal bone crest (MM-bBC) or the most coronal location of bone substitute particles on the buccal side, and height from the margo mucosae to the lingual bone crest (MM-LBC). All these measurements were recorded in millimeters.

### Profilometric analysis

Prior to tooth extraction, following implant placement, and at sacrifice, digital impressions of the implant sites and the 2 neighboring teeth were made. The profilometric analysis was performed by superimposing the surface scans of the 3 time-points and analyzing the



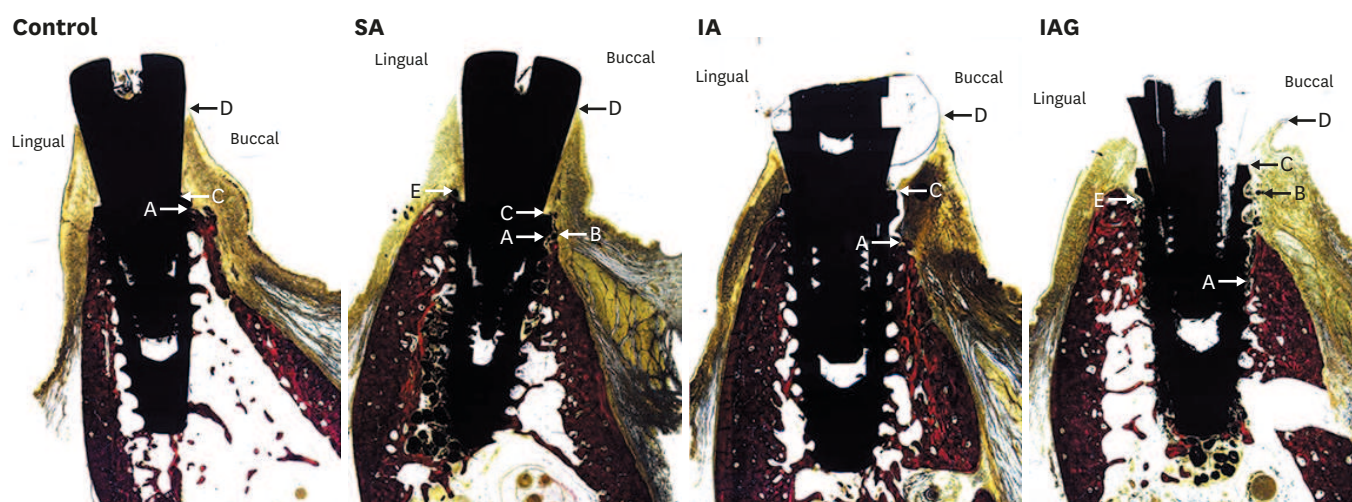

**Figure 2.** Histological slides of all 4 groups (control, SA, IA, and IAG) at sacrifice. (A) The first bone-to-implant contact on the buccal side. (B) The buccal bone crest or the most coronal location of bone substitute particles. (C) The implant shoulder on the buccal side. (D) The most coronal level of the margo mucosae on the buccal side. (E) The lingual bone crest.

SA: alloplastic bone substitute material + standardized healing abutment, IA: alloplastic bone substitute material + individualized healing abutment, IAG: alloplastic bone substitute material + individualized healing abutment + a subepithelial connective tissue graft.

volumetric and contour changes of the peri-implant tissues. This was carried out through digital software (SMOP, Swissmeda AG, Baar, Switzerland) at the University of Zurich.

The following measurements were made at the buccal aspect of the implant sites: volumetric changes from baseline (before tooth extraction; B) to post-implant placement (B-pIP), from baseline to sacrifice (B-S), and from post-implant placement to sacrifice (pIP-S). These volumetric changes were calculated by defining a rectangular region measuring 3 mm in width and 1 mm in height at the level of the soft tissue margin of the superimposed scans. The digital software was able to calculate an average of the multiple thicknesses between both scans in this rectangular area at different time-points, and recorded it in millimeters (Figure 3).

Horizontal changes at the level of the MM, and at 1 mm and at 3 mm below the MM from baseline (prior to extraction) to sacrifice were calculated.

### Statistical analysis

Continuous variables were described using mean values, standard deviations, median values, and quartiles.

Intergroup differences were analyzed by nonparametric mixed models, and in case of a significant result, multiple pairwise comparisons of the groups were made using the Bonferroni correction. However, because of the small sample size, the power of the pairwise comparisons was quite low. *P* values <0.05 were considered to indicate statistical significance. Intragroup differences (showing time effects) could not be statistically analyzed due to the limited number of dogs (5).



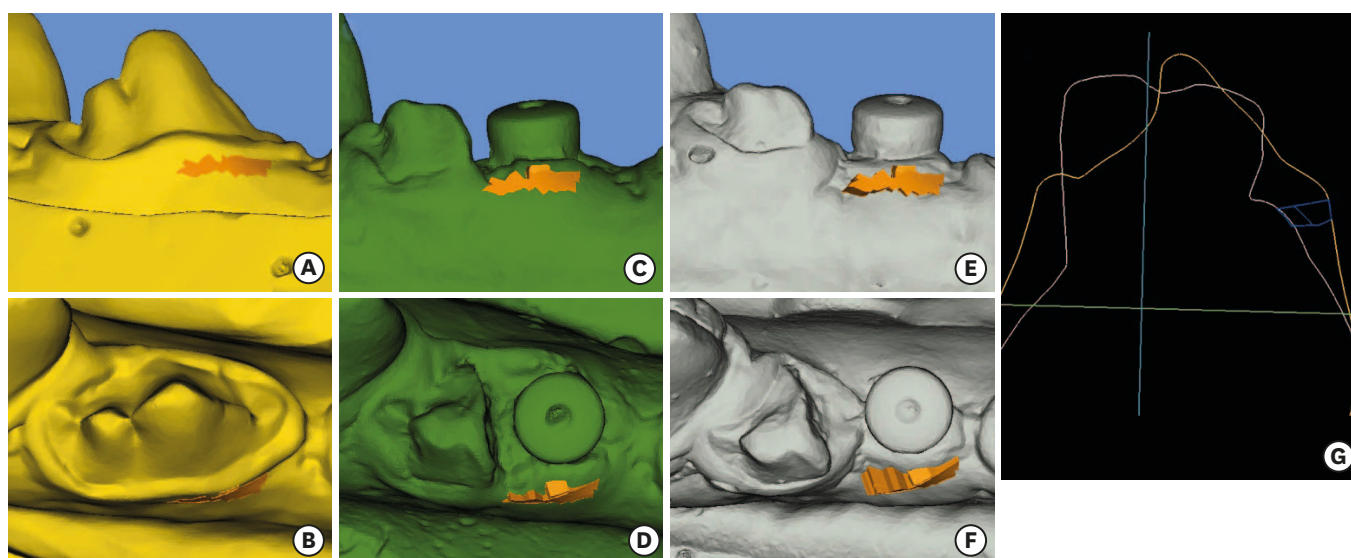

**Figure 3.** Digital analysis of surface scans at (A, B) baseline, (C, D) post-implant placement, and (E, F) sacrifice at an implant site from the control group. The orange rectangle corresponds to the area of interest, measuring the overall volume change defined in that region. (G) The volume of interest in a sagittal 2-dimensional cut between baseline and sacrifice.



## RESULTS

All animals remained healthy during the study period, and no wound healing complications or local infections were observed. Nonetheless, 1 implant failed in dog #2, and 3 implants failed in dog #5 (all during the early healing period).

### Clinical outcomes

All clinical measurements are reported in Table 1 at baseline (before tooth extraction), post-implant placement, and at the time of sacrifice.

The primary outcome was the mean change of the level of the buccal MM in relation to the healing abutment from post-implant placement to sacrifice. The level of the buccal MM in the control group showed a coronal shift of  $0.88 \pm 0.48$  mm. This was followed by the SA group, with a coronal shift of  $0.37 \pm 1.11$  mm. The IA group exhibited an apical shift of the mucosa of  $-0.7 \pm 1.15$  mm, whereas the IAG group had the greatest apical shift, amounting to  $-1.1 \pm 0.96$  mm. The intergroup differences were not significant ( $P=0.213$ ) (Figure 4).

### Histomorphometric outcomes

All histomorphometric data were obtained at sacrifice and are displayed in Table 2. An illustrative image of the histological analysis is presented in Figure 5.

**Table 1.** Clinical measurements of the treatment groups

Clinical measurements	Control	SA	IA	IAG
HA-bMM distance at pIP (mm)	$2.8 \pm 0.27$	$2.6 \pm 0.65$	$1.5 \pm 0.70$	$0.8 \pm 0.75$
HA-bMM distance at S (mm)	$1.8 \pm 0.50$	$2.1 \pm 0.63$	$2.2 \pm 0.67$	$1.9 \pm 0.65$
Change of bMM from pIP to S (mm)	$0.88 \pm 0.48$	$0.37 \pm 1.1$	$-0.7 \pm 1.15$	$-1.1 \pm 0.96$
HA-lMM distance at pIP (mm)	$3 \pm 0.61$	$3.1 \pm 0.64$	$1.3 \pm 0.97$	$0.9 \pm 0.54$
HA-lMM distance at S (mm)	$1.75 \pm 0.5$	$2.37 \pm 0.47$	$2 \pm 0.79$	$1.6 \pm 0.74$
Change of lMM from pIP to S (mm)	$1 \pm 0.4$	$0.62 \pm 0.47$	$-0.7 \pm 0.83$	$-0.7 \pm 1.25$

SA: alloplastic bone substitute material + standardized healing abutment, IA: alloplastic bone substitute material + individualized healing abutment, IAG: alloplastic bone substitute material + individualized healing abutment + a subepithelial connective tissue graft, HA-bMM: distance from the top of the healing abutment to the buccal margo mucosae, bMM: buccal margo mucosae, pIP: post-implant placement, S: sacrifice, HA-lMM: distance from the top of the healing abutment to the lingual margin mucosae, lMM: lingual margo mucosae.



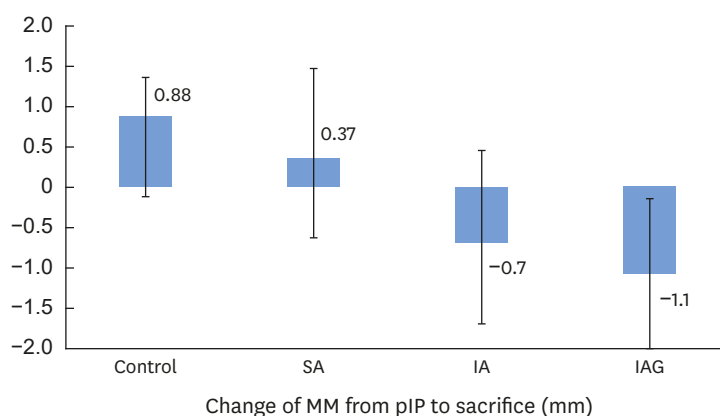

**Figure 4.** Mean clinical changes of the level of the buccal MM in relation to the healing abutment from pIP to sacrifice in all 4 treatment groups.

SA: alloplastic bone substitute material + standardized healing abutment, IA: alloplastic bone substitute material + individualized healing abutment, IAG: alloplastic bone substitute material + individualized healing abutment + a subepithelial connective tissue graft, MM: margo mucosae, pIP: post-implant placement.

**Table 2.** Histological measurements in the different treatment groups

Histological measurements	Control	SA	IA	IAG
MM-IS height (mm)	4.0±0.5	4.1±0.3	2.6±0.0	2.6±0.6
MM-fBIC height (mm)	4.1±0.7	5.1±0.3	4.3±0.8	4.9±0.9
MM-bBC height (mm)	4.0±0.4	4.2±0.6	4.0±0.4	4.2±1.0
MM-IBC height (mm)	3.9±0.7	4.5±0.6	3.6±0.5	3.8±1.0
M-IS thickness (mm)	2.4±1.1	2.8±0.7	2.6±0.6	2.5±0.6
M-1IS thickness (mm)	2.3±1.0	2.3±0.9	1.71±0.7	1.8±1.0
M-IBC thickness (mm)	2.2±0.3	2.1±0.7	3.0±0.6	3.0±0.7

SA: alloplastic bone substitute material + standardized healing abutment, IA: alloplastic bone substitute material + individualized healing abutment, IAG: alloplastic bone substitute material + individualized healing abutment + a subepithelial connective tissue graft, MM-IS: height from the margo mucosae to the implant shoulder, MM-fBIC: height from the margo mucosae to the first bone-to-implant contact, MM-bBC: height from the margo mucosae to the buccal bone crest or the most coronal location of bone substitute particles on the buccal side, MM-IBC: height from the margo mucosae to the lingual bone crest, M-IS: thickness of the mucosa at the level of the implant shoulder, M-1IS: thickness of the mucosa at 1 mm below the implant shoulder, M-IBC: thickness of the mucosa at the level of the lingual bone crest.



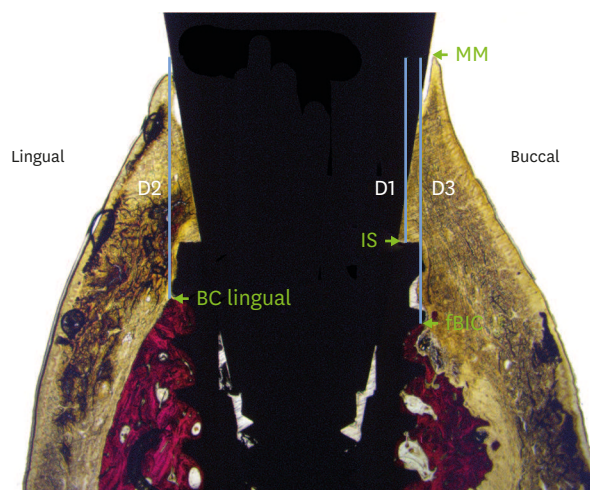

**Figure 5.** Histological slide with vertical measurements.

MM: margo mucosae, IS: implant shoulder, BC lingual: bone crest lingual, fBIC: first bone-to-implant contact, D1: distance from MM to IS, D2: distance from MM to BC lingual, D3: distance from MM to fBIC.

The mean distance from the MM-bBC or the most coronal location of bone substitute particles (MM-bBC) was greatest in the SA group (4.2±0.58 mm), followed by the IAG (4.2±0.96 mm) and IA (4.0±0.37 mm) groups. The control group had the least distance (4.0±0.37 mm). The intergroup differences were not significant ( $P=0.787$ ) (Figure 6).

The mean distance from the margo mucosae to the implant shoulder (MM-IS) on the buccal side was greatest in the SA group (4.1±0.28 mm), followed by the control group (4.0±0.50 mm) and the IA group (2.6±0.04 mm). The IAG group had the least height (2.6±0.62 mm). The intergroup differences were statistically significant ( $P<0.001$ ).

The mean distance from the margo mucosae to the first bone-to-implant contact (MM-fBIC) on the buccal side was greatest in the SA group (5.1±0.30mm), followed by the IAG (4.9±0.92 mm) and IA (4.3±0.79 mm) groups. The shortest distance was measured in the control group (4.1±0.67 mm). The intergroup differences were not significant ( $P=0.166$ ).



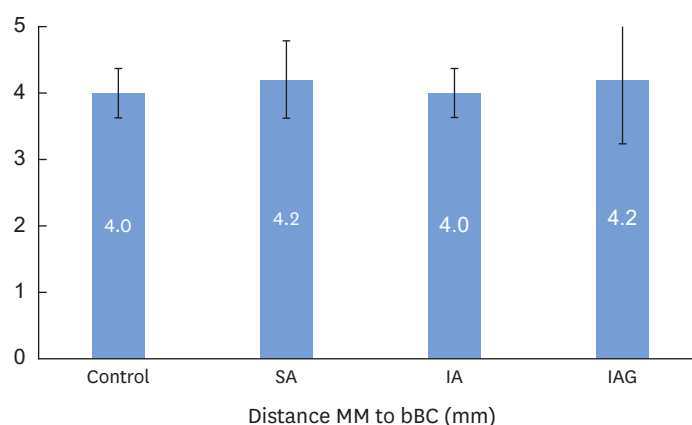

**Figure 6.** Mean histological distance from the MM to the BBC or the most coronal location of bone substitute particles at sacrifice in all 4 treatment groups. SA: alloplastic bone substitute material + standardized healing abutment, IA: alloplastic bone substitute material + individualized healing abutment, IAG: alloplastic bone substitute material + individualized healing abutment + a subepithelial connective tissue graft, MM: margo mucosae, BBC: buccal bone crest.

### Profilometric measurements

All profilometric data are shown in Table 3. The mean volume change from baseline (prior to tooth extraction) to post-implant placement was greatest in the IAG group, with a gain of  $0.40 \pm 0.51$  mm. The remaining groups demonstrated a decrease in volume of  $-0.03 \pm 0.26$  mm (IA group),  $-0.21 \pm 0.22$  mm (SA group) and  $-0.28 \pm 0.17$  mm (control group). The intergroup differences were not significant ( $P=0.209$ ).

A loss of volume from post-implant placement to sacrifice was found in all groups, and was greatest in the IAG group ( $-1.3 \pm 0.94$  mm), followed by the SA ( $-0.76 \pm 0.62$  mm), IA ( $-0.70 \pm 0.28$  mm) and control ( $-0.65 \pm 0.46$  mm) groups. The intergroup differences were not significant ( $P=0.089$ ).

An overall loss of volume from baseline to sacrifice was found in all groups, with calculated mean values of  $-0.97 \pm 0.73$  mm (SA),  $-0.93 \pm 0.44$  mm (control),  $-0.88 \pm 0.45$  mm (IAG), and  $-0.73 \pm 0.46$  mm (IA). The intergroup differences were not significant ( $P=0.855$ ) (Figure 7).

**Table 3.** Profilometric measurements in the treatment groups

Profilometric measurements	Control	SA	IA	IAG
Volume change B-pIP	$-0.28 \pm 0.17$	$-0.21 \pm 0.22$	$-0.03 \pm 0.26$	$0.40 \pm 0.51$
Volume change pIP-S	$-0.65 \pm 0.46$	$-0.76 \pm 0.62$	$-0.70 \pm 0.28$	$-1.3 \pm 0.94$
Volume change B-S	$-0.93 \pm 0.44$	$-0.97 \pm 0.73$	$-0.73 \pm 0.46$	$-0.88 \pm 0.45$
Thick MM B-S	$-1.6 \pm 0.74$	$-1.0 \pm 1.68$	$-1.16 \pm 0.60$	$-1.8 \pm 0.60$
Thick 1MM B-S	$-1.28 \pm 0.62$	$-1.12 \pm 0.29$	$-0.8 \pm 0.47$	$-1.26 \pm 0.53$
Thick 3MM B-S	$-0.86 \pm 0.48$	$-0.33 \pm 0.57$	$-0.26 \pm 0.31$	$0.22 \pm 0.11$

SA: alloplastic bone substitute material + standardized healing abutment, IA: alloplastic bone substitute material + individualized healing abutment, IAG: alloplastic bone substitute material + individualized healing abutment + a subepithelial connective tissue graft, volume change B-pIP: overall volume change from baseline (before tooth extraction) to post-implant placement at the buccal aspect of the implant sites, volume change pIP-S: overall volume change from post-implant placement to sacrifice at the buccal aspect of the implant sites, volume change B-S: overall volume change from baseline to sacrifice at the buccal aspect of the implant sites, thick MM B-S: thickness change at the level of the margo mucosae from baseline to sacrifice at the buccal aspect of the implant sites, thick 1MM B-S: thickness change at 1 mm below the margo mucosae from baseline to sacrifice at the buccal aspect of the implant sites, thick 3MM B-S: thickness change 3 mm below the margo mucosae from baseline to sacrifice at the buccal aspect of the implant sites.



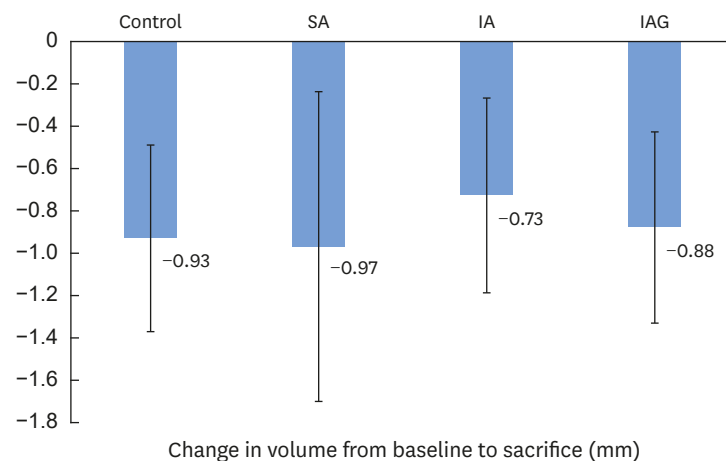

**Figure 7.** Mean volume change between baseline and sacrifice in all 4 treatment groups.

SA: alloplastic bone substitute material + standardized healing abutment, IA: alloplastic bone substitute material + individualized healing abutment, IAG: alloplastic bone substitute material + individualized healing abutment + a subepithelial connective tissue graft.

The mean horizontal change at the level of the margo mucosae from baseline to sacrifice was greatest in the IAG group, with a loss of  $-1.8 \pm 0.60$  mm. This was followed by the control group, with a loss of  $-1.6 \pm 0.74$  mm. The SA group had the least loss of thickness, with  $-1.0 \pm 1.68$  mm, followed by the IA group, with  $-1.16 \pm 0.60$  mm. The intergroup differences were not significant ( $P=0.516$ ).

The mean horizontal change at 1 mm apical of the MM between baseline and sacrifice was higher in the control group, with a loss of  $-1.28 \pm 0.62$  mm, followed by the IAG group, with a loss of thickness of  $-1.26 \pm 0.53$  mm. The least loss was observed in the IA group ( $-0.8 \pm 0.47$  mm), followed by the SA group ( $-1.12 \pm 0.29$  mm). The intergroup differences were not significant ( $P=0.446$ ).

The mean horizontal change at 3 mm apical of the MM between baseline and sacrifice showed the highest loss in the control group ( $-0.86 \pm 0.48$  mm), followed by the SA group ( $-0.33 \pm 0.57$  mm). The IAG group had the least loss ( $-0.22 \pm 0.11$  mm), followed by the IA group, with  $-0.26 \pm 0.31$  mm of thickness loss. The intergroup differences were not significant ( $P=0.102$ ).

## DISCUSSION

The present study evaluated the effect of individualized healing abutments, the placement of a bone substitute material, and soft tissue grafting on clinical, volumetric, and histological outcome measures at immediate implant sites. The study demonstrated that: i) clinically, a coronal shift occurred in the buccal height of the mucosa in groups with a standardized healing abutment (control, SA), and a slight loss in mucosal height took place in groups with an individualized healing abutment with or without a soft tissue graft (IA, IAG); ii) histologically, a greater height of the mucosa was observed relative to the IS in the control and SA groups than in groups with an individualized healing abutment (IA, IAG), but a similar distance was found between the bone crest and the marginal mucosa in all groups; and iii) based on profilometric outcomes, the most favorable preservation of buccal volume occurred in the IA group.

The purpose of providing immediate provisionalization of implants is to shape the peri-implant soft tissues into an emergence profile that matches that of natural teeth [9] and to prevent future midfacial recession of the marginal mucosa [19]. De Bruyn [15] showed that both papillae and midfacial soft tissue levels remained fairly stable over time after immediate provisionalization. The emergence profile is developed by applying pressure to the submucosal tissue. If too much pressure is applied in provisional reconstructions, however, mucosal recession might occur due to excessive tension and decreasing vascularity of the peri-implant tissues. In the present study, the individualized healing abutments were slightly over-contoured. The clinical and histological analysis, therefore, revealed that the IA and IAG groups had more midfacial mucosal recession than the groups with a standardized healing abutment. This contradicts results from previous publications [15,19,20]. One might speculate that in groups with a standardized healing abutment, more room was available for the soft tissue to grow, thereby leading to a coronal shift of the marginal mucosa.

The histological analysis confirmed the clinical data. The effect of adding an individualized healing abutment was detrimental to the crestal bone. This was shown by a longer distance between the implant shoulder and the fBIC in groups with an individualized healing abutment than in groups with a standardized healing abutment. Apart from the possible explanation of applying too much pressure, the surface roughness of the composite material could have affected the histological and clinical outcomes. Even though the composite material of the individualized healing abutments was polished, its surface was rougher and probably more plaque-retentive than a polished titanium standard abutment. Surface roughness can affect microbial aggregation [21,22]. Bacteria could therefore have adhered and colonized the resin surface more easily, resulting in a more prominent inflammatory reaction that affected the quality of the attachment between the mucosa and the implant. Moreover, it is known that the abutment material can affect the location of the mucosal margin, the presence of inflammatory cells, and the location of the crestal bone. Based on preclinical studies, when some abutment materials are used on 2-piece dental implants, they can cause a stronger inflammatory reaction and therefore subsequent bone loss, clinically visible as an apical displacement of the mucosal margin [23,24].

Synthetic bone substitute materials have been utilized for various clinical indications [25]. Different ratios of HA and TCP affect the resorption rate of the material. The bone graft used in this study consisted of coated biphasic calcium phosphate with 60% HA and 40%  $\beta$ -TCP, which has been used successfully for bone regeneration in animal models [26,27] and in humans [28,29]. The material shows a very low resorption rate, thereby providing a scaffold for volume preservation [30,31].

In the present study, the addition of the bone substitute material provided volumetric tissue stability at the immediate implant sites. This conclusion was made based on profilometric measurements assessing the contour changes close to the mucosal margin and horizontal changes at different heights below the mucosal margin. The effect of the bone substitute material was limited to the profilometric and horizontal measurements. This can be explained by the fact that all other measurements (clinical and histological) primarily focused on the level of the soft tissues. At such a coronal level, bone substitute material does not have any effect. More apically, close to the IS, bone substitute is thought to minimize changes in the ridge following tooth extraction, with or without immediate implant placement. This was confirmed in the present study, with a more stable tissue contour at the level of the bone (as assessed by profilometric measurements).



The use of an SCTG did not improve mucosal height, and only provided an additional benefit in thickness gain at the most apical location (3 mm from the MM). These findings contradict previous publications reporting that soft tissue augmentation around implants with an SCTG positively influenced the stability of the facial peri-implant soft tissues [12-14]. A possible explanation for why the IAG group had more midfacial mucosal recession may be linked to 2 factors: the apico-coronal position of the SCTG and the fact that a flap was raised. First, the grafts were positioned very apically in relation to the mucosal margin. This might be a reason why the effect of the soft tissue graft on thickness gain was only notable at the most apical location (3 mm from the MM). Moreover, a partial-thickness flap was performed to create a pouch for the SCTG. Such split incisions can cause mucosal dehiscence when the tissue is insufficiently thick due to disruption of the blood supply of the already fragile buccal bone [32]. This finding is in line with previous research showing that flapless implant placements resulted in less recession of the midfacial mucosa [33-35].

One of the limitations of the study was the limited sample size, which could explain the lack of significant differences in the results. Secondly, the effect of an individualized healing abutment alone could not be properly investigated, since another experimental group with only an abutment was missing.

## CONCLUSION

The group with a standardized healing abutment and no grafting procedures demonstrated the most favorable change (coronal shift) of the MM and the largest dimensions of peri-implant soft tissues. The addition of a bone substitute material and an individualized healing abutment, however, resulted in slightly better preservation of the peri-implant soft tissue contour.

## ACKNOWLEDGEMENTS

The authors thank Dr. Jürg Hüsler, University of Bern, for performing the statistical analysis. The support of Gisela Müller, the study monitor, and Sonja Hitz, main histologist, at the Clinic of Fixed and Removable Prosthodontics and Dental Material Science, Center for Dental Medicine, University of Zurich, is highly acknowledged. The authors also want to thank the research team at Yonsei University for their support during the preclinical surgical procedures. The study was partially supported by a grant from Sunstar Suisse SA, Etoy, Switzerland.

## REFERENCES

1. Lang NP, Pun L, Lau KY, Li KY, Wong MC. A systematic review on survival and success rates of implants placed immediately into fresh extraction sockets after at least 1 year. *Clin Oral Implants Res* 2012;23 Suppl 5:39-66.  
[PUBMED](#) | [CROSSREF](#)
2. Covani U, Chiappe G, Bosco M, Orlando B, Quaranta A, Barone A. A 10-year evaluation of implants placed in fresh extraction sockets: a prospective cohort study. *J Periodontol* 2012;83:1226-34.  
[PUBMED](#) | [CROSSREF](#)
3. Hämmerle CH, Chen ST, Wilson TG Jr. Consensus statements and recommended clinical procedures regarding the placement of implants in extraction sockets. *Int J Oral Maxillofac Implants* 2004;19 Suppl:26-8.  
[PUBMED](#)

4. Esposito M, Grusovin MG, Polyzos IP, Felice P, Worthington HV. Timing of implant placement after tooth extraction: immediate, immediate-delayed or delayed implants? A Cochrane systematic review. *Eur J Oral Implantology* 2010;3:189-205.  
[PUBMED](#)
5. Belser UC, Grütter L, Vailati F, Bornstein MM, Weber HP, Buser D. Outcome evaluation of early placed maxillary anterior single-tooth implants using objective esthetic criteria: a cross-sectional, retrospective study in 45 patients with a 2- to 4-year follow-up using pink and white esthetic scores. *J Periodontol* 2009;80:140-51.  
[PUBMED](#) | [CROSSREF](#)
6. Merheb J, Quirynen M, Teughels W. Critical buccal bone dimensions along implants. *Periodontol* 2000 2014;66:97-105.  
[PUBMED](#) | [CROSSREF](#)
7. Vignoletti F, Matesanz P, Rodrigo D, Figuero E, Martin C, Sanz M. Surgical protocols for ridge preservation after tooth extraction. A systematic review. *Clin Oral Implants Res* 2012;23 Suppl 5:22-38.  
[PUBMED](#) | [CROSSREF](#)
8. Chen ST, Buser D. Esthetic outcomes following immediate and early implant placement in the anterior maxilla--a systematic review. *Int J Oral Maxillofac Implants* 2014;29 Suppl:186-215.  
[PUBMED](#) | [CROSSREF](#)
9. Tarnow DP, Chu SJ, Salama MA, Stappert CF, Salama H, Garber DA, et al. Flapless postextraction socket implant placement in the esthetic zone: part 1. The effect of bone grafting and/or provisional restoration on facial-palatal ridge dimensional change-a retrospective cohort study. *Int J Periodontics Restorative Dent* 2014;34:323-31.  
[PUBMED](#) | [CROSSREF](#)
10. Caneva M, Botticelli D, Pantani F, Baffone GM, Rangel IG Jr, Lang NP. Deproteinized bovine bone mineral in marginal defects at implants installed immediately into extraction sockets: an experimental study in dogs. *Clin Oral Implants Res* 2012;23:106-12.  
[PUBMED](#) | [CROSSREF](#)
11. Araújo MG, Lindhe J. Socket grafting with the use of autologous bone: an experimental study in the dog. *Clin Oral Implants Res* 2011;22:9-13.  
[PUBMED](#) | [CROSSREF](#)
12. Migliorati M, Amorfini L, Signori A, Biavati AS, Benedicenti S. Clinical and aesthetic outcome with post-extractive implants with or without soft tissue augmentation: a 2-year randomized clinical trial. *Clin Implant Dent Relat Res* 2015;17:983-95.  
[PUBMED](#) | [CROSSREF](#)
13. Yoshino S, Kan JY, Rungcharassaeng K, Roe P, Lozada JL. Effects of connective tissue grafting on the facial gingival level following single immediate implant placement and provisionalization in the esthetic zone: a 1-year randomized controlled prospective study. *Int J Oral Maxillofac Implants* 2014;29:432-40.  
[PUBMED](#) | [CROSSREF](#)
14. Zuiderveld EG, Meijer HJ, den Hartog L, Vissink A, Raghoobar GM. Effect of connective tissue grafting on peri-implant tissue in single immediate implant sites: A RCT. *J Clin Periodontol* 2018;45:253-64.  
[PUBMED](#) | [CROSSREF](#)
15. De Bruyn H, Raes F, Cooper LF, Reside G, Garriga JS, Tarrida LG, et al. Three-years clinical outcome of immediate provisionalization of single Osseospeed<sup>TM</sup> implants in extraction sockets and healed ridges. *Clin Oral Implants Res* 2013;24:217-23.  
[PUBMED](#) | [CROSSREF](#)
16. Chu SJ, Salama MA, Garber DA, Salama H, Sarnachiaro GO, Sarnachiaro E, et al. Flapless postextraction socket implant placement, part 2: the effects of bone grafting and provisional restoration on peri-implant soft tissue height and thickness- a retrospective study. *Int J Periodontics Restorative Dent* 2015;35:803-9.  
[PUBMED](#) | [CROSSREF](#)
17. Cooper LF, Reside GJ, Raes F, Garriga JS, Tarrida LG, Wiltfang J, et al. Immediate provisionalization of dental implants placed in healed alveolar ridges and extraction sockets: a 5-year prospective evaluation. *Int J Oral Maxillofac Implants* 2014;29:709-17.  
[PUBMED](#) | [CROSSREF](#)
18. Kilkenny C, Browne W, Cuthill IC, Emerson M, Altman DG; National Centre for the Replacement, Refinement and Reduction of Animals in Research. Animal research: reporting *in vivo* experiments--the ARRIVE guidelines. *J Cereb Blood Flow Metab* 2011;31:991-3.  
[PUBMED](#) | [CROSSREF](#)
19. De Rouck T, Collays K, Wyn I, Cosyn J. Instant provisionalization of immediate single-tooth implants is essential to optimize esthetic treatment outcome. *Clin Oral Implants Res* 2009;20:566-70.  
[PUBMED](#)

20. Cooper LF, Raes F, Reside GJ, Garriga JS, Tarrida LG, Wiltfang J, et al. Comparison of radiographic and clinical outcomes following immediate provisionalization of single-tooth dental implants placed in healed alveolar ridges and extraction sockets. *Int J Oral Maxillofac Implants* 2010;25:1222-32.  
[PUBMED](#)
21. Quirynen M, Bollen CM, Papaioannou W, Van Eldere J, van Steenberghe D. The influence of titanium abutment surface roughness on plaque accumulation and gingivitis: short-term observations. *Int J Oral Maxillofac Implants* 1996;11:169-78.  
[PUBMED](#)
22. Quirynen M, van der Mei HC, Bollen CM, Schotte A, Marechal M, Doornbusch GI, et al. An *in vivo* study of the influence of the surface roughness of implants on the microbiology of supra- and subgingival plaque. *J Dent Res* 1993;72:1304-9.  
[PUBMED](#) | [CROSSREF](#)
23. Welander M, Abrahamsson I, Berglundh T. The mucosal barrier at implant abutments of different materials. *Clin Oral Implants Res* 2008;19:635-41.  
[PUBMED](#)
24. Abrahamsson I, Berglundh T, Glantz PO, Lindhe J. The mucosal attachment at different abutments. An experimental study in dogs. *J Clin Periodontol* 1998;25:721-7.  
[PUBMED](#) | [CROSSREF](#)
25. Dahlin C, Obrecht M, Dard M, Donos N. Bone tissue modelling and remodelling following guided bone regeneration in combination with biphasic calcium phosphate materials presenting different microporosity. *Clin Oral Implants Res* 2015;26:814-22.  
[PUBMED](#) | [CROSSREF](#)
26. Schmidlin PR, Nicholls F, Kruse A, Zwahlen RA, Weber FE. Evaluation of moldable, in situ hardening calcium phosphate bone graft substitutes. *Clin Oral Implants Res* 2013;24:149-57.  
[PUBMED](#) | [CROSSREF](#)
27. Yip I, Ma L, Mattheos N, Dard M, Lang NP. Defect healing with various bone substitutes. *Clin Oral Implants Res* 2015;26:606-14.  
[PUBMED](#) | [CROSSREF](#)
28. Kakar A, Rao BH, Hegde S, Deshpande N, Lindner A, Nagursky H, et al. Ridge preservation using an in situ hardening biphasic calcium phosphate ( $\beta$ -TCP/HA) bone graft substitute-a clinical, radiological, and histological study. *Int J Implant Dent* 2017;3:25.  
[PUBMED](#) | [CROSSREF](#)
29. Lückerrath W, Röder L, Enkling N. The effect of primary stabilization of the graft in a combined surgical and prosthodontic ridge preservation protocol: a prospective controlled clinical pilot study. *Int J Periodontics Restorative Dent* 2018;38:e49-58.  
[PUBMED](#) | [CROSSREF](#)
30. Favero V, Lang NP, Canullo L, Urbizo Velez J, Bengazi F, Botticelli D. Sinus floor elevation outcomes following perforation of the Schneiderian membrane. An experimental study in sheep. *Clin Oral Implants Res* 2016;27:233-40.  
[PUBMED](#) | [CROSSREF](#)
31. Naenni N, Bienz SP, Jung RE, Hämmerle CH, Thoma DS. Histologic analyses of flapless ridge preservation in sockets with buccal dehiscence defects using two alloplastic bone graft substitutes. *Clin Oral Invest* 2019;  
[PUBMED](#) | [CROSSREF](#)
32. Raes F, Cosyn J, Crommelinck E, Coessens P, De Bruyn H. Immediate and conventional single implant treatment in the anterior maxilla: 1-year results of a case series on hard and soft tissue response and aesthetics. *J Clin Periodontol* 2011;38:385-94.  
[PUBMED](#) | [CROSSREF](#)
33. Blanco J, Nuñez V, Aracil L, Muñoz F, Ramos I. Ridge alterations following immediate implant placement in the dog: flap versus flapless surgery. *J Clin Periodontol* 2008;35:640-8.  
[PUBMED](#) | [CROSSREF](#)
34. Chen ST, Darby IB, Reynolds EC, Clement JG. Immediate implant placement postextraction without flap elevation. *J Periodontol* 2009;80:163-72.  
[PUBMED](#) | [CROSSREF](#)
35. Fickl S, Kebschull M, Schupbach P, Zuhr O, Schlagenhauf U, Hürzeler MB. Bone loss after full-thickness and partial-thickness flap elevation. *J Clin Periodontol* 2011;38:157-62.  
[PUBMED](#) | [CROSSREF](#)