



**University of
Zurich**^{UZH}

**Zurich Open Repository and
Archive**

University of Zurich
University Library
Strickhofstrasse 39
CH-8057 Zurich
www.zora.uzh.ch

Year: 2020

Synergy of CT and MRI in detecting trajectories of lodged bullets in decedents and potential hazards concerning the heating and movement of bullets during MRI

Gascho, Dominic ; Tappero, Carlo ; Zoelch, Niklaus ; Deininger-Czermak, Eva ; Richter, Henning ; Thali, Michael J ; Schaerli, Sarah

Abstract: The purpose of this study was to assess the value of magnetic resonance imaging (MRI) in addition to computed tomography (CT) in gunshot wound cases with bullets or pellets lodged inside the head. In this context, the potential heating and movement of the lodged bullets were additionally investigated using animal models. Eleven forensic cases of penetrating gunshot wounds underwent CT and MRI. The data of each imaging modality were reviewed according to the following relevant characteristics: bony lesion at the entrance, intracranial bone fragments, intracranial metal fragments, gunshot residues, the wound channel and the severity of metal artifacts. Four-point Likert scales were used for the assessment. The heating of projectiles and their magnetic field interactions with the static magnetic field were assessed using animal models. MRI presented major advantages in cases with transversal trajectories and non-ferromagnetic bullets compared to CT. In general, MRI enabled a clear visualization of the wound channel and gunshot-related soft tissue injuries. An image fusion of CT and MRI datasets demonstrated the individual strengths of both modalities. Radio frequency (RF)-induced heating due to bullets lodged inside the brain tissue was invalidated. The likelihood of ferromagnetic projectile migration inside brain tissue is low. MRI of decedents with a bullet lodged inside their heads is viable and provides a valuable supplement to CT. The in situ, noninvasive depiction of the wound channel and gunshot-related soft tissue injuries on MRI can contribute to the knowledge of wound ballistics.

DOI: <https://doi.org/10.1007/s12024-019-00199-y>

Posted at the Zurich Open Repository and Archive, University of Zurich

ZORA URL: <https://doi.org/10.5167/uzh-178401>

Journal Article

Accepted Version

Originally published at:

Gascho, Dominic; Tappero, Carlo; Zoelch, Niklaus; Deininger-Czermak, Eva; Richter, Henning; Thali, Michael J; Schaerli, Sarah (2020). Synergy of CT and MRI in detecting trajectories of lodged bullets in decedents and potential hazards concerning the heating and movement of bullets during MRI. *Forensic Science, Medicine, and Pathology*, 16(1):20-31.

DOI: <https://doi.org/10.1007/s12024-019-00199-y>

Synergy of CT and MRI in detecting trajectories of lodged bullets in decedents and potential hazards concerning the heating and movement of bullets during MRI

Dominic Gascho^{1,2} · Carlo Tappero^{1,3} · Niklaus Zoelch^{1,4} · Eva Deininger-Czermak^{1,5} · Henning Richter⁶ · Michael J. Thali¹ · Sarah Schaerli¹

Accepted: 28 October 2019
© Springer Science+Business Media, LLC, part of Springer Nature 2019

Abstract

The purpose of this study was to assess the value of magnetic resonance imaging (MRI) in addition to computed tomography (CT) in gunshot wound cases with bullets or pellets lodged inside the head. In this context, the potential heating and movement of the lodged bullets were additionally investigated using animal models. Eleven forensic cases of penetrating gunshot wounds underwent CT and MRI. The data of each imaging modality were reviewed according to the following relevant characteristics: bony lesion at the entrance, intracranial bone fragments, intracranial metal fragments, gunshot residues, the wound channel and the severity of metal artifacts. Four-point Likert scales were used for the assessment. The heating of projectiles and their magnetic field interactions with the static magnetic field were assessed using animal models. MRI presented major advantages in cases with transversal trajectories and non-ferromagnetic bullets compared to CT. In general, MRI enabled a clear visualization of the wound channel and gunshot-related soft tissue injuries. An image fusion of CT and MRI datasets demonstrated the individual strengths of both modalities. Radio frequency (RF)-induced heating due to bullets lodged inside the brain tissue was invalidated. The likelihood of ferromagnetic projectile migration inside brain tissue is low. MRI of decedents with a bullet lodged inside their heads is viable and provides a valuable supplement to CT. The in situ, noninvasive depiction of the wound channel and gunshot-related soft tissue injuries on MRI can contribute to the knowledge of wound ballistics.

Keywords Magnetic resonance imaging · Gunshot wound · Radiologic wound ballistics · Bullet · Projectile · Forensic radiology

Introduction

Postmortem computed tomography (CT) has demonstrated a high diagnostic value in identifying osseous lesions in gunshot wounds to the head, allowing conclusions concerning the ballistic trajectory of a bullet [1–3]. The detection of the entrance and exit wound, blood along the wound channel, intracranial bone splinters and intracranial bone lesion indicates the ballistic trajectory of a bullet [2, 4]. In the case of gunshot wounds with projectiles lodged inside the head, metallic foreign bodies are highlighted and easily located on CT scans [2, 4]. However, a projectile also causes severe metal artifacts on CT scans [5], and thus, the identification of the intracranial wound channel can be severely hampered. Assuming that a straight line between the entrance wound and the bullet terminus mirrors the actual bullet path is imprecise since a bullet may change its trajectory after ricocheting off the inner table of the skull or may slide along the inner table of the skull [6]. A retained bullet may also migrate postmortem along

✉ Dominic Gascho
dominic.gascho@irm.uzh.ch

¹ Department of Forensic Medicine and Radiology, Institute of Forensic Medicine, University of Zurich, Zurich, Switzerland
² Department of Forensic Medicine and Imaging, Zurich Institute of Forensic Medicine, University of Zurich, Winterthurerstrasse 190/52, CH-8057 Zurich, Switzerland
³ Department of Radiology, Hôpital Fribourgeois, Fribourg, Switzerland
⁴ Department of Psychiatry, Psychotherapy and Psychosomatics, Hospital of Psychiatry, University of Zurich, Zurich, Switzerland
⁵ Institute of Diagnostic and Interventional Radiology, University Hospital Zurich, Zurich, Switzerland
⁶ Diagnostic Imaging Research Unit (DIRU), Clinic for Diagnostic Imaging, Vetsuisse Faculty, University of Zurich, Zurich, Switzerland

the wound channel due to gravity or mechanical manipulation [7]. In the case of lodged projectiles, further imaging modalities may be considered to supplement CT to detect soft tissue lesions and identify the intracranial trajectory.

Postmortem magnetic resonance imaging (MRI) demonstrated advantages to postmortem CT with regard to the depiction of the morphology and the detection of soft tissue lesions or hemorrhages [8–11]. Previous studies on phantoms and animal models demonstrated that non-ferromagnetic projectiles present only minimal metal artifacts [12–14] and that metal artifacts caused by ferromagnetic projectiles can be reduced using special MRI sequences and parameter settings [15]. Nevertheless, postmortem MRI is hardly performed in cases of gunshot wounds [16, 17], and thus far, only a few reported cases concerning MRI of decedents with a bullet lodged inside the body can be found in the literature [4, 7, 18, 19]. In addition to limited access to MRI scanners, reasons for restraint in performing MRI on decedents with a bullet lodged inside the body are assuredly concerns regarding heating due to the applied radio frequency (RF) and movement of ferromagnetic bullets due to interactions with the static magnetic field of an MRI unit.

Severe RF-induced temperature increases were observed in studies on cardiac pacemakers and guidewires [20, 21]. A temperature increase to 63 °C was measured at the electrode tip of a cardiac pacemaker [20] and an increase to 48 °C was measured at the tip of a guidewire [21]. According to investigations on electric marks, focal tissue damage can occur within 25 s when the temperature reaches a mere 50 °C, and the focal electric mark is largely a thermal burn injury [22]. To date, only two studies have investigated the RF-induced heating of bullets using gel-filled phantoms [12, 14]. Smith et al. [12] investigated RF-induced heating by placing the bullets in contact with the bulb of an alcohol thermometer within an unspecified block of gel and reported no relevant heating of the studied bullets. More than 20 years later, Dedini et al. [14] investigated the RF-induced heating of five different bullets and detected a maximal temperature increase of only 1.7 °C; the bullets were embedded in a homogeneous phantom of gelled saline according to standard test methods of the American Society for Testing and Materials (ASTM) (ASTM F2182-11a). However, these in vitro measurements using the ASTM phantom can differ from measurements in inhomogeneous tissue with differences in electrical conductivity and thermal properties [23]. Together with the local electric field generated by the RF transmitter and the density of the tissue, the electrical conductivity of the tissue determines the specific absorption rate (SAR), which characterizes the deposited power in the tissue. At the tips or edges of metallic objects, high electric fields may occur, which will lead to a high local SAR in the surrounding tissue and finally induce a temperature increase depending on the thermal properties of the tissue [24, 25]. Accordingly, assessing the RF-induced heating of bullets in brain tissue was deemed necessary for this study.

The discrepancy between phantoms and biological tissue concerning the movement of ferromagnetic bullets due to the magnetic pull of the MRI unit was also discussed [26]. Previous studies investigated magnetic field interactions of projectiles in air [14, 27], according to ASTM standard test methods (ASTM F2052), or in ballistic gelatin [12, 28, 29]. Without a doubt, a lodged projectile experiences more friction in biological tissue than in air, and ordnance gelatin was developed as a substitute for biological tissue in high-velocity ballistic experiments. Thus, gelatin is not necessarily an appropriate substitute for biological tissue in low-velocity experiments, as would be the case in the migration of bullets due to the magnetic pull of the MRI unit. Bolliger et al. [26] used removed calf brains and pig livers to assess the potential movement of steel-jacketed projectiles in biological tissue. A bullet was manually inserted into the removed organs, which were placed in a plastic bucket within tissue paper, and exposed to the magnetic field of a 3 Tesla MRI scanner. They observed a migration of the ferromagnetic bullets several times; however, removed organs are drained of blood and thus differ in their tissue density compared to in situ organs. Additionally, the material that surrounds the organ, i.e. the fixation of the organ, may affect the likelihood of bullet migration within the organ. In light of this, removed organs may provide different results concerning the movement of a projectile within organs inside the body. Thus, it was deemed necessary to assess the magnetic field interactions of ferromagnetic bullets lodged in brain tissue that was still in situ.

This study consisted of three research topics. First, the diagnostic value of MRI in addition to CT in selected forensic cases of fatal gunshot injuries with projectiles lodged in the head was assessed, and the benefit of CT combined with MRI was demonstrated. Second, in this context, RF-induced heating due to retained bullets was investigated in situ using a porcine model, and third, magnetic field interactions of ferromagnetic bullets with the static magnetic field were assessed in situ using sheep models as a substitute for humans.

Methods and materials

Study population

This study included forensic cases with fatal gunshot wounds to the head. All cases were transported to our institute for postmortem imaging as part of the forensic judicial investigations. First, postmortem CT was performed. Decedents with a projectile, shot pellet or bullet fragment lodged inside the head were considered appropriate for this study. In consultation with the responsible case manager and under consideration of the available time before autopsy, an additional MRI was performed in selected cases ($n = 11$). In nine cases, the estimated postmortem interval (PMI) was less than 2 days (mean

149 PMI: 27 h; range: 6–47 h). One case had an estimated PMI of
150 3–5 days, and one case was examined in an advanced stage of
151 decomposition with an estimated PMI of 1–2 weeks.
152 Projectiles, shot pellets and larger bullet fragments were final-
153 ly removed and delivered to a ballistic expert of the forensic
154 institute. Before delivery, each projectile, pellet or bullet frag-
155 ment was assessed concerning ferromagnetism using a perman-
156 ent magnet.

157 **Imaging protocols and radiological assessments**
158 **of forensic cases**

159 The CT data were acquired on a 128-slice scanner using z-
160 flying focal spot technology (Somatom Definition Flash,
161 Siemens Healthcare, Forchheim, Germany). The scan param-
162 eters were 120kVp and 750mAs. The raw data were recon-
163 structed in an adjusted field of view with a 0.6 mm slice
164 thickness using a hard kernel (H60) and a soft kernel (H31).
165 MRI was performed on a 3 Tesla scanner (Achieva 3.0 TX,
166 Philips Healthcare, Best, the Netherlands). The MRI in-house
167 protocol included a T1-weighted inversion recovery sequence
168 (TR: 2000 ms, TE: 20 ms) mainly for anatomy, a T2-weighted
169 turbo spin echo sequence (TR: 3000 ms, TE: 80 ms) mainly
170 for lesions, and a T2*-weighted fast field echo sequence
171 (TR = 909.8, TE = 16.1) for blood. All these sequences were
172 acquired in an axial orientation. Additionally, an isotropic T2-
173 weighted spin echo (TR: 2500 ms, TE: 226 ms) sequence was
174 performed to align the image to the bullet path.

175 The CT data and MRI data of each case were assessed by a
176 radiologist with expertise in postmortem imaging and forensic
177 medicine. The radiological foci were bone lesions at the entrance
178 wound, intracranial bone fragments, intracranial metal fragments,
179 gunshot residues, and the wound channel. A 4-point Likert scale
180 was used to rate the detectability of the aforementioned findings
181 on CT (hard and soft kernel reconstructions) and on MRI (T1-
182 weighted, T2-weighted and T2*-weighted sequences). The de-
183 tectability of findings was graded as follows: 0 = not visible, 1 =
184 barely identifiable, 2 = indicated, and 3 = clearly identifiable.
185 Additionally, the severity of metal artifacts was assessed. A 4-
186 point Likert scale was also used to rate the severity of artifacts on
187 CT (extent of streaks) and on MRI (extent of signal loss) accord-
188 ing to their impairment concerning radiological diagnosis. The
189 ratings were performed with regard to soft tissue assessments;
190 thus, only the reconstruction with the soft kernel was used for CT
191 ratings. For MRI ratings, a mean ranking for all three weightings
192 was carried out. The severity of artifacts was graded as follows:
193 I = minimal or not apparent, II = moderate, III = considerable,
194 and IV = severe.

195 Finally, an image registration and fusion software
196 (Syngo.via, Siemens Healthcare, Forchheim, Germany) [30,
197 31] was used to automatically superimpose the CT and MRI
198 datasets to demonstrate the findings of both modalities at

once. The intracranial trajectories were defined based on the 199
CT and MRI findings and compared with the autopsy results. 200

Heating tests in animal models 201

A ballistic expert from the forensic institute was consulted for 202
selecting frequently encountered bullets of different sizes and 203
shapes. All selected bullets had been discharged in firing prac- 204
tice. Seven different projectiles were examined concerning 205
heating during MRI scanning: 206

- 1) 8 × 57 JS bullet (standard hunting ammunition) (8 × 207
57 mm) 208
- 2) .308 Winchester bullet (7.82 × 51 mm) 209
- 3) GP90 bullet (5.56 × 45 mm) 210
- 4) GP90LSP bullet (5.56 × 45 mm) 211
- 5) 7.65 Browning bullet (7.65 × 17 mm) 212
- 6) PP41 bullet (9 × 19 mm) 213
- 7) .223 Remington bullet (5.66 × 45 mm) 214

All projectiles had lead cores and steel jackets, but the 215
.223 Remington bullet had a jacket made of tombac. A pig 216
head that was severed postmortem was used as a substitute 217
for human tissue. The intracranial temperature of the pig 218
head was approximately 13 °C, which was measured using 219
a 100 Ω resistance temperature detector (Delta OHM, 35030 220
Caselle di Selvazzano (PD), Italy). To avoid temperature 221
changes due to the adjustment of the projectile in the sur- 222
rounding tissue, each projectile was put in a bucket filled 223
with water at approximately 13 °C (similar to the tempera- 224
ture of the pig head) for a few minutes before testing. 225
Temperature measurements of each bullet were performed 226
using a dedicated fiber optic thermometer (Luxtron 812, 227
LumaSense Technologies, Santa Clara, CA, USA). The 228
small fiber optic probe was fixed with a tape on the back 229
of the bullet, ensuring that the front part remained free of 230
tape. The bullet with the fixed probe was manually inserted 231
into the cerebellum through the foramen magnum of the 232
severed pig head. Over a scan period of approximately 233
25 min, the temperature was continuously measured 30 234
times per minute. The scan protocol consisted of the follow- 235
ing standard sequences with a SAR below the maximum 236
values defined by the International Commission on Non- 237
Ionizing Radiation Protection (ICNIRP) [32]: T1-weighted 238
(whole body SAR: 0.218 W/kg), T2-weighted (whole body 239
SAR: 0.218 W/kg) and T2*-weighted (whole body SAR: 240
0.002 W/kg). The body coil was used for transmission, 241
and an XL torso coil was used to receive the signal. The 242
recorded temperatures were processed graphically using 243
dedicated open source software (RStudio, Version 1.0.153, 244
R Core Team, R Foundation for Statistical Computing, 245
Vienna, Austria). 246

247 Movement tests in animal models

248 Two ferromagnetic, steel-jacketed bullets were selected for
 249 evaluations concerning potential movement due to the mag-
 250 netic pull. A *GP11* bullet (7.5×55 mm), which is elongate,
 251 and a *PP41* bullet (9×19 mm) were placed into each of seven
 252 severed sheep heads with a PMI of less than 12 h and one
 253 sheep head with a PMI of 80 h. The bullets were manually
 254 inserted through the foramen magnum into the cerebellum.
 255 During this process, the orientation of the projectile was ran-
 256 dom with respect to the z-axis of the scanner. A CT scan was
 257 performed before and after the sheep head with the bullet
 258 lodged inside it was exposed to the magnetic field of the 3
 259 Tesla MRI scanner. Every time a sheep head was exposed to
 260 the magnetic force of the scanner, it was placed in the middle
 261 of the MRI table, as would be the case in an MRI examination
 262 of a human head. The table was moved three times in and out
 263 of the MRI gantry. Each sheep head was used for both types of
 264 bullet. The *GP11* bullet was inserted and tested first using half
 265 of the sheep heads. Then, the same four sheep heads were used
 266 a second time for the *PP41* bullet. For the remaining half of the
 267 sheep heads, the order of bullet types was reversed.
 268 Consequently, upon insertion of the second bullet, the brain
 269 tissue had been previously lacerated due to manual insertion
 270 of a *GP11* bullet in half of the heads and due to that of a *PP41*
 271 bullet in the other half of the heads. The tests were repeated
 272 approximately every 24 h using the same sheep heads. The
 273 heads were stored in a cooler at 7°C (44.6°F) between the
 274 tests, and the bullets were removed after each test by pulling
 275 on a thin thread fixed at the base of each bullet. The CT data
 276 from the scan before and after the bullet was exposed to the
 277 MRI magnetic field were reconstructed in an extended CT
 278 scale [33] for a clear depiction of the bullet and its position
 279 and orientation. The data sets were superimposed [30, 31]
 280 using dedicated software (Syngo.via, Siemens Healthcare,
 281 Forchheim, Germany) to reveal a movement of the bullet. A
 282 movement was defined as rotation if the bullet only rotated
 283 along its longitudinal axis without any visible migration. In
 284 contrast, a movement was defined as migration if the bullet
 285 visibly changed its position with or without an additional
 286 rotation.

287 Results

288 Radiological assessments of forensic cases

289 The results of the radiological assessments are listed in
 290 Table 1. CT was superior in detecting bone lesions at the
 291 entrance wound, bone fragments, metal fragments and gun-
 292 shot residues compared to MRI. In contrast, MRI was superior
 293 in detecting the wound channel and soft tissue injuries. The
 294 superimposed reconstructions clearly demonstrated the

295 diagnostic strength of both imaging modalities (Fig. 1).
 296 Autopsy confirmed all radiologically defined trajectories.

297 In 9/11 cases, the wound channel was not visible or was
 298 barely identifiable on CT. In two cases (case nos. 7 and 11),
 299 the wound channel was not visible with either imaging mo-
 300 dality. The wound channel could not be identified in case no. 7
 301 since the bullet did not penetrate intracranial tissue and was
 302 stuck in the facial bones. Case no. 10 was penetrated by nu-
 303 merous shot pellets. Nevertheless, the soft tissue could be
 304 assessed on MRI, and the pellets caused only minimal artifacts
 305 compared to the severe artifacts observed on the CT scan
 306 (Fig. 2). In case no. 11, the tissue remains of the heavily
 307 decomposed brain did not allow any conclusion on the wound
 308 channel or gunshot-related soft tissue lesions (Fig. 3). With
 309 regard to artifacts, MRI presented only minimal (8/11 cases) to
 310 moderate (2/11 cases) artifacts, but in case no. 3, the artifacts
 311 were graded as severe (Fig. 4). This particular case was the
 312 only case in which the projectile was ferromagnetic (steel-
 313 jacketed). Nevertheless, movement of the bullet was not de-
 314 tected, and no thermal injuries due to heating were revealed at
 315 autopsy. In comparison, the artifacts were graded considerable
 316 (3/11 cases) to severe (5/11 cases) on CT scans in the majority
 317 of cases. In particular, cases with transversal trajectories
 318 yielded severe artifacts on the CT scans, and the artifacts sub-
 319 stantially impeded the radiological assessment of the relevant
 320 findings (Fig. 5).

321 Heating test results

322 The range between the minimum and maximum temperatures
 323 was $<1^{\circ}\text{C}$ for all bullets (8×57 JS bullet: $14.7\text{--}15.3^{\circ}\text{C}$; .308
 324 Winchester bullet: $15.1\text{--}15.9^{\circ}\text{C}$; GP90 bullet: $12.2\text{--}12.6^{\circ}\text{C}$;
 325 GP90LSP bullet: $11.8\text{--}12.2^{\circ}\text{C}$; 7.65 Browning bullet: 13.4--
 326 13.9°C ; PP41 bullet: $13.1\text{--}13.5^{\circ}\text{C}$; and .223 Remington bul-
 327 let: $10.9\text{--}11.3^{\circ}\text{C}$) (Fig. 6). The initial temperatures varied
 328 slightly ($11.1\text{--}15.84^{\circ}\text{C}$) between the bullets, possibly depend-
 329 ing on the location and time in the water-filled bucket.

330 Movement test results

331 Overall, 96 movement tests were carried out (Table 2). Bullets
 332 rotated or aligned to the z-axis of the scanner on 72 occasions
 333 (*GP11* bullet: 38 times; *PP41* bullet: 34 times), and migration
 334 was observed on 18 occasions (both bullets: 9 occasions). On
 335 five occasions, the bullet migrated through the entire brain
 336 (approximately 9 cm), whereas in some other tests, the migra-
 337 tion distance was less than 3 cm. In five tests, the *PP41* bullet
 338 did not rotate or migrate after exposure to the magnetic force
 339 of the MRI scanner; in one test, the same outcome was ob-
 340 served for the *GP11* bullet (Fig. 7). During all the tests on the
 341 sheep heads with a PMI of <12 h, the *PP41* bullet migrated
 342 only once. Similarly, the *GP11* bullet migrated once in a sheep
 343 head with a PMI of <12 h, although in the same head, the

Table 1 Radiological assessment

t1.2	No.	PMI	Shot entrance	Trajectory	Bone lesion at the entrance			Bone fragments			Metal fragment			Residues			Wound channel			Artifacts			Projectile	Name / Brand	
					MR	CT	Diff.	MR	CT	Diff.	MR	CT	Diff.	MR	CT	Diff.	MR	CT	Diff.	MR	CT	Diff.			MR
t1.3																									
t1.4	1	30 h	oral cavity	transversal	1	2	°	°	3	°°°	2	3	°	0	0	0	/	3	0	°°°	II	IV	°°	deformed	Action 4
t1.5	2	47 h	oral cavity	transversal	1	2	°	°	1	3	°°	2	3	°	0	0	/	2	1	°	I	III	°°	deformed and fragments	.357 Magnum
t1.6	3	33 h	nostril	caudo-cranial and transversal *	1	3	°°	°°	0	3	°°°	2	3	°	0	0	/	2	2	/	IV	II	°°	intact	.25 ACP
t1.7	4	24 h	temporal bone	transversal	3	3	/	/	1	3	°°	1	3	°°	0	3	°°°	3	1	°°	I	IV	°°°	deformed and fragments	.22 Long Rifle
t1.8	5	24 h	temporal bone	transversal	2	3	°	°	0	3	°°°	1	3	°°	0	3	°°°	3	1	°°	I	IV	°°°	deformed and fragments	.22 Long Rifle
t1.9	6	35 h	oral cavity	transversal	1	2	°	°	0	2	°°	2	3	°	0	1	°	3	0	°°°	I	IV	°°°	deformed and fragments	.38 Special
t1.10	7	6 h	facial bones	transversal	1	3	°°	°°	0	3	°°°	1	3	°°	0	3	°°°	0	0	/	I	III	°°	fragmented	GP11
t1.11	8	24 h	frontal bone	caudo-cranial and transversal *	3	3	/	/	0	3	°°°	1	3	°°	0	2	°°	3	2	°	I	II	°	deformed	.25 ACP
t1.12	9	20 h	occipital bone	caudo-cranial and transversal *	2	3	°	°	0	3	°°°	2	3	°	0	0	/	3	1	°°	I	III	°°	deformed	.380 ACP
t1.13	10	3–5 d	frontal bone	transversal **	3	3	/	/	3	3	/	2	3	°	0	0	/	1	0	°	II	IV	°°	numerous pellets	12/76 Magnum
t1.14	11	7–14 d	parietal bone	transversal	2	3	°	°	1	3	°°	2	3	°	0	3	°°°	0	0	/	I	II	°	deformed and fragments	.22 Long Rifle
t1.15				OVERALL	20	30			6	32		18	33		0	15		22	8						

h hours, d days, * = internal ricochet, ** shotgun, Diff. = difference, ° = CT was better graded, / = CT and MRI were equally good, °° = MRI was better graded, 0 = not visible, I = barely identifiable, 2 = indicated, 3 = clearly identifiable, I = minimal or not apparent, II = moderate, III = considerable, IV severe

Postmortem CT demonstrated superiority in the detection of bone lesions, bone fragments, metal fragments and especially gunshot residues. All cases in this study in which gunshot residues were detected were confirmed as self-inflicted, close-range shots. In contrast, postmortem MRI revealed superiority in the visualization of the wound channel. Furthermore, the susceptibility artifacts was only minimal to moderate on MRI except in case no. 3, which contained the only ferromagnetic projectile in this study. The metal artifacts on CT were graded as considerable or severe in 8/11 cases

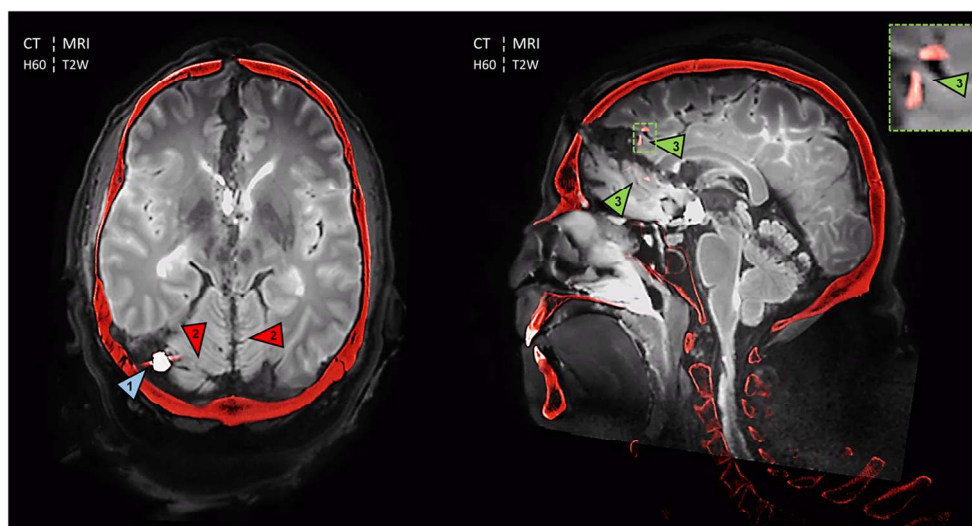

Fig. 1 The fusion of CT and MRI (CT bone (H60): highlighted in red; MRI: 3D T2-weighted (T2W)) aligned to the bullet path demonstrates the diagnostic strength of both imaging modalities in cases of penetrating gunshot wounds. By windowing into a higher range, the soft tissue visually disappeared on CT, while osseous lesions, bone fragments and the projectile, pellets or bullet fragments were still clearly visible. The now invisible soft tissue from CT was replaced by the detailed soft tissue from MRI by automated image fusion. While postmortem CT depicts the inwardly beveled cranial bone fracture at the entrance, locates the lodged

bullet (no. 1: blue arrowhead) and highlights bone splintering (no. 3: green arrowheads) inside the soft tissue of the brain, postmortem MRI clearly illustrates the wound channel and the gunshot-related soft tissue injuries of the brain in this case of an intracranial ricochet (case no. 8). Due to severe metal artifacts on postmortem CT, the soft tissue injuries of the cerebellum were not visible; thus, the wound channel through the cerebellum was not visible on CT but was visible on MRI (no. 2: red arrowheads)

344 *PP41* bullet, which had been tested first, did not migrate. Up
345 to a PMI of several days, neither the *PP41* bullet nor the *GP11*
346 bullet migrated in four of the eight heads.

347 Discussion

348 This article demonstrates that postmortem MRI is a valuable
349 supplement to postmortem CT for gunshot wounds with

transversal trajectories and non-ferromagnetic projectiles that
are lodged inside the body. The RF-induced heating of bullets
in brain tissue when the bullet is centered in the bore of the
scanner and near the isocenter during the examination, as
would be the case in a standard MRI examination of the head,
was invalidated. A migration of a ferromagnetic bullet inside
the brain tissue due to the magnetic pull of the scanner is rather
unlikely at a short PMI, while an alignment to the z-axis of the
scanner is quite likely, especially for longish projectiles.

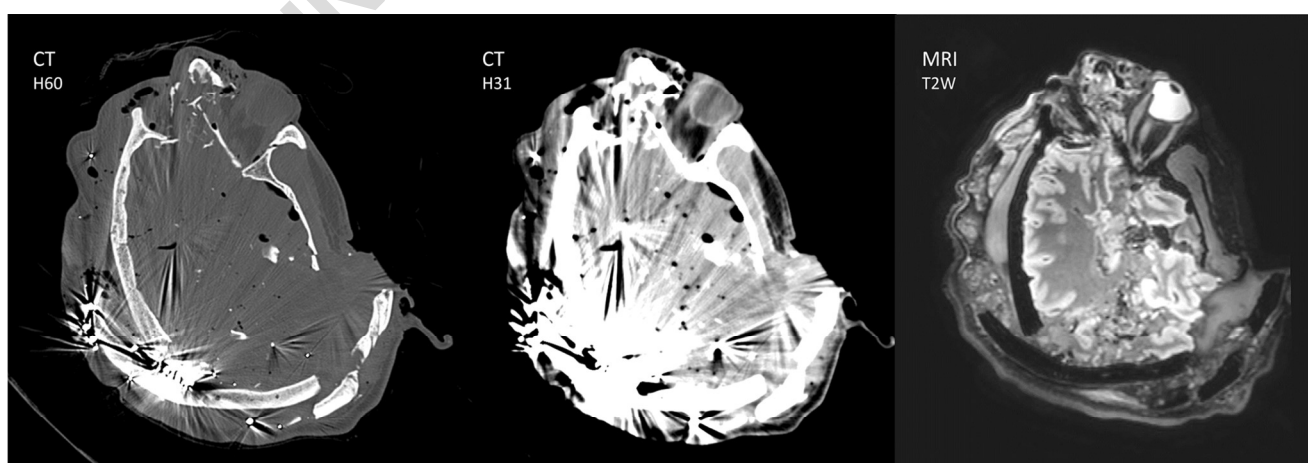

Fig. 2 Case no. 10 demonstrates severe bone and soft tissue destruction from numerous shotgun pellets (transversal view; left: CT bone (H60); middle: CT soft tissue (H31); right: MRI T2-weighted (T2W)). While CT allows the depiction of the osseous lesions, the soft tissue is not assessable due to severe metal artifacts caused by the pellets. In contrast, MRI allows

visualization of the soft tissue, as the metallic shot pellets cause only moderate susceptibility artifacts. Although it is not possible to visualize each individual wound channel due to the large number of pellets, the soft tissue destruction still allows the analysis of the impact of the gunshot

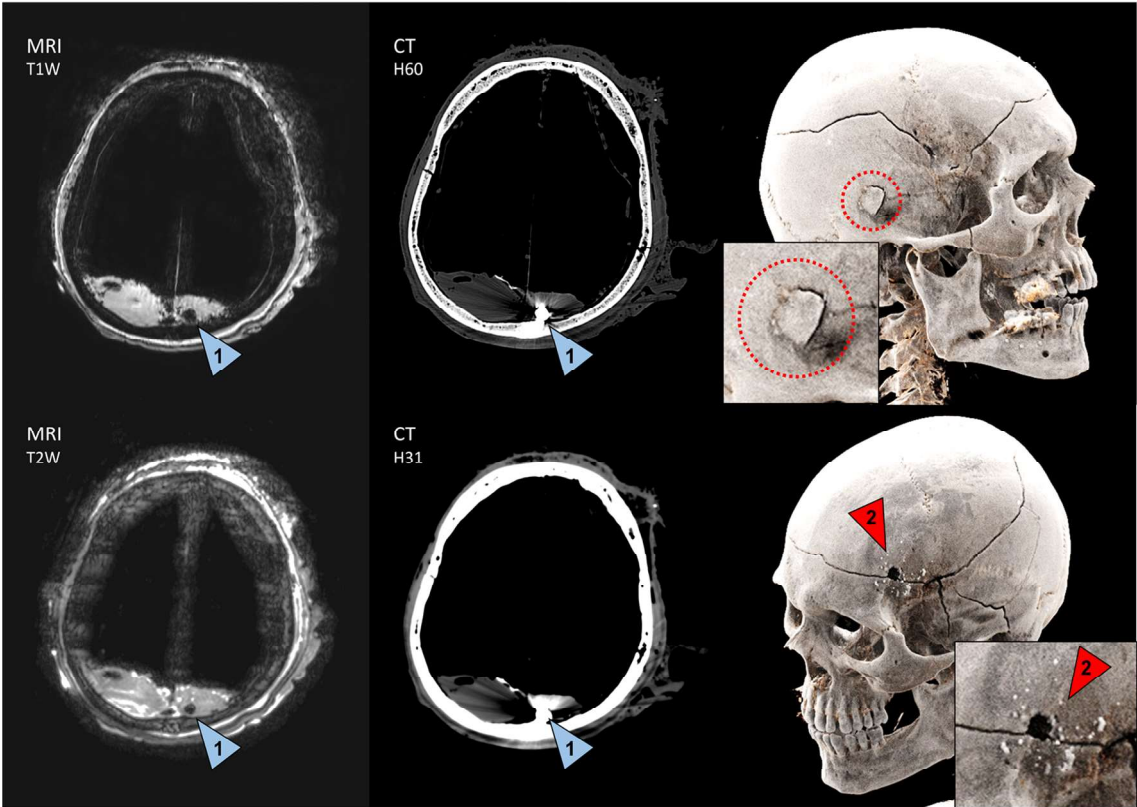

Fig. 3 Case no. 11 underwent imaging in an advanced state of decomposition (left column: MRI T1-weighted (T1W) and T2-weighted (T2W); middle column: CT bone (H60) and soft tissue (H31); right column: CT cinematic renderings). The retained bullet is visible on CT and MRI (no.1: blue arrowheads). At this stage of decomposition, the soft

tissue of the brain was no longer diagnostically assessable. The 3D CT reconstructions (right column) impressively demonstrate the radiating fracture lines, the point of ricochet (red circles) and gunshot residues at the entrance (no. 2: red arrowheads)

The present study suggests soft tissue visualization with MRI as a replacement for soft tissue visualization with CT in fused image reconstructions. The combination of bone and metal visualizations on CT and the soft tissue depiction on MRI in a fused reconstruction demonstrates the diagnostic advantages of both imagining modalities. The main disadvantage of CT in cases with transversal trajectories compared to caudocranial trajectories can be explained by the fact that a retained bullet causes streaking artifacts along the slice orientation, and thus the transversal orientation, that extend over the whole CT image and impede the identification of relevant findings [34]. Although special iterative metal artifact reconstruction algorithms may reduce the extent of these streaks on CT [34], MRI is still superior concerning the visualization of the wound channel and soft tissue injuries. While non-ferromagnetic bullets present fewer artifacts on MRI compared to CT, ferromagnetic bullets also cause severe artifacts on MRI. However, these artifacts do not extend over the whole image slice as metal artifacts on CT do; thus, a diagnostic assessment of soft tissue injury beyond the signal loss caused by the ferromagnetic bullet is feasible (Fig. 3). Additionally, special metal artifact reduction techniques may reduce the extent of the signal loss in the case of ferromagnetic

projectiles [15]; hence, MRI may also be of value in the case of ferromagnetic projectiles. In this study, only one of the 11 cases involved a ferromagnetic steel-containing bullet, which indicates that non-ferromagnetic bullets are more frequently encountered in our region, albeit only a small number of cases was presented here.

The visualization and assessment of soft tissue injuries in real decedents can provide important knowledge for the field of wound ballistics. A recent study demonstrated [35] that common synthetic models (“surrogates”) showed similarities in terms of perforation and penetration capacities but also revealed non-negligible differences concerning the deformation of bullets compared to real bodies. While synthetic models caused only slight deformation, real bodies presented a stronger deformation for the same type of bullet [34]. This is an important finding since the degree of deformation affects the velocity and energy of the bullet and thus has an influence on the characteristics of the injury [35].

The RF-induced heating of bullets of different sizes and shapes inside the brain tissue was invalidated only under the explicit conditions selected for this study. Interactions between metallic objects and the RF field inside the bore of a scanner during image acquisition vary according to several conditions.

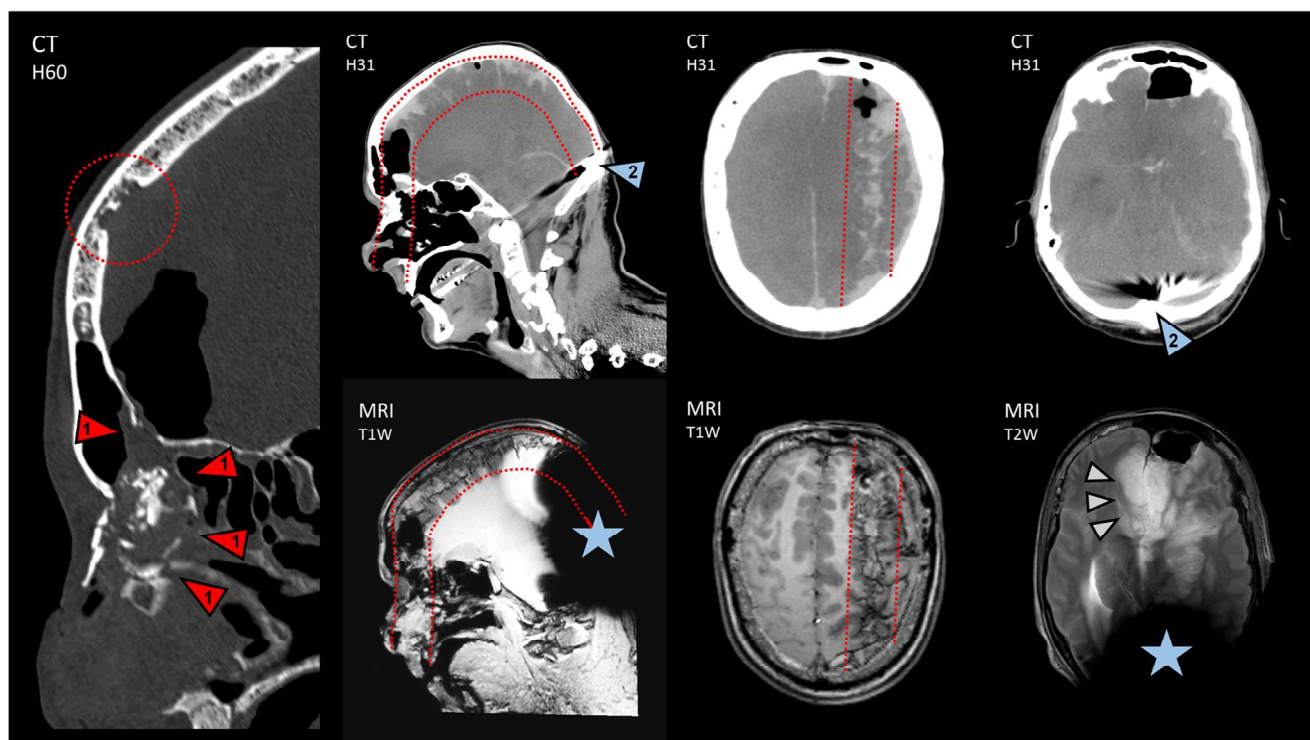

Fig. 4 Case no. 3 shows a gunshot through the left nostril (left image: CT bone (H60); upper row: CT soft tissue (H31); lower row: MRI T1-weighted (T1W) and T2-weighted (T2W)). The point of ricochet is visible on the CT scan (red circle) as well as the osseous lesions and intracerebral gas at the bullet's entrance into the skull (no. 1: red arrowheads). Although the ferromagnetic bullet (no. 2: blue arrowhead) presents severe susceptibility artifacts on MRI (blue asterisks), the soft

tissue injuries along the bullet path (red lines) at the frontal part of the brain were still visible on MRI. Blood was visible along the bullet path on CT, which allowed identification of the wound channel on both CT and MRI. However, MRI was superior for visualizing the other soft tissue lesions; for example, T2-weighted MRI presents an edema adjacent to the bullet path (small gray arrowheads)

405 The location of the metallic object inside the body and the
406 position of the body within the MRI bore influence the local
407 amplification of the SAR and thus the RF-induced heating [25].
408 Other factors, such as the type of RF transmit coil, the selected
409 imaging parameters and the field strength of the MRI unit, also
410 affect the SAR [36]. With regard to the measurement setup, one
411 may suggest that the selected positioning of the thermometer
412 probe on the back of the bullet was inappropriate since RF-
413 induced heating occurs in the soft tissue near the tip of a metal-
414 lic object [21, 25]. However, it can be expected that the poten-
415 tial heating in the soft tissue at the tip of the projectile would
416 also be detectable at the back of the bullet due to efficient heat
417 transfer within the projectile. According to several studies on
418 RF-induced heating during MRI [20, 21, 25] no or only mini-
419 mal heating was reported for projectiles positioned in the center
420 of the bore; dangerous RF-induced heating was mainly de-
421 scribed in studies on long and thin implants with a size compa-
422 rable to the theoretical half wavelength of the RF waves [24].
423 The half wavelength of the electromagnetic field inside a hu-
424 man body is approximately 12 cm with a 3 Tesla MRI unit [37];
425 hence, the length and diameter of projectiles do not provide
426 adequate conditions for RF-induced heating near the center of
427 the bore of the MRI unit.

428 With regard to the movement of ferromagnetic bullets inside
429 an MRI unit, Bolliger et al. [26] observed that longish *GP11*
430 bullets as well as *9-mm Luger* bullets, which have the same
431 caliber as the *PP41* bullets in the present study, exited removed
432 calf brains almost every time they were positioned in a horizontal
433 longitudinal orientation. In contrast, according to the results of
434 this study, the migration of a ferromagnetic projectile in situ, and
435 thus the creation of an artificial trajectory, is rather unlikely.
436 Although the brain tissue was increasingly lacerated over the
437 successive use of the sheep heads, migrations occurred in few
438 tests. These results indicate that removed brains are not appropri-
439 ate for studying the migration of projectiles in situ. Nonetheless,
440 migration could not be completely excluded in situ, as migration
441 depends on the degree of decomposition, the extent of tissue
442 destruction, the size of the wound channel, the position of the
443 bullet inside the head and the course of the trajectory. The
444 strength of the magnetic pull varies according to the location of
445 the bullet within the body and the position of the body within the
446 MRI bore. The attraction is stronger at the outer range of the bore
447 [26]; for example, a bullet lodged in the lateral part of the liver
448 will experience more attraction than a bullet lodged in the brain.
449 This should also be considered in cases of multiple gunshot
450 wounds with more than one bullet lodged inside the body.

Fig. 5 Especially in cases of horizontal trajectories (upper row: case no. 1; lower row case no. 6; left column: CT soft tissue (H31); right column: MRI T2-weighted (T2W)), the metal artifacts of the bullets (blue arrowheads) on CT (left column) severely impede the assessment of the bullet path (red lines). On MRI (right column), the susceptibility artifacts of the non-ferromagnetic bullets (blue asterisks) are only minimal to moderate, which enables visualization of the wound channel and clearly shows soft tissue injuries along the bullet's trajectory



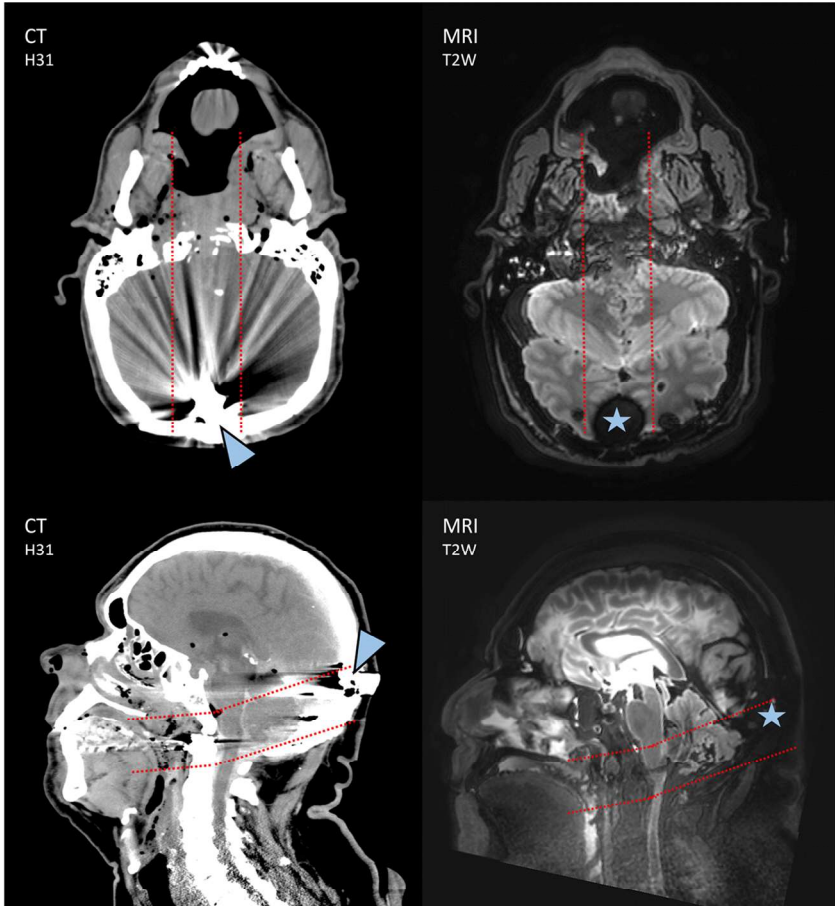

Since only a migration will cause an artificial trajectory, which may lead to a false diagnostic assessment, the rotation of a bullet, which was frequently observed, was considered

much less relevant. Performing a postmortem CT before a postmortem MRI examination to document the positions of lodged bullets or bullet fragments is recommended.

Fig. 6 The temperature of the bullet was documented 30 times per minute over a period of 25 min. None of the bullets exhibited a relevant change in temperature during the MRI examination using standard sequences. It appears that the .308 Winchester bullet and the 8 × 57 JS bullet demonstrated a minimal decrease in temperature, which probably occurred due to the lower temperature of the brain tissue (13 °C), since the temperature of the bullet may adjust to the temperature of the tissue. All bullets presented 13 ± 2.5° in accordance with the temperature of the pig head (13°) after 25 min of scanning



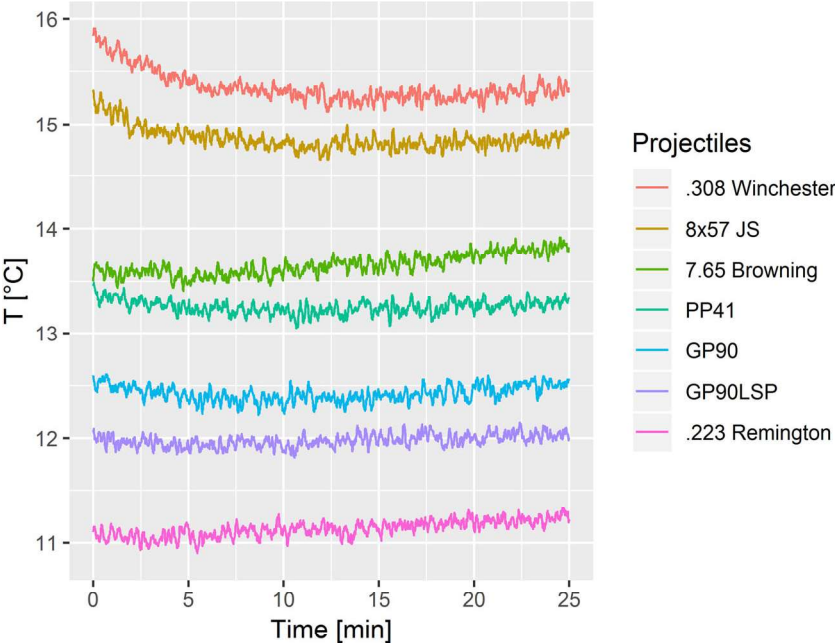

t2.1 **Table 2** Movement tests of the
t2.2 *GP11* and *PP41* bullets

Bullet	Test	PMI	Head 1*	Head 2*	Head 3*	Head 4*	Head 5**	Head 6**	Head 7**	Head 8**
<i>GP11</i>	1	<12 h	°	°	—	<i>n.t.</i>	°	°	•	°
	2	<36 h	°	°	<i>n.t.</i>	<i>n.t.</i>	°	°	•	<i>n.t.</i>
	3	<60 h	°	•	°	<i>n.t.</i>	°	°	<i>n.t.</i>	<i>n.t.</i>
	4	<84 h	°	•	°	°	°	•	<i>n.t.</i>	<i>n.t.</i>
	5	<108 h	°	•	°	<i>n.t.</i>	°	°	<i>n.t.</i>	°
	6	<132 h	°	•	<i>n.t.</i>	°	°	•	°	•
	7	<156 h	<i>n.t.</i>	<i>n.t.</i>	<i>n.t.</i>	°	<i>n.t.</i>	<i>n.t.</i>	<i>n.t.</i>	<i>n.t.</i>
	8	<180 h	<i>n.t.</i>	<i>n.t.</i>	°	<i>n.t.</i>	<i>n.t.</i>	<i>n.t.</i>	<i>n.t.</i>	<i>n.t.</i>
<i>PP41</i>	1	<12 h	°	°	°	<i>n.t.</i>	°	•	°	°
	2	<36 h	°	•	<i>n.t.</i>	<i>n.t.</i>	°	°	°	<i>n.t.</i>
	3	<60 h	—	•	°	<i>n.t.</i>	°	°	<i>n.t.</i>	<i>n.t.</i>
	4	<84 h	°	•	°	°	—	•	<i>n.t.</i>	<i>n.t.</i>
	5	<108 h	°	•	°	<i>n.t.</i>	—	°	<i>n.t.</i>	•
	6	<132 h	°	•	<i>n.t.</i>	°	—	°	—	•
	7	<156 h	<i>n.t.</i>	<i>n.t.</i>	<i>n.t.</i>	°	<i>n.t.</i>	<i>n.t.</i>	<i>n.t.</i>	<i>n.t.</i>
	8	<180 h	<i>n.t.</i>	<i>n.t.</i>	°	<i>n.t.</i>	<i>n.t.</i>	<i>n.t.</i>	<i>n.t.</i>	<i>n.t.</i>

* = *GP11* bullet was tested first, ** = *PP41* bullet was tested first, ° = rotation, • = migration, — = no change in position, and *n.t.* = no test was performed

Sheep heads 1–4 were used for the first tests of the *GP11* bullet, and sheep heads 5–8 were used for the first tests of the *PP41* bullet; after the first series of tests, the brain tissues of the heads had not yet been lacerated due to previous insertions and tests of the other type of bullet. In the first test series, the *GP11* bullet underwent migration once (in sheep head 7, after previous tests with the *PP41* bullet); similarly, the *PP41* bullet underwent migration only once (in sheep head 6). Across all of the movement tests over several days, bullet migrations occurred only occasionally (18.75% of tests), whereas bullet rotation was observed four times more often (75% of tests). Half of the observed migrations occurred in a single head (sheep head 2), in which migrations were consistently observed after the *PP41* bullet first migrated in the second test series

Fig. 7 Superimposed CT datasets of the scan before and after MRI (A–D). The CT data acquired before exposure to the MRI unit were inverted; thus, the initial position of the bullet is illustrated in black. In most cases, the bullets presented an alignment to the z-axis of the scanner (A: *GP11* bullet). Migrations were observed in only four of the eight heads (B: *GP11* bullet; C: *PP41* bullet). On one occasion and five occasions, the *GP11* bullet and *PP41* bullet, respectively, presented no change in position (D)



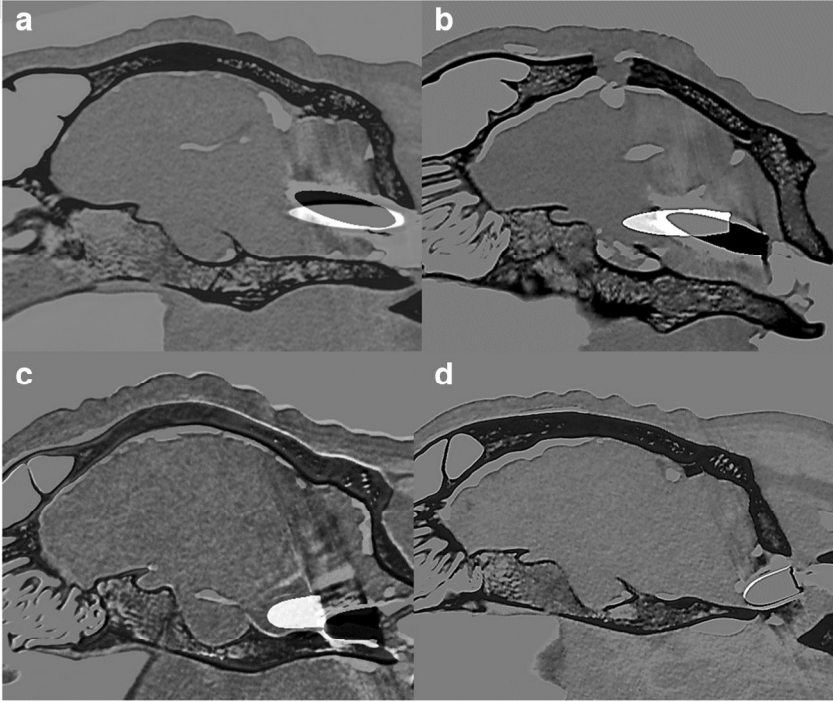

Conclusions

Postmortem MRI is viable in cases of penetrating gunshot wounds with intact, deformed or fragmented bullets or pellets lodged inside the head. Postmortem MRI provides a valuable supplement to postmortem CT concerning the detection of wound channel and soft tissue injuries. MRI examinations may even provide further knowledge about wound ballistics since this imaging modality enables non-invasive precise visualization of soft tissue injuries in situ.

Key points

- 1. Postmortem MRI is a valuable supplement to postmortem CT in cases of gunshot wounds with regard to the detection of the wound channel and soft tissue lesions.
- 2. In the case of a transversal trajectory, the metal artifacts of retained bullets severely impede the identification of relevant findings on CT, whereas non-ferromagnetic bullets and pellets cause only small artifacts on MRI.
- 3. Bullets do not present relevant temperature increases during a standard MRI examination of the head.
- 4. The likelihood of migration of ferromagnetic projectiles lodged inside brain tissue is low in cadavers with a short postmortem interval (<12 h).
- 5. Ferromagnetic projectiles align their longitudinal axis to the z-axis of the MRI scanner.

Acknowledgments The authors would like to thank their colleagues from the forensic institutes for providing information on the bullets. The authors would also like to thank Patrick Kircher from the Vetsuisse Faculty (University of Zurich) for endorsing the collaboration of these institutes in this field of research. The authors express their gratitude to Emma Louise Kessler for her donation to the Zurich Institute of Forensic Medicine, University of Zurich, Switzerland.

Funding This scientific paper received no external funding.

Compliance with ethical standards

This study was performed with human cadavers. Ethical approval was waived by the responsible ethics committee of the Canton of Zurich (waiver number: 2015–0686). This article does not contain any studies with (living) human participants. No animals were killed for the scientific purpose of this study. The animal models used in this study were obtained from a veterinary pathology institute. The fresh cadavers were subsequently used in other studies, according to the 3Rs (Replacement, Reduction, and Refinement) - the guiding principles for the more ethical use of animals in science.

Conflict of interest The authors have no financial conflicts of interest to disclose.

References

1. Levy AD, Abbott RM, Mallak CT, Getz JM, Harcke HT, Champion HR, et al. Virtual autopsy: preliminary experience in high-velocity gunshot wound victims. *Radiology*. 2006;240:522–8.

2. Andenmatten MA, Thali MJ, Kneubuehl BP, Oesterhelweg L, Ross S, Spendlove D, et al. Gunshot injuries detected by post-mortem multislice computed tomography (MSCT): a feasibility study. *Legal Med*. 2008;10:287–92.

3. Garetier M, Deloire L, Dédouit F, Dumoussiet E, Saccardy C, Ben SD. Postmortem computed tomography findings in suicide victims. *Diagn Interv Imaging*. 2017;98:101–12.

4. Thali MJ, Yen K, Vock P, Ozdoba C, Kneubuehl BP, Sonnenschein M, et al. Image-guided virtual autopsy findings of gunshot victims performed with multi-slice computed tomography (MSCT) and magnetic resonance imaging (MRI) and subsequent correlation between radiology and autopsy findings. *Forensic Sci Int*. 2003;138:8–16.

5. Stuehmer C, Blum KS, Kokemueller H, Tavassol F, Bormann KH, Gellrich NC, et al. Influence of different types of guns, projectiles, and propellants on patterns of injury to the viscerocranium. *J Oral Maxillofac Surg*. 2009;67:775–81.

6. Yong YE. A systematic review on ricochet gunshot injuries. *Legal Med*. 2017;26:45–51.

7. Gascho D, Ampanozi G, Ebert LC, Bolliger SA, Eggert S, Franckenberg S, et al. A moot point! A homicide case report on ambiguous projectile movement on postmortem MR. *J Forensic Radiol Imaging*. 2016;5:62–7.

8. Cha JG, Kim DH, Kim DH, Paik SH, Park JS, Park SJ, et al. Utility of postmortem autopsy via whole-body imaging: initial observations comparing MDCT and 3.0T MRI findings with autopsy findings. *Korean J Radiol*. 2010;11:395–406.

9. Jackowski C, Warntjes MJB, Kihlberg J, Berge J, Thali MJ, Persson A. Quantitative MRI in isotropic spatial resolution for forensic soft tissue documentation. Why and how? *J Forensic Sci*. 2011;56:208–15.

10. Tschui J, Jackowski C, Schwendener N, Schyma C, Zech WD. Post-mortem CT and MR brain imaging of putrefied corpses. *Int J Legal Med*. 2016;130:1061–8.

11. Gascho D, Heimer J, Tappero C, Schaeferli S. Relevant findings on postmortem CT and postmortem MRI in hanging, ligature strangulation and manual strangulation and their additional value compared to autopsy – a systematic review. *Forensic Sci Med Pathol*. 2019;15:84–92.

12. Smith AS, Hurst GC, Duerk JL, Diaz PJ. MR of ballistic materials: imaging artifacts and potential hazards. *Am J Neuroradiol*. 1991;12:567–72.

13. Hess U, Harms J, Schneider A, Schleef M, Ganter C, Hannig C. Assessment of gunshot bullet injuries with the use of magnetic resonance imaging. *J Trauma*. 2000;49:704–9.

14. Dedini RD, Karacozoff AM, Shellock FG, Xu D, McClellan RT, Pekmezci M. MRI issues for ballistic objects: information obtained at 1.5-, 3- and 7-tesla. *Spine J*. 2013;13:815–22.

15. Eggert S, Kubik-Huch RA, Klarhöfer M, Peters A, Bolliger SA, Thali MJ, et al. Fairly direct hit! Advances in imaging of shotgun projectiles in MRI. *Eur Radiol*. 2015;25:2745–53.

16. van Kan RAT, Haest IHH, Lahaye MJ, Hofman PAM. The diagnostic value of forensic imaging in fatal gunshot incidents: a review of literature. *J Forensic Radiol Imaging*. 2017;10:9–14.

17. Giorgetti A, Giraudo C, Viero A, Bisceglia M, Lupi A, Fais P, et al. Radiological investigation of gunshot wounds: a systematic review of published evidence. *Int J Legal Med*. 2019;133:1149–58.

18. Oehmichen M, Gehl HB, Meissner C, Petersen D, Höche W, Gerling I, et al. Forensic pathological aspects of postmortem

- 568 imaging of gunshot injury to the head: documentation and biomet- 602
- 569 ric data. *Acta Neuropathol (Berl)*. 2003;105:570–80. 603
- 570 19. Abdul Rashid SN, Martinez RM, Ampanozi G, Thali MJ, Bartsch 604
- 571 C. A rare case of suicide by gunshot with nasal entry assessed by 605
- 572 classical autopsy, post-mortem computed tomography (PMCT) and 606
- 573 post-mortem magnetic resonance imaging (PMMR). *J Forensic 607*
- 574 Radiol Imaging. 2013;1:63–7. 608
- 575 20. Achenbach S, Moshage W, Diem B, Bieberle T, Schibgilla V, 609
- 576 Bachmann K. Effects of magnetic resonance imaging on cardiac 610
- 577 pacemakers and electrodes. *Am Heart J*. 1997;134:467–73. 611
- 578 21. Konings MK, Bartels LW, Smits HFM, Bakker CJG. Heating 612
- 579 around intravascular guidewires by resonating RF waves. *J Magn 613*
- 580 Reson Imaging. 2000;12:79–85. 614
- 581 22. Saukko P, Knight B. Electrical fatalities. In: Saukko P, Knight B, 615
- 582 editors. *Knight's forensic pathology*. 4th ed. Boca Raton: CRC 616
- 583 Press; 2016. p. 325–38. 617
- 584 23. Guo R, Chen M, Zheng J, Yang R, Chen J, Kainz W. Comparison of 618
- 585 in-vivo and in-vitro MRI RF heating for orthopedic implant at 3 619
- 586 tesla. 2017 IEEE Int Symp Electromagn Compat Signal Power 620
- 587 Integr EMCSI. 2017. pp. 123–8. 621
- 588 24. Yeung CJ, Susil RC, Atalar E. RF safety of wires in interventional 622
- 589 MRI: using a safety index. *Magn Reson Med*. 2002;47:187–93. 623
- 590 25. Luechinger R, Zeijlemaker VA, Pedersen EM, Mortensen P, Falk E, 624
- 591 Duru F, et al. In vivo heating of pacemaker leads during magnetic 625
- 592 resonance imaging. *Eur Heart J*. 2005;26:376–83. 626
- 593 26. Bolliger SA, Thali MJ, Gascho D, Poschmann SA, Eggert S. 627
- 594 Movement of steel-jacketed projectiles in biological tissue in the 628
- 595 magnetic field of a 3-T magnetic resonance unit. *Int J Legal Med*. 629
- 596 2017;131:1363–8. 630
- 597 27. Diallo I, Auffret M, Attar L, Bouvard E, Rousset J, Salem DB. 631
- 598 Magnetic field interactions of military and law enforcement bullets 632
- 599 at 1.5 and 3 tesla. *Mil Med*. 2016;181:710–3. 633
- 600 28. Eggert S, Kubik-Huch RA, Lory M, Froehlich JM, Gascho D, Thali 634
- 601 MJ, et al. The influence of 1.5 and 3 T magnetic resonance unit 635
- 602 magnetic fields on the movement of steel-jacketed projectiles in 636
- 603 ordnance gelatin. *Forensic Sci Med Pathol*. 2015;11:544–51. 637
- 604 29. Luijten M, Haest IJH, van Kan RAT, van Lohuizen W, Kroll J, 638
- 605 Schnerr RS, et al. Can postmortem MRI be used to assess trajecto- 639
- 606 ries in gunshot victims? *Int J Legal Med*. 2016;130:457–62. 640
- 607 30. Gascho D, Philipp H, Flach PM, Thali MJ, Kottner S. Standardized 641
- 608 medical image registration for radiological identification of dece- 642
- 609 dents based on paranasal sinuses. *J Forensic Legal Med*. 2018;54: 643
- 610 96–101. 644
- 611 31. Gascho D, Flach PM, Schaerli S, Thali MJ, Kottner S. Application 645
- 612 of 3D image fusion for radiological identification of decedents. *J 646*
- 613 Forensic Radiol Imaging. 2018;13:12–6. 647
- 614 32. Hartwig V, Giovannetti G, Vanello N, Lombardi M, Landini L, Simi 648
- 615 S. Biological effects and safety in magnetic resonance imaging: a 649
- 616 review. *Int J Environ Res Public Health*. 2009;6:1778–98. 650
- 617 33. Gascho D, Thali MJ, Niemann T. Post-mortem computed tomogra- 651
- 618 phy: technical principles and recommended parameter settings for 652
- 619 high-resolution imaging. *Med Sci Law*. 2018;58:70–82. 653
- 620 34. Berger F, Niemann T, Kubik-Huch RA, Richter H, Thali MJ, 654
- 621 Gascho D. Retained bullets in the head on computed tomography 655
- 622 – get the most out of iterative metal artifact reduction. *Eur J Radiol*. 656
- 623 2018;103:124–30. 657
- 624 35. Riva F, Lombardo P, Zech WD, Jackowski C, Schyma C. Individual 658
- 625 synthetic head models in wound ballistics — a feasibility study 659
- 626 based on real cases. *Forensic Sci Int*. 2019;294:150–9. 660
- 627 36. Gupta AA, Shrivastava D, Spaniol MA, Abosch A. MRI-related 661
- 628 heating near deep brain stimulation electrodes: more data are need- 662
- 629 ed. *Stereotact Funct Neurosurg*. 2011;89:131–40. 663
- 630 37. Kainz W. MR heating tests of MR critical implants. *J Magn Reson 664*
- 631 Imaging. 2007;26:450–1. 665
- 632 **Publisher's note** Springer Nature remains neutral with regard to jurisdic- 666
- 633 tional claims in published maps and institutional affiliations. 667