



---

Year: 2019

---

## **The expression of PD-L1 in salivary gland carcinomas**

Vital, Domenic ; Ikenberg, Kristian ; Moch, Holger ; Rössle, Matthias ; Huber, Gerhard F

**Abstract:** Objective was to analyze the role of PD-L1 and its relation to demographic, patho-clinical and outcome parameters in salivary gland carcinoma (SGC) patients. Patients treated for salivary gland carcinomas between 1994 and 2010 were included. A retrospective chart review for baseline characteristics, pathohistological, clinical and outcome data was performed. Immunohistochemistry for PD-L1 was performed using tissue microarrays. PD-L1 expression was assessed in tumor cells and tumor-infiltrating immune cells (TIIC) and statistical analysis with regard to baseline and outcome data was performed. Expression of PD-L1 (by means 1% of the cells with PD-L1 positivity) was present in the salivary gland carcinoma cells of 17%, in the TIIC of 20% and in both tumor cells and TIIC of 10% the patients. PD-L1 expression in tumor cells and both tumor cells and TIIC was related to tumor grading ( $p = 0.035$  and  $p = 0.031$ , respectively). A trend towards higher grading was also seen for PD-L1 expression in TIICs ( $p = 0.058$ ). Patients with salivary duct carcinomas and PD-L1 expressing TIICs showed a significantly worse DFS and OS ( $p = 0.022$  and  $p = 0.003$ , respectively), those with both tumor cells and TIIC expressing PD-L1 a significantly worse DFS ( $p = 0.030$ ). PD-L1 expression is present in 17% and 20% of salivary gland carcinoma cells and TIIC. Ten percent of the patient showed a PD-L1 positivity in both tumor cells and TIIC. This is related to high tumor grading and therefore might be a negative prognostic factor.

DOI: <https://doi.org/10.1038/s41598-019-49215-9>

Posted at the Zurich Open Repository and Archive, University of Zurich

ZORA URL: <https://doi.org/10.5167/uzh-178854>

Journal Article

Published Version



The following work is licensed under a Creative Commons: Attribution 4.0 International (CC BY 4.0) License.

Originally published at:

Vital, Domenic; Ikenberg, Kristian; Moch, Holger; Rössle, Matthias; Huber, Gerhard F (2019). The expression of PD-L1 in salivary gland carcinomas. *Scientific Reports*, 9(1):12724.

DOI: <https://doi.org/10.1038/s41598-019-49215-9>

**OPEN**

# The expression of PD-L1 in salivary gland carcinomas

 Domenic Vital<sup>1</sup>, Kristian Ikenberg<sup>2</sup>, Holger Moch<sup>2</sup>, Matthias Rössle<sup>4</sup> & Gerhard F. Huber<sup>3</sup>

Received: 17 October 2018

Accepted: 21 August 2019

Published online: 04 September 2019

**Objective** was to analyze the role of PD-L1 and its relation to demographic, patho-clinical and outcome parameters in salivary gland carcinoma (SGC) patients. Patients treated for salivary gland carcinomas between 1994 and 2010 were included. A retrospective chart review for baseline characteristics, pathohistological, clinical and outcome data was performed. Immunohistochemistry for PD-L1 was performed using tissue microarrays. PD-L1 expression was assessed in tumor cells and tumor-infiltrating immune cells (TIIC) and statistical analysis with regard to baseline and outcome data was performed. Expression of PD-L1 (by means  $\geq 1\%$  of the cells with PD-L1 positivity) was present in the salivary gland carcinoma cells of 17%, in the TIIC of 20% and in both tumor cells and TIIC of 10% the patients. PD-L1 expression in tumor cells and both tumor cells and TIIC was related to tumor grading ( $p = 0.035$  and  $p = 0.031$ , respectively). A trend towards higher grading was also seen for PD-L1 expression in TIICs ( $p = 0.058$ ). Patients with salivary duct carcinomas and PD-L1 expressing TIICs showed a significantly worse DFS and OS ( $p = 0.022$  and  $p = 0.003$ , respectively), those with both tumor cells and TIIC expressing PD-L1 a significantly worse DFS ( $p = 0.030$ ). PD-L1 expression is present in 17% and 20% of salivary gland carcinoma cells and TIIC. Ten percent of the patient showed a PD-L1 positivity in both tumor cells and TIIC. This is related to high tumor grading and therefore might be a negative prognostic factor.

Salivary gland carcinoma (SGC) is a rare disease with an incidence of 25–30 per one million individuals, accounting for about 0.5% of all malignancies and 5% of all head and neck cancers<sup>1,2</sup>. Regardless of its histological subtype, curative treatment consists of a surgical resection with or without postoperative adjuvant radiation therapy<sup>1,3,4</sup>, although adjuvant treatment options like (chemo)radiation do not have a detectable impact on survival in highly aggressive subtypes like salivary duct carcinomas<sup>5</sup>. There is also no standard treatment of proven efficacy for patients with unresectable primaries/recurrences or patients with distant metastasis<sup>1</sup>. The benefit of chemotherapies like combinations of cisplatin, doxorubicin and cyclophosphamide was reported to be minimal with a prognosis that remains poor<sup>1,6–8</sup>.

Immunotherapies have shown remarkable success in various entities not limited to non-small cell lung cancer and malignant melanoma. All these therapies share a similar mode of action directing the body's own immune system to dispose tumor cells<sup>9,10</sup>. Although the immune system is one of the major defense elements in antitumor response, tumor cells derive from the patient's own cells and therefore maintain many natural autoimmune defense mechanisms that can prevent tumor immune destruction<sup>11</sup>. The programmed death (PD)-1/programmed death ligand 1 (PD-L1) pathway is one of these mechanisms to elude antitumor immune response, by which expansion and activity of cytotoxic T cells is suppressed by binding of the tumor cell's PD-L1 on the PD-1 receptor on tumor-specific T cells<sup>1,12,13</sup>. A targeted immune therapy with PD-1/PD-L1 inhibitors (e.g. pembrolizumab, atezolizumab) can disrupt these pathways and enhance the immune system's antitumor activity<sup>10</sup>.

So far, not much is known about the role of PD-L1 in SGC. Nevertheless, it often affects younger patients and efficacy of chemotherapeutic agents is limited as mentioned above, why it would be of advantage to identify factors predicting outcome with regard to a patient-tailored treatment. Up to present, there were only a few studies analyzing the role of PD-L1 in SGC, considering the immune profiling of PD-L1 and -L2 in adenoid-cystic carcinomas (ACC) or examining the correlation between PD-L1 expression and clinic-pathologic behavior of

<sup>1</sup>Department of Otorhinolaryngology, Head and Neck Surgery, Zurich University Hospital and University of Zurich, Frauenklinikstrasse 24, CH-8091, Zurich, Switzerland. <sup>2</sup>Department of Pathology and Molecular Pathology, Zurich University Hospital and University of Zurich, Schmelzbergstrasse 12, CH-8091, Zurich, Switzerland. <sup>3</sup>Department of Otorhinolaryngology, Head and Neck Surgery, Kantonsspital St. Gallen, Rorschacher Strasse 95, CH-9007, St. Gallen, Switzerland. <sup>4</sup>Department of Pathology, Luzerner Kantonsspital, Spitalstrasse, CH-6000, Lucerne 16, Switzerland. Domenic Vital and Kristian Ikenberg contributed equally. Matthias Rössle and Gerhard F. Huber jointly supervised this work. Correspondence and requests for materials should be addressed to D.V. (email: [domenic.vital@usz.ch](mailto:domenic.vital@usz.ch))

SGC<sup>1,6,14</sup>. Therefore, objective of our study was to analyze the role of PD-L1 and its relation to demographic, patho-clinical and outcome parameters in our cohort of patients with SGC.

## Materials and Methods

**Patients.** The study protocol was approved by the ethics committee of the local authority (Kantonale Ethikkommission Zürich (KEK); KEK-ZH-Nr. 2010-0206/0). All experiments and analyses were performed in accordance with the relevant guidelines and regulations. Informed consent was obtained. Patient with salivary gland carcinomas, who underwent treatment between January 1<sup>st</sup>, 1994 and December 31<sup>st</sup>, 2010 (17 years) were eligible to be included in this study. The same cohort was used in a previous study focusing on the expression of cancer testis antigens in salivary gland carcinomas<sup>15</sup>. Patients with incomplete data sets or insufficient tissue quality or quantity were excluded. Retrospective chart review focused on age at initial diagnosis, sex, tumor entity and localization, TNM classification (UICC, 7<sup>th</sup> ed.), tumor grading, resection margins, extranodal extension of lymph node metastasis, perineural invasion, blood and lymphatic vessel invasion, recurrence and survival. Given that there is no universally used grading system for the different SGC entities, the grading system according to Brandwein *et al.*<sup>16</sup> was used for mucoepidermoid carcinoma (MEC) and the grading system according to Szanto *et al.*<sup>17</sup> for acinic cell carcinoma (AcCC). Grading of all the other SGC entities was based on similarity to normal tissue of origin, grade of pleomorphism/anaplasia, vascular and perineural invasion and mitotic activity.

All patients underwent resection of their SGC, frequently treated with postoperative radiation therapy. Radiation therapy was indicated in case of large primaries with infiltration of surrounding tissues, high-grade histology, perineural or lymphovascular invasion, close or positive resection margins, multiple lymph node metastasis or lymph node metastasis with extranodal extension. None of the patients underwent treatment with PD-1/PD-L1 inhibitors.

Disease free survival (DFS) is the period of time without evidence of disease (i.e. persistence, recurrence or metastasis) after primary treatment. Disease-specific survival (DSS) and overall survival (OS) were defined as the duration after primary treatment to death due to SGC or any other reason, respectively. Oncologic follow-up was performed at the Department of Otorhinolaryngology, Head and Neck Surgery, University Hospital of Zurich. It consisted of clinical examinations and routine use of ultrasonography as well as cross-sectional imaging (MRI and/or PET-CT). Minimal oncologic standard surveillance time in SGC patients with salivary gland carcinomas is 10 years.

**Tissue microarray construction/immunohistochemistry.** To perform immunohistochemistry, sections of a tissue microarray (TMA), which has been previously described, were used<sup>15</sup>. Briefly, two core biopsies (diameter, 0.6 mm; length, 3–4 mm) from a morphologically representative area of interest of the paraffin ‘donor’ blocks were precisely arrayed into a new ‘recipient’ paraffin block using a stereomicroscope and the Beecher TMA instrument (Beecher Instruments, Sun Prairie, WI)<sup>18</sup>. From these (“recipient”) TMA paraffin blocks, 3.0 µm sections were freshly cut and used for further immunohistochemistry. The staining procedure was conducted according to the manufacturer’s instructions on an automated staining system (Leica Bond-III, Leica Biosystems, Wetzlar Germany). Briefly for PD-L1: Pretreatment Buffer H1, rabbit monoclonal anti PD-L1 (SP142) antibody (Spring Bioscience, Pleasanton, CA, USA)<sup>19</sup>. A tonsillectomy specimen served as positive control. A dilution of 1:100 resulted in a strong and distinct membranous staining pattern without unspecific background signal in positive controls (tonsil, Fig. 1). Staining intensity was analyzed using the percentage of positive cells (PP). Positivity for PD-L1 was defined as any unequivocal membranous staining of at least 1% of the tumor cells or the tumor infiltrating immune cells (TIIC)<sup>1,20</sup>. Multiple core’s PP were averaged and rounded to the nearest whole number. Two different authors (K.I. and D.V.), both blinded for the patient’s data, analyzed the percentage of positive tumor cells and TIIC.

**Statistics.** Data was analyzed using descriptive statistics. Analysis of variance (ANOVA) and chi-square tests were performed to analyze baseline characteristics. The relationship between the PD-L1 expression and the clinico-pathologic variables such as TNM classification or tumor grading (which were used in its non-dichotomized form) were correlated using cross tabulation and chi square test. DFS, DSS and OS were compared with Kaplan-Meier survival analyses and log rank tests. SPSS statistics (IBM Corp; Armonk, NY), version 24, was used to assist with statistical analysis. A p-value < 0.05 was considered statistically significant.

## Results

Retrospective chart review enabled identification of 167 patients with malignant salivary gland tumors and a mean age of  $57.2 \pm 18.9$  years (mean  $\pm$  standard deviation, range 8–95 years). Eighty-three patients were women (49.7%), 84 men (50.3%). Tumor localization was in the parotid gland in 118 cases (70.6%), in the submandibular gland in 18 cases (10.8%), in the sublingual gland in one case (0.6%) and in other/accessory salivary glands in 30 patients (18.0%). Overall mean estimated DFS was 121.2 months (95% CI 105.5–137.0 months), DSS 225.7 months (95% CI 208.5–242.9 months) and OS 174.0 months (95% CI 152.4–195.5 months). Patients were followed-up over a mean period of 68.9 months (95% confidence interval (CI) 60.2–77.7 months, range 0–271 months).

As expected the well-established prognostic factors TNM classification, tumor grading, perineural, vascular and lympho-vascular invasion had a highly significant impact on DFS, DSS and OS (all  $p < 0.018$ ).

Baseline characteristics of the patients among PD-L1 positivity and negativity are depicted in Table 1. Of the 167 patients, 28 (16.8%) showed positivity of PD-L1 in tumor cells and 34 (20.4%) in TIIC (Fig. 2). Seventeen patients (10.2%) demonstrated positivity for PD-L1 in both in both tumor cells and TIIC (Table 2). Patients with PD-L1 positive tumor cells and both tumor cells and TIIC positive for PD-L1 showed a higher histologic tumor grade than their negative counterparts ( $p = 0.035$  and  $p = 0.031$ , respectively), whereas there was no further



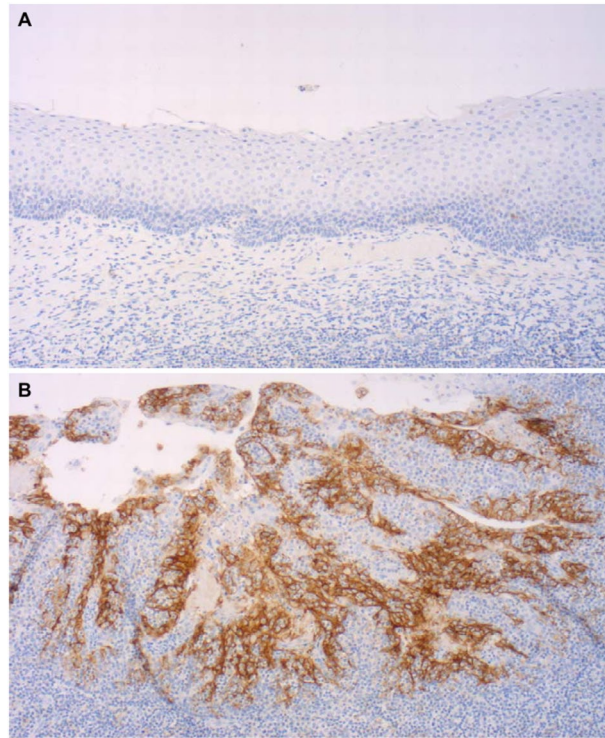

**Figure 1.** Tonsil tissue stained for PD-L1 demonstrating the quality of the applied staining protocol with clearly negative superficial squamous epithelium (A) and strong diffuse staining in reticular crypt epithelial cells (B), consistent with the manufactures specifications.

correlation of PD-L1 expression with baseline characteristics. A trend towards a higher grading was present in TIIC PD-L1 positive tumors ( $p = 0.085$ ). The four different groups of patients with PD-L1 positivity or negativity in tumor cells and/or TIIC (i.e. both tumor and TIIC positive, tumor positive/TIIC negative, tumor negative/TIIC positive, both tumor and TIIC negative) did not show any significant difference with regard to DFS, DSS or OS. Also, PD-L1 expression did not influence patient's outcome if stratified by histologic tumor grading. The extent of immune infiltrate in relation to PD-L1 positivity is given in Table 3. In patients with PD-L1 positive TIIC, extent of immune infiltrate was significantly higher ( $p < 0.001$ ).

PD-L1 expression in tumor cells and TIIC of to the various tumor entities are depicted in Table 4. Outcome analysis with regard to tumor subtype showed a worse DFS (Fig. 3) and OS (Fig. 4) in patients with salivary duct carcinoma and PD-L1 expressing TIIC ( $p = 0.022$  and  $p = 0.003$ , respectively). This was also true with regard to DFS in patients with both SDC cells and TIIC being positive for PD-L1 ( $p = 0.030$ , Fig. 5). Due to the small size of the sub-cohort of patients with salivary duct carcinoma ( $n = 10$ ), a multivariate analysis was not performed. All other subtypes of SGC did not show a relation between PD-L1 expression in tumor cells and/or TIIC and outcome.

## Discussion

Our retrospective analysis of PD-L1 expression in salivary gland carcinoma cells and in its tumor infiltrating immune cells reports the following major findings:

- Expression of PD-L1 (by means  $\geq 1\%$  of the cells with PD-L1 positivity) was present in the salivary gland carcinoma cells of 17% and in the TIIC of 20% of the patients. Ten percent of the patients demonstrated PD-L1 positivity for both tumor cells and TIIC.
- PD-L1 expression in tumor cells and both tumor cells and TIIC was related to a higher tumor grading ( $p = 0.035$  and  $p = 0.030$ , respectively). A trend towards higher grading was also seen for PD-L1 expression in TIICs ( $p = 0.058$ ).
- Patients with salivary duct carcinomas and PD-L1 expressing TIICs showed a significantly worse DFS and OS than their PD-L1 negative counterparts ( $p = 0.022$  and  $p = 0.003$ , respectively), those with both SDC cells and TIIC expressing PD-L1 a significantly worse DFS ( $p = 0.030$ ).

There is scarce literature on the role of PD-L1 in salivary gland carcinomas and only few other studies analyzing prognostic relevance of PD-L1 expression in different types of salivary gland carcinomas<sup>1,6,21–23</sup>. Mukaigawa *et al.* used the same threshold of  $\geq 1\%$  for PD-L1 positivity and demonstrated PD-L1 expression in a slightly higher fraction (23%) of the patient's tumor cells and a moderately lower rate (13%) of the patient's tumor-infiltrating mononuclear cells<sup>1</sup>. Harada *et al.* used a threshold of  $\geq 5\%$  for PD-L1 positivity and detected PD-L1 expression

	PD-L1 in tumor cells			PD-L1 in tumor-infiltrating immune cells			PD-L1 in tumor and tumor-infiltrating immune cells		
	positive (n = 28, 16.8%)	negative (n = 139, 83.2%)	p value	positive (n = 34, 20.4%)	negative (n = 133, 79.6%)	p value	positive (n = 17, 10.2%)	negative (n = 150, 89.8%)	p value
Age	61.5 ± 22.7 years	56.4 ± 18.1 years	0.269	63.1 ± 20.6 years	55.7 ± 18.3 years	0.063	64.5 ± 24.7 years	56.4 ± 18.1 years	0.208
Gender (F/M)	15/13 (53.6/46.4%)	68/71 (48.9/51.1%)	0.653	16/18 (47.1/52.9%)	67/66 (50.4/49.6%)	0.730	9/8 (52.9/47.1%)	74/76 (49.3/51.7%)	0.804
T classification			0.178			0.714			0.376
T1	3 (10.7%)	32 (23.0%)		7 (20.6%)	28 (21.0%)		2 (11.8%)	33 (22.0%)	
T2	12 (42.9%)	29 (20.9%)		12 (35.3%)	29 (21.8%)		8 (47.1%)	33 (22.0%)	
T3	8 (28.6%)	33 (23.7%)		11 (32.4%)	30 (22.6%)		4 (23.5%)	37 (24.7%)	
T4a	3 (10.7%)	17 (12.2%)		3 (8.8%)	17 (12.8%)		3 (17.6%)	17 (11.3%)	
T4b	0	3 (2.2%)		1 (2.9%)	2 (1.5%)		0	3 (2.0%)	
Tx	2 (7.1%)	25 (18.0%)		0	27 (20.3%)		0	27 (18.0%)	
N classification			0.894			0.723			0.681
N0	11 (39.3%)	53 (38.1%)		14 (41.2%)	50 (37.6%)		6 (35.3%)	58 (38.6%)	
N1	1 (3.6%)	6 (4.3%)		2 (5.9%)	5 (3.8%)		1 (5.9%)	6 (4.0%)	
N2a	2 (7.1%)	6 (4.3%)		3 (8.9%)	5 (3.8%)		1 (5.9%)	7 (4.7%)	
N2b	6 (21.4%)	21 (15.2%)		8 (23.5%)	19 (14.2%)		5 (29.4%)	22 (14.7%)	
Nx	8 (28.6%)	53 (38.1%)		7 (20.5%)	54 (40.6%)		4 (23.5%)	57 (38.0%)	
M classification			0.073			0.904			0.543
M0	18 (64.3%)	111 (79.9%)		26 (76.5%)	103 (77.4%)		12 (70.6%)	117 (78.0%)	
M1	10 (35.7%)	28 (20.1%)		8 (23.5%)	30 (22.6%)		5 (29.4%)	33 (22.0%)	
Mx	0	0		0	0		0	0	
Grading			0.035*			0.058			0.031*
G1	6 (21.4%)	56 (40.3%)		11 (32.4%)	51 (38.3%)		2 (11.8%)	60 (40.0%)	
G2	4 (14.3%)	29 (20.9%)		3 (8.8%)	30 (22.6%)		3 (17.6%)	30 (20.0%)	
G3	18 (64.3%)	52 (37.4%)		20 (58.8%)	50 (37.6%)		12 (70.6%)	58 (38.7%)	
Gx	0	2 (1.4%)		0	2 (1.5%)		0	2 (1.3%)	
Perineural invasion			0.096			0.054			0.305
Pn0	18 (64.3%)	63 (45.3%)		22 (64.7%)	59 (44.3%)		11 (64.7%)	70 (46.7%)	
Pn1	10 (35.7%)	71 (51.1%)		12 (35.3%)	69 (51.9%)		6 (25.3%)	75 (50.0%)	
Pnx	0	5 (3.6%)		0	5 (3.8%)		0	5 (3.3%)	
Lymphatic vessel invasion			0.515			0.230			0.404
L0	19 (67.9%)	99 (71.2%)		22 (64.7%)	96 (72.2%)		11 (64.7%)	107 (71.4%)	
L1	9 (32.1%)	35 (25.2%)		12 (35.3%)	32 (24.0%)		6 (35.3%)	38 (25.3%)	
Lx	0	5 (3.6%)		0	5 (3.8%)		0	5 (3.3%)	
Blood vessel invasion			0.056			0.891			1.000
V0	22 (78.6%)	122 (87.8%)		30 (88.2%)	114 (85.7%)		15 (88.2%)	129 (86.0%)	
V1	6 (21.4%)	12 (8.6%)		4 (11.8%)	14 (10.5%)		2 (11.8%)	16 (10.7%)	
Vx	0	5 (3.6%)		0	5 (3.8%)		0	5 (3.3%)	

**Table 1.** Characteristics of patients of with salivary gland carcinomas (n = 167) with respect to PD-L1 expression in tumor cells and tumor-infiltrating immune cells. Chi-square test: A p-value < 0.05 is considered significant.

in 51.1% of the patients with salivary gland carcinomas<sup>22</sup>. Other groups, which analyzed the immunoprofile of adenoid-cystic carcinoma, did not find any expression of PD-L1<sup>6</sup> or PD-1 positive SGC infiltrating T cells<sup>23</sup>. In our data, PD-L1 positivity of TIIC was furthermore associated with more extensive immune infiltrate. Consistent with the findings of Mukaigawa *et al.*<sup>1</sup>, PD-L1 expression in tumor cells and TIIC was associated with higher histological grading of SGC. However, a correlation with AJCC/UICC stage as reported by Harada *et al.* for membranous PD-L1 positivity<sup>22</sup> or a correlation with age, sex, tumor localization, T and N stage as found by Mukaigawa *et al.*<sup>1</sup> could not be confirmed with our data.

There is an ongoing debate about the prognostic role of PD-L1 (i.e. the prognostic implication of PD-L1 expression apart from the treatment with PD-1/PD-L1 blockers) with both favorable and unfavorable outcomes being reported in various malignancies<sup>24–28</sup>. Most of these authors conclude a negative impact of PD-L1 on outcome, which seems, looking to the data of Mukaigawa *et al.*<sup>1</sup> and Harada *et al.*<sup>22</sup>, also to be true for salivary gland carcinomas. This effect is explained by its role as an immunosuppressive molecule, which interacts with the PD-1 receptor and leads to tumor protection and immunotolerance<sup>29–31</sup>. Indeed, the link between PD-L1 expression in both tumor and immune cells can roughly be explained by interferon gamma, which is produced by the tumor infiltrating immune cells and is one of the molecular mechanisms inducing PD-L1 expression<sup>25,32,33</sup>. The





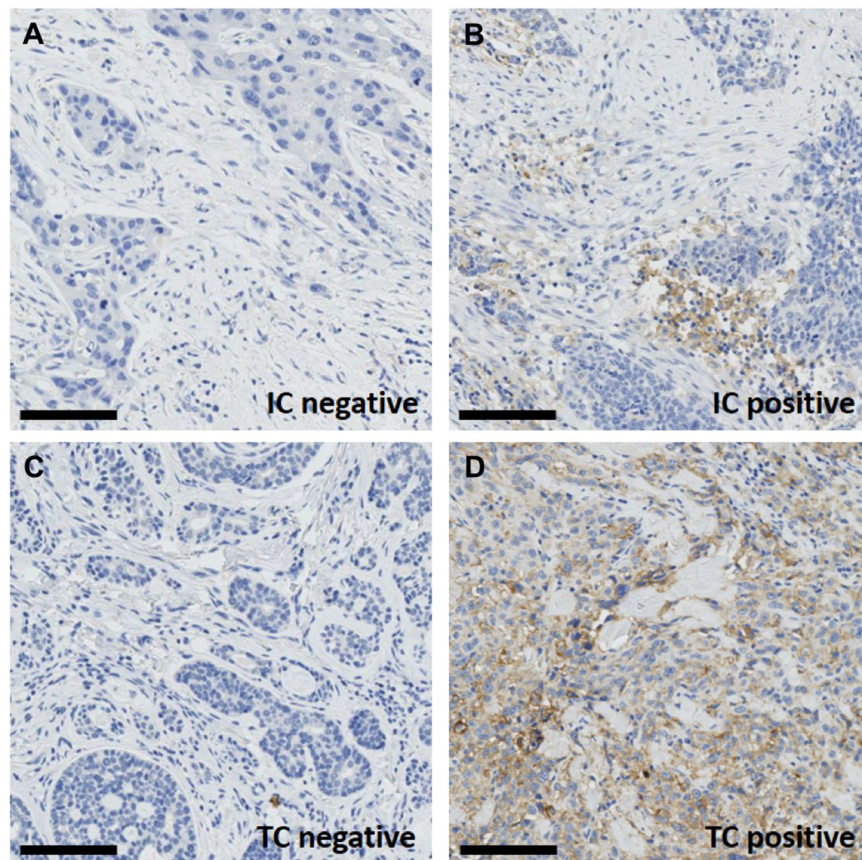

**Figure 2.** Representative immunohistochemical staining of salivary gland carcinoma demonstrating immunoreactivity in for PD-L1 in tumor-infiltrating immune cells ((B) corresponding H&E staining (A)) and in tumor cells ((D) corresponding H&E staining (C)). (A,B and C,D) are two different patients. Scale bar 100 μm, IC = immune cells, TC = tumor cells.

		Tumor cells	
		PD-L1 negative (n = 139)	PD-L1 positive (n = 28)
Tumor-infiltrating immune cells	PD-L1 negative (n = 133)	122 (73.0%)	11 (6.6%)
	PD-L1 positive (n = 34)	17 (10.2%)	17 (10.2%)

**Table 2.** PD-L1 positivity in tumor cells versus tumor-infiltrating immune cells of different salivary gland carcinomas (n = 167).

		PD-L1		
		Tu+/TIIC+ (n = 17)	Tu+/TIIC− (n = 11)	Tu−/TIIC+ (n = 17)
Intensity of immune infiltrate	0 (n = 6)	0	6 (54.5%)	0
	1 (n = 14)	2 (11.8%)	3 (27.3%)	9 (53.0%)
	2 (n = 19)	12 (70.6%)	2 (18.2%)	5 (29.4%)
	3 (n = 6)	3 (17.6%)	0	3 (17.6%)

**Table 3.** Extent of immune infiltrate versus PD-L1 positivity in tumor cells and tumor-infiltrating immune cells of different salivary gland carcinomas (n = 167).

prognostic relevance of PD-L1 in our study is limited to patients with salivary duct carcinomas, demonstrating an adverse effect on outcome in patient with PD-L1 positivity of TIIC.

Salivary duct carcinoma (SDC) is a relatively rare, highly aggressive subtype of SGC, which most likely arises from the ductal epithelium and accounts for about 1–3% of all salivary gland malignancies<sup>5,34–36</sup>. It has one of the

	PD-L1 positivity in	
	tumor cells	tumor-infiltrating immune cells
Mucoepidermoid carcinoma (n = 36)	9 (25%)	13 (36%)
Adenoid cystic carcinoma (n = 36)	3 (8%)	1 (3%)
Acinic cell carcinoma (n = 30)	4 (13%)	6 (20%)
Adenocarcinoma NOS (n = 12)	2 (17%)	4 (33%)
Epithelial-myoepithelial carcinoma (n = 11)	0	2 (2%)
Salivary duct carcinoma (n = 10)	3 (30%)	4 (40%)
Carcinoma ex pleomorphic adenoma (n = 10)	1 (10%)	0
Polymorphous low grade adenocarcinoma (n = 7)	1 (14%)	0
Basal cell adenocarcinoma (n = 3)	1 (33%)	0
Squamous cell carcinoma (n = 2)	1 (50%)	1 (50%)
Small cell carcinoma (n = 2)	1 (50%)	1 (50%)
Large cell carcinoma (n = 1)	1 (100%)	1 (100%)
Lymphoepithelial carcinoma (n = 1)	1 (100%)	1 (100%)
All carcinomas (n = 167)	28 (17%)	34 (20%)

**Table 4.** PD-L1 positivity in tumor cells and tumor-infiltrating immune cells of different salivary gland carcinomas (n = 167). Patients with oncocytic carcinoma (n = 2), myoepithelial carcinoma (n = 2), cystadenocarcinoma (n = 1) and carcinosarcoma (n = 1) did not show any PD-L1 positivity in either tumor cells or tumor-infiltrating immune cells.



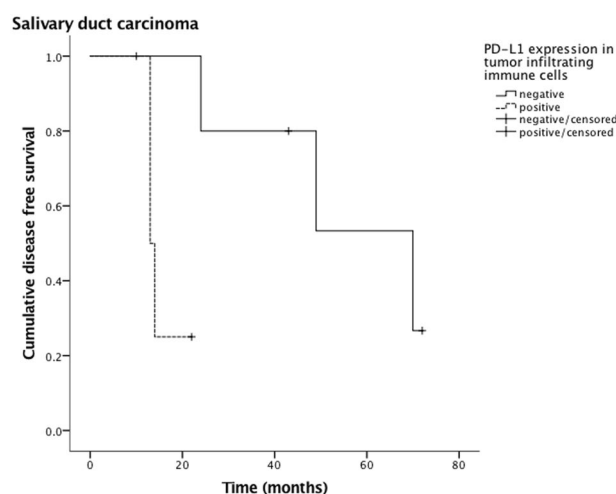

**Figure 3.** Disease-free survival of tumor infiltrating immune cell (TIIC) PD-L1 positive and negative patients with salivary duct carcinoma. The statistical difference is significant (p = 0.022).

worst outcomes within the group of SGC. Patients with SDC show rapid progression of disease and a high incidence of metastasis (distant metastatic disease in 40–70%), which leads to tumor-related death within 3 years in the majority of the patients<sup>37–39</sup>. Due to its very low incidence, literature is limited to small retrospective studies and the optimal treatment remains still unclear, especially given the fact that current adjuvant treatments do not have a detectable impact on survival and the effect of chemotherapies for unresectable or metastatic tumors remains minimal<sup>1,5–8</sup>.

Looking at the paucity of literature on SDC, it is difficult to discuss our findings by reviewing of the contemporary literature. To our knowledge, there is only one article considering PD-L1 receptor expression as a prognostic factor of SDC, which studied 67 patients with SDC or SDC ex pleomorphic adenoma. However, the authors Haderlein *et al.* failed to demonstrate a significant relationship between PD-L1 receptor expression and outcome of patients with SDC<sup>21</sup>. A more recent study by Sato *et al.* analyzed a small collective of 12 patients with SDC and found an unfavorable prognosis in patients with PD-L1 positive tumor cells<sup>40</sup>. Invasive ductal carcinoma of the breast, furthermore, resembles SDC and shows similar immunohistochemical staining patterns<sup>37,41,42</sup>. It is well known that PD-L1 expression in ductal carcinoma of the breast is correlated with high-risk features such as tumor grading and therefore could be an indicator of advanced stage and poor prognosis<sup>30,43,44</sup>. The adverse effect of PD-L1 expression in TIIC on outcome in the context of invasive ductal breast cancer can be explained by the following effects: An inhibition of T lymphocyte clonal expansion either by reverse signaling processes or by inhibition of other T lymphocytes by binding to its receptors (T cell-T cell interaction)<sup>30,45,46</sup>.



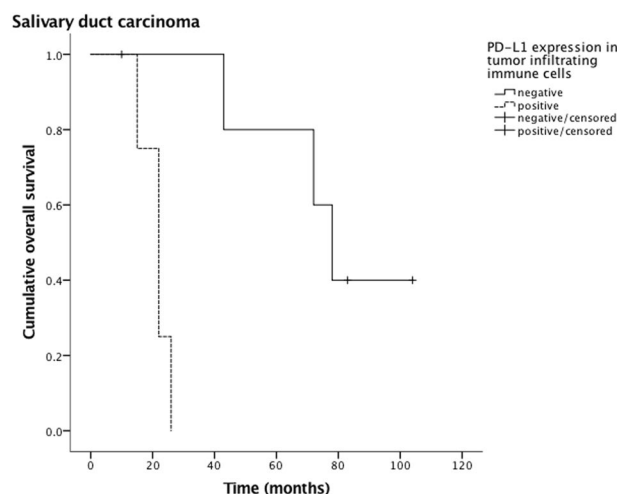

**Figure 4.** Overall survival of tumor infiltrating immune cell (TIIC) PD-L1 positive and negative patients with salivary duct carcinoma. The statistical difference is significant ( $p = 0.003$ ).



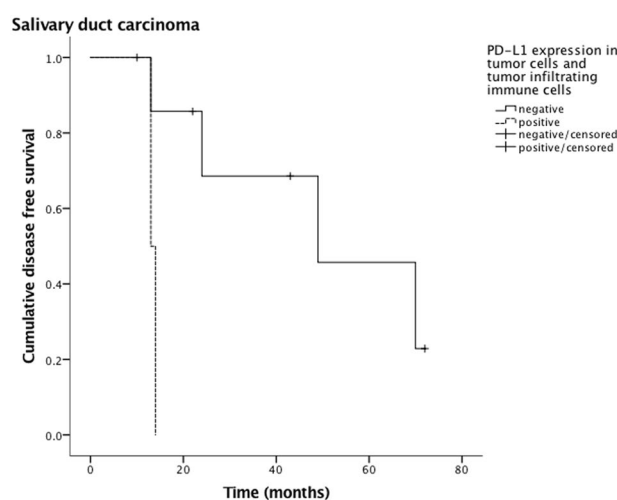

**Figure 5.** Disease-free survival of both PD-L1 positive salivary duct carcinoma cells and TIIC. The statistical difference is significant ( $p = 0.030$ ).

Our study has several limitations: It is a retrospective study on a robust number of SGCs, which consists of several different tumor entities. Consequently, the subgroups of the different entities are small. However, the statistical findings in the rare, but clinically relevant subgroup of SDC are significant. These findings merit evaluation in more detailed studies with larger numbers of SDC in a multicenter setting, which might be applicable to future studies on the usefulness of treatment with PD-1/PD-L1 inhibitors in SGC, or SDC in particular.

## References

1. Mukaigawa, T. *et al.* Programmed death ligand-1 expression is associated with poor disease free survival in salivary gland carcinomas. *J Surg Oncol* **114**, 36–43, <https://doi.org/10.1002/jso.24266> (2016).
2. Speight, P. M. & Barrett, A. W. Salivary gland tumours. *Oral Dis* **8**, 229–240 (2002).
3. Garden, A. S. *et al.* Postoperative radiotherapy for malignant tumors of the parotid gland. *Int J Radiat Oncol Biol Phys* **37**, 79–85 (1997).
4. Terhaard, C. H. *et al.* The role of radiotherapy in the treatment of malignant salivary gland tumors. *Int J Radiat Oncol Biol Phys* **61**, 103–111, <https://doi.org/10.1016/j.ijrobp.2004.03.018> (2005).
5. Osborn, V. *et al.* Characterization, treatment and outcomes of salivary ductal carcinoma using the National Cancer Database. *Oral Oncol* **71**, 41–46, <https://doi.org/10.1016/j.oraloncology.2017.05.005> (2017).
6. Sridharan, V. *et al.* Immune Profiling of Adenoid Cystic Carcinoma: PD-L2 Expression and Associations with Tumor-Infiltrating Lymphocytes. *Cancer Immunol Res* **4**, 679–687, <https://doi.org/10.1158/2326-6066.CIR-16-0031> (2016).
7. Laurie, S. A., Ho, A. L., Fury, M. G., Sherman, E. & Pfister, D. G. Systemic therapy in the management of metastatic or locally recurrent adenoid cystic carcinoma of the salivary glands: a systematic review. *Lancet Oncol* **12**, 815–824, [https://doi.org/10.1016/S1470-2045\(10\)70245-X](https://doi.org/10.1016/S1470-2045(10)70245-X) (2011).
8. Alberts, D. S., Manning, M. R., Coulthard, S. W., Koopmann, C. F. & Herman, T. S. Adriamycin/cis-platinum/cyclophosphamide combination chemotherapy for advanced carcinoma of the parotid gland. *Cancer* **47**, 645–648 (1981).



9. Topalian, S. L., Taube, J. M., Anders, R. A. & Pardoll, D. M. Mechanism-driven biomarkers to guide immune checkpoint blockade in cancer therapy. *Nat Rev Cancer* **16**, 275–287, <https://doi.org/10.1038/nrc.2016.36> (2016).
10. Dolan, D. E. & Gupta, S. PD-1 pathway inhibitors: changing the landscape of cancer immunotherapy. *Cancer Control* **21**, 231–237 (2014).
11. Outh-Gauer, S. *et al.* Current events in immunotherapy for upper aerodigestive tract cancer. *Ann Pathol* **37**, 79–89, <https://doi.org/10.1016/j.annpat.2016.12.013> (2017).
12. Iwai, Y. *et al.* Involvement of PD-L1 on tumor cells in the escape from host immune system and tumor immunotherapy by PD-L1 blockade. *Proc Natl Acad Sci USA* **99**, 12293–12297, <https://doi.org/10.1073/pnas.192461099> (2002).
13. Dong, H. *et al.* Tumor-associated B7-H1 promotes T-cell apoptosis: a potential mechanism of immune evasion. *Nat Med* **8**, 793–800, <https://doi.org/10.1038/nm730> (2002).
14. Mosconi, C. *et al.* Immunohistochemical investigations on the expression of programmed cell death ligand 1, human leukocyte antigens G and E, and granzyme B in intraoral mucocutaneous carcinoma. *Arch Oral Biol* **83**, 55–62, <https://doi.org/10.1016/j.archoralbio.2017.07.004> (2017).
15. Vital, D., Ikenberg, K., Moch, H., Roessle, M. & Huber, G. F. The expression of the Cancer Testis Antigen MAGE A4: A Favorable Prognostic Biomarker in Salivary Gland Carcinomas Related to Low Tumor Grading. *Laryngoscope Investigative Otolaryngology* **3**, 182–190 (2018).
16. Brandwein, M. S., Ferlito, A., Bradley, P. J., Hille, J. J. & Rinaldo, A. Diagnosis and classification of salivary neoplasms: pathologic challenges and relevance to clinical outcomes. *Acta Otolaryngol* **122**, 758–764 (2002).
17. Szanto, P. A., Luna, M. A., Tortoledo, M. E. & White, R. A. Histologic grading of adenoid cystic carcinoma of the salivary glands. *Cancer* **54**, 1062–1069 (1984).
18. Storz-Schweizer, M. & Moch, H. In *Molecular Genetic Pathology* (eds Cheng, L. & Zhang, D. Y.) Ch. Chapter 4, 133–140 (Humana Press, 2008).
19. Ruf, M., Moch, H. & Schraml, P. PD-L1 expression is regulated by hypoxia inducible factor in clear cell renal cell carcinoma. *Int J Cancer* **139**, 396–403, <https://doi.org/10.1002/ijc.30077> (2016).
20. Scheel, A. H. *et al.* Predictive PD-L1 immunohistochemistry for non-small cell lung cancer: Current state of the art and experiences of the first German harmonization study. *Pathologe* **37**, 557–567, <https://doi.org/10.1007/s00292-016-0189-1> (2016).
21. Haderlein, M. *et al.* Impact of postoperative radiotherapy and HER2/new overexpression in salivary duct carcinoma: A monocentric clinicopathologic analysis. *Strahlenther Onkol* **193**, 961–970, <https://doi.org/10.1007/s00066-017-1196-8> (2017).
22. Harada, K., Ferdous, T. & Ueyama, Y. PD-L1 expression in malignant salivary gland tumors. *BMC Cancer* **18**, 156, <https://doi.org/10.1186/s12885-018-4069-3> (2018).
23. Lemound, J. *et al.* Cytogenetic and immunohistochemical biomarker profiling of therapy-relevant factors in salivary gland carcinomas. *J Oral Pathol Med* **45**, 655–663, <https://doi.org/10.1111/jop.12429> (2016).
24. Zandberg, D. P. & Strome, S. E. The role of the PD-L1:PD-1 pathway in squamous cell carcinoma of the head and neck. *Oral Oncol* **50**, 627–632, <https://doi.org/10.1016/j.oraloncology.2014.04.003> (2014).
25. Schaper, K., Köther, B., Hesse, K., Satzger, I. & Gutzmer, R. The Pattern and Clinicopathological Correlates of PD-L1 Expression in Cutaneous Squamous Cell Carcinoma. *Br J Dermatol*, <https://doi.org/10.1111/bjd.14955> (2016).
26. Lyford-Pike, S. *et al.* Evidence for a role of the PD-1:PD-L1 pathway in immune resistance of HPV-associated head and neck squamous cell carcinoma. *Cancer Res* **73**, 1733–1741, <https://doi.org/10.1158/0008-5472.CAN-12-2384> (2013).
27. Kim, H. S. *et al.* Association Between PD-L1 and HPV Status and the Prognostic Value of PD-L1 in Oropharyngeal Squamous Cell Carcinoma. *Cancer Res Treat* **48**, 527–536, <https://doi.org/10.4143/crt.2015.249> (2016).
28. Badoual, C. *et al.* PD-1-expressing tumor-infiltrating T cells are a favorable prognostic biomarker in HPV-associated head and neck cancer. *Cancer Res* **73**, 128–138, <https://doi.org/10.1158/0008-5472.CAN-12-2606> (2013).
29. Ohigashi, Y. *et al.* Clinical significance of programmed death-1 ligand-1 and programmed death-1 ligand-2 expression in human esophageal cancer. *Clin Cancer Res* **11**, 2947–2953, <https://doi.org/10.1158/1078-0432.CCR-04-1469> (2005).
30. Ghebeh, H. *et al.* The B7-H1 (PD-L1) T lymphocyte-inhibitory molecule is expressed in breast cancer patients with infiltrating ductal carcinoma: correlation with important high-risk prognostic factors. *Neoplasia* **8**, 190–198, <https://doi.org/10.1593/neo.05733> (2006).
31. Slater, N. A. & Googe, P. B. PD-L1 expression in cutaneous squamous cell carcinoma correlates with risk of metastasis. *J Cutan Pathol* **43**, 663–670, <https://doi.org/10.1111/cup.12728> (2016).
32. Lipson, E. J. *et al.* PD-L1 expression in the Merkel cell carcinoma microenvironment: association with inflammation, Merkel cell polyomavirus and overall survival. *Cancer Immunol Res* **1**, 54–63, <https://doi.org/10.1158/2326-6066.CIR-13-0034> (2013).
33. Taube, J. M. *et al.* Colocalization of inflammatory response with B7-h1 expression in human melanocytic lesions supports an adaptive resistance mechanism of immune escape. *Sci Transl Med* **4**, 127ra137, <https://doi.org/10.1126/scitranslmed.3003689> (2012).
34. Otsuka, K. *et al.* Clinical Outcomes and Prognostic Factors for Salivary Duct Carcinoma: A Multi-Institutional Analysis of 141 Patients. *Ann Surg Oncol* **23**, 2038–2045, <https://doi.org/10.1245/s10434-015-5082-2> (2016).
35. Mifsud, M. *et al.* Salivary Duct Carcinoma of the Parotid: Outcomes with a Contemporary Multidisciplinary Treatment Approach. *Otolaryngol Head Neck Surg* **154**, 1041–1046, <https://doi.org/10.1177/0194599816636812> (2016).
36. Al-Qahtani, K. H. *et al.* Clinicopathological features and treatment outcomes of the rare, salivary duct carcinoma of parotid gland. *J Otolaryngol Head Neck Surg* **45**, 32, <https://doi.org/10.1186/s40463-016-0146-2> (2016).
37. Hosai, A. S., Fan, C., Barnes, L. & Myers, E. N. Salivary duct carcinoma. *Otolaryngol Head Neck Surg* **129**, 720–725, <https://doi.org/10.1016/S0194-59980301386-X> (2003).
38. Jaehne, M. *et al.* Clinical and immunohistologic typing of salivary duct carcinoma: a report of 50 cases. *Cancer* **103**, 2526–2533, <https://doi.org/10.1002/cncr.21116> (2005).
39. Roh, J. L. *et al.* Prognostic factors and oncologic outcomes of 56 salivary duct carcinoma patients in a single institution: high rate of systemic failure warrants targeted therapy. *Oral Oncol* **50**, e64–66, <https://doi.org/10.1016/j.oraloncology.2014.08.010> (2014).
40. Sato, F. *et al.* The expression of programmed death ligand-1 could be related with unfavorable prognosis in salivary duct carcinoma. *J Oral Pathol Med* **47**, 683–690, <https://doi.org/10.1111/jop.12722> (2018).
41. McHugh, J. B., Visscher, D. W. & Barnes, E. L. Update on selected salivary gland neoplasms. *Arch Pathol Lab Med* **133**, 1763–1774, <https://doi.org/10.1043/1543-2165-133.11.1763> (2009).
42. Etges, A., Pinto, D. S., Kowalski, L. P., Soares, F. A. & Araújo, V. C. Salivary duct carcinoma: immunohistochemical profile of an aggressive salivary gland tumour. *J Clin Pathol* **56**, 914–918 (2003).
43. Mittendorf, E. A. *et al.* PD-L1 expression in triple-negative breast cancer. *Cancer Immunol Res* **2**, 361–370, <https://doi.org/10.1158/2326-6066.CIR-13-0127> (2014).
44. Cimino-Mathews, A. *et al.* PD-L1 (B7-H1) expression and the immune tumor microenvironment in primary and metastatic breast carcinomas. *Hum Pathol* **47**, 52–63, <https://doi.org/10.1016/j.humpath.2015.09.003> (2016).
45. Dong, H. & Chen, L. B7-H1 pathway and its role in the evasion of tumor immunity. *J Mol Med (Berl)* **81**, 281–287, <https://doi.org/10.1007/s00109-003-0430-2> (2003).
46. Seo, S. K. *et al.* Co-inhibitory role of T-cell-associated B7-H1 and B7-DC in the T-cell immune response. *Immunol Lett* **102**, 222–228, <https://doi.org/10.1016/j.imlet.2005.09.007> (2006).

### Author Contributions

D.V., K.I., M.R. and G.F.H. designed the study. D.V. and K.I. collected data. M.R. and G.F.H. supervised data collection. D.V., K.I., H.M., M.R. and G.F.H. analyzed data. D.V. and K.I. wrote the main manuscript text and prepared the figures. H.M., M.R. and G.F.H. critically revised the manuscript. H.M., M.R. and G.F.H. supervised the study.

### Additional Information

**Competing Interests:** The authors declare no competing interests.

**Publisher's note:** Springer Nature remains neutral with regard to jurisdictional claims in published maps and institutional affiliations.



**Open Access** This article is licensed under a Creative Commons Attribution 4.0 International License, which permits use, sharing, adaptation, distribution and reproduction in any medium or format, as long as you give appropriate credit to the original author(s) and the source, provide a link to the Creative Commons license, and indicate if changes were made. The images or other third party material in this article are included in the article's Creative Commons license, unless indicated otherwise in a credit line to the material. If material is not included in the article's Creative Commons license and your intended use is not permitted by statutory regulation or exceeds the permitted use, you will need to obtain permission directly from the copyright holder. To view a copy of this license, visit <http://creativecommons.org/licenses/by/4.0/>.

© The Author(s) 2019