



**University of
Zurich**^{UZH}

**Zurich Open Repository and
Archive**

University of Zurich
University Library
Strickhofstrasse 39
CH-8057 Zurich
www.zora.uzh.ch

Year: 2019

Feasibility of iliosacral screw placement in patients with upper sacral dysplasia

Laux, Christoph J ; Weigelt, Lizzy ; Osterhoff, Georg ; Slankamenac, Ksenija ; Werner, Clément M L

Abstract: BACKGROUND Exact knowledge of the sacral anatomy is crucial for the percutaneous insertion of iliosacral screws. However, dysplastic anatomical patterns are common. In addition to a preoperative computed tomography (CT) analysis, conventional radiographic measures may help to identify upper sacral dysplasia and to avoid damage to surrounding structures. Aiming to further increase safety in percutaneous iliosacral screw placement in the presence of sacral dysmorphism, this study examined the prevalence of previously established radiographic signs and, in addition, defined the "critical SI angle" as a new radiographic criterion. **METHODS** Pelvic CT scans of 98 consecutive trauma patients were analysed. Next to assessment of established signs indicating upper sacral dysplasia, the critical sacroiliac (SI) angle was defined in standardized pelvic outlet views. **RESULTS** The critical SI angle significantly correlates with the presence of mammillary bodies and an intraarticular vacuum phenomenon. With a cut-off value of -14.2° , the critical SI angle detects the feasibility of a safe iliosacral screw insertion in pelvic outlet views with a sensitivity of 85.9% and a specificity of 85.7%. **CONCLUSIONS** The critical SI angle can support the decision-making when planning iliosacral screw fixation. The clinical value of the established signs of upper sacral dysplasia remains uncertain.

DOI: <https://doi.org/10.1186/s13018-019-1472-7>

Posted at the Zurich Open Repository and Archive, University of Zurich

ZORA URL: <https://doi.org/10.5167/uzh-178939>

Journal Article

Published Version



The following work is licensed under a Creative Commons: Attribution 4.0 International (CC BY 4.0) License.

Originally published at:

Laux, Christoph J; Weigelt, Lizzy; Osterhoff, Georg; Slankamenac, Ksenija; Werner, Clément M L (2019). Feasibility of iliosacral screw placement in patients with upper sacral dysplasia. *Journal of Orthopaedic Surgery and Research*, 14(1):418.

DOI: <https://doi.org/10.1186/s13018-019-1472-7>

RESEARCH ARTICLE

Open Access



Feasibility of iliosacral screw placement in patients with upper sacral dysplasia

Christoph J. Laux^{1*} , Lizzy Weigelt^{2†}, Georg Osterhoff^{1,3}, Ksenija Slankamenac⁴ and Clément M. L. Werner¹

Abstract

Background: Exact knowledge of the sacral anatomy is crucial for the percutaneous insertion of iliosacral screws. However, dysplastic anatomical patterns are common. In addition to a preoperative computed tomography (CT) analysis, conventional radiographic measures may help to identify upper sacral dysplasia and to avoid damage to surrounding structures. Aiming to further increase safety in percutaneous iliosacral screw placement in the presence of sacral dysmorphism, this study examined the prevalence of previously established radiographic signs and, in addition, defined the “critical SI angle” as a new radiographic criterion.

Methods: Pelvic CT scans of 98 consecutive trauma patients were analysed. Next to assessment of established signs indicating upper sacral dysplasia, the critical sacroiliac (SI) angle was defined in standardized pelvic outlet views.

Results: The critical SI angle significantly correlates with the presence of mammillary bodies and an intraarticular vacuum phenomenon. With a cut-off value of -14.2° , the critical SI angle detects the feasibility of a safe iliosacral screw insertion in pelvic outlet views with a sensitivity of 85.9% and a specificity of 85.7%.

Conclusions: The critical SI angle can support the decision-making when planning iliosacral screw fixation. The clinical value of the established signs of upper sacral dysplasia remains uncertain.

Keywords: Iliosacral screw placement, Pelvic ring injury, Upper sacral dysplasia, Sacral dysmorphism, Radiographic signs, Safety

Introduction

Exact knowledge of the sacral anatomy is crucial for the percutaneous insertion of iliosacral screws for fixation of posterior pelvic ring injuries. Despite its widespread use, this technique remains demanding. Due to the long screw trajectory and the proximity of neurovascular structures, even deviations of only a few degrees bear the risk of a cortical breach and neurovascular complications. This is true especially in patients with a dysmorphic upper sacral anatomy [1]. The lumbosacral nerve roots are the structures most at risk [1–3]. Miller and Routt identified radiographic signs indicating upper sacral dysmorphism on pelvic outlet and lateral plain films (collinearity, mammillary processes, noncircular and misshapen anterior first sacral neuroforamina, residual disc space S1/S2) [4]. However, their reliability

and clinical value for preoperative planning of iliosacral screw fixation remains unknown. To achieve adequate and safe fixation in dysplastic upper sacral segments, iliosacral screw insertion into the S2 segment was recommended [5–8]. As such dysplastic patterns are very common [9–11], preoperative computed tomography (CT) analysis is regarded to be mandatory in order to identify them and to consequently avoid damage to surrounding structures [6].

Aiming to further increase safety in percutaneous iliosacral screw placement in the presence of sacral dysmorphism, this study examined the prevalence of previously established radiographic signs and, in addition, defined the “critical SI angle” as a new radiographic criterion in this context.

Material and methods

Patients

For this retrospective cohort study, pelvic computed tomography (CT) scans of consecutive trauma patients

* Correspondence: christoph.laux@me.com

[†]Christoph J. Laux and Lizzy Weigelt contributed equally to this work.

¹Department of Trauma Surgery, University Hospital Zurich, University of Zurich, Rämistrasse 100, 8091 Zurich, Switzerland

Full list of author information is available at the end of the article



younger than 50 years of age, who were transferred to our level I trauma centre between January 2010 and December 2012, were analysed. To facilitate our measurements, only those patients without a significant pelvic trauma (Young and Burgess LC II, LC III, APC II, APC III and VS type injuries), without dislocated or intraarticular sacral fractures and without ankylosis of the sacroiliac (SI) joints were included. In patients with metallic implants in the posterior pelvic ring or the lumbosacral junction, the affected side was excluded due to image artefacts. All patients beyond the age of 50 years were excluded to reduce a possible image bias due to degenerative alterations of the pelvic ring such as osteophytic extensions or static compensatory mechanisms that are associated with degenerative disc disease. Ninety-eight patients were included. Three SI joints were excluded because of unilateral fractures with joint involvement. A lumbosacral transitional vertebra impeded the radiological measurements in two SI joints, which were excluded accordingly. Thus, 191 SI joints were considered in the analysis.

Radiological analysis

In the acute trauma setting, plain radiographs are associated with poor projections and visualization due to insufficient patient positioning and extracorporeal foreign material. In order to obtain comparable views of the pelvis without obstructive extracorporeal items, we acquired standardized outlet views generated from three-dimensional reconstructions of the CT image data using maximum intensity projections (MIP) of the pelvis (Fig. 1). Due to the individual spinopelvic geometry, the sagittal projection angle needed for a “true” pelvic outlet view is individual [12]. Images were aligned accordingly using a multiplanar reformation (MPR) tool to achieve a projection of the symphysis on the median sagittal plain with the upper rim centred on the body of the S2 vertebra [13]. The coronal and axial CT planes were adjusted to

the axis of the S1 vertebra to best detect and visualize mammillary bodies and non-spherical neuroforamina. Radiographic signs indicating upper sacral dysmorphism as defined by Miller and Routt as well as the presence of an intraarticular vacuum phenomenon as a possible indicator of joint degeneration were assessed (Fig. 2).

The authors did assess the technical feasibility of an iliosacral S1 screw based on reconstructed outlet views. If a horizontal screw (parallel to the S1 vertebral end plate) with a 7.3-mm diameter aiming at the S1 vertebral body was fully covered by bone, screw placement was rated to be feasible. If the screw was only partially uncovered by bone in a horizontal manner, but sufficient bony coverage within the S1 vertebra could be achieved by using a modified, ascending screw trajectory, screw placement was rated to be limitedly feasible. If, irrespective of the screw angulation, no sufficient bony coverage could be attained, screw placement was judged as impossible.

For further anatomic evaluation, the critical sacroiliac (SI) angle was defined (Fig. 3). The first ray of this angle is a horizontal line parallel to the S1 vertebral end plate. The second ray connects the centre of the S1 vertebral end plate with the most lateral portion of the sacral ala before constituting the SI joint. The angle was measured by the first and senior authors CL, LW and CW as exemplified in Fig. 4.

Statistical analysis

Data was collected in spreadsheets (Microsoft Excel 2010, Microsoft Corporation, Redmond, USA). All statistical analyses were performed using Stata software (version 14, StataCorp. LLC, College Station, Texas). Both the distribution of independent variables and the association of the critical SI angle with the established signs of sacral dysmorphism were assessed with descriptive statistics. We compared all endpoints between groups using simple and multivariable logistic regression models



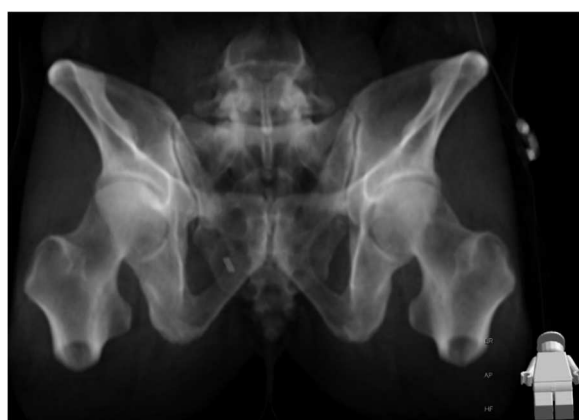

Fig. 1 Reconstruction of an outlet ap-view from a full body CT scan using maximum intensity projections (MIP)



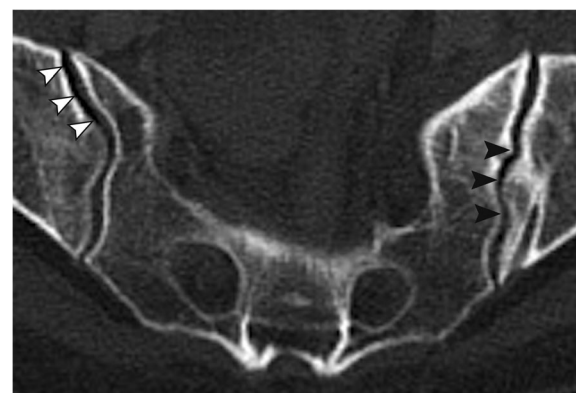

Fig. 2 Intraarticular vacuum phenomenon as a sign of joint degeneration (white arrow heads) and a tongue-in-groove pattern (black arrow heads) as a sign for upper sacral dysplasia [4]

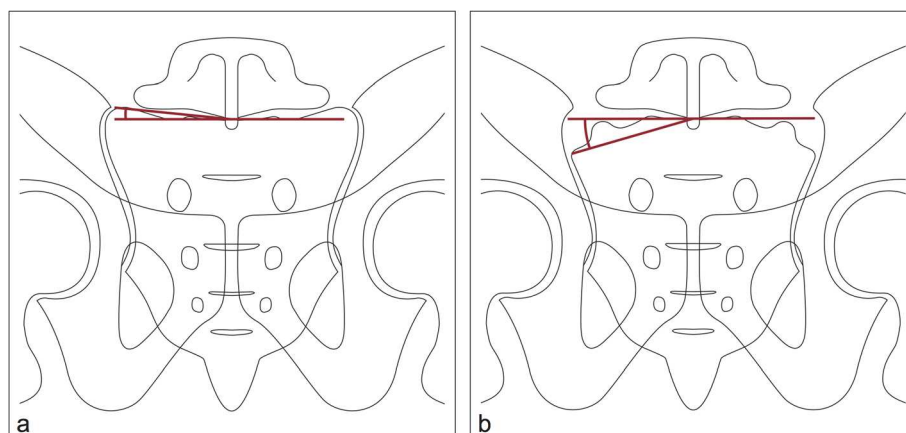

Fig. 3 Illustration of the critical SI angle in a normal (a) and a dysplastic (b) upper sacral segment

adjusting for potential confounders such as age and sex. In multiple testing, the significance level was corrected according to Bonferroni using a p value < 0.017 . The cut-off value for the critical SI angle was calculated using the area under the curve (AUC). In addition, the interobserver reliability using Cohen's kappa [14] and the intraclass correlation coefficient were determined [15].

Results

The study population showed a median age of $34 (\pm 11)$ years and a sex ratio (m:f) of 1.5. The critical SI angle is significantly associated with the presence of mammillary bodies on both sides (Table 1). However, none of the other signs of sacral dysmorphism as described by Routt et al. were found to correlate with it. Furthermore, the critical SI angle was demonstrated to be associated with the presence of an intraarticular vacuum phenomenon in the SI joints (Table 1). A side-specific calculation of the respective association of the critical SI angle (CSIA)

to sacral dysmorphic signs did not yield new results of significance (Additional file 1). The interobserver reliability showed a moderate to perfect agreement according to Altmann with Cohen's kappa being 0.42 (right) and 1.00 (left) [14]. The intraclass correlation coefficient according to Fleiss showed excellent agreement for both sides (0.99 and 0.95, respectively) [15].

For the preoperative judgement of the feasibility of iliosacral screw placement, the critical SI angle is an auxiliary parameter with a cut-off value of -14.2° with AUC 0.8722 (95% CI 0.807–0.919) (Table 2). Sensitivity and specificity of the critical SI angle at this cut-off are 85.9 % and 85.7 %, respectively.

Multiple testing showed that the critical SI angle allows for discrimination between impossible and feasible screw placement as well as between feasible and limitedly feasible (using a modified screw angulation) screw placement on both sides (Table 3). However, cases with impossible and limitedly feasible iliosacral screw insertion cannot be discriminated based on the critical SI angle.



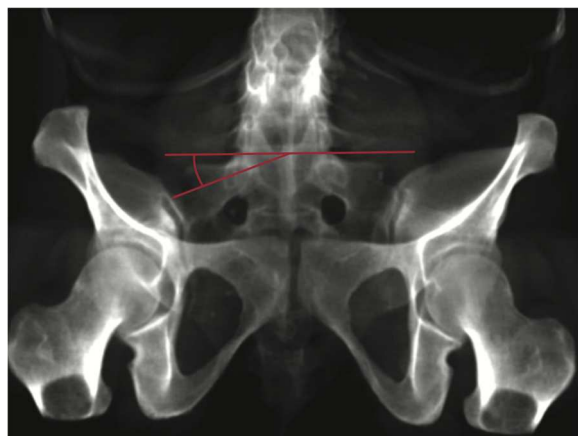

Fig. 4 Practical application of the critical SI angle on a reconstructed outlet view with a dysplastic upper sacral segment (CSIA = -20°)

Discussion

According to Routt, safe iliosacral screw placement relies upon three criteria: accurate reduction of the posterior pelvic ring, thorough understanding of the posterior pelvic anatomy and its variations, and its fluoroscopic visualization of the posterior pelvic ring using standard projections (inlet, outlet, true lateral) [9].

In this study, we found the critical SI angle to facilitate understanding of the posterior pelvic anatomy and to support the decision-making when planning an iliosacral screw fixation in patients with dysplastic upper sacral anatomy. With a sensitivity and specificity of 85.9% and 85.7%, respectively, the critical SI angle predicts the feasibility of safe iliosacral screw insertion in pelvic outlet views. Moreover, based on the critical SI angle, the surgeon can choose to place iliosacral screws using

Table 1 Association of the critical SI angle (CSIA) with signs of upper sacral dysplasia and an intraarticular vacuum phenomenon. Results were adjusted for age and sex as possible confounders. Adjusted differences between sacroiliac joints with and without the respective dysmorphic sign are presented as median with 95% confidence interval

Signs of upper sacral dysplasia			Critical SI angle
Mamillary bodies	No <i>n</i> = 152	Yes <i>n</i> = 39	−10.4° (−15.6° to −5.2°); <i>p</i> < 0.001
Tongue-in-groove	No <i>n</i> = 178	Yes <i>n</i> = 13	3.4° (−5.4° to 12.2°); <i>p</i> = 0.447
Intervertebral disc	No <i>n</i> = 42	Yes <i>n</i> = 149	−3.5° (−8.8° to 1.8°); <i>p</i> = 0.193
Collinearity	No <i>n</i> = 184	Yes <i>n</i> = 7	−8.9° (−20.5° to 2.6°); <i>p</i> = 0.129
Unispherical neuroforamina	No <i>n</i> = 123	Yes <i>n</i> = 68	−0.7° (−5.4° to 4.0°); <i>p</i> = 0.769
Intraarticular vacuum phenomenon	No <i>n</i> = 108	Yes <i>n</i> = 71	−6.8° (−11.3° to 2.4°); <i>p</i> = 0.003

Data in bold signifies *p*-value <0.05.

either a traditional or a modified trajectory into S1 or a S2 trajectory instead. As with any radiographic parameter, possible interreader variations need to be taken into account, especially for measurements close to the cut-off value. In our interreader reliability calculation, we found a moderate to perfect agreement. Even at its cut-off value, the precision and the discriminatory power of the critical SI angle was solid and showed a sufficient sensitivity and specificity.

Radiographic tools for the assessment of the feasibility of iliosacral screw insertion have been proposed before. The lateral sacral triangle method as described by Mendel et al. elaborately investigates the presence of safe S1 corridors for the strictly transverse insertion of iliosacral screws [16]. However, the possibility of angulated screw trajectories is not taken into account. The acute alar slope as delineated by Routt et al. is a qualitative criterion and does not provide cut-off values with regard to the feasibility of iliosacral screw placement [9]. However, as stated before, lateral sacral imaging is still critical for intraoperative understanding of the sacral alar anatomy and for facilitation of safe screw insertion.

Because sacral dysplasia typically affects the anterosuperior portion of the sacral ala, the amount of dysplasia might be underestimated on standard ap-radiographs and is best displayed in the outlet projection. Additionally, Kaiser et al. concluded that the coronal and axial angulation of the upper sacral segment accurately discriminates dysmorphic sacra [11]. Accordingly, we chose

to reconstruct pelvic outlet views rather than more easily obtainable standard ap-views. Gardner et al. showed in their series of 50 pelvises that the upper sacral safe zone for iliosacral screw insertion is 36% smaller and more oblique in dysplastic sacra [17]. Even though this precluded transverse screw placement in all dysmorphic S1 segments, there was sufficient cross-sectional area within the ala in 91% of patients. As a consequence of the obliquely oriented safe zones, Gardner et al. concluded that the standard fluoroscopic markers of sacral dysmorphism must be interpreted differently when placing iliosacral screws. This corresponds to the present results of our analysis. The screw obliquity required was numbered 30° caudal to cranial on the pelvic outlet view and 15° posterior to anterior on the pelvic inlet view. In cases presenting a critical SI angle below the cut-off value of −14°, a C-clamp might be superior to percutaneous screw fixation as primary surgical stabilization measure.

The suitability of the classical radiographic signs of sacral dysplasia in the assessment of iliosacral screw placement has not been investigated so far. With a prevalence of up to 78% (residual disc space S1/S2) in this series of asymptomatic individuals, the significance of these signs should be scrutinized in accordance to the literature [18]. In this regard, the slight male predominance of this trauma population can probably be neglected.

When defining the critical SI angle, we decided to aim the second ray to the most lateral aspect of sacral ala rather than using a tangent to the ascending (or

Table 2 Cut-off of the critical SI angle (CSIA). Results were adjusted for age and sex as possible confounders

	Screw placement impossible <i>n</i> = 21	Screw placement feasible <i>n</i> = 135	Unadjusted RR (95% CI, <i>p</i> value)	Adjusted RR (95% CI, <i>p</i> value)
CSIA ≥ −14.2°	3 (14.3%)	116 (85.9%)	36.6 (9.8 to 136.4) <i>p</i> < 0.001	37.9 (10.0 to 143.5) <i>p</i> < 0.001

RR relative risk

Table 3 Multiple testing of the critical SI angle (CSIA) when compared to feasibility of iliosacral screw insertion. Significance level (p value) has to be corrected according to Bonferroni: significant p value < 0.017

	Impossible (group 1)	Feasible (group 2)	Limited feasible (group 3)	Group 1 vs. 2 Adjusted difference (95% CI), p value	Group 1 vs. 3 Adjusted difference (95% CI), p value	Group 3 vs. 2 Adjusted difference (95% CI), p value
CSIA left (°)	$n = 9$ -29.3 (-31.7 to -29.2)	$n = 69$ -2.9 (-10.4 to 9.6)	$n = 18$ -16.3 (-22.4 to -9.4)	23.8 (14.0 to 33.5) $p < 0.001$	8.4 (-2.8 to 19.36) $p = 0.134$	13.8 (6.8 to 20.8) $p < 0.001$
CSIA right (°)	$n = 12$ -23.0 (-27.3 to -16.2)	$n = 66$ -2.5 (-10.1 to 10.1)	$n = 18$ -14.6 (-19.6 to -8.1)	19.1 (10.5 to 27.8) $p < 0.001$	4.9 (-4.5 to 14.3) $p = 0.294$	11.3 (3.8 to 18.8) $p = 0.004$

descending) upper alar margin because the tangent underestimates flat but very medial defects and overestimates steep and very lateral defects. Moreover, the tangent is more sensitive to changes of the projection angle in the outlet view.

The literature on pelvic ring disruptions is based largely on radiographic images [19]. Many authors have suggested radiographic measurements of displacement in pelvic ring disruptions using pelvic outlet radiographs [20, 21]. However, the reliability of these measurements has been found to be moderate. This is a well-known and well-investigated limitation. We therefore aimed to enhance the accuracy of our measurements by using standardized CT reconstructions that are easily obtainable. The critical SI angle has been investigated in standardized “true” pelvic outlet views, which are not standard projections in the acute trauma setting. Then again, since the strong implementation of whole-body computed tomography in the diagnostic workup of polytraumatized patients due to increased survival pelvic CT data is commonly available and can be easily accessed for MIP reconstructions by the trauma radiologist [22, 23].

With increasing displacement, it becomes more and more difficult to ascertain any radiographic parameter in fractured or disrupted pelvises. In case of large displacement (i.e. vertical shear injuries, severely displaced or comminuted sacral fractures), it is therefore suggested to get radiographs in a pelvic binder—with or without traction.

By contrast, intraoperative guidance is usually provided by fluoroscopy [9]. Here, inlet, outlet and true lateral projections are routinely employed during iliosacral screw fixation. Accordingly, pelvic outlet views considering the individual spinopelvic anatomy can also be obtained by preoperative fluoroscopy as an alternative to CT-based reconstructions. Determination of the critical SI angle can then support the screw vectoring.

The most substantial limitation of this study is that the screw placement in S1 is simply assessed empirically. However, this reflects the clinical practice in acute trauma care and more elaborate measurements such as three-dimensional planning of optimal screw positioning often are inappropriate. The critical SI angle offers a

quick and easy method to evaluate the sacral anatomy from a surgeon's point of view. Moreover, in contrast to the so far established signs of sacral dysmorphism, the critical SI angle is an objective and quantifiable parameter. Thus, it may also be used for comparative and scientific purposes.

In our analysis, the critical SI angle is not capable of adequately discriminating cases with impossible and limited feasible screw placement. This information would be desirable considering that 21% of the sacral alae (14% of patients) investigated are judged not being amenable to iliosacral screw fixation. In the analysis by Gardner et al., this group represents 9% of patients. In this regard, our results with use of the critical SI angle are not critically different to the elaborate measurements conducted Gardner and colleagues.

Intraarticular gas, also referred to as vacuum phenomenon, has been associated to degenerative changes before, especially in the elderly [24–27]. The association of intraarticular gas formation in the SI joint and a far negative critical SI angle might represent the joint degeneration due to relative overload in SI joints with sacral alar dysplasia. Even though the clinical relevance is uncertain, this observation might help explain these pathomorphological changes.

In summary, this article suggests a newly defined parameter with the aim to reduce critical complications on the one hand and to advance the anatomical comprehension of this biomechanically important area. However, with this being a first description an analysis of inter- and intrareader validity and reliability is still lacking and provides another scientific incentive.

Conclusion

The critical SI angle supports the decision-making when planning an iliosacral screw fixation in patients with dysplastic upper sacral anatomy. In this regard, the clinical value of the established signs remains uncertain. When finding a critical SI angle below the cut-off value of -14° , alternative measures for stabilization of the posterior pelvic ring should be considered. In addition, the critical SI angle might predict degenerative changes in the sacroiliac joints.

Abbreviations

AUC: Area under the curve; SI: Critical SI angle; CT: Computed tomography; MIP: Maximum intensity projections; RR: Relative risk; SI: Sacroiliac

Acknowledgements

None.

Authors' contributions

CL and LW drafted the manuscript and carried out radiological measurements. KS accomplished the statistical analyses. GO and CW made substantial contributions in the conception of the study and supervised the conduction of it. CL, LW and GO revised the manuscript. All authors proof-read and approved the manuscript.

Funding

There is no funding source.

Availability of data and materials

All data analysed during this study are included in this published article and its supplements.

Ethics approval and consent to participate

Patients' general consent was obtained prior to study inclusion. The study was approved by the Cantonal Ethics Committee Zurich (ref. 2014-0557).

Consent for publication

Not applicable.

Competing interests

The authors declare that they have no competing interests.

Author details

¹Department of Trauma Surgery, University Hospital Zurich, University of Zurich, Rämistrasse 100, 8091 Zurich, Switzerland. ²Department of Orthopaedics, Balgrist University Hospital, University of Zurich, Forchstrasse 340, 8008 Zurich, Switzerland. ³Department of Orthopaedic, Trauma and Plastic Surgery, University Hospital Leipzig, Liebigstrasse 20, 04103 Leipzig, Germany. ⁴Institute of Emergency Medicine, University Hospital Zurich, University of Zurich, Rämistrasse 100, 8091 Zurich, Switzerland.

Received: 21 August 2019 Accepted: 13 November 2019

Published online: 09 December 2019

References

- Templeman D, Schmidt A, Freese J, Weisman I. Proximity of iliosacral screws to neurovascular structures after internal fixation. *Clin Orthop Relat Res*. 1996;194–8.
- van den Bosch EW, van Zwiene CMA, van Vugt AB. Fluoroscopic positioning of sacroiliac screws in 88 patients. *J Trauma*. 2002;53:44–8.
- Roult MLC, Simonian PT, Mills WJ. Iliosacral screw fixation: early complications of the percutaneous technique. *J Orthop Trauma*. 1997;11:584–9.
- Miller AN, Roult MLC. Variations in sacral morphology and implications for iliosacral screw fixation. *J Am Acad Orthop Surg*. 2012;20:8–16.
- Mendel T, Noser H, Kuervers J, Goehre F, Hofmann GO, Radetzki F. The influence of sacral morphology on the existence of secure S1 and S2 transverse bone corridors for iliosacroiliac screw fixation. *Injury*. Elsevier Ltd. 2013;44:1773–9.
- Hasenboehler EA, Stahel PF, Williams A, Smith WR, Newman JT, Symonds DL, et al. Prevalence of sacral dysmorphism in a prospective trauma population: Implications for a "safe" surgical corridor for sacro-iliac screw placement. *Patient Saf Surg*. BioMed Central Ltd. 2011;5:8.
- Moed BR, Geer BL. S2 iliosacral screw fixation for disruptions of the posterior pelvic ring: a report of 49 cases. *J Orthop Trauma*. 2006;20:378–83.
- Lee JJ, Rosenbaum SL, Martusiewicz A, Holcombe SA, Wang SC, Goulet JA. Transsacral screw safe zone size by sacral segmentation variations. *J Orthop Res*. 2015;33:277–82.
- Roult ML, Simonian PT, Agnew SG, Mann FA. Radiographic recognition of the sacral alar slope for optimal placement of iliosacral screws: a cadaveric and clinical study. *J Orthop Trauma*. 1996;10:171–7.
- Conflitti JM, Graves ML, Chip Routt ML. Radiographic quantification and analysis of dysmorphic upper sacral osseous anatomy and associated iliosacral screw insertions. *J Orthop Trauma*. 2010;24:630–6.
- Kaiser SP, Gardner MJ, Liu J, Routt ML Jr, Morshed S. Anatomic Determinants of Sacral Dysmorphism and Implications for Safe Iliosacral Screw Placement. *J Bone Joint Surg Am*. 2014;96(14):e120.
- Krappinger D, Lindtner RA, Benedikt S. Preoperative planning and safe intraoperative placement of iliosacral screws under fluoroscopic control. *Oper Orthop Traumatol*. 2019 [Epub ahead of print].
- Mostafavi H, Tornetta P 3rd. Radiologic evaluation of the pelvis. *Clin Orthop Relat Res*. 1996;329:6–14.
- Altman DG. *Practical Statistics for Medical Research*: Chapman and Hall; 1991.
- Fleiss J. *The design and analysis of clinical experiments*. Hoboken, NJ, USA: John Wiley & Sons, Inc; 1986. p. i–xiv.
- Mendel T, Noser H, Wohlab D, Stock K, Radetzki F. The lateral sacral triangle—a decision support for secure transverse sacroiliac screw insertion. *Injury*. 2011;42:1164–70.
- Gardner MJ, Morshed S, Nork SE, Ricci WM, Chip Routt ML. Quantification of the upper and second sacral segment safe zones in normal and dysmorphic sacra. *J Orthop Trauma*. 2010;24:622–9.
- Weigelt L, Laux CJ, Slankamenac K, Ngyuen TDL, Osterhoff G, Werner CML. Sacral Dysmorphism and its Implication on the Size of the Sacroiliac Joint Surface. *Clin Spine Surg*. 2018;00:1–5.
- Lefavre KA, Blachut PA, Starr AJ, Slobogean GP, O'Brien PJ. Radiographic displacement in pelvic ring disruption: Reliability of 3 previously described measurement techniques. *J Orthop Trauma*. 2014;28:160–6.
- Lefavre KA, Starr AJ, Reinert CM. Reduction of Displaced Pelvic Ring Disruptions Using a Pelvic Reduction Frame. *J Orthop Trauma*. 2009;23:299–308.
- Sagi HC, Militano U, Caron T, Lindvall E. A comprehensive analysis with minimum 1-year follow-up of vertically unstable transforaminal sacral fractures treated with triangular osteosynthesis. *J Orthop Trauma*. 2009;23:313–9.
- Huber-Wagner S, Lefering R, Quick LM, Körner M, Kay MV, Pfeifer KJ, et al. Effect of whole-body CT during trauma resuscitation on survival: a retrospective, multicentre study. *Lancet*. Working Group on Polytrauma—German Trauma Society (DGU). Cologne. 2009;373:1455–61.
- Gordic S, Alkadhi H, Hodel S, Simmen H-P, Brueesch M, Frauenfelder T, et al. Whole-body CT-based imaging algorithm for multiple trauma patients: radiation dose and time to diagnosis. *Br J Radiol*. 2015;88:20140616.
- Gohil I, Vilensky JA, Weber EC. Vacuum phenomenon: Clinical relevance. *Clin Anat*. 2014;27:455–62.
- Takata Y, Higashino K, Morimoto M, Sakai T, Yamashita K, Abe M, et al. Vacuum phenomenon of the sacroiliac joint: Correlation with sacropelvic morphology. *Asian Spine J*. 2016;10:762–6.
- Lo SSM, Atceken Z, Carone M, Yousem DM. Sacroiliac joint vacuum phenomenon—underreported finding. *Clin Imaging*. Elsevier Inc. 2011;35:465–9.
- Yanagawa Y, Ohsaka H, Jitsuiki K, Yoshizawa T, Takeuchi I, Omori K, et al. Vacuum phenomenon. *Emerg Radiol*. Emergency Radiology. 2016;23:377–82.

Publisher's Note

Springer Nature remains neutral with regard to jurisdictional claims in published maps and institutional affiliations.

Ready to submit your research? Choose BMC and benefit from:

- fast, convenient online submission
- thorough peer review by experienced researchers in your field
- rapid publication on acceptance
- support for research data, including large and complex data types
- gold Open Access which fosters wider collaboration and increased citations
- maximum visibility for your research: over 100M website views per year

At BMC, research is always in progress.

Learn more biomedcentral.com/submissions

