



Diagnosis and treatment of rotatory knee instability

Hughes, Jonathan D ; Rauer, Thomas ; Gibbs, Christopher M ; Musahl, Volker

Abstract: **BACKGROUND** Rotatory knee instability is an abnormal, complex three-dimensional motion that can involve pathology of the anteromedial, anterolateral, posteromedial, and posterolateral ligaments, bony alignment, and menisci. To understand the abnormal joint kinematics in rotatory knee instability, a review of the anatomical structures and their graded role in maintaining rotational stability, the importance of concomitant pathologies, as well as the different components of the knee rotation motion will be presented. **MAIN BODY** The most common instability pattern, anterolateral rotatory knee instability in an anterior cruciate ligament (ACL)-deficient patient, will be discussed in detail. Although intra-articular ACL reconstruction is the gold standard treatment for ACL injury in physically active patients, in some cases current techniques may fail to restore native knee rotatory stability. The wide range of diagnostic options for rotatory knee instability including manual testing, different imaging modalities, static and dynamic measurement, and navigation is outlined. As numerous techniques of extra-articular tenodesis procedures have been described, performed in conjunction with ACL reconstruction, to restore anterolateral knee rotatory stability, a few of these techniques will be described in detail, and discuss the literature concerning their outcome. **CONCLUSION** In summary, the essence of reducing anterolateral rotatory knee instability begins and ends with a well-done, anatomic ACL reconstruction, which may be performed with consideration of extra-articular tenodesis in a select group of patients.

DOI: <https://doi.org/10.1186/s40634-019-0217-1>

Posted at the Zurich Open Repository and Archive, University of Zurich

ZORA URL: <https://doi.org/10.5167/uzh-179459>

Journal Article

Published Version



The following work is licensed under a Creative Commons: Attribution 4.0 International (CC BY 4.0) License.

Originally published at:

Hughes, Jonathan D; Rauer, Thomas; Gibbs, Christopher M; Musahl, Volker (2019). Diagnosis and treatment of rotatory knee instability. *Journal of Experimental Orthopaedics*, 6(1):48.


DOI: <https://doi.org/10.1186/s40634-019-0217-1>

REVIEW

Open Access



Diagnosis and treatment of rotatory knee instability

Jonathan D. Hughes¹ , Thomas Rauer², Christopher M. Gibbs¹ and Volker Musahl^{1*}

Abstract

Background: Rotatory knee instability is an abnormal, complex three-dimensional motion that can involve pathology of the anteromedial, anterolateral, posteromedial, and posterolateral ligaments, bony alignment, and menisci. To understand the abnormal joint kinematics in rotatory knee instability, a review of the anatomical structures and their graded role in maintaining rotational stability, the importance of concomitant pathologies, as well as the different components of the knee rotation motion will be presented.

Main Body: The most common instability pattern, anterolateral rotatory knee instability in an anterior cruciate ligament (ACL)-deficient patient, will be discussed in detail. Although intra-articular ACL reconstruction is the gold standard treatment for ACL injury in physically active patients, in some cases current techniques may fail to restore native knee rotatory stability. The wide range of diagnostic options for rotatory knee instability including manual testing, different imaging modalities, static and dynamic measurement, and navigation is outlined. As numerous techniques of extra-articular tenodesis procedures have been described, performed in conjunction with ACL reconstruction, to restore anterolateral knee rotatory stability, a few of these techniques will be described in detail, and discuss the literature concerning their outcome.

Conclusion: In summary, the essence of reducing anterolateral rotatory knee instability begins and ends with a well-done, anatomic ACL reconstruction, which may be performed with consideration of extra-articular tenodesis in a select group of patients.

Keywords: Rotatory knee instability, Lateral tenodesis, Anterolateral

Background

The concept of rotatory knee instability was introduced in 1870 by French surgeon Paul Segond while studying the role of rotation in causing knee injuries with hemarthrosis [63]. Segond's lone orthopaedic publication provided the first description of knee injuries resulting from forced rotational motion, and earned him the still-used eponym, the Segond Fracture [63] (Fig. 1). In 1968, Slocum described anteromedial rotatory instability after knee injury as a "pathologically increased outward rotation of the tibia on the femur" [88]. In 1976, Hughston et al. introduced a classification system which included anteromedial instability, anterolateral instability, posterolateral instability, or combined rotational injury of the knee [36, 37]. As such, rotatory knee instability is a large and complex topic.

Studying this injury in smaller subdivisions of pathology involving the anteromedial, anterolateral, posteromedial, and posterolateral ligaments, bony alignment, and menisci allows one to form an understanding of this vast topic, which is vital to properly diagnose and treat rotatory knee disorders [66]. This report will discuss the etiology, diagnosis, and treatment of each type of rotatory knee instability; however, particular attention will be given to anterolateral rotatory knee instability due to the limited understanding and controversial treatment recommendations surrounding this particular instability pattern and the anterolateral capsular complex.

Review

Anteromedial rotatory instability

Etiology

Anteromedial rotatory instability (AMRI) results from excessive valgus strain with simultaneous external rotation of the knee, leading to pathologic anterior subluxation of

* Correspondence: musahlv@upmc.edu

¹Department of Orthopaedic Surgery, UPMC Freddie Fu Sports Medicine Center, University of Pittsburgh, 3200 S. Water St, Pittsburgh, PA 15203, USA
Full list of author information is available at the end of the article

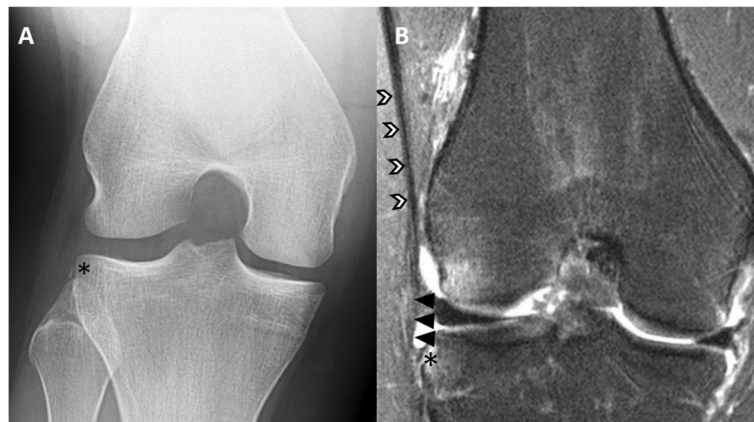

Fig. 1 Radiograph (a) and magnetic resonance imaging exam (b) of a Second fracture with injury to the anterolateral capsule. The black star denotes the Second fracture, or an avulsion fracture off the lateral tibial plateau. The black and white errors denote the iliotibial band, while the black arrows demonstrate the anterolateral capsule

the medial tibial plateau relative to the medial femoral condyle [19]. AMRI can be caused by injury to the superficial and deep medial collateral ligaments (MCL), posterior capsule, and posterior medial corner (PMC). The PMC, which is comprised of the posterior horn of the medial meniscus, posterior oblique ligament (POL), semimembranosus expansions, meniscotibial ligaments, and oblique popliteal ligament, normally functions to provide static and dynamic stabilization to the medial aspect of the knee [86, 88]. Of these various structures,

the POL is consistently implicated in different injury patterns [92].

Recently, lesions within the posterior horn of the medial meniscus, including root tears (Fig. 2) and ramp lesions, have been implicated in rotatory knee instability [67, 75, 85, 89]. A ramp lesion is a complete, longitudinal lesion of the posterior horn medial meniscus that occurs within the periphery of the meniscus (Fig. 3). These lesions are frequently missed on radiographic examination, and can be missed on arthroscopic examination. A

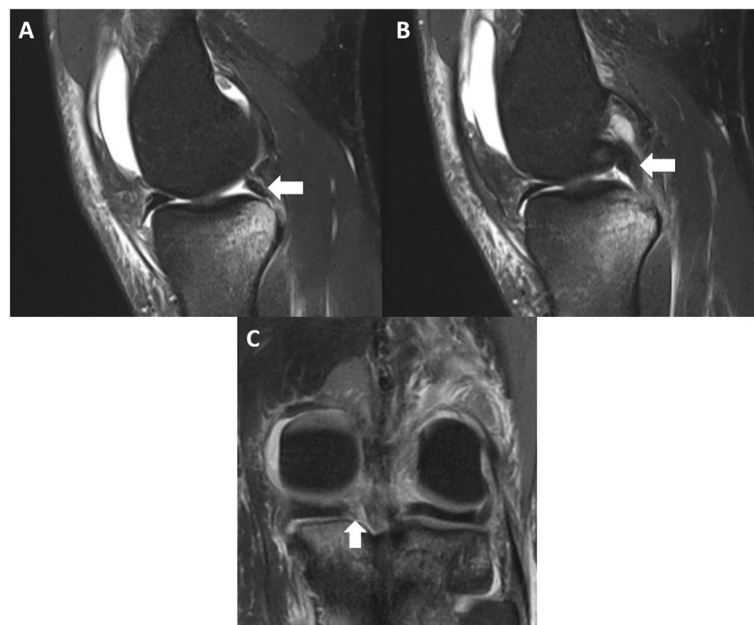

Fig. 2 A magnetic resonance imaging of a medial meniscus root tear in conjunction with an anterior cruciate ligament tear. The white arrows point to the meniscus root as it enters its insertion on the tibia. On the top images (a and b), there is fluid underneath the root with no clear attachment to the tibia. The bottom image (c) demonstrates no clear attachment of the root to the tibia



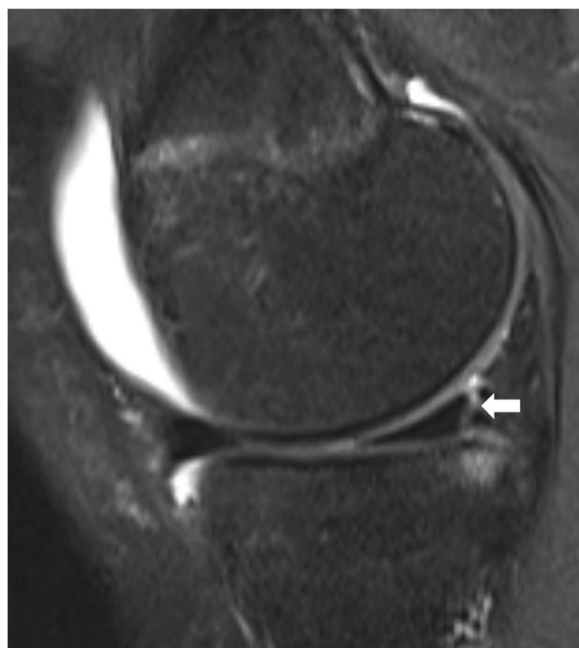

Fig. 3 A ramp lesion on a sagittal magnetic resonance imaging exam (MRI). The white arrow points to a peripheral tear in the posterior horn of the medial meniscus, aka a ramp lesion. These lesions are often missed on MRI, and even during arthroscopic examination

supplemental portal through the notch during arthroscopic examination may be required to fully evaluate for these lesions.

Diagnosis

AMRI is clinically evaluated with physical examination findings of pain in the medial and postero-medial aspects of the knee as well as increased laxity with abduction stress applied at 30 degrees of knee flexion, coupled with anterior rotatory subluxation of the medial tibial plateau relative to the corresponding femoral condyle [86]. Another useful clinical test includes the rotatory instability test, which is an anterior drawer test with the knee in 15 degrees of external rotation. Pathologically increased anterior and lateral displacement of the tibia is considered a positive test [88]. A positive dial test, consisting of increased external rotation at 30 and 90 degrees of knee flexion with anterior subluxation of the medial tibial plateau, is also indicative of a complete injury to the medial structures causing AMRI [19]. Finally, meniscal instability manifesting as medial or lateral subluxation can also be assessed during abduction and adduction stress to the knee [86].

Imaging studies can prove useful in the diagnosis of AMRI. Radiographic analysis can reveal increased medial compartment gapping under valgus stress [46].

MRI is also useful for delineating the extent of involvement of medial structures [86, 92].

Treatment

Isolated grade I and II MCL injuries are treated nonoperatively, consisting of rest, ice, and elevation with or without bracing and rehabilitation [19, 92]. Isolated treatment can also be considered for grade III MCL injury; however concomitant cruciate ligament injury, or avulsion of the distal superficial MCL external to the pes anserinus insertion, is typically considered an indication for surgical repair of the MCL with or without the POL [19]. A variety of surgical techniques have been described. Acute repair typically involves addressing the superficial or deep MCL and using this for attachment of PMC structures as a sheet of tissue; chronic reconstruction involves various methods of using auto- or allograft to recreate the medial structures of the knee [92].

Posterolateral rotatory instability

Etiology

Posterolateral Rotatory Instability (PLRI) is a relatively rare injury involving injury to the arcuate ligament complex, comprised of the lateral collateral ligament (LCL), arcuate ligament, popliteus muscle and tendon, and lateral head of the gastrocnemius. PLRI usually is the result of a hyperextension, varus moment, and rotatory force on the knee [13]. This causes the lateral tibial plateau to subluxate posteriorly in relation to the lateral femoral condyle [23].

Diagnosis

PLRI can be diagnosed on physical exam by multiple exam maneuvers. While ambulating into the examination room, the patient may demonstrate a varus thrust and stance phase knee hyperextension during gait [13]. Increased posterior tibial translation at 30 degrees of knee flexion is indicative of an isolated posterolateral corner (PLC) injury, while increased laxity at 30 and 90 degrees of knee flexion is indicative of concomitant PLC and PCL injury [13]. Lateral compartment widening under varus stress applied with gentle internal rotation of the tibia at 0 and 30 degrees of knee flexion occurs in combined LCL and PLC injuries [13]. The external-rotation recurvatum test is performed by grasping bilateral great toes and lifting the leg off of the examination surface, with positive findings including knee recurvatum, tibial external rotation, and increased varus deformity [13]. The posterolateral external rotation test is performed at both 30 and 90 degrees of knee flexion by applying a posterior force couple with external rotation of the tibia; positive test consisting of posterolateral subluxation of the lateral tibial plateau at 30 degrees only is indicative of isolated PLRI. If posterolateral subluxation of the lateral tibial plateau occurs at both 30

and 90 degrees, concomitant PCL injury should be suspected [13]. A reverse pivot shift test consists of applying a valgus load with the tibia in external rotation while bringing the knee from flexion to extension. A positive test includes a palpable shift or jerk as the posteriorly subluxated medial tibia reduces, indicating possible PLRI [13]. Finally, a standing apprehension test, in which the knee is slightly flexed while bearing weight, is reported to be 100% for PLRI, with a positive test of internal rotation of the lateral femoral condyle relative to the tibial plateau with the subjective feeling of “giving way”.

Imaging studies, including varus stress and full-length weightbearing radiographs, to assess overall limb alignment can be helpful in the diagnosis and surgical planning of PLRI. MRI may also be useful for delineation of injury to individual structures in the PLC [13].

Treatment

Cases of mild instability may be managed nonoperatively with a brief period of immobilization followed by rehabilitation in a select group of patients; however, symptomatic instability with functional limitations or PLRI with concomitant cruciate ligament injury necessitates surgical intervention for optimal outcomes [13]. In general, direct repair is preferred and is often possible within 2 weeks of injury; however, in cases in which the tissue quality is not amenable to direct repair or the injury is more chronic in nature, reconstruction with allograft and capsular advancement may be required [23]. Different techniques have been described, including those that are purely fibular-based or those that involved both the tibia and fibula [17, 47, 48].

Anterolateral rotatory instability

Etiology

An understanding of the pathoanatomy of anterolateral rotatory instability (ALRI) has been complicated by the wide variety of nomenclature used in the literature. The anterolateral stabilizing structures of the knee have been referred to by many names, including the mid-third lateral capsular layer, anterior oblique band of the fibular collateral ligament, the capsulo-osseous layer of the iliotibial band (ITB), the anterolateral ligament (ALL), the anterolateral capsule, and the anterolateral complex [28, 30] (Fig. 4).

Many structures play a role in rotatory knee stability, but similar to the nomenclature of structures, there remains controversy as to the relative role that each structure plays in maintaining rotational integrity. Early work showed that anterior cruciate ligament (ACL) incompetence is necessary for pathologic internal rotation of the tibia on the femur, as division of the anterolateral structures of the knee with an intact ACL did not produce significant tibial internal rotation on the femur [52]. In a biomechanical study of ACL-deficient and

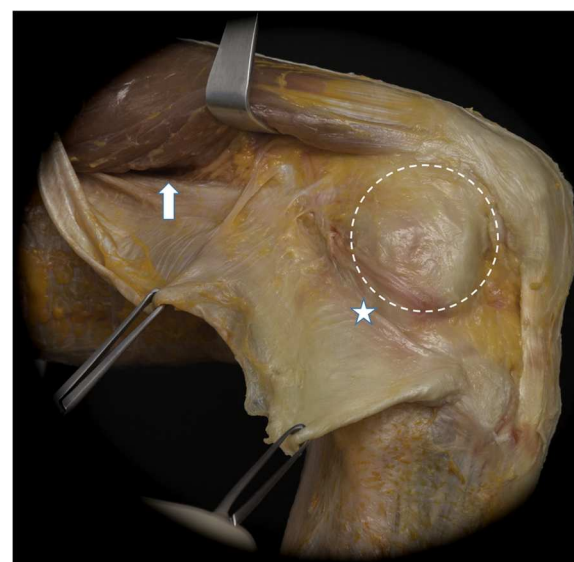

Fig. 4 An anatomic dissection of the lateral aspect of a right knee, with the iliotibial band (ITB) cut and reflected posteriorly (within clamps). The Kaplan fibers (arrow) can be seen running from the superficial ITB, which play a role in rotatory knee stability. The posterior fibers of the ITB (star) blend with the capsulo-osseous layer and the deep ITB to insert on Gerdy's tubercle. The lateral knee capsule (dotted circle) is also identified

intact knees, the authors suggested that the ITB played the role of primary restraint to internal tibial rotation, particularly with greater knee flexion; however, a separate study reported that a positive pivot shift test still occurred in ACL-deficient knees with an intact ITB and a portion of the anterolateral complex known as the ALL, suggesting that these anterolateral structures are secondary stabilizers to the ACL in controlling internal tibial rotation [42, 71]. Additionally, rotatory instability, as demonstrated by the pivot shift test, is drastically improved following ACL reconstruction (ACL-R) [10]. Sectioning of the portion of the anterolateral complex described as the ALL increased internal rotation in an ACL-deficient knee by 2.7 degrees during a simulated pivot shift test, suggesting that the structures of the anterolateral knee play a secondary role in controlling tibial rotation [80]. One study showed that the fibers described as the ALL provided more significant resistance to internal rotation than the ACL at flexion angles > 30 degrees, whereas the ACL provided more significant resistance at flexion angles < 30 degrees [15, 73]. Similarly, the in situ force in the ACL during simulated pivot shift testing was significantly greater than the forces in the anterolateral corner (ALC) at low flexion angles, but significantly lower at higher degrees of knee flexion, inferring that joint position is an important factor in determining the primary component responsible for rotational integrity [4]. Moreover, the lateral meniscus and bony morphology of the distal femur

have been shown to play a role in maintaining rotatory knee stability [65, 77].

Recently, efforts have been initiated to improve both the nomenclature and functional description of the anterolateral structures of the knee. The International ALC consensus group met in 2017. They concluded that the ALL is a structure with considerably variable gross morphology between individuals that resides in the anterolateral capsule, and that the ACL is the primary resistance to rotation at near extension, with secondary stabilization provided by the ITB with Kaplan fibers, lateral meniscus, ALL and anterolateral capsule [26].

Diagnosis

Rotatory knee instability in the ACL-deficient knee is an abnormal, complex three-dimensional motion comprised of translation and rotation along a helical axis [11, 16]. When discussing rotatory knee instability, distinction must be made between axial rotation laxity envelope, coupled rotation, and dynamic laxity [6, 16, 69, 81]. Axial rotation laxity envelope describes the maximum internal and external tibial rotation under a defined load [16, 69]. Coupled rotation refers to the obligatory internal tibial rotation that occurs during anterior tibial translation when an anterior tibial load is applied [16, 81]. The dynamic laxity of the knee, which is the tibial rotation during a giving way symptom, is assessed by the pivot shift test.

ALRI can be evaluated by manual testing consisting mainly of the pivot shift test, imaging modalities including radiographs or magnetic resonance imaging (MRI), static or dynamic measurement, navigation with dynamic radio-stereometry, stereo-dynamic fluoroscopy, opto-electronic measurement, electromagnetic measurement, and by accelerometers [16]. The pivot shift test is the only dynamic and most specific clinical test for ACL injury, as well as the most representative of knee dysfunction and predictive of patient outcome [5, 16, 32, 49]. It has been argued that dynamic radiographs have only limited significance in the evaluation of rotatory knee instability [16]. By using the Porto-Knee Testing Device (PKTD®, Soplast, Valongo, Portugal) that applies a specified anterior load and internal rotation torque to the knee, the dynamic MRI can observe rotatory knee instability with a differential cut-off value of 3.5 mm between the medial and lateral tibial plateau [16, 21]. A recent MRI study showed that even static anterior subluxation of the lateral tibial plateau of 3.0 mm or greater was associated with high-grade rotatory knee instability [51]. Besides the above mentioned imaging modalities, several systems of static measurement of rotational knee instability have been described in the last two decades [9, 56, 62, 64, 72, 84]. All static, and therefore passive, measurement methods are similar in that a special device applies a rotational torque to the lower leg while the angle of rotation is documented at defined knee

flexion angles [16]. While these methods are well validated, straightforward applications, they do exhibit some limitations including possible motion between the leg and the device, the passive nature of constraints, and the requirement to measure the complete range of rotation [16]. However, various studies have postulated that the static measurements do not sufficiently describe the complex nature of rotatory knee instability [7, 33].

The pivot shift test is the most specific clinical test for ACL injury, and works by assessing kinematic dysfunction of the ACL-deficient knee during simulation of a rotatory knee injury mechanism [5, 32, 40, 87]. The pivot shift test is divided into two phases, an anterior subluxation of the lateral tibia plateau and its spontaneous reduction [25, 32]. Many studies have expressed concern regarding obtaining objective and quantitatively reliable measurements due to the variability of test application amongst different physicians [32, 70]. In order to address this concern, a standardized procedure of the pivot shift test, based on a prior published technique, was introduced at the Panther Global Summit in Pittsburgh, USA, in August 2012 [25, 32]. Another study reported that measuring the anterior translation of the lateral tibial plateau rather than global rotation could provide a convenient and reliable evaluation of the pivot shift test corresponding to a clinical grading scale [3, 16, 32]. A quantitative evaluation of the pivot shift test can be achieved with the assistance of different navigation systems using dynamic radio-stereometry, stereo-dynamic fluoroscopy, opto-electronic measurement, or electromagnetic measurement [7, 12, 14, 16, 20, 34, 39, 44, 45, 54, 74]. The disadvantages of the navigated measurement methods are their limited availability, as they cannot be used outside the operating room, are invasive, and are expensive, making them impractical in the clinical setting [16, 32]. Other techniques to quantify the pivot shift test measure the acceleration of the tibia on the femur during the pivot shift test with accelerometers or gyroscope sensors [8, 43, 53, 55, 59]. Recently, a study demonstrated a simple, reliable, and affordable quantitative evaluation of the lateral pivot shift test by a video-based image analysis measurement using the iPad [32].

Treatment

Surgical fixation to address pathologic anterolateral knee rotation with extra-articular tenodesis (LET) procedures has been present for decades. In the 1970's, surgeons treated ACL-deficient knees with various LET procedures, without concomitant ACL-R, until two landmark studies illustrated that LET grafts merely provided temporary stability with poor long-term outcomes [41, 82, 94]. Due to these poor long term outcomes, surgeons addressed ACL-deficient knees with intra-articular ACL-R alone. As the years passed, various studies demonstrated no difference

in functional outcomes between ACL-R and ACL-R with concomitant LET [1, 91]. Recently, however, as ACL-R failures continue to occur and surgical technique improves, renewed interest in LET procedures has arisen in order to improve rotatory control of the knee [18]. Numerous techniques have been described, performed in conjunction with ACLR, a few of which are briefly detailed below in the surgical technique section.

Surgical technique

Before consideration of LET procedures, a well-done anatomic ACL-R must be performed, as described previously [2, 24]. This includes placing the graft in the center of the anatomic footprints of the ACL on the tibia and femur. (Fig. 5) Once the decision is made to proceed with LET, a 5 cm incision is made on the lateral side of the knee over the distal ITB, with sharp dissection through skin and subcutaneous tissue. The ITB is identified and harvested as described below.

Lemaire [50] Lemaire described the first LET procedure in 1967. This technique involves harvesting a strip of ITB, detaching it proximally, and then passing it deep to the LCL. It is looped through a drill tunnel at the origin of the lateral gastrocnemius muscle, then passed deep to the LCL and sutured to itself at Gerdy's tubercle. The graft is tensioned with the knee in external rotation and 30 degrees of flexion.

Modified Lemaire [95] A 1 cm strip of ITB is harvested and detached proximally. The graft is passed deep to the LCL and attached to the superolateral femur. The site is first prepared by decorticating it with a periosteal elevator. A small staple is used to attach the graft to the prepared insertion site, with the knee in 60 degrees of flexion and neutral rotation.

MacIntosh et al. [58] This technique, detailed in 1976, involves harvesting a strip of ITB, detaching it proximally, and tunneling it deep to the LCL. An osteoperiosteal flap is then developed posterior to the origin of the LCL, under which the strip is passed. The flap is then reattached, creating a sling over the top of the iliotibial strip. The strip is tunneled through the lateral intermuscular septum, and then passed distally, deep to the LCL, and sutured to itself at Gerdy's tubercle. The graft is tensioned with the knee in external rotation and at 90 degrees of flexion.

Losee et al. [57] First described in 1978, this surgical procedure, termed the "sling and reef operation", entails harvesting a strip of iliotibial tract and detaching it proximally. The strip is then passed deep to the LCL, through a drill tunnel starting at the superior aspect of the insertion of the lateral gastrocnemius muscle and ending at the LCL origin, and secured at Gerdy's tubercle. The graft is

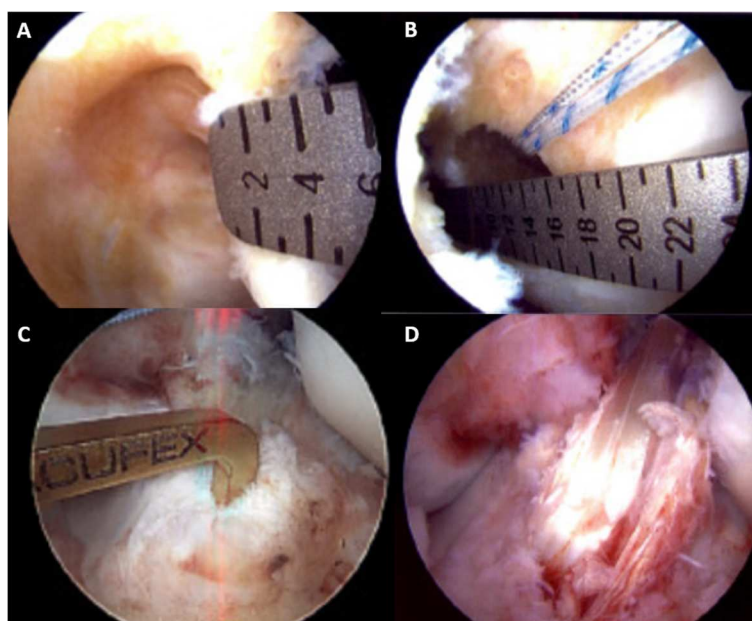

Fig. 5 Anatomic anterior cruciate ligament (ACL) reconstruction on a left knee. **a** demonstrates 3–4 mm of posterior wall remaining after reaming the femoral tunnel, viewed from the anteromedial portal. **b** shows the anatomic position of the femoral tunnel viewed from the anteromedial portal, placed within the femoral footprint on the posterior aspect of the condyle. **c**, viewed from the anterolateral portal, demonstrates the tip aimer placed in the center of the tibial footprint. **d** demonstrates the final anatomic ACL reconstruction

tensioned with the knee in external rotation and flexed to 30 degrees.

Marcacci et al. [61] This technique, described in 1998, combines ACL-R with an LET, for a combined intra-articular and extra-articular reconstruction. The semitendinosis and gracilis tendons are harvested and detached proximally, while maintaining their distal attachment. A standard ACL tibial tunnel is created, through which the graft is passed. The intra-articular graft is then passed through the femoral notch, over the top of the femoral condyle, deep to the LCL, and finally attached to Gerdy's tubercle. The graft is tensioned with the knee in external rotation and flexed to 30 degrees.

Author's technique (Fig. 6) The authors prefer to perform a modification of the Lemaire technique whenever the patient has high grade rotatory instability, persistent intraoperative rotational instability after anatomic ACL-R, and when addressing of concomitant pathology.

Concomitant pathology

It is imperative that the treating physician search for concomitant pathology in high grade rotatory knee laxity and revision cases. Bony morphology on the tibia and femur have been associated with an increased risk of ACL injury and rotatory knee laxity. An increased posterior tibial slope was found to predict high-grade rotatory knee laxity, while a smaller medial tibial depth and increased lateral tibial plateau slope have been associated with increased risk of ACL injuries [29, 78, 79]. Distal femoral characteristics, such as an increased posterior femoral condylar depth, a decreased notch width and notch width index have been associated with risk of ACL injury and persistent instability after ACL injury [38, 77, 93]. Meniscus tears, especially root tears, can cause increased rotatory knee laxity in an ACL-deficient knee [35, 85, 89]. These

injuries, especially root tears, can easily be missed on preoperative MRI (Fig. 2). If these characteristics are identified preoperatively, consideration for LET in conjunction with ACL-R may be warranted, as well as osteotomies in the revision setting to address the bony pathology.

Outcomes

As techniques have evolved and our knowledge of the knee improved, a trend to include an LET has emerged. Initially, various authors concluded that LET over constrains the knee and results in poor long-term outcomes [68, 83]. However, recent studies have found contradictory results. One study demonstrated the addition of LET to ACL-R can be an effective procedure, and showed minimal complications at two-year follow-up [90]. Another study reported only 2 (out of 54) patients had greater than 5 mm side-to-side difference in anterior-posterior laxity at long-term follow, with 90% of the patients having good or excellent IKDC scores [60]. A recent long-term follow-up study demonstrated the addition of LET to ACL-R had improved knee stability with no increased risk of osteoarthritis, and a decreased rate of ACL failure [22]. Various studies have shown the addition of LET to an anatomic ACL-R decreased rotational knee laxity with no increased risk of osteoarthritis [22, 31, 60, 76, 89]. Most recently, a multicenter, randomized clinical trial (STABILITY I) compared anatomic ACL-R with hamstring autograft with combined ACL-R and LET, utilizing a Modified Lemaire technique. This study specifically assessed high risk patients, including those that had two of the three following criteria: generalized laxity, returning to high risk/pivoting sports, and grade 2 pivot shift or greater. The authors concluded that ACL-R with LET in a select group of young patients significantly reduces graft failure and persistent anterolateral rotatory knee laxity at 2 years post operatively [27]. Currently, there is an ongoing multicenter, randomized control trial (STABILITY II) comparing ACL-R with quadriceps tendon and bone-patellar tendon-bone autografts with and without the addition of LET.

Conclusion

Rotatory knee instability is a complex diagnosis requiring prompt identification and appropriate surgical intervention. Various clinical and radiographic tools are available for the treating surgeon to diagnose this condition. Importantly, to address both medial and lateral rotatory knee instability patterns, the surgeon should address concomitant pathology, such as meniscus, root, or collateral ligament injury. In addition, especially in complex revision scenarios the bony morphology should be considered. The essence of reducing rotatory knee instability begins and ends with a well-done, anatomic ACL reconstruction, which may be performed with consideration of LET in a select group of patients.

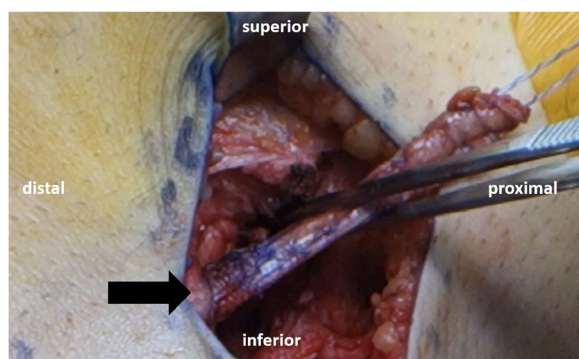

Fig. 6 The modified Lemaire technique on a left knee. A 1 cm × 8 cm strip of iliotibial band is harvested and detached proximally. The graft is passed deep to the LCL (black arrow) and attached superolaterally to the distal femur at Lemaire's point with a staple (forceps)

Abbreviations

ACL: Anterior cruciate ligament; ACL-R: Anterior cruciate ligament reconstruction; ALC: Anterolateral corner; ALL: Anterolateral ligament; ALRI: Anterolateral rotatory instability; AMRI: Anteromedial rotatory instability; ITB: Iliotibial band; LCL: Lateral collateral ligament; LET: Lateral extra-articular tenodesis; MCL: Medial collateral ligament; MRI: Magnetic resonance imaging; PCL: Posterior cruciate ligament; PLC: Posterolateral corner; PLRI: Posterolateral rotatory instability; PMC: Posteromedial corner; POL: Posterior oblique ligament

Acknowledgements

Not applicable

Authors' contributions

JDH, TR, CMG performed the literature review and primary preparation of this manuscript. VM assisted with literature review, initial drafting of the manuscript, as well as editing and final draft preparation. All authors read and approved the final manuscript.

Funding

Not applicable

Availability of data and materials

Not applicable

Ethics approval and consent to participate

Not applicable

Consent for publication

Not applicable

Competing interests

The authors declare that they have no competing interests.

Author details

¹Department of Orthopaedic Surgery, UPMC Freddie Fu Sports Medicine Center, University of Pittsburgh, 3200 S. Water St, Pittsburgh, PA 15203, USA.

²Department of Trauma Surgery, University Hospital Zurich, Zurich, Switzerland.

Received: 7 November 2019 Accepted: 13 December 2019

Published online: 21 December 2019

References

- Anderson AF, Snyder RB, Lipscomb AB (2001) Anterior cruciate ligament reconstruction a prospective randomized study of three surgical methods. *Am J Sports Med* 29:272–279
- Araujo PH, Kfuri Junior M, Ohashi B, Hoshino Y, Zaffagnini S, Samuelsson K et al (2014) Individualized ACL reconstruction. *Knee Surg Sports Traumatol Arthrosc* 22:1966–1975
- Bedi A, Musahl V, Lane C, Citak M, Warren RF, Pearle AD (2010) Lateral compartment translation predicts the grade of pivot shift: a cadaveric and clinical analysis. *Knee Surg Sports Traumatol Arthrosc* 18:1269–1276
- Bell KM, Rahnemai-Azar AA, Irarrazaval S, Guenther D, Fu FH, Musahl V et al (2018) In situ force in the anterior cruciate ligament, the lateral collateral ligament, and the anterolateral capsule complex during a simulated pivot shift test. *J Orthop Res* 36:847–853
- Benjaminse A, Gokeler A, van der Schans CP (2006) Clinical diagnosis of an anterior cruciate ligament rupture: a meta-analysis. *J Orthop Sports Phys Ther* 36:267–288
- Berruto M, Uboldi F, Gala L, Marelli B, Albisetti W (2013) Is triaxial accelerometer reliable in the evaluation and grading of knee pivot-shift phenomenon? *Knee Surg Sports Traumatol Arthrosc* 21:981–985
- Bigozzi S, Zaffagnini S, Lopomo N, Fu FH, Irrgang JJ, Marcacci M (2010) Clinical relevance of static and dynamic tests after anatomical double-bundle ACL reconstruction. *Knee Surg Sports Traumatol Arthrosc* 18:37–42
- Borgstrom PH, Markolf KL, Foster B, Petrigliano FA, McAllister DR (2014) Use of a gyroscope sensor to quantify tibial motions during a pivot shift test. *Knee Surg Sports Traumatol Arthrosc* 22:2064–2069
- Branch TP, Browne JE, Campbell JD, Siebold R, Freedberg HI, Arendt EA et al (2010) Rotational laxity greater in patients with contralateral anterior cruciate ligament injury than healthy volunteers. *Knee Surg Sports Traumatol Arthrosc* 18:1379–1384
- Bull AE, Earnshaw PH, Smith A, Katchburian MV, ANA H, Amis AA (2002) Intraoperative measurement of knee kinematics in reconstruction of the anterior cruciate ligament. *J Bone Joint Surg* 84-B:1075–1081
- Bull AM, Amis AA (1998) The pivot-shift phenomenon: a clinical and biomechanical perspective. *Knee* 5:141–158
- Bull AM, Earnshaw PH, Smith A, Katchburian MV, Hassan AN, Amis AA (2002) Intraoperative measurement of knee kinematics in reconstruction of the anterior cruciate ligament. *J Bone Joint Surg Br* 84:1075–1081
- Chen FS, Rokito AS, Pitman MI (2000) Acute and chronic posterolateral rotatory instability of the knee. *J Am Acad Orthop Surg* 8:97–110
- Citak M, Suero EM, Rozell JC, Bosscher MR, Kuestermeyer J, Pearle AD (2011) A mechanized and standardized pivot shifter: technical description and first evaluation. *Knee Surg Sports Traumatol Arthrosc* 19:707–711
- Claes S, Vereecke E, Maes M, Victor J, Verdonk P, Bellemans J (2013) Anatomy of the anterolateral ligament of the knee. *J Anat* 223:321–328
- Colombet P, Jenny JY, Menetrey J, Plaweski S, Zaffagnini S (2012) Current concept in rotational laxity control and evaluation in ACL reconstruction. *Orthop Traumatol Surg Res* 98:S201–S210
- Dickens CJF, Kilcoyne CK, Kluk CM, Rue CJ-P (2011) The posterolateral corner: surgical approach and technique overview. *J Knee Surg* 24:151–158
- Draganich LF, Reider B, Ling M, Samuelson M (1990) An in vitro study of an intraarticular and extraarticular reconstruction in the anterior cruciate ligament deficient knee. *Am J Sports Med* 18:262–266
- Engebretsen L, Lind M (2015) Anteromedial rotatory laxity. *Knee Surg Sports Traumatol Arthrosc* 23:2797–2804
- Engebretsen L, Wijdicks CA, Anderson CJ, Westerhaus B, LaPrade RF (2012) Evaluation of a simulated pivot shift test: a biomechanical study. *Knee Surg Sports Traumatol Arthrosc* 20:698–702
- Espregueira-Mendes J, Pereira H, Sevivas N, Passos C, Vasconcelos JC, Monteiro A et al (2012) Assessment of rotatory laxity in anterior cruciate ligament-deficient knees using magnetic resonance imaging with Porto-knee testing device. *Knee Surg Sports Traumatol Arthrosc* 20:671–678
- Ferretti A, Monaco E, Ponzio A, Basigliani L, Iorio R, Caperna L et al (2016) Combined intra-articular and extra-articular reconstruction in anterior cruciate ligament deficient knee: 25 years later. *Arthroscopy* 32(10):2039–2047
- Flandry F, Sinco SM (2006) Surgical treatment of chronic posterolateral rotatory instability of the knee using capsular procedures. *Sports Med Arthrosc Rev* 14:44–50
- Fu FH, van Eck CF, Tashman S, Irrgang JJ, Moreland MS (2015) Anatomic anterior cruciate ligament reconstruction: a changing paradigm. *Knee Surg Sports Traumatol Arthrosc* 23:640–648
- Galway HR, MacIntosh DL (1980) The lateral pivot shift: a symptom and sign of anterior cruciate ligament insufficiency. *Clin Orthop Relat Res* 147:45–50
- Getgood A, Brown C, Lording T, Amis A, Claes S, Geeslin A et al (2019) The anterolateral complex of the knee: results from the international ALC consensus group meeting. *Knee Surg Sports Traumatol Arthrosc* 27:166–176
- Getgood AM, Bryant D, Litchfield RB, McCormack RG, Heard M, MacDonald PB et al (2019) Lateral Extra-Articular Tenodesis Reduces Failure of Hamstring Tendon Autograft ACL Reconstruction-Two Year Outcomes from the STABILITY Study Randomized Clinical Trial. *Orthop J Sports Med* 7:232596711952325900280
- Guenther D, Griffith C, Lesniak B, Lopomo N, Grassi A, Zaffagnini S et al (2015) Anterolateral rotatory instability of the knee. *Knee Surg Sports Traumatol Arthrosc* 23:2909–2917
- Hashemi J, Chandrashekar N, Mansouri H, Gill B, Slauterbeck JR, Schutt RC et al (2010) Shallow medial Tibial plateau and steep medial and lateral Tibial slopes: new risk factors for anterior cruciate ligament injuries. *Am J Sports Med* 38:54–62
- Herbst E, Albers M, Burnham JM, Fu FH, Musahl V (2017) The anterolateral complex of the knee. *Orthop J Sports Med* 5:2325967117730805
- Hewison CE, Tran MN, Kaniki N, Remtulla A, Bryant D, Getgood AM (2015) Lateral extra-articular Tenodesis reduces rotational laxity when combined with anterior cruciate ligament reconstruction: a systematic review of the literature. *Arthroscopy* 31:2022–2034
- Hoshino Y, Araujo P, Ahlden M, Samuelsson K, Muller B, Hofbauer M et al (2013) Quantitative evaluation of the pivot shift by image analysis using the iPad. *Knee Surg Sports Traumatol Arthrosc* 21:975–980
- Hoshino Y, Kuroda R, Nagamune K, Araki D, Kubo S, Yamaguchi M et al (2012) Optimal measurement of clinical rotational test for evaluating anterior cruciate ligament insufficiency. *Knee Surg Sports Traumatol Arthrosc* 20:1323–1330

34. Hoshino Y, Kuroda R, Nagamune K, Yagi M, Mizuno K, Yamaguchi M et al (2007) In vivo measurement of the pivot-shift test in the anterior cruciate ligament-deficient knee using an electromagnetic device. *Am J Sports Med* 35:1098–1104
35. Hoshino Y, Miyaji N, Nishida K, Nishizawa Y, Araki D, Kanzaki N et al (2019) The concomitant lateral meniscus injury increased the pivot shift in the anterior cruciate ligament-injured knee. *Knee Surg Sports Traumatol Arthrosc* 27:646–651
36. Hughston JCA, James R, Cross MJ, Moschi A (1976) Classification of knee ligament instabilities part 1. The Medial Compartment and Cruciate Ligaments. *J Bone Joint Surg* 58-A:159–172
37. Hughston JCA, James R, Cross MJ, Moschi A (1976) Classification of knee ligament instabilities part II. The Lateral Compartment. *J Bone Joint Surg* 58-A:173–179
38. Ireland ML, Ballantyne BT, Little K, McClay IS (2001) A radiographic analysis of the relationship between the size and shape of the intercondylar notch and anterior cruciate ligament injury. *Knee Surg Sports Traumatol Arthrosc* 9:200–205
39. Ishibashi Y, Tsuda E, Yamamoto Y, Tsukada H, Toh S (2009) Navigation evaluation of the pivot-shift phenomenon during double-bundle anterior cruciate ligament reconstruction: is the posterolateral bundle more important? *Arthroscopy* 25:488–495
40. Jakob RP, Staubli HU, Deland JT (1987) Grading the pivot shift. Objective tests with implications for treatment. *J Bone Joint Surg Br* 69:294–299
41. Kennedy J, Stewart R, Walker DM (1978) Anterolateral rotatory instability of the knee joint. An early analysis of the Ellison procedure. *J Bone Joint Surg Am* 60:1031–1039
42. Kittl C, El-Daou H, Athwal KK, Gupte CM, Weiler A, Williams A et al (2016) The role of the anterolateral structures and the ACL in controlling laxity of the intact and ACL-deficient knee. *Am J Sports Med* 44:345–354
43. Kopf S, Kauert R, Halpaap J, Jung T, Becker R (2012) A new quantitative method for pivot shift grading. *Knee Surg Sports Traumatol Arthrosc* 20:718–723
44. Labbe DR, de Guise JA, Mezghani N, Godbout V, Grimard G, Baillargeon D et al (2011) Objective grading of the pivot shift phenomenon using a support vector machine approach. *J Biomech* 44:1–5
45. Lane CG, Warren RF, Stanford FC, Kendoff D, Pearle AD (2008) In vivo analysis of the pivot shift phenomenon during computer navigated ACL reconstruction. *Knee Surg Sports Traumatol Arthrosc* 16:487–492
46. LaPrade RF, Bernhardson AS, Griffith CJ, Macalena JA, Wijdicks CA (2009) Correlation of Valgus stress radiographs with medial knee ligament injuries: an in vitro biomechanical study. *Am J Sports Med* 38:330–338
47. LaPrade RF, Johansen S, Wentorf FA, Engebretsen L, Esterberg JL, Tso A (2004) An analysis of an anatomical posterolateral knee reconstruction: an in vitro biomechanical study and development of a surgical technique. *Am J Sports Med* 32:1405–1414
48. Larson RV (2001) Isometry of the lateral collateral and popliteofibular ligaments and techniques for reconstruction using a free semitendinosus tendon graft. *Oper Tech Sports Med* 9:84–90
49. Leitz Z, Losee RE, Jokl P, Johnson TR, Feagin JA (2005) Implications of the pivot shift in the ACL-deficient knee. *Clin Orthop Relat Res* 436:229–236
50. Lemaire M (1967) Ruptures anciennes du ligament croise anterieur du genou. *J Chir* 93:311–320
51. Lian J, Novaretti JV, Sheehan AJ, Patel NK, Whaley S, Popchak A et al (2019) Static lateral Tibial plateau subluxation predicts high-grade rotatory knee laxity in anterior cruciate ligament-deficient knees. *Am J Sports Med* 47:277–284
52. Lipke JM, Janecki CJ, Nelson CL, McLeod P, Thompson C, Thompson J et al (1981) The role of incompetence of the anterior cruciate and lateral ligaments in anterolateral and anteromedial instability. A biomechanical study of cadaver knees. *JBJS* 63:954–960
53. Lopomo N, Signorelli C, Bonanzinga T, Marcheggiani Muccioli GM, Visani A, Zaffagnini S (2012) Quantitative assessment of pivot-shift using inertial sensors. *Knee Surg Sports Traumatol Arthrosc* 20:713–717
54. Lopomo N, Zaffagnini S, Bignozzi S, Visani A, Marcacci M (2010) Pivot-shift test: analysis and quantification of knee laxity parameters using a navigation system. *J Orthop Res* 28:164–169
55. Lopomo N, Zaffagnini S, Signorelli C, Bignozzi S, Giordano G, Marcheggiani Muccioli GM et al (2012) An original clinical methodology for non-invasive assessment of pivot-shift test. *Comput Methods Biomech Biomed Engin* 15:1323–1328
56. Lorbach O, Wilmes P, Theisen D, Brockmeyer M, Maas S, Kohn D et al (2009) Reliability testing of a new device to measure tibial rotation. *Knee Surg Sports Traumatol Arthrosc* 17:920–926
57. Losee RE, Johnson TR, Southwick W (1978) Anterior subluxation of the lateral tibial plateau. A diagnostic test and operative repair. *J Bone J Surg Am* 60:1015–1030
58. MacIntosh D (1976) Lateral substitution reconstruction. In proceedings of the Canadian Orthopaedic Association. *J Bone Joint Surg* 58:142
59. Maeyama A, Hoshino Y, Debandi A, Kato Y, Saeki K, Asai S et al (2011) Evaluation of rotational instability in the anterior cruciate ligament deficient knee using triaxial accelerometer: a biomechanical model in porcine knees. *Knee Surg Sports Traumatol Arthrosc* 19:1233–1238
60. Marcacci M, Zaffagnini S, Giordano G, Iacono F, Presti ML (2009) Anterior cruciate ligament reconstruction associated with extra-articular Tenodesis a prospective clinical and radiographic evaluation with 10-to 13-year follow-up. *Am J Sports Med* 37:707–714
61. Marcacci M, Zaffagnini S, Iacono F, Neri M, Loreti I, Petitto A (1998) Arthroscopic intra-and extra-articular anterior cruciate ligament reconstruction with gracilis and semitendinosus tendons. *Knee Surg Sports Traumatol Arthrosc* 6:68–75
62. Mayr HO, Hoell A, Bernstein A, Hube R, Zeiler C, Kalteis T et al (2011) Validation of a measurement device for instrumented quantification of anterior translation and rotational assessment of the knee. *Arthroscopy* 27:1096–1104
63. Murgier J, Devitt BM, Sevre J, Feller JA, Cavaignac E (2019) The origin of the knee anterolateral ligament discovery: a translation of Segond's original work with commentary. *Arthroscopy* 35:684–690
64. Musahl V, Bell KM, Tsai AG, Costic RS, Allaire R, Zantop T et al (2007) Development of a simple device for measurement of rotational knee laxity. *Knee Surg Sports Traumatol Arthrosc* 15:1009–1012
65. Musahl V, Citak M, O'Loughlin PF, Choi D, Bedi A, Pearle AD (2010) The effect of medial versus lateral Meniscectomy on the stability of the anterior cruciate ligament-deficient knee. *Am J Sports Med* 38:1591–1597
66. Musahl V, Zaffagnini S, LaPrade R, Hirschmann MT, Karlsson J (2015) The challenge of treating complex knee instability. *Knee Surg Sports Traumatol Arthrosc* 23:2769–2770
67. Naendrup J-H, Pfeiffer TR, Chan C, Nagai K, Novaretti JV, Sheehan AJ et al (2019) Effect of meniscal ramp lesion repair on knee kinematics, bony contact forces, and in situ forces in the anterior cruciate ligament. *Am J Sports Med* 47:3195–3202
68. Neyret P, Palomo J, Donell S, Dejour H (1994) Extra-articular tenodesis for anterior cruciate ligament rupture in amateur skiers. *Br J Sports Med* 28:31–34
69. Nielsen S, Ovesen J, Rasmussen O (1984) The anterior cruciate ligament of the knee: an experimental study of its importance in rotatory knee instability. *Arch Orthop Trauma Surg* 103:170–174
70. Noyes FR, Grood ES, Cummings JF, Wroble RR (1991) An analysis of the pivot shift phenomenon. The knee motions and subluxations induced by different examiners. *Am J Sports Med* 19:148–155
71. Noyes FRH, Lauren E, Levy M (2017) Rotational knee instability in ACL-deficient knees: role of the anterolateral ligament and Iliotibial band as defined by Tibiofemoral compartment translations and rotations. *J Bone Joint Surg* 99:305–314
72. Park HS, Wilson NA, Zhang LQ (2008) Gender differences in passive knee biomechanical properties in tibial rotation. *J Orthop Res* 26:937–944
73. Parsons EM, Gee AO, Spiekerman C, Cavanagh PR (2015) The biomechanical function of the anterolateral ligament of the knee. *Am J Sports Med* 43:669–674
74. Pearle AD, Kendoff D, Musahl V, Warren RF (2009) The pivot-shift phenomenon during computer-assisted anterior cruciate ligament reconstruction. *J Bone Joint Surg Am* 91(Suppl 1):115–118
75. Peltier A, Lording T, Maubisson L, Ballis R, Neyret P, Lustig S (2015) The role of the meniscotibial ligament in posteromedial rotational knee stability. *Knee Surg Sports Traumatol Arthrosc* 23:2967–2973
76. Pernin J, Verdonk P, Si Selmi TA, Massin P, Neyret P (2010) Long-term follow-up of 24.5 years after intra-articular anterior cruciate ligament reconstruction with lateral extra-articular augmentation. *Am J Sports Med* 38:1094–1102
77. Pfeiffer TR, Burnham JM, Kanakamedala AC, Hughes JD, Zlotnicki J, Popchak A et al (2019) Distal femur morphology affects rotatory knee instability in patients with anterior cruciate ligament ruptures. *Knee Surg Sports Traumatol Arthrosc* 27:1514–1519

78. Rahnama-Azar AA, Abebe ES, Johnson P, Labrum J, Fu FH, Irrgang JJ et al (2016) Increased lateral tibial slope predicts high-grade rotatory knee laxity pre-operatively in ACL reconstruction. *Knee Surg Sports Traumatol Arthrosc.* <https://doi.org/10.1007/s00167-016-4157-3>
79. Rahnama-Azar AA, Yaseen Z, van Eck CF, Irrgang JJ, Fu FH, Musahl V (2016) Increased lateral Tibial plateau slope predisposes male college football players to anterior cruciate ligament injury. *J Bone Joint Surg Am* 98:1001–1006
80. Rasmussen MT, Nitri M, Williams BT, Moulton SG, Cruz RS, Dornan GJ et al (2016) An in vitro robotic assessment of the anterolateral ligament, part 1: secondary role of the anterolateral ligament in the setting of an anterior cruciate ligament injury. *Am J Sports Med* 44:585–592
81. Robinson J, Carrat L, Granchi C, Colombet P (2007) Influence of anterior cruciate ligament bundles on knee kinematics: clinical assessment using computer-assisted navigation. *Am J Sports Med* 35:2006–2013
82. Schindler OS (2012) Surgery for anterior cruciate ligament deficiency: a historical perspective. *Knee Surg Sports Traumatol Arthrosc* 20:5–47
83. Schon JM, Moatshe G, Brady AW, Cruz RS, Chahla J, Dornan GJ et al (2016) Anatomic anterolateral ligament reconstruction of the knee leads to overconstraint at any fixation angle. *Am J Sports Med* 44(10):2546–2556 [0363546516652607](https://doi.org/10.1177/0363546516652607)
84. Shultz SJ, Shimokochi Y, Nguyen AD, Schmitz RJ, Beynon BD, Perrin DH (2007) Measurement of varus-valgus and internal-external rotational knee laxities in vivo—part II: relationship with anterior-posterior and general joint laxity in males and females. *J Orthop Res* 25:989–996
85. Shybut TB, Vega CE, Haddad J, Alexander JW, Gold JE, Noble PC et al (2015) Effect of lateral meniscal root tear on the stability of the anterior cruciate ligament-deficient knee. *Am J Sports Med* 43:905–911
86. Sims WF, Jacobson KE (2004) The posteromedial corner of the knee: medial-sided injury patterns revisited. *Am J Sports Med* 32:337–345
87. Slocum DB, James SL, Larson RL, Singer KM (1976) Clinical test for anterolateral rotary instability of the knee. *Clin Orthop Relat Res* 118:63–69
88. Slocum DB, Larson RL (1968) Rotatory instability of the knee: its pathogenesis and a clinical test to demonstrate its presence. *J Bone Joint Surg* 50-A:211–225
89. Song GY, Zhang H, Wang QQ, Zhang J, Li Y, Feng H (2016) Risk factors associated with grade 3 pivot shift after acute anterior cruciate ligament injuries. *Am J Sports Med* 44:362–369
90. Sonnery-Cottet B, Thaumat M, Freychet B, Pupim BH, Murphy CG, Claes S (2015) Outcome of a combined anterior cruciate ligament and anterolateral ligament reconstruction technique with a minimum 2-year follow-up. *Am J Sports Med* 43:1598–1605
91. Strum GM, Fox JM, Ferkel RD, Dorey FH, Del Pizzo W, Friedman MJ et al (1989) Intraarticular versus intraarticular and extraarticular reconstruction for chronic anterior cruciate ligament instability. *Clin Orthop Relat Res* 245:188–198
92. Tibor LM, Marchant MH, Taylor DC, Hardaker WT, Garrett WE, Sekiya JK (2010) Management of Medial-Sided Knee Injuries, part 2: posteromedial corner. *Am J Sports Med* 39:1332–1340
93. Uhorchak JM, Scoville CR, Williams GN, Arciero RA, St Pierre P, Taylor DC (2003) Risk factors associated with noncontact injury of the anterior cruciate ligament: a prospective four-year evaluation of 859 west point cadets. *Am J Sports Med* 31:831–842
94. Warren RF, Marshall JL (1978) Injuries of the anterior cruciate and medial collateral ligaments of the knee: a long-term follow-up of 86 cases-part II. *Clin Orthop Relat Res* 136:198–211
95. Williams A, Ball S, Stephen J, White N, Jones M, Amis A (2017) The scientific rationale for lateral tenodesis augmentation of intra-articular ACL reconstruction using a modified ‘Lemaire’ procedure. *Knee Surg Sports Traumatol Arthrosc* 25:1339–1344

Publisher's Note

Springer Nature remains neutral with regard to jurisdictional claims in published maps and institutional affiliations.

Submit your manuscript to a SpringerOpen[®] journal and benefit from:

- Convenient online submission
- Rigorous peer review
- Open access: articles freely available online
- High visibility within the field
- Retaining the copyright to your article

Submit your next manuscript at ► [springeropen.com](https://www.springeropen.com)